



22101448572




E. Renshaw

Owens Coll.









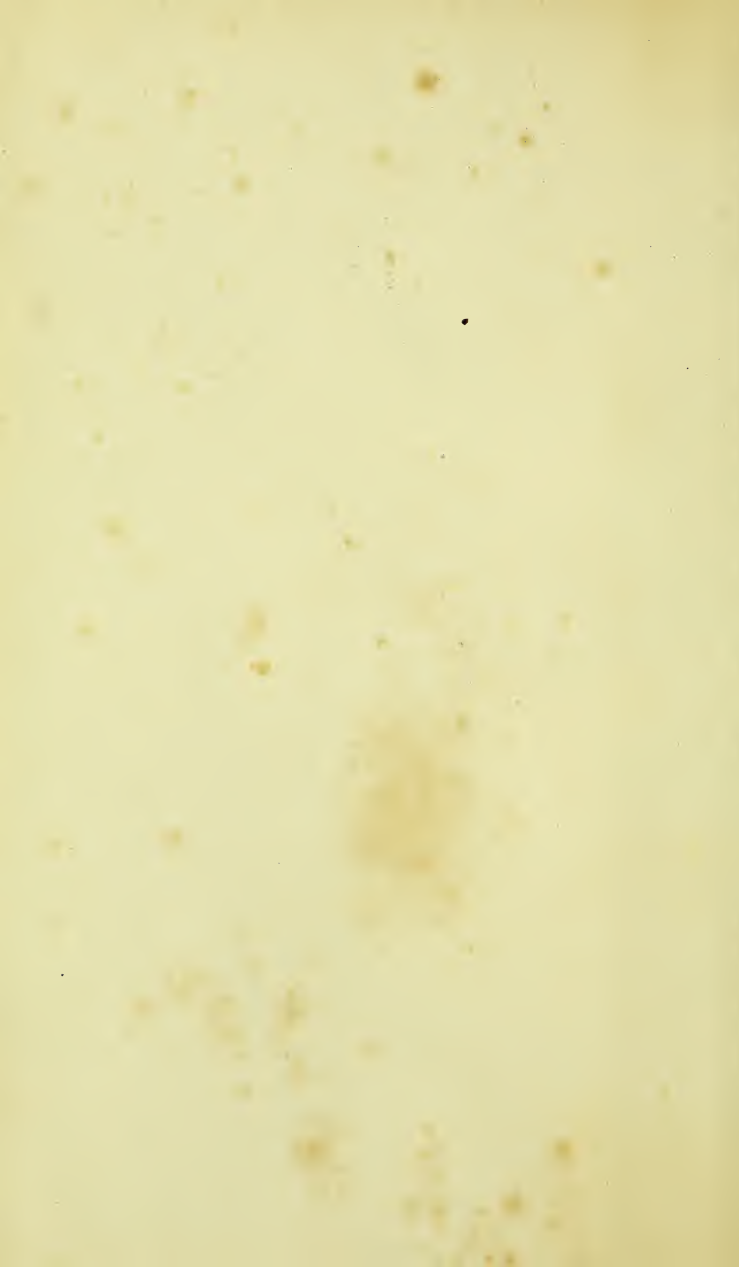

Digitized by the Internet Archive  
in 2014

<https://archive.org/details/b20386242>



DEMONSTRATIONS  
OF  
A N A T O M Y.

Robert-Smith Remond

LONDON:  
SPOTTISWOODES and SHAW,  
New-street-Square.



DEMONSTRATIONS  
OF  
ANATOMY;  
BEING  
A Guide to the Knowledge  
OF THE  
HUMAN BODY BY DISSECTION.

BY  
GEORGE VINER ELLIS,  
PROFESSOR OF ANATOMY IN UNIVERSITY COLLEGE, LONDON.

THIRD EDITION, REVISED.

LONDON:  
TAYLOR, WALTON, AND MABERLY,  
BOOKSELLERS AND PUBLISHERS TO UNIVERSITY COLLEGE,  
UPPER GOWER STREET, AND IVY LANE, PATERNOSTER ROW.

1852. 41

Hgley 4 223 11 0  
S13. S. 2  
S7B

WELLCOME INSTITUTE LIBRARY	
Coll.	weIMCmec
Call No.	Q54
	1852
	E47d

M15093



## P R E F A C E.

---

IN this edition of my "Demonstrations of Anatomy," I have endeavoured to make the work more complete by the correction of inaccuracies, and to render it more efficient, as a guide to dissection, by the introduction of such alterations as are suited to the increased attention that is now given to the study of Practical Anatomy.

No alteration has been made in the original plan of the work, which consists of a system of dissections of the several parts of the body after the following method: — "In the examination of a part the attention of the student is directed first to its limits, to the superficial prominences of bone or muscle, and to the impressions that point out the situation of the subjacent vessels. The different strata interposed between the surface and the bones are next examined in succession, with reference particularly to the natural position of the several objects and their connections one with another, so that they may be observed in much the same order as they would be met with in an operation of surgery. The anatomical description of the whole is likewise arranged in conformity with the mode of dissection, and each blood-vessel, nerve, or other structure, is described only to such an extent as it may be laid bare in the region under examination."

The instructions for conducting the progressive stages of a dissection having been carefully revised, are better adapted to aid the student in following the more difficult

directions, and to assist him in recognising objects that become visible on the removal of the superficial parts.

In consequence of the short period that has elapsed since the publication of the former edition, the necessary additions are not numerous, though the diligent student in Anatomy will, doubtless, perceive that the present is not a mere reprint of the former volume.

G. V. E.

Oct. 1. 1852.

# CONTENTS.

---

## CHAPTER I.

### DISSECTION OF THE HEAD AND NECK.

	Page
<i>Section</i> 1. External Parts of the Head - - -	1
2. Internal Parts of the Head - - -	9
3. The Face - - -	22
4. The Orbit - - -	42
5. The Neck, right side - - -	52
Posterior triangular space - - -	56
Front of the Neck - - -	60
Anterior triangular space - - -	63
6. Pterygo-maxillary Region - - -	85
7. Sub-maxillary Region - - -	97
8. Superior Maxillary Nerve and Vessels - - -	104
9. Deep Vessels and Nerves of the Neck - - -	106
10. Left Side of the Neck - - -	122
11. The Pharynx - - -	127
12. The Mouth - - -	137
13. Cavity of the Nose - - -	139
14. Spheno-palatine and Otic Ganglia, Facial and Nasal Nerves, and Internal Maxillary Artery - -	144
15. The Tongue - - -	153
16. The Larynx - - -	161
17. Hyoid Bone, Cartilages and Ligaments of the Larynx, Structure of the Trachea - -	169
18. Prevertebral Muscles and the Vertebral Vessels -	175
19. Ligaments of the first two Cervical Vertebrae, and of the Clavicle - - -	178

## CHAPTER II.

### DISSECTION OF THE BRAIN.

<i>Section</i> 1. Membranes and Vessels - - -	183
2. Origin of the Cranial Nerves - - -	190

				Page
<i>Section</i>	3. Medulla Oblongata and Pons Varolii	-	-	197
	4. The Cerebrum, or Great Brain	-	-	205
	The under Surface, or the Base	-	-	206
	The upper Surface	-	-	211
	The Interior	-	-	213
	Structure of the Cerebrum	-	-	226
	5. The Cerebellum, or Little Brain	-	-	229
	Surfaces and Lobes	-	-	230
	Structure of the Mass	-	-	233
	Fourth Ventricle	-	-	235

## CHAPTER III.

## DISSECTION OF THE UPPER LIMB.

<i>Section</i>	1. The Wall of the Thorax, and the Axillary Space	-	-	244
	2. Scapular Muscles, Vessels, Nerves, and Ligaments	-	-	264
	3. The Front of the Arm	-	-	273
	Back of the Arm	-	-	284
	4. The Front of the Fore-arm	-	-	289
	5. The Palm of the Hand	-	-	304
	6. The Back of the Fore-arm	-	-	316
	7. Ligaments of the Elbow, Wrist, and Hand	-	-	324

## CHAPTER IV.

## DISSECTION OF THE THORAX.

<i>Section</i>	1. Cavity of the Thorax	-	-	336
	The Pleuræ	-	-	339
	Connections of the Lung	-	-	341
	The Pericardium	-	-	343
	The Heart and its large Vessels	-	-	345
	Nerves of the Thorax	-	-	369
	The Trachea, and the Characters and Structure of the Lung	-	-	374
	Parts in Front of the Spine and the Cord of the Sympathetic	-	-	380
	Parietes of the Thorax	-	-	388
	2. Ligaments of the Trunk	-	-	391
	Articulation of the Ribs to the Vertebrae	-	-	391
	Articulation of the Ribs to the Sternum	-	-	393
	Articulations of the Sternum	-	-	393
	Articulations of the Vertebrae	-	-	393



## CHAPTER V.

## DISSECTION OF THE BACK.

	Page
First Layer of Muscles - - - - -	398
Second Layer of Muscles - - - - -	404
Third Layer of Muscles - - - - -	406
Fourth Layer of Muscles with Vessels and Nerves - -	408
Fifth Muscular Layer, and the Sacral Nerves - -	417

## CHAPTER VI.

## DISSECTION OF THE SPINAL CORD.

Membranes of the Cord - - - - -	423
Roots of the Spinal Nerves - - - - -	427
Vessels of the Cord - - - - -	430
Form and Divisions of the Cord - - - - -	431
Structure of the Cord, and the deep Origin of the Nerves -	433
Intra-spinal Vessels - - - - -	435

## CHAPTER VII.

## DISSECTION OF THE PERINÆUM.

<i>Section</i> 1. Perinæum of the Male - - - - -	437
Posterior Half of the Space - - - - -	439
Anterior Half of the Space - - - - -	443
Operation of Lithotomy - - - - -	454
2. Perinæum of the Female - - - - -	455

## CHAPTER VIII.

## DISSECTION OF THE ABDOMEN.

<i>Section</i> 1. Wall of the Abdomen - - - - -	458
2. Hernia of the Abdomen - - - - -	482
3. Cavity of the Abdomen - - - - -	493
Connections of the Viscera - - - - -	495
Peritoneum and its Folds - - - - -	501
Mesenteric Vessels and Part of the Sympathetic Nerve - - - - -	506
Connections of the Aorta and Vena Cava - -	512
Connections of the Duodenum and Pancreas -	513

	Page
Vessels and Nerves of the Chylo-poietic Viscera	515
Sympathetic and Vagus Nerves - -	520
<i>Section</i> 4. Anatomy of the Abdominal Viscera - -	524
The Stomach - - - -	524
The Small Intestine - - - -	527
The Large Intestine - - - -	532
The Pancreas - - - -	536
The Spleen - - - -	538
The Liver - - - -	540
The Gall Bladder - - - -	547
The Kidney and the Ureter - - - -	549
The Supra-renal Capsule - - - -	554
The Testis and the Vas Deferens - - - -	555
5. Vessels of the Abdomen and some deep Muscles -	561
6. Lumbar Plexus and the Cord of the Sympathetic Nerve - - - - -	576

#### DISSECTION OF THE PELVIS.

<i>Section</i> 1. Fascia of the Cavity and the Muscles of the Pelvic Outlet - - - - -	581
2. Connections of the Viscera in the Male - -	586
3. Connections of the Viscera in the Female - -	594
4. Vessels and Nerves of the Pelvis - - -	599
5. Anatomy of the Viscera of the Male - -	610
The Prostate Gland and the Seminal Vesicles	611
The Urinary Bladder - - -	614
The Urethra and the Penis - - -	617
The Rectum - - - -	622
6. Anatomy of the Viscera of the Female - -	624
External Organs of Generation - -	625
The Vagina - - - -	627
The Uterus - - - -	629
Ovaries and Fallopian Tubes - - -	631
Bladder, Urethra, and Rectum - - -	634
7. Internal Muscles of the Pelvis - - -	635
Articulations of the Pelvis - - -	636

#### CHAPTER IX.

##### DISSECTION OF THE LOWER LIMB.

<i>Section</i> 1. The Front of the Thigh - - - -	645
Femoral Hernia - - - -	655
Deep Muscles, Vessels, and Nerves on the Front of the Thigh - - - -	664

	Page
Deep Parts on the inner Side of the Thigh -	674
2. The Buttock, or the Gluteal Region -	682
3. The Back of the Thigh and the Popliteal Space -	694
4. The Back of the Leg - - -	704
5. The Sole of the Foot - - -	715
6. The Front of the Leg and the Dorsum of the Foot	727
7. Ligaments of the Knee, Ankle, and Foot -	737

## CHAPTER X.

## DISSECTION OF THE EYE.

Sclerotic Coat and Cornea - - - -	756
Choroid Coat and Ciliary Processes - - -	759
Ciliary Ligament and Muscle - - - -	762
The Iris - - - - -	762
Ciliary Vessels and Nerves - - - -	764
The Retina and Jacob's Membrane - - -	765
Vitreous Body, and Hyaloid Membrane, with the Canal of Petit - - - - -	768
Crystalline Lens and its Capsule - - - -	770

## CHAPTER XI.

## DISSECTION OF THE EAR.

The Auditory Canal - - - - -	773
The Tympanum, with its Vessels and Nerves - - -	775
Ossicles of the Tympanum, and their Muscles and Ligaments -	778
The Osseous Labyrinth of the Inner Ear - - -	783
Vestibule - - - - -	783
Semicircular Canals - - - - -	784
Cochlea and its Septum - - - - -	785
The Membranous Labyrinth, or Sacs - - - -	788
Utricle - - - - -	789
Saccule - - - - -	789
Blood-vessels of the Labyrinth - - - - -	790
Nerve of the Cochlea and of the Membranous Sacs - -	791



# DEMONSTRATIONS OF ANATOMY.

---

## CHAPTER I.

### DISSECTION OF THE HEAD AND NECK.

#### SECTION I.

##### EXTERNAL PARTS OF THE HEAD.

THE superficial parts of the head should be first examined, so as to allow the speedy removal of the brain. On the left side of the head the muscles are to be seen, and on the opposite side the vessels and nerves are to be displayed. Directions respecting the dissection.

For the subsequent guidance of the student it may be here stated, at the outset, how much of the dissection has to be finished whilst the body lies on the back. The parts described in the first sixty pages are to be learnt before the position is altered to allow of the dissection of the back ; but should want of time necessitate an omission of some part, the examination of the facial nerve (p. 39.) can be best deferred till a subsequent stage. Certainly the orbit, and the posterior triangular space on both sides of the neck, should be dissected before the first position of the body is changed. Concerning time.

*Position.*—During the examination of the scalp, the body lies on the back, with the head raised to a suitable height and turned to the right side. Position of the body.

*MUSCLES OF THE EXTERNAL EAR.*—Three muscles fix the outer ear to the side of the head. Two are above it, one elevating, the other drawing it forwards ; and the third, a Muscles of the ear.

retrahent muscle, is behind the ear. There are other special muscles of the cartilage of the ear, which will be afterwards described.

Dissec-  
tion of  
upper  
muscles,

*Dissection.*—When the ear has been drawn down by hooks, the position of the two upper muscles will be indicated by a slight prominence between it and the head; and the extent of their muscular fibres will be reached by means of the two following incisions, made no deeper than the skin. One of these is to be directed upwards along the cutaneous ridge before-mentioned and the side of the head, for about three inches; and the other, from before backwards close above the ear, for nearly the same distance, so that the two may join at a right angle. On carefully raising the flaps of skin from below upwards, and removing some subjacent tissue, the thin muscular fibres will come into view—the more anterior constituting the *atrahens*, and the posterior the *attollens aurem* muscle.

of pos-  
terior  
muscle.

When the ear is drawn forwards, a ridge marks in like manner the situation of the posterior muscle. To remove the integuments, let the scalpel be carried down, about an inch behind the ear, from the transverse cut above, as far as to a level with the lobule of the ear, and then forwards below the lobule. After the piece of skin included by these cuts is reflected towards the ear, the retrahent muscle will be easily found beneath the subcutaneous tissue, for it is stronger though deeper than the others.

Attra-  
hens-  
aurem  
muscle

The *ATTRAHENS AUREM* is a small fan-shaped muscle that *arises* from the aponeurosis of the occipito-frontalis, near its anterior part. Its fibres are directed backwards, and are *inserted* into the projection on the front of the rim of the ear. This muscle is united with the following at its origin, but a cellular interval exists between them near the ear. Beneath it are the temporal vessels.

is united  
with  
next.

Attol-  
lens  
aurem  
muscle.

The *ATTOLLENS AUREM* has the same form as the preceding, though its fibres are longer and more marked. Arising also from the tendon of the occipito-frontalis, the fibres converge to their *insertion* into the inner or cranial surface of the pinna of the ear, into an eminence corresponding to the navicular fossa on the opposite aspect.

Retra-  
hens  
aurem

The *RETRAHENS AUREM* (*musculi retrahentes*, Alb.) consists of two or three roundish, but separate bundles of fibres,



which are stronger than those of the other muscles. The fibres *arise* from the root of the mastoid process, and pass almost transversely forwards to be *inserted* by aponeurotic fibres into the lower part of the ear (concha) at its cranial aspect. The posterior auricular artery and nerve are in connection with this muscle. consists of two or three bundles.

The OCCIPITO-FRONTALIS MUSCLE covers the arch of the skull, and consists of an anterior and a posterior fleshy part, with an intervening tendon. Occipito-frontalis.

*Dissection.*—On the same side of the head (the left) the occipito-frontalis is to be dissected. To bring this muscle into view, a cut may be made along the middle line of the skull, from the root of the nose to a little below the occipital protuberance, and this may be connected in front with the transverse incision on the side of the head. The flap of skin, thus marked out, is to be raised from before and thrown backwards, when the dissector will observe first the anterior fleshy part of the muscle, next a white shining thin aponeurosis, and lastly the posterior fleshy belly towards the outer part of the cranium. The student should bear in mind that the aponeurosis of the muscle is easily taken away with the granular fat; and should the under surface of the flap of the integuments have a white instead of a yellow appearance, he may infer he is removing that aponeurosis. Occipito-frontalis how seen.

The *anterior* or *frontal* part is a thin muscular expansion over the os frontis, which is not connected to the subjacent bone, but mixes with some muscles of the face. Along the line of the eyebrow (its *origin*) the fibres are blended with those of the orbicularis palpebrarum and corrugator supercilii, whilst opposite the nose they join those of the pyramidalis nasi muscle. From this attachment the fibres are directed upwards to the aponeurosis, and end in it rather below the level of the coronal suture. Frontal part,

The *posterior* or *occipital* part is stronger than the anterior; it *arises* from the mastoid portion of the temporal bone, and from the outer half or two-thirds of the upper curved line of the occipital bone. The fibres are about one inch and a half in length, and ascend to the aponeurosis. occipital part,

The *tendon*, or epicranial aponeurosis, extends over the and aponeurosis.

upper part of the cranium, and is continuous across the middle line with the same structure of the opposite half of the head. On the side it gives origin to the auricular muscles, and a thin fascia is here prolonged from it over the fascia covering the temporal muscle. Posteriorly, the aponeurosis is attached to the superior curved ridge of the occipital bone between the fleshy parts of the muscles of opposite sides. The aponeurotic expansion is closely attached to the skin; but it is connected to the pericranium only by a loose cellular membrane devoid of fat, so that it moves freely over the skull.

Its connections.

Superficial to the occipito frontalis are the cutaneous vessels and nerves of the scalp. In front, the muscles of opposite sides are joined above the root of the nose.

How to see temporal fascia.

*Dissection.*—After the removal of the superior auricular muscles, together with the temporal vessels, and the epicranial aponeurosis and its lateral prolongation, the attachment of the temporal fascia may be seen on the side of the head.

Temporal fascia.

The *temporal fascia* is a white, shining membrane, which is much stronger than the epicranial aponeurosis, and gives attachment to the subjacent temporal muscle. Superiorly it is inserted into the curved line that limits the temporal fossa on the side of the skull; and inferiorly, where it is narrower and thicker, it is fixed to the zygoma. By its cutaneous surface the fascia is in contact with the muscles already examined, and with the superficial temporal vessels and nerves.

Attachments.

connections,

and layers.

An incision into the fascia, a little above the zygoma, shows it to consist there of two layers, which are fixed to the margins of that process of bone. Between the layers is some cellular membrane, with a small branch of the temporal artery, and a slender twig from the orbital branch of the superior maxillary nerve.

To see temporal muscle.

*Dissection.*—The temporal fascia is now to be detached from the subjacent muscle and the skull, and to be thrown down; then a soft cellular tissue that lies beneath it, near the zygoma, is to be taken away. The difference in thickness of parts of the fascia will be now evident.

Temporal muscle.

The TEMPORAL MUSCLE is only in part laid bare. Wide and thin above, it becomes narrower and thicker at the lower part. The muscle *arises* from the temporal fascia,

and from all the surface of the impression on the side of the skull, known as the temporal fossa. From this origin the fibres descend converging around a tendon, and are *inserted* through it into the coronoid process of the lower jaw. On the cutaneous surface is the temporal fascia, with the parts superficial to that membrane; and concealed by the muscle are the deep temporal vessels and nerves, which ramify in it. The insertion of the muscle underneath the zygoma will be afterwards followed.

Insertion and connections.

*Dissection.*—For the dissection of the vessels and nerves let the head be turned to the left side, and let the piece of skin, that covers the opposite half of the head, be removed by means of an incision carried along the eyebrow and zygoma to a little behind the ear. The flap of integument is then to be raised from before backwards, but the subcutaneous fat should be left till the nerves are found. Behind the ear the skin should be reflected as on the other side, in order to uncover the posterior auricular vessels and nerves.

How to reflect skin on right side.

Along the eyebrow are the branches of vessels and nerves that come from the orbit, viz. the supra-orbital and frontal vessels, and the supra-orbital and supra-trochlear nerves. They lie at first beneath the muscular fibres, and the student must cut through these to find them: the supra-orbital branches issue opposite the middle, and the supra-trochlear near the inner part of the orbit.

Seek nerves and vessels in front,

On the side of the head, in front of the ear, are the superficial temporal vessels and nerves; and somewhat above the zygoma are branches of the facial and superior maxillary nerves, whose branches join. Behind the ear, and close to it, are the posterior auricular vessels and nerve. Branches from the great auricular nerve to the tip and back of the ear will be likewise seen; one or more of these should be traced to their junction with the posterior auricular nerve.

on side of head,

At the back of the head the ramifications of the occipital vessels, and the large and small occipital nerves will be found; the former nerve lies by the side of the artery, and the latter about midway between it and the ear.

at back of head.

CUTANEOUS VESSELS.—The arteries of the scalp are furnished by the internal and external carotid arteries, and

Vessels of the scalp.

anastomose freely over the side of the head. Only two small branches, the supra-orbital and frontal, come from the former; whilst the temporal, occipital, and posterior auricular arteries are offsets of the latter.

Supra-orbital artery.

The *supra-orbital branch* of artery leaves the orbit through the notch in the margin of the orbit, and is distributed on the forehead. Some of its branches are superficial to the occipito-frontalis, and ascend towards the top of the head, whilst others remain beneath the muscle, and supply it, the periosteum, and the bone.

Frontal artery.

The *frontal branch* is close to the inner angle of the orbit, and is much smaller than the preceding. It soon ends in branches for the supply of the muscles, integuments, and periosteum.

Superficial temporal has

The *superficial temporal artery* is the terminal branch of the external carotid. After ascending over the zygoma for about two inches, the vessel divides on the temporal fascia into anterior and posterior branches.

anterior and

The *anterior division* runs forward with a serpentine course to the forehead, supplying muscular, cutaneous, and pericranial offsets, and anastomoses with the supra-orbital artery. It is this branch that is opened when blood is taken from the temporal artery.

posterior part.

The *posterior division* is larger than the other, and arches backwards above the ear towards the occipital artery, with which it anastomoses. Its branches are similar to those of the other division, and it communicates moreover with the artery of the opposite side over the top of the head.

Occipital artery.

*Occipital Artery.*—The terminal part of this artery, after perforating the trapezius, divides into large and tortuous branches, which spread over the back of the head and the occipito-frontalis muscle. Communications are established by means of these branches with the artery of the opposite side, with the posterior division of the temporal, and with the following artery. Some offsets pass deeply to supply the muscle, the pericranium, and the bone.

Posterior auricular.

The *posterior auricular artery* appears in front of the mastoid process, and divides into two branches. One (mastoid) is directed backwards to supply the occipito-frontalis, and anastomose with the occipital artery. The other (auricular) is furnished to the retrahent muscle and back of the

pinna of the ear; and an offset from it pierces the pinna to be distributed on the opposite surface.

The VEINS of the exterior of the head are so similar to the arteries, that a full notice of each is not required. All the veins corresponding to the branches of the internal carotid artery enter the facial vein, whilst the rest open into the jugular veins. These superficial veins communicate both with the sinuses in the interior of the skull by means of small branches named *emissary*, and with the veins occupying the spongy substance (diploë) of the cranial bones. Veins of the scalp.

The *frontal vein* is directed towards the inner angle of the orbit, where it receives the *supra-orbital vein*, the two giving rise to the angular vein of the face. Both the *superficial temporal* and *posterior auricular* veins open into the external jugular; and the *occipital* joins the internal jugular vein. like the arteries.

CUTANEOUS NERVES.—The terminal parts of the several nerves are furnished from both the cranial and spinal nerves. Nerves of the scalp are The half of the head anterior to the ear receives branches from the three trunks of the fifth cranial nerve, and a few offsets from the facial nerve. All the rest of the head is supplied by spinal nerves, from both anterior and posterior divisions, except close behind the ear, where there is a branch of the facial (seventh cranial) nerve.

The *supra-orbital nerve* is a branch of the first trunk of the fifth nerve, and escapes from the orbit with its companion artery; whilst beneath the occipito-frontalis muscle, the nerve gives offsets to it and the orbicularis palpebrarum, as well as others to the pericranium. Finally, the nerve ends in two cutaneous branches, which ramify between the epicranial aponeurosis and the skin:— Supra-orbital nerve;

One of these (inner) soon pierces the occipito-frontalis, and reaches backwards as far as the parietal bone. The other branch (outer) is of larger size, and perforating the muscle higher up, extends over the arch of the head to the occipital bone. Whilst the nerve is escaping from the supra-orbital notch it furnishes some filaments (*palpebral*) to the upper eyelid. In the orbicular muscle a communication is established between this and the facial nerve. its two cutaneous branches,

At the inner angle of the orbit is the small *supra-trochlear branch* and supra-trochlear branch. It turns upwards to the forehead close to the bone, and piercing the muscular fibres ends in the integument.



Branches are given from it to the orbicularis and corrugator supercilii, and some twigs (*palpebral*) descend to the eyelid.

**Tempo-  
ral  
nerves ;** The *superficial temporal nerves* are derived from the second and third trunks of the fifth nerve, and from the facial nerve.

**from  
superior  
maxil-  
lary ;** a. The *temporal branch* of the *superior maxillary nerve* (second trunk of the fifth) is usually a slender twig, which perforates the temporal aponeurosis about a finger's breadth above the zygoma. When become cutaneous, the nerve is distributed on the temple, and communicates with the facial nerve, also sometimes with the next.

**from in-  
ferior  
maxil-  
lary,** b. The *auriculo-temporal branch* of the *inferior maxillary nerve* (third trunk of the fifth) is near the ear, and accompanies the temporal artery to the top of the head. As soon as the nerve emerges from beneath the parotid gland, it divides into two terminal branches:—the more posterior branch is the smaller of the two, and supplies the *attrahens aurem* muscle and the integument above the ear; the other branch ascends vertically to the top of the head, and is distributed over the epicranial and temporal aponeuroses. The nerve also furnishes an *auricular branch* (upper) to the anterior part of the pinna, above the auditory meatus.

**and from  
facial  
nerve.** c. The *temporal branches* of the *facial nerve* are directed upwards over the temporal aponeurosis to the orbicularis palpebrarum muscle. They will be described with the dissection of the trunk of the facial nerve.

**Poste-  
rior au-  
ricular  
nerve,  
has** The *posterior auricular nerve* lies behind the ear with the artery of the same name. It arises from the facial nerve close to the stylo-mastoid foramen, and turns upwards in front of the mastoid process. Soon after the nerve becomes superficial, it communicates with the great auricular nerve, and divides into an occipital and an auricular branch, which are distributed as their names express:—

**occipital  
branch,** The *occipital branch* is long and slender, and ends in the posterior belly of the occipito-frontalis muscle. It lies near the occipital bone, enveloped in dense fibrous structure, and furnishes offsets to the integuments.

**and auri-  
cular.** The *auricular branch* ascends to the back of the ear, supplying the retrahent muscle and the posterior aspect of the pinna.

**Great  
auricu-** The *great auricular nerve* of the cervical plexus is seen to some extent at the lower part of the ear, but its anatomy

will be afterwards given with the description of the cervical <sup>lar</sup> plexus. <sup>nerve.</sup>

The *great occipital* is the largest cutaneous nerve at the back of the head, and is recognised by its proximity to the occipital artery. Springing from the posterior division of the second cervical nerve, it perforates the muscles of the back of the neck, and divides on the occiput into numerous large branches; these spread over the posterior part of the occipito-frontalis muscle, and end mostly in the integument, but one (*auricular branch*) reaches the cranial aspect of the ear. As soon as this nerve pierces the trapezius, it is joined by an offset from the third cervical nerve; and on the back of the head it communicates also with the smaller occipital nerve. <sup>Great occipital nerve</sup> <sup>gives an auricular branch.</sup>

The *small occipital nerve* of the cervical plexus lies midway between the ear and the preceding nerve, and is continued upwards in the integuments higher than the level of the ear. It communicates with the nerve on each side; viz. the posterior auricular and great occipital. Usually this nerve furnishes an *auricular branch* to the upper part of the ear at its cranial aspect, which supplies also the attollens aurem muscle. <sup>Small occipital nerve</sup> <sup>has an auricular branch.</sup>

*Dissection.*—Before opening the skull the dissector should detach on the right side the temporal muscle from the bone, nearly down to the zygoma, without separating the fascia covering it; but all the remaining soft parts may be divided by an incision carried around the skull, about one inch above the margin of the orbit at the forehead, and as low as the protuberance at the occiput. <sup>Dissection to open the skull,</sup>

The cranium is now to be sawn in the same line as the former incision, but the saw is to extend only through the outer osseous plate, whilst the inner plate is to be broken through with a chisel, in order to avoid injuring the subjacent membrane of the brain (*dura mater*). The skull cap is next to be forcibly detached, and the *dura mater* will then come into view. <sup>to cut through bone.</sup>

## SECTION II.

### INTERNAL PARTS OF THE HEAD.

*Directions.*—It will be more advantageous for the student to proceed at once with the parts described in this *Section*, <sup>How to proceed.</sup>



than to examine the brain at this stage. Directions are given (p. 13.) for the preservation of the brain, after its removal, till it can be dissected.

Dura mater.

Appearance of outer surface.

The DURA MATER is the most external of the membranes investing the brain. It is a strong, fibrous structure, that serves as an internal periosteum to the bones, and supports the cerebral mass. The outer surface of the membrane is rough, and presents, now it is separated from the bone, numerous small fibrous and vascular processes; but these are most marked along the line of the sutures, where the attachment of the dura mater to the bone is much the most intimate. Ramifying on the upper part of the membrane are branches of the middle meningeal vessels, ascending towards the top of the head. Small granular fibrous bodies, glands of Pacchioni, are also seen along the middle line. The number of these bodies is very variable, and is increased with age. Occasionally the surface of the skull is indented by these so-called glands.

Cut through the dura mater.

*Dissection.*—For the purpose of seeing the interior of the dura mater, divide this membrane with a scissors close to the margin of the skull, except in the middle line before and behind, where the superior longitudinal sinus lies. The cut membrane is then to be raised towards the top of the brain; and on the right side the veins connecting it with the cerebral hemisphere may be broken through.

Inner surface.

When the dura mater is cut through, its inner surface is seen to present a smooth and polished aspect; and this appearance is due to an epithelial covering, similar to that lining serous membranes.

Structure,

and processes.

This external envelope of the brain consists of white fibrous tissue so disposed as to give rise to two distinct layers, viz., an external or endosteal, and an internal proper to the dura mater. At certain spots these layers are slightly separated, and form thereby the spaces or sinuses for the passage of the venous blood. Moreover, the innermost layer sends processes between different parts of the brain, forming the falx, tentorium, &c.

Falx.

The *falx cerebri* is the process of the dura mater, in shape like a sickle, that dips between the hemispheres of the cerebrum, along the middle line. Its form and extent will be evident if the right hemisphere is gently separated from it.

It is narrow and pointed in front, where it is attached to the crista galli of the ethmoid bone, but widens posteriorly, and joins a horizontal piece of the dura mater, named the tentorium cerebelli. The upper border is convex, and is fixed to the middle line of the skull as far backwards as the occipital protuberance; whilst the lower, or free border, is concave, and turned towards the corpus callosum of the brain, with which it is in contact posteriorly. In this fold of the dura mater are contained the following sinuses:—the superior longitudinal along the convex border, the inferior longitudinal in the lower edge, and the straight sinus at the line of junction between it and the tentorium.

Form  
and at-  
tach-  
ments.

Sinuses  
in it.

The *superior longitudinal sinus* extends from the ethmoid bone to the occipital protuberance. Its position in the convex border of the falx will be made manifest by the escape of blood through numerous small veins, if the finger is carried backwards along the middle line of the head. When the sinus is opened, it is seen to be narrow in front, and to become wider as it proceeds backwards, till it ends in a common point of union of certain sinuses (torcular Herophili) at the centre of the occipital bone. Its cavity is triangular in form, with the apex of the space turned to the falx; and across it are stretched small tendinous cords (chordæ Willisii) near the openings of some of the cerebral veins. Occasionally small glandulæ Pacchioni are present in the sinus.

Superior  
longitu-  
dinal  
sinus.

Situa-  
tion and  
ending.

Its in-  
terior.

This sinus receives small veins from the substance and exterior of the skull, and larger ones from the hemispheres of the brain. The cerebral veins open chiefly at the posterior part of the brain, and lie for some distance against the wall of the sinus before they perforate it; their course is likewise directed from behind forwards, so that the motion of the blood in them is evidently opposed to the direction of the current in the sinus. This disposition of the veins may be seen on the left side of the brain, where the parts are undisturbed.

Veins  
opening  
into it.

Current  
of blood  
in it.

*Dissection.*—Before the rest of the dura mater can be seen, the brain must be taken from the body. To facilitate its removal, let the head incline backwards, whilst the shoulders are raised on a block, in order that the brain may separate somewhat from the base of the skull. Cut across now the anterior part of the falx cerebri, and the different cerebral

Dissec-  
tion for  
removal  
of brain.

veins entering the longitudinal sinus; raise and throw backwards the falx, but leave it connected behind with the rest of the dura mater. For the division of the nerves and vessels of the brain, a very sharp scalpel will be necessary; and the nerves are to be cut longer on the one side than on the other.

Mode of  
proceed-  
ing and  
parts  
cut.

*Removal of the brain.*—Begin the removal of the brain by gently raising with the fingers the anterior lobes and the olfactory bulbs. Next cut through the internal carotid artery and the second and third nerves, which first present themselves to the dissector; the artery having the large second nerve on its inner, and the round third nerve on its outer side. A small branch of artery to the orbit should likewise be divided at this time. The brain is now to be supported in the left hand, and the pituitary body to be dislodged from the hollow in the centre of the sphenoid bone. Afterwards a strong horizontal process of the dura mater (*tentorium cerebelli*) comes into view; and along its free margin will be seen the small fourth nerve, which is to be cut at this stage of the proceeding. Next make an incision through the tentorium on each side, close to its attachment to the temporal bone, without injuring the parts underneath. The following nerves, which now appear, are to be divided in succession. Near the inner margin of the tentorium is the fifth nerve, consisting of a large and small root; whilst towards the middle line of the head is the long slender sixth nerve. Below the fifth, and somewhat external to it, is the seventh nerve with its facial and auditory parts, the former being anterior and the smaller of the two. Directly below the seventh are the three divisions of the eighth nerve in one line: of these, the upper small piece is the glosso-pharyngeal; the flat band next below, the pneumo-gastric; and the long round nerve ascending from the spinal canal, the spinal accessory division. The remaining nerve is the ninth, which consists of two small pieces. After dividing the nerves, cut through the vertebral arteries as they wind round the upper part of the spinal cord. Lastly, cut across the spinal cord as low as possible, as well as the roots of the spinal nerves that are attached on each side. By placing the right first two fingers in the spinal canal, the cord may be raised, and the whole brain may then be taken readily from the skull in the left hand.

*Its preservation.*—The brain may be immersed in spirit to harden the texture, and wood spirit may be used on account of its cheapness. To allow the spirit to reach the interior of the ventricles, cut off the upper part of each hemisphere nearly to the level of the corpus callosum, and then open each lateral ventricle by a longitudinal incision, about two inches long, near the inner margin of the divided hemisphere. Now place the brain upside down on a piece of calico, long enough to wrap over it, and then set it aside in the spirit, together with the top of one hemisphere.

How to preserve the brain.

*Its examination.*—At the end of one day the dissector should return to the examination of the other membranes and the vessels. As soon as the vessels have been learnt, carefully remove the membranes from all the surface of the brain, without detaching the different cranial nerves. Finally, let the brain remain in the spirit till the dissection of the head and neck has been completed. The description of the brain will be found after that of the head and neck.

To examine it.

Its description.

*Directions.*—After setting aside the brain, the anatomy of the dura mater, and of the vessels and nerves in the base of the skull, should be proceeded with. Let the head be raised to a convenient height, and the tentorium be fastened in its natural position with a few stitches. The dissector should be furnished with the base of a skull, whilst studying the following parts.

Directions.

At the base of the cranium the dura mater is much more closely united to the bones than it is at the top of the skull. Here it dips into the different inequalities on the surface of the bones; it also sends processes through the several foramina, which join for the most part the pericranium, and furnish sheaths to the nerves. Beginning the examination in front, the student will find the membrane sending a prolongation into the foramen cæcum, as well as a series of tubes through the apertures in the cribriform plate of the ethmoid bone. A large process also enters the orbit by the sphenoidal fissure, and a covering is continued on the optic nerve to the eyeball. After lining the sella Turcica, the dura mater adheres closely to the basilar process of the occipital bone; and it may then be traced into the spinal canal through the foramen magnum, to the margin of which it is very firmly connected.

Dura mater in base of skull;

its prolongations

and connections to bone.



**Tentorium cerebelli;** The *tentorium cerebelli* is the piece of the dura mater that is interposed in a somewhat horizontal position between the cerebellum and the posterior part of the cerebrum. Its upper surface is raised along the middle, where it is joined by the falx cerebri, and is hollowed laterally for the reception of the back part of the cerebral hemispheres; whilst its under surface corresponds to the little brain and the falx cerebelli. The anterior margin is free, except at the ends, where it is fixed by a narrow slip to each anterior clinoid process. The posterior or attached part is connected to the following bones:—occipital (its transverse groove), inferior angle of the parietal, petrous portion of the temporal (upper border), and posterior clinoid process of the sphenoid. Along the centre of the tentorium is the straight sinus, whilst in the attached edge are the lateral and the superior petrosal sinuses.

its attachments  
and the sinuses in it.

Falx cerebelli

contains occipital sinuses.

The *falx cerebelli* has the same position below the tentorium as the falx cerebri above that fold. It is much smaller than the like process of the cerebrum, and will be seen by detaching the tentorium. Triangular in form, this fold is attached to the middle of the occipital bone, below the transverse ridge, and projects between the hemispheres of the cerebellum. Its base is directed to the tentorium, and the apex ends below, at the foramen magnum, to each side of which it gives a small slip. In it are contained the occipital sinuses.

Sinuses of the skull.

The SINUSES are venous spaces between the layers of the dura mater, into which the blood is received. All the sinuses open either into a large space opposite the occipital protuberance (torcular Herophili), or into the two cavernous sinuses by the sides of the body of the sphenoid bone.

Occipital centre receives

A. The TORCULAR HEROPHILI is placed in the tentorium, opposite the centre of the occipital bone. It is of an irregular shape, and numerous sinuses open into it; viz. the superior longitudinal, the straight and inferior longitudinal, and the occipital and lateral sinuses.

Superior longitudinal.

The *superior longitudinal sinus* has been already described (see p. 11.).

Inferior longitudinal.

The *inferior longitudinal sinus* resembles a small vein, and is contained in the lower border of the falx cerebri at

its posterior part. This vein receives blood from the falx and the larger brain, and ends in the straight sinus at the edge of the tentorium.

The *straight sinus* lies along the middle of the tentorium, and seems to continue the preceding sinus to the common point of union. Its form is triangular, like the superior longitudinal. Joining it are the inferior longitudinal sinus, the veins of Galen from the interior of the large brain, and some small veins from the upper part of the small brain. Straight sinus.

The *occipital sinus* is a small space in the falx cerebelli, which reaches to the foramen magnum, and collects the blood from the occipital fossæ. This sinus may be double. Occipital sinus.

The *lateral sinus* is the channel by which most of the blood passes from the skull. There is one on each side, right and left, which extends from the occipital protuberance to the foramen lacerum jugulare, where it ends in the internal jugular vein. In this extent the sinus corresponds to the winding groove in the interior of the skull, between the two points of bone before mentioned. Besides small veins from the brain, the sinus is joined by the superior petrosal sinus, opposite the upper border of the petrous portion of the temporal bone, and by the inferior petrosal at the foramen lacerum. Oftentimes it communicates with the occipital vein through the mastoid foramen, and sometimes with the veins of the diploë of the skull. The right sinus is often larger than the left. Lateral sinus.  
Position to bone.  
Sinuses joining it.

The foramen lacerum jugulare is divided into three compartments by bands of the dura mater; through the posterior space the lateral sinus passes, through the anterior the inferior petrosal sinus, and through the central one the eighth nerve. Situation in foramen lacerum.

*Dissection.*—To examine the cavernous sinus, say on the left side, let the dura mater on the side of the sphenoid bone be cut through from the anterior to the posterior clinoid process, and internal to the position of the third nerve. Behind the last-named process, let the knife be directed inwards for about half the width of the basilar part of the occipital bone. By placing the handle of the scalpel in the opening thus made, the extent of the space will be defined. A probe should be passed into the different sinuses that join the cavernous sinus. Dissection.

Cavernous sinus

B. The CAVERNOUS SINUS, which has been so named from the reticulate structure in its interior, is situate on the side of the body of the sphenoid bone. This space, resulting from the separation of the layers of the dura mater, is of an irregular shape, and extends from the sphenoidal fissure to the tip of the petrous portion of the temporal bone. Externally, the piece of dura mater bounding the sinus is of some thickness, and contains in its substance the third and fourth nerves, with the orbital trunk of the fifth nerve. The cavity of the sinus is larger behind than before, and in it are shreds of fibrous tissue with small vessels. Through the space winds the trunk of the internal carotid artery, with the sixth nerve on the outer side of the vessel; but these are shut out from the blood in the space by a thin lining membrane. The cavernous sinus receives the ophthalmic vein of the orbit, some small cerebral veins, and twigs from the pterygoid veins outside the skull. It communicates with its fellow on the opposite side by the circular and transverse sinuses, and its blood is transmitted to the lateral sinus by the superior and inferior petrosal channels.

has nerves in outer wall;

contains carotid artery and sixth nerve;

and communicates with following sinuses, viz.

Circular sinus,

The *circular sinus* lies around the pituitary body, and reaches from one cavernous sinus to the other across the middle line. Besides serving as the means of communication between those sinuses, it receives small veins from the pituitary body. This sinus is usually destroyed by the removal of the pituitary body.

Transverse sinus,

The *transverse* or *basilar sinus* crosses the basilar process of the occipital bone, on a level with the petrous part of the temporal bone, and joins the opposite cavernous sinuses. A second transverse sinus is sometimes found nearer the foramen magnum.

Superior petrosal,

The *superior petrosal sinus* lies in a groove in the upper margin of the petrous part of the temporal bone, and extends between the cavernous and lateral sinus. A small vein from the cerebellum, and another from the internal ear, are received into it.

Inferior petrosal.

The *inferior petrosal sinus* extends between the same sinuses as the preceding, and lies along the line of junction of the petrous part of the temporal with the basilar process of the occipital bone; it is joined by a small vein from the outside of the skull, through the foramen lacerum medium



at the base of the cranium. The sinus passes through the anterior compartment of the jugular foramen, and ends in the internal jugular vein.

**MENINGEAL ARTERIES.**—The arteries that supply the dura mater are found in all three fossæ of the base of the skull, and may be accordingly named anterior, middle, and posterior. Arteries of dura mater are,

The *anterior meningeal* are two very small branches which are derived from the ethmoidal arteries (p. 49.): they are distributed to the dura mater near the ethmoid bone. Anterior meningeal.

The *middle meningeal* arteries are three in number; two, that are named large and small, are derived from the internal maxillary trunk, and the third is an offset of the ascending pharyngeal artery. Middle meningeal.

The *large meningeal branch* of the internal maxillary artery enters the skull by the foramen spinosum of the sphenoid bone, and ascends towards the anterior inferior angle of the parietal bone. At this spot the vessel enters a deep groove in the bone, and ends in ramifications that spread over the side of the head, some of these reaching to the top, and others towards the occiput. Two *veins* run with this artery. from internal maxillary;

*Branches.*—As soon as the artery enters the cranial cavity, it furnishes branches for distribution to the dura mater and osseous structure, and to the ganglion of the fifth nerve. One small branch, *petrosal*, enters the hiatus Fallopii, and extends through the aqueduct of the same name till it meets the stylo-mastoid artery. One or two branches also enter the orbit, and anastomose with the ophthalmic artery. its veins; gives branches to dura mater and ear;

The *small meningeal* branch is an offset of the large one outside the skull, and is transmitted through the foramen ovale to the membrane lining the middle fossa. small meningeal;

The other *meningeal branch* from the ascending pharyngeal artery, appears sometimes in the middle fossa of the skull, after passing through the foramen lacerum medium (basis cranii). from ascending pharyngeal.

The *posterior meningeal branches* are likewise small, and are furnished by the occipital and vertebral arteries. Posterior meningeal

Those from the occipital, one on each side, enter the skull by the jugular foramen; and those from the vertebral arise opposite the foramen magnum. Both sets ramify in the posterior fossa of the skull. from occipital and vertebral.

**MENINGEAL NERVES.**—The source of the nerves of the Nerves

of dura-  
mater. dura mater is very uncertain. Offsets to it are derived from both the cranial and sympathetic nerves. To make these nerves apparent, it would be necessary to steep the dura mater in diluted nitric acid.\*

Cranial  
nerves in  
base of  
skull are,  
CRANIAL NERVES.—The cranial nerves consist of nine pair, and pass from the brain through apertures in the base of the skull. As each leaves the cranium it is invested by processes of the membranes of the brain, which are thus disposed:—those of the dura mater and pia mater are lost on the nerve; whilst that of the arachnoid membrane, after a short distance, is reflected back to the skull. Some of the nerves, those in the middle fossa of the skull for instance, are received into sheaths of the dura mater before they approach the foramina of transmission.

only  
partly  
seen. Only part of the course of each nerve will be now seen, the rest must be learnt in the dissection of the base of the brain.

Olfac-  
tory  
nerve,  
ends in  
the nose. The FIRST NERVE ends anteriorly in the enlargement of the olfactory bulb. This swelling lies on the cribriform plate of the ethmoid bone, and supplies filaments to the nose, which descend through the small foramina in the subjacent bone. These delicate nerves are surrounded by prolongations of the membranes of the brain, whose disposition will be noticed in the dissection of the nose.

Optic  
nerve  
enters  
the eye. The SECOND NERVE diverging from its commissure to the eyeball, is seen entering the orbit through the optic foramen: accompanying the nerve is the ophthalmic artery.

Dissec-  
tion of  
third  
and  
fourth  
nerves;  
Dissection.—The third, fourth, and ophthalmic trunk of the fifth nerve lie in the outer wall of the cavernous sinus; and it will be necessary, in order to see them, to remove the sheaths of the dura mater that they receive.

of fifth  
nerve. Afterwards the student should follow outwards the roots of the fifth nerve into the middle fossa of the skull, and take away the dura mater from the surface of the large Gasserian ganglion, as this lies on the point of the petrous part of the temporal bone. And the two large trunks that leave the

\* Many of the cranial nerves are said to supply the dura mater; and the student who is desirous for further information may consult Kölliker's *Mikroskopische Anatomie*, p. 495.

front of the ganglion, viz. superior and inferior maxillary, should be traced to their apertures in the skull.

The THIRD NERVE is destined for the muscles of the orbit, and enters the wall of the cavernous sinus, near the anterior clinoid process. At this spot it is deprived of its tube of arachnoid membrane, and in the wall of the sinus it is placed above the other nerves, till it is about to enter the orbit through the sphenoidal fissure. Near the orbit this nerve is joined by one or two delicate filaments of the cavernous plexus (p. 22.). Motor-oculi nerve passes to orbit.

The FOURTH NERVE, like the preceding, courses forwards to a muscle in the orbit. It is the smallest of the nerves in the wall of the sinus, and lies below the third; but as it is about to pass through the sphenoidal fissure it becomes higher than all the other nerves. In the wall of the sinus, the fourth nerve is joined by twigs of the sympathetic, and sometimes it is united with the ophthalmic trunk of the fifth. Trochlear nerve in the wall of cavernous sinus.

FIFTH NERVE.—This nerve is distributed to the face and head, and consists of two parts or roots—a large or sensory, and a small or motory. The two roots of the nerve pass together through an aperture in the dura mater, into the middle fossa of the base of the skull. Immediately afterwards, the larger root enlarges in the Gasserian ganglion, whilst the smaller root passes beneath the ganglion, without communicating with it, and joins one trunk derived from the ganglion. Trifacial nerve has two roots, their arrangement.

The *ganglion of the root of the fifth nerve* (Gasserian ganglion) is placed in a depression on the point of the petrous part of the temporal bone. The upper surface of the ganglion is closely united to the dura mater, and presents a semi-lunar elevation, whose convexity looks forwards. Some filaments from the plexus of the sympathetic on the carotid artery enter its inner side. Gasserian ganglion on large root,

*Branches.*—From the front of the ganglion proceed the three following trunks:—The ophthalmic nerve is the first and highest, and is destined for the orbit and face. Next in order is the superior maxillary nerve, which leaves the skull by the foramen rotundum, and ends in the face below the orbit. And the last, or inferior maxillary nerve, passes downwards through the foramen ovale to reach the lower gives three branches.

jaw, the lower part of the face, and the tongue. If the ganglion be raised, the small root will be seen passing by it to enter the trunk of the inferior maxillary nerve.

Difference in the branches.

Those branches of the ganglion that are unconnected with the smaller or motor root, viz. the ophthalmic and superior maxillary, are solely nerves of sensation; but the inferior maxillary is a nerve both of sensation and motion, like a spinal nerve. It is not, however, the whole of the inferior maxillary nerve that so differs from the rest, for the motor root is mixed almost exclusively with the part of the trunk which supplies the muscles of the lower jaw; and it is, therefore, only that small part of the nerve that possesses a double function, and resembles a spinal nerve.

Ophthalmic nerve of ganglion enters orbit;

The *ophthalmic nerve* is the only one of the three trunks that needs a more special notice in this stage of the dissection. It enters the orbit through the sphenoidal fissure, and is continued through that space to the forehead. In form it is a flat band, and in its course to the orbit the nerve is contained in the wall of the cavernous sinus, where it lies beneath the third and fourth nerves. In this situation it is joined by filaments of the cavernous plexus of the sympathetic, and gives a small *recurrent* filament to that part of the dura mater which forms the tentorium cerebelli (Arnold).

Supplies dura mater.

Abducent nerve is in cavernous sinus.

The **SIXTH NERVE** enters the orbit through the sphenoidal fissure and supplies one of the orbital muscles. It pierces the dura mater behind the body of the sphenoid bone, and crosses the space of the cavernous sinus, instead of lying in the outer wall with the other nerves, in its course to the orbit. In the sinus, the nerve is placed close against the outer side of the carotid artery, where it is joined by one or two branches of the sympathetic nerve surrounding that vessel.

Seventh nerve has two parts.

**SEVENTH NERVE.**—This cranial nerve consists of two trunks, facial and auditory, and both enter the meatus auditorius internus. In the bottom of the meatus they separate; the facial nerve courses through the aqueduct of Fallopius to the face, whilst the auditory nerve is distributed to the internal ear.

Eighth nerve has three parts.

**EIGHTH NERVE.**—There are three trunks here combined in this nerve, viz. glosso-pharyngeal, pneumo-gastric, and spinal accessory. All three pass through the central com-



partment of the foramen lacerum jugulare, but all are not contained in one tube of the dura mater and of the arachnoid membrane. The glosso-pharyngeal nerve is external to the other two, being separated from them by the inferior petrosal sinus, and has distinct sheaths of the dura mater and arachnoid membrane; but the pneumo-gastric and spinal accessory nerves are inclosed in the same tube of the dura mater, only a piece of the arachnoid intervening between them. Their passage through foramen lacerum.

The NINTH NERVE is the motor nerve of the tongue, and consists of two small pieces that pierce separately the dura mater opposite the anterior condyloid foramen; these unite after passing through that aperture.

*Dissection.*—The dissector may now return to the examination of the trunk of the carotid artery, as it winds through the cavernous sinus. Dissection of carotid,

On the opposite side, viz. that on which the nerves in the wall of the cavernous sinus are untouched, an attempt may be made to expose two small plexuses of the sympathetic on the carotid artery. It will be necessary to cut off the anterior clinoid process, and to dissect out with care the third, fourth, fifth, and sixth nerves, looking for filaments between these and a plexus on the vessels near the root of that process of bone. Another plexus joining the sixth and fifth nerves will be found on the artery as it enters the sinus. In an injected body this dissection is scarcely possible. of sympathetic.

The INTERNAL CAROTID ARTERY appears in the base of the skull at the apex of the petrous part of the temporal bone. In its ascent to the brain, the vessel lies in the space of the cavernous sinus, along the side of the body of the sphenoid bone, and makes two remarkable bends, so as to look like the letter S reclined. On entering the sinus, the artery ascends, at first, to the posterior clinoid process; it is then directed forwards to the root of the anterior process of the same name; and lastly, it turns upwards internal to this point of bone, perforates the dura mater bounding the sinus, and divides into cerebral arteries at the base of the brain. In this course the artery is enveloped by nerves derived from the sympathetic in the neck. Internal carotid artery.  
winds through cavernous sinus.

The *branches* of this part of the artery are few. In the

branches are to dura mater and orbit. sinus there are some small arteries (*arteriæ receptaculi*) for the supply of the dura mater, the nerves, and the pituitary body; and opposite the anterior clinoid process the ophthalmic *branch* arises. The terminal branches of the carotid will be seen in the dissection of the base of the brain.

Sympathetic on carotid forms. SYMPATHETIC NERVE.—Around the carotid artery is a prolongation of the sympathetic nerve of the neck, which forms the following plexuses:—

carotid plexus, The *carotid plexus* is situate on the outer side of the vessel, at its entrance into the cavernous sinus, and communicates with the sixth nerve, and with the Gasserian ganglion.

cavernous plexus. The *cavernous plexus* is placed below the bend of the artery, which is close to the root of the anterior clinoid process. This small plexus is more immediately connected with the offset of the upper cervical ganglion of the sympathetic, that courses along the inner side of the carotid artery. Filaments are given from this plexus to unite with the third, fourth, and ophthalmic nerves. One filament is also furnished to the lenticular ganglion, either separately from, or in conjunction with the nasal nerve.

Union with cranial nerves.

After forming these plexuses, the nerves surround the trunk of the carotid, and are lost on the cerebral membranes.

Two petrosal nerves in base of skull.

*Petrosal nerves*.—Beneath the Gasserian ganglion is the *large superficial petrosal nerve*, entering the hiatus Fallopii to join the facial nerve. External to this is occasionally seen another small *petrosal nerve* (*nervus petrosus superficialis tertius*, Bidder), which springs from the sympathetic on the middle meningeal artery, and enters the bone to join the facial nerve with the preceding. A third *petrosal nerve* is contained in the substance of the temporal bone.

The source and the connections of these small nerves will be afterwards learnt. It will suffice now for the student to note them, and to see that they are preserved fit for examination at a future time.

For preservation of parts.

*Directions*.—Now the base of the skull has been examined, a preservative fluid should be applied, and the flaps of integuments should be stitched together.

### SECTION III.

#### DISSECTION OF THE FACE.

Directions.

*Directions*.—The left side of the face the dissector may

use for the muscles and vessels, and the right side he is to reserve for the nerves.

*Position.*—The previous position of the body for the examination of the base of the skull will require to be changed. Position of body. The head is to be lowered, and the side of the face to be dissected is to be placed upwards.

*Dissection.*—As a preparatory step, the fibres of the eyelids, lips, and side of the nose, are to be made tense by inserting a small quantity of tow or cotton wool into the different apertures; and the margins of the eyelids and lips are then to be fastened with a few sutures. Dissection.

The integument is to be removed from the left side of the face by means of the following incisions:—one is to be made in front of the ear, from above the zygoma to the angle of the jaw; and another is to be continued from the last point along the base of the jaw to the chin. The flap of skin is to be raised from behind forwards, and left adherent along the middle line. Much care must be taken in detaching the skin from the thin, and oftentimes pale fibres of the orbicular muscle of the eyelids, otherwise these will be cut away in consequence of the little cellular tissue that intervenes between the two. On the side of the nose the skin is closely united to the subjacent parts, and must be detached with care. How to raise skin Around the mouth are also many fleshy slips and around mouth. that extend both upwards and downwards from the orbicular muscle, but they are all marked so distinctly as to escape injury, except the small risorius muscle that comes from the angle of the lower jaw towards the corner of the mouth. When removing the fat from these muscles, each fleshy slip should be made tense by means of hooks. from muscle of eyelid, side of nose,

The facial vessels and their branches will come into view as the parts are cleaned; but the nerves may be disregarded on this side. Near the ear is the parotid gland, whose duct is on a level with the meatus auditorius, and pierces the middle of the cheek. Facial vessels and parotid.

**MUSCLES OF THE FACE.**—The superficial muscles of the face are gathered around the apertures of the eye, nose, and mouth. An orbicular or sphincter muscle surrounds the aperture both of the eye and of the mouth; and other muscles are blended with it in each instance to enlarge the aper- In the face the muscles surround the apertures.

ture. There are three distinct sets of muscles: one of the opening of the eyelids; another of the nostril; and a third of the aperture of the mouth. One of the muscles of mastication, viz. the masseter, is also now seen, but it will be afterwards examined.

Four  
muscles  
of eye-  
lids.

OF THE EYELIDS.—The muscles of the eyelids are four in number, viz. orbicularis palpebrarum, corrugator supercilii, levator palpebræ superioris, and tensor tarsi.\* The two latter are dissected in the orbit, and will be described with that part.

Orbicu-  
laris  
palpe-  
brarum

arises in-  
ternally,

and con-  
sists of  
three  
sets of  
fibres.

Connec-  
tion with  
parts  
around.

Corru-

The ORBICULARIS PALPEBRARUM is the sphincter muscle of the elliptical opening between the eyelids. It is a flat and thin layer, which extends from the margin of the lids beyond the circumference of the orbit. At the inner angle of the orbit the muscle is fixed to the surface and borders of the small tendo palpebrarum; above that tendon to the nasal process of the upper maxillary bone, and to the internal angular process of the frontal bone; and below it to the same process of the superior maxillary bone, and to the inner part of the margin of the orbit. From this origin the fibres are directed above and below the aperture of the lids, giving rise to ovals, which lie side by side, and increase in size towards the outer margin of the muscle. The external fibres (orbital) are the strongest, and project beyond the margin of the orbit; the internal fibres (ciliary) are very pale and thin, and form a small bundle close to the cilia or eyelashes; whilst the fibres (palpebral), which occupy the eyelids, are intermediate in size. The muscle is subcutaneous, and its circumference is free, except above, where it is blended with the occipito-frontalis. Beneath the upper half of the orbicularis, as it lies on the margin of the orbit, is the corrugator supercilii muscle with the supra-orbital vessels and nerve; and beneath the lower half is part of the elevator of the upper lip. At the outer part of the orbit the palpebral loops are fixed to the subjacent bone by means of dense fibrous tissue (external palpebral ligament); and sometimes slips from the outer fibres join the other contiguous muscles.

The CORRUGATOR SUPERCILII is found beneath the orbi-

\* The tensor tarsi muscle (p. 51.) is sometimes described as part of the orbicularis.



cularis, near the inner angle of the orbit. Its fibres *arise* from the inner part of the superciliary ridge of the frontal bone, and are directed thence outwards to join the orbicular muscle about the middle of the orbital arch. It is a short muscle, and is distinguished by the closeness of its fibres.

*gator supercilli*

is blended with orbicularis.

OF THE NOSE.—The muscles of the nose are the following: pyramidalis nasi, compressor naris, levator alæ nasi, with some fibres that dilate the nostril, and depressor alæ nasi.

Four muscles of nose.

The PYRAMIDALIS NASI is a small pyramidal slip that covers the nasal bone, and appears to be a prolongation of the occipito-frontalis muscle. Over the cartilaginous part of the nose, its fibres end in an aponeurosis, which joins that of the compressor naris. By the outer border the muscle is united with the orbicularis palpebrarum, and along the inner border is the muscle of the opposite side.

Pyramidalis nasi is over nasal bone.

COMPRESSOR NARIS.—This muscle is not well seen till after the examination of the following one. Triangular in shape it *arises* by a point from the canine fossa of the upper maxillary bone. The fibres are directed inwards, spreading out at the same time, and end in an aponeurosis, which covers the cartilaginous part of the nose, and joins the tendon of the opposite muscle. This muscle is partly concealed by the next one—the common elevator of the ala of the nose and the upper lip.

Compressor naris

covers cartilage of nose.

The LEVATOR LABII SUPERIORIS ALÆQUE NASI is placed by the side of the nose, and *arises* from the nasal process of the upper maxillary bone, internal to the orbicularis. As the fibres descend from the inner part of the orbit, the most internal are attached by a narrow slip to the wing of the nose, whilst the rest are blended inferiorly with those of the orbicularis oris. Near its origin the muscle is partly concealed by the orbicularis palpebrarum, but in the rest of its extent it is subcutaneous; its outer border joins the elevator of the upper lip.

Elevator of wing of nose

is part elevator of upper lip.

*Dilatator Naris.*—In the dense tissue on the outer side of the nostril, are found a few muscular fibres both in front and behind, to which the above name has been given by Theile: they are seldom visible without a lens. The *anterior* slip

Dilatator of nostril.

anterior and

passes from the cartilage of the aperture to the integument of the margin of the nostril; and the *posterior*, from the upper jawbone and the small sesamoid cartilages to the integuments of the nostril.

The *DEPRESSOR ALÆ NASI* is found beneath the mucous membrane on the side of the frænum of the upper lip. It *arises* below the nose from a depression of the upper jawbone before the root of the second incisor tooth, and ascends to be *inserted* into the septum and the posterior part of the ala of the nose.

**MUSCLES OF THE MOUTH.**—The muscles that act on the aperture of the mouth consist of a sphincter; an elevator of the upper lip, and of the angle of the mouth; depressors of the lower lip, and of the angle of the mouth, and an elevator of the lower lip; together with other small muscles that act on the corner, viz. *zygomatichi* and *risorius* of Santorini. Lastly, the buccinator muscle may be reckoned in this set, as it acts on the mouth.

The *ORBICULARIS ORIS* MUSCLE surrounds the aperture of the mouth, and is constructed for the most part by the fibres of the several muscles acting on that aperture. It consists of two parts, inner and outer, which differ much in appearance and arrangement.

The *inner* part, whose fibres are pale in colour and fine in texture, forms a rounded thick fasciculus that extends from the margin of the lip to the arch of the coronary artery. The fibres of this portion of the muscle are unattached to bone, and some pass from lip to lip round the corner of the mouth.

The *outer* part is thin, wide, and more irregular in form, and has an attachment to the subjacent bone, besides its connection with the contiguous muscles. In the upper lip it is attached, on each side of the middle line, to the back of the septum of the nose (*naso-labial slip*), and to the outer surface of the upper jaw opposite the canine and incisor teeth, external to the depressor of the nose. And in the lower lip it is fixed into the inferior jawbone, on the same aspect, opposite the canine tooth, or external to the levator menti muscle. To see these attachments, the lip must be everted, and the mucous membrane raised.

The inner margin of the muscle is free, and bounds the aperture of the mouth; whilst the outer edge blends with the different muscles that elevate or depress the lips and the angle of the mouth. Beneath the orbicularis in each lip is the coronary artery, with the mucous membrane and the labial glands.

Connections: blends with other muscles.

The LEVATOR LABII SUPERIORIS extends vertically from the lower margin of the orbit to the orbicularis oris. It arises from the upper maxillary and malar bones, above the infra-orbital foramen, and is inserted into the orbicularis oris, between the middle line and the angle of the mouth. Near the orbit the muscle is overlapped by the orbicularis palpebrarum, but below that spot it is subcutaneous. By its inner side it joins the common elevator of the ala of the nose and the upper lip; and to its outer side lie the zygomatic muscles. Beneath it are the infra-orbital vessels and nerve.

Elevator of upper lip

passes from the orbit to mouth.

Connections.

The LEVATOR ANGULI ORIS has well-marked fibres, and is partly concealed by the preceding muscle. Arising from the canine fossa, beneath the infra-orbital foramen, its fibres spread out towards the angle of the mouth, where they are superficial to the buccinator, and mix with the rest of the muscles, but the greater number are continued into the depressor anguli oris and the lower lip.

Elevator of the angle

mixes with depressor of angle.

The DEPRESSOR LABII INFERIORIS is opposite the elevator of the upper lip, and has much yellow fat mixed with its fibres. The muscle takes its *origin* from the front of the lower jaw, and ascends to be blended with the orbicularis in the lower lip. Its inner border is contiguous to the muscle of the opposite side, and its outer is overlapped by the depressor anguli oris.

Depressor of lower lip

is in the middle of chin.

The DEPRESSOR ANGULI ORIS is triangular in shape, and passes from the oblique line on the outer surface of the lower jaw to the angle of the mouth, where its fibres are continued into the elevators of the angle. This muscle conceals the labial branch of the inferior dental vessels and nerve. At its origin the depressor is united with the platysma myoides, and at its insertion with the risorius muscle.

Depressor of angle

is a strong muscle.

The LEVATOR MENTI is a small muscle on the side of the frænum of the lower lip, which corresponds to the depressor of the ala of the nose in the upper lip. When the mucous

Elevator of chin.

is seen inside mouth. membrane has been removed, this muscle will be seen to *arise* from a fossa near the symphysis of the lower jaw, and to descend to its *insertion* into the integument of the chin. Its position is internal to the depressor of the lip, and the attachment of the orbicularis.

Zygo-matic muscles; The ZYGOMATIC MUSCLES are directed obliquely from the arch of the same name towards the angle of the mouth. One is longer and larger than the other; hence the names major and minor.

large The *zygomaticus major* arises from the outer part of the malar bone at its union with the temporal, and is inserted into the angle of the mouth.

and small: The *zygomaticus minor* is attached to the malar bone anterior to the other, and is blended more frequently with the fibres of the elevator of the upper lip, than with the orbicularis at the angle of the mouth.

last may be absent. The RISORIVS MUSCLE (Santorini) is a narrow bundle of fibres, sometimes divided into two or more parts, which arises externally from the fascia over the masseter muscle, and is connected internally with the apex of the depressor anguli oris.

Risorius muscle is almost transverse. The BUCCINATOR is a thin flat muscle, that occupies the interval between the jaws, and bounds in this direction the

Buccinator muscle. cavity of the mouth. Superiorly and inferiorly the muscle *arises* from the outer surface of the upper and lower maxillæ, as far forward as the first molar tooth; and in the interval between the jaws it is attached to a band of fascia—the pterygo-maxillary ligament. From this origin the fibres are directed forwards to the angle of the mouth, where they mix with the other muscles and both parts of the orbicularis; and as some of the central fibres descend to the lower lip whilst others ascend to the upper lip, a decussation takes place at the corner of the mouth. On the cutaneous surface of the buccinator are the different muscles that converge to the angle of the mouth; and crossing the upper part is the duct of the parotid gland, which perforates the muscle opposite the second upper molar tooth. Internally the muscle is lined by the mucous membrane of the mouth, and externally it is covered by a fascia that is continued to the pharynx. By the intermaxillary origin the buccinator corresponds to an attachment of the superior constrictor of the pharynx.

Parts in contact with it.



The VESSELS OF THE FACE consist of the facial and transverse facial arteries with their accompanying veins. The arteries are branches of the external carotid, and the facial vein is received into the internal jugular trunk. Arteries of the face.

The *facial artery* emerges from the neck, and appears on the lower jaw, anterior to the masseter muscle. From this point the artery ascends in a tortuous manner, near the angle of the mouth and the side of the nose, to the inner angle of the orbit, where it anastomoses with the ophthalmic artery. The course of the vessel is comparatively superficial, though lying in the mass of fat of the inner part of the cheek. At first the artery is concealed by the platysma whilst crossing the jaw, but this thin muscle does not prevent pulsation being recognised during life; and near the mouth the zygomatic muscle is superficial to it. The vessel rests successively on the lower jaw, buccinator muscle, elevator of the angle of the mouth, and elevator of the upper lip. Accompanying the artery is the facial vein, which is nearly a straight tube, and lies to its outer side. Facial artery; course, and connections.

*Branches.*—From the outer side of the vessel unnamed branches are furnished to the muscles and integuments, some of which anastomose with the transverse facial artery. From the inner side are given the following branches:— Plan of the branches.

1. The *inferior labial branch* runs inwards beneath the depressor anguli oris muscle, and is distributed between the lower lip and chin; it communicates with the inferior coronary, and with the labial branch of the inferior dental artery. Inferior labial.

2. *Coronary branches.*—There is one for each lip (superior and inferior), which arise together or separately from the facial, and are directed inwards between the orbicular muscle and the mucous membrane of the lip, till they inosculate with the corresponding branches of the opposite side. From the arterial arches thus formed, offsets are supplied to the lips and labial glands. From the arch in the upper lip a branch is given to the septum of the nose,—artery of the septum. Two coronary form an arch in the lip. Branch to nose.

3. The *lateral nasal branch* arises opposite the ala of the nose, and passes beneath the levator labii superioris alæque nasi, to be distributed on the side of the nose, where it anastomoses with the nasal branch of the ophthalmic artery. Lateral nasal branch.

4. The *angular branch* is the terminal twig of the facial artery at the inner angle of the orbit, and joins with a branch of the ophthalmic artery. Angular branch.

The *facial vein* commences at the root of the nose by a Facial vein

is away  
from  
artery ;

small vein named angular (p. 7.). It then crosses over the elevator of the upper lip, and separating from the artery courses beneath the zygomatic muscle to the side of the jaw. Afterwards it has a short course in the neck to join the internal jugular vein.

is joined  
by some  
branch-  
es.

*Branches* — At the inner side of the orbit it receives veins from the lower eyelid (inferior palpebral) and the side of the nose. Below the orbit it is joined by the infra-orbital vein, also by a large branch that comes from the pterygoid region (anterior internal maxillary); and thence to its termination by veins corresponding to the branches of the artery both in the face and neck.

Trans-  
verse  
facial  
artery.

The *transverse facial* is a branch of the temporal artery, and appears in the face at the anterior border of the parotid gland. It lies by the side of the parotid duct, with branches of the facial nerve, and distributes offsets to the muscles and integuments; some branches anastomose with the facial artery.

Lay bare  
the pa-  
rotid.

*Dissection.* — The parotid gland may next be displayed. To see the gland, raise the skin from its surface towards the ear by means of a cut from the base of the jaw to the anterior border of the sterno-mastoid muscle; this cut may be united with that made for the dissection of the posterior muscle of the ear. A strong fascia covers the gland, and is connected above and behind to the zygoma and the cartilage of the ear, but in front is continued over the face. After the fascia has been removed, the superficial connections of the gland will appear. The great auricular nerve will be also seen ascending to the lobe of the ear.

Parotid  
gland.

The PAROTID is the largest of the salivary glands; it occupies the space between the ear and the lower jaw, and is named from its position. Its excretory duct enters the mouth through the middle of the cheek.

Irregu-  
lar in  
shape ;

The shape of the gland is irregular, and is determined somewhat by the bounding parts. Thus inferiorly, where there is not any resisting structure, the gland projects into the neck, and comes into close proximity with the sub-maxillary gland, though separated from it by a process of the cervical fascia: a line from the angle of the jaw to the sterno-mastoid muscle marks usually the extent of the parotid in this direction. Above, the parotid is limited by the zygoma and the temporal bone; and at the posterior part

is lodged  
between  
the jaw  
and ear;

by the sterno-mastoid muscle. Anteriorly, the gland projects somewhat on the face, and has a small accessory part, *socia parotidis*, prolonged from it over the masseter. accessory part.

Connected with the anterior border is the excretory duct — duct of Stenson (*ductus Stenonis*), which crosses the masseter below the *socia parotidis*, and perforates the cheek obliquely opposite the second molar tooth of the upper jaw. The duct lies between the transverse facial artery and the branches of the facial nerve, the latter being below it. A line drawn from the meatus auditorius to a little below the nostril would mark the level of the duct in the face, and the central point of the line would be opposite the opening into the mouth. The length of the duct is about two inches and a half, and its capacity is about equal to a large crow-quill, but the opening into the mouth is only large enough to allow a small probe to pass. The duct crosses side of face to reach mouth. Its length and size.

The cutaneous surface of the parotid is smooth, and has one or two lymphatic glands seated on it; but from the deep part processes are sent into the inequalities of the space between the jaw and the mastoid process. Cutaneous surface of gland.

*Dissection.*—By removing with care the parotid gland, the hollows that it fills up will come into view: at the same time the dissector will see the vessels and nerves that pass through the gland. An examination of the processes of the gland, and of the number of important vessels that are in relation with it, will demonstrate the impossibility of removing this body, and the dangers attending any operation on it. The duct may be now opened, and a probe passed along it to the mouth to show the diminished size of its aperture. Dissection.

Two large processes of the gland extend deeply into the neck. One dips behind the styloid process, and projects beneath the mastoid process and sterno-mastoid muscle, whilst it reaches also the deep vessels and nerves of the neck. The other piece is situate in front of the styloid process; it passes into the glenoid hollow behind the articulation of the lower jaw, and beneath the ramus of that bone along the internal maxillary artery. Deep part sinks behind jaw.

Passing through the middle of the gland is the external carotid artery, which ascends behind the ramus of the jaw, and furnishes the transverse facial, auricular, superficial temporal, and internal maxillary branches. Superficial to Vessels and nerves in the gland.

the artery is the trunk formed by the junction of the temporal and internal maxillary veins, from which the external jugular vein springs; and opening into this common trunk are some veins from the parotid, whilst a branch through the gland connects it with the internal jugular vein.\* Crossing the gland from behind forwards is the trunk of the facial nerve, which passes over the artery, and distributes its branches through the parotid. The superficial temporal branch of the inferior maxillary nerve likewise lies above the upper part of the glandular mass; and offsets of the great auricular nerve pierce the gland at the lower part, and join the facial.

The gland formed by termination of the ducts,

The *structure* of the parotid resembles that of the other salivary glands. The glandular mass is divided into numerous small lobules by intervening processes of fascia; and each lobule consists of a set of the closed terminal extremities of the excretory duct, surrounded by capillary vessels. The size of these little closed sacs, which by their aggregation form the mass of the lobule, is about  $\frac{1}{1200}$  of an inch in diameter.

and the duct has two coats.

From the lobules issue small ducts, which unite to form larger tubes, and finally all the ducts of the gland are collected into one. An examination of the common duct (duct of Stenson) will show it to be composed of an external thick fibrous coat, and of an internal mucous coat which is covered with columnar epithelium.

Vessels and nerves.

The parotid receives its arteries from the external carotid, and its nerves from the sympathetic, facial, and great auricular. Its lymphatics join those of the neck.

Molar glands.

Two or three small glands (*molar*) lie along the origin of the buccinator, and open into the mouth near the last molar tooth by separate ducts.

Nasal cartilages.

**CARTILAGES OF THE NOSE.**—These close the nasal aperture which exists in the skeleton, and form part of the outer nose and of the septum. They are five in number, two on each

\* Oftentimes a different arrangement of these veins will be found. In such case the external jugular is continued from the occipital (half or all) and posterior auricular veins. Whilst the temporal and internal maxillary veins unite to form a trunk (temporo-maxillary), that receives the facial below the jaw, and opens into the internal jugular vein opposite the upper border of the thyroid cartilage. When this condition exists, the temporo-maxillary trunk accompanies the external carotid artery.



side (lateral cartilage and cartilage of the aperture), together with a central one, or cartilage of the septum of the nose. Only the lateral cartilages are seen in this stage of the dissection.

*Dissection.*—The lateral cartilages will be seen when all the muscular and cellular structure of the left side of the nose, and the skin of the lower part of the nostril of the same side have been taken away. By passing the knife deeply in the middle line, the cartilage of the septum will be rendered apparent between the lateral cartilages of each side.

The *upper lateral cartilage* is flattened, and is somewhat triangular in form. Posteriorly it is attached to the nasal and superior maxillary bones; and anteriorly it meets the one of the opposite side for a short distance above, but the two are separated below by an interval, in which the cartilage of the septum appears. Inferiorly the lateral cartilage is contiguous to the cartilage of the aperture, and is connected to it by fibrous tissue.

The *cartilage of the aperture* forms nearly a ring around the nostril; for it is bent at an acute angle in front, and from this point a piece extends backwards on both the outer and inner sides of the aperture. The *part* of the cartilage, that bounds the opening externally, does not reach downwards to the margin of the nostril, but ceases on a level with the groove on the outer aspect of the wing of the nose; it is narrow and pointed behind, but swells out in front, and forms with its fellow the prominence of the apex of the nose. The *inner part* projects backwards along the septum of the nose, nearly to the superior maxillary bone; this part assists in the formation of the partition between the nostrils, and lies below the level of the septum nasi. This cartilage of the aperture has not any attachment directly to bone; but is united above to the lateral cartilage by fibrous tissue, and below it is connected with the dense structure that forms the margin of the aperture of the nostril. At the tip of the nose the cartilages of opposite sides touch.

Behind the outer half of the cartilage of the aperture, in the dense tissue that fixes it to the bone, are two or three small pieces of cartilage (cartilaginee minores vel sesamoideæ), which seem to result from the breaking up of the hinder extremity of the cartilage of the aperture.

Access-  
sory  
parts of  
the eye.

The APPENDAGES OF THE EYE consist of the eyebrow, the eyelid, and the lachrymal apparatus. Some of these can be seen now on the opposite side of the face ; but the apparatus for the tears will be dissected after the orbit has been completed.

Eye-  
brow.

The *eyebrow* (supercilium) is a curved eminence just above the eye, which corresponds to the orbital arch of the frontal bone. Each consists of thickened integuments, and its prominence is also due to subjacent fat and the orbicularis palpebrarum. Each is furnished with long coarse hairs, that are directed outwards, and towards one another.

Eyelids.

The *eyelids* are two semilunar folds in front of the eye, which are freely moveable, and can be approached over the eyeball, or can be separated so as partly to lay it bare. The upper lid is the largest and the more moveable of the two, and descends below the middle of the eyeball when the two meet ; it is also provided with a special muscle to raise it. The interval between the lids, when they are open, is named *fissura palpebrarum*. Externally and internally they are united by a commissure or *canthus*.

Shape of  
margin.

The free margin is thicker than the rest of the lid, and is semilunar in form for the greater part ; but towards the inner side, or about a quarter of an inch from the commissure, it becomes straight : at the spot where these differently shaped parts join is a small white eminence, in which is the *punctum lachrymale*, or the opening of the canal for the tears. This margin is provided anteriorly with the eyelashes, and posteriorly with the openings of the Meibomian glands : but both the cilia and the Meibomian glands are absent from the part of the lid which is internal to the opening of the lachrymal canal.

Punc-  
tum.

Where  
hairs  
and  
aper-  
tures.

Eye-  
lashes.

The *eyelashes* (cilia) are two or more rows of long hairs, which are fixed into the anterior edge of the free border of the lid ; they are largest in the upper lid, and diminish in length from the centre towards the sides. The cilia are so arranged as to be convex towards one another.

Differ-  
ent parts  
in eye-  
lids.

STRUCTURE OF THE EYELIDS.—Each lid consists fundamentally of a piece of cartilage attached to the bones by ligaments. Superficial to this is the integument, with a layer of fibres of the orbicularis palpebrarum, and beneath it a mucous lining of the conjunctiva. The upper lid has also in

it the tendon of the levator palpebræ. Vessels and nerves are furnished to these parts.

*Dissection.*—The student may continue with the structure of the lids on the left side, on which the muscles are dissected. Let the bit of tow or wool remain beneath the lids, and let the palpebral part of the orbicularis palpebrarum be thrown inwards by means of an incision around the margin of the orbit. In raising the muscle, care must be taken of the palpebral ligament, and of the vessels and nerves of the lids.

Examine structure of lids.

*Orbicularis palpebrarum.*—The palpebral and ciliary fibres of this muscle form the thin pale layer that occupies the eyelids. A thin stratum of cellular tissue, without fat, connects the muscle with the skin.

Layer of orbicularis.

The *palpebral ligament* is a stratum of fibrous membrane, that is continued from the margin of the orbit to join the tarsal cartilage. At the inner part of the orbit the ligament is thin and loose, but at the outer part it is much thicker and stronger.

A fibrous layer.

The *tarsal cartilages*, one for each eyelid, give the form and strength to the lids, and are of the nature of yellow or spongy cartilage. Each is fixed internally by the tendo palpebrarum, and externally by a fibrous band—external tarsal ligament—to the outer part of the orbit. The margin corresponding to the edge of the lid is free, and thicker than the rest of the cartilage, whilst the opposite margin is thin, and is united with the palpebral ligament. On the inner surface each cartilage is lined by the mucous membrane or conjunctiva.

Fibro-cartilage forms part of the lid.

The cartilages are not alike in the two lids. In the upper eyelid, in which the cartilage is the largest, it is about half an inch wide in the centre, but gradually tapers to the ends; and to its upper convex border is also attached the tendon of the levator palpebræ. In the lower lid the cartilage is a narrow band, about two lines broad, with borders nearly straight.

Difference in the two lids.

*Tendon of the eyelids* (tendo palpebrarum, tendo oculi) is a small band at the inner part of the orbit, which is attached to the anterior margin of the lachrymal groove. It is about a quarter of an inch long, and divides into two processes, which are united one with each tarsal cartilage. This tendon gives a fibrous expansion to cover the lachrymal sac,

Tendon of eyelids attaches cartilages.

and the fleshy fibres of the orbicularis palpebrarum arise from it.

**Follicular tubes beneath cartilage, their structure.** The *Meibomian glands* or follicles are placed in grooves on the ocular surface of the tarsal cartilages. They extend parallel to one another, from the thick towards the thin margin of the cartilage; and their number is about thirty in the upper, and twenty in the lower lid. The apertures of the glands are at the posterior edge of the free border of the lid. Each gland is a small yellowish tube, closed at one end, and having minute lateral appendages connected with it. Each contains a sebaceous secretion, and is lined by scaly epithelium.

**Tendon of levator palpebræ.** If the palpebral ligament be cut through in the upper lid, the tendon of the levator palpebræ will be seen to be attached to the upper part of the tarsal cartilage by a wide aponeurotic expansion.

**Mucous lining of lid forms caruncle and the contiguous fold.** The *conjunctiva*, or mucous membrane, lines the interior of the eyelids, where it has numerous fine papillæ, and covers the anterior part of the ball of the eye. At the free margin of the lids this membrane joins the common integument; and it is further continued down the lachrymal canals and sac to the interior of the nose. At the inner commissure of the eyelids the conjunctiva forms a prominent, red, fleshy-looking body—*caruncula lachrymalis*, which encloses a group of mucous follicles, and has a few minute hairs on its surface. External to the caruncle is a small fold of the mucous membrane—*plica semilunaris*, which extends to the ball of the eye, and resembles the membrana nictitans of birds.

**Arteries of lids.** *Bloodvessels of the eyelids.*—The *arteries* of the eyelids are furnished by the ophthalmic artery, and consist of the palpebral and lachrymal branches.

**Palpebral and lachrymal.** The *palpebral arteries*, one for each eyelid, run outwards from the inner canthus, lying between the orbicularis muscle and the tarsal cartilage, and anastomose externally with the lachrymal artery. From the arch that each forms, branches are distributed to the eyelids. The *lachrymal artery* perforates the palpebral ligament near the outer part of the orbit, and its offsets supply the lid, as well as anastomose with the palpebral branches.

**Veins.** The *veins* of the lids open into the frontal and angular veins at the root of the nose.



The *nerves of the eyelids* are supplied from the ophthalmic and facial nerves. Nerves of lids

The branches of the ophthalmic nerve (of the fifth) that give offsets to the upper lid, are the following: *lachrymal*, near the outer part; *supra-orbital*, about the middle; and *supra-trochlear* and *infra-trochlear* at the inner side (p. 44.). In the lower eyelid, about its middle, is a *branch* of the *superior maxillary nerve* (of the fifth). The *branches* of the *facial nerve* enter both lids at the outer part, and supply the orbicularis muscle; they also communicate with the branches of the fifth nerve. from fifth  
and seventh nerve.

EXTERNAL EAR.—The outer ear consists of a trumpet-shaped structure, named pinna or auricle, which collects sounds; and of a tube—meatus auditorius, which conveys those sounds to the inner ear. The pinna may be examined on the left side of the head, but the meatus will be described with the rest of the anatomy of the ear. Parts of external ear.

The *pinna*, or *auricle of the ear*, is an uneven piece of yellow cartilage, which is covered with integument, and is fixed to the margin of the meatus auditorius externus. It is of an oval form, with the margin folded, and the larger end placed upwards. Texture and form of pinna.

The surface next the head is convex, but the opposite one is hollowed out, and presents the undermentioned elevations and depressions. In the centre of the ear is a deep hollow named *concha*, which conducts to the meatus auditorius. In front of that hollow is a projection of a triangular shape—the *tragus*, which has some hairs on the under-surface; and on the opposite side of the hollow, rather below the level of the *tragus*, is another projection, the *antitragus*. The round, rim-like margin of the ear is called the *helix*, and the depression internal to it, the groove, or fossa of the helix. Within the helix, between it and the *concha*, is the large eminence of the *antihelix*, which presents at the upper part a well-marked depression, the *fossa* of the antihelix. Inferiorly, the external ear is terminated by a soft, pendulous part, the *lobule*. Surfaces marked by fossæ and eminences.

The *muscles of the pinna*, which extend from one part of the cartilage to another, are very delicate, and in some bodies are not to be found. Five small muscles are usually described, which receive their names for the most part from Five small muscles of external ear.

the several eminences of the external ear, except from the antihelix.

Seek the  
small  
muscles.

*Dissection.*—In seeking the following small muscles, let the integument be removed only over the spot where each muscle is said to be placed. A sharp knife and a good light are necessary to display the muscular fibres. Frequently the dissector will not find one or more of the set described below.

One  
muscle  
on tra-  
gus.

The *muscle of the tragus* is always found on the external aspect of the process from which it takes its name. The fibres are short, nearly transverse, and extend from the outer to the inner part of the tragus.

One from  
antitragus  
to anti-  
helix.

The *muscle of the antitragus* is the best marked of all. It arises from the outer part of the antitragus, and the fibres are directed upwards to be inserted into the pointed extremity of the antihelix.

One on  
root of  
helix.

The *small muscle of the helix* is often indistinct or absent. It is placed on the part of the rim of the ear, that extends into the concha.

Another  
higher  
on helix.

The *large muscle of the helix* arises above the small muscle of the same part, and is inserted into the front of the helix, where this is about to curve backwards. It is usually present.

And one  
muscle  
at back  
of con-  
cha.

The *transverse muscle of the auricle* is found at the back of the ear, in the depression between the antihelix and the convexity of the surface. It arises from the convexity of the cartilage that forms the concha, and is inserted into the back of the antihelix. The muscle is mixed with much fibrous tissue, but it is well seen when this is removed.

Clean  
the car-  
tilage.

*Dissection.*—The pinna may now be detached by cutting it as close as possible to the bone. When the integuments are entirely taken off, the cartilage of the pinna will be apparent; but in removing the integuments, the lobule of the ear, which consists only of skin and fat, will disappear.

Carti-  
lage  
forms  
only part  
of exter-  
nal ear.

The *cartilage of the pinna* resembles much the external ear in form, and presents for notice nearly the same parts. The rim of the helix, however, subsides posteriorly about the middle of the pinna in the antihelix; whilst anteriorly a small piece projects from it, and a fissure will be found near that projection. The antihelix is divided posteriorly into two pieces; one of these is pointed, and is joined by the helix, the other is continued into the antitragus. Inferiorly, the cartilage is fixed to the margin of the external auditory aperture in the temporal bone, and forms the outer part of

Defi-  
cient in-  
feriorly

and at  
upper  
part of  
meatus.



the meatus auditorius, but it does not give rise to a complete tube, for the upper and posterior part of that canal is closed by fibrous tissue. On the posterior aspect of the concha is a strong vertical process of cartilage.

In the piece of cartilage that forms the under-part of the meatus are two *fissures* (Santorini); one is at the base of the tragus, the other passes from before backwards. Its fissures.

*Ligaments* connect the pinna with the head, and pass from one point of the cartilage to another. Ligaments.

The external ligaments are the condensed bands of fibrous tissue that extend between the same points as the external muscles (p. 2.), though commonly only an anterior and posterior are described. The chief special ligament crosses the interval between the tragus and the beginning of the helix, and completes the tube of the meatus. External;  
Special.

The FACIAL NERVE (portio dura) is a part of the seventh cranial nerve, and confers motor power on the muscles of the face. Numerous communications take place between it and the fifth nerve, and the chief of these are found above and below the orbit, and on the side of the lower jaw. Outline of facial nerve.

*Dissection.*—The facial nerve is to be displayed on the right side of the face if time still serves (see p. 1.). Part of the nerve is concealed by the parotid gland, but the greater part is anterior to the glandular mass. Dissection of nerve

To expose its ramifications beyond the parotid gland, let the skin be raised from the face in the same manner as on the left side. The different branches of the nerve are then to be sought as they escape from beneath the anterior border of the gland, and to be followed forwards to their termination. The highest branches that go to the temple have been already partly dissected above the zygoma; and their junction with the temporal branch of the superior maxillary, and with the supra-orbital nerve has been seen. Other still smaller branches are to be traced to the outer part of the orbit, where they enter the eyelids and communicate with the other nerves in them; and by means of this set, whilst they cross the malar bone, a junction is formed with the subcutaneous malar nerve (of the fifth). With the duct of the parotid are two or more large branches, that are to be followed below the orbit to their junction with the infra- beyond parotid,

orbital, nasal, and infra-trochlear nerves. The remaining branches to the lower part of the face are smaller in size: one joins with the buccal nerve at the lower part of the buccinator muscle; and one or two others are to be traced forwards to the lower lip and to the labial branch of the inferior dental nerve.

and of  
the  
nerve in  
the pa-  
rotid.

In order to trace backwards the trunk of the nerve through the gland, the integuments should be taken from the surface of the parotid as on the other side, and the gland removed piece by piece. In this proceeding the small branches of communication of the great auricular nerve with offsets of the facial, and the branches that dip down from the facial to the auriculo-temporal nerve are to be sought. Lastly, the tip of the mastoid process is to be cut off with a chisel; and after turning it backwards with the sterno-mastoid muscle adhering to it, the small branches of the facial nerve to the back of the ear, and to the digastric and stylo-hyoid muscles, are to be looked for close to the base of the skull.

Branch-  
es out-  
side the  
skull.

THE NERVE OUTSIDE THE SKULL.—The nerve issues from the stylo-mastoid foramen, after traversing the aqueduct of Fallopius, and furnishes immediately the three following small branches:—

Poste-  
rior au-  
ricular  
branch.

The *posterior auricular branch* turns upwards in front of the mastoid process, where it communicates with the great auricular, and with a branch to the ear from the pneumogastric (eighth) nerve, and ends in auricular and mastoid offsets (p. 8.).

Branch  
to di-  
gastric.

The *branch to the digastric muscle* generally arises in common with the next. It is distributed by many branches to the posterior belly of the muscle near its origin. Sometimes one of these branches passes through the fleshy fibres, and descends to join the glosso-pharyngeal nerve.

Branch  
to stylo-  
hyoid.

The *branch to the stylo-hyoideus* is a long slender nerve, that is directed inwards to its muscle, which it enters about the middle. This branch communicates with the sympathetic nerve on the external carotid artery.

As soon as the facial nerve has given off those branches, it is directed forwards through the gland, and divides near the ramus of the jaw into two large trunks — temporo-facial and cervico-facial.

The up-

The TEMPORO-FACIAL DIVISION furnishes offsets to the

side of the head and face, whose ramifications extend as low as the meatus auditorius. As this trunk crosses over the external carotid artery, it sends downwards branches to join the auriculo-temporal division of the inferior maxillary nerve, and in front of the ear it gives some filaments to the tragus of the pinna. Three sets of branches, temporal, malar, and infra-orbital, are derived from the temporo-facial division. peh division  
has three sets of branches.

The *temporal branches* ascend obliquely over the zygoma to the orbicular muscle and the anterior part of the occipito-frontalis, in which they are united with offsets of the supra-orbital nerve. The *attrahens aurem* muscle is supplied by this set; and a junction takes place above the zygoma with the temporal branch of the superior maxillary nerve. Tempo-  
ral  
branch-  
es pass  
to side of  
head.

The *malar branches* are directed to the outer angle of the orbit, where they are distributed to the orbicular muscle and the eyelids. In the eyelids communications occur with the palpebral filaments of the fifth nerve (p. 37.); and near the outer part of the orbit, with the small subcutaneous malar branch of the superior maxillary nerve. Malar  
branch-  
es go to  
eyelids.

The *infra-orbital branches* are larger than the rest, and are furnished to the muscles and integument between the eye and mouth. Close to the orbit, and beneath the elevator of the upper lip, a remarkable communication, *infra-orbital plexus*, is found between these nerves and the infra-orbital branches of the superior maxillary. After crossing the branches of the fifth nerve, some small offsets of the facial nerve pass inwards to the side of the nose, and others upwards to the inner angle of the orbit, to join the nasal and infra-trochlear branches of the ophthalmic nerve. Infra-or-  
bital  
branch-  
es are  
lost be-  
tween  
eye and  
mouth.

The CERVICO-FACIAL DIVISION of the portio dura is smaller than the other trunk, and supplies nerves to the lower part of the face and to the upper part of the neck. Its highest branches join the lowest offsets of the temporo-facial division, and thus complete the network on the face. This trunk, whilst in the parotid, gives twigs to the gland, and is united with the great auricular nerve. The branches that are distributed from it are, buccal, supra-maxillary, and infra-maxillary. Lower  
division  
also  
gives  
three  
sets of  
branch-  
es.

The *buccal branches* pass forwards to the angle of the mouth, where they terminate in the orbicular muscle. On Buccal  
branch-  
es to

corner of the buccinator they join the branch of the inferior maxillary nerve to that muscle.

*Supra-maxillary branches* course inwards above the base of the lower jaw to the middle line of the chin, and supply the muscles and integument between the chin and mouth. Beneath the depressor anguli oris the branches of the facial join offsets of the labial branch of the inferior dental nerve, in the same manner as the union is made below the orbit, viz. the branches of the facial cross those of the fifth nerve in their course onward to the middle line.

*Infra-maxillary branches* are placed below the jaw, and are distributed to the upper part of the neck. The anatomy of these nerves will be given with the dissection of the anterior triangle of the neck (p. 61.).

## SECTION IV.

### DISSECTION OF THE ORBIT.

*Direction.*—The orbit should be dissected on that side on which the muscles of the face have been seen.

*Position.*—In the examination of the orbit, the head is placed in the same position as in the dissection of the sinuses of the base of the skull.

*Dissection.*—In order that the contents of the orbit may be seen, it will be necessary to take away the bones forming the roof of the space in the following manner:—Two cuts should be made with a saw through the margin of the orbit, one being placed at the outer, the other near the inner angle of the cavity; and these should be continued backwards with a chisel, along the roof of the orbit, nearly to the optic foramen. The piece of bone included in the incisions may now be tilted forwards, but is not to be cut away. Afterwards all the rest of the roof of the orbit is to be cut away with the bone forceps, except a ring of bone around the optic foramen; and any overhanging bone on the outer side, that may interfere with the dissection, may likewise be got rid of. The dissector should take care that all the wadding is removed from the eyelids, and that the eye is pulled gently forwards. The periosteum is now left detached from the bone.



The *periosteum* of the orbit is continuous with the dura mater of the brain through the sphenoidal fissure. It incases the contents of the orbit like a sac, and adheres but loosely to the bones. Apertures exist posteriorly in the membrane for the entrance of the different nerves and vessels; and on the sides prolongations of the membrane accompany the vessels and nerves that leave the cavity.

Periosteum of orbit.

Apertures in it.

*Dissection.*—The periosteum is next to be divided along the middle of the orbit, and to be cut away. After the removal of a little fat, the following nerves, vessels, and muscles come into view :—

Open periosteum.

The frontal nerve and vessels lie in the centre, the lachrymal nerve and vessels close to the outer wall of the cavity, and the small fourth nerve at the back of the orbit. These nerves enter the orbit above the muscles. The superior oblique muscle is recognised by the fourth nerve entering it: the levator palpebræ and superior rectus are beneath the frontal nerve; and the external rectus is partly seen below the lachrymal nerve. In the outer part of the orbit, near its front, is the lachrymal gland.

Position of parts.

The frontal and lachrymal nerves should be followed forwards to their exit from the orbit, and all of them backwards through the sphenoidal fissure to the wall of the cavernous sinus. In tracing them back, it will be expedient to remove the projecting clinoid process, should this still remain; and some care and trouble will be necessary in order to follow the lachrymal nerve to its commencement.

Clean the parts.

The muscles and vessels, referred to above, are to be cleaned, but it is not requisite to take all the fat from the orbit in this stage of the dissection.

*Contents of the orbit.*—Besides the eyeball and the lachrymal gland, there is a great quantity of granular fat in the orbit. Connected with the eye are six muscles—four straight and two oblique; and there is also an elevator of the upper eyelid in the cavity. The nerves in this small space are numerous, viz. the second, third, fourth, ophthalmic (of the fifth), and sixth nerve, and their general distribution is as follows :—the second nerve enters the eyeball, the third is furnished to all the muscles but two, the fourth enters the superior oblique (one of the two excepted), and the sixth is spent in the external rectus muscle. The fifth nerve sup-

In the orbit is eyeball, with seven muscles,

several cranial nerves,

their distribution;

and  
some  
vessels.

plies some filaments to the eyeball, but the greater number of its branches pass through the orbital cavity to the face. The ophthalmic vessels are likewise contained in the orbit.

Lachry-  
mal  
gland is  
at the  
outer  
part of  
orbit.

The *lachrymal gland* secretes the tears, and is situate in the hollow on the inner side of the external angular process of the frontal bone. It is of a lengthened form, something like an almond; and from its anterior part a thin piece projects beneath the upper eyelid. The upper surface is convex, and in contact with the periosteum, to which it is connected by fibrous bands that constitute a ligament for the gland; the lower surface rests on the eye and the external rectus muscle.

Its ducts  
open on  
upper  
eyelid.

In *structure*, the lachrymal resembles the salivary glands; and its ducts, from six to eight in number, open by as many apertures in a semicircular line on the inner surface of the upper eyelid, near the outer canthus.

Fourth  
nerve

supplies  
superior  
oblique.

The **FOURTH NERVE** is the most internal in position of the three nerves that enter the orbit above the muscles. After reaching this space, it is directed inwards to the superior oblique muscle, which it enters at the orbital surface, contrary to the general mode of distribution of the nerves on the ocular surface of the muscles.

Oph-  
thalmic  
nerve  
gives  
three  
branch-  
es.

The **OPHTHALMIC NERVE** (of the fifth p. 20.) as it approaches the sphenoidal fissure, furnishes from its inner side the nasal branch, and then terminates by dividing into the frontal and lachrymal branches; the former enters the orbit between the heads of the external rectus, but the other two lie, as before said, above the muscles.

Frontal  
branch

supplies  
the fol-  
lowing.

1. The *frontal nerve* is close to the outer side of the fourth as it enters the orbit, and is much larger than the lachrymal branch. In its course to the forehead the nerve lies along the middle of the orbit, and bifurcates anteriorly into the supra-trochlear and supra-orbital branches.

Branch  
above  
the pul-  
ley of  
oblique  
muscle;

somet-  
times  
two:  
and

The *supra-trochlear branch*, which is of small size, passes inwards towards the pulley of the superior oblique muscle, where it leaves the orbit to end in the eyelid and forehead (p. 7.). Before the nerve turns round the margin of the frontal bone, it sends downwards a branch of communication to the infra-trochlear branch of the nasal nerve. Frequently there are two supra-trochlear branches; in such instances one arises near the back of the orbit.

The *supra-orbital branch* is the continuation of the frontal nerve



in direction and size, and leaves the orbit by the supra-orbital notch. It then turns upwards on the forehead, and supplies the external part of the head (p. 7.). Whilst in the notch, the nerve gives downwards palpebral filaments to the upper lid. branch through orbital notch.

2. The *lachrymal nerve*, after entering the orbit in a separate tube of the dura mater, is directed forwards in the outer part of the cavity, and beneath the lachrymal gland, to the upper eyelid, where it pierces the palpebral ligament, and is distributed to the structures of the lid. Lachrymal nerve ends in eyelid ;

The nerve furnishes branches to the lachrymal gland, and near the gland it sends downwards one or two small filaments to communicate with the orbital branch of the superior maxillary nerve. Occasionally this nerve takes also a twig of origin from the fourth nerve. its off-sets join superior maxillary.

3. The *nasal nerve* is not visible at this stage of the dissection : it will be noticed afterwards at p. 47.

*Dissection.* — Divide the frontal nerve about its middle, and throw the ends forwards and backwards : by raising the posterior part of the nerve, the distinct origin of the nasal branch from the ophthalmic trunk will be seen. The lachrymal nerve may remain uncut. Dissection.

The LEVATOR PALPEBRÆ SUPERIORIS is the most superficial muscle, and is *attached* posteriorly to the roof of the orbit in front of the optic foramen. The muscle widens as it extends forwards, and in front of the eyeball it turns downwards, to be *inserted* by a wide tendon into the upper border of the tarsal cartilage. By one surface the muscle is in contact with the frontal nerve and the periosteum, and by the other, with the superior rectus muscle. If it is cut across about the centre, a small branch of the third nerve will be seen entering the under surface. Elevator of upper eyelid is attached to tarsal cartilage ; is highest muscle in orbit.

The RECTUS SUPERIOR is the upper of the four muscles that lie around the globe of the eye. It *arises* from the upper part of the optic foramen, and is connected with the other recti muscles around the optic nerve. Near the front of the eye the fleshy fibres end in a tendon, which is *inserted*, like the other recti, into the sclerotic coat behind the union of this with the cornea. The ocular surface of the muscle is in contact with the globe of the eye, and some vessels and nerves to be afterwards seen ; the other surface is covered by the preceding muscle. Upper rectus muscle. Origin. Insertion. Position to other parts.

Upper  
oblique  
muscle

The SUPERIOR OBLIQUE MUSCLE is thin and narrow, and passes through a pulley at the inner angle of the orbit, before reaching the eyeball. The muscle *arises* from the inner part of the optic foramen, and ends anteriorly in a rounded tendon, which, after passing through the pulley, is reflected between the superior rectus and the globe of the eye, and is *inserted* into the sclerotic coat behind the middle of the eyeball. The fourth nerve is supplied to the orbital surface of the muscle, and the nasal nerve lies below it. The thin insertion of the muscle lies between the superior and the external rectus, and near the tendon of the inferior oblique.

enters a  
pulley.

Inser-  
tion.

Conne-  
ctions.

Pulley  
of the  
muscle.

The *pulley*, or *trochlea*, is a fibro-cartilaginous ring about two lines and a half in length, which is attached to the depression of the frontal bone at the inner angle of the orbit by fibrous tissue. A fibrous prolongation is continued from the anterior margin of the pulley on the tendon as far as the eyeball; and a synovial membrane lines the ring, to facilitate the movement of the tendon through it. To see the synovial membrane and the tendon this prolongation must be taken away.

Dissec-  
tion.

*Dissection.*—The superior rectus muscle is next to be cut across about the middle, and turned backwards, when a branch of the third nerve to its under surface will be found. The nasal nerve and the ophthalmic artery and vein will be now seen crossing inwards above the optic nerve: these should be traced forwards to the inner angle, and backwards to the posterior part of the orbit. By taking away some of the fat between the optic nerve and the external rectus, at the back of the orbit, the small lenticular ganglion and its branches will be discovered: the student will find the ciliary branches, that lie along the side of the optic nerve, the best guide to the ganglion. The dissector should then find the branches from the nasal and third nerves to the ganglion. And, lastly, he should separate from one another the nasal, third, and sixth nerves, as they enter the orbit between the heads of the external rectus muscle.

To find  
lenti-  
cular  
gan-  
glion.

Third  
nerve

as it

The THIRD NERVE is highest in position in the wall of the cavernous sinus, but at the sphenoidal fissure it descends below the fourth, and the two branches (frontal and lachrymal) of the ophthalmic nerve. The nerve enters the orbit

between the heads of the outer rectus, having previously divided into two parts. enters orbit.

The *upper division*, the smallest in size, ends in the under surface of the levator palpebræ and in that of the superior rectus muscle. Its upper branch.

The *lower division* supplies some of the other muscles, and will be dissected afterwards (p. 50.). Lower branch.

The *nasal branch* of the ophthalmic nerve enters the orbit between the heads of the rectus, and lies between the divisions of the third nerve. In the orbit the nerve is directed obliquely inwards, to reach the anterior of the two foramina in the inner wall. Passing through this aperture, the nerve appears in the cranium, at the outer margin of the cribriform plate of the ethmoid bone. Finally, it enters the nasal cavity by an aperture in the front of the cribriform plate; and after passing behind the nasal bone, it is directed between that bone and the cartilage, to end on the outer side of the nose. Nasal nerve.  
General course to the face.

In the *orbit*, the nasal lies at first over the optic nerve, but beneath the superior rectus and levator palpebræ muscles, and afterwards below the superior oblique; in this part of its course it furnishes the following *branches*:— In orbit.

The *branch to the lenticular ganglion* is about half an inch long and very slender, and arises as soon as the nerve enters the orbit. This is the long root of the lenticular ganglion. Branches.  
Long root of lenticular ganglion.

*Long ciliary branches*.—As the nasal crosses the optic nerve, it supplies two or more ciliary branches to the eyeball. These lie on the inner side of the optic, and join the ciliary branches of the lenticular ganglion. Long ciliary branches.

The *infra-trochlear branch* arises as the nasal nerve is about to leave the cavity, and is directed forwards below the pulley of the superior oblique muscle to the inner part of the orbit, where it ends in the upper eyelid, conjunctiva, and side of the nose. Before this branch leaves the orbit it receives an offset of communication from the supra-trochlear nerve. Infra-trochlear branch.

In the *nose*. Whilst in the nasal cavity the nerve furnishes branches to the lining membrane of both the septum narium and the outer wall: these will be subsequently referred to with the nose. In the nose.

*Termination of the nasal nerve*.—After the nerve becomes cutaneous on the side of the nose, it descends beneath On the face.

the compressor naris muscle, and ends in the integuments of the ala and tip of the nose.

**Lenticular ganglion.** The OPTHALMIC OR LENTICULAR GANGLION is a small roundish body, of the size of a pin's head, and of a reddish colour. It is placed at the back of the orbit, between the optic nerve and the external rectus, and commonly on the outer side of the ophthalmic artery. By its posterior part the ganglion has branches of communication with other nerves (its roots); and from the anterior part proceed the ciliary nerves to the eyeball. In the ganglion are combined sensory, motory, and sympathetic filaments.

**Situation.** The *offsets of communication* are three in number. One, the *long root*, is the branch of the nasal nerve before noticed, which joins the superior angle. A second branch of considerable thickness (*short root*) passes from the inferior angle to join the branch of the third nerve that supplies the inferior oblique muscle. And the third *root* is derived from the sympathetic (its cavernous plexus), either as a distinct branch to the posterior border of the ganglion, or in union with the long root.

**Connection.** *Branches.*—The short *ciliary nerves* are ten or twelve in number, and are collected into two bundles, which leave the upper and lower parts (superior and inferior angles) of the ganglion. In the upper bundle are four or five, and in the lower, six or seven nerves. As they extend along the optic nerve to the eyeball they occupy its outer and under part, and communicate with the long ciliary branches of the nasal nerve.

**Structure.** The OPTHALMIC ARTERY is a branch of the internal carotid, and enters the orbit through the optic foramen. At first the vessel is outside the nerve, but it then courses inwards, over the nerve, to the inner angle of the orbit, where it ends in terminal branches.

**Three roots: long, short, and sympathetic.** The *branches* of the artery are numerous, though considerable in size, and they are sometimes arranged in three sets:—one being outside the optic nerve, another above it, and a third set on its inner side.

**Ciliary branches to eyeball.** *a.* The *lachrymal branch* accompanies the nerve of the same name to the upper eyelid, where it ends by supplying that part, and anastomosing with the palpebral arches. It supplies branches, like the nerve, to the lachrymal gland and to the conjunctiva; it anastomoses also with the middle meningeal and deep temporal arteries, by offsets through the sphenoidal fissure and outer wall of the orbit.

**Ophthalmic artery**

**in orbit.**

**Branches.**

**Lachrymal branch supplies gland.**

*b.* The *central artery of the retina* is a very small branch that enters the optic nerve, and so reaches its destination in the eyeball. Branch to the retina.

*c.* The *supra-orbital branch* arises beneath the levator palpebræ and superior rectus muscles; it then takes the course of the nerve of the same name through the notch in the margin of the orbit, and ends in branches on the forehead (p. 6.). As it turns round the margin of the orbit it supplies the eyelid and the orbicularis muscle. Supra-orbital branch.

*d.* The *ciliary branches* are uncertain in their origin, and enter the eyeball at both its front and back. The *posterior ciliary* are furnished from the ophthalmic trunk, or some of its branches. About twelve in number, they are continued to the eyeball around the optic nerve, and perforate the sclerotic coat at its posterior part. Two of this set (one on each side of the optic nerve) are named *long ciliary*; they pierce the sclerotic coat further out than the rest, and are then placed along the middle of the eyeball. The *anterior ciliary* arteries arise from muscular branches of the ophthalmic, and pierce the sclerotic coat near the cornea: in the eyeball they anastomose with the posterior ciliary. See the dissection of the eyeball for the anatomy of these vessels. Ciliary arteries are posterior; two named long ciliary; and anterior ciliary.

*e.* The *muscular branches* are furnished from the artery in its course, and those to the lower muscles often arise together. Muscular.

*f.* The *ethmoidal branches* are two, anterior and posterior, which pass through the two foramina in the inner wall of the orbit. The *posterior* is the smaller of the two, and furnishes small meningeal arteries (anterior) to the dura mater of the base of the skull. The *anterior* branch accompanies the nasal nerve, and gives likewise small meningeal offsets to the dura mater. Both send branches to the nose through the apertures in the cribriform plate of the ethmoid bone. Ethmoidal branches. Posterior and anterior.

*g.* The *palpebral branches*, one for each eyelid, generally arise together opposite the pulley of the superior oblique muscle, and then separate from one another. The arches they form have been dissected with the eyelids (p. 36.). Branches to eyelids.

*h.* The *nasal* is one of the last branches of the ophthalmic, and is distributed to the side of the nose, on which it anastomoses with the nasal and frontal branches of the facial artery.

*i.* The *frontal branch* turns round the margin of the orbit, and is distributed on the forehead (p. 6.).

The *ophthalmic vein* corresponds in its course and branches to the artery of the same name. It begins at the inner angle of the orbit, where it joins the facial vein, and receives tributary branches in its progress to the back of that Ophthalmic vein



ends in  
cavern-  
ous si-  
nus.  
Optic  
nerve

cavity. Posteriorly, it leaves the artery, and escapes from the orbit by the sphenoidal fissure, between the heads of the external rectus. It ends in the cavernous sinus.

ends in  
retina.

The OPTIC NERVE is now seen to extend from the optic foramen to the back of the eyeball. As the nerve enters the foramen, it is surrounded by the recti muscles; and beyond that spot, as far as the eyeball, the ciliary arteries and nerves entwine around it. It terminates in the retinal expansion of the eye.

Dissec-  
tion.

*Dissection.*—Take away the ophthalmic artery, and divide the optic nerve about its middle, together with its small ciliary vessels and nerves. Turn forwards the eyeball, and fasten it in that position with hooks. On removing some fat, the three recti muscles—inner, outer, and inferior, and the lower division of the third nerve will appear.

Lower  
branch  
of third  
nerve is  
muscu-  
lar,

The *lower division of the third nerve* supplies three muscles in the orbit. Whilst entering this space between the heads of the external rectus, it lies below the nasal, and rather above the sixth nerve. Almost immediately afterwards the nerve divides into three large branches. One of these enters the internal rectus; another the inferior rectus; and the third, the longest and most external branch, is continued forwards to the inferior oblique muscle. Soon after its origin, the last nerve communicates with the lenticular ganglion, forming the short root of that body, and furnishes two or more filaments to the inferior rectus.

and joins  
lenticu-  
lar gang-  
lion.

Sixth  
nerve  
enters  
external  
rectus.

The SIXTH NERVE enters the orbit between the heads of the external rectus, below the other nerves in that interval, and above the ophthalmic vein. In the orbit it is distributed to the external rectus muscle.

Straight  
muscles  
of eye-  
ball.  
Origin.

RECTI MUSCLES. — The *internal, inferior, and external rectus* muscles are placed with reference to the eyeball as their names express. They *arise* posteriorly from the circumference of the optic foramen by a common attachment, that partly surrounds the optic nerve; and the external rectus has, moreover, an additional fasciculus of origin, which is joined to that of the superior rectus, and separated from the common origin by a slight interval. The muscles are directed forwards, and have a tendinous *insertion* into the ball of the eye, about a quarter of an inch from the cornea. Between the heads of origin of the external rectus, the dif-

Inser-  
tion.



ferent nerves before mentioned enter the orbit, viz. the third, the nasal branch of the fifth, and the sixth, together with the ophthalmic vein.

*Dissection.*—By opening the optic foramen, the attachment of the recti muscles will be more fully seen. To dissect out the inferior oblique muscle, let the eyeball be replaced in its natural position, then by taking away the conjunctival lining of the lower eyelid near the inner part, and removing some fat, the muscle will appear beneath the eyeball, bending from the inner to the outer side. Dissect inferior oblique.

The INFERIOR OBLIQUE MUSCLE is situate near the anterior margin of the orbit, and differs from the other muscles in the circumstance of its course being directed across, instead of in the axis of the orbit. It *arises* from the superior maxillary bone, between the margin of the orbit and the groove for the lachrymal sac. From this spot the muscle passes outwards beneath the inferior rectus, and between the eyeball and the external rectus, to be *inserted* into the sclerotic coat, between the last muscle and the superior rectus. The borders of the muscle look forwards and backwards, and the posterior receives the branch of the third nerve. The tendon of insertion is close to that of the superior oblique muscle, but rather nearer to the optic nerve. Lower oblique muscle.  
Origin.  
Course.  
Insertion.  
Connections.

*Dissection.* — To expose the small tensor tarsi muscle, the attachment of the eyelids to the margin of the orbit must be cut through, where this has not been done, but the lids must be left connected at the inner commissure by means of the tendo palpebrarum. By looking to the posterior aspect of the tendon attaching the tarsal cartilages, after the lids have been placed across the nose, the pale fibres of the tensor tarsi will be seen. Seek tensor tarsi.

The TENSOR TARSI MUSCLE *arises* from the ridge on the os unguis, and slightly from the bone behind the ridge. Its fibres are pale, and form a very small flat band, behind the tendo palpebrarum, which divides like that tendon into a slip for each eyelid. In each eyelid the slip surrounds the lachrymal canal, and blends with the other muscular fibres at the free margin of the tarsal cartilage. Tensor tarsi muscle.  
Insertion.

*Dissection.* — A small nerve, the orbital branch of the superior maxillary nerve, lies in the outer angle of the floor of the orbit, and will come into view by the removal of the Trace offset of superior maxillary nerve.

eyeball and its muscles. This nerve is very soft and easily broken. Two branches, temporal and malar, are to be traced forwards from it; and a filament of the lachrymal nerve is to be followed to its junction with the former. The outer wall of the orbit may be cut away, bit by bit, to follow the temporal branch through to the surface of the head.

Orbital  
branch  
of supe-  
rior  
maxil-  
lary  
nerve ;

The *orbital branch* of the *superior maxillary nerve* arises in the sphenomaxillary fossa, and enters the orbit by the fissure of the same name. At the back of the orbit the nerve divides into malar and temporal branches, which ramify in the face and the side of the head.

its malar

*a.* The *malar branch* (r. subcutaneus malæ) is directed forwards along the floor of the orbit, and through a foramen in the malar bone to the face. After emerging from its foramen, this branch supplies the orbicularis, and communicates with the facial nerve.

and tem-  
poral  
branch  
es.

*b.* The *temporal branch* ascends on the outer wall of the orbit, either beneath the periosteum, or in a groove in the bone, and being joined by a filament from the lachrymal nerve, passes into the temporal fossa through a foramen in the malar bone. The nerve then turns upwards between the temporal muscle and the bone, and perforates the temporal fascia near the orbit. Its distribution has been seen in the examination of the cutaneous nerves of the head (p. 8.).

Appara-  
tus for  
the  
tears.

**LACHRYMAL APPARATUS.**—The lachrymal gland and ducts, with the puncta, canals, and sac, constitute the apparatus by which the tears are formed and conveyed to the nose. The gland has been already described (see p. 44.).

Dissec-  
tion.

*Dissection.*—Some bristles should be introduced into the lachrymal canals through the puncta of the eyelids that remain attached. The lachrymal sac will appear by removing the tensor tarsi and the cellular membrane from its surface, as it lies on the os unguis. The prolongation from the tendo palpebrarum over the sac should likewise be prepared.

Aper-  
tures in  
eyelids.

The *puncta lachrymalia* are two small apertures, one for each lid, by which the tears enter the lachrymal canals. Each is situate in the free margin of the lid, about a quarter of an inch from the inner canthus, and in the elevation of the papilla lachrymalis.

Canals  
for the  
tears.

The *lachrymal canals* are two small tubes that reach from the puncta, and convey the tears to the lachrymal sac; their situation is marked by the bristles that are inserted in

them. In their course inwards, the canals lie along the tendo palpebrarum, one above and the other below it, and they are somewhat arched with the concavity towards the tendon. Internally, they open near together into the lachrymal sac rather above its middle. The canal in the upper eyelid is longer and more arched than that in the lower lid. Difference in the two lids.

The *lachrymal sac* and *duct* extend from the inner part of the orbit to the nose, and convey the tears into the latter cavity. They form one tube, of which the upper dilated part is the sac, and the lower constricted end the duct. Receptacle of the tears.

The *sac* is situate in the hollow formed by the os unguis and nasal process of the superior maxillary bone. Externally, it is crossed by the tendo palpebrarum, and is covered by an expansion, derived from that tendon, which is fixed to the margins of the bony groove. If the aponeurotic covering be removed, the mucous membrane lining the interior will be seen. Into the outer side of the sac the lachrymal canals open. Situation of the sac, or dilated part.

The *duct* (ductus ad nasum) is the narrowed part of the tube, that reaches to the nose. It is entirely encased by bone, and in length, size, and direction, it corresponds to the passage of the same name in the dried skull. In the nasal cavity it opens into the front of the inferior meatus, and a bent probe introduced through the nostril may be readily passed into it from that meatus. Canal leading to the nose.

The examination of the eyeball must be made on the fresh eye of either the ox or the sheep; but this may be omitted with more advantage to the student till the dissection of the head and neck has been completed. The eyeball is described at the end of the book. Anatomy of eyeball afterwards.

## SECTION V.

### DISSECTION OF THE NECK.

*Position.*—For the dissection of the right side of the neck let the head be supported at a moderate height, and let the face be turned to the left side, and fastened in that position with hooks. To obtain a good view of the neck, the right arm should be drawn under the body, so that the point of the shoulder may be depressed, and the parts put on the stretch. Position of the part.

Boundaries of the side of neck.

*Surface-marking.*—The side of the neck presents a somewhat square outline, and is limited in the following way :—

Division into two triangles by sterno-mastoid.

Inferiorly is the prominence of the clavicle, and superiorly is the base of the lower jaw with the skull. In front, the limit is marked by a line from the chin to the sternum, and behind, by another line from the occiput to the acromial end of the clavicle. The part thus marked out is divided into two— anterior and posterior—triangular spaces by the diagonal position of the sterno-mastoid muscle. In consequence of the direction of that muscle the base of the anterior space is at the jaw, and the apex at the sternum, whilst the base of the posterior one is at the clavicle, and the apex at the head. The surface in front of the sterno-mastoid is depressed at the upper part of the neck, over the position of the carotid vessels; and behind the muscle, near the clavicle, is another slight hollow, which points to the situation of the subclavian artery.

Prominences in the middle line of neck,

Along the middle line of the neck the following parts can be recognised through the skin :— About two inches and a half from the base of the jaw is the eminence of the os hyoides, with its cornu extending laterally on each side. Below this may be felt the wide prominence of the thyroid cartilage, called *pomum Adami*, which is most marked in man; and between the cartilage and the hyoid bone is a slight interval corresponding to the thyro-hyoid membrane. Inferior to the thyroid, is the narrow prominent ring of the cricoid cartilage; and between the two the finger may distinguish another interval, which is opposite the crico-thyroid membrane. From this spot to the sternum, and between the sterno-mastoid muscles, is a depression, whose depth is much increased in emaciated individuals, in which the tube of the trachea can be felt. In some bodies, especially in women, the swelling of the thyroid gland may be perceived by the side of the upper part of the trachea.

and supra-sternal depression.

*Direction.*—As the time will not allow now the examination of the whole side of the neck, the student should lay bare in this stage only the parts behind the sterno-mastoid muscle.

Dissection of the platysma.

*Dissection.*—To raise the integuments from the posterior triangle of the neck, and from the structures immediately connected with it, the skin may be divided along the sterno-mastoid from one end to the other, and afterwards along the



clavicle as far as the acromion. The triangular flap of skin is to be reflected from before back towards the trapezius muscle. The superficial fascia, which will be then brought into view, contains the platysma; and to see that muscle, it will be necessary to take the subcutaneous fat from its surface.

The PLATYSMA MYOIDES is a thin subcutaneous muscular layer, which is now seen only in its lower half. The muscle <sup>Platysma muscle.</sup> is placed across the side of the neck, and extends from the top of the shoulder to the face. Its fibres take *origin* from the superficial fascia over the upper part of the pectoral and deltoid muscles, and then ascend over the clavicle and the triangular spaces of the neck, to be *inserted* into the jaw. The lower part of the muscle is more closely united to the skin than the upper, and covers the external jugular vein as well as the lower part of the posterior triangle. At first the fibres of the muscle are thin and scattered, but they increase in strength as they ascend. The direction of the fibres should be noted, because in venesection in the external jugular vein the incision is so made as to cut them across. <sup>arises at shoulder; inserted into jaw; covers triangle.</sup>

*Dissection.*—The platysma is now to be cut across near the clavicle, and to be reflected upwards as far as the incision over the sterno-mastoid muscle, but it is here to be left attached. In raising the muscle the student must be careful of the deep fascia of the neck, of the external jugular vein, and of the superficial descending branches of the cervical plexus, which are close beneath it. <sup>Dissection.</sup>

The *external jugular vein*, commences in the parotid gland (p. 32.), and is directed backwards between the platysma and the deep fascia to the lower part of the neck, where it pierces the fascia to open into the subclavian vein. Its course down the neck will be marked by a line from the angle of the jaw to the middle of the clavicle. The part of the vein now seen is joined by small superficial branches, and an offset connects it with the anterior jugular vein. Its size, and the level at which it crosses the sterno-mastoid muscle, are very uncertain. <sup>External jugular vein crosses side of neck to subclavian.</sup>

The *deep cervical fascia* consists, like the aponeuroses in other regions of the body, of a superficial layer that surrounds the part continuously, and of processes that are prolonged inwards between the muscles. In some bodies this <sup>Cervical fascia.</sup>



fascia is thin and indistinct. In its extent round the neck the membrane incases the sterno-mastoideus, and presents a different disposition before and behind that muscle. As now seen passing backwards from the muscle, the fascia continues over the posterior triangular space, and then encloses the trapezius, in its progress to the spines of the vertebræ. At the lower part of the neck the fascia is attached to the clavicle, and is perforated by the external jugular vein and the cutaneous nerves. After the superficial layer has been removed near the clavicle, a deep process may be observed to envelop the small omo-hyoid muscle, and to extend beneath the clavicle to the costo-coracoid sheath of the axillary vessels.

Part behind sterno-mastoid muscle.

sends a process beneath clavicle.

Dissection of triangular space.

*Dissection.*—By the removal of the cervical fascia and the fat from the space between the sterno-mastoid and trapezius muscles, the posterior triangle of the neck will come into view. Crossing the space obliquely about an inch above the clavicle, and thus dividing it into two, is the small omo-hyoid muscle.

Nerves above omo-hyoid;

Above the omo-hyoid muscle will be found the ramifications of the branches of the cervical plexus, together with the spinal accessory nerve: the latter will be recognised by its piercing the sterno-mastoid muscle: the greater number of the branches of the cervical plexus descend to the shoulder, but the small occipital and great auricular nerves ascend to the head, whilst the superficial cervical branch turns forwards over the sterno-mastoid muscle.

vessels below.

Below the omo-hyoideus are the subclavian artery and the brachial plexus, which have a deep position. In this part also the following vessels and nerve are to be sought, viz. the supra-scapular vessels behind the clavicle; the transverse cervical vessels beneath the omo-hyoid muscle; and, lastly, the small branch of nerve to the subclavian muscle, which lies about the middle of the space between the clavicle and the omo-hyoideus.

in triangular space.

#### POSTERIOR TRIANGULAR SPACE.

Posterior triangular space of the neck

This space, having the form and position before noted, is about eight inches in length, and contains the cervical and brachial plexuses, as well as the part of the subclavian artery on which a ligature is usually placed. It is bounded in front

by the sterno-mastoid muscle, and behind by the trapezius. Boundaries.  
 Its base corresponds to the middle third of the clavicle, and its apex is at the skull. In the area of the space are several muscles, which are to be recognised in the following order from above down, viz., splenius capitis, levator anguli scapulæ, and middle and posterior scalenus; and at the lower and outer angle, somewhat beneath the trapezius, is the upper part of the serratus magnus. Covering the space, are the structures already examined, viz. the skin and superficial fascia, the platysma over the lower half or more, and the deep fascia. The small omo-hyoid muscle crosses the lower part of the space, so as to subdivide it into a lower or clavicular, and an upper or occipital part.

is divided into two by omo-hyoid-mus.

Part near clavicle.

The *clavicular part* is small in size and close to the clavicle, and contains the subclavian artery. It is triangular in form, and is bounded in front by the sterno-mastoid, above by the omo-hyoid muscle, and below by the clavicle. This small space measures commonly about one inch and a half from before backwards, and somewhat less in front at its base.

Crossing the area of this part of the space, rather above the level of the clavicle, is the trunk of the subclavian artery (its third part), which issues from beneath the anterior scalenus muscle, and is directed over the first rib to the axilla. Above the artery are the large cords of the brachial plexus, which accompany the vessel, and become closely applied to it beneath the clavicle. Beneath the artery and the nerves is the middle scalenus muscle. Along the clavicular side of the space, and rather beneath the clavicle, are the supra-scapular vessels; and crossing the upper angle, at the meeting of the omo-hyoid and sterno-mastoid muscles, are the transverse cervical vessels. Entering the space from above is the external jugular vein, which descends over the omo-hyoideus near its anterior part, and opens into the subclavian vein; in this spot the vein receives the supra-scapular and transverse cervical branches, and sometimes a small vein, over the clavicle, from the cephalic vein of the arm.

Vessels and nerves in this part,

and their relative position.

The size of the clavicular part of the posterior triangular space is influenced by the extent of attachment of the trapezius and sterno-mastoid muscles along the clavicle, since in some bodies these muscles occupy nearly the whole length

Variations in the size of the space;

of the bone. The space may be farther increased or diminished by the position of the omo-hyoideus in the neck; for this muscle may lie close to the clavicle, being attached thereto, or it may be distant one inch and a half from that bone. In depth the space varies naturally, and in a short thick neck, with a prominent clavicle, the artery is farther from the surface than in the opposite condition of the parts. But the depth is altered much more by the position of the arm to the body, according as the limb is raised or depressed; for the arm and shoulder may be carried upwards until the clavicle rises above the level of the omo-hyoid muscle, and entirely conceals the artery in its usual position.

also in  
the  
depth,

both na-  
tural  
and arti-  
ficial.

Depar-  
ture  
from the  
ordinary  
state of  
the ves-  
sels.

The situation of the trunk of the subclavian artery may vary much, for it may be one inch and a half above the clavicle, or at any point intermediate between this and its usual level, just above the prominence of that bone. Further, its position to the anterior scalenus may be altered; and instead of the vessel being beneath, it may be in front of, or even between the fibres of that muscle. Commonly there is not any branch connected with the artery in this part of its course; but the posterior scapular branch may take origin from it at different distances from the scalenus, or there may be more than one branch (Quain). In the ordinary disposition of the vessels the subclavian vein is not seen, owing to its situation being lower down, beneath the clavicle; but it not unfrequently rises upwards as high as the artery, or it may even lie with the artery beneath the anterior scalenus in some rare instances. The position of the external jugular vein with regard to the subclavian artery is very uncertain, and the branches connected with its lower part may form a kind of plexus over the arterial trunk.

Part of  
triangu-  
lar  
space  
near the  
head

contains  
cervical  
plexus  
and  
lymph-  
atic  
glands;

also spi-  
nal ac-  
cessory  
nerve.

The *occipital part* of the posterior triangular space is of larger extent than the other. Its boundaries in front and behind are the same as in the clavicular part, and it is separated from the clavicular portion by the omo-hyoid muscle. In it are contained chiefly the ramifications of the cervical plexus; and a chain of lymphatic glands lies along the sterno-mastoid muscle. Beneath the spinal nerves is the middle scalenus, and still farther behind are some muscles of the back before seen. The spinal accessory nerve is directed obliquely across this interval from the sterno-mas-

toid muscle, which it pierces, to the under-surface of the trapezius; and a communication takes place in the triangular space between this cranial nerve and the spinal nerves.

**SUPERFICIAL BRANCHES OF THE CERVICAL PLEXUS.**— Nerves of the cervical plexus  
Behind the sterno-mastoid muscle appear some of the ramifications of the cervical nerves in the plexus of the same name, and from them superficial branches are furnished both upwards and downwards.

A. The **ASCENDING SET** are three in number, viz. small that ascend are occipital, great auricular, and superficial cervical.

1. The *small occipital branch* comes from the second small occipital cervical nerve, and is directed upwards to the head along the posterior border of the sterno-mastoid muscle. At first the nerve is beneath the fascia; but near the occiput it becomes cutaneous, and is distributed between the ear and the great occipital nerve (p. 9.). Occasionally there is a second cutaneous nerve to the head.

2. The *great auricular nerve* is a branch of that part of great auricular. the plexus which is formed by the second and third nerves. Perforating the deep fascia at the posterior border of the sterno-mastoid muscle, the nerve is then directed upwards beneath the platysma to the lobule of the ear, where it ends in the following branches:—

The *facial branches* are sent forwards to the integument over Supplies facial, the parotid, and a few slender filaments pass through the gland to join the facial nerve.

The *auricular branches* ascend to the external ear, and are auricular, chiefly distributed on its cranial aspect; one or more reach the opposite surface by piercing the pinna. On the ear they communicate with the branches furnished from the facial and pneumogastric nerves.

The *mastoid branch* is directed backwards to the integument and mastoid branches. between the ear and the mastoid process, and it joins the posterior auricular branch of the facial nerve (p. 8.).

3. The *superficial cervical nerve* springs from the same Superficial cervical nerve. source as the preceding, and turns forwards round the sterno-mastoid muscle about the middle. Afterwards it pierces the fascia, and ramifies over the anterior triangular space beneath the platysma myoides (see p. 61.). There may be more than one branch to represent this nerve.

B. The **DESCENDING SET** of branches (supra-clavicular) Nerves that de-



ascend  
are are derived from the third and fourth nerves of the plexus, and are directed towards the clavicle over the lower part of the posterior triangular space. Their number is somewhat uncertain, but usually there are about three on the clavicle.

sternal,  
supra-  
clavicular,  
and  
acromial. The most internal branch (sternal) crosses the clavicle near its inner end ; the middle branch lies about the middle of that bone ; and the posterior (acromial) turns over the attachment of the trapezius to the acromion. All are distributed to the integuments of the chest and shoulder.

Lymph-  
atic  
glands  
of neck. The *lymphatic glands* (glandulæ concatenatæ) that lie along the sterno-mastoid muscle, are continuous at the lower part of the neck with the glands in the cavity of the thorax. There is also a superficial chain along the external jugular vein.

Dissec-  
tion *Dissection.*—The dissection of the posterior triangle should be repeated on the left side of the neck, in order that the difference in the vessels may be observed. Afterwards the reflected parts are to be replaced and carefully fastened in their natural position with a few stitches, after preservative fluid has been applied by means of strips of calico.

of back  
made  
now. *Directions.*—It is supposed that the body will now be turned on its fore part for the dissection of the back. During the period allotted for this position the student is to learn the posterior part of the neck. After the completion of the dissection of the back the student should examine the spinal cord, and then return to the examination of the front of the neck.

#### FRONT OF THE NECK.

Ex-  
amine  
right  
side of  
neck. *Directions.*—When the body has been turned again, so as to allow the dissection of the remainder of the right side of the neck, the head and neck may be taken from the trunk, supposing the thorax to be finished, by dividing the spinal column between the second and third dorsal vertebræ. By this step the student obtains the clavicles and the first ribs, and preserves the natural position of the parts at the root of the neck : he should moreover be careful to take the arch of the aorta.

Position  
of part. *Position.*—After the part has been detached, place a small



narrow block beneath the neck, and make this tense by means of hooks, so that the position shall be nearly the same as that for the dissection of the posterior triangular space.

*Dissection.*—An incision along the base of the jaw will readily allow the piece of integument in front of the sterno-mastoideus to be raised towards the middle line. Beneath the skin is the superficial fascia, containing the ramifications of the superficial cervical nerve. The nerve is to be followed forwards from its trunk, and the fat is to be taken away from the anterior part of the platysma muscle.

**PLATYSMA MYOIDES.**—The anterior part of the platysma, viz. from the sterno-mastoid muscle to the lower jaw, covers the anterior triangular space in the same manner as it concealed the posterior. The fibres have the same appearance in this as in the lower half of the muscle, but they are rather stronger. At the base of the jaw they end in the following manner:—the internal fibres are blended with the muscle of the opposite side; the external are inserted for the most part into the oblique line on the side of the jaw, but some are continued upwards to the corner of the mouth, or even to the zygomatic muscle; and the intervening fibres mingle with the depressor anguli and depressor labii inferioris muscles. This part of the muscle is superficial, and conceals the following nerves:—

The *superficial cervical nerve* has been traced from its origin in the cervical plexus to its position superficial to the fascia of the neck (p. 59.); and the nerve may arise from the plexus by two pieces. Beneath the platysma it divides into an ascending and a descending branch.

The *ascending branch* perforates the platysma, and is distributed to the integuments over the anterior triangle, about half way down the neck, as well as to the platysma. Whilst this branch is beneath the platysma it joins with the facial nerve.

The *descending branch* likewise passes through the platysma, and is distributed below the preceding, reaching as low as the sternum.

*Dissection.*—Raise the platysma to the base of the jaw, and dissect out the cervical branches of the facial nerve that are beneath it. Clean also the deep fascia of the neck.

The *infra-maxillary branches of the facial nerve* (rami subcutanei colli) pierce the deep cervical fascia, and pass forwards beneath the platysma, forming arches across the

Dissec-  
tion.Platys-  
ma mus-  
cle in  
front of  
sterno-  
mastoid.Inser-  
tion into  
jaw.Superfi-  
cial cer-  
vical  
nerve.Branch-  
es to  
inte-  
guments  
and pla-  
tysma  
of neck.Dissec-  
tion.Branch-  
es of  
facial  
nerve to  
the neck.

side of the neck, which reach as low as the hyoid bone. Most of the branches end in the platysma, but a few filaments perforate it and supply the integument. Beneath the muscle there is a communication established between these branches of the facial and the offsets of the superficial cervical nerve.

Cervical  
fascia in  
front of  
sterno-  
mastoid

The part of the *deep cervical fascia* in front of the sternomastoideus is stronger than it is behind that muscle, and has the following disposition. Near the sternum the fascia forms a white firm membrane, which is attached to that bone; but higher in the neck it becomes thinner, and is fixed to the base of the jaw and the zygoma, covering the parotid gland. From the angle and ramus of the jaw a piece is prolonged downwards, between the parotid and submaxillary glands, to join the styloid process; this piece is named *stylo-maxillary ligament*. Intermuscular partitions are sent between the muscles, and the layer beneath the sterno-mastoid is connected with the sheath of the cervical vessels. One of these strata, viz. that beneath the sternothyroid muscle, descends in front of the great vessels at the root of the neck to the arch of the aorta and the pericardium.

forms  
stylo-  
maxil-  
lary liga-  
ment  
and  
sheath of  
vessels.

Dissec-  
tion of  
anterior  
triangle.

*Dissection.*—To define the anterior triangular space, take away the deep fascia of the neck, and clean the surface of the hyoid muscles that appear along the middle line, dissecting out at the same time the anterior jugular vein. Next, the parts that occupy the anterior triangle are to be brought into view by taking away the fat and fascia, but without displacing or injuring them.

Seek a  
small  
nerve.

In removing the sheath from the cervical vessels, as these appear from beneath the muscles at the lower part of the neck, the dissector should be careful of the small descending branch of the ninth nerve in front of it. In the sheath between the vessels (carotid artery and jugular vein) will be found the pneumo-gastric nerve, and behind the same the sympathetic nerve. The trunks into which the artery bifurcates are to be followed upwards, especially the more superficial one (external carotid), whose numerous branches are to be traced as far as they lie in the space. Crossing the space, in the direction of a line from the mastoid process to the hyoid bone, are the digastric and stylo-hyoid muscles; and lying below them is the hypo-glossal nerve, which gives

Trace  
arteries.

and  
nerves.

one branch (*descendens noni*) in front of the sheath, and another to the thyro-hyoid muscle. Directed downwards from beneath the same muscles to the sterno-mastoid muscle, is the spinal accessory nerve. On the inner side of the vessels, between the hyoid bone and the thyroid cartilage, the dissector will find the superior laryngeal nerve; and lying with the descending part of the superior thyroid artery, its small external laryngeal branch.

Lastly, clean the submaxillary gland close to the base of the jaw; and on partly dislodging it from the surface of the mylo-hyoid muscle, the student will expose the small branch of nerve to that muscle with the submental artery. The interval between the jaw and the mastoid process is supposed to be cleared out by the removal of the parotid gland in the dissection of the facial nerve.

#### ANTERIOR TRIANGULAR SPACE.

This space contains the carotid vessels and their branches, with many nerves, and corresponds to the hollow on the surface of the neck in front of the sterno-mastoid muscle. Its limits are the following:—behind is the sterno-mastoid muscle, and in front a line, from the chin to the sternum, along the middle of the neck. Above, at the base of the space, would be the lower jaw, and a line prolonged from it to the sterno-mastoideus; and below, at the apex, is the sternum. Over this space are placed the skin and superficial fascia, the platysma in part, the deep fascia, and the ramifications of the facial and superficial cervical nerves. In the area of the triangular space, as it is above defined, are seen the larynx, and many muscles converging towards the hyoid bone as a centre, some being above and some below it. Below it are the depressors of the bone, viz. omo-hyoid, sterno-hyoid, and sterno-thyroid; and above it the elevators of the bone, viz. mylo-hyoid, and digastric and stylo-hyoid. Connected with the back of the hyoid bone and the larynx are some of the constrictor muscles of the gullet.

The carotid blood vessels occupy the hinder and deeper part of the space along the side of the sterno-mastoid muscle, and their course would be marked on the surface by a line from the sterno-clavicular articulation to a point midway between the angle of the jaw and the mastoid process. As

Laryngeal nerves.

Clean gland, seek nerve to mylo-hyoid.

Triangular space in front of neck.

Boundaries.

Carotid artery in space.

Course.

Coverings.

high as the level of the cricoid cartilage, however, the vessels are covered by the depressor muscles of the os hyoides, but beyond that they are concealed only by the common coverings of the space, though, before the parts are displaced, the sternomastoid muscle will overhang or conceal the vessels somewhat higher—in some bodies to a level with the top of the thyroid cartilage, and in others as far as the hyoid bone. For a short distance after its appearance from beneath the muscles at the root of the neck, the common carotid artery remains a single trunk, but opposite the upper border of the thyroid cartilage it divides into two large vessels, external and internal carotid. From the place of division these trunks are continued onwards, beneath the digastric and stylo-hyoid muscles, to the interval between the jaw and the mastoid process. At first the trunks lie side by side, the vessel destined for the internal parts of the head being the more posterior of the two, but above the digastric muscle one becomes superficial to the other. The more superficial artery (external carotid) furnishes many branches to the neck and the outer part of the head, viz. some forwards to the larynx, tongue, and face; others backwards to the occiput and ear; and others upwards to the head. The deeper trunk (internal carotid) ascends to the head without branching, and is distributed to the interior of the skull. But the common carotid does not always branch, as here said, for it sometimes ascends, without division (though very rarely), furnishing offsets to the neck and head. Or the point of branching of the vessel may be removed from the upper border of the thyroid cartilage, either upwards or downwards, so that the trunk of the carotid may remain undivided till it is beyond the os hyoides, or end in branches opposite the cricoid cartilage. The division beyond the usual place is more frequent than the branching short of that spot. In close contact with the outer side of both the common trunk and the internal carotid artery, is the large internal jugular vein, which receives branches in the neck corresponding to some of the branches of the superficial artery; but in some cases the vein covers the artery, and the branches joining it above may form a kind of plexus over the upper part of the common arterial trunk.

Its situation and bifurcation.

Position of two trunks to one another.

Branches.

Changes in the place of division of carotid.

Jugular vein

alters position.

Nerves in con-

In connection, more or less intimate, with the large ves-



sels, are the following nerves:—within the sheath of the vessels, between the carotid artery and jugular vein, is the pneumogastric nerve; and behind the sheath is the sympathetic nerve. Crossing over the vessels, so as to form an arch below the digastric muscle, is the hypo-glossal nerve, which gives downwards a branch (*descendens noni*) most commonly in front of the sheath. Along the outer part of the vessels the spinal accessory nerve extends for a short distance, till it pierces the sterno-mastoid muscle. And on the inner side of the internal carotid artery, opposite the hyoid bone, the superior laryngeal nerve appears, whilst a little lower down, with the descending branches of the thyroid artery, is the external laryngeal branch of that nerve. Appearing also on the inner side of the two carotid arteries, close to the base of the space, is the glosso-pharyngeal nerve, which courses forwards between them.

nection  
with the  
arteries.

Two glandular bodies, the submaxillary and thyroid, have their seat in this triangular space of the neck. Altogether in front of the vessels, and partly concealed by the jaw, is the submaxillary gland; and beneath it on the surface of the mylo-hyoideus is the small nerve to that muscle, with the submental artery. On the side of the thyroid cartilage, between it and the common carotid artery, is the thyroid body, which is covered by the sterno-thyroid muscle: in the female this body is much more strongly marked than in the male.

Glands  
submax-  
illary

and thy-  
roid  
body.

At the base of the space, if the parts were not disturbed, would be the parotid gland, which is wedged into the hollow between the jaw and the mastoid process, and projects somewhat below the level of the jaw. Its connections have been noticed at p. 31.

Parotid  
gland.

*Direction.*—The student has next to proceed with the examination of the individual parts that have been referred to in connection with the triangular spaces.

*Anterior jugular vein.*—This small vein occupies the middle line of the neck, and its size is dependent upon the degree of development of the external jugular. Beginning in some small branches below the chin, the vein descends to the sternum, and then turns outwards, beneath the sterno-mastoid muscle, to open into the subclavian vein, or into the

Anterior  
jugular  
vein



joins  
subcla-  
vian  
vein.

external jugular. In the neck the anterior and external jugular veins communicate. There are two anterior veins, one for each side, though one is usually larger than the other, and at the bottom of the neck they are joined by a transverse branch.

Sterno-  
mastoid  
muscle

has its  
origin at  
sternum,

and in-  
sertion  
at skull.

Guide to  
artery.

Position  
to other  
parts.

The STERNO-CLEIDO-MASTOID MUSCLE forms the superficial prominence of the side of the neck, and divides the lateral surface of the neck into two triangular spaces. The muscle is narrower in the centre than at the ends, and is attached to the trunk by two heads of origin, which are separated by a cellular interval. The inner head is fixed by a tendon to the anterior part of the first piece of the sternum, and the outer head has a wide attachment to the sternal third of the clavicle. From this origin the heads are directed upwards, the internal passing backwards and the external almost vertically, and are blended about the middle of the neck in a roundish muscle. Near the head the muscle ends in a tendon, which is then *inserted* into the outer aspect of the base of the mastoid process, and by a thin aponeurotic part into a rough surface behind that process, as well as into the outer part of the upper curved line of the occipital bone. The borders of the muscle correspond to the triangular spaces of the neck, and the anterior one is the guide to the position of the common carotid artery. On its cutaneous surface the sterno-mastoid is covered by the common integuments and platysma, by the external jugular vein and superficial branches of the cervical plexus (across the middle part), and by the deep fascia. If the muscle be cut through below and raised, it will be seen to lie on the following parts: — the clavicular origin lies over the anterior scalenus and omo-hyoid muscles; and the sternal attachment conceals the depressors of the hyoid bone, and the common carotid artery with its vein and nerves. After the union of the heads, the muscle is placed over the cervical plexus and the middle scalenus, and near the skull, on the digastric and splenius muscles, with the occipital artery, and on a part of the parotid gland. The spinal accessory nerve perforates the muscular fibres about the upper third. The extent of the attachment to the clavicle varies, and in some bodies it may reach even to the trapezius.

Omo-  
hyoid  
muscle

The OMO-HYOID MUSCLE crosses beneath the sterno-mastoid, and consists of two fleshy bellies united by a small

round tendon. The *origin* of the muscle from the scapula, begins at the scapula, and the connections of the posterior part, are studied in the dissection of the back. From the intervening tendon, the and ends at hyoid bone. anterior fleshy part is directed forwards along the border of the sterno-hyoid muscle, and is *inserted* into the lower part of the body of the hyoid bone, close to the great cornu. The anterior belly of the muscle is in contact with the fascia, Connections. after escaping from beneath the sterno-mastoid; and rests on the sterno-thyroid muscle. This muscle crosses the common carotid artery on a level with the cricoid cartilage.

The STERNO-HYOID MUSCLE is a flat thin band nearer the middle line than the preceding. It *arises* from the posterior aspect of the sternum and the cartilage of the first rib, and sometimes also from the clavicle. From this spot the fibres ascend, and are *inserted* into the lower border of the body of the os hyoides, internal to the preceding muscle. One surface is in contact with the fascia, and is often marked by a tendinous intersection near the clavicle. When the muscle is divided and turned aside, the deep surface will be found to rest on the sterno-thyroideus and its continuation (thyro-hyoid), also on the superior thyroid vessels. The muscles of opposite sides are separated by a cellular interval which is largest below. The origin of the muscle varies much. Sterno-hyoid muscle named from its attachments. Parts above and beneath,

The STERNO-THYROID MUSCLE is wider and shorter than the sterno-hyoid, beneath which it lies. Like the other hyoid muscle, it *arises* from the posterior surface of the sternum, from the cartilage of the first rib below the former, and sometimes from the cartilage of the second rib; and is *inserted* into the oblique line on the side of the thyroid cartilage, where it is continuous with the thyro-hyoid muscle. The inner border corresponds to the middle line of the neck and to the thyroid veins, whilst the outer reaches the carotid artery. The superficial surface is concealed by the preceding hyoid muscles; and the opposite surface is in contact with the lower part of the carotid artery, the trachea, and the larynx and thyroid body. A transverse tendinous line crosses the muscle near the sternum. Sterno-thyroid muscle is named from its attachments. Parts above and beneath.

The THYRO-HYOIDEUS is a continuation of the last muscle. Beginning on the side of the thyroid cartilage, the fibres ascend to the inner half of the great cornu of the os hyoides, and to the outer part of the body of the bone. On the Thyro-hyoid a continuation of preceding to os hyoides.

muscle lie the omo-hyoideus and sterno-hyoideus ; and beneath it are the superior laryngeal nerve and vessels. This is sometimes considered one of the special muscles of the larynx.

*Direction.*—The remaining parts included in this SECTION are the scaleni muscles and the subclavian blood vessels, and the cervical nerves and the carotid blood-vessels. The student may examine these in the order here given.

Dissec-  
tion of  
the sub-  
clavian  
artery

*Dissection.*—Supposing the sterno-mastoid to be cut, the fat and fascia are to be taken away from the lower part of the neck, so as to prepare the scaleni muscles, with the subclavian vessels and their branches. By means of a little dissection the anterior scalenus muscle will be seen ascending from the first rib to the neck, having the phrenic nerve and subclavian vein in front of it, the latter being near the rib. The part of the subclavian artery that is on the inner side of the scalenus is then to be cleaned, care being taken not only of its branches, but of the branches of the sympathetic nerve which course from the neck to the chest. This dissection will be facilitated by the removal of a part or the whole of the clavicle. All the branches of the artery are in general easily found, except the superior intercostal, which is to be sought in the thorax in front of the neck of the first rib. On the branch (inferior thyroid) ascending to the thyroid body, or near it, is the middle cervical ganglion of the sympathetic, and the dissector should follow downwards from it the small nerves to the thorax. Only the origin and first part of the course of the vascular branches can now be seen ; their termination is met with in other stages of this dissection, or in the dissection of other parts of the body. In this stage the student should seek the small right lymphatic duct that opens into the subclavian vein near its junction with the jugular. A notice of it will be given with the lymphatics of the thorax.

and  
branch-  
es.

Of lym-  
phatic  
uct.

Of  
brachial  
plexus.

The outer part of the subclavian artery having been already prepared, let the dissector remove more completely the cellular membrane from the nerves of the cervical and brachial plexuses. From the brachial plexus trace the small subclavian branch ; and some branches to the rhomboid and serratus muscles, which pierce the posterior scalenus. If it

is necessary, the anterior scalenus may be cut through after the artery has been studied.

From the cervical plexus, besides muscular branches, the student should seek small twigs to join the descendens noni, and should define the roots of the phrenic nerve. Lastly, let the surface of the middle scalenus muscle be cleaned, as it lies beneath the cervical nerves.

The SCALENI muscles are usually described as three in number, and are named, from their relative position, anterior, middle, and posterior: they extend from the first two ribs to certain of the transverse processes of the cervical vertebræ.

The SCALENUS ANTICUS extends from the first rib to the lower cervical vertebræ, and is somewhat conical in shape. It is attached by its apex to the inner border and the upper surface of the first rib, so as to surround the projection on this aspect of the bone; and by its base it is *inserted* into the anterior roots of the transverse processes of four of the cervical vertebræ, viz. sixth, fifth, fourth, and third. More deeply seated below than above, the muscle is concealed by the clavicle and the subjacent muscle (subclavius), and by the clavicular part of the sterno-mastoid: the phrenic nerve lies along the cutaneous aspect of the muscle, and the subclavian vein crosses over it near the rib. Along the inner border is the internal jugular vein. Beneath the scalenus are the pleura and the subclavian artery, and the nerves of the brachial plexus. The insertion into the vertebræ corresponds to the origin of the rectus capitis anticus major muscle.

The SCALENUS MEDIUS MUSCLE is larger than the anterior, and extends farthest of all on the vertebræ. Inferiorly it is attached to the inner border of the first rib, and to a groove on the upper surface, which extends from the posterior tubercle to the smooth surface for the subclavian artery. The muscle ascends behind the spinal nerves, and is *inserted* into the posterior parts of the tips of the transverse processes of the lower six cervical vertebræ. In contact with the anterior surface are the subclavian artery and the spinal nerves, together with the sterno-mastoid muscle, whilst the posterior surface touches the posterior scalenus and the deep lateral muscles of the back of the neck. The outer border is perforated by the nerves of the rhomboid and serratus muscles.

cervical  
plexus.

How  
many  
scaleri  
muscles.

Scalenus  
anticus.

Origin  
from  
first rib;

inser-  
tion;

connec-  
tions  
with  
muscles,  
vessels,

and  
nerves.

Scalenus  
medius.  
Origin.

Inser-  
tion.

Parts in  
contact  
with it.



Scalenus  
posticus.  
Attach-  
ments.

The SCALENUS POSTICUS is inconsiderable in size, and appears part of the preceding. It is attached below by a slip, about half an inch wide, to the upper border of the second rib, in front of the elevator of that bone; and above, it is inserted with the scalenus medius into two or three of the lower cervical vertebræ.

Meaning  
of sub-  
clavian  
artery.  
Extends  
to upper  
limb,

The SUBCLAVIAN ARTERY is a given part of the large vessel that supplies the upper limb with blood, to which this name has been applied from its position beneath the clavicle. This vessel of the limb is derived from the branching of the innominate artery behind the sterno-clavicular articulation, and the part of it named subclavian extends as far as the lower border of the first rib. To reach the limb the artery crosses the lower part of the neck, taking an arched course over the bag of the pleura and the first rib, and between the scaleni muscles. For the purpose of describing the numerous connections of the subclavian artery the vessel may be divided into three parts: the first extending from the sterno-clavicular articulation to the inner border of the anterior scalenus; the second, beneath the scalenus; and the third, from the outer border of that muscle to the lower edge of the first rib.

and is  
divided  
into  
three  
parts.

First  
part in-  
ternal to  
scalenus  
is deep.

*First part.*—Internal to the anterior scalenus the artery lies deeply in the neck, and ascends slightly from the level of its origin. Between the vessel and the surface will be found the common tegumentary coverings and the deep fascia, the sterno-mastoid, sterno-hyoid, and sterno-thyroid muscles, and a deep process of fascia from the inner border of the scalenus muscle. Crossing the artery near the scalenus are the large internal jugular, and the small vertebral vein; and internal to these veins is the pneumogastric nerve. Some branches of the sympathetic are likewise placed in front of the vessel. This part of the subclavian lies over the longus colli muscle, though at some distance from it, and separated from it by cellular membrane, by the recurrent branch of the pneumogastric nerve, and by the sympathetic nerve. Below the artery, both in this and the next part, is the pleura, which ascends into the arch formed by the vessel.

Parts in  
front,

behind,

below.

Branch-  
es.

Three branches arise from the subclavian in this part of its extent.

Second  
part be-

*Second part.*—Beneath the scalenus the vessel is less



deep than it is when internal to that muscle, and at this spot it rises highest above the clavicle. This second part, like the first, is covered by the integuments, platysma, and deep fascia, then by the clavicular origin of the sterno-mastoideus, and lastly by the anterior scalenus with the phrenic nerve. Behind the vessel is the middle scalenus. And above it, in the interval between the scaleni, are the large trunks of the lower cervical nerves; with the exception of the trunk formed by the union of the last cervical and first dorsal, that lies between the artery and the middle scalenus. The subclavian vein is below the level of the artery, and separated from it by the scalenus muscle. From this part of the subclavian one branch takes its origin.

neath  
scalenus.  
Parts in  
front,

behind,  
above.

Branch-  
es.

*Third part.*—Beyond the scalenus the subclavian artery is contained in the clavicular part of the posterior triangular space (p. 57.), and is nearer the surface than in the rest of its course. This part of the artery is comparatively superficial, whilst in the space before mentioned, for it is covered only by the integuments, the platysma and deep fascia, with some superficial nerves of the cervical plexus and the external jugular vein; but near its termination the vessel gets under cover of the supra-scapular artery and vein, and the clavicle and subclavius muscle. In the third part of its course the artery rests on the surface of the first rib. Above the vessel is the brachial plexus, and below it is the subclavian vein. Usually no branch leaves the last part of the artery.

Third  
part

is super-  
ficial.  
Parts co-  
vering it;

beneath  
it;

above  
and be-  
low.

*Peculiarities.*—There are some peculiarities affecting the origin, the course, and the level in the neck of the subclavian artery.

Peculia-  
rities of  
origin of  
the  
trunk;

With reference to origin. The level at which it springs from the innominate trunk may vary, so that in one case it may be above the sterno-clavicular articulation; in another, below that joint. Or the artery may spring as a separate trunk from the arch of the aorta; and in such a state of the parts, the vessel takes a deeper place than usual to reach the scaleni muscles:—a condition that will be referred to with the arch of the aorta in the thorax. It has been before said (p. 58.) that the artery may be in front of the scalenus or in its fibres; or that it may be placed one inch and a half above the level of the clavicle.

course  
and level

*Branches of the subclavian.*—Usually there are four branches to the subclavian artery. Three of these arise from the first part of the arterial trunk; one (vertebral) ascends to the head, another (internal mammary) descends to the

Branch-  
es of  
subcla-  
vian ar-  
tery

chest, and the remaining one (thyroid axis) is a short thick trunk, which furnishes branches inwards and outwards. These arise commonly near the scalenus muscle, so as to leave an interval at the origin free from offsets. This interval varies in length, being from half an inch to an inch in the greater number of cases; and its extremes range from somewhat less than half an inch to an inch and three quarters. But in some instances the branches are scattered over the whole extent of this part of the artery (Quain). \* The fourth branch (superior intercostal) arises from the second part of the artery, or beneath the anterior scalenus, and gives off the deep cervical branch. If there is a branch present on the third part of the artery, it is commonly the posterior scapular: if more than one, the internal mammary, or some of the offsets of the thyroid axis may be added.

Origin  
of the  
branch-  
es.

Verte-  
bral ar-  
tery in  
the neck.

1. The *vertebral artery* is generally the first and largest branch of the subclavian, and arises from the upper and posterior part of that vessel. Ascending between the contiguous borders of the scalenus and longus colli muscles, this branch enters the aperture in the transverse process of the sixth cervical vertebra, and is continued upwards to the skull, through the chain of foramina in the transverse processes of the other cervical vertebræ. Before the artery enters the transverse process it is partly concealed by the internal jugular vein, and passes beneath the thyroid artery; it is accompanied by branches of the sympathetic nerve, and supplies small muscular branches. Its course and distribution will be given afterwards.

Small  
branch-  
es.

On left  
side.

On the left side the commencement of the vertebral artery is crossed by the thoracic duct.

Differ-  
ence in  
place of  
origin.

The origin of the vertebral may vary in its position along the first part of the trunk of the subclavian; or it may be transferred to the arch of the aorta, especially on the left side; or to the right common carotid artery, when the subclavian of the same side arises from the aorta. The course of the artery is not constant through the hole in the transverse process of the sixth vertebra; it may enter any other as high as the second.

\* The student is referred for fuller information respecting the peculiarities of the vessels, and the practical applications to be deduced from them, to the original and valuable work on the Anatomy of the Arteries of the Human Body, by Richard Quain, F.R.S.

The *vertebral vein* issues with its accompanying artery, to which it is superficial in the neck, and is directed over the subclavian artery to join the subclavian vein; it receives the *deep cervical vein* and the *branch* that accompanies the ascending cervical artery.

Vertebral vein, and branches.

2. The *internal mammary branch* leaves the lower part of the subclavian artery, and coursing downwards beneath the clavicle and subjacent muscle, and the subclavian vein, enters the thorax between the first rib and the bag of the pleura. As the artery is about to enter the chest, it is crossed (superficially) by the phrenic nerve. The distribution of the vessel to the walls of the chest and abdomen will be seen with the dissection of those parts.

Internal mammary artery in the neck.

3. *Thyroid axis*.—This is a short thick trunk, that arises from the front of the artery near the anterior scalenus muscle, and soon divides into three branches:—one to the thyroid body, and two to the scapula that run outwards across the neck. On the left side of the body the thoracic duct lies in front of the thyroid axis.

Thyroid axis

divides into three.

a. The *supra-scapular branch* courses outwards across the lower part of the posterior triangular space of the neck, behind the clavicle and subclavian muscle, to the superior costa of the scapula, and entering the supra-spinal fossa is distributed on the dorsum of that bone. The connections of this artery are seen in the dissection of the back.

Supra-scapular branch.

b. The *transverse cervical branch*, usually larger than the preceding, takes a similar direction, though higher in the neck, and ends beneath the border of the trapezius muscle in the superficial cervical and posterior scapular arteries. (See "DISSECTION OF THE BACK.") In its course outwards this artery crosses the anterior scalenus, the phrenic nerve, and the brachial plexus, and lies in the upper part of the space that contains the third part of the subclavian artery. Some small branches are supplied by it to the posterior triangular space of the neck.

Transverse cervical branch.

Offsets.

Though the transverse cervical artery supplies ordinarily the posterior scapular branch, there are many examples in which, though holding its usual position in the neck, it is too small in size to give origin to so large an offset. In such instances the diminished artery ends in the trapezius muscle, whilst the posterior scapular branch arises separately from the third, or even the second part of the subclavian artery.

Place of origin varies.

c. The *inferior thyroid branch* is the largest offset of the thyroid axis. Directed inwards to the thyroid body, the artery passes be-

Inferior thyroid branch

neath the common carotid artery and the accompanying vein and nerves, and in front of the longus colli muscle and the recurrent nerve. In this course the vessel is tortuous. At the lower part of the thyroid body it divides into branches that enter the under surface, whilst others communicate with the superior thyroid, and with the corresponding artery of the opposite side, forming a very free anastomosis between these vessels. Near the larynx a *laryngeal branch* is distributed to the back of that tube, and other offsets are furnished to the trachea.

gives laryngeal offset,

and ascending cervical branch.

The *ascending cervical artery* is a branch of the thyroid near its commencement; it is directed upwards between the scalenus and rectus capitis anticus major, and ends in branches to those muscles and to the posterior triangle of the neck. Some small spinal branches are conveyed along the spinal nerves to the cord and its membranes.

Accessory branch to the lower thyroid.

*d. Lowest thyroid.*—In connection with the thyroid body a third thyroid branch may be occasionally present, which has been named art. thyroidea ima. This offset usually comes from the trunk of the innominate artery, but it may spring from the right common carotid, or from the arch of the aorta. Whatever its origin, the small vessel ascends in front of the trachea to the thyroid body, and either takes the place of an absent inferior thyroid artery, or assists a smaller vessel than usual in supplying that body.

Veins corresponding to arteries.

The *veins* corresponding to the branches of the thyroid axis have the following destination:—those with the supra-scapular and transverse cervical arteries open in the external jugular vein. But the inferior thyroid vein begins in a plexus connected with the thyroid body, and descends in front of the trachea, beneath the muscles covering it, to end in the innominate vein.

Superior intercostal artery in neck.

4. The *superior intercostal artery* arises from the posterior part of the subclavian, and bends downwards over the neck of the first rib to the thorax. Its distribution to the first two intercostal spaces will be seen in the thorax.

Deep cervical artery.

Arising in common with this branch is the *deep cervical artery* (art. profunda cervicis). Analogous to the dorsal branch of an intercostal artery, it bends backwards between the transverse process of the last cervical vertebra and the first rib, and ends beneath the complexus muscle at the posterior part of the neck (Quain)..

Subclavian vein;

The SUBCLAVIAN VEIN has the same limits as the artery of the same name, viz. between the lower border of the first rib and the sterno-clavicular articulation. It is a continua-



tion upwards of the axillary vein, and ends by joining the internal jugular to form the innominate vein. Its course is nearly straight, and commonly below the level of the artery, from which it is separated by the anterior scalenus muscle. The external jugular joins this vein outside the scalenus, and the vertebral and superior intercostal veins enter it inside that muscle. Into the angle of union of the subclavian and jugular veins the right lymphatic duct opens ; and at the same spot, on the left side, is the entrance of the large lymphatic duct. It should be borne in mind that not unfrequently the vein is as high as the artery in the third part of its course ; and that the vein has been twice seen with the artery beneath the anterior scalenus.

its  
branch-  
es ;

opening  
of  
lymph-  
atic  
ducts.

The ANTERIOR DIVISIONS OF THE CERVICAL NERVES spring from the common trunks in the inter-vertebral foramina, and appear on the side of the neck between the inter-transverse muscles. These spinal nerves are eight in number, and are equally divided between the cervical and the brachial plexus ; the highest four being combined in the former, and the remaining nerves in the latter plexus. At their commencement the nerves intermix by communicating branches, and receive offsets of communication from the sympathetic.

Cervical  
nerves.

Position  
and  
number.

To this general statement, respecting the position of the nerves between the inter-transverse muscles, some modification is necessary for the first two nerves ; and the peculiarities concerning them will be noticed in *Section 18*.

First  
two dif-  
fer from  
rest.

BRACHIAL PLEXUS.—The first dorsal and four lower cervical nerves are blended in this plexus, and a fasciculus is added to them from the lowest nerve entering the cervical plexus. Thus formed the plexus reaches from the lowest part of the neck to the axilla, where it ends in nerves for the upper limb. Only the part of it above the clavicle can now be seen. In the neck the nerves have but little of a plexiform disposition : they lie at first between the scaleni muscles, and have the following arrangement : —

Brachial  
plexus

formed  
by five  
nerves.

The fifth and sixth nerves unite near the vertebræ ; the seventh remains distinct as far as the outer border of the posterior scalenus ; and the last cervical and first dorsal are blended in one trunk beneath the anterior scalenus ; so that they are combined at first into three cords. Near the attach-

Disposi-  
tion of  
nerves in  
the plex-  
us in the  
neck.



ment of the middle scalenus to the rib, the seventh nerve throws itself into the trunk formed by the fifth and sixth, and there then result two cords to the plexus:—the one formed by the fifth, sixth, and seventh cervical nerves, and the other, by the eighth cervical and the first dorsal nerve. These two trunks accompany the subclavian artery, lying to its acromial side, and are continued to the axilla, where they are more intimately blended.

Branches

in the neck are

*Branches.*—The branches of the plexus may be classed into those above the clavicle, and those below that bone. The highest set end mostly in the muscles of the lower part of the neck, and in those of the chest and shoulder; whilst the other set consist of the terminal branches, and are furnished to the upper limb, with which they will be learnt.

To phrenic nerve,

BRANCHES ABOVE THE CLAVICLE.—1. *Branch to the phrenic nerve.* This offset comes from the trunk of the fifth cervical nerve, and joins the phrenic on the anterior scalenus muscle.

Nerve of subclavius,

2. The *branch to the subclavius muscle* is a very slender twig, that arises from the trunk formed by the fifth and sixth nerves, and is directed downwards over the subclavian artery to the under-surface of the muscle; it is often united with the phrenic nerve at the lower part of the neck.

Nerve of rhomboideus,

3. The *branch for the rhomboid muscle* springs from the fifth nerve in the substance of the posterior scalenus, and perforates the fibres of that muscle; it is afterwards directed beneath the levator anguli scapulæ to its destination. Branches are usually given from this nerve to the levator anguli scapulæ.

Nerve of serratus,

4. The *posterior thoracic nerve* (nerve of the serratus, external respiratory nerve of Bell) is contained in the scalenus, like the preceding, and arises from the fifth and sixth nerves, near the intervertebral foramina. Piercing the fibres of the scalenus lower than the preceding branch, the nerve is continued behind the brachial plexus, and enters the serratus magnus muscle on the axillary surface.

Nerves of scaleni and longus colli,

5. *Branches for the scaleni and longus colli muscles.*—These are small twigs that are seen when the anterior scalenus is divided; they arise from the trunks of the nerves as soon as these leave the spinal canal.

Supra-scapular nerve.

6. The *supra-scapular nerve* is larger than either of the others. It arises near the subclavian branch from the same cord of the plexus formed by the fifth and sixth nerves. Its destination is the dorsum of the scapula, on which it will be dissected.

Cervical plexus is

The CERVICAL PLEXUS is formed by the anterior divisions

of the first four cervical nerves. Situate at the upper part of the neck, it lies beneath the sterno-mastoid muscle, and on the middle scalenus and levator anguli scapulæ. Its appearance differs much from that of the brachial plexus, for it resembles a network more than a bundle of large cords. The following is the general arrangement of the nerves in the plexus:—each nerve, except the first, divides into an ascending and a descending branch, and these unite with similar parts of the contiguous nerves, so as to give rise to a series of arches. From these loops or arches the different branches arise.

formed by branching of the nerves.

*Branches.*—The branches of the plexus are both superficial and deep. The superficial set are described with the triangular space of the neck, as consisting of ascending and descending nerves (p. 59.). In this stage of the dissection the ascending branches are seen to spring from the union of the second and third nerves, and the descending ones to come from the loop between the third and fourth nerves. The deep set of branches remain now to be examined.

Its offsets are superficial,

and deep branches.

The DEEP BRANCHES OF THE PLEXUS are both muscular and communicating, and may be arranged into an internal and an external series.

Deep branches are,

A. INTERNAL SERIES.—1. The *phrenic or muscular nerve* of the diaphragm is derived from the third and fourth nerves of the plexus, and is usually joined by a fasciculus from the fifth cervical nerve. Descending obliquely on the surface of the anterior scalenus, from the outer to the inner edge, it enters the chest in front of the internal mammary artery, but behind the subclavian vein, and traverses that cavity to reach the diaphragm. At the lower part of the neck the phrenic nerve is joined by a filament of the sympathetic, and sometimes by an offset of the nerve to the subclavian muscle.

Phrenic nerve,

2. The *branches communicating with the descendens noni* are two in number. One of the branches arises from the second, and the other from the third cervical nerve; they are directed inwards either over or under the internal jugular vein, and communicate with the descending muscular branch (*descendens noni*) of the ninth nerve.

Nerves to join descendens noni,

3. *Muscular branches* are furnished to the recti muscles; these arise from the loop between the first two nerves, and from the trunks of the other nerves close to the intervertebral foramina.

Branches to recti,

4. Some *connecting branches* pass from the loop between the first

Branches to

other nerves. two nerves to the sympathetic, and to the cranial nerves near the base of the skull, these will be afterwards referred to.

Branches to other muscles. **B. EXTERNAL OR POSTERIOR SERIES.**—1. *Muscular branches* are given from the second nerve to the sterno-mastoideus; from the third nerve to the levator anguli scapulæ; and from the third and fourth nerves to the trapezius. Further, some small branches supply the substance of the middle scalenus.

Branches joining spinal accessory. 2. *Connecting branches from the spinal accessory nerve.*—The communications between this cranial and the spinal nerves are numerous. First, in the sterno-mastoid muscle; next, in the posterior triangular space; and, lastly, beneath the trapezius. The union with those branches that are distributed to the trapezius has almost the appearance of a plexus.

Common carotid artery. The COMMON CAROTID ARTERY is the chief vessel for the supply of blood to the neck and head, and is remarkable in not furnishing collateral branches. The origin of the vessel is different on the two sides of the body, being, on the right, at the lower part of the neck, and on the left, in the thorax.

Origin. The artery of the right side commences opposite the sterno-clavicular articulation at the bifurcation of the innominate artery, and ends at the upper border of the thyroid cartilage by dividing into the two trunks before seen, viz.

Course. external and internal carotid arteries. The course of the artery is along the side of the trachea and larynx, gradually diverging from the vessel on the opposite side in consequence

Situation. of the increasing size of the larynx; and its position will be marked by a line from the sterno-clavicular articulation to a point midway between the angle of the jaw and the mastoid process. Contained in a sheath of cervical fascia, with the internal jugular vein to its outside, and the pneumogastric nerve between the two, the carotid artery has the

Parts covering it, following connections with the surrounding parts:—As high as the cricoid cartilage the vessel is deeply placed, and is concealed by the common coverings of the skin platysma and fasciæ, and by the muscles at the lower part of the neck, viz. sterno-mastoid (sternal origin), sterno-hyoid, sterno-thyroid, and omo-hyoid; and beneath the muscles by the middle thyroid vein. But above the cricoid cartilage to its termination the artery lies near the surface, and is covered only by the common investments of the part; superficial to it here is the descendens noni nerve, and crossing the upper part are the

superior thyroid veins. The vessel rests on the longus colli muscle, on the sympathetic nerve and its branches, and on the recurrent nerve and the inferior thyroid artery. To the inner side of the carotid lie the trachea and larynx, with the œsophagus and the thyroid body, the last overhanging the vessel by the side of the larynx. Along the outer side of the carotid sheath is a chain of lymphatic glands.

**INTERNAL JUGULAR VEIN.**—This vein extends upwards to the base of the skull by the side of the carotid blood vessels, but only the part of it that accompanies the common carotid artery is now seen. Placed on the outer side of the artery, the vein ends below by uniting with the subclavian in the innominate vein. Its proximity to the carotid is not equally close in all the extent of this vessel, for at the lower part of the neck the vein inclines outwards, leaving a space between it and the artery, in which the vagus nerve is seen, about midway between the two. In this part of its course the vein receives the superior and middle thyroid branches.

*Peculiarities.*—Some of the following peculiarities of the common carotid may be met with. Its origin on the right side may be above or below the given point; or it may be transferred to the arch of the aorta, or, to the left carotid in the thorax. Mention has been made of the difference in the place of bifurcation above, and of the fact that, occasionally, the common carotid artery is not divided into two. (See page 64.)

Instead of one there may be two trunks issuing from the hyoid muscles, for the common carotid has been found divided in one case after an extent of one inch and a half. As an extremely rare occurrence, its usual terminal branches, the external and internal carotids, may arise as distinct arteries from the arch of the aorta.

Usually the common carotid is without branch, but it may give origin to the superior thyroid, the inferior thyroid, or the vertebral artery.

*Dissection.*—The dissector may next trace out completely the trunk of the external carotid, and follow its branches until they disappear beneath different parts. Afterwards he may separate from one another the digastric and stylo-hyoid muscles, which cross the carotid, and define their origin and insertion.

The **DIGASTRIC MUSCLE** consists of two fleshy bellies, united by an intervening tendon, whence its name. The



has two bellies,

posterior belly, the larger of the two, *arises* from the groove beneath the mastoid process, whilst the anterior belly takes origin from the border of the lower jaw, on the side of the symphysis. From these places of origin the fibres are directed to the intervening tendon:—those of the posterior belly are the longest, and are inclined obliquely forwards, and those of the anterior belly pass downwards, but less obliquely. The tendon of the muscle is surrounded by fibres of the stylo-hyoideus; and it is attached to its fellow and to the os hyoides by means of an aponeurotic expansion, that keeps in position the arch of the muscle, and is inserted below into the body, and a part of the great cornu of the hyoid bone. The arch formed by the digastric is superficial, except at the outer part, where it is beneath the sterno and trachelo-mastoid muscles. The posterior belly crosses the carotid vessels and the accompanying veins and nerves, and is placed across the anterior triangular space of the neck in the position of a line from the mastoid process to the hyoid bone; along its lower border will be found the occipital artery and the hypo-glossal nerve, the former passing backwards, the latter forwards. The anterior belly rests on the mylo-hyoid muscle.

which are joined by a tendon.

Position to other parts.

The muscle bounds a space

that contains parotid and sub-maxillary glands.

Stylo-hyoideus.

Origin.

Insertion. Surrounds digastric tendon.

Ninth nerve in the ante-

The digastric muscle describes an arch across the side of the neck, and forms the lower boundary of a space that reaches upwards to the jaw and the mastoid process, and to the base of the skull in front of the ear. This space is divided into two parts by the stylo-maxillary ligament. In the posterior part are contained the parotid gland and the vessels and nerves in connection with it (p. 31.); in the anterior are the submaxillary gland and the facial vessels, and deeper still the muscles between the chin and the hyoid bone.

The **STYLO-HYOID MUSCLE** is thin and slender, and has the same position as the posterior belly of the digastric. It *arises* from the outer aspect of the styloid process, near the base or about the middle, and is *inserted* into the body of the os hyoides. The muscle has the same connections as the digastric (posterior belly): and its fleshy fibres are usually perforated by the tendon of that muscle. In many bodies the stylo-hyoid muscle is absent.

The **HYPO-GLOSSAL NERVE** (ninth cranial) may now be examined, at least that part of it which is seen in the anterior



triangle of the neck. Appearing at the lower edge of the digastric muscle, the nerve hooks round the occipital artery; it is then directed forwards below the digastric, and disappears in front beneath the mylo-hyoid muscle. As the nerve crosses the neck, it lies over the carotid vessels; and near the cornu of the os hyoides it crosses the lingual artery, so as to become higher than it.

*Branches.*—In this part of its course the nerve gives the descendens noni branch, and a small muscular offset to the thyro-hyoideus.

The *descending branch* (ram. descend. noni) arises from the trunk of the hypo-glossal on the outer side of the carotid artery, and descends on the front, or in the sheath of the vessel, to about the middle of the neck, where it is joined by the communicating branches of the cervical nerves. After the union of the spinal nerves offsets are supplied to the lower hyoid muscles, viz. omo-hyoid (both bellies), sterno-hyoid, and sterno-thyroid. Sometimes another offset is continued to the thorax, where it joins the phrenic and cardiac nerves. The connection between the descendens noni and the spinal nerves is formed by two or more cross filaments, so as to construct an arch with the concavity upwards; and an interchange of filaments between the two nerves has been described.

The EXTERNAL CAROTID ARTERY springs from the bifurcation of the common carotid at the upper border of the thyroid cartilage, and furnishes branches to the face, the neck, and the outer parts of the head.

From the place of origin the vessel ascends to the interval between the jaw and the mastoid process, and ends in the internal maxillary and temporal branches, near the condyle of the jaw. In this course the artery lies at first to the inner side of the internal carotid, but it afterwards becomes superficial to this vessel; and its direction is somewhat arched forwards, though the position would be marked sufficiently by a line from the front of the meatus of the ear to the cricoid cartilage. At first the external carotid is comparatively superficial, and easily reached from the surface, being overlaid only by the common coverings of the anterior triangular space, viz. the skin, the superficial and deep fasciæ with the platysma, and the superficial nerves. But above the situation of a line extended from the mastoid

process to the hyoid bone, the carotid artery is crossed by the digastric and stylo-hyoid muscles with the hypo-glossal nerve; and still higher it enters the substance of the parotid gland, where it lies beneath the facial nerve and the external jugular vein. The external carotid is also crossed by the branches of veins joining the internal jugular trunk. At first the artery is situate over the superior laryngeal nerve, and is unsupported by muscular fibre, though it rests against the pharynx; but above the angle of the jaw it is placed over the styloid process and the glosso-pharyngeal nerve, which separate it from the internal carotid. To the inner side of the vessel at first is the pharynx, and still higher are the ramus of the jaw and the stylo-maxillary ligament. In certain conditions a companion vein from the temporal and internal maxillary (p. 32.) will accompany the arterial trunk.

The *branches* of the external carotid are numerous, and are classed into an anterior, posterior, and ascending set. The anterior set comprise branches to the thyroid body, the tongue, and the face, viz. superior thyroid, lingual, and facial arteries; in the posterior set are the occipital and posterior auricular branches; and the ascending set include the ascending pharyngeal, temporal, and internal maxillary arteries. Besides these, the carotid gives other branches to the sternomastoid muscle and the parotid gland.

The regular origin of the branches, as this will be described below, may be departed from by means of the closer aggregation of the branches on the trunk of the carotid. And further, the usual number may be diminished by two or more taking origin in common; or the number may be increased by some of the secondary offsets being transferred to the parent trunk.

All the branches, except the ascending pharyngeal, lingual, and internal maxillary, may now be examined; but those three will be afterwards described with the regions they occupy.

The *superior thyroid artery* arises near the cornu of the os hyoides, and turns downwards on the inner side of the common carotid artery, passing beneath the omo-hyoid, sternohyoid, and sterno-thyroid muscles, to the thyroid body, to which it is distributed on the anterior aspect. This branch is superficial in the anterior triangle, and furnishes offsets to

beneath  
it,

and on  
inner  
side.

Its  
branch-  
es are  
anterior,

poste-  
rior,  
and  
ascend-  
ing.

Change  
in origin

and in  
number.

Branch-  
es now  
seen are

Superior  
thyroid,

has off-  
sets to

the lowest constrictor as well as to the muscles beneath which it is continued, in addition to the following named branches :—

*a.* The *hyoid branch* is very inconsiderable in size, and runs in-wards below the hyoid bone ; it supplies the parts attached to that bone, and anastomoses with the vessel of the opposite side. the hyoid bone,

*b.* A branch for the *sterno-mastoid muscle* lies in front of the sheath of the common carotid artery, and is distributed chiefly to the muscle from which it takes its name. sterno-mastoid muscle,

*c.* The *laryngeal branch* pierces the membrane between the hyoid bone and thyroid cartilage, with the superior laryngeal nerve, and ends in the interior of the larynx. to larynx.

*d.* A small *crico-thyroid branch* is placed on the membrane between the cricoid and thyroid cartilages, and communicates with the corresponding artery of the opposite side, forming an arch. to crico-thyroid membrane.

The *superior thyroid vein* commences in the larynx and the thyroid body, and crosses the end of the common carotid artery, to open into the internal jugular vein. Accompanying vein.

The *facial artery* arises above the lingual, and is directed upwards over the lower jaw to the face. In the neck the artery passes beneath the digastric and stylo-hyoid muscles, and is afterwards received on the submaxillary gland, on which it makes a remarkable sigmoid turn. Its disposition in the face has been examined (p. 25.). The cervical part of the artery gives branches to the pharynx, and to the parts below the jaw, viz. :— Facial artery.

*a.* The *inferior palatine branch* ascends to the pharynx beneath the jaw, passing between the stylo-glossus and stylo-pharyngeus muscles. In its course it furnishes a branch to the tonsil, and it is distributed to the soft palate. This branch frequently arises from the ascending pharyngeal artery. supplies branches in the neck

*b.* The *tonsillar branch* is smaller than the preceding, and ascends between the internal pterygoid and stylo-glossus muscles. Opposite the tonsil it perforates the constrictor muscle, and ends in branches to that body. to the palate,

*c.* *Glandular branches* are supplied to the submaxillary gland, and are given from the part of the artery in contact with it. sub-maxillary gland

*d.* The *submental branch* arises near the inferior maxilla, and passes forwards on the mylo-hyoideus to the anterior belly of the digastric muscle, where it ends in branches ; some of these turn over the jaw to the chin and lower lip ; and the rest supply the muscles between the jaw and the hyoid bone, one or two perfora- and mylo-hyoid muscle.

ting the mylo-hyoideus and anastomosing with the sublingual artery.

Facial vein.

The *facial vein* (p. 29.) joins the internal jugular vein. In the cervical part of its course it receives branches corresponding to those of the artery, and often throws itself into the temporo-maxillary trunk.

Occipital artery

The *occipital artery* is of considerable size, and is destined for the back of the head. It arises from the carotid opposite the facial branch, and at the lower border of the digastric muscle. From this spot the artery ascends to the inner part of the mastoid process of the temporal bone; next it turns horizontally backwards on the occipital bone, passing above the transverse process of the atlas; and finally becomes cutaneous near the middle line (p. 6.). In the neck this artery passes beneath the digastric muscle and a part of the parotid gland, and crosses over the internal carotid artery, the jugular vein, and the spinal accessory and hypo-glossal nerves.

ends on occiput;

in neck has an offset to

the dura mater.

The only offset from the artery in the front of the neck is a small *posterior meningeal branch* to the dura mater in the posterior fossa of the base of the skull. This ascends along the internal jugular vein, and enters the skull by the foramen lacerum (p. 17.). The branches at the back of the neck will be afterwards seen.

Occipital vein.

The *occipital vein* begins at the back of the head (p. 6.), and has the same course as the artery; it communicates with the lateral sinus through the mastoid foramen, also with the diploic veins, and opens into the internal jugular, sometimes into the external jugular vein.

Posterior auricular artery in neck supplies

The *posterior auricular artery* is smaller than the preceding branch, and takes origin above the digastric muscle. Ascending in the same direction as 'the occipital artery,' viz. to the interval between the ear and the mastoid process, it divides finally into two branches for the ear and occiput (p. 6.).

a branch to the ear.

A small branch, *stylo-mastoid*, enters the foramen of the same name, and supplies the internal ear.

Vein with artery.

The *vein* with the artery receives a stylo-mastoid branch, and terminates in the trunk formed by the temporal and internal maxillary veins.

Temporal artery,

The *temporal artery* is in direction the continuation of the external carotid trunk, and is one of the terminal branches of that artery. Ascending through the parotid gland, in the



interval between the ear and the articulation of the jaw, the vessel divides on the temporal fascia, about two inches above the zygoma, into anterior and posterior branches; and these are distributed to the front and side of the head (p. 6.). The trunk of the artery gives offsets to the surrounding parts: viz.:—

a. *Parotid branches* are furnished to the gland which conceals the artery. *Articular* twigs are supplied to the articulation of the lower jaw, and other *muscular* branches enter the masseter. Some *anterior auricular* branches are also distributed to the pinna and meatus of the external ear. besides terminal branches, gives

b. The *transverse facial branch* quits the temporal artery opposite the condyle of the jaw, and is directed forwards over the masseter muscle (p. 30.); on the side of the face it supplies the muscles and the integuments, and anastomoses with the facial artery. Branch to face.

c. The *middle temporal branch* arises just above the zygoma, and pierces the temporal aponeurosis to enter the substance of the temporal muscle. In the muscle it anastomoses with branches of the internal maxillary artery. Branch to temporal muscle

d. A small branch of the temporal artery is likewise found between the layers of the temporal fascia; this becomes cutaneous near the orbicularis muscle. and of the temple.

The *temporal vein* commences on the side of the head (p. 7.), and is contiguous to its companion artery. Near the zygoma it is joined by the middle temporal vein; next by other branches corresponding to those of the artery; and finally it ends by uniting with the internal maxillary vein. Corresponding vein.

*Directions.*—The lower part of the neck will not be again returned to for some days, so that the dissector may stitch together the flaps of skin, when he has applied the fluid to preserve it.

## SECTION VI.

### PTERYGO-MAXILLARY REGION.

IN this region are included the muscles superficial to and beneath the ramus of the jaw, together with the articulation of the bone. In connection with the muscles (pterygoid) beneath the ramus of the jaw, are the internal maxillary blood vessels and the inferior maxillary trunk of the fifth nerve. Contents of the region.

*Dissection.*—The masseter muscle which is superficial to Dissection.



the jaw, comes first in the order of position. To see it the branches of the facial nerve and the transverse facial artery should be cut through, and turned backwards off the face. A little cleaning will suffice to show the fibres, and to define the origin and insertion of the muscle. Should there be in the mouth any of the material that made tense the fibres of the orbicularis, let it be removed.

Masse-  
ter

has two  
parts.

The MASSETER MUSCLE conceals the ramus of the lower jaw, and is divided into two parts, superficial and deep, by means of an aponeurosis, which projects above into the muscular fibres.

Superfi-  
cial is di-  
rected  
back-  
wards.

Deep  
part for-  
wards.

The superficial part *arises* from the anterior two-thirds of the zygomatic arch, and its fibres are directed downwards and backwards to be *inserted* into the angle, and into the lower half of the ramus of the jaw. The deeper part takes *origin* by fleshy fibres from the remaining third, and from all the posterior aspect of the arch; and its fibres, taking an opposite direction to those of the superficial part, are *inserted* into the outer surface of the coronoid process and ramus of the jaw above the attachment of the other part of the muscle.

Muscle  
nearly  
subcuta-  
neous;

lies on  
the jaw.

The lower part of the masseter is subcutaneous, but the upper is partly concealed by the parotid gland (*socii parotidis*), and is crossed by Stenson's duct, and by the transverse facial vessels and the facial nerve. The anterior border projects over the buccinator muscle, and a quantity of fat resembling that in the orbit is found beneath it. The muscle covers the ramus of the jaw, and the masseteric branch of nerve and artery that enter it by the under-surface.

To see  
surface  
of tem-  
poral  
muscle

*Dissection.*—To lay bare the temporal muscle to its insertion, the following dissection may be made:—The temporal fascia is to be detached from the upper border of the zygomatic arch, and removed from the surface of the muscle. Next, the arch is to be sawn through in front and behind, so as to include its whole length; and to be thrown down with the masseter muscle still attached to it, by separating the fibres of the muscle from the upper part of the ramus of the jaw. In detaching the masseter muscle, the nerve and artery to it, that appear through the sigmoid notch, will be found. The surface and insertion of the temporal muscle may then be cleaned.

Inser-  
tion.

Afterwards, to see the insertion and extent of origin of

the muscle, let the coronoid process be sawn off by a cut passing from the centre of the sigmoid notch nearly to the last molar tooth, in order to include the whole of the insertion of the muscle; and in this proceeding, let the student be careful of the buccal artery and nerve issuing from beneath it. Lastly, the coronoid process should be raised in order that the extent of the lower fibres of the temporal muscle and their contiguity to the external pterygoid, close below them, may be observed.

The temporal muscle has been before seen to occupy the upper part of the temporal fossa (p. 4.); and by the previous dissection it has been laid bare in the lower part of the fossa. The *origin* of the muscle is the following:—It occupies the whole of the temporal fossa, reaching up to the semicircular line on the side of the skull, and downwards to the crest on the outer aspect of the great wing of the sphenoid bone. From this extensive origin the fibres converge to a superficial tendon, which is *inserted* into all the inner surface of the coronoid process, from the apex to near the last molar tooth. Behind the posterior border of the tendon are the masseteric vessels and nerve, and in front of it the buccal vessels and nerve: the last nerve occasionally perforates some of the fibres of the muscle.

*Dissection.*—For the display of the pterygoid muscles, it will be necessary to remove a piece of the ramus of the jaw. But first, the greater part of the temporal muscle is to be detached from the subjacent bone with the handle of the scalpel, and the deep temporal vessels and nerves to be sought in the fibres of the muscle. A piece of the ramus of the jaw is next to be removed, but without injuring the vessels and nerves in contact with its inner surface, by sawing across the bone close to the condyle, and again close above the dental foramen; and to make the dental vessels and nerve secure from injury, the handle of the scalpel may be inserted close beneath the bone and carried downwards to the entrance of the foramen. The masseteric artery and nerve are liable to be cut in sawing the bone; should these be divided, turn them upwards for the present, and afterwards unite the ends. After the loose piece of bone has been removed, and the subjacent parts freed from fat, the pterygoid muscles will appear, — the external being directed

Origin of  
tem-  
poral  
muscle.

Insertion.

To  
dissect  
ptery-  
goid.

outwards to the condyle of the jaw, and the internal, which is parallel in direction to the masseter, being inclined to the angle of the jaw. In removing the cellular membrane, the student must be careful not to take away the thin fascia of the internal lateral ligament, which is beneath the jaw.

Position  
of the  
parts..

Many vessels and nerves will be found in this region, with the following position to other parts. Crossing inwards over the external pterygoid muscle, is the internal maxillary artery, which distributes offsets upwards and downwards; sometimes this artery will be placed beneath the muscle. Escaping from beneath the lower border of the same muscle are the large dental and gustatory nerves, the latter being the more internal of the two; and appearing between the upper border of the muscle and the cranium, are the masseteric and deep temporal nerves. The buccal branch of nerve perforates the fibres of the external pterygoid near its inner attachment. Branches of the above-mentioned artery accompany these nerves. At the anterior part of the space now dissected, coursing along the posterior part of the upper jaw, is the small posterior dental nerve with an artery.

Inter-  
maxil-  
lary  
band.

Between the jaws is the whitish narrow band of the pterygo-maxillary ligament, to which the buccinator and superior constrictor muscles are connected.

External  
ptery-  
goid  
is hori-  
zontal.

The EXTERNAL PTERYGOID MUSCLE extends almost horizontally from the zygomatic fossa to the condyle of the lower jaw. Its *origin* is from the surface of bone corresponding to the zygomatic fossa, viz. from the great wing of the sphenoid

Attach-  
ments.

bone, below the crest on it, from the outer aspect of the external pterygoid plate, and from the tuberosity of the palate, and of the superior maxillary bone. The fibres are directed outwards and somewhat backwards, those attached to the margin of the spheno-maxillary fissure forming at first a separate bundle, and are *inserted* into the hollow in front of the neck of the lower jaw bone, and into the inter-

Inser-  
tion.

Contigu-  
ous  
parts.

articular cartilage of the joint. Externally the muscle is concealed by the temporal muscle and the lower jaw, and the internal maxillary artery lies on it. By the deep surface it is in contact with the inferior maxillary nerve, with a plexus of veins, and with the internal lateral ligament. The parts in contact with the borders of the muscle have been enume-

A second  
head.

rated in the dissection of the region. Sometimes the slip of

the muscle, attached to the margin of the sphe-no-maxillary fissure and the root of the external pterygoid plate, is described as a separate head with an insertion chiefly into the inter-articular cartilage.

The INTERNAL PTERYGOID MUSCLE is nearly parallel to the ramus of the jaw, and its fibres are longer than those of the preceding muscle. *Arising* from the pterygoid fossa, but chiefly from the inner surface of the external pterygoid plate, the fibres descend to be *inserted* into the angle and inner surface of the ramus of the jaw, as high as the inferior dental foramen. On the muscle are placed the dental and gustatory nerves, the dental artery, and the internal lateral ligament. The deep surface is in connection below with the superior constrictor, and at its origin with the tensor palati muscle.

Internal pterygoid is beneath the ramus of the jaw ;

vessels and nerves around.

*Directions.*— Before proceeding farther in the dissection, the student may learn now with advantage the anatomy of the articulation of the lower jaw.

TEMPORO-MAXILLARY ARTICULATION. — In this joint the condyle of the jaw is received into the anterior part of the hollow of the glenoid fossa of the temporal bone. The bones are retained in contact mostly by the strong muscles of the lower jaw ; but the following ligaments are concerned in uniting them.

Joint of lower jaw.

The *external lateral* is a short, ligamentous band, which is attached above to the tubercle at the point of bifurcation of the root of the zygoma, and below to the outer side of the neck of the inferior maxilla.

External lateral and

The *internal lateral ligament* is a long, thin, membranous band, which is not in contact with the joint. Superiorly it is connected by a pointed piece to the spinous process of the sphenoid, and the vaginal process of the temporal bone; and inferiorly is inserted into the orifice of the dental canal in the lower jaw. This ligament lies beneath the ramus of the jaw, between it and the internal pterygoid muscle, and its origin is concealed by the external pterygoid muscle. Between the ligament and the jaw is the internal maxillary artery.

internal lateral ligament.

Besides these ligaments there are some scattered fibres

Capsule.



surrounding the articulation, which serve the purpose of a capsular membrane.

Dissec-  
tion.

*Dissection.*—After the external lateral ligament and the capsule of the joint have been removed, an inter-articular cartilage, with a synovial membrane above and below it, will be exposed.

Fibro-  
carti-  
lage;

its form

and  
attach-  
ments.

Two sy-  
novial  
mem-  
branes.

The *inter-articular fibro-cartilage* is adapted to the surfaces of the bones. It is elongated transversely, is thinner in the centre than at the margins, and an aperture is sometimes present in the middle. The upper surface fits into the glenoid fossa, being concavo-convex from before backwards, and the lower is moulded to the convexity of the condyle of the jaw. Externally it is connected with the external lateral ligament, and in front the external pterygoid muscle is attached to it.

Two *synovial membranes* are present in the articulation—one above, and one below the fibro-cartilage. The lower one is the smaller of the two; and, besides investing the interior of the capsule, it extends from this to the surface of the jaw.

Stylo-  
maxil-  
lary liga-  
ment.

Another structure—the *stylo-maxillary ligament*—is described as a uniting band to this articulation. This is a process of the deep cervical fascia, which extends from the styloid process to the hinder part of the ramus of the jaw. The piece of fascia here referred to, gives attachment to the stylo-glossus muscle, and has been seen to separate the parotid and submaxillary glands.

Dissec-  
tion.

*Dissection.*—The condyle of the jaw is next to be disarticulated, still keeping the external pterygoid muscle uncut, so as to see the fifth nerve beneath; and in cutting through the ligaments the dissector must be careful of the auriculo-temporal nerve close beneath. By drawing forwards the pterygoid muscle, and removing some cellular membrane, the dissector will find the trunk and branches of the inferior maxillary nerve. All the four small muscular branches of the nerve should be traced to the trunk in the foramen ovale of the sphenoid bone; its auriculo-temporal trunk should be followed backwards with care behind the articulation; and the small chorda tympani should be found joining the posterior part of the gustatory nerve near the skull. The middle meningeal artery is to be sought beneath



the external pterygoid; and oftentimes the trunk of the internal maxillary artery will be found beneath that muscle.

The INTERNAL MAXILLARY ARTERY is one of the terminal branches of the external carotid, and takes a winding course beneath the lower jaw and the temporal muscle to the sphenomaxillary fossa, where it ends in branches for the face, the interior of the nose, and the palate. Internal maxillary artery.

At first the artery is directed inwards beneath the jaw, between the bone and the internal lateral ligament of the joint, and crosses the dental nerve. Next, the vessel winds over the external pterygoid muscle, being placed between it and the temporal muscle. And, lastly, the artery enters the sphenomaxillary fossa between the processes of origin of the external pterygoid muscle. The trunk of the artery may be divided into three parts: one beneath the jaw, a second between the muscles, and a third in the sphenomaxillary fossa. The course of the artery is sometimes beneath, instead of over the external pterygoid muscle. In such instances the artery gains the sphenomaxillary fossa by coming upwards between the origin of the muscle covering it. Course and connections. Varies in its position.

The *branches* of this artery are very numerous, and are classed into three sets, corresponding to the divisions made in the trunk of the artery: thus, one set arises beneath the jaw, another beneath the temporal muscle, and another in the sphenomaxillary fossa. Branches are three sets.

Two branches, viz. the inferior dental and middle meningeal, leave the internal maxillary artery, whilst it is in connection with the ramus of the jaw. Those beneath jaw,

1. The *inferior dental branch* descends between the internal lateral ligament and the jaw, and enters the foramen on the inner surface of the ramus, along with the dental nerve, to supply the teeth. inferior dental;

As this artery is about to enter the foramen it furnishes a small twig, *mylo-hyoid branch*, to the muscle of that name; this is conducted by a groove on the inner surface of the bone, in company with a branch from the dental nerve, to the superficial surface of the mylo-hyoid muscle, where it anastomoses with the submental artery. has a branch to mylo-hyoid muscle;

2. The *middle or great meningeal artery* is the largest branch, and arises opposite the preceding one. It ascends beneath the external pterygoid muscle, crossing the internal lateral ligament, and enters the skull through the foramen spinosum of the sphenoid Middle meningeal artery

ends in bone. When in the skull the artery ends in branches which ascend to the vertex of the head, and supply the bone and the dura mater (p. 17.). Before the meningeal artery enters the skull, it furnishes the two following small branches.

The *tympanic* branch enters the tympanum through the Glasse-rian fissure, and is distributed in that cavity, anastomosing with the other arterial branches of the part.

The *small meningeal branch* arises also near the skull, and passes through the foramen ovale with the inferior maxillary nerve; it supplies the dura mater in the middle fossa of the skull.

The branches from the second part of the artery, viz. whilst it is between the muscles, are altogether muscular in their destination, and are named temporal, masseteric, buccal, and pterygoid.

1. The *deep temporal arteries* are two in number (anterior and posterior), and each occupies the part of the temporal fossa indicated by its name. They ascend beneath the temporal muscle, and anastomose with the superficial temporal artery. The anterior also communicates, through the malar bone, with branches of the lachrymal artery. When the parent trunk has the unusual position beneath the pterygoid, the anterior branch is beneath that muscle, instead of over it.

2. The *masseteric artery* is directed outwards with the nerve of the same name behind the tendon of the temporal muscle; and passing through the sigmoid notch, enters the under-surface of the masseter muscle. Its branches anastomose with the other branches to the muscle from the external carotid trunk.

3. The *buccal branch* quits the artery near the upper jaw, and in the unusual position of the artery it may perforate the fibres of the pterygoid; it then descends beneath the coronoid process with its companion nerve, and is distributed to the buccinator muscle and the side of the face, on which it joins the branches of the facial artery.

4. The *pterygoid branches* are uncertain in their position; whether derived from the trunk or some of the branches of the internal maxillary, they enter the pterygoid muscles.

Of the branches that arise from the artery when it is about to enter, or has entered the spheno-maxillary fossa, only one, the superior dental, will be now described. The remainder will be examined with the superior maxillary nerve and Meckel's ganglion (*Section 14.*); they are infra-orbital, superior palatine, pterygo-palatine, spheno-palatine, and vidian.

1. The *superior* or *posterior* dental branch arises near the upper maxillary bone, and descends to the teeth with a tortuous course on the outer surface of that bone, along with a small branch of the superior maxillary nerve. For the most part its offsets enter the foramina in the bone, and supply the upper molar and bicuspid teeth, but some are furnished to the gums. A few branches reach the lining membrane of the antrum.

Superior dental.

The INTERNAL MAXILLARY VEIN receives the veins corresponding to the branches of the artery in the first two parts of its course. Those several veins of this region form a plexus — *pterygoid*, between the two pterygoid muscles, and in part between the temporal and external pterygoid muscles. This plexus communicates with the facial vein by a large branch (anterior internal maxillary), and with the cavernous sinus in the interior of the skull, by means of branches that pass through apertures in the base of the cranium. Escaping from the plexus, the vein accompanies the artery to the parotid gland, and there joins the superficial temporal vein, — the union of the two giving rise to a vessel that may enter either the external or the internal jugular vein (p. 32.).

Internal maxillary vein

begins in plexus (pterygoid),

and ends in external jugular.

The INFERIOR MAXILLARY NERVE is the largest of the three trunks arising from the Gasserian ganglion (p. 19.), and resembles a spinal nerve in possessing fibrils that confer both motory and sensory properties on the parts to which they are distributed. The nerve leaves the skull by the foramen ovale in the sphenoid bone, and divides into two chief parts beneath the external pterygoid muscle: an anterior, small, or muscular part; and a large, posterior, or sensory part.

Inferior maxillary nerve

consists of a motor and sensory part.

A. The SMALLER DIVISION receives nearly all the fibres of the motor root of the nerve, and ends in branches to the muscles of the jaw, viz. temporal, masseteric, and pterygoid, and to one muscle of the cheek, the buccinator. Should the internal maxillary artery obstruct the view of the branches, it may be taken away.

Muscular division

supplies four branches to

1. The *deep temporal branches* are furnished to the temporal muscle. Like the arteries, they are two in number, anterior and posterior. From their origin these nerves course upwards along the outer surface of the skull, passing first beneath the external pterygoid, and, lastly, beneath the temporal muscle.

temporal muscle;

two in number,

The *posterior branch* is the smallest, and is often derived from the masseteric nerve; it is near the back of the temporal fossa.

posterior and

anterior. The *anterior branch* supplies the greater part of the muscle, and usually communicates with the buccal nerve.

Masse- 2. The *masseteric branch* takes at first a backward direction  
ter. , above the external pterygoid muscle, and then a horizontal one, behind the temporal muscle and through the sigmoid notch, to the under surface of the masseter muscle. In the masseter the nerve can be followed to near the anterior border. As this branch passes by the articulation of the jaw it gives one or more twigs to that joint.

Branch- 3. The *pterygoid branches* are supplied to the muscles of that  
es to name. The branch or branches to the external pterygoid enter  
ptery- the under-surface, but the nerve to the internal pterygoid is placed  
goid muscles. on the pharyngeal aspect of this muscle close to the skull: this last, which cannot now be seen, will be learnt in the dissection of the otic ganglion, *Section 14*.

Buccina- 4. The *buccal branch* is longer than the others, and perforates  
tor. the external pterygoid near its inner attachment; afterwards it is directed inwards, beneath the coronoid process and the temporal muscle, to the surface of the buccinator, where it ends in two terminal branches. As the nerve perforates the pterygoid muscle filaments are given to the fleshy substance; and after it has passed through the fibres, it furnishes a branch to the temporal muscle, which frequently joins the anterior deep temporal nerve. Some offsets are likewise distributed to the upper part of the buccinator muscle and to the mucous membrane lining it.

This branch ends in two parts,  
upper and The *upper branch* resulting from the division reaches the upper part of the buccinator muscle, and communicates with the facial nerve around the facial vein.

lower. The *lower branch* is in direction the continuation of the nerve. Its offsets are inclined towards the angle of the mouth, supplying the integument, together with the buccinator muscle and the lining mucous membrane. This branch is united freely with the facial nerve, and forms a kind of plexus.

Sensory trunk of inferior maxillary. Conveys a few motor fibres. B. The *LARGER BRANCH* of the inferior maxillary nerve ends in three trunks, auriculo-temporal, dental, and gustatory nerves. A few of the fibres of the small (motor) root of the fifth are applied to this trunk, and are conveyed by it to certain muscles, viz. tensor tympani, circumflexus palati, and mylo-hyoideus.

Auriculo-temporal division lies beneath jaw, The *AURICULO-TEMPORAL NERVE* separates from the others near the base of the skull, and oftentimes has two roots. Its course to the surface of the head is first backwards beneath the external pterygoid muscle, as far as the inner part of the articulation of the jaw; and lastly upwards with the tem-



poral artery in front of the ear, and beneath the parotid gland. In this course the nerve furnishes branches to the surrounding parts, viz. to the joint, the ear, and the parotid gland, and communicates also with the facial nerve. Its ramifications on the head are described at page 8. Its branches in the part now dissected are the following:—

*a. Branches communicating with the facial nerve.*—Two or more branches connect the auriculo-temporal with the facial nerve, and these usually surround the external carotid artery. to join facial;

*b. Branches for the meatus auditorius and articulation.*—From the point of union of the branches of the facial with the auriculo-temporal nerve, two offsets are directed to the interior of the auditory meatus, between the cartilage and the bone. The branch to the articulation of the jaw is supplied from the trunk of the auriculo-temporal near the same spot, or from the branches of it to the meatus. to the meatus and joint of jaw;

*c. The inferior auricular branch* supplies the parts of the external ear below the meatus auditorius. This branch also furnishes offsets along the internal maxillary artery, which communicate on it with the sympathetic nerve. a branch to the ear, and

*d. Parotid branches.*—These are small filaments that enter the substance of the gland. parotid branches.

The INFERIOR DENTAL is the largest of the three trunks into which the inferior maxillary nerve divides, and is directed to the canal in the lower jaw. At first the nerve lies beneath the external pterygoid muscle, where it is external in position to the gustatory; and is afterwards placed on the internal pterygoid, near the dental foramen, and on the internal lateral ligament. After the nerve enters the bone, it is continued forwards beneath the teeth to the foramen in the side of the jaw, and ends at that spot by dividing into an incisor and a labial branch. Only one other muscular branch (mylo-hyoid) is supplied by the dental nerve. Its branches are:—

*a. The mylo-hyoid branch* arises from the trunk of the nerve as this is about to enter its foramen, and is continued along a groove on the inner aspect of the ramus of the jaw, to the cutaneous surface of the mylo-hyoideus and the anterior belly of the digastric muscle. inferior dental is between pterygoid muscles, and supplies teeth;

*b. The dental branches* arise in the bone and supply the fangs of the molar and bicuspid teeth. If the bone is soft, the canal containing the nerve and artery may be laid open so as to expose these branches. also branch to mylo-hyoideus. Dental branches to grinding



and cutting teeth. *c.* The *incisor branch* continues the trunk of the nerve onwards to the middle line, and furnishes offsets to the canine and incisor teeth, beneath which it lies.

Branch to lower lip. *d.* The *labial branch* (mental?) issues on the face beneath the depressor of the angle of the mouth. At first it communicates with the facial nerve, and gives branches to the muscle covering it, as well as to the orbicularis and the integuments. But the greater part of the nerve is directed upwards, beneath the depressor labii inferioris, and is distributed on the inner and outer surfaces of the lower lip.

Dental artery. The *inferior dental artery*, after entering the lower jaw with the nerve, has the same course and distribution. Thus it supplies dental branches to the molar and bicuspid teeth, has an and ends anteriorly in an incisor and a labial branch.

incisor and. The *incisor branch* is continued to the symphysis of the jaw, beneath the canine and incisor teeth, which it supplies, and anastomoses with the artery of the opposite side.

labial branch. The *labial branch*, after it has left the bone, ramifies in the structures covering the lower jaw, and communicates with the branches of the facial artery.

Gustatory nerve. The GUSTATORY OR LINGUAL NERVE is the remaining part of the inferior maxillary, and is concealed at first, like the courses to the tongue; others, by the external pterygoid muscle. It is then inclined inwards over the internal pterygoid muscle, and under cover of the side of the jaw to the tongue. The remainder of this nerve will be seen in the dissection of the submaxillary region.

no branch here, In this extent of the nerve there is not any branch distributed to the parts around, but a communicating branch (*chorda tympani*) is received by it.

but is joined by chorda tympani. The *chorda tympani* is a branch of the facial nerve which is distributed to the tongue. The origin of this nerve, and its course across the tympanum, to its position beneath the external pterygoid, are described in *Section 14*. After issuing from the tympanum, by an aperture near the Glasserian fissure, this small nerve is inclined forwards to be applied to the gustatory nerve at an acute angle. At the point of junction some fibres communicate with the gustatory, but the greater part of the *chorda tympani* is conducted by that nerve to the lingualis muscle. An offset will be seen in the subsequent *Section* to be furnished from it to the submaxillary ganglion.

## SECTION VII.

## SUBMAXILLARY REGION.

THE term submaxillary region is applied to the part between the jaw and the hyoid bone. In it will be found the small muscles between the os hyoides and the jaw and tongue, the vessels and nerves of the tongue, and the sublingual and submaxillary glands. Parts occupying the region.

*Position.*—In this dissection the position of the neck is the same as that for the examination of the anterior triangle. Position.

*Dissection.*—This part has been directed to be cleaned with the triangular space ; but if any cellular membrane has been left on the submaxillary gland, or on the mylo-hyoid muscle, let it be taken away. Dissection.

The *submaxillary gland* lies below the jaw in the anterior part of the space limited by that bone and the digastric muscle. Its shape is irregular, and the facial artery winds over the surface. The gland rests on the mylo-hyoideus, and sends a process round the posterior or free border of that muscle. In front of it is the anterior belly of the digastric, and behind it is the stylo-maxillary ligament separating it from the parotid. Occupying that position, somewhat beneath the side of the jaw, the gland is very near the surface, being covered only by the integuments and platysma, and by the deep fascia. Situation and connections of submaxillary gland.

In structure, the submaxillary resembles the parotid gland (p. 32.), and its duct — duct of Wharton — extends beneath the mylo-hyoid muscle to the mouth.

*Dissection.*—The mylo-hyoid muscle may be seen by detaching the anterior belly of the digastric from the jaw, and by dislodging, without injury, the submaxillary gland from its position under the jaw. Dissection.

THE MYLO-HYOID MUSCLE is triangular in shape, with the base at the jaw and the apex at the hyoid bone, and unites along the middle line with its fellow of the opposite side. It arises from the ridge (mylo-hyoid) on the inner surface of the jaw as far back as the last molar tooth, and is inserted into the lower part of the middle of the body of the hyoid bone, as well as into a central tendinous band between the jaw and that bone. On the cutaneous surface are the Mylo-hyoideus arises from jaw; inserted into hyoid bone.

Parts  
around  
it.

digastric muscle, the submaxillary gland, the facial artery with its submental branch, and the branch of nerve and artery to the muscle. Its fibres are frequently deficient near the jaw, and allow the next muscle to appear. Only the posterior border is unattached, and round it a piece of the submaxillary gland winds. The parts in contact with the deep surface of the muscle will be perceived after the following dissection has been made.

Dissec-  
tion, to  
detach  
mylo-  
hyoid.

*Dissection.*—To bring into view the muscles beneath the mylo-hyoid, and to trace the vessels and nerves to the substance of the tongue, the student should first cut through the facial vessels on the jaw, and remove them with a superficial part of the submaxillary gland, but should be careful to leave the deep part of the gland that turns beneath the mylo-hyoideus. Next he should cut through the small branch of artery and nerve on the surface of the mylo-hyoideus; and detaching that muscle from the jaw and its fellow, should throw it down to the os hyoides, but without injuring the genio-hyoid muscle beneath it.

To see  
deep  
muscles

Afterwards the soft parts covering the lower jaw are to be divided, and the bone is to be sawn through rather on the right side of its symphysis. The side of the jaw, which will then be loose (for the ramus of the bone has been previously cut), is to be raised to see the parts beneath; but it is neither to be taken away, nor to be detached from the mucous membrane of the mouth. To enable the dissector to raise upwards sufficiently this loose piece of bone, let the apex of the tongue be drawn well out of the mouth over the upper teeth, and fastened in that position with a stitch; then let the scalpel be passed between the cut surfaces of the bone, for the purpose of dividing a strong band of the mucous membrane of the mouth, and let it be carried onwards along the middle line of the tongue to its tip. After these directions have been followed the loose piece of the jaw can be easily turned upwards; and it is to be fastened in that position with a stitch.

and  
nerves.

By means of a hook, the os hyoides may be drawn down, and the muscular fibres made tense. All the cellular membrane is now to be removed, and in doing this the student is to take care of the Whartonian duct, of the hypo-glossal nerve and its branches that lie on the hyo-glossus muscle,

also of the gustatory nerve, nearer the jaw, with its small ganglion close to the submaxillary gland. The student should endeavour to follow the small chorda tympani nerve along the gustatory to the tongue, and to define the offset from it to the submaxillary ganglion. The ranine vessels and the gustatory nerve are to be traced along the under part of the tongue.

*Parts beneath mylo-hyoideus.*—The following is the position of the objects brought into view by the steps of the previous dissection. Extending from the cornu of the hyoid bone to the side of the tongue is the hyo-glossus muscle, whose fibres are crossed superiorly by those of the stylo-glossus. On the hyo-glossus, from below upwards, are placed the hypo-glossal nerve, the Whartonian duct, and the gustatory nerve, the latter crossing the duct; and near the inner border of that muscle the two nerves are united by branches. Beneath the same muscle is the lingual artery with its vein. Above the hyo-glossus is the mucous membrane of the mouth, with the sublingual gland attached to it in front, and some fibres of the superior constrictor muscle covering it behind near the jaw.

Between the chin and the os hyoides, along the middle line, is the genio-hyoid muscle; and larger and deeper than this is a fan-shaped muscle, the genio-hyo-glossus. Along the outer side of the last muscle lie the ranine vessels; and a sub-lingual branch for the gland springs from the lingual artery at the inner border of the hyo-glossus. On the under aspect of the tongue, near the margin, is the gustatory nerve; and in the fibres of the genio-hyo-glossus, the hypo-glossal nerve.

The HYO-GLOSSUS MUSCLE is thin and somewhat of a square shape. The muscle *arises* from the lateral part of the body of the os hyoides (basio-glossus), from all the great cornu of the same bone (cerato-glossus), and separately from the small cornu (chondro-glossus). The two first parts form a thin sheet, and enter into the back part and side of the tongue\*; they will be after seen to mingle with fibres of

\* For further detail respecting the anatomy of this and the other lingual muscles, reference is to be made to the dissection of the tongue, Section 15.



named from attachment ;

in contact with many parts.

Stylo-glossus

comes to side of tongue.

Genio-hyoideus

along middle line of neck.

Genio-hyo-glossus

connected with chin, hyoid bone, and tongue.

Contiguous parts.

Lingual artery

ascends to the tongue

the palato- and stylo-glossus. The parts in contact with one surface of the hyo-glossus have been already enumerated ; and those beneath the muscle are portions of both the genio-hyo-glossus, and the middle constrictor, together with the ligual artery. Along the anterior border is the genio-hyo-glossus muscle, and beneath the posterior pass the lingual artery, the glosso-pharyngeal nerve, and the stylo-hyoid ligament.

The **STYLO-GLOSSUS** is a slender muscle, whose attachments are expressed by its name. Arising from the styloid process near the apex, and from the stylo-maxillary ligament, the muscle is continued forwards to the side of the tongue. Here it gives fibres to the dorsum, and, crossing the preceding, turns to the under surface, and extends to the tip of the tongue. Beneath the jaw this muscle is crossed by the gustatory nerve.

The **GENIO-HYOID MUSCLE** *arises* from the lower of the two tubercles on the inner aspect of the symphysis of the jaw, and is *inserted* into the middle and lower part of the hyoid bone. Covered by the mylo-hyoideus, this muscle rests on the genio-hyo-glossus. The inner border is close to its fellow of the opposite side, and the two are often united.

The **GENIO-HYO-GLOSSUS** is the largest muscle of this region ; it has a triangular form, the apex being at the jaw, and the base at the tongue, and is in contact along the middle line with the corresponding muscle of the other side. It takes *origin* from the upper tubercle behind the symphysis of the jaw. From this spot the fibres radiate, the posterior passing downwards to their insertion, by a membrane, into the body of the hyoid bone, the anterior forwards to the tip of the tongue, and the intermediate to the whole length of the tongue, from root to point. Lying along the middle of the tongue, it is in contact with its fellow, whilst the lower border of the muscle corresponds to the genio-hyoideus, and the upper to the frænum linguæ. On its outer side are the ranine vessels and the hyo-glossus muscle, and the ninth nerve perforates the posterior fibres.

The *lingual artery* is one of the anterior branches of the external carotid, and arises between the superior thyroid and facial branches. At first it is directed inwards above the os hyoides, but is afterwards inclined slightly upwards beneath



the hyo-glossus to the under part of the tongue, and ends at the anterior border of that muscle, in the sublingual and ranine branches. Before reaching the hyo-glossus, the artery is superficial, though it is crossed near that muscle by the ninth nerve, and by the digastric and stylo-hyoid muscles. Beneath the hyo-glossus, the vessel rests on the middle constrictor and genio-hyo-glossus muscles, and is situate below the level of the glosso-pharyngeal nerve. Its *branches* are these :—

beneath  
hyo-  
glossus.  
  
Its  
branches  
are—

A small *hyoid branch* is distributed along the upper border of the os hyoides, where it anastomoses with the one of the opposite side, and with the hyoid branch of the superior thyroid artery.

to hyoid  
bone;

A *branch to the dorsum of the tongue* arises beneath the hyo-glossus muscle, and ascends to supply the substance of that organ. The fibres of the muscle must be divided to see it.

to back  
of  
tongue;

The *sublingual branch* springs from the final division of the artery at the edge of the hyo-glossus, and is then directed outwards to the gland from which it takes its name. Some branches supply the gums and the mylo-hyoid muscle, and one offset continues behind the incisor teeth to join a similar artery from the other side.

to the  
sublin-  
gual  
gland.

The *ranine branch* is the terminal part of the lingual artery, and extends forwards along the outer side of the genio-hyo-glossus to the tip of the tongue, where it ends by anastomosing with the artery of the other side of the body. Muscular offsets are furnished to the substance of the tongue. This artery corresponds to the frænum linguæ, near the tip of the tongue, but lies close to the muscular fibres.

to the  
sub-  
stance of  
tongue.

This lies  
along  
frænum.

The *lingual vein* commences both on the upper and under surfaces of the tongue. It accompanies the artery of the same name, and ends in the internal jugular vein.

Lingual  
vein.

The GUSTATORY OR LINGUAL NERVE has been followed in the examination of the pterygo-maxillary region to its passage between the ramus of the lower jaw and the internal pterygoid muscle. In this dissection the nerve is seen to be inclined forwards to the side of the tongue over the mucous membrane of the mouth and the origin of the superior constrictor muscle, and above the deep part of the submaxillary gland. Lastly, the nerve is directed across the Whartonian duct, and along the side to the apex of the tongue. In this region the gustatory nerve is separated altogether from the

Lingual  
nerve

along  
side of  
tongue

cavity of the mouth by the layer of mucous membrane.

*gives branches* *Branches* are furnished to the surrounding parts, thus:—

*to the ganglion* Two or more branches connect it with the submaxillary ganglion, near the gland of that name.

*to ninth nerve,* Farther forwards branches descend on the hyo-glossus to unite in a kind of plexus with twigs of the hypo-glossal nerve.

*to mucous membrane, to the papillæ.* Other filaments are supplied to the mucous membrane of the mouth, to the gums, and to the sublingual gland.

Lastly the *branches for the tongue* ascend through the muscular substance, and are distributed to the conical and fungiform papillæ.

*Sub-maxillary ganglion ;* *Submaxillary ganglion.*—Closely connected with the gustatory nerve is this little ganglion, which resembles the other ganglia connected with the three trunks of the fifth nerve in the fact of communicating with sensory, motory, and sympathetic nerves. It is a small reddish body, about the size of the lenticular ganglion, and is placed above the deep process of the submaxillary gland. From the upper part offsets proceed to connect it with other nerves, and from the lower part arise the branches that are distributed to the parts around.

*joins gustatory, facial, and sympathetic nerves.* *Connection with nerves—roots.*—Two or three branches, in the form of loops, pass from the ganglion to the gustatory nerve. At the posterior part, the ganglion is further joined by an offset from the chorda tympani (of the facial nerve) which lies in contact with the gustatory. And its sympathetic branch comes from the nerves around the facial artery.

*Branches.* *Branches.*—From the lower part of the ganglion five or six branches descend to the substance of the submaxillary gland; and from the anterior part other large filaments are furnished to the mucous membrane of the mouth and to the Whartonian duct.

*Ninth nerve, between the chin and hyoid bone* The HYPO-GLOSSAL OR NINTH NERVE, after crossing the side of the neck and the anterior triangle (p. 80.), enters between the small muscles of the submaxillary region. Here the nerve lies on the hyo-glossus muscle, being concealed by the mylo-hyoideus; but at the inner border of the hyo-glossus it enters the fibres of the genio-hyo-glossus, and is continued along the middle line of the tongue to the apex. The position of the ninth nerve is in the centre of the tongue, whilst the gustatory lies near the margin: the ninth supplies branches to the muscular structure, and the gustatory ends chiefly in the papillæ.

*is lost in middle of tongue.*

*Branches.*—On the hyo-glossus the ninth nerve furnishes branches to the muscles of the submaxillary region, except the mylo-hyoid, viz. to the hyo-glossus, stylo-glossus, genio-hyoideus, and genio-hyo-glossus. Further, some offsets ascend on the hyo-glossus to communicate with the gustatory nerve. Along the middle of the tongue the nerve sends upwards long filaments with the branches of the ranine artery, that supply the structure of the tongue, and communicate with the gustatory nerve.

The *duct of the submaxillary gland*, or Wharton's duct, issues from the deep part of the glandular mass that turns round the border of the mylo-hyoid muscle. It is about two inches in length, and is directed upwards on the hyo-glossus muscle, and beneath the gustatory nerve, to open on the side of the frænum linguæ, in the centre of an eminence. The duct consist of three coats, an external thin and fibrous, a middle or muscular, and an internal or mucous; and its opening in the mouth will be seen if a bristle be passed along it. This is the only salivary duct that, according to Kölliker, possesses a stratum of the muscular contractile cells in its composition. The deep part of the submaxillary gland extends, in some instances, even to the sublingual gland.

The *sublingual gland* is somewhat of the shape of an almond, and the longest measurement, which is about one inch and a half, is directed backwards. It is situate beneath the anterior part of the tongue, in contact with the inner surface of the lower jaw, close to the symphysis. Separated from the cavity of the mouth by the mucous membrane, the gland is prolonged across the upper border of the genio-hyo-glossus muscle, so as to touch the one of the opposite side.

The sublingual resembles the other salivary glands in its composition (p. 32.). The ducts of the lobules (ductus Riviniani) are from eight to twenty in number, of which some open beneath the tongue along a crescentic shaped fold of the mucous membrane, but others join the Whartonian duct; and one or more form a larger tube, that either joins that duct or opens near it.

## SECTION VIII.

## SUPERIOR MAXILLARY NERVE AND VESSELS.

Superior  
maxilla-  
ry nerve  
next.

THE remaining trunk of the fifth nerve, viz. superior maxillary, may be learnt conveniently after the dissection of the pterygo-maxillary and submaxillary regions.

Dissec-  
tion.

*Dissection.*—The superior maxillary division of the fifth nerve, in its course to the face, occupies successively the skull, the sphe-no-maxillary fossa, and the infra-orbital canal; and to lay bare the whole extent of the nerve, it will be necessary to open the skull, the fossa, and the orbit. The skull and orbit are supposed to be opened; but if the latter is not, see the dissection necessary for that step (p. 42.).

in sphe-  
no max-  
illary  
fossa.

To trace the nerve in the sphe-no-maxillary fossa, the student may make the following dissection:—The middle fossa of the base of the skull is to be cut through from the inside with a chisel, from the foramen lacerum orbitale in front to the foramen spinosum behind, and the cut is to be made external to the foramen rotundum and foramen ovale. The side of the skull is then to be sawn through vertically in front of the petrous-part of the temporal bone, so that the incision shall end at the posterior extremity of the cut made in the base. Afterwards, with a bone forceps or a saw the outer wall of the orbit is to be divided into the sphe-no-maxillary fissure. The piece of bone forming part of both the skull and orbit is now loose, and is to be removed with the temporal muscle. The nerve can be partly seen as it crosses the sphe-no-maxillary fossa; but to bring it more completely into view, some of the sphenoid bone bounding the fossa must be taken away, so as to leave only an osseous ring round the nerve at its exit from the skull. In the fat of the fossa the student is to seek the following offsets,—the orbital branch, branches to Meckel's ganglion, and dental branches to the upper jaw.

in floor  
of orbit.

To follow onwards the nerve in the floor of the orbit, the contents of the cavity must be away, and the bony canal in which it lies must be opened even to the face. Near the front of the orbit the anterior dental branch is to be traced downwards for some distance in the bone. The infra-orbital vessels are to be prepared with the nerve.



The SUPERIOR MAXILLARY NERVE commences in the Gasserian ganglion (p. 19.), and leaves the cranium by the foramen rotundum. The course of the nerve is then almost straight to the face, along the orbital aspect of the superior maxilla. Outside the cranium the nerve is first placed across the sphenomaxillary fossa, and it afterwards enters the infra-orbital canal. Issuing from the canal by the infra-orbital foramen, the nerve is concealed by the elevator of the upper lip, and ends in branches to the eyelid, nose, and upper lip. It furnishes the following branches:—

1. The *orbital branch* arises in the sphenomaxillary fossa, and enters the orbit through the fissure of the same name; it divides into a malar and a temporal branch (see p. 52.).

2. The *sphenopalatine branches* descend from the nerve in the fossa, and supply the nose and palate: these are connected with Meckel's ganglion, and will be dissected with it.

3. Two *posterior dental branches* leave the trunk of the nerve near the upper jaw. One is distributed to the gums and the buccinator muscle. The other enters a canal in the upper maxilla, and supplies branches to the molar teeth and the lining membrane of the antrum; it joins the anterior dental branch soon after entering the bone, and again near the teeth.

4. The *anterior dental branch* quits the trunk of the nerve in the floor of the orbit, and descends to the anterior teeth in a special canal in front of the antrum. It is distributed by two branches. One (the inner) gives filaments to the incisor and canine teeth, and furnishes, moreover, one or two filaments to the lower meatus of the nose; the other (outer) ends by supplying the bicuspid teeth.

5. *Infra-orbital or facial branches*.—These are larger than the other offsets of the nerve, and form its terminal ramifications. Some incline inwards to the side of the nose, and the rest descend to the upper lip. These branches are crossed near the orbit by branches of the facial nerve, with which they communicate, the union forming the *infra-orbital plexus* (p. 41.).

a. The *branches to the side of the nose* supply the muscular and tegumentary structures.

b. The *branches to the upper lip* are three or four in number, and are distributed chiefly to the surfaces of the lip, though they supply as well the labial glands and the muscles.

6. Before the nerve ends in the facial branches, it supplies a small *papebral branch* to the lower eyelid; this is directed upwards to the lid in a groove in the margin of the orbit.

The *infra-orbital artery* is one of the terminal branches

Upper  
maxilla-  
ry nerve

passes to  
face,

through  
infra-  
orbital  
canal,

where  
it ends.

Its  
branches  
are to  
orbit,

to the  
nose and  
palate,

to the  
teeth,  
and buc-  
cinator,

to ante-  
rior  
teeth.

Infra-  
orbital  
branches

join  
facial  
nerve,  
and sup-  
ply the  
nose

and up-  
per lip.

Branch  
of eyelid.

Infra-



orbital artery of the internal maxillary artery in the spheno-maxillary fossa, and accompanies the superior maxillary nerve. Taking the course of the nerve through the infra-orbital canal, the vessel appears in the face beneath the elevator muscle of the upper lip, and ends in branches, which are distributed, like those of the nerve, to the part of the face between the eye and the mouth. In the face, its branches anastomose with the facial and buccal arteries.

ends in face;

has a branch to orbit,

and one to anterior teeth.

In the canal in the upper maxilla this artery furnishes branches to the orbit.

Another branch, *anterior dental*, runs with the nerve of the same name, and supplies the incisor and canine teeth. This gives branches to the antrum of the maxilla, and near the teeth it anastomoses with the posterior dental artery.

Infra-orbital vein.

The *vein*, accompanying the artery, communicates in front with the facial vein; and behind, with a plexus of veins corresponding to the branches of the internal maxillary artery in the spheno-maxillary fossa (p. 149).

## SECTION IX.

### DEEP VESSELS AND NERVES OF THE NECK.

Parts in this section.

In this section are included the deepest styloid muscle, the internal carotid and ascending pharyngeal arteries, and the eighth, ninth, and sympathetic nerves.

Position.

*Position.*—The position of the part is to remain still the same, viz. the neck is to be fixed over a small block.

Dissection of the stylo-pharyngeus.

*Dissection.*—To see the remaining styloid muscle; the posterior belly of the digastric, and the stylo-hyoid muscle should be detached from their origin, and thrown down. At the same time, a filament of the facial nerve may be sometimes seen to perforate the digastric muscle, and join the glosso-pharyngeal nerve beneath. The trunk of the external carotid artery is to be removed by cutting it through where the hypo-glossal nerve crosses it, and by cutting those branches that have been already examined, as well as, if it is necessary, the veins accompanying the arteries. In cleaning the surface of the stylo-pharyngeus muscle, the glosso-pharyngeal nerve and its branches may be prepared. The side of the jaw is still to remain turned upwards, as in the dissection of the submaxillary region.

The **STYLO-PHARYNGEUS MUSCLE** resembles the other styloid muscles in its elongated form. The fibres *arise* from the root of the styloid process on the inner surface, and descend, between the superior and middle constrictors, to be *inserted* partly into the pharynx, and partly into the upper border of the thyroid cartilage. The muscle lies below the stylo-glossus, and between the carotid arteries; and the glosso-pharyngeal nerve turns over the lower part of its fleshy belly.

Stylo-pharyngeus.  
Origin.  
Insertion.  
Is between carotid arteries.

The *stylo-hyoid ligament* is a fibrous band, that extends from the tip of the styloid process to the small cornu of the os hyoides. Its position is between the stylo-glossus and stylo-pharyngeus muscles, and over the internal carotid artery, whilst the lower end is beneath the hyo-glossus muscle. To the posterior border the middle constrictor muscle is attached. It is frequently cartilaginous or osseous in part of, or in all its extent.

Stylo-hyoid ligament.  
lies by side of preceding.

The **INTERNAL CAROTID ARTERY** supplies parts within the head, viz. the brain and the orbit, and takes a circuitous course through, and along the base of the skull, before it terminates in the brain.

Internal carotid artery.

*Dissection.* — The part of the arterial trunk in the base of the skull, and its offset to the orbit, have been already examined, whilst the part in the neck, and in the temporal bone remains to be dissected. Its branches to the brain are described with that part.

Some parts already seen.

For the display of the cervical part of the artery there is now but little dissection required, since by detaching the styloid process at its root, and throwing it with its attached muscles to the middle line, the internal carotid artery and jugular vein may be followed upwards to the skull. Only a dense fascia now conceals them, which is to be taken away carefully, so that the branches of the eighth and ninth nerves, that are in contact with the vessels near the base of the skull, may not be injured. In the fascia, and superficial to the artery, are the pharyngeal branch of the vagus (near the skull), and the glosso-pharyngeal nerve and its branches; whilst the superior laryngeal branch of the vagus is beneath the artery. Between the vein and artery, near the skull, are the vagus, hypo-glossal, and sympathetic nerves; and crossing

Dissection of carotid in the neck;

backwards, over or under the vein, the spinal accessory nerve. External to the position of the vessels will be found a loop of the first and second cervical nerves, over the transverse process of the atlas, which communicates with the large ganglion of the sympathetic beneath the artery, and with the eighth and ninth nerves. Ascending to the cranium, on the inner side of the carotid, is the ascending pharyngeal artery.

in the  
temporal  
bone.

To open the carotid canal in the temporal bone, and to follow the contained artery into the cranium, make a cut down the side of the skull in the following manner:—the saw being placed behind the mastoid process, cut forwards to the foramen spinosum in the wing of the sphenoid bone (to which spot the side of the skull has been already taken away), and let the instrument be directed through the stylo-mastoid foramen and the root of the styloid process, but rather external to the jugular foramen and the carotid canal. When the piece of detached bone has been taken away, the carotid canal may be opened with the bone forceps. In dissecting the artery in the canal, large reddish branches of the superior cervical ganglion of the sympathetic will be found on it; and with care two small filaments may be recognised, one from Jacobson's nerve, joining the sympathetic at the posterior part of the canal; the other from the vidian nerve, at the front of the canal.

Piece of  
tympanum ob-  
tained.

On the piece of bone that is cut off, the dissector may prepare very readily the tympanum with its membrane, chain of bones, and chorda tympani nerve.

Internal  
carotid  
enters  
the skull.

The carotid artery springs from the bifurcation of the common carotid trunk, and extends from the upper border of the thyroid cartilage to the base of the skull, then through the petrous portion of the temporal bone, and lastly along the base of the skull to the anterior clinoid process, where it ends in branches for the brain. This winding course of the artery may be divided into three parts:—one part in the neck, another in the temporal bone, and a third inside the skull.

Its  
course is  
first

through  
the neck,

*Cervical part.*—In the neck the artery ascends almost vertically from its origin to the carotid canal, and is in contact with the pharynx on its inner side. Its depth from the surface varies as in the external carotid; and the line of the digastric muscle may be taken as the index of this difference.

Thus, below that muscle, the internal carotid is superficial in the anterior triangular space, being covered only by the common teguments, fascia, and platysma, and is on the same level as the external carotid, though outside it. But, above that muscle, the vessel is placed deeply beneath the external carotid artery and the parotid gland, and is crossed by the styloid process and the stylo-pharyngeus muscle, by the glosso-pharyngeal nerve and its branches, and by the pharyngeal branch of the vagus nerve. Whilst in the neck the internal carotid lies on the rectus capitis anticus major muscle, which separates it from the vertebræ, also on the superior laryngeal and sympathetic nerves. Accompanying the artery is the internal jugular vein, which is placed on the outer side, and between the two vessels is the pneumo-gastric nerve. This part of the artery remains much the same in size to the end, and usually does not furnish any branch.

where it is superficial below

but deep above;

resting on longus colli,

with internal jugular vein and vagus.

*Part in the temporal bone.*—In the carotid canal the tortuous course of the vessel commences. Following the winding of its canal, the artery first ascends in front of the cochlea and tympanum; next it is directed forwards almost horizontally; and lastly turns upwards into the skull opposite the foramen lacerum medium (basis cranii.) The ascending branches of the sympathetic nerve surround the carotid artery in the temporal bone.

Second part in temporal bone.

Surrounded by sympathetic.

The *cranial part* of the artery is described with the base of the skull (see p. 21.).

Third part.

*Peculiarities in the carotid.*—The length of the internal carotid vessel varies in a given number of bodies, both from difference in the length of the neck, and in the point of division of the common carotid trunk. The course of the vessel may be very tortuous, instead of being straight. It has been already said (p. 79.), that the internal carotid may arise sometimes from the arch of the aorta. Further, this vessel may be absent from the neck: in such cases the common carotid may take its place, and give the usual offsets of the external carotid. In one case (Quain) where the artery was deficient in the neck, two branches of the internal maxillary entered the skull, and formed by their union a substitute for it in the cranium.

Peculiarities in length,

direction, and origin.

Absence.

The INTERNAL JUGULAR VEIN is continuous with the lateral sinus of the skull, and extends from the foramen lacerum jugulare to the sterno-clavicular articulation. At the lower part of the neck it has been seen to join the sub-

Internal jugular vein

joins inferiorly subclavian.



Is on  
outside  
of caro-  
tids,

and is  
joined by  
branches  
below  
os hyoi-  
des.

Ascend-  
ing pha-  
ryngeal  
artery

ends  
near  
skull, in

a branch  
to me-  
ninges,

and an-  
other to  
pharynx  
and  
palate.

clavian, to form the innominate vein (p. 79.). As far as the thyroid cartilage this vein accompanies the internal carotid, but below that point the common carotid artery; and it is placed on the outer side of each.\* Its contiguity to the artery is not equally close in all its extent, for near the skull there is a small interval between them, containing the eighth and ninth nerves, and at the lower part of the neck there is a still larger intervening space, in which the pneumogastric nerve is found. The size of the vein remains much the same till near the os hyoides, where it is suddenly increased by the addition of those branches of the head and neck, corresponding to the branches of the external carotid artery, that do not join the external jugular vein. The following branches open into the internal jugular, viz. the facial, lingual, thyroid (superior), occipital, and pharyngeal; and at the lower part of the neck it receives the middle thyroid vein.

The *ascending pharyngeal artery* is a long slender branch of the external carotid, which arises near the commencement of that vessel. Directed upwards on the spinal column, between the internal carotid and the pharynx, the artery becomes tortuous near the skull, and divides into branches for the pharynx and the cranium. In the neck the artery gives some small branches to the surrounding parts, viz. the muscles on the vertebræ, the nerves, and the lymphatic glands; and other branches anastomose with the ascending cervical artery.

The *meningeal branch* enters the cranium through the foramen lacerum medium (basis cranii), and is distributed to the meninges of the middle fossa of the skull.

The *pharyngeal branch*, which is larger than the preceding, turns inwards to the pharynx, and dividing into several twigs, supplies the muscular structure of the pharynx, the soft palate, and the Eustachian tube. The size of the *palatine branch* depends upon that of the inferior palatine branch of the facial artery: it courses above the upper constrictor, and ends in branches for the front and back of the soft palate, that lie beneath the mucous membrane.

\* Sometimes the term *internal cephalic* is applied to the vein between the skull and the hyoid bone, whilst that of internal jugular is given to the part below that bone, and the junction of the large branches at that spot.



The *vein* corresponding to the pharyngeal artery receives Its vein. branches from the cranium and the pharynx, and ends in the internal jugular vein.

*Dissection of the eighth nerve.*—By the time the student Directions concerning eighth nerve. has arrived at this stage of the dissection, it will not be possible for him to trace the very minute filaments of the eighth nerve in the foramen lacerum of the skull. The student is therefore recommended to omit, for the present, all the paragraphs marked with an asterisk. Afterwards, if a fresh piece of the skull can be obtained, in which the nerves have been hardened by spirit, and the bone softened by acid, he may return to the examination of the parts that are now passed over.

\* *In the foramen lacerum.*—Supposing the dissection of Dissection to open foramen lacerum. the internal carotid to be made as it is described at page 108., let the student cut across with care the jugular vein near the skull, and the internal carotid, if it is necessary. Let him then remove, bit by bit, with the bone forceps, or with a scalpel if the part has been softened, the ring of bone that bounds externally the jugular foramen, proceeding as far forwards as the crest of bone between the foramen and the aperture of the carotid canal. Between the ring of bone and the coat of the jugular vein, is the small auricular branch of the pneumo-gastric nerve, which is directed backwards to a foramen near the styloid process.

\* First trace the pneumo-gastric and spinal accessory Follow pneumo-gastric and spinal accessory and their branches; nerves through the canal, by opening the fibrous sheath that surrounds them. On the pneumo-gastric is a small ganglion, from which filaments are to be sought passing to the smaller portion of the spinal accessory nerve, and to the ascending branch of the upper cervical ganglion of the sympathetic; the auricular branch, before referred to, also takes origin from this ganglion. Two parts, large and small, of the spinal accessory nerve should be defined: the former is to be shown joining the ganglion of the vagus, and then applying itself to the trunk of that nerve. A communication also exists between the two parts of the spinal accessory.

\* Next follow the glosso-pharyngeal nerve through the afterwards, glosso-pharyngeal foramen, and take away any bone that overhangs it. This nerve presents two ganglia, as it passes from the skull: one (jugular), that is scarcely to be perceived, near the upper

and its  
branch-  
es.

part of the tube of membrane that contains it; the other, much larger (petrous), is placed at the lower border of the petrous portion of the temporal bone. From the lower one, seek a filament of communication with the sympathetic in the neck; also Jacobson's nerve, that enters an aperture in, or on one side of the crest of bone between the jugular foramen and the carotid canal. Sometimes there will exist a filament from the lower ganglion to join the auricular branch of the pneumo-gastric, and another to end in the upper ganglion of the pneumo-gastric nerve.

Dissec-  
tion of  
the  
nerves  
in the  
neck.

*Below the foramen* of exit from the skull, the eighth nerve has been sufficiently denuded, by the dissection of the internal carotid, to examine its branches in the neck, with the exception of the inferior laryngeal nerve. But the connections between the eighth, ninth, sympathetic, and first two spinal nerves should be traced out near the skull. Taking the pneumo-gastric nerve, it will be found to swell into a large oval body (lower ganglion), which is closely united with the ninth, and is connected by branches with the other nerves. The ninth nerve communicates also with the sympathetic and the spinal nerves. Lastly the student should trace the recurrent branch of the vagus from the lower part of the neck to the larynx.

Eighth  
nerve

The EIGHTH CRANIAL NERVE consists of three distinct trunks, viz. glosso-pharyngeal, pneumo-gastric, and spinal accessory, which leave the cranium by the foramen lacerum jugulare (p. 21.). Outside the skull these nerves take different directions according to their destination; thus the glosso-pharyngeal is inclined inwards to the tongue and pharynx; the spinal accessory passes backwards to the sterno-mastoid and trapezius muscles; and the pneumo-gastric nerve descends to the thorax and the abdomen.

consists  
of the  
three  
follow-  
ing-  
trunks:

Glosso-  
pharyn-  
geal  
nerve;

has two  
ganglia  
in fora-  
men  
lacerum

The GLOSSO-PHARYNGEAL NERVE is the smallest of the three trunks, and in the jugular foramen is placed somewhat in front of the other two; it lies in a groove in the lower border of the petrous part of the temporal bone. In the aperture of exit, the nerve is marked by two ganglionic swellings, the upper one being the jugular, and the lower one the petrous ganglion.

Its upper

*Ganglia.*—The *jugular ganglion* (gang. superius) is of

very small size, and is situate at the upper part of the osseous groove that contains the nerve. It occupies the outer part of the glosso-pharyngeal trunk, and includes only some fibres of the nerve. The *petrosal ganglion* (gang. inferius) is much larger than the preceding, and encloses all the fibrils of the nerve. This ganglion is placed in a hollow in the lower border of the temporal bone, and from it arise the branches that unite the glosso-pharyngeal with the other nerves. and lower ganglion.

After the nerve has quitted the foramen, it comes forwards between the jugular vein and the carotid artery, and crossing inwards over the artery, reaches the lower border of the stylo-pharyngeus muscle. At this spot, the nerve becomes almost transverse in direction in its course to the pharynx; it passes over the stylo-pharyngeus, and forms an arch, across the side of the neck (p. 65.), above the superior laryngeal nerve. Finally the nerve enters beneath the hyo-glossus muscle, and ends in branches to the pharynx, the tongue, and the tonsil. In the neck, courses to the tongue and pharynx.

The *branches* of the glosso-pharyngeal may be classed into those connecting it with other nerves at the base of the skull, and those that are distributed in the neck. Branches to join

*Connecting Branches.*—These arise chiefly from the petrosal ganglion, and in this set is the tympanic nerve. with others, viz.

1. \* A *filament* ascends from the *sympathetic nerve* in the neck to join the petrosal ganglion; and sometimes there is a filament given from this ganglion to the auricular branch of the vagus, as well as to the upper ganglion of that nerve. sympathetic and vagus,

2. \* The *tympanic branch* (nerve of Jacobson) enters the aperture in the ridge of bone between the jugular and the carotid foramen, and ascends by a special canal to the inner wall of the tympanum, where it ends in branches. Its distribution is given with the anatomy of the tympanum of the ear. facial and sympathetic,

3. *Connecting branch of the facial nerve.*—This pierces the digastric muscle, and joins the trunk of the glosso-pharyngeal, below the petrosal ganglion: it is not always present. and with facial;

*Branches for Distribution.*—In the neck the branches are furnished chiefly to the tongue and the pharynx, but they are also united with other nerves. distributed to

1. *Carotid branches* surround the artery of that name, and communicate on it with the pharyngeal branch of the vagus, and with the sympathetic nerve. carotid artery.

stylo-pharyngeus,

2. Some *muscular branches* enter the stylo-pharyngeus, whilst the nerve is in contact with it.

pharynx and pharyngeal plexus,

3. *Branches to the pharynx* form the pharyngeal plexus by uniting with nerves from the sympathetic and vagus. This plexus is opposite the middle constrictor, and branches are furnished by it to the muscles, and to the pharyngeal mucous membrane between the tongue and the hyoid bone.

the tonsil,

4. The *tonsillitic branches* supply the tonsil and the arches of the soft palate. On the former they form a kind of plexus—*circulus tonsillaris*.

and the tongue.

5. *Lingual branches*.—The terminal branches of the nerve supply the root, and the posterior part of the tongue, as well as the lateral surface. The distribution of these is described with the tongue (*Section 15*).

Vagus nerve

The PNEUMO-GASTRIC NERVE (vagus nerve) is the largest of the three trunks of the eighth cranial nerve, and occupies the same sheath of dura mater as the spinal accessory. In the foramen it has a distinct ganglion (gang. of the root), to which the small part of the spinal accessory nerve is connected.

in foramen lacerum,

and in the neck,

When the nerve has escaped from the foramen, it receives the small part of the spinal accessory, and swells into a large ganglion (gang. of the trunk). Here the nerve lies between the carotid artery and the jugular vein, and communicates with the several nerves at this part. To reach the thorax, the vagus descends, almost vertically, between the internal jugular vein and the internal and common carotid arteries, and enters that cavity, on the right side, by crossing over the subclavian artery.

courses to the thorax.

One ganglion in foramen,

*Ganglia*.—The *ganglion of the root* (gang. superius) is of a greyish colour, and in texture is like the ganglion on the posterior root of the spinal nerves. The small branches of the vagus in the foramen lacerum come from this ganglion. The *ganglion of the trunk* (gang. inferius) is cylindrical in form, is reddish in colour, and is nearly an inch in length. It communicates with the hypo-glossal, spinal, and sympathetic nerves. All the fibres of the trunk of the nerve are not surrounded by the ganglionic substance, for those derived from the spinal accessory nerve pass by the ganglion without being inclosed in it.

another below.

Branches

The same arrangement may be made of the *branches* of the pneumo-gastric in the neck, as was adopted for the



branches of the glosso-pharyngeal, viz. into those uniting it with other nerves, and those that are distributed to the parts around.

*Connecting Branches.*—Branches of communication arise from both the ganglion of the root and that of the trunk of the nerve. to unite with others;

\* *a. From the ganglion of the root.*—One or two short filaments unite this ganglion with the spinal accessory nerve. Another filament of the sympathetic nerve in the neck enters the ganglion; and occasionally there is a filament to join the lower (petrosal) ganglion of the glosso-pharyngeal nerve. Its chief branch is the following. spinal accessory, sympathetic glosso-pharyngeal;

\* The *auricular branch* traverses the substance of the temporal bone, and reaches the outer ear, on which it is distributed. This little nerve arises from the ganglion, and crosses the jugular fossa to enter an aperture near the root of the styloid process. Its farther course to the outer ear will be described with the anatomy of the ear. auricular branch;

\* *b. From the ganglion of the trunk.*—This ganglion is connected intimately with the hypo-glossal nerve; and other branches pass between it and the ganglion of the sympathetic, and between it and the loop of the first two cervical nerves. with ninth, sympathetic, spinal nerves.

*Branches for Distribution.*—These branches arise from the inner side of the nerve, and are directed to the middle line, to supply the pharynx, the larynx, and the heart. Branches to supply

1. The *pharyngeal branch* is an offset from the upper part of the ganglion of the trunk of the pneumo-gastric, which terminates, as the name expresses, in the pharynx. The nerve is directed inwards over the internal carotid artery, and joins the branches of the glosso-pharyngeal nerve on that vessel. Finally it courses to the side of the middle constrictor muscle, and communicates with branches of the glosso-pharyngeal, superior laryngeal, and sympathetic nerves, to form the *pharyngeal plexus* of the same side. pharynx and join glosso-pharyngeal

2. The *superior laryngeal nerve* is much larger than the preceding branch, and arises from the middle of the ganglion of the trunk of the vagus. From this spot the nerve inclines obliquely inwards, beneath the internal carotid artery, and reaches the larynx opposite the interval between the hyoid bone and the thyroid cartilage. The nerve then perforates the thyro-hyoid membrane, and is distributed to the mucous membrane of the larynx. (See "LARYNX.") In the neck it furnishes branches to the thyroid body, and to one laryngeal muscle. and pharyngeal plexus. To enter larynx,

The *external laryngeal branch* arises in the neck, beneath the internal carotid artery. Taking a course similar to that of the and supply it and a branch outside larynx



to crico-  
thyroid,  
and thy-  
roid  
body.

superior laryngeal nerve, but below it, this branch reaches the side of the larynx, and gives offsets to the pharyngeal plexus. Finally, the nerve is continued beneath the sterno-thyroideus, to supply the crico-thyroid muscle and the thyroid body. Near its origin this branch communicates with the sympathetic nerve (superficial cardiac branch).

Branches  
to the  
heart  
at upper  
and low-  
er part of  
neck.

3. *Cardiac branches*.—Some small cardiac nerves arise from the pneumo-gastric at the upper part of the neck, and join branches (cardiac) of the sympathetic. At the lower part of the neck, on each side, there is a single cardiac nerve; that of the right side enters the chest, and joins one of the deep nerves of the heart from the sympathetic; and on the left side, the corresponding nerve terminates in the superficial cardiac plexus of the thorax.

Another  
branch  
to la-  
rynx,

ends  
in mus-  
cles in  
interior.

4. The *inferior laryngeal* or recurrent nerve of the right side leaves the pneumo-gastric trunk opposite the subclavian artery, and winding round that vessel, takes an upward course in the neck to the larynx. To reach its destination, the nerve ascends beneath the common carotid and inferior thyroid arteries, and then between the trachea and the œsophagus. At the larynx it enters beneath the ala of the thyroid cartilage, and it will be afterwards followed into the interior. The following branches arise from it:—

It has

branches  
to heart,

a. Some *cardiac branches* leave the nerve as it turns round the subclavian artery; these enter the thorax, and join the cardiac nerves of the sympathetic.

to tra-  
chea,  
and œso-  
phagus.

b. *Muscular branches* spring from the recurrent nerve whilst it lies between the trachea and the œsophagus, and are distributed to both those tubes. Near the larynx also some filaments are furnished to the inferior constrictor muscle.

Left re-  
current  
nerve.

On the left side of the body the recurrent nerve arises in the thorax, opposite the arch of the aorta, around which it turns. In the neck its position is between the trachea and the œsophagus, as on the right side.

Spinal  
access-  
ory in  
foramen  
has two  
parts

The SPINAL ACCESSORY NERVE passes through the foramen lacerum with the pneumo-gastric, but is not marked by any ganglion while in the foramen. This nerve is constructed of two parts, viz. accessory to the vagus, and spinal, which have a different origin and distribution. See Origin of the cranial nerves.

access-  
ory to  
vagus

in fora-  
men.

The part *accessory to the vagus* is the smaller of the two, and finally blends with the vagus beyond the skull. In the foramen lacerum it lies close to the vagus; and here it joins the upper ganglion of that nerve by one or two filaments.

Below

Having passed through the foramen, this part is applied

to the vagus; it is then continued over the lower ganglion of the nerve, and blends with the trunk of the vagus only beyond the ganglion. It gives offsets to join the pharyngeal and upper laryngeal branches of the vagus; and according to Bendz, offsets from it may be traced into many other branches of the same nerve.

The *spinal* part is much larger, is round and cord-like, and is connected with the smaller piece, whilst it is passing through the foramen lacerum.

Beyond the foramen the nerve takes a backward course through the sterno-mastoid muscle, and across the side of the neck to the trapezius muscle. At first it is somewhat concealed by the jugular vein, but it then passes either over or under that vein, to take the course above indicated. The connections and distribution of the nerve beyond the sterno-mastoideus have been already examined.

This nerve furnishes muscular offsets to the sterno-mastoideus and the trapezius.

The HYPO-GLOSSAL OR NINTH NERVE, after passing from the cranium by the anterior condyloid foramen, lies deeply beneath the internal carotid artery and the jugular vein. It then comes forwards between the vein and the artery, turning round the outer side of the vagus, to which it is intimately united. The nerve next descends in the neck, and becomes superficial below the digastric muscle, in the anterior triangular space. From this spot the nerve is directed inwards to the tongue and its muscles.

The *branches* of this nerve are furnished to the muscles on the fore part of the windpipe, and to the muscular substance of the tongue; but there are also some branches connecting it with other nerves near the skull.

*Connecting branches.*—Near the skull the hypo-glossal is connected by branches with the vagus nerve, and the two are almost inseparably united.

Rather lower down, the nerve has connecting branches with the sympathetic, and with the loop of the first two spinal nerves.

The *branches for distribution* to parts around are included in the description of the dissections of the neck, submaxillary region, and tongue.

*Dissection.*—The small rectus capitis lateralis muscle, between the transverse process of the atlas and the base of

fora-  
men;  
  
how  
ends.

Spinal  
part in  
foramen.

In the  
neck.  
crosses  
to  
trape-  
zius.

Supplies  
muscles.

Ninth  
nerve

crosses  
inwards  
to  
tongue.

Branch-  
es join it  
with

the va-  
gus,

sympa-  
thetic,  
and spi-  
nal;  
and sup-  
plies  
muscles.

Dissec-  
tion of  
rectus  
lateralis.

the skull, is now to be more completely cleaned. At its inner border the anterior branch of the first cervical nerve, which joins in the loop of the atlas, is to be found.

Rectus  
lateralis  
is first  
inter-  
trans-  
verse  
muscle.

The RECTUS CAPITIS LATERALIS is a small thin muscle, which is analogous to an inter-transverse muscle. It arises from the anterior root, and the tip of the transverse process of the atlas, and is inserted into the jugular eminence of the occipital bone, close behind the foramen lacerum. On the anterior surface rests the jugular vein; and the posterior is in contact with the vertebral artery. To the inner side is the anterior branch of the first cervical nerve.

Dissec-  
tion of  
first  
nerve.

*Dissection.*—For the purpose of tracing backwards the anterior branch of the first cervical nerve to its ganglion, divide the rectus lateralis muscle, observing the branch of nerve to it; then cut off the end of the transverse process of the atlas, and remove the vertebral artery, so as to bring into view the nerve as it lies on the first vertebra.

Sub-  
occipital  
nerve

lies on  
atlas,

The *anterior division* of the *first*, or sub-occipital nerve, is a slender nerve that arises from the common trunk on the arch of the atlas. From that origin it is directed forwards on the atlas, beneath the vertebral artery, to the inner side of the rectus lateralis. Here the nerve bends down in front of the transverse process, and forms a loop by uniting with the second cervical nerve. Branches pass between this loop and the vagus, ninth, and sympathetic nerves. As the nerve passes forwards, it supplies the rectus lateralis muscle, and sends a filament along the side of the vertebral artery.

forms a  
loop  
with  
second.

Branch-  
es.

Sympa-  
thetic  
nerve in  
neck

has three  
ganglia,

SYMPATHETIC NERVE.—In the neck, the sympathetic nerve consists, on each side, of a gangliated cord, which lies close to the vertebral column, and is continuous with the similar cord in the thorax. On this part of the nerve are three ganglia; one near the skull, another on the neck of the first rib, and a third midway between the two; these are named respectively superior, inferior, and middle ganglion. From the ganglia proceed some branches, that are connected with the spinal and most of the cranial nerves, and other branches that are distributed to viscera.

and joins  
ganglia  
on fifth  
nerve.

Besides the ganglia above mentioned, there are other ganglionic masses, in the head and neck, in connection with the three trunks of the fifth nerve.

*Dissection.*—To dissect the branches of the sympathetic nerve requires greater care than is necessary in following the white-fibred nerves, for they are softer, more easily torn, and generally of smaller size. In the neck the ganglia and their branches are already partly prepared, and will therefore require only the following dissection to bring them into view:—the carotid artery and jugular vein having been already cut through, the upper ganglion will be seen by raising the trunks of the eighth and ninth nerves, and cutting through the branches that unite these to the loop of the atlas. If it is thought necessary, the two cranial nerves may be cut across close to the skull. The several branches of the ganglion should be traced upwards, inwards, and outwards.

Dissec-  
tion of  
upper  
gan-  
gion.

The dissector has already seen the middle ganglion on or near the inferior thyroid artery, and has now to trace out its branches.

Middle

To obtain a view of the inferior ganglion, the greater part of the first rib is to be taken away, and a part of the sub-clavian artery is to be removed, without, however, destroying the fine nerves that pass over it. Of course the clavicle is supposed not to be in position. The ganglion is found on the neck of the first rib; its branches are large, and easily followed to the vertebral artery, the spinal nerves, and the thorax.

and in-  
ferior  
gan-  
gion.

The SUPERIOR CERVICAL GANGLION is the largest of the cervical ganglia, and is of a reddish grey colour. Of a fusiform shape, it is of the length of two cervical vertebræ (second and third), and is placed on the rectus capitis anticus major muscle, beneath the carotid artery and the cranial nerves in connection with it. Branches either connect the ganglion with other nerves, or are distributed to the blood-vessels, the pharynx, and the heart.

Superior  
gan-  
gion is  
near  
skull,

beneath  
carotid.

*Connecting branches* unite the sympathetic with both the spinal and the cranial nerves.

Branch-  
es join it

*With the spinal nerves.*—The four highest spinal nerves have branches of communication with the upper ganglion of the sympathetic; but the branch to the fourth spinal nerve may come from the cord connecting the upper ganglion to the next.

with  
spinal  
nerves,

*With the cranial nerves.*—Near the skull the trunks of the eighth (its lower ganglion) and ninth nerves are joined by branches of

with  
cranial

the sympathetic. In the foramen lacerum also, both the petrosal ganglion of the glosso-pharyngeal and the ganglion of the root of the vagus receive small filaments, one to each, from an ascending branch of the ganglion.

Other communications are formed with cranial nerves by means of the offset continued upwards from the ganglion into the carotid canal.

*Branches for Distribution.*—This set of branches is more numerous than the preceding, and the nerves are of larger size.

1. *Branches for bloodvessels* (nervi molles). These nerves proceed to the external carotid artery, and ramify on its branches, forming plexuses on the vessels, which have the same name as the arteries they surround. Some small ganglia are occasionally found on these ramifying branches. By means of the plexus on the facial artery the submaxillary ganglion receives its branch of the sympathetic; and through the plexus on the internal maxillary artery the otic ganglion is supplied with a similar branch.

With these nerves may be described another offset of the ganglion to the internal carotid artery and its branches. This offset ascends from the upper part of the ganglion, of which it appears to be a continuation. Near the skull it divides into two parts, that enter the carotid canal with the artery, one on each side of it, and are continued, forming secondary plexuses on the ophthalmic and cerebral branches, to the eyeball and the meninges of the brain. In the carotid canal communications are formed with the tympanic nerve (p. 113.) and with the sphenopalatine ganglion (p. 147.); the former being placed near the lower, and the latter near the upper opening of the canal. The communications and plexuses that these nerves form in their course to the base of the brain are described at p. 22.

2. The *pharyngeal nerves* pass inwards to the side of the pharynx, where they join in the pharyngeal plexus with the other pharyngeal branches of the eighth cranial nerve.

3. *Cardiac nerves.*—The cardiac nerves enter the thorax to join in the cardiac plexuses of the heart. There are three cardiac nerves on each side, viz. superior, middle, and inferior, each taking its name from the ganglion of which it is an offset.

The *superior* or *superficial cardiac nerve* of the right side continues through the neck, behind the sheath of the carotid vessels, and enters the thorax beneath, or in front of the subclavian artery. In some bodies this nerve ends in the neck by joining one of the other cardiac nerves. In the neck the nerve is connected with the



cardiac branch of the vagus, with the external laryngeal, and with others in the recurrent nerve. neck.

The MIDDLE CERVICAL GANGLION (gang. thyroideum) is of small size, and is situate opposite the fifth cervical vertebra, usually on or near the inferior thyroid artery. It is of a roundish shape, and lies beneath the great cervical vessels. Its branches are the following: —

*Connecting branches* with the spinal nerves pass outwards, and sink between the borders of the longus colli and anterior scalenus to join the fifth and sixth cervical nerves. Is joined to spinal nerves,

*Branches for distribution.*—These consist of nerves to the thyroid body, together with the middle cardiac nerve. and gives offsets, viz.

1. The *thyroid branches* ramify around the inferior thyroid artery, and end in the thyroid body; they join the external laryngeal and recurrent laryngeal nerves. thyroid branches

2. The *middle* or *great cardiac nerve* descends to the thorax across the subclavian artery; its termination in the cardiac plexus will be seen in the chest. In the neck it communicates with the upper cardiac and recurrent laryngeal nerves. and a cardiac nerve.

The INFERIOR CERVICAL GANGLION is irregular in shape, and occupies the interval between the first rib and the transverse process of the last cervical vertebra, its position being internal to the superior intercostal artery. Oftentimes it extends, in front of the neck of the rib, to join the first swelling of the knotted cord in the thorax. One or two filaments around the trunk of the subclavian artery likewise connect these ganglia, and supply filaments to that bloodvessel. The branches of this ganglion are very similar to those of the other ganglia. Inferior ganglion is on neck of first rib. Branches to blood-vessels,

*Connecting branches* join the last two cervical nerves. Other nerves accompany the vertebral artery in its canal, forming a plexus—*vertebral*, around it, and communicate with the spinal nerves as high as the fourth. and spinal nerves,

Only one branch for distribution, the *inferior cardiac nerve*, issues from the lower ganglion. It lies beneath the subclavian artery, where it joins the recurrent laryngeal nerve, and then enters the thorax to terminate in the deep cardiac plexus behind the arch of the aorta. and one nerve to cardiac plexus.

*Directions.*—All the parts, on the right half of the head and neck, are to be preserved during the examination of those on the left half.

## SECTION X.

## DISSECTION OF THE LEFT SIDE OF THE NECK.

Left side differs from right. In repeating the dissection of the left half of the neck, the differences observable between it and the right side are specially to be studied. When the description of the right side will suffice, reference will be made to it.

Dissection of anterior triangle of neck, *Directions.*—After the neck has been made tense over a narrow block, the anterior triangle and the anterior part of the neck are to be prepared as on the opposite side. The description of the right side (p. 63.) is to be used for both those regions, for the sterno-mastoideus, and for the depressor muscles of the hyoid bone.

of scaleni and subclavian artery. Next the scaleni muscles and the subclavian vessels are to be taken. The dissection and description of those parts on the right side (p. 68.), will serve for these on the left, except that the student will meet on the left side with the thoracic duct. This little tube will be seen in connection with the part of the artery internal to the scalenus muscle, and afterwards to cross in front of the scalenus to join the subclavian vein. On this side, too, the clavicle may remain articulated.

Subclavian artery The LEFT SUBCLAVIAN ARTERY arises from the arch of the aorta, instead of from the innominate artery, and ascends thence, over the first rib, in its course to the upper limb. With this difference on the two sides in the origin of the subclavian, the one vessel beginning opposite the sterno-clavicular articulation, the other in the thorax, it is evident that the length and connections of the part of the artery on the inner side of the scalenus must vary much on opposite sides.

in the first part of its extent. *First part.*—The part of the artery internal to the anterior scalenus is much longer on the left than the right side, and is almost vertical in direction, instead of being horizontal, like its fellow vessel. Moreover it is deeply placed in the neck, near the spine and the œsophagus, and does not rise so high above the first rib as the right subclavian.

Connections with surrounding parts. Between the artery and the surface are the same parts as are superficial to the right vessel, viz. the common teguments and deep fascia, with the sterno-mastoid, hyoid, and

thyroid muscles. Behind the vessel is the longus colli muscle, with the inferior ganglion of the sympathetic. To the inner side are the œsophagus and the thoracic duct; and the pleura is in contact with the anterior and outer parts. Its connections lower in the chest are described in the dissection of the thorax.

The pneumo-gastric nerve is in connection with this part of the artery, but its position is parallel to the vessel instead of across it, as on the right side. The internal jugular vein, in like manner, is parallel to the artery for a short distance, and superficial to it. Accompanying also the subclavian artery are the cardiac branches of the sympathetic, which course along the side of the vessel to the chest.

Position of vagus

and internal jugular vein to it.

The *second* and *third* parts of the artery, viz. beneath and beyond the scalenus, are the same as on the right side.

Rest of the artery.

The *branches* of this artery resemble so closely those of the right trunk, that one description will serve for both. It may be remarked, that the superior intercostal of the left side is usually internal to the scalenus, instead of beneath it; in other words, this branch arises sooner (see p. 74.).

Branches resemble those of right vessel.

The *thoracic duct* conveys the chyle and lymph of the greater part of the body into the venous circulation. Escaping from the thorax, between the subclavian artery and the œsophagus, the duct ascends in the neck as high as the seventh or sixth cervical vertebra. At the spot mentioned as its highest extent, the duct arches outwards above the subclavian artery, but in front of the scalenus muscle and phrenic nerve, to open into the subclavian vein rather external to the union of this with the jugular vein. Double valves, like those of the veins, are present in the interior of the tube; and two guard the opening into the posterior part of the vein, to prevent the passage of the blood into it. Most commonly the upper part of the duct is divided; and there may be separate openings in the large vein, corresponding to those divisions.

Thoracic duct comes from thorax

and joins subclavian vein.

Examine next the brachial and cervical plexuses, using the description of the right side, p. 75.

Spinal nerves.

COMMON CAROTIDS.—On opposite sides, these vessels have a difference like that between the right and left subclavian arteries; for on the left side the vessel arises alone, and from the arch of the aorta, and is, therefore, deep in the

Difference in origin of right and left carotids.

chest, and longer than the right. The part of the artery between its origin and the upper piece of the sternum will be seen in the dissection of the thorax.

In the neck

Beyond the sterno-clavicular articulation the vessels, on both sides, so nearly resemble one another that the same description will serve for the two (p. 78.). It must be remarked, however, that, on the left side, the jugular vein and the pneumo-gastric nerve are much nearer to the accompanying artery than on the right side, and are commonly placed over the artery in the lower third of the neck.

difference in vein and nerve.

Thyroid body consists of two lobes united by a cross piece.

The THYROID BODY is a soft reddish mass, which is situate opposite the upper part of the trachea. It consists of two lobes, one on each side, which are united by a narrow piece across the front of the windpipe; this connecting piece, about half an inch in depth, is named the *isthmus*, and is placed opposite the second and third rings of the air tube.

Connections and

extent of lobes.

Each lobe is somewhat conical in shape, with the smaller end upwards, and is about two inches in length. It is interposed between the windpipe and the sheath of the common carotid artery, where it is covered by the sterno-thyroid, sterno-hyoid, and omo-hyoid muscles. The extent of the lobe depends upon the variations in its size; but usually the lateral piece reaches as high as the ala of the thyroid cartilage, and as low as the sixth ring of the trachea.

Accessory piece or pyramid.

From the upper part of the thyroid body, and most commonly from the left lobe, there is occasionally found a conical piece — *pyramid* — ascending towards the hyoid bone, to which it is connected by a fibrous band. Sometimes this part is attached to the hyoid bone by a slip of muscle, the *levator glandulæ thyreoideæ* of Sæmmerring.

Weight and size.

This body is of a brownish red or purple hue, and weighs from one to two ounces. Its size is larger in the woman than in the man. No excretory tube has been found attached to it.

No distinct capsule.

*Structure.*—The thyroid body is not provided with a distinct capsule, but is surrounded by cellular tissue, that projects into its substance and divides it into masses. It has a granular texture.

Consists of vesicles,

The substance of the gland consists of spherical or elongated vesicles, which vary in size, some being as large as the head of a small pin, and others only  $\frac{1}{850}$  of an inch.

These vesicles are simple sacs, distinct from one another, and contain a yellow fluid, with nuclear-like bodies sometimes; in the wall of these bodies are found a thin proper membrane, and a nucleated epithelial lining. Capillary vessels and areolar tissue connect the vesicles together into small irregular masses or lobules, of the size of the little finger nail. On cutting into the gland a viscid yellowish fluid escapes.

*Bloodvessels.*—The *arteries* to the thyroid body are two on each side (superior and inferior thyroid); and occasionally there is an additional branch (lowest thyroid), from the innominate artery. The branches of the external carotid (superior thyroid) ramify chiefly on the anterior aspect; while those from the subclavian (inferior thyroid) pierce the under surface of the thyroid body. A very free communication is established between all the arteries; and in the glandular substance the arteries form a fine capillary network around the vesicles, and so pass into the capillary radicles of the veins.

The *veins* are also large and numerous; they are superior, middle, and inferior thyroid on each side. The first two have been traced to the internal jugular vein (p. 83.). The *inferior thyroid veins*, two in number, issue from the lower part of the thyroid body, and descend on the trachea, the two forming a plexus on that tube beneath the sterno-thyroid muscles; each finally enters the innominate vein of its own side.

The *TRACHEA*, or air tube, is continued from the larynx to the thorax, and ends by dividing into two tubes (bronchi), one for each lung. It occupies the middle line of the body, and extends commonly from the fifth cervical to the third dorsal vertebra, measuring about four inches and a half in length, and nearly one in breadth. The front of the trachea is rounded in consequence of the existence of firm cartilaginous bands in the anterior wall, but at the posterior aspect the cartilages are absent, and the tube is flat and muscular. Its cavity remains pervious in health, under all conditions.

The cervical part of the trachea is very moveable, and has the following relative position to the surrounding parts. Covering it in front are the small muscles from the sternum to the hyoid bone, with the deep cervical fascia: beneath the muscles is the inferior thyroid plexus of veins; and near the larynx is the isthmus of the thyroid body. Behind the tube



and  
vessels.

is the œsophagus, with the recurrent nerves. On each side are the common carotid artery and the thyroid body.

The structure of the trachea is described at p. 174.

Œso-  
phagus

occupies  
neck and  
thorax.

The ŒSOPHAGUS, or gullet, reaches from the pharynx to the stomach. It commences, like the trachea, opposite the fifth cervical vertebra, and ends opposite the tenth dorsal vertebra. In length it measures about nine inches. This tube reaches through part of the neck, and through the whole of the thorax, and occupies, for the most part, the middle line of the body.

Position  
in neck

In the neck its position is behind the trachea, till near the thorax, where it projects to the left side, beyond the air tube, and comes into connection with the thyroid body and the thoracic duct. Behind the œsophagus is the longus colli muscle; and on each side is the common carotid artery, the proximity of the left being greatest, because of the projection of the œsophagus towards the same side.

and con-  
nections.

The structure of the œsophagus will be learnt in the dissection of the thorax.

Muscles  
and  
nerves  
in an-  
terior  
triangle.

*Directions.*—Let the dissector examine next the digastric and stylo-hyoid muscles, with the hypo-glossal nerve; and, afterwards, the trunk of the external carotid, with its following branches, superior thyroid, facial, occipital, posterior auricular, and superficial temporal. The description of the right side (p. 79.) may be used for these parts.

Pterygo-  
and sub-  
maxilla-  
ry re-  
gions to  
be omit-  
ted.

The dissector is not to examine the pterygo-maxillary or sub-maxillary regions on this (the left) side of the neck, because the proceeding would interfere with subsequent dissections. Before learning the pharynx he should lay bare, on this side, the middle and inferior ganglia of the sympathetic and their branches.

Dissec-  
tion of  
sympa-  
thetic,

*Dissection.*—For the dissection of the two lower ganglia of the sympathetic and their branches, it will be necessary to cut across the common carotid artery at the lower part of the neck, and the external and internal carotid where they are crossed by the digastric muscle. In removing these vessels with the internal jugular vein, care must be taken of the sympathetic beneath them. The upper end of the sternum with its attached clavicle is next to be taken away, by cutting through the middle of the first rib; and the piece of bone thus obtained is to be put aside for the subsequent

examination of the sterno-clavicular articulation. The middle ganglion will be found in the cellular membrane near the inferior thyroid artery; and the inferior one will be seen on the neck of the first rib, after a piece of the subclavian artery has been cut out. The upper cardiac nerve will be found descending beneath the carotid sheath.

The *middle* and *inferior cervical ganglia* of the sympathetic nerve are so similar to the corresponding ganglia of the right side, that the same description will suffice (p. 121.).

The *cardiac nerves* are three in number on the left, as on the right side, viz. superior, middle, and inferior, but they present some peculiarities.

The *superior cardiac nerve* has on both sides a similar course in the neck; but the left in entering the chest is between the carotid and subclavian arteries, and parallel to them.

The *middle cardiac nerve* frequently joins the next nerve, and passes beneath the subclavian artery to the deep cardiac plexus.

The *inferior cardiac nerve* is generally a small branch that enters the thorax conjoined with the preceeding, and ends in the cardiac plexus.

## SECTION XI.

### DISSECTION OF THE PHARYNX.

THE pharynx, or the commencement of the alimentary passage, can be examined only when it has been separated from the rest of the body; and it will therefore be necessary to cut through the base of the skull in the manner mentioned below, so as to have the anterior half of the skull, with which the pharynx is connected, detached from the posterior half.

*Dissection.* — Preparatory to sawing the skull certain other steps are necessary. In the first place, the block being removed from beneath the neck, the head is to be placed downwards, so that it may stand on the cut surface of the skull. Next the trachea and œsophagus, together with the vagus and sympathetic nerves, are to be cut near the first rib (should these be still uncut), and all are to be separated from the spine as high as the basilar process of the occipital bone, but without disturbing, on the left side, the vessels and nerves near the skull.

For the division of the skull, let the dissector chisel through

base of  
skull ex-  
ternally,

the basilar process of the occipital bone, between the attachment of the pharynx and the muscles of the spinal column, the cut being directed backwards. Turning upwards then the inner surface of the base of the skull, the dissector will make the following incisions in the posterior fossa. On the right side, a cut with a chisel is to be carried along the line of union of the petrous part of the temporal with the occipital bone, as far forwards as the incision across the basilar process. On the left side, another cut with the chisel is to be made in the same direction, but through the occipital bone, internal to the foramen lacerum jugulare and the inferior petrosal sinus: this is to begin rather behind the foramen lacerum, and to end opposite the one on the other side. Lastly, the side of the skull is to be sawn through close behind the mastoid part of the temporal bone, so that the incision shall meet the posterior end of the cut made with the chisel. The base of the skull is now divided into two parts; one having the pharynx attached to it, the other articulating with the spine,—which can be readily separated with a scalpel.

and cut  
the re-  
mainder  
from in-  
side,

and then  
cut soft  
parts.

Preserve  
piece of  
spine.

The spinal column, with the piece of the occipital bone connected with it, should be set aside, and kept for after-examination.

Fasten  
pharynx  
in posi-  
tion.

*Dissection of the pharynx.*—Let the student take the anterior part of the divided skull, and, after filling the pharynx with tow, fasten it with hooks on a block, so that the œsophagus may be pendent and towards him.

Dissect  
nerves  
on left  
side,

On the left side of the pharynx a view may be obtained of the eighth, ninth, and sympathetic nerves near the skull, when some cellular membrane, and the styloid process with its muscles have been removed.

and mus-  
cles on  
the op-  
posite.

Afterwards, on one side, say the right, the dissector may proceed to remove the fascia from the constrictor muscles in the direction of their fibres, which radiate from the side to the middle line. The margins of the two lower constrictor muscles (middle and inferior) are to be defined. Beneath the lower one, near the larynx, will be found the recurrent nerve; whilst, intervening between the middle and superior, are the stylo-pharyngeus muscle and the glosso-pharyngeal nerve. To see the attachment of the superior constrictor to the lower jaw and the pterygo-maxillary ligament, it will be

necessary to cut through the internal pterygoid muscle. Above the upper fibres of this constrictor, and near the base of the skull (petrous part of the temporal bone), will be found two small muscles of the palate:—one, tensor palati, lies between the internal pterygoid plate and the pterygoid muscle; and the other, levator palati, is rather farther back, and of larger size.

The PHARYNX is the upper part of the alimentary tube, Pharynx is behind mouth and nose. which is situate behind the mouth, nose, and larynx. Through the upper part of this passage, besides the food, the air is transmitted in respiration. Its extent is from the base of the skull to the cricoid cartilage of the larynx, where it ends Extent, in the œsophagus. In form it is somewhat conical, and is so form, and placed that the base or dilated part is upwards, and the apex or narrower part downwards. In length it measures about length; four inches and a half.

The tube of the pharynx is incomplete in front, where it is an incomplete bag; communicates with the cavities above mentioned, but is quite closed behind. On each side of the pharynx are the trunks is between blood-vessels and in front of spine. of the carotid arteries, with the internal jugular vein and the accompanying eighth, ninth, and sympathetic nerves. Behind it is the spinal column, covered by the deep muscles, viz. longus colli and rectus capitis anticus major.

The wall of the pharynx is constructed in front by the Components. larynx, the hyoid bone, and the tongue, and by the bony framework of the nasal cavity; but behind it possesses thin, fleshy and membranous strata. In the posterior wall are three thin muscles, which are so arranged, that the lower overlays the middle, and the middle the upper muscle, like the disposition of scales; and at the upper part the bag is farther completed by an aponeurotic expansion, which fixes it to the base of the skull. The whole is lined by mucous membrane.

The *aponeurosis* of attachment is seen at the upper part of the pharynx, where the muscular fibres are deficient, to connect the muscular part to the base of the skull, and to complete the posterior boundary. Superiorly, it is fixed to the basilar process of the occipital bone, and to the petrous part of the temporal bone, as well as to the cartilage between them; but inferiorly it becomes thin and cellular, and extends



between the muscular and mucous strata. On this membrane some of the fibres of the constrictor muscles terminate.

Lower  
constrictor  
muscle  
arises  
from  
larynx

and ends  
in  
middle  
line.

Parts in  
contact  
with it.

The INFERIOR CONSTRICTOR, the most superficial of the muscles of the pharynx, *arises* from the side of the cricoid cartilage, from the oblique line and the borders of the ala of the thyroid cartilage, and from the part of the last cartilage behind that line. The origin is small when compared with the insertion, for the fibres are directed backwards, radiating, and are *inserted* along the middle line, where it meets the corresponding muscle of the opposite side. The outer surface of the muscle is in contact with the sheath of the carotid artery, and with the muscles covering the spinal column. The lower border is straight, and is continuous with the fibres of the œsophagus, whilst the upper border overlaps the fibres of the middle constrictor. The recurrent nerve enters beneath the lower border.

Middle  
constrictor

passes  
from hyoid  
bone  
to  
middle  
line  
behind.

Connections.

The MIDDLE CONSTRICTOR MUSCLE has the same shape as the preceding; that is to say, it is narrow in front and expanded behind. Its fibres *arise* from the great cornu of the os hyoides, from the small cornu of the same bone, and from the stylo-hyoid ligament. From this origin the fibres radiate, and are blended along the middle line with the other muscles. The surfaces of the muscle have connections similar to those of the preceding constrictor. The upper border is separated from the superior constrictor by the stylo-pharyngeus muscle and the glosso-pharyngeal nerve, and ends on the aponeurosis of the pharynx, about an inch from the base of the skull. The lower border descends beneath the inferior constrictor; and between the two is the superior laryngeal nerve.

Stylo-pharyngeus.

The *stylo-pharyngeus muscle* may be again seen with the pharynx. Its description is given at p. 107.

Upper  
constrictor.

Origin  
in front.

The SUPERIOR CONSTRICTOR is the least marked of the three muscles, and wants the regular or conical form. Its *origin* is extensive, and is connected successively, from above down, with the inner surface of the internal pterygoid plate (its lower third), with the pterygo-maxillary ligament, with the posterior part of the mylo-hyoid ridge of the lower jaw, with the mucous membrane of the mouth, and with the side of the tongue. The fleshy fibres pass backwards, and are *inserted* into the aponeurosis of the pharynx, as well as into the *raphé* along the middle line. The parts in contact,

Insertion  
behind as  
the  
others.



externally, with this muscle are all the deep vessels and nerves of the neck; and internally, it is lined by the aponeurosis and the mucous membrane. The upper border consists of the arched fibres which are directed backwards from the pterygoid plate, and above it the levator and tensor palati muscles are seen. The lower border has been seen to be overlaid by the middle constrictor muscle. The attachment to the pterygo-maxillary ligament corresponds to the origin of the buccinator muscle.

Contiguous parts.

*Dissection.*—Open the pharynx by an incision along its middle, and, after removing the tow from the interior, keep it open with hooks. A better view of the cavity will be obtained by partly dividing the occipital attachment on each side.

Dissection.

The *interior of the pharynx* is wider from side to side than from before back. Its greatest width is opposite the hyoid bone, from which spot it diminishes both upwards and downwards, but much more rapidly in the latter than in the former direction. In it the following objects are to be noticed:—At the top are the posterior apertures of the nares, which are separated by the septum nasi; and below them is the soft palate, partly closing the cavity of the mouth. By the side of the aperture from each nostril is the trumpet-shaped end of the Eustachian tube. Below the soft palate is the opening into the mouth—isthmus faucium; and on each side of this is the tonsil, which is placed in a hollow between two prominences, named pillars of the soft palate, one proceeding from the soft palate to the side of the tongue, and another from the same part to the side of the pharynx. Next in order, below the mouth, is the aperture of the larynx, and close in front of it is the epiglottis, or the valve that assists to close the opening during deglutition. And lowest of all is the opening from the pharynx into the œsophagus.

Interior of pharynx.

Objects to be noted.

The *apertures* into the pharynx then are seven in number, and have the following position and boundaries:—

Seven apertures, viz. Nares;

The *nares* or the posterior openings of the nasal fossæ are two in number. Each is of an oval form, corresponding to the shape of the osseous parts that bound it in the dried skull, and is lined by mucous membrane. They are separated by the vomer, or the posterior part of the septum narium.

Eustachian tubes ;

The *Eustachian tube* is a canal, partly osseous, partly cartilaginous, by which the cavity of the tympanum communicates with the external air. Only the cartilaginous part that is external to the bone can now be seen.

cartilaginous part is an inch long,

If the mucous membrane be removed from the naris on one side, the cartilaginous part of the tube will appear to be nearly an inch long. It is narrow superiorly, where it is fixed to the margins of a groove between the sphenoid and the petrous part of the temporal bone ; and is directed downwards to the pharynx, where it ends by a wide aperture on the inner surface of the internal pterygoid plate, rather above the inferior spongy bone of the nose. Its opening in the pharynx is oval in form ; and the inner side, which is larger than the outer, projects forward, giving rise to a trumpet-shaped mouth. This part of the tube is constructed by a triangular piece of cartilage, whose margins are bent downwards, and enclose a narrow space ; but at the outer and under aspect the cartilage is deficient, and the space is limited by fibrous membrane. Closely united to the pterygoid plate, the tube is covered by the mucous membrane ; and through it the cavity of the tympanum receives its mucous lining from the pharynx.

has a wide opening;

is a bent piece of cartilage.

Mucous membrane covers and lines it.

Opening of the fauces.

The *isthmus faucium* is a somewhat narrowed passage between the mouth and the fauces, whose size is altered by the elevated or pendent position of the soft palate. The space is bounded below by the root of the tongue ; above, by the soft palate ; and on each side by the projecting arches of the soft palate, which are named *pillars* of the *fauces*.

Upper opening of larynx.

The *aperture of the larynx* is wide in front, where it is bounded by the epiglottis, and pointed behind, between the arytaenoid cartilages. The sides are sloped from before back, and are formed by folds of the mucous membrane extending between the arytaenoid cartilages and the epiglottis. During respiration this aperture is unobstructed, but during the act of deglutition it is closed by the epiglottis.

Beginning of œsophagus.

The *opening into the œsophagus* is the narrowest part of the pharynx, and is opposite the cricoid cartilage, or the fifth cervical vertebra. Internally, the mucous membrane of the œsophagus is paler than in the pharynx ; and externally, the point at which the pharynx ends is marked by a

slight contraction, and by a change in the direction of the muscular fibres.

The **SOFT PALATE** (*velum pendulum palati*) is a moveable structure between the mouth and the pharynx, which can either close the isthmus of the fauces, or cut off the passage to the nose, according as it is depressed or elevated. In the usual position of the soft palate (the state of relaxation) the anterior surface is somewhat curved, and is continuous with the roof of the mouth, whilst the opposite surface is convex and turned to the pharynx. The upper border is fixed to the posterior margin of the hard palate; and each lateral part joins the pharynx. The lower border is free, and presents in the centre a conical pendulous part—the *uvula*. Along the middle line is a slight prominence, indicative of the original separation into two halves.

Soft palate is at back of mouth;

surfaces,

borders;

from it hangs uvula.

Springing from the lower part of the soft palate, near to the uvula, are two folds on each side, containing muscular fibres, which are directed downwards on the sides of the isthmus faucium. These are named *arches* or *pillars* of the *palate*, and are distinguished from one another by their relative position. The *anterior* one reaches the side of the tongue near its root, and the *posterior*, longer than the other, is continued to the side of the pharynx. As they diverge from their common origin to their insertion, they limit a triangular space, in which the tonsil lies.

Arches or pillars;

anterior, posterior.

The velum consists of an aponeurosis, together with muscles, vessels and nerves, and mucous glands; and the whole is enveloped by the mucous membrane.

Elements of velum.

*Dissection.*—Some of the muscles of the palate are readily displayed, but others require great care in their dissection.

Dissection of the muscles.

On the right side, the two principal muscles of the soft palate—the elevator and tensor, are to be seen. These have been partly dissected on the outside of the pharynx, but to follow them to their destination, let the upper attachment of the pharynx on the same side, and the part of the superior constrictor, which arises from the internal pterygoid plate, be cut through. The levator will be fully laid bare by the removal of the mucous membrane and the muscular fibres covering its lower part; and the tendon of the tensor palati should be followed round the hamular process of the pterygoid

Levator and tensor on right half.

plate. The position of the Eustachian tube with respect to those muscles should be defined.

On left  
palato-  
pharyn-  
geus,

On the left side, the mucous membrane is to be raised with care from the posterior aspect of the palate, to obtain a view of the superficial fibres. Immediately beneath the mucous covering are some transverse fibres of the palato-pharyngeus muscle, and beneath these, in the middle line, the longitudinal fibres of the azygos uvulæ. The student should next remove the mucous membrane from the muscular fibres constituting the arches of the palate, and should follow these upwards and downwards: in order to see those of the anterior fold, it will be necessary to take the membrane from the anterior aspect of the palate. If the part is not tolerably fresh, some of the paler fibres will not be visible.

azygos  
uvulæ

and  
palato-  
glossus.

Aponeu-  
rosis of  
palate.

*Aponeurosis of the soft palate.*—Giving strength to the velum is an aponeurosis, which is attached to the hard palate. This structure becomes thinner as it descends in the velum; and it is joined by the tendon of the tensor palati muscle.

Nine  
muscles:

The MUSCLES of the soft palate are four on each side,—an elevator and tensor; together with the palato-glossus and palato-pharyngeus, which act as depressors. In addition, there is a small central azygos muscle.

Elevator  
muscle  
arises  
outside  
pharynx,

The LEVATOR PALATI is a thick, roundish muscle, and is partly situate outside the pharynx. It *arises* from the under surface of the apex of the petrous part of the temporal bone, and from the inner aspect of the cartilage of the Eustachian tube. The fibres descend, enter the pharynx above the superior constrictor, and then spread out in the soft palate, where they join along the middle line with those of the muscle of the opposite side. Outside the pharynx this muscle rests against the Eustachian tube. In the palate it forms a stratum, that reaches the whole depth of that structure, and is embraced by the two planes of fibres of the palato-pharyngeus.

and is  
lost in  
velum.

Tensor  
muscle

The TENSOR vel CIRCUMFLEXUS PALATI arises like the preceding outside the palate and pharynx: it is a thin, riband-like band, which is tendinous at its deep border, and is situate between the internal pterygoid plate and the pterygoid muscle. The muscle is about one inch and a half wide at its origin, and is attached to the slight depression

arises  
outside  
pharynx



(scaphoid fossa) at the root of the internal pterygoid plate, to the outer part of the Eustachian tube, and still farther out to the spinous process of the sphenoid, and to the front of the vaginal process of the temporal bone. Inferiorly the fleshy fibres end in a tendon, which is reflected round the hamular process, and is *inserted* into about half an inch of the posterior border of the palate, viz. from the central spine to a projecting point; whilst inferiorly the tendon joins the aponeurosis of the velum. As the tendon winds round the bone, it is thrown into folds, and in the soft palate it lies beneath the levator muscle. The Eustachian tube is directed inwards between this muscle and the preceding one. Between the tendon and the hamular process is a small bursa.

turns  
around  
hamular  
process,

and ends  
in apo-  
neurosis;

is deeper  
than  
others.

The PALATO-GLOSSUS MUSCLE (constrictor isthmi faucium) is a small, fleshy band of fibres, which is contained in the anterior arch of the soft palate, and reaches to the side of the tongue. The muscles of opposite sides narrow the opening between the mouth and fauces, hence the name that has been applied to them. It is connected inferiorly with the lateral aspect and dorsum of the tongue; from this spot the fibres ascend before the tonsil, to the anterior aspect of the soft palate, where they form a thin muscular stratum, and join those of the fellow muscle along the middle line. At its origin the muscle is blended with the glossal muscles, and at its insertion it is placed before the tensor palati.

Palato-  
glossus.

Attach-  
ments.

The PALATO-PHARYNGEUS is much larger in size than the preceding muscle; it gives rise to the eminence of the posterior pillar of the soft palate, and bounds the tonsil posteriorly. The muscle *arises* inferiorly from the posterior border of the thyroid cartilage, and some fibres blend with the contiguous portion of the pharynx. Ascending thence behind the tonsil, the fibres enter the side of the palate, and separate into two fleshy strata. The posterior of the two, thin and in contact with the mucous membrane, joins at the middle line the corresponding muscle. The deeper or anterior stratum, much the strongest, enters the substance of the palate between the levator and tensor, and joins also, at the middle line, the like part of the opposite muscle. In the palate the muscle encloses the levator palati and azygos muscles between its two strata.

Palato-  
pharyn-  
geus,

in pillar  
of soft  
palate.

Attach-  
ments.



Azygos muscle is single along middle ;

The AZYGOS UVULÆ is situate along the middle line of the velum near its posterior aspect. The muscle consists of two narrow slips of pale fibres, which *arise* from the spine at the posterior border of the hard palate, or from the contiguous aponeurosis, and end inferiorly in the tip of the uvula. Behind this muscle, separating it from the mucous membrane, is the thin stratum of the palato-pharyngeus.

attach-ments.

Tonsil is between pillars of palate.

The *tonsil* is a collection of muciparous follicles close above the base of the tongue, and between the arches of the soft palate. It is roundish in shape, but variable in size, and the apertures of the follicles are generally apparent on its surface. Externally the tonsil is opposite the superior constrictor muscle, and the angle of the lower jaw ; and when the tonsil is enlarged it may press against the carotid blood vessels.

Vessels.

Its *arteries* are numerous, and are derived from the facial, lingual, ascending pharyngeal, and internal maxillary branches of the external carotid ; and its *veins* have a plexiform arrangement on the outer side of the body. *Nerves* are furnished to it from the fifth and eighth cranial nerves.

Nerves.

Mucous membrane of pharynx continues into the apertures.

The *mucous membrane of the pharynx* is continuous anteriorly with the mucous lining of the mouth and nose. Covering the soft palate and its numerous small glands (palatine), the membrane is continued to the tonsils on each side, and is prolonged by the Eustachian tubes to the tympanum. From the dorsum of the tongue it is continued over the epiglottis, forming three small folds, and then lines the pharynx. In front of each arytenoid cartilage it encloses a mass of muciparous glands (arytenoid), and sends another prolongation into the larynx. Inferiorly, it is continued by the œsophagus to the stomach.

Superiorly has columnar, inferiorly scaly epithelium.

The mucous membrane is thicker, redder, and better provided with glands in the upper, than in the lower part of the pharynx ; and its character, near the different apertures, resembles that of the membranes lining the cavities opening into the pharynx. Its epithelium is scaly below the palate, that is to say, in the part through which the food passes ; but columnar, and ciliated above that spot, where only the air is transmitted.

Beginning of

*Beginning of the œsophagus.*—In addition to what has been said of the commencement of the œsophagus, and its

connections in the neck, it may be remarked, that the size of this tube is less than that of the pharynx, and that the walls are flaccid. œsophagus.

On dissection the tube will be found to consist of two layers of muscular fibres, with a lining of mucous membrane. Formed of two layers of fibres;

The *external layer* is formed of longitudinal fibres, which commence opposite the cricoid cartilage by three bundles, anterior and two lateral;—the former is attached to the ridge at the back of the cartilage, and the others join the inferior constrictor. The *internal layer*, on the other hand, is formed by circular fibres, which are continuous with those of the constrictor. The structure of the œsophagus is described more fully in the dissection of the thorax. outer or longitudinal, and inner or circular.

## SECTION XII.

### CAVITY OF THE MOUTH.

THE cheeks, the lips, and the teeth, may be examined with the mouth, as all these may be considered accessory parts.

THE MOUTH.—The cavity of the mouth is situate below the nose, and extends from the lips in front to the isthmus of the fauces behind. Its boundaries are partly osseous and partly muscular, and its size depends upon the position of the lower jaw. When the lower jaw is moderately removed from the upper one, the mouth is an oval cavity with the following boundaries. The *roof* is concave, and is formed by the hard and soft palate, and is limited anteriorly by the arch of the teeth. In the *floor* is the tongue, bounded by the arch of the lower teeth; and beneath the tip of that body is the frænum linguæ, with the sublingual gland on each side. Each *lateral boundary* consists of the cheek and the ramus of the lower jaw; and in it, near the second molar tooth in the upper jaw, is the opening of the parotid duct. The anterior opening of the mouth is bounded by the lips, and the posterior corresponds to the pillars of the soft palate. Mouth. Situation, form, and boundaries.

The *mucous membrane* of the mouth is much thicker on the hard than the soft parts of the cavity; it lines the in- Lining of mouth

terior of the cavity, and is reflected over the tongue. Anteriorly it is continuous with the tegument, and posteriorly with the lining of the pharynx.

On tracing its disposition, the membrane is seen to form a small fold—frænulum, between the lip and the gum of the corresponding jaw. On the bony part of the roof it is thick and thrown into folds, and covers vessels, nerves, cellular tissue and glands; but on the soft palate it is smooth and thinner. Along the middle of the palate is a ridge, which ends in front in a small papilla. In the floor of the mouth, the membrane forms the frænum linguæ beneath the tip of the tongue, and sends tubes into the openings of the Whartonian and sublingual ducts; whilst on each side of the frænum it is raised into a crest by the subjacent sublingual gland. On the interior of the cheek and lips the mucous lining is smooth, and is separated from the muscles by small buccal and labial glands in addition to the ordinary submucous tissue. Over the whole oral cavity, but especially on the lips, are found papillæ for the purpose of touch. The epithelium covering the membrane is of the scaly variety.

**Cheek;** The CHEEK extends from the commissure of the lips to the ramus of the lower jaw, and is attached, above and below, to the alveolar process of the jaw on the outer aspect. The chief constituent of the cheek is the fleshy part of the buccinator muscle: on the inner surface of this is the mucous membrane; and on the outer, the integuments, with some muscles, vessels, and nerves. The parotid duct perforates the cheek opposite the second molar tooth of the upper jaw, and receives a lining of the mucous membrane.

**Lips,** The LIPS surround the opening of the mouth; they consist of the fleshy part of the orbicularis oris muscle, covered externally by integument, and internally by mucous membrane. The lower lip is the larger and more moveable of the two. Between the muscular structure and the mucous covering are the labial glands; and in the substance of the lip, nearer the inner than the outer aspect, and at the line of junction of the two parts of the orbicularis, is the arch of the coronary artery.

**Teeth,** TEETH.—In the adult there are sixteen teeth in each jaw, which are set in the alveolar border of the maxilla, in the form of an arch, and are surrounded by the gums. Each

dental arch has its convexity turned forwards; and, commonly, the arch in the upper maxilla overhangs that in the lower maxilla when the jaws are in contact. The teeth are similar in the half of each jaw, and have received the following names:—the most anterior two are incisors, and the one next behind is the canine tooth; two, still farther back, are the bicuspid teeth, and the last three are molar teeth. Moreover, the last molar tooth has been also called “dens sapientiae,” from the late period of its appearance. The names applied to the teeth indicate very nearly the part they perform in mastication; thus the incisor and canine teeth act as dividers of the food, whilst the bicuspid and molar teeth serve to grind the aliment.

ment in  
jaw;

different  
kinds.

Use in  
mastication.

The several parts of the teeth, viz. the crown, fang, and neck; the general and special characters of these parts, and of the different groups of the teeth; and the structure of the different components of a tooth, must be referred to elsewhere.\*

Fuller  
notice  
else-  
where.

## SECTION XIII.

### DISSECTION OF THE NOSE.

To obtain a view of the interior of the nose, it will be necessary to make a longitudinal section through the base of the skull. Whilst the student examines the boundaries of the nose, he should be provided with a section of the skull.

*Dissection.*—Before making the necessary sawing of the bone, the loose part of the lower jaw on the right side should be taken away; further, the tongue, hyoid bone, and larynx, all united, may be detached from the opposite half of the lower jaw, and laid aside till the dissector is ready to use them.

Dissec-  
tion be-  
fore saw-  
ing  
bone.

The saw being placed on the right side of the crista galli of the ethmoid bone, is to be carried vertically through the frontal and nasal bones, the cribriform plate of the ethmoid, and part of the body of the sphenoid bone. Now the roof of the mouth is to be turned upwards, and the soft parts to be

Cut  
through  
the bone  
with  
saw.

\* For this information the student may refer to the account of the teeth that has been given by Dr. Sharpey, in *Quain's Anatomy*, fifth edition.



divided; and then the saw is to be carried through the hard palate on the right side of the septum nasi, and through the body of the sphenoid bone, in such a direction as to make the cut join the incision from above. The piece of the skull is now easily separated into two parts, right and left; and by proceeding as above directed, the delicate bones of the nose are less injured than they would be by sawing continuously in one direction. The right half will serve for the examination of the meatuses, and the left will show the septum nasi.

Situa-  
tion of  
nose.

The CAVITY OF THE NOSE occupies the centre of the bones of the face; it is situate above the mouth, and between the orbits, and the sinuses of the superior maxillary bones. This space is divided into two parts — nasal fossæ, by a vertical partition.

Division  
into two.

Open-  
ings.

Each fossa is larger below than above, and is flattened in form, so that the measurement from before back or above down, exceeds much that from within out. It communicates both with the face and the pharynx by apertures named nares, and has also apertures of communication with the sinuses in the surrounding bones, viz. frontal, ethmoid, sphenoid, and superior maxillary. In each fossa are a roof and floor, an inner and an outer wall, and an anterior and posterior opening, to be examined.

Roof.

The *roof* is somewhat arched, and is formed by the cribriform plate of the ethmoid bone in the centre, by the nasal bone and cartilages in front, and by the body of the sphenoid, and part of the palate bone at the posterior part. Many apertures exist in the ethmoid bone for the passage of the olfactory nerves, and in the front of the body of the sphenoid are the openings of its sinuses.

Floor.

The *floor* is slightly hollowed from side to side, and in it are found the palate and superior maxillary bones — their palate processes. Near the front is the aperture of the anterior palatine canal.

Inner  
bound-  
ary

partly  
osseous,

partly

The *inner boundary* (septum narium) is partly osseous and partly cartilaginous, and will be seen when the lining membrane has been removed. The osseous part is constructed by the vomer, by the perpendicular plate of the ethmoid bone, and by the parts of the frontal and nasal, with which this last bone articulates above. The irregular



space present in the dried bones is filled by the *triangular cartilage of the septum*, which forms part of the partition between the nostrils, and supports the cartilages of the anterior aperture. Fixed between the vomer, the ethmoid plate, and the nasal bones, the cartilage rests anteriorly on the median ridge between the superior maxillary bones, and projects even beyond, between the cartilages of each nostril. The septum narium is commonly bent to one side.

The *outer boundary* has the greatest extent and the most irregular surface. The bones entering into this wall come in the following order, when they are enumerated from before backwards:—the nasal and superior maxillary; the lateral mass of the ethmoid bone, with the small os unguis; and posteriorly the ascending part of the palate bone, with the internal pterygoid plate of the sphenoid bone: of these, the nasal and lingual reach only half-way from roof to floor, whilst the others extend the whole depth; and altogether in front of the bones, the lateral cartilages may be said to construct part of this boundary. On this wall are three convoluted osseous pieces, named *spongy* or *turbinate bones*, which project into the cavity:—the two upper are processes of the ethmoid bone, but the lower is the separate inferior spongy bone. Between each turbinate bone and the wall of the nose, is a longitudinal hollow or meatus; and into these hollows, the nasal duct, and the sinuses of the surrounding bones, open.

The *meatuses* are the spaces overhung by the spongy bones, but as these are limited to a certain part of the outer wall, so is the extent of the spaces that are determined by them.

The *upper* one is the smallest of the three meatuses, and occupies about the posterior half of the outer boundary: into it the posterior ethmoidal and the sphenoidal sinuses open—the first at the front, the other at the back; and at its posterior part, in the dried bone, is the spheno-palatine foramen, by which the nerves and vessels enter the nose. The *middle meatus* is longer than the preceding, and reaches about two-thirds of the length of the outer wall. It communicates anteriorly by a funnel-shaped passage (infundibulum) with the frontal sinus and the anterior ethmoidal cells; and near its middle is a small aperture, about the size of a

cartilaginous.

Outer boundary,

is irregular on surface;

presents fissures.

Upper fissure, or meatus,

middle,

lower. crow-quill, that leads into the cavity of the upper jaw. The *inferior meatus* equals in length four-fifths of the outer wall of the nasal fossa; in its front is the opening of the ductus ad nasum, and nearly on a level with it, behind, the Eustachian tube may be seen.

Nares. The *nares*. In the recent condition of the parts, each fossa has a distinct anterior opening in the face, and another in the pharynx, but in the skeleton there is only one common opening, in front, for both sides. These apertures, and the parts bounding them, have been before described (pp. 32. and 131.).

Mucous lining of the nose. The *mucous membrane* that lines the nasal fossæ is called the pituitary or Schneiderian membrane. It is continuous with the integument at the nostrils, and with the membrane lining the pharynx through the posterior nares: moreover, it is also continuous, by means of the openings into the meatuses, with that of the ear and eyeball, and with the lining membrane of the different sinuses, viz. frontal, ethmoidal, sphenoidal, and maxillary.

Differs on spongy bones and in sinuses. In the lower region of the nose, where chiefly the air passes to the lungs, the membrane is thick, and closely united to the subjacent periosteum and perichondrium, and on the margins of the spongy bones it is projected somewhat by the large submucous vessels, so as to increase the extent of surface; but in the canals and sinuses it is very thin. Near the nostril it is furnished with papillæ, and small hairs (vibrissæ). The foramina in the dry bones, that transmit nerves or vessels, are entirely closed by the membrane, viz. anterior palatine, sphenopalatine, and the holes in the cribriform plate; and the apertures, that lead to the sinuses and the orbit, are much diminished by the lining they receive: the membrane is stretched over the opening of the ductus ad nasum, and in it is a small aperture. From the close connection of the mucous membrane with the periosteum, the lining membrane of the nose is sometimes called a fibro-mucous membrane.

Some foramina closed, others diminished by it. The surface is covered by the apertures of muciparous glands, which are in greatest abundance, and of largest size, about the middle and posterior parts of the nasal fossæ. In the lower part of the nose, and in the sinuses, its epithelium is of the columnar ciliated kind, which becomes laminated or

Aper-  
tures of  
glands  
and epi-  
thelium.

scaly near the nostrils; but in the upper part it has special characters.

*Olfactory region.\**—This is the part of the nose in which the olfactory nerve is distributed, and is therefore the seat of the sense of smell. In this spot the mucous lining differs in character from that in the lower portion of the nose.

This region is situate at the top of the nose, and is confined to the piece of the roof formed by the cribriform plate of the ethmoid bone; to that part of the outer wall constructed by the upper, and the fore part of the middle spongy bone; and to a corresponding extent of the septum, viz. about one-third.

The epithelium of the mucous lining covering this region is of a brownish tint, is laminar, and is composed of many strata; and the glands of the part resemble those of ordinary sweat glands in their position, and in the length and structure of the tubes.

*Dissection.*—By the time the student has arrived at this stage of the dissection, little will be seen of the distribution of the olfactory nerve. If the septum nasi be removed, so as to leave entire the membrane covering it on the opposite side (the left), the filaments of the nerve will appear on the surface, near the cribriform plate. On the membrane, too, near the front of the septum, is a branch of the nasal nerve. At the same time, the naso-palatine nerve and artery may be seen lower down, being directed from behind forwards, towards the anterior palatine canal. By cutting through the anterior part of the membrane, that has been detached from the septum, other branches of the olfactory nerve may be traced along the outer wall of the nasal fossa.

The OLFACTORY NERVE forms a bulb on the cribriform plate of the ethmoid bone, from which branches descend to the olfactory region of the nose through the apertures in that bone. These branches are about twenty in number, and are divisible into three sets. An inner set descend in the grooves on the septum narium, and branching, extend on its upper third. A middle set is confined to the roof of the nose. And an external set is distributed on the two

Olfac-  
tory  
region.

Limits.

Epithe-  
lium;

glands.

Dissec-  
tion of  
nerves  
and ves-  
sels.

Olfac-  
tory  
nerve

is distri-  
buted to  
third of  
septum,  
the roof,  
and two

\* This region has been specially described in the third part of the *Physiological Anatomy* of Dr. Todd and Mr. Bowman.

spongy  
bones.

upper spongy bones, and on the flat surface of the ethmoid bone in front of them. As the branches of the olfactory nerve leave the skull, they receive tubes from the dura mater and pia mater, which are lost in the tissue to which the nerves are distributed. The nerves ramify in the pituitary membrane, and form tufts of filaments that communicate freely with the contiguous twigs, forming a network, but their mode of termination in the tissue is unknown.

Struc-  
ture.

The olfactory nerve differs in structure from the other cranial nerves; its branches are deficient in the white substance of Schwann, are not divisible into fibrillæ, and are nucleated and granular in texture. They resemble the gelatinous fibres in appearance, and seem to be formed of an extension of the nervous matter of the olfactory bulb.—(Todd and Bowman.)

The other branches of the nerves, and the vessels, which are found in the nose, will be described in the following section.

#### SECTION XIV.

SPHENO-PALATINE AND OTIC GANGLIA, FACIAL AND NASAL NERVES, AND BRANCHES OF THE INTERNAL MAXILLARY ARTERY.

Branch-  
es from  
Meckel's  
gan-  
glion;

*Branches of Meckel's ganglion.*—FROM the ganglion of Meckel in the sphenomaxillary fossa, branches are furnished to the nose through the sphenopalatine foramen, to the palate through the canals of the same name, and to the facial nerve along the vidian canal. The position of these several nerves may first be ascertained by examining their apertures of transmission in the skull.

Seek  
branches  
to the  
nose,

*Dissection.*—The branches of the ganglion that enter the nose may be found on the left part of the sawn skull, by seeking them opposite the sphenopalatine foramen, through which they enter the nasal fossa with corresponding arteries. One of these nerves (nasopalatine), before referred to as lying in the membrane of the septum, is to be isolated from the pituitary membrane, and followed forwards to where it enters the floor of the nose. Branches of the internal maxillary artery accompany the nerves, and are to be dissected with them.



To lay bare the nerves that descend to the palate, the posterior part of the piece of mucous membrane that has been separated from the septum of the nose, as well as that lining the posterior part of the nasal fossa behind the spongy bones, should be taken away. After this has been removed, the palatine nerves and vessels will be seen through the thin ascending plate of the palate bone, and will be readily reached by breaking through the bone with a chisel. Afterwards, the tube of membrane that contains the vessels and nerves is to be opened, and these are to be followed down to the soft palate and roof of the mouth, and then onwards towards the incisor teeth. The palatine nerves will lead upwards to the ganglion, which is close to the body of the sphenoid bone. But to bring the ganglion fully into view, it will be necessary to saw through the projecting part of the sphenoid bone, to cut away pieces of the bones surrounding the hollow in which it lies, and to remove with care the enveloping fat and the periosteum. The ganglion may be then seen to be a small reddish-looking body, from which the vidian nerve passes backwards.

To trace backwards the vidian branch to the carotid plexus and the facial nerve, the student must lay open the canal which contains it in the root of the pterygoid process; and in doing this he must be careful of a small pharyngeal branch of nerve and artery that are superficial to the vidian, and lie in the pterygo-palatine canal. At the back of the pterygoid canal, a small branch from the vidian to the carotid plexus is to be looked for. Lastly, the vidian nerve is to be followed into the skull by cutting away the point of the petrous part of the temporal bone, and the internal carotid artery; and is to be pursued on the surface of the temporal bone, beneath the ganglion of the fifth nerve, to the hiatus Fallopii. Its junction with the facial nerve will be seen with the dissection of that nerve. It is rather a troublesome task to trace the nerve through the cartilage in the foramen lacerum medium (basis cranii).

The SPHENO-PALATINE GANGLION (ganglion of Meckel) occupies the sphenomaxillary fossa, close to the sphenopalatine foramen, and is connected with the palatine branches of the superior maxillary nerve. The ganglionic

branches  
to the  
palate,

body of  
gan-  
glion;

vidian  
nerve.

Gan-  
glion of  
Meckel.

Situa-  
tion and



con-  
nection  
with  
spheno-  
palatine  
branch-  
es.

Struc-  
ture.

mass is somewhat triangular in form, and of a greyish colour. It is situate, for the most part, behind the branches of the superior maxillary nerve to the palate, so as to surround only part of their fibres; and it is prolonged posteriorly into the vidian nerve. Meckel's ganglion resembles the other ganglionic masses of the fifth nerve in having sensory, motor, and sympathetic offsets or roots connected with it, and in this wise: — its sensory nerve fibres come from the fifth nerve, its motor fibres from the facial nerve through the vidian branch, and its sympathetic fibres are continued from the carotid plexus in the sheath of the vidian.

Branch-  
es given

The *Branches* of the ganglion are directed upwards to the orbit; downwards to the mouth; inwards to the nose; and backwards to the pharynx, and to the facial and sympathetic nerves.

to the  
orbit,

*Branches to the orbit.* — These are two or three in number, which ascend through the spheno-maxillary fissure, and end in the periosteum. It will be necessary to cut through the sphenoid bone to follow these nerves to their termination.

to the  
palate,

*Branches to the palate.* — The nerves of the palate, though connected in part with the ganglionic mass, are the continuation of the spheno-palatine branches of the superior maxillary nerve (p. 105.). Below the ganglion they are divided into three palatine nerves (large, small, and external), which are distributed to the roof of the mouth, the soft palate and tonsil, and the lining membrane of the nose.

are  
three.

Large

has  
branch-  
es to  
nose;

*a. The large palatine nerve* (anterior) reaches the roof of the mouth through the largest palatine canal, and extends forwards nearly to the incisor teeth, where it joins the naso-palatine nerve. Whilst in its canal, the nerve furnishes two or more filaments (*inferior nasal*) to the membrane on the middle and lower spongy bones; and, in the roof of the mouth, it supplies the mucous membrane and glands, as well as an offset to the soft palate.

small,  
and

*b. The small palatine nerve* (posterior) lies in the smaller canal, and ends inferiorly in the soft palate and the levator palati muscle; it also supplies the uvula and tonsil.

external  
palatine.

*c. The external palatine nerve* is smaller than the other two, and descends in the canal of the same name. Leaving the canal, the nerve is distributed to the velum palati and the tonsil.

Nasal  
branches  
are

*Branches to the nose.* — The nasal branches, from three to five in number, are for the most part very small and soft, and pass inwards through the spheno-palatine foramen. One

of these is the naso-palatine nerve. Their distribution is mentioned below.

*a.* The *superior nasal branches* (anterior) are distributed in the mucous membrane on the two upper spongy bones, and a few filaments reach the back part of the septum narium. Superior nasal,

*b.* The *naso-palatine nerve* (nerve of Cotunnus) crosses the roof of the nasal fossa to reach the septum nasi, and descends on this partition to near the front. The nerve now enters a special canal, by the side of the septum, that of the left side of the body being anterior to the other, and is conveyed to the roof of the mouth, where it lies in the centre of the anterior palatine foramen. Finally, the nerves of opposite sides are united in the mouth, and are distributed in the mucous membrane behind the incisor teeth; at their distribution they are connected with the great palatine nerves. On the septum narium, filaments are supplied by the naso-palatine nerve to the mucous membrane. To follow the nerve to its termination, the canal in the roof of the mouth ought to be opened. Naso-palatine.

The *posterior branches* are two: a pharyngeal branch, and the vidian nerve. Branches backwards are to pharynx

*a.* The *pharyngeal branch* is very small, and is directed through the pterygo-palatine canal to the mucous membrane of the pharynx near the Eustachian tube, in which it ends.

*b.* The *vidian nerve* passes backwards through the vidian canal, and sends some small filaments, through the bone, to the membrane of the back part of the roof of the nose (*upper posterior nasal branches*). At its exit from the canal, the nerve furnishes a soft reddish offset (*carotid branch*) to join the sympathetic on the outer side of the carotid artery. The continuation of the nerve enters the cranium through the cartilaginous substance closing the foramen lacerum medium (basis cranii), and is directed backwards in a groove on the surface of the petrous part of the temporal bone, where it takes the name of *large superficial petrosal nerve*. Lastly it is continued through the hiatus Fallopii, to join the gangliform enlargement on the facial nerve. Whilst in the temporal bone, the vidian receives a twig from the tympanic nerve. and the facial and sympathetic nerves through the vidian.

The vidian nerve may be considered to consist of motor and sympathetic fibres in the same sheath, which may be combined here in the same manner as in the connecting branches between the sympathetic and spinal nerves. Vidian a compound nerve.

*Directions.*—The student may now direct his attention to the remaining nerves and vessels that are distributed in the nasal cavity.

*Dissection.*—The nasal nerve is to be sought in the nose Seek the

nerves  
and ves-  
sels of  
nose.

behind the nasal bone, by gently detaching the lining membrane, after having cut off the projecting bone. A branch is given from the nerve to the septum, but probably this and the trunk of the nerve will be seen but imperfectly in the present condition of the part. The terminal branches of the internal maxillary artery and vein in the sphenomaxillary fossa are to be completely traced out.

Nasal  
nerve

The *nasal nerve* (of the ophthalmic) has already been seen in the orbit and skull, and at its termination in the face (p. 47.); and the part that connects the two through the nose is now to be learned. Entering the nasal fossa by an aperture in the front of the ethmoid bone, the nerve gives a branch to the septum narium, and is then continued in a groove behind the os nasi to the lower margin of that bone, where it escapes to the surface of the nose.

lies be-  
neath  
nasal  
bone ;  
gives

branch  
to sep-  
tum

*Branches.*—The *branch to the septum* divides into filaments that ramify on the anterior part of that partition, and reach nearly to the lower part.

and to  
outer  
wall.

*One or two filaments* are likewise furnished by the nerve to the fore part of the outer wall of the nasal fossa; these extend as low as the inferior spongy bone.

Branch-  
es of in-  
ternal  
maxil-  
lary ar-  
tery are

*Terminal branches of the internal maxillary artery.*—The branches of the artery in the sphenomaxillary fossa, which have not been hitherto seen, are the following:—superior palatine, naso-palatine, pterygo-palatine, and vidian.

palatine  
branch,

1. The *superior* or *descending palatine* is the largest branch of the artery in the fossa, and accompanies the large palatine nerve in its canal. Arrived at the palate, the vessel is directed forwards in the roof of the mouth, and anastomoses, behind the incisor teeth, with the artery of the opposite side, and with a branch that descends from the nose through the anterior palatine canal. In its course the artery supplies branches to the other palatine canals, which pass with the contained nerves to the soft palate and tonsil; and some offsets are furnished to the lining membrane of the nose. In the roof of the mouth the mucous membrane, glands, and gums, receive their branches from this artery.

nasal  
branch-  
es,

2. The *nasal* or *sphenopalatine artery* enters the nose through the sphenopalatine foramen, and divides into branches:—Some of these are distributed on the spongy bones and the outer wall of the nasal fossa, and supply offsets to the membrane lining the posterior ethmoid cells. One long branch, artery of the septum (*art. naso-palatina*), runs on the partition between the nostrils to the anterior palatine canal, through which it anastomoses with the

one to  
septum  
nasi,

superior palatine in the roof of the mouth. This branch accompanies the naso-palatine nerve, and covers the septum with numerous ramifications.

3. The *pterygo-palatine* is a very small branch, which, passing backwards through the canal of the same name, is distributed to the Eustachian tube and the lining membrane of the pharynx. pterygo-palatine branch,

4. The *vidian* or *pterygoid branch* is contained in the vidian canal with the nerve of the same name, and, escaped from the canal, ends on the upper part of the Eustachian tube and the pharynx. vidian branch.

Some other small *nasal arteries* are furnished by the anterior and posterior ethmoidal branches of the ophthalmic (p. 49.), and by the facial artery near the nostril. Other nasal arteries.

*Veins.*—The veins corresponding to the terminal branches of the internal maxillary artery unite in the spheno-maxillary fossa in the *alveolar* plexus. Into this plexus offsets are received from the pterygoid plexus and the infra-orbital vein; and from it a large trunk (alveolar, anterior internal maxillary vein) is directed forwards below the malar bone to join the facial vein (p. 30.). Beneath the mucous membrane of the nose these vessels have a plexiform arrangement, which is particularly large over the free margin of the spongy bones. Veins;  
alveolar plexus.

FACIAL NERVE IN THE TEMPORAL BONE.—The nerve winds through the petrous part of the temporal bone, where it is followed with difficulty, in consequence of the extreme density of the bone, and the absence of marks on the surface to indicate its position. To render this dissection easier, the student should be provided with a temporal bone, in which the course of the facial nerve and the cavity of the tympanum are displayed. Facial nerve.

*Dissection.*—The examination of the nerve is to be begun at the stylo-mastoid foramen, and to be traced inwards from that point. With this view, the side of the skull should be sawn through between the meatus externus and the anterior border of the mastoid process, so as to open the posterior part of the aqueduct of Fallopius. The nerve will then be seen entering deeply into the substance of the temporal bone; and it will be readily followed if the dissector cuts away with the bone forceps all the bone projecting above it. In this last step, the cavity of the tympanum will be more or less opened, and the chain of bones in it exposed. The Dissection of nerve in bone,



nerve is now to be traced onwards along the inner side of the tympanum, till it becomes enlarged, and bends suddenly inwards to the meatus auditorius internus. The surrounding bone is to be removed from the enlargement on the nerve, so as to trace to it the petrosal nerves; and then the meatus auditorius is to be laid open, to see the facial and auditory nerves in that hollow.

of  
chorda  
tympani,

The course of the chorda tympani nerve (branch of the facial) across the tympanum will be seen by the removal of the incus. The nerve may also be traced through the wall of the cavity behind, as well as out of the cavity in front.

and  
other  
branches.

The remaining branches of the facial nerve in the bone are very minute, and are not to be seen, unless on a fresh piece of the skull, which has been softened in acid. The student may therefore omit all the paragraphs, marked with an asterisk, till he is able to obtain a part on which a careful examination can be made.

Facial  
nerve

winds  
through  
temporal  
bone,

is marked  
by  
swelling  
which  
receives  
many  
twigs.

The *facial nerve* has been seen, in the base of the skull, to enter the internal auditory meatus with the auditory nerve, with which it is connected. The nerve is then received into the aperture of the aqueduct of Fallopius in the bottom of the meatus, and is conducted through the temporal bone to the stylo-mastoid foramen and the face (p. 40.). In its serpentine course through the bone, the nerve is first directed outwards to the inner wall of the tympanum: at that spot it suddenly bends backwards, and is marked by a gangliform swelling (intumescencia gangliformis) to which several nerves are united. From this swelling the nerve is continued through the arched aqueduct, passing along the inner wall of the tympanum, and then behind that cavity to the aperture of exit from the bone. The branches of the nerve in the bone serve for the most part to connect it with other nerves; but one supplies the tongue, and another the stapedius muscle.

Branches  
joining  
nerve

*Connecting branches.*—These branches communicate with the auditory and glosso-pharyngeal nerves; also with two trunks, (superior and inferior maxillary) of the fifth nerve.

to audi-  
tory  
nerve,

\* *a. Union with the auditory nerve.*—In the bottom of the meatus the facial and auditory nerves are connected by one or two minute filaments.

to su-

\* *b. Connecting branches of the gangliform enlargement.*—The



swelling of the facial nerve receives three small twigs. One in front is the *large superficial petrosal* nerve (vidian) ; another is the *small superficial petrosal* of the tympanic nerve ; and the third is the *external superficial petrosal*, which is derived from the sympathetic on the middle meningeal artery.

perior  
maxil-  
lary,  
tympan-  
ic, and  
sympa-  
thetic,

*c. Chorda tympani.*—This long but slender branch of the facial nerve crosses the tympanum, and ends in the tongue. Arising about a quarter of an inch from the stylo-mastoid foramen, the nerve is directed forwards to the tympanum, through a canal in the posterior boundary, and enters that cavity below the pyramid. In the cavity the nerve is directed forwards, across the handle of the malleus and the membrana tympani, to an aperture on the inner side of the Glasserian fissure, through which it leaves the tympanum. Outside the skull, the chorda tympani joins the gustatory nerve, and then continues along it to the submaxillary ganglion and the tongue (p. 96.).

to gusta-  
tory by  
chorda  
tympani.

The AUDITORY NERVE will be examined with the ear. It may now be seen to divide into two parts, one of which enters the cochlea, and the other the vestibule.

Audi-  
tory  
nerve.

OTIC GANGLION.—At this late period of the dissection, there is little to be seen of this ganglion, but the student should remember that it is one of the things to be examined in a fresh part. Its situation is on the inner aspect of the inferior maxillary nerve, close to the base of the skull, and it must therefore be arrived at from the inner side.

To be  
seen on  
a fresh  
part.

*Dissection.*—Putting the part in the same position as for the examination of Meckel's ganglion, the dissector should define the Eustachian tube and the muscles of the palate, and then take away the levator palati and the tube, using much care in removing the last. When some cellular membrane has been cleared away, the internal pterygoid muscle comes into view, with the trunk of the inferior maxillary nerve above it, and a small branch (internal pterygoid) descending from that nerve to the surface of the muscle. If this branch of nerve to the pterygoid muscle be taken as a guide, it will lead to the ganglion.

Dissec-  
tion.

\* To complete the dissection, saw vertically through the petrous part of the temporal bone, a little nearer the middle line than the inner wall of the tympanum, the bone being supported whilst it is divided. Taking off now some membrane that covers the ganglion, the student may follow backwards a small branch to the tensor tympani muscle, but

To de-  
fine  
gan-  
gion

and its  
branch-  
es.

he must previously open the small fissure that contains the muscle, by entering it from below through the carotid canal. Above this small branch is another minute nerve (small superficial petrosal nerve), that issues from the skull, and joins the back of the ganglion. A small twig is to be sought from the front of the ganglion to the tensor palati muscle, and another, near the same spot, to join the sympathetic nerve on the middle meningeal artery.

Otic ganglion is on inner side of inferior maxillary.

Structure.

The OTIC GANGLION (gang. auriculare, Arnold) resembles the other ganglia connected with the fifth nerve. It is a small reddish body, which is situate on the inner aspect of the inferior maxillary nerve, close to the skull, and surrounds the origin of the nerve to the internal pterygoid muscle. By its inner surface the ganglion is in contact with the Eustachian tube, and at a little distance behind is seen the middle meningeal artery. In this ganglion, as in the others above referred to, filaments from motor, sensory, and sympathetic nerves are blended. Some twigs are furnished by it to muscles.

Branches join it with fifth,

sympathetic,

and tympanic nerves.

\* *a. Connecting branches — roots.* — The ganglion is joined by a fasciculus from the motor part of the inferior maxillary nerve, and is closely united with the nerve to the internal pterygoid muscle, thus receiving two of its roots, motor and sensory, from the fifth nerve. Its connection with the sympathetic is established by a twig, that is received from the plexus on the middle meningeal artery. Further, the ganglion is connected with the tympanic nerve by means of the small superficial petrosal nerve, that joins the posterior part.

Other branches enter muscles.

\* *b. Branches to muscles.* — Two muscles receive their nerves from the otic ganglion, viz. tensor tympani and circumflexus palati. The nerve to the tensor tympani is directed backwards, and enters the bony canal that contains that muscle. The branch for the circumflexus, arising from the front of the ganglion, may be supposed to be derived from the internal pterygoid nerve.

Nerve of internal pterygoid.

The *nerve of the internal pterygoid muscle* is a long slender branch, that arises from the inner side of the inferior maxillary nerve near the skull, and is directed downwards to the deep surface of the muscle. This nerve is joined by a fasciculus from the motor part of the fifth nerve.

*Directions.* — The dissection of the left pterygo-maxillary region may be again repeated on this side of the body.

## SECTION XV.

## DISSECTION OF THE TONGUE.

*Directions.*—The tongue and larynx are to remain connected whilst the student learns the general form, and the structure of the first.

*Dissection.*—The ends of the extrinsic lingual muscles that have been detached, may be cut off, but enough of each should be left to trace it afterwards into the substance of the tongue. Dissection.

The TONGUE occupies the floor of the mouth, and is rather ovoidal in shape, with the larger end turned backwards. It is free over the greater part of the surface; but at the hinder part, and at the posterior two-thirds of the under surface, it gives attachment to the muscles and the mucous membrane that fix it to the parts around. Tongue.  
Situation and form.

The apex or tip of the tongue is in contact with the incisor teeth; and the base, which looks towards the pharynx, is attached to the hyoid bone, and is likewise connected with the epiglottis by three folds of mucous membrane—a central and two lateral. The upper surface or dorsum of the tongue is somewhat convex, and is received into the hollow of the roof of the mouth; in the anterior two-thirds it is divided into two equal parts by a median groove, which ends a little in front of a hollow named foramen cæcum. This aspect is rough and covered with papillæ over the anterior two thirds; but is smoother at the posterior third, though even here the surface is irregular, in consequence of projecting muciparous glands. The under surface, free only in part, gives attachment to the mucous membrane, and to the different lingual muscles that are connected with the hyoid bone and the jaw; and in front of these muscles is the fold of the mucous membrane named frænum linguæ. The borders of the tongue are thick and round at the base of the organ, where they are marked by vertical ridges and furrows, but gradually become thinner near the apex. Connections of apex, base.  
Upper surface.  
Under surface.  
Borders.

*Papillæ.*—On the dorsum of the tongue are the following kinds of papillæ; the conical and filiform, the fungiform, and the caliciform. Kinds of papillæ;

conical  
and fili-  
form,

situation  
in mid-  
dle of  
tongue;

tungi-  
form

mostly  
at tip  
and  
sides;

calici-  
form,  
near  
root of  
tongue;

form

is mark-  
ed by  
other  
papillæ.

Second-  
ary pa-  
pillæ.

Struc-  
ture of  
papillæ.  
Of sim-  
ple.

Of com-  
pound.

The *conical* and *filiform* papillæ are the numerous small projections, like the villi on the mucous membrane of the small intestine, that cover the anterior two thirds of the dorsum of the tongue. Some of the papillæ (conical) are wider at their attached than at their free end, and these are most developed over the central part of the tongue. Others become longer (filiform), especially towards the sides of the tongue. These small papillæ are covered with secondary minute hair-like processes; and towards their limit behind, as well as on the side of the tongue, they have a linear arrangement.

The *fungiform* papillæ are less numerous but larger than the preceding set, amongst which they are scattered. They are wider at the free end, than at the part fixed to the tongue, and they project beyond the other set; they are mostly situate at the tip and sides of the tongue. The free or larger end is covered with small filamentous projections.

The *caliciform* (papillæ vallatæ) are fewer in number and larger than the others, and are placed at the junction of the two anterior, with the posterior third of the tongue. Their number varies from eight to ten. These papillæ extend across the tongue in a line resembling the letter V. Each papilla consists of a central truncated part of a conical form, which is surrounded by a fold of the mucous membrane. Its wider part or base projects above the surface, whilst the apex is attached to the tongue. Both the papilla and the surrounding fold are furnished with smaller secondary papillæ.

Minute simple papillæ exist in the part of the tongue behind the caliciform kind; but they cannot be observed till the epithelium is removed.\* — (Todd and Bowman.)

*Structure of the papillæ.* — The *simple* papillæ are constructed like those of the skin, viz. of a projecting cone of formative membrane, which is covered by epithelium, and filled with a loop of the capillaries, and a loop of a nerve. The three other *compound* forms of the papillæ may be said to be formed by aggregations of the simple kind. Thus

\* These same papillæ are said, by Mr. Salter, to occupy "the whole of the under surface of the free portion of the tongue." — *Cyclop. of Anatomy*; art. TONGUE.

the common papillary elevation of limiting membrane is covered with smaller eminences, and each has its separate investment of epithelium, by which the brush-like appearance on the surface is produced. In the interior of the papilla the capillary vessels form a plexus, which furnishes a looped offset to each smaller papillary projection; whilst the entering nerve sends offsets to the different subdivisions of the papilla, whose mode of ending in each is unknown, though Kölliker thinks he has seen it in the form of a loop, like that of the vessels.

**STRUCTURE.**—The tongue consists of two symmetrical halves, and separating them is a fibrous structure in the middle line. Each half is made up of a mass of muscular fibre with interspersed fat; and entering it are the lingual vessels and nerves. The whole tongue is enveloped by the mucous membrane, and a special fibrous membrane attaches it to the hyoid bone.

*Dissection.*—By the time the student has arrived at this stage, the muscular fibres may have lost their colour; but, with a fresh part, the facts here stated can be easily ascertained.

To define the septum, and the membrane attaching the tongue to the hyoid bone, the tongue is to be placed on its dorsum, and, the remains of the mylo and genio-hyoideus having been removed, the genio-hyo-glossi muscles are to be cleaned, and drawn from one another along the middle line. After separating these muscles, except in front, and cutting across their intercommunicating fibres, the edge of the septum will appear; and by tracing then the hinder fibres of the two muscles towards the os hyoides, the hyo-glossal membrane will be arrived at; but the membrane will be more completely denuded by cutting through the anterior fibres of the left hyo-glossus. At the front of the tongue the genio-hyo-glossus will be afterwards followed out.

Outside this triangular muscle, in the middle line, is the longitudinal bundle of the inferior lingualis, which may be cleaned on the left side, though it will subsequently be better seen on the right half.

*Fibrous tissue.*—Along the middle line of the tongue is a thin lamina of this tissue, forming a septum; at the root, is another fibrous structure, named the hyo-glossal membrane;



and covering the organ, for the greater part, is a submucous layer of the same tissue.

its  
septum.

*a. Septum.*—This fibrous structure forms a vertical partition between the two halves of the tongue, and extends from the base to the apex. It is stronger posteriorly than anteriorly, and is connected behind with the hyo-glossal membrane. To each side the transverse muscle is connected. Its disposition may be better seen, subsequently, on a vertical section.

Hyo-  
glossal  
mem-  
brane.

*b. The hyo-glossal membrane* is a thin, but strong fibrous lamina, that attaches the root of the tongue to the upper border of the body of the hyoid bone. On its under or anterior surface the hinder fibres of the genio-hyo-glossi are collected, as if this was their aponeurosis to attach them to the os hyoides.

Sub-  
mucous  
aponeu-  
rosis.

*c. The submucous fibrous* or aponeurotic *stratum* of the tongue invests the organ, and is continued into the sheaths of the muscles. Over the posterior third of the dorsum its strength is greater than elsewhere, and, in front of the epiglottis, it forms bands in the folds of the mucous membrane in this position. Into it the muscular fibres, that end on the surface of the tongue, are inserted.

Muscles  
in each  
half.

Two  
kinds.

**MUSCLES.**—Each half of the tongue is made up of extrinsic and intrinsic muscles. The former are distinguished by having only their termination in the tongue; and the latter, by having both origin and insertion within the organ, that is to say springing from one part, and ending at another.

Extrin-  
sic,  
number.

**A. The extrinsic muscles** are the following, viz., palato and stylo-glossus, hyo and genio-hyo-glossus, and pharyngeoglossus. Only the lingual endings of these are now to be noticed, for the origin from the bones around have been before made out.

Dissec-  
tion of

palato  
and  
stylo-  
glossus.

**Dissection.**—After the tongue has been firmly fastened on its left side, the extrinsic muscles may be dissected on the right half. Three of these muscles, viz. palato, stylo, and hyo-glossus, come together to the side of the tongue, at the junction of the middle and posterior third; and, to follow their radiating fibres forwards, it will be necessary to remove the mucous membrane from the dorsum and the under surface, between the tip and the point at which they come in

contact with the border. On the dorsum of the tongue a thin muscular stratum, that is superficial to these fibres, is to be taken away with the mucous membrane; and beneath the tip, a junction between the stylo-glossus muscles of opposite sides is to be traced.

Only the two parts of the hyo-glossus (basio and cerato-glossus, p. 99.), that arise from the body and great wing of the hyoid bone, are referred to above. To lay bare its third part, or the chondro-glossus, the other two portions of the muscle must be cut through with the lingual vessels, and raised, and shown entering the tongue. The origin of this small muscular slip, two to three lines in width, can now be seen close to the small cornu of the os hyoides, but it is concealed farther by some fibres of the genio-hyo-glossus that ascend to the upper constrictor; and its radiation, near the upper surface of the tongue, will be prepared by taking the mucous membrane, and the thin underlying muscular stratum, from the remaining third of the dorsum.

The part of the constrictor muscle that is attached to the tongue, and the ending of the genio-hyo-glossus, come into view through the division of the hyo-glossus.

The *Palato* and *Stylo-glossus* are partly combined at their attachment to the lateral part of the tongue, and form, together with the following muscle, an expansion that covers the three anterior fourths of the dorsum, beneath the superficial lingualis. In this muscular stratum the fibres radiate from the point of contact of the muscles with the tongue, some passing almost horizontally inwards to the centre, and others obliquely forwards to the tip of the organ.

A great portion of the stylo-glossus is directed along the side of the tongue, and some fibres are inclined to the under surface, in front of the hyo-glossus, to join those of the opposite muscle beneath the tip.

*Hyo-glossus*.—The two superficial parts of the muscle (basio and cerato-glossus, p. 99.) enter the under surface of the tongue, between the stylo-glossus and the lingualis. After entering the lower surface by separate bundles, they are bent round the margin of the tongue, and then form, with the two preceding muscles, a stratum on the dorsum, whose disposition and extent have been before stated.

The third part of the muscle, or the *chondro-glossus*, is

Of hyo-glossus;

Of constrictor muscle.

Combined palato and stylo-glossus position and extent. Fibres.

Rest of stylo-glossus joins fellow.

Hyo-glossus; superficial parts; mode of ending.

Deeper part or

chondro distinct from the rest at its origin, and is separated from  
glossus, them higher up by a slip of the genio-hyo-glossus, and by  
the lingual vessels. About two or three lines wide at its  
origin, *origin* from the root of the small cornu, and from part of the  
body of the os hyoides, the muscle is directed upwards and  
connec- forwards to the root of the tongue beneath the hinder fibres  
tions  
ending in the tongue. fibres spread out, beneath the upper lingualis, obliquely in-  
wards and forwards over the posterior third of the dorsum,  
and extend as far as the hyo-glossus, with which they be-  
come blended.

Muscu- *Cortex of the tongue.*—The muscles above described, to-  
lar cortex of gether with the superficial lingualis, constitute a cortical  
tongue. layer of oblique and longitudinal fibres, that covers the  
tongue, except below, where some muscles are placed, and  
resembles “a slipper turned upside down.”\* This stratum  
is pierced by deeper fibres.

Ar- The *genio-hyo-glossus* enters the tongue vertically on the  
range- side of the septum, and perforates its cortical covering to  
ment in end in the submucous tissue. In the tongue the fibres  
the tongue; spread like the ribs of a fan from apex to base, and are col-  
lected into laminae as they pass through the transversalis.

its poste- The most posterior fibres end on the hyo-glossal membrane,  
rior fibres. and a slip is continued from that part, beneath the hyo-  
glossus, to the upper constrictor of the pharynx. A vertical  
section, at a future stage, will show the radiation of its  
fibres.

Con- The *pharyngeo-glossus* (glosso pharyngeus), or the part of  
strictor at the the upper constrictor attached to the side of the tongue,  
tongue, passes amongst fibres of the stylo and hyo-glossus, and en-  
how tering into the lingual substance, is continued with the  
ends. transverse muscle to the septum.

Number B. The *intrinsic muscles* are three in number in each half  
and names of the tongue, viz. a transverse, and a superior and an in-  
of those. ferior lingualis.

First *Dissection.*—To complete the preparation of the inferior  
com- lingualis, on the right side, the fibres of the stylo-glossus  
plete inferior,

\* This apt simile has been used by Mr. Zaglas in an accurate paper on the muscular structure of the tongue. See *Annals of Anatomy and Physiology*, Part I., by Mr. Goodsir. Edin.

covering it in front, and those of the genio-hyo-glossus over it behind, are to be cut through. The superior lingualis may be shown, on the left side, by taking only the mucous membrane from the upper surface from tip to base. The transversalis may be laid bare, on the right side, by cutting away, on the upper aspect, the stratum of the extrinsic muscles already seen, and on the lower aspect, the inferior lingualis and the genio-hyo-glossus.

then  
superior  
lin-  
gualis,  
then  
trans-  
versa-  
lis.

The nerves for the supply of the tongue should be traced on the left half, as well as the part will admit; but a separate recent part would be required to follow these satisfactorily.

Trace  
the  
nerves.

The *transversalis* muscle forms an almost horizontal partition, that reaches from the base to the apex of the tongue. The fibres are attached internally to the side of the septum, and are thence directed outwards, the posterior being somewhat curved, to their insertion into the side of the tongue. Its fibres are collected into vertical plates, so as to allow the passage of the ascending fibres between them.

This is  
hori-  
zontal.

Attach-  
ments.

Fibres.

The *superior lingualis* (Noto-glossus of Zaglas \*) is a thin layer of oblique and longitudinal fibres, close beneath the submucous tissue on the dorsum of the tongue. Its fibres arise from the fascia along the middle line, and from the frænum epiglottidis; from this attachment they are directed obliquely outwards, the anterior becoming longitudinal, to the margin of the tongue, at which they end like they began. This is the most superficial lingual muscle, and assists in forming the cortex.

This is  
super-  
ficial.

Origin.

Fibres.

Ending.

The *inferior lingualis* is much stronger than the preceding, and is placed below the tongue, between the hyo and genio-hyo-glossus. The muscle arises posteriorly from the fascia on the dorsum, near the root of the tongue †; and the fibres are collected into a roundish bundle in the position before noted. From its attached surface bundles are continued vertically through the transverse fibres upwards to the dorsum; and at the anterior third of the tongue, where the muscle is overlaid by the stylo-glossus, some of its fibres are applied to that muscle, and distributed with them.

Position  
below  
tongue.

Origin.

Ending.

\* The description given by this author I find more correct than that of others.

† The fibres are sometimes continuous with the small chondro-glossus.



Perpendicular  
fibres,

Some *perpendicular* fibres, distinct from those of the genio-hyo-glossus, are said by anatomists to occupy more or less of the middle line of the tongue. A few of these appear to be present in the apex of the tongue, where they pass from the upper to the lower surface, and give transit to the fasciculi of the transverse muscle.

where  
present.

Mucous  
mem-  
brane;

The *mucous membrane* is a continuation of that lining the mouth, and is provided with a laminar epithelium: partly investing the tongue, it is reflected off at different points in the form of folds (p. 137.). At the epiglottis are three small *glosso-epiglottid* folds, connecting this to the root of the tongue, the central one of which is called the frænum of the epiglottis. Like the membrane of the mouth, it is furnished with numerous muciparous glands, and some follicles.

its epi-  
thelium

and fol-  
licles;

The *follicles* occupy the dorsum of the tongue, between the papillæ vallatæ and the epiglottis, where they form a continuous stratum, some projecting under the mucous membrane.

and  
glands at  
the base

The *glands* (lingual) are compound in structure, similar to those of the lips and cheek, and are placed beneath the mucous membrane and follicles covering the posterior third of the dorsum of the tongue. A few are found in front of the caliciform papillæ, where they project into the muscular substance. Some ducts open on the surface, and others into the hollows around the large papillæ, or even into the foramen cæcum. Opposite the papillæ vallatæ, at the margin of the tongue, is another small collection of submucous glands.

and be-  
neath  
tip.

Under the tip of the tongue, on each side of the frænum, is a collection of the same kind of glands, from which several ducts issue.

Nerves  
from  
three  
sources,

NERVES.—There are three nerves distributed in each half of the tongue, viz. the gustatory, the hypo-glossal, and the glosso-pharyngeal.

gusta-  
tory,

ninth,

and glos-  
so-phar-  
yngeal.

The *gustatory nerve* gives upwards filaments to the muscular substance, and to the two smallest sets of papillæ, conical and fungiform; it also joins the hypo-glossal nerve. The *hypo-glossal nerve* is spent in long slender filaments that are furnished to the muscular substance of the tongue. The *glosso-pharyngeal nerve* divides into two branches near the border of the tongue:—One turns to the dorsum of the tongue, and ends in the mucous membrane behind the foramen cæcum. The other passes beneath the tongue, and divides into filaments that enter the muscular sub-



stance, and supply the papillæ caliciformes, as well as the mucous membrane covering the lateral part of the tongue.

**VESSELS.**—The arteries are derived chiefly from the lingual artery of each side; these, together with the veins, have been examined, p. 100. After supplying the muscular substance the vessels enter the papillæ, and end as before said. Arteries  
and  
veins.

## SECTION XVI.

### DISSECTION OF THE LARYNX.

**THE LARYNX** is the upper dilated part of the air tube, in which the voice is produced. This organ of the voice consists of several cartilages, which are united together by ligamentous bands; of muscles to move the cartilages; and of vessels and nerves. The whole is lined by mucous membrane. Outline  
of la-  
rynx.

*Dissection.*—The tongue may now be removed from the larynx by cutting through its root, but this is to be done without injuring the epiglottis. The parts that are now to be described would be much better seen on a fresh larynx. Dissec-  
tion.

Occupying the middle line of the neck, the larynx is placed in front of the pharynx, and between the carotid vessels. It is pyramidal in form. Its base is turned upwards, and is attached to the hyoid bone, and to it the epiglottis is connected; whilst its apex is directed downwards, and is continuous with the trachea. The front is prominent along the middle line of the neck; and the posterior surface is covered by the mucous membrane of the pharynx. The larynx is very moveable, and during deglutition is elevated and depressed by the different extrinsic muscles that are connected with it and the hyoid bone. Situa-  
tion and  
connec-  
tions.  
  
Is very  
move-  
able.

**MUSCLES.**—The special muscles of the larynx pass from one cartilage to another, and modify by their action the condition of the vocal apparatus. Commonly six muscles are described, but the number is stated differently by anatomists. Three are outside the cartilages, and three are more or less concealed by the thyroid cartilage; most of them are in pairs, and alike on the two sides of the body. Six spe-  
cial mus-  
cles of  
larynx.

*Directions.*—On one side of the larynx, say the right, the muscles may be dissected, and on the opposite side the nerves

and vessels; and those superficial muscles are to be first learnt, that do not require the cartilages to be cut.

Dissec-  
tion

of the  
external  
set of  
muscles.

*Dissection.*—The larynx should be first extended, and when it has been fastened in that state with pins, the dissector may clear away from the os hyoides and the thyroid cartilage the following extrinsic muscles, that are inserted into them, viz. the constrictor, sterno-hyoid, sterno thyroid, and thyro-hyoid. In front, between the thyroid and cricoid cartilages, one of the three small external muscles, crico-thyroid, will be seen. The other two external muscles are situate at the posterior aspect of the larynx: to denude them it will be necessary to turn over the larynx, and to remove the mucous membrane covering it. On the back of the cricoid cartilage the dissector will find the crico-arytænoides posticus muscle; and above it, on the posterior part of the ary-tænoid cartilages, the ary-tænoid muscle will appear.

Crico-  
thyroi-  
deus

is small.

The CRICO-THYROID MUSCLE is triangular in form, and is separated by an interval from the one of the opposite side. It *arises* from the front and lateral part of the cricoid cartilage, and its fibres ascend, diverging from one another, to be *inserted* into the small cornu, and into the lower border of the thyroid cartilage as far forwards as the tubercle, also, for a short distance (a line), into the inner surface of the cartilage. The muscle rests on the crico-thyroid membrane, and is concealed by the sterno-thyroid muscle.

Crico-  
arytæ-  
noideus  
posticus

is on  
back of  
cricoid  
carti-  
lage.

The CRICO-ARYTÆNOIDEUS POSTICUS MUSCLE lies on the posterior part of the cricoid cartilage. Its *origin* is from the depression, on the side of the vertical ridge, at the posterior aspect of that cartilage. From this origin the fibres are directed outwards, and converge to be *inserted*, by fleshy and tendinous fibres, into the projection at the outer part of the base of the ary-tænoid cartilage.

Arytæ-  
noideus

deep  
or trans-  
verse  
fibres.

super-  
ficial or  
oblique

The ARYTÆNOIDEUS is a single muscle in the middle line, and is placed in the concavity on the posterior aspect of the ary-tænoid cartilages. Two sets of fibres with different directions are seen in the muscle. The deep fibres are transverse, and are inserted into the outer border and the posterior surface of the cartilages; they close the interval between the cartilages. The superficial fibres consist of two oblique fasciculi, which cross like the parts of the letter X, each passing from the base of one cartilage to the apex of

the other. A few of the oblique fibres of the muscle are usually continued round the cartilage to join the thyro-arytænoid muscle, or to blend with the fibres in the arytæno-epiglottidean fold of mucous membrane.

*Dissection.*—To bring into view the remaining muscles, which are somewhat concealed by the thyroid cartilage, it will be necessary to remove the right half of the thyroid, by cutting through it near the middle line, after its small cornu has been detached from the cricoid cartilage. By the removal of a little cellular membrane, the dissector will define inferiorly the lateral crico-arytænoid muscle; above it, the thyro-arytænoideus muscle; and still higher, the thin muscular fibres in the fold of mucous membrane between the epiglottis and the arytænoid cartilage.

The CRICO-ARYTÆNOIDEUS LATERALIS is a small lengthened band, which *arises* from the lateral part of the upper border of the cricoid cartilage; its fibres are directed backwards to be *inserted*, with the thyro-arytænoid muscle, into the projection on the outer side of the base of the arytænoid cartilage, as well as into the contiguous part of the cartilage on the anterior aspect. This muscle is concealed by the crico-thyroideus, and its upper border is contiguous to the succeeding muscle.

The THYRO-ARYTÆNOIDEUS MUSCLE extends backwards in the interior of the larynx from the thyroid to the arytænoid cartilage; it is thick below, but thin and expanded above. The muscle *arises* from the thyroid cartilage near the middle line, for about the lower half of its depth, and from the crico-thyroid ligament. The fibres are directed backwards, with different directions; the external ascend somewhat, and are inserted into the upper part of the arytænoid cartilage on its anterior and outer aspect; but the internal and lower fibres are transverse, and form a thick bundle, which is inserted into the anterior part of the base of that cartilage, as well as into the anterior surface, and some fibres are attached to the vocal cord. By its outer aspect the muscle is in contact with the thyroid cartilage; and the inner surface rests on the vocal cords, and on the ventricle of the larynx and its pouch.

The DEPRESSOR OF THE EPIGLOTTIS (reflector epiglottidis, thyro-arytæno-epiglottideus) is the thin muscular layer,

Dissection of internal muscles.

Lateral crico-arytænoideus

is beneath thyroid cartilage

Thyro-arytænoideus.

Some fibres ascend to tip,

others go to base of arytænoideus cartilage.

Connections.

Depressor of epiglottis

double  
origin.

which is contained in the fold of mucous membrane bounding laterally the upper opening of the larynx. Its fibres *arise*, posteriorly, from the front and upper part of the arytaenoid cartilage, some being continuous with the oblique fibres of the arytaenoid muscle; and a fasciculus (thyro-epiglottideus) is attached, anteriorly, to the inner surface of the thyroid cartilage. From this origin the fibres turn upwards with very different directions, and are *inserted* into the border of the epiglottis.

Insertion.

The strength of this muscle varies much in different bodies.

Some of the lower fibres of this muscle, that cover the top of the laryngeal pouch, have been described by Mr. Hilton\* as a separate muscle, and named *compressor sacculi laryngis*.

Parts  
inside  
larynx.

PARTS INSIDE THE LARYNX. — The laryngeal cartilages are so arranged as to enclose a space, and the parts more immediately concerned in the production of the voice, viz. the vocal cords, the glottis, and the ventricle of the larynx and its pouch.

Dissec-  
tion to  
expose  
them.

*Dissection.* — For the purpose of displaying the vocal apparatus, let the tube of the larynx be divided along the posterior part; and in cutting through the arytaenoid muscle, let the incision be rather to the right of the middle line, so as to avoid the nerves that enter it. On looking into the larynx a hollow (ventricle) will be seen on each side; and if a probe be passed into the ventricle it may be made to enter a small pouch by an aperture in the anterior and upper part. The dissector should fill the pouch on the right side by introducing very small, round bits of cotton wool into it.

Space  
partly  
filled,

The *laryngeal space* reaches from the aperture behind the epiglottis to the lower border of the cricoid cartilage. At the upper part, the space that corresponds to the large interval between the alæ of the thyroid cartilage, is much diminished in size by the thyro-arytaenoid muscles and the vocal cords, and only a narrow interval, the glottis, is left at one spot. At the lower part, however, the space remains of the same shape and size as the cricoid cartilage, and is therefore circular, and larger than the narrow part before alluded to.

produc-  
ing glot-  
tis.

The rest  
large.

Upper  
orifice,

The *upper orifice* of the larynx will be seen by placing in contact the surfaces of the cut along the posterior part.

\* See No. 5. of Guy's Hospital Reports.



It is triangular in shape, with the base in front and the apex <sup>shape,</sup> behind, and its sides are sloped obliquely downwards, in the antero-posterior direction. Its boundaries are,—the epiglottis in front, the arytaenoid muscle and cartilages behind, <sup>and boundaries.</sup> and the arytaeno-epiglottidean fold of mucous membrane on each side. This aperture is closed by the epiglottis during deglutition.

The *glottis*, or *rima glottidis*, is the interval between the <sup>Glottis,</sup> lower vocal cords, and is the narrowest part of the laryngeal <sup>position,</sup> cavity. Like the upper orifice, it is somewhat triangular in <sup>form,</sup> form, but its wider part is turned backwards to the arytaenoid muscle. Its sides are not constructed wholly of a yielding <sup>con-</sup> material, but partly of ligament and partly of cartilage: <sup>struc-</sup>—thus, for about the anterior two thirds, is the elastic vocal cord, whilst, at the posterior third, is the smooth inner <sup>tion,</sup> aspect of the arytaenoid cartilage. The size of the interval <sup>size</sup> differs in the two sexes: In the male it measures, from before <sup>differs.</sup> back, nearly an inch (about eleven lines), and across, at the base, about a third of the other measurement. In the female, the dimensions will be less by two or three lines.

Alterations in the size and form affect the interval, where <sup>Changes</sup> it is bounded by the cartilage, as well as by the liga- <sup>in size.</sup> ment. In the former part, the changes are occasioned by <sup>in two</sup> the rotation of the arytaenoid cartilages around their axis; <sup>ways.</sup> but in the latter they are due to the lengthening or shortening of the bands, or to their yielding, as in the passage of an instrument. In the living body the muscles are constantly <sup>Action</sup> producing alterations in the fissure, some acting more imme- <sup>of the</sup> diately on the cartilages so as to be dilators or contractors <sup>muscles,</sup> of its base, and others acting on the ligaments, and thereby elongating or shortening the sides. The base is enlarged, <sup>on base,</sup> and the interval rendered triangular by the posterior crico-arytaenoid; and is diminished by the arytaenoid, the thyro-arytaenoid, and the lateral crico-arytaenoid. And the sides <sup>on sides</sup> are elongated and made tense by the crico-thyroid; but shortened by the thyro-arytaenoid. In inspiration the fissure is slightly larger than in expiration.

The *ventricle* of the larynx is the oval hollow, on each side, <sup>Ventri-</sup> above the vocal cord. The upper margin of the opening <sup>cle.</sup> is semilunar, and the lower is straight. On the outer sur- <sup>Situa-</sup> tion.



Parts around. face are the fibres of the thyro-arytænoid muscle, and in the anterior part is the aperture into the laryngeal pouch.

Pouch of larynx. The *laryngeal pouch* (sacculus laryngis) will be best seen by removing, still on the right side, the thyro-arytænoid muscle, and some fibrous tissue that covers it. It is a small membranous sac, half an inch deep, and cylindrical in form, which projects upwards between the thyro-arytænoid muscle and the upper thyro-arytænoid ligament, and reaches sometimes as high as the upper border of the thyroid cartilage. Its cavity communicates with the front of the ventricle by a narrow aperture, provided mostly with two folds of mucous membrane. On the outer surface are numerous small glands, whose ducts are transmitted through the coats of the sac to the inside. Numerous nerves are distributed over the inner aspect of the sac. Its upper part is covered by the muscular slip before referred to (p. 164.).

Surrounding parts.

Dissection. — The mucous membrane should be removed on the right side from the two whitish bands, thyro-arytænoid ligaments, that bound the ventricle of the larynx above and below. Then the lateral crico-arytænoid muscle, and any fibres that may remain of the thyro-arytænoideus should be taken away.

Thyro-arytænoid ligaments.

The *thyro-arytænoid ligaments*, or the vocal cords, are two bands, on each side, which are extended from the angle of the thyroid to the arytænoid cartilage,—one forming the upper, the other the lower margin of the ventricle,—and are about seven lines long in man, and two less in the woman.

Inferior or vocal cord

a. The *inferior ligament* (chorda vocalis) is a band of elastic tissue, which is almost transverse in direction. Attached, in front, to the angle of the thyroid cartilage, about half way down, the fibres of the ligament are directed backward parallel to one another, and are inserted into the anterior prominence at the base of the arytænoid cartilage. Internally, this band is covered only by thin mucous membrane, and projects towards its fellow into the cavity of the larynx, the interval between it and the opposite one being the glottis; externally, it is connected with the thyro-arytænoid muscle; and inferiorly it is continuous with the crico-thyroid membrane. The edge that bounds the ventricle is straight and well defined, and vibrates to produce sounds.

has these connections.

b. The *upper ligament* (false vocal cord) is semilunar in form, and is much weaker than the preceding one. It is fixed in front to the angle of the thyroid cartilage, near the attachment of the epiglottis; and behind to the rough anterior surface of the arytaenoid cartilage. This ligament contains chiefly fibrous tissue in its structure, which is continuous with that in the arytaeno-epiglottidean fold of mucous membrane. Upper ligament  
is a very slight band.

The *mucous membrane* of the larynx is derived from that investing the pharynx, and is prolonged to the lungs through the trachea. When entering the larynx it is stretched between the epiglottis and the tip of the arytaenoid cartilage, forming the arytaeno-epiglottidean fold on each side of the laryngeal orifice: in this part it is very loose, and the sub-mucous tissue abundant. In the larynx the membrane closely lines the cavity, sinks into the ventricle, and is prolonged into the laryngeal pouch. On the thyro-arytaenoid ligaments it is very thin and adherent, allowing these to be visible through it. Mucous membrane.

A columnar ciliated epithelium covers all the surface below the superior vocal cords, and is continued anteriorly in the adult to the root of the epiglottis (Kölliker). In the part of the larynx above the line mentioned, the epithelium is of the laminar kind. Epithelium  
has different nature.

Numerous *muciparous glands* are connected with the mucous membrane of the larynx; and their orifices will be seen on the surface, especially at the posterior aspect of the epiglottis. In the edge of the arytaeno-epiglottidean fold there is a little swelling occasioned by a mass of subjacent glands (arytaenoid), and a small fibro-cartilaginous body. None exist over the vocal cord. Glands.

*Dissection.*—The course of the laryngeal nerves in the neck has been already traced, and their termination in the larynx may be dissected on the untouched side. For this purpose the other half of the thyroid is to be disarticulated from the cricoid cartilage, and care should be taken of the recurrent nerve, which lies near the junction between the two. The trachea and larynx should next be fastened down with pins, and after the thyroid has been drawn away from the cricoid cartilage, the inferior laryngeal nerve can be traced over the side of the latter cartilage to the muscles of the Dissection of nerves.

larynx, and to the mucous membrane of the pharynx. Afterwards the superior laryngeal is to be followed to the mucous membrane of the interior of the larynx, and to that of the pharynx. Two communications are to be found between these nerves; one is beneath the thyroid cartilage, the other in the mucous membrane of the pharynx. An artery accompanies each nerve, and is to be dissected at the same time.

Nerves  
are from  
vagus.

**NERVES.**—The nerves that supply branches to the larynx, are the superior and inferior laryngeal branches of the pneumo-gastric nerve (p. 115.); the former is distributed to the mucous membrane, and the latter to the muscles.

Recur-  
rent  
nerve

supplies  
special  
muscles  
except  
one.

*a.* The *inferior laryngeal* nerve (recurrent), when about to enter the larynx, furnishes backwards an offset to the mucous membrane of the pharynx, which joins with filaments from the upper laryngeal nerve. The nerve then passes beneath the ala of the thyroid cartilage, and ends in branches for all the special muscles of the larynx, except the crico-thyroideus. Its small muscular branches are easily followed, but that to the aryttænoïd muscle passes beneath the crico-aryttænoïdeus posticus. Beneath the thyroid cartilage this nerve is joined by a long offset of the upper laryngeal nerve.

Superior  
laryn-  
geal  
nerve

joins re-  
current,

and ends  
in mu-  
cous  
mem-  
brane.

*b.* The *superior laryngeal* nerve pierces the thyro-hyoid ligament, and gives offsets to the mucous membrane covering the back of the larynx; it also furnishes a long branch, beneath the ala of the thyroid cartilage, to communicate with the recurrent nerve. The trunk of the nerve then terminates in many branches for the supply of the mucous membrane:—Some of these ascend in the aryttæno-epiglottidean fold of that membrane to the epiglottis, and the root of the tongue. The others, which are the largest, descend on the inner side of the ventricular pouch, and supply the lining membrane of the larynx as low as the vocal cords. One nerve of this set pierces the aryttænoïd muscle, and appears (?) to supply it.

Arteries

**VESSELS.**—The arteries of the interior of the larynx are furnished from the superior and inferior thyroid branches (pp. 74. 83.).

from su-  
perior  
thyroid;

*a.* The *laryngeal branch* of the *superior thyroid artery* enters the larynx with the superior laryngeal nerve, and divides like it into ascending and descending branches; some of these enter the muscles, but the rest supply the mucous membrane of the epiglottis, that of the root of the tongue, and that of the interior of the larynx. It anastomoses with the following artery both beneath the ala of the thyroid cartilage, and in the mucous membrane of the pharynx.

*b.* The *laryngeal branch* of the *inferior thyroid artery* ascends from inferior thyroid on the back of the cricoid cartilage, and supplies the mucous membrane of the pharynx and the muscles of the larynx, like the nerve.

*c.* Some other twigs from the inferior thyroid artery perforate the crico-thyroid membrane, and end in the mucous lining of the interior of the larynx at the lower part. two sources.

*Veins.*—The vein, that accompanies the branch of artery from the superior thyroid, joins the internal jugular or the superior thyroid vein; whilst the vein, corresponding to the other artery, opens into the plexus connected with the inferior thyroid veins (pp. 83. 125.). Veins end differently.

## SECTION XVII.

### HYOID BONE, CARTILAGES AND LIGAMENTS OF THE LARYNX, AND STRUCTURE OF THE TRACHEA.

*Dissection.*—All the muscles and the mucous membrane should be taken away so as to denude the hyoid bone, the cartilages of the larynx, and the epiglottis; but the piece of membrane that joins the hyoid bone to the thyroid cartilage, and the ligaments uniting one cartilage to another, should be left with care. In the arytaeno-epiglottidean fold of mucous membrane, a small fibro-cartilaginous body (cuneiform cartilage) should be sought. Dissection.

The *hyoid bone* (os hyoides) is situate between the larynx and the root of the tongue. Resembling the letter U, placed horizontally and with the legs turned backwards, it offers for examination a central part or body, and two side pieces or cornua. Hyoid bone. Form.

The body is flattened, and measures most in the vertical direction. Convex in front, where it is marked by a tubercle, it presents an uneven surface for the attachment of muscles; whilst on the opposite aspect it is concave. To the upper border, the fibrous membrane (hyo-glossal) fixing the tongue is attached. Body of the bone.

The cornua are two in number on each side (large and small). The *large* cornu continues the bone backwards, and is joined to the body of the os hyoides by a surface covered with cartilage. The surfaces of this cornu look somewhat upwards Side pieces, large



and downwards; and the size decreases from before backwards till it ends posteriorly in a tubercle. The *small* cornu, or appendix, is directed upwards from the point of union of the great cornu with the body, and is joined by the stylohyoid ligament. It is seldom wholly ossified.

**CARTILAGES OF THE LARYNX.**—There are four large cartilages in the larynx, which are concerned in the production of the voice, viz. the thyroid, the cricoid, and the two arytaenoid. In addition, there are some fibro-cartilaginous structures called yellow cartilage, viz. the epiglottis, a capitulum to each arytaenoid cartilage, and on each side a small roundish piece in the arytaeno-epiglottidean fold of mucous membrane.

The *thyroid cartilage* is the largest of all: it forms the upper part of the larynx, and protects the vocal apparatus as with a shield. The upper part of this cartilage is considerably wider than the lower, and in consequence of this the form of the larynx somewhat resembles a funnel. The anterior part is prominent in the middle line, forming the subcutaneous swelling named *pomum Adami*; but the cartilage is concave behind, at the same part, and gives attachment to the epiglottis and the thyro-arytaenoid muscles and ligaments. The upper border is notched in the centre.

The cartilage consists of two square parts or halves, which are united in the middle line. Posteriorly each half of the cartilage has a thick border, which terminates upwards and downwards in a rounded projection or cornu, both of which are bent slightly inwards: of the two the upper cornu is the longest; but the lower cornu is thicker than the other, and articulates with the cricoid cartilage. The inner surface of each half is smooth; but the outer is marked by an oblique line, that extends from a tubercle near the root of the upper cornu, nearly to the middle of the lower border.

The *cricoid cartilage* is stronger though smaller than the thyroid; it is partly concealed by the shield-like cartilage, below which it is placed, and encircles the cavity of the larynx. It is very unequal in depth before and behind, the posterior part being three times deeper than the anterior, something like a signet ring.

The outer surface is rough, and gives attachment to muscles. At the back of the cartilage there is a flat and



rather square surface, which is marked by a median ridge, and two contiguous lateral depressions; and on each side, immediately in front of the square surface, is a slight articular mark, which receives the lower cornu of the thyroid cartilage. The inner surface is smooth, and is covered by mucous membrane.

The lower border is almost straight, and is united to the first ring of the trachea by fibrous membrane. But the upper border is irregular in its outline: it is nearly straight posteriorly, opposite the deep part of the cartilage, and this portion is limited on each side by an articular mark for the arytenoid cartilage; but in front of that spot the border is sloped obliquely downwards to the middle line. At the middle line behind there is a slight excavation in each border.

The *arytenoid cartilages* are two in number, one on each side of the middle line, and are placed on the upper border of the cricoid cartilage, at the back of the larynx. Each cartilage is pyramidal in shape, and offers for examination a base and apex, and three surfaces.

The base has a slightly hollowed surface, posteriorly, for articulation with the cricoid cartilage, and is elongated anteriorly by means of a process, which gives attachment to the vocal cord: at the outer aspect there is a smaller projection, that receives the insertion of some of the muscles. The apex is directed backwards and somewhat inwards, and is surmounted by the cartilage of Santorini. The inner surface is narrow, especially above, and flat; but the outer is wide and irregular. At the posterior aspect the cartilage is concave and smooth.

*Cartilages of Santorini.*—Attached to the apex of each arytenoid cartilage is the small, conical cartilaginous body of Santorini (cornicula capitula Santorini), which is bent inwards towards the one of the opposite side. The aryteno-epiglottidean fold is connected with it.

*Cuneiform cartilages.*—Two other small fibro-cartilaginous bodies, one on each side, which are contained in the aryteno-epiglottidean folds, have received this name. Each is somewhat circular in form, and is situate vertically in front of the capitulum of the arytenoid cartilage: the situation of each in the fold of the mucous membrane is marked by a slight whitish projection.

Borders,  
the upper most  
uneven.

Arytæ-  
noid car-  
tilages.  
Situa-  
tion and  
form.

Base.

Apex.

Three  
surfaces.

Two  
carti-  
lages of  
Santo-  
rini.

Two cu-  
neiform  
carti-  
lages.

Epiglottis.  
Form and position.

The *epiglottis* is the largest of the pieces of yellow cartilage. In form it resembles a leaf, with the stalk below, and the lamina or expanded part above. Its position is behind the tongue, and in front of the orifice of the larynx. During respiration it is placed vertically, but during deglutition it assumes a horizontal direction, so as to close the opening of the larynx.

Surfaces.

The anterior surface is bent forwards to the tongue, to which it is connected by three folds of mucous membrane; and the posterior surface is hollowed from side to side, but

Sides.

convex from above down. To its sides the arytaeno-epiglottidean folds of mucous membrane are united. The lower

Foot-stalk.

part is connected by a fibrous band (thyro-epiglottidean ligament) to the posterior surface of the thyroid cartilage, near the notch in the upper border. The epiglottis is further connected to the hyoid bone, and the root of the tongue, by strong bands of elastic and fibrous tissue. After the mucous membrane has been removed from the epiglottis, the fibro-cartilaginous structure will be seen to be perforated by numerous apertures, that lodge muciparous glands.

Glands in it.

Supposed gland.

Between the epiglottis and the hyoid bone is a mass of yellowish fat with some glands, which has been sometimes called the epiglottidean gland.

Ligaments of the larynx,

LIGAMENTS OF THE LARYNX.—The larynx is connected by ligaments with the hyoid bone above, and with the trachea below. Besides, there are connecting fibres uniting together the cartilages; and between some of the cartilages synovial membranes exist.

between os hyoides and trachea.

*Union of the larynx with the hyoid bone and the trachea.*—A thin loose elastic membrane (thyro-hyoid) passes from the thyroid cartilage to the hyoid bone, and a second membrane connects the cricoid cartilage with the trachea.

Thyro-hyoid membrane.

The *thyro-hyoid ligament* is attached on the one part to the upper border of the thyroid cartilage, and on the other, to the upper border of the hyoid bone, at the posterior aspect. Of some thickness in the centre, it gradually becomes thinner towards the sides, and finally ends in a rounded elastic cord, that intervenes between the extremity of the hyoid bone, and the upper cornu of the thyroid cartilage. The superior laryngeal nerve and artery perforate this ligament, and a synovial membrane is placed between it and the posterior surface of the hyoid bone. In the elastic lateral part of the

ligament will be sometimes found a small ossific nodule (cartilago triticea).

The membrane joining the lower border of the cricoid cartilage to the first ring of the trachea—*crico-tracheal ligament*, resembles the bands joining one ring of the trachea to another.

Crico-tracheal membrane.

*Union of the cricoid and thyroid cartilages.*—These cartilages are joined, in the middle line in front, by the crico-thyroid ligament; and on the side, by a capsular ligament around the small cornu of the thyroid cartilage.

Between cricoid and thyroid cartilages are

The *anterior crico-thyroid ligament* or membrane is yellow in colour, and is formed mostly of elastic tissue. At its centre it is thick and strong, and is attached to the contiguous margins of the cartilages from which it is named; but on the sides the ligament is thin, and leaving the lower border of the thyroid cartilage is continued upwards to the chorda vocalis. Some small apertures exist in this membrane for the passage of small arteries into the larynx. The ligament is partly concealed by the crico-thyroid muscle.

an anterior ligament

The *lateral crico-thyroid*, or *capsular ligament* surrounds the articular surfaces between the side of the cricoid, and the lower cornu of the thyroid cartilage. Its fibres are strongest behind. A *synovial membrane* lines the capsule.

and a lateral joint.

*Articulation between the cricoid and arytaenoid cartilages.*—This articulation allows of most movement, and the surfaces of the cartilages, which are in contact, are retained by a capsule, and possess a synovial sac.

Between cricoid and arytaenoid

The *capsular ligament* is fixed to each cartilage around its articular surface, and one part—*posterior ligament*, is strongest on the inner and posterior aspects. A loose *synovial membrane* is present in the articulation.

is a capsule and sac.

A kind of *capsule*, with a *synovial sac*, unites the apex of the arytaenoid cartilage with the hollowed base of the cartilage (capitulum) of Santorini. Sometimes these cartilages are blended together.

Between arytaenoid and capitulum.

The *ligaments* joining the *thyroid* with the *arytaenoid cartilages* (thyro-arytaenoid) have been already seen in the interior of the larynx (p. 166.).

Between thyroid and arytaenoid.

*Ligaments of the epiglottis.*—A band—*thyro-epiglottidean*—connects the lower part of the epiglottis to the posterior surface of the thyroid cartilage, close to the excavation in

Two ligaments of epiglottis.

the upper border. Some fibrous and elastic tissue — *hyo-epiglottidean ligament* — likewise connects the front of the epiglottis to the hyoid bone.

Constituents of trachea.

**STRUCTURE OF THE TRACHEA.**—The anterior part of the trachea is formed of a series of pieces of cartilage (segments of rings), which are connected together by fibrous tissue. The interval at the back of the tube, between the cartilages, is closed by fibrous membrane, and by muscular fibres and muciparous glands. And the tube is lined by the mucous membrane with a subjacent elastic tissue.

Cartilages. Form.

Peculiarities

are contained in fibrous tissue.

Dissection.

Muscular fibres close trachea behind.

Elastic tissue lines trachea.

**Cartilages.**—The pieces of cartilage vary in number from sixteen to twenty. Each forms an incomplete ring, which occupies about three fourths of a circle; and each is convex forwards, forming the front and sides of the air tube. At the extremities of the trachea, both above and below, these cartilaginous pieces are least constant in size and form; for towards the larynx they increase in depth, whilst the lowest piece of cartilage is shaped like the letter V: at the extremes, also, of the tube, the cartilages may be slit at their ends, or may be blended together. A fibrous tissue is continued from one to another on both aspects, though in greatest quantity externally, so as to incase and unite them, and is extended across the posterior part of the air tube.

**Dissection.**—On removing the fibrous membrane and the muciparous glands from between the cartilages at the back of the trachea, the muscular fibres will appear. After the muscular fibres have been examined, they may be cut through to see the elastic tissue and the mucous membrane.

**Muscular fibres.**—Between the ends of the cartilages is a continuous layer of transverse unstriped fibres, which are attached on the sides to the truncated ends, and the inner surface of the cartilages.\* By the one surface the fibres are in contact with the fibrous membrane and the glands, and by the other with the next structure.

The *elastic tissue* forms a complete lining to the tracheal tube, beneath the mucous membrane; though at the pos-

\* Some fine longitudinal fibres are said to be found superficial to the transverse in some instances (Kramer); they are arranged in scattered bundles, and are attached to the fibrous tissue.—See *Kölliker's Anatomie*, p. 305. (Zweiter Band).



terior part, where the cartilages are deficient, it is gathered into strong longitudinal folds. This layer is closely connected with the mucous membrane covering it.

The *mucous membrane* of the trachea lines the tube, and resembles that of the larynx, with which it is continuous, in being furnished with a columnar ciliated epithelium. Mucous membrane, epithelium, and glands. Connected with this membrane are numerous muciparous compound *glands* of variable size. The largest set are found at the back of the trachea, in the interval between the cartilages, where some are placed beneath the mucous membrane, and others outside the fibrous tissue of that part: the ducts of the last pass forwards between the muscular fibres to the surface of the mucous membrane. Other smaller glands occupy the front and sides of the trachea, being situated on and in the fibrous tissue connecting the cartilaginous rings.

## SECTION XVIII.

### PREVERTEBRAL MUSCLES AND VERTEBRAL VESSELS.

*Directions.*—On the part of the spinal column that was laid aside after the separation of the pharynx from it, the student Deep muscles of spine. is to dissect the deep muscles on the front of the vertebræ.

*Dissection.*—To dissect those muscles, it will be necessary Dissection. to remove the cellular membrane. The muscles are three in number on each side, and are easily distinguished: the largest one, nearest the middle line, is the longus colli; the muscle external to this, which reaches to the head, is the rectus capitis anticus major; and the small muscle, external to the last and close to the skull, the rectus capitis anticus minor. The small rectus muscle is usually injured in cutting through the basilar process of the occipital bone.

The LONGUS COLLI MUSCLE is situate on the side of the Longus colli. bodies of the cervical and upper dorsal vertebræ, and is pointed above, but larger below. It consists of two parts — Origin internal and external, the former of which is vertical, and the latter oblique in direction. The internal part *arises* by two pieces. by fleshy and tendinous processes from the bodies of the two upper dorsal, and two lower cervical vertebræ; and the external piece takes origin from the upper border of the anterior roots of the transverse processes of four cervical



Insertion.

vertebræ (sixth, fifth, fourth, and third). Both parts of the muscle are blended above, and the whole is *inserted* by four slips into the lower border of the bodies of the four upper cervical vertebræ. Some of the lowest fibres of the muscle, those which sometimes extend to the neck of the first rib, are attached separately by tendon to the transverse processes of one or two of the lower cervical vertebræ. In contact with the anterior surface of this muscle is the pharynx. The inner border is at some distance, inferiorly, from the muscle of the opposite side, but, superiorly, only the pointed anterior common ligament of the spine separates the two. The outer border is contiguous to the scalenus, to the vertebral vessels, and to the rectus capitis anticus major muscle.

Parts in contact with it.

Rectus capitis major.  
Origin.

The RECTUS CAPITIS ANTICUS MAJOR is external to the preceding muscle, and is largest at its upper end. Its *origin* is by pointed tendinous slips from the summits of the transverse processes of four cervical vertebræ (sixth, fifth, fourth, and third); and the fibres ascend to be *inserted* into the basilar process of the occipital bone, in front of the foramen magnum. The anterior surface of the muscle is covered by the pharynx, and by the internal carotid artery and the numerous nerves near the base of the skull. This muscle partly conceals the following one. At its insertion the rectus is fleshy, and reaches from the middle line to the temporal bone.

Insertion.  
Connections.

Rectus capitis minor is beneath preceding.

The RECTUS CAPITIS ANTICUS MINOR is a small flat muscle, that *arises* from the transverse process, and partly from the anterior arch (body) of the atlas; and ascends to be *inserted* into the basilar process of the occipital bone, between the foramen magnum and the preceding muscle, and half an inch from its fellow. The anterior division of the suboccipital nerve lies between the borders of this muscle and the rectus capitis lateralis.

Dissection.

*Dissection.*—The small intertransversales will come into view, when the other muscles have been removed from the front and back of the transverse processes. By tracing towards the spine the anterior division of one of the cervical nerves, the muscles will be readily found, for they are placed on the sides of the nerve. After the muscles and nerves have been examined, the tips of the transverse processes may be cut off to lay bare the vertebral artery.

The INTERTRANSVERSE MUSCLES are slender fleshy slips that occupy the intervals between the transverse processes. In the neck there are seven pairs — one for each space. The first pair is between the atlas and the axis, whilst the last is between the last cervical, and the first dorsal vertebra. One set is attached to the anterior, and the other to the posterior tubercles on the tips of the transverse processes. Between the muscles, except in the first two spaces, is the anterior division of a cervical nerve; and beneath the posterior muscle is the other division of the same nerve. In the upper intertransverse space the posterior muscle is often wanting; and, in the lowest space, the muscle of the anterior set is smaller than the others, or it may be absent.

Inter-transverse muscles.  
Number and attachments.

Peculiarities.

*Cervical nerves at their exit from the spinal canal.* — The cervical nerves issue from the spinal canal through the intervertebral foramina, with two exceptions, and bifurcate into an anterior and a posterior trunk.

Cervical nerves in their foramina give

The *anterior division* passes outwards between the intertransverse muscles, and joins the plexuses in the neck (p. 75.).

anterior

The *posterior division* turns to the back beneath the posterior intertransverse muscle, and the other muscles attached to the posterior roots of the transverse processes; here it will be found close to the bone between the articular processes of the vertebra.

and posterior division.

*Peculiarities in first two.* — The first two nerves leave the spinal canal above the posterior arches of the first two vertebrae, and divide at the back of the neck into anterior and posterior trunks.

First two nerves differ

*Anterior division.* — The anterior part of the first or suboccipital nerve has been examined (p. 118). The anterior division of the second nerve, after perforating the membrane between the posterior arches of the first and second vertebrae, is directed forwards, outside the vertebral artery, and beneath the intertransverse muscle of the first space, to join the cervical plexus.

in both anterior and

The *posterior divisions* of the first two nerves are described in the dissection of the back.

posterior divisions.

The *vertebral artery* has been seen at its origin in the neck (p. 72.), and its termination will be described with the vessels of the brain. Entering the foramen in the trans-

Vertebral artery in the foramina

of cervical vertebrae. The transverse process of the sixth cervical vertebra (usually), the artery ascends vertically through the foramina in the transverse processes; and having passed through the aperture in the atlas, the vessel turns backwards on the posterior arch of that bone, and enters the skull through the foramen magnum, after piercing the ligament joining the atlas and the occipital bone. In its course through the foramina, the artery lies in front of the anterior trunks of the cervical nerves, except those of the first and second, the former of which crosses on the inner, and the latter on the outer side of the vessel. The vessel is accompanied by a vein, and a plexus of nerves of the same name. In its course the artery furnishes small twigs to the spinal canal, and the contained cord.

Position to the nerves.

A vein and nerves are with it.

Vertebral vein

ends in subclavian.

Branches.

Plexus of nerves.

The *vertebral vein* commences by small radicles in the occiput, and in the muscles of the back of the neck, and enters the aperture in the transverse process of the atlas, where it sometimes receives a vein through the posterior condyloid foramen of the occipital bone. Accompanying the artery, the vein traverses the apertures in the transverse processes, and ends in the subclavian vein. In its course it receives branches from the internal and external spinal veins; its other branches are described at p. 73.

The *vertebral plexus of nerves* is derived from the inferior cervical ganglion of the sympathetic. The plexus surrounds the artery, and communicates with the spinal nerves as high as the third or fourth.

## SECTION XIX.

### LIGAMENTS OF THE VERTEBRÆ AND CLAVICLE.

*Directions.*—On the remaining part of the spine the ligaments, that connect the cervical vertebræ one to another and to the occipital bone, are to be examined.

Dissection.

*Dissection.*—Separate the cervical from the dorsal vertebræ by disarticulating between the seventh and the first. Then remove altogether the muscles, vessels, nerves, and cellular structure from the vertebræ. By sawing through the occipital bone, so as to leave only an osseous ring bounding posteriorly the foramen magnum, the ligaments between the atlas and the occipital bone can be more easily cleaned.

The COMMON LIGAMENTS attaching together the cervical vertebræ are the same as unite the vertebræ in other parts of the spine, viz. an anterior and a posterior strong ligament; connecting bands between the laminæ and spines; capsular ligaments and synovial membranes between the articulating processes; and an inter-articular ligament between the bodies of the bones.

Common ligaments of a vertebra.

*Directions.*—These ligaments are first to be learnt: their preparation and description will be found with the ligaments of the spine, at the end of the dissection of the thorax. But in opening the spinal canal, to see the ligaments inside it, the arches of the three highest vertebræ should for the present be left untouched.

These ligaments described elsewhere.

SPECIAL LIGAMENTS unite the first two cervical vertebræ one to another and to the occipital bone: some of these are external to, and others within the spinal canal.

Special ligaments

The *ligaments outside the spinal canal* are thin fibrous membranes, that connect the arches of the first two vertebræ in front and behind, and join the atlas with the occipital bone at the same aspects. Capsular ligaments surround the articular surfaces of all the bones, but these will be examined more conveniently after the spinal canal has been opened.

between first two vertebræ and occipital bone,

*a. Union of the atlas with the axis.*—1. The *posterior ligament* (atlo-axoid) is a thin loose membrane, which is attached by the one margin to the posterior arch of the atlas, and by the other to the arch of the axis. Below the superficial layer are some deeper and stronger fibres. 2. The *anterior ligament* unites the anterior parts of the first two vertebræ, in the same manner as the preceding ligament connects their posterior arches. It is thickest in the middle.

posterior and

*b. Union of the atlas with the occipital bone.*—1. The *anterior ligament* (occipito-atloid) is thin and wide, and passes from the surface of the occipital bone, in front of the foramen magnum, to the anterior part of the atlas. The middle part of the ligament, which is fixed to the tubercle on the front of the atlas, is much the thickest. 2. The *posterior ligament* is fixed to the occipital bone behind the foramen magnum, and to the posterior arch of the atlas. It is thin, and is perforated on each side by the vertebral artery, and by the posterior division of the suboccipital nerve.

and anterior

and posterior occipito-atloid.

The *ligaments inside the spinal canal* are peculiar in

Ligaments in-



ternally  
between  
same  
bones.

form, and assist to retain the skull in position during the rotatory and nodding movements of the head. Between the occipital bone and the second vertebra are three strong ligaments — a central one, and two lateral or check ligaments; and, moreover, the odontoid process of the axis is fixed against the anterior arch of the atlas by a strong transverse ligament.

Dissec-  
tion.

*Dissection.*—Supposing the laminæ of the cervical vertebræ to be removed, except from the first three bones, the posterior arches of these vertebræ are to be sawn through internal to their articular processes. Afterwards the ring of the occipital bone that bounds posteriorly the foramen magnum is to be taken away. Lastly, the student should detach the tube of dura mater from the interior of the spinal canal; and on raising, from below, the upper part of the posterior common ligament of the bodies of the vertebræ, the central ligamentous band between the occipital bone and the axis (occipito-axoid) will come into view.

Between  
skull and  
axis is a  
thick  
central  
band.

*a. Union of the occipital bone with the axis.*—1. The *central ligament* (occipito-axoidean) is a strong thick band, which is connected with the posterior ligament of the bodies of the vertebræ, and is rather pyramidal in form, with the base uppermost. Above, it is attached to the basilar process on the cranial aspect, and near the margin of the foramen magnum, extending as far on each side as the insertion of the check ligaments. From this spot it descends over the odontoid process, and, becoming narrower, is inserted into the transverse ligament of the atlas, and into the body of the axis. Occasionally a bursa is found between the transverse ligament of the atlas, and the superficial fibres of the occipito-axoidean ligament which are continued to the second vertebra.

Dissec-  
tion.

*Dissection.*—After the removal of the occipito-axoidean ligament, the following check ligaments will be partly seen, together with the transverse ligament. A band of fibres is to be defined, that passes upwards and downwards from the transverse ligament; but the upper offset may be cut through for the purpose of seeing the check ligaments.

And two  
lateral or  
check  
liga-  
ments.

2. The lateral *odontoid* or *check ligaments* are two strong bundles of fibres, one on each side: each is attached by one end to the rough side of the head of the odontoid process, and by the other to a depression on the inner surface of the



condyle of the occipital bone. These ligaments are covered by the occipito-axoidean band, and diverge from a central point to the sides; their upper fibres are short and almost horizontal, and the lower are longer and oblique.

Between the lateral bands there is a central *odontoid ligament*, that connects the tip of the odontoid process to the margin of the basilar process of the occipital bone. With a central band.

*b. Union of the atlas with the axis.*—The *transverse ligament* of the atlas is a flat, strong, arched band behind the odontoid process, which is attached on each side to a tubercle below the inner part of the articular process of the atlas. To fix odontoid process there is a This ligament is widest in the centre, and at this spot it has a band of longitudinal fibres connected with its upper and lower margins, so as to produce a cruciform appearance: of these bands, the upper one is inserted into the basilar process, and the lower one into the body of the second vertebra. transverse ligament, Its surface towards the cord is concealed by the occipito-axoid ligament. This ligament fixes firmly the odontoid process of the second vertebra against the anterior arch of the atlas, confining it in a ring.

When the transverse and check ligaments are cut through, the tip of the odontoid process will be seen to have two cartilaginous surfaces; one in front where it touches the atlas, the other at the opposite aspect, where it is in contact with the transverse ligament. Two *synovial membranes* facilitate the movements of the odontoid process, one being between that piece of bone and the atlas, and the other between it and the transverse ligament. articular surfaces, and two synovial membranes.

*Union of the articular surfaces.*—*a.* The articular surfaces of the occipital bone and atlas are surrounded by a capsular ligament of scattered fibres, which is strongest externally and in front. When the joint is opened, the condyle of the occipital bone will be seen to look somewhat outwards, whilst the hollowed surface of the atlas has an opposite direction. A loose *synovial membrane* is placed between the bones. *b.* The articular surfaces of the first two vertebræ are enclosed on each side by a capsule, which is stronger in front than behind. On opening the joint, the surfaces of the bones in contact will be seen to be almost horizontal. On each side there is a separate loose *synovial membrane*. Capsule and synovial sac to articular surfaces.

Joint at  
sternal  
end of  
clavicle.

**STERNO-CLAVICULAR ARTICULATION.**—The internal end of the clavicle is received on a fibro-cartilage, and is retained in position by a capsular ligament, by a band to the first rib, and by another between the ends of the two clavicles.

Dissec-  
tion.

*Dissection.*—For the examination of the ligaments in the sterno-clavicular articulation, take the piece of the sternum that was laid aside for that purpose; and should the ligaments have become dry, they ought first to be moistened for a short time. The several ligaments will appear after the removal of the cellular membrane.

Capsular  
liga-  
ment.

*Capsular ligament.*—This a thin membranous expansion, that contains the articular ends of the bones, and the fibro-cartilage. It is attached near the articular surface of each bone, and is thinner before than behind. Sometimes the stronger fibres, that exist in front and at the back, are described as separate ligaments.

Inter-  
clavicu-  
lar,

The *interclavicular ligament* extends above the sternum, between the ends of the clavicles. The fibres do not cross in a straight line, but dip into the hollow between the clavicular bones, and are connected with the upper part of the sternum.

and cos-  
to-clavi-  
cular li-  
gament.

The *costo-clavicular ligament* is a short strong band of oblique fibres intervening between the first rib and the clavicle. Inferiorly it is fixed to the upper surface of the cartilage of the first rib, and superiorly to a tubercle on the under surface of the clavicle near its sternal end. The subclavius muscle is in front of the ligament. Sometimes the clavicle touches the rib, and is provided with an articular surface and a synovial membrane at that spot.

Fibro-  
carti-  
lage.

The *interarticular fibro-cartilage* will come into view by cutting the ligaments before described, and raising the clavicle. It is flat, and almost circular in form, but is thicker at the circumference than the centre. By its upper surface the cartilage is united to the head of the clavicle, which is imbedded in it; and by the opposite surface it is connected with the cartilage of the first rib. At its circumference it joins the capsule of the joint. Sometimes there is an aperture in the centre of the cartilage.

Two syn-  
ovial  
mem-  
branes.

Two *synovial membranes* are present in the articulation, one being on each side of the fibro-cartilage. The sac in contact with the sternum is looser than that touching the clavicle.

## CHAPTER II.

## DISSECTION OF THE BRAIN.

## SECTION I.

## MEMBRANES AND VESSELS.

DURING the examination of the membranes, the vessels, and the nerves, the brain is to be placed upside down, resting in the coil of a cloth which supports it evenly. Position of the brain.

MEMBRANES OF THE BRAIN.—The coverings of the brain (meninges) are three in number, viz. dura mater, pia mater, and arachnoid membrane. Three meninges. The dura mater is a firm, fibrous investment that supports parts of the brain, and serves as an endosteum to the bones. The pia mater is the most internal layer, and is very vascular. And the arachnoid is a thin serous sac, which is situate between the other two.

Besides enveloping the brain, these membranes are prolonged on the cord into the spinal canal, and will be noticed in the dissection of that part. The description of the dura mater will be found at p. 10. Dura mater.

The ARACHNOID is a thin serous membrane, which lines the inner aspect of the dura mater\*, and is reflected over the pia mater and the brain. Around the vessels and nerves, that intervene between the skull and the brain, the membrane forms sheaths, which extend a short distance into the several apertures, and then become continuous with the parietal or cranial portion. Like other serous membranes, it forms a sac which contains a lubricating moisture; and it consists of a parietal and a visceral part. Arachnoid membrane.

The *parietal* part is inseparably united to the inner surface of the dura mater, giving to it a smooth and polished aspect, and is continued in the same manner over the pieces of that membrane that project between the different portions of the brain. Parietal part.

\* The existence of a distinct parietal part to this membrane is denied by Kölliker, *Mikroskopische Anatomie*, p. 489. (Zweiter Band).

Visceral  
part is  
not close  
to brain,

The *visceral* part covers the encephalon loosely, especially at the under surface, and beneath it there is a considerable interval (subarachnoid space). When it is traced over the brain, the following is the disposition of the serous membrane. On the upper or convex surface of the brain the membrane passes from one convolution to another, without dipping into the intervening hollows; but it lines the great median fissure as low as the extent of the falx. On the lower or under surface of the cerebral mass the arachnoid covers the anterior lobes, and sinks also into the median fissure: but farther back there is a space between it and the brain. Still more posteriorly the serous membrane is closely connected to the pons and to the under surface of the cerebellum; but between the hemispheres of the little brain there is another space beneath it, similar to that at the under part of the cerebrum.

hollow  
beneath,

varies at  
spots;

it is the  
sub-  
arach-  
noid  
space.

The *subarachnoid space*, or the interval between the arachnoid membrane and the pia mater, is larger in one spot than another, and contains more or less fluid, that has been named cerebro-spinal. This space is largest in the fissure between the hemispheres both of the cerebrum and the cerebellum, and at the under part of the great brain about its middle. If the arachnoid covering is removed from the fissure between the hemispheres of the cerebellum, the aperture of the fourth ventricle will be perceived, by which the cavity in the interior of the brain communicates with the subserous space both of the encephalon and of the spinal cord.

Pia ma-  
ter

sends  
pieces  
into the  
brain;

The *PIA MATER*, or the vascular covering of the brain, closely invests the different parts of the cranial mass, and dips into the fissures, as well as into the hollows between the convolutions and laminae. Besides covering the exterior of the brain, it sends processes into the interior to supply vessels to the walls of the enclosed spaces: thus, one penetrates into the cerebrum below the corpus callosum, and is named velum interpositum; and two vascular fringes project into the fourth ventricle, and are known as the choroid plexuses of that ventricle.

it is a  
net-work  
of blood-  
vessels.

This membrane is a net-work of vessels, and is constructed of the minute ramifications of the arteries, before they enter the substance of the brain, and of the veins that issue from



the cerebral substance; whilst the intervals between the vessels are closed by cellular tissue, so as to form a continuous membrane. From the under surface of the pia mater proceed numerous fine vessels for the nutrition of the brain.

*Vessels and nerves.*—The arachnoid membrane has but few vessels, whilst the pia mater is almost entirely composed of vessels and nerves. The arachnoid is considered to be nerveless; but the pia mater is largely supplied by the offsets of the sympathetic, that accompany the blood vessels at the base of the brain (p. 22.). Bochdalek has also described offsets to it from some cranial nerves.

*Dissection.*—To follow out the arteries, let the brain remain upside down, and let the arachnoid membrane be removed from the vessels that are seen on the surface. First, the two arteries that lie in the median fissure of the great brain may be defined; next, the artery that passes outwards transversely between the two lobes of the brain; and, lastly, a vessel that bends backwards along the inner part of the great brain (cerebrum). One artery is seen ramifying on the upper (in the present position) surface of the little brain, and another is to be followed to the opposite surface.

*Divisions of the brain.*—Before entering into the detail of the anatomy of the arteries, the different divisions of the brain, and the larger parts that are seen on its under-surface, may be mentioned shortly.

The cranial or encephalic mass of the nervous system consists of cerebrum or great brain, cerebellum or small brain, and pons and medulla oblongata. Each of these parts has the following situation and subdivisions:—

The medulla oblongata, or the upper end of the spinal cord, lies in the groove between the halves of the small brain, and is divided into two symmetrical parts by a median fissure. To each half some of the cranial nerves are united.

The pons Varolii is situate in front of the medulla oblongata, and is marked along the middle by a groove, which indicates its separation into two halves. In front of it are two large processes (crura cerebri) that pass to the great brain; on each side it is united to the small brain by a

Vessels  
and  
nerves.

Dissec-  
tion of  
the ves-  
sels.

Outline  
of cranial  
mass.

Upper  
part of  
spinal  
cord.

Pons  
Varolii

and its  
crura.



similar white mass (*crus cerebelli*); and behind it is the enlarged upper part of the cord.

Cerebellum.

The cerebellum, or the small brain, is divided into two halves by a median fissure, and each half will be subsequently seen to be subdivided into lobes.

Cerebrum

The cerebrum, or the large brain, is also divided into two halves by a longitudinal fissure in the middle line. Each half is further subdivided into anterior, middle, and posterior lobes. Between the anterior and the middle lobe is the fissure of Sylvius, but the limit between the middle and the posterior is an imaginary line corresponding to the anterior part of the small brain. In the centre of the cerebrum, between the hemispheres and in front of the pons, are several small bodies that will be afterwards enumerated.

and its great divisions.

Arteries of the brain.

**ARTERIES OF THE BRAIN.**—The brain is supplied with blood by the two vertebral, and the two internal carotid arteries.

Vertebral

The *vertebral artery* is a branch of the subclavian artery, and enters the spinal canal by piercing the membrane between the atlas and the occipital bone. Then ascending to the brain, round the side of the medulla oblongata, the artery enters the skull through the foramen magnum, and is blended with its fellow in one trunk (*basilar*) at the lower border of the pons. As the vessel winds round the upper part of the cord, it lies between the roots of the ninth and suboccipital nerves; but it is afterwards internal to the ninth.

ends in basilar,

winds round medulla.

Branches

*Branches.*—Between its entrance into the spinal canal and its termination, each artery furnishes offsets to the spinal cord, to the dura mater, and to the cerebellum.

to spinal cord,

anterior and

1. The *posterior spinal branch* is of inconsiderable size, and arises opposite the posterior part of the cord: it descends along the side of the cord, behind the nerves, anastomosing with its fellow, and with branches that enter by the inter-vertebral foramina.

posterior,

2. The *anterior spinal branch* is as small as the preceding, and is an offset opposite the front of the spinal cord. This small branch joins the corresponding twig of the opposite side, and the resulting vessel is continued along the middle of the cord on its anterior aspect.

of dura mater.

3. The *posterior meningeal artery* leaves the vertebral

trunk opposite the foramen magnum, and ramifies in the dura mater lining the fossæ of the occipital bone.

4. The *inferior cerebellar artery* (posterior) is distributed to the under surface of the cerebellum. Taking origin from the end of the vertebral, or from the basilar artery, this branch winds backwards round the side of the medulla, between the pneumo-gastric and spinal accessory nerves, and enters the median fissure of the cerebellum. Directed on-wards along the fissure, the artery reaches the upper surface of the cerebellum, and there anastomoses with the superior cerebellar artery. A branch of this vessel ramifies over the under surface of the cerebellum, and ends externally by anastomosing with the upper cerebellar artery. As the vessel lies by the side of the aperture of the fourth ventricle, it gives a small offset to the choroid plexus of that cavity.

Branch  
to the  
under  
part of  
cerebel-  
lum.

The *basilar artery* is the vessel resulting from the union of the two vertebral arteries. It reaches from the lower to the upper border of the pons, and ends at the last spot by dividing into two branches (posterior cerebral) for the cerebrum. The vessel touches the basilar process of the occipital bone, from that circumstance receiving its name, and corresponds to the median groove of the pons. On each side of, and almost parallel to it is the sixth nerve.

Basilar  
artery.  
Extent  
and

situa-  
tion.

*Branches.* — Besides the terminal branches mentioned above, the artery supplies transverse offsets to the pons and to the under part of the cerebellum, and a large branch to the upper surface of the cerebellum.

Branch-  
es :

1. The *transverse arteries* of the pons are four or six small twigs, that are named from their direction, and are distributed to the substance of the pons. One of these gives an offset to the internal auditory meatus along the seventh nerve. Resembling most this set of branches is the following artery, the *inferior cerebellar* (anterior): this arises from the basilar trunk, and is directed outwards to the under-surface of the cerebellum, at the anterior part, on which it is distributed.

Trans-  
verse to  
the pons

and in-  
ferior ce-  
rebellar.

2. The *superior cerebellar artery* is derived from the basilar so near its termination, that it is often described as one of the final branches of that vessel. Its destination is the upper aspect of the cerebellum, to which it is directed backwards over the third nerve and the crus cerebri, but

Superior  
cerebel-  
lar.

parallel to the fourth nerve. On the upper surface of the cerebellum the artery spreads out in branches, and its ramifications anastomose with the vessel of the opposite side, and with the inferior cerebellar artery. Some twigs of this vessel enter the piece of the pia mater (*velum interpositum*), that projects into the posterior part of the cerebrum.

Posterior  
cerebral  
artery;

3. The *posterior cerebral artery* takes on each side a backward course, similar to that of the preceding artery, but separated from it by the third nerve. The vessel is then inclined to the posterior lobe of the cerebrum, at its inner side, and divides into many branches. Some of these supply the under part of the posterior lobe, whilst others turn upwards both on the outer and inner aspects of the back of the hemisphere, and anastomose with the other cerebral arteries. Its branches are the following:—

its offsets  
are

commu-  
nicating  
and cho-  
roid.

Numerous small long branches leave it close to its origin, and enter the base of the brain between the *crura cerebri* (posterior perforated spot). Soon afterwards the vessel is joined by a small straight branch (posterior communicating) from the internal carotid artery. Lastly, it furnishes a small *choroid* artery to the fold of pia mater that projects into the cerebrum: this small branch winds round the *crus cerebri*, and is transmitted between the *crus* and the hemisphere of the cerebrum to the *velum interpositum* and the choroid plexus.

Part of  
brain  
supplied  
by ver-  
tebral  
arteries.

From the foregoing examination of the branches of the vertebral arteries, and of the trunk (*basilar*) that continues them onwards, it appears that about half the encephalon—viz. the medulla oblongata, the pons, the cerebellum, and the posterior third of the cerebrum—receives its blood through those branches of the subclavian arteries.

Internal  
carotid

ends in  
cerebral  
arteries.

The INTERNAL CAROTID ARTERY terminates in the brain by supplying branches to its remaining two thirds, or to the anterior and middle lobes. Having passed through the space of the cavernous sinus (p. 21.), the vessel emerges on the inner side of the anterior clinoid process, and divides at the inner end of the fissure of Sylvius into anterior cerebral, middle cerebral, and posterior communicating arteries. At the base of the brain the carotid artery lies between the second and third nerves, but nearest the former.

Branch-  
es.

*Branches.*—In the skull the carotid artery supplies the

ophthalmic artery, before it ends in the following terminal branches to the cerebrum.

1. The *anterior cerebral artery* supplies the inner part of the cerebral hemisphere. The vessel of each side is directed forwards to the median fissure between the hemispheres; and as the two are about to enter it, they are united by a short thick artery, the *anterior communicating*. Each artery then runs forwards in the fissure, and bends round the anterior part of the corpus callosum, so as to be placed on its upper aspect in the natural position of the brain. Still continuing backwards nearly to the posterior extremity of the hemisphere, the vessel gives off numerous branches, which anastomose with the other cerebral arteries. It supplies other branches, thus:—

Anterior cerebral supplies inner part of hemisphere; communicating artery

Near its commencement the artery furnishes many small branches to the part of the brain contiguous to the inner end of the fissure of Sylvius (anterior perforated space); and it distributes also some branches to the under part of the anterior lobe.

its off-sets.

2. The *middle cerebral artery* is the largest offset of the internal carotid, and supplies the outer side of the hemisphere. Passing outwards in the fissure of Sylvius, the artery divides in it into many large branches that issue at the outer end of that groove, and spreading over the external aspect of the hemisphere of the cerebrum, inosculate with the other two cerebral arteries at the front, the back, and the upper part of the brain. Only the remaining fine offsets require notice:

Middle cerebral artery

ends in outer part of hemisphere.

A set of small branches arises at the inner end of the fissure of Sylvius, and enter the cerebral substance through the part called locus perforatus anticus.

Offsets.

3. The *posterior communicating artery* is a small twig that is directed backwards parallel to the third nerve, and on its inner side, to join the posterior cerebral artery (of the basilar) near the pons.

Posterior communicating.

4. The *choroid artery* (anterior) is small in size, and arises either from the trunk of the carotid, or from the middle cerebral artery. It passes backwards on the outer side of the preceding, and finds its way between the hemisphere and the crus cerebri to the choroid plexus of the lateral ventricle.

Choroid artery.

*Circle of Willis.*—This term has been applied to the chain

Circle of Willis;



vessels  
that take  
a share  
in it,

and the  
free inos-  
culation  
between  
them.

Veins of  
the  
brain.

Dissec-  
tion.

Care to  
be taken  
in re-  
moving  
pia ma-  
ter.

of communications between the arteries at the base of the brain; for the vessels of the brain are united freely both on their own side and across the middle line, and give rise to an arterial circle. On each side this circle is formed by the trunk of the internal carotid, giving forwards the anterior cerebral, and backwards the posterior communicating artery. In front it is constructed by the converging anterior cerebral, and the anterior communicating artery; and behind, by the bifurcation of the basilar trunk into the posterior cerebral arteries. In the area of the circle lie the several parts of the brain that correspond to the floor of the third ventricle. The complete inosculation between the cranial vessels, in the circle of Willis, allows at all times a free circulation of blood through the brain, even though a large vessel on one side should be obstructed.

The VEINS of the brain enter the sinuses of the dura mater, instead of uniting into trunks that are companions to the arteries.

*Dissection.*—The pia mater and the vessels are now to be stripped from the brain, and the origin of the cranial nerves to be defined. Over the greater part of the cerebrum, the pons, and the medulla, the pia mater is detached with tolerable facility by using two pair of forceps; but over the cerebellum the membrane adheres so closely that it will require some care to remove it without tearing the substance of the brain. In clearing out the fissure between the halves of the cerebellum on the under surface, the membrane that bounds on each side the opening of the fourth ventricle will probably be taken away. The student should therefore observe the position and size of that opening between the back of the medulla oblongata and the inferior vermiform process. When the surface has been cleaned, the brain is to be replaced in the spirit till it is hardened.

## SECTION II.

### ORIGIN OF THE CRANIAL NERVES.

Origin THE cranial nerves take origin from the encephalon, with one exception (spinal accessory), and leave the skull through apertures in that bony case.



The origin of a nerve is not determined by the place at which it appears on the surface of the brain, for fibres or roots may be traced deeply into the nervous substance. Each nerve has, therefore, a superficial or apparent, and a deep or real origin in the encephalon.

Respecting the superficial attachment to the brain there cannot be any doubt; but respecting the deep origin there is much difference of opinion, in consequence of the difficulties attending any investigation. When the roots are followed into the encephalon, they are found to be connected with masses of grey substance, which Stilling has named, in many instances, nerve nuclei.\*

The cranial nerves may be regarded either as nine or twelve pairs, according to the mode of classifying them. Those anatomists, who take the smaller number, include in one nerve all the trunks contained in the same aperture of the skull: this may be instanced in the eighth nerve, which consists of three trunks in the foramen lacerum jugulare. But those who enumerate twelve nerves, consider each of the three trunks of the eighth nerve before mentioned, and all other trunks issuing from the encephalon, to constitute a separate cranial nerve, notwithstanding that it may be combined with others in its foramen of exit.

The nomenclature of the several nerves has a three-fold origin: Thus, the designation may be numerical, as first, second, third, and so forth, and this mode of naming applies to all and is the one generally used. But a second name is obtained, by a few nerves, from the parts to which they are supplied; as instances of this the terms hypo-glossal, pneumogastric, may be taken. And a different appellation is given to others, in consequence of the function conferred on the part to which they are distributed, as the terms auditory and olfactory express. In this way two names may be employed, almost indifferently, in referring to a nerve:—one being numerical, the other local or functional.

The FIRST OR OLFACTORY NERVE (olfactory process) is very soft and pulpy, being destitute of a neurilemma; and it may be considered an advanced part of the brain, for it has both grey substance and white fibres in its composition, like the cerebrum.

The olfactory process is a flat-looking band, wider at each

\* The statements of Stilling concerning the deep origin are here adopted, as his inquiries are the most complete, but many will probably require modification.

lies on  
anterior  
lobe,

end than in the middle, which is lodged in a sulcus on the under aspect of the anterior lobe of the cerebrum, and is kept in position by the reflection of the arachnoid membrane over it. When the so-called nerve is raised from its sulcus, it may be seen to be prismatic in form, the apex of the prism being directed downwards (in this position).

forms  
olfactory  
bulb,

Anteriorly, the nervous substance swells into the olfactory bulb, a mass of grey matter, that rests on the ethmoid bone, and distributes nerves to the nose. Posteriorly, the olfactory process is connected to the cerebrum by three roots of origin, external, internal, and middle.

has  
external

The *external* or *long root* is a slender white band, which passes along the outer part of the anterior perforated space, and across the fissure of Sylvius, and disappears by sinking into the substance of the middle lobe of the cerebrum.

internal  
and

The *internal* or *short root* is also white and delicate, and comes from the inner part of the anterior lobe of the cerebrum.

middle  
root.

The *middle* or *grey root* is connected with a conical elevation at the posterior part of the sulcus which lodges the nerve.

Deep  
origin.

*Deep origin.*—The external root is said to be connected with the corpus striatum and the anterior commissure, and with the white matter covering the end of the hippocampus major. The inner root joins a band of white fibres connected with a convolution (gyrus fornicatus) to be afterwards examined. And the middle root is continuous with the grey matter of the convolutions.

Optic  
nerve,

The SECOND OR OPTIC NERVE is the largest of the cranial nerves, except the fifth, and appears as a flat band on the crus cerebri. Anteriorly the nerves of opposite sides are united in a commissure. The part of the nerve posterior to the commissure is named optic *tract*; but the part beyond the commissural union, which is round and firm from being invested by a neurilemmar sheath of dura mater, is called optic *nerve*. The destination of the nerve is to the eyeball.

part call-  
ed tract,

The *tract* is the flattened part of the nerve, winding round the peduncle of the cerebrum, which is destitute of neurilemma. In front it ends in the commissure, and behind it splits into two parts at its attachment to the brain. As the tract reaches forwards it crosses the crus cerebri, to which it is attached by its outer or anterior edge; and in front of that

part,  
nerve.  
Tract  
of the  
nerve

peduncle it is placed between the locus perforatus anticus, on the outside, and the tuber cinereum, on the inside, but whether it receives filaments from one or both of those bodies is uncertain.

The *commissure* (chiasma) of the optic nerves is somewhat of a square shape, and lies on the olivary eminence of the sphenoid bone, within the circle of Willis. It is placed in front of the tuber cinereum; and passing beneath it (in this position of the brain) is the thin lamina cinerea. In the commissure there is a partial crossing of the fibres of the nerves after this manner;—the outer fibres of each nerve, few in number, are continued straight to the eyeball of the same side, but the greater part of its fibres decussate,—those of the right nerve being continued to the left, and *vice versâ*, and enter the eye of the opposite side. At the front and back of the commissure are other transverse fibres: the posterior are continued through the optic tracts back to the brain, without entering the eyes; and the anterior are prolonged through the part of the nerve in front of the commissure to the eyeballs, but have not any connection with the brain.

Its commissure.

Situation and structure.

Arrangement of fibres.

The *origin* of the nerve will be afterwards seen to come from two of the corpora quadrigemina (nates and testis of one side), and from the optic thalamus and the corpora geniculata.

Origin from cerebrum.

The THIRD NERVE, muscular nerve of the eyeball, is round and firm, and is attached to the inner aspect of the cerebral peduncle, near the locus perforatus, and close in front of the pons Varolii.

Origin of third nerve is

*Deep origin.*—The fibres of the nerve pierce the peduncle, passing through the locus niger, and enter a mass of gray substance in the floor of the aqueduct of Sylvius.\*

deep in crus cerebri.

The FOURTH or TROCHLEAR NERVE cannot be followed backwards, at present, to its origin. It is the smallest of the cranial nerves, and springs from the valve of Vieussens, over the fourth ventricle. The nerve appears between the cerebrum and the cerebellum, on the side of the crus cerebri,

Origin of fourth nerve from cerebellum,

\* The origin of this nerve, and of the others as far as the eighth, is taken from the following work of Stilling, *Untersuchungen über den Bau des Hirnknötens*.

and is then directed forwards to enter an aperture in the tentorium cerebelli, near the posterior clinoid process.

and  
Sylvian  
aque-  
duct.

*Deep origin.* — In entering the valve of Vieussens, the nerves of opposite sides cross. Each then divides into two parts : one (anterior) enters a nucleus of gray matter on the side of the aqueduct of Sylvius ; the other (posterior), a nucleus (upper trigeminal), near the top of the fourth ventricle, and in front of the prolongation of the gray matter of the locus cæruleus.

Fifth  
nerve  
has two  
roots.

The FIFTH OR TRIGEMINAL NERVE is the largest cranial nerve, and consists of two parts, large and small. This nerve resembles a spinal nerve, in possessing two roots, ganglionic or sensory, and aganglionic or motor, which are blended beyond the ganglion.

Origin  
from  
pons.

The nerve is attached to the side of the pons Varolii, nearer the upper than the lower border. The small or aganglionic root is highest, and is separated from the other by two or three of the transverse fibres of the pons. Both roots pass outwards, through an aperture in the dura mater, above the petrous part of the temporal bone, where they are blended in the peculiar manner stated in p. 20.

near  
floor of  
fourth  
ventri-  
cle,  
begin-  
ning  
of the  
large  
root,

*Deep origin.* — Both roots penetrate the fibres of the pons, and are connected with nuclei near the floor of the fourth ventricle.

The *large root* divides into two parts near the mass of gray matter called locus cæruleus (p. 237.). One of these bends downwards to the restiform body. The other, which is smaller, arises from the locus cæruleus, and from the gray matter near it (upper trigeminal nucleus) which the lower part of the trochlear nerve enters ; from the gray substance in the floor of the fourth ventricle, near the hypoglossal nucleus ; and from a deeper nucleus, *lower trigeminal*, opposite the lower border of the pons, within the fibres continued from the lateral tract of the medulla.

and of  
small.

The *small root* begins with the fourth nerve in the *upper trigeminal* nucleus, which is in front of the prolongation upwards from the locus cæruleus, and anterior to the floor of the fourth ventricle.

Origin  
of sixth  
nerve.

The SIXTH NERVE, abducent nerve of the eyeball, springs from the pyramidal body, close to the pons, and sometimes from the lower part of the pons.

Arises  
from  
fourth  
ventri-  
cle.

*Deep origin.* — The fibres of the nerve bend backwards, through the medulla oblongata, to a nucleus in the floor of the fourth ventricle, whose position is on the outer part of the fasciculus teres, and on a level with the anterior fossa. See Anatomy of Fourth Ventricle.



The SEVENTH CRANIAL NERVE (Willis) appears at the lower border of the pons, near where this is joined by the restiform body. It consists of two distinct trunks, facial and auditory; the former being the motor nerve of the face, and the latter the special nerve for the organ of hearing.

Seventh  
nerve  
has two  
parts.

The *facial nerve* (portio dura, seventh nerve, Soemmerring) is firm and round, and smaller than the auditory, internal to which it is placed. It issues from the lateral tract of the medulla, close to the pons, and is connected with the lower border of the pons.

Origin  
of the  
facial.

The facial nerve receives a small accessory band of fibres that is intermediate between it and the auditory (intermediate portion of Wrisberg); it is then applied to the auditory nerve, and with it enters the internal meatus.

Small  
accessory  
piece.

The *auditory nerve* (portio mollis, eighth nerve, Soemmerring) has a surface attachment to the floor of the fourth ventricle, and the restiform body. The nerve is very soft, for it obtains its neurilemma, and thereby consistence, only in the meatus auditorius.

Auditory  
part.

*Deep origin.*—The *facial nerve* penetrates to the floor of the fourth ventricle, and arises from the same nucleus as the sixth nerve. The *auditory nerve* has a superficial connection with the white transverse fibres that issue out of the median groove in the floor of the fourth ventricle. But it is connected deeply with the lower end of the gray mass, called locus cæruleus, by means of many fibres, that penetrate the upper part of the restiform body, and the lower part of the pons. It is said by some to be joined with the crus cerebelli by a fasciculus of fibres. Stilling notices gray matter in connection with its fibres, as these penetrate the pons Varolii.

Deep  
origin of  
facial;  
of audi-  
tory.

The EIGHTH CRANIAL NERVE (Willis) is placed along the side of the medulla oblongata, and consists of three distinct trunks, glosso-pharyngeal, pneumo-gastric, and spinal accessory: the names of the two first indicate their destination, whilst the last joins the pneumo-gastric, and supplies some muscles.

Eighth  
nerve  
has three  
parts.

a. The *glosso-pharyngeal nerve* (ninth nerve, Soemmerring) is the smallest of the three, and is situate highest. Its apparent origin is by three or more fibrils, which penetrate the fibres of the lateral tract, close to the facial nerve.

Origin of  
glosso-  
pharyn-  
geal,

b. The *pneumo-gastric* or *vagus* (tenth nerve, Soemmerring) is connected with the lateral tract of the medulla, below

vagus,



the glosso-pharyngeal nerve, by a series of filaments that, collected at first into bundles, are finally gathered into one flat band.

*c. The spinal accessory nerve* (eleventh nerve, Soemmerring) consists of two parts — accessory to the vagus, and spinal.

The *accessory* part is of small size, and arises by fine filaments in a line with the roots of the vagus, as low as the first cervical nerve. Finally this fasciculus throws itself into the pneumo-gastric nerve outside the skull. (See p. 116.)

The *spinal* part is firm and round, like the third or the sixth nerve, but only a small piece of it can now be seen. It takes origin, by a number of fine filaments, from the lateral surface of the cord near the fissure in this position, as low as the sixth cervical nerve. Along the side of the cord it lies between the ligamentum dentatum and the posterior roots of the spinal nerves, with the upper of which it may be sometimes connected; and it finally enters the skull by the foramen magnum.

All three of the nerves converge to a spot below the crus cerebelli, where they rest on a small lobe of the cerebellum (flocculus). From that spot they are directed outwards to the foramen lacerum jugulare (p. 20.).

*Deep origin.*—The fibres of the nerves pierce the medulla, and each nerve, except the spinal part of the last, takes origin, according to Stilling\*, from a special nucleus at the back of the medulla oblongata, and near the lower angle of the fourth ventricle.

The *nucleus* of the *glosso-pharyngeal* nerve and that of the *vagus* are in a line, one above another, outside the fasciculus teres. See of glosso-pharyngeal. the Anatomy of the Fourth Ventricle, p. 237.

The *accessory* part of the spinal accessory enters a nucleus, rather below that of the vagus, which corresponds to the posterior horn of the gray substance of the cord. The *spinal* part of the nerve pierces at intervals the lateral column of the cord, and its roots are connected with a gray external projection near the base of the anterior cornu of the gray crescent of the cord.

The NINTH OR HYPO-GLOSSAL NERVE of Willis (twelfth nerve, Soemmerring) is placed on the front of the medulla oblongata, and issues by a series of filaments from the sulcus between the pyramidal and olivary bodies, in a line with the anterior roots of the spinal nerves.

\* Consult his treatise, *Ueber den Bau der Medulla oblongata*.

The filaments of origin unite into two bundles, which separately pierce the dura mater, and do not become blended together till they are outside the cranial aperture. Origin from medulla.

*Deep origin.*—The filaments of this nerve are traced to a nucleus in the floor of the fourth ventricle, between the groove of the middle line and the nuclei of the glosso-pharyngeal and vagus nerves, which corresponds to the lower part of the fasciculus teres. Deep origin from fourth ventricle.

### SECTION III.

#### MEDULLA OBLONGATA AND PONS VAROLII.

THE medulla oblongata and the pons are interposed between the spinal cord and the brain proper; and in these bodies the elements of the cord are re-arranged and increased in volume before entering the cerebrum and the cerebellum.

*Directions.*—On a single brain the student may ascertain nearly all the anatomy of the parts composing the medulla and the pons; but if he can procure one hardened specimen of the medulla and the pons united, and another of a vertical section through those same bodies, his knowledge will be much more perfect. Directions.

*Position.*—The brain is to remain in the position in which it was placed during the examination of the nerves and the vessels. Position of the part.

THE MEDULLA OBLONGATA is the upper dilated part of the spinal cord which is contained in the cranium. Its limit is the lower border of the pons in one direction, and the level of the upper margin of the atlas in the opposite direction. This part of the cord is pyramidal in form, and measures about one inch and a quarter in length, half an inch in thickness, and three quarters of an inch in breadth at its widest part. Upper part of spinal cord. Situation and form.

The larger part or the base of the medulla joins the pons, the transverse fibres of the latter marking its limit; and the apex is blended with the cord at the spot before mentioned. The anterior surface is irregularly convex, and is in contact with the hollowed basilar process of the occipital bone. The opposite surface is somewhat excavated superiorly, where it forms the floor of the fourth ventricle, and rests in the Base. Apex. Surfaces.

fissure between the halves of the cerebellum. On the posterior aspect there are not any cross fibres of the pons, as in front, to mark the extent of the medulla.

Division  
into  
halves by  
fissures.

The medulla oblongata is divided into halves by a median fissure in front and behind. The fissures are in a line with those along the cord, and their extent is influenced by the cross fibres before alluded to on the surface; for whilst the anterior one ceases at the pons in a dilated part (foramen cæcum), the posterior is prolonged behind the pons, and into the groove in the floor of the fourth ventricle.

Compo-  
nents of  
each  
half.

Each half of the medulla is constituted of the three segments of the spinal cord, which are continued into it; and indications of these are still to be seen on the surface, though the names are altered, and the fibres differently arranged. Thus at the middle line in front is the anterior pyramid corresponding to the anterior column; at the middle line behind the restiform body, continuous with the posterior column; and between these are the fibres of the lateral tract, with an oval projecting body (corpus olivare), on their inner side.

Anterior  
pyramid  
is most  
internal,

*a.* The *anterior pyramid* is the most internal eminence, and receives its name from its form and position. Situate on the side of the median fissure, it is internal to the olivary body, from which it is separated by a slight groove. Inferiorly, the pyramid is continuous with the anterior column of the cord, and is also connected internally with some decussating fibres across the anterior median fissure (decussation of the pyramids). Enlarging as it ascends, this body enters the pons, but, before disappearing beneath the transverse fibres, it is somewhat constricted and rounded.

and is  
joined  
internal-  
ly by  
fibres.

Lateral  
tract

*b. Lateral tract and olivary body.*—The *lateral tract* (funiculus lateralis), continuous with the lateral column of the cord, fills the interval between the anterior pyramid and the restiform body; but its width at the surface is not the same throughout. Opposite the lower part of the medulla oblongata, it is equal in size to each of the other constituent bodies before and behind it; but near the pons its width is diminished, so that it occupies, on the surface, only the hollow between the outer side of the olivary, and the restiform body. Its direction also is not vertical, for it is inclined backwards above, as if it was pushed out of the straight line by the projecting olivary body.

varies in  
size

and  
course.

The *olivary body* (*corpus olivare*) is the oval projection close to the anterior pyramid. A shallow groove separates it from the pyramid, and a deeper and wider one is between it and the restiform body. This eminence is shorter than the pyramid, and does not reach to the pons: its upper end is most prominent, and arching round the lower end, or sometimes over the surface, are some white fibres (*fibræ arciformes*). Olivary body  
does not reach pons.  
Some arched fibres.

*c. Restiform body and posterior pyramid.*—The *restiform body* (*restis*, a rope) forms the largest prominence on the half of the medulla oblongata, and cannot be seen satisfactorily except on a distinct preparation. This body is posterior to the lateral tract, and projects laterally, so as to give the greater width to the upper part of the medulla oblongata. The restiform swelling is continuous inferiorly with the posterior column of the spinal cord; and superiorly it appears to be continued into the pons, like the other segments of the medulla oblongata; but the disposition of its fibres at this part will be subsequently referred to. Below the level of the olivary body it is divided into two parts by a distinct groove on the surface; one of these, the smaller and posterior of the two, is the *funiculus gracilis*, or the posterior pyramid; and the anterior and larger part, has been named *funiculus cuneatus* (Burdach). Between the restiform bodies, at the back of the medulla, is the space of the fourth ventricle. The *posterior pyramid* (*funic. gracilis*) is a continuation of that part of the spinal cord which is close to the posterior median fissure. By drawing forwards the medulla, or using a separate piece of hardened medulla, the pyramid will be seen to be slightly enlarged (*clava*) at the apex of the fourth ventricle, where the restiform bodies diverge, and then to become gradually indistinct on the surface of the corpus restiforme. Restiform body is the largest piece,  
of what parts it consists.  
Posterior pyramid is close to posterior median fissure.

Where the posterior pyramidal bodies separate they are connected by an intervening band or cross piece (*obex*, *Riegel* of the Germans), that closes behind the point of the fourth ventricle. A little higher on each side is a thin lamina of nervous substance (*tænia*, *ligula*), which is about a line in width, and forms part of the roof of the fourth ventricle; this membranous sheet is attached by one edge to the hinder part of the restiform body, but is free by the other, where it is connected with the vascular fold of the ventricle. Obex  
tænia  
of pyramids.



Fibres of  
the me-  
dulla.

**STRUCTURE.** — The elements of the spinal cord, viz. anterior, middle, and posterior columns, are continued into the lower part of the medulla oblongata, where they can at first be recognised; but they soon become mixed together, and have an arrangement different from that of the cord.

Dissec-  
tion to  
trace  
the  
pyra-  
mid.

**Dissection.** — In the pyramid two sets of fibres have to be shown, — one from the same, and one from the opposite side of the cord. The fibres from the opposite half of the cord will appear in the median fissure, when the pyramids are gently drawn one from another, where they are named the decussating fibres; and to lay these bare more completely, the small part of the anterior column of the cord on their side, that remains below the cross fibres (for the cord has been cut through near these), may be forcibly detached from its position, and turned outwards. The fibres to the pyramid from the same half of the cord will be demonstrated by evert-ing the anterior column below the decussation, as on the other side.

Fibres of  
anterior  
pyramid.

The *anterior pyramid* receives fibres, inferiorly, from the anterior column of the cord of its own side, and, internally, from the lateral column of the opposite half of the cord. The inner set of fibres are deep at their origin, but they become superficial in the median fissure, and are then directed upwards, close to that fissure, so as to push outwards the inferior fibres continued from the anterior column; and as the inner fibres of each pyramid are derived from the lateral column of the opposite side, they must cross one another in the anterior median fissure of the spinal cord: — thus they form the decussation of the pyramids.

Deriva-  
tion

and dis-  
tribu-  
tion.

The pyramid is continued into both the cerebrum and cerebellum. Its fibres are white and longitudinal, and are collected into a bundle of a prismatic form. Superiorly, most of the fibres enter the pons, to reach the cerebrum, but two offsets proceed from the outer side. One is very small and superficial, and is directed below the corpus olivare to the restiform body and the cerebellum; the other invests the olivary body so as to be thickest on the sides, and receiving a band from it, enters the pons as the olivary fasciculus, or the fillet.

Olivary  
body

The *olivary body*, and its *fillet*. — When the olivary body has been sliced obliquely, it will be seen to consist of a wavy



yellowish line, surrounding a centre or nucleus of whitish matter; and this toothed appearance has been named corpus dentatum. The zigzag bounding line forms a capsule or bag, with the dilated part towards the surface, and the narrowed part or neck open and directed backward. A band of fibres issues from the nucleus by the aperture in the posterior part of the capsule, and unites with the longitudinal fibres of the pyramid investing the corpus olivare, to form the olivary fasciculus, or the *fillet*, and through it to reach the cerebrum.

is an incomplete sac open behind.  
A band issues from it.

*Dissection.*—For the purpose of seeing the arrangement of the fibres of the lateral column and the restiform body, the anterior pyramid is to be cut across on the left side, between its decussation and the olivary body, and to be raised together with this body towards the pons. Afterwards the remaining part of the pyramid is to be separated by dividing the fibres it receives from the decussation.

Dissection of lateral and restiform pieces.

The *lateral tract* of the medulla is continuous inferiorly with the part of the spinal cord between the anterior and posterior roots of the nerves, and is prolonged superiorly in greater part to the cerebrum, but it gives an offset to the cerebellum. Soon after entering the medulla oblongata, it is divided into three sets of fibres, external and internal, and middle. The external fibres are both superficial and deep, and, joining the restiform body, reach the cerebellum; the internal offset enters the pyramid of the opposite side; whilst the middle fibres, the continuation of the column, ascend beneath the olivary body, and leaving the surface of the medulla at the pons, incline backwards and inwards to the floor of the fourth ventricle (where they form the *eminientia teres*), in their course to the cerebrum.

Lateral fibres of cord

are much mixed in medulla,

and pass deeply.

The decussation of the pyramids is formed by the crossing of the internal fibres of the lateral columns before they enter the pyramid of the opposite side. This interweaving of the fibres occupies the anterior groove of the medulla oblongata, at the distance of three quarters of an inch from the pons, and is about a quarter of an inch in length. In it will be found three or four bundles of fibres from each side.

Decussation of pyramids formed by lateral columns.

The *restiform body* is divided between the cerebrum and the cerebellum. Inferiorly, it is continuous with the posterior column of the cord; and accessory fibres are continued

Restiform body

enters cere-  
brum  
and cere-  
bellum.

to it, in front, from the anterior pyramid, and from the lateral column. Superiorly, its fibres are continued to both the large and the small brain in the following manner:—The wedge-shaped part (funic. cuneatus) divides into two rather above the point of the fourth ventricle; the external offset bends outwards to the cerebellum without entering the pons, whilst the inner one is continued with the slender fasciculus (funic. gracilis, p. 199.) or posterior pyramid, along the floor of the fourth ventricle, with the fasciculus teres of the same side, into the peduncular fibres of the cerebrum (p. 208.).

Commis-  
sural  
fibres.

*Arched or commissural fibres* of the medulla. In each half of the medulla oblongata are fibres directed almost horizontally, from behind forwards, both on its exterior, and through its substance. And in the middle line the same system of fibres forms a *septum* or *raphé* between the opposite halves.

Origin  
Arrange-  
ment of  
outer set  
and in-  
ner set.

The transverse fibres, both outer and inner, seem to be derived from the restiform body and the crus cerebelli:—the *external* set more or less marked in different bodies cross, on the front of the medulla, the olivary and pyramidal bodies, and some may be seen entering the median fissure; below the olivary body they often form a band, the *fibræ arciformes* of Rolando. At the back of the medulla some may be seen issuing from the median fissure, and crossing that part, to enter the auditory nerve and the crus cerebelli. The *internal* set can be seen only on sections of the hardened and prepared medulla: they penetrate all the fibres of the medulla, except the anterior pyramid, and end at the middle line; in their course they perforate the gray capsule of the olivary body as well as its contiguous deposit, and are said by Stilling to constitute the white substance of the former.

Septal  
fibres.

The *septum* consists of both antero-posterior and transverse fibres. The antero-posterior reach from the one median fissure to the other, and consist of two strata, one casing each half of the medulla. These fibres are continuous with the external set, but some of the inner transverse seem to be added to them. Between the two strata of antero-posterior fibres is a slight interval, which is occupied by the inner transverse fibres, that cross from the one half to the other of the medulla.

Gray  
matter,  
two  
kinds;

*Gray matter of medulla oblongata.*—In the medulla oblongata there is the continuation of the gray matter in the interior of the spinal cord, and there are also some special

deposits. Cross sections would be required to see completely its arrangement.

In the lower part of the medulla the gray substance has the same arrangement as lower down in the cord, but it gradually loses the regular arrangement and becomes blended with the white substance. Thus the part corresponding to the central or transverse commissure of the cord is laid bare, behind, in the fourth ventricle, in consequence of the restiform bodies being removed from the middle line; there it forms a stratum for the floor of that space and is continued specially amongst the fibres of the lateral tracts. The crescentic half of the gray matter of the cord, more especially its hinder part, comes to occupy the restiform body, and then to be continued upwards amongst the fibres. In the restiform body it reaches the surface as a gray streak (gray tubercle of Rolando). some continuous with that in cord.

The special deposits are at the fore and hinder parts: — Those behind are chiefly nerve nuclei, and will be noticed with the fourth ventricle (p. 237.); those in front are in connection with the anterior pyramids, or with fibres derived from these — Firstly, there is the thin wavy stratum, that forms the corpus dentatum in the olivary body (p. 200.). Next, outside this, and towards its upper and outer end, is another small collection (olivennebenkern, Stl.), which appears as a flattened yellow streak, and has the same structure as the dark stratum of the olivary body. Lastly, Stilling describes one collection in the anterior pyramid, near the olivary body; and another, external to the nucleus by the side of the olivary body, in the fibres that are continued from the pyramid around the olivary body. Special deposits; behind, before.

#### PONS VAROLII.

The PONS, or ANNULAR PROTUBERANCE (pons Varolii, *nodus encephali*), is situate above the medulla oblongata, and between the hemispheres of the cerebellum. Whilst in its natural position it fills the hollow in front of the tentorium cerebelli. It is nearly of a square shape, though it is rather widest from side to side, and measures two inches in the last direction. The anterior surface is grooved along the middle line, and is received into the basilar hollow in the base of the skull. By the opposite surface the pons enters into the fourth ventricle, forming part of the floor of that space. The upper border is longest and most curved, and arches over the cerebral peduncles; and the lower border overlays the pro- Pons: position, form, surfaces and borders.

longations of the medulla oblongata. On each side is the crus cerebelli, whose fibres radiate over the surface.

It is formed by longitudinal and transverse fibres.

*Structure.*—In the pons are alternating strata of transverse and longitudinal fibres: the transverse set are continuous with the fibres of the crus cerebelli, and are interspersed with much gray matter; the longitudinal are prolonged from the constituent bodies of the medulla oblongata.

Dissection to expose the fibres.

*Dissection.*—The transverse fibres of the pons may be divided along the line of the pyramidal body of the left side, and turned outwards, so as to denude the longitudinal fibres of the pyramid. In like manner a second mass of transverse fibres, which lie below those of the pyramid (the first set of longitudinal ones) may be cut through outside the pyramidal; and the deep fibres of the lateral and posterior columns of the cord (a second longitudinal set) will appear. Amongst that set of longitudinal fibres is the fillet of the corpus olivare, which the dissector should attempt to trace upwards from this body. The superficial fibres of the pons can be seen on the side that is untouched.

The transverse fibres form a

The *transverse fibres* of the annular protuberance are collected chiefly into two strata—a superficial and deep, which are united in the middle line: they serve as commissural fibres of the cerebellum, and are derived from the crus or middle peduncle of that body. There are a few other transverse, that will be described with the septum.

superficial and

The superficial set are mostly horizontal, but some from the lower part of the crus ascend obliquely over the others to reach the upper margin of the pons.

deep layer.

The deep layer is thickest, and contains much gray matter between its fibres.

Three sets of longitudinal fibres.

The *longitudinal fibres* consist of three sets, viz. one from the anterior pyramidal body; another from the lateral and posterior columns of the cord; and a third from the corpus olivare. These are not simply continued through the pons, but are increased in number by the addition of special fibres (peduncular, Stilling), that begin in the upper two thirds of the pons and join them on the outer side. It is said by some, that the transverse fibres of the pons become longitudinal, and thus increase the number.

from anterior pyramid

*a.* The fibres of the anterior pyramid pass through the pons between the two sets of transverse fibres, but not as



one mass, for they are divided into a number of small bundles in their progress. Much increased in number, the fibres enter the crus cerebri at the upper border of the pons, and give rise to that fasciculated surface of the peduncle, which is now uppermost.

*b.* The ascending fibres of the lateral and posterior columns of the cord are altogether deeper than the commissural fibres of the pons, and are mixed up with gray matter; they are also more numerous than the preceding set. These fibres project close to the middle line, in the floor of the fourth ventricle, and form the eminence of the fasciculus teres; from that spot they are continued upwards to the crus cerebri, where they enter its deeper or cerebral part. In the pons a band from the olivary fasciculus is added to these fibres.

from lateral part of spinal cord,

and posterior part

*c.* The olivary fasciculus (fillet, p. 200.) divides into two slips in the pons. One passes backwards to the upper (in this position deeper) part of the crus cerebri, and ends in and beneath the corpora quadrigemina (p. 226.). The other is continued to the cerebrum with the fibres of the lateral column.

from olivary body.

*Septum.*—In the pons, as in the medulla oblongata, there is a septum between the halves, but only at the posterior part, for anteriorly the transverse or commissural fibres of opposite sides are continuous. It consists like that of the medulla oblongata of antero-posterior and transverse fibres.

Septum of pons.

The *antero-posterior fibres* are derived partly from the floor of the fourth ventricle; and partly from the transverse of the pons, that bend backwards for a certain distance before they cross to the opposite side.

Antero-posterior fibres.

The *transverse fibres* of the pons, opposite the septum, are very slender, and are seen only on transverse sections of a hardened pons; they come from the floor of the fourth ventricle, pierce the longitudinal fibres, and are then continued across the middle line, between the antero-posterior, as in the medulla oblongata.

Transverse.

## SECTION IV.

### DISSECTION OF THE CEREBRUM.

THE cerebrum, or the great brain, is the largest of the parts into which the encephalon is subdivided. It may be said to fill that part of the cavity of the skull, which is above a cir-

Situation of the cerebrum.



cular line on a level with the eyebrows and the occipital protuberance.

**Form:** Taking the general form of the skull, the cerebrum is convex on the upper aspect, and uneven on the lower aspect. It consists of two hemispheres, which are placed side by side, and are partly separated by a median or longitudinal fissure; but in the middle line these are united by certain interior parts (commissures), as well as by several connecting structures at the under surface. Superiorly, the surface of the hemisphere is entire, but inferiorly it is divided into lobes.

has two hemi-spheres joined by median parts.

Under surface of cerebrum.

**UNDER SURFACE, or BASE OF THE CEREBRUM.**—At its under part the cerebrum is very irregular, in consequence of its fitting into the inequalities of the base of the skull; and on this aspect the separation into hemispheres is not complete, as on the upper surface, for the median fissure exists only at the fore and hinder part. The following objects are to be recognised at the base of the brain:—

Division of the hemisphere.

On the under surface of each hemisphere, about one third from its front, is the fissure of Sylvius, which divides it into two. Of these the fore part constitutes the anterior lobe; and the hinder large part consists of middle and posterior lobes, but there is not any groove to mark the separation between these, and the anterior border of the cerebellum is taken as the limit between the one and the other.

And parts along the middle line.

In the middle line, in front of the pons, are the two large white masses of the peduncles of the cerebrum (*crura cerebri*), one belonging to each hemisphere; and between them is a space perforated by vessels, which is named *locus perforatus posticus*. Outside the peduncle is the optic tract, and between it and the inner part of the hemisphere is a fissure leading into the lateral ventricle. Proceeding forwards in the middle line, the student will find two white bodies like peas, the *corpora albicantia*, and in front of these a grayish mass, called *tuber cinereum*. From the *tuber cinereum* a conical reddish tube, the *infundibulum*, descends to the pituitary body in the *sella Turcica* of the sphenoid bone. Anterior to this same mass (*tuber cinereum*), are the converging optic tracts with their commissure. Beneath the commissure of the optic nerves lies a thin grayish layer

(lamina cinerea); and still farther forwards is the anterior part of the great longitudinal fissure between the hemispheres, with the white corpus callosum in the bottom of it. At the inner end of the fissure of Sylvius is another spot, perforated by vessels, and distinguished by the name locus perforatus anticus.

Parts of some special convolutions may now be seen. One convolution, that of the corpus callosum (gyrus fornicatus), is visible at its beginning and ending; its anterior part is in contact with the body from which it takes its name, and its posterior extremity rests on the outer side of the crus cerebri. Parts of convolutions of corpus callosum

Another is the convolution of the margin of the great median fissure, which is bare at its anterior part, and contains the olfactory nerve in a groove on its surface. of median fissure,

A third large convolution surrounds the fissure of Sylvius; and in that fissure are some other small convolutions, which will be examined with it. of fissure of Sylvius.

The several parts of the base of the brain are now to be noticed more in detail.

*Lobes of the cerebrum.*—There are three lobes in each hemisphere, but this division into parts is confined to its under aspect. The *anterior* lobe is triangular in form, and the apex is turned backwards; it is somewhat excavated on the surface now seen, which, in the natural position of the brain, rests on the orbital plate of the frontal bone. The olfactory nerve lies near the inner margin. The *middle* lobe is the most prominent of the three, and projected before the brain was removed, into the middle fossa of the base of the skull. The fissure of Sylvius intervenes between it and the anterior lobe. The *posterior* lobe has no fissure to separate it from the middle one; its extent forwards is determined, as before said, by the anterior or outer margin of the cerebellum. This lobe would not be in contact with the base of the skull, supposing it in position, but would be supported on the tentorium cerebelli. Three lobes in each hemisphere; anterior, middle, posterior.

The *fissure of Sylvius* is directed outwards between the anterior and middle lobes, and branches externally into two parts, one of which passes before, and the other behind some small convolutions, to which the term island of Reil has been applied. At the inner extremity of the fissure is a narrowed Fissure of Sylvius

point, corresponding to a subjacent band of white fibres (fasciculus uncinatus) that connects the two lobes.

is surrounded by a convolution.

Surrounding the cleft is the *convolution of the Sylvian fissure*, which is much bent as it makes the circuit; it is joined internally by the convolutions in the fissure, and externally by convolutions on the outer surface of the hemisphere of the cerebrum.

and contains other convolutions.

The *island of Reil* consists of five or six small, short convolutions, which lie in the Sylvian fissure, and are concealed by the anterior and middle lobes in the natural condition of the parts. These convolutions are connected with the large convolution around the fissure.

Crus cerebri is fixed in the under part of hemisphere.

*Peduncle of the cerebrum* (crus cerebri). This is a large, white, stalk-like looking body, which reaches from the upper border of the pons to the under part of the cerebral hemisphere, of the same side, near its inner margin. Each is about three quarters of an inch long, and widens as it approaches the cerebrum. Crossing its outer surface is the optic tract; and between the crura of opposite sides is the interpeduncular space, which contains the locus perforatus, the corpora albicantia, and the tuber cinereum.

Formed of longitudinal fibres.

*Structure.*—The peduncle may be said to be formed by a continuation upwards of the longitudinal fibres of the pons, which enclose here a mass of gray matter between them.

Dissection.

*Dissection.*—For the purpose of demonstrating the structure of the crus, say on the left side, the fibres continuous with the anterior pyramid should be cut across in the pons, and should be raised and carried forwards into the crus as far as the optic tract. In this proceeding the mass of gray matter (locus niger) will appear, and beneath it will be seen a second or deeper set of longitudinal fibres.

Its superficial fibres

*a.* The superficial fibres, which form the cranial or free part of the crus, are continued from the anterior pyramidal body. They are longitudinal in direction, and coarse in texture, and are directed upwards radiating to the cerebrum. The portion of the crus, which is composed of these fibres, is called the *fasciculated* portion, or the *crust*.

form crust;

deep fibres

*b.* The deeper fibres are also prolonged to the cerebrum. They are derived from the lateral and posterior tracts or columns of the medulla oblongata, and from the olivary fasciculus (p. 200.); and some of the fibres of the lateral

tract of one side cross offsets from the tract of the other, so that there is a decussation, like that in the pyramids, across the middle line, and the peduncle consequently contains fibres that are continued into both sides of the medulla oblongata.\* In addition to those fibres derived from the medulla oblongata, are others coming from the cerebellum, which decussate across the middle line, and mix with the former (see p. 235.). The fibres obtained from these sources are situate beneath (as now seen) the gray matter: besides being deeper, they are finer than the superficial set, and are interspersed with gray matter. The deeper part of the crus, viz. that at the cerebral aspect, is constructed by these fibres, and is named *tegmentum*. form tegmentum.

c. The gray matter of the crus (*locus niger*) is nearer the inner than the outer margin, and is convex towards the free surface, but concave in the opposite direction. The gray matter.

The *posterior perforated spot* (*pons Tarini*) is situate between the peduncles of the cerebrum; it consists of grayish matter, into which numerous vessels enter. This structure corresponds to part of the floor of the third ventricle. Locus perforatus.

The *corpora albicantia* (*corp. mamillaria*) are two small, white bodies, about the size of peas, which are formed, as it will be afterwards seen, in greater part by the crus of the fornix. If one, say the left, is cut across, it will be found to contain gray matter. In front of them is a mass of gray substance, and behind they are connected together by white substance. Corpora albicantia.

The *tuber cinereum*, or the mass of gray matter behind the optic commissure, forms part of the floor of the third ventricle, and is continuous with the gray substance in that cavity. In front of it is the optic nerve, and from its centre projects the following:—The *infundibulum* (funnel) is a conically-shaped tube, that reaches to the upper part of the posterior lobe of the pituitary body. In the fetus this tube is open between the third ventricle and the pituitary body, but in the adult it is closed inferiorly. It consists of a layer Tuber cinereum  
and infundibulum.

\* This is part of the median commissure of M. Foville, which reaches through the medulla oblongata, pons, and cerebral peduncles. See the work of M. Foville, entitled: *Traité complet de l'Anatomie, &c., du Système Nerveux cérébro-spinal*, p. 323.



of gray matter, surrounded by the pia mater, and is lined by the membrane of the third ventricle as far as it is pervious.

Pituitary body.

The *pituitary body* will be very imperfectly seen when it has been removed from its resting-place: therefore it should be sometimes examined in the base of the skull, by removing the surrounding bone. Its use is unknown.

This body is situate in the hollow in the centre of the sphenoid bone (the sella Turcica), and consists of two lobes, anterior and posterior. The anterior is the largest, and is hollowed out behind, where it receives the posterior lobe. In the adult this mass is firm and solid in texture, and reddish in colour; but in the fetus it is hollow, and opens into the third ventricle through the infundibulum.

Structure.

This structure is firm and reddish externally, but softer and yellowish internally. In it are large vesicular nucleated bodies, which are imbedded in a granular matrix.

Dissection.

*Dissection.*—To see the lamina cinerea and the anterior termination of the corpus callosum, the convolutions of the anterior lobe of the cerebrum may be removed on the left side, where they overlay those parts. The convolution (gyrus fornicatus) in contact with the corpus callosum may be divided, and its ends turned forwards and backwards.

Gray lamina.

The *lamina cinerea* is a thin layer of gray matter, that extends backwards from the anterior termination of the corpus callosum to the tuber cinereum. This structure closes the anterior part of the third ventricle, and is continuous laterally with the anterior perforated spot. In consequence of its great thinness, this structure is often broken through in removing the brain.

Corpus callosum

The *corpus callosum* is now seen to be bent in front, and then to be extended horizontally backwards in the longitudinal fissure to a spot within a quarter of an inch of the anterior commissure, where it presents a well-marked concave margin, to which the lamina cinerea is joined. A white band, fillet or peduncle of the corpus callosum, is continued onwards, on each side, from the line of termination before alluded to, to the anterior perforated spot. To the anterior bend of the corpus callosum the term knee (genu) is applied, and to the prolonged central part the appellation beak (rostrum) has been given. Laterally, the corpus callosum reaches into the anterior lobe, and bounds the lateral ven-

ends inferiorly in two bands,

and extends laterally



tricle in the same direction, so that an incision through it <sup>into</sup> would open that cavity. In contact with this now denuded <sup>hemi-</sup> surface of the corpus callosum is the convolution, named <sup>sphere.</sup> Its con- <sup>Its con-</sup> gyrus fornicatus, which may be seen to begin by a narrow <sup>volution.</sup> part in front of the anterior perforated spot.

*Anterior perforated spot* (locus perforatus anticus) is a <sup>Locus</sup> space near the inner end of the fissure of Sylvius, which is <sup>perfora-</sup> situate between the anterior and middle lobes of the cere- <sup>tus</sup> brum, and in front of the optic tract. On the inner side it <sup>anticus.</sup> is continuous with the lamina cinerea, and crossing it, from within outwards, is the fillet of the corpus callosum. This space is gray on the surface, and corresponds to the corpus striatum in the interior of the brain; it is perforated by numerous vessels for that body.

*Position of the part.*—Now the base of the cerebrum has <sup>Position</sup> been dissected, the brain should be turned over for the <sup>of brain</sup> examination of the upper part. After the brain has been <sup>to ex-</sup> turned, something should be placed beneath the anterior <sup>amine</sup> lobes, in order that they may be raised to the same level as <sup>upper</sup> the posterior; and a cloth rolled up, should encircle the <sup>part.</sup> whole, to support the hemispheres.

UPPER SURFACE OF THE CEREBRUM.—On the upper sur- <sup>Cere-</sup> face, the cerebrum, taken as a whole, is oval in form, with <sup>brum is</sup> the larger end backwards, and is convex in its outline, in <sup>convex</sup> accordance with the shape of the skull. The cerebral mass is <sup>above,</sup> only partly separated into two portions or hemispheres by a <sup>and di-</sup> median longitudinal fissure, for the corpus callosum extends <sup>vided</sup> from one hemisphere to another, and interrupts the depth of <sup>into two.</sup> the fissure at the middle part, but before and behind that connecting piece its separation into two halves is complete.

Each hemisphere is smaller in front than behind. <sup>Each</sup> Its <sup>half.</sup> outer surface is convex; but the inner is flat, and in contact with the opposite hemisphere at the fore part. On the upper aspect the surface of the hemisphere is not cleft by fissures into lobes, but on the under aspect it is separated into two pieces by the large sulcus before seen. The super- <sup>is</sup> ficies of the hemisphere is marked by tortuous eminences, <sup>marked</sup> similar to those of the convoluted small intestine, so that the <sup>by con-</sup> brain has the appearance of consisting of a somewhat rounded <sup>volution</sup> tube, bent and twisted in different directions; the projections <sup>and sulci.</sup>

on it are named convolutions or gyri, and the intervening depressions, sulci or anfractuositities.

Chief  
convolu-  
tions.

*Convolution.*—Of the numerous convolutions the student may notice the following as the most regular:—one on the corpus callosum; another at the margin of the longitudinal fissure; and some others on the outer surface of the hemisphere. The convolution of the Sylvian fissure has been already noticed (p. 208.).

Dissec-  
tion.

*Dissection.*—The upper part of each hemisphere having been already cut off as low as the convolution of the corpus callosum, that convolution is to be cut through on the left side, and its ends turned forwards and backwards; a white longitudinal band (covered band of Reil) will be seen beneath it. It is supposed that the top of one hemisphere has been kept for the purpose of examining the convolutions.

Convo-  
lution  
of corpus  
callo-  
sum;

*a.* The *convolution of the corpus callosum* (gyrus fornicatus) extends around the root of the hemisphere, except at the fissure of Sylvius. It is narrow in front, and begins at the anterior perforated spot; then courses round the corpus callosum and the crus cerebri, and ends at the posterior part of the same spot. Whilst lying on the inner surface of the hemisphere, it is joined by the convolutions of that part. Beneath this convolution is a band of fibres (covered band of Reil, fillet of the corpus callosum), which is connected in front and behind with the anterior perforated spot, and gives offsets to the other secondary convolutions in the median longitudinal fissure.

its fillet  
or band.

Convo-  
lution  
of longitu-  
dinal  
fissure.

*b.* The *convolution of the margin of the longitudinal fissure* takes a similar course with the preceding around the hemisphere, but it lies at the margin of the great median fissure, instead of being placed deeply in it. Commencing at the anterior perforated spot, where it forms the inner part of the anterior lobe (p. 207.), it is directed back along the margin of the great fissure, and along the under part of the hemisphere to the front of the middle lobe. This is not so distinct as the preceding convolution.

Convo-  
lutions of  
outer  
part of  
cere-  
brum.

*c.* The *convolutions of the outer surface* of the hemisphere cross more or less obliquely, from the convolution of the margin of the great median fissure to the convolution of the Sylvian fissure. The posterior are most oblique and become irregular. On opposite sides of the brain these convolutions are not symmetrical.

A con-  
volution  
has base  
and  
summit;

*Structure of the convolutions.*—From the section now made into the brain, it may be perceived that each convolution is continuous with the interior of the brain on the one side (base), and that it is free on the surface of the brain on

the other side, where it presents a summit and lateral parts. Externally it consists of a layer of grayish cerebral substance (cortical layer), which is continued from one eminence to another over the surface of the hemisphere; and internally it is composed of white cerebral substance (medullary part), that is derived from the fibrous mass in the interior.

is gray  
outside  
and  
white  
within.

On a closer examination the cortical layer is found to be composed of three strata: an outer white stratum, an inner reddish-yellow one, and an intervening gray lamina:—The outer white stratum differs in development in different parts of the brain, and is most marked over the hinder and lower portion of the convolution of the corpus callosum, where it is pierced by minute holes. The inner stratum equals in thickness the other two, and has on its external surface also a thin white lamina, so that white and gray laminae will alternate with one another in the gray matter of the convolutions.

its struc-  
ture.

The *sulci*, or the intervals between the convolutions, vary in size in different parts of the brain; they are deepest generally on the outer aspect of the hemisphere, where they measure about an inch.

Sulci.

There is one of considerable depth on the inner surface of the hemisphere, on a level with the corpus callosum, which projects inwards beneath an eminence (hippocampus minor) in the floor of the lateral ventricle. From it another sulcus is directed vertically upwards to the convex part of the hemisphere.

The  
deepest  
where  
found.

INTERIOR OF THE CEREBRUM.—When viewed from the outer surface, the cerebrum appears, as before said, to be a twisted tube, but when a cut has been made into it, it will be found to be solid in texture, with a convoluted crust or exterior.

Compo-  
sition.

Each half of the brain consists of a foot stalk or peduncle, and of a dilated part or hemisphere; and the following description may serve as an outline of the general arrangement of its constituents:—connected with the base of the foot stalk, where it joins the hemisphere, are certain central or fundamental bodies; and in the interior are some connecting pieces, that join together distant parts of the brain. In the interior, is a large central space, which is subdivided into

Outline  
of hemi-  
sphere.

smaller hollows or ventricles by the before mentioned connecting pieces. And the whole, except the foot stalk, is surrounded by a convoluted crust.

Funda-  
mental  
bodies,

The fundamental parts of the hemisphere are the crus cerebri, and the two masses of gray substance (*corpus striatum* and *optic thalamus*), which are situate above the crus: the two last bodies are sometimes called ganglia of the brain, because the fibres of the peduncle, whilst passing through them, are increased in number. The connecting pieces, which are named commissures, pass from hemisphere to hemisphere, across the middle line of the brain, or connect together the parts of the same half of the cerebrum: some of the commissural pieces serve as bounding parts of the ventricles.

and com-  
mis-  
sures.

In conducting the dissection of the cerebrum, the student will have to learn the form and situation of the several constituent parts, and afterwards to trace the connections between these by means of fibres.

Centrum  
ovale  
minus  
of the  
hemi-  
sphere.

*Hemisphere above the ventricles.*—In the right hemisphere, which has been cut through above the level of the convolution of the corpus callosum, the surface displays a white central mass of an oval shape (*centrum ovale minus*), that sends projections into the several convolutions. In a fresh brain, this surface is studded with drops of blood which escape from the divided vessels.

Centrum  
ovale  
majus  
is deeper.

When the hemispheres have been sliced off to the level of the corpus callosum, a much larger white surface comes into view, which has been named larger oval centre (*centrum ovale*, Vieussens). The white mass in each hemisphere may be further seen to be continuous across the middle line of the brain, where it is connected by a narrowed part,—the corpus callosum.

Corpus  
callo-  
sum.

The *corpus callosum* reaches from the one half of the cerebrum to the other, and forms the roof of a space (lateral ventricle) in each hemisphere. But between the halves of the brain, where it occupies the longitudinal fissure, this body is but of small extent. Here it is about four inches in length, and somewhat arched from before backwards; it is also narrower in front than behind, and extends nearer to the anterior than the posterior part of the cerebrum.

Situa-  
tion  
and  
form.

Upper  
Surface

On the upper surface the fibres are seen to be directed



from the hemispheres to the middle line, the middle ones being transverse, but those from the anterior and posterior parts oblique. Along the middle is a mark or raphé, and close to it are two or more longitudinal white lines (nerves of Lancisi). Still further out may be seen other longitudinal lines (covered band, p. 212.) beneath the convolution resting on the lateral part of the corpus callosum. The longitudinal fibres in the middle line are continued downwards anteriorly, and join the prolongation from the covered band or fillet to the anterior perforated spot.

has transverse and longitudinal fibres.

In front, the corpus callosum is bent to the base of the brain, as before seen (p. 210.); and behind, it ends in a thick roll which is connected with the subjacent fornix.

Anterior part bends down

*Dissection.*—In order to see the thickness of the corpus callosum, and to bring into view the parts in contact with its under surface, the cut already made through that body into the ventricle is to be extended forwards and backwards on the left side, as far as the limits of the cavity. Whilst cutting through the corpus callosum, the student may observe that a thin membraniform structure lines its under surface.

Dissection.

The corpus callosum is thicker at each end than at the centre, in consequence of a greater number of fibres being collected in a given space; and the posterior part is the thickest of all. Connected with the under surface is the partition between the ventricles (septum lucidum), and still posterior to that is the fornix.

Is thickest at each end.

Under part.

This body is the chief commissural part of the halves of the brain, and reaches laterally even to the convolutions, but its fibres are not distinct far in the hemisphere.

Is the transverse commissure.

*Dissection.*—The lateral ventricle is to be dissected in the opposite hemisphere, and to prepare it for examination, as much of the corpus callosum and of the white substance of the brain, as form the roof of the cavity, are to be removed. A part of the ventricular space dips down in the middle lobe of the cerebrum towards the base of the brain; and to open it, a cut is to be carried outwards through the substance of the left hemisphere, and then downwards, also through the hemisphere, along the course of the hollow.

Dissection.

**VENTRICLES OF THE BRAIN.**—The ventricular spaces in the interior of the cerebrum are derived, as before explained,

Five ventricles are



in the  
brain.

from the subdivision of the large central space, and are four in number. One extends into both halves of the brain; but commonly the part in each hemisphere is described as a separate ventricle (the lateral), so that these constitute the first and second. Another (third) occupies the middle line of the brain near the under surface; and another small one (fifth) is included in the partition between the large ventricle of the hemispheres. The fourth ventricle is situated between the cerebellum and the posterior surface of the medulla oblongata and pons.

Lateral  
ventri-  
cle.

The *lateral ventricles* are two in number, one occupying each hemisphere; they are incompletely separated in the middle line by a septum, for they communicate by an aperture below that partition. The interior is lined by a thin stratum of nucleated epithelium, with, in some spots, a sub-jacent stratum of areolar tissue.

Shape  
and po-  
sition;

Each is a narrow interval, which extends into the anterior, posterior, and middle lobes of the corresponding hemisphere. Its central part (body) is almost straight, but the points (cornua) by which it reaches into the different lobes are curved. There are three cornua in each, corresponding to the half of the cerebrum, which have the following dispositions:—The anterior is directed outwards from its fellow in the anterior lobe. The posterior (digital cavity) is much smaller in size, and is bent inwards in the posterior lobe, towards the one of the opposite side. And the inferior cornu, beginning opposite the posterior fold of the corpus callosum, descends in a curved direction in the middle lobe, with the concavity of the bend turned inwards.

three  
cornua.

Consists  
of two  
parts.

For the purpose of examining its boundaries, the ventricle may be divided into an upper or horizontal, and a lower or descending part.

One is  
hori-  
zontal.

Its roof;  
floor,  
and  
bodies  
along it.

The upper or horizontal part reaches from the anterior into the posterior lobe, and is shaped something like the *Italic letter f*. Its roof is formed by the corpus callosum. Its floor is irregular in outline, and presents, from before backwards, the following parts:—first, a small piece of the under part of the corpus callosum; next, a large gray, pear-shaped body, the corpus striatum; behind this, another large white projection, named optic thalamus; and between these two last bodies is a white line, *tænia semicircularis*. On

the surface of the optic thalamus is a vascular fold of the pia mater, known as the plexus choroides, together with the thin white edge of the fornix. Close behind the optic thalamus is the beginning of a projection (hippocampus), that will be seen in the floor of the descending part of the lateral ventricle; and in the posterior cornu is an elongated eminence, the hippocampus minor. The inner boundary of the ventricle, or the septum ventriculorum, is a thin partition, which has been named septum lucidum; below the anterior part of this partition, opposite the front of the optic thalamus, is the aperture of communication between the two lateral ventricles (foramen of Monro). Inner boundary.  
Aperture between.

The lower or descending part of the ventricle winds beneath the optic thalamus, and forms a curve like the half-bent fore finger. Forming the roof, will be the optic thalamus and the contiguous part of the hemisphere. In the floor is a large curved, convex eminence, somewhat indented at the end, which is called the hippocampus major; and along its concave margin is a thin white band (*tænia*), that is prolonged from the fornix. External to the projection of the hippocampus is another white eminence, the pes accessorius, or eminentia collateralis. In this part of the ventricle the vascular fringe of the plexus choroides will be also seen: it enters by a fissure internal to the hippocampus. The descending part;  
roof,  
floor,  
and bodies on it.

The *septum lucidum*, or the thin partition between the ventricles, is a translucent part of the cerebral matter, which hangs vertically, in the middle line, between the corpus callosum and the fornix. It is somewhat triangular in form, with the larger part turned forwards, and the narrow or pointed extremity directed backwards. Its surfaces look to the lateral ventricles. The upper border is attached altogether to the under aspect of the corpus callosum; and the lower border is joined to the fornix, but only in part, for, in front of that body it is connected with the under or prolonged portion (rostrum) of the corpus callosum. The septum consists of two layers, which enclose a space (fifth ventricle), and each layer is formed of white substance, with an external coating of gray matter. Septum lucidum;  
position,  
form,  
surfaces,  
borders,  
structure.

*Dissection.*—The space of the fifth ventricle will come into view by cutting through the part of the corpus callosum, that remains in the middle line, and by detaching the Dissection.

anterior half from the septum lucidum, so that it can be raised forwards.

Fifth  
ven-  
tricle.

The *ventricle of the septum* (fifth ventricle) exists in the anterior part of the ventricular partition, where the depth is greatest. Like the septum that contains it, its largest part is in front. In the adult it is distinct from the other ventricles, but in the fetus it opens inferiorly into the third, between the pillars of the fornix. Its surface has an epithelial covering, like that in the lateral ventricles.

Dissec-  
tion.

*Dissection.*—The fornix should be next examined. To lay bare that body the posterior part of the corpus callosum should be detached with care from it, and thrown backwards; and the septum lucidum should also be removed from its upper surface.

Fornix ;  
position  
and  
form.

The *fornix*, or arch, is a thin white horizontal stratum beneath the corpus callosum, which, projecting on each side into the lateral ventricle, forms part of the floor of that cavity. It is triangular in shape, with the base turned backwards, and is connected with the rest of the brain only by its apex and base, where it gives off processes or crura, both before and behind.

Poste-  
rior and

At its posterior part or base, the fornix has the following arrangement:—At the middle line it joins the corpus callosum, whilst on each side it sends off a small riband-like band—*tænia hippocampi*—along the concave margin of the hippocampus major. At the anterior part, or apex, it is arched over the foramen of *Monro*, opposite the front of the optic thalamus, and ends likewise in two processes or crura, which will be afterwards followed to the corpora albicantia and the optic thalami (p. 225.). To the upper surface, along the middle line, the septum lucidum is attached. Each border is free in the corresponding lateral ventricle, where it rests on the optic thalamus, and along it lies the choroid plexus.

anterior  
part.

Upper  
surface  
and bor-  
ders.

Under  
surface

If the fornix be cut across near its front, the foramen of *Monro* will be opened, and the descending anterior pillars will be seen. When the posterior part is raised, the fornix will be found to be supported on a process of the pia mater, named *velum interpositum*; and at its base (on the under aspect) between the two offsets, or the *tæniæ hippocampi*, a triangular surface will be seen, which is marked by trans-

marked

verse and sometimes by longitudinal lines: the surface which is so defined has been called (incorrectly) the lyra. by the lyra.

The fornix may also be described as consisting of two bands, right and left, which are united for a certain distance in the central part or body. According to this view, each band, commencing in the optic thalamus, passes over the foramen of Monro, and, after forming the body of the fornix, is continued as a distinct piece to the surface of the hippocampus. Fornix formed of two bands.

The *foramen of Monro* is the aperture beneath the anterior part of the fornix, in which the plexus choroides lies. Through it the lateral ventricles communicate with one another and with the third ventricle. This aperture joins lateral ventricles.

FLOOR OF THE LATERAL VENTRICLE.—The student may leave untouched, for the present, the membrane on which the fornix rests, and proceed to examine, on the left side, the different bodies that have been enumerated as constituting the floor of the lateral ventricle. In floor of lateral ventricle are

The *corpus striatum* (superior ganglion of the cerebrum), is the large gray body in the anterior part of the lateral ventricle. It has received its name from the striated appearance that it presents on a section being made through it; and it corresponds, externally, to the island of Reil in the fissure of Sylvius. striate body in front.

*Dissection.*—To see the structure of the corpus striatum, the student should make a cut in it from before backwards, until certain white fibres, crossing it obliquely from within outwards, are reached. The knife should then be carried through this layer of white fibres until another mass of gray substance, similar to the first, is arrived at. Dissection for structure.

The striate body now appears to be a conical mass of gray matter of considerable thickness, which is surrounded by the white substance of the hemisphere, except where it projects into the lateral ventricle. Its position is oblique with respect to the middle line of the brain, for the anterior part is near the septum of the ventricles, whilst the posterior part is external to the optic thalamus. By means of the incision that has been made into the corpus striatum, white fibres can be seen to be directed through it in such a way as to divide the mass of gray matter into two parts, — one being Its form, position; is divided into two parts by white fibres.



situate in the ventricle (intra-ventricular) above the white fibres, and the other outside the ventricular space, below those fibres, (extra-ventricular).

One part  
in the  
ventri-  
cle,

*a.* The *intra-ventricular* part (nucleus candatus) of the striate body is pear-shaped, and projects into the floor of the ventricle. The end, directed forwards, is large and rounded; whilst the opposite end is thin and pointed, and is continued backwards, outside the optic thalamus, to the roof of the descending cornu of the lateral ventricle. Numerous veins cover this part of the corpus striatum.

the other  
outside  
that  
cavity.

*b.* The *extra-ventricular* part (nucleus lenticularis) will be best seen, afterwards, by sections made from the outer side or from below. It is oval in form, but does not reach so far back as the other, and is bounded inferiorly by a white capsule; through it the anterior commissure of the brain passes very obliquely, as a subsequent dissection will show.

Tænia  
semicir-  
cularis

The *tænia semicircularis* is a thin white band of longitudinal fibres, that lies between the corpus striatum and the optic thalamus. In front, this band becomes broad, and joins the pillar of the fornix; and behind, it is continued, along with the pointed end of the corpus striatum, into the white substance of the roof of the descending cornu of the lateral ventricle. Superficial to the anterior part of the tænia is a yellowish semi-transparent layer (lamina cornea), and beneath this some veins pass in their course to the veins of Galen.

ends in  
inferior  
cornu.

Optic  
thalamus

The *optic thalamus* is only partly laid bare in this stage of the dissection, and its examination may be omitted till after the third ventricle has been learnt.

Hippo-  
campus  
in pos-  
terior  
cornu;

The *hippocampus minor* (calcar avis) resembles a cock's spur as it lies in the posterior cornu of the ventricle. It is pointed at its posterior extremity, and is covered on the free surface by the medullary layer of the corpus callosum. When it is cut across a gray stratum will be found beneath it, and the eminence itself seems to be produced by the extension inwards of the sulcus at the posterior part of the inner surface of the hemisphere (p. 213.).

how  
formed.

Hippo-  
campus  
major in  
lower  
cornu.

The *hippocampus major* is the curved projection in the floor of the descending cornu of the lateral ventricle. Con- vex on the surface that looks to the cavity, this body is curved in the same direction as the cornu, and has its con-



cavity turned inwards. The anterior extremity is the largest, and presents two or three indentations, which give it the appearance of the foot of a carnivorous animal, hence its designation *pes hippocampi*. Along the inner or concave margin is the small band or *tænia* that is prolonged from the fornix; and beneath that band is a thin layer of gray matter, with a notched border, which has been named *fascia dentata*. has a large end  
and jagged border.

*Dissection.* — To examine more fully the hippocampus, the parts of the corpus callosum and fornix, that remain in the middle line, should be divided, and the posterior lobe of the left hemisphere should be drawn backwards. When the pia mater has been removed from the inner side of the hippocampus, and this projection cut across, the structure of this body will be seen. Dissection.

The hippocampus is covered on the ventricular surface by a medullary investment, in which the *tænia*, or the band of the fornix ends. On the opposite aspect this body is hollowed, and contains gray matter from the surface of the brain. Along the free margin of the hippocampus the gray matter projects in the form of a notched ridge, the *fascia dentata*. Structure of hippocampus.

*Transverse fissure of the cerebrum.* — By drawing the separated hemisphere away from the *crus cerebri* and the optic thalamus (the central parts of the cerebrum), and then replacing it, the dissector will comprehend the position, and the boundaries of the great cleft at the posterior part of the brain. This fissure is placed beneath the fornix, and extends downwards, on each side, from the middle line, to the end of the descending cornu. It is bounded on the one side by the fornix and the hemisphere, and on the other, by the peduncle of the cerebrum. Through this great slit the pia mater passes into the brain, and forms the *velum interpositum* and the *plexus choroides*. Where the pia mater projects into the lateral ventricle, beneath the edge of the fornix, it receives a prolongation from the lining structure of the cavity, and thus the interval through which it enters is closed. Great transverse fissure  
is beneath fornix and corpus callosum  
and reaches base of brain.  
Pia mater enters it.

**PARTS IN THE MIDDLE LINE.** — The student is now to return to the examination of the parts in the centre of the brain, viz. the fold of pia mater and its vessels; the third Parts in the middle of brain.

ventricle, and the parts connected with it. At the same time the optic thalamus is to be seen.

**Velum,** " The *velum interpositum* is the central part of the fold of  
or fold of  
pia  
mater,  
the pia mater that enters the brain by the great transverse  
fissure. Triangular in shape, the membrane has the same  
extent as the body of the fornix, and reaches in front to the  
foramen of Monro. The upper surface is in contact with  
the fornix, to which it supplies vessels; and the lower sur-  
face forms the roof of the third ventricle, and covers the  
pineal body, and a part of each optic thalamus. Along each  
side is a vascular roll of the membrane (choroid plexus).

**is over**  
**third**  
**ven-**  
**tricle;**  
The *choroid plexus* is the red, somewhat round, and fringed  
margin of the fold of pia mater in the interior of the brain.  
Its lower end is larger than the upper, and each is described  
as extending from the foramen of Monro to the extremity of  
the descending cornu. On its surface the choroid plexus is  
villous; and the villi are minutely subdivided, and covered  
by laminated (? ciliated) nucleated epithelium, like that on  
the surface of the ventricle.

**Vessels**  
**of the**  
**velum.** *Vessels of the velum.* — Some small *arteries* have been  
already traced to the velum and the choroid plexus from the  
**Arteries;** cerebral and cerebellar arteries (p. 188.). These supply  
**veins;** branches to the surrounding cerebral substance. The *veins*  
of the choroid plexus receive branches from the ventricle,  
and end in the following.

**with**  
**those**  
**of**  
**Galen.** Along the centre of the velum are two large veins, *veins*  
*of Galen*, which begin at the foramen of Monro, by the  
union of branches from the corpus striatum and the choroid  
plexus. Lying side by side, these veins are usually united  
into one, at the posterior part of the velum, which opens  
into the straight sinus.

**Dissec-**  
**tion.** *Dissection.* — When the velum interpositum has been  
raised and thrown backwards, the third ventricle will be  
visible. In reflecting the piece of pia mater, the student  
must be careful of the pineal body, which would otherwise  
be detached. On the under-surface of the velum are the  
choroid plexuses of the third ventricle.

**Other**  
**choroid**  
**plexuses.** The *choroid plexuses* of the *third ventricle* are two fringed  
bodies beneath the velum, which resemble the like parts in  
the lateral ventricle.

**Third**  
**ventricle** The *third ventricle* is an interval between the optic tha-

lami, and reaches to the base of the brain. Its situation is in the middle line of the cerebrum, and below the level of <sup>is near</sup> the other ventricles, with which it communicates. Its <sup>base of</sup> brain. boundaries and communications are given below :—

The roof is formed by the velum interpositum and the <sup>Roof.</sup> fornix. The floor is very oblique from behind forwards, so <sup>Floor.</sup> that the depth of the cavity is greater in front than behind : corresponding to the floor are the parts at the base of the brain, which lie between the crura cerebri and the anterior longitudinal fissure, viz. locus perforatus, corpora albicantia, tuber cinereum, commissure of the optic nerves, and lamina cinerea. On the sides of the cavity the optic thalami are <sup>Parts</sup> situate. In front of the space are the descending pillars of <sup>on the</sup> the fornix, with part of the anterior commissure of the cere- <sup>sides,</sup> brum in the 'interval between them. Behind, are the <sup>in front,</sup> posterior commissure and the pineal body. Crossing the <sup>and be-</sup> centre of the space, from one optic thalamus to another, is a band of gray matter — the soft commissure. <sup>hind.</sup>

This space communicates with the other ventricles of the <sup>Opening</sup> brain in the following way : — In front, it joins each lateral <sup>into</sup> ventricle through the foramen of Monro, and opens into the <sup>other</sup> fifth ventricle in the fetus. Behind, is an opening into the <sup>ventri-</sup> fourth ventricle, beneath the posterior commissure, which is <sup>cles.</sup> named aqueduct of Sylvius. At the lower part, in front, there is a depression opposite the infundibulum (iter ad infundibulum). The lining of the ventricle is continued into the neighbouring cavities through the different apertures of communication, and closes the iter ad infundibulum.

*Gray matter of the ventricle.* — A stratum of gray matter <sup>Gray</sup> is seen to cover most of the surface of the ventricle. At the <sup>matter of</sup> lower part of each optic thalamus, it envelops the crus of the <sup>the ven-</sup> fornix, and ascends to the septum lucidum ; and in the floor <sup>tricle.</sup> of the cavity it also exists in abundance, entering into the corpora albicantia, and uniting the structures that form the floor of the third ventricle. In the middle of the space it reaches from side to side, and forms most of the soft commissure.

The *anterior commissure* of the cerebrum is a round <sup>Anterior</sup> bundle of white fibres, which passes through each corpus <sup>commis-</sup> striatum, and connects the opposite hemispheres. To see <sup>sure :</sup> form and <sup>extent.</sup>

it in one half of its extent, the student should make the following dissection: —

To see it,  
open  
corpus  
striatum.

*Dissection.*—On the side on which the corpus striatum has been cut into, the commissure is to be followed into the interior of that body, by scraping away the gray matter (intra ventricular) with the handle of the scalpel. The commissure will be then seen to perforate the white fibres of the corpus striatum, and to pass through the other mass of gray matter (extra-ventricular) of the same body.

Position;

Free only in the middle line, where it lies before the pillars of the fornix, the anterior commissure perforates the corpus striatum, and passes in succession through the intra-ventricular gray mass, the white fibres, and the extra-ventricular grey matter. Lastly, the commissure pierces the white stratum bounding externally the corpus striatum, and ends in the roof of the inferior cornu of the lateral ventricle.

and  
course

to roof  
of in-  
ferior  
cornu.

Poste-  
rior com-  
missure.

The *posterior commissure* of the cerebrum is smaller than the anterior, and is placed above the opening into the fourth ventricle. Laterally it enters the substance of the optic thalamus.

Thala-  
mus  
opticus.

Form  
and po-  
sition.

The *thalamus opticus* (inferior ganglion of the cerebrum) will be best seen on that side on which the inferior cornu of the lateral ventricle has been opened. It is a square-shaped body, which forms part of the lateral and third ventricles, and is unattached where it enters into those cavities.

Upper  
surface.

Under  
part;

Inner  
side,

outer  
side,  
anterior,  
and pos-  
terior  
parts.

The upper surface projects in the floor of the lateral ventricle, and is marked, in front, by a prominence (anterior tubercle) near the *tænia semicircularis*. The under surface forms part of the roof of the inferior cornu of the lateral ventricle, and into it the *crus cerebri* is inserted. By the inner side this body enters into the third ventricle; and along its upper part, on this aspect, lies the peduncle of the pineal body. On the outer side are the corpus striatum, and the substance of the hemisphere. The anterior part looks to the foramen of Monro. And the posterior part, which is free in the inferior cornu of the lateral ventricle, presents inferiorly two small roundish tubercles, internal and external geniculate bodies, with which the optic nerve is connected.

Origin  
of optic  
nerve.

The *origin* of the *optic nerve* from the thalamus, and from the geniculate and quadrigeminal bodies, can now be well seen. At the back of the *crus cerebri* the optic tract



receives fibres from the optic thalamus, which it touches, and then divides into two terminal bands:—one of these is connected with the gray matter in the external geniculate body, and is continued onwards to one of the corpora quadrigemina (nates); the other is similarly connected with the internal geniculate body, and then continued to another of the quadrigeminal bodies (testis).

*Dissection.*—The origin of the fornix in the optic thalamus is next to be followed out. But the anterior commissure and the anterior part of the corpus callosum should be first cut along the middle line, so that the left hemisphere can be separated from the other; on this the crus of the fornix is to be traced downwards to the corpus albicans, and then upwards into the optic thalamus. Dissection.

*Anterior pillar of the fornix.*—The fornix begins in the thalamus opticus, near the tubercle on the upper surface. From this origin it descends in a curved direction to the corpus albicans, where it makes a turn like half of the figure 8, and furnishes a white envelope to the gray matter of that body. The crus then ascends, with a bend forwards, through the gray substance on the side of the optic thalamus, and is here joined by the fibres of the tænia semicircularis and the peduncle of the pineal gland. Lastly, the crus is applied to the like part of the opposite side to form the body of the fornix. Origin of fornix in optic thalamus;  
how forms corpus albicans.  
Joined by other fibres.

The *pineal body* and the *corpora quadrigemina*, which are placed behind the third ventricle, are to be next seen.

*Dissection.*—All the pia mater should be carefully removed from the surface of the quadrigeminal bodies, especially on the left side, on which they are to be examined. The posterior lobe of the hemisphere of the same side may be cut off. Dissection.

The *pineal gland* (conarium) is a small conical body, which is situate above the posterior commissure, and between the anterior pair of the corpora quadrigemina. In shape like the cone of a fir, it is less than a quarter of an inch in length, and has the base or wider part turned forwards. It is connected to the optic thalami by two white bands,—peduncles of the pineal body: these begin at the base of the pineal gland, and extending forwards, one on each side, along the inner part of the optic thalami, end by Pineal gland;  
position,  
shape,  
attachment to thalamus.

joining the crura of the fornix. The base of the gland is further connected by transverse white fibres with the posterior commissure.

Structure.

This body is of a red colour and vascular, and encloses a cavity. It contains in its substance large pale nucleated cells, with a few nerve fibres, and much calcareous material.

Corpora quadrigemina.

The *corpora quadrigemina* are four small bodies, which are arranged in pairs, right and left, and are separated by a median groove. Each pair is situate on the cerebral aspect of the peduncle of the cerebrum of the same side.

In pairs on each side.

Anterior one (nates) joins thalamus.

The anterior eminence (nates) is somewhat larger than the posterior, from which it is separated by a slight depression; it is oblong from before backwards, and sends forwards a white band to join the optic thalamus and the optic nerve.

Posterior one joins thalamus.

The posterior eminence (testis) is rounder in form and whiter in colour than the preceding: it has also a lateral white band, which is directed beneath the corpus geniculatum internum, and blends with the optic tract and the thalamus opticus.

Structure and their bands.

These bodies are small masses of gray substance enveloped by white, and are placed on the band of the fillet that forms the roof of the aqueduct of Sylvius. They send processes (brachia) to the optic thalamus, which are accessory parts to the peduncular fibres of the cerebrum.

Fillet of olivary body

*Fillet of the olivary body.*—If the upper margin of the cerebellum be pulled aside, a white band, about a quarter of an inch in width, will be seen to issue from the transverse fibres of the pons, and to be directed upwards to the corpora quadrigemina. This is the upper or commissural piece of the fillet (p. 205.), which enters the corpora quadrigemina, and joins beneath them over the Sylvian aqueduct, with the similar part of the opposite side.

passes beneath corpora quadrigemina.

Three sets of fibres in cerebrum.

STRUCTURE OF THE CEREBRUM.—In each cerebral hemisphere three principal sets of constituent fibres are recognised, viz. diverging, and both transverse, and longitudinal: the former are in part continuous with those of the spinal cord, and are supposed to form parts of the cerebrum, while the two latter join distant bodies, and are considered to be only connecting or commissural in their office.

Fibres of crus

A. *Peduncular or diverging fibres.*—In the crus cerebri

or the root of the cerebral hemisphere, two bundles of longitudinal fibres are collected; these are separated, in part, by gray matter, and are derived mediately from the spinal cord (p. 208.). From this source the hemisphere may be said to spring.

*Dissection.*—A complete systematic view of the diverging fibres cannot be given now, because the dissection necessary for that purpose would destroy parts that have not yet been seen. At this stage it is purposed to show chiefly the passage of those fibres from the crus through the two cerebral ganglia.

To trace the diverging fibres onwards, beyond the crus cerebri, through the corpus striatum, the nucleus caudatus of that body should be scraped away from above them; and this dissection should be made on the side on which the striate body and the optic thalamus remain uncut. In this proceeding the pecten of Reil comes into view, viz. gray matter passing between the white fibres, and giving the appearance of the teeth of a comb.

On taking away completely the prolonged part of the nucleus, others of the same set of fibres will be seen issuing from the outer side of the optic thalamus, and then radiating to the posterior and inferior lobes. After tracing those fibres, a part of the upper surface of the optic thalamus, that at the posterior end, may be taken away to denude an accessory bundle to the peduncular fibres, that comes beneath the corpora quadrigemina from the superior peduncle of the cerebellum.

Their *arrangement.*—The *diverging fibres* radiate from the peduncle of the cerebrum to the surface of the hemisphere, passing in their course through the two cerebral ganglia (optic thalamus and corpus striatum), and they form a conically-shaped mass, whose apex is below and base above.

The fibres that form the free or fasciculated part of the peduncle pass mostly through the middle of the striate body; whilst those on the opposite aspect of the peduncle, which form its tegmentum, are transmitted chiefly through the under part of the optic thalamus, though some pass through both corpus striatum and optic thalamus. In those two ganglionic bodies the fibres are greatly increased in number;

their accessory bands.

In the hemisphere they extend to convolutions.

and in the optic thalamus, they receive accessory bundles from the superior peduncle of the cerebellum (p. 233.), from the fillet of the olivary body, from one pair of the corpora quadrigemina, and from the corpora geniculata. On escaping from the striate body and the thalamus, the fibres radiate into the anterior, middle, and posterior parts of the cerebral hemisphere, forming the *corona radiata*. In the hemisphere the fibres are continued to the convolutions, but before reaching the circumference of the brain they decussate with the converging fibres of the corpus callosum. Their expansion in the hemisphere resembles a fan bent down in front and behind, forming thus a layer which is concave on the under side.

Fibres not reaching throughout.

Their *extent*.—It must not be supposed that all the fibres of the peduncle reach the surface of the brain, nor that all those at the circumference are originally derived from the peduncle; for some of the fibres of the crus cerebri end in the corpus striatum and the optic thalamus, especially the former; and others extend only from those ganglionic bodies to the surface of the hemisphere. Thus, in addition to the fibres that extend throughout, some connect the peduncle of the cerebrum with the ganglia, and others connect the ganglia with the convolutions on the exterior.

Source from cord.

Their *source*.—The fibres thus entering inferiorly the cerebrum through its peduncle, and continued thence to the periphery of the hemisphere, are derived from all three divisions of the medulla oblongata, viz. anterior pyramid, lateral column, and restiform body, and therefore directly from all the divisions of the spinal cord (p. 200.). The decussations between the fibres of opposite sides have been before referred to (pp. 201. 208.).

Commissural transverse fibres,

B. The *transverse commissural fibres* connect the hemispheres of the cerebrum across the middle line. These fibres give rise to the great commissure, or the corpus callosum (p. 214.), and to the anterior and posterior commissures (p. 223.). All these bodies have been already examined.

Commissural longitudinal fibres.

C. *Longitudinal fibres*.—Other connecting fibres pass from before backwards, uniting together parts of the same hemisphere, and having mostly a circular arrangement.

Are found

The fibres of this system are collected chiefly in the follow-



ing different bands, viz. the fornix, the tænia semicircularis, and the peduncles of the pineal body. Other longitudinal fibres may also be enumerated on the upper and under surfaces of the corpus callosum, along the middle line, together with the band of the convolution of the corpus callosum: all these last are connected with the anterior perforated spot of the base of the brain.

in fornix  
and its  
access-  
sory  
parts;  
and on,  
and  
under  
corpus  
callo-  
sum.

*Structure of the optic thalamus.*—On making sections of the optic thalamus on the side on which it is entire (the left), this body will be found to consist of layers of gray and white substance, at the upper and inner parts; and of the medullary fibres (tegumentum) of the peduncle of the cerebrum, at the lower and outer parts.

Optic  
thala-  
mus  
differs  
above  
and  
below.

*Corpus striatum.*—By slicing through the corona radiata on the right side, so as to expose the extra-ventricular part (nucleus lenticularis) of the corpus striatum, the extent and form of that mass, and the situation of the anterior commissure, will be apparent.

Section  
of corpus  
striatum  
from  
outside.

*Crus cerebri.*—A section may be made through the right peduncle of the cerebrum, to see the disposition and the thickness of the two layers of its longitudinal fibres, and the situation of the locus niger between them.

Section  
of crus  
cerebri.

*Dissection.*—The cerebellum is to be detached from the remains of the cerebrum, by carrying the knife through the optic thalamus, so that the cerebellum with the corpora quadrigemina, the crura cerebri, the pons, and the medulla oblongata, may remain connected together.

Proceed-  
ing to  
prepare  
cere-  
bellum.

When the cerebellum, united with the other parts mentioned above, has been detached from the cerebrum, all the pia mater is to be carefully removed from the fissure on its under surface, and the different bodies in that fissure are to be separated from one another. Lastly the handle of the scalpel should be passed along a sulcus, at the circumference of the cerebellum, between the upper and under surfaces.

Parts to  
be sepa-  
rated  
from one  
another.

## SECTION V.

### THE CEREBELLUM.

THE *cerebellum*, *little brain*, is flattened from above downwards, so as to be widest from side to side, and measures about four inches in this last direction. This part of the

Form  
and  
position

of cere-  
bellum.  
Divi-  
sions.

encephalon is situate in the posterior fossæ of the base of the skull, beneath the tentorium cerebelli. Like the cerebrum, it is incompletely divided into two hemispheres,—the division being marked by a wide groove along the under surface, and by a notch, at the posterior part, which receives the falx cerebelli.

No  
groove  
on the  
upper  
surface;  
halves  
joined by  
median  
part.

UPPER SURFACE.—On the upper aspect the cerebellum is raised in the centre, but is sloped towards the circumference. There is not any median sulcus on this aspect, and the halves are united by a central constricted part or isthmus, the superior vermiform process. Separating this surface from the under one, at the circumference, is the horizontal fissure, which is wide in front, and extends backwards from the pons to the middle line of the cerebellum.

Laminæ  
and  
their  
arrange-  
ment.

The surface of the cerebellum is marked by plates or laminæ, instead of convolutions, which are notched on the sides, and form segments of circles, with their convexity directed backwards, and with a concentric stratiform arrangement. On the upper aspect the laminæ pass from the one hemisphere to the other, with only a slight bending forwards of the most anterior in the superior vermiform process; but on the under aspect they join the sides of the different bodies, or commissures, in the median fissure. Between the laminæ are sulci or fissures, which are lined by the pia mater, and reach to different depths: the shallower of these separate the laminæ; but the deeper limit the lobes, and reach downwards to the white substance of the interior. Here and there the sulci are interrupted by cross laminæ.

Sulci are  
shallow  
or deep.

A fissure  
is pre-  
sent  
below,

The UNDER SURFACE is convex, being received into the fossæ of the skull, and is divided into hemispheres by a median hollow (vallecula).

which is  
called  
valley,

and con-  
tains ver-  
miform  
process.

The central sulcus, or the vallecula, receives the medulla oblongata, and is wider at the middle than at either the anterior or the posterior part. In the bottom of the hollow is a mass, named inferior vermiform process, which corresponds to the central part connecting the halves of the cerebellum on the upper surface: the two together constitute the general commissure of the halves of the cerebellum.

Consti-  
tuents of  
vermi-

*Constituents of vermiform process.*—Entering into the constitution of the inferior vermiform process are the follow-

ing eminences, which may be easily separated from one another with the handle of the scalpel : — Most anteriorly is a narrow body, the *uvula*, which is named from its resemblance to the same part in the throat; it is longer from before backwards than from side to side, and is divided into laminae. Its anterior projection into the fourth ventricle is named *nodule*, or laminated tubercle; and on its side is a ridge of gray matter, which is notched on the surface (*furrowed band*), and unites it with the almond-like lobe of the hemisphere. Connected to the nodule is a thin white layer on each side, the *medullary velum*; but this and the furrowed band will be seen in a subsequent dissection (p. 232.). Behind the uvula is a tongue-shaped body, named *pyramid*, which is elongated from side to side, and is marked by transverse laminae. Still farther back are certain transverse pieces extending between the posterior lobes of the hemispheres, of which they were considered by Reil to be the commissures.

LOBES OF THE HEMISPHERE. — Each hemisphere is subdivided into lobes, both on the upper and the under aspect; and issuing from its anterior part is a large stalk-like process, which is subdivided into three pieces, and connects the cerebellum with other parts, viz. an upper peduncle to the cerebrum, a middle one to the pons, and an inferior one to the medulla oblongata.

On the upper surface there are two lobes, anterior and posterior, which are separated by a sulcus, but the interval between them is not well marked. The *anterior* or square lobe extends back to a level with the posterior edge of the vermiform process; and the *posterior* reaches thence to the great horizontal fissure at the circumference.

On the under surface of the cerebellum, there are three lobes that are separated, as above, by sulci amongst the laminae, but these are not more distinct than on the upper surface : —

Beginning behind, the student will meet first the *posterior lobe*, which joins the commissural laminae behind the pyramid in the vallecule. Next in order is the *slender lobe*, which is connected with the posterior part of the pyramid, as well as with the other transverse laminae behind that body. And

and bi-  
ventral.

lastly, attached to the side of the pyramid, is the *biventral lobe*.

Two  
other  
lobes in  
valley.  
Amygda-  
loid

Two other lobes appear between the biventral lobe and the medulla oblongata:—One of these is the *amygdaloid lobe*, which projects into the vallecule opposite the uvula, and touches the medulla oblongata. The other is a small pyramidal slip, that is directed outwards over (the under surface being uppermost) the crus cerebelli, and is named *flocculus*, or subpeduncular lobe.

and flocc-  
culus.

Dissec-  
tion.

*Dissection.*—To see the flocculus and the posterior medullary velum, the biventral and slender lobes of the under surface are to be sliced off, on the left side, so that the amygdaloid lobe may be everted. The flocculus is then bared, and passing from it to the tip of the uvula is the thin white layer of the posterior velum; beneath the last a bit of paper may be inserted. The furrowed band on the side of the uvula can now be fully seen.

Position  
and

structure  
of flocc-  
culus.

*Flocculus and medullary velum.*—The position of the flocculus to the crus cerebelli, and in front of the biventral lobe, has been before mentioned. This body resembles the other lobes in structure, and may be considered a rudimentary lobe, for it is divided on the surface into laminae, and contains a white medullary centre, from which offsets are furnished to those divisions.

Poste-  
rior me-  
dullary  
velum.

Form  
and at-  
tach-  
ments.

Passing from the flocculus to the tip of the inferior vermiform process (nodule) is a thin white layer, the *medullary velum* (inferior or posterior), which serves as a commissure to the flocculi. On each side this band is semilunar in form, its anterior edge is free, but its posterior border is attached in front of the transverse furrowed band. In front of the nodule the pieces of opposite sides are united, and form the membranous velum.

Cere-  
bellum is  
solid in-  
ternally.

**INTERIOR OF THE CEREBELLUM.**—In the cerebellum there is not any cavity or ventricle enclosed, as in the cerebrum. In the interior there is a large white centre, corresponding to that of the cerebrum, which furnishes offsets to the laminae, and to other parts of the encephalon. The space of the fourth ventricle is between the cerebellum and the medulla oblongata.

Dissec-  
tion of

*Dissection.*—For the purpose of seeing the structure of the



laminae, an incision may be made across them on the upper laminae, surface of the left hemisphere.

And the medullary centre, with its contained corpus den- of centre, tatum, may be seen on the right side by removing all the laminae from the upper surface. This object may be accomplished by placing the scalpel in the horizontal fissure, at the circumference, and then carrying it inwards as far as the upper vermiform process, so as to detach the cortical stratum. If the corpus dentatum does not at first appear, thin slices and corpus dentatum. may be made till it is reached.

*Structure of the laminae.*—Each lamina consists of a A lamina has white internal, and a gray external substance. The white part is derived from the central medullary mass, and dividing, like the branching of a tree, ends in small lateral offsets, that enter the subdivisions of the laminae. side;

Besides the white stalk of the lamina, which is derived from the central mass, there are other white fibres that pass colla- teral white fibres ; from one lamina to another.

The stratum of gray matter, that envelops the white substance, resembles somewhat the cortical covering of the convolutions of the cerebrum. It is constructed of two strata, inner and outer, that can be distinguished by the difference in their colour. The superficial stratum is gray, and about equal to the other in thickness ; but the deeper one is of a rust-colour, and is generally thickest in the hollows between the laminae. and gray outside.

**MEDULLARY CENTRE.**—A large white mass occupies the centre of each cerebellar hemisphere, and contains in its substance a dentate body. From its surface offsets are furnished to the different laminae; and from the anterior part proceed three large processes or peduncles—superior, middle, and inferior. White centre of cerebellum. gives offsets, viz.

*a.* The *superior peduncle* (processus ad cerebrum) is directed forwards towards the testis. It is rather flat in shape, and forms part of the roof of the fourth ventricle : between the peduncles of opposite sides the valve of Vieussens is situate. Continuous behind, with the inferior vermiform process, its fibres receive an offset from the interior of the corpus dentatum, and then pass beneath the band of the fillet, and beneath the pair of the corpora quadrigemina of superior peduncle. is above fourth ventricle.

the same side, to enter the crus cerebri and the optic thalamus.

Its fibres  
decussate.

Beneath the corpora quadrigemina the internal fibres of the crus are directed inwards, through those continued from the fasciculus teres, and cross the corresponding fibres of the other side, forming thus a decussation like that of the pyramids\* (p. 201.). In this way the fibres of each peduncle end partly in the same, and partly in the opposite hemisphere of the cerebrum.

Has  
valve of  
Vieussens  
between  
the two.

Between the superior peduncles is the thin, translucent, white layer, the *valve of Vieussens* (velum medullare anterius), which forms part of the roof of the fourth ventricle. It is thin and pointed anteriorly, but widens behind, where it is connected with the under part of the vermiform process. Near the corpora quadrigemina the fourth nerve is attached to the upper aspect of the valve, the nerves of opposite sides being united; and near the lower part, the upper surface is marked by some gray transverse ridges.

Middle  
peduncle

*b.* The *middle peduncle* (processus ad pontem) is commonly named crus cerebelli, and is the largest of the three peduncular processes. Its fibres begin in the lateral part of the cerebellum, and are directed forwards to the pons, of which they form the transverse fibres, and in which they unite with the fibres of the peduncle of the opposite side. This peduncle is supposed to perform, for the cerebellum, the same office as the corpus callosum for the cerebrum, viz. to serve as a commissural or connecting piece.

is the  
commissure  
of  
cerebellum.

Inferior  
peduncle,

*c.* The *inferior peduncle* (processus ad medullam) passes downwards to the medulla oblongata, and forms part of the restiform body. Its fibres are connected chiefly with the laminæ of the upper surface of the cerebellum. It will be better seen when the fourth ventricle has been opened.

Fibres  
of middle  
peduncles,

*Course of the fibres.*—The fibres issuing in the peduncles from the cerebellar hemisphere connect it with its fellow, with the cerebrum, and with the spinal cord of the same side. The description already given of the middle peduncle, both here and with the pons, will suffice for its fibres.

\* This intercommunication was known to Reil, and was named "ansa," by him, but the decussation has been verified more recently by Stilling, *Ueber den Bau des Hirnknötens*: 1846.

The fibres of the upper peduncle are continued into the of upper, crus cerebri, and thus form part of the diverging cerebral set of fibres; but before they reach their final destination there is a partial decussation of the fibres, so that those of the right half of the cerebellum are continued to the left half of the cerebrum, and *vice versâ*.

The fibres of the lower peduncle enter the cord, and connect the cerebellum with all three portions of the half of the medulla oblongata of the same side; and so, indirectly, with the corresponding half of the cord, except the small posterior median column: for fibres connect it with the anterior pyramid, with the lateral tract or column, and with the restiform body.

The *dentate body* (corpus dentatum) is contained in the white fibres of the cerebellum, and resembles in structure that in the corpus olivare of the medulla oblongata. This body measures three fourths of an inch from before backwards, and is situate near the inner part of the white centre. It consists of a thin, wavy, grayish-yellow stratum, which is so arranged as to form a small capsule; this bag is open at the anterior part, and encloses a nucleus of whitish matter. Through its anterior aperture issues a band of fibres, from the nucleus, to join the superior peduncle.

*Dissection.*—One other section must be made to show the fourth ventricle and the structure of the vermiform process. Let the knife be carried vertically through the centre of the upper vermiform process (the cerebellum still resting on its under surface), and then, on separating the halves of the cerebellum, the structure of the central part, as well as the boundaries of the fourth ventricle, may be observed.

*Structure of the vermiform process.*—The vermiform processes (upper and lower) of the cerebellum are united in one central part; and this connects together the hemispheres. Internally, the structure of this connecting piece is the same as in the rest of the cerebellum, viz. a central white stalk, with lateral branches for the laminæ. Here the branching appearance of a tree (*arbor vitæ*) is best seen, in consequence of the stalks being longer, and the laminæ more divided.

The **FOURTH VENTRICLE** (*fossa rhomboidalis*) is a space between the cerebellum and the posterior aspect of the

medulla oblongata and pons. It has the form of a lozenge, with the points placed upwards and downwards. The upper angle reaches as high as the upper border of the pons; and the lower, to a level with the inferior part of the olivary body. Its greatest breadth is at the spot where the crus cerebelli is connected with the medulla and pons; and a transverse line in this situation would divide the hollow into two triangular portions. The lower of those two portions has been named the *calamus scriptorius*, from its resemblance to a writing pen.

The lateral boundary is more marked at the upper than at the lower part. For about half way down, the cavity is limited on each side by the superior peduncle of the cerebellum, which projects over it, forming part as well of the roof; and along each side of the lower half lies the eminence of the restiform body.

The roof of the space is somewhat arched, and is formed above by the valve of Vieussens, and the under part of the vermiform process; and, towards the lower part, by the thin nervous stratum of the ligula (p. 199.), and by the reflection of the pia mater from the spinal cord to the surface of the vermiform process.

The floor of the ventricle corresponds to the posterior surfaces of the medulla oblongata and pons, and is grayish in colour. Along its centre is a median groove, that ends below, at the point of the calamus and within the swollen part of the posterior pyramid, in a minute hole,—the remains of the canal of the cord. On each side of the groove is a spindle-shaped elevation, the *fasciculus s. eminentia teres*. This eminence reaches the whole length of the floor, and is pointed and little marked inferiorly, where it is covered by gray substance; but it becomes whiter and more prominent superiorly, and its widest point is opposite the attachment of the crus cerebelli. It is formed by the fibres derived from the lateral tract and the restiform body, which ascend to the cerebrum. The outer border of the eminence is limited externally by a slight groove, which (in some bodies well marked) will point out the position of two fossæ (fovea anterior et posterior). The *posterior fossa* is near the beginning of the groove, and the *anterior* is opposite the crus cerebelli. At the top of the anterior fossa is a collection of



very dark "gray substance" which has a bluish appearance, as it is seen through the thin stratum covering it, and is named *locus cæruleus*\*; and a bluish streak (*tænia violacea*) <sup>locus cæruleus,</sup> is continued upwards, at the outer edge of the *eminentia teres*, to the opening in the top of the fourth ventricle. Crossing the floor on each side, opposite the lower border of the pons, are some white streaks, that vary much in their arrangement, and sometimes are not to be recognised. They <sup>white striæ.</sup> issue from the central median fissure, and enter the *crus cerebelli*, and the auditory nerve (p. 202.); but one may oftentimes be seen to enter the *locus cæruleus*.

Besides the objects above mentioned, there are other <sup>Eminences of nerve nuclei.</sup> eminences in the floor of the ventricle, that have been referred to by Stilling as indicating the position of the nuclei of origin of certain nerves. In the lower half of the ventricle—the part called *calamus scriptorius*—are three somewhat triangular eminences on each side for the eighth and ninth nerves:—One of these, viz. that for the ninth nerve, <sup>In lower half;</sup> is close to the middle line, and corresponds to the lower <sup>of ninth,</sup> pointed part of the *fascic. teres*. The other two are outside that *fasciculus*, and are placed in a line one above another, but separated by a well-marked groove; the lower of the two is the nucleus of the *vagus*, and the upper, that of the <sup>of vagus,</sup> *glosso-pharyngeal*. Running into the *vagus* nucleus, below, <sup>glosso-pharyngeal,</sup> is that of the small portion of the spinal accessory nerve, <sup>spinal accessory.</sup> which begins at the point of the fourth ventricle, close to the middle line, and extends upwards and outwards. In the upper half of the space some nerves take their origin, <sup>In upper half,</sup> but there is only one projection pointing out the locality. This is the common nucleus of the sixth and the facial <sup>of the sixth and facial.</sup> nerve: it is a half globular elevation on the outer part of the *eminentia teres*, about a line above the white cross *striæ* on the floor, and close to the lower end of the *fovea anterior*.

The fourth ventricle communicates at the upper part with the third ventricle through the Sylvian aqueduct; and with the sub-arachnoid space of the cord and brain, through an aperture in the *pia mater* that intervenes between the <sup>Openings of the ventricle</sup>

\* The term *locus cæruleus* seems to be applied to the spot, for the dark vesicular matter in it has been named *substantia ferruginea*.

medulla and the cerebellum: laterally, the ventricular space is extended between the cerebellum and the side of the medulla oblongata. The lining of the other ventricles is prolonged into this by the aperture of communication with the third.

and its  
lining.

Choroid  
plexus of  
the ca-  
vity.

In this ventricle is a vascular fold, or a choroid plexus, on each side, similar to the body of the same name in the other ventricles. It is attached to the inner surface of the membrane (pia mater), that closes the ventricle between the medulla and the cerebellum, and it extends upwards on the side. Its vessels are supplied by the inferior cerebellar artery.

Gray  
matter,  
two  
kinds.

*Gray matter of fourth ventricle.*—The gray matter in connection with the floor of the fourth ventricle exists in the form of masses, and as a surface-covering.

Special  
deposits,

surface  
stratum.

The special collections, at least those that are to be detected on the surface, have been already referred to, and those that are deeper placed are described with the origin of the nerves from them. The surface-covering forms a tolerably thick stratum, that is continuous below with the central gray matter of the cord, and extends upwards to the aqueduct of Sylvius.

TABLE OF THE CHIEF ARTERIES OF THE HEAD AND NECK.

[illegible]

TABLE OF THE CHIEF VEINS OF THE HEAD AND NECK.

Brachio-cephalic is formed by the union of	Internal jugular -	1. Lateral sinus -	{ Superior longitudinal sinus inferior longitudinal sinus straight sinus occipital sinuses ophthalmic vein superior petrosal inferior petrosal.	
			{ Meningeal branches pharyngeal.	
			{ Superficial dorsal lingual ranine.	
		2. ascending pharyngeal -	{ Angular - - { Supra-orbital frontal palpebral nasal.	
			{ inferior palpebral dorsal and lateral nasal veins	
		3. lingual -	{ alveolar or maxillary - { Alveolar branches infra-orbital descending palatine naso-palatine vidian.	
			{ coronary { superior inferior	
		4. facial -	{ buccal masseteric labial submental inferior palatine tonsillitic glandular.	
			{ Mastoid vein cervical.	
			{ Thyroid laryngeal.	
			{ middle thy- roid.	
			{ 1. Vertebral { Spinal deep cervical ascending cervical.	
			{ 1. Internal maxillary - { Middle meningeal inferior dental deep temporal pterygoid masseteric.	
	{ 2. temporal - - { Anterior posterior middle temporal parotid anterior auricular transverse facial.			
	subclavian -	2. external jugular -	{ 3. posterior auricular - { Auricular stylo-mastoid.	
			{ 4. branch of the inter- nal jugular	
			{ 5. supra-scapular - { Supra-spinal infra-spinal.	
		{ 6. transverse cervical - { Superficial cervical posterior scapular.		
		3. anterior jugular.		
		4. superior intercostal of the right side.		



## TABLE OF THE CRANIAL NERVES.

1. First nerve - Filaments to nose.
2. Second nerve - To retina of the eye.
3. Third nerve - To muscles of orbit.
4. Fourth nerve - To oblique muscle.

5. Fifth or tri-facial nerve	Ophthalmic -	{	Meningeal.			
			lachrymal -	{	Lachrymal palpebral.	
			frontal -	{	Supra-orbital supra-trochlear.	
	ophthalmic or lenticular ganglion -	{	nasal -	{	To lent. ganglion ciliary nerves infra-trochlear nasal.	
			Connecting branches	{	To nasal nerve to the third nerve to sympathetic.	
	Superior maxillary -	{	Ciliary nerves -			
			Orbital branch -	{	Malar temporal.	
			to Meckel's ganglion posterior dental anterior dental infra orbital.			
	Meckel's ganglion -	{	Internal branches -	{	Nasal naso-palatine.	
			ascending -	-	To the orbit.	
		{	descending -	{	Anterior palatine posterior external.	
			posterior -	{	Vidian pharyngeal.	
	Inferior maxillary -	{	Small or muscular division -	{	deep temporal masseteric buccal pterygoid.	
			large or inferior division -	{	Auriculo-temporal -	Articular, and to meatus parotid auricular temporal.
					gustatory -	To sub-maxillary and sub-lingual ganglia to hypoglossal to the tongue.
		{		{	inferior dental -	Mylo-hyoid labial incisor.
	Otic ganglion -	{	Connecting branches	{	To Jacobson's nerve to the fifth and sympathetic.	
		{	Branches for muscles.			
	Submaxillary ganglion -	{	Connecting branches	{	To the gustatory, chorda tympani, and sympathetic.	
		{	branches to the gland and the mucous membrane.			

TABLE OF THE CRANIAL NERVES—*continued.*

6. Sixth nerve    To external rectus.

7. Seventh nerve	Portio dura -	Connecting branches	{ To join auditory to Meckel's ganglion tympenic and sympathetic nerves the chorda tympani.	
		Branches for distribution	{ Posterior auricular digastric branch stylo-hyoid branch	
	portio mollis -		temporo-facial	{ Temporal malar infra-orbital.
			cervico-facial	{ Buccal supra-maxillary infra-maxillary.
			To the portio dura nerve to cochlea.	
		nerve to vestibule	{ To the common sac to the sacculus to the semi-circular canals.	
8. Eighth nerve	Glosso-pharyngeal -	Connecting branches	{ To vagus to sympathetic Jacobson's nerve	
		Branches for distribution	{ To carotid artery to the pharynx tonsillitic branches muscular lingual.	
	pneumo-gastric -	Connecting branches	{ To glosso-pharyngeal sympathetic and auricular nerves to the hypoglossal	
		Branches for distribution -	Pharyngeal nerve	{ External laryngeal ascending { to the descending { mucous { membrane { to join the inferior { laryngeal.
			superior laryngeal	
			cardiac nerves	
		inferior laryngeal	{ Cardiac oesophageal, tracheal to constrictor and muscles of larynx to join superior laryngeal.	
	spinal accessory -	Connecting branches	{ To pneumo-gastric to the cervical plexus	
		Branches for distribution	{ To sterno-mastoideus and trapezius.	
	9. Ninth or hypoglossal nerve	Connecting branches	{ To the pneumo-gastric nerve to the sympathetic to loop of atlas to gustatory nerve.	
Branches for distribution		{ Descendens noni thyro-hyoid nerve to the lingual muscles and tongue.		

TABLE OF THE SPINAL AND SYMPATHETIC NERVES OF THE  
HEAD AND NECK.

*Spinal Nerves.*



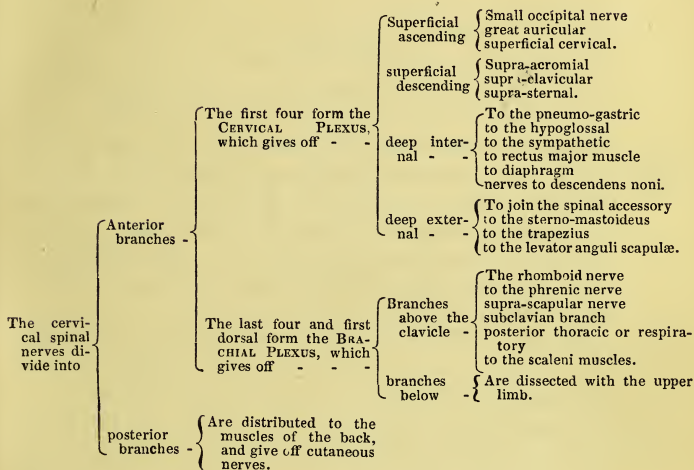

*Sympathetic Nerve.*



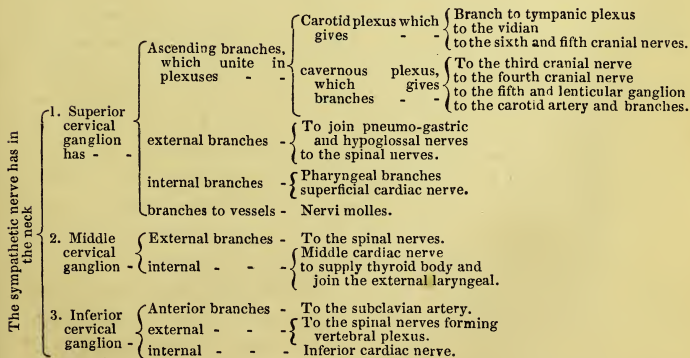

## CHAPTER III.

## DISSECTION OF THE UPPER LIMB.

## SECTION I.

## THE WALL OF THE THORAX AND THE AXILLA.

Direction for the dissection.

THE parts included in this Section, viz. the wall of the chest and the axilla, are to be learnt within a fixed time, in order that the examination of the thorax may be undertaken. Whilst the dissection of the thorax is in progress, the student will have to discontinue his labours on the upper limb; but, on the completion of that cavity, he must be ready to begin the part of the back that may belong to him.

Position of body.

*Position.* — Whilst the body lies on the back, the thorax is to be raised to a convenient height by a block, and the arm, being slightly rotated outwards, is to be placed at a right angle to the trunk of the body. Before the dissection is begun, attention should be given by the student to the chief depressions on the surface, to the prominences of muscles, and to the projection of the bones; because these serve as guides to the position of objects beneath the skin.

Marking of surface. Arm-pit.

*Surface-marking.* — Between the arm and the chest is the hollow of the arm-pit, in which the large vessels and nerves of the limb are lodged. The extent of this hollow may be seen to vary much with the position of the limb to the trunk; for in proportion as the arm is elevated, the boundaries are carried upwards, and rendered tense, and the depth of the space is diminished. In this spot the skin is of a dark colour, and is furnished with hairs, and large sweat glands. If the arm is forcibly raised and moved in different directions, whilst the fingers of one hand are placed in the arm-pit, the head of the humerus may be recognised.

Shoulder.

On the outer side of the limb is the prominence of the shoulder; and immediately above it is an osseous arch, which is formed internally by the clavicle, and externally by the spine and the acromion process of the scapula. Con-



tinued downwards from about the middle of the clavicle, between the pectoral and deltoid muscles, is a slight depression, in which the coracoid process can be felt near that bone. A second groove is sometimes seen extending outwards from the sternal end of the clavicle; this corresponds to the interval between the clavicular and sternal origins of the great pectoral muscle.

Along the front of the arm is the prominence of the biceps Arm. muscle; and on each side of that muscle is a groove, which subsides inferiorly in a depression in front of the elbow-joint. The inner of the two grooves is the most marked, and corresponds to the position of the brachial vessels.

If the elbow-joint be semiflexed, the prominences of the Elbow-joint. outer and inner condyles of the humerus will be rendered evident, especially that on the inner side of the limb. Below the outer condyle, and separated from it by a slight interval, is the projection of the head of the radius, which will be recognised by rotating this bone, the fingers at the same time being placed over it. At the back of the articulation is the prominence of the olecranon.

*Dissection.*—The dissection is to be commenced by raising the skin from the side of the chest, and from the arm-pit, so as to lay bare the great pectoral muscle and the hollow of the axilla beneath it. These parts may be denuded by means of the following incisions:—one is to be made along the middle of the sternum (its whole length); another is to be continued along the clavicle for the inner two thirds of the length of that bone, and thence down the front of the arm as low as the fold of the arm-pit. From the xiphoid cartilage two other cuts are to be directed outwards:—one is to extend along the anterior fold of the arm-pit, till it is a little below the extremity of the other cut at that spot, and is then to be turned across the inner part of the arm, as far as to the posterior fold of the axilla. The remaining incision is to pass horizontally outwards over the side of the chest, opposite the xiphoid cartilage, as far back as to a level with the posterior fold of the arm-pit. The two flaps now marked out should be reflected outwards, and be left attached to the body, in order that they may be afterwards used for the preservation of the part.

Dissec-  
tion to  
raise the  
integu-  
ment.

The *subcutaneous fascia* of the thorax resembles the same Fasciæ,

superficial,

structure in other parts of the body; but in this locality the superficial layer does not contain much fat.

deep.

Beneath the subcutaneous layer is a *deeper* and stronger *special fascia* that closely invests the muscles, and is continuous with the deep fascia of the arm. It is thin on the side of the chest, but becomes much thicker where it is stretched across the axilla. An incision through it, over the armpit, will render evident its increased strength in this situation, and its connections with the muscular folds of the axilla; and if the fore-finger be introduced through the opening, some idea will be gained of its capability of confining an abscess in that hollow.

Dissection of cutaneous nerves of the chest.

*Dissection.*—The cutaneous nerves of the side of the chest are next to be sought in the fat. Some of these (from the cervical plexus) will be found crossing the clavicle at the middle, and at the inner part; others (anterior cutaneous of the thorax) appear at the side of the sternum,—one from each intercostal space; and others (lateral cutaneous of the thorax) should be sought along the side of the chest, about one inch below the anterior fold of the axilla, there being one from each intercostal space except the first. As soon as the last mentioned nerves appear through the muscles, they are divided into an anterior and a posterior branch: in the two highest nerves the posterior branches are larger than in the rest; they are to be followed across the arm-pit, and a junction is to be found with a branch (nerve of Wrisberg) of the brachial plexus.

Descending cutaneous nerves of the cervical plexus.

*Cutaneous nerves of the cervical plexus.*—These cross the clavicle, and are distributed to the integuments over the pectoral muscle. The most internal branch (sternal) lies near the inner end of the bone, and reaches but a short distance below it. Other branches (clavicular), two or more in number, and of larger size, cross the centre of the clavicle, and extend to near the lower border of the pectoralis major; these join one or more of the anterior cutaneous nerves of the thorax.

Cutaneous branches of the intercostal nerves. Are in two rows.

The *cutaneous nerves of the thorax* are derived from the trunks of the intercostal nerves between the ribs. Of these there are two sets:—one, the lateral cutaneous nerves of the thorax, arise from the trunks of the nerves about midway between the spine and the sternum; the other set, the

anterior cutaneous nerves of the thorax, are the terminations of the same intercostal trunks at the middle line of the body.

The *anterior cutaneous* nerves, after piercing the pectoral muscle, are directed outwards in the integuments in the form of slender filaments. The offset of the second nerve joins a cutaneous branch of the cervical plexus; and the others supply the mammary gland and the integuments. Small cutaneous branches of the internal mammary vessels are found with these nerves.

The *lateral cutaneous* nerves come between the digitations of the serratus muscle, and divide immediately into an anterior and a posterior branch. There is not usually any lateral cutaneous nerve to the first intercostal trunk; and that of the second intercostal trunk wants commonly the anterior of the two offsets, into which the other lateral cutaneous nerves bifurcate.

The *anterior branches* bend forwards over the pectoral muscle, and furnish offsets to the mammary gland and the integuments. The lowest also give twigs to the digitations of the external oblique muscle.

The *posterior branches* are distributed to the integuments over the latissimus dorsi muscle and the back of the scapula. The branch from the second intercostal nerve is larger than the rest, and, perforating the fascia of the axilla, supplies the integument of the arm (p. 277.), from which circumstance it is named *intercosto-humeral*. As it crosses the axilla it is divided into two or more pieces, and is connected to the nerve of Wrisberg by a filament of variable size. The branch of the third intercostal also gives filaments to the arm-pit and the inner part of the arm.

The MAMMA, or the breast, is the gland for the secretion of the milk, and is situate on the front of the chest, though somewhat towards the lateral aspect.

The gland is hemispherical in form, and is placed over the great pectoral muscle, but it is rather most prominent at the inner and the lower part. Its dimensions and weight vary greatly. In a breast that is not enlarged by lactation, the mamma measures commonly about four inches in each direction; and extends longitudinally from the third to the sixth or seventh rib, and transversely from the side of the sternum to the axilla. Its depth is about one inch and a

half. The weight of the breast ranges from six to eight ounces.

Nearly in the centre of the gland (rather to the inner side of the centre) is the conical or cylindrical projection of the nipple or mamilla. This projection is about half an inch or rather more in length, is slightly turned outwards, and presents in the centre a shallow depression, where it is likewise rather redder. Around the nipple is a coloured ring, the areola, about an inch in width, whose tint is influenced by the complexion of the body, and, in life also, during the time of menstruation, pregnancy, and lactation. The skin both of the nipple and its areola is provided with numerous papillæ and lubricating glands; and on the surface are some tubercles marking the position of the ducts of those glands.

In the male the mammary gland resembles that of the female in general form, for it is prominent, though in a much less degree; and it possesses a small nipple, which is surrounded by an areola provided with hairs. Farther than this the similitude does not hold, for the glandular or secretory structure is very imperfect.

*Structure.*—In its texture the mamma resembles those compound glands that are formed by the vesicular endings of branched ducts. During lactation the glandular mass is of a reddish white colour, and consists of small vesicles, which are united to form lobules and lobes. Connected with each lobe is an excretory or lactiferous duct; and the whole is surrounded, and bound together by areolar tissue.

A *cellular layer*, containing fat, surrounds the gland, and penetrates into the interior, subdividing it into lobes. Some fibrous septa fix the gland to the skin, and support it; these are the ligamenta suspensoria of Sir A. Cooper. In the ultimate structure of the gland, in the nipple, and in the areola, there is not any fatty substance.

*Vesicles, lobules, and lobes.*—The little vesicles or cells at the ends of the most minute ducts are lenticular or rounded in shape, and when filled with milk or mercury are just visible to the naked eye, being about the size of a small pin-hole in paper.—(Cooper.) Each is surrounded externally by a close vascular network. A collection of the vesicles around their duct forms the smallest divisions of the gland,



viz. lobules or glandules, which vary in size from a pin's head to a small tare. By the union of the lobules the lobes are produced, of which there are about twenty altogether, and each is provided with a distinct duct.

The *ducts* issuing from the several lobes are about twenty in number, and are named from their office *galactopherous* ducts; they converge to the areola, where they swell into oblong dilatations or reservoirs (*sacculi*) of one-sixth to one-third of an inch in width. Onwards from that spot the ducts become straight, and are continued through the nipple, nearly parallel to one another, and gradually narrowing in size, to open on its summit by apertures varying from the size of a bristle to that of a common pin. Like other excretory ducts, the milk tubes consist of an external or fibrous, and an internal or mucous coat; they are sheathed also by a scaly or pavement epithelium, and in the reservoirs the epithelial lining is said to be columnar. In the nipple the ducts are surrounded by elastic fibrous tissue.

Some of the lubricating *glands* beneath the skin of the nipple and that of the areola are simple sebaceous glands, but others are larger aggregate glands that open in the tubercles before mentioned.

*Bloodvessels, nerves, and lymphatics.*—The *arteries* of the breast are supplied by the axillary, internal mammary, and intercostal arteries, and enter both surfaces of the organ. The vessels on the cutaneous surface supply branches to the nipple, which pass from base to apex, being nearly parallel. The *veins*, after issuing from the substance of the breast, are thus disposed:—some form a plexus on the anterior aspect, and a circle around the areola, and end principally in the axillary and internal mammary trunks; but others enter one or more of the intercostal veins, or ascend over the clavicle to join the veins of the neck. In the nipple the veins have an arrangement like that of the arteries. The *nerves* are supplied from the anterior and lateral cutaneous nerves of the thorax, viz. those of the third, fourth, and fifth intercostal nerves. The *lymphatics* pass either from the inner or the outer part of the gland: at the former side they accompany the branches of the internal mammary artery, and open into the anterior mediastinal glands; and on the latter, they reach the axillary glands.

*Dissection.*—With the arm in the same position with respect to the trunk, the student is first to remove the fascia and the fat from the surface of the great pectoral muscle.

In this proceeding the scalpel should be carried in the direction of the fibres, viz. from the arm to the thorax ; and the dissection may be begun either at the upper or lower border of the muscle, according as the one or the other may be the most convenient on the opposite sides of the body.

and the  
arm-pit.

The fascia and the fat are then to be taken from the arm-pit, but the numerous vessels, nerves, and glands contained in the space, are to be left uninjured. The dissection will be best begun, at the outer part, by removing the fascia from the large axillary vessels, where these are about to quit the space and enter the arm. Following upwards those bloodvessels, the student will arrive at the branches that are directed towards the chest, viz. the long thoracic under cover of the anterior boundary, and the circumflex and subscapular vessels and nerves on the posterior boundary of the axilla. Some arterial twigs enter the axillary glands, and a few should be traced out. In taking away the fascia from the posterior boundary of the space, so as to follow the muscles to their insertion into the humerus, a small nerve (internal cutaneous of the musculo-spiral) should be looked for towards the great vessels.

#### THE AXILLA.

Situa-  
tion and  
form of  
the arm-  
pit.

The axilla, or arm-pit, is the hollow between the arm and the chest. It is somewhat conical in form, and has the apex upwards at the root of the neck. The space is larger near the thorax than at the arm, and its boundaries are as follows: —

Bounda-  
ries.

*Boundaries.* — In front and behind the space is limited by muscles passing from the trunk of the body to the upper limb, and the folds of the axilla are constructed by the unattached parts of those fleshy strata. In the anterior boundary are the two pectoral muscles, but these take unequal shares in its construction in consequence of the difference in their shape and size: for the pectoralis major extends over the whole front of the space, reaching from the clavicle to the lower edge of the anterior fold ; but the pectoralis minor, which is a narrow muscle, corresponds only to the middle part or third of that fold. In the posterior boundary, from above downwards, are the subscapularis, the

The  
pectoral  
muscles  
in front,

and  
latissi-  
mus

teres major, and the latissimus dorsi muscles : this boundary reaches lower than the anterior, especially near the humerus, and its lower margin, which is formed by the latissimus dorsi, projects beyond the level of the subscapularis. teres and subscapularis behind.

On the inner side of the arm-pit are the first four ribs, with their corresponding intercostal muscles, and the part of the serratus magnus that takes origin from those bones. Parts at the inner and outer sides. On the outer side the space has but small dimensions, and is limited by the humerus, and by the biceps and coracobrachialis muscles.

The apex of the hollow is situate between the clavicle, the upper margin of the scapula, and the first rib; and the fore finger may be introduced into the space, for the purpose of ascertaining its depth, as well as its upper boundary. Situation of the apex and base. The base or widest part of the conically-shaped interval is turned downwards, and is closed by the thick aponeurosis that reaches from the anterior to the posterior fold.

*Contents of the space.* — In the arm-pit are contained the axillary vessels and the brachial plexus, with their branches; Contents of the space. some branches of the intercostal nerves; together with lymphatic glands, and a large quantity of loose cellular tissue and fat. The position of all these, with reference to the boundaries of the space, is to be carefully studied.

*Position of the trunks.* — The large axillary vessels cross the space obliquely between the neck and the upper limb. Position The part of these vessels, that can now be seen, reaches beyond the line of the anterior fold of the arm-pit, and is covered only by the common superficial layers, viz. the skin, the fatty or superficial fascia, and the deep fascia. and connections of the axillary vessels. Behind the vessels are the tendons of the latissimus and teres muscles. On looking into the arm-pit, from below, the axillary vein will be found to lie to the thoracic side of the artery, and to conceal it. After the vein has been drawn aside, the arterial trunk will be seen to lie amongst the large nerves of the upper limb, with the median nerve to the outside; the ulnar, and the small nerve of Wrisberg to the inner side; the internal cutaneous generally in front of, and the musculo-spiral nerve behind it. This part of the artery gives branches to the side of the chest and to the shoulder. The vein, likewise, receives some branches in this spot.

Situation of branches of vessels and nerves on the boundaries of the arm-pit.

*Position of the branches.*—The several branches of the large vessels and nerves have the undermentioned position with respect to the boundaries. Close to the anterior fold, and rather concealed by it, the long thoracic artery extends to the side of the chest; and taking the same direction, though nearer the middle of the arm-pit, is a small companion vein (external mammary). Extending along the posterior fold, within its lower margin, and in contact with the edge of the subscapularis muscle, are the subscapular vessels and nerves; and near the humeral end of the subscapularis the posterior circumflex vessels and nerve bend backwards beneath the large axillary trunks. On the inner boundary, near the upper part, are a few inconsiderable branches of the superior thoracic artery, which ramify on the serratus muscle; but these are commonly so unimportant, that this part of the axillary space may be considered free from vessels in respect of any surgical operation. Lying on the surface of the serratus magnus muscle, is the external respiratory nerve of Bell; and perforating the inner boundary of the space, are the lateral cutaneous nerves of the thorax,—two or more offsets of which are directed across the axilla to the arm, and receive the name intercosto-humeral.

Lymphatic glands of the axilla.

The *lymphatic glands* occupy principally the lower part of the axilla, and lie nearer the chest than the arm. Commonly they are ten or twelve in number; but in this particular, as well as in size, they vary much. By their lower ends the glands receive the lymphatic vessels of the arm, of the fore part of the thorax, of the mamma, and of the posterior surface of the back: their efferent ducts unite to form a trunk that opens in the neck, into the lymphatic duct of the same side, or into the subclavian vein by a separate tube. Small vascular twigs from the branches of the axillary vessels are furnished to the glands.

end in the lymphatic duct.

Pectoralis muscle.

Origin from chest and clavicle.

The PECTORALIS MAJOR is a triangularly-shaped muscle, which has its base at the thorax and its apex at the arm. It arises internally from the front of the sternum, and the cartilages of the true ribs except the last; superiorly, from the sternal half of the clavicle; and inferiorly from the aponeurosis of the external oblique muscle of the abdomen. From this wide



origin the fibres take different directions, — those from the clavicle being inclined obliquely downwards, and those from the lower ribs upwards, beneath the former; and all end in a tendon, which is *inserted* into the outer edge of the bicipital groove of the humerus. This muscle bounds the axilla anteriorly, and is connected sometimes to its fellow by fibres in front of the sternum. Besides the superficial structures and the mamma, the platysma covers the pectoralis major close below the clavicle. A cellular interval, which corresponds to the depression on the surface, separates the clavicular from the sternal attachment. One border (upper) is in contact with the deltoid muscle, and with the cephalic vein and a small artery; and the lower border forms the margin of the anterior fold of the axilla.

Insertion  
into the  
hume-  
rus.

Parts<sup>1</sup>  
covering  
it,

and <sup>1</sup>  
along  
the  
borders.

*Dissection.*—It will now be necessary to cut the great pectoral muscle, but this may be done in the following manner. First, only the clavicular part is to be divided, so that a branch of nerve and artery to the muscle may be found, and a thin membrane around the blood vessels be prepared. By raising the cut part of the muscle, and carefully removing, with the handle of the knife, the fat that appears above the border of the small pectoral muscle, the membranous sheath (costo-coracoid), that contains the axillary vessels and nerves, will be seen; at the same time the cephalic vein will be detected crossing inwards to the axillary vein. A branch of nerve (anterior thoracic), and the acromial thoracic artery perforate this tube of membrane, and are to be followed to the pectoral muscles.

Dissec-  
tion  
of the  
parts be-  
neath  
pecto-  
ralis.

The remaining part of the pectoralis major may be cut about its centre, and the pieces thrown inwards and outwards. Any fat, now coming into view, is to be removed, and the insertion of the tendon of the pectoralis is to be followed to the humerus. The parts beneath the pectoral muscle are now laid bare.

Its inser-  
tion.

*Insertion of the pectoralis.*—The tendon of this muscle consists of two parts, anterior and posterior, at its attachment to the bone; the anterior receives the clavicular and upper sternal fibres, and joins the tendon of the deltoid muscle; and the posterior gives attachment to the lower ascending fibres. The tendon is one inch and a half to two inches wide, and sends upwards one expansion over the bicipital

Tendon  
of inser-  
tion of  
pecto-  
ralis.



groove to the head of the humerus, another backwards to line the groove, and a third to the fascia of the arm.

Parts  
covered  
by the  
muscle.

*Parts covered by the pectoralis.*—The great pectoral muscle covers the pectoralis minor, and forms alone, above and below that muscle, the anterior boundary of the axilla. Between the pectoralis minor and the clavicle it conceals the subclavian muscle, the sheath containing the axillary vessels, and the branches that perforate the sheath. Below the small pectoralis it lies on the side of the chest, on the axillary vessels and nerves, and, near the humerus, on the biceps and coraco-brachialis muscles.

Pectora-  
lis minor  
arises  
from  
chest ;

The PECTORALIS MINOR resembles the preceding muscle in shape, and is extended like it from the thorax to the arm. Its *origin* is connected, by means of slips, with the front and the upper border of the third, fourth, and fifth ribs, external to their cartilages ; and between the ribs, with the aponeurosis covering the intercostal muscles. The fibres converge to their *insertion* into the upper surface of the anterior half of the coracoid process of the scapula. This muscle is placed before the axillary space, and assists the pectoralis major in forming the middle part of the anterior boundary. In that position it conceals the axillary vessels and the accompanying nerves, and two small anterior thoracic nerves. The upper border lies near the clavicle, but between it and that bone is an interval of a somewhat triangular form. The lower border projects beyond the pectoralis major, close to the chest ; and along it the long thoracic artery lies. The tendon of insertion is united with that of the coraco-brachialis and the short head of the biceps.

inserted  
into sca-  
pula.

Connec-  
tions  
with  
parts  
around.

Costo-  
coracoid  
mem-  
brane

conceals  
subcla-  
vius, and  
forms a  
sheath  
around  
vessels.

The *costo-coracoid membrane*, or ligament, receives this name from its insertion on the one side into the rib, and on the other into the coracoid process of the scapula. Between those points of attachment it is connected to the clavicle, and covers the subclavius muscle ; but when traced downwards, the membrane is found to descend around the axillary vessels and nerves, to which it furnishes a loose tube, and to join the common cellular sheaths on those trunks beneath the small pectoral muscle : its extent moreover is not so great on the inner as on the outer side, for internally it reaches but a very short distance on the axillary vein. This sheath (axillary) resembles, in its form and office, the funnel-shaped

tube of membrane that surrounds the femoral vessels in the upper part of the thigh. The front of the sheath is strongest near the subclavius muscle, where it forms a strong band over the axillary blood vessels. The anterior part of the tube is perforated by the acromial thoracic artery and the anterior thoracic nerve.

Strongest in front.

*Dissection.*—The tube of fascia around the vessels will be demonstrated by making a transverse cut in the membrane near the clavicle, so that the handle of the scalpel can be passed beneath it around the vessels and nerves. By raising the lower border of the subclavius, this muscle will be seen to be incased by fascia, viz. in front by the costo-coracoid membrane, and behind by a strong process of the deep cervical fascia, that descends beneath the muscle to join the membrane in this position.

Dissection of costo-coracoid fascia.

After the costo-coracoid membrane has been examined, the remains of it are to be taken away; and the upper part of the axillary vessels and nerves, with their branches, is to be carefully cleaned.

Clean vessels.

The SUBCLAVIUS MUSCLE is thin and roundish in form, and is placed between the clavicle and the first rib. It *arises* by a tendon from the first rib, at the junction of the osseous and cartilaginous parts, and in front of the costo-clavicular ligament. The fibres ascend obliquely, and are *inserted* into a groove on the under surface of the clavicle which reaches between the two tubercles, internal and external, for the attachment of the costo and coraco-clavicular ligaments. The muscle overhangs the large vessels and nerves of the limb, and is enclosed, as before said, in a sheath of fascia.

Subclavius muscle

is attached to clavicle and first rib.

The AXILLARY ARTERY is the continuation of the subclavian vessel onwards through the axilla to the upper limb; and the part of the vessel, to which this name is applied, extends from the lower border of the first rib to the lower border of the teres major muscle. In its course through the axillary space, its direction is dependant upon the position of the limb to the trunk; for when the arm lies by the side of the body the vessel is curved, its convexity being upwards, and in proportion as the limb is removed to a right angle with the chest the artery becomes straight. In the upper part of the axilla the vessel is deeply placed, but it becomes

Axillary artery is

arched in the axilla.

Has following connections:—

superficial as it approaches the arm. Its connections with surrounding parts are numerous; and the description of these will be facilitated by dividing the artery into three parts—one above, one beneath, and one below the small pectoral muscle.

above small pectoral muscle,

*a.* Above the small pectoral muscle the artery is contained in the sheath of the costo-coracoid membrane; on its thoracic side is the axillary vein, and on its acromial side, the brachial plexus, but the cords of the nerves are separated from it by a cellular interval. In this part the cephalic vein crosses it, and it is covered by the clavicular portion of the great pectoral muscle. Behind it are the intercostal muscles of the first space and the first digitation of the serratus magnus muscle, together with a small nerve, the external respiratory.

beneath that muscle,

*b.* Beneath the pectoralis the artery is surrounded by the large nervous cords of the plexus, and is thus separated from the vein which is still to the inner side, and from the surrounding muscles. Superficial to the vessel is the pectoralis minor, with part of the pectoralis major; but there is not any muscle immediately in contact with it behind, for the artery is now placed at the top of the axillary space, particularly when the limb is in the position required by the dissection.

and beyond it.

*c.* Beyond the pectoralis minor the artery is concealed in part by the lower border of the great pectoral muscle, but beyond that, to its termination, it is covered only by the integuments and the fascia. Beneath it will be found the lower part of the subscapularis muscle, and the tendons of the latissimus and teres. To the outer side is the caracobrachialis muscle. Here the artery is still in the midst of the large trunks of nerves into which the plexus has been resolved:—Thus on the outer side is the median nerve, with the external cutaneous for a short distance; on the inner side are the ulnar and internal cutaneous, with the nerve of Wrisberg; and behind are the musculo-spiral and circumflex nerves, the latter extending only as far as the border of the subscapular muscle. The axillary vein remains as above on the thoracic side of the artery.

Position of nerves

and vein to it.

Branches are supplied

The *branches* of the axillary artery are furnished to the wall of the thorax and to the shoulder. The thoracic

branches are four in number; two of these (superior and acromial thoracic) arise from the artery above the pectoralis minor, one (alar thoracic) beneath the muscle, and one (long thoracic) at the lower border. Three branches are supplied to the shoulder, viz. one subscapular and two circumflex; the first springs opposite the edge of the muscle of the same name, and the others wind round the neck of the humerus.

1. The *superior thoracic* branch is the highest offset of the artery, and arises opposite the first intercostal space; it is a small vessel, and ramifies on the side of the chest, where it anastomoses with the intercostal arteries.

2. The *acromial thoracic* branch is a short trunk on the front of the artery, which appears at the upper border of the pectoralis minor, and opposite the interval between the large pectoral and deltoid muscles. Its branches are directed either inwards to supply the two pectoral, or outwards to the deltoid muscle. The inner or thoracic set, besides supplying the thoracic muscles, give a few offsets to the side of the chest, which anastomose with the intercostal and other thoracic arteries. The outer or acromial set end mostly in the deltoid, but one small artery which is derived from them accompanies the cephalic vein for a short distance; and another branch (inferior acromial) perforates the deltoid muscle, and anastomoses on the acromion process, with a branch of the supra-scapular artery of the neck. One or two small twigs ascend from the trunk of the artery to the subclavius and deltoid muscles.

3. The *alar thoracic* branch is very inconstant as a distinct artery, and its place is supplied frequently by offsets of the subscapular or long thoracic branches; the artery is distributed to the glands of the axillary space.

4. The *long thoracic* branch (external mammary) is directed along the border of the pectoralis minor to the side of the chest, on which it extends to about the sixth intercostal space; it supplies the pectoral and serratus muscles, and anastomoses with the intercostal and thoracic arteries. In the female it gives branches to the mammary gland.

A second external mammary artery is not unfrequently met with, especially in the female; its position is nearer the middle of the axilla with the vein of the same name.

5. The *subscapular* branch courses with a nerve of the same name along the subscapular muscle, as far as the lower angle of the scapula, where it ends in branches for the serratus magnus and the latissimus dorsi and teres muscles. Near its origin the artery sends backward a considerable branch round the edge of the sub-



a dorsal  
branch.

scapular muscle: this *dorsal* branch gives an offset, *infra scapular*, to the ventral aspect of the scapula, and then turns to the dorsum of that bone, where it will be afterwards dissected. The subscapular artery is frequently combined at its origin with other branches of the axillary, or with branches of the brachial artery.

Two  
circum-  
flex.

6. The *circumflex* branches (anterior and posterior) arise near the end of the axillary artery. One turns in front of, and the other behind the bone. They will be dissected in the examination of the arm.

Axillary  
vein,

extent  
and con-  
nections.  
Branch-  
es.

The *axillary vein* continues upwards the basilic vein of the arm, and has the same extent and connections as the axillary artery. It lies to the thoracic side of the artery, and receives thoracic and subscapular branches. Opposite the subscapular muscle it is joined, externally, by a large vein, which is formed by the *venæ comites* of the brachial artery; and near the clavicle the cephalic vein opens into it.

Dissec-  
tion of  
brachial  
plexus.

*Dissection.*—In order that the branches of the brachial plexus may be followed out, the pectoralis minor is to be cut through, near its insertion into the coracoid process, and to be turned towards the chest, but without injuring the thoracic nerves in contact with it. The axillary vessels are then to be cut across opposite the second rib\*, and to be drawn down with hooks; and their thoracic branches may likewise be removed. A dense fascia is to be cleared away from the large nerves of the plexus.

Nerves  
entering  
brachial  
plexus.

Its situa-  
tion

and con-  
nections.

The BRACHIAL PLEXUS results from the union of the anterior branches of the first dorsal and the four lower cervical nerves; and to the completion of the plexus, a slip is added from the lowest nerve in the cervical plexus. This interlacement of the nerves is placed partly in the neck and partly in the axilla, and divides opposite the coracoid process into large trunks for the supply of the limb. The part of the plexus above the clavicle is described in the dissection of the head and neck (p. 75.). The part below the clavicle has the same connections as the axillary artery with the surrounding muscles, and the nerves are arranged in it in the following manner:—

\* The student must be careful not to cut the vessels higher than the spot mentioned, otherwise he will injure the dissection of the neck.



At first the plexus consists of two cords, which are placed external to the artery, and are thus constituted ; — that nearest the vessel is formed by the last cervical and first dorsal nerves, and the other, by the fifth, sixth, and seventh cervical nerves. But a third cord is soon produced by the union of two fasciculi, which are derived, one from each of the others ; so that, beneath the small pectoral muscle, the plexus consists of three large cords, one being to the outer side, one to the inner side, and one behind the vessel. Occasionally there may be some deviation from this mode of arrangement.

The nerves form three cords that lie around the artery,

The *branches* of the plexus below the clavicle are furnished to the muscles of the front of the chest, to some of the muscles of the scapula and the latissimus dorsi, and to the arm. They arise from the several cords in the following way : —

and give the several branches, viz.

The *outer cord* gives origin to one anterior thoracic branch, to the musculo-cutaneous trunk, and to the outer head of the median nerve.

from the outer,

The *inner cord* produces a second anterior thoracic nerve, the inner head of the median, the internal cutaneous, the nerve of Wrisberg, and the ulnar nerve.

inner, and

The *posterior cord* furnishes the subscapular branches, and ends in the circumflex and musculo-spiral nerves.

posterior cord.

Only the thoracic and subscapular nerves are now dissected to their termination ; the remaining nerves will be seen in the arm.

The following are seen, viz.

The *anterior thoracic* branches are two in number, — outer and inner with respect to the cords of the plexus.

two anterior thoracic,

a. The *outer* nerve crosses inwards, over the axillary artery, to the under surface of the great pectoral muscle in which it ends. On the inner side of the vessel it communicates with the following branch. b. The *inner thoracic* branch turns upwards between the artery and vein, and, after receiving the branch of junction from the other, divides into many branches that enter the under surface of the pectoralis minor. Some twigs enter the great pectoral muscle, after passing either through or above the border of the pectoralis minor.

outer

and inner.

The *subscapular nerves* are three in number. Two enter the subscapular muscle, and are named upper and lower from their relative position ; and the third is the long subscapular.

Three subscapular ;

upper, *a.* The *upper* branch is the smallest and enters the highest part  
lower, of the subscapularis muscle. *b.* The *lower subscapular* branch  
and (nerve of the teres muscle) gives an offset to the inferior part of  
long sub- the subscapular muscle, and ends in the teres major. *c.* The *long*  
scapular. *subscapular* nerve takes the course of the artery of the same name  
along the posterior wall of the axilla, and ends in the latissimus  
dorsi muscle.

Poste- Another small nerve, *posterior thoracic* (nerve to the  
rior tho- serratus, external respiratory, Bell) is now seen on the sur-  
racic. face of the serratus muscle. It arises above the clavicle  
(p. 76.), from the fifth and sixth cervical nerves; to reach  
its destination, it descends behind the axillary artery, and  
enters the surface of the serratus magnus muscle which is  
towards the axilla.

Latissimus in the fold of the axilla. The LATISSIMUS DORSI MUSCLE may now be examined as  
far as it enters into the posterior fold of the axilla. Arising  
from the back of the trunk of the body, and crossing the  
lower angle of the scapula, the muscle ascends to be *inserted*  
by a tendon into the bottom of the bicipital groove. At its  
attachment to the bone, the tendon is about one inch and a  
half in depth, and is in front of that of the teres; at its lower  
border aponeurotic fibres connect it with the teres, but a well  
marked bursa intervenes between the two near the bone.  
Disposi- The fibres have a cross arrangement in their course to the  
tion of its tendon of insertion; for whilst those that are attached to the  
fibres. lower ribs ascend to the upper edge of the tendon, those  
from the spines of the dorsal vertebræ descend to its lower  
edge. Thus the fibres produce a hollow or groove, which  
lodges the lower border of the scapula and the teres major  
muscle.

Dissec- *Dissection.* — To lay bare the serratus muscle, which  
tion of the serratus. passes from the chest to the base of the scapula, the arm  
must be drawn from the trunk, so as to separate the scapula  
from the thorax. The nerves of the brachial plexus should  
then be cut through opposite the second rib, and the fat  
and the cellular structure should be cleaned from the surface  
of the muscle.

Serratus muscle is attached to the ribs and scapula, The SERRATUS MAGNUS MUSCLE extends between the base  
of the scapula and the thorax. It *arises* from the outer sur-  
face and the lower border of the eight upper ribs, about two  
inches from their cartilages, by pointed processes, which are  
nine in number, in consequence of the second rib having

two. The fibres converge towards the base and the angles of the scapula, but from a difference in their direction, the muscle appears to consist of three parts. The *upper* part is attached internally to the first two ribs and to an aponeurotic arch between them; and externally to an impression on the ventral surface of the upper angle of the scapula. A *middle* part, which is very thin, extends from the second, third, and fourth ribs to the base of the shoulder bone. And a *lower* part, which is the strongest, is connected on the one side with four ribs (fifth, sixth, seventh, and eighth), where it digitates with like processes of origin of the external oblique muscle; and, on the other side, it is fixed into the rough surface of bone on the costal aspect of the lower angle of the scapula. The muscle is applied against the ribs and the intercostal muscles, and is partly concealed by the pectoral muscles and the axillary vessels and nerves: in the ordinary position of the arm, the scapula and the subscapularis muscle are in contact with it.

and its  
fibres  
seem to  
form  
three  
parts.

Conne-  
tions of  
the mus-  
cle.

*Dissection.*—The intercostal muscles will be brought into view by detaching the processes of origin of the serratus from the ribs, and taking the cellular membrane from the external layer of those muscles. Towards the front of the chest a thin aponeurosis, that is continued forwards from the external fleshy stratum to the sternum, is to be retained. Some of the lateral cutaneous nerves should be preserved.

Dissec-  
tion  
of the  
inter-  
costal  
muscles.

The INTERCOSTAL MUSCLES are named from their position between the ribs. There are two layers in each space; but neither stratum occupies the whole length of a space, for one (the external) stops short of the middle line in front, and the other (internal) fails to reach the middle line behind. Their number, and their depth and size are determined by the intercostal spaces. And the direction of the fibres differs in each stratum; for, whilst those of the external muscle pass very obliquely downwards and forwards, those of the internal layer have an opposite though less oblique direction, so that the fibres cross.

Inter-  
costal  
muscles  
are two  
layers in  
each  
space.

The *external muscle* is fixed to the outer margins of the ribs of the corresponding space, and consists of fleshy and tendinous fibres. Posteriorly the fibres begin at the tubercle of the rib, and anteriorly they end short of the middle line, but after a different manner in the upper and lower spaces.

Outer  
layer

is defi-  
cient an-  
teriorly;

difference  
above  
and  
below,

In the intervals corresponding to the true ribs, they cease near the cartilages, and a thin aponeurosis is continued onwards from the point of ending to the sternum. In the lower spaces, the muscles are continued between the cartilages (Theile), and in the last two they reach the ends of the ribs.

Dissec-  
tion of  
deeper  
muscle,

*Dissection.* — The internal intercostal muscle will be seen by cutting through and removing the external layer in one of the spaces, say the second, where it is widest; the muscle will be recognised by the difference in the direction of the fibres.

of nerves  
and  
vessels.

Far back between the two muscles, and close to the rib above, the intercostal nerve and artery will be found. A branch of the nerve to the surface (lateral cutaneous of the thorax) should be followed through the external muscular layer; and the trunk of the nerve is to be traced forward in one or more spaces to the sternum and the surface of the thorax. The hinder part of these muscles will be seen in the dissection of the back, and that of the thorax.

Inner  
layer of  
the  
muscles  
deficient  
posteriorly;  
joins  
internal  
oblique  
below.

The *internal intercostal* muscle is attached to the inner border of the ribs bounding the intercostal space. It begins in front at the anterior part of the space, and ceases behind near the angle of the ribs. Behind, the muscles do not end at the same distance from the spine, for the upper and lower approach nearer than the middle set; and, in front, in the two lowest spaces, the muscular fibres are continuous with those of the internal oblique of the abdomen. One surface is covered by the external muscle and by the intercostal vessels and nerve; and the opposite surface is in contact with the pleura.

Dissec-  
tion of  
internal  
mam-  
mary  
vessels.

*Dissection.* — To bring into view the triangularis sterni muscle and the internal mammary vessels, the cartilage of each true rib, except the first and seventh, is to be taken away on the right side of the body\*; but those ribs are to be left untouched for the advantage of the dissectors of the abdomen and the head and neck. Small branches of arteries to each intercostal space and to the surface of the thorax, as well as the intercostal nerves, are to be preserved. The surface of the triangularis sterni will be made apparent, after the removal of the cartilages, by cleaning the cellular membrane from it.

\* On the left side the vessels and the muscle will be injured by the injection of the body.



The TRIANGULARIS STERNI is a thin muscle, which is placed inside the cavity of the thorax, and beneath the costal cartilages. It *arises* internally from the side of the xiphoid cartilage, from the side of the sternum as high as the third cartilage, and from the three or four lower sternal costal cartilages. Its fibres are directed outwards, the upper being most oblique, and are *inserted* by fleshy fasciculi into the four or five lower true ribs, at the junction of the bone and cartilage, and into the aponeurosis in the intervals between the ribs. The muscle is covered by the ribs and the internal intercostal muscles, and by the internal mammary vessels and the intercostal nerves. It lies on the pleura; its lower fibres are continuous with those of the transversalis abdominis.

Triangularis sterni

is in the thorax and attached to the ribs.

Connections.

The *internal mammary artery* is a branch of the subclavian (p. 73.), and enters the thorax beneath the cartilage of the first rib. It is continued through the thorax, lying beneath the costal cartilages and about half an inch from the sternum, as far as the interval between the sixth and seventh ribs; here it gives externally a large muscular branch (musculo-phrenic), and then passing beneath the seventh rib, enters the sheath of the rectus muscle of the wall of the abdomen. In this course in the chest the artery lies on the pleura and the triangularis sterni, and is crossed by the intercostal nerves. It is accompanied by two veins, and by a chain of lymphatic glands. The following *branches* take origin in the thorax:—

Internal mammary is a branch of subclavian;

courses through thorax to abdomen.

Branches

a. A small branch (*comes nervi phrenici*) arises as soon as the artery enters the chest, and descends to the diaphragm along the phrenic nerve.

to phrenic nerve,

b. A few small *mediastinal* branches are distributed to the remains of the thymus gland, the pericardium, and the triangularis sterni muscle.

mediastinal,

c. Two *anterior intercostal branches* turn outwards in each space, one being placed on the border of each costal cartilage, and terminate by anastomosing with the aortic intercostal arteries.

intercostal, and

d. *Perforating branches*, one or two for each space, pierce the internal intercostal and pectoral muscles, and are distributed on the surface of the body with the intercostal nerves. The lower branches supply the mamma in the female.

perforating branches.

e. The *musculo-phrenic* branch courses outwards beneath the cartilages of the seventh and eighth ribs, and enters the wall of the abdomen by perforating the diaphragm. It supplies anterior

Musculo-phrenic branch.



branches to the lower intercostal spaces, and its termination will be seen in the dissection of the abdominal wall.

**Veins.** Two *veins* accompany the artery; these join into one trunk, which opens into the innominate vein.

**Inter-costal nerves ;** The *intercostal nerves* supply the wall of the thorax, and are seen now in the anterior part of their extent. They are the anterior trunks of the dorsal nerves, and are placed at first between the layers of the intercostal muscles. About midway between the spine and the sternum, each gives off the lateral cutaneous nerve of the thorax : diminished in size by the emission of that offset, the trunk is continued onwards, at first in, and afterwards beneath the internal intercostal muscle, as far as the side of the sternum, where it ends as the anterior cutaneous nerve of the thorax. The intercostal nerves supply branches to the intercostal muscles, and to the triangularis sterni.

**Inter-costal arteries are with the nerves, and branch into two.** The *aortic intercostal arteries* furnish branches to the thoracic wall; they lie with the nerves between the strata of intercostal muscles, and nearer the upper than the lower rib of the contained space. About the mid point (from before back) of the space the artery bifurcates : — one branch follows the line of the upper rib, and the other descends to the lower rib : both anastomose anteriorly with the intercostal branches of the internal mammary artery. A small cutaneous offset is distributed with the lateral cutaneous nerve of the thorax.

**At this stage the thorax and back are dissected.** The dissector of the upper limb now waits the appointed time for the examination of the thorax. But as soon as the body is turned for the dissection of the back, he is to proceed with the parts marked for him in that chapter. After the back is finished, the limb is to be detached from the trunk by sawing the clavicle about the middle, and cutting through the soft parts connected with the scapula.

## SECTION II.

### SCAPULAR MUSCLES, VESSELS, NERVES, AND LIGAMENTS.

**Position.** *Position.*— After the limb has been separated from the trunk it is to be placed with the subscapularis uppermost.

*Dissection.*—The different muscles that have been traced to the scapula in the dissection of the front of the thorax and the back, are now to be cleaned, and followed to their insertion into the bone. A small part of each, about an inch in length, should be left for the purpose of ascertaining more exactly the osseous attachment. Dissection of muscles.

The borders and the angles of the scapula have the following muscles connected with them:— Muscles inserted

The *upper margin* of the scapula has but one muscle, the omo-hyoid, attached to it. At its origin that muscle is about half an inch wide, and is connected to the edge of the bone behind the notch, but sometimes to the ligament (posterior proper) which converts the notch into a foramen. The *lower margin*, or costa, gives origin to the long head of the triceps, and to some fibres of the teres major; but these statements will be verified in the progress of the dissection. into the margins of the scapula;

The *base* of the bone has many muscles inserted into it. Between the superior angle and the spine, the levator anguli scapulæ is inserted. Opposite the spine, the rhomboideus minor is fixed; and between the spine and the inferior angle the rhomboideus major is attached: the upper fibres of the last muscle often end in an aponeurotic arch, and are thus connected indirectly to the bone by means of an expansion from it. Internal to these muscles, and inserted into the whole extent of the base of the scapula, is the serratus magnus muscle. into the base;

On the *angles* of the scapula the fibres of the serratus magnus are collected in this way: the highest fibres are fixed to the under surface of the upper angle, and the lower fibres are inserted into an impression on the corresponding aspect of the lower angle. On the outer surface of the inferior angle lies the teres major, which will be subsequently seen. into the angles of the bone;

The insertion of the small pectoral muscle into the anterior and upper part of the *coracoid process* may be now ascertained. into coracoid process.

*Dissection.*—By the separation of the serratus from the subscapularis a thin fascia comes into view, that belongs to the last muscle, and is fixed to the bone around its margins. After the fascia has been observed, it may be removed; and Dissection.

the muscle is then to be followed forwards to its insertion into the humerus. Next, the axillary vessels and nerves, and the offsets of these to the muscles should be nicely cleaned.

Subscapularis

fills the hollow of scapula ;

is inserted into humerus.

Connections.

The SUBSCAPULARIS MUSCLE occupies the under surface of the scapula, and is concealed by that bone, when the limb is in its natural position. The muscle *arises* from all the concave surface of the ventral aspect of the scapula, except the neck and the angles, and is connected to the ridges of the bone by tendinous processes. It is *inserted* by a tendon into the small tuberosity of the humerus, and by fleshy fibres into the neck of the bone for nearly an inch below that process. By one surface the muscle bounds the axilla, and is in contact with the axillary vessels and nerves and the serratus magnus. By the other, it rests against the scapula and the shoulder joint; and between its tendon and the root of the coracoid process is a bursa, which generally communicates with the shoulder joint. The lower border projects much beyond the bone: it is contiguous to the teres major, and comes into contact with the latissimus dorsi and the long head of the triceps: along this border is the subscapular artery, which here gives backwards its dorsal branch.

Dissection.

*Dissection.*—The subscapular muscle is next to be separated from the bone; and at the same time the tendinous processes of origin, the connection between the tendon of insertion and the capsule of the shoulder joint, as well as the bursa, are to be observed. A small arterial anastomosis on the ventral surface of the bone is likewise to be dissected out.

Small infra-scapular artery.

The *infrascapular artery*, ramifies on the ventral surface of the scapula, and is an offset of the dorsal branch of the subscapular vessel (p. 258.). It enters beneath the subscapularis muscle, and forms an anastomosis with small twigs of the supra, and posterior scapular branches.

Position for the shoulder

*Position.*—The examination of the muscles on the opposite surface of the scapula is next to be undertaken. For this purpose the scapula is to be turned over, and a block, which is of sufficient height to allow the shoulder to be made prominent, is to be placed between it and the arm.

Dissection of

*Dissection.*—The skin is to be removed from the pro-

minence of the shoulder, by beginning in front at the anterior border of the deltoid muscle. Some small cutaneous nerves are to be found in the fat: some of these descend, from above, over the acromion, and others come to the surface about half way down the posterior border of the deltoid muscle.

*Superficial nerves.*—Branches of nerves, *supra-acromial*, descend to the surface of the shoulder from the cervical plexus (p. 59.). A *cutaneous branch* of the circumflex nerve turns forward from beneath the posterior border of the deltoid, and supplies the integument covering the lower two thirds of that muscle.

*Dissection.*—The fat and fascia are now to be taken from the deltoid muscle, its fibres being made tense at the same time. Beginning at the anterior edge of the muscle, the dissector is to carry the knife upwards and downwards in the direction of the fibres, in order that its coarse, rough, muscular fasciculi may be more easily cleaned. At the same time the fascia may be removed from the back of the scapula, so as to denude the teres major, and a part of the infraspinatus muscle.

The DELTOID MUSCLE is triangular in form, and has its base at the scapula and clavicle, and its apex at the humerus. It *arises* from nearly all the lower edge of the spine of the scapula, from the anterior border of the acromion, and from the outer half or third of the clavicle. Its fibres converge to a tendon, and are *inserted* by means of it into an impression, two inches in extent, about the middle of the outer surface of the humerus. The anterior border is contiguous to the pectoralis major muscle and the cephalic vein; and the posterior rests on the infraspinatus and triceps muscles. The origin of the muscle corresponds to the extent of the attachment of the trapezius to the bones of the shoulder; the insertion is united with the tendon of the pectoralis major, and has a fasciculus of the brachialis anticus on each side of it.

*Dissection.*—The deltoid is to be divided near its origin, and thrown down as much as the circumflex vessels and nerve will permit. As the muscle is raised a large thick bursa between it and the head of the humerus comes into sight. The cellular membrane is to be taken away from the



circumflex vessels and nerve, and the remains of the bursa are to be removed. The insertion of the muscle should also be examined.

Parts covered by the deltoid.

*Parts covered by deltoid.*—The deltoid conceals the head and the upper part of the humerus, and those parts of the dorsal scapular muscles that are fixed to the great tuberosity of that bone. Below the head of the bone are the circumflex vessels and nerve, and the upper part of the biceps muscle; and in front of the humerus is the coracoid process with its muscles. A large bursa, sometimes divided into small sacs, intervenes between the convex head of the bone and the under surfaces of the deltoid muscle and the acromion process.

Dissection of circumflex vessels.

*Dissection.*—By following back the circumflex vessels and nerve, through a space between the humerus and the long head of the triceps, their origin from the axillary trunks will be arrived at. In taking the fat from that space care must be taken of a branch of nerve to the teres minor muscle. Arching backwards, in front of the neck of the humerus, is the small anterior circumflex artery.

Two circumflex arteries;

The *circumflex arteries* are the last branches of the axillary trunk, and arise near its termination (p. 258.). They are two in number, and are named anterior and posterior from their position on the neck of the humerus.

anterior and

The *anterior* branch is a small artery that courses transversely outwards, beneath the coraco-brachialis and biceps muscles, and anastomoses in front of the humerus with branches of the posterior circumflex. As it crosses the bicipital groove it gives upwards a branch in it to the articulation and the head of the humerus.

posterior.

The *posterior circumflex* artery is larger in size, and arises opposite the border of the subscapular muscle. It winds backwards through a space between the humerus and the long head of the triceps, and is distributed chiefly to the deltoid muscle, in which it anastomoses with the acromial thoracic artery. Branches are given from it to the head of the humerus and the shoulder joint, and to anastomose with the anterior circumflex artery. It supplies branches likewise to the teres minor, and the long head of the triceps.

One circumflex nerve

The *circumflex nerve*, at its origin (p. 259.), is placed beneath the axillary artery, and leaves the axilla by turning



round the border of the subscapular muscle, with the artery of the same name. Behind the neck of the humerus the nerve divides into two parts, that supply the surrounding muscles, the integuments, and the shoulder joint:—

One branch turns forwards beneath the deltoid nearly to the anterior border, and ends in the muscle, with the exception of one or two cutaneous filaments that pierce the fibres. The other branch gives an offset to the teres minor muscle, which is remarkable in having a gangliform swelling on it, and then becomes cutaneous over the deltoid (p. 267.), after supplying the posterior part of the muscle. Before the circumflex nerve bifurcates it gives an *articular* filament to the under part of the shoulder joint.

The INFRASPINATUS MUSCLE occupies the infraspinal fossa of the scapula, and extends to the head of the humerus. The muscle *arises* from all the infraspinal fossa of the scapula, except at the neck of the bone, and towards the inferior border and the lower angle, where the teres muscles are attached; it also arises from the lower side of the spine of the bone, and from the special fascia covering its surface. Its fibres converge to a tendon, which is *inserted* into the middle impression on the great tuberosity of the humerus, and joins with the tendons of the supraspinatus and teres minor muscles. The greater part of the muscle is subcutaneous, and the fibres that arise from the spine of the scapula overlay the others and the tendon: the upper part is concealed by the deltoid, and the lower end, by the latissimus dorsi. The lower border is parallel to the teres minor, with which it is sometimes united. The muscle lies on the scapula and the humero-scapular articulation, but it is separated from the last by a bursa.

The TERES MINOR is a narrow fleshy slip, which is often inseparably united with the preceding muscle, along whose lower border it lies. It *arises* on the dorsum of the scapula, from a special surface along the two upper thirds of the inferior costa of the bone, and from the investing fascia; and it is *inserted* by a tendon into the lowest of the three marks on the great tuberosity of the humerus, as well as by fleshy fibres into the humerus below that spot—about an inch altogether. This muscle is partly covered by the deltoid; and it rests on the long head of the triceps and the shoulder

has cutaneous,

muscular, and

articular branches.

Infra-spinatus muscle

arises from fossa of that name;

Insertion.

is partly covered by deltoid.

Other connections.

Teres minor is on back of the scapula.

Insertion with the former.

Parts around it.

joint. Underneath it the dorsal branch of the subscapular artery turns.

Teres major reaches from lower angle of scapula

to the humerus.

Adjacent muscles.

Tendon and bursa.

Two spaces between the teres and head of the triceps. Anterior and posterior.

Dissection of ligaments of the clavicle

and scapula.

The TERES MAJOR muscle is extended from the inferior angle of the scapula to the humerus. Its *origin* is from the rough surface on the dorsum of the scapula near the inferior angle, from the inferior costa of the bone for some distance, and from the fascia covering the teres minor. The fibres end in a tendon which is *inserted* into the inner edge of the bicipital groove of the humerus. This muscle forms part of the posterior fold of the axilla, and has the axillary vessels and nerves on it near the humerus. At its origin it is covered by the latissimus dorsi. The upper border is contiguous to the subscapularis muscle, and the lower is received into a hollow formed by the fibres of the latissimus dorsi. At the humerus the tendon of the muscle is about two inches wide, and lies behind that of the latissimus; above, the two are separated by a bursa; but below, they are united, and an expansion is sent from them to the fascia of the arm. A second bursa between the tendon and the bone has been noticed.

Below the scapula (inferior costa), where the teres muscles separate from one another, is a triangular interval, which is bounded in front by the shaft of the humerus, and above and below by the teres muscles. This space is divided into two by the long head of the triceps. Through the anterior part, which is of a quadrilateral shape, the posterior circumflex artery and the circumflex nerve pass to the outer side of the limb; and through the posterior smaller part, the dorsal branch of the subscapular artery turns to its distribution.

*Dissection.*—In order that the acromion process may be sawn through to expose the supra-spinatus muscle, the ligaments of the scapula and clavicle, which would be injured by such a proceeding, should be next dissected. These ligaments will be recognised by removing the cellular membrane at the spots specified. One ligament (coraco-clavicular) passes from the coracoid process to the under part of the clavicle. A capsular ligament, connecting the outer end of the clavicle with the acromion, will be seen by taking away the fibres of the trapezius and deltoid muscles. Another strong band (coraco-acromial) passes transversely between the acromion and the coracoid process; and lastly a small

fasciculus (posterior proper ligament) will be found over the notch in the superior costa.

LIGAMENTS OF THE CLAVICLE AND SCAPULA. — The clavicle is connected to the scapula by a distinct articulation with the acromion, and by a strong ligament (coraco-clavicular) between it and the coracoid process. Union of the clavicle and scapula.

The *coraco-clavicular* ligament consists of two parts, each having a different direction and designation. The posterior piece, called *conoid* from its shape, is fixed by its apex to the posterior and inner part of the coracoid process, and by its base to the tubercle on the under surface of the clavicle, at the junction of the outer with the middle third of the bone. The anterior part, *trapezoid ligament*, is external to the conoid piece: it is connected inferiorly to the inner border of the coracoid process, and superiorly to the line on the under surface of the clavicle, which extends outwards from the tubercle before mentioned. The two parts of the ligament are united posteriorly, but are separated by an interval in front. Coraco-clavicular, has a conical and a square piece.

*Acromio-clavicular articulation.* — The articular surfaces of the clavicle, and the acromion process of the scapula, are retained in contact by some scattered fibres, which form a kind of capsule for the joint. Some of the fibres are stronger above and below, and are thus considered to constitute a *superior* and an *inferior* ligament. An *interarticular fibro-cartilage* is generally found between the bones only at the upper part of the joint; but sometimes it forms a complete interarticular septum. If the fibro-cartilage is perfect, there are two *synovial membranes*; if it is imperfect, there is only one present in the joint. The joint should be opened to see the cartilage and the synovial membrane. Joint with the acromion, superior and inferior bands, fibro-cartilage, and synovial sac.

The *special ligaments* of the scapula are two in number, anterior and posterior, and extend from one part to another of the bone. Ligaments of scapula.

The *posterior* ligament is a round fasciculus of fibres across the notch in the upper costa of the scapula. By one end it is attached to the base of the coracoid process, and by the other to the costa behind the notch. It converts the notch into a foramen, through which the suprascapular nerve passes. Posterior and

anterior. The *anterior* ligament is triangular in form, and extends transversely between the acromion and the coracoid process. Externally it is inserted by its point or apex into the tip of the acromion; and internally, where it is much wider, it is attached to all the outer border of the coracoid process, and extends backwards to the attachment of the capsule of the shoulder joint. This ligament overhangs the shoulder joint; it usually consists of two thickened bands, anterior and posterior, with a thin intervening part.

This is formed of two pieces.

Dissection.

*Dissection.*—To lay bare the supraspinatus muscle, the the acromion process is to be sawn through, and removed with the outer end of the clavicle. A strong fascia covers the surface of the muscle; this is to be observed, and then taken away.

Supraspinatus fills the hollow of that name;

is inserted into humerus. Connections.

The SUPRASPINATUS MUSCLE has the same form as the hollow of the bone that it fills. It *arises* from all the surface of the supraspinal fossa of the scapula, except from the cervical part; from the upper side of the spine of the bone; and from the fascia covering its surface. Its fibres end in a tendon, that crosses over the shoulder joint, and is *inserted* into the upper impression on the great tuberosity of the humerus. The muscle is concealed by the trapezius and the acromion process; and it rests upon the scapula, the shoulder joint, and the suprascapular vessels and nerve. Its tendon joins that of the infraspinatus, at the attachment to the humerus.

Dissection of suprascapular vessels.

*Dissection.*—The vessels and nerves on the dorsum of the scapula will be traced by separating the supra, and infraspinatus muscles from the bone. In the supraspinal fossa are the suprascapular vessels and nerve, which are to be followed beneath the acromion to the infraspinous fossa; and entering the infraspinous fossa, beneath the teres minor muscle, is the dorsal branch of the subscapular artery. The anastomosis between the vessels should be carefully cleaned.

Suprascapular artery

gives a supraspinal branch, and ends

The *suprascapular artery* is derived from the subclavian trunk, and is one of the branches into which the thyroideus axis subdivides (p. 73.). After a short course in the neck it crosses over the ligament at the superior costa, and enters beneath the supraspinatus muscle. In that position it furnishes a *supraspinal* branch for the supply of the muscle, the bone, and the shoulder joint; and it ends in the infra-



spinal fossa, where it gives offsets to the infraspinatus muscle in infra-spinatus. and the scapula, and anastomoses with the dorsal branch of the subscapular, and with the posterior scapular artery (of the subclavian, p. 73.).

The companion *vein* of the suprascapular artery joins the Vein. external jugular vein.

The *suprascapular nerve* is a branch of the brachial Supra- plexus (p. 76.). When it reaches the costa of the scapula, it scapular enters the supraspinal fossa beneath the posterior proper nerve ligament. In the fossa it supplies two branches to the su- has mus- praspinatus; and the nerve is then continued, beneath a cular fibrous band, to the infraspinatus muscle, in which it ends. branches The nerve gives some *articular* filaments to the shoulder like ar- joint, and other offsets to the scapula. tery. and ar-

The *dorsal branch* of the *subscapular artery* turns back- Dorsal wards below the inferior costa of the scapula, through the branch posterior of the two spaces between the teres muscles. En- of sub- tering the infraspinous fossa, beneath the teres minor, it sup- scapular plies that muscle and the infraspinatus, and anastomoses artery. with the ending of the suprascapular artery. This artery sends a branch along the dorsum of the scapula, between the teres muscles, towards the inferior angle of the bone, where it anastomoses with the posterior scapular artery.

### SECTION III.

#### THE FRONT OF THE ARM.

*Position.*—For the dissection of the anterior part of the arm Position the limb should lie flat on the table, with the front upper- most.

*Dissection.*—The skin is to be raised from the front of and inci- the arm and the front of the elbow-joint. To allow of its sions in reflection, make one incision along the centre of the biceps, the as far as two inches below the elbow; and at its termination, skin. a second cut, half round the fore-arm. The skin should now be stripped from the front and back of the arm, as low as the transverse incision, so that the fat or the superficial fascia, which contains the cutaneous vessels and nerves, may be denuded. Between the skin and the prominence of the olecranon a large bursa may be seen.

Seek  
superfi-  
cial  
veins.

The cutaneous veins may be first sought in the fat. These vessels are very numerous below the bend of the elbow, and issue from beneath the integument. One in the centre of the fore-arm is the median vein, which bifurcates rather below the elbow. External to this is a small vein (radial); and internal to it are the anterior and posterior ulnar veins, coming from the front and back of the fore-arm. In the arm these veins are united into two; one (basilic) is to be followed along the inner border of the biceps, and the other (cephalic) along the outer side of that muscle.

Trace  
cutane-  
ous  
nerves  
of outer  
side

and  
inner  
side of  
the  
limb.

The cutaneous nerves may next be traced out. On the outer side of the arm, about its middle, are the external cutaneous branches (two in number) of the musculo-spiral; and in the outer bicipital groove, in front of the elbow or rather below it, is the cutaneous part of the musculo-cutaneous nerve. On the inner part of the limb the nerves to the surface are more numerous. Taking the basilic vein as a guide, the internal cutaneous nerve of the fore-arm will be found by its side, about the middle of the arm; and rather external to this nerve is a small cutaneous offset from it, which pierces the fascia higher up. Behind the internal cutaneous, in the lower third of the arm, is the small nerve of Wrisberg; and in the upper third are the small nerves that have been already met with in the dissection of the axilla, viz. the intercosto-humeral, and the internal cutaneous of the musculo-spiral.

Super-  
ficial fat.

The *superficial fascia* forms a continuous investment for the limb, but it is thicker in front of the elbow than in the other parts of the arm. In that spot it may be divided into two layers, which enclose the superficial vessels and lymphatics.

The cu-  
taneous  
veins are

**CUTANEOUS VEINS.**—The position and the connections of the superficial veins in front of the elbow are to be attentively noted by the dissector, because the operation of venesection is practised in them.

median  
vein ;

divides  
into two  
branch-  
es.

The *median vein* of the fore-arm divides into two branches, internal and external, rather below the bend of the elbow; and at its point of division it is joined by an offset from a deep vein. The internal branch (median basilic) crosses to the inner border of the biceps, and unites with the ulnar veins to form the basilic vein of the inner side of the arm.

The external branch (median cephalic) is usually longer than the other, and by its union with the radial vein gives rise to the cephalic vein of the arm.

*Branches.*—The *median cephalic* vein is directed obliquely outwards, and lies over the hollow between the biceps and the outer mass of muscles of the fore-arm. Beneath it is the musculo-cutaneous nerve. This vein is altogether removed from the brachial artery, and is generally smaller than the median basilic vein. If opened with a lancet, it does not often yield much blood, in consequence of its being removed from the influence of external pressure by its position in a hollow between muscles. The *median basilic* vein is usually more horizontal in direction than the preceding, and crosses the brachial artery as it bends to the inner side of the limb. It is larger than the corresponding vein of the outer side of the arm, and is firmly supported by the fascia beneath. Branches of the internal cutaneous nerve lie beneath it, and some small twigs of the same nerve are generally placed over it. Only the aponeurosis of the arm, strengthened by fibres from the tendon of the biceps, intervenes between the vein and the brachial vessels.

Position and connections of median cephalic,

and of the median basilic vein.

The median basilic is the vein on which the operation of bloodletting is commonly practised, by reason of its size and superficial position, and the facility with which it may be compressed: but from the close proximity of the vein to the brachial vessels, the spot chosen for the venesection should not be immediately over the trunk of the artery.

Venesection is practised in this branch.

The *basilic vein*, commencing near the inner condyle of the humerus in the manner before said, ascends near the inner border of the biceps muscle to the middle of the arm, where it passes beneath the deep fascia, and is continuous with the axillary vein. In this course it lies over, or to the inner side of the brachial artery.

Basilic vein on inner side of the arm.

The *cephalic vein* is chiefly derived from the external branch of the median, for the radial vein is oftentimes very small. It is continued to the shoulder along the outer side of the biceps, and sinks between the deltoid and pectoral muscles, near the clavicle, to open into the axillary vein.

Cephalic vein at outer side of the arm.

The *superficial lymphatics* of the arm lie for the most part along the basilic vein, and enter into the glands of the axilla. A few lymphatics accompany the cephalic vein, and

Superficial lymphatics.

passing between the pectoral and deltoid muscles, end as the others in the axillary glands. A lymphatic gland is commonly found as low in the limb as the elbow, where it lies in front of the inner condyle of the humerus.

The superficial nerves are derived from brachial plexus, except one.

**CUTANEOUS NERVES.**—The superficial nerves of the arm appear on the inner and outer sides, and spread so as to cover the circumference of the limb. All with one exception (intercosto-humeral) are derived from the brachial plexus, either as distinct branches, or as offsets of other nerves. On the outer side of the limb are branches of the musculo-spiral and musculo-cutaneous nerves; on the inner side are two internal cutaneous nerves (large and small), and a third internal cutaneous from the musculo-spiral, together with the intercosto-humeral nerve.

Two external cutaneous of musculo-spiral,

**EXTERNAL CUTANEOUS NERVES.**—The external cutaneous branches of the *musculo-spiral* nerve are two in number, and appear at the outer side of the limb in the spot before mentioned. The *upper* one turns forwards with the cephalic vein, and reaches to the front of the elbow, supplying the anterior part of the arm. The *lower* pierces the fascia somewhat farther down, viz. about the middle of the outer surface of the arm, and after supplying some cutaneous filaments to that part of the limb, is continued to the fore-arm.

and one of musculo-cutaneous.

The cutaneous part of the *musculo-cutaneous nerve* pierces the fascia in front of the elbow, and at the outer side of the tendon of the biceps muscle. It lies beneath the median cephalic vein, and divides into branches for the fore-arm.

Two internal cutaneous of brachial plexus.

Large

**INTERNAL CUTANEOUS NERVES.**—The *larger internal cutaneous nerve* perforates the fascia in two parts, or as one trunk that divides almost directly into two. The external branch lies beneath the median basilic vein, and is directed to the front of the fore-arm; but the internal branch winds to the back of the fore-arm, over the prominence of the inner condyle of the humerus.

A *cutaneous* offset of this nerve pierces the fascia near the axilla, and reaches as far, or nearly as far as the elbow: it supplies the integuments over the inner part of the biceps muscle.

and small.

The *small internal cutaneous nerve* (Wrisberg) appears below the preceding, and extends to the interval between the olecranon and the inner condyle of the humerus, where it ends in filaments over the back of the olecranon. The nerve gives offsets to the posterior surface of the lower third of the arm, and joins, above the elbow, the inner division of the larger internal cutaneous nerve.

Cutaneous of musculo-spiral.

The *internal cutaneous branch* of the musculo-spiral nerve, after it becomes subcutaneous (in the upper third), winds to the back of the arm, and extends nearly as far as the olecranon.



The *intercosto-humeral branch* of the second intercostal nerve (p. 247.) perforates the fascia near the axilla, and furnishes filaments to the inner side and the posterior surface of the arm, in the upper half. But the size, and even the distribution of the nerve, will depend upon the development and extent of the small internal cutaneous, and the offset of the musculo-spiral nerve.

The *aponeurosis* of the arm is a white shining membrane that envelops the limb, and sends inwards processes between the muscles. Over the biceps muscle it is thinner than elsewhere. At certain points it receives accessory fibres from the subjacent tendons:—thus in front of the elbow there is an offset from the tendon of the biceps, and near the axilla the tendons of the pectoralis major, latissimus dorsi, and teres, send prolongations to the fascia. At the upper part of the limb the fascia is continuous with that of the axilla, and is prolonged over the deltoid and pectoral muscles to the scapula and the clavicle. Inferiorly it is continued to the fore-arm, and is connected to the prominences of bone around the elbow joint, especially to the condyloid ridges of the humerus. Its attachments to those lines of the humerus give rise to the two intermuscular septa of the arm.

*Directions.*—As the back of the arm will not be first dissected, the skin may be replaced on it until the front has been examined. And to keep in place the vessels and nerves at the upper part of the limb, they should be tied together with string, as nearly as may be in their natural position, and then fastened to the coracoid process.

*Position.*—The limb is still to lie on the back, but the upper part is to be raised by means of a small block beneath the scapula, and this bone is to be fixed in such a position as to render tense the muscles. The inner surface of the arm is to be placed towards the dissector.

*Dissection.*—The aponeurosis is to be reflected from the front of the arm by an incision along the centre, like that through the integuments; and it is to be removed, on the outer side, as far as the line of the humerus leading to the outer condyle, but on the inner side, rather farther back than the corresponding line, so as to bare part of the triceps muscle. In raising the fascia the knife must be carried in the direction of the fibres of the biceps muscle, and care must be taken not to displace the brachial artery and the nerves that are with it.

**MUSCLES ON THE FRONT OF THE ARM.**—The most prominent muscle along the centre of the arm is the biceps; and the one along its inner side, reaching about half way down, is the coraco-brachialis. The brachialis anticus muscle is beneath the biceps. Some muscles of the fore-arm are connected to the outer and inner condyles of the humerus, as well as to the line above the outer condyle.

The **BICEPS MUSCLE** forms the prominence observable on the front of the arm. It is wider at the middle than at either end, and the upper part of the muscle consists of two pieces or heads, of different lengths, which are attached to the scapula. The short head is tendinous, and *arises* from the apex of the coracoid process in common with the coraco-brachialis muscle; and the long head, which is also tendinous, is attached to the upper part of the glenoid cavity of the scapula, within the capsule of the shoulder joint. Muscular fibres spring from each head of origin, and are blended, about the middle of the arm, in one fleshy mass or belly, which is somewhat flattened from before back, and is *inserted* by a tendon into the radius behind the tubercle.

The muscle is superficial except at the extremities: at its upper part the biceps is concealed by the pectoralis major and deltoid muscles; and at the lower part the tendon dips into the hollow in front of the elbow, but it previously gives an offset to the fascia of the arm. Beneath the biceps are the brachialis anticus muscle, the musculo-cutaneous nerve, and the upper part of the humerus. The inner border is the guide to the brachial artery, below the middle of the humerus, but the coraco-brachialis muscle intervenes between it and the vessel above that spot. The connection of the long head of the biceps with the shoulder joint, and the insertion of the muscle into the radius will be afterwards dissected.

The **CORACO-BRACHIALIS** is a muscle of a roundish form, and is named from its bony attachments. Its *origin* is fleshy from the tip of the coracoid process, and from the tendinous short head of the biceps. Its fibres end below in a tendon which is *inserted* into a ridge, on the inner side of the humerus, that separates the anterior and posterior surfaces, and is about opposite the attachment of the deltoid muscle on the outer aspect; from its tendon of insertion an aponeurotic slip is continued to the head of the humerus. Part of the muscle is beneath the pectoralis major, and forms a prominence in

the axilla; but the rest is superficial, except at the insertion, where it is covered by the brachial vessels and the median nerve. Perforating it is the musculo-cutaneous nerve. Along the inner border is the large artery of the limb with its nerves. The coraco-brachialis conceals the subscapular muscle, the anterior circumflex artery, and the tendons of the latissimus and teres.

The BRACHIAL ARTERY is a continuation of the axillary trunk, and supplies vessels to the upper limb. It begins at the lower border of the teres major muscle, and ends rather below the bend of the elbow, or "opposite the neck of the radius," in branches (radial and ulnar) for the fore-arm.

In the upper part of its extent the vessel is internal to the humerus, but afterwards it is in front of that bone; and its situation is indicated, on the surface, by the depression along the inner border of the biceps and coraco-brachialis muscles. In its course the brachial artery is very superficial; for it is covered only by the integuments and the deep fascia, except at the bend of the elbow, where it is crossed, in addition, by the median basilic vein and the prolongation from the tendon of the biceps. To the outer side of the vessel are the coraco-brachialis and biceps muscles, the latter somewhat overlapping it in the lower part of the arm. Posteriorly, the artery has the following muscular connections: whilst it is inside the humerus it is placed over the long head of the triceps, and on the inner head of the same muscle; but when the vessel has turned to the front of the bone, it lies on the insertion of the coraco-brachialis and on the brachialis anticus.

*Venæ comites* lie on the sides of the artery, encircling it with branches; and the basilic vein is near the line of the artery in the lower half of the arm, but separated from it by the fascia. The nerves in relation with the artery are the following:—The internal cutaneous is in contact with the vessel until it has perforated the fascia about the middle of the arm. The ulnar nerve lies to the inner side as far as the insertion of the coraco-brachialis muscle; and the musculo-spiral is behind the artery for a distance of about two inches. The median nerve is close to the vessel in all its course, but alters its position in this way:—as low as the

round-  
ing  
parts.

Brachial  
artery  
extends  
to elbow.

Position  
to bone,  
and si-  
tuation  
in the  
limb.

Con-  
nec-  
tions  
with  
muscles  
and  
fasciæ,

with  
vessels

and with  
nerves.

insertion of the coraco-brachialis the nerve is on the outer side, but it then crosses obliquely either over or under the artery, and is placed internal to the vessel about two inches above the elbow joint.

*Branches* spring both externally and internally from the brachial artery. Those on the outer side are muscular, and supply the coraco-brachialis and biceps ; those on the inner side are named superior and inferior profunda, anastomotie, and nutritious arteries.

*a.* The *superior profunda* branch is larger than the others, and leaves the artery near the lower border of the tendon of the teres major ; it winds backwards with the musculo-spiral nerve to the triceps muscle, and will be dissected with the back of the arm.

*b.* The *inferior profunda* branch arises opposite the coraco-brachialis muscle, and accompanies the ulnar nerve to the interval between the olecranon and the inner condyle of the humerus. In the spot mentioned, it anastomoses with the posterior ulnar recurrent and anastomotie branches, and supplies the triceps. It often arises in common with the superior profunda artery.

*c.* A *nutritious* artery is given off near the preceding branch, and enters the nutrient canal about the middle of the humerus ; it is distributed to the osseous substance, and to the membrane lining the medullary canal.

*d.* The *anastomotie* branch arises from one to two inches above the elbow, and its course is transversely inwards, through the inter-muscular septum, to the hollow between the olecranon and the inner condyle of the humerus. Here the artery inosculates with the inferior profunda and the posterior ulnar recurrent branch, and gives some branches to the triceps muscle : one of the muscular offsets forms an arch across the back of the humerus, with a branch of the superior profunda, near the articulation of the elbow. The anastomotie branch likewise sends an offset in front of the elbow joint, which joins with the anterior ulnar recurrent, and supplies the pronator teres muscle.

The *brachial veins* are placed along the artery, one on each side, and have branches of communication across that vessel ; they receive contributing veins, which correspond to the branches of the arteries. Superiorly they join the axillary vein near the subscapular muscle.

*Peculiarities of the artery in position.* — The brachial trunk may leave the inner border of the biceps in the lower half of the arm, and course along the inner intermuscular septum, with the median nerve, to the inner condyle of the humerus. At this spot the



vessel is directed inwards, to its usual position in front of the elbow, either through or beneath the fibres of the pronator teres. In this unusual course the artery is often found to lie behind a projecting bony point on the humerus.

In the *division*.—Occasionally the artery is split for a short distance, like the main vessel in the lower limb. And the terminal bifurcation of the vessel may be short of the ordinary spot, or beyond it:—the former condition is much the most frequent; for only in one instance did Mr. Quain find the vessel carried farther into the limb before it bifurcated, and in that example the point of division was “between two and three inches” beyond the elbow joint. In place of division.

In the *origin of the arteries of the fore-arm*.—The arteries of the fore-arm, viz. radial and ulnar, or the interosseous, may be carried backwards, along the parent trunk, to any point between the axilla and the common source at the elbow; but this unusual origin is not seated, with equal frequency, on every part of the humeral trunk, for it is most common in the upper third, and least frequent in the middle third, where a ligature may be applied. When one of the vessels referred to thus deviates from the ordinary condition, there would be two large arteries in the arm in the place of one; and these commonly lie close together, though, sometimes, one of them, viz. the trunk that is to supply the front of the fore-arm and the palm of the hand, will lie close to the intermuscular septum, with the median nerve, like the trunk of the brachial artery. In origin of usual arteries of fore-arm.

In some few cases the brachial artery has been observed to divide into three instead of two branches (radial, ulnar, and interosseous) at some little distance above the elbow, so that three trunks would be present in a given part of the arm. Unusual branching.

In *vasa aberrantia*.—Sometimes there are occasional long slender vessels, vasa aberrantia, which connect the brachial or the axillary trunk with one of the arteries of the fore-arm, or with a branch of them. These accessory vessels very rarely end in the ulnar artery. In vasa aberrantia.

In *muscular covering*.—In some bodies the humeral artery is covered by an additional slip of origin of the biceps muscle. And sometimes a slip of the brachialis anticus may conceal, in cases of high origin of the radial, the remainder of the arterial trunk that continues to the fore-arm. In muscular covering.

NERVES OF THE ARM.—The nerves on the front of the arm are derived from the terminal cords of the brachial plexus. Few of them furnish offsets to the arm, but they are continued, for the most part without branching, to the fore-arm and the hand. The cutaneous branches of some of them have been referred to (p. 276.). Nerves on front of arm.

Median  
nerve in  
the arm  
is with  
the ar-  
tery ;

The *median nerve* arises from the brachial plexus by two roots, one from the outer, and the other from the inner cord of the nerves (p. 259.) ; its destination is the palm of the hand, and it accompanies the brachial artery to the fore-arm. Commencing on the outer side of the artery, the nerve crosses over or under the vessel about the middle of the arm, and is found on the inner side a little above the elbow. It does not give any branch in the arm, but there may be a fasciculus connecting it with the musculo-cutaneous nerve. Its connections with muscles are the same as those of the artery.

has not  
any  
branch  
in the  
arm.

Ulnar  
nerve  
changes  
its direc-  
tion.

The *ulnar nerve* is derived from the inner cord of the brachial plexus, and in its progress to the inner side of the hand, it courses along the inner part of the arm, and enters the fore-arm at the inner side of the elbow joint. At first the nerve lies close to the inner side of the axillary, and of the brachial artery as far as the insertion of the coracobrachialis ; but in the remainder of the arm it leaves the vessel, and is directed inwards through the inner inter-muscular septum, and descends, almost surrounded by the muscular fibres of the triceps, to the interval between the olecranon and the inner condyle. There is not any branch given from this nerve till it reaches the elbow joint, but a branch to the triceps muscle, from the musculo-spiral, accompanies it in the lower part of its course.

Is with-  
out  
branch  
as far  
as the  
elbow.

Internal  
cuta-  
neous  
nerve  
beneath  
the  
fascia.

The *internal cutaneous* is a tegumentary nerve of the fore-arm, to which it is prolonged like the others. Part of the nerve has been before seen, and only that small portion which is beneath the fascia of the limb, remains to be studied in the arm. Arising from the inner cord of the plexus, it is at first internal, and then becomes superficial to the humeral artery as far as the middle of the arm, where it divides into two branches that perforate the investing fascia (p. 276.). Near the axilla it furnishes a small cutaneous offset to the integuments of the arm, which pierces the fascia higher than the trunk of the nerve.

Nerve of  
Wris-  
berg

The *small internal cutaneous nerve* (nerve of Wrisberg \*) is distributed in the part of the arm now dissected. It

\* An account of this nerve is given by Klint. See a paper in Ludwig's *Scriptores Neurologici Minores*, tom. iii. "De Nervis Brachii."

arises with the preceding, and is concealed at first by the axillary vein. It is directed inwards, either beneath or through the vein, and joins with the intercosto-humeral nerve. Afterwards it lies along the inner part of the arm, as far as the middle, where it perforates the fascia to end in the integument (p. 276.). beneath the fascia.

The *musculo-cutaneous nerve* (nerv. perforans, Casserii) Musculo-cutaneous nerve in the arm. is so named from supplying both muscles and integument: it ends on the surface of the fore-arm, and supplies offsets to the flexors of the elbow joint whilst it is passing through the upper arm. It leaves the outer cord of the brachial plexus opposite the lower border of the pectoralis minor, and perforates directly the coraco-brachialis; it is then directed obliquely to the outer side of the arm, between the biceps and brachialis anticus muscles. Near the elbow, its continuation has been seen to become a cutaneous nerve of the fore-arm.

The nerve furnishes branches to the muscles in front of the humerus, viz. to the coraco-brachialis, as it passes through the fibres, and to the biceps and brachialis anticus muscles, where it lies between them. Before perforating the coraco-brachialis, the nerve gives a separate twig to that muscle and the short head of the biceps; and sometimes there is a large branch of communication with the median nerve after it has pierced the muscle. Its muscular branches.

*Dissection.*—The brachialis anticus muscle will be brought into view by cutting through the tendon of the biceps near the elbow, and turning upwards this muscle. The cellular membrane should be taken from the surface, and the lateral extent of the muscle defined; so as to show that it reaches the intermuscular septum largely on the inner side, but only for a short distance, above, on the outer side. Dissection.

The BRACHIALIS ANTICUS covers the elbow joint, and the lower half of the front of the humerus. It *arises* from all that surface of the bone below the insertion of the deltoid muscle, and from the intermuscular septa on the sides, though in very unequal proportions. The fleshy fibres converge to a tendon, which is *inserted* into the impression on the ulna before the coronoid process. This muscle is concealed by the biceps, by the brachial artery, and by the median, and the musculo-cutaneous and musculo-spiral nerves; and it Brachialis anticus. Origin. Insertion.

Position over the elbow joint, and connections. lies on the humerus and the articulation of the elbow. Its origin embraces by two parts the attachment of the deltoid, and its insertion is placed between two corresponding fleshy pieces of the flexor profundus digitorum. The inner border touches the intermuscular septum in all its length; but the outer border is in contact with the septum, only above, for about one inch and a half, and is separated from it lower down by two muscles of the fore-arm (supinator longus and extensor carpi radialis longior), which extend upwards on the humerus. The tendon of insertion will be seen in the dissection of the fore-arm.

#### BACK OF THE ARM.

Position of the part. *Position.*—During the examination of the back of the arm the limb is to be turned over, and raised into a semi-flexed position by means of a block of moderate thickness beneath the elbow. The scapula is to be drawn away, till it is nearly in a line with the humerus, so as to tighten the muscular fibres; and it is then to be fastened with hooks in that position.

How to lay bare triceps. *Dissection.*—On the back of the arm there is only one muscle, the triceps, with a nerve and an artery beneath it. The muscle will be readily laid bare, for it is covered only by fascia—the skin having been before reflected, if the directions before given have been followed by the dissector. To take away the fascia, an incision is to be carried along the limb as far as to rather below the elbow; and in reflecting it the sub-fascial cellular tissue should be removed at the same time.

Triceps muscle has three heads. The TRICEPS muscle is divided superiorly into three parts; and, as a consequence, three heads of origin to it,—inner, outer, and middle, have been described. Two of these are attached to the humerus, and one to the scapula.

Origin of middle head, of outer head, and of The *middle* piece, or head, is the longest, and has a tendinous origin, about an inch wide, from the inferior costa of the scapula, close to the glenoid cavity, where it is connected with the capsule of the shoulder joint. The *external* head reaches from the outer condyle of the humerus, to the insertion of the teres minor muscle, and is attached to the outer part of the posterior surface of that bone, as well as to the intermuscular septum of the same side. The *in-*



*ternal* head extends from the inner condyle to the insertion of the *teres major* into the bicipital groove, and arises from the contiguous intermuscular septum, and the inner part of the posterior aspect of the bone. From these heads of origin the fibres are directed to a common tendon of *insertion*, at the lower part, with different degrees of inclination: those of the middle head are directed vertically, but those of the inner and outer heads pass inwards or downwards to the sides and the under part of the tendon. The muscle is inserted inferiorly into the end of the olecranon process of the ulna, and gives an expansion to the aponeurosis of the fore-arm: between the tip of the olecranon and the tendon is a small bursa.

inner head.

Inser-  
tion.  
Direc-  
tion  
of the  
fibres.

The triceps is superficial, except at the upper part, where it is overlapped by the deltoid muscle. It lies on the humerus, and conceals the musculo-spiral nerve, the superior profunda vessels, and the articulation of the elbow. On the sides the muscle is united to the intermuscular septa, and the lower fibres of the outer head are continuous with the anconeus — one of the muscles of the fore-arm.

Connec-  
tions  
of  
the  
muscle.

*Sub-anconeus muscle.* — This is a thin fleshy stratum beneath the triceps near the elbow, which will be dissected by cutting through that muscle at the lower part. It consists of two fasciculi, inner and outer: these are attached above the fossa for the olecranon, and end in the capsule of the joint. A corresponding muscle is placed beneath the extensor of the knee-joint.

Sub-  
ancon-  
eal  
slip.

The *intermuscular septa* are processes of fibrous structure, continuous with the investing aponeurosis of the arm, which are fixed to the ridges leading to the condyles of the humerus: they intervene between the muscles on the front and back of the lower half of the arm, and give attachment to the fleshy fibres. The *internal* is the strongest, and reaches as high as the coraco-brachialis muscle, from which it receives some tendinous fibres: the brachialis anticus is attached to it in front, and the triceps behind; and the ulnar nerve and the inferior profunda and anastomotic arteries pierce it. The *external* septum is thinner; behind it is the triceps; and in front of it are the brachialis anticus, and the muscles of the fore-arm that arise above the condyle of the humerus: it is pierced by the musculo-spiral nerve.

Two in-  
termus-  
cular  
septaattached  
to ridges  
of hu-  
merus.An inner  
and

outer.

Dissec-  
tion of  
vessels  
and  
nerve.

*Dissection.*—To follow now the superior profunda artery and the musculo-spiral nerve, the middle head of the triceps should be cut across over them, and any cellular membrane that may obscure their position should be removed. To trace out the branches of the nerve and artery, that descend to the olecranon and the anconeus muscle, the triceps is to be divided in its whole length, and along the line of union of the outer with the middle head. The trunks of the vessel and nerve are to be afterwards followed beneath the outer head of the triceps to the front of the humerus.

Superior  
profunda  
artery

lies be-  
hind the  
hume-  
rus.

The *superior profunda* branch of the brachial artery (p. 280.) is the chief vessel for the supply of the triceps muscle. Accompanying the musculo-spiral nerve, it turns to the back of the humerus in the interval between the inner and outer heads of the triceps. In this position the artery supplies large muscular branches, and is then continued onwards beneath the external head of the triceps to the outer part of the arm, where it divides into its terminal twigs:—one of these courses on the nerve to the front of the elbow joint, anastomosing with the recurrent radial artery; whilst others continue to the elbow along the intermuscular septum, and join the interosseous recurrent artery.

Supplies  
triceps,  
and  
forms a  
circle  
around  
joint.

*Branches.*—The *muscular* offsets of the vessel descend to the olecranon, supplying the triceps, and communicating with the other branches of the brachial artery, viz. inferior profunda and anastomotic (p. 280.), as well as with the recurrent branches of the arteries of the fore-arm. One offset deserves especial notice; it accompanies a distinct branch of the musculo-spiral nerve, and ends in the anconeus muscle in the interval between the olecranon and the outer condyle of the humerus.

Mus-  
culo-  
spiral  
nerve  
winds  
behind  
humerus

The *musculo-spiral nerve* arises from the posterior cord of the brachial plexus, of which it is the largest trunk, and is continued along the back, and the outer part of the limb to the hand. In the arm the nerve is first placed behind, and close to the axillary and brachial arteries; but it soon leaves the last vessel, and winds with the profunda artery, from the inner to the outer part of the arm, beneath the triceps muscle. At the outer aspect of the limb it is continued between the brachialis anticus and supinator longus muscles to the external condyle of the humerus, in front of

to outer  
side of  
the arm.

which it divides into the radial and posterior interosseous nerves. In this extent the nerve gives muscular branches, and cutaneous nerves to both the inner and outer parts of the arm. Branches.

a. The *internal cutaneous* branch of the arm is of small size, and arises in the axillary space, in common with the branch to the inner head of the triceps; it is directed across the posterior boundary of the axillary space to the inner side of the arm, where it becomes cutaneous in the upper third, and is distributed as before said (p. 276.). Internal cutaneous branch.

b. The *muscular* branches to the triceps are numerous, and supply all the three heads. One slender offset, that is distributed to the inner head, arises in common with the preceding cutaneous branch, and lies close to the ulnar nerve, till it enters the muscular fibres at the lower third of the arm. And a long slender branch, that appears as if it ended in the triceps, can be followed downwards to the anconeus muscle. On the outer part of the limb the musculo-spiral nerve supplies the brachialis anticus, and two muscles of the fore-arm — supinator longus and extensor carpi radialis longior. Branches to the triceps, brachialis and muscles of fore-arm.

c. The *external cutaneous* branches are two in number: they perforate the outer head of the triceps at its attachment to the humerus, and are distributed in the integument of the arm and fore-arm (p. 276.). Two external cutaneous.

*Dissection.* — Now the dissection of the arm has been completed as far as the elbow, it will be advisable to examine next the shoulder joint. For this purpose the tendons of the surrounding muscles, viz. those of the subscapularis, supra and infra spinatus, and teres minor, must be detached from the joint. On the removal of the cellular membrane and some loose fibrous tissue, the articular capsule, with a thickened band on the fore part, will be ready prepared. Dissection of the shoulder joint.

**SHOULDER JOINT.** — The joint is formed between the head of the humerus and the glenoid fossa of the scapula, these parts being enclosed in a fibrous capsule. This articulation has great extent of movement; and the bones entering into its formation are but slightly bound together by ligamentous bands, for, on the removal of the muscles, the articular surface of the humerus drops from the other with great readiness. A ligamentous band (glenoid ligament) deepens the shallow cavity for the reception of the large head of the humerus. Shoulder joint; how formed.

**Capsular ligament.** The *capsular ligament* surrounds the articular ends of the bones, and receives some fibres from the contiguous tendons. At the upper part it is fixed around the neck of the scapula, where it is connected with the middle head of the triceps.

**Attachments.** At the lower part the ligament is attached to the humerus close to the hemispherical articular surface; and its continuity is interrupted between the tuberosities of the bone by the tendon of the biceps muscle. Below the coracoid process, and on the inner side, there is an aperture in the capsule through which the synovial membrane of the joint projects beneath the tendon of the subscapularis. The following muscles surround the articulation:—superiorly are the tendons of the supraspinatus, infraspinatus, and teres minor; inferiorly, the capsule is only partly covered by the subscapularis: and internally, it is well supported by the same muscle.

**Muscles around.**

**Accessory band.** On the front of the capsule is a thickish band of fibres,—the *coraco-humeral* or *accessory* ligament, which starts from the base of the coracoid process of the scapula, and ends in the great tuberosity of the humerus.

**Dissection.**—The articulation is to be opened by cutting through the capsule near the scapula. When this has been done, the attachment of the capsule to the bones, the glenoid ligament, and the tendon of the biceps will be fully seen.

**Tendon of the biceps.** The *tendon of the biceps* muscle arches over the head of the humerus, and serves the purpose of a ligament in restraining the upward movements of that bone. It is attached to the upper part of the glenoid fossa of the scapula, and is connected on each side with the glenoid ligament. As it is directed outwards, it becomes round, and is received into the groove between the tuberosities of the humerus, in which it is confined by a prolongation from the tendon of the pectoralis major muscle.

**Glenoid ligament.** The *glenoid ligament* is a firm, fibrous band, that surrounds the fossa of the same name, deepening it for the reception of the head of the humerus. It is about two lines high, and is connected in part with the sides of the tendon of the biceps; but some of its fibres are fixed separately to the edge of the glenoid fossa.

**Synovial membrane.** The *synovial membrane* lines the articular surface of the capsule, and is continued along it from the one bone to the



other. At the aperture in the capsule, on the inner side of the joint, a prolongation is continued beneath the subscapularis muscle. The membrane is further reflected around the tendon of the biceps, and lines the bicipital groove of the humerus.

## SECTION IV.

### THE FRONT OF THE FORE-ARM.

*Position.*—THE limb is to be placed with the palm of the hand uppermost; and the marking of the surface, and the projections of bone, are first to be noted. Position of the limb.

*Surface-marking.*—On the anterior aspect of the fore-arm are two depressions, corresponding to the position of the vessels. The external one is placed over the radial artery, and inclines towards the middle of the fore-arm as it approaches the elbow. The internal one is evident only beyond the middle of the fore-arm, and points out the part of the ulnar artery that is uncovered by muscle. The bones of the fore-arm (radius and ulna) are sufficiently near the surface to be traced in their whole length: each ends below in a point,—the styloid process, and that of the radius is the lowest. The articulation of the wrist is about an inch above the transverse marking that separates the fore-arm from the hand. Surface of the fore-arm.

In the palm of the hand two lateral projections are seen; the external of these is formed by the muscles of the thumb, and the internal one by the muscles of the little finger. Between those projections is a hollow, which is pointed towards the wrist. The superficial palmar arch of arteries extends forwards a little way into the hollow, and its position may be marked by a line drawn across the palm from the root of the thumb, when that digit is placed at a right angle to the hand. Two transverse lines are seen in the palm, but neither reaches completely across it; the anterior one serves to direct to the line of the articulations between the metacarpus and the phalanges, and it is about a quarter of an inch behind those joints, when the fingers are extended, except in the case of the fore-finger. Surface of palm of the hand.

Transverse lines are seen on both aspects of the joints of Surface

of the  
fingers.

the thumb and the fingers. The lines on the palmar surface of the fingers may be used to point out the articulations of the phalanges. Thus the joint between the metacarpal phalanx and the next will be found about a line in front of the chief of the transverse grooves, that appear about the middle (in length) of the finger; whilst the articulation between the two last phalanges is situate about a line in front of the single groove, that is nearer the tip of the finger.

Dissec-  
tion to  
remove  
the skin.

*Dissection.*—With the position of the limb still the same, an incision is to be carried through the skin along the middle of the front of the fore-arm, as far as an inch beyond the wrist; and at its termination a second transverse one is to be united with it. The skin is next to be reflected carefully from the front and the back of the fore-arm, without injury to the numerous superficial vessels and nerves that are beneath; and it should also be taken from the back of the hand, by prolonging the ends of the transverse cut along the margins of the hand to a little beyond the knuckles. One finger should have the integument removed from it, in order that the nerves may be traced to the end.

Seek the  
superfi-  
cial ves-  
sels and  
nerves  
in front,

The superficial vessels and nerves can now be traced in the fat. They have the following position:—Along the inner side of the fore-arm are the ulnar veins, with the continuation of the internal cutaneous nerve; and near the wrist there is occasionally a small offset from the ulnar nerve. On the outer side, are the radial vein and the superficial part of the musculo-cutaneous nerve. Close to the hand, in the middle of the fore-arm, is the small palmar branch of the median nerve.

behind.

At the back of the fore-arm the external cutaneous branch of the musculo-spiral nerve is to be traced, and offsets are to be followed to this aspect from the nerves in front. On the posterior part of the hand is an arch of superficial veins; and the radial nerve, and a branch of the ulnar nerve, are to be found on the back of the hand, as they run to the fingers, —one along the outer, the other along the inner border of the hand.

Subcu-  
taneous  
veins of  
the fore-  
arm are

**CUTANEOUS VEINS.**—The superficial veins of the fore-arm are named median, radial, and ulnar, from their position in the limb. They commence in the hand, chiefly at the dorsal

aspect, where they form an arch, and are continued along the fore-arm to end in the basilic and cephalic veins of the arm.

*Superficial arch.* — This arch on the back of the hand is more or less perfect, and receives the posterior or superficial digital veins. Arch on the hand. At the sides the arch terminates in the radial and ulnar veins of the fore-arm.

The *radial vein* begins in the outer part of the arch before mentioned, and in some small radicles from the back of the thumb. It is then continued along the fore-arm, at first behind, and then on the outer border, as far as the elbow, where it gives rise to the cephalic vein by its union with the outer branch of the median vein. radial ;

The *ulnar veins* are anterior and posterior, and occupy the front and the back of the fore-arm. The *anterior* arises near the wrist, by the junction of small roots from the hand and fore-arm, and runs on the inner part of the fore-arm to the elbow ; here it unites with the inner branch of the median, and forms the basilic vein. The *posterior* ulnar vein is situate on the back of the limb. It commences, at the hand, by the union of a large branch, “vena salvatella,” from the back of the little finger, with the offset of the venous arch ; it is then continued along the back of the fore-arm, nearly to the elbow, and bends forwards to open into the anterior ulnar vein. ulnar ; two sets, anterior and posterior ;

The *median vein* commences on the front of the arm, near the wrist, by small branches which are derived from the palmar surface of the hand, and is directed along the centre of the fore-arm nearly to the elbow. Here the vein divides into external and internal branches (median basilic and median cephalic), which unite, as before seen (p. 274.) with the radial and ulnar veins. At its point of bifurcation the median receives a communicating branch from a vein accompanying the artery beneath the fascia. median.

CUTANEOUS NERVES. — In the fore-arm the superficial nerves are continued from those of the arm, viz. on the inner part, from the large internal cutaneous nerve ; and on the outer part, from the two external cutaneous nerves derived from the musculo-spiral and the musculo-cutaneous. Occasionally there is a small offset of the ulnar nerve in the fore-arm. On the back of the hand is the termination of the radial nerve, together with a branch of the ulnar nerve. Superficial nerves of fore-arm and back of hand are

The *internal cutaneous nerve* was seen in a previous dissection (p. 276.) to be divided into two parts. The *anterior* branch extends on the front of the fore-arm as far as the wrist, and supplies the integument on the inner half of the anterior surface. internal cutaneous ;

Near the wrist it communicates sometimes with a cutaneous offset from the ulnar nerve. The *posterior* branch continues along the back of the fore-arm (ulnar side) to rather below the middle.

musculo  
or ex-  
ternal  
cuta-  
neous ;

The *cutaneous part* of the musculo-cutaneous nerve is continued from the arm, and courses along the radial border of the fore-arm as far as the ball of the thumb, on which it terminates in cutaneous offsets. Near the wrist the nerve is placed over the radial artery, and some twigs pierce the fascia to ramify on the vessel. A little above the middle of the fore-arm the nerve gives backwards, to the integument on the posterior aspect, a branch that reaches nearly to the wrist, and communicates with the radial nerve as well as with the following cutaneous nerve.

external  
cutane-  
ous of  
muscu-  
lo-spiral.

The *external cutaneous branch* of the musculo-spiral nerve, after passing the elbow, turns to the posterior aspect of the fore-arm, and reaches as far as the wrist. Near its termination it joins the preceding cutaneous nerve.

Ending  
of the  
radial  
nerve

The *radial nerve* is distributed to the integument of the back of the hand, and to that of the thumb and the next two fingers. It becomes cutaneous at the outer border of the fore-arm in the lower third, and after giving backwards some filaments to the posterior aspect of the limb, divides into two branches : —

by exter-  
nal and  
internal  
branch ;

a. One (external) is joined by the musculo-cutaneous nerve, and is distributed to the radial border and the ball of the thumb.

b. The other branch (internal) supplies the remaining side of the thumb, both sides of the next two digits, and half the ring finger ; so that the radial nerve supplies the same number of digital branches on the dorsal aspect as the median nerve furnishes on the palmar aspect. This division of the radial nerve communicates with the musculo-cutaneous and ulnar nerves ; and the offset, which is distributed to the contiguous sides of the ring and middle fingers, is joined by another twig from the dorsal branch of the ulnar nerve.

which  
supply  
the fin-  
gers.

Termin-  
ation.

On the sides of the fingers each of these dorsal digital nerves is united with an offset from the corresponding digital nerve on the palmar surface, and then extends to the tip of the finger.

Branch  
of ulnar  
nerve to  
back of  
hand and

fingers.

The *dorsal branch* of the *ulnar nerve* furnishes offsets to the rest of the fingers and to the back of the hand. Appearing by the styloid process of the ulna, this branch joins in an arch across the back of the hand with a twig from the radial nerve, and is then distributed to both sides of the little finger, and to the contiguous side of the ring finger : moreover, it communicates with the part of the radial nerve that supplies the space between the ring and middle fingers. The ulnar nerve will be afterwards seen to supply branches to the same number of digits on the palmar surface.

Deep

The *anoneurosis* of the fore-arm is continuous with a



similar investment of the arm; it furnishes the muscles with sheaths, and is thicker behind than before. It is of a pearly white colour, and is formed of fibres that cross obliquely. Near the elbow it is stronger than towards the hand; and at that part it receives fibres from the tendons of the biceps and brachialis anticus, and joins the muscles attached to the inner condyle of the humerus. On the back of the fore-arm, the aponeurosis is connected to the margins of the ulna, so as to leave the upper part of that bone subcutaneous; and it receives some fibres from the tendon of the triceps. Horizontal processes are sent downwards from the aponeurosis to separate the superficial and deep layers of muscles, both on the front and the back of the fore-arm; and longitudinal white bands indicate the position of the different intermuscular processes, which isolate one muscle from another, and give origin to the muscular fibres.

fascia of  
the fore-  
arm.

On the  
back of  
the limb.

Inter-  
muscu-  
lar  
pieces.

At the wrist the fascia joins the anterior annular ligament; and near this band, the tendon of the palmaris longus pierces the fascia, and receives a sheath from it. Behind the wrist it is thickened by transverse fibres, and gives rise to the posterior annular ligament; but on the back of the hand and fingers the fascia becomes very thin and cellular.

at the  
wrist;

annular  
liga-  
ment.

*Dissection.*—The skin is to be replaced on the back of the fore-arm and hand, in the same manner as on the back of the arm, in order that the parts that are denuded may not become dry. Beginning with the dissection of the anterior aspect of the limb, let the student divide the aponeurosis along the front of the fore-arm as far as the wrist, and take it away with all the cutaneous vessels and nerves, except the small palmar cutaneous offsets of the median and ulnar nerves near the wrist. In cleaning the muscles, it will be impossible to remove the aponeurosis from them, at the upper part of the fore-arm, without detaching the muscular fibres.

Take  
away  
fascia,  
nerves,  
and  
veins.

After the aponeurosis has been removed, the termination of the brachial artery will be observed to lie in some fat in a hollow in front of the elbow, between two masses of muscles, — one arising from the inner, and the other from the outer condyle of the humerus. Two large arteries are in part laid bare; one (radial) lies along the radial border of the fore-arm, the other (ulnar) is superficial only in the lower half of

Vessels  
then  
seen.

the fore-arm, and at the ulnar side. These vessels and their branches should be carefully cleaned.

Define  
anterior  
annular  
liga-  
ment.

The anterior annular ligament of the wrist, which arches over the tendons passing from the fore-arm to the hand, is next to be defined. This structure is at some little depth from the surface; whilst the student attempts to make it apparent by removing the tissue superficial to it, he must take care of the small branches of the median and ulnar nerves to the palm of the hand. The ulnar artery and nerve pass over the ligament, and will serve as a guide to it.

Hollow  
in front  
of the  
elbow.

*Hollow in front of the elbow.*—This hollow in front of the bend of the elbow, corresponds to that of the popliteal space in the leg, and is situate between the inner and the outer mass of the muscles of the fore-arm. The interval is somewhat triangular in shape, and the wider part is towards the humerus. On the outer side it is bounded immediately by the supinator longus muscle, and on the inner side by the pronator teres. The aponeurosis of the limb is stretched over the space; and the bones of the arm, covered by the brachialis anticus muscle, form the deep boundary.

Bounda-  
ries.

Contents  
of the  
space

*Contents.*—In this hollow are lodged the termination of the brachial artery with the median nerve, the musculo-spiral nerve, the tendon of the biceps muscle, and some cellular membrane; these several parts have the following relative position in the space:—The tendon of the biceps is directed towards the outer boundary to reach the radius, into which it is inserted; and the musculo-spiral nerve is close to the outer side, being partly concealed by the supinator longus muscle. The brachial vessels and the median nerve occupy nearly the centre of the space, the nerve being internal; but as the artery is inclining to the outer part of the limb, they are soon distant from one another about half an inch. In this space the brachial artery divides into two trunks—radial and ulnar.

and their  
position  
to one  
another.

Superfi-  
cial  
layer  
has five  
muscles.

**MUSCLES ON THE FRONT OF THE FORE-ARM.**—The muscles on the anterior and inner parts of the fore-arm are divided into a superficial and a deep layer. In the superficial layer there are five muscles, which are fixed to the inner condyle of the humerus, mostly by a common tendon, and lie in the undermentioned order from the outer to the inner side of the limb; viz. pronator radii teres, flexor carpi

radialis, palmaris longus, flexor carpi ulnaris, which are on the same level; and deeper and larger than any of these is the flexor sublimis digitorum. The deep layer will be met with in a future dissection.

The PRONATOR RADII TERES arises from the inner condyle of the humerus by the common tendon, and often by fleshy fibres from the ridge above the condyle; from the inner part of the coronoid process by a second tendinous slip; and from the fascia and the intermuscular septum between it and the next muscle. It is *inserted* by a rather flat tendon into an impression, an inch in length, on the outer surface of the middle of the radius. The muscle is superficial, except at its insertion, where it is crossed by the radial artery, and concealed by the supinator longus of the outer set of muscles. The outer border constitutes one boundary of the triangular space in front of the elbow, and the inner border is contiguous to the flexor carpi radialis. By gently separating the muscle from the rest, it will be found to lie on the brachialis anticus, on the flexor sublimis digitorum, and on the ulnar artery and the median nerve. The second small head of origin is directed inwards between the artery and the nerve.

The FLEXOR CARPI RADIALIS takes its origin from the common tendon, from the aponeurosis of the fore-arm, and from the intermuscular septum on each side. The tendon of the muscle, becoming free from fleshy fibres about the middle of the fore-arm, passes through a groove in the os trapezium, outside the attachment of the anterior annular ligament, and is *inserted* into the bases of the metacarpal bones of the index and middle fingers. This muscle rests chiefly on the flexor sublimis digitorum, but near its origin it is in contact with the ulnar artery and the median nerve; and at the lower part of the fore-arm it lies over the flexor longus pollicis,—a muscle of the deep layer. As low as the middle of the fore-arm the muscle corresponds externally to the pronator teres, and below that point to the radial artery, to which its tendon is taken as the guide. The ulnar border is at first in contact with the palmaris longus muscle, and then with the median nerve for about two inches above the wrist.

Pronator  
teres.

Origin.

Insertion.

Connections.

Radial  
flexor of  
the wrist

is superficial;

is the  
guide to  
the radial  
artery.

The PALMARIS LONGUS is often absent; or it may present Long

palmar  
muscle

lies over  
annular  
liga-  
ment  
and ends  
in fascia  
of palm.

Flexor  
carpi  
ulnaris.  
Origin.

Insertion  
into pisi-  
form  
bone.

Adjacent  
parts.

Course  
and ex-  
tent of  
the ra-  
dial ar-  
tery.

Situation  
in the  
fore-  
arm.

great irregularity in the proportion between its fleshy and tendinous parts. Its origin is like that of the preceding muscle, viz. from the common tendon, the fascia, and the intermuscular septa. Its long thin tendon is continued through the centre of the fore-arm, and over the annular ligament to end in the palmar fascia. The palmaris is situate between the flexor carpi radialis and flexor carpi ulnaris muscles, and rests on the flexor sublimis digitorum.

The FLEXOR CARPI ULNARIS has an aponeurotic attachment to the inner condyle of the humerus; to the inner side of the olecranon; and to the ridge of the ulna, between the internal and external surfaces, for three fourths of its length. The fibres are continued vertically downwards or obliquely forwards to a tendon, which occupies the anterior aspect of the muscle in its lower half, and some join it as low as the wrist; and the tendon is *inserted* into the pisiform bone, whilst an offset is sent to the annular ligament, and to the muscles of the little finger. One surface of the muscle is in contact with the fascia; and its tendon may be taken as the guide to the ulnar artery, since it can be readily felt through the skin. To its radial side are the palmaris and flexor digitorum sublimis muscles, but below the middle of the fore-arm the ulnar artery and nerve are placed along it. When the attachment to the inner condyle has been divided, and the subjacent parts cleaned, the muscle will be seen to conceal the flexor digitorum sublimis and flexor profundus, the ulnar nerve, and the ulnar vessels in part. Between the attachments to the condyle and the olecranon the ulnar nerve enters the fore-arm.

The RADIAL ARTERY is one of the vessels derived from the bifurcation of the brachial trunk, and its destination is the palm of the hand. It is first placed along the outer side of the fore-arm as far as the end of the radius; it then winds backwards below the end of that bone; and it enters finally the palm of the hand through the first interosseous space. In consequence of this circuitous course the artery will be found in three different regions; viz. the front of the fore-arm, the back of the wrist, and the palm of the hand.

*In the front of the fore-arm.*—In this part of the limb the position of the artery will be marked, on the surface, by a line drawn from the centre of the hollow of the elbow to



the styloid process of the radius. This vessel is smaller than the ulnar artery, though it appears in direction to be the continuation of the brachial trunk.

In all its extent the radial artery is quite superficial, being covered only by the common tegumentary investments and the deep fascia, and during life it can be felt beating as the pulse near the wrist. Its connections with the surrounding muscles and the radius are these:—in the upper half of the fore-arm the artery is placed between the supinator longus externally and the pronator teres internally, the former somewhat overlapping it; but below that point it lies between the tendons of the supinator longus and flexor carpi radialis muscles. At first the vessel is on the inner side of the radius, but afterwards over that bone; it is placed successively over the following parts, viz. the fleshy supinator brevis, the tendon of the pronator teres, the thin radial origin of the flexor sublimis, some muscles of the deep layer, viz. flexor pollicis longus and pronator quadratus, and lastly on the end of the radius. The usual venæ comites are found on the sides of the artery. The radial nerve is on the outer side of, though not in contact with the vessel, in the upper two thirds of the fore-arm, or until it passes backwards beneath the tendon of the supinator longus, and becomes cutaneous.

Connections with parts over it,

on the sides,

behind, and with the radius.

Veins and nerve with it.

*Branches.*—The radial artery furnishes in the fore-arm many unnamed muscular and nutrient branches to the surrounding parts; and three named branches, viz. recurrent radial, superficial volar, and anterior carpal.

Branches both muscular and anastomotic.

*a.* The *radial recurrent* is the first branch of the artery, and supplies the muscles of the outer side of the fore-arm. Its course is almost transverse to the supinator longus muscle, beneath which it terminates in muscular branches. One offset ascends beneath the supinator, to anastomose with the superior profunda branch of the brachial artery.

Radial recurrent.

*b.* The *superficial volar* branch usually arises near the lower end of the radius, but its exact place of origin is uncertain. It is directed to the palm of the hand, across the mass of muscle in the ball of the thumb, and it either ends in those muscles, or joins the superficial palmar arch.

Superficial volar.

*c.* The *anterior carpal* branch is very inconsiderable in size, and will be seen in the examination of the deep layer of muscles on the front of the fore-arm. Arising rather above the lower end of the

Anterior carpal.

radius, this artery passes transversely beneath the muscles, and anastomoses with a similar branch from the ulnar artery. From the arch thus formed at the lower border of the pronator quadratus muscle, offsets are given to the carpus.

Variations in the origin

*Peculiarities of the radial artery.*—The origin of the radial artery may be carried upwards in the arm, from the usual place even to the axilla; and the unusual beginning of this vessel in the humeral is much more frequent than that of either of the other arteries of the fore-arm, bearing to their variation in this particular the proportion in a given number of cases of about three to four. In one instance (Quain), it was noticed between two and three inches below the elbow joint, and in that case a *vas aberrans* connected it with the axillary artery. When the radial artery has the high origin, its course in the arm is close to the brachial artery, along the edge of the biceps muscle; and in passing the bend of the elbow it may be subcutaneous, viz. above the deep fascia, and be mistaken for a vein in venesection. In the fore-arm it may likewise be subcutaneous, and superficial to the supinator longus muscle.

and course of the radial.

Connecting branches.

The *vasa aberrantia*, or the long slender branches of the axillary or brachial trunks, open commonly into the radial artery. In some cases of high origin of the radial, there is a connecting branch, at the bend of the elbow, between that irregular vessel and the trunk in the place of the brachial artery.

Dissection.

*Dissection.*—To bring into view the remaining muscle of the superficial layer (*flexor sublimis digitorum*), the origin of the *flexor carpi radialis* and *palmaris longus* must be cut through near the inner condyle of the humerus, and turned to one side. Small branches of the ulnar artery and median nerve may be seen to enter the under surface of those muscles. For the present, the pronator teres may be left uncut.

Superficial flexor of fingers.

Origin.

The *FLEXOR DIGITORUM SUBLIMIS* vel *PERFORATUS* is the largest of the muscles of the superficial layer, and is named from its position with regard to another flexor in the deep layer of muscles. It *arises* from the inner condyle of the humerus, from the internal lateral ligament, and from the intermuscular septa, in common with the preceding muscles; and it takes origin in addition from the bones of the fore-arm, viz. from the inner part of the coronoid process of the ulna; and from the oblique line on the radius, from the tubercle to as far as two inches below the insertion of the pronator teres. Rather below the middle of the fore-arm the muscle ends in four tendons, which are continued across

the hand to be *inserted* into the middle phalanges of the fingers, after being perforated by the tendons of the deep flexor.

Insertion.  
Its tendons

The flexor sublimis is concealed above by the other muscles of the superficial layer; and the radial vessels lie on the attachment to the radius. Along the inner border is the flexor carpi ulnaris, with the ulnar vessels and nerve. The tendons of the muscle are arranged in pairs before they enter beneath the annular ligament of the wrist; those of the middle and ring fingers being anterior, and those of the index and little finger posterior in position. When the coronoid and condyloid attachments are divided, the muscle will be seen to cover two flexors of the deep layer (flexor digit. profundus and flexor pollicis), the median nerve, and the upper part of the ulnar artery.

pierced by deep flexor.

Connections with parts around.

The ULNAR ARTERY is the larger of the two branches from the bifurcation of the brachial trunk, and is directed along the inner side of the fore-arm to the palm of the hand. At its extremity it forms the superficial palmar arch, and joins the radial artery.

Ulnar artery ends in palm of hand.

In the fore-arm the vessel has an arched direction, and its depth from the surface varies in the first and last parts of its course. In the upper half of the fore-arm the artery is inclined obliquely inwards, between the superficial and deep layers of muscles, and is covered by the former, viz. by the pronator teres, flexor sublimis, palmaris longus, and flexor carpi radialis. But below the spot mentioned, the vessel is quite superficial between the tendons of the flexor sublimis and flexor carpi ulnaris, and is concealed only by the common integuments and the proper fascia of the limb, though the flexor ulnaris somewhat overlays it, and serves as the guide to its position. Beneath the artery will be found first the brachialis anticus for a short distance, and afterwards the flexor profundus.

Connections in the upper

and lower half of the fore-arm.

The two companion veins are situate on the sides of the artery. The median nerve lies to the inner side of the vessel for about an inch, but then crosses over that trunk to gain the outer side. About the middle of the fore-arm, the ulnar nerve approaches the artery, and continues thence on the inner side. A small branch of the ulnar nerve descends on its lower part to the palm of the hand.

Position of veins and nerves.

Position  
on the  
annular  
liga-  
ment.

On the annular ligament of the wrist, the artery lies close to the pisiform bone, and is crossed by a band of fibres prolonged from the tendon of the flexor carpi ulnaris to that ligament. The ulnar nerve still accompanies the vessel, having the same position, viz. on the inner side.

Its  
branches  
besides  
muscu-  
lar are

*Branches.*—The greater number of the collateral branches of the artery are distributed to the muscles. But the branches which are named are the following:—

anterior  
and

*a.* The *anterior ulnar recurrent* branch arises generally in common with the next, and turns upwards on the brachialis anticus muscle, to inosculate with the small anastomotic artery beneath the pronator radii teres. It gives offsets to the contiguous muscles.

posterior  
recur-  
rent,

*b.* The *posterior ulnar recurrent* branch, of larger size than the anterior, is directed inwards beneath the flexor sublimis muscle to the interval between the inner condyle and the olecranon. Here it passes with the ulnar nerve between the attachments of the flexor carpi ulnaris, and joins the ramifications of the inferior profunda and anastomotic arteries on the inner side of the elbow joint. Some of its offsets enter the muscles, and others supply the articulation and the ulnar nerve.

inter-  
osseous,

*c.* The *interosseous* branch is a short, thick trunk, about an inch long, that is directed backwards towards the interosseous membrane, and divides into anterior and posterior interosseous arteries: these branches will be afterwards followed.

meta-  
carpal,

*d.* The *metacarpal* branch arises from the artery near the lower end of the ulna, and turns back along the metacarpal bone of the little finger, of which it forms a dorsal branch.

and  
carpal.

*e.* The *carpal* branches (anterior and posterior) ramify on the front and back of the carpus, on which they anastomose with corresponding offsets of the radial artery, and form arches across the wrist.

The ori-  
gin

*Peculiarities of the ulnar artery.*—The *place of origin* has a tendency to approach the trunk of the body, and it may therefore be changed to any point along the arm, or even to the axilla; but this deviation is much less frequent in it than in the radial artery. Once the origin was found between two and three inches below the elbow. (Quain.)

and  
course of  
the ar-  
tery may  
vary.

Its *position* in the fore-arm, when the vessel is irregular, is more frequently changed than that of the radial under similar circumstances. Commonly, in the instances of high origin, the ulnar artery is superficial to the flexor muscles at the bend of the elbow (only one exception Mr. Quain), but beneath the aponeurosis of the fore-arm, though sometimes it is subcutaneous with the superficial veins.



The ULNAR NERVE enters the fore-arm between the attachments of the flexor carpi ulnaris to the olecranon and the inner condyle of the humerus. Under cover of that muscle the nerve reaches the ulnar artery about the middle (in length) of the fore-arm, and is then continued on the inner side of the vessel to the hand. On the annular ligament the nerve is rather posterior to the artery. In the fore-arm it furnishes articular, muscular, and cutaneous branches as below:—

Ulnar nerve in the fore-arm.

Its branches are

*a. Articular nerves.*—In the interval between the olecranon and the inner condyle, the ulnar nerve gives slender filaments to the articulation against which it lies.

to elbow joint,

*b. Muscular branches.*—It furnishes offsets near the elbow joint to two muscles of the fore-arm, viz. flexor carpi ulnaris and flexor profundus. One branch enters the upper part of the flexor carpi ulnaris, and another supplies the inner half of the flexor profundus digitorum.

two muscles of fore-arm,

*c. Cutaneous nerve of the fore-arm and hand.*—About the middle of the fore-arm a small cutaneous branch (palmar) arises from the nerve, and continues on the ulnar artery, sending twigs around it, to end in the integuments of the palm of the hand. Sometimes a cutaneous offset from it perforates the aponeurosis of the fore-arm, and joins the internal cutaneous nerve.

cutaneous branch of palm of hand,

*d. The dorsal cutaneous nerve of the hand* arises about two inches above the end of the ulna, and passes obliquely backwards beneath the flexor carpi ulnaris muscle: it finally perforates the aponeurosis of the limb, and is lost on the back of the hand and fingers (see p. 292.)

cutaneous nerve of back of hand.

The MEDIAN NERVE leaves the hollow of the elbow between the heads of origin of the pronator teres, and takes the middle line of the fore-arm in its course to the hand. It is placed beneath the flexor sublimis as low as two inches from the annular ligament, but it then becomes superficial along the outer border of the tendons of that muscle. Lastly the nerve dips beneath the annular ligament to enter the palm of the hand, where it is distributed. This is the muscular nerve of the front of the fore-arm, for it furnishes cutaneous offsets only to the hand.

Median nerve

lies between the two layers of muscles.

*a. Muscular offsets* leave the trunk of the nerve near the elbow, and are distributed to all the muscles of the superficial layer in front of the fore-arm, except the flexor carpi ulnaris; in addition, the nerve supplies the deep layer through the following branch

Supplies the muscles, except one and a half,

(interosseous), except a part, viz. the inner half of the flexor profundus digitorum.

in both  
layers.

*b. The anterior interosseous nerve.*—By means of this nerve, the remaining muscles of the deep layer are supplied, with the exception above specified. It accompanies the anterior interosseous artery, and will be dissected with that vessel.

A cutaneous  
branch  
to palm  
of hand.  
Radial  
nerve in

*c. The cutaneous palmar branch* arises at the lower part of the fore-arm; it pierces the fascia near the annular ligament, and crosses the ligament to reach the palm of the hand.

the fore-  
arm,

ends on  
back of  
the hand.

The RADIAL NERVE is the larger of the two branches into which the musculo-spiral divides in front of the outer condyle of the humerus. This nerve is placed along the outer border of the fore-arm, under cover of the supinator longus; and on the outer side of the radial artery till within three inches of the wrist, where it becomes cutaneous at the posterior part of the tendon of the supinator. On the surface of the limb it divides into two branches, which are distributed on the dorsum of the hand, and on the thumb and the next two fingers (p. 292.). No offset is furnished by the part of the nerve beneath the aponeurosis.

Dissec-  
tion of  
deep  
layer of  
muscles.

*Dissection.*—To examine the deep layer of muscles it will be necessary to draw well over to the radial side of the fore-arm the pronator teres and flexor sublimis muscles; or, if it is thought necessary, these muscles may be divided. The cellular tissue is to be taken from the muscular fibres; and the anterior interosseous vessels and nerve, which lie on the interosseous membrane and are concealed by the muscles, are to be traced out.

Three  
muscles  
in the  
deep  
layer.

DEEP LAYER OF MUSCLES.—Only three muscles are present in the deep layer on the front of the fore-arm. One lies on the ulna, and is the deep flexor of the fingers; another covers the radius, — the long flexor of the thumb; and the third is the pronator, which is beneath the other two, near the lower end of the bones.

Deep  
flexor of  
fingers.  
Origin.

The FLEXOR DIGITORUM PROFUNDUS vel PERFORANS arises from the anterior and inner surfaces of the ulna for three-fourths of the length of the bone, and from the inner half of the interosseous ligament; from the inner part of the olecranon, and from an aponeurosis common to this muscle and the flexor carpi ulnaris. The muscle has a thick fleshy belly, and ends in four tendons, which are not separate above the annular ligament, and whose destination is the last phalanges

Is at-  
tached to  
last pha-  
langes.

of the fingers. The cutaneous surface of the muscle is in contact with the ulnar nerve and vessels, and with the superficial flexor of the fingers, and the flexor carpi ulnaris; and the deep surface rests on the ulna and the pronator quadratus muscle. The outer border touches the flexor pollicis longus and the anterior interosseous vessels and nerve; and the inner is connected by the aponeurosis to the posterior margin of the ulna.

The FLEXOR LONGUS POLLICIS arises from the hollowed anterior surface of the radius as low as the pronator quadratus, from the outer part of the interosseous membrane, and by a round distinct slip from the coronoid process of the ulna, external to the attachment of the brachialis anticus. The fleshy fibres descend to a tendon, which is continued beneath the annular ligament and is *inserted* into the last phalanx of the thumb. On the cutaneous surface of the muscle is the flexor sublimis, together with the radial vessels for a short distance inferiorly; and the muscle lies on the radius and the pronator quadratus. To the inner side is the flexor profundus digitorum.

The PRONATOR QUADRATUS is a flat muscle, and occupies the front of the bones of the fore-arm at the lower fourth. The muscle *arises* from the anterior and inner parts of the ulna, where it is somewhat the widest, and is *inserted* into the fore part of the radius for about two inches. The anterior surface is covered by the tendons of the flexor muscles of the fingers, and by the radial artery; and the posterior surface rests on the radius and ulna with their intervening membrane, and on the interosseous vessels and nerve.

The *anterior interosseous artery* (p. 300.) is continued on the front of the interosseous membrane, between or in the fibres of the deep flexor muscles, till it reaches the aperture below that membrane. At that spot the artery turns from the front to the back of the fore-arm, and descends to the posterior aspect of the carpus, where it ends by anastomosing with the posterior interosseous and carpal arteries.

*Branches.*—Numerous offsets are given to the contiguous muscles. One long branch (median) accompanies the median nerve, supplying it, and either ends in the flexor sublimis, or extends beneath the annular ligament to the hand. About

Parts  
around  
it.

Long  
flexor  
of  
thumb.  
Origin.

Insertion.

Parts  
above

and be-  
neath it.

Pronator  
quadra-  
tus is on  
lower  
end of  
bones of  
fore-arm

is deep  
in posi-  
tion.

Anterior  
inter-  
osseous  
artery.

Its  
branches  
chiefly  
muscu-  
lar.

to the  
bones.

the middle of the fore-arm the nutrient vessels of the bones arise from the artery. Where it is about to turn backwards, it furnishes twigs to the pronator quadratus, and one branch is continued beneath that muscle to anastomose with the anterior carpal arteries.

Anterior  
interos-  
seous  
nerve  
ends in  
prona-  
tor.

The *anterior interosseous nerve* is derived from the median (p. 302.), and accompanies the artery of the same name to the pronator quadratus muscle, on the under surface of which it ends. Some lateral branches are distributed by it to the deep flexor muscles.

## SECTION V.

### THE PALM OF THE HAND.

Dissec-  
tion.  
Seek the  
cuta-  
neous  
nerves.

*Dissection.*—Without any change in the position of the hand, the skin is to be reflected from the palm by means of two incisions. One is to be carried along the centre of the hand from the wrist to the fingers; and the other is to be made, from side to side, at the termination of the first. In raising the inner flap, the small palmaris brevis muscle will be recognised at the inner margin of the hand, near the wrist. In the fat the ramifications of the small branches (palmar) of the median and ulnar nerves are to be found.

Define  
the pal-  
mar fas-  
cia,

The student should remove the fat from the small muscle, and from the strong palmar fascia in the centre of the hand, and should be careful not to destroy a thin transverse band of tissue (transverse ligament), that passes across the roots of the fingers. When cleaning the fat from the palmar fascia he will recognise the digital vessels and nerves, and must direct his attention especially to two:—viz. those of the inner side of the little finger and outer side of the index finger, which appear farther back than the rest, and are most likely to be injured.

and ex-  
pose  
digital  
sheaths.

Lastly, the skin and the fat may be reflected from the thumb and the fingers by an incision along each, so as to expose the sheaths of the tendons with the collateral vessels and nerves.

Two cu-  
taneous  
palmar  
nerves.

*Cutaneous palmar nerves.*—Two named cutaneous nerves ramify in the palm of the hand. *a.* One of these is an offset of the median nerve (p. 302.), and crosses the annular ligament: it extends to about the middle of the palm, and is connected with the palmar



branch of the ulnar nerve. A few filaments of this nerve are furnished to the ball of the thumb. *b.* The other palmar branch is derived from the ulnar nerve (p. 301.); it has been already traced on the ulnar artery to the hand, and it may now be observed as far as its distribution in the palm.

One of median, other of ulnar nerve.

Some unnamed twigs are also furnished to the integument from both the median and ulnar nerves in the hand.

Some unnamed twigs.

The *PALMARIS BREVIS* is a small subcutaneous muscle, about an inch and a half wide, whose fibres are collected into separate bundles. It is attached on the outer side to the palmar aponeurosis, and its fibres are directed inwards to join the skin at the inner border of the hand. This muscle lies over the ulnar artery and nerve. After it has been examined, it may be thrown inwards.

Palmaris brevis is subcutaneous, and ends in the skin.

The *palmar fascia*, or aponeurosis, consists of a central and two lateral parts; but the latter, which cover the muscles of the thumb and little finger, are so thin as not to require a separate notice.

Palmar fascia.

The central part is a strong, white, shining layer, which is pointed at the wrist; but is expanded towards the fingers, where it covers the whole width of the hand. Posteriorly, the central part of the fascia receives the tendon of the palmaris longus, and is connected to the annular ligament; and anteriorly it ends in four processes, which are continued forwards, one for each finger, to join the sheaths of the tendons. At the point of separation of the processes one from another, are placed some transverse fibres, which arch over the lumbricalis muscle, and the digital artery and nerve that appear at this spot. A few superficial fibres are prolonged from the four pieces, into which the fascia divides, to the integument at the cleft of the fingers, and to the transverse ligament.

Its central part

ends in a piece for each finger.

*Dissection.*—To follow one of the processes of the fascia to its junction with the sheath of the tendons, its superficial fibres must first be removed, and it must then be divided longitudinally, by inserting the knife beneath it, opposite the head of the metacarpal bone.

Dissection.

The process of the fascia may be now seen to send downwards, on each side of the tendons, an offset, which is fixed to the ligament connecting together the ends of the metacarpal bones, as well as to the borders of the corresponding

Ending of the pieces of fascia.

bone for a short distance. The same disposition exists in each of the processes.

Liga-  
ment of  
the fin-  
gers.

The *transverse ligament of the fingers* is a thin fibrous band, which stretches across the roots of the fingers, and is contained in the fold of skin forming the rudiment of a web between them. Beneath it the digital nerves and vessels are continued onwards to their terminations.

Sheath  
of the  
tendons

varies in  
thick-  
ness.

Has a  
synovial  
sac.

Dissec-  
tion.

Superfi-  
cial pal-  
mar  
arch.

Position  
in the  
hand and

connec-  
tions.

Branch-  
es are

to join

*Sheath of the flexor tendons.*—Along each finger the flexor tendons are retained in position against the phalanges by a fibrous sheath. Opposite the middle of each of the two nearest phalanges, the sheath is formed by a strong fibrous band, which is almost tendinous in consistence; but opposite the joints of the fingers it consists of scattered and oblique fibres, that form a thin membrane. If the sheath be opened, it will be found to be lined by a synovial membrane that lubricates the tendons, and forms vascular folds (*vincula vasculosa*) between the tendons and the wall of the sheath.

*Dissection.*—The palmar fascia, and the thinner parts of the sheaths of the tendons opposite the joints of the fingers, may now be taken away. On the removal of the fascia the palmar arch of arteries, and the median and ulnar nerves become apparent.

**PALMAR PART OF THE ULNAR ARTERY.**—In the palm of the hand the ulnar artery is directed outwards towards the muscles of the thumb, where it communicates with the radial artery through the superficial volar branch, and the branch to the radial side of the fore-finger. The curved part of the artery, that lies across the hand, is named the *superficial palmar arch*. Its convexity is turned towards the fingers, and its position in the palm would be nearly marked by a line across the hand from the root of the thumb. The arch is comparatively superficial; it is covered in greater part only by the integuments and the palmar fascia, but at the inner border of the hand the palmaris brevis muscle overlays it. Beneath it are the flexor tendons and the branches of the ulnar and median nerves.

*Branches.*—From the convexity of the arch proceed the digital arteries, and from the concavity, some small offsets to the palm of the hand. A small branch (*profunda*) arises as soon as the artery enters the hand.

*a.* The *deep* or communicating (*profunda*) *branch* is small

in size, and passes downwards, with a branch of the ulnar nerve, between the abductor and short flexor muscles of the little finger, to inosculate with the deep palmar arch of the radial artery. the deep arch.

*b. The digital branches* are four in number, and supply both sides of the three inner fingers and one side of the index finger. The branch to the inner side of the hand and the little finger is undivided in its course; but the others correspond to the three inner interosseous spaces, and bifurcate anteriorly to supply the contiguous sides of the above-said digits. In the hand these branches are accompanied by the digital nerves, which they sometimes pierce. Near the root of the fingers each receives a communicating branch from the vessels of the deep arch; but the artery for the inner side of the little finger has its communicating offset about the middle of the hand. Four digital branches.  
In the hand.

From the point of bifurcation the branches extend along the sides of the fingers, accompanied by the digital nerves, and on the last phalanx the vessels of opposite sides unite in an arch, from whose convexity offsets proceed to supply the papillæ of the ball of the finger, as well as the pulp beneath the nail. Collateral branches are furnished to the finger and the sheath of the tendons; and some small twigs are supplied to the phalangeal articulations from a small arterial arch on the bone, close behind each joint. Termination on sides of the fingers.

**PALMAR PART OF THE ULNAR NERVE.**—The ulnar nerve divides on the annular ligament or near it, into a superficial and a deep branch; these are distributed to one finger and a half, and to some of the muscles of the hand. Ulnar nerve in the hand

The *deep branch* accompanies the profunda artery to the muscles, and will be subsequently dissected with that vessel. has a deep and

The *superficial branch* furnishes an offset to the palmaris brevis muscle, and some filaments to the integument of the inner part of the hand, and then ends in two digital nerves for the supply of both sides of the little finger and half the next:— superficial part.

*Digital nerves.*—The more internal nerve is undivided, like the corresponding artery. The other is directed to the cleft between the ring and little fingers, where it bifurcates for the supply of their opposed sides. In the palm of the hand this last branch is connected with a digital branch of the median nerve. Along the sides of the fingers the digital The last ends in two digital nerves, for little finger and half next.

branches have the same anatomy as those of the median nerve.

**PALMAR PART OF THE MEDIAN NERVE.**—As soon as the median nerve issues from beneath the annular ligament into the palm of the hand, it becomes enlarged and somewhat flattened, and is divided into two nearly equal parts: from these divisions the digital nerves to the thumb and to the remaining two fingers and a half are derived. The more external of the two parts furnishes likewise a small muscular branch to the ball of the thumb. The trunk of the nerve and its branches are covered in the hand by the palmar fascia; and beneath them are the tendons of the flexor muscles.

The *branch to the muscles of the thumb* supplies the outer half of the short flexor, and ends in the abductor and opponens pollicis muscles.

The *digital nerves* are five in number. Three of them, which are distributed to the sides of the thumb and the radial side of the fore-finger, are undivided, and are furnished by the external of the two parts into which the trunk of the median divides; the other two spring from the inner branch resulting from the division of that nerve, and are bifurcated to supply the opposed sides of the middle and fore, and the middle and ring fingers.

The *first two* nerves belong to the thumb, one being on each side, and the most external communicates with branches of the radial nerve. The *third* is directed to the radial side of the index finger, and gives a branch to the most external lumbrical muscle. The *fourth* furnishes a nerve to the second lumbrical muscle, and divides to supply the contiguous sides of the fore and middle fingers. The *fifth*, like the fourth, is distributed by two branches to the opposed sides of the middle and ring fingers: it is joined by a branch from the ulnar nerve.

On the sides of the fingers the nerves are superficial to the arteries, and reach to the last phalanx, where they end in filaments for the ball on the front of the finger, and for the skin beneath the nail. In their course forwards, the nerves supply chiefly tegumentary branches: one of these is directed backwards by the side of the metacarpal phalanx, and, after uniting with the digital nerve on the back of the finger (p. 292.), is continued to the dorsum of the last phalanx.

**Dissec.** *Dissection.*—The tendons of the flexor muscles may next



be followed to their termination. For that purpose the ulnar artery should be cut through below the origin of the profunda branch; and the small superficial volar branch (of the radial) having been also divided, the arch is to be thrown forwards to the fingers. The ulnar and median nerves are then to be cut below the annular ligament, and turned forwards. A longitudinal incision is to be made through the centre of the annular ligament, without injuring the small muscles that arise from it, and the pieces of the ligament are to be thrown to the sides. Finally the sheaths of the fingers may be opened for the purpose of observing the insertion of the tendons.

**FLEXOR TENDONS.**—Beneath the annular ligament the tendons of the deep and superficial flexors are surrounded by a large and loose synovial membrane, which projects upwards into the fore-arm, and downwards into the hand, and sends an offset into the digital sheath of both the thumb and the little finger. In the hand the tendons of the deep flexor give attachment to the small lumbrical muscles.

*Tendons of the flexor sublimis.*—Beneath the annular ligament, the tendons of the flexor sublimis are superficial to those of the deep flexor; and the four tendons are nearly on the same level, instead of being arranged in pairs as in the fore-arm. Crossing the palm of the hand, the tendons enter the sheaths of the fingers, and are *inserted* by two processes into the margins of the middle phalanx, about the centre. When first entering the digital sheath, the tendon of the flexor sublimis conceals that of the flexor profundus; but near the front of the first phalanx it is slit for the passage of the tendon of the latter muscle.

*Dissection.*—To see the tendons of the deep flexors and the lumbrical muscles, the flexor sublimis must be cut through above the wrist, and thrown towards the fingers. There will be a little cellular tissue to take away.

*Tendons of the flexor profundus.*—At the lower border of the annular ligament the tendinous mass of the flexor profundus is divided into four pieces; but in the fore-arm only one tendon, that of the fore-finger, is distinct from the rest. From the ligament the four tendons are directed through the hand to the fingers. At the root of the finger each enters the digital sheath with a tendon of the flexor sublimis, and

tion of  
deep  
tendons

Synovial  
sac sur-  
rounds  
tendons.

Tendons  
of super-  
ficial  
flexor

in the  
hand.  
Inser-  
tion.

Are slit  
for the  
deep  
flexor.

Dissec-  
tion.

Tendons  
of deep  
flexor

cross the  
hand

to their inser-  
tion. having passed through that tendon, is *inserted* into the base of the last phalanx.

Tendon of long flexor of thumb. *Tendon of the flexor pollicis longus.*—Beneath the annular ligament this tendon is external to those of the flexor profundus; it then turns outwards between the heads of the flexor brevis pollicis, and is *inserted* into the last phalanx of the thumb. The common synovial membrane surrounds it beneath the annular ligament, and sends a prolongation, as before said, into its digital sheath.

Lumbrical muscles are attached to deep flexor, and first phalanx. The *lumbricales muscles* are four small fleshy slips that are connected with the tendons of the deep flexor. They *arise* from the side of the tendons, near the annular ligament, and are directed to the radial side of the fingers, one for each, to be *inserted* into an aponeurotic expansion on the dorsal aspect of the first or metacarpal phalanx. These muscles are concealed for the most part by the tendons and vessels that have been removed; but they are subcutaneous for a short distance in the hand between the processes of the palmar fascia. The outer two arise from single tendons, but each of the others is connected with two tendons.

Dissection of muscles of thumb and little finger. *Dissection.*—The deep palmar arch of the radial artery and the interossei muscles will come into view if the flexor profundus is cut above the wrist, and thrown with the lumbricales muscles towards the fingers; but in raising the tendons the student should endeavour to preserve two small nerves that enter the two inner lumbrical muscles.

The dissection of the short muscles of the ball of the thumb and of the little finger is next to be prepared. Some care is necessary to make a satisfactory separation of the different small muscles of the thumb: those of the little finger are more easily defined.

Four muscles in the ball of the thumb, viz. **SHORT MUSCLES OF THE THUMB.**—These are four in number, and are named from their action on the thumb. The most superficial is the abductor pollicis; beneath it is the opponens pollicis, which is recognised by its attachment to the whole length of the metacarpal bone. To the inner side of the last is the short flexor; and the wide muscle coming from the the third metacarpal bone is the adductor of the thumb.

Abductor. The ABDUCTOR POLLICIS is thin, about an inch wide, and

is superficial to the rest. It *arises* from the upper part of the annular ligament at the radial side, and from the ridge of the os trapezium, and is *inserted* into the outer part of the base of the first phalanx of the thumb. The muscle is subcutaneous, and rests on the opponens pollicis: it is oftentimes connected at its origin with a slip from the tendon of the extensor ossis metacarpi.

Attachments.  
Is the most superficial.

*Dissection.*—The opponens pollicis will be seen on cutting through the abductor. To separate the opponens from the short flexor on the inner side, the student should begin near the farther end of the metacarpal bone, where there is usually a cellular interval.

Dissection.

The OPPONENS POLLICIS *arises* from the lower part of the annular ligament beneath the preceding, and from the os trapezium and its ridge; it is *inserted* into the front and the outer border of the metacarpal bone in the whole length. This muscle is partly concealed by the preceding, though it is larger and projects on each side. Along its inner border is the flexor brevis pollicis. An insertion into the internal sesamoid bone is described by Theile.

Opponens fixed to metacarpal bone,

beneath former.

The FLEXOR BREVIS POLLICIS is the largest of the short muscles of the thumb: it consists of two parts (inner and outer) at the insertion, but these are partly united at the origin. The *outer head*, the smallest, arises partly beneath the opponens from about the two outer thirds of the annular ligament, at the lowest part, and from the os magnum. The *inner head* has a wide origin from the os trapezoides and os magnum, from the sheath of the flexor carpi radialis, and from the bases of the second and third metacarpal bones. The heads are soon blended in one mass; and this is *inserted* by two parts into the sides of the base of the first phalanx of the thumb,—the inner piece being united with the adductor, and the outer with the abductor pollicis. A sesamoid bone is connected with each lateral piece at its insertion. The tendon of the long flexor lies on this muscle, and afterwards occupies the interval between its processes of insertion; and the deep palmar arch comes from beneath the inner head.

Flexor brevis

arises by two heads,

and is inserted by two heads.

It is deep in the hand.

The ADDUCTOR POLLICIS is pointed at the thumb, and wide at the opposite end. Its *origin* is fixed to the lower two thirds of the metacarpal bone of the middle finger, on the

Adductor crosses from third

metacarpal bone, anterior aspect ; and its *insertion* is attached, with that of the short flexor, to the inner side of the first phalanx of the thumb.

joins short flexor, and is deep in the hand. The cutaneous surface is in contact with the tendons of the flexor profundus and their lumbrical muscles ; and the deep surface lies over (in this position) the abductor indicis in the first interosseous space, and the second and third metacarpal bones and the intervening muscles.

Two or three muscles to little finger. SHORT MUSCLES OF THE LITTLE FINGER.—There are commonly two muscles in the ball of the little finger,—an abductor and an adductor. Sometimes there is a short flexor muscle between the other two.

An abductor. The ABDUCTOR MINIMI DIGITI is the most internal of the short muscles. It *arises* from the pisiform bone and the tendon of the flexor carpi ulnaris, and is *inserted* into the ulnar side of the base of the first phalanx of the little finger ; an offset is sent from it to the extensor tendon on the back of the phalanx. The palmaris brevis partly conceals the muscle.

Flexor brevis is often absent. The FLEXOR BREVIS MINIMI DIGITI appears to be only a part of the abductor. Placed at the radial border of the preceding muscle, it takes *origin* from the tip of the process of the unciform bone, and slightly from the annular ligament ; it is *inserted* with the abductor into the first phalanx. It lies on the adductor ; and near its origin it is separated from the abductor muscle by the deep branches of the ulnar artery and nerve.

Is on the inner side of preceding. The ADDUCTOR vel OPPONENS DIGITI MINIMI resembles the opponens pollicis in being attached to all the length of the metacarpal bone. Its *origin* is from the process of the unciform bone, and from the lower part of the annular ligament near it : its *insertion* is fixed into the ulnar margin of the metacarpal bone of the little finger. This is partly overlaid by the preceding muscles ; and beneath it the deep branches of the ulnar artery and nerve pass.

Dissection of deep arch and interosseal muscles. The DISSECTION.—The radial artery comes into the palm of the hand between the first two metacarpal bones ; and to lay it bare, it will be requisite to detach the inner head of the flexor brevis pollicis at the origin. The deep palmar arch, and the branch of the ulnar nerve that accompanies it, together with their offsets, are to be dissected out. A fascia, which covers the interossei muscles, is to be removed, when



the dissector has observed its connection with the transverse ligament uniting the heads of the metacarpal bones.

**RADIAL ARTERY IN THE HAND.**—The radial artery enters the palm of the hand at the first interosseous space, between the heads of the abductor indicis muscle; and after furnishing one branch to the thumb, and another to the index finger, turns across the hand towards the ulnar side, and thus forms the deep palmar arch. Radial artery in hand

The *deep palmar arch* extends from the first interosseous space to the base of the metacarpal bone of the little finger, where it joins the communicating (*profunda*) branch of the ulnar artery. Its convexity, which is but slight, is directed forwards, and its position is more posterior, or nearer the carpal bones, than that of the superficial arch. The arch has a deep position in the hand, and lies on the metacarpal bones and the interossei muscles; it is covered by the long flexor tendons, and in part by the inner head of the flexor brevis pollicis. The *branches* of the deep palmar arch are the following:— forms deep arch  
which lies near carpal bones  
and beneath all muscles.  
Branches of the arch.

*a. Recurrent branches* pass from the concavity of the arch to the front of the carpus; these supply the bones, and anastomose with the other carpal arteries. *b. Three perforating arteries* pierce the interossei muscles, and communicate with the interosseous arteries on the back of the hand. *c. Usually there are three palmar interosseous arteries*, which occupy the three inner spaces between the metacarpal bones, and terminate by joining the digital branches of the superficial palmar arch at the clefts of the fingers: these branches supply the interosseous muscles, and vary much in their size and distribution. Recurrent.  
Perforating.  
Interosseous.

*Branches of the radial artery.*—As soon as the radial artery enters the hand, it gives off the large artery of the thumb, and the digital branch of the index finger:— Other branches of radial.

The *large artery of the thumb* (art. princeps pollicis) runs along the metacarpal bone of the thumb, between the abductor indicis and the flexor brevis pollicis, to reach the interval between the heads of the last muscle, where it divides into the two collateral digital branches of the thumb. The distribution of these is the same as that of the arteries of the superficial arch. Digital artery of the thumb.

The *digital branch of the index finger* (art. radialis indicis) is directed over the abductor indicis, and beneath the short flexor and the adductor pollicis, to the radial side of Digital artery of the finger.

the fore-finger. At the lower border of the abductor indicis this branch is connected by an offset with the superficial arch; and at the end of the finger it unites with the digital branch furnished to the opposite side by the ulnar artery.

The *deep branch of the ulnar nerve* accompanies the deep palmar arch of the radial artery as far as the muscles of the thumb, and terminates in branches to the adductor pollicis, the inner head of the short flexor, and the abductor indicis.

*Branches.*—Near its origin the nerve furnishes branches to the muscles of the little finger. In the palm it gives an offset to each palmar and dorsal interosseous muscle, and to each of the two inner lumbrical muscles, besides the terminal branches to the muscles before mentioned.

The *transverse metacarpal ligament* connects together the heads of the metacarpal bones. Its cutaneous surface is hollowed where the flexor tendons cross it; and beneath it the interossei muscles pass to their insertion. To the posterior border the fascia that covers the interossei muscles is united. This ligament should be taken away to see the interossei muscles.

The INTEROSSEI MUSCLES are so named from their position between the metacarpal bones, and are seven in number. Two muscles occupy each space, except the first, in which there is only one, and they are inserted into the first phalanx of each finger. They are divided into palmar and dorsal interossei, but all the small muscles are evident in the palm of the hand, though some project more than the others.

The *palmar* muscles are three in number, and are smaller than the dorsal set, although they are most prominent in the palm. Undivided at the posterior part, they *arise* from the palmar surface of the metacarpal bones of the fingers on which they act, viz. those of the fore, ring, and little fingers, and are inserted into the ulnar side of the fore, and the radial side of the other digits, (supposing the hand supine): their attachments may be kept in mind by considering them adductors of the fingers before mentioned to the middle line of the second.

The *dorsal* interossei extend farther back than the palmar set, and *arise* by a double head from the lateral surfaces of the two metacarpal bones, between which they lie. The dorsal muscles are thus allotted to the digits: two belong to

Deep  
branch  
of ulnar  
nerve.

Muscu-  
lar off-  
sets.

Liga-  
ment of  
heads of  
metacar-  
pal  
bones.

Seven  
inter-  
ossei  
muscles,

divided  
into  
palmar  
and dor-  
sal.

Number  
and ori-  
gin of  
palmar

attach-  
ments.

Dorsal  
set.

Number.

the middle finger, one is connected with the radial side of the fore, and one with the ulnar side of the ring finger. They may be considered abductors from the middle line of the second finger: thus those attached to the fore and ring fingers will draw those digits from the middle one; and the two muscles that are connected with the middle finger will carry this to the right and left of a line passing through its centre. The first muscle of this set is noticed separately below, under the name *abductor indicis*.

Attachment and action.

Both sets of muscles have a similar termination:—the fibres end in a tendon, which is *inserted* into the side of the first or metacarpal phalanx, and sends an expansion to join the aponeurotic covering of that bone.

Common insertion of both sets.

The *abductor indicis*, or the first dorsal interosseous muscle, *arises* from nearly the whole of the metacarpal bone of the index finger, and from the upper half of that of the thumb; and is *inserted* into the radial side of the first phalanx of the fore-finger. By the palmar surface the muscle is in contact with the adductor and flexor brevis pollicis; and by the opposite surface it is subcutaneous. The radial artery perforates it to enter the palm.

First dorsal interosseous

is a large distinct muscle

perforated by radial artery.

*Dissection.*—The attachments of the annular ligament to the carpal bones on each side may next be dissected out. To define the ligament the small muscles of the thumb and little finger must be taken from it. Before reading the description of this structure, the ends of the cut ligament should be placed in apposition.

Dissection.

The *anterior annular ligament* is a firm ligamentous band that arches over the flexor tendons of the fingers. It is attached externally to the front of the os scaphoides, and to the ridge of the os trapezium, and internally to the unciform and pisiform bones. By its upper border it is connected with the aponeurosis of the fore-arm, and by its lower border with the palmar fascia. On the cutaneous surface lie the palmaris longus and the ulnar artery and nerve.

Annular ligament of front of wrist.

*Dissection.*—Next follow the tendon of the flexor carpi radialis to its insertion, and dissect out more fully the attachment of the biceps and brachialis anticus muscles to the bones of the fore-arm.

Dissection.

The *tendon of the flexor carpi radialis*, in passing from the fore-arm to the hand, lies in the groove in the os tra-

Insertion of tendon of

flexor carpi radialis. pezium, between the attachments of the annular ligament to the bone, but outside the arch of that ligament : here it is bound down by a fibrous sheath, lined by a synovial membrane. The tendon is *inserted* into the base of the metacarpal bones of the index and middle fingers.

Insertion of brachialis anticus. The *insertion of the brachialis anticus* takes place by a broad, thick tendon, about an inch in extent, which is fixed into the anterior part of the coronoid process of the ulna.

Insertion of the biceps tendon. *Insertion of the biceps.*—The tendon of the biceps is inserted into the inner part of the tubercle of the radius, and into the bone behind it. A bursa is found between it and the bone. Near its attachment the tendon changes the direction of its surfaces; the anterior surface becoming external, and *vice versâ*. The supinator brevis muscle partly surrounds the insertion.

## SECTION VI.

### THE BACK OF THE FORE-ARM.

*Position.*—During the dissection of the back of the forearm, the limb lies with the fore part down, and a small block is to be placed beneath the wrist for the purpose of stretching the tendons.

Take away the superficial vessels and the fascia. *Dissection.*—The fascia with the cutaneous nerves and vessels are to be reflected from the muscles of the forearm, and from the tendons on the back of the hand ; but a thickened band of it (posterior annular ligament), opposite the carpus, is to be left. If the integument has not been taken from the fingers, let the dissector proceed to remove it, in order that the tendons may be traced to the ends of the fingers. The several muscles should be separated from one another up to their origin, especially the radial extensors of the wrist.

Annular ligament behind the wrist. The *posterior annular ligament* consists of the special aponeurosis of the limb, thickened by the addition of some transverse fibres, and is situate opposite the lower ends of the bones of the forearm. This ligamentous band is connected at the outer part to the radius, and at the inner to the cuneiform and pisiform bones. It confines the extensor



tendons, and sends downwards processes, which are fixed to the bones, forming sheaths for those tendons. The ligament will be subsequently examined more in detail.

MUSCLES OF THE BACK OF THE FORE-ARM. — The muscles are arranged in a superficial and a deep layer, like those of the front of the fore-arm. The superficial layer is composed of seven muscles, which arise mostly by a common tendon from the outer condyle of the humerus, and have the under-mentioned position one to another. Proceeding from without inwards, the student will find in succession the long supinator, two radial extensors of the wrist (long and short), the common extensor of the fingers, the extensor of the little finger, and lastly the ulnar extensor of the wrist. There is one other small muscle near the elbow, the anconeus.

The SUPINATOR RADII LONGUS is contained partly in the arm and partly in the fore-arm, and limits, on the outer side, the hollow in front of the elbow. The muscle *arises* from the upper two thirds of the outer condyloid ridge of the humerus, and from the front of the external intermuscular septum. The fleshy fibres end, above the middle of the fore-arm, in a tendon, by means of which the muscle is *inserted* into the lower end of the radius above the styloid process. In the arm the margins of the supinator are directed from the fascia to the bone, but in the fore-arm the muscle is flattened over the others, and its edges have an opposite direction, viz. from before backwards. Near its insertion the supinator is covered by two extensors of the thumb. Along its inner border, below the elbow, is the radial artery; and above the joint, it is in contact with the brachialis anticus. Beneath this muscle are found the extensors of the wrist, the radial nerve, and the radius.

The EXTENSOR CARPI RADIALIS LONGIOR arises from the lower third of the outer condyloid ridge of the humerus, and from the front of the contiguous intermuscular septum. The muscle descends on the short radial extensor; and its tendon passes beneath the extensors of the thumb, and through the annular ligament, to be *inserted* into the base of the metacarpal bone of the index finger. Along its outer border is the radial nerve.

The EXTENSOR CARPI RADIALIS BREVIOR is attached to the orbicular ligament of the radius, and to the outer condyle of

Two layers of muscles.

Superficial has seven muscles, viz.

Supinator longus

arises from humerus

and is inserted into radius.

Is superficial, and forms part of hollow in front of the elbow.

Extensor carpi longus is nearly as long as the preceding.

Insertion.

Extensor carpi brevis

is contained in the fore-arm.

Insertion into metacarpal bone.

Has a common origin with three following.

Common extensor muscle. Origin in the fore-arm.

Insertion of the tendons into the phalanges.

Connections of the muscle.

the humerus, by a tendon common to it and the three following muscles, viz. the common extensor of the fingers, the extensor of the little finger, and the ulnar extensor of the wrist: it also takes origin from aponeuroses on its under and inner sides. The tendon of the muscle is closely connected with the preceding, and after passing with it through the same compartment of the annular ligament, is *inserted* into the base of the metacarpal bone of the middle finger. Concealed by the two preceding muscles, this extensor rests on the radius and on some of the muscles attached to it; that is to say, on the supinator brevis, the pronator teres, and the extensor ossis metacarpi pollicis. Along the inner side is the common extensor of the fingers, and the extensors of the thumb come between the two. Both the radial extensors of the carpus have usually a bursa at their insertion.

The EXTENSOR COMMUNIS DIGITORUM is single at its origin, but is divided inferiorly into four tendons. It *arises* from the common tendon, from aponeurotic septa between it and the muscles around, and from the aponeurosis of the limb. Near the lower part of the fore-arm the muscle ends in three tendons, which pass through a compartment of the annular ligament with the indicator muscle. Escaping from the ligament, the most internal tendon divides into two, and all four are directed along the back of the hand to their insertion into the two last phalanges of the fingers.

On the back of the fingers the tendons have the following disposition:—Opposite the metacarpo-phalangeal articulation each tendon sends down lateral bands to join the capsule; and on the dorsum of the first phalanx it forms an expansion with the tendons of the lumbricales and interossei muscles. At the anterior part of the first phalanx this tendinous expansion is divided into three parts: the central one is fixed into the base of the second phalanx, whilst the lateral pieces unite at the front of the same phalanx, and are inserted into the last. On the fore and little fingers the expansion is joined by the special tendons of those digits.

This muscle is placed between the extensors of the wrist and little finger, and conceals the deep extensors. The tendon of the ring finger is united by an oblique band with

each collateral tendon, so as to prevent the raising of that finger if the other fingers are closed.

The EXTENSOR MINIMI DIGITI is the most slender muscle on the back of the fore-arm, and appears to be but a part of the common extensor. Its *origin* is in common with that of the extensor communis, but it passes through a distinct sheath of the annular ligament; and its tendon, which is split into two directly afterwards, ends by joining the common expansion on the first phalanx of the little finger.

Extensor of little finger. Common origin

and termination.

The EXTENSOR CARPI ULNARIS MUSCLE arises from the common tendon and from the aponeurosis of the fore-arm; it is also firmly fixed by the fascia to the posterior border of the ulna below the anconeus muscle (about the middle third). The tendon of the muscle becomes free from fleshy fibres near the annular ligament, and passes through a separate sheath in that structure to be *inserted* into the base of the metacarpal bone of the little finger. Beneath this extensor are some of the muscles of the deep layer with part of the ulna. On the outer side is the extensor of the little finger.

Extensor carpi ulnaris.

Origin.

Insertion. Is the most internal muscle.

The ANCONEUS is a small triangular muscle near the elbow joint, which *arises* from the outer condyle of the humerus by a tendon distinct from, and posterior to the common tendon of origin of the other muscles. From this origin the fibres diverge to their *insertion* into the outer side of the olecranon, and into the impression on the upper third of the posterior surface of the ulna. The upper fibres are nearly transverse, and are contiguous to the lowest of the triceps muscle; and beneath the anconeus are the supinator brevis muscle and the recurrent interosseous vessels.

Anconeus has

a distinct origin

and insertion;

is close to the triceps.

*Dissection.* — For the display of the deep muscles of the back of the fore-arm, and the posterior interosseous artery and nerve, some of the superficial muscles, viz. the extensor communis, extensor minimi digiti, and extensor carpi ulnaris must be detached from their origin, and turned aside: some small branches of the nerve and artery, which will be seen entering the muscles, may be divided. The cellular membrane is then to be removed from the muscles, and from the ramifications of the artery and nerve; and a slender part of the nerve, that sinks beneath one muscle (extensor of the

Dissection of deep layer of muscles

and interosseous

vessels  
and  
nerve.

second phalanx of the thumb), about the middle of the fore-arm, should be carefully dissected. The separation of the muscles should be made, but that between the small muscles of the thumb, especially between the two highest, is not always very distinct.

Five  
muscles  
in the  
deep  
layer,  
viz.

DEEP LAYER OF MUSCLES. — In this layer there are five small muscles, viz. one supinator of the fore-arm, and four special extensor muscles of the thumb and fore-finger. The highest muscle, that partly surrounds the upper end of the radius, is the supinator brevis. Below this are the three extensors of the thumb in the following order — one of the metacarpal bone, one of the first, and one of the second phalanx. On the ulna the indicator muscle is placed.

Extensor  
metacarpi  
pollicis  
has a  
wide  
attach-  
ment.

The EXTENSOR OSSIS METACARPI POLLICIS (abductor pollicis longus) is the largest and highest of the extensor muscles of the thumb, and is sometimes united with the supinator brevis, below which it lies. It *arises* from the posterior surfaces of the radius and ulna, about three inches from each, and from the intervening interosseous membrane. The tendon of the muscle is directed outwards over the radial extensors of the wrist, and through the outer compartment in the annular ligament, to be *inserted* into the base of the metacarpal bone of the thumb. The muscle is at first concealed by the common extensor of the fingers; but it becomes cutaneous between the last muscle and the extensors of the wrist, about two inches above the end of the radius. Opposite the carpus the radial artery winds backwards beneath its tendon. The ulnar origin is higher than the radial, and begins close below the attachment of the anconeus: between the contiguous borders of this muscle and the supinator brevis, the posterior interosseous artery appears.

Insertion.

The  
muscle is  
at first  
deep, but

after-  
wards  
super-  
ficial.

Extensor  
of  
first pha-  
lanx of  
thumb

has a  
small  
origin,  
and lies  
with pre-  
ceding.  
Insertion  
into the  
thumb.

The EXTENSOR PRIMI INTERNODII POLLICIS is the smallest muscle of the deep layer, and its tendon is closely connected with that of the preceding extensor. Its *origin* is about two inches in extent—one from the radius, and one from the interosseous membrane, — close below the attachment of the preceding muscle. Its fibres end in a tendon, which passes through the same space in the annular ligament as the extensor of the metacarpal bone, and is *inserted* into the metacarpal end of the first phalanx of the thumb. With



respect to surrounding parts, this muscle has the same connections as the previous one.

The **EXTENSOR SECUNDI INTERNODII POLLICIS** varies in the extent of its bony attachment. It may be said to arise from the middle third of the ulna, for about three inches, and from the interosseous membrane below, for one inch; but oftentimes it may be connected with the three middle fifths of the ulna. Its tendon of insertion, after passing through a sheath in the annular ligament, distinct from that of the other two extensor muscles, is directed along the dorsum of the thumb to be fixed to the base of the last phalanx. It is covered by the same muscles as the other extensors of the thumb, but it becomes superficial nearer the lower end of the radius. Below the annular ligament its tendon crosses the radial artery, and the tendons of the extensors of the wrist.

Extensor of second phalanx lies alone in the annular ligament.

Insertion.

Is lower than the preceding two.

The **EXTENSOR INDICIS** (indicator muscle) arises from the ulna, for three or four inches, usually below its middle, though the attachment may be carried upwards beyond the middle of the bone. Near the annular ligament the tendon becomes free from muscular fibres, and passing through the ligament with the common extensor of the fingers, is applied to the external tendon of that muscle, and becomes blended with it in the expansion on the first phalanx of the forefinger. Until this muscle has passed the ligament it is covered by the superficial layer, but afterwards it is sub-fascial.

Indicator muscle.

Origin.

It is applied to common extensor, and inserted with it.

*Dissection.*—To lay bare the supinator brevis, it will be necessary to detach the anconeus from the external condyle of the humerus, and to cut through the supinator longus and the radial extensors of the wrist. After those muscles have been divided, its fibres are to be followed forwards to their insertion into the radius; and that part of the origin of the flexor profundus digitorum, which lies on the outer side of the insertion of the brachialis anticus, is to be removed.

Dissection of supinator brevis.

The **SUPINATOR BREVIS** arises from the orbicular ligament of the radius and from the external lateral ligament of the elbow joint; from a depression below the small sigmoid cavity of the ulna; and from the external margin of the ulna for about two inches. From this origin the fibres pass outwards, and are *inserted* into the outer surface of the

Origin of short supinator;

and in-

section  
into the  
radius.

Over-  
lying

and con-  
tiguous  
parts.

upper third of the radius, reaching downwards to the insertion of the pronator teres, and forwards to the tubercle and the oblique line. This supinator is altogether concealed at the posterior and external aspects of the limb by the muscles of the superficial layer; and anteriorly the radial artery and nerve lie over it. The lower border is contiguous to the extensor ossis metacarpi pollicis, only the posterior interosseous artery intervening. Through the substance of the muscle the posterior interosseous nerve winds to the back of the limb. The upper third of the radius is surrounded by the fleshy fibres of the muscle, except at the tubercle and along a slip of bone, beneath it, for about an inch and a half.

Poste-  
rior in-  
teros-  
seous  
artery

is be-  
tween  
the two  
layers of  
muscles.

Its re-  
current  
branch.

Interos-  
seous  
nerve.

Position  
to mus-  
cles.

Termi-  
nation  
on back  
of the  
carpus.

Its mus-  
cular off-  
sets.

The *posterior interosseous artery* is an offset from the common interosseous trunk (p. 300.), and reaches the back of the fore-arm above the ligament between the bones. Passing between the contiguous borders of the supinator brevis and the extensor ossis metacarpi, the artery descends between the superficial and deep layer of muscles nearly to the wrist, where it ends by anastomosing with the carpal and anterior interosseous arteries. It furnishes many *muscular* offsets, and the following recurrent branch:—

The *recurrent* branch springs from the artery near its commencement, and ascends through some fibres of the supinator, but beneath the anconeus, to supply the elbow joint, and to anastomose with a long branch of the superior profunda artery in the last named muscle.

The *posterior interosseous nerve* takes its origin from the musculo-spiral trunk in front of the outer condyle of the humerus, and winds backwards through the fibres of the supinator brevis. Escaped from the supinator, the nerve is placed between the superficial and deep layers of the muscles as far as the middle of the fore-arm. Much reduced in size at that spot, it sinks beneath the extensor of the second phalanx of the thumb, and runs on the interosseous membrane to the back of the carpus. Finally, the nerve enlarges beneath the tendons of the extensor communis digitorum, and terminates in filaments to the ligaments and the articulations of the carpus.

*Branches.*—This nerve furnishes branches to all the muscles of the deep layer; and to those of the superficial

layer, with the exception of three, viz. the anconeus, the supinator longus, and the extensor carpi radialis longior.

**RADIAL ARTERY AT THE WRIST.**—At the wrist the radial artery winds below the end of the radius to the back of the carpus, and enters the palm of the hand at the first interosseous space, between the heads of origin of the first dorsal interosseous muscle. At first the vessel lies deeply on the external lateral ligament of the wrist joint, and is beneath the tendons of the extensors of the metacarpal bone and first phalanx of the thumb; but afterwards it is more superficial, and is crossed by the tendon of the extensor of the second phalanx of the thumb. Offsets of the external cutaneous nerve entwine around the artery. Its *branches* are numerous, but inconsiderable in size.

Radial artery on back of wrist.

Connections with parts around.

Branches are small.

a. The *dorsal carpal branch* passes transversely beneath the extensor tendons, and forms an arch with the corresponding offset of the ulnar artery. From this arch branches descend to the third and fourth interosseous spaces, and constitute the *dorsal interosseous arteries*.

To back of carpus.

b. The *metacarpal or first dorsal interosseous branch* reaches the space between the second and third metacarpal bones, and anastomoses, like the corresponding arteries of the other spaces, with a perforating branch of the deep palmar arch. Finally, it is continued to the cleft of the fingers, where it ends by joining the digital artery of the superficial palmar arch, and giving small dorsal branches to the index and middle fingers.

Metacarpal branch.

c. Two small *dorsal arteries of the thumb* arise opposite the metacarpal bone, along which they extend, one on each border, to be distributed on its posterior aspect.

Dorsal arteries of the thumb

d. The *dorsal branch of the index finger* is distributed on the radial edge of the metacarpal bone of that digit.

and forefinger.

The different *compartments* of the *annular ligament* may now be more completely seen, by dividing the sheaths of the ligament over the different tendons passing beneath. There are six different spaces, which are lubricated by synovial membranes. The most external one lodges the two first extensors of the thumb; the next is a large hollow for the two radial extensors of the wrist; and a very small space for the extensor of the second phalanx of the thumb follows on the ulnar side. Still to the inner side is the common sheath for the extensor of the fingers, and that of the forefinger; and there is a separate internal compartment for the

Sheaths of the annular ligament are six.

Position from without inwards.

Bones  
grooved  
by the  
tendons.

extensor of the little finger. Internal to all is the space for the extensor carpi ulnaris. The last muscle grooves the ulna; but all the others, with the exception of the extensor minimi digiti which is between the bones, lie in hollows in the radius in the order mentioned above.

To see  
supina-  
tor bre-  
vis,

*Dissection.*—If the supinator brevis be divided by a vertical incision, and raised from the radius, its attachment will be better seen.

interos-  
seous  
nerve,

The posterior interosseous nerve, and the offsets from its gangliform enlargement, may be more completely traced after the tendons of the extensor of the fingers and the indicator muscle have been cut at the wrist.

and in-  
terossei  
muscles.

The dorsal aspect of the posterior interossei muscles of the hand may be cleaned, so that their double origin, and their tendon of insertion into the side and dorsum of the phalanges may be observed. Appearing between the heads of origin of these muscles are the posterior perforating arteries.

## SECTION VII.

### LIGAMENTS OF THE ELBOW, WRIST, AND HAND.

Direc-  
tions.

*Directions.*—The ligaments of the remaining articulations of the limb may be examined at once if they are still moist, but should any of them have become dry, these must be softened with a wet cloth whilst the others are learnt.

Dissec-  
tion of  
the  
elbow  
joint.

*Dissection.*—To make the necessary dissection of the ligaments of the elbow joint, the brachialis anticus must be taken away from the front, and the triceps from the back of the joint; the muscles connected with the outer and inner condyles, as well as the supinator brevis and the flexor profundus, are to be removed. By means of a little cleaning, the four ligaments—anterior, posterior, and two lateral—will come into view.

The interosseous membrane, between the bones of the fore-arm, will be prepared by the removal of the muscles on both the anterior and posterior aspects.

Bones  
forming  
the  
elbow  
joint.

THE ELBOW JOINT.—In this articulation the lower end of the humerus is received into the hollow of the ulna, so as to produce a hinge-like arrangement; and the upper end of the radius assists to form part of the joint. Where the

The liga-



bones touch, the surfaces are covered with cartilage, and their articular ends are kept in place by the following ligaments: —

The *external lateral ligament* is a roundish fasciculus, which is attached by its upper part to the outer condyle of the humerus, and by its lower part to the orbicular ligament around the head of the radius. A few of the posterior fibres pass backwards to the upper portion of the external margin of the ulna. External lateral.

The *internal lateral ligament* is triangular in shape: it is pointed at its upper extremity, and is connected to the inner condyle of the humerus. The fibres diverge as they descend, and are inserted in this way:—The anterior which are the strongest, are fixed to the inner edge of the coronoid process; the posterior are attached to the inner side of the olecranon; whilst the middle fibres join a transverse ligamentous band over the notch between the olecranon and the coronoid process. The ulnar nerve is in contact with this ligament; and some vessels enter the joint by an aperture beneath the transverse band. Internal lateral is wide.  
  
Inferior attachments.  
  
A notch on inner side of the joint.

The *anterior ligament* is thin, and its fibres are separated by masses of fat lodged in intervals between them. By its upper margin the ligament is inserted into the front of the humerus, and by its lower margin into the anterior part of the coronoid process and the orbicular ligament. The brachialis anticus muscle covers it. Anterior ligament is thin.

The *posterior ligament* is thinner than the anterior, and is completely covered by the triceps muscle. Superiorly it is attached to the humerus above the fossa for the olecranon, and inferiorly it is inserted into the olecranon. Some few fibres are transverse between the margins of the fossa before mentioned. Posterior ligament is weakest.

*Dissection.*—Open the joint by an incision across the front, near the humerus, and disarticulate the bones, in order that the form of the articular surfaces may be seen. Dissection.

The *synovial membrane* lines the joint, and can be traced from one bone to another along the inner surface of the connecting ligaments. It projects between the head of the radius and the orbicular ligament, and serves for the articulation of the head of that bone with the small sigmoid cavity of the ulna. Synovial membrane.

Lower  
end of  
the hu-  
merus.  
One sur-  
face for  
radius,

another  
for the  
ulna ;

also for  
coronoid  
process,

and ole-  
cranon.

End of  
the ulna.

End of  
the  
radius.

Radius  
is joined  
to ulna.

At the  
upper  
end by

orbicu-  
lar liga-  
ment

around  
the head  
of the  
bone,

*Articular surfaces of the bones.*—The humerus presents inferiorly two distinct articular surfaces for the bones of the fore-arm. The one for the radius is on the outer side, and consists of a rounded eminence (capitellum) on the front of the bone, which is covered with cartilage only on the anterior aspect: between it and the surface that corresponds to the ulna is a slight hollow. The surface in contact with the ulna is limited internally and externally by a prominent ridge, and is hollowed out in the centre like a pulley (trochlea): the external ridge corresponds to the interval between the heads of the radius and ulna. On the front of the humerus, above the articular surface, is a depression that receives the coronoid process during flexure of the joint; and on the posterior aspect is a large fossa for the reception of the olecranon in extension of the fore-arm.

On the end of the ulna there is a large excavation named sigmoid cavity, which is narrow in the centre, but expanded in front and behind. A slightly raised line extends from front to back through the cavity, and is received into the hollow of the trochlea of the humerus, in the motions of the joint.

The end of the radius presents a circular depression, with a raised margin. It touches the humerus only in the bent state of the joint; in that state the depression of the radius is fitted on the eminence of the humerus, and the bone is thus supported during rotation of the limb.

**UNION OF THE RADIUS AND ULNA.**—The radius is connected with the ulna, both at the upper and lower ends, by means of distinct ligaments and a synovial membrane; and the shafts of the bones are further united by an interosseous ligament.

*Upper radio-ulnar articulation.*—In this joint the head of the radius is received into the small sigmoid cavity of the ulna, and is kept in place by the following ligamentous band:—

The *annular* or *orbicular ligament* is a strong fasciculus of fibres, about a quarter of an inch wide, which is placed over the prominence of the head of the radius, and is attached to the anterior and posterior edges of the small sigmoid cavity of the ulna. Its upper border is connected with the ligaments of the elbow joint; but the lower is free,

and is applied around the neck of the radius. The radius moves freely in the socket formed by the ligament and the cavity of the ulna.

The *synovial membrane* is a prolongation of that lining the elbow joint; it projects between the neck of the radius and the lower margin of the annular ligament. and synovial membrane.

*Shafts of the bones.*—The aponeurotic stratum connecting together the bones in nearly their whole length consists of the two following parts:— Union of the shafts.

The *interosseous membrane* is a thin fibrous layer, which is attached to the contiguous margins of the radius and ulna, and forms an incomplete septum between the muscles on the front and back of the fore-arm. Superiorly the membrane is wanting for a considerable space, and through the interval the posterior interosseous vessels pass backwards. Some small apertures exist in it for the passage of vessels; and the largest of these is about two inches from the lower margin, through which the anterior interosseous artery turns to the back of the wrist. The membrane gives attachment to the deep muscles. Most of its fibres are directed obliquely inwards towards the ulna, though a few on the posterior surface have an opposite direction. Radius is joined in the middle by interosseous membrane. This is deficient above.

The *round ligament* is a slender band above the interosseous membrane, whose fibres have a direction opposite to those of the membrane. By one end it is fixed to the front of the coronoid process, and by the other it is inserted into the radius below the tubercle. This ligament divides the space above the interosseous membrane into two parts. Oftentimes this band is not to be recognised. by round ligament.

The lower radio-ulnar articulation cannot be well seen till after the examination of the wrist joint. The lower end after.

*Dissection.*—To see the ligaments of the wrist joint, the tendons and the annular ligaments must be removed from both its front and back; and the cellular membrane and the small vessels must be cleaned away carefully from the surface of the ligaments. Dissection.

THE WRIST JOINT.—The lower end of the radius and the first row of the carpal bones enter into the wrist joint; and four ligaments maintain the osseous surfaces in contact, viz. anterior and posterior, and two lateral. The ulna is united by. Bones forming wrist

shut out from this articulation by means of a piece of fibro-cartilage.

external  
lateral,

The *external lateral ligament* is a short and strong band, that intervenes between the styloid process of the radius and the upper part of the scaphoid bone.

internal  
lateral,

The *internal lateral ligament* is smaller than the external, but is longer than it. It is attached by one end to the styloid process of the ulna, and by the other to the rough, upper part of the cuneiform bone. Some of the anterior fibres are continued to the pisiform bone.

anterior  
and

The *anterior ligament* takes origin from the end of the radius, and is inserted into the anterior surface of the first row of carpal bones, except the os pisiforme.

posterior  
ligament.

The *posterior ligament* is membranous, like the anterior, and its fibres are directed downwards and inwards. Superiorly it is attached to the lower end of the radius, and inferiorly it is fixed, after the manner of the anterior ligament, to the first row of carpal bones, on the posterior aspect.

Dissec-  
tion.

*Dissection.*—To see the form of the articulating surfaces, the joint may be opened by a transverse incision through the posterior ligament, near the bones of the carpus.

Surface  
of ra-  
dius.

*Articular surfaces.*—The end of the radius, and the fibro-cartilage uniting it with the ulna, form an arch for the reception of the carpal bones; and the surface of the radius is divided by a prominent line into an external triangular, and an internal square impression. The three bones of the first carpal row constitute a convex eminence, which is received into the hollow before mentioned, and the different surfaces of both touch in this way;—the scaphoid bone corresponds to the external mark of the radius, the semilunar bone to the square impression, and the cuneiform bone is in contact with the triangular fibro-cartilage.

Of first  
row of  
carpal  
bones.

Synovial  
sac.

The *synovial membrane* has the arrangement common to simple joints. This joint sometimes communicates with the lower radio-ulnar articulation, by means of an aperture in the fibro-cartilage separating the two.

Lower  
ends of  
radius  
and ulna  
joined by

**LOWER RADIO-ULNAR ARTICULATION.**—In this articulation the convexity of the end of the ulna is received into a concavity on the radius;—an arrangement just the opposite to that which exists between the upper ends of the bones. The chief bond of union between the bones is a strong fibro-



cartilage; but a kind of capsule, consisting of scattered capsule. fibres, surrounds loosely the end of the ulna.

The *triangular fibro-cartilage* is placed transversely beneath the end of the ulna, and is thickest at its margins and apex. By its base the cartilage is fixed to the ridge which separates the carpal from the ulnar articulating surface of the radius; and by its apex, to the depression at the root of the styloid process of the ulna. Its margins are united with the contiguous anterior and posterior ligaments of the wrist joint; and its surfaces enter into the construction of different joints, viz. those of the wrist and lower radio-ulnar articulation. Occasionally it is perforated by an aperture. triangular fibro-cartilage. Attachments and connections.

The *synovial membrane* (*membrana sacciformis*) is very loose, from which circumstance it has received its name, and ascends between the radius and the ulna: it is separated from that of the wrist-joint by the triangular fibro-cartilage. Synovial membrane.

*Dissection.*—The articulation of the carpal bones will be prepared by taking away all the tendons from the hand, and cleaning carefully the surface of the connecting ligamentous bands. To the pisiform bone there are distinct ligaments. Dissection of carpal,

At the same time, the ligamentous bands uniting the metacarpal with the carpal bones, and with one another, should be dissected. and metacarpal joints.

UNION OF THE CARPAL BONES.—The several bones of the carpus are united into two rows by dorsal, palmar and interosseous bands; and the two rows are connected one to another by separate ligaments. Bones are joined into two rows.

*Bones of the first row.*—The *os semilunare* is united to the contiguous bones, viz. the scaphoid and cuneiform, by a *dorsal* and a *palmar* transverse band, as well as by a strong *interosseous* ligament to each. The pisiform bone is articulated to the front of the cuneiform bone by a distinct *capsule* and a *synovial* membrane; it has further two special ligaments;—one of these is attached to the process of the unciform bone, and the other to the base of the fifth metacarpal bone. How first row is formed. Separate ligaments of pisiform bone.

The *bones of the second row* are connected together in the same way as those of the first row, viz. by a *dorsal* and a *palmar* band of fibres from one bone to another. Between Second row is like first.

the os magnum and the bone on each side, viz. the unciform and trapezoid, in an *interosseous* ligament.

The two rows are joined by *One row with another.*—The two rows of carpal bones are connected by an anterior and posterior, and two lateral ligaments.

anterior, The *anterior* ligament consists of irregular fibres, and intervenes between the two rows on the palmar aspect. The posterior, *posterior* ligament, which is stronger, and the greater number of whose fibres are transverse, has a corresponding attachment on the dorsal aspect of the bones. Of the *lateral* and lateral ligaments. *ligaments*, the external is the best marked, and extends between the os trapezium and the scaphoid bone; whilst the internal ligament passes between the cuneiform and unciform bones.

Dissection. *Dissection.*—After the division of the lateral and posterior ligaments, the one row of bones may be separated from the other, so as to allow the articular surfaces to be seen.

Surface of each row in contact. *Articular surfaces.*—The first row of carpal bones forms an arch, whose hollow is turned towards the other. In the second row, the os magnum and os unciforme present a condyloid projection, which is received into the arch before mentioned: whilst the two outer bones are much below the level of the others and form a slight hollow for the reception of the scaphoid bone.

One synovial membrane for all the carpal bones, *One synovial membrane* serves for the articulation of all the carpal bones, except that of the pisiform with the cuneiform bone. Lining the joint between the two rows of the carpus, the membrane sends upwards and downwards prolongations between the individual bones. The offsets upwards are two, and sometimes they join the synovial membrane of the wrist joint; but the offsets in the opposite direction are three, and may be continued to all or only some of the articulations between the four inner metacarpal with their carpal bones.

and four inner metacarpal. *UNION OF THE METACARPAL BONES.*—The metacarpal bones of the four fingers are connected at their bases by the following ligaments:—Superficial *dorsal* and *palmar* fasciculi of fibres pass transversely from one bone to that next it; and those in the palm are the strongest. Besides, there are short *interosseous* bands between the contiguous rough surfaces of the bones.

Meta-carpal bones are joined by their bases

At their anterior extremities the same metacarpal bones are bound together by the *transverse ligament*, which has been examined in the dissection of the hand (p. 314.). and by their heads.

UNION BETWEEN THE METACARPAL AND CARPAL BONES. Joint between carpal and metacarpal bones ;  
 —The metacarpal bones of the fingers are articulated with the carpal bones after one plan, and have usually the common synovial membrane of the carpal bones ; but the joint formed between the fourth and fifth with the unciform bone, is sometimes provided with a separate synovial sac. The bone of the thumb has a separate capsule, and there is an additional synovial membrane.

*a.* The *metacarpal bone of the thumb* articulates with the os trapezium, and the ends of the bones are encased in a separate articular ligament. The joint is supplied with a *synovial* membrane, which is simple in its arrangement. that of the thumb ;

*b.* The *metacarpal bones of the fingers* receive longitudinal bands from the carpal bones on both aspects, thus :— those of other fingers

The *dorsal ligaments* are two to each of the four, except that of the little finger. The bands to the metacarpal bone of the fore-finger come from the os trapezium and os trapezoides ; those to the third bone are from the os magnum and os trapezoides ; those to the bone of the ring finger from the os magnum and os unciforme ; and to the fifth metacarpal bone there is but one band from the unciform bone. The *palmar ligaments* are weaker and less constant than the dorsal. through dorsal and palmar bands. There is one to each metacarpal bone, except that of the little finger : they may be oblique in direction and a band may be divided between two bones, as in the case of the ligament that is attached to the os trapezium and the second and third metacarpals. Sometimes one or more may be wanting.

On the ulnar side of the metacarpal bone of the middle finger is a longitudinal or *lateral band*, which is attached above to the os magnum and os unciforme, and below to the rough ulnar side of the base of the above mentioned metacarpal bone. Sometimes this band isolates the articulation of the two last metacarpals with the unciform bone from the remaining carpo-metacarpal joints : but more frequently it is divided into two parts, and does not separate those joints. Lateral band.

This band may be seen by opening the articulation be- How seen.

tween the unciform and the last two metacarpal bones; and then cutting through, with care, the transverse ligaments joining the third and fourth bones, so as to allow the separation of the fourth from the third metacarpal.

Dissec-  
tion.

*Dissection.*—The articulating surfaces of the bones in the carpo-metacarpal articulation will be seen by cutting through the rest of the ligaments on the posterior aspect of the hand.

Surface  
of the  
ends of  
the  
bones.

*Articular surfaces.*—The metacarpal bone of the forefinger presents a hollowed articular surface, which receives the prominence of the os trapezoides, and articulates laterally with the os trapezium and os magnum. That of the middle finger articulates with the os magnum. But the metacarpal bones of the ring and little finger are opposed to the unciform bone, and do not reach so far back as the other two.

Inter-  
osseous  
liga-  
ments of  
meta-  
carpal  
bones,  
carpal.

*Interosseous ligaments.*—The interosseous ligaments between the bases of the metacarpal bones may be demonstrated by detaching one bone from another. On forcibly separating the carpal bones, their strong interosseous ligaments will also appear, viz. one on each side of the os semilunare in the first row, and on each side of the os magnum in the second row.

Side  
union.

*Lateral union.*—Where the metacarpal bones touch they are covered by articular cartilage, and the surfaces are furnished with prolongations of the same synovial membrane, that serves for their articulation with the carpus.

Dissec-  
tion of  
finger  
joints.

*Dissection.*—For the examination of the joint between the head of the metacarpal bone and the first phalanx of the finger, it will be requisite that the tendons and the tendinous expansion around it should be cleared away. A lateral ligament on each side, and an inferior thick band are to be defined. Another joint may be opened to see the articular surfaces.

The same dissection may be made for the articulations between the phalanges of the finger.

Meta-  
carpal  
bones  
and  
pha-  
langes,

UNION BETWEEN THE METACARPAL BONES AND THE FIRST PHALANGES. — In these joints the convex head of the metacarpal bone is received into the glenoid fossa of the phalanx, and the two are retained in contact by the extensor and flexor tendons, and by the following ligaments:—

Lateral  
liga-  
ments.

The *lateral ligaments* are the same on both sides of the joint. Each is triangular in form; it is attached by its



upper part to the tubercle on the side of the head of the metacarpal bone, and ends below by being inserted into the side of the phalanx, and into the inferior ligament. The *inferior ligament* is a longitudinal band, which is fixed firmly to the phalanx, but loosely to the metacarpal bone. It is fibro-cartilaginous in substance, and is grooved for the flexor tendon: to its sides the lateral ligaments are attached. Covering the upper part of the joint is the extensor tendon, which takes the place of a superior ligament, and sends down an expansion on each side. The *synovial* membrane is a simple sac, which lines the joint.

Inferior  
liga-  
ment.

Synovial  
mem-  
brane.

In the articulation of the thumb two sesamoid bones are connected with the inferior ligament, and receive most of the fibres of the lateral ligaments.

Joint of  
thumb.

UNION OF THE PHALANGES. — The ligaments of the first joint are the same as those in the metacarpo-phalangeal articulation, viz. two lateral and an inferior.

Joints of  
the pha-  
langes  
have

The *lateral ligaments* are triangular in form; each is connected by its apex to the side of the phalanx near the anterior part, and by its base, to the inferior ligament. The *inferior ligament* has the same mode of attachment between the extremities of the bones as in the metacarpo-phalangeal joint, but it is not so strong as in that articulation. There is a simple *synovial membrane* present in the joint.

lateral  
and

inferior  
liga-  
ment.

The articulation of the second with the last phalanx is like the preceding joint, both in the number and disposition of its ligaments, and in the surfaces of the bones; but all the articular parts are much less strongly marked.

*Articular Surfaces.* — The anterior end of each phalanx is marked by a pulley-like surface. The posterior end of the phalanx presents a transversely hollowed fossa, and is provided with a crest, which fits into the central depression of the opposite articular surface in the movements of the joint.

Surface  
of the  
bones.

TABLE OF THE CHIEF ARTERIES OF THE UPPER LIMB.

The 'sub-clavian is continued in the arm by	1. Axillary artery	{ Superior thoracic					
		{ acromial thoracic - -		-	{ Muscular		
		{ long thoracic			{ inferior acromial		
		{ alar thoracic			{ humeral thoracic.		
		{ subscapular - -		-	{ Dorsal artery -	-	{ Infra-scapular.
	2. brachial artery	{ anterior circumflex			{ muscular.		
		{ posterior circumflex.					
		{ To coraco-brachialis					
		{ superior profunda - -		-	{ Muscular to triceps		
		{ nutritious			{ and anconeus		
	3. radial artery	{ inferior profunda - -		-	{ anastomotic.		
		{ anastomotic			{ Muscular to triceps		
		{ muscular.			{ anastomotic.		
		{ Recurrent					
		{ muscular					
	4. ulnar artery	{ superficial volar					
		{ posterior carpal					
		{ anterior carpal					
		{ metacarpal					
		{ dorsal of the thumb					
		{ of the index finger					
		{ princeps pollicis					
		{ radialis indicis					
		{ deep arch - -		-	{ Recurrent		
		{ perforating			{ interosseous		
		{ communicating.			{ communicating.		
		{ Anterior recurrent					
		{ posterior recurrent					
		{ interosseous - -		-	{ Anterior - -	-	{ Nutritious
		{ muscular			{ posterior - -	-	{ muscular.
		{ muscular					{ Recurrent
		{ dorsal of the hand, or meta-		-	{ Dorsal carpal		
		{ carpal - -		-	{ metacarpal or interosseous.		
		{ anterior carpal					
		{ superficial arch -			{ Communicating		
		{ four digital branches			{ cutaneous		
		{ muscular.			{ muscular.		

TABLE OF THE SPINAL NERVES OF THE UPPER LIMB.

BRACHIAL PLEXUS gives off below the clavicle	Anterior thoracic	-	-	{ Superficial deep.	
	subscapular	-	-	{ Superior inferior long.	
	circumflex	-	-	{ Articular cutaneous to teres minor to deltoid.	
	nerve of Wrisberg				
	internal cutaneous	-	-	{ Small cutaneous anterior of fore-arm posterior of fore-arm.	
	musculo-cutaneous	-	-	{ To coraco-brachialis biceps and brachialis anticus cutaneous external of fore- arm articular to carpus.	
	median	-	-	{ To pronator teres to muscles of fore-arm, ex- cept flexor ulnaris and part of profundus anterior interosseous cutaneous palmar to muscles of thumb in part five digital branches.	
	ulnar	-	-	{ Articular to elbow to flexor carpi ulnaris to flexor profundus in part cutaneous branch of fore- arm and palm dorsal cutaneous of the hand superficial palmar division deep palmar nerve.	{ Communicating two digital branches.
	musculo-spiral	-	-	{ Internal cutaneous to triceps and anconeus external cutaneous to supinator and extensor radialis longus posterior interosseous radial	{ Muscular articular. Cutaneous of back of thumb, and of first two fingers and half the next.

## CHAPTER IV.

## DISSECTION OF THE THORAX.

## SECTION I.

## CAVITY OF THE THORAX.

Definition.

THE cavity of the thorax is the space included by the spinal column, the ribs, and the sternum, and by certain muscles that close the intervals between portions of the bony framework. In it the organs of respiration, and the heart with its great vessels are lodged; and through it the gullet, and some nerves and vessels are transmitted.

Contents.

Dissection to open thorax.

*Dissection.*—When the parts that cover in front the bony parietes of the thorax have been examined and taken away, the cavity is to be opened by removing the sternum and a part of the anterior boundary. To make a sufficient opening into the thorax, the sternum is to be sawn through opposite the interval between the first two ribs, and again between the insertion of the cartilages of the fifth and sixth ribs. After detaching the lining membrane (pleura) from the inner surface of the chest, the student is to cut through all the true ribs, except the first and last,\* as far back as he can conveniently reach. The loose sternum and the ribs can be removed, by dividing the intercostal muscles in the first and sixth spaces. The internal mammary artery may now be cut across, and the bag of the pleura opened: when this has been done, the cavity with its contents will be ready for examination.

Sternum to be kept.

The sternum and the cartilages of the ribs will be required hereafter for the dissection of the ligaments.

Form in general.

*Form.*—The cavity is of the same general form as the thorax, that is to say, irregularly-conical, with the apex

\* The student must be mindful to leave those ribs uncut. The division of them will not be advantageous to his own part, and will interfere with the dissection of the neck and abdomen.



above and the base downwards; and it appears, from the collapsed state of the lungs, to be only partly filled by the contained viscera, but during life the whole of the now vacant space is occupied by the expanded lungs. On a horizontal section its shape would appear somewhat cordiform; for the cavity is flattened on the sides, is diminished behind by the prominent spinal column, and is projected backwards on each side of the spine. On a cross section.

*Boundaries.*—The enclosing parts consist of the bones of the trunk, with certain accessory muscles, both laterally and above and below, as in the following enumeration. Parts bounding it

On the sides the ribs with their intercostal muscles form the wall; whilst in front is the sternum, and behind is the spine, together with the additional muscles that would, in each instance, be contiguous to the middle line. on sides, in front, behind.

The base is constructed at the circumference by the last dorsal vertebra behind, by the end of the sternum before, and by the ribs on the side; and within the bony scaffolding the fleshy diaphragm fills the space. The base is wider transversely than from front to back, and is on the whole convex towards the chest, though a closer inspection will show an undulating surface, and a different level at different points. Thus in the centre it is lower than at the sides, and is on a level with the xiphoid cartilage. On the right side it rises to a level with the upper border of the fifth rib; and on the left, only to the upper border of the sixth rib.\* The base, its level, formed by diaphragm. From these lateral projections, the diaphragm slopes suddenly towards its attachment to the ribs, but more behind than before, so as to leave a narrow interval between it and the wall of the chest. The level of this attached part will correspond to an oblique line over the side of the chest from the xiphoid cartilage to the eleventh rib; but it differs slightly on the two sides, being rather lower on the left. its surface

The apex is continued higher than the osseous part of the wall, and reaches into the root of the neck. And the highest point is not in the centre of the space, for there the windpipe, blood vessels, &c. lie; but is prolonged on each Apex reaches into neck,

\* This is the height in the dead body. The level to which it may reach in great respiratory efforts during life will be stated with the account of the Diaphragm.

side for an inch or an inch and a half above the first rib, so that the apex may be said to be bifid. Each point projects between the scaleni muscles, so as to touch the subclavian blood-vessels, and is bounded by those bodies. In the interval between the apices are the several parts that pass between the neck and the thorax.

*Capacity.*—The hollow of the thoracic cavity does not correspond to the visible size of the thorax, for about the lower half of the space included by the ribs is occupied by the abdominal viscera; and, above, it reaches beyond the ribs into the neck.

In consequence of the arched condition of the diaphragm the depth of the space must vary greatly at different points. At the centre, where the depth is least, it measures about seven inches, but at the back as much again; and the other vertical measurements can be estimated by means of the data given with respect to the correspondence of the base to parts of the wall of the thorax.

*Alterations in capacity.*—The size of the thoracic cavity is constantly varying during life with the condition of the ribs and the diaphragm in breathing.

It is increased in the horizontal measurements in inspiration, when the ribs are raised and separated from one another; and is diminished in expiration as the ribs approach one another, and the sternum sinks.

An alteration in depth is due to the condition of the diaphragm in respiration; for the muscle descends when air is taken into the lungs, thus increasing the cavity, and ascends when the air is expelled from those organs, so as to restore the previous size of the space, or in violent efforts to diminish it. But the movement of the diaphragm is not equal throughout, and some parts of the cavity will be increased proportionally more than others. For instance the central, tendinous piece is joined to the heart case and moves but slightly; but the lateral, bulging, fleshy halves descend freely, and add greatly to the size of the lateral part of the chest by their separation from the thoracic parietes.

It is evident that the thoracic cavity may be diminished by the base being pushed upwards by enlargement, either temporary or permanent, of the viscera in the upper part of

the abdomen; or by the existence of fluid in the latter cavity.

## THE PLEURÆ.

The pleuræ are two serous membranes, or closed sacs, which are reflected around the lungs in the cavity of the thorax. One occupies the right, and the other the left half of the cavity; each is restricted to its own side, but it approaches its fellow along the middle line of the body, forming a thoracic partition, though the two do not communicate.

Each pleura is a sac of a conical form, whose apex projects into the neck above the first rib, and whose base is in contact with the diaphragm. Its outer surface is rough, and is connected to the lung and the wall of the chest by cellular membrane, but its inner surface is smooth and secerning. Surrounding the lung, and lining the interior of one half of the chest, the serous membrane consists of a parietal part or the pleura costalis, and of a visceral part, the pleura pulmonalis. The bags of the pleuræ approach one another in the middle line, as before said, and form a partition called mediastinum between the two sides of the cavity of the chest.

There are some differences in the shape and the extent of the two pleural bags. On the right side the bag is wider and shorter than on the left; and the latter is narrowed by the projection of the heart against it.

The continuity of the bag of the pleura over the lung, and along the wall of the chest, may be traced circularly from a given point to the same, in the following manner:—

Supposing the membrane to be followed outwards from the sternum, it may be traced on the walls of the chest as far as the spinal column; here it is directed forwards to the root of the lung, and is reflected over the lung, covering its surface, and connecting together its different lobules. From the front of the root of the lung, the pleura may be seen to course over the side of the pericardium to the sternum. If the serous sac be traced in a circle, above the root of the lung, it will be found to be in contact throughout with the thoracic parietes. Below the root the pleura gives rise to a thin fold,

Sac of the pleura.

Form.

Outer surface.

Inner surface. Disposition in thorax.

Difference in sac of right and left side.

The sac is continuous over lung.

The continuity is here traced.

the ligamentum latum pulmonis, which intervenes between the lung and the side of the pericardium.

Along middle of chest the sacs form a partition; their arrangement.

*The mediastinum.*—The thoracic partition, or the mediastinum, is formed by the approximation of the pleural bags along the middle line, and is constructed of two layers of membrane, one being derived from each sac. But the two strata do not approximate equally closely throughout; for about midway between the sternum and the spine they are widely separated from one another by the heart. In front of the heart and behind it, however, portions of the mediastinum may still be distinctly seen with the contiguous strata near one another, to which the terms “anterior and posterior mediastina” are sometimes applied; but it should not be forgotten that these are only parts of one great mediastinum or septum reaching from the sternum to the spine.

Part of septum in front of the heart encloses a space of hour-glass shape.

The *part in front of the heart* (anterior mediastinum) extends from the pericardium to the back of the sternum, and is formed by the pleural bag on each side. Behind the second piece of the sternum the bags touch one another, but above and below that spot they are separated by an interval. This interpleural space in the anterior part of the mediastinum is narrowed at the centre, and is inclined below to the left of the middle line. In the upper part of the space are the remains of the thymus gland, and the origin of some of the hyoid and laryngeal muscles; and in the lower part is some cellular tissue, together with the triangularis sterni muscle of the left side.

Part behind heart encloses a larger space.

The *part behind the heart* (posterior mediastinum) intervenes between the back of the pericardium with the roots of the lungs, and the spinal column. Its lateral boundaries are the pleural sacs; and here these are separated by a larger interpleural space than in the part of the mediastinum in front of the heart. If the pleura be divided behind the lung on the right side, the extent of the space will appear. In this space are contained the different bodies that lie on the front of the spine, and pass through or out of the thoracic cavity, viz. the aorta, the vena azygos and the thoracic duct, the œsophagus with its nerves, the trachea, the splanchnic nerves at the lower part, and some lymphatic glands.

The contents of the space.

Clean the root of the

*Dissection.*—The pleura and the fat are now to be cleaned from the side of the pericardium; and the root of the lung



is to be dissected out, by taking away the pleura and the lung. cellular tissue from its front and back, without injuring its several vessels. In this dissection the phrenic artery and nerve will be found, near the front of the root, together with a small plexus of nerves (anterior pulmonary); the last is best seen on the left side. Behind the root of the lung is the large vagus nerve. For the present, the arch of the aorta and the small nerves on it may be left untouched. Trace the nerves.

# CONNECTIONS OF THE LUNG.

The lungs are two in number, and are contained in the cavity of the thorax, one on each side of the spinal column. In these organs the blood is changed in respiration. Number and use.

The lung is of a somewhat conical form, corresponding to the shape of the half of the chest in which it is lodged, and is unattached on all sides, except at the inner part, where the vessels enter and form its root. It is covered, as before said, by the bag of the pleura, except at the root. From the irregularity of its shape, it presents for examination a base and apex, two borders, and two surfaces; it is also divided into lobes by fissures, and has a root composed of the vessels and nerves entering its inner surface. Form.

The base of the lung is hollowed, and fits on the convexity of the diaphragm; and at its circumference is a thinned part, that projects into the narrow space between the muscle and the thoracic wall. Following the shape of that muscle, it is sloped obliquely from before backwards, and in consequence reaches much lower at the posterior than at the anterior edge. Its position with respect to the wall of the thorax may be ascertained externally by taking the levels of the diaphragm as guides (p. 337.); and it must be remembered that the lung will be half a rib's breadth lower in front on the left, than on the right side. The apex is rounded, and projects an inch to an inch and a half above the first rib, where it lies beneath the clavicle, the anterior scalenus muscle, and the subclavian artery. Base touches diaphragm. Shape and level. Apex is in the neck.

The anterior edge or border is thin, and overlays in part the pericardium. On the right side it lies along the middle of the sternum as low as the sixth costal cartilage. On the left side it is in contact with its fellow, only pleura being Anterior edge is thin. Position on right and left side.

between, as low as the fourth costal cartilage; but below that spot it presents a V shaped notch, whose apex is opposite the outer part of the cartilage of the fifth rib, and whose base is turned to the middle line. Two fissures are seen in this border of the right lung, but only one in that of the left lung. The posterior border is as long again as the anterior, and projects inferiorly between the lower ribs and the diaphragm; it is thick and vertical, and is received into the hollow by the side of the spinal column.

Posterior edge is thick.

On the outer aspect the lung is convex, and is in contact with the wall of the thorax. A large cleft divides this surface into two pieces (lobes of the lung), and on the right side there is a second smaller fissure. The inner surface is flat when compared with the outer, and is marked by the following inequalities:—Altogether in front, is the hollow corresponding to the heart and its large vessels, which is greatest on the left lung; behind this, but nearer the posterior than the anterior border, is a fissure about three inches long (hilum pulmonis), which receives the vessels forming the root of the lung.

External surface.

Internal surface.

gives attachment to the root.

Division into lobes.

Each lung is divided incompletely into two parts or lobes by an oblique fissure, that begins near the apex, and ends in the anterior border near the base. From the form of the lung and the direction of the fissure, the lower lobe is necessarily the largest. In the right lung a second horizontal fissure is directed forwards, from the middle of the oblique one, to the anterior border, and cuts off a small triangular piece from the upper lobe: this is the third lobe of that lung. Occasionally there may be a trace of the third lobe in the left lung.

Left has two,

and the right three lobes.

Besides the difference in the number of the lobes, the right lung is larger and heavier, and is wider and more hollowed out at the base than the left; it is also shorter by an inch. The increased length and the narrowness of the left lung are due to the absence below of a large projecting body like the liver, and to the direction of the heart to the left more than to the right side.

Difference in form and size of the lungs.

*Root of the lung.*—The vessels of the lung entering the fissure on the inner surface are bound together by the pleura and some cellular membrane; they form a foot-stalk or the root, which fixes the lung to the heart and the windpipe.

The root is situate at the inner surface, about midway between the base and apex, and about a third of the breadth of that surface from the posterior border of the lung. In front of the root, on both sides, are the phrenic nerve and the anterior pulmonic plexus, the former being at some little distance from it; and anterior to the right root is the descending cava. Behind, on both sides, is the posterior pulmonic plexus; and on the left side there is, in addition, the descending aorta. Above, on the right side, is the vena azygos, and on the left side the arch of the aorta. Below each root is the fold of pleura called *ligamentum latum pulmonis*.

Situation.

Connections.

In the root of the lung are found the vessels connected with the function of respiration, viz. a division of the air tube (bronchus), a branch of the pulmonary artery, and two pulmonary veins; together with small nutritive bronchial arteries and veins, and some nerves and lymphatics. These different bodies have the following position to one another:—

Constituents of the root;

On both sides, the bronchus is most posterior, the pulmonary veins most anterior, and the pulmonary artery between the other two. In the direction from above downwards, the position on the right side is, bronchus, pulmonary artery, and pulmonary veins; but on the left side there is a slight difference, owing to the bronchus and artery having changed places; consequently the relative position will there be, artery, bronchus, and veins. This difference in the two sides may be accounted for by the fact of the left division of the air tube being at a lower level than the right one.

their relative position.

#### THE PERICARDIUM.

The bag that contains the heart is named the pericardium. It is situate in the middle of the thorax, in the interval between the pleuræ of opposite sides. Before proceeding with the anatomy of this sac, the following dissection should be undertaken:—

Situation.

*Dissection.*—Supposing the surface of the pericardium to be already cleaned, the student should next dissect out the large arteries and veins connected with the heart. He should afterwards seek carefully the following nerves, that

Clean vessels of heart and seek small nerves crossing

arch of  
aorta.

cross the arch of the aorta:—the nerve most to the left, and the largest, is the vagus; that to the right of the vagus, and the next largest in size, is the phrenic nerve. Between the preceding, and close to the coats of the artery, are the two following small nerves, the left superficial cardiac nerve of the sympathetic, and the cardiac branch of the left vagus; of the two, the last is the smallest, and to the right of the other.

Dissect  
superfi-  
cial  
plexus  
in arch  
of aorta.

The two cardiac nerves of the vagus and sympathetic are to be followed onwards to a small plexus (superficial cardiac) in the concavity of the aorta. An offset of the plexus is to be traced downwards between the pulmonary artery and the aorta, towards the anterior coronary artery of the heart; and another prolongation is to be found coming forwards by the side of the arterial duct, from the deep cardiac plexus, to join the superficial one. When the pericardium is opened, the nerves will be followed on the heart, but their dissection is difficult, and will require some care. Oftentimes these small nerves are destroyed in injecting the body.

Conne-  
ctions of  
the peri-  
cardium.

The *pericardium* is larger than the viscus it contains. Occupying the interpleural space, it is situate behind the sternum, and projects below on each side of that bone, but much more towards the left than the right side. Somewhat conical in form, the wider part of the bag is turned towards the diaphragm, and the narrower part upwards towards the large vessels of the heart. Laterally, the pericardium is covered by the pleura, and the phrenic nerve and vessels lie in contact with it. Its anterior and posterior surfaces correspond to the objects contained in the fore and hinder part of the interpleural space; and on the anterior aspect the bag is partly covered by the margins of the lungs, especially the left, in the manner stated. This envelope of the heart consists of a fibrous structure, which is lined internally by a serous membrane.

Fibro-  
serous  
case.

Fibrous  
part  
gives  
sheaths  
to ves-  
sels.

Joins  
dia-  
phragm.

The *fibrous* part surrounds the heart entirely, and is pierced by the different vessels entering that organ. It gives prolongations around the vessels that pass through it, and the strongest of these sheaths is that on the aorta. Inferiorly, it is united by fibres to the central tendon of the diaphragm; but on the left side it extends beyond the limit



of that tendon, and reaches the fleshy fibres. This membrane is thickest at the upper part, and is formed of fibres that cross in different directions, many being longitudinal. When the pericardium has been cut open, the serous lining will be discernible.

Its structure.

The *serous sac* lines the interior of the fibrous pericardium, and is reflected over the surface of the heart. Like other serous membranes, the arachnoid for example, it has a parietal and a visceral part. After lining the interior of the fibrous case, to which it gives the shining appearance, the membrane is conducted to the surface of the heart by the different vessels. As it is reflected on the aorta and the pulmonary artery, it contains those vessels in one tube, not passing between their contiguous surfaces; and at the posterior part of the pericardium it forms a pouch between the pulmonary veins of opposite sides. The cavity of the serous sac is lubricated by a little fluid.

Serous layer lines fibrous,

and covers surface of heart.

Peculiarities in its reflections.

The *vessels* of the pericardium are derived from the internal mammary, the bronchial, the œsophageal, and the phrenic arteries.

Vessels.

#### THE HEART AND ITS LARGE VESSELS.

The heart is a hollow muscular body, and is divided into four compartments by septa. It is the centre of the vascular system, and the agent in the propulsion of the blood through the body. Into it all veins enter, and from it the arteries issue.

This hollow body is centre of circulation.

*Form.*—When the heart is distended, its form is rather conical; and it lies in the chest with the wider part, or the base directed upwards and to the right, and the rounded apex forwards and to the left side of the cavity. It is rather flattened from before backwards, and rounded on the left side, so that the surfaces and borders have differences which serve to distinguish one from another:—thus the anterior surface is slightly convex, whilst the posterior is nearly flat; the left border is thick and round, but the right is thin, sharp, and less firm.

Form.

Surfaces and borders.

*Size.*—The size varies greatly, and in general the heart of the woman is smaller than that of the man. The measurements may be said to be, commonly, four inches and

Size.

three quarters in length, three inches and a half in width, and two inches and a half in thickness.

Situation  
in the  
chest

*Position and direction.*—The heart lies beneath the lower two thirds of the sternum, and projects on each side of it, but more on the left than the right side. Its axis is not parallel to that of the body, but is inclined obliquely across it; and its left margin is undermost, whilst the right is foremost.

placed  
almost  
horizon-  
tally.

The heart has not a vertical direction in the chest, with the base upwards and the apex down, but almost a horizontal one, so that the base is directed backwards to the right, and the apex forwards to the left side.

Limits

*Limits.*—The limits of the whole heart are the following:—

of base

The base is opposite the spinal column, and corresponds to the interval between the fifth and the eighth dorsal vertebræ. The apex strikes the wall of the thorax during life just below the fifth rib, near its junction with the cartilage, and at a spot on the surface, “two inches below the nipple and one on the sternal side” (Williams).

of upper  
margin,

The upper limit would be a line across the sternum on a level with the upper border of the third costal cartilage. And the lower limit, a line across the sternum, at the junction of the xiphoid cartilage, from the articulations of the sixth and seventh cartilages of the right side to the spot where the apex touches.

lower  
border;

Its lateral limits are the following. On the right it projects from one to one inch and a half beyond the middle line of the sternum, and its increase in this direction is constantly varying with the degree of distension of the right half of the heart. On the left side the heart projects three inches to three inches and a half from the centre of the sternum.

only  
some  
parts  
touch  
the wall.

*Position to wall.*—In consequence of the direction of the heart in the thorax, only some parts can be near, or in contact with the parietes in front: thus the base must be directed away from the sternum and the costal cartilages; and the left border will be undermost and deep in the cavity, whilst the right half will be forwards and in contact largely with the anterior wall.\*

\* If the dissector wishes for farther information respecting the cor-

*Component parts.* — The heart is a double organ, and is made up of two similar halves, right and left. In each half are two hollow portions, an auricle and a ventricle; these communicate, and are provided with vessels for the entrance and exit of the blood. The right half receives black blood by the systemic veins, and sends the same to the lungs by means of the pulmonary artery; but the left half is supplied with red blood from the lungs by the pulmonary veins, and distributes its contents over the body through the aorta.

The heart is double,

each half having an auricle and ventricle.

On the surface of the heart are certain grooves, indicative of this division. Thus passing circularly round the heart, nearer the base than the apex, is a groove which cuts off, as it were, the thin auricular, from the fleshy ventricular part. This auricular portion is placed at the base of the organ, and is subdivided into two halves (right and left) by a median partition. In like manner the ventricular portion is parted into right and left ventricles by a septum: the situation of the median partition between the ventricles is recognised by a longitudinal sulcus on the surface. But it may be seen that this sulcus does not occupy the mid space either on the anterior or the posterior aspect, but is nearer the left border of the heart, in front, and the right border behind; so that most of the anterior surface is formed by the right, and the greater part of the posterior surface by the left ventricle.

Grooves marking position of

auricles

and ventricles,

and partition between these:

right most in front.

The *auricles* are two (right and left), as before said, and are placed so deeply at the base of the heart, behind the aorta and the pulmonary artery, that only the tip of the right one comes forwards to the sternum. They receive their appellation from the resemblance that the tips or appendices, that project forwards on the sides of the arteries, bear to the dog's ears. The auricles are much thinner than the ventricles, and are recipients of blood from large veins. Of the two, the right is rather the larger and the more anterior; it is joined by the upper and the lower cava, and by the

Number and situation of the auricles.

Veins join their cavities. Right.

responsiveness of the different portions of the heart to points of the wall of the thorax, he may refer to the Papers by Dr. Sibson, in vol. xii. of the *Trans. of the Provincial Med. and Surg. Association.*

Left. veins of the substance of the heart. The left auricle receives the two pulmonary veins from each side.

The ven-  
tricles  
commu-  
nicate  
with ar-  
teries.  
Number. The  
right.

The *ventricles* constitute the fleshy part of the heart, and are thicker than the auricles, below which they lie. Two in number, like the auricles, each has an opening into the auricle of its own side, by which it receives blood, and another opening into an artery, by which the blood is transmitted from the cavity. Their unequal extent on the aspects of the heart has been before alluded to: thus the right ventricle forms the right thin border, and the greater part of the anterior surface, and is prolonged upwards on the left side

into the pulmonary artery. The left ventricle enters alone into the apex, the left border, and most of the posterior surface of the heart: with its cavity the aorta is connected.

Dissect  
coro-  
nary ves-  
sels and  
nerves,

*Dissection.*—Before opening the heart, the vessels for the nutrition of its substance (coronary arteries) are to be dissected on the surface, together with the small nerves and veins that accompany them. The small vessels appear on the sides of the pulmonary artery, and occupy the grooves on the surface of the heart, where they are surrounded by fat; one branches over the right, and the other over the left side. With the anterior artery is a plexus of nerves, which is to be followed upwards to the superficial cardiac plexus; and with the remaining artery is another plexus.

and co-  
ronary  
sinus.

At the back of the heart, in the groove between the auricles and ventricles, the student will find the large coronary vein, and the dilated coronary sinus in which it ends: the last should be defined and followed to its ending in the right auricle.

Two  
arteries  
of the  
heart,  
viz.

The *coronary arteries* are two small vessels that are so named from their course around the heart; they are the first branches of the aorta, and arise close above the semi-lunar valves. One is distributed on the right, and the other on the left side of the heart.

right  
coro-  
nary,

a. The *right coronary* branch appears on the right side of the pulmonary artery, and is directed onwards in the depression between the right auricle and ventricle, to the posterior aspect of the heart, where it anastomoses with a similar circular offset from the left coronary artery. In this course branches are distributed upwards and downwards to the right half of the heart. Two of these are of larger size than



the rest: one runs on the anterior aspect of the right ventricle towards the free margin; the other descends on the back of the heart, along the septum between the ventricles, and anastomoses towards the apex with the left coronary artery.

*b.* The *left coronary* branch is inclined behind the pulmonary artery to the left side of that vessel, then in the groove between the left auricle and ventricle to the back of the heart, where it anastomoses with the right coronary branch. Like the preceding artery, it furnishes offsets to the substance of the auricle and ventricle. The largest of these descends in the anterior sulcus, over the partition of the ventricles, towards the apex of the heart, and communicates with the descending branch of the right coronary artery at the back of the heart.

The *veins* of the substance of the heart (cardiac) are not the same in number, nor have they the same distribution as the arteries. There may be said to be three sets, but for the most part they are united into one large trunk, the coronary sinus, which opens into the right auricle.

*a.* The *great cardiac* or *coronary vein* begins in front, near the apex of the heart, in the substance of the ventricles. From this origin, the vessel turns to the back of the heart in the sulcus between the left auricle and ventricle, and opens into a dilatation, named coronary sinus, about an inch from the right auricle. It receives collateral branches in its course, and its ending in the sinus is marked by two valves.

The *coronary sinus* will be seen on raising the heart to be apparently the dilated ending of the great coronary vein. To show its anatomy it may be opened with a scissors. About an inch usually in extent, it is limited on the one side by two valves that exist at the opening of the great coronary vein into it, and on the other by another valve, where it opens into the right auricle. Its walls are distinctly muscular (Reid). Inferiorly it receives some branches from the back of the ventricles, whose openings are guarded by valves; and nearly at its outer termination is another vein without a valve,—the *oblique* vein of Mr. Marshall,—that ascends along the back of the left auricle.

*b.* *Anterior* and *posterior cardiac veins*.—Some small veins on the anterior part of the right ventricle open sepa-

left  
coronary  
artery.

Veins of  
the  
heart.

Large  
cardiac  
vein is  
single.

and  
opens  
into  
sinus.

Sinus of  
coronary  
vein,

struc-  
ture,

veins  
joining.

Small  
anterior  
and pos-

terior  
cardiac  
veins.

rately, by one or more trunks, into the lower part of the right auricle. Similar small veins exist over the back of the ventricles; and one, larger than the rest, lies over the septum: they enter the coronary sinus by separate valved openings.

Smallest  
cardiac.

*c. Smallest cardiac.*—A third set of veins (veins of Thebesius, *venæ minimæ*) lie in the substance of the heart: these are noticed in the description of the right auricle.

Cardiac  
nerves.

*Cardiac nerves.*—The nerves for the supply of the heart are derived from a large plexus (cardiac) around the roots of the aorta and the pulmonary artery. Part of this plexus is superficial to the pulmonary artery, and part beneath it; and from each an offset is sent with a coronary artery. Only the superficial part can be now seen.

Super-  
ficial  
plexus

The small *superficial cardiac plexus* is placed by the side of the ductus arteriosus, and below the arch of the aorta. The nerves that join it are the left superficial cardiac nerve of the sympathetic, and the small (cervical) cardiac branch of the left vagus (p. 116.), and a considerable bundle of nerves comes forward to it from the deep cardiac plexus. A small ganglionic mass is sometimes seen in the plexus. Inferiorly, the plexus ends in nerves to the heart, that accompany the right coronary artery. A few filaments pass on the left division of the pulmonary artery to the front of the root of the lung of the same side.

ends in  
anterior  
coro-  
nary.

Anterior  
plexus  
of heart.

*a.* The *anterior* or *right coronary plexus* passes downwards from the plexus above described, to reach the right coronary artery, and receives near the heart a communication from the right half of the deep cardiac plexus.

Poste-  
rior  
plexus.

*b.* The *posterior* or *left plexus* is derived, as will be subsequently seen, from the deep cardiac plexus, and accompanies the left coronary artery to the heart.

Accom-  
pany the  
arteries.

On the heart the nerves at first surround the arteries, but they soon leave the vessels, and becoming smaller by subdivision, are lost in the muscular substance of the ventricles. On and in the substance of the heart the nerves are marked by small ganglia.

Four  
cavities  
of the  
heart.

The CAVITIES OF THE HEART may be examined in the order in which the current of the blood passes through them, viz. right auricle and ventricle, and left auricle and ventricle.

Dissec-  
tion to  
open  
right  
auricle.

*Dissection.*—In the examination of its cavities the heart is not to be removed from the body. To open the right auricle, an incision may be made in it, near the free border,

and from the superior cava nearly to the inferior cava; from the centre of that incision the knife is to be carried across the anterior wall to the auricle. By means of these cuts an opening will be made of sufficient size; and on raising the flaps with hooks, and removing the coagulated blood, the shape of the cavity will be apparent.

The CAVITY OF THE RIGHT AURICLE\* is rather of an irregular form, though when seen from the right side, with the flaps held up as above directed, it has somewhat the appearance of a cone, with the base to the right and the apex to the left. Form of right auricle.

The *base* or wider part of the cavity is turned towards the right side, and at its extremities are the openings of the superior and inferior cavæ. Between those vessels the wall of the cavity projects somewhat, and presents a slight elevation in some bodies (tubercle of Lower). The *apex* is prolonged downwards towards the junction of the auricle with the ventricle, and in it is the large opening into the right ventricular cavity. Its base; apex.

The *anterior wall* is thin and loose. Near its upper part is an opening leading into the pouch of the appendix or auricula, which will admit the tip of the little finger. Around, and in the interior of the appendix, are fleshy bands, named *musculi pectinati*, which cross in different directions, forming a network that contrasts with the general smoothness of the auricle. Anterior wall presents auricula.

The *posterior wall* corresponds for the most part, in consequence of the position of the heart, to the septum between the auricles. On it, nearer the inferior than the superior cava, is a large oval depression, the *fossa ovalis*, which is the remains of an opening in the fetus between the auricles. Inferiorly the fossa merges into the opening of the lower cava. A thin semitransparent structure forms the bottom of the fossa, and there is oftentimes a small oblique aperture at its upper part. Around the upper three fourths of that hollow is an elevated band of muscular fibre, called *annulus seu isthmus Vieussenii*, which is most prominent above and Posterior wall is marked by fossa ovalis. Annulus

\* Sometimes the term cavity of the auricle is applied only to the appendix, and the term *sinus venosus* to the rest of the space here named auricle.

of Vieus-  
sens.  
Aper-  
tures of  
cardiac  
veins.

on the inner side, and gradually subsides inferiorly. Altogether at the lower part of the posterior wall, between the opening into the ventricle and that of the inferior cava, is the small aperture of the coronary vein or sinus. Other small apertures are seen scattered over the surface: some lead only into depressions, but others are the mouths of the veins of the substance of the heart (*venæ cordis minimæ*), and are named *foramina Thebesii*.

Aper-  
tures of  
cavæ.

The chief *apertures* in the auricle are those of the two cavæ, of the coronary vein, and of the ventricle; but the openings of the cavæ should be specially noted, because they are so placed that the current of blood issuing from one, in the fetus, does not mix much with that from the other. The opening of the superior cava is in the front and top of the auricle, and its direction is downwards and somewhat forwards. The inferior cava enters the lowest part of the auricle near the septum, and is directed inwards and backwards to the fossa ovalis.

Valves  
of chief  
aper-  
tures.  
Inferior  
cava  
is pro-  
vided  
with  
Eusta-  
chian  
valve.

All those openings, except that of the superior cava, have some kind of *valve*. In front of the inferior cava is a thin fold of the lining membrane of the cavity, the Eustachian valve, but in the adult this is only a remnant of a structure, that is much larger in the fetus. This valve, in its perfect state, is semilunar in form, with its convex margin attached to the wall of the vein, and the other free in the cavity of the auricle. Its surfaces are directed forwards and backwards. In width, the valve surpasses the size of the vein, so that its extremities reach the surface of the auricle; and the left end is connected with the annulus, or the rim of the fossa ovalis. The free margin of the valve is often reticular. The aperture of the coronary vein in the lower part of the auricle is closed by a thin fold of the lining membrane — valve of Thebesius. The auriculo-ventricular opening will be seen, in examining the right ventricle, to be provided with valves, which prevent regurgitation into the auricular cavity.

Coro-  
nary  
vein.

Auri-  
culo-  
ventri-  
cular  
opening.

Course  
of blood  
in au-  
ricle in  
adult,  
and in  
the fetus.

In the adult there is but one current of blood in the right auricle towards the ventricle. In the fetus there are two; one of pure, and the other of impure blood, which cross one another. The placental or pure blood entering by the inferior cava, is directed by the Eustachian valve chiefly into the left auricle, through the opening (*foramen ovale*) in the



septum; whilst the current of systemic or impure blood, coming in by the superior cava, flows downwards in front of the other to the right ventricle.

*Dissection.*—Seizing the right ventricle, the student should pass the scalpel through it below the opening from the auricle, and bring it out inferiorly near the apex of the heart, without injuring the septum ventriculorum. A flap is thus formed, like the letter V, of the anterior part of the ventricle. In the examination of the cavity of the right ventricle, both the flap and the apex of the heart should be raised with hooks, so that the space may be looked into from below.

The CAVITY OF THE RIGHT VENTRICLE is triangular in form, and has the base turned upwards to the auricle of the same side. On a cross section the cavity would appear semilunar in form, and the septum between the ventricles, convex towards the cavity.

The *apex* of the cavity reaches the right border of the heart, at a little distance from the apex. At its *base* the ventricle is sloped, and is perforated by two apertures; one of these, on the right, leading into the auricle, is the right auriculo-ventricular opening; the other on the left, and much higher, is the mouth of the pulmonary artery. The part of the cavity which communicates with the pulmonary artery is funnel-shaped and is named infundibulum, or conus arteriosus.

The *anterior wall*, or the loose part of the ventricle, is comparatively thin, and forms most of the anterior surface of the ventricular portion of the heart. The *posterior wall* corresponds in greatest part to the septum between the ventricles, and is of considerable thickness.

Over the greater part of the cavity the *surface* is irregular, and is marked by projecting fleshy bands of muscular fibres, the columnæ carneæ, but near the aperture of the pulmonary artery the wall becomes smooth. The fleshy columns are of various sizes, and of three different kinds. Some merely form a prominence in the ventricle, as on the septum. Others are attached at each end, but free in the middle (trabeculæ carneæ). And a third set, which are fewer in number, and much the largest, project into the cavity, and form rounded bundles, named muscoli papillares;

To open  
right  
ventri-  
cle.

Cavity of  
right  
ventri-  
cle.

Apex.

Base and  
its open-  
ings.

Anterior  
and

posterior  
wall.

Interior  
of the  
cavity is  
uneven.

On it  
there are  
three  
sets of  
fleshy  
columns.

these give attachment by their free ends to the little tendinous cords of the valve of the auriculo-ventricular opening.

**Opening from the auricle ; position ; form ;** The *auriculo-ventricular orifice* is situate in the base of the ventricle near the right, or the free border of the heart, and is opposite the centre of the sternum, between the third costal cartilages : it is slightly larger than the corresponding aperture of the left side of the heart. It is oval from side to side, and its shape is maintained by a strong fibrous band that surrounds it. Prolonged from the circumference of the opening is a thin membranous valve, which projects into the cavity of the ventricle. Near its attachment to the heart the valve is undivided, but it is serrated, or divided into three chief points at its free margin, and is named *tricuspid* ; to this margin are attached small tendinous cords (*chordæ tendineæ*), that unite it to the muscular bundles of the ventricle.

s guarded by the tricuspid valve.

**Tricuspid valve ; how formed ; divisions ;**

The *tricuspid valve* is constructed by the lining membrane of the heart, with fibrous tissue derived from the circumference of the auriculo-ventricular opening. Its three slips or tongues are thus placed :—One is next the front of the ventricle ; another is in contact with the posterior wall, and the remaining one, the largest and most moveable, is interposed between the apertures into the auricle and the pulmonary artery. The central part of each segment is strong, whilst the points are thin and notched ; and between the primary divisions there are sometimes secondary points (*Kürschner*).

**attachment of tendinous cords,**

The tendinous cords that keep the valve in position ascend from the *musculi papillares* in the intervals between the pieces of the valve, and are connected with the two segments between which they lie\* : they end on the surface of the valve turned away from the opening, in three different ways ; some reaching the attached upper margin of the valve, others entering the central thickened part of the segment, and the rest, that are much finer, ending in the thin point of the tongue of the valve. During the contraction of the ventricle the valve is raised by the blood, so as to close the opening

**and use.**

\* The papillary muscles are collected into two principal groups, whose tendons enter the interval on each side of the right or anterior tongue of the valve. In the interval between the left and the posterior segment of the valve the tendinous cords are very small, and are connected with the septum.

into the auricle, but the farther protrusion of it into the latter cavity is arrested by the small tendinous cords.

The *mouth* of the *pulmonary artery* will be seen when the incision in the anterior wall of the ventricle is prolonged upwards into it. It is situate on the left of the opening into the auricle, and is opposite the upper border of the third costal cartilage of the left side, close to the sternum. Into it the funnel-shaped part of the right ventricle, or the infundibulum is prolonged, and in its interior are three *semilunar* or *sigmoid valves*. Each valve is attached to the side of the vessel by its convex border, and is free in the cavity by the opposite border, in which there is a slight, thickened, and projecting part, that has been named the *corpus Arantii*. Mouth of pulmonary artery; position;  
has three semilunar valves; their attachment.

The *semilunar valves* resemble in structure the tricuspid, for they are formed of fibrous tissue, with a covering of the lining membrane. In the valves the fibrous tissue has a special arrangement:—There is one band along the attached margin; a second along the free margin, which is connected with the projecting nodule; and a third set of fibres is directed from the nodule across the valve, so as to leave a triangular or semilunar interval almost free from fibres, between it and the band in the free edge, which has been named *lunula*. The use of these little valves is obvious, viz. to give free passage to fluid in one direction, and to prevent its return by closing the area of the vessel. Whilst the blood is entering the artery, the valves are placed against the wall; but when the vessel acts on the contained blood, the valves are thrown towards the centre of the cavity, and arrest the return of the circulating fluid into the ventricle. Structure of sigmoid valves,  
Arrangement of fibrous tissue, and use.

*Dissection.*—To open the cavity of the left auricle, the apex of the heart is to be raised, and a cut is to be made across the posterior surface from the right to the left pulmonary veins. Another incision should be made in the auricula, at right angles to the former one. The apex of the heart must necessarily be kept raised during the examination of this auricle. To open left auricle.

The CAVITY OF THE LEFT AURICLE is smaller than that of the right side, which it nearly resembles.\* Irregularly conical in shape, the wider part is turned towards the spinal Shape of cavity of left auricle.

\* The division of the cavity into auricle and sinus venosus may be made on this as on the other side.

column, and receives the pulmonary veins ; and the narrowed part opens inferiorly into the left ventricle.

On anterior wall is auricula.

On the left side, and at the upper part, is the aperture of the pouch of the auricula, which is narrower than that on the right side. In the interior of the pouch, as well as around the entrance, are the fleshy fibres or the muscoli pectinati, which resemble those before seen in the other auricle.

On posterior, remnant of foramen ovale.

On the part of the wall corresponding to the septum auricularum, is a superficial fossa of a semilunar form, the remains of the oval aperture through that partition ; this is bounded below by a projecting ridge, concave upwards, which is the edge of the structure that closed the opening in the fetus. This impression in the left auricle is above the fossa ovalis in the right cavity, because the aperture of communication between the two, in the fetus, was an oblique canal through the septum.

Openings are four pulmonary veins.

The *apertures* in this auricle are those of the four pulmonary veins, two on each side, together with the opening of communication with the left ventricle. The mouths of the two pulmonary veins are close to one another ; those from the right lung open into the extreme right of the auricle near the septum, and those from the left lung enter the opposite part of the cavity, near the auricula. These veins are not provided with valves. The aperture into the ventricle will be afterwards seen to have a large and complicated valve, as on the right side, to guard it.

One into ventricle.

Current of blood in adult ; in fetus.

In the adult, the blood enters this cavity by the pulmonary veins, and passes to the left ventricle by the large inferior opening between the two. In the fetus, however, the lungs are impervious to the air and the circulating fluid ; and the left side of the heart receives its pure blood at once from the right auricle through the aperture (foramen ovale) in the septum.

How to open left ventricle.

*Dissection.*—The left ventricle may be opened by an incision along both the anterior and the posterior surface, near the septum ; these are to be joined at the apex, and are not to be extended so far upwards as to reach the auricle. On raising the triangular flap, the interior of the cavity will be seen.

Form of

THE CAVITY OF THE LEFT VENTRICLE is longer, and more



conical in shape than that of the opposite ventricle, and on a transverse section of the heart it appears oval or almost circular. left ventricle.

The *apex* of the cavity reaches into the apex of the heart, for the fibres of the left ventricle alone form this part. The *base* is turned towards the auricle, and is sloped slightly in a direction opposite to that of the right ventricle. In this part are the openings into the aorta and the left auricle. Apex. Base with its openings.

The *walls* of this ventricle are the thickest, and the anterior boundary is formed by the septum ventriculorum. Walls.

Its *surface* is irregular, like that of the right ventricle, in consequence of the projections of the fleshy columns, or the *carneæ columnæ*; but near the great artery (aorta) that leads from the cavity the surface is smooth. Three sets of fleshy columns are seen in this as in the right ventricle, but the set that projects into the cavity and receives the small tendinous bands of the valve is the most marked. The *musculi papillares* spring from the front and back of the parietes, and are collected, for the most part, into two large muscular projections. Inner surface has fleshy columns, but some very large.

The *aperture* into the *left auricle* (auriculo-ventricular) is placed on the left of the orifice of the aorta, and close to it, only a thin fibrous band intervening between the two. This opening is rather smaller than the corresponding aperture of the right side, and like it is longest in the transverse direction: its position is beneath the right auriculo-ventricular opening, opposite the centre of the sternum. It is furnished with a membranous valve that projects into the ventricle; but this is stronger and of greater length than the tricuspid, and has also firmer and more tendinous cords. Attached to a fibrous ring around the aperture, the valve is divided below by a notch on each side, into two instead of three pieces; its segments lie one before another, having their edges directed to the sides, and their surfaces towards the front and back of the cavity. From a fancied resemblance of it to a mitre it has been called the mitral valve. The anterior tongue of the valve intervenes between the auricular and aortic openings, and is attached above to the fibrous band in that position; it is larger and looser than the posterior segment. Left auriculo-ventricular aperture. Form and size. Position. It has a large valve named mitral.

The *mitral* resembles the tricuspid valve in its structure Mitral valve.

and office. Its segments consist of thicker and thinner parts, and in the notches at the sides there are also secondary pieces between the segments. The strong tendinous cords ascend to be attached to the valve in the lateral notches between the tongues, and each of the large papillary muscles acts on both divisions of the valve. The ending of the tendinous cords is the same as in the tricuspid valve.

**Attach-ment of cords.** The *opening of the aorta* is somewhat on a higher level than that of the auricle, and is next the septum of the ventricles. By slitting up the side of the vessel without cutting the pulmonary artery, its aperture will be found to be round, and rather smaller than that of the pulmonary artery, beneath, and below and internal to which it lies : with respect to the wall of the thorax, it is opposite the lower border of the third left costal cartilage, behind the contiguous part of the sternum. In its interior are three *semilunar* or *sigmoid valves*, which are larger and stronger than the analogous parts in the pulmonary artery, but have a like structure, attachment, and function. The projection in the centre of each valve, viz. corpus s. nodule Arantii is also better marked. Opposite each valve the coat of the aorta is bulged as on the right side, though in a greater degree, and presents also a little hollow on the inner side named sinus of Valsalva. Above the free margin of two of the small valves are the apertures of the coronary arteries.

**Aortic opening;**  
**position and form.**  
**Is guarded by three sigmoid valves.**  
**Relative position of the apertures of the heart.**  
**From before back.**  
*Apertures in the heart.*—Two openings have been seen in each ventricle, one of the auricle of its own side of the heart, and one of an artery. The apertures of the arteries (aorta and pulmonary) are nearest the septum; and as the two vessels were originally formed from one tube, they are close together, but the pulmonary artery is the more anterior of the two. The aperture of communication with each auricle is next the side of the heart (the right in the one case, and the left in the other), and is posterior in its position to the artery that issues from the fore part of the ventricle. The position of the openings to one another, from before backwards, has been before referred to; thus the right auriculo-ventricular is before the left; and the opening of the pulmonary artery is before that of the aorta, and rather higher than it.

**Structure of the** **STRUCTURE.**—The heart is composed of strata of muscular fibres, and of certain fibrous rings which serve as fixed points

for their attachment. These structures must be studied on a separate heart, or on that of the ox or sheep, in which the fibres have been hardened by boiling, so that they can be separated. The description of the structure of the heart may therefore be omitted till a fit preparation of the fibres can be made.

heart  
fibrous  
and mus-  
cular.

The *fibrous structure* forms rings around the auriculo-ventricular and arterial orifices, and sends prolongations into the valves connected with those openings.

Fibrous  
bands

*a.* The *auriculo-ventricular rings* give attachment to the muscular fibres both of the auricles and ventricles, as well as to the framework of fibrous tissue in the tricuspid and mitral valves. These bands are distinct from those encircling the arterial mouths, except at the right part of the left auriculo-ventricular opening, where the auricular and the arterial circles are blended.

form  
rings  
around  
auriculo-  
ventri-  
cular  
open-  
ings,

*b.* An *arterial ring* surrounds each large artery (aorta and pulmonary), fixing those vessels, and giving attachment to the muscular fibres and the semilunar valves. Each is a circular band, with an uninterrupted margin towards the ventricle, and a toothed or wavy margin towards the artery. This last margin has three notches, which are filled by corresponding projections of the artery, and give attachment, internally, to the sigmoid valves along their semilunar edges.

and  
around  
arterial  
open-  
ings.

To these  
last the  
sigmoid  
valves

The artery is connected with the band of fibrous tissue in the following manner:—The middle coat presents three projecting convex pieces, that are received into and connected with the notches of the fibrous ring, but most intimately with the points; and the union between the two is strengthened externally by the parts around the vessel, and internally by the endocardium.

and mid-  
dle coat  
of the  
artery  
are  
fixed.

The *muscular substance* forms concentric bands of fibres, which are arranged mostly in a circular or spiral direction, and enclose the different cardiac cavities. In the wall of the auricles the fibres are quite distinct from those in the ventricles, though both sets are attached to the fibrous circles around the cardiac orifices, as to a common point of origin or insertion. Some of the fibres enter the bases of the auriculo-ventricular valves. The fibres belong to the invo-

Muscu-  
lar sub-  
stance of  
heart  
is dis-  
tinct in  
auricles  
and ven-  
tricles.

luntary class of muscles, and yet they are marked with transverse striæ.

Disposition in the auricles,

where they are transverse, annular, and oblique.

*a. In the wall of the auricles* the fibres are mostly transverse, and are best marked at the lower part, though they form here but a thin layer; and some of these fibres dip into the septum between the auricular cavities. Besides this set, there are annular fibres around the appendages of the auricles, and the openings of the different veins. Lastly, a few oblique fibres pass upwards over the auricles, and are attached below, both in front and behind, to the fibrous rings surrounding the auriculo-ventricular orifices.

In the ventricles they pass from base to apex.

*b. In the wall of the ventricles* the fibres are disposed in layers, which pass spirally downwards from the base towards the smaller part of the heart, where they make a sudden bend, and are reflected upwards with a straighter direction and a deeper position, to form the inner surface of the ventricular cavity. To allow of this turning inwards of the fibres, the deepest layers extend the shortest distance from the base of the ventricle. Each ventricle has, for the most part, its own formative fibres, which assist in constructing the septum between the cavities; but some bands are concerned in the production of the wall of both ventricles on the anterior and posterior aspects of the heart, near the base of the ventricles, where the fibres are nearly circular in direction, and cross the interventricular grooves. When these inter-communicating fibres are divided, the ventricles may be detached from one another.\*

The fibres of the ventricles are mostly separate,

but some common to both.

Lining membrane of the heart

forms folds in the interior by covering fibrous tissue.

*Endocardium.*—Lining the interior of the cavities of the heart is a thin membrane, which is continuous on the one hand with the lining of the veins, and on the other with that of the arteries. This membrane is so named in opposition to the external investment or pericardium. Where the membrane passes from an auricle to a ventricle, or from a ventricle to an artery, it forms duplicatures or valves, in which fibrous tissue is enclosed. In the ventricle it also covers the tendinous cords of the valves, and the projecting muscular bundles. The thickness of the membrane is less in the auricles than in the ventricles.

\* For fuller detail concerning the structure of the heart, the student may refer to the article "Heart" in the *Cyclopædia of Anatomy and Physiology*.



GREAT VESSELS OF THE HEART.—The arteries that take origin from the heart are the pulmonary artery and the aorta. The large veins entering the heart, besides the coronary, which have been examined, are the superior and the inferior cava, and the pulmonary veins.

Vessels of base of the heart.

The PULMONARY ARTERY is a short thick trunk that conveys the dark or impure blood from the right side of the heart to the lungs. From its commencement in the right ventricle, the vessel is directed upwards on the left of the aorta; and at a distance of an inch and a half or two inches from its origin, divides into two branches, of nearly equal size, for the lungs. Near the bifurcation of the artery is a small ligamentous cord, the remnant of the arterial duct, which passes from the left branch of the vessel to the arch of the aorta, and is named *ligamentum ductus arteriosi*. The trunk of the pulmonary artery is contained in the pericardium; and beneath it is the beginning of the aorta, together with the left auricle. On each side are the coronary artery and the auricula.

The pulmonary artery

is a short trunk, and divides into two for the lungs.

Connections.

The *right branch* is longer than the left. In its course to the lung it lies beneath the aorta, and the vena cava superior, and rests on the bronchus or the division of the air tube: and as it passes outwards, it is above the level of the right auricle of the heart. At the lung the artery divides into three primary branches, one for each lobe, which enter the pulmonic substance.

Right branch is longest.

The *left branch* is rather smaller than the right; it is directed in front of the descending aorta and the left bronchus, to the fissure of the root of the lung, where it divides into two branches corresponding to the number of the lobes.

Left branch.

As the right and left branches of the pulmonary artery pass outwards, they cross the divisions of the air tube, and enclose with these a lozenge-shaped space which contains some bronchial glands.

Space at the bifurcation.

*Ductus arteriosus*.—In the fetus, the part of the pulmonary artery which is now ligamentous, was the continuation of the trunk of the vessel, and was larger than either branch to the lung. At that period the vessel above referred to receives the name arterial canal or duct (*ductus arteriosus*, Botalli), and opens into the aorta rather beyond the

Condition of the artery in the fetus.

origin from the arch of the last great vessel of the head and neck. As the lungs do not give passage to the circulating fluid before birth, the blood of the pulmonary artery passes into the aorta below the attachment of the vessels of the head and neck, in order that it may be transmitted to the placenta to be purified; but after birth the function of the lungs is established, and the current of blood is directed along the branches of the pulmonary arteries instead of through the arterial duct: then this last channel becomes gradually smaller, and is quite obliterated before the eighth or the tenth day.

This  
great  
vessel  
extends

through  
chest  
and ab-  
domen.

Its first  
part is  
arched.

The ex-  
tent

and di-  
visions  
of the  
arch.

First  
part:

length  
and con-  
nections.

The AORTA is the great systemic vessel that conveys the blood from the heart to the different parts of the body. The vessel first arches backwards to reach the spinal column, on which it afterwards extends through the chest and the abdomen. In the thorax, the vessel is divided into two parts—arch of the aorta, and the descending or thoracic aorta.

*Arch of the aorta.*—The aorta has its origin in the left ventricle, close below the junction of the cartilage of the third rib of the left side with the sternum. From that point it ascends, and curves backwards over the windpipe and the gullet, to reach the left side of the spinal column. And it loses its designation of “arch” at the lower border of the body of the third dorsal vertebra. The arch has its convexity upwards and to the right, and from it the large vessels for the supply of the upper part of the body take their origin. For the purpose of reducing to order the numerous connections of this portion of the aorta, the arch is divided into three parts—ascending, transverse, and descending.

*a.* The first or ascending part is about two inches in length, or slightly more, and is directed upwards behind, and very close to the sternum: it reaches as high as the upper border of the cartilage of the second rib on the right side, and is contained nearly altogether in the pericardium. At first the pulmonary artery is superficial to the aorta; but as these vessels take different directions, the latter is soon uncovered, and remains so to its termination. On the right side is the descending cava, and on the left, the pulmonary artery. Behind it is the right division of the pulmonary artery. Near the heart the vessel bulges opposite

each semilunar valve, forming the sinuses of the aorta; and there is sometimes another dilatation along the right side, which is named the great sinus of the aorta. The two coronary arteries arise close to the swellings first alluded to.

Gives origin to coronary arteries.

*b.* The second or transverse piece crosses behind the sternum, and reaches from the second right costal cartilage to the left side of the body of the second dorsal vertebra. It rests upon the trachea above its bifurcation, as well as over the œsophagus. Lying in front of this part of the artery are the pneumogastric, phrenic, and superficial cardiac nerves; and the first nerve sends backwards its recurrent branch beneath the vessel. Along the upper border is the innominate vein; and from this border arise the three great vessels of the head and the upper limbs. To the lower border, near its termination, the remnant of the arterial duct is attached.

Second part is transverse.

Connections.

Gives origin to large vessels.

*c.* The third or descending part of the arch is very short, extending only from the second, to the lower part of the third dorsal vertebra. It lies against the third dorsal vertebra, and the fibro-cartilage between it and the second; and it is covered by the left pleura.

Third part is without vessels.

In the concavity of the arch of the aorta are contained the left auricle of the heart, the root of the left lung, the branching of the pulmonary artery with its arterial duct, and the left recurrent nerve. Deeper than these bodies, will be found the œsophagus and the thoracic duct, with some lymphatic glands.

Parts contained in the arch.

The *branches* of the arch of the aorta are five in number; two come from the ascending, and three from the transverse part. The two first are the coronary arteries of the heart, which have been already noticed (p. 348.). The other three are much larger in size, and supply the neck, the head, and the upper limbs. First on the right is the large trunk of the innominate artery; close to it is the left carotid; and last of all is the left subclavian, which is distant a small space from the preceding vessel.

Five branches of the arch: two coronary,

innominate, carotid, subclavian.

*Peculiarities.*—The exceptions to the usual condition of the arch of the aorta, that the student may expect to find, concern the height and direction of the arch, and the position and number of its branches.

Peculiarities.

*Height.*—The arch reaches commonly to about an inch from the

Height and

upper part of the sternum, but it may ascend nearly to the top of that bone, or stop an inch and a half or more from it.

direction of the arch

*Direction.*— Sometimes the aorta is arched over the root of the right instead of the left lung, as in birds; and is directed afterwards to its usual place on the spinal column, without any other change in the position of the viscera of the body. Or, all the viscera of the cavities of the thorax and abdomen being transposed, the arch of the aorta may share the general disturbance in locality.

Position of the primary branches.

*Position of branches.*— The large branches of the neck may have their usual origin (the highest part of the arch) moved more to the right; or their distance from one another may be increased or diminished. When there is transposition of the arch there is likewise transposition of the branches — the innominate artery supplying the left side, and the carotid and subclavian vessels on the right side having separate attachments to the arch; but Tiedemann gives an instance of the innominate going to the left side of the neck without transposition.

Their number may be reduced to two, or increased to four,

*Number of branches.*— The most frequent change in number is the reduction of the arteries to two, as when the left carotid arises from the innominate artery, or the left carotid and left subclavian are conjoined. But the number may be increased to four by the absence of the innominate trunk, and the separate origin of the right carotid and subclavian arteries from the arch: — in this last case the right subclavian varies in its position, though commonly it is attached to the arch of the aorta, to the left of the rest. Lastly, there may be five or six primary trunks from the arch; and in instances of this state, the internal and external carotids take their origin from it, in consequence of absence of the trunk common to the two, on one or both sides.

five, or six.

Secondary branch.

Some smaller or *secondary arteries* take origin occasionally from the arch. The most frequent example of this peculiarity is seen in the origin of the left vertebral artery, between the left carotid and subclavian trunks, or beyond them. Occasionally a thyroid artery (lowest thyroid), or the right internal mammary, or both vertebrales, will be seen to spring from the arch of the aorta.

Innominate artery

ends in carotid and subclavian.

The *innominate artery* (brachio-cephalic) is the largest offset of the transverse part of the arch, and is the first of the three branches. It is a thick trunk, varying from one inch and a half to two inches in length; ascending to the right, beneath the sternum, it divides into carotid and subclavian arteries, opposite the sterno-clavicular articulation. The artery is crossed by the left innominate vein, and is behind the upper piece of the sternum, and the origin of the hyoid and thyroid muscles. At first the innominate artery

Length



rests on the trachea, but as it ascends it is placed on the right of the air tube. On its right is the innominate vein of the same side, with the phrenic nerve. Usually no lateral branch arises from the artery. and connections.

*Peculiarities.*—The length of the artery may exceed two inches, or it may be only one inch or less: in these different states the place of bifurcation will be altered, being in one case beyond, and in the other below the level of the upper border of the clavicle. Length may be altered;

*Branches.*—The left carotid is frequently joined with this artery at its origin. Or a branch to the thyroid body (art. thyroidea ima), or to the thymic body, or to the root of the lung, may arise from the innominate. branches from it.

*Position.*—The innominate artery belongs to the left side of the neck in cases of transposition of the arch. (See p. 364.) Position.

*Left common carotid artery.*—The common carotid artery of the left side of the neck springs from the arch of the aorta, and is therefore longer than the right by the distance between the arch and the top of the sternum. Left common carotid artery arises from arch of aorta.

In the thorax, the artery ascends obliquely to the left sterno-clavicular articulation, but not close to the first piece of the sternum and the origin of the depressor muscles of the hyoid bone and larynx. In that course it crosses beneath the left innominate vein, and the remains of the thymus gland; and it lies at first on the trachea, but it afterwards crosses to the left of that tube, so as to be placed over the œsophagus and the thoracic duct. To its outer side is the left pneumo-gastric nerve, with one or more cardiac branches of the sympathetic nerve. In the neck, the connections of the vessels of opposite sides are the same (p. 78.). Connections in the thorax.

*Peculiarities in origin.*—This is the most frequent change in the vessel. The carotid is sometimes united with the innominate artery; or, should the innominate artery be absent, the common carotids, right and left, arise usually by one trunk. Its junction with the left subclavian is rare, except with transposition of the arch. Peculiarities in its origin.

*In position.*—It seldom changes its relative position with respect to the other branches of the arch, but if this is altered it tends generally towards the right. in position.

The *left subclavian artery* arises from the arch of the aorta, and ascends to the lower part of the neck through the upper aperture of the thorax. Beyond the first rib the vessels of opposite sides are alike (p. 70.). Left subclavian artery.

Course  
and con-  
nections  
in the  
thorax.

The left subclavian trunk is directed almost vertically from the arch of the aorta to the inner margin of the first rib. In the thorax the vessel lies deeply, resting at first on the œsophagus, and afterwards on the vertebral column, in front of the longus colli muscle ; it is covered by the left pleural bag in all its extent. On its inner side are the trachea and the œsophagus, with the thoracic duct. Somewhat anterior to the level of the artery, though running in the same direction, are the vagus nerve, and some of the cardiac nerves.

Vari-  
ations in  
its origin  
not fre-  
quent.

*Peculiarities in origin.*—The left subclavian is subjected less frequently than the other branches of the arch to variations from its ordinary arrangement. Occasionally it arises in common with the left carotid when the arch has its usual direction. Should there be transposition of the arch, the subclavian arises usually from an innominate trunk ; but this is not a constant rule, for the subclavian, in such a condition of the vessels, may be the last on the arch, like the right vessel, and cross the front of the spinal column to take its place in the neck : or it may take origin, though rarely, from a dilatation connected with the remains of the arterial duct.

Right  
subcla-  
vian  
may  
arise  
from the  
arch.

*Right artery from the arch.*—In some instances the right subclavian arises from the arch of the aorta, and when this peculiarity exists, the vessel may be placed first, second, or third, though most frequently it is last on the arch. To reach the inner margin of the first rib of the right side, when it is last on the arch (most to the left), the artery is directed between the œsophagus and the vertebral column, or it may be, as in one case, between the trachea and the œsophagus. The right subclavian may also be connected with a pouch, or the pervious part of the ductus arteriosus, in the same way as the left subclavian. (See Mr. Quain's work, p. 159.)

Veins of  
the  
heart are

**VEINS OF THE HEART.**—These are, as before said, the superior and the inferior cava, and the pulmonary veins : the former are the great systemic veins that return impure blood to the right auricle ; and the latter convey pure blood from the lungs into the left auricle.

superior  
cava ;  
which is  
formed  
by inno-  
minate  
veins ;

The *superior* or *descending cava* is formed by the union of the right and left innominate veins, and brings to the heart the blood of the head, neck, upper limbs, and thorax. Its origin is on the right side of the arch of the aorta, opposite the interval between the cartilages of the first two ribs. From that spot the large vein descends to the pericardium,

perforates the fibrous layer of that bag, about one inch and a half above the heart, and ends in the right auricle. On its outer aspect, the vein is covered by the right pleura, and the phrenic nerve is in contact with it. On the inner side is the ascending part of the arch of the aorta. Behind the vein is the root of the right lung. ends in heart.

When the cava is about to perforate the pericardium it is joined by the large azygos vein of the thorax: higher than that spot it receives small veins from the pericardium, and the parts in the mediastinal space. Its branches.

The *innominate veins* are united inferiorly in the trunk of the descending cava: they are two in number, right and left, and each is formed, behind the inner end of the clavicle, by the union of the subclavian and internal jugular veins of the same side of the neck. The trunks differ in length and direction, and in their connections with the surrounding parts. Innominate veins are right and left. How formed.

The *right* vein is about one inch and a half long, and descends vertically, on the right side of the innominate artery, to its junction with the vein of the opposite side. On the outer surface the pleura covers it, and along it the phrenic nerve is placed. Right an inch and a half long;

The *left* vein is twice or three times as long as the right, and is directed obliquely downwards above the level of the arch of the aorta, to join with its fellow in the superior cava. Between its origin and termination the vein crosses behind the sternum, and the remains of the thymus gland; and it lies on the three large branches of the aortic arch, as well as on the several nerves that descend over the arch. left, three times as long and oblique in direction.

The *branches* of these veins are not the same on the two sides. Into the right vein the inferior thyroid, and the internal mammary of the same side are received: and into the left, besides two branches from the left side of the body, corresponding to those joining the other vein, there are collected, the left superior intercostal, and small thymic and pericardiac veins. Their branches.

*Peculiarities.*— Sometimes the innominate veins are not united into one, but remain separate, and have distinct openings in the right auricle. When such a variety exists, the right vein takes the course of the upper cava; but the left vein descends in front of the root of the left lung, and turning to the back of the heart, Sometimes they open separately into the heart.

receives the cardiac veins, and opens into the right auricle. A cross branch is found connecting the two above the heart.\*

This usual in fetus.

This occasional condition in the adult is a regular one in a very early period of the fetus; and is also persistent in some mammalia.

How two are changed into one.

The changes that take place in the veins during the growth of the fetus, so as to produce the arrangement common in the adult, concern mostly the trunk on the left side. The following concise statement may serve as an outline of them. First the cross branch between the two enlarges and forms the future left innominate vein. And the trunk (left) below the cross branch disappears at its middle, and undergoes transformations at each end:—At the upper end it becomes converted into the superior intercostal vein. At the lower end it remains pervious for a short distance as the coronary sinus; and even the small oblique vein opening into the end of that sinus in the adult (p. 349.), is a remnant of the part of the trunk of the vein that lay beneath the heart.

Forms coronary sinus.

Inferior cava.

The *inferior* or *ascending cava* enters the right auricle as soon as it has pierced the diaphragm. No branches open into the vein in the thorax. The anatomy of this vein will be given with that of the vessels of the abdomen.

Four pulmonary veins.

The *pulmonary veins* are two on each side; they issue from the fissure of the root of the lung, and end in the left auricle; their position to the other vessels of the root has been noticed at p. 343.

Right veins longest.

The right veins are longer than the left, and lie beneath the right auricle of the heart. The superior one receives its roots from the upper and middle pulmonic lobes, and the inferior vein is formed by branches of the lower lobe.

Left.

The left veins cross in front of the descending aorta; and one springs from each lobe of the lung.

Their number varies.

*Peculiarities in number.*—The number of the pulmonary veins may be altered, by the union of those of the left side into one; or by the want of union on the right side, from which three trunks result, corresponding to three lobes. But other peculiarities may be found as to number, for six or seven veins, taking both sides together, have been observed, and a bronchial vein has been found opening into one of the left veins.

\* An example of those two large vessels "double vena cava," opening into the heart in the adult, has been given to the College Museum by Dr. Sharpey. The student may consult an excellent paper by Mr. John Marshall, on the development of the veins of the neck,—*Philosoph. Trans. for 1850.*



NERVES OF THE THORAX.

The pneumo-gastric and the sympathetic nerves supply the viscera of the thorax. Some other nerves (intercostal) which are contained in the wall of the thorax, will be afterwards dissected. In the cavity of the thorax is the phrenic nerve, but this only courses through it to the diaphragm.

Nerves of the thorax.

*Dissection.*—The phrenic nerve is sufficiently denuded for its examination; but the student should trace the vagus nerve on each side through the cavity of the thorax. The vagus is to be followed, on both sides, behind the root of the lung, and a large plexus of it in that position is to be dissected out: some filaments of the gangliated cord of the sympathetic, that come forwards to the plexus, must be looked for. In front of the root, the nerve supplies a few pulmonary filaments, especially on the left side. From the root of the lung the vagus is to be pursued along the œsophagus, by raising the lung and removing the pleura.

To trace the nerves, particularly vagus.

The PHRENIC NERVE (internal respiratory) is a muscular branch from the cervical plexus to the diaphragm (p. 77.). In its course through the thorax, it lies along the side of the pericardium, and at a little distance from the root of the lung, with a small companion artery. When near the diaphragm each is divided into branches that perforate the muscle, and are distributed on its under surface. The nerves of opposite sides differ in length, and in their connections above the root of the lung.

Phrenic nerve is derived from the cervical plexus,

and passes through thorax to the diaphragm.

The *right* nerve is deeper at first in its position, and is also shorter and straighter than the left. As it enters the chest the nerve crosses behind the subclavian vein, but in front of the internal mammary artery; and it lies afterwards along the right side of the innominate vein and the superior cava till it comes in front of the root of the lung.

Right nerve above root of lung.

The *left* nerve has the same position to vessels as the right when entering the cavity, but it is directed in front of the arch of the aorta to the root of the lung; and, lower down, it makes a curve around the projecting heart. Before reaching the arch of the aorta, the nerve is external to the left common carotid artery, and crosses the left vagus from without inwards, so as to be internal to that nerve on the arch.

Left nerve above root,

is longer than right.

Some  
offsets.

*Branches.*—Some small filaments are said to be furnished from the phrenic nerve to the pericardium; and occasionally the nerve is joined, near the upper part, by a twig from the branch of the nerve to the subclavius muscle.

Internal  
mam-  
mary  
artery

*Internal mammary artery.*—A small part of this artery, which furnishes a branch to the diaphragm, has not yet been noticed. This part intervenes between the point of entrance of the artery into the chest (p. 73.), and its course through the cavity along the side of the sternum (p. 263.). Lying beneath the first rib the vessel winds round the phrenic nerve and the innominate vein to reach the side of the sternum. It gives the following offset:—

winds  
round  
aperture  
of tho-  
rax,

and gives  
phrenic  
branch.

The *superior phrenic branch* (comes nervi phrenici) is a very slender artery, that accompanies the phrenic nerve to the diaphragm, and is distributed to that muscle, anastomosing therein with the other arteries from the aorta, and the musculo-phrenic branch of the internal mammary.

Vagus  
nerve  
in the  
thorax]  
corre-  
sponds  
on both  
sides be-  
low root  
of lung.

The PNEUMO-GASTRIC NERVE is one of the three trunks constituting the eighth cranial nerve (p. 114.). Like the phrenic nerve, each passes through the thorax in its course from the neck to the abdomen. In the lower part of the thorax the nerves resemble one another in their course, for they pass behind the root of the lung, each on its own side, and along the œsophagus to the stomach. But above the root of the lung, the right and left nerves differ as much as the phrenic. Each supplies branches to the viscera, viz. to the heart, the lungs, and the gullet.

Right  
vagus  
above  
the root  
of the  
lung,

The *right* nerve is posterior to the left in its position. As the nerve appears in the thorax, it lies between the subclavian artery and the right innominate vein, and sends backwards a recurrent branch round the former. At first it is directed obliquely backwards, over the side of the trachea, to the interval between that tube and the œsophagus; and thus supported, the nerve reaches the posterior aspect of the root of the lung, where it forms the posterior pulmonary plexus. From the plexus two large offsets are continued to the œsophagus and unite into one near the diaphragm: the trunk thus formed, lies behind the gullet, and passes along it to the posterior surface of the stomach.

and on  
the back  
of the  
œsopha-  
gus be-  
low root.

Left  
nerve  
above

The *left* nerve enters the thorax behind the left innominate vein, and to the outer side of the left common carotid artery.

Lying between the left subclavian and the common carotid arteries, the nerve courses over the arch of the aorta, then beneath the root of the lung, and forms there a larger plexus than on the right side. From the pulmonic plexus one or two branches pass to the front of the œsophagus, and join with the corresponding branches of the right nerve in a plexus on that tube. Finally, the divisions of the nerve are collected into one trunk, which is continued on the front of the œsophagus to the anterior part of the stomach.

the root  
of the  
lung,  
  
and on  
the front  
of the  
œsopha-  
gus.

The *branches* of the pneumo-gastric nerve in the thorax are the following:—

Branch-  
es are,

1. The *recurrent* or *inferior laryngeal* nerve is the first branch in the thorax. Arising on the right side on a level with the subclavian artery, and on the left at the lower border of the arch of the aorta, the nerve bends backwards to the trachea, along which it ascends to the larynx. On each side this branch is freely connected with the cervical cardiac branches of the sympathetic nerve, especially on the left side beneath the arch of the aorta.

recur-  
rent la-  
ryngeal  
in the  
thorax ;

2. *Cardiac branches* (thoracic).— Besides the cardiac branches furnished by the vagus in the neck, there are other offsets in front of the trachea to communicate with the cardiac plexus. These branches come from the trunk and the recurrent branch of the nerve on the right side, but they are supplied by the recurrent nerve alone on the left side.

cardiac  
branches  
in the  
thorax ;

The termination of the lower *cervical cardiac branch* of each nerve (p. 116.) may now be seen. The branch of the right vagus lies by the side of the innominate artery, and joins a cardiac nerve of the sympathetic from the neck ; but the branch of the left vagus crosses over the arch of the aorta, and ends in the superficial cardiac plexus.

lower  
cardiac  
branch  
of the  
neck ;

3. *Pulmonary branches*.— There are two sets of branches for the lung, one to the anterior and the other to the posterior aspect of the root.

Pulmon-  
ary  
branch-  
es.

a. The anterior branches are two or three in number, and of small size, and communicate with filaments of the sympathetic on the pulmonary artery, to form the anterior pulmonary plexus. These nerves are best seen on the left side.

Small  
anterior.

b. The posterior branches are the largest and much the most numerous, and are obtained by the splitting of the trunk of the nerve after it has become flattened. Forming a plexiform arrangement (posterior pulmonary plexus) behind the root of the lung, these nerves are joined by filaments from the third and fourth ganglia of the knotted cord of the sympathetic, and are conveyed into the interior of the lung on the divisions of the air tube.

Large  
poste-  
rior  
  
form a  
plexus.

Œso-  
phageal  
branches

form a  
plexus.

Part of  
the sym-  
pathetic  
in tho-  
rax con-  
sists of

a gangli-  
ated  
cord,

and a  
central  
cardiac  
plexus.

Dissec-  
tion of  
the  
plexus.

To find  
the right  
part.

To ex-  
pose the  
left part.

4. *Œsophageal branches* are furnished to the gullet all along the thorax, but in greatest abundance in the lower half. Below the root of the lung the branches of the pneumo-gastric nerves surround the œsophagus with a network, which has been named *plexus gulæ*.

**SYMPATHETIC NERVE.**—In the thorax the sympathetic nerve consists, as in the abdomen, of a knotted cord along each side of the spinal column, which communicates with the spinal nerves: and of a large prevertebral or cardiac plexus, which distributes branches to the viscera, viz. to the heart and the lungs.

The gangliated cord will be seen in a future stage of the dissection, after the heart and the lungs have been removed.

The *cardiac plexus* lies at the base of the heart, around the great bloodvessels. A part of this network, the superficial cardiac plexus, has been already described (p. 350.). The remaining part, or the deep cardiac plexus, will be found beneath the arch of the aorta by means of the following dissection:—

**Dissection.**—The cardiac plexus has been interfered with by the previous examination of the heart, but, by following the directions now given, the student will obtain a knowledge of the disposition of the nerves, and will be able to make a complete dissection of them when the opportunity offers.

The arch of the aorta is to be cut across with care, close above the pulmonary artery, and to be drawn well over to the left side: next, the descending cava is to be divided above the entrance of the vena azygos, and its lower part thrown down. By the removal of some cellular membrane and lymphatic glands, the right part of the plexus, in which the cervical cardiac branches of the sympathetic and pneumo-gastric nerves of the right side are united, will be seen in front of the trachea, above the right branch of the pulmonary artery. The offsets to the heart should be followed downwards on the trunk of the pulmonary artery; and those to the right lung should be traced along the branch of that artery.

To lay bare the part of the plexus into which the cervical branches of the sympathetic and vagus nerves of the left



side of the body enter, the arch may be cut through a second time, to the left of the junction of the ligamentum arteriosum with it; and that ligament is to be divided, so as to allow the transverse part of the arch to be turned upwards with the great vessels attached to it. The lymphatic glands and the cellular tissue are to be cleared away, as on the opposite side, from the nerves; and the nerves are to be followed downwards to the heart, chiefly to the posterior coronary plexus.

In the *deep cardiac plexus* are united the several cardiac nerves derived from the ganglia of the sympathetic in the neck, except the highest nerve of the left side; and in it are also collected all the cardiac branches of the vagus nerve both in the neck and the chest, with the exception of its lowest cervical cardiac branch of the left side. This large centre is situate between the trachea and the arch of the aorta, above the branches of the pulmonary artery; and from it nerves are furnished to the heart and the lungs. The several nerves entering the plexus are not intermingled in a ganglionic mass in front of the trachea; but those of the right side unite together on the corresponding part of the air tube, and those of the left half of the neck have a like disposition on their side.

Nerves entering the deep cardiac plexus.

Its situation;

is formed of two parts, right and left.

a. The *right* part of the plexus is above the right branch of the pulmonary artery, and receives the nerves of the right side, viz. the cardiac nerves of the sympathetic in the neck, the cardiac branches of the trunk of the vagus, both in the neck and chest, and the cardiac offsets of its recurrent branch. The branches of this half of the plexus are distributed mostly to the right side of the heart. From its lower end cardiac nerves pass downwards before and behind the right branch of the pulmonary artery. Those in front of that vessel run on the trunk of the pulmonary artery nearly to the heart, where they send a few twigs behind the vessel, to join the plexus on the posterior coronary artery; and lastly, they appear between the aorta and the pulmonary artery, to end in the anterior coronary plexus (p. 350.). The other nerves, those that are behind the branch of the pulmonary artery, supply the right auricle of the heart. Offsets are also sent laterally on the branch of that artery to the nerves of the root of the lung.

Right part how formed.

Branches are distributed to the heart

in the anterior coronary plexus.

A few go to root of lung.

b. The *left* half of the plexus is close to the ligamentum arteriosum, and rather on the left of the trachea. In it are collected the cardiac nerves of the sympathetic cord of the left side of the neck, except the highest, and in addition it has numerous and large

Left part; nerves entering it.

Offsets  
descend  
to left  
coronary  
plexus

branches of the left recurrent nerve of the vagus. Nerves descend from it around the left branch of the pulmonary artery to the trunk of that vessel, on which they are continued to the heart; and after supplying nerves to the left auricle, they terminate in the bundle of nerves of the posterior coronary plexus (p. 350.). A considerable offset is directed forwards to the superficial cardiac plexus by the side of the ligamentum arteriosum; and some nerves reach the anterior pulmonary plexus by passing along the branch of the artery to the lung.

Other  
cardiac  
nerves  
from the  
neck.

The *cardiac branches* of the gangliated cord of the sympathetic nerve in the neck (p. 118.), are now seen at their termination in the thorax. The nerves enter the chest on each side, over or beneath the subclavian artery, and join in the deep cardiac plexus, with one exception in the left superficial cardiac branch.

All on  
the right  
side  
enter  
deep  
plexus.

*On the right side.* — Though usually three in number, there may be but two cardiac nerves on this side, for the highest nerve is sometimes blended with one of the other two. The middle and inferior nerves pass beneath the subclavian artery to the right half of the deep cardiac plexus. All three communicate with the branches of the recurrent laryngeal nerve of the vagus at the root of the neck, or in the upper part of the thorax, as well as with one another.

On left  
one  
enters  
super-  
ficial,  
others  
deep  
plexus.

*On the left side* the superficial or highest cardiac nerve passes for the most part over the arch of the aorta, and ends in the superficial cardiac plexus, but it may give a branch beneath the arch to the deep plexus. Only one other large nerve may be seen entering the left side of the deep cardiac plexus, for oftentimes the middle cardiac throws itself into the lower cardiac nerve.

#### THE TRACHEA AND THE LUNG.

To see  
the  
trachea  
and its  
divi-  
sions.

*Dissection.* — To see the bronchi, or the divisions of the air tube, in the root of the lung, it will be necessary to remove the pulmonary artery and its branches, together with the pulmonary veins. When the transverse part of the arch of the aorta, which has been already cut through, is turned to one side, the dissector will be able to clear away the bronchial glands, the nerves, and the cellular membrane from the part of the trachea in the thorax, and from the branches into which it bifurcates.

The TRACHEA, or the air tube, reaches from the larynx to the lungs, and lies on the front of the spinal column. The tube begins at the lower part of the larynx, opposite the fifth cervical vertebra; and ends at the third dorsal vertebra\*, by dividing into two pieces (bronchi), one for each lung. Its connections in the neck are described at p. 125., and its structure at p. 174. The part in the thorax remains to be studied.

Trachea  
lies in  
the neck,

and in  
the  
thorax,  
where it  
ends in  
bronchi.

In the thorax the trachea is situate, with the great vessels, in the space between the pleural bags. Here it is covered by the arch of the aorta, by the innominate and left carotid arteries, and by the cardiac plexus of nerves; and superficial to the last arteries is the left innominate vein. Behind the air tube is the œsophagus, but this is slightly inclined to the left near the arch of the aorta. On the right side is the vagus, with the innominate artery, for a short distance, after this has passed over the trachea; and on the left side is the vagus with its recurrent branch.

Its con-  
nections  
in the  
thorax.

The *bronchi*, or the divisions of the air tube, are contained in the root of the lung, where they are surrounded by vessels, glands, and nerves. Near the lung each is divided into as many primary pieces as there are lobes to that organ. In their structure and form the bronchi resemble the windpipe, for they are round and cartilaginous in front, but flat, and muscular and membranous behind. Their position behind the other pulmonary vessels has been described at page 343., but the peculiarities of each are now to be noticed.

Bronchi  
lie in the  
roots of  
the  
lungs;

are like  
the  
trachea  
in form.

The *right* branch is about an inch in length, and is larger than the left; it passes outwards on a level with the fourth dorsal vertebra, and is placed above the right pulmonary artery: the vena azygos arches over it. The *left* branch is about two inches long. It is directed obliquely downwards through the arch of the aorta, and joins the root of the left lung, at a spot a vertebra lower than on the opposite side. In this course the tube lies on the œsophagus and the thoracic duct, and on the descending aorta; it is at first below the level of the corresponding pulmonary artery.

The  
right  
differs  
from the  
left  
branch  
in  
length,

course,  
and con-  
nections.

\* The place of its bifurcation is sometimes opposite the fifth dorsal vertebra.

Remove  
the  
lungs to  
examine  
them.

*Dissection.*—The lungs are next to be removed from the body in order that their physical characters and the structure may be learnt. Those bodies will be detached as soon as the vessels of the root are cut through. Next, the remains of the heart and pericardium are to be taken away. To effect their removal the inferior cava is to be divided, and the pericardium to be detached from the surface of the diaphragm; and in doing this, some care should be taken by the dissector not to injure the parts contained in the interpleural space in front of the spine.

Surface  
is  
smooth;  
is mark-  
ed by  
lobules

**PHYSICAL CHARACTERS OF THE LUNG.**—The surface of the lung is smooth and shining, in consequence of its pleural investment. Through the serous covering the mass of the lung may be seen to be divided by cellular septa, and by dark spots or sometimes lines, into small irregularly sized pieces or lobules. On looking closely at the pulmonary substance, especially at a thin margin, the texture will be perceived to be spongy, or composed of minute cells.

and  
small  
cells.

Colour  
varies  
with  
age.

The tint of the lung varies with age. In infancy the colour is a pale red; but in the adult the texture becomes grayish in colour, and presents here and there dark gray spots or lines, whose colour deepens with increasing age, and becomes even black in old people. From the position of the body after death, the colour of the posterior border may be of a bluish black shade.

Acciden-  
tal co-  
lour.

Consist-  
ence.

To the touch the lung is soft and yielding, and on a section being made into it, the pulmonary substance will appear porous and spongy; but the lung which is deprived of its air by pressure has a tough leathery feel. In the ordinary condition of the lung, slight pressure with the thumb and finger drives the air from its containing cells through the pulmonary structure, and produces the noise known as crepitation. If the lung contains serum, a frothy red fluid will run out when it is cut. The texture of the lung is very elastic; this elasticity causing the organ both to diminish greatly when the thorax is opened, and to expel air that may be blown into it.

Crepita-  
tion,

and elas-  
ticity of  
the pul-  
monary  
texture.

Specific  
gravity,

The specific gravity of the lung varies with the conditions of dilatation and collapse, or of infiltration with fluid. When the pulmonary tissue is free from fluid, and filled with air it floats in water; but when it is quite deprived of



air it is slightly heavier than water, and sinks in that fluid. The weight of the lung is influenced greatly by the quantity of fluid or other material contained in its texture; ordinarily it varies from eighteen to twenty-one ounces, and the right lung is about two ounces heavier than the left. In the male the lungs are larger, and slightly heavier than in the female.

*Dissection.*—By tracing the large branches of the bronchi, and the bloodvessels and nerves into the lung, their mode of branching will be apparent; and by inflating a part of the lung, the cellular structure may be seen. But the arrangement of the air cells about their tube, and that of the different vessels cannot be ascertained without injections, and the use of a microscope.

STRUCTURE OF THE LUNG.—The spongy pulmonary structure consists of minute cells, in which the smallest branches of the air tube terminate; and the mass of the lung is formed by the collection of those cells into small groups or lobules, and by the aggregation of these into larger masses or lobes. Each lobule is distinct from the surrounding ones, and is furnished with its air tube and nerves, and with its own set of vessels concerned in both its function and nutrition. The constituents of the lung are united by a serous covering, which is prolonged continuously over the surface, and by a subserous cellular coat, which penetrates into the interior, subdividing it into pieces. These several parts are examined more in detail below.

*Serous and subserous coverings.*—The coat derived from the pleura is thin and transparent, and forms an entire capsule for the lung, except at the root, where the vessels enter. The subserous cellular layer contains fibres of elastic tissue, and not only covers the surface, but extends inwards, establishing the division of the mass into lobules: where it separates the lobules it is named interlobular cellular tissue, and is there free from fat.

*Bronchial branches in the lung.*—When a bronchus is followed into the pulmonary structure, it is found to divide generally in a binary order, and to diminish in size at each subdivision, until one terminal offset appertains to a lobule. In the lobule, the tube has a diameter of  $\frac{1}{30}$  to  $\frac{1}{30}$ th of an

till they end in cells. inch. When this last degree of diminution is arrived at, the tubes give origin to the air cells.

Difference in large and small tubes in structure and in form. The larger bronchial branches have the same constituent parts as the trachea, only these are somewhat differently arranged; and they are round in the lung, instead of being hemispherical as in the trachea. The smallest branches, and the air cells, want some of the common structures; and those from which the cells spring are irregular in shape, appearing to be spaces amongst the cells rather than tubes with continuous walls.

Constituents of the air tube in the lung. *Changes in the elements of the bronchi.*—The modifications which the elementary pieces of the air tube undergo in the bronchial divisions and in the air cells are the following:—The *pieces of cartilage*, which are regularly arranged in a line in the trachea, become broken up in the bronchial tubes, and scattered over the wall as irregular fragments.

Pieces of cartilage. Becoming thinner and smaller as the subdivision of the air tube proceeds, they at last disappear, and are absent from the terminal branches.

Fibrous and elastic tissue. The *fibrous* and *elastic* tissues of the bronchial tubes are continued even to the air cells; but in the small cell-bearing branches, the bundles of elastic tissue are diffused, and the two textures, much diminished in strength, are blended together to form the parietal structure.

Muscular fibres. The *muscular fibres*, that exist only at the back of the trachea, are diffused over the inner surface of the bronchi, where they have an annular arrangement, and extend along the air tube beyond the limit of the pieces of cartilage,

Mucous membrane. but they cease where the cells begin to be formed. The *mucous membrane* becomes thinner as it extends onwards along the air tube, and is finally continued to the cells, where it is transparent. Its ciliated columnar epithelium is changed for nucleated scaly or pavemental in the air cells.

Lobules, how formed. *Lobules and lobes.*—A lobule is a cluster of air cells around a terminal branch of the air tube. Varying in size and shape, the lobule is invested by cellular tissue, and possesses its own offset of the air tube, as well as distinct branches of vessels and nerves.

Lobes. The larger masses of the lung, viz. lobes, are produced by the aggregation of the lobules.

Nature and form of the air cells; The *air cells* are the little sacs or dilatations in which the smallest branches of the air tube terminate. They are poly-

hedral in form, except on the surface, and are distinct one from another, save through the channel of the air passage. The cells are clustered in groups around the terminal division of the air tube, and are situate both along the sides and at the extremity of the passage, with which they communicate by large orifices. In size, these small cells vary from  $\frac{1}{200}$  to  $\frac{1}{70}$ th of an inch across, but they are larger on the surface and at the edges than in the deeper parts of the lung. The cell wall is formed by fibrous, with some scattered fibres of elastic tissue, and is lined by a transparent mucous membrane possessing scaly epithelium.\* Beneath the mucous lining is a network of the pulmonary vessels.

*Vessels of the lung.*—Two sets of vessels are furnished to the lung, one being concerned in its function, the other in its nutrition. The vessels that convey blood to the lung to be aërated, or that carry the same away after it has been subjected to the respiratory process, are named pulmonary; whilst the vessels connected with the nutrition of the structure are called bronchial.

*a. The pulmonary artery* after entering the lung, divides like the bronchus which it accompanies to the lobule. At the lobule the arterial branch is minutely subdivided and its ramifications, entering the interlobular fissures, end in a capillary network in the wall of the air cells, beneath the mucous lining. The vascular circle around one cell communicates with the contiguous ones. The *pulmonary veins* begin in the arterial network before mentioned, and the twigs issuing from the several lobules are united in larger tubes, which, in their course to the root of the lung, are not generally located with the arteries and the bronchi. Although the small lobular branches of the arteries remain separate from one another, the corresponding veins anastomose together.

*b. The bronchial arteries* enter the lung on the air tube, and supply offsets to those tubes and the contiguous bronchial glands, to the large bloodvessels, and to the interlobular cellular tissue of the lung. The *bronchial vein* begins by roots corresponding to the branches of the artery, except in the smallest divisions of the air tubes, the capillaries of which communicate with the pulmonary vessels—most probably the arteries.

*Nerves and lymphatics.*—The lung receives *nerves* from the vagus and the sympathetic, and the offsets follow the divisions of the air

\* Some excellent observers deny the existence of an epithelial mucous lining to the cells.

Lym-  
phatics. tube. Remak describes small ganglia on the sympathetic filaments. The *lymphatics* of the lung are both superficial and deep, and enter the bronchial glands at the root of the lung.

#### PARTS IN FRONT OF THE SPINE AND THE CORD OF THE SYMPATHETIC.

In front of the spinal column are the several parts enumerated as lying in the interpleural space of the posterior half of the mediastinum, viz. the aorta, vena azygos, thoracic duct, and œsophagus.

Dissec-  
tion of  
the parts  
above  
men-  
tioned, *Dissection.*—The small thoracic duct should first be found near the diaphragm, and on the right of the aorta: this slender vessel may be injected with tallow. Next, the cellular membrane is to be cleared away from the different parts before mentioned, and the thoracic duct to be followed upwards beneath the arch of the aorta and along the œsophagus, till it leaves the upper aperture of the thorax. The azygos or intercostal veins, one on the right, and two on the left of the aorta, should likewise be dissected.

and of  
sympa-  
thetic. After raising the pleura from the inner surface of the thorax, the gangliated cord of the sympathetic nerve will be seen lying along the side of the spinal column, over the heads of the ribs. Branches should be followed outwards from the ganglia to the intercostal nerves, and others should be traced inwards over the bodies of the vertebræ to form the three trunks of the splanchnic nerves.

Thora-  
cic aorta.  
Extent,  
  
course,  
  
and con-  
nections. The THORACIC AORTA is the part of the great systemic vessel, which is above the diaphragm. Its extent is from the lower border of the third dorsal vertebra (the left side), where the arch ceases, to the front of the last dorsal vertebra. Contained in the interpleural space, in front of the spine, the vessel is rather arched in its course, lying at its upper part on the left, but at its lower part on the front of the spine, so that the resulting curve has its convexity turned to the left. In front of the vessel is the root of the left lung with the pericardium. On the left side, in all its length, it is covered by the pleura; and on the right side are the œsophagus and the thoracic duct, but near the diaphragm the former is placed over the aorta. Beneath the vessel are the vertebræ and the smaller azygos vein.

Branch-  
es. The *branches* of the vessel are distributed to the sur-



rounding parts, and are named from their destination, viz. bronchial, pericardial, œsophageal, mediastinal, and intercostal.

1. The *bronchial arteries* supply the structure of the lungs, and arise from the front of the aorta, but their number and place of origin are liable to vary. These vessels adhere to the posterior part of the bronchial tubes, and so enter the interior of the lung, in which they ramify (p. 379.); they give some twigs to the bronchial glands and the œsophagus.

Arteries  
of the  
lung.

Distribution.

a. The artery of the right lung arises either in common with one of the left bronchial arteries (superior), or from the first intercostal artery of the right side.

One  
right,

b. For the left lung there are two arteries (superior and inferior), that arise from the aorta at a distance one from another.

two left.

*Bronchial veins.*—One vein issues from the root of each lung, to end in the following manner :—the right one joins the larger azygos vein ; and the left ends in the superior intercostal vein of its own side.

Vein of  
the lung.

2. The *pericardial branches* are some irregular twigs that are furnished to the posterior part of the cardiac covering.

Pericardial  
branches.

3. *Æsophageal branches* arise at different points of the aorta, and are four or five in number. Ramifying in the structure of the gullet, these vessels anastomose with one another ; above, they communicate with branches of the inferior thyroid artery near the pharynx, and below, with twigs of the coronary artery of the stomach.

Æsophageal  
branches.

4. Small *mediastinal branches* (posterior) supply the cellular tissue and the glands in the posterior part of the interpleural space.

Mediastinal  
branches.

5. The *intercostal arteries* are commonly ten or nine in number on each side, and are furnished to the same number of the lower intercostal spaces. To the other one or two upper spaces branches are supplied from the intercostal artery of the subclavian trunk. These small vessels arise from the posterior part of the aorta, and run outwards on the vertebræ, and beneath the cord of the sympathetic nerve, to the intercostal spaces, where each divides into an anterior and a posterior branch. In this course the upper branches have a somewhat oblique, and the lower a transverse direction. As the aorta lies on the left of the spine, the right

Intercostal  
arteries.

Number.

Direction to  
the intercostal  
spaces.

Right,  
longest.

branches are the longest, and pass beneath the œsophagus, the thoracic duct, and the vena azygos major; they supply many twigs to the bodies of the vertebræ on which they lie.

The anterior branch occupies intercostal space

*a.* The *anterior branch* is the continuation of the common trunk in direction and size. At first this artery lies in the centre of the intercostal space, beneath the pleura and a fascia prolonged backwards from the internal intercostal muscle, and resting on the external intercostal muscular layer. But near the angle of the rib it ascends to the upper limit of the space, and then continues onwards between the intercostal strata nearly to the anterior third of the thoracic wall, where it ends in two branches that anastomose with the intercostal arteries of the internal mammary (p. 263.).

with nerve and vein.

Accompanying the artery are the intercostal nerve and vein,—the vein being commonly above, and the nerve below it; but in the upper spaces the nerve is at first higher than the artery, though it soon takes its place below that vessel. Branches are furnished to the layers of intercostal muscles and to the ribs: about the centre (from front to back) of the intercostal space a superficial twig accompanies the cutaneous nerve.

Offsets.

Anastomoses.

The upper artery of the set anastomoses with the superior intercostal branch of the subclavian artery; and those below the true ribs enter the abdominal wall, and anastomose in it with the arteries of that part.

Posterior branch turns to the back.

*b.* The *posterior branch* turns backwards between the vertebra and the ascending costo-transverse ligament, and is distributed in the back. As it passes by the intervertebral foramen it furnishes a small spinal branch to the vertebræ and the spinal cord.—(See VESSELS OF THE SPINAL CORD.)

Intercostal vein.

The *intercostal vein* closely resembles the artery in its course and branching. Near the head of the rib it receives a contributing dorsal branch, and then joins the azygos vein.

Superior intercostal artery is derived from subclavian.

The *superior intercostal artery* of the subclavian trunk is referred to in the dissection of the neck (p. 74.). Descending over the neck of the first rib, external to the ganglion of the sympathetic, it supplies a branch to the first intercostal space: continuing to the second space, which it may supply in like manner, it ends by anastomosing with the upper aortic intercostal branch. Each intercostal offset from it divides into an anterior and a posterior branch, like the arteries from the aorta.

Supplies one or two spaces.

The vein on the

The *vein* corresponding to the artery is differently disposed on the two sides. On the right it opens into the subclavian

or the innominate vein. On the left side the superior intercostal vein is formed by branches from the two or three highest spaces; it is joined by the left bronchial vein, and ends in the left innominate vein, after crossing the arch of the aorta.

The PREVETEBRAL OR AZYGOS VEINS are two in number, large and small, and receive branches corresponding to the offsets furnished by the thoracic aorta. By means of the larger vein, the inferior cava communicates with the superior, so that blood may reach the heart from the lower part of the body or *vice versâ*, if one of the cavæ should be obliterated.

The *smaller* or left *azygos vein* (inferior) begins in the abdomen, in the lumbar veins of the left side of the vertebral column. Having entered the thorax along with the aorta, or through the crus of the diaphragm, the vein ascends on the left of the aorta as high as the seventh or eighth dorsal vertebra, and then crosses beneath that vessel and the thoracic duct to end in the larger or right vein. It receives the four or five lower intercostal veins of the left side, and some œsophageal and mediastinal veins.

Most commonly there is a second left azygos vein (superior Breschet), which is formed by offsets from the spaces between the superior intercostal and the highest branch of the small azygos vein. Receiving three or four branches, the trunk either joins the lower azygos, or crosses the spine to open separately into the larger vein.

The *larger* or right *azygos vein* begins in the lumbar veins on the right side of the spine, and its origin is described with the vessels of the abdomen. It enters the thorax through the aortic opening of the diaphragm, and ascends on the right side of the thoracic duct, over the intercostal arteries and the bodies of the vertebræ. Opposite the third intercostal space, the vein arches forwards above the root of the right lung, and enters the superior cava as this vessel pierces the pericardium. Its valves are very incomplete, so that the intraspinal and intercostal veins may be injected through it.

*Branches.*—In this vein are collected the intercostals of the right side below the upper two spaces; some of the intercostals of the left side of the thorax, by means of the

right  
and on  
left side.

Two  
azygos  
veins.

Small, or  
left,

begins in  
abdomen,

ends in  
larger  
azygos.

Branches.

There  
may be  
another  
azygos  
vein.

Large  
or right  
azygos  
is on  
right  
side of  
spine,

and joins  
superior  
cava.

Branches  
joining it.

left azygos veins ; some œsophageal, mediastinal, and vertebral veins, and the right bronchial vein.

Œsophagus is partly in neck

The ŒSOPHAGUS is a hollow muscular tube which extends from the pharynx to the stomach. The cervical part of the tube has been described at page 126., and the thoracic part is now to be examined.

and partly in the thorax, where it lies in front of the spine, passes through diaphragm.

Parts covering it,

on the sides,

and beneath.

Entering the thorax rather to the left of the middle line, the gullet is directed inwards beneath the arch of the aorta, and reaches the centre of the spine about the fourth or fifth dorsal vertebra. From that spot it is continued through the greater part of the interpleural space on the right of the aorta, and superficial to the other contiguous bodies ; but at the lower part of the thorax, it is again inclined to the left, over the aorta, to gain the œsophageal opening of the diaphragm. As far as the arch of the aorta the œsophagus lies beneath the trachea, though it is inclined somewhat to the left of the air tube ; but beyond the arch it is crossed by the left bronchus, and is concealed by the pericardium, down to the diaphragm. In this extent the tube is covered on the sides by the pleuræ, and lies, below the arch, on the left of the aorta. At the upper part of the thorax the œsophagus will be found to rest on the longus colli muscle and the vertebræ ; but below the arch of the aorta it is separated from the spine by the intercostal vessels, and lastly it lies on the aorta. Below the situation of the bronchus the pneumogastric nerves surround the œsophagus with their branches, and above the same spot the thoracic duct will be found to the left of the tube.

Three coats are in it.

*Structure.*—If a piece of the middle of the gullet be removed and distended with cotton wool, it will be found to consist of a muscular, a cellular, and a mucous coat.

A muscular coat.

*a.* The *muscular coat* is thick and strong, and consists of two layers of fibres ; the external of these is longitudinal, and the internal circular in direction, like the muscular tunic of the other parts of the alimentary tube. In the upper third of the œsophagus the fibres are red, and have the striped character ; but they gradually change, so that at the lower end they are pale, and are mostly of the unstriped kind.

of external longitudinal

The *external layer* is formed of parallel longitudinal fibres, which form an entire covering, and end below on the



stomach. The fibres begin by longitudinal bands opposite the cricoid cartilage (p. 136.).

The *internal layer* of circular fibres is continuous above with the fibres of the pharynx; these are more oblique at the middle than at either end of the œsophagus. and internal circular fibres.

*b.* The *cellular layer* is between the muscular and mucous coats, and attaches one to the other loosely. Cellular coat.

*c.* The *mucous coat* or lining will be seen on cutting open the tube to be reddish in colour above, but pale below, and of some thickness. It is very loosely connected with the muscular coat, and is thrown into longitudinal folds when the œsophagus is contracted. Lining the interior is a thick layer of scaly epithelium, and the surface is studded with minute papillæ. Mucous coat.

Some *compound glands* (œsophageal) are scattered along the tube; and at the lower part of the gullet they form a ring (cardiac glands) close to the stomach. Some glands.

LYMPHATICS OF THE THORAX.—In the thorax there are lymphatic vessels both of the wall and the viscera, which enter collections of glands in certain positions, and end in either the one or the other of the two lymphatic ducts. Besides these, the large thoracic duct traverses the thorax in its course from the abdomen to the neck. In the thorax, lymphatic glands and duct.

*a. Lymphatic glands.*—Along the course of the internal mammary artery is a chain of *sternal* or mediastinal glands, which receive lymphatics from the front of the chest, the thymus gland, the pericardium, and the upper surfaces of the diaphragm and liver. On each side of the spine, near the heads of the ribs as well as between the intercostal muscles, is a set of *intercostal glands*, that receives the lymphatics of the posterior wall of the thorax. At the division and along the trachea are numerous *bronchial glands*, through which the lymphatics of the lung pass. And beneath the arch of the aorta are a few *cardiac glands*, which receive the lymphatics of the heart. Along the side of the aorta and œsophagus is a chain of *œsophageal glands*, which are joined by the lymphatics of the œsophagus, and communicate with those of the lungs. Several sets of glands, into which the lymphatics are collected.

*b.* The *thoracic duct* is the great channel by which the lymphatic and lacteal fluid of all the lower half of the body, and that of the left side of the upper half of the body, is Thoracic duct

begins in the abdomen and ends in neck. conveyed to the blood. The duct begins in the abdomen in an enlargement (chyli receptaculum), and ends in the left subclavian vein of the neck. It is from eighteen to twenty inches in length, and is contained in the thorax, except at its origin and termination. It has the undermentioned connections :—Entering the cavity on the right side of the aorta and through the same opening, the duct ascends on the right of that vessel, between it and the vena azygos, as high as the arch. Opposite the second dorsal vertebra it passes beneath the arch of the aorta and the left subclavian artery, and is applied to the left side of the œsophagus, by which it is conducted to the neck. Lastly, at the lower part of the neck, the duct arches outwards, as before described (p. 123.), to open into the left subclavian vein. In this course the tube is oftentimes divided in two, which unite again, or it may even form a plexus; and near its termination it is generally branched. It is provided with valves, like a vein, at intervals, and these are in greater number at the upper than at the lower part. Occasionally the duct may be found on the left instead of the right side of the aorta.

Connections in the thorax.

May be divided.

Is furnished with valves.

Receives lymphatics.

Right duct

is in the neck.

It receives lymphatics of the arm and of the thorax.

Their structure

*Branches.*—In the thorax the duct receives the lymphatics of the left half of the wall of the cavity, viz. from the sternal and intercostal glands; also, the lymphatics of the left lung, those of the left side of the heart, and those of the trachea and œsophagus.

*c.* The *right lymphatic* duct, though not in the thorax, is mainly formed by the large branches received from the viscera in that cavity. It is a short trunk at the lower part of the neck, which is about half an inch in length, and opens into the angle of union of the subclavian and jugular veins of the same side (p. 75.). Its opening is guarded by valves.

*Branches.*—Into this trunk the lymphatics of the right upper limb, and the right side of the head and neck pour their contents. In addition, the lymphatics of the right side of the chest, those of the right lung and the right side of the heart, and some from the right lobe of the liver, after passing through their respective glands, unite into a few large trunks that ascend beneath the innominate vein to reach the duct in the neck.

*Structure of the ducts.*—The wall of these tubes resembles in its structure that of the blood vessels :—it has an external

stratum of areolar tissue ; an inner lining of thin nucleated like blood epithelium ; and a middle coat formed chiefly of circular vessels. fibres, like those in the blood vessels.

**CORD OF THE SYMPATHETIC NERVE.** — The thoracic part Thoracic cord of sympathetic of the gangliated cord of the sympathetic nerve lies on each side of the spinal column, and is placed over the heads of the ribs and the intercostal vessels. The ganglia present on it has twelve ganglia, are usually twelve, one being opposite each dorsal nerve, but this number varies much : of these, the upper one is the largest ; and the last two are rather anterior to the line of the others, being situate on the side of the bodies of the corresponding vertebræ. In the chest the sympathetic nerve is covered by the pleura, and it is continuous above and below and is covered by pleura. with the cord in the neck and the abdomen.

Each ganglion furnishes external branches to communicate with the spinal nerves, and internal or visceral branches. Branches

*Connecting branches.* — Two offsets pass outwards from each ganglion to join a spinal nerve (intercostal). In the to join the spinal nerves branches of communication both spinal and sympathetic nerve fibres are combined ; but one consists almost entirely of white, and the other nearly altogether of sympathetic nerve fibres.

The *internal branches* differ in size and distribution, according as they are derived from the upper or the lower six to supply viscera. ganglia.

The *branches* of the *upper six* are very small, and are distributed to the aorta, and the vertebræ and their ligaments. Mr. Swan describes a plexus in front of the spine, as formed by the union of the branches of opposite sides. From the third and fourth ganglia offsets enter the posterior pulmonary plexus. In the upper six ganglia offsets are small.

The *branches* of the *lower six* ganglia are larger and much whiter than the others, and are united together to form visceral nerves (splanchnic) of the abdomen. These splanchnic nerves are three in number (large, small, and smallest), and pierce the diaphragm to end in the solar or the renal plexus. In the lower six, large and white, and form three nerves.

*a.* The *great splanchnic nerve* is a large white cord, which Great splanchnic, arises by roots apparently from only four or five ganglia (sixth to the tenth), but its fibres may be traced upwards on the knotted cord as high as the third ganglion. The nerve which

ends in  
semi-  
lunar  
ganglion.

descends on the bodies of the vertebræ, pierces the fibres of the crus of the diaphragm, and ends in the semilunar ganglion of the abdomen.—(See NERVES OF THE ABDOMEN.)

At the lower part of the thorax the nerve may be divided into large bundles, and it may present a ganglion, or more than one, on its different bundles.

Small  
splanchnic

*b.* The *small splanchnic nerve* is formed by roots from the tenth and eleventh ganglia, or their intervening cord : and in the thorax it communicates sometimes with the great splanchnic nerve. It is transmitted inferiorly through the crus of the diaphragm, and enters the part of the solar plexus by the side of the celiac artery.

joins  
celiac  
plexus.

Smallest  
splanchnic  
ends in  
renal  
plexus.

*c.* The *smallest splanchnic nerve* begins in the last ganglion, and accompanies the other nerves through the diaphragm. In the abdomen it ends in the renal plexus. When this nerve is absent, its place is taken by a branch of the preceding nerve.

Position  
of parts  
in the  
upper  
aperture.

*Parts in the upper aperture of the thorax.* — The relative position of the several bodies that enter or leave the thorax by the upper opening may now be studied.

In mid-  
dle line.

In the middle line lie the trachea and the œsophagus, with the remains of the thymus gland. In front of those parts are the lower ends of the sterno-hyoid and sterno-thyroid muscles, and behind them is the longus colli muscle : between the two tubes is the recurrent nerve of the left side.

On each  
side.

On each side the bag of the pleura and the apex of the lung project into the neck ; and between the pleura and the trachea and œsophagus, are found the several vessels and nerves that pass from the thorax to the neck, or in the opposite direction. On both sides, there is the innominate vein with the phrenic and pneumo-gastric nerves, but farther back the objects on the two sides are different : — thus, on the right side, come the innominate artery and the cardiac nerves ; but on the left side, the left common carotid artery, the thoracic duct, and the left subclavian artery with the cardiac nerves. Lastly, altogether behind, on both sides, are the cord of the sympathetic, the first intercostal nerve, and the superior intercostal artery.

Partly  
the same  
on both  
sides,  
and partly  
not.

#### PARIETES OF THE THORAX.

Soft

Between the ribs, forming part of the wall of the thorax,



are the two layers of intercostal muscles, with the intervening nerves and arteries. At the base of the thorax is the diaphragm, which bounds the cavity in this direction. parts bounding the thorax,

**INTERCOSTAL MUSCLES.** — The anterior part of these muscles has been described with the wall of the thorax in the dissection of the upper limb (p. 261.). The posterior part of the same muscles may now be examined from the inner side. Inter-costal muscles.

The *internal intercostal muscle* is fixed to the inner margin of the ribs bounding the intercostal space. Beginning at the sternum, it reaches backwards only to the angle of the ribs in the middle spaces, but above and below the muscular fibres approach nearer the spine. Where the muscle ceases, a thin fascia is prolonged from it to the spine. The inner surface is lined by the pleura, and the opposite surface is in contact with the intercostal nerve and vessels. Inner layer reaches angle or head of the rib. Connections.

The *infra-costal muscles* are small slips of fleshy fibres, that are situate on the inner surface of the ribs, where the internal intercostals cease. Apparently part of the inner intercostals, they arise from the inner surface of one rib, and are attached below to the upper border and internal surface of the rib next succeeding. They are uncertain in number, but there may be nine: they are smaller above than below, and the upper and lower may pass over more than one space. Infra-costal, position, attachments, irregularities.

*External intercostal muscle.* — Between the posterior border of the internal muscle and the spine, when the fascia and the muscles above referred to have been removed, the external intercostal muscle will be seen. Its attachments are connected above and below with the margins of two contiguous ribs, and its fibres cross those of the internal muscular layer. Whilst this muscle extends backwards to the spinal column, it does not reach farther forwards than the cartilages of the ribs, as before seen (p. 261.). Outer layer extends back to head of the rib.

*Dissection.* — In a few spaces the internal intercostal muscle may be cut through, and the intercostal nerve and artery traced outwards. Trace nerves.

The **INTERCOSTAL NERVES** are the anterior primary branches of the dorsal nerves. In distribution they differ from the Inter-costal nerves

are not  
joined in  
a plexus.

other spinal nerves of the body, inasmuch as they course forwards almost horizontally to the middle line, without being united together in a plexus. Twelve in number they occupy the intercostal spaces, except the last, and this is below the twelfth rib. There is the following difference between the upper and the lower nerves, viz. that the upper six lie between the ribs in all their extent, and are confined to the wall of the thorax, whilst the lower six enter the abdominal wall where the ribs cease in front.

Upper  
six are  
in the  
spaces;  
lower six  
leave  
them in  
front.

Con-  
nec-  
tions  
with  
mus-  
cles;

At the posterior part of the chest the nerves are seen to lie at first between the pleura and the external intercostal muscle, with an artery and vein; but they soon enter between the two strata of the intercostal muscles, and extend forwards to the middle line of the body, as before said. Near the head of the rib each nerve is joined by filaments from the sympathetic. In its course it supplies branches to the intercostal muscles of the ribs; as well as cutaneous offsets to the surface, which are described in the dissections of the upper limb (p. 247.), and the wall of the abdomen.

with the  
sympa-  
thetic.  
Offsets.

Excep-  
tions in  
two first.

There are some deviations in the first and second nerves from the general arrangement above specified.

First  
nerve  
enters  
brachial  
plexus.

The *first nerve* ascends in front of the neck of the upper rib, and ends in the brachial plexus. Before it leaves the chest, it supplies a small branch to the first intercostal space; this extends forwards furnishing muscular offsets, and becomes cutaneous by the side of the sternum. But there is not any lateral cutaneous branch from this nerve, except in those cases in which the next nerve is not as large as usual.

Has not,  
usually,  
cutane-  
ous  
branch.

Second  
nerve.

The *second nerve* may extend a considerable way on the wall of the chest before entering between the intercostal muscles, and may ascend even to the first space. It is remarkable in having a very large lateral cutaneous branch (p. 247.). In front it ends like the others.

Form of  
upper  
surface  
of dia-  
phragm.

*Upper surface of the diaphragm.* — The anatomy of the diaphragmatic partition between the thorax and the abdomen will be specially described with the deep muscles of the latter cavity. The arch of the muscle towards the thorax has been before referred to (p. 237.): the centre of the arch is tendinous, but the sides are fleshy. In contact with the upper surface are the lungs, one on each side, and the

Parts in  
contact  
with it.

pericardium in the middle. In the muscle are the following apertures:—one for the œsophagus and the pneumogastric nerves, another for the vena cava, and a third for the aorta with the thoracic duct and the vena azygos. The phrenic vessels and nerves enter the upper surface, external to the pericardium; and the splanchnic and sympathetic nerves are transmitted to the abdomen through the posterior part.

*Directions.*—The dissector of the thorax now waits while the dissection of the back is made. Afterwards he is to examine the ligaments of the ribs, and those of the spine: a notice of these will be found in the following section.

## SECTION II.

### LIGAMENTS OF THE TRUNK.

THE ligaments connecting together the vertebræ, the ribs to the spinal column and the sternum, and the pieces of the sternum one to another, are described in this section.

*ARTICULATION OF THE RIBS.*—The rib is united to the vertebræ on the one side, and to the sternum on the other, by three sets of ligaments, viz. one between the head of the bone and the bodies of the vertebræ; a second from its neck and tubercle to the transverse processes of the vertebræ; and a third, for each true rib, between its cartilage and the sternum.

*Dissection.*—For the purpose of examining the ligaments between the head and neck of the rib and the vertebræ, take a piece of the spinal column with three or four ribs attached. After removing the intercostal muscles and the cellular membrane from the surface of the bones, the student will be able to define the following under-mentioned ligaments, as these pass to the spinal column and the transverse processes.

The ligaments attaching the costal cartilage to the rib and the sternum are to be dissected on the part of the anterior wall of the thorax that was removed in opening the thoracic cavity.

*A. Ligaments from the head of the rib.*—The head of the

of head  
of rib  
are

rib is received into a hollow on the side of the bodies of two contiguous vertebræ, except in the first, eleventh, and twelfth ribs; and the articulation is provided with two retaining ligaments—costo-vertebral and interarticular, and two synovial sacs.

costo-  
verte-  
bral or  
stellate,

The *costo-vertebral ligament*, which is also named *stellate* from its form, is composed of radiating fibres, and fixes the rib to two vertebræ. It consists of three sets of fibres:—the upper set, the largest, is attached to the body of the vertebra above the rib; the lower one descends to the inferior of the two vertebræ with which the head articulates; and the central part is united with the fibro-cartilage between those vertebræ.

inter-  
articu-  
lar

The *interarticular ligament* will be seen when the stellate ligament is divided. It is a short thin band, which is attached on one side to the ridge separating the articular surfaces on the head of the rib, and becomes blended by the other end with the interosseous substance between the vertebræ. In the first, eleventh, and twelfth ribs it is absent.

with two  
sacs.

*Synovial sacs*.—There are two sacs in the articulation, one on each side of the interarticular ligament, except in the three ribs before mentioned, where there is but one articular surface for each bone.

Liga-  
ments of  
neck of  
rib,

*B. Ligaments from the neck and tubercle of the rib*.—Three ligaments (costo-transverse) pass from the neck and tubercle of the rib to the transverse processes. And there is one synovial sac between the rib and its transverse process.

anterior  
costo-  
trans-  
verse.

The *anterior costo-transverse* ligament is larger and longer than the others, and ascends from the upper border of the neck of the rib to the lower edge of the transverse process of the upper of the two vertebræ with which the head of the rib is connected. It is wanting in the first and last ribs. Between this ligament and the vertebræ the posterior branches of the intercostal artery and dorsal nerve pass backwards.

Pos-  
terior  
costo-  
trans-  
verse

covers a

The *posterior costo-transverse* is placed at the posterior aspect of the rib. It is a short band of fibres between the tip of the transverse process of the lower of the two vertebræ with which the head articulates, and the rough part of the tubercle of the rib. If the fibres are divided, a *syno-*



*synovial membrane* will be found in the joint, but this is absent synovial sac. in the two lowest ribs.

The *middle* or *interosseous costo-transverse* is placed horizontally between the neck of the rib and the transverse process with which the tubercle articulates. It will be best seen by sawing horizontally through the rib and the transverse process. Its fibres are mixed with reddish cellular membrane.

C. *Ligaments from the cartilages of the ribs.*—The costal cartilages of the true ribs are united to the sternum by anterior and posterior ligaments, which cover a synovial membrane; and they are further joined externally to the bony part of the rib. Some of the lower cartilages touch, and are connected together by fibrous bands and synovial membrane.

a. In the *chondro-sternal articulation*, the cartilages of the true ribs are received into the depressions on the side of the sternum, and are fixed in position by surrounding fibres, but chiefly in front and behind, where they give rise to an *anterior* and a *posterior ligament*. Between the cartilage and the articular surface of the bone is a *synovial membrane*. A separate band of fibres passes between the cartilage of the seventh rib and the xiphoid cartilage, and is named *costo-xiphoid ligament*.

b. *Costal cartilage with the rib.*—The bony part of the rib is hollowed to receive the costal cartilage, and the two are united only by the investing membrane of the rib.

c. *One costal cartilage to another.*—The contiguous surfaces of the costal cartilages, from the sixth to the ninth, are connected by ligamentous fibres, and the articulations are provided with synovial membranes.

ARTICULATION OF THE PIECES OF THE STERNUM.—The upper piece of the sternum is connected to the lower by anterior and posterior longitudinal fibres, and between them is an intervening cartilage.

ARTICULATION OF THE VERTEBRÆ.—The several vertebræ composing the spinal column are united together by two sets of ligaments—one between the bodies, and the other between the processes of the bones.

These ligaments have a general resemblance along the spinal column, and one description will suffice for all except

for those between the first two vertebræ and the head, and those between the bones of the pelvis. The description of the special ligaments, thus excepted, will be found in the dissection of the neck (p. 179.) and in that of the ligaments of the pelvis.

How to  
see the  
several  
liga-  
ments.

*Dissection.*—After the dissection of the ligaments of the ribs, the same piece of the spinal column will serve for the ligaments of the bodies and the articular processes of the vertebræ. It is supposed that the spinal canal has been opened to examine the spinal cord, and that the posterior ligament of the bodies of the vertebræ is therefore laid bare, but if the canal should not be opened, the arches of the vertebræ must be sawn through close to the articular processes. The anterior ligament of the bodies will be prepared with very little trouble, by only removing the cellular tissue.

The remaining ligaments between the arches and spines of the bones may be defined on those pieces that have been taken away in opening the spinal canal.

The  
bodies  
are  
united  
by

A. *Ligaments of the bodies of the vertebræ.*—The bodies of the vertebræ are united by an anterior and a posterior common ligament, and by intervening pieces of fibro-cartilage.

Anterior  
common  
liga-  
ment,  
varies in  
width,

length,  
and at-  
tach-  
ment of  
its fibres,

The *anterior common ligament* is whiter and stronger than the posterior, and reaches from the atlas to the sacrum: it is widest opposite the lumbar vertebræ, and becomes narrower as it is traced upwards. Its fibres are longitudinal in direction, and consist of a superficial and a deep layer: by detaching the ligament, the superficial fibres will be seen to reach the length of three or more vertebræ, whilst the deep pass from bone to bone. At its attachment, a greater number of the fibres are found to be connected with the intervertebral fibro-cartilages than with the bones; and more are fixed to the margins than to the centre of the body of a vertebra. Its outline is uneven, for it is broader over the bodies of the vertebræ than on the intervertebral substance; and if the ligament be cut across at intervals it will be found to be thickest opposite the hollow part of the body of the vertebra.

and  
in thick-  
ness.

Pos-  
terior  
common  
liga-  
ment

The *posterior common ligament* is contained in the spinal canal, lying on the posterior aspect of the bodies of the vertebræ, and extends from the sacrum to the occipital bone.

This ligament is wide above, and diminishes in size downwards, just the opposite of the anterior: in the neck it is loose, and extends all across the bodies of the vertebræ, whilst in the loins it is only a thin narrow band. Opposite the dorsal and lumbar intervertebral substance it is wider than at the centre of the body of the vertebræ, and sends off on each side a pointed process to be attached to the pedicle of the neural arch, so that the margins are zigzag or dentate in those regions of the spine. Its fibres are superficial and deep as in the anterior ligament, and are more closely united with the intervertebral substance than with the bone. One surface of the ligament is in contact with the dura mater; and between the opposite surface and the vertebræ are the large veins issuing from the bones.

is wide  
at parts;

attach-  
ment  
and

connec-  
tions.

*Dissection.*—To see the intervertebral substance, the anterior and posterior common ligaments must be taken away. One vertebra should be detached from the intervening fibro-cartilage to obtain a horizontal view of it; and two other vertebræ should be sawn vertically to see the difference in the consistence, and the arrangement of the laminae.

To see  
the in-  
terver-  
tebral  
sub-  
stance.

The *intervertebral substance* is placed between the contiguous surfaces of the bodies of the vertebræ, from the axis to the sacrum. Taking the shape of the vertebræ it forms an almost circular disc between those bones; and it is connected, in front and behind, with the anterior and posterior common ligaments, and, on the side, with the stellate ligaments of the heads of the ribs. These masses are thicker between the lumbar and cervical, than between the dorsal vertebræ; and where the spinal column is arched forwards, as in the loins and neck, they are deepest at the anterior edge.

Inter-  
vertebral  
sub-  
stance  
has the  
shape of  
the  
bones,

and gives  
some  
curves to  
the  
spine.

By means of the dissections before made, the intervertebral substance may be observed to consist of two distinct parts; an external, firm and laminar, and an internal, soft and elastic.

Consti-  
tuent  
parts;

The outer laminar part forms more than half of the disc, and is composed of a series of plates of fibro-cartilage, alternating with strata of fibrous tissue. The strata are arranged in layers one within another, like the scales of an onion, and are connected by their edges to the bodies of the vertebræ; but all have not a vertical position between the vertebræ, for

the outer  
formed  
of lami-  
næ;  
how ar-  
ranged;

not ver-  
tical;

the external pieces are bent, so that the convexity is towards the surface, and the internal have the convexity towards the centre of the disc. The laminæ of the fibro-cartilage form complete rings less frequently than those composed of fibrous tissue. Each layer is constructed of oblique fibres, and the fibres of one layer are directed across those of another like the parts of the letter X. This disposition of the fibres will be best seen on the discs between the lumbar vertebræ; and it may be rendered evident by dissecting layer after layer.

their  
fibres  
cross.

Inner  
part

without  
marked  
strata;

construc-  
tion.

Cartilage  
covering  
bones.

Several  
liga-  
ments of  
the ver-  
tebral  
pro-  
cesses.

To the  
articular,  
are cap-  
sule and  
sac.

Those  
of the  
arches

The central portion of the disc is very soft and elastic, and projects when two vertebræ and the interposed mass are sawn through. It has a yellowish colour, and is deficient in the stratiform arrangement so conspicuous at the circumference. Towards the confines of the two portions of the intervertebral substance, there is still an alternating arrangement of fibrous tissue and fibro-cartilage, though the former is gradually diminishing; but towards the centre a loose fibro-cartilaginous material preponderates, and amongst it are spaces containing fluid.

The surfaces of the vertebræ in contact with the discs, have a cartilaginous covering. This may be seen by cutting the intervertebral substance from the bone. Over the centre of the osseous surface it forms a continuous layer, but towards the circumference it consists of separate pieces.

*B. Ligaments of the processes of the vertebræ.*—The several processes of the vertebræ have special uniting ligaments:—thus the articular processes are joined by a capsular ligament and a synovial membrane; the plates of the vertebræ are connected by yellow ligaments; the spinous processes have one band along the tip and another between them; and the transverse processes are provided with intervening bands of fibres.

*a. Ligaments of the articular processes.*—Between the articulating processes there is a moveable joint. The bones are covered with cartilage, and are surrounded by a loose capsular ligament of scattered fibres, which encloses a synovial membrane. In the cervical region of the spine, the capsular ligaments are larger and looser than in the dorsal or lumbar part.

*b. Ligaments of the arches.*—The *ligamenta subflava*, so named from their colour, are situate between the plates or



arches of the vertebræ, and close the spinal canal behind. In the interval between the arches of two continuous vertebræ, are two somewhat square ligaments, one for each half of the arch, which approach one another along the middle line. Each consists of elastic yellow tissue, and is attached above to the inner surface of the arch, but below to the upper border, and somewhat to the outer surface of the corresponding part of the arch next below. On each side the ligament reaches from the articular process to the root of the spinous process. Between the first two vertebræ and the skull there are special fibrous ligaments in the corresponding situation (see p. 179.).

are two  
to each  
space.

Attach-  
ments.

*c. Ligaments of the spines.*—Along the tips of the spinous processes of the dorsal and lumbar vertebræ is a longitudinal band of fibres, or the *supraspinous* ligament. It is thicker in the lumbar than in the dorsal region of the spine, and is formed by superficial and deep fibres; the former reaching over three or more spines, whilst the latter pass from bone to bone. It is closely united with the tendons of the muscles. The ligamentum nuchæ takes its place in the neck.

Those  
of the  
spines  
are  
along  
their tip

Along the spinal column there are also thin and somewhat membranous *interspinous* ligaments, which reach from the root to the tip of the spinous process. The strength of these bands is dependant upon the interval they have to fill; therefore they are more marked in the lumbar than in the other vertebræ, and they are least strong in the cervical region.

and be-  
tween  
the  
spines.

*d. Ligaments of the transverse processes.*—In the loins the *intertransverse ligaments* are thin membranous bands in the intervals between the processes. In the dorsal vertebræ they are round bundles of fibres. And in the neck the fibres exist only at the apex of the processes, or they may be wanting here and there.

Those  
of the  
trans-  
verse  
pro-  
cesses.

## CHAPTER V.

## DISSECTION OF THE BACK.

How the dissec- tion is to be con- ducted. ACCORDING to the mode of dividing the body, the dissection of the back will in one school be allotted to one student ; and in another school it will be undertaken conjointly by the dissectors of the head and upper limbs, — one preparing the cervical, the others the dorsal and lumbar regions. If the last arrangement should be the one adopted, the dissector of the upper limb may give his attention only to those paragraphs that are marked with an asterisk ; and the dissector of the neck may take, for the most part, the paragraphs which are not so marked.

Position of body.

*Position.*—For this dissection the body lies with the face downwards ; and the trunk is to be raised by blocks beneath the chest and the pelvis, so that the limbs may hang over the end and sides of the dissecting table. To make tense the neck, the head is to be depressed and fastened with hooks.

Dissec- tion

*Dissection.*—In the back the student will meet with successive strata of large muscles, five in all, amongst which vessels and nerves are interspersed.

to raise the skin.

The first step in the dissection is to raise the skin from the surface in two flaps, by means of the following incisions : — One cut is to be made along the middle line of the body, from the occipital protuberance to the back of the sacrum : another incision is to be carried from the last dorsal vertebra to the acromion process of the scapula. The flap of skin above the last cut is to be turned outwards by both dissectors. The remaining piece of integument is to be detached by a transverse incision opposite the crest of the ilium, and then to be reflected by the dissector of the upper limb, in the same direction as the other flap. Under the upper flap of skin is the trapezius, and underneath the lower one is the latissimus dorsi muscle.

Seek

The cutaneous nerves may now be sought in the subcu-

taneous cellular layer. These nerves vary much in size in the different parts of the back, and their number is also irregular: as a general rule, there is one corresponding to each vertebra. In the neck, and opposite the upper part of the thorax, the nerves will be found near the spines of the vertebræ, and beneath the superficial fat; but over the lower part of the thorax, and in the loins, they issue in a line with the angles of the ribs. Small cutaneous arteries accompany the nerves, and guide the student to their position. The cutaneous branches of the sacral nerves come into the dissection of the lower limb.

**CUTANEOUS NERVES.**—The tegumentary nerves of the back are derived from the posterior trunks of the spinal nerves; these are divided into two, inner and outer, and the cutaneous offsets are derived at one part from the external, and at another from the internal branch. Small arteries accompany the greater number of the nerves; these bifurcate like the nerves, and the cutaneous offsets are derived in the same way from the one or the other branch.

*Cervical nerves.*—In the neck the nerves are derived from the inner of the two branches into which the trunks bifurcate: they perforate the trapezius, and supply the neck and the back of the head. They are four in number, viz. one from each nerve, except the first, and the three last. The *branch of the second nerve* is named large occipital, and accompanies the occipital artery to the back of the head (p. 9.) The *branch of the third cervical nerve* supplies a transverse offset to the neck, and then bends upwards to the lower part of the head, where it is united with the great occipital nerve, and is distributed internal to it.

\* *Dorsal nerves.*—These are obtained from both the inner and the outer branches of the nerves—the upper six from the former, and the lower six from the latter. On the surface they are directed outwards in the integument over the trapezius and latissimus dorsi muscles. The *six upper nerves* perforate the trapezius near the spines of the vertebræ; and the branch of the second, which is larger than the rest, reaches as far as the scapula. The *six lower nerves* pierce the latissimus dorsi mostly in a line with the angles of the ribs; these are oftentimes uncertain in number.

\* *Lumbar nerves.*—In the loins the nerves are derived from the outer branches, and only from the first three; they perforate the latissimus dorsi muscle in a line with the outer border of the erector spinæ, and crossing the crest of the ilium, are distributed in the integuments of the buttock.

Dissec-  
tion.

*Dissection.*—The cellular membrane is now to be taken from the trapezius and latissimus dorsi in the direction of the fibres of each, viz. from the shoulder to the spinal column; and the upper limb is to be carried backwards or forwards according as it may be necessary to put on the stretch the different portions of the muscles. Some of the cutaneous nerves may be left, in order that they may be traced afterwards through the muscles to their origin.

Two  
muscles  
in first  
layer.  
Trape-  
zius.

FIRST LAYER OF MUSCLES.—Two muscles, the trapezius and the latissimus dorsi, are present in this layer.

Origin  
aponeu-  
rotic.

\* The **TRAPEZIUS MUSCLE** is triangular in shape, with the base towards the spine, but the two muscles taken together have a trapezoid form. The muscle has an extensive aponeurotic *origin* along the middle line, from the head to the loins, viz. from the spines of the dorsal vertebræ and their supraspinous ligament; from the spinous process of the seventh cervical vertebra; from the ligamentum nuchæ between the last point and the head; and lastly from the inner third of the superior transverse ridge of the occipital bone. From this origin the fibres are directed outwards, converging to the shoulder, and are *inserted* into the outer third of the clavicle, at its posterior aspect; into the posterior border of the acromion; and into the upper edge of the spine of the scapula. The muscle is subcutaneous. At its origin it is tendinous between the sixth cervical and the third dorsal vertebra, as well as at its attachment to the head; and at the outer side the lowest fleshy fibres end in a small triangular tendon, that glides over the smooth surface at the root of the spine of the scapula. The anterior border bounds behind the posterior triangular space of the side of the neck. By its insertion the trapezius corresponds to the origin of the deltoid muscle.

Insertion  
fleshy.

Connec-  
tions.

Trace  
spinal  
accessory.

*Dissection.*—The fibres of the trapezius are to be divided near the scapula, and over the spinal accessory nerve, so that the ramifications of that nerve in the muscle, and its junction with the branches of the cervical plexus may be traced. A small artery to the trapezius (art. superficialis colli) accompanies the nerve.

Spinal  
accessory  
nerve in  
trape-  
zius.

The *spinal accessory nerve* (p. 116.), having crossed the posterior triangle of the neck, enters beneath the trapezius, and forms a plexiform arrangement with branches of the



third and fourth nerves of the cervical plexus. The nerve is distributed to the muscle, and its filaments reach nearly to the lower border.

*Dissection.*—To see the parts that are covered by the trapezius, this muscle is to be divided longitudinally, internal to the position of the spinal accessory nerve, and the two parts are to be thrown inwards and outwards. Dissection to reflect trapezius;

The dissector of the upper limb should clean the fibres of the rhomboidei and levator anguli scapulæ muscles, which are fixed to the base of the scapula; and whilst this is being done, the scapula is to be drawn away from the trunk to make tense the fibres. to clean scapular muscles;

The dissector of the neck should define the parts beneath the clavicle, viz. the posterior belly of the omo-hyoid muscle with the suprascapular nerve and artery; the transverse cervical vessels; and the small branches of nerves to the levator anguli scapulæ, and the rhomboid muscles. If the trapezius be detached in the neck, the ligamentum nuchæ, from which it takes origin, will be brought into view. to dissect parts in the neck.

\* *Parts covered by the trapezius.*—The trapezius conceals in the neck the splenius and a small part of the complexus, with the levator anguli scapulæ; and in the dorsal region it covers the following muscles—the rhomboidei, the erector spinæ, and the latissimus dorsi. As it reaches the scapula it lies over the supraspinatus muscle. Parts covered by trapezius.

The *ligamentum nuchæ* is a narrow fibrous band, that extends from the spinous process of the seventh cervical vertebra to the occipital protuberance. This structure serves as a partition between the muscles of opposite sides of the neck; and from the under part processes are sent down to be attached to the spines of the six lower cervical vertebræ. Ligamentum nuchæ.

\* The LATISSIMUS DORSI is a thin and wide muscle in the back, but is pointed and fleshy towards the humerus: at its inner attachment it is aponeurotic, and is inseparably blended with the subjacent tendon of the erector spinæ. Its origin is connected with the outer edge of the crest of the ilium in front of the ilio-lumbar ligament, with the spines of the four or five lower dorsal, and some of the lumbar vertebræ, and between these points with the subjacent aponeurosis, as before said; in addition, the muscle has three or four fleshy Latissimus dorsi is named from its shape. Origin is tendinous along middle line, and fleshy from some ribs.

Insertion into humerus. Connections.

processes of origin from as many of the lower ribs, which digitate with pieces of the external oblique muscle. All the fibres converge to the inferior angle of the scapula, and after crossing that point of bone are continued forwards to be *inserted*, by means of a tendon, into the bottom of the bicipital groove of the humerus (p. 260.). The muscle is subcutaneous, except a small part of the upper border which is covered by the trapezius; near the scapula there is a space between the two muscles, in which the ribs and the intercostal and rhomboid muscles are seen. The lower or anterior border is either parallel to the edge of the external oblique muscle of the abdomen, in the interval between the last rib and the crest of the ilium, or it overlays that muscle. Frequently the latissimus has a distinct fleshy slip from the inferior angle of the scapula.

Dissection to reflect latissimus.

*Dissection.*—The latissimus is to be divided about midway between the spines of the vertebræ and the angle of the scapula, and is to be reflected inwards and outwards. In raising the inner part of the muscle, care must be taken not to destroy the thin lower serratus and the aponeurosis continued upwards from it. In the interval between the last rib and the crest of the ilium the latissimus is adherent to the aponeurosis of the transversalis abdominis muscle, and should not be detached from it.

Parts covered by the latissimus.

\* *Parts covered by the latissimus.* — The latissimus dorsi muscle lies on the erector spinæ, on the serratus posticus inferior, and on the lower ribs with their intercostal muscles. As it rests on the angle of the scapula, it conceals the teres major, and a part of the rhomboid muscle. Its relation to the teres is worthy of note: at the angle of the scapula it is in contact with the posterior surface of the teres, but nearer the humerus it turns round the muscle, and is inserted in front of it. Between the angle of the scapula and the humerus the latissimus forms part of the posterior boundary of the axilla.

Forms axillary wall.

Dissection of fascia lumborum;

*Dissection.*—After the latissimus dorsi has been reflected, the dissector of the abdomen should examine the disposition of the posterior tendon of the transversalis abdominis (fascia lumborum) between the last rib and the innominate bone.

of muscles at-

In the spot referred to are parts of the abdominal muscles

that have been left in the previous dissection. Firstly, there may, or may not remain a piece of the external oblique muscle. After the removal of this muscle (supposing a part to be left), the internal oblique will be seen to be attached to a subjacent aponeurosis, and to the ribs and the crest of the ilium; its attachments above and below are to be cut through, and it is to be raised from the transversalis muscle, as far as it can be, towards the spine. Then the aponeurosis of the transversalis muscle (fascia lumborum) appears, and perforating it are two nerves:—one, the last dorsal, with an artery near the last rib; and the other, the ilio-hypogastric, close to the crest of the ilium.

Two offsets are prolonged backwards from this fascia to the transverse processes. To see one prolongation, that is attached to the apices of the processes, the latissimus dorsi is to be cut through (both its aponeurosis and fleshy part) by an incision directed outwards from the middle line, on a level with the spinous process of the third lumbar vertebra; on raising the outer border of the muscle (erector spinæ), which comes into view, the strong process of the fascia will be apparent. After dividing this first prolongation transversely, another muscle (quadratus lumborum) will be seen: and on raising its outer border the second thin offset of the fascia will be evident on the abdominal aspect of that muscle.

The *fascia lumborum* is the posterior aponeurosis of the transversalis abdominis muscle, and occupies the interval between the last rib and the crest of the ilium. By its cutaneous surface it gives attachment to the internal oblique muscle, sometimes to the external oblique, and slightly to the aponeurosis of the latissimus dorsi. The last dorsal and ilio-hypogastric nerves pierce the aponeurosis in their course from the abdomen. From the inner part of the aponeurosis two prolongations reach the transverse processes of the lumbar vertebræ, and enclose the quadratus lumborum. The more superficial of the two is the strongest; it passes beneath the erector spinæ, in this position of the body, and is connected to the apices of the transverse processes, but it also fills the intervals between those pieces of bone. The deeper or anterior prolongation passes on the abdominal surface of the quadratus lumborum, to be fixed

Fascia lumborum is part of transversalis abdominis;

has two offsets behind

one to apex,

the other to

root of transverse processes, which form sheaths for muscles.

to the roots of the transverse processes, and to the bodies of the vertebræ. Thus the prolongations of the fascia contain the quadratus lumborum in a sheath. In like manner the erector spinæ lies in another sheath, which is formed by the aponeurosis of the latissimus on the one side, and by the posterior of the two prolongations of the fascia lumborum on the other.

Second muscular layer.

**SECOND LAYER OF MUSCLES.**—This stratum contains the elevator of the angle of the scapula, and the large and small rhomboid muscles. Besides these, there will be found in the neck the posterior belly of the omo-hyoid muscle, with some vessels and nerves that turn backwards towards the scapula.

Elevator of angle of scapula.

\* The *LEVATOR ANGULI SCAPULÆ* arises by tendinous slips from the posterior tubercles on the tips of the transverse processes of the three or four upper cervical vertebræ. The fibres form rather a roundish muscle, and are *inserted* into the base of the scapula between the spine and the superior angle. At its origin the muscle is beneath the sterno-mastoideus, and at its insertion, beneath the trapezius; the rest of the muscle appears in the posterior triangular space of the neck. Beneath it are some of the other cervical muscles (*splenius colli* and *cervicalis ascendens*).

Attachments and connections.

Rhomboid muscles are two.

\* **RHOMBOIDEI MUSCLES.**—The thin muscular layer of the rhomboidei, that is attached to the base of the scapula, consists of two pieces, large and small, separated by a cellular interval.

Small muscle.

\* The *rhomboideus minor* is a small narrow band, that *arises* from the spinous processes of the seventh cervical and first dorsal vertebræ, and from the ligamentum nuchæ; it is *inserted* into the base of the scapula, opposite the smooth surface at the root of the spine of that bone.

Attachments.

Large muscle. Origin.

\* The *rhomboideus major* is larger than the preceding by the width of three or more spinous processes. It *arises* from the spines of the four or five upper dorsal vertebræ, and from the supraspinous ligament; and its fibres are directed outwards to be fixed to the base of the scapula between the spine and the lower angle. Sometimes all the fibres do not reach directly the scapula, but some end on a tendinous arch near the bone. These muscles are covered chiefly by the trapezius and the latissimus, but a portion of

Insertion.

Connections.



the larger rhomboid muscle is subcutaneous near the angle of the scapula.

The OMO-HYOID MUSCLE consists of two fleshy bellies, anterior and posterior, which are united by an intervening tendon (p. 66.). Only the posterior half is now seen. The muscle *arises* from the upper border of the scapula, behind the notch, and from the ligament that converts the notch into a foramen. The fibres form a thin riband-like muscle, which is directed forwards across the lower part of the neck, and ends anteriorly in a tendon beneath the sterno-mastoides. This muscle is placed partly beneath the trapezius; and is partly superficial in the posterior triangular space of the neck, where it lies above the clavicle and the subclavian artery. It lies on the brachial plexus, and, near the scapula, on the suprascapular vessels and nerve.

Posterior belly of omo-hyoid-eus.

Origin

and termination.

Connections.

The *suprascapular artery* is a branch of the subclavian trunk (p. 73.), and is directed almost horizontally outwards across the lower part of the neck to the back of the scapula. The vessel lies behind the clavicle, and courses along that bone, with the suprascapular nerve, but beneath the trapezius and omo-hyoid muscles, to the supraspinal fossa of the scapula. Before entering the fossa it furnishes a small branch (supra-acromial) to the upper surface of the acromion.

Suprascapular artery of the subclavian

ends on back of scapula.

The *suprascapular nerve* is an offset of the brachial plexus (p. 76.), and is inclined backwards to the superior costa of the scapula. It passes through the notch in the superior costa of the bone, and beneath the supraspinatus muscle; its termination in the muscles on the dorsum of the scapula will be seen in the dissection of the arm (p. 273.).

Suprascapular nerve

accompanies artery.

The *transverse cervical artery* is also a branch of the subclavian, and has the same direction as the suprascapular branch, viz. towards the upper part of the scapula, but it is placed at a greater height above the clavicle. Crossing the upper part of the space in which the subclavian artery lies, this branch passes beneath the trapezius, and divides into the two following branches—superficial cervical and posterior scapular:—

Transverse cervical artery of the subclavian

divides into

a. The *superficial cervical branch* is distributed chiefly to the under surface of the trapezius, though it furnishes offsets to the levator anguli scapulae and the cervical glands.

superficial cervical and

b. The *posterior scapular branch* crosses beneath the levator of

posterior scapular

the angle of the scapula, and turns downwards along the base of that bone beneath the rhomboid muscles. If these muscles are divided, the artery will be seen to furnish branches to them; and to give anastomotic twigs to both surfaces of the scapula, which join the other arteries distributed on the bone. This artery arises, very frequently, as a separate branch from the third part of the subclavian trunk.

Accompanying veins.

The *veins* have the same name and course as the arteries above described; they open into the external jugular vein near its junction with the subclavian vein.

Nerve of rhomboid muscle.

*Nerve to the rhomboid muscles.*—This slender nerve of the brachial plexus (p. 76.) takes the same course as the preceding artery, beneath the elevator of the angle of the scapula. Before its termination it supplies one or two twigs to the elevator of the scapula; it is lost in the rhomboidei, on their under surface.

Dissection.

*Dissection.*—By reflecting the rhomboidei muscles towards the spinous processes, and removing the cellular membrane, the thin upper serratus muscle which is beneath them will be laid bare.

Third layer of muscles.

THIRD LAYER.—In this stratum are the following muscles:—the serratus posticus superior and inferior, with the splenius.

Serrati are two in number.

\* The SERRATI muscles are very thin, and receive their name from their toothed attachment to the ribs. They are two in number, superior and inferior, and have aponeurotic origins from the spines of the vertebræ.

Smaller one at upper part of the thorax.

\* The *serratus posticus superior* arises from the ligamentum nuchæ, and from the spinous processes of the last cervical, and the two or three upper dorsal vertebræ. The fleshy fibres are inclined downwards, and are attached by slips to the second, third, and fourth ribs, external to their angles. The muscle rests on the splenius.

Larger muscle at lower part of thorax.

\* The *serratus posticus inferior* occupies the lumbar region, and is wider than the preceding muscle. Its aponeurosis of *origin* is inseparably united with that of the latissimus dorsi, and is connected to the spinous processes of the two last dorsal and the three first lumbar vertebræ.

Connections.

The fleshy fibres ascend to be inserted by offsets into the four last ribs in front of their angles, each successive process extending further forward than the one below. This

muscle lies on the mass of the erector spinæ, and from its upper border the vertebral aponeurosis is continued.

\* The *vertebral aponeurosis* is a fibrous expansion, which is spread over the fourth layer of muscles, and confines it in the hollow by the side of the spinous processes. Attached inferiorly to the upper border of the inferior serratus, the aponeurosis is continued beneath the superior serratus, and binds down the splenius muscle. Internally, it is fixed to the spines of the vertebræ, and externally it is inserted into the angles of the ribs.

Vertebral aponeurosis. Attachments.

*Dissection.*—The superior serratus is to be cut through, and the subjacent vertebral aponeurosis taken away, and then the splenius muscle will be denuded.

Dissection.

The SPLENIUS muscle consists of cervical and cranial parts, which are named respectively splenius colli and splenius capitis. The two are united at their origin.

Splenius has two parts.

The *splenius colli* arises from the spines of three or four upper dorsal vertebræ, beginning at the sixth. Ascending in the neck, the muscle is *inserted* by tendinous processes into the posterior tubercles on the tips of the transverse processes of the three upper cervical vertebræ, and behind the attachment of the elevator of the angle of the scapula.

One to the neck.

The *splenius capitis* arises from the spines of the last cervical and two first dorsal vertebræ, and from the ligamentum nuchæ as high as the third cervical vertebra. The fleshy fibres ascend and are inserted into the apex and outer surface of the mastoid process, and into the ridge behind it for about an inch and a half.

One to the head.

The splenius colli is smaller than the splenius capitis, and its fibres are more oblique. These muscles are beneath the trapezius, the rhomboidei, and the serratus superior; and the insertion into the occipital bone is beneath the sternomastoideus. The complexus muscle can be seen above the upper border of the splenius capitis.

Their connections with other muscles.

*Dissection.*—To lay bare the fourth layer of muscles, the splenii must be detached from the spinous processes, and thrown outwards. The serratus inferior is also to be detached in the same way with the vertebral aponeurosis, and the cellular membrane is to be cleaned from the surface of the large mass of the erector spinæ, that now comes into view.

Dissection of, fourth layer.

Opposite the last rib is the beginning of a cellular interval,

Sacro-lumbal-

lis and  
accessory  
muscles.

which divides the erector spinæ into an outer piece or the sacro-lumbalis, and an inner piece or the longissimus dorsi. By sinking the knife into this interval, the sacro-lumbalis may be turned outwards, so as to uncover the fleshy slips of its accessory muscle, which are fixed to the angles of the ribs. A thin narrow muscle, the cervicalis ascendens, which is continued from the sacro-lumbalis beyond the ribs, should be separated in the neck from the muscles around by the dissector of that part.

Offset  
to the  
neck.

Vessels  
and  
nerves.

In dissecting the sacro-lumbalis muscle, the external branches of the dorsal nerves with their accompanying arteries will be found.

Longis-  
simus  
dorsi  
and pro-  
longa-  
tions.

Before the longissimus can be displayed, it will be needful to raise towards the spinous processes the thin muscular fasciculus of the spinalis dorsi, which lies between it and the spines of the vertebræ in the dorsal region. Then the attachments of the longissimus dorsi are to be traced out. Externally it has thin muscular processes of insertion into about the eight lower ribs. Internally it is inserted into the transverse processes of the lumbar and dorsal vertebræ by rounded tendons; and for the purpose of seeing these tendons, the longissimus must be drawn away from the spinous processes, and its superficial aponeurosis must be cut through, below the ribs, in the line of separation between this muscle and the multifidus spinæ on its inner side. Between the longissimus and the multifidus spinæ are the internal branches of the dorsal nerves, and those of the intercostal and lumbar arteries.

Vessels  
and  
nerves.

Offsets  
to the  
neck.

The dissector of the neck should trace upwards a fleshy prolongation of the longissimus beyond the ribs: this is blended at first with the fibres of the longissimus; but it is afterwards divided like the splenius into a cranial part (trachelo-mastoid) and a cervical part (transversalis colli).

Fourth  
layer of  
muscles

FOURTH LAYER.—In this layer are included the spinalis dorsi; the erector spinæ, with its divisions and its accessory muscles to the neck; and the complexus muscle. Most of the vessels and nerves of the back are in connection with this layer of muscles.

consists  
of

Spinalis  
dorsi,

\* The SPINALIS DORSI is found only by the sides of the spines of the dorsal vertebræ, and is united with the longissimus dorsi. Inferiorly it *arises* by tendinous processes



from the spines of the last two dorsal and the first two lumbar vertebræ, and from the contiguous tendon of the longissimus. From this origin the fibres ascend, forming arches whose concavity looks inwards, and are connected by tendinous processes to the spines of the dorsal vertebræ, as low as the eighth or ninth, or only for half that extent.

only  
along  
the dor-  
sal ver-  
tebræ.

\* The *ERECTOR SPINÆ* is the muscular mass that lies on the side of the spine in the lumbar region. It is single and pointed below; and its cutaneous surface is covered near the sacrum by a wide and strong tendon, which is common to it and the multifidus spinæ. The muscle *arises* from the tendon or aponeurosis above mentioned, and from the inner surface of the innominate bone at its posterior part. Opposite the last rib it divides into sacro-lumbalis and longissimus dorsi. The attachment on the inner aspect of the os ilii corresponds in part to the origin of the gluteus maximus on the outer aspect.

Erector  
spinæ  
is single  
at its  
origin,

but is  
divided  
at the  
last rib  
into two.

\* The *SACRO-LUMBALIS* (ilio costalis) is the smallest of the two pieces resulting from the division of the erector spinæ. The fibres that compose it end in six or seven flat tendons, which are connected together by their margins, and are inserted into the angles of as many of the lower ribs. The muscle is continued onwards to the other ribs and the neck by a fleshy part, which constitutes the two under-mentioned muscles:—

Sacro-  
lumbalis

is in-  
serted  
into six  
lower  
ribs.

\* The *musculus accessorius ad sacro-lumbalem* begins by a series of tendinous and fleshy bundles on the angles of the six lower ribs, internal to the tendons of insertion of the sacro-lumbalis; and ends in tendons, which are *inserted* into the remaining ribs (upper six) in a line with those of the sacro-lumbalis, and into the transverse process of the seventh cervical vertebra.

Muscu-  
lus ac-  
cesso-  
rius

is at-  
tached  
to the  
ribs.

\* The *cervicalis ascendens* is a muscular slip that prolongs the accessorius into the neck. United with the preceding, this muscle is attached like it to four ribs (third, fourth, fifth, and sixth), and is inserted into the tips (posterior tubercles) of the transverse processes of the cervical vertebræ with the same numerical designation.

Cervi-  
calis  
ascen-  
dens  
reaches  
the neck.

\* The *LONGISSIMUS DORSI* gradually decreases in size as it ascends along the thorax. Internally the muscle is *inserted* into the transverse processes of all the lumbar and dorsal

Longis-  
simus  
dorsi  
is in-  
serted

into ribs  
and  
trans-  
verse  
pro-  
cesses ;

vertebræ by a series of tendinous and fleshy bundles ; and externally into the ribs, except the two or three first, by thin fleshy processes which are fixed between the tubercle and angle. In the lumbar region the inner attachment is partly fleshy, and is connected to the whole length of the transverse process, as well as to the fascia lumborum outside the process ; and partly tendinous, and is fixed to the tubercle (process. accessorius) at the root of the same process. In the dorsal region the insertion is tendinous, and is connected with the tips of the transverse processes. Its muscular prolongation to the neck is inseparably united with the upper fleshy fibres, and splits into the two following pieces : —

is con-  
tinued to  
the neck  
by the

trans-  
versalis  
colli,

The *transversalis colli* arises from the transverse processes of the six upper dorsal vertebræ and is *inserted* into the transverse processes (posterior parts) of the cervical vertebræ, except the first and last.

and to  
the head  
by the  
trachelo-  
mastoid.

The *trachelo-mastoid* muscle arises in common with the preceding, and has besides an attachment by distinct tendons to the articular processes of the four or five last cervical vertebræ. The fibres form a thin muscle, that is *inserted* into the upper half of the posterior border of the mastoid process, beneath the splenius : its insertion is about three quarters of an inch wide.

Con-  
nections  
of  
the erec-  
tor  
spinæ.

\* *Connections of erector spinæ.* — The erector spinæ and its prolongations occupy the lumbar, thoracic, and cervical parts of the back. In the loins the muscle is contained in an aponeurotic sheath (p. 404.), and has the multifidus spinæ on its inner side. Opposite the ribs the sacro-lumbalis and longissimus dorsi are concealed by the muscles of the other layers already examined. In the neck the accessory small muscles are beneath the splenius and the trapezius : the cervicalis ascendens is attached in a line with the splenius colli ; and the transversalis colli and the trachelo-mastoid are more internal, or between these and the complexus.

Com-  
plexus.

Origin.

The COMPLEXUS is internal to the prolongations from the longissimus dorsi, and converges towards its fellow of the opposite side at the occipital bone. Narrow at its lower end, the muscle *arises* by tendinous points from the tips of the transverse processes of the three upper dorsal vertebræ, and from the articular processes of the cervical vertebræ as high

as the third. From the tendons of origin the fibres pass upwards, the inferior more vertically than the superior, to be *inserted* into an impression, between the curved lines of the occipital bone, which reaches outwards nearly two inches from the middle line. Closely united to the inner border is the following muscular slip: —

The *biventer cervicis* is internal to the preceding, of which it may be considered a part: it is so named from its having two fleshy bellies with an intervening tendon. It *arises* from the transverse processes of two or three dorsal vertebræ, below the attachment of the complexus, and is *inserted* into the occipital bone on the inner side of that muscle. The biventer cervicis frequently receives a fleshy slip from the spines of one or two of the lower cervical vertebræ.

The complexus and biventer cervicis muscles are concealed by the splenius and the trapezius; and the cutaneous surface of the complexus presents a tendinous cross intersection towards its upper end. Two or three of the cervical nerves perforate the complexus. Along the inner side is the semispinalis muscle, with the ligamentum nuchæ. Beneath it are the small recti and obliqui muscles, the semispinalis, and the cervical nerves and vessels.

*Dissection.*—In the neck the nerves and vessels will be brought into view by detaching the complexus from the occipital bone and the spines of the vertebræ, and raising it with care from the subjacent parts. Beneath the muscle is a dense fascia, in which are contained the ramifications of the internal branches of the four or five highest cervical nerves. The first or suboccipital nerve is the most difficult of the set to find, but all should be sought with some care: this little nerve is a short trunk that is contained in the interval between the recti and obliqui muscles near the head, and does not branch into two (inner and outer pieces) in the same regular way as the others; it will be best found by looking for the small twigs that are furnished by it to the recti muscles. The inner branches of the others are partly above and partly beneath the fibres of the semispinalis muscle. The external branches are very small, and are given off close to where the trunks appear.

In the dissection of those nerves the deep cervical artery is exposed on the semispinalis muscle; a part of the vertebral

artery will be found with the suboccipital nerve; and the occipital artery will be seen crossing the occipital bone.

of the  
same in  
the  
dorsal  
region.

Opposite the thorax the dorsal nerves and vessels will readily be dissected on the removal of a little cellular membrane from between the transverse processes, and on the inner side of the longissimus dorsi muscle. External and internal branches are to be traced from each trunk; some of the former have been seen in the interval between the sacrolumbalis and longissimus dorsi.

In the  
lumbar  
region.

The lumbar nerves and vessels resemble the dorsal, and are found in the same line; but the inner branches are more difficult to recognise.

The sacral nerves are beneath the multifidus spinæ, and will be dissected after the examination of that muscle (p. 420.).

Poste-  
rior di-  
vision of  
spinal  
nerves.

POSTERIOR BRANCHES OF THE SPINAL NERVES.—The spinal nerves, with a few exceptions in the cervical and sacral parts of the spinal column, bifurcate in the intervertebral foramina into anterior and posterior primary branches. The posterior resulting from this division turn backwards to supply the integument and the muscles of the back, and are now to be described.

In the  
neck

*In the neck.*—The posterior primary branches of the cervical nerves are eight in number. All, except those of the first two, appear beneath the posterior intertransverse muscles, and still divide into an internal and an external branch. In both the first and second nerves, the posterior primary branch crosses the arch of the vertebra next beneath, after leaving its trunk.

they  
divide  
into two.

External  
branches  
are  
small.

*a.* The *external branches* are very inconsiderable in size, and end in the muscles inserted into the transverse processes, viz. the splenius, and the prolongations from the erector spinæ muscle. There is not any external branch to the first, or the suboccipital nerve.

None to  
the first.

Internal  
branches  
above  
three  
last, give  
cuta-  
neous  
offsets.

*b.* The *internal branches* are larger than the external. All are directed inwards beneath the complexus towards the spinous processes; and those of the three lowest nerves pass in addition beneath the semispinalis muscle. By the side of the spines of the vertebræ, cutaneous branches are furnished to the neck and the head by those nerves that are superficial to the semispinalis; these superficial offsets ascend to the



surface through the splenius, the complexus, and the trapezius muscles, and are distributed as before seen (p. 399.). In their course to the spine the nerves supply the surrounding muscles, viz. the complexus, semispinalis, multifidus spinæ, and interspinales. The inner branches of the second and third nerves end on the occiput, and require a more lengthened notice. Those of second and third.

That of the second nerve, named *great occipital*, appears beneath the inferior oblique muscle to which it gives offsets: it is then directed upwards to the head through the complexus and the trapezius, and ends on the occiput (p. 9.). Second ends on head.

The branch of the third nerve supplies an offset to the integument of the neck; and then ascending to the head through the trapezius, is distributed to the lower part of the occiput, internal to the great occipital nerve. Usually this nerve joins the preceding both beneath, and superficial to the trapezius. Third supplies neck and head.

The *suboccipital nerve*, or the posterior primary branch of the first spinal trunk, deviates from the others in its course and branching. It is very short, and appears in the interval between the recti and obliqui muscles; in passing from the spinal canal it is placed between the arch of the atlas and the vertebral artery, and pierces the ligament between the first cervical vertebra and the occipital bone. The following branches radiate from the extremity of the nerve:—One enters the under surface of the complexus near the cranial attachment. A slender branch is furnished to each of the small muscles that bound the space in which the nerve is contained, viz. the rectus major and minor, and the superior and inferior oblique: the offset to the last muscle often joins the inner branch of the second cervical nerve. Occasionally the suboccipital nerve gives a cutaneous branch to the occiput.\* Sub-occipital nerve has different branching; ends in the muscles. Occasionally a cutaneous offset.

The suboccipital nerve and the internal branches of the two next cervical nerves are sometimes connected by branches beneath the complexus; when such an intercommunication exists, it forms the "posterior cervical plexus" of M. Cruveilhier. Posterior cervical plexus.

\* In the *dorsal region*.—The posterior primary branches of the dorsal nerves are twelve in number, and appear between Twelve dorsal nerves

\* See note to p. 139. of the first edition of this work.

divide  
into  
inner  
and  
outer  
branch-  
es.

the transverse processes. Each nerve soon divides into an internal and an external branch, which is distributed after the same plan as those in the neck. Cutaneous offsets are furnished from the one or the other set of branches, but not commonly from both branches of the same nerve.

Outer  
branches  
of upper  
six end  
in mus-  
cles,

\* The *external branches* increase in size from the first to the last, and are differently distributed above and below. The *upper six* pass beneath the longissimus and its cervical prolongation, as far as to the interval between the longissimus and the sacro-lumbalis, and end by supplying these muscles and the levatores costarum. The *lower six* have a similar arrangement and distribution with respect to the muscles; but, after reaching the cellular interval between the sacro-lumbalis and the longissimus dorsi, they are continued to the surface through the serratus and latissimus muscles, in a line with the angles of the ribs.

but those  
of lower  
six give  
cuta-  
neous  
offsets.

Inner  
branches  
of upper  
six have  
cuta-  
neous  
offsets.

\* The *internal branches* decrease in size from above downwards. The *upper six* are directed inwards between the semispinalis dorsi and multifidus spinæ muscles, and become cutaneous along the side of the spinous processes, by perforating the rhomboideus and trapezius muscles. Offsets are supplied to the muscles between which they are placed. The *lower six* are small in size, and end in the multifidus spinæ muscle.

Lower  
six not.

Lumbar  
nerves  
are di-  
vided  
into two.

\* *In the loins.* — The posterior primary branches of the lumbar nerves are five in number, and appear between the erector and multifidus spinæ. In their mode of dividing and general arrangement they resemble the dorsal nerves. Cutaneous offsets are furnished only by the external set of branches.

External  
branches  
give  
cuta-  
neous  
from  
first  
three.

\* The *external branches* enter the fibres of the erector-spinæ, and supply it and the small intertransverse muscles. The three first pierce the erector-spinæ, and become cutaneous after piercing the aponeurosis of the latissimus. The outer branch of the last nerve is connected with the corresponding part of the first sacral nerve by an offset which lies near the bones.

Internal  
branches  
end in  
the mus-  
cles.

\* The *internal branches* are supplied to the multifidus spinæ muscle. Near their origin they are difficult to find, in consequence of being contained in grooves near the articular processes of the vertebræ.

**VESSELS IN THE BACK.**—The vessels that are now dissected are the occipital and the deep cervical artery; part of the vertebral artery; and the posterior branches of the intercostal and lumbar arteries of the aorta. Veins accompany the arteries for the most part. The vessels are

*In the neck.*—The vessels in the neck are the occipital, the vertebral, and the deep cervical.

The *occipital artery* may be seen coursing along the occipital bone. Appearing from beneath the digastric muscle, the vessel is directed backwards beneath the sterno-mastoideus, the splenius, and sometimes the trachelo-mastoideus, but over the obliquus superior and complexus muscles. Near the middle line of the body it perforates the trapezius and ascends to the occiput, on which it is distributed (p. 6.). It supplies the surrounding muscles, and furnishes the following branch to the neck:— Part of the occipital artery, which gives a

The *cervical branch* (r. princeps cervicis) distributes twigs to the under part of the trapezius, and then passing beneath the complexus, anastomoses with the vertebral and deep cervical arteries. cervical branch.

The *vertebral artery* lies on the posterior arch of the first vertebra, behind the articulating process of that bone; and appears in the interval between the straight and oblique muscles, as it perforates the ligament between the atlas and the occipital bone on its way to the skull. Small branches are supplied by the vessel to the surrounding parts. Beneath the artery is the suboccipital nerve. Part of the vertebral artery.

The *deep cervical artery* is a branch of the superior intercostal (of the subclavian, p. 74.), and resembles the posterior branches of the other intercostal arteries. Passing backwards between the transverse process of the last cervical vertebra and the neck of the first rib, the vessel appears in this dissection between the complexus and semispinalis muscles. Finally, the artery ascends as high as the upper border of the semispinalis muscle, and anastomoses with the cervical branch of the occipital artery. The contiguous muscles receive branches from the deep cervical artery, and anastomoses are formed between its offsets and those of the vertebral artery. Deep cervical artery.

\* *In the dorsal region.*—The posterior branches of the intercostal vessels accompany the nerves between the vertebræ and the anterior costo-transverse ligaments. In the Inter-costal arteries are split into

back they are divided like the nerves into inner and outer branches.

inner and \* The *inner branches* end in the fleshy mass of the multifidus spinæ and semispinalis muscles, and furnish small offsets with those nerves that reach the surface.

outer branches, \* The *external branches* cross beneath the longissimus dorsi, and supply it and the erector spinæ. Like the nerves, the lowest branches of this set are the largest, because they extend to the surface.

and give a branch to spinal cord. As the dorsal branch of the intercostal artery passes by the intervertebral foramen, it furnishes a small *spinal artery* to the cord and its membranes, as well as other twigs to the vertebræ.

Lumbar arteries \* *In the loins.* — The posterior branches of the lumbar arteries divide, like the intercostal, into internal and external pieces, as soon as they reach the interval between the longissimus dorsi and multifidus spinæ. They give also a *spinal branch* to the spinal canal, and the cord and the membranes investing it.

inner and \* The *internal branches* are small, and end in the multifidus spinæ muscle.

outer branches. \* The *external branches* supply the erector spinæ, and some are continued onwards, with the nerves, to the integuments.

Veins are deep cervical, VEINS. — With the deep cervical artery is a large vein, *vena profunda cervicis*, that communicates with the occipital and other deep veins in this region, forming the posterior plexus of the neck; and then passes forwards between the transverse processes, with the artery, to join the vertebral vein. The *occipital vein* lies with its artery, and sometimes communicates with the lateral sinus through the mastoid foramen. The *dorsal* and *lumbar* veins correspond to the arteries they accompany in their branching and distribution, and end in the intercostal veins. In contact with the spinous processes and plates of the vertebræ is a deeper set of veins (*dorsi spinal*), which anastomose freely together, and enter the veins in the interior of the spinal canal.

Dissection of the last layer of muscles. *Dissection.* — Most of the remaining fifth layer of muscles of the back is uncovered by the previous dissection. Thus, between the first two vertebræ and the occipital bone lie the small straight, and oblique muscles: in the cervical and dorsal regions the semispinalis muscle will be seen, with the



small interspinal muscles internal to it; and occupying a corresponding position in the loins is the multifidus spinæ. The small intertransverse muscles of the lumbar vertebræ will be found by cutting through the erector spinæ.

FIFTH LAYER. — In this layer are the following small muscles; — the recti and obliqui, the semispinales, interspinales, multifidus spinæ, and intertransversales. Muscles of the fifth layer.

The RECTUS CAPITIS POSTICUS MAJOR is the largest of the three muscles between the occipital bone and the first vertebræ. It *arises* from the side of the spine of the second vertebra, and is *inserted* into the inferior curved line of the occipital bone for about an inch, as well as into the surface below it: its upper attachment is beneath the superior oblique muscle. This muscle is directed outwards very obliquely, and forms one side of the triangular space that contains the suboccipital nerve. Rectus capitis major passes between axis and occipital bone.

The RECTUS CAPITIS POSTICUS MINOR is internal to the preceding, and is much smaller than it. *Arising* from the posterior arch of the atlas, the muscle ascends to be *inserted*, close to the middle line, into the inferior curved ridge of the occipital bone, and between this and the foramen magnum. This small muscle is fan-shaped, and is deeper than the rectus major: it covers the ligament between the atlas and the occipital bone. The two recti muscles are analogous to the interspinales between the other vertebræ. Rectus capitis minor passes from atlas to occipital bone.

The OBLIQUUS INFERIOR lies obliquely between the first two vertebræ. It *arises* from the spinous process of the axis, external to the rectus major muscle, and is *inserted* into the transverse process of the atlas. Obliquus inferior is between first two vertebræ.

The OBLIQUUS SUPERIOR takes *origin* from the extremity of the transverse process, where the preceding muscle terminates, and is directed inwards to be *inserted* between the curved lines of the occipital bone, near the mastoid process. This muscle is concealed by the complexus and trachelomastoideus, and crosses the vertebral artery. Its insertion is beneath the splenius, but above the rectus major muscle. Obliquus superior extends from atlas to occiput.

The SEMISPINALIS occupies the vertebral groove in the dorsal and cervical regions, and extends from the transverse to the spinous processes of the vertebræ. The lower part of the muscle is called semispinalis dorsi, and the upper part semispinalis colli. Connections. Semi-spinalis is divided into

semi-  
spinalis  
dorsi,  
and

The *semispinalis dorsi* arises from the transverse processes of the dorsal vertebræ, from the tenth to the sixth; and is *inserted* into the spinous processes of the four upper dorsal and the two last cervical vertebræ.

semi-  
spinalis  
colli.

The *semispinalis colli* arises from the transverse processes of the five or six upper dorsal vertebræ, and from the articular processes of the cervical vertebræ, except the three first: it is inserted into the spines of the cervical vertebræ above the attachment of the *semispinalis dorsi*, the atlas not receiving any slip.

Con-  
nections.

The *semispinalis* muscle is covered by the complexus, and by the deep cervical artery and the cervical nerves. To its inner side is the multifidus spinæ muscle.

Inter-  
spinal  
muscles  
in pairs

\* The INTERSPINAL MUSCLES are placed as their name expresses: they are arranged in pairs, and are best seen in the neck and the loins.

in the  
neck;

In the *cervical region* the muscles are pairs between the spinous processes, but they are absent from the interval between those of the first two vertebræ. They are small round bundles, and are attached above and below to the bifurcated apices of the spines.

in the  
back;

\* In the *dorsal region* the muscles are rudimentary, and exist only between the first, or the first two pairs of the vertebræ; and between the last pair, and the lowest dorsal and the first lumbar vertebræ.

in the  
loins.

\* In the *lumbar region*, as in the cervical, there is a pair in each interspinal space. Here they are thin flat muscles, that reach all the length of the spines.

Inter-  
trans-  
verse  
muscles

\* The INTERTRANSVERSE MUSCLES lie between the transverse processes of the vertebræ; but only those in the loins and the back are now dissected.

in the  
neck,

In the *neck* they are double, like the interspinal muscles of the same vertebræ (p. 177.).

and  
dorsal  
region,

\* In the *dorsal region* they are found only between the lower processes, and are rounded bundles: their number varies from three to six, and in the upper spaces tendinous bands take their place.

in loins.

\* In the *lumbar region* they form thin fleshy muscular planes between the bony processes. There are two muscles to each space, as in the neck.

*Dissection.*—The multifidus spinæ muscle, which fills the hollow by the side of the spinous processes, may now be dissected. Over the sacrum it will be necessary to remove from it the thick aponeurosis, that covers it and the erector spinæ. In the neck, and in the dorsal region the muscle will appear on detaching the semispinalis from the spines, and turning it aside.

Dissec-  
tion of,  
multi-  
fidus  
spinæ.

\* The MULTIFIDUS SPINÆ muscle extends from the sacrum to the second vertebra, and is much larger towards the pelvis than in the neck. It takes its *origin* inferiorly from the aponeurosis covering the surface; from the back of the sacrum, between the central and external row of processes, as low as the fourth aperture; from the inner surface of the posterior superior spinous process of the innominate bone, and from the ligaments connecting this bone to the sacrum. Along the side of the spine, the muscle arises differently in the several regions:—Thus in the loins it arises from the accessory and the articular processes of the lumbar vertebræ; in the dorsal region, from the transverse processes of the corresponding vertebræ; and in the neck, from the articular processes of the four or five lower cervical vertebræ. From this origin the fibres are directed obliquely inwards, some extending more than the length of one vertebra, to be *inserted* into the spines and the laminæ of all the vertebræ except the first. This muscle chiefly fills the vertebral groove, and is concealed by the erector spinæ and the semispinalis. The internal branches of the vessels and nerves of the back lie along its outer border. The following small muscles may be said to be parts of the multifidus.

Multi-  
fidus  
spinæ  
has an  
exten-  
sive  
origin.

Inser-  
tion.  
Con-  
nec-  
tions.

\* *Rotatores spinæ.*—These are eleven small muscles beneath the multifidus spinæ in the dorsal region, and are separated from that muscle by cellular tissue. Each is attached on the one hand to the tip and the upper edge of a transverse process, and on the other to the lower border of the lamina of the vertebra next above. The first starts from the transverse process of the second vertebra.

Rota-  
tores  
spinæ  
are parts  
of multi-  
fidus.

The *aponeurosis* of the multifidus is connected in the middle line with the spines of the lower lumbar vertebræ, and with those of the sacrum. On the outer side it is attached to the

Aponeu-  
rosis of  
multi-  
fidus.

posterior part of the crest of the ilium ; and to the outer row of tubercles on the back of the sacrum, being here connected with the great sacro-sciatic ligament. Above, it is continued some way on the surface of the erector spinæ.

Dissec-  
tion of  
sacral  
nerves.

*Dissection.* — To find the branches of the sacral nerves, it will be necessary to remove the part of the multifidus spinæ that covers the sacrum. These nerves are very fine, but they may be detected by following inwards the external branches that lie on the great sacro-sciatic ligament. The two lowest nerves must be sought on the back of the sacrum, below the extent of the multifidus spinæ muscle : the fourth comes through its aperture, and the fifth through the lower opening of the spinal canal.

Five  
sacral  
nerves :

SACRAL NERVES.—The posterior primary branches of the sacral nerves are five in number : four issue from the spinal canal by the apertures in the back of the sacrum, and the fifth through the large inferior aperture of the spinal canal. The three first have the common division into inner and outer branches, like the other spinal nerves, but the last two are undivided.\*

are dif-  
ferently  
distrib-  
uted.

Three  
first have  
inner  
and  
outer  
branch-  
es ;

\* The *first three nerves* are covered by the multifidus spinæ, and divide regularly. The *inner branches* of these nerves end in the multifidus. The *outer branches* are larger in size, and have communicating offsets from one to another on the back of the sacrum ; the outer branch of the first nerve is further connected with the corresponding part of the first lumbar ; and that of the third nerve joins in a similar manner the sacral nerve next below. After this looping, the nerves pass outwards to the surface of the great sacro-sciatic ligament, where they join a second time, and then become cutaneous.—(See DISSECTION OF THE BUTTOCK.)

the last  
give cu-  
taneous  
offsets.

Two  
last are  
undiv-  
ided.

\* *Two last nerves.*—These nerves, which are below the multifidus, are much smaller than the preceding, and are undivided : they are connected one with another, and with the coccygeal nerve, on the back of the sacrum. A few filaments are distributed to the back of the sacrum and the coccyx.

\* See a paper on the mode of branching of the spinal nerves, in the *Lond. Med. Gazette* of Feb. 10. 1843.



\* The *coccygeal nerve* may be recognised with care by the side of the coccyx. It is joined by the last sacral nerve, and ends on the posterior aspect of the coccyx. Coccygeal nerve.

\* Small *sacral arteries* leave the spinal canal with the sacral nerves; they supply the muscular mass of the erector spinæ, and the structures on the back of the sacrum. Anastomoses take place between these vessels and the branches on the sacrum from the gluteal and sciatic arteries. Small sacral arteries.

*Dissection.*—The examination of the posterior part of the wall of the thorax may be made before the body is again turned. By the removal of the sacro-lumbalis and longissimus dorsi, opposite the ribs, the small levatores costarum will be uncovered. The hinder part of the external intercostal muscle will be denuded at the same time. Dissection of intercostal structures.

\* The *LEVATORES COSTARUM* are twelve small fan-shaped muscles, and are connected with the hinder part of the ribs. Each, except the first, *arises* from the apex and lower border of the transverse process of a dorsal vertebra, and is *inserted*, the fibres spreading out, into the upper border of the rib beneath, from the tubercle to the angle. The muscles increase in size from above down, and their fibres have the same direction as the external intercostal layer. The first is fixed above to the transverse process of the last cervical vertebra, and below to the outer surface of the first rib. Levatores costarum extend from transverse processes to ribs.

In some of the four lower muscles a few fibres are continued beyond one rib to that next succeeding. These longer slips have been named *levatores longiores costarum*. Other elevator muscles.

\* The *external intercostal muscle* is continued backwards along the ribs as far as the tubercle, and is overlaid by the elevator muscle. Beneath this outer muscle are the intercostal nerve and artery. Outer intercostal muscle.

*Dissection.*—To trace the anterior and posterior primary branches of the dorsal nerves to their origin in a common trunk, the elevator of the rib and the external intercostal muscle are to be cut through in one or more spaces. The intercostal artery, with its posterior branch, is laid bare at the same time. Dissection.

\* The *dorsal nerves* can now be seen to split in the intervertebral foramina into anterior and posterior primary branches. Dorsal nerve has

- posterior \* The *posterior* branches are directed backwards, internal to the anterior costo-transverse ligament, and have been already examined (p. 413.).
- and anterior trunk. \* The *anterior* is named intercostal, and is continued between the ribs, to the front of the chest. Its anatomy is learnt in the dissection of the thorax (p. 264.).
- Intercostal artery. \* The *intercostal artery* has an almost exact correspondence with the dorsal nerve in its branching and distribution.

## CHAPTER VI.

DISSECTION OF THE SPINAL CORD AND ITS  
MEMBRANES.

THE spinal cord gives origin to the spinal nerves, and is lodged in the canal formed by the bodies and the arches of the vertebræ. It is invested by prolongations of the membranes of the brain, which form sheaths around it, and is supported by them in its large canal.

Cord is contained in spinal canal, invested by membranes.

*Dissection.*—To obtain the cord and its enveloping membranes, it will be necessary to open the spinal canal; but as a preparatory step all the muscle is to be taken from the sides of the spines of the vertebræ. The canal may be opened by sawing through the arches of the vertebræ, on each side, close to the articular processes; and the cuts of the saw should extend to the lower end of the sacrum, but not higher in the neck than the fourth cervical vertebra. As it is difficult to use the saw in the hollow of the lumbar region, a chisel and a mallet will be found useful to divide the plates of the vertebræ. When the loose bits of bone have been taken away, the tube of the dura mater will be seen to be covered by some veins, and by some fat and a loose cellular tissue sometimes containing fluid, especially at the lower part. The fat is to be scraped away with the handle of the scalpel, and the lateral prolongations through the intervertebral foramina are to be defined.

Dissection to get cord and membranes.

**MEMBRANES OF THE CORD.**—Three membranes, like those of the brain, envelop the cord, viz. an external tube of dura mater, an internal sheath of pia mater, and an intervening arachnoid or serous covering.

Three membranes of the cord.

The *dura mater* forms a strong tube, and is prolonged from that lining the interior of the skull. Surrounding loosely the cord and the nerves, it extends along the spinal canal, and forms a sheath as far as the top of the sacrum; but beyond that point it is impervious, and is continued by a slender cord to the back of the coccyx. The capacity of

Dura mater surrounds cord loosely,

the sheath is much greater than is necessary for the contents; and the size of the sheath is also larger in the neck and the loins than in the back. On the outer aspect the dura mater is smooth, when a comparison is made between it and that in the skull, for it does not act as a periosteum to the bones. Between it and the osseous surfaces are some vessels and fat; and it is connected to the posterior common ligament of the vertebræ by a few fibrous bands. On each side the dura mater sends offsets along the spinal nerves issuing by the intervertebral foramina; inferiorly these several offsets become gradually longer, forming small tubes which enclose the sacral nerves, and lie for some distance within the spinal canal. In the midst of these tubes, into which the dura mater seems to be divided below, will be seen the slender before-mentioned impervious cord, that descends from the lower part of the tube of the dura mater to the end of the spinal canal, and is blended with the periosteum covering the back of the coccyx.

*Dissection.*—The sheath of the dura mater with the contained cord is next to be removed from the body. For this purpose the lateral processes in the intervertebral apertures are to be cut, and the central prolongation is to be detached from the coccyx. Next, the cord and its membranes are to be divided opposite the lower cervical vertebræ, and to be removed by cutting the bands that attach the dura mater to the ligament of the vertebræ.

When the cord is taken out, it is to be placed on a piece of board, or on a table, with the lateral offsets widely separated. To show the arachnoid covering, the dura mater is to be slit along the middle, on both aspects, as far as the small median cord before referred to; but it is to be raised whilst it is being cut through, so that the loose arachnoid, that envelops the cord, may not be injured. Lastly, the dura mater is to be fastened back with pins.

The *arachnoid membrane* is the thin serous covering of the cord which is immediately beneath the dura mater. Like the corresponding membrane in the skull, it invests the nervous centre and lines the dura mater, and consists thus of a visceral and a parietal part\*; but the visceral piece,

\* This reflection of the membrane over the dura mater is denied by



around the cord, is much looser than the like part on the brain. The outer or *parietal* part is inseparably joined to the inner surface of the dura mater, and gives to that membrane its shining appearance. The inner or *visceral* layer surrounds the cord loosely, so as to leave a considerable interval between the two (subarachnoid space): at the lower part of the spinal canal this loose sheath is much the largest, and envelops the mass of nerves that form the cauda equina. As the different spinal nerves extend to the intervertebral foramina they receive sheaths from the loose or visceral part of the arachnoid membrane, and retain the same till they perforate the dura mater.

parietal  
or at-  
tached  
layer,  
and  
a loose  
or vis-  
ceral  
layer.

Between  
it and  
cord is  
sub-  
arach-  
noid  
space.

*Dissection.* — The subarachnoid space of the cord may be made evident, either by placing the handle of the scalpel beneath the visceral layer, or by putting a detached piece of the cord in water, with the posterior aspect uppermost, and blowing air beneath the serous membrane.

To ex-  
pose  
sub-  
arach-  
noid  
space.

The *subarachnoid space* is situate between the loose or visceral part of the arachnoid membrane, and the spinal cord invested by pia mater. Larger at the lower than at the upper part of the spinal canal, the space contains a special fluid (cerebro-spinal); and it communicates with the cavity in the interior of the brain by the aperture in the fourth ventricle. Crossing the space are bundles of fibrous tissue, at the posterior part of the cord, especially in the neck, where these bands are collected into an imperfect partition or septum along the middle line. In the space likewise are the serrations of the ligamentum denticulatum, and the roots of the spinal nerves, with some vessels.

Sub-  
arach-  
noid  
space is  
largest  
below,  
contains  
a fluid,  
and com-  
muni-  
cates  
with ca-  
vities of  
brain.

There is  
an im-  
perfect  
septum  
behind.

*Dissection.* — For the purpose of seeing the next covering of the cord with the ligamentum denticulatum, the arachnoid membrane is to be taken away.

Dissec-  
tion of  
next co-  
vering.

The *pia mater* is much less of a vascular structure on the spinal cord than on the brain. Thicker and more fibrous in its nature, the membrane closely surrounds the cord; it sends thin prolongations into the anterior and posterior median fissures of the cord, and furnishes offsets to the roots of the spinal nerves. The outer surface of the pia mater is

Pia  
mater  
supports  
the cord,  
gives  
offsets.

Kölliker. According to the view of this anatomist, the membrane is a simple tube corresponding to the *visceral* layer in the text.

Fibrous  
bands  
are con-  
nected  
with it.

rough. Along its front is a central, anterior fibrous band (linea splendens, Haller); and on each side another fibrous band, the ligamentum denticulatum, is attached to it. Scattered through the fibrous membrane are branched yellow or brown pigment cells, which in the neck are so numerous as to give it a darkish appearance.

And ends  
inferi-  
orly in  
a fibrous  
piece,

Where the medulla spinalis ceases, viz. about the lower part of the body of the first lumbar vertebra, the investing tube of the pia mater is suddenly reduced in size, and has the appearance of a round fibrous cord. This cord-like part reaches towards the end of the spinal canal: it is unprovided with nervous substance, except for a short distance, and is blended with the central impervious prolongation of the dura mater, on a level with the upper part of the sacrum. It serves to fix the lower end of the medulla, and has been named, from that circumstance, the central ligament of the cord. A vein and artery accompany this fibrous piece, and thus mark it out from the surrounding nerves.

which is  
called  
central  
liga-  
ment.

The den-  
tate liga-  
ment,  
which is  
fixed on  
one side  
to cord

The *ligamentum denticulatum* is the white fibrous band on each side of the spinal cord, that is so named from its serrated appearance: it has the same structure as the dura mater, except that it wants an epithelial covering. Situate between the anterior and posterior roots of the nerves, the band reaches upwards to the medulla oblongata, and ends inferiorly on the lower pointed extremity of the cord. Internally it is united to the pia mater. Externally it ends in a series of triangular or tooth-like projections, which are fixed along the dura mater, about midway between the apertures of transmission of the roots of the spinal nerves. There are twenty or twenty-one of these denticulations, of which the first is attached to the dura mater opposite the margin of the occipital foramen, between the vertebral artery and the hypoglossal nerve; and the last is inserted opposite the last dorsal or the first lumbar vertebra. This fibrous band supports the spinal cord, and has received the name ligament from that circumstance.

and on  
other to  
dura  
mater by  
points.

Number  
and at-  
tach-  
ment of  
these.

Vessels  
and  
nerves  
of dura  
mater,

*Vessels and nerves of the membranes.*—The *dura mater* of the cord has but few vessels in comparison with that in the skull, for its office is different; nerves have not yet been traced into it, though they have been found on the vessels that supply the cord and its membranes.

The *arachnoid* is sparingly supplied with vessels like serous membranes in general, and proof of its containing nerves is yet wanting. of arachnoid.

The *pia mater* has a network of vessels in its substance, though this is much less marked than in the membrane on the brain, and from it offsets enter the cord. In its substance are many nerves; these were supposed by Purkinje to be derived from the sympathetic, but Remak has shown that their chief source is from the posterior roots of the spinal nerves. of pia mater.

*Dissection.*—The arachnoid membrane is next to be taken from the fibrils of the roots of a nerve; and the roots of this are to be traced outwards to their transmission through two apertures in the dura mater. One or more of the lower offsets of the dura mater, that have been cut of some length, are to be laid open to show the contained ganglion. The student should define the ganglion, and should trace the roots of the nerve to their union beyond the ganglion. Dissection of roots of nerves.

**SPINAL NERVES.**—The spinal nerves are thirty-one in number. The trunk of each is constructed by the blending together of two roots (anterior and posterior) in the intervertebral foramen. They are divided into groups corresponding to the regional subdivisions of the spinal column, viz. cervical, dorsal, lumbar, sacral, and coccygeal. In each group the nerves are equal to the number of the vertebræ, except in the cervical region of the spine, where there are eight, and in the coccygeal region, where there is only one. In consequence of the cervical nerves exceeding the number of the vertebræ, the last is placed below the seventh vertebra; and consequently the lowest nerve of each group will be below its corresponding vertebra. Each nerve divides into two, viz. anterior and posterior primary branches; the former of these is distributed to the front of the body and the limbs, and the latter is confined to the hinder part of the trunk. Trunks of spinal nerves.  
Number and arrangement in groups.  
Last nerve of a group below the vertebra.

**ROOTS OF THE NERVES.**—Two roots or bundles of fibrils (anterior and posterior) attach the nerve to the side of the spinal cord; and these blend together to form the trunk of the nerve either in the intervertebral foramen, or, it may be, in the spinal canal. The posterior root is marked by a ganglion, but the anterior root is aganglionic. Each nerve has two roots, anterior and posterior.

The *posterior* or *ganglionic roots* surpass in size the anterior. Posterior root

is larger  
than an-  
terior.

Is col-  
lected  
into two  
bundles

that en-  
ter the  
inter-  
verte-  
bral gan-  
glion.

Anterior  
root is  
without  
ganglion.

Its fibres  
pass  
through  
a sepa-  
rate  
opening  
in dura  
mater,

and join  
posterior  
root  
beyond  
ganglion.  
Charac-  
ters of  
roots.

Some set  
of fibrils  
join.

Poste-  
rior root  
largest,  
except in  
first.

propor-  
tionably  
largest  
in neck.

Roots  
increase  
above  
down,

except  
dorsal  
and  
sacral.

terior, and are formed by larger and more numerous fibrils. They are attached to the side of the cord, between the posterior and lateral columns or pieces, in a straight line, which they keep even to the last nerve. In their course to the trunk of the nerve, the fibrils of the root pass outwards, converging to an aperture in the dura mater opposite the intervertebral foramen; as they approach that aperture they are collected into two bundles which, lying side by side, receive a sheath from the dura mater, and enter the intervertebral ganglion.

The *anterior* or *aganglionic roots* arise from the side of the cord by filaments that are attached irregularly — not in a straight line, and approach inferiorly the centre of the front of the cord. Taking the same direction as the posterior root to the intervertebral foramen, its fibrils enter a distinct opening in, and have a separate sheath of the dura mater: in their further course to the trunk of the nerve, they pass over the ganglion of the other root, without joining it, and finally the two roots are blended beyond the ganglion to form one trunk.

*Characters of the roots.*— Besides the relative size between the two roots, the following characters are to be noted:—

*Union of the fibrils.*— The fibrils of the posterior root never join those of the anterior; and the opposite; but the anterior root of one nerve may receive offsets from the corresponding root of the nerve above, and the same may occur in the posterior roots.

*Relative size of the roots.*— The posterior root is larger than the anterior, except in the suboccipital nerve; and the number of the fibrils is also greater. Further, the posterior is proportionally larger in the cervical than in any other set of the nerves; in the dorsal nerves there is but a very slight difference in favour of the hinder root.

*Size of the roots along the cord.*— Both roots are larger where the nerves for the limbs arise, than at other parts of the cord, and greater in the nerves to the lower than in those to the upper limbs; so that the nerve roots increase in size from above down, except in the dorsal region, where they are of much the same size from the second to the last, and at the lower extremity of the cord.



*Direction and length.*—As the apertures of transmission from the spinal canal are not opposite the place of origin of the nerves, the roots must be directed more or less obliquely. This obliquity increases from above down; for in the upper cervical nerves the roots are horizontal, but in the lumbar and sacral nerves they have a vertical direction around the end of the medulla spinalis. This appearance of the long fibrils around the end of the cord has much resemblance to the extremity of a horse's tail, and bears appropriately the term *cauda equina*.

Oblique  
in  
course.

Most so  
inferi-  
orly,

and form  
cauda  
equina.

The length of the roots increases proportionally as the obliquity, so that in the lower cervical nerves it amounts to the depth of one vertebra; in the lower dorsal it corresponds to the depth of two vertebræ; and in the lumbar and sacral nerves each succeeding one becomes a vertebra longer, since the cord does not reach beyond the first lumbar vertebra.

Length  
increases

from  
above  
down.

*Place of union of roots.*—Commonly the roots unite as before stated in the intervertebral foramina; and the trunk of the nerve bifurcates at the same spot into its anterior and posterior primary branches. But deviations from this arrangement are found at the upper and lower ends of the spinal column, in the following nerves:—

Union  
of the  
roots.  
In inter-  
vertebral  
foramen,

The roots of the first two cervical nerves join in each instance on the posterior arch of the corresponding vertebra; and the anterior and posterior branches diverge from the trunk in that situation.

except  
in first  
two cer-  
vical,

In the sacral nerves the union of the roots takes place within the canal; and the primary branches of the nerves issue by the apertures in the front and back of the sacrum.

and the  
sacral  
nerves,

The roots of the coccygeal nerve are also united in the spinal canal; and the anterior and posterior branches of its trunk escape by the lower aperture of that canal.

and coc-  
cygeal.

*Ganglia and their situation.*—Each posterior root is provided with a ganglion: but sometimes the first or suboccipital nerve is without a posterior root and a ganglion. The ganglia are reddish in colour, and appear oval in shape, whilst they are surrounded by the dura mater; and their size corresponds to that of the root. By means of the dissection that has been made, the ganglion may be seen to be bifid at the inner part, where it is joined by the fibrils of the root; so that it might be said to possess two small ganglia,

Number  
of gan-  
glia

form

construc-  
tion.

Two  
ganglia.

one for each bundle of fibrils, which are joined together at their outer ends.

Their usual situation.

Exceptions in neck.

Sacral and coccygeal.

The ganglia are situate in the intervertebral foramina, but where the regular position of those apertures is wanting, as at the upper and lower extremities of the spinal canal, they have the following position: — In the first two nerves they lie on the arches of the first and second vertebræ. In the sacral nerves they are contained in the spinal canal. In the coccygeal nerve it is also within the canal, and about the middle of the long posterior root (Schlemm).

Arteries of cord are

**VESSELS OF THE SPINAL CORD.**—The arteries on the surface of the cord are anterior and posterior spinal.

Anterior spinal, a single artery, which comes from vertebral,

and is continued by anastomotic branches.

Termination.

*a.* The *anterior spinal artery* occupies the middle line of the cord beneath the fibrous band before alluded to in that position. It commences at the medulla oblongata by the union of two small branches of the vertebral artery (p. 186.); and it is continued to the lower part of the cord by a series of anastomotic branches, which are derived from the vertebral and ascending cervical arteries in the neck, and from the intercostal and lumbar arteries in the dorsal and lumbar regions. The branches of this artery ramify in the pia mater, and are then distributed to the substance of the cord, some entering the median fissures. Inferiorly it supplies the roots of the nerves forming the cauda equina, and ends on the central fibrous prolongation of the cord.

Posterior arteries are two; lie on sides of cord; their distribution; are continued along cord like anterior.

Veins

*b.* The *posterior spinal arteries*, one on each side, are continued from the upper to the lower part of the cord, behind the roots of the nerves. Dividing into small branches, the vessels of opposite sides form a free anastomosis around the posterior roots, and some offsets enter the fissure of the cord. These vessels begin superiorly by offsets from the vertebral artery, and their continuity is maintained by a series of anastomotic branches, which enter the canal along the spinal nerves, and are furnished from the same source as the twigs that reinforce the anterior spinal artery.

pass from spinal canal.

Termination at top of cord.

The *veins* of the spinal cord are very tortuous, and form a plexus on the surface. At intervals, larger trunks arise, which accompany the spinal nerves to the intervertebral foramina, and end in the veins outside the spinal canal. Near the top of the cord the veins are united into two or more small branches; these terminate in the inferior cerebellar, or in the petrosal sinuses, after communicating with the vertebral veins.

Situation of the cord.

The **SPINAL CORD** (*medulla spinalis*) is the cylindrical elongated part of the cerebro-spinal centre that is enclosed within the spinal canal. Invested by the membranes before

examined, the medulla occupies about two thirds of the length of the canal formed by the vertebræ, and is much smaller than the bony case that surrounds it.

The extent of the cord is from the level of the atlas to the lower border of the first lumbar vertebra, but its termination inferiorly may be a little higher or lower than that spot. Its length is usually about sixteen or seventeen inches. Superiorly the cord joins the medulla oblongata; and inferiorly it becomes pointed, being sometimes marked by one or two swellings, and ends by the fibrous prolongation of the pia mater, named the central ligament of the cord. In the embryo, before the third month, the medulla reaches all the length of the spinal canal, but it afterwards gradually recedes from below, as the surrounding bones increase in size, until it takes the position it has in the adult.

The size of the spinal cord is much increased opposite the origin of the nerves for the supply of the limbs. There are therefore two enlargements on it:—one corresponds to the lower cervical vertebræ, reaching as high as the third; the other is smaller, and is on a level with the last dorsal vertebra. In the cervical enlargement, the greatest thickness is from side to side; but in the inferior swelling the measurement of the cord is greatest from before backwards.

Whilst the pia mater remains on the cord, the anterior surface is distinguished from the posterior by the central fibrous band and the anterior spinal artery; and by the irregular line of the anterior roots, which approaches the centre towards the lower end.

*Dissection.*—For the examination of the structure the student should possess a piece of the cord which has been hardened in spirit, for that which is obtained from the spinal canal, at this period, is not fitted for the purpose of dissection. Supposing the pia mater removed from the surface of the cord, without the roots of the nerves being detached, the student will be able to observe the following divisions in it:—

**FISSURES OF THE CORD.**—On both the anterior and posterior aspects of the cord is a median longitudinal cleft, the anterior and posterior median fissures, which mark its division into halves; and along the line of the posterior roots of the nerves, in each half, is another slit, the lateral fissure.

anterior  
median,

*a.* The *anterior median fissure* is wider than the posterior, and penetrates about one-third of the thickness of the medulla. It is lined by a fold of the pia mater, and is deepest towards the lower end of the cord. The medullary substance of the surface enters the fissure, lining it; and in the bottom of the cleft the white fibres are transverse, and are separated by apertures for bloodvessels.

posterior  
median,

*b.* The *posterior median fissure* is not so wide, nor so well marked as the anterior, but it is best seen at the upper part of the neck, and in the lower enlargement. The vessels at the posterior aspect of the cord enter this fissure.

and  
lateral  
fissure.

*c.* The *lateral fissure* (posterior) is situate along the line of attachment of the fibrils of the posterior roots. It reaches inwards to the gray matter in the interior of the medulla.

Sup-  
posed  
other  
lateral  
fissure.

Some anatomists describe another *lateral fissure* (anterior) along the line of origin of the anterior roots, but there is not any cleft in that situation.

The  
cord is  
divided  
into

SEGMENTS OF THE CORD. — Each half of the cord, viz. from the anterior to the posterior median fissure, is divided into two parts by the lateral sulcus: the piece in front of that slit and the posterior roots of the nerves is called the antero-lateral column, and the piece behind, the posterior column. A central or commissural piece unites the halves of the medulla.

antero-  
lateral  
column

*a.* The *antero-lateral column* includes rather more than two thirds of the half of the cord, extending backwards to the posterior roots of the nerves, and gives attachment to the anterior roots.

and pos-  
terior  
column,

*b.* The *posterior column* is situate between the posterior roots of the nerves and the central fissure along the posterior aspect of the cord. Near the median fissure, is a slight groove or furrow, which marks off a slender piece, the *posterior median column*: this separation is best seen in the cervical part of the cord.

with  
com-  
mis-  
sure.

*c.* The *commissure* of the cord is the central piece connecting the halves of the medulla, and limiting the depth of the median fissures.

Different  
division  
of it.

*Different division of the cord.* — Each half of the cord is sometimes divided into three parts or columns — anterior, lateral, and posterior, whose limits are the following: — The anterior reaches from the anterior roots of the nerves to the



median fissure in front, and is in a line with the anterior pyramid of the medulla oblongata (p. 200.). The lateral column is limited before and behind by the roots of the nerves, and is continued with that name into the medulla oblongata. The posterior, with its small segment, is placed between the posterior roots and the median fissure behind: above, it is prolonged into the restiform body.

STRUCTURE OF THE CORD.—A horizontal section of the medulla shows more distinctly the division into halves, with the commissural or connecting piece between them. The same cut demonstrates the existence of white and gray matter in its composition, as in the brain; but it will be at once perceived, that the gray substance is surrounded by the white, instead of being external to it as in the encephalon.

a. The *commissural* piece consists chiefly of a transverse band of gray matter, but it has a white stratum at the anterior part.

The gray part consists of nerve cells, and of transverse nerve fibres derived from the opposite halves of the cord and the posterior roots of the nerves. In its centre is a streak or band of a lighter yellow colour, which has been named the *gray nucleus* by Kölliker, and is composed of small multinuclear, and branched cells.

The white anterior piece of the commissure is formed partly by fibres of the anterior column; and partly by fibres of the anterior roots of the nerves, which here decussate as they cross from one half to the other (Kölliker). It is best marked opposite the enlargements on the cord, and least developed in the dorsal region.

b. In the half of the medulla, the gray and white material have the same position to one another as in the commissure, but the former is elongated from before back, and is quite surrounded by the latter.

The gray matter has the same general structure as that in the commissural piece, and is of a semilunar or crescentic shape, with the horns of the crescent directed towards the roots of the nerves, and the convexity to the centre of the cord: the crescentic masses in opposite halves of the cord are united by the commissure. The posterior cornu is long and slender, and reaches to the fissure along the attachment of

Cord  
consists  
of gray  
and  
white  
matter ;

these in  
commis-  
sure.

Struc-  
ture of  
the gray

and of  
the white  
part.

The  
same in  
the half  
of the  
cord.

Struc-  
ture  
and ar-  
range-  
ment of  
the part

Conne-  
ctions of  
the cres-  
cent.

Substan-  
tia gela-  
tinosa.

the posterior roots: at its extremity it is cased with a more transparent stratum of small nerve cells, which has been named the *substantia gelatinosa* of Rolando. The anterior cornu is shorter and thicker than the other, and projects towards the anterior roots without reaching the surface of the cord.

Arrange-  
ment of  
white  
matter.

The white covering of the half of the cord is composed chiefly of nerve fibres disposed longitudinally in bundles, so as to give passage to intermediate vessels. By the projection of the cornua of the gray crescent towards the surface, it is separated more or less completely into three parts— anterior, middle, and posterior, corresponding to the columns of the cord; but the anterior and middle portions are united along their line of contact, because the cornu does not reach the surface.

Deep  
origin of  
nerves  
uncer-  
tain.

ORIGIN OF THE NERVES.—The deep origin of the spinal nerves is uncertain, like that of the cranial nerves: the fibrils in each root enter the gray matter of the cord, but their precise connection with it has not been made out.\*

Anterior  
roots.

The *anterior roots* penetrate between the anterior and lateral columns into the anterior cornu of the gray mass, and are connected with the anterior column of the opposite side, and the lateral column of the same side in this way:—In the gray matter the fibrils divide into two sets: One is directed inwards, forming part of the white layer on the front of the commissural piece of the cord, and ends in the anterior column of the opposite side; so that the roots of opposite halves of the cord decussate on the front of the commissure.

from  
anterior  
column  
of other  
side.

With a  
decussa-  
tion,

and from  
lateral  
column  
of same  
side.

The other more considerable part of the root turns outwards to the anterior part of the lateral column of the same side, and its fibres are continuous with it.

Posterior  
roots  
from

The *posterior roots* enter the cord between the lateral and posterior columns, and are connected with both those columns of the same side, if not of both sides of the cord, after passing through the substantia gelatinosa. As in the other root, the fibrils divide in the gray substance: some of these bend upwards, and become continuous especially with the posterior column: whilst the others, penetrating deeper, are con-

hinder  
and late-  
ral co-  
lumn of

\* The statement in the text respecting the origin of the nerves, embodies the views of Professor Kölliker. In many respects these correspond with opinions previously held.

nected with the lateral column, and enter the gray part of the commissure of the cord. By means of the transverse fibres in the commissure the posterior root may possibly be connected, like the anterior root, with the opposite half of the cord.

same side.  
Perhaps of opposite.

Neither in the anterior nor in the posterior roots could Kölliker discover any junction of the nerve cells with the nerve fibres, whilst these were in the gray substance.

Do nerve cell, and roots join ?

**INTRASPINAL VESSELS.**—The arteries in the interior of the spinal canal supply the cord and its membranes, and the bodies of the vertebræ. The veins form a remarkable plexus within the canal, but much of this will be destroyed in the process of sawing the bones and removing the cord.

Vessels of the spinal canal.

The *intraspinal arteries* are derived from the vessels along the sides and front of the spinal column, viz. from the vertebral and ascending cervical, from the intercostal, and from the lumbar and lateral sacral.

Source of the intraspinal arteries.

As each artery enters the spinal canal by the intervertebral foramen, it divides into two branches, upper and lower: these branches are directed, one upwards and the other downwards, behind the bodies of the two contiguous vertebræ and outside the edge of the posterior common ligament, to join in anastomotic loops with offsets of the intraspinal artery above and below. These loops extend from one intervertebral foramen to another, and furnish branches to the periosteum, and the bodies of the vertebræ on their posterior surface, as well as anastomotic twigs to connect the arches across the vertebræ.

Distribution to the vertebræ and the cord.

The *intraspinal veins* cannot be dissected unless they are injected. They consist of two anterior longitudinal veins, which extend the whole length of the spinal canal behind the bodies of the vertebræ; of veins from the bodies of the vertebræ; and of a plexus of veins beneath the plates or arches of the vertebræ.

Veins within the spinal canal are large.

a. The *anterior longitudinal veins* are close to the bodies of the vertebræ, one on each side of the common ligament uniting those bones; and are irregular in outline, owing to certain constrictions near the intervertebral foramina. They receive opposite the body of each vertebra the vein from that bone; and they send outwards, through the intervertebral foramina, branches of communication with the veins outside the spine in the neck, the dorsal region, and the loins.

Anterior longitudinal

are on bodies of vertebræ.

b. *Veins of the bodies of the vertebræ.*—Within the canals in the

Veins of

the ver-  
tebræ

bodies of the vertebræ are contained large veins, that join on the front of each vertebra with veins in that situation ; and unite together, behind, into one trunk, that passes from the bone by the large aperture on the posterior surface. Escaped from the bone, the trunk divides into two branches that run, one to the right another to the left, to open into the large longitudinal veins.

Posterior  
spinal  
veins are  
in con-  
tact with  
laminæ.

c. The *posterior spinal veins* form a plexus between the dura mater and the laminæ of the vertebræ. A large vein may be said to lie on each side of the middle line, which joins freely with its fellow, and with the anterior longitudinal vein by lateral branches. Into this plexus the small veins on the outside of the laminæ pour their contents. Branches from these vessels are directed to the intervertebral foramina, where they end in the veins at the roots of the transverse processes.



## CHAPTER VII.

## DISSECTION OF THE PERINÆUM.

## SECTION I.

## PERINÆUM OF THE MALE.

*Directions.*—THE perinæum should belong to the abdomen in the division of the body, and its examination should be made before that of the abdomen, because the distinctness of many of the parts is destroyed soon after death. Before the body is placed in the position suited for the dissection, the student may practise passing the catheter along the urethra.

Before  
the dis-  
section  
pass ca-  
theter.

*Position of the body.*—Whilst the body lies on the back it is to be drawn to the end of the dissecting table, till the buttocks hang slightly over it. A moderately sized block is then to be placed beneath the pelvis, to raise the perinæum to a convenient height. The legs are to be raised and kept out of the way by the following means:—After the thighs are bent upon the trunk, and the knees also bent, the limbs are to be fastened in that position with a cord. For this purpose make one or two turns of the cord round one bent knee (say the right), carry the cord beneath the table, and encircling the opposite limb in the same manner, fasten it finally round the right knee. When the position has been arranged, let the student raise the scrotum, and place a small bit of cotton wool or tow within the anus, but let him avoid distending the rectum.

Place the  
body in  
position,

and  
fasten  
upwards  
the legs.

*Superficial limits, and marking of the surface.*—The perinæal space in the male is limited on the surface of the body by the scrotum in front, and by the thighs and buttocks on the sides and behind. This region is of a dark colour, and is covered with hairs. About its centre is the aperture

The  
surface  
presents

of the anus, which is posterior to a line extended from the the anus, anterior part of the one ischial tuberosity to the other. In front of the anus the surface is slightly convex, and presents a raphé, a longitudinal prominent line or *raphé*, which divides this hollow on side of anus, part of the space into two halves. Between the anus and the tuberosity of the ischium the surface is somewhat depressed, especially in emaciated bodies, and corresponds to the hollow of the subjacent ischio-rectal fossa. The margin and folds and veins around that opening. of the anal aperture possesses numerous converging folds, but these are more or less obliterated by the position of the body and the distension of the rectum; and projecting oftentimes through and around the opening are some dilated hæmorrhoidal veins (hæmorrhoids).

Bound-  
ing parts  
around,  
same as  
those of  
outlet of  
pelvis.

*Deep boundaries.*—The deep boundaries of the perinæal space will be ascertained, in the progress of the dissection, to correspond to the inferior aperture or the outlet of the pelvis. The limits may be made out by referring to a dry or prepared pelvis, on which the ligaments remain entire; and the student should trace, on the body, the individual boundaries with his finger. In front, is the arch of the pubes with the subpubic ligament; and at the posterior part is the tip of the coccyx. On each side, from before backwards, is that portion of the innominate bone, which consists of the ramus of the pubes and the ramus and tuberosity of the ischium; and still farther back is the great sacro-sciatic ligament extending from the tuberosity of the ischium to the tip of the coccyx. The space included within these boundaries has the form of a lozenge, and measures about four inches from before backwards, and three inches between the tuberosities of the ischium. A line from the front of the tuberosity of one side to the corresponding point on the other, will divide the perinæal space into two triangular parts. The anterior (urethral) half contains the penis and the urethra, with their muscles and accessory parts. The posterior (rectal) half is occupied by the lower end of the large intestine, with its muscles, &c. The depth of the perinæum from the anus to the bladder may be said to be generally about three inches, but this measurement varies much in different bodies.

Form  
of the  
space  
and mea-  
sure-  
ments.  
A line  
between  
the tube-  
rosities  
divides  
it into  
two.

Depth  
of the  
space.

## POSTERIOR HALF OF THE SPACE.

This portion of the perinæal space contains the lower end of the rectum, surrounded by its elevator muscle and by the muscles acting on its opening — the anus. The gut, however, does not occupy the whole of the interval between the pelvic bones; for on each side is a space, the ischio-rectal fossa, in which is much loose fat, together with the vessels and nerves that supply the end of the gut.

Contents and

general position.

*Dissection.*—The skin is to be raised from this division of the perinæum by the employment of the following cuts: —One is to be made across the perinæum at the front of the anus, and is to be extended rather beyond the tuberosity of the ischium on each side; a second is to be carried a little behind the tip of the coccyx, in the same direction and for the same distance. The two transverse cuts are then to be connected by carrying the knife along the middle line and around the anus. The two flaps of skin, thus marked out, are to be raised and thrown outwards from the middle line: in detaching the skin from the margin of the anus, the superficial sphincter muscle may be injured, without care, for it is close to the skin. The dissector should first trace that muscle back to the coccyx, and then forwards beneath the remaining piece of skin.

Dissection

of sphincter ani.

The next step is to bring into view the hollow of the ischio-rectal fossa, between the side of the rectum and the tuberosity of the ischium: on the left side the fat is to be cleared out of it without reference to the vessels and nerves, but on the opposite side a special dissection is to be made of these. To clean out the fat from the left fossa, begin at the outer margin of the sphincter, and from that point proceed forwards and backwards. In front the dissection should not extend beyond the anus, whilst behind it should lay bare the margin of the gluteus maximus. On the inner side of the hollow the fibres of the levator ani (sometimes very pale) and of the coccygeus are to be dissected; and on the outer boundary, the pudic vessels should be denuded, as they lie in a canal formed by fascia.

Difference in exposing the ischio-rectal fossa.

Dissection of left ischio-rectal fossa,

On the opposite side it is not necessary to clean the mus- and of

that on  
right  
side,  
seeking  
vessels  
and  
nerves,

cular fibres when following the vessels and nerves. If the student begins at the outer border of the sphincter, he will find the inferior hæmorrhoidal vessels and nerve, which he may trace outwards to their trunks (pudic vessels and nerve): some branches of the nerve are to be followed forwards to their junction with two other nerves, the superficial perinæal and inferior pudendal. In the posterior angle of the space there is a small offset of the fourth sacral nerve; and sometimes, external to it, one or more branches of the sciatic nerve and artery are found turning round the border of the gluteus. Near the front of the fossa is a superficial perinæal artery and nerve (of the pudic); and the last, after communicating with the hæmorrhoidal nerve, leaves the fossa in front. The trunks of the pudic vessels and nerve may be laid bare on the outer wall.

Situa-  
tion of  
the fossa.

The *ischio-rectal fossa* is the space intervening between the rectum and the ischial part of the innominate bone.

Form.

*Form, size, and boundaries.*—On a vertical section the interval would appear to be triangular, with its apex above and its base towards the surface. Its width is about one inch at the base, and its depth about two inches; but it is larger behind than before. It is filled by a soft granular fat. The inner side of the space is very oblique, and is bounded by the levator ani muscle, and slightly by the sphincter; but the outer side is straight, and corresponds to the obturator muscle and the fascia covering it. In front it is limited by the triangular ligament (to be afterwards seen); and behind by the great sacro-sciatic ligament and the largest gluteal muscle.

Dimen-  
sions.

Bound-  
aries.

Pudic  
vessels  
on the  
outer  
wall,

and  
nerves  
in the  
space.

First cut  
in litho-  
tomy  
enters  
this  
space.

*Position of vessels.*—Along the outer wall are the pudic vessels and nerve; these lie in a tube of fascia, being one inch and a half from the margin of the tuberosity of the ischium, but towards the front of the space they approach nearer to the edge of the ramus of that bone. Crossing the centre of the space are the inferior hæmorrhoidal vessels and nerve,—branches of the pudic. At the anterior part, for a short distance, is a superficial perinæal nerve (of the pudic); and in the posterior part is a small branch of the fourth sacral nerve. Into this space the surgeon sinks his knife in the first incisions in the lateral operation of lithotomy; and as he carries the knife from before backwards,



he will divide the superficial hæmorrhoidal vessels and nerve.

**MUSCLES.**—Connected with the lower end of the rectum are three muscles, two sphincters (external and internal) and the levator ani. Muscles of rectum.

The **EXTERNAL SPHINCTER** (sphincter ani externus) is a flat, thin, orbicular muscle, which is pointed in front and behind, and surrounds the lower part of the rectum. As in other orbicular muscles, the fibres form ellipses around a central aperture. The muscle *arises* posteriorly from the tip of the coccyx by a fibrous band, and from the superficial fascia in front of that bone. The fibres pass forwards to the anus, where they separate to encircle that aperture, and having again united in front of it, are *inserted* into the superficial fascia and the central point of the perinæum. External sphincter surrounds rectum. Origin.  
Insertion.  
 The sphincter is close beneath the skin, and partly conceals the levator ani. The outer border projects over the ischio-rectal fossa, and the inner is contiguous to the internal sphincter. Connections.

The **INTERNAL SPHINCTER** (sphincter ani internus) is situate around the extremity of the intestine, internal to the preceding muscle, and will be seen by removing the mucous membrane. The fibres of this muscle are pale, and of a finer texture than those of the other sphincter. Sometimes they encircle the lower part of the rectum in the form of a band, and are quite separate from the surrounding muscular fibres; at other times they are connected before or behind with the contiguous muscles. The muscle may be considered to be only a band, about a third of an inch deep, of the circular fibres of the large intestine. Internal sphincter is a pale band around the end of the gut. Inserted into common point sometimes.

The **LEVATOR ANI** muscle can be seen now only in part, and the external sphincter should be detached from the coccyx, that its insertion may be more apparent. The muscle descends from the inner aspect of the innominate bone to be *inserted* along the middle line, from the coccyx to the central point of the perinæum. The most posterior fibres are connected to the side of the coccyx; and between that bone and the rectum the muscles of opposite sides are united in a central tendinous line. The middle fibres are blended with the anal muscles and the side of the intestine (rectum). Whilst the anterior are joined with the fibres of Insertion of levator ani to coccyx, to tendon in front of it; to rectum, and to centre of perinæum.

the opposite muscle, in front of the rectum, in the central point of the perinæum. This muscle bounds the ischio-rectal fossa on the inner side.

**ARTERIES.**—The inferior hæmorrhoidal is the only named branch of the pudic artery that is now dissected. Some other small branches of the pudic and sciatic are also seen.

The *inferior hæmorrhoidal artery* arises from the trunk of the pudic, internal to the tuberosity of the ischium; it divides into branches that pass inwards across the ischio-rectal fossa, and end in the skin, and the sphincter and levator ani muscles. On the rectum this artery anastomoses with the upper and middle hæmorrhoidal branches, and with the artery of the opposite side. In a well-injected body, some cutaneous branches may be seen to run forwards to the anterior part of the perinæum, and to communicate with the superficial perinæal branch. A *vein* accompanies the artery.

Other small branches of the pudic artery cross the front of the ischio-rectal fossa, and supply the anterior part of the levator ani muscle.

*Branches of the sciatic artery* appear on the inner aspect of the gluteus maximus at the back of the fossa; some end in that muscle, and others are continued round its border to the surface.

**NERVES.**—The branches of nerves are the inferior hæmorrhoidal, an offset of the fourth sacral nerve, and some branches of the small sciatic nerve.

The *inferior hæmorrhoidal nerve* is most frequently a branch of the pudic, though it may have a separate origin from the sacral plexus. Accompanying the artery of the same name across the ischio-rectal fossa, it reaches the margin of the anus, where it terminates in offsets to the integument and the sphincter muscle. Other cutaneous offsets of the nerve turn forwards over the fossa, and communicate with the superficial perinæal nerve, and with the inferior pudendal (of the small sciatic) on the margin of the thigh.

The *hæmorrhoidal branch* of the *fourth sacral nerve* reaches the ischio-rectal fossa by piercing the fibres of the coccygeus, or by passing between that muscle and the levator ani. Appearing in the posterior part of the fossa, close to

the coccyx, the nerve ends by supplying the external sphincter, and the integument behind the anus. supplies sphincter.

One or two *cutaneous branches* of the *small sciatic nerve* turn round the lower border of the gluteus, in their course to the integuments on its surface. Cutaneous offsets of small sciatic.

ANTERIOR HALF OF THE PERINÆAL SPACE.

In the anterior part of the perinæal space the tube of the urethra is lodged, as this comes from the interior of the pelvis to the surface of the body. It is supported about midway between the bones by a fibrous structure, named the triangular ligament. Muscles are collected around it, to aid in the expulsion of the urine: some of these are before, and some behind the triangular ligament before alluded to. The vessels and nerve lie, as in the posterior half, along the outer side, and send inwards offsets. Contents and general position of parts.

Supporting the anterior part of the urethra is the penis: this body with its muscles and vessels has to be examined generally with the other contents of this division of the perinæal space.

*Dissection.*—To raise the skin from the anterior part of the perinæum, a transverse cut is to be made at the back of the scrotum, and continued for a short distance (two inches) on each thigh. A second incision along the middle line will allow the flaps of skin to be reflected. Incisions to raise the skin.

After the reflection of the skin the superficial fascia, covering the front of the perinæal space, is to be blown up by means of a blow-pipe introduced beneath it at the posterior part. Each side is to be inflated to demonstrate the fact that a partition exists behind in the middle line: at the same time, it will be evident that there is another partition between the space and the thigh, for the air does not pass along the limb. The student is next to cut through the superficial fascia, on the left side, from the scrotum to the ischio-rectal fossa, and to remove some cellular membrane, in order to bring into view the line of attachment of that fascia to the bones externally, and to the triangular ligament posteriorly: the septum along the middle line should also be defined. To demonstrate more completely the partition of the superficial fascia between the perinæal Blow up superficial fascia, and reflect it. Define partition between

thigh  
and pe-  
rinæal  
space.

space and the thigh, which is connected with the rami of the pubes and ischium, it will be necessary to take away, on the left side, the fat from the fascia lata of the thigh, external to the line of the bones before mentioned.

On right  
side seek  
inferior  
puden-  
dal  
nerve.

Amongst the fat of the thigh on the right side, the student should seek the inferior pudendal nerve, which pierces the fascia lata about one inch anterior to the tuberosity of the ischium, and the same distance from the margin of the ramus of that bone; and should trace its junction with the inferior hæmorrhoidal nerve in the fat. Afterwards this nerve is to be followed forwards to where it enters beneath the piece of the superficial fascia in the middle line.

Superfi-  
cial fas-  
cia.

The *superficial fascia* of the anterior half of the perinæum is continuous with that of the rest of the body, extending on each side to the thigh, in front to the scrotum, and backwards around the anus. Its depth, and the quantity of fat in it will vary with the condition of the body. It resembles the superficial fascia of the groin and the upper part of the thigh, in having two strata;—one is a subcutaneous fatty stratum, continuous with that in other parts of the body; and the other is a deeper membranous layer, which is of limited extent, and is connected with the firm subjacent structures. Air blown beneath the fascia has been seen to pass only forwards to the scrotum; and this direction is given to it by the connections of the deeper layer on the under surface.

Its thick-  
ness va-  
ries.

Resem-  
bles that  
of groin,  
in having  
two lay-  
ers.

Con-  
nections  
of deep  
layer.

An examination of the deep or membranous stratum will show it to have the following attachments:—On the outer side it is fixed to the rami of the pubes and ischium, external to the line of the crus penis and its muscle, extending as low as the tuberosity of the ischium. Posteriorly the stratum bends down to join the triangular ligament of the perinæum; but in front it is unattached, and is continued to the scrotum and the penis. By means of similar connections on both sides, a pouch is formed over the anterior half of the perinæal space underneath the superficial fascia. From the under surface of this part of the fascia a septum dips downwards, and divides the subjacent space posteriorly into two parts; but anteriorly this partition is less perfect or disappears. Should urine be effused beneath the membranous part of the fascia, the fluid will necessarily be directed for-

Forms a  
pouch,  
open in  
front;  
this  
divided  
by a  
septum.

Course  
of effused  
urine.



wards, through the scrotum, to the penis and the front of the abdomen.

*Dissection.*—The superficial vessels and nerves are to be traced beneath the superficial fascia, on the right side of the perinæum, by cutting through it there in the same manner as on the left side. One long slender artery is the superficial perinæal, which gives a transverse branch near its commencement: sometimes there are two superficial branches. Two superficial perinæal nerves are to be found with the artery; and the inferior pudendal is to be traced forwards to the scrotum. Communications are to be sought between these nerves anteriorly, and between one of the perinæal and the inferior hæmorrhoidal posteriorly; and all the nerves are to be followed back to their origin.

Dissec-  
tion of  
nerves;  
and ves-  
sels on  
right  
side.

*ARTERIES.*—The arteries beneath the fascia, viz. superficial and transverse perinæal, are branches of the pudic, and are two or three in number.

Super-  
ficial  
vessels  
of pudic.

The *superficial perinæal* branch is given off from the pudic artery in front of the branch to the rectum. Perforating usually the base of the triangular ligament, it turns forwards over or under the transverse muscle, and beneath the superficial fascia, to the back of the scrotum, where it ends in flexuous branches for that part. As the vessel lies beneath the fascia, internal to the rami of the ischium and pubes, it supplies offsets to the muscles beneath; and in front, it anastomoses with the external or superficial pudic arteries. Sometimes there is a second superficial perinæal branch.

Super-  
ficial  
perinæal

ends in  
scrotum,

and sup-  
plies the  
muscles.

At the origin of the superficial perinæal, some other *muscular branches* pass inwards to the front of the levator ani.

Other  
muscu-  
lar  
branch-  
es.

The *transverse artery* of the perinæum arises from the preceding, or at the same spot, and is directed transversely to the middle of the perinæal space, where it is distributed to the integuments and the transverse muscles. It anastomoses with the one of the opposite side.

Trans-  
verse  
artery.

Branches of *veins* correspond to those of the artery, and open into the trunk of the pudic vein.

Veins  
with the  
arteries.

*NERVES.*—There are three long cutaneous nerves of the scrotum, viz. the inferior pudendal from the small sciatic, and two superficial perinæal branches from the pudic nerve.

Cuta-  
neous  
nerves  
of scro-  
tum.

The *superficial perinæal nerves*, two in number, are named anterior and posterior from their relative position at their origin: they arise from the perinæal branch of the pudic nerve.

Two su-  
perficial  
perinæal.

Posterior

crosses over fossa to the scrotum,

and anterior has same anatomy as posterior ;

muscular branches ;

both are joined and distributed to scrotum and penis.

Inferior pudendal nerve

ends in scrotum, and joins superficial perinæal.

Other offsets of small sciatic.

Dissection of muscles of the urethra and penis.

or nerves.

*a.* The *posterior branch* appears at the front of the ischio-rectal fossa, and entering beneath the superficial fascia, is continued forwards with the artery of the same name to the back of the scrotum. Whilst in the fossa, the nerve gives inwards an offset to the integuments in front of the anus, and this communicates with the inferior hæmorrhoidal nerve.

*b.* The *anterior branch*, appearing somewhat farther forward than the other, passes either over or under the transverse muscle, and accompanies the posterior branch to the scrotum. At its origin muscular offsets are furnished to the levator ani muscle.

Other *muscular branches* arise from the pudic nerve at the same spot as the preceding nerve, but these will be afterwards examined.

The superficial perinæal branches communicate with one another, and the posterior one is joined by the inferior pudendal nerve. At the scrotum they are distributed by long slender filaments, some of which reach as far as the under surface of the penis. In the female these nerves supply the labia pudendi.

The *inferior pudendal nerve* is a branch of the small sciatic ; it pierces the fascia lata about one inch in front of the tuberosity of the ischium, and coursing forwards along the inner part of the thigh, enters beneath the superficial fascia of the perinæum ; finally, it passes forwards with the superficial perinæal nerves, and ends in the outer part and the front of the scrotum. A communication takes place between this nerve and the posterior of the two superficial perinæal branches. In the female the inferior pudendal nerve is distributed to the labium.

On the surface of the thigh some other offsets (internal branches) of the small sciatic nerve may be observed.

*Dissection.*—For the dissection of the muscles, the superficial fascia, as well as the vessels and nerves that have been examined, must be taken away from the anterior half of the perinæal space : it will be also necessary to remove a thin subjacent aponeurotic layer from the muscles. The muscle in the middle line is the accelerator urinæ ; and in cleaning it the student is to follow two fasciculi of fibres, the posterior and anterior, which are prolonged from it. On the outer side of the space is the erector penis ; and behind, passing horizontally between the other two, is the transverse muscle.

The student should seek, on the right side, the branches of

nerves to the muscles: to the erector penis there is a separate branch, and beneath the transversalis is the offset that supplies the other two muscles and the urethra.

MUSCLES. — Superficial to the triangular ligament, in the anterior half of the perinæal space, are three muscles, viz. the erector penis, the accelerator urinæ, and the transversalis perinæi. Other muscles of the uræthra are beneath the triangular ligament and will be subsequently seen.

Three muscles above triangular ligament.

*Central point of the perinæum.* — Between the urethra and the rectum is a white fibrous spot, to which this term has been applied. It occupies the middle line, being, as the name expresses, nearly in the centre of the perinæum: in it most of the muscles acting on the rectum and the urethra are united; and it serves as a common point of support to the space.

Central point.

where muscles join.

The ERECTOR PENIS is the most external of the three muscles, and is narrower at each end than in the middle. It covers the crus penis, and its fibres arise from the inner surface of the tuberosity of the ischium further back than the attachment of the crus of the penis, and from the ramus of the pubes on each side of the crus. Superiorly the muscle ends in an aponeurosis, and is inserted into the inner and outer surfaces of the crus penis. The muscle rests on the crus of the penis and the bone.

Erector penis.

Origin.

Insertion.

The ACCELERATOR URINÆ muscle lies on the urethra along the middle line of the perinæum. The muscles of opposite sides join through the interposition of a median tendon. Each muscle arises from the common tendon along the middle line and from the central point of the perinæum. The fibres are directed outwards, curving around the convexity of the urethra, and give rise to a thin muscle, which has the following insertion: — The most posterior are lost on the anterior surface of the triangular ligament. The anterior fibres, which are the longest and best marked, turn round the penis to be inserted on its outer aspect anterior to the erector; and, according to Kobelt\*, they send a tendinous expansion over the dorsal vessels of the penis. Whilst the middle or intervening fibres turn round the urethra,

Accelerator urinæ.

Origin at middle line.

Insertion by three parts.

\* *Die Männlichen und Weiblichen Wollust-Organen*, von G. L. Kobelt, 1844.

Covers  
the ure-  
thra, and  
sur-  
rounds  
it in a  
sling.

passing between it and the body of the penis, and join in a central tendon with the muscle of the opposite side. The accelerator muscle covers the bulb, and the urethra for two inches in front of the triangular ligament. If the muscle be cut through on the right side, and turned off the urethra, the insertion on the opposite aspect of that tube will be apparent.

Com-  
pressor  
of the  
bulb.

Some of the deeper fibres, that immediately surround the bulb, have been described as a separate stratum by Kobelt. These are separated by a cellular layer from the superficial, and join those of the opposite side by a small tendon above the urethra. The name *compressor hemisphærium bulbi* has been proposed for it by that anatomist.

Trans-  
versalis  
perinæi.

Origin.

Ends in  
central  
point  
of peri-  
næum.

The TRANSVERSALIS PERINÆI is a small thin muscle, which lies across the perinæum opposite the base of the triangular ligament. *Arising* by a tendon from the inner aspect of the ascending ramus of the ischium, the fibres run inwards, and join in the central point of the perinæum with the muscle of the opposite side, and with the sphincter ani and the accelerator urinæ. Behind this muscle the superficial fascia dips down to join the triangular ligament.

Acces-  
sory  
trans-  
versalis.

Sometimes there is a second small muscular slip anterior to the transversalis, which has been named *transversalis alter*; this throws itself into the accelerator muscle.

A trian-  
gular  
space  
between  
the  
three  
muscles  
de-  
scribed.

Now the three muscles above described have been separated from one another by the dissection, they may be seen to enclose a triangular space, of which the accelerator urinæ forms the inner boundary, the erector penis the outer side, and the transversalis perinæi muscle the base. In the area of this interval is the triangular ligament of the urethra, with the superficial perinæal vessels and nerves. Into the posterior part of this space the knife enters during the deeper incisions in the operations of lithotomy; and as the instrument is carried backwards in the direction of the external incision, it will cut the transverse muscle and artery, and probably the superficial perinæal vessels and nerves.

The  
knife  
enters  
this in  
litho-  
tomy.

Dissec-  
tion to  
see  
trian-  
gular  
liga-  
ment.

*Dissection.*—For the display of the triangular ligament, the structures that are superficial to it, viz. the muscles and the crus penis are to be detached in the following way:—On the left side the accelerator urinæ is to be removed completely from the front of the ligament, and the erector muscle



from the crus of the penis. The same steps may be repeated on the right side, if it is thought desirable; but the dissector should observe, before cutting away the muscles, the branches of the nerve to them: one nerve is also to be traced to the urethra. Next, the crus penis is to be detached from the bone on the left side, and, if necessary, on the right side also; but this must be done with care so as not to cut the triangular ligament at the same time, and not to injure near the pubes the terminal parts of the pudic artery to the penis.

The *triangular ligament of the urethra* (perinæal aponeurosis) occupies the anterior part of the pubic arch, and supports the urethral canal. The ligament is of a triangular form, with the apex above and the base below; and is about one inch and a half in depth. On the sides it is fixed to the rami of the pubes and ischium, beneath the crura penis. Its apex is prolonged on the front of the symphysis pubis, and joins the periosteum. Its base is turned towards the rectum, and is partly attached and partly free; in the middle line it is connected with the central point of the perinæum, whilst laterally it is sloped towards the bone, so that it measures less in the centre than at the sides: connected with the lower border, is a thin fascia that covers the surface of the levator ani muscle in the ischio-rectal fossa. The anterior surface is in contact with the muscles in the anterior half of the perinæal space, and the superficial fascia is united to it near the lower border. Perforating the ligament about one inch below the symphysis pubis is the canal of the urethra, but the margin of the opening, that gives passage to the tube, is blended by means of fibres with the tissue of the urethra. About midway between the preceding opening and the symphysis pubis, is the aperture for the dorsal vein of the penis; and external to the last, near the bone on each side, the terminal parts of the pudic nerve and artery to the penis perforate the ligament. The triangular ligament is composed chiefly of transverse fibres, but it is so thin as to allow the vessels and the muscular fibres to be seen through it. Beneath the ligament are the membranous part of the urethra, with its muscles, vessels and glands, as the subsequent dissection will show.

Triangular ligament of urethra.  
Extent and form.

Attachments.

Anterior surface.

Apertures in it for urethra,

for dorsal vein of penis, and for dorsal vessels and nerves.

Consists of fibres.

Parts beneath.

In some anatomical works the triangular ligament of the urethra Dis-

ferent  
view of  
triangular  
ligament.

is said to consist of two layers (anterior and posterior), that enclose the membranous part of the urethra with its muscular fibres. The structure, which has been described as the posterior layer, is part of the fascia lining the interior of the pelvis, and is not perforated by the membranous canal of the urethra.

Dissection.

*Dissection.*—The muscles connected with the urethra behind or beneath the ligament will be reached by cutting with care, on the left side, the triangular ligament near its attachment to the bone, and raising and turning inwards the piece of membrane. By a little cautious dissection, and the removal of some veins, the following objects will come into view with the undermentioned position :—

Parts  
beneath  
triangular  
ligament.

*Parts beneath the ligament.*—Near the base of the ligament is a narrow transverse muscle, which is directed to the bulb of the urethra. Coming downwards to the urethra, from behind the ramus of the pubes, is the fasciculus of fibres of the compressor urethræ muscle, which surrounds the membranous part of the urethra. And below the urethra are the two glands of Cowper. Beneath the bone (rami of the ischium and pubes) are the pudic artery and nerve, the former giving its branch to the bulb; and below the pubes is the subpubic ligament. Deeper than all, the student will be able to recognise the layer of the pelvic fascia that separates these parts from the cavity of the pelvis.

Muscles  
of urethra.

**MUSCLES.**—The muscles beneath the triangular ligament, which are connected with the membranous part of the urethra, are two in number, viz. a deep transverse muscle, and a constrictor of the urethral passage.

Deep  
transverse.

Origin.

The DEEP TRANSVERSE muscle of the perinæum (elevator urethræ, Santorini) is a thin flat band, on a level with the base of the triangular ligament. It *arises* externally from the upper part of the ramus of the ischium, and occasionally from the ramus of the pubes, and is directed inwards below the tip of the bulb and the membranous part of the urethra, to join (sometimes by a tendon) the muscle of the opposite side, and to be inserted into the central point of the perinæum. This muscle conceals Cowper's gland near the bulb, and is frequently placed over the artery of the bulb.

Termination.

Constrictor  
of urethral  
passage

The CONSTRICTOR MUSCLE of the urethra (constrictor isthmi urethralis) encloses the membranous part of that tube, from the bulb to the prostate gland. It consists of two

parts, viz. one of transverse fibres, both above and below the urethra, which are connected on each side to the arch of the pubes; and a deeper layer of circular fibres.

The *transverse* part of the muscle arises by aponeurotic fibres from the descending ramus of the pubes, for the distance of half or three quarters of an inch; but this attachment is not evident unless the muscle has been dissected from behind. From this origin the fibres pass inwards, and separate near the urethra into two layers, of which one passes over, the other under that canal; in the middle line these unite, sometimes by tendinous bands, with the muscle of the opposite side. Or the fibres may be described as extending across the perinæum from the one lateral attachment to the other, and enclosing the tube of the urethra in their passage like the sphincter ani encircles the rectum.

Transverse part arises from pubes,

and ends in middle line,

over and under urethra.

The deeper *circular* part surrounds the urethra between the bulb and the prostate; its fibres do not reach outwards to the bone, but are blended with the transverse fibres of the other portion of the muscle.\*

Circular part.

The *glands of Cowper* will be found by cutting through the transverse muscle: they are situate below the membranous part of the urethra, one on each side of the middle line, and close behind the bulb. Each gland is about the size of a pea, and is made up of many small lobules. Connected with each is a minute duct, nearly an inch in length, which perforates obliquely the wall of the urethra (corpus spongiosum), and opens into the urethral canal about half an inch in front of the triangular ligament: the aperture of the duct in the ordinary condition of the parts does not admit a bristle. These bodies are sometimes so small as to escape detection, and they appear to decrease in size with advancing age.

Cowper's glands.

Situation and size.

Length and termination of the duct.

*Dissection.* — The student may complete the examination of the perinæum by tracing out the pudic vessels and nerve, and their remaining branches. From the point of its divi-

Dissection of the pudic vessels and nerve.

\* Further information respecting this muscle may be obtained by consulting the *Septemdecim Tabulæ* of Santorini; a Paper by Wilson (James), in the first volume of the *Med. Chirur. Transactions*; the Work of Mr. Guthrie, *On the Anatomy and Diseases of the Neck of the Bladder and Urethra*; and the Treatise of J. Müller, *Ueber die Organischen Nerven der erectilen Männlichen Geschlechts Organe*, &c.

sion into two branches (dorsal branch of penis and branch of the corpus cavernosum) beneath the crus, the artery is to be followed backwards along the outer wall of the right ischio-rectal fossa. The pudic nerve is exposed at the same time, and should any of the branches be cut away, the corresponding ones may be sought on the opposite side.

Pudic  
artery

The *pudic artery* is a branch of the internal iliac ; it enters the perinæal space through the small sacro-ischiatic notch, and is distributed to the perinæum and the genital organs.

courses  
along  
ramus of  
ischium

Entering the posterior part of the ischio-rectal fossa, the artery extends forwards along the outer wall about one inch and a half above the tuberosity of the ischium, and is contained in an aponeurotic canal, which attaches it to the fascia covering the obturator muscle : but at the base of the triangular ligament the vessel is near the margin of the ramus of the pubes. It then ascends beneath the triangular ligament, and along the ramus of the os pubis nearly to the subpubic ligament, where it perforates the triangular ligament, and divides into the artery of the body, and that of the dorsum of the penis.

and of  
pubes,

and ends  
on penis.

Branch-  
es not  
yet seen  
are :

The *branches* of the vessel in the perinæal space are numerous. The superficial offsets, viz. inferior hæmorrhoidal, transverse perinæal, and superficial perinæal, have been examined : the remaining, for the supply of the penis and the urethra, are subjoined :—

Artery of  
bulb  
beneath  
triangu-  
lar liga-  
ment.

The *artery of the bulb* of the urethra is a branch of considerable size, and arises near the base of the triangular ligament. Passing almost transversely inwards beneath the ligament, and about half an inch from the base of it, the artery reaches the bulb of the urethra, and enters its spongy structure. Near the urethra it furnishes a small branch to Cowper's gland.

Its si-  
tuation  
varies.

The distance of this branch from the base of the ligament depends upon its origin at a point nearer the front or back of the perinæal space. If the vessel arises farther behind than usual, it may be altogether below the base of the ligament, and cross the front of the ischio-rectal fossa ; but if it arises more anteriorly, as when it comes from an accessory pudic branch (see below), its position will be higher than the level of the bulb. From the size of the vessel its place is important in the operation of lithotomy : in the case first mentioned, it would be liable to be cut across, whilst in the last it would be altogether out of the way of the knife.

The im-  
portance  
of this  
in litho-  
tomy.

Artery

The *artery of the cavernous structure* of the penis (art. corporis



cavernosi) is one of the terminal branches of the pudic. At first of body of penis. this small vessel lies between the crus penis and the bone, but it soon enters the cavernous structure of the penis, and ramifies in it.

The *dorsal artery of the penis* is in direction and size the continuation of the pudic; it runs upwards like the preceding between the crus penis and the bone, and reaches the dorsum of the penis Artery of dorsum of penis. by passing between the layers of the suspensory ligament. Its distribution with the accompanying nerve is noticed at page 465. It is much smaller in the female than in the male.

*Accessory pudic.* — In some cases the pudic is not large enough to supply all the branches above described to the penis and the urethra. Then one or more will be contributed by an accessory artery, which leaves the pelvis, in front, by piercing the triangular ligament. The source of this artery Accessory pudic artery, source. is the internal iliac, like that of the pudic.

The *pudic vein* has the same connections, and the same branches as the artery, with the exception that the dorsal vein of the penis does not join it. Pudic vein.

The *pudic nerve* is derived from the sacral plexus, and distributes offsets corresponding to the branches of the pudic artery. Accompanying the blood vessels, the nerve enters the posterior part of the ischio-rectal fossa, and supplies there the inferior hæmorrhoidal (p. 442.), and a large perinæal branch. Much diminished in size, it continues with the artery without branching, pierces the triangular ligament Pudic nerve is with artery and ends like it on penis. of the urethra near the pubes, and is continued onwards to the dorsum of the penis with the dorsal branch of the pudic artery; its termination is described at page 465. The following are its offsets:—

The *perinæal branch* is distributed to the perinæum: it first supplies the superficial perinæal nerves, which have been already seen (p. 445.), and then extends forwards below the pudic artery, nearly to the base of the triangular ligament, where it ends in offsets to the muscles, as well as to the bulb of the urethra. Perinæal branch ends in the following

*Muscular branches.* — One turns outwards to enter the under surface of the erector penis; others pass beneath the transversalis, supplying it and the accelerator urinæ; and one or two other slender filaments pierce the triangular ligament, and supply the muscles beneath it. muscular off-sets.

The *nerve of the bulb* is a long slender branch that supplies, like the artery, the spongy structure investing the canal of the urethra. Some of its filaments run for a great distance on the surface before entering the corpus spongiosum urethræ. Nerve of the bulb.

Parts  
cut in  
litho-  
tomy.

*Parts cut in the operation of lithotomy.*—A review of the relative position of the parts in the perinæum will bring to mind those that must be injured in reaching the bladder, and those that are to be avoided.

In cut-  
ting  
from  
the sur-  
face to  
the staff,

In making the external incisions the knife is entered in the middle line of the perinæum, one inch in front of the anus, and is drawn backwards, on the left side, to midway between the tuberosity of the ischium and the anus. In this proceeding the skin and the superficial fascia, and the inferior hæmorrhoidal vessels and nerves, lying across the ischio-rectal fossa, would be cut; and the transverse perinæal muscle and artery, with, possibly, the superficial perinæal vessels and nerves, may be then divided. In the subsequent attempt to reach the staff, when the knife is introduced into the anterior part of the wound, the lower part of the triangular ligament and the deep transverse urethral muscle will be divided; and when the knife is placed within the groove of the staff, the membranous part of the urethra, with the circular muscular fibre about it, will be cut. Lastly, as the knife is pushed along the staff into the bladder, it incises in its progress the membranous part of the urethra, and part of the substance of the prostate gland with the large vessels around it.

and in  
running  
knife  
along  
staff into  
bladder.

Parts to  
be avoid-  
ed are  
rectum,

The several parts to be avoided in the stages of the operation are the following:—In the first incisions in the ischio-rectal fossa, the rectum may be cut if the knife is turned inwards across the intestine, instead of being kept parallel with it, and if the gut is not kept out of the way with the fore-finger of the left hand. The pudic vessels on the outer wall of the ischio-rectal fossa may be wounded near the anterior part of that hollow, where they approach the margin of the ramus of the pubes; but, posteriorly, they are very securely lodged inside the projection of the tuberosity of the ischium. Whilst making the deeper incisions to reach the staff, the bulb and its artery lie immediately in front of the knife, and will be entered if the incisions are made too far forward; but the vessel must necessarily be cut, when it arises farther back than usual, and crosses the front of the ischio-rectal fossa in its course to the bulb of the urethra. In dividing the prostate gland the edge of the knife is to be turned outwards and downwards, in the direction of a line

pudic  
vessels,

bulb and  
its ar-  
tery,

ejacula-  
tory  
duct.

from the urethra through the left lateral lobe of that body, so as not to injure the ejaculatory duct below. The whole of the prostate and its fibrous capsule are not to be cut through, otherwise the urine may be effused beneath the peritoneum. Capsule of the prostate gland.

When the dissection of the perinæum is completed, the flaps of skins are to be fastened together, after some preservative fluid has been used, and the limbs are to be put down.

## SECTION II.

### PERINÆUM OF THE FEMALE.

IN the female the perinæum differs from the like region in the male more in the external form than the internal anatomy; but it has special parts distinguishing it, viz. the aperture of the vagina surrounded by its sphincter, and the aperture of the vulva with the labia. Perinæum of female has special parts.

*Surface marking.*—On the surface of the perinæal space in the middle line, there are two apertures, viz. those of the anus and vulva, which are separated from one another by an interval of about an inch; the former is situate relatively rather farther back than in the male, and the vulva is in the situation of the scrotum of the other sex. Bounding the vulva are the labia majora, one on each side. Within the vulva, at the upper part, is the clitoris, with two small membranous folds, labia minora, extending downwards from it. Below the clitoris is the small aperture of the urethra; and still lower down is the vagina, whose opening is sometimes partly closed by a thin piece of membrane, the hymen. Along middle, apertures of anus and vulva. Parts within vulva.

*Deep boundaries.*—The deep boundaries of the perinæum are alike in both sexes; but in the female the outlet of the pelvis, corresponding to the perinæum, is larger than that of the male. In this sex the perinæum is not so deep. Parts bounding space are same in both sexes.

*Dissection.*—The steps of the dissection are much the same in both sexes, and the same description will serve, generally, for the perinæum both of the male and the female. First, the dissection of the ischio-rectal fossa is to be made; and afterwards the muscles, vessels, and nerves of the pos- Take first ischio-rectal fossa.

terior half of the perinæal space are to be examined. (See description of the MALE PERINÆUM, p. 439.)

Then  
examine  
anterior  
half of  
peri-  
næum.

Next the skin is to be taken from the anterior half of the perinæal space, as in the male; and the transverse incision in front is to be made at the anterior part of the vulva. The attachments of the superficial fascia are then to be looked to, and the cutaneous vessels and nerves are to be traced beneath it (p. 443.).

Superfi-  
cial  
fascia.

*Superficial fascia.*—The description of this structure in the male will serve for the anatomy of it in the female with these modifications; that in this sex it is less perfect and of less extent, in consequence of the aperture of the vulva; and that it is continued forwards through the labia majora (the homologue of the scrotum) to the inguinal region.

Dissec-  
tion of  
the mus-  
cles.

*Dissection.*—The labia and the superficial fascia are to be removed, to follow the sphincter vaginæ muscle around the opening of the vagina. The two other muscles that are exposed at the same time (transversalis perinæi and erector clitoridis) resemble those in the male.

Sphinc-  
ter  
vaginæ.

Origin.

Inser-  
tion.

Erector  
clito-  
ridis.

Trans-  
versalis.

To ex-  
pose tri-  
angular  
liga-  
ment.

Triangu-  
lar liga-  
ment.

To see  
muscles  
of ure-  
thra.

The SPHINCTER VAGINÆ is an orbicular muscle around the orifice of the vagina. Posteriorly it is attached to the central point of the perinæum, where it mixes with the sphincter ani and transversalis muscles; and its fibres are directed forwards, some on each side of the vagina, to be *inserted* into the body of the clitoris.

The ERECTOR CLITORIDIS resembles the erector of the penis in the male, though it is much smaller. The *transversalis* is similar to the same muscle in the male. The one description will suffice for these parts in both sexes (p. 447.).

*Dissection.*—To see the triangular ligament of the urethra, the erector and the crus clitoridis are to be detached from the bone, and the outer fibres of the sphincter vaginæ are to be removed.

The *triangular ligament* transmits the urethra, but is not quite so strongly marked as in the male; its extent is partly interrupted behind by the large aperture of the vagina (p. 455.).

*Dissection.*—By cutting through the ligament in the same way as in the male, the deep muscles, with the pudic vessels and nerve and their branches, will be arrived at. Afterwards the trunks of those vessels, and that of the pudic nerve, are to be traced backwards.



The DEEP TRANSVERSE MUSCLE (depressor urethræ, Santorini) has the same origin externally as in the male, and it meets its fellow at the middle line. Santorini described the muscle as passing over, instead of below the urethra; hence the name given to it by its discoverer. Deep transverse muscle.

The CONSTRICTOR MUSCLE of the urethra resembles that of the male in its origin from the pubes, and its disposition around the urethra. Constrictor urethræ.

The description of the *pudic artery* (p. 452.) will serve for both sexes, except that the branch in the female, corresponding to the artery of the bulb in the male, is furnished to the vagina. The terminal branches are much smaller too in the female. Pudic vessels.

The *pudic nerve* has the same peculiarity as the artery with respect to the branches to the vagina, and the smaller size of the terminal part of the nerve on the clitoris. Pudic nerve.

## CHAPTER VIII.

## DISSECTION OF THE ABDOMEN.

## SECTION I.

## WALL OF THE ABDOMEN.

Directions for the dissection.

THE dissector of the abdomen may be reminded that the perinæum is included in the part of the body assigned to him. And he is to keep in mind that he has not only to finish the dissection of that region, but to proceed as far as the end of Section 3. before the body is turned for the examination of the back.

Position of the body.

*Position.*—The body will be sufficiently raised by the blocks placed beneath the thorax and buttocks, according to the directions given in the dissection of the limbs; but the dissector should see that the chest is higher than the pelvis. After the abdomen has been inflated by an aperture through the umbilicus, let the markings on the surface be first attended to.

Appearances on the front of the abdomen.

*Surface-marking.*—On its anterior aspect, the abdomen is for the most part convex, especially in fat bodies; whilst on the sides, between the ribs and the crest of the ilium, the surface is somewhat depressed. Along the middle line is a slight groove, corresponding to the linea alba, which presents about its centre the excavation of the umbilicus. Inferiorly the groove ceases a little above the pelvis, in the prominence of the pubes; and superiorly it subsides below the ensiform cartilage, in a hollow named the epigastric fossa. On each side of the middle line is the projection of the rectus muscle, and this is intersected in well-formed bodies by two or three transverse depressions.

Projections of pubes

Beneath the eminence of the pubes the student will be able to recognise with his finger the symphysis pubis, and to trace outwards from it the crest of the os pubis which leads to the spinous process. If the finger is still carried outwards

to the crest of the innominate bone, it will detect the firm band of Poupart's ligament, and sometimes a few inguinal glands. Rather above and to the outside of the pubes, the opening of the external abdominal ring may be felt, and the prominence of the spermatic cord descending through it to the testicle may be perceived. The internal abdominal ring is still to the outer side, though it cannot, usually, be recognised on the surface by the finger; but its position may be ascertained by taking a point midway between the symphysis pubis and the crest of the innominate bone, and a little above Poupart's ligament. Attached to the front of the symphysis pubis in the male are the penis and the scrotum.

and Poupart's ligament.  
Abdominal rings.

*Dissection.*—The incisions requisite to raise the skin from the sides and front of the belly are the following:—One cut is to extend outwards over the side of the chest from the ensiform cartilage to about midway between the sternum and the spine, if this has not been already made by the dissector of the upper limb. A second incision is to be begun in the middle line midway between the umbilicus and the pubes, and to be carried outwards to the crest of the ilium, and along the crest till it ends opposite the first cut; lastly, the hinder extremities of those two incisions are to be connected along the side of the chest and the belly. The piece of skin thus marked out is to be raised towards the middle line, and the cutaneous vessels and nerves are to be sought in the fat at the undermentioned spots:—

Raise the skin.

Along the side of the abdomen are the lateral cutaneous nerves, five or six in number, which are in a line with the corresponding nerves of the thorax; they give offsets backwards, and are then directed forwards with small cutaneous arteries. On the crest of the ilium, near its front, is the branch from the last dorsal nerve; and still farther back on the crest, is the cutaneous branch of the ilio-hypogastric nerve. Near the middle line the small anterior cutaneous nerves will be found; these are uncertain in number and size, and are directed outwards in the integuments.

Position of cutaneous nerves.

The piece of skin that covers the lower part of the abdomen or the groin is next to be thrown downwards, on both sides, by means of an incision along the middle line to the root of the penis. After its reflection, the cutaneous vessels

Take the skin from the groin.

and nerves are to be dissected on the right side, and the superficial fascia on the left.

Seek  
vessels  
and  
nerves  
in right  
groin.

To make the necessary dissection on the right side, all the fascia that is superficial to the vessels is to be raised in the same manner as the piece of the skin. The vessels that will then appear are the superficial pudic on the inside, the superficial epigastric in the centre, and there may be an offset of the superficial circumflex iliac artery on the outside. Some inguinal glands are seen along the line of the reflected fascia. Two cutaneous nerves are to be sought; one, the ilio-inguinal, comes out through the abdominal ring, and descends to the thigh; the other, ilio-hypogastric, appears in the superficial fascia above, and rather outside the abdominal ring.

Separate  
super-  
ficial  
fascia  
into  
layers  
in left  
groin.

In the dissection of the fascia, on the left side, two strata or layers are to be made out, one above and one beneath the vessels. The layer that is superficial to the vessels is to be raised by means of one transverse cut, not much above Poupart's ligament, from the spine of the ilium to the middle line, and another along the middle line to the pubes: the position of the subjacent vessels marks the depth of the layer; and when these are reached, a flap of the fascia like that of the skin, is to be thrown down towards the thigh. To define the thinner under stratum, cut it across in the same manner as the other layer, and then detach it with the vessels on it from the tendon of the external oblique muscle. This stratum, like the preceding, is to be traced around the cord to the scrotum; and as the student follows it downwards, he will find it connected with Poupart's ligament, and inseparably joined with the fascia lata close below that structure.

Super-  
ficial  
fascia  
  
is di-  
vided  
into two  
layers.

The *superficial fascia* is a single layer over the greater part of the abdomen, and lies between the skin and the special fascia investing the muscles; but in the groin it is divided into a subcutaneous and a deeper layer by the vessels and the glands.

The sub-  
cuta-  
neous  
layer  
contains  
fat,

*a.* The *subcutaneous layer* contains the fat, and therefore varies in appearance and thickness in different bodies; for it is sometimes divisible into several strata, whilst at others it is somewhat membranous near the thigh. This layer is continuous with the cutaneous fatty covering of the thigh, and



with that of the rest of the abdomen; and if it is traced to the limb, it is found to be separated from Poupart's ligament beneath, by the superficial vessels and glands. Internally it is continued to the penis and the scrotum, where it loses its adipose tissue; and after investing the testicle, the layer is prolonged to the superficial fascia of the perinæum.

except  
in the  
penis  
and scro-  
tum.

*b.* The *deeper layer* of the superficial fascia (aponeurosis of the fascia lata, Scarpa) is thinner and more membranous than the other, and is closely united to the tendon of the external oblique by fibrous bands, especially towards the linea alba. Like the subcutaneous part of the fascia, this layer is continued upwards on the abdomen, and inwards to the penis and the scrotum: in this last part it becomes very thin, and, having passed through the scrotum, reaches the perinæum, where it has attachments to the subjacent parts as before specified (p. 444.). Towards the top of the limb it extends only a very short distance, and ends a little below Poupart's ligament, by joining the fascia lata across the front of the thigh; as it passes over the ligament it is closely joined to that band by a thin membrane.

Deeper  
layer is  
thin and  
mem-  
branous;

Special  
charac-  
ters and  
disposi-  
tion in  
scrotum  
and peri-  
næum.

Is joined  
to Pou-  
part's  
liga-  
ment,

and ends  
on fascia  
lata.

Attach-  
ments  
deter-  
mine  
course  
of ef-  
fused  
urine.

Should urine be effused from rupture of the urethra, it will be directed through the scrotum, by reason of the attachments of the superficial fascia in the perinæum, and then upwards along the cords to the abdomen. From the disposition of the deep layer across the thigh, it is evident that the fluid cannot pass down the limb, whilst its progress over the front of the abdomen is uninterrupted.

In the female the superficial fascia of the groin is separable into two layers, and the disposition of each is nearly the same as that in the male; but the part that is continued to the scrotum in the one sex, enters the labium in the other, in its course to the perinæum. In the female the round ligament of the uterus is lost in the superficial fascia of the groin.

Fascia in  
the fe-  
male.

CUTANEOUS NERVES. — The nerves in the superficial fascia are chiefly derived from the trunks of the lower five or six intercostal nerves; for the lateral cutaneous branches along the side of the belly are offsets from those nerves, whilst the anterior cutaneous branches along the front are the terminal parts of the same trunks. Two cutaneous off-

Cuta-  
neous  
nerves

are de-  
rived  
from  
two  
sources.

sets from the lumbar plexus, viz. the ilio-hypogastric and ilio-inguinal, are present at the lower part of the abdomen.

Lateral cutaneous of the intercostal,

which divide into

posterior and

anterior branch.

The *lateral cutaneous nerves* of the abdomen emerge between the digitations of the external oblique muscle, in a line with the same set of nerves on the thorax, and the lowest are the most posterior. As soon as they appear on the surface they divide, with the exception of the last, into an anterior and a posterior branch.

The *posterior branches* are of small size, and are directed backwards to the integuments over the latissimus dorsi muscle.

The *anterior branches* run forwards in the superficial fascia nearly to the edge of the rectus muscle, and supply the integuments on the side of the belly: they furnish offsets to the digitations of the external oblique muscle.

Last dorsal nerve.

The lateral cutaneous branch of the *last dorsal nerve* is larger than the rest, and does not divide like the others. After piercing the fibres of the external oblique muscle, it is directed over the crest of the ilium to the surface of the gluteal region.

Anterior cutaneous nerves of intercostal.

The *anterior cutaneous nerves* of the abdomen reach the surface by piercing the sheath of the rectus: in the integuments they turn outwards towards the lateral cutaneous nerves. The number, and the place of exit of these small nerves from the abdominal wall, are very uncertain.

Ilio-hypogastric of lumbar plexus.

The *ilio-hypogastric nerve* is distributed on the surface by two pieces: one lies over the crest of the ilium (iliac branch), the other ramifies on the lower part of the abdomen (hypogastric branch).

Iliac branch.

The *iliac branch* is close to the crest of the innominate bone behind the last dorsal nerve, and enters the integument of the gluteal region: its size and its position on the bone are dependant upon the development and the situation of the offset of the last dorsal nerve.

Hypogastric branch.

The *hypogastric branch* pierces the aponeurosis of the external oblique muscle above the external abdominal ring, and is distributed, as the name expresses, to the integument of the lower region of the abdominal parietes.

Ilio-inguinal nerve of the plexus.

The *ilio-inguinal nerve* becomes cutaneous through the external abdominal ring, and having perforated the deeper layer of the superficial fascia, descends to the scrotum and the upper part of the thigh.

Vessels from two sources.

CUTANEOUS VESSELS.—Some cutaneous vessels are found with both sets of nerves on the abdomen: with the lateral

cutaneous nerves are branches from the intercostal arteries, and with the anterior cutaneous are offsets from the internal mammary and epigastric vessels. In the groin, are three small superficial branches of the femoral artery, viz. pudic, epigastric, and circumflex iliac: these last are dissected on the right side.

The *lateral cutaneous arteries* have the same anatomy as the nerves they accompany. They are directed towards the front of the abdomen, and end about the outer edge of the rectus muscle. The *anterior cutaneous* vessels are irregular in number and in position, like the nerves. After piercing the sheath of the rectus, they run outwards with the nerves towards the other set of branches.

*Branches of the femoral artery.* — These three cutaneous offsets turn upwards from the thigh, between the layers of the superficial fascia, and ramify in the integuments of the genital organs, and those of the lower part of the abdomen. The greater portion of these vessels appears in the dissection of the thigh.

The *external pudic branch* (superficial) crosses the spermatic cord. to which it gives offsets, and ends in the integuments of the under part of the penis.

The *superficial epigastric branch* ascends over Poupart's ligament, near the centre, and is distributed in the superficial fascia as high as the umbilicus. Its size varies very much.

The *circumflex iliac branch* lies usually below the level of the crest of the ilium, and sends only a few offsets upwards to the abdomen.

Small *veins* accompany the arteries, and join the internal saphenous vein in the thigh.

The *glands of the groin* are three or four in number, and lie over the line of Poupart's ligament. They are placed between the two layers of the superficial fascia, and receive the lymphatics from the abdomen, from the upper and outer part of the thigh, and from the superficial parts of the genital organs. Their efferent ducts pass downwards to the saphenous opening in the thigh to enter the abdomen.

*Dissection.* — After the examination of the superficial fascia with its vessels and nerves on the abdomen, the student may make the dissection of the cutaneous coverings of the penis and scrotum. The skin may be divided along the dorsum of the penis, and thrown to each side; and the

Both lateral

and anterior cutaneous.

From femoral artery these branches:

External pudic.

Superficial epigastric.

Circumflex iliac.

Veins.

Inguinal glands.

Ducts enter thigh.

Dissection of coverings of penis.

skin of the scrotum is then to be reflected by means of a vertical incision on the left side.

**Tegumentary covering of penis** *Cutaneous coverings of the penis and scrotum.*—The penis is attached to the front of the pubes by a suspensory ligament, and is provided with a tegumentary covering, and with vessels and nerves.

**is thin, and without fat,** **forms prepuce** On *the penis* the tegumentary covering is continuous with that of the abdomen, but the superficial fascia loses the fat that it possesses in most other parts of the body, and acquires special characters.—Around the end of the penis it forms the loose sheath of the prepuce in the following way:—when the skin has reached the extremity, it is reflected backwards as far as to the base of the glans, constituting thus the double layer of the prepuce; it is afterwards continued over the glans, and joins the mucous membrane of the urethra at the orifice on the surface. At the under part of the glans, and behind the aperture of the urethra, the integument forms a

**and frænum.**

**Sebaceous glands,**

**and in scrotum.**

small triangular fold, *frænum preputii*. Where the integument covers the glans it is very thin, and in some cases assumes the character of a mucous membrane; and behind the glans are some sebaceous follicles — *glandulæ odoriferæ*.

*In the scrotum.*—The superficial fascia becomes thin, and of a reddish colour. If it is cut through, the student will perceive that the prolongation sent around the cord on one side, does not communicate with that on the other side; and that the two pouches come in contact in the middle line, and form the septum scroti.

**Muscular nature of fascia.**

The superficial fascia in the scrotum and penis, and in the front of the perinæum contains muscular fibre cells, to which the corrugation of the skin is owing. This contractile structure is named the *tunica dartos*.

**Dissection of vessels and nerves.**

*Dissection.*—By removing the cellular membrane from the root of the penis and the front of the symphysis pubis, the suspensory ligament will be defined. And the dorsal arteries, nerves, and vein of the penis, which are seen in the preceding step, are to be followed forwards in the superficial fascia.

**Suspensory ligament of penis.**

**Attachments.**

The *suspensory ligament of the penis* is a rather deep band of fibrous tissue, of a triangular form, which is attached by its apex to the front of the symphysis pubis near the lower part. Widening as it descends, the ligament divides



into two pieces, which are fixed to the upper surface of the body of the penis, and are prolonged on it for some distance. In the interval between the layers are the dorsal vessels and nerves of the penis.

Contains vessels and nerves.

*Dorsal vessels and nerves.* — The arteries and nerves on the dorsum of the penis, are the terminal parts of the pudic trunks of each side. The vein corresponding to the arteries enters the front of the pelvis through the triangular perinæal ligament.

Source of vessels and nerves.

The *dorsal artery*, one on each side, appears between the layers of the suspensory ligament, and extends forwards to the glans, where it ends in many branches for that structure: in this course the artery supplies the integuments and body of the penis. It may be derived from the *accessory pudic* (p. 453.).

Dorsal artery of penis, a branch of pudic. Peculiarities.

The *dorsal vein* is a single trunk, and commences by numerous branches from the prepuce and the glans penis. The course of the vein is backwards by the side of the artery, between the layers of the suspensory ligament, and then through the triangular ligament of the urethra, to join the prostatic plexus of veins. In its extent along the penis the vein receives branches from the erectile structures of that body.

Dorsal vein ends in prostatic plexus.

Each *dorsal nerve* takes the same course as the artery to the glans penis, and ends like it in numerous branches to that part. It furnishes a large branch to the corpus cavernosum penis, and other offsets to the integuments of the dorsum, the sides, and the prepuce of the penis.

Dorsal nerve of pudic.

In the female these vessels are much smaller than in the male, and they occupy the upper surface of the clitoris.

Vessels on clitoris.

*Dissection.* — The surface of the external muscle of the abdominal wall is next to be freed from fascia on both sides of the body. It is not advisable to begin cleaning this muscle in front, because there it has only a thin aponeurosis, and is readily removed with the fat. Behind, however, the muscle is thick and fleshy, and cannot well be injured; whilst beginning the dissection at the posterior part, the student is to carry the knife obliquely upwards and downwards in the direction of the fibres. The thin aponeurosis before referred to is in front of a line extended upwards from the anterior part of the crest of the ilium; and as the dissector approaches this spot, he must be more careful not to injure it, especially at the upper part, where it lies on the margin of the ribs.

To expose external oblique muscle.

To de-  
fine ab-  
dominal  
ring.

On the right side, the margin of the external abdominal ring may be defined to show the cord passing through it; and on the left side, a thin fascia (intercolumnar), that is connected with the margin of that opening, is to be preserved. Lastly, the dissector should make evident the free margin of the external oblique muscle between the last rib and the crest of the ilium.

On side  
three  
flat mus-  
cles

*Muscles of the abdominal wall.*—On the side of the abdomen are three large flat muscles, which are named from their position to one another, and from the direction of their fibres. The most superficial muscle is the external oblique, the next one the internal oblique, and the last is the transversalis. Along the middle line the muscles have a vertical direction; in front are the rectus and pyramidalis, and behind the quadratus lumborum; these are incased by sheaths derived from the aponeuroses of the lateral muscles.

and their  
aponeu-  
roses in-  
case  
three  
vertical  
ones.

External  
oblique  
muscle is  
first.

Origin  
from  
ribs.

The EXTERNAL OBLIQUE MUSCLE is fleshy on the side, and aponeurotic on the fore part of the abdomen. It *arises* by fleshy points or digitations from the eight lower ribs; the five highest pieces, attached to the outer surface and the borders of the ribs, alternate with similar parts of the serratus magnus; and the three lowest, connected with the margins, interdigitate with the processes of origin of the latissimus dorsi muscle. From the attachment to the ribs, the fibres are directed over the side of the abdomen in the following manner:—the lower fibres descend almost vertically to be *inserted* into the anterior half of the crest of the ilium, at the outer margin; whilst the upper and middle fibres are continued forwards, the one set horizontally, the other obliquely, to the aponeurosis on the front of the belly.

Inser-  
tion into  
pelvis  
and linea  
alba.

Aponeu-  
rosis of  
the mus-  
cle  
covers  
front of  
the belly

Disposi-  
tion  
above  
and be-  
low.

The *aponeurosis* of the muscle occupies the anterior part of the abdomen, in front of a line from the eighth rib to the crest of the ilium, and is rather narrower about the centre, than either above or below. Along the middle line of the body this expansion ends in the linea alba,—the common point of union of the aponeuroses of opposite sides. Above, it is thin, and is continued on the rectus muscle to the pectoralis major and the ribs. Below, the fibres of the aponeurosis are stronger and more separate than above, and are directed obliquely downwards and inwards to the pelvis: some of them are fixed to the front of the pubes; whilst the

rest are collected into a firm band between the pubes and the crest of the ilium, which is named Poupart's ligament. Appearing through the aponeurosis, external to the linea alba, is a white line, the linea semilunaris, corresponding to the outer edge of the rectus muscle; and crossing between the two are three or four whitish marks, the lineæ transversæ. Numerous small apertures in the tendon give exit to cutaneous vessels and nerves; and near the pubes is the large opening of the external abdominal ring, which gives passage to the cord in the male, or the round ligament in the female.

Lines on it.

Apertures in it.

Abdominal ring.

*Connections.*—The muscle is subcutaneous. Its posterior border is usually free between the last rib and the crest of the ilium, and is contiguous to the edge of the latissimus dorsi, so that oftentimes a part of the internal oblique may be seen between them; but this border may be concealed by the latissimus dorsi muscle.

Connections.

*Parts of the aponeurosis.*—Besides the general arrangement of the aponeurosis over the front of the abdomen, the student is to examine more minutely the linea alba in the middle line; the external abdominal ring with the fascia prolonged from its margin; and the rounded border named Poupart's ligament.

Objects on the aponeurosis.

*Linea alba.*—This is the central line of union of the aponeuroses of opposite sides on the front of the abdomen. It extends from the xiphoid cartilage to the pubes, and serves as a ligament between those parts. Its breadth is wider above than below, and it is perforated here and there by small apertures, that allow masses of fat to protrude in some bodies. A little below the centre is the umbilicus; this projects now beyond the surface, though before the skin was removed there was a hollow corresponding to it: through it a piece of intestine may protrude from the abdomen.

In the linea alba the aponeuroses are united.

In its middle is umbilicus.

*External abdominal ring.*—This opening may be said to be an interval between the fibres of the aponeurosis as they diverge, near the pubes, to their attachment to two points of bone, at a little distance from one another. It is somewhat triangular in form, with the base at the crest of the os pubis, and the apex pointing upwards and outwards. The long measurement of the aperture is about an inch, and the transverse about half an inch. Its margins are named pillars,

External abdominal ring.

Form and situation.

Size.

Inner  
side or  
pillar.

Outer  
margin.

A fascia  
prolong-  
ed from  
the  
opening.

The  
cord in  
male,

and her-  
nial pro-  
trusion  
pass  
through.

Inter-  
column-  
nar  
fibres.

Attach-  
ment in-  
feriorly.

They  
cross  
upper  
part of  
ring,

and pro-  
duce the  
thin in-  
terco-  
lumnar  
fascia.

To see  
insertion  
of Pou-  
part's li-  
gament.

Throw  
down  
piece of  
external  
oblique.

and differ in strength:—the inner one is thin and straight, and is attached below, by means of the piece of the aponeurosis that forms it, into the front of the symphysis pubis, where it crosses over the corresponding piece of the opposite side. The outer margin is the strongest, and is not straight like the inner, but is bent around the spermatic cord, so as to form a kind of groove for it. This margin is continuous with Poupart's ligament, and is attached below to the spine or tuberosity of the os pubis. A thin membrane (intercolumnar or spermatic fascia) obscures the sides of the opening, and is derived from some intermarginal or intercolumnar fibres on the surface of the aponeurosis. The ring gives passage in the male to the spermatic cord, and in the female to the round ligament; in each case the transmitted part lies on the outer or lower margin or pillar as it passes through, and obtains a covering from the intercolumnar fibres. Through the same aperture the inguinal hernia protrudes from the wall of the abdomen.

The *intercolumnar fibres* form a layer over the aponeurosis at the lower part of the abdomen, and bind together its parallel fibres, so as to construct a resisting membrane. Inferiorly a bundle of the fibres is connected with the outer third of Poupart's ligament, and is extended back to the crest of the ilium. At the external abdominal ring they stretch from side to side (hence the origin of their name), and, becoming stronger and aggregated together, close the upper part of that opening. Moreover they are prolonged on the cord from the margin of the ring, and give rise to the membrane named *intercolumnar fascia*. On the left side, where the fascia is entire, this thin covering will be manifest on the surface of the cord, or on the round ligament.

*Dissection.*—To see the attachments and connections of Poupart's ligament, it will be necessary to reflect, on both sides of the body, the lower part of the aponeurosis towards the thigh. For this purpose an incision is to be carried through the aponeurosis from the crest of the ilium nearly to the linea alba. The aponeurosis is to be detached from the subjacent parts with the handle of the scalpel; and when it cannot be separated farther from the tendons beneath, near the middle line, it is to be cut in the direction of a vertical line to the symphysis pubis. After the triangular



piece of the aponeurosis has been thrown towards the thigh, the cord is to be dislodged from the surface of the ligament, to see the insertion of this band into the os pubis, and to lay bare the fibres that ascend therefrom to the linea alba, and are named triangular ligament.

*Poupart's ligament* is the lower border of the aponeurosis, which intervenes between the crest of the ilium and the pubes. Externally it is round and cord-like, and is attached to the anterior superior spine of the ilium; but internally it widens as it approaches the pubes, and is inserted into the spine of the os pubis and the pectineal line for about three quarters of an inch, so as to form a triangular looking piece, with its base directed outwards, which is named *Gimbernats ligament*. (See the DISSECTION OF THE THIGH.) The line of Poupart's ligament is not straight between its outer and inner attachment, but is curved downwards to the thigh, and retains this position as long as the fascia lata remains uncut. Its outer half is oblique, and is firmly united with the subjacent iliac fascia; along the line of union of the two the other lateral muscles of the abdominal wall are attached. Its inner half is placed over the vessels passing from the abdomen to the thigh, and beneath the spermatic cord.

Poupart's ligament.

Situation.

Outer and inner attachments:

last forms Gimbernats ligament.

Its direction,

and parts in contact with it.

*Triangular ligament*.—From the insertion of Poupart's ligament into the pectineal line, some fibres are directed upwards and inwards to the linea alba, where they become blended with the other tendons. As the fibres ascend, they diverge and form a thin band, to which the name *triangular ligament* has been applied.

Triangular ligament.

*Dissection*.—The remnant of the external oblique is now to be taken away, on both sides of the body, to see the parts that are covered by it. The muscle may be detached by carrying the scalpel through the digitations on the ribs back to the free border, and then through the attachment to the crista ilii. The muscle may be thrown forwards as far as it is practicable, after the nerves that cross the crest of the ilium are dissected out; but in raising it care must be taken not to detach the rectus muscle from the ribs, nor to cut through the tendon of the internal oblique near the same part. By the removal of the cellular membrane the underlying internal oblique muscle, with some nerves on its surface below, will be cleaned: at the lower border of the internal oblique the cremaster muscle is to be dissected out on the cord.

Dissection to expose internal oblique.

Parts covered by external oblique.

*Parts covered by external oblique.*—Beneath the external, is the internal oblique muscle, with the ribs and the intercostal muscles. At the lower part of the abdomen the outer muscle conceals the cord, and the branches of nerves from the lumbar plexus contained in the abdominal wall. The aponeurosis of the external oblique assists to form the sheath of the rectus.

Internal oblique muscle.

Origin from pelvis.

Insertion into the ribs and linea alba,

except lowest fibres.

Aponeurosis of the muscle.

Divides to incase rectus.

Attachments to chest,

and inferiorly.

Parts in contact with oblique.

The INTERNAL OBLIQUE MUSCLE is fleshy below and aponeurotic above, just the reverse of the preceding muscle; and its fibres (except the lowest) ascend across the direction of those of the external oblique. The muscle *arises* from the outer half of Poupart's ligament, from the anterior two thirds of the crest of the ilium, and from the tendon of the transversalis muscle (fascia lumborum) in the interval between the crest of that bone and the last rib. The fibres diverge on the abdomen to their destination:—The posterior fibres ascend to be *inserted* into the cartilages of the three lower ribs, and join the internal intercostal muscles of the two lowest spaces. The anterior or lower fibres arch downwards and inwards (from Poupart's ligament) over the spermatic cord, and end in the aponeurosis, near the pubes. And the intervening fibres pass obliquely to the aponeurosis.

The *aponeurosis* of the muscle covers the anterior part of the abdomen from the pelvis to the chest, and blends with its fellow along the middle line. Over the greater part of the front of the abdomen the aponeurosis incases the rectus muscle; but midway between the umbilicus and the pubes it is undivided, and lies in front of that muscle. Superiorly it is attached to the thorax after the following manner: the stratum that is superficial to the rectus is fixed to the ninth rib, and blends with the aponeurosis of the external oblique; and the stratum beneath the muscle joins, the cartilages of the eighth and seventh ribs and the ensiform cartilage. Inferiorly its fibres become more distinct and separate, as in the external oblique, and are inserted into the front of the os pubis, and into the pectineal line for half an inch, behind the attachment of Poupart's ligament.

*Connections.*—The internal is covered by the external oblique muscle. It is attached on all sides, except between Poupart's ligament and the os pubis, where it arches over the cord, and has the cremaster muscle contiguous to it. The

parts that are covered by the internal oblique cannot be seen till the muscle is reflected.

The CREMASTER MUSCLE is a fasciculus of fibres, that lies along the lower border of the internal oblique muscle, and is so named from suspending the testicle. Superiorly the muscle has attachments at the inner and outer sides similar to those of the internal oblique. Externally it is fleshy, and is attached to Poupart's ligament below the internal oblique, with which some of the fibres are connected, and it may also join the transversalis; but internally it is small and pointed, and is fixed, chiefly by tendon, to the front of the os pubis and the sheath of the rectus. Between those two points the fibres descend on the front and sides of the cord, forming loops with the convexity downwards; and the lowest loops are connected with the tunica vaginalis testis. The muscular fibres are united by cellular membrane so as to give rise to a covering on the front of the cord, which is named *fascia cremasterica*. Occasionally the fibres may be behind as well as on the sides and front of the cord.

Cremaster muscle.

Attachments: external fleshy, internal tendinous;

forms loops over the cord,

giving rise to cremasteric fascia.

*Dissection.*—On the left side of the body the student is not to make any further dissection of the abdominal wall; but the parts that have been reflected in the groin should be carefully replaced, until the examination of those parts in connection with hernia are returned to.

In left groin replace parts.

On the right side the dissection is to be carried deeper by the reflection of the internal oblique and the cremaster. The last muscle may be reflected from the cord by means of a longitudinal incision. To raise the internal oblique, it will be necessary to cut it through near the ribs, and near the crest of the ilium, and then to connect those incisions behind: its depth will be indicated by a cellular layer between it and the transversalis. In raising the muscle towards the edge of the rectus, the student must separate with great care the lower fibres from those of the transversalis, with which they are often conjoined; and must dissect out the trunks of the intercostal nerves and arteries, the last dorsal nerve, and the two branches of the lumbar plexus (ilio-hypogastric and ilio-inguinal) near the front of the crest of the ilium: the intercostal offsets that enter the muscle must be cut.

On right side of abdomen reflect cremaster and internal oblique.

*Parts covered by the oblique.*—The internal oblique con-

Parts

covered  
by inter-  
nal ob-  
lique.

ceals the transversalis muscle, and the vessels and nerves between the two. Near Poupart's ligament it lies on the spermatic cord and the fascia transversalis: the rectus muscle is concealed by the aponeurosis, and partly incased by it.

Trans-  
versalis  
muscle.

The TRANSVERSALIS MUSCLE forms the third stratum in the wall of the abdomen; like the former muscle, it is attached on all sides except where the spermatic cord lies, and takes origin from the pelvis, the chest, and the lumbar vertebræ: it has both an anterior and a posterior aponeurosis. At the pelvis it arises from the outer third of Poupart's ligament, and from the two anterior thirds of the crest of the ilium.

Origin  
from  
chest,  
loins,  
and  
pelvis.

At the chest it takes origin from the six lower ribs, viz. by tendon from the two lowest, and by fleshy processes from the under surface of the cartilages of the four next above. And it is connected with the lumbar vertebræ between the chest and the pelvis, by means of the posterior aponeurosis of the fascia lumborum. Most of the fibres are directed transversely to the aponeurosis in front: but the lower arch downwards above the spot at which the cord leaves the abdomen, and join the aponeurosis internal to that aperture.

Fibres  
end in  
aponeu-  
rosis.

Lowest  
arch  
down to  
pubes.

The  
aponeu-  
rosis  
passes  
beneath  
rectus  
to linea  
alba, ex-  
cept in-  
feriorly.

Its *aponeurosis* is widest inferiorly, as in the most external muscle. It is continued to the linea alba beneath the rectus, except midway between the umbilicus and the pubes, where it passes in front of that muscle to reach the middle line. Its attachment below to the os pubis is nearly the same as that of the aponeurosis of the internal oblique, for it is fixed to the front of the pubes, and to the pectineal line for about an inch, but beneath the insertion of the oblique muscle. At the insertion into the pubes, some of the fibres are spent on the transversalis fascia, and are connected with the deep arch.

Fibres  
to trans-  
versalis  
fascia.

At pel-  
vis joins  
that of  
internal  
oblique  
in con-  
joined  
tendon.

*Conjoined tendon.*—The aponeuroses of the oblique and transversalis muscles are united more or less near their attachment to the bone, and thus give origin to the conjoined tendon; but it must be remarked that the tendon of the oblique muscle seldom extends more than half an inch along the pectineal line, whilst that of the transversalis reaches an inch along the bony ridge, and forms the greater part of that structure.

Poste-

The *posterior aponeurosis* of the transversalis, or the



fascia lumborum, is described in the dissection of the back (p. 403.). rior aponeurosis.

*Connections of the muscle.*—Superficial to the transversalis are the two muscles before examined; and beneath it is the thin fascia transversalis, which separates it from the peritoneum. Its fleshy attachments to the ribs digitate with like processes of the diaphragm. The lower border is fleshy in the outer, but tendinous in the inner half, and is arched over the internal abdominal ring. Occasionally the muscle arises from Poupart's ligament as low down as the internal oblique, with which, and with the cremaster, it is then inseparably united. Connections of transversalis muscle.

*Dissection.*—To remove the aponeurosis from the rectus muscle, make a longitudinal incision through the tendinous sheath, and turn it to each side. A small muscle, the pyramidalis, will be exposed at the same time near the pubes. The dissector should take care of the nerves entering the outer border of the rectus. To expose rectus and pyramidalis.

The RECTUS MUSCLE extends along the front of the abdomen from the pelvis to the chest. The muscle is narrowest inferiorly, and is attached to the pubes by two tendinous processes;—one, internal to the other and the smallest, arises from the front of the symphysis, where it joins that of the opposite side; and the external process is attached to the crest of the pubes. Becoming wider towards the thorax, the muscle is inserted by three large fleshy processes into the cartilages of the three last true ribs; and the highest slip, which is also external, is attached to both the bone and the cartilage of its rib. The muscle is contained in an aponeurotic sheath, except above and below; and its fibres are interrupted at intervals by irregular tendinous lines, the *inscriptiones tendineæ*. Rectus muscle.  
Attachments to pubes.  
Insertion into ribs.  
Has cross tendons.

*Sheath of the rectus.*—The aponeurotic casing of the rectus muscle is derived from the splitting of the aponeurosis of the internal oblique; for one of the pieces passes before, the other under the muscle, and the two unite at the inner border. Inseparably united with the stratum in front of the muscle is the aponeurosis of the external oblique; and joined in a similar manner with that behind, is the aponeurosis of the transversalis. The sheath is deficient behind, both above and below. Above, the muscle rests on the ribs, without Its sheath,  
how formed.  
Its extent.

Deficient inferiorly.

the hinder stratum of the sheath, for this is fixed to the margin of the thorax. Below, midway between the umbilicus and the pubes, the internal oblique fails to incase the rectus, and passes altogether in front of it with the other aponeuroses; the spot where the sheath ceases inferiorly will be seen to be marked by a white, well-defined margin (the fold of Douglas) when the outer edge of the muscle is raised. Where the sheath is deficient, the rectus is in contact with the fascia transversalis.

Lineæ transversæ

are three or more. Situation.

The *Lineæ transversæ* are the tendinous intersections that cross the surface of the rectus. There are usually three of these lines at the following spots: one is opposite the umbilicus, another at the ensiform cartilage, and the third midway between the other two. If there is a greater number, the additional one will be below the umbilicus. These markings seldom extend the whole breadth or depth of the muscular fibres, more particularly above and below.

Linea semilunaris

is at edge of rectus.

*Linea semilunaris*.—This line which was before alluded to with the aponeurosis of the external oblique muscle, corresponds to the outer edge of the rectus, and reaches from the eighth rib to the outer part of the crest of the pubes: it marks the line of the division of the aponeurosis of the internal oblique muscle.

Pyramidalis muscle.

Attachment to pubes and linea alba.

The PYRAMIDALIS MUSCLE is triangular in form, and is placed in front of the rectus near the pelvis. The muscle arises by its base from the front of the os pubis, and is inserted by its apex into the linea alba, about midway between the umbilicus and the pubes. This small muscle is often absent.

Nerves in wall of abdomen.

NERVES.—Between the internal oblique and transversalis muscles, are the intercostal nerves; and near the pelvis, are the two branches of the lumbar plexus. Some arteries accompany the intercostal nerves, but they will be referred to with the vessels of the abdominal wall (p. 480.).

Intercostal nerves

are between oblique and transversalis.

a. The six lower *intercostal nerves* (p. 389.) enter the wall of the abdomen at the anterior part of the intercostal spaces. Placed between the two deepest lateral muscles, the nerves are directed forwards to the edge of the rectus, and then through this muscle to become cutaneous along the front of the abdomen. About midway between the spine and the linea alba, the nerves furnish cutaneous branches to

the side of the abdomen (lateral cutaneous, p. 462.); and whilst between the abdominal muscles they supply muscular branches, as well as offsets of communication one with another. A greater part of the lower than of the upper nerves is visible, because of the shortness of the inferior intercostal spaces.

The *last dorsal nerve* is placed below the twelfth rib, and therefore not in an intercostal space, but otherwise it has connections and distribution like those of the preceding. As it extends forwards to the rectus it sometimes communicates with the ilio-hypogastric nerve: its lateral cutaneous branch perforates the two oblique muscles.

Last dorsal nerve.

*b. Two branches of the lumbar plexus*, viz. ilio-hypogastric and ilio-inguinal, are contained for a certain distance between the muscles of the wall of the abdomen, as they course forwards to the surface of the body.

Branches of lumbar plexus.

The *ilio-hypogastric nerve* perforates the back of the transversalis muscle, near the crest of the ilium, and gives off the *iliac* or lateral cutaneous branch. The nerve then turns forward near the crest of the ilium, and is connected with its companion (ilio-inguinal), near the front of that bone. Perforating then the fleshy part of the internal oblique, and the aponeurosis of the external oblique near the linea alba, the nerve becomes cutaneous as before seen (p. 462.). The *iliac branch* pierces both oblique muscles, close to the crest of the ilium, to reach the gluteal region.

Ilio-hypogastric lies near crest of the ilium.

Furnishes cutaneous branch.

The *ilio-inguinal nerve* perforates the transversalis, near the front of the crest of the ilium, where it is connected with the preceding. The nerve afterwards pierces the internal oblique, to which it supplies branches, and coursing over that muscle, reaches the surface of the thigh through the external abdominal ring (p. 462.).

Ilio-inguinal issues through ring.

This nerve may be so small as to end by joining the ilio-hypogastric branch. In such case the ilio-hypogastric furnishes an offset that takes the usual place of, and corresponds in distribution to the ilio-inguinal nerve.

May be very small.

*Dissection.*—For the purpose of seeing the transversalis fascia, it will be necessary to raise, on the right side, the lower part of the muscle of the same name by two incisions; — one of these is to be carried through the fibres that are attached to Poupart's ligament; the other, across the muscle

Dissection of transversalis fascia.

from the crest of the ilium to the margin of the rectus. With a little care the muscle may be easily separated from the thin fascia beneath.

Fascia transversalis

is best marked in the groin.

Superiorly it decreases in strength.

Near Poupart's ligament is the internal abdominal ring.

Is fixed into the pelvis.

Is partly joined to Poupart's ligament, and partly not.

Situation of abdominal ring.

Dissection to trace process on cord.

Subperitoneal fat in the groin.

The *fascia transversalis* is a thin fibrous layer between the transversalis muscle and the peritoneum, which has been so named by Sir A. Cooper. In the groin or inguinal region where it is unsupported by muscles, the fascia is considerably stronger than elsewhere, and is joined by fibres of the aponeurosis of the transversalis muscle; but above that region it gradually decreases in strength, until at the thorax it becomes an unimportant cellular structure. In the part of the fascia now laid bare is an opening — the internal abdominal ring, which gives passage to the spermatic cord, or the round ligament, according to the sex. On the inner side of that opening the fascia is thinner than on the outer side, and is fixed internally into the os pubis and the pectineal line of that bone, behind the conjoined tendon with which it is united. When traced down to Poupart's ligament, this membrane is found to be connected to the posterior margin of that band along the outer half; but it passes down to the thigh in front of the blood vessels, along the inner half, being but slightly connected with the ligament, and forms the anterior part of a loose sheath (crural) around the vessels.

*Abdominal ring.*—The opening of the internal abdominal ring is situate midway between the symphysis pubis and the anterior superior spine of the ilium, and half an inch above Poupart's ligament. From its margin a thin tubular prolongation of the fascia is continued around the cord.

*Dissection.*—The prolongation of the fascia transversalis on the cord may be traced by cutting the fascia horizontally above the opening of the ring, and then longitudinally over the cord. With the handle of the scalpel the thin membrane may be reflected to each side from the subperitoneal fat. After the subperitoneal fat has been seen, let it be removed to trace the remains of the tube of peritoneum along the cord.

The *subperitoneal fat* forms a layer between the fascia transversalis and the peritoneum. Its depth varies much in different bodies, but the stratum is thicker at the lower part of the abdomen than elsewhere. A prolongation is sent from it along the cord. This structure will be more spe-



cially examined in the dissection of the wall of the abdomen from the inside.

The *peritoneum*, or the serous sac of the abdominal cavity, projects slightly forwards opposite the abdominal ring. Connected with it, at that spot, is a fibrous process, the remains of a prolongation from it to the testis in the fetus, which extends a certain distance along the front of the cord; but there is great variety in its condition. In one body the process can be followed only a very short distance, whilst in another it may be traced as a fine band to the tunica vaginalis of the testis. In other instances it may be sacculated at intervals, or, in rarer cases, it may form only one large bag in front in the cord: these conditions can be explained by an arrest in the changes usually taking place in the piece of the peritoneum that is prolonged to the testis, for should this be closed only opposite the abdominal ring, one large pouch or sac would be left in front of the cord, and should it be obliterated here and there, the sacculated state would result. Lastly, as a rare condition, the tube of peritoneum may be found unobliterated, so that a coil of intestine could descend in it from the abdomen.

Peritoneum of the groin is prolonged on the cord;

piece may be imperious, or sacculated,

or open.

In the female the tube of peritoneum sometimes remains pervious for a short distance in front of the round ligament; the unobliterated passage is named the canal of Nuck.

In female, partly open.

The SPERMATIC CORD extends from the internal abdominal ring to the testis, and consists of the vessels and the efferent duct of that gland, united together by coverings from the structures by or through which they pass. In the wall of the abdomen the cord lies obliquely, because its aperture of entrance amongst, is not opposite its aperture of exit from the muscles; but escaped from the abdomen, it descends almost vertically to its destination. As it lies in the passage, which has been named the inguinal canal, it is placed at first (beginning externally) beneath the internal oblique, and rests against the fascia transversalis; but beyond the lower border of the oblique muscle it rests on the upper surface of Poupart's ligament, and has the aponeurosis of the external oblique between it and the surface of the body, and the conjoined tendon behind it. Its different coverings are derived from the wall of the abdomen, there being a prolongation from each stratum, except from the transver-

Spermatic cord,

is oblique in the abdomen

and vertical beyond.

Connections with parts around.

Coverings.

salis muscle. Thus, in proceeding from within outwards, the student will find the following layers around the constituents of the cord:—first the sub-peritoneal fat, then the tube of the fascia transversalis, next the cremaster muscle—continuous with the internal oblique, afterwards the inter-columnar fascia from the external oblique muscle, and lastly the superficial fascia and the skin.

In female  
round li-  
gament  
is in  
place of  
cord.

The *round ligament*, or the suspensory cord of the uterus, occupies the inguinal canal in the female, and ends in the integuments of the groin. Its coverings are similar to those of the spermatic cord, except it wants, usually, the cremaster.

Dissec-  
tion.

*Dissection.*—The constituents of the cord will be displayed by turning aside the different surrounding layers, and removing the cellular membrane. The dissector should trace branches of the genito-crural nerve and epigastric artery into the cremasteric covering.

Constitu-  
ents of  
the cord.

*Vessels and nerves of the cord.*—In the cord are collected together the spermatic artery and veins that convey the blood to, and take it away from the testis; nerves and lymphatics of the testicle; and the vas deferens or the efferent duct.

Spermatic  
artery,

The *spermatic artery* is a branch of the aorta. It enters the cord through the internal abdominal ring, and descends to the testis, in which it ends: it distributes branches to the vas deferens and the epididymis. In the female, a branch from the *ovarian* artery (spermatic?) enters the round ligament. The *spermatic veins* leave the posterior part of the testicle, and receive branches from the epididymis: ascending in the cord, in front of the vas deferens, they divide and anastomose, and form the *spermatic plexus*.

veins,

Artery  
and  
nerve of  
the  
coverings  
of the  
cord.

The *cremasteric covering* of the cord has a separate artery and nerve. The *artery* is derived from the cremasteric branch of the epigastric (p. 481.), and is distributed to the coverings of the cord. The *genital branch* of the genito-crural nerve enters the cord by the internal abdominal ring, and ends in the cremaster muscle. Other filaments to the coverings of the cord come from the ilio-inguinal nerve.

Nerves.

The *nerves* of the testicle are derived from the spermatic plexus of the sympathetic in the abdomen; they accompany the spermatic artery. The *lymphatics* begin in the testis,

Lymph-  
atics.

and ascend along the cord, through the internal abdominal ring, to join the lumbar glands.

The *vas deferens* reaches from the testicle to the urethra, and is placed behind the other constituents of the cord; it will be easily recognised by its resemblance in feel to a piece of whipcord, when it is taken between the finger and the thumb. As it enters the abdomen through the opening in the fascia transversalis (internal ring), it lies on the inner side of the vessels of the testicle; and as it begins its descent to the pelvis, it winds behind the epigastric artery.

Vas deferens.  
Situation

and course.

*Dissection.*—A fibrous band below Poupart's ligament, which has been named the deep crural arch, will be found by cutting through the cord near the external ring, and raising it towards the inner abdominal ring: this thin band passes inwards to the os pubis, and is to be defined with care.

Dissection of deep arch

The remaining vessels of the abdominal wall, viz., the epigastric and circumflex iliac, and the ending of the internal mammary artery, are next to be dissected: the epigastric and mammary arteries will be seen, on turning up the outer edge of the rectus, one above and the other below; and the epigastric with its earliest branches may be further traced, by removing the fascia transversalis from it near Poupart's ligament. The circumflex iliac artery lies behind the outer half of Poupart's ligament, and should be pursued along the crest of the ilium.

and of the vessels.

*Deep crural arch.*—Below the level of Poupart's ligament is a thin band of fibres, which lies over the femoral vessels, and has received the name of deep *crural* arch from its position, and its resemblance to Poupart's ligament or the superficial crural arch.\* This fasciculus of fibres begins externally about the centre of the ligament, and is prolonged inwards to the pubes, where it is widened, and is inserted into the pectineal line at the abdominal aspect of Gimbernat's ligament. This structure is closely connected with the front

Deep crural arch.

\* Sometimes this structure is a firm distinct band, and is formed, as it would seem, by some of the lower fibres of the aponeurosis of the external oblique. At other times it is only a thickening of the fascia transversalis with fibres added from the tendon of the transversalis muscle. In six bodies, both male and female, that I examined carefully, I found the deep arch to be formed only by a thickening of the fascia transversalis.

of the femoral sheath, and is arched down on the inner side to be fixed to the bone.

Vessels  
in abdo-  
minal  
wall.

**VESSELS IN THE WALL OF THE ABDOMEN.**—On the side of the abdomen are the intercostal and lumbar arteries, with the intercostal nerves; in the sheath of the rectus are the epigastric and internal mammary vessels; and around the crest of the ilium is the circumflex iliac branch.

Inter-  
costal  
arteries.

The *intercostal arteries* issue from the spaces between the ribs, and enter the abdominal wall between the transversalis and internal oblique muscles: they extend forwards with the nerves, supplying the contiguous muscles, and anastomose with the internal mammary, epigastric, and lumbar arteries.

Lumbar.

*Lumbar artery.*—The vessel that accompanies the last dorsal nerve is furnished by the first lumbar artery.

Internal  
mammary.

*The internal mammary artery.*—The abdominal branch of this vessel (p. 263.) enters the wall of the abdomen beneath the cartilage of the seventh rib. Descending for a short distance in the sheath of the rectus, the artery enters the substance of that muscle, and anastomoses in it with the epigastric artery.

Muscu-  
lo-phre-  
nic.

The *musculo-phrenic* part of the same artery passes outwards along the margin of the thorax to the last intercostal space: it appears on the under surface of the diaphragm at the ninth rib, and gives offsets to that muscle and the lower intercostal spaces.

Epigas-  
tric ar-  
tery  
anasto-  
moses  
with in-  
ternal  
mam-  
mary in  
sheath of  
rectus.

The *epigastric artery* arises from the external iliac, about a quarter of an inch above Poupart's ligament; it ascends in the sheath of the rectus above the umbilicus, and divides into branches that enter the muscle, and anastomose with the internal mammary. In this course the vessel is first bent inwards, and ascends beneath the fascia transversalis; but it perforates that fascia, and enters the sheath of the rectus over the defined border at the posterior aspect. As it courses to the rectus, the artery passes beneath the cord and on the inner side of the internal abdominal ring; and is directed obliquely inwards, across the lower part of the abdomen, where it forms the outer boundary of a triangular space close to the edge of the rectus. The *branches* of the artery are numerous but inconsiderable in size;—

Connec-  
tions in  
wall of  
abdo-  
men.

Branch-  
es.

Pubic

*a.* The *pubic branch* is a small transverse artery, that runs behind Poupart's ligament to the posterior aspect of the pubes, and



anastomoses with a similar branch from the opposite side. Behind the pubes it communicates with a small offset from the obturator artery : the size of this anastomosis varies very much, but its situation is internal to the crural ring. joins obturator by an offset.

*b. A cremasteric branch* is furnished to the coverings of the cord as before mentioned. Cremasteric.

*c. Muscular branches* are given from the outer side of the artery to supply the abdominal wall, and to anastomose with the intercostal arteries. Other branches enter the rectus. Muscular.

*d. Some cutaneous offsets* pierce the rectus, and ramify in the integument with the anterior cutaneous nerves. Cutaneous.

Two *veins* are found with the epigastric artery ; finally these join into one and open into the external iliac vein. Epigastric veins.

*Peculiarities.*—The *position* of this artery on the trunk of the external iliac may be gradually shifted upwards, from the level of Poupart's ligament, as far as two inches and a half above it ; or the origin of the vessel may be below the ligament, being transferred to the superficial or the deep femoral artery. Peculiarities in origin.

*Union with branches.*—Frequently the epigastric furnishes the obturator artery to the pelvis ; in such case the small communicating offset, which is ordinarily given to the obturator, may be supposed to be enlarged. Or the epigastric may arise from the obturator—this having its usual course. May give off obturator.

The *circumflex iliac artery* arises from the outer side of the external iliac, opposite the epigastric, and then courses outwards around the crest of the ilium, as the name expresses. Having pierced the tube of membrane that surrounds the upper part of the femoral vessels, the artery lies at first below Poupart's ligament, but it next passes beneath the transversalis muscle to the middle of the crest of the ilium. Here the vessel pierces the transversalis, and is continued backwards, between it and the internal oblique, to anastomose with the ilio-lumbar branch of the internal iliac artery. Its *branches* are muscular and anastomotic. Circumflex iliac is in wall of abdomen, and anastomoses with ilio-lumbar.

Near the front of the crest of the ilium a small branch ascends between the internal oblique and transversalis muscles, supplying them, and anastomoses with the epigastric and lumbar arteries. As the vessel extends backwards it gives lateral offsets, that supply the neighbouring muscles, and communicate on the one side with the ilio-lumbar, and on the other with the gluteal artery. Muscular offsets.

The companion *vein* with this artery is formed by the junction of two collateral branches, like the epigastric, and Circumflex vein.

crosses the external iliac artery, nearly an inch above Poupart's ligament, to reach the iliac vein on the inner side.

## SECTION II.

### HERNIA OF THE ABDOMEN.

Inguinal  
hernia.

THE lower part of the wall of the abdomen, that has been reserved on the left side of the body, should now be dissected for the anatomy of inguinal hernia.

The dis-  
section  
on the  
left  
groin.

*Dissection.* — The skin, the superficial fascia, and the aponeurosis of the external oblique having been already reflected in the previous examination of the wall of the abdomen, the necessary dissection of the inguinal region will be completed by reflecting the internal oblique muscle. To raise upwards the muscle, its lower fleshy origin from Poupart's ligament must be detached. For this purpose let one incision be made across the fleshy part of the internal oblique, from the crest of the ilium towards the linea alba; and after the depth of the muscle has been ascertained by the cellular layer beneath it, let the lowest fibres be carefully cut through at their origin from Poupart's ligament. By detaching the muscle cautiously, the student will be able to raise it from the subjacent transversalis, so that it may be turned upwards on the abdomen: the separation of the two muscles just mentioned is sometimes difficult in consequence of their fibres being blended together, but a cellular interval, and a branch of the circumflex iliac artery, mark their intermuscular space. The cremaster muscle is then to be divided along the cord, and to be reflected to the sides.

Reflect  
oblique.

Clean  
subja-  
cent  
parts.

Let the dissector clean the surface of the transversalis muscle, without displacing its lower arched border, and trace with care the conjoined tendon of the internal oblique and transversalis, to show its exact extent outwards. The fascia transversalis and the spermatic cord should likewise be nicely cleaned. Crossing the interval apparent below the border of the transversalis muscle, is the epigastric artery, which lies close to the inner side of the internal abdominal ring, but beneath the fascia transversalis: a small piece of

the fascia should be cut away to show the vessel on the side of the abdominal ring.

**INGUINAL HERNIA.**—A protrusion of the intestine through the lower part of the abdominal wall above Poupart's ligament,—the part corresponding to the inguinal region, is named an inguinal hernia. The escape of the intestine in this region is predisposed to by the deficiency in the muscular strata, by the passage of the spermatic cord through the abdominal parietes, and by the existence of fossæ on the inner surface of the wall. The gut, in leaving the abdomen, either passes through the internal abdominal ring with the cord; or is projected through the part of the abdominal wall between the epigastric artery and the edge of the rectus muscle.

Situation of inguinal hernia.

Predisposition naturally.

Course it follows.

The hernia of this region is distinguished by the names external and internal, derived from its position to the epigastric artery; and by the terms oblique and direct, from its position in the abdominal wall; so that the hernia that comes through the internal abdominal ring with the cord is called synonymously external or oblique, whilst the hernia between the edge of the rectus and the epigastric artery is named, in like manner, internal or direct.

Two kinds, external or oblique;

internal or direct.

**EXTERNAL OR OBLIQUE INGUINAL HERNIA** leaves the abdomen with the spermatic cord, and traversing the inguinal canal, makes its exit from the wall of the abdomen by the external abdominal ring.

External or oblique.

*Anatomy.*—To acquire a knowledge of the anatomy of this hernia it will be necessary to study the space in which it lies (inguinal canal), the apertures by which it enters and leaves the wall of the abdomen (abdominal rings), and the coverings that it receives in its progress to the surface of the body.

Anatomy of parts concerned.

The *inguinal canal* is the interval between the flat muscles of the abdominal wall, which contains the spermatic cord in the male, and the round ligament in the female. Its direction is oblique downwards and inwards, being nearly parallel to Poupart's ligament; and its length is about one inch and a half. Superiorly it communicates with the cavity of the abdomen by the internal abdominal ring, and inferiorly ends on the surface at the external abdominal ring. Towards the surface of the body the canal is bounded, though unequally, by the two oblique muscles:—thus in

Inguinal canal.

Direction.

Length

Openings.

Boundaries next surface.

Next the  
abdomi-  
nal ca-  
vity.

the outer third of its extent (half an inch) it is formed by both oblique muscles; but at the inner or lower two-thirds (one inch) it is bounded in front only by the aponeurosis of the external oblique. Next the cavity of the abdomen the wall of the canal is constructed by the fascia transversalis, and the conjoined tendon of the internal oblique and transversalis, in this wise:—the fascia reaches about half an inch of the distance, like the internal oblique; and the conjoined tendon, with the fascia transversalis behind it, extends the rest of the way (an inch) along the posterior boundary. Occasionally the triangular ligament projects far enough outwards to take part in the formation of the posterior wall of the canal, behind the external abdominal ring.

Flooring  
and roof  
of the  
canal.

Along the lower part, or the floor, the canal is limited by the union of the fascia transversalis with Poupart's ligament, and by the fibres of that ligament that turn back to the pectineal line; whilst along the upper part, its extent is determined only by the apposition of the muscles.

Canal in  
the fe-  
male.

In the female, the canal has the same length and boundaries, though it is usually somewhat smaller. In that sex it lodges the round ligament.

Internal  
abdomi-  
nal ring.  
Situa-  
tion.

Form  
and  
margin.

The *internal abdominal ring* is an aperture in the fascia transversalis, which is situate half way between the symphysis pubis and the crest of the ilium, and half an inch above Poupart's ligament. It is oval in form, the extremities of the oval being directed upwards and downwards, and the fascia at its outer and lower parts is stronger than at the opposite side. Arching above the aperture, and then descending on the inner side, is the lower border of the transversalis muscle; this is fleshy at the outer, but tendinous at the inner half. On the inner side of the opening lies the epigastric artery. This opening in the fascia transversalis is the inlet to the inguinal canal, and through it the cord, or the round ligament, passes into the wall of the abdomen. The external hernia likewise leaves the abdomen at the same spot. All the protruding parts receive as a covering the prolongation of the fascia from the margin of the opening.

Upper  
and

inner  
bound-  
ary.

Parts  
trans-  
mitted  
through  
it.

Exter-  
nal ab-  
domi-  
nal ring.  
Situa-  
tion.

The *external abdominal ring* is the outlet of the inguinal canal, and through it the cord, or the inguinal hernia, reaches the surface of the body. This aperture is placed in



the aponeurosis of the external oblique muscle, near the crest of the os pubis; and from the margin a prolongation is sent on the parts passing through it (see p. 467.).

*Course and coverings of the hernia.*—A piece of intestine that leaves the abdomen with the cord, and continues with it through the inguinal canal to the surface of the body, will obtain the same coverings as the cord, viz. one from every structure in the lateral part of the wall of the abdomen, except from the transversalis muscle. It receives its investments in this order:—as the intestine is first thrust outwards, it carries before it the peritoneum and the subperitoneal fat, and enters the tube of the fascia transversalis (infundibuliform fascia) that surrounds the cord. Still increasing in size the piece of gut is forced downwards to the lower border of the internal oblique muscle, where it will have the cremasteric fascia or covering applied to it. The intestine is afterwards directed along the front of the cord to the external abdominal ring, and in passing through that opening receives the investment of the intercolumnar or spermatic fascia. Lastly, as the hernia descends to the scrotum, it has the additional coverings of the superficial fascia and the skin. So that in a hernia which has passed the external abdominal ring, the coverings from without inwards are the following: the skin and the superficial fascia, the spermatic and cremasteric fasciæ, the fascia transversalis, the subperitoneal fat, and the peritoneum or sac: these different laminæ become much thickened in a hernia that has existed for some time. Should a piece of intestine remain in the inguinal canal, the layers that invest it will depend upon the spot to which it has extended.

The intestine, following the course of the cord,

has coverings of the peritoneum and fat, fascia transversalis,

cremaster,

spermatic fascia, superficial fascia, and skin,

if it has left the abdominal wall.

*Seat of stricture.*—The protruded intestine may be constricted in the internal abdominal ring by the neck of the sac, in the inguinal canal by the fleshy internal oblique muscle, or at the external abdominal ring; and the seat of stricture with respect to frequency is the same as the order in which it is here mentioned. Whilst efforts are being made to force back the piece of protruded intestine, the direction of the canal and the situation of the internal abdominal ring should be borne in mind; and should it be necessary to lay bare the intestine and divide the strictured

Stricture where situate.

To free it, direction of

the incision.

part from within, the incision should be made directly upwards.

Terms applied to the inguinal hernia

from its position;

*Designations.* — This kind of hernia has other names sometimes applied to it by surgeons, according as it has passed certain points in the wall of the abdomen. If the protrusion remains in the inguinal canal, the term *bubonocoele* is applied to the swelling; but if it has extended into the scrotum, the appellation of *scrotal rupture*, or *oscheocoele*, is given to it.

two varieties;

*Varieties of the hernia.* — There are two varieties of the oblique inguinal hernia, which are distinguished by the condition of the peritoneal covering. For, if the piece of the peritoneum, that accompanies the testicle from the abdomen in the fetus, remain unobliterated, so that the intestine descends in it without protruding any fresh piece of the serous membrane, the hernia is called *congenital*. Should the prolongation of the peritoneum be only partly obliterated, say in the inguinal canal, so that the descending intestine, invested by its own peritoneal covering, projects into or behind the unobliterated sac, like a viscus into a serous membrane, the hernia is named *infantile*.

from the nature of the peritoneal sacs.

Internal hernia comes behind external ring.

The INTERNAL or DIRECT INGUINAL HERNIA passes through the wall of the abdomen internal to the epigastric artery, and has a straight course through the abdominal parietes and the external abdominal ring. Its situation and coverings, and the seat of stricture, will be better comprehended after the examination of the part of the abdominal wall through which the hernia passes.

It passes through a triangular space, which is strengthened in part by conjoined tendon.

*Anatomy.* — At the lower part of the abdominal wall is a small triangular space between the epigastric artery on one side, the outer edge of the rectus muscle on the other, and the inner half of Poupart's ligament below. Over the two inner thirds of the area of the space the conjoined tendon of the internal oblique and transversalis is stretched, as it descends to its insertion into the pectineal line; but at the outer third there exists only fascia transversalis. Any intestine protruding in this spot must, it is evident, rupture or elongate the different structures, because there is not any aperture or tube by which it can descend, as in the external hernia. Further, the coverings of the hernia, and its extent and direction in the lower part of the inguinal canal, must

Hernia in this space of

vary according as the gut is forced through the part of the space covered by the conjoined tendon, or through the part free from that tendon.

*Course and coverings of the hernia.*—The common kind of internal hernia (inferior) passes through the inner part of the triangular space which is covered by the conjoined tendon, and then straight through the abdominal wall to the external ring; since it does not accompany the cord along the inguinal passage. The intestine in protruding carries before it the peritoneum, the subperitoneal cellular membrane, and the fascia transversalis; next, it either elongates the conjoined tendon, or, as is the case in a sudden rupture, separates the fibres, and escapes between them. Then, the intestine advances into the lower part of the inguinal canal where it is opposite the external abdominal ring; and it passes outwards through the ring, lying on the inner side of the cord, and receiving at the same time the covering of the fascia spermatica. Lastly, it is invested by the superficial fascia and the skin. In number the coverings of this internal hernia are the same as those in the external form; and in kind they are the same, with this exception, viz. that the conjoined tendon is substituted for the cremasteric covering.

*Seat of stricture.*—The stricture in this form of hernia occurs most frequently at the neck of the sac, next in frequency at the margin of the fissured tendon, and last at the external abdominal ring. The position of the openings in the abdominal wall should be kept in mind during attempts to reduce an internal hernia; and the straightness of the course of the intestine, in a comparison with an external hernia, should be remembered. Where it is necessary to open the hernial sac to relieve the structure, the cut is to be made directly upwards, as in the external hernia.

*Variety of internal hernia.*—Another kind of internal hernia (superior) projects through the part of the area of the triangular space, where only the fascia transversalis is found. Its existence is dependant upon the position of the obliterated hypogastric artery, behind the wall of the abdomen (p. 489.). If this hernia existed, it is evident that it would pierce the abdominal wall close to the epigastric

two kinds.

Coverings of the more common kind are

peritoneum and subjacent fat, fascia transversalis, conjoined tendon,

spermatic fascia, superficial fascia, and skin.

Stricture. Situation.

Its division.

Rarer kind of internal hernia

is farther out than the preceding in the triangular space,

and is oblique in direction.

artery, and would descend along nearly the whole of the inguinal canal to reach the external abdominal ring; consequently the term direct will not apply to the form of internal hernia now under consideration.

Coverings are same as in external hernia.

*Coverings.*—As this internal hernia traverses nearly the whole of the inguinal canal, it has exactly the same number and kind of coverings as the external hernia that accompanies the spermatic cord, viz. the skin and the superficial fascia, the spermatic and cremasteric fasciæ, the fascia transversalis, and the subperitoneal fat and the peritoneum.

Stricture at same spots.

*Seat of stricture.*—The constriction of the intestine will take place at the same spots as in the external hernia; and from the inability always to decide, in the living body, whether the kind of hernia is internal or external, the rule observed in dividing the deep stricture is to cut directly upwards, as in the other kinds of inguinal hernia.

Division of it.

Umbilical hernia.

UMBILICAL HERNIA, or exomphalos, is a protrusion of the intestine either through or by the side of the umbilicus. It is very variable in size, and its course is straight through the abdominal wall.

Coverings

*Coverings.*—The coverings of the intestine in a small hernia are thin, and few in number, viz. the skin and the superficial fascia, a prolongation from the tendinous margin of the abdominal opening, together with the remaining common coverings of the fascia transversalis, the subperitoneal fat and the peritoneum. If the hernia is suddenly produced, it may want the investment that otherwise is derived from the tendon of the external oblique muscle.

become united over the tumour.

Over the end of the tumour the fat of the superficial fascia disappears, and this covering becomes blended with the other contiguous structures.

Stricture, where found.

*Seat of stricture.*—The stricture on the intestine is generally found at the margin of the tendinous opening in the abdominal wall; and it should be remembered that this opening is at the upper part, not in the centre of the swelling. The constriction may be removed by cutting upwards, but there is not any vessel to be injured in the operation.

Other abdominal herniæ are

femoral,

OTHER FORMS OF HERNIA.—At each of the other natural apertures in the parietes of the abdomen, a piece of intestine may be protruded, so as to form a hernial tumour. For instance, there may be *femoral hernia* below Poupart's liga-



ment, with the femoral vessels; *obturator hernia* through the obturator foramen, with the artery of the same name; and *ischiodic hernia* through the ischiadic notch. The femoral hernia, as the most important, will be noticed presently; but the student must refer to some special treatise\* for his information respecting the other abdominal herniæ.

*Dissection.*—The abdomen may now be opened to see the cords and the depressions on the posterior aspect of the abdominal wall, below the umbilicus. For that purpose a transverse cut is to be made through the umbilicus across the front of the abdomen. On holding up the lower part of the abdominal wall certain cords will be seen ascending to the umbilicus from the pelvis.

*Cords of the abdominal wall.*—In the middle line of the abdominal wall, at its posterior aspect, is the prominence of the remains of the urachus, which reaches from the summit of the bladder to the umbilicus. On each side is another cord, formed by the obliterated hypogastric artery; this is directed from the side of the pelvis to the umbilicus, and usually lies behind or close to the epigastric artery, near Poupart's ligament.

*Fossæ.*—When the disposition of the cords is such as above mentioned, two fossæ are seen near Poupart's ligament, one on each side of the obliterated hypogastric artery, corresponding to the situation of the internal and external abdominal rings, and to the places where the external and internal (common kind) herniæ occur. But occasionally the cord of the obliterated hypogastric is moved inwards from the line of the epigastric artery, and comes to lie behind the triangular space between this artery and the edge of the rectus, at the line of junction of the outer with the two inner thirds of the space. In this last case there would be a hollow or fossa at the lower part of the abdomen on each side of that cord, corresponding to the two subdivisions of the triangular space between the rectus and the epigastric artery, and to the spots at which the two kinds of internal hernia escape. When the hypogastric cord has the unusual position last mentioned, there may be three fossæ at each side, on the lower part of the abdominal wall; one between

\* *A Treatise on Ruptures*, by W. Lawrence, F.R.S.

Number of the hernial protrusions same as fossæ.

it and the urachus, another between it and the epigastric, and a third outside the epigastric artery. The presence of these fossæ determines the existence of the different kinds of inguinal hernia; there being one, two, or three, on each side, according to the fossæ.

Situation of the femoral hernia.

**FEMORAL HERNIA.**—In this hernia the intestine leaves the abdomen, below Poupart's ligament, in the loose sheath that surrounds the femoral vessels. The course that the intestine takes, and the coverings that it receives, will be readily understood after the anatomy of the parts among which it passes has been learnt. Only so much of the structures will be described here, as can be now seen, the rest is fully noticed in the dissection of the thigh.

Dissection of the parts concerned.

*Dissection.*—The examination of the structures concerned in the femoral hernia is to be made on the left side of the body. The lower part of the abdominal wall is to be divided from the umbilicus to the pubes, and the peritoneum is to be detached from the inner surface of the wall, and from the iliac fossa. The layer of the subperitoneal fat is next to be separated in the same way, but before doing this it will be necessary to cut through the cord at the abdominal ring: as this layer is raised, one or more lymphatic glands will be seen by the side of the iliac vessels. Any cellular membrane that remains, is to be taken away to show the upper opening of the membranous sheath that contains the femoral vessels. In this dissection the genito-crural nerve is seen on the iliac artery. Afterwards the iliac fascia and the fascia transversalis are to be traced to Poupart's ligament, to see the part that each takes in the production of the femoral sheath.

Anatomy of the structures.

*Anatomy.*—The parts concerned in the femoral hernia are severally to be examined, viz. the subperitoneal fat; the membranes (transversalis and iliac fascia) lining the interior of the abdominal cavity near Poupart's ligament, with the sheath to which they give origin; and, lastly, the crural ring, or the space through which the hernia leaves the abdomen.

Subperitoneal fat

The *subperitoneal fat* extends as a continuous layer beneath the peritoneum, though it is thickest and most fibrous at the lower part of the abdomen, where the vessels pass beneath Poupart's ligament. At that spot it extends over the upper opening of the sheath of the vessels, instead of descend-

ing in it around the vessels; and internal to the vein, it covers a space named crural ring, and a lymphatic gland that occupies that space. The piece of the layer that stretches over the crural ring is named by M. Cloquet forms septum crurale. *septum crurale*, and is described by him as being concave towards the abdomen, and convex towards the thigh: some apertures exist in it for the ducts of the inguinal glands, and one gland is generally attached to its under surface.

The *fascia transversalis* has been before described Fascia transversalis. (p. 476.). When traced down to Poupart's ligament, it may be seen to join the iliac fascia external to the situation of the large iliac artery; but internal to that spot it is continued downwards to the thigh, in front of the femoral vessels, and forms the anterior part of the crural or femoral sheath.

The *iliac fascia* covers the iliacus muscle, and lies beneath the iliac vessels. At Poupart's ligament its disposition is found to resemble that of the transversalis fascia; for external to the iliac vessels it joins that fascia along the line of Poupart's ligament; but, internal to the spot mentioned, it is prolonged behind the vessels into the posterior part of the crural sheath. Iliac fascia.

The *crural* or *femoral sheath* is the loose membrane that encloses the femoral vessels as these enter the thigh: it is derived from the membranes that line the abdomen; — its anterior half being continuous with the fascia transversalis, and its posterior half with the fascia iliaca. The whole of the upper part of the sheath is not filled by the vessels, for a space (crural ring) remains on the inner side of the vein, which contains a gland, and through which the intestine descends in femoral hernia. Sheath of femoral vessels formed by offsets of preceding.

The *crural ring* is partly described in the dissection of the thigh, but its boundaries are better seen in the examination of the abdomen. It is the interval in the sheath, at the inner side of the femoral vein; it is about half an inch wide, and is filled by a lymphatic gland. Internally, it is bounded by Gimbernat's ligament and the conjoined tendon, and externally by the femoral vein. In front is Poupart's ligament with the deep arch, and behind is the pubes. Along the front of the space is the spermatic cord in the male, and the round ligament in the female. A space on inner side of the vessels is the crural ring. Size and boundaries.

Usual  
vessels  
around  
ring.

*Position of vessels around the ring.*—Commonly the crural ring is almost surrounded by vessels. Thus, on the outer side, is the femoral vein; and above this, on the outer side, are the epigastric vessels. In front is a small branch (pubic) from the epigastric artery to the back of the pubes; and, the vessels of the spermatic cord may be said to be placed along the anterior aspect of the ring. The ring is bounded therefore by vessels, except internally and behind.

State of  
the un-  
usual  
vessels.

But in some bodies the obturator artery takes origin from the epigastric, and comes to lie along a part of the ring as it passes to the pelvis. In that course it may have two positions with respect to the ring: either it lies close to the iliac vein, and therefore on the outer side of the ring; or it arches over the ring, descending on the inner side, at the base of Gimbernat's ligament. If the artery takes the first-mentioned course, which is the most frequent arrangement, the inner side of the ring will still be free from vessels; but in the other condition the ring will have an additional vessel on the inner side, and will be entirely encircled except at the posterior part.

Course  
and co-  
verings  
of the  
hernia.

*Course and coverings of femoral hernia.*—The intestine leaves the abdomen by the opening of the crural ring; and it descends in the large sheath of the vessels, internal to the vein, as far as the saphenous opening, where it projects to the surface of the thigh. In its progress the intestine will push before it the peritoneum, the subperitoneal fat (septum crurale), and will displace, or cause to be absorbed, the gland that fills the crural ring. Having reached the level of the saphenous opening, the intestine carries before it the inner side of the femoral sheath and the cribriform fascia; and, lastly, it receives coverings from the superficial structures of the thigh. The dissection of the thigh may be referred to for fuller detail.

From  
abdomen  
it has  
perito-  
neum  
and sub-  
perito-  
neal fat.

Inner  
part of  
sheath.

Stricture

*Seat of stricture.*—The stricture of a femoral hernia is either in the neck of the sac, opposite the base of Gimbernat's ligament; or lower down, at the margin of the saphenous opening in the thigh. To free the intestine from the constricting band of the saphenous opening, an incision is to be made upwards and inwards; and to relieve the stricture in the neck of the sac, the knife is to be carried horizontally in-

either in  
neck, or  
at saph-  
enous  
opening.

Incision



wards through a few fibres of the free edge of Gimbernats's ligament. to divide it.

*Danger to vessels.*—When the incision is made upwards and inwards to loosen the band at the margin of the saphenous opening, there will not be any vessel injured unless, indeed, the cut should be made so long as to reach the spermatic cord, or the small pubic branch of the epigastric artery. And in the division of the stricture deep in the neck of the sac, there is not, in ordinary cases, any vessel on the inner side of the ring, and therefore in the way of the knife, as this is carried inwards. But in some few instances (once in about eighty operations, Lawrence), the obturator artery takes its unusual course, lying in front, and on the inner side of the neck of the sac, and will be before the knife in the division of the constriction. This condition of the vessel cannot be recognised beforehand, but the surgeon would best avoid the danger of wounding the artery by a cautious and sparing use of the knife. Risk of wounding vessels in regular and irregular condition of them.

### SECTION III.

#### CAVITY OF THE ABDOMEN.

THE abdominal cavity is the space included between the spinal column and the arches continued forwards from it, with the intervening muscles. It contains the digestive, urinary, and generative organs, and their vessels and nerves. Definition and contents.

*Dissection.*—To prepare the cavity for examination, the remainder of the abdominal wall above the umbilicus is to be divided by a cut along the left side of the linea alba as far as the xiphoid cartilage, and the flaps are to be thrown to the sides. Dissection to open abdomen.

*Size and form.*—This space is the largest in the body. It is oval in form with the ends of the oval upwards and downwards, so that it measures more in the vertical than the transverse direction; and it is much wider superiorly than inferiorly. Is largest in the body. Is oval.

*Boundaries.*—Above it is limited by the diaphragm; and below, by the levatores ani, and the structures that close the outlet of the pelvis: both these boundaries are fleshy, and concave towards the contents of the cavity, so that the Above is the diaphragm; below levator ani.

viscera will be acted on by their contraction and flattening.

In front  
and on  
sides.

Bones  
and mus-  
cles.

Behind  
is spine.

In front and on the sides the parietes are partly osseous and partly muscular: thus towards the upper and lower limits is the bony framework of the body, viz. the ribs in one direction and the pelvis in the other; but in the centre are the muscles of the abdominal wall. Behind is the spinal column with the muscles contiguous to it, viz. the psoas and the quadratus lumborum.

Depth is  
altered  
by action  
of dia-  
phragm  
and le-  
vator ani.

*Alterations in size.*—The dimensions of the cavity are influenced by the varying conditions of the boundaries. The depth is diminished by the contraction and descent of the diaphragm, and the contraction and ascent of the levatores ani; and is restored to its former dimensions by the relaxation of those muscles. The width is diminished by the contraction of the abdominal muscles; and is enlarged during their relaxation by the viscera driven outwards, during the diminution in depth, by the action of the diaphragm and the levatores ani. The greatest diminution of the space is effected by the simultaneous contraction of the muscular boundaries, as in the expulsion of the excreta.

Width  
by mus-  
cles in  
wall of  
abdo-  
men.

How  
excreta  
expelled.

Division  
of space.

*Divisions of the space.*—An arbitrary division of the space into that of the pelvis and that of the abdomen proper, has been made.

Pelvic  
portion.

The *pelvic* portion is situate below the brim of the pelvis, and contains chiefly the generative and urinary organs.

Abdo-  
men  
proper.

The *abdominal* portion reaches from the diaphragm to the brim of the pelvis, and lodges the alimentary tube and its appendages, together with the kidneys—the secretory organs of the urine. A serous membrane, the peritoneum, lines the cavity, and covers the viscera.

Abdo-  
men pro-  
per here  
describ-  
ed.

The following description concerns the part of the cavity between the diaphragm and the brim of the pelvis. Towards the end of the dissection of the abdomen, the cavity of the pelvis will receive a separate notice.

Pelvis  
after.

Abdomi-  
nal ca-  
vity is  
marked  
out into  
regions.

*Regions.*—The abdominal cavity is divided artificially into regions by lines extended between certain points of the parietes. If two circular lines are carried round the body, so that one shall be opposite the cartilage of the ninth rib, and the other on a level with the most prominent part of the crest of the ilium, the abdominal cavity will be divided into three parts,—the epigastric above, the hypogastric below,

and the umbilical in the middle. Each of these regions is further subdivided into three by two lines, one on each side, from the cartilage of the eighth rib to the centre of Poupart's ligament. This vertical line will mark off on each side a piece from each of the three circles, which is named respectively, from above downwards, hypochondriac, lumbar, and iliac. In addition, the central and lower part of the hypogastric subdivision is named pubic region, whilst its lateral portion is designated the inguinal region.

*Contents and their position.*—The alimentary tube and its accessory parts, the liver, pancreas, and spleen, occupy the upper division of the cavity of the abdomen. The kidney is also situate in the same part of the abdominal space.

The alimentary tube presents differences in form, and is divided into stomach, small intestine, and large intestine; and each of these divisions is further subdivided as it will afterwards appear. The several viscera have the following general position:—

The small intestine is much coiled, and occupies the greater part of the cavity; whilst the great intestine arches around it. Both are fixed in position by folds of the serous lining. Above the arch of the great intestine are located the stomach, the liver, the spleen, and the pancreas; and below it is the convoluted small gut. Behind the large intestine on each side is the kidney with its excretory tube.

*Superficial view of the contents.*—On first opening the abdomen the following viscera appear:—On the right side is the liver, which is partly concealed by the ribs. On the left side a part of the stomach is visible; but this viscus lies chiefly beneath the ribs, and is somewhat overlaid by the liver. Descending from the stomach is a fold of peritoneum (the large omentum), which reaches to the pelvis, and conceals the intestine: in some bodies the omentum is raised into the left hypochondriac region, and leaves the small intestine uncovered. If the bladder is distended, a small part of it may come into view just above the pelvis.

# CONNECTIONS OF THE VISCERA.

Before the natural position of the viscera is disturbed, their connections with the surrounding parts, and their situa-

to be  
seen.

tion in the different regions of the abdomen, should be examined.

Position  
of sto-  
mach.

*The stomach.* — The stomach intervenes between the gullet and the small intestine, and is retained in position partly by folds of the serous membrane. It is somewhat of a conical form, with the larger end to the left side; and it occupies the left hypochondriac, the epigastric, and part of the right hypochondriac region.

Extre-  
mities,  
large

At the left end it receives the œsophagus, and it is therefore firmly fixed by this tube to the diaphragm. This end lies beneath the ribs, and is in contact with the spleen, to which it is connected by a fold of peritoneum (splenic omentum): when this part of the stomach is distended it pushes up the diaphragm, and encroaches on the space for the heart, and the left lung. The right extremity ends in the small intestine and reaches towards the gall bladder; it is in contact with the wall of the abdomen and the under surface of the liver.

and  
small.

Surfaces.

The anterior surface is in contact, from left to right, with the diaphragm, the abdominal wall, and the under part of the liver; and the posterior surface corresponds to the pancreas, the pillars of the diaphragm with the aorta, and the solar plexus.

Borders.

The upper border is connected to the liver by a fold of peritoneum, the small omentum; and the lower border gives attachment to another peritoneal fold, the great omentum or epiploon, which floats freely over the intestine.

Con-  
nec-  
tions  
de-  
pend  
on  
its  
con-  
dition.

The connections with the surrounding parts will be influenced by the condition of the stomach: for when this viscus is empty its surfaces look forwards and backwards, and its borders upwards and downwards; but when it is distended, it becomes somewhat circular, and makes a half rotatory movement, so as to bring forwards the border usually lowest, and to turn upwards that surface which is directed forwards at other times.

Altera-  
tions  
in  
posi-  
tion  
from  
dis-  
ease.

The position and the connections of the stomach may be also changed by an alteration in the size of any of the surrounding organs, or by accumulation of fluid in the chest, or in the belly. The stomach may likewise be dragged down by the great omentum entering a hernial sac, or it may be forced down towards the pelvis by the pressure of tight stays.



In all these different changes in its position, the right end moves more than the left, because it is attached only by peritoneum to the parts around.

*The small intestine.*—The smaller part of the intestinal tube (intestinum tenue) reaches from the stomach to the right iliac region, where it ends in the large intestine. It is divided into three parts, duodenum (twelve fingers intestine), jejunum, and ileum; of the two last, one receives its name from its empty condition, and the other from its numerous coils.

Small intestine.

Situation and divisions.

The *duodenum* cannot be satisfactorily seen at present, and it will be examined afterwards.

Duodenum.

The *jejunum* and *ileum* begin on the left side of the second lumbar vertebra, without any distinct mark of separation from the duodenum. Two-fifths of the intestine are given to the jejunum, and the remaining three-fifths to the ileum. This part of the intestinal tube forms many convolutions in the umbilical, hypogastric, lumbar, and iliac regions of the abdomen; and it descends oftentimes in the female into the cavity of the pelvis. In front of the convolutions is the great omentum; and posteriorly the small intestine (beyond the duodenum) is fixed to the spine by a fold of peritoneum named the mesentery, which includes the vessels and nerves. Surrounding the jejunum and ileum is the large intestine or colon; but on the left side of the body the large is concealed by the small intestine.

Jejunum and ileum.

Situation.

Connections.

*The large intestine.*—The large intestine or colon is sacculated, and is less moveable than the small intestine. It begins in the right iliac region in a dilated part or head (caput cæcum coli), and ascends to the liver through the right iliac, lumbar, and hypochondriac regions. Then crossing the abdomen below the stomach, it reaches the left hypochondriac region; and it lies in this transverse part of its course between the epigastric and umbilical regions, or altogether in the latter. Finally, it descends on the left side through the regions corresponding to those it occupied on the right, forms a remarkable bend (sigmoid flexure) in the left iliac fossa, and enters the pelvis to end on the surface of the body. The large intestine takes an arched course around the small intestine, and is divided into six parts, viz. cæcum,

Large intestine how distinguished.

Course

and extent.

Divisions.

ascending colon, transverse colon, descending colon, sigmoid flexure, and rectum.

**Cæcum, or head of colon.** The *cæcum*, or the commencement of the colon, is placed in the right iliac fossa, in which it is fixed by the peritoneum stretched over it. In front are the convolutions of the small intestine, but when it is distended it touches the abdominal wall. Behind, it rests on the iliac fascia, only cellular membrane intervening. On the inner side it is joined by the small intestine; and it presents inferiorly a worm-like piece — the vermiform appendix. Sometimes the peritoneum surrounds the cæcum, and attaches it by a fold to the abdominal wall.

**Ascending colon.** The *ascending colon* reaches from the cæcum to the under surface of the liver, on the right of the gall bladder. It lies against the quadratus lumborum inferiorly, but higher up it is placed in front of the kidney. The peritoneum fixes it immoveably to the wall of the abdomen; and usually it does not surround more than two-thirds of the circumference, but it may be found to encircle the tube, and form a fold behind this, as in the cæcum. To its inner side are the convolutions of the small intestine.

**Parts around.** The *transverse colon* passes obliquely upwards and to the left, along the curvature of the stomach, as far as the spleen; but in this course it is somewhat bent, for it is deeper at each end than in the middle, and is sometimes named the arch of the colon. In this extent it has above it the liver and the gall bladder, the stomach, and the spleen; and below it the small intestine. In front is the great omentum; and behind, is a fold of peritoneum, the transverse meso-colon, which attaches it to the back of the abdominal wall, and contains its vessels and nerves. The transverse colon is more moveable than any other part of the large intestine, its peritoneal fold allowing it to be raised and placed on the margin of the ribs. Small pieces of peritoneum, containing fat, the appendices epiploicæ, are fixed along it.

**Connec-tions of the trans-verse co-lon :** The *descending colon* commences below the spleen, and reaches to the left iliac fossa. At first it is deeply placed in the left hypochondriac region, and in its whole course it is deeper than the right colon. In front of it are the convolutions of the small intestine; and behind, are the diaphragm, the outer part of the kidney, and the quadratus lumborum.

**Descend-ing co-lon.**

**Situa-tion.**

**is most move-able piece of large in-testine.**

This part of the intestine is smaller than either the right or the transverse portion; and it is commonly less surrounded by the peritoneum that attaches it to the abdominal wall.

Is covered by small intestine.

The *sigmoid flexure* of the colon is situate in the left iliac fossa, to which it is attached by a fold of the peritoneum, the sigmoid meso-colon, but it is often partly situate in the cavity of the pelvis. The intestine makes two turns like the letter S, and has obtained its name from that circumstance. It is concealed by the small intestine, which is directed more to the left than to the right side. The extent of this part of the colon is from the crest of the ilium to the junction of the same bone with the sacrum, where it ends in the rectum.

Sigmoid flexure

is in left iliac fossa.

The *rectum* is the termination of the large intestine, which is contained in the pelvis; and it will be seen in the dissection of that cavity.

Rectum.

*The liver.*—The liver is situate in the right hypochondriac, and epigastric regions, and reaches slightly into the left hypochondriac. Folds of peritoneum (ligaments) retain it in its place.

Position of the liver.

The upper surface is convex, and turned to the vault of the diaphragm, and is divided into two parts by the suspensory ligament; its right half, more prominent than its left, reaches to the level of the fifth intercostal space. The under surface is in contact with the stomach and the duodenum, with the ascending colon, and the right kidney and the suprarenal body. Attached to this surface is a fold of the peritoneum (small omentum) that contains the hepatic vessels.

Surfaces.

The anterior border is thin, and is constantly varying its position to the wall of the thorax according to the distension of the stomach, and the position of the body and the diaphragm. This edge, except a small part near the xiphoid cartilage, lies, in adult males, usually within the margin of the ribs, but in women and children it projects below that line. The gall bladder projects beyond this edge. The posterior border is thick, and is connected to the diaphragm by certain ligaments or folds of the peritoneum; it lies on the spine, on the large vessels (aorta and cava), and on the pillars of the diaphragm.

Borders.

The liver is constantly changing its situation with the ascent and descent of the diaphragm in respiration; for in inspiration it descends, and in expiration it regains its for-

Position is changed by diaphragm,

by posture of body, mer level. In the upright and sitting postures this viscus descends lower than in the horizontal condition of the body; so that in the former state, the anterior border may be felt underneath the edge of the ribs, but in the latter it is withdrawn within their margin. The connections of the liver with the surrounding parts may be changed by the growth of tumours, by collections of fluid in the chest or in the abdomen, or by constricting the space for its lodgment, as in tight lacing.

and by disease in other parts.

Situation of spleen. *The spleen.*—The spleen lies deeply in the left hypochondrium, between the stomach and the ribs, and is connected by peritoneum to the great end of the stomach on the one side, and to the diaphragm on the other side. Its position is almost vertical. Its outer surface is convex, and corresponds to the diaphragm, and is opposite the ninth, tenth, and eleventh ribs. At the inner surface, which is concave, the vessels enter, and to it the fold of peritoneum, the gastro-splenic omentum, is attached; in front of the vessels it touches the stomach, and behind them it is in contact with the left crus of the diaphragm, the suprarenal capsule, and the tail of the pancreas. Below the spleen are the kidney and the beginning of the descending colon. When the stomach is distended the spleen is somewhat behind it.

Connec- tions.

Kidney *The kidney.*—The kidney should be examined on the left side of the body, so that the duodenum may not be displaced. In order that it may be seen, the descending colon and the peritoneum must be separated from the abdominal wall. This viscus is surrounded with fat, and is situate in the lumbar region (one on each side), opposite the last dorsal, and the two or three upper lumbar vertebræ. Its position is somewhat oblique, so that the upper is nearer than the lower end to the spinal column. In front of the kidney are the peritoneum and the colon; and behind it, are the quadratus lumborum and psoas muscles, and the diaphragm and the last two ribs. Above each kidney and resting on it, is the suprarenal capsule; and below each is the crest of the ilium. The inner border looks to the spine and receives the vessels: whilst the outer border projects towards the side of the abdominal wall. Sometimes the two are united in front of the aorta, and form the horse-shoe kidney.

occupies lumbar region.

Parts in front, behind, above, below, inside.

Right highest. *Difference on opposite sides.*—The right kidney is placed



rather lower than the left ; it reaches to the lower border of the last rib but one, whilst its fellow is opposite the upper border of the corresponding rib. In front of it, in addition to the common connections before specified, are the duodenum and the liver ; and before the left one is the lower end of the spleen.

Different  
parts  
before

Above the right is the liver, and above the left the spleen.

and  
above,

The *connections* of the *pancreas* may be omitted for the present.

Pan-  
creas.

### THE PERITONEUM.

This is the largest serous membrane in the body. Like other membranes of the kind it is a closed sac, except in the female, in whom it is continuous with the lining of the Fallopian tubes. One part of it lines the wall of the abdomen (parietal layer), and another is reflected over the different viscera (visceral layer), except where the vessels enter. Its inner surface is smooth ; but the outer is rough, when it is detached from the surfaces with which it is naturally in contact. The membrane forms folds as it passes from viscus to viscus along the vessels ; these attach the viscera to the abdominal wall, and consist for the most part of two layers, one on each side of the vessels.

Perito-  
neum

consists  
of a pa-  
rietal  
and vis-  
ceral  
layer,

and  
forms  
folds on  
vessels.

The continuity of the sac may be traced both in a vertical and a horizontal direction.

*Horizontal circle around the abdomen.*—If the membrane be followed outwards from the umbilicus, it will be found partly to enclose the large intestine, and to fix it to the abdominal wall. From the colon it may be traced over the kidney as far as the middle line, where it is reflected along the vessels going to the small intestine, over the intestine, and then back to the spine along the other aspect of the vessels. Lastly it may be pursued outwards to the right colon, which it encircles like the left, and along the wall of the abdomen to the umbilicus. The membrane, that fixes the colon on each side to the abdominal wall, is named meso-colon, and that attaching the small intestine is the mesentery.

Conti-  
nuity of  
the  
mem-  
brane  
around  
the body,  
opposite  
umbili-  
cus.

*Vertical circle or from above downwards.*—Beginning at the liver, the student may perceive that the peritoneum covering it is prolonged from the under surface of that viscus on the vessels. From the liver it may be followed along those vessels, one piece before and the other behind them, forming the small omentum, to the upper border of the stomach. At the stomach, the two pieces enclosing the vessels separate, one going before, and the other behind

Conti-  
nuity of  
the  
serous  
mem-  
brane  
from  
above  
down;

it; but beyond that viscus, they are applied to one another to form the great omentum or epiploon. After descending in contact in that fold to the lower part of the abdomen, they may be traced in it backwards and upwards, and may be seen to separate to enclose the transverse colon like the stomach, and then to continue to the spine, giving rise to the transverse meso-colon. At the attachment of the transverse meso-colon to the spine, the two companion pieces will be found to separate,—one passing upwards, the other downwards.

forms  
pouch of  
omental-

*a.* The ascending piece is continued in front of the pancreas and the pillars of the diaphragm, and blends with the peritoneum on the posterior aspect of the liver: in its ascent it forms the posterior part of a pouch or bag, which is behind the stomach.

and de-  
scends  
over the  
intestine  
to the  
pelvis.

*b.* The descending piece or layer may be followed from the transverse meso-colon along the middle line of the spine, over the duodenum and the great vessels on the spine (aorta and cava), till it meets with the artery to the small intestine, along which it is continued to form the mesentery, as before explained in tracing the peritoneum in a circular direction. From the root of the mesenteric artery the peritoneum descends to the pelvis, and partly covers the viscera in that cavity. Thus it surrounds the upper part of the rectum, and attaches this to the abdominal wall by the meso-rectum; next, it is continued forwards between the rectum and the bladder, or between the rectum and the uterus, where it forms a pouch; thence it passes from the pelvis over the back and sides of the bladder. Lastly, the serous membrane is continued to the inguinal region, where it presents the pouches before alluded to (p. 489.); and it can be traced upwards on the wall of the abdomen and the diaphragm to the rest of the membrane on the upper surface of the liver.

Chief  
folds of  
the peri-  
toneum.

*Folds of the peritoneum.*—After tracing the continuity of the serous sac over the viscera, the student is to examine the chief folds or processes of the membrane, in connection with the alimentary tube. The pieces of the peritoneum that fix the liver, will be examined after: and the folds on the viscera of the pelvis will be learnt with the dissection of that cavity.

On the  
stomach  
omenta.

*Folds on the stomach.*—The processes of the serous membrane in connection with the stomach are named omenta. They are three in number:—one, small omentum, is attached to the upper curve, another, great omentum, to the lower curve, and the third, splenic omentum, is fixed to the great end of the viscus.

Small

The *small* or *gastro-hepatic omentum* is stretched between

the under surface of the liver and the upper border of the stomach, and contains the vessels and nerves of the liver. It is formed by two pieces of peritoneum, as before explained, and presents a free border on the right side. Behind it is the space called foramen of Winslow. Its lower border is fixed to the small curve of the stomach; whilst its upper border is attached to the transverse fissure, as well as to the posterior half of the longitudinal fissure of the liver, becoming blended with the left lateral ligament of that viscus.

omen-  
tum.  
Situ-  
ation.

Attach-  
ments.

The *gastro-colic* or *great omentum* is the largest fold of the peritoneum, and consists of two pieces or layers, continuous with those on the front and back of the stomach. It is attached to the spleen and to the lower border of the stomach, where the pieces are separated by vessels, and then descends in front of the intestine, but lower on the left than the right side of the body. At the lower part of the abdomen the fold is bent backwards, and returns towards the spine, the pieces of which it is composed separating and enclosing the transverse colon as before seen. Between the layers of the peritoneum are contained some fat, and some vessels and nerves; and the power of separating the one from the other diminishes with the increase of the distance from the stomach, until at last they are not to be separated, and the membrane they form is thin and net-like. The anterior part of the omentum is separated from the posterior by a space (bag of the omentum), that extends a varying distance.

Great  
omen-  
tum.

Attach-  
ments.

Forms  
a fold  
in front  
of small  
intes-  
tine.

Consists  
of two  
layers.

*a. Cavity or bag of the great omentum.*—When an opening is made through the great omentum, near the stomach, and this viscus is raised, a large space is seen to extend upwards to the liver, and downwards into the omentum. This is the omental sac. In front the space is bounded by the small omentum, the stomach, and the anterior part of the great omentum. Behind it are the posterior part of the great omentum, with the transverse colon, and the transverse meso-colon with its ascending layer. Above is the liver; and below is the doubling of the great omentum. This bag communicates with the rest of the peritoneal cavity, through the space behind the small omentum (foramen of Winslow). If the bag of the omentum were perfect, it could be inflated through the foramen; or if it were detached from the surrounding parts, it could be drawn through the same hole into the general bag of the peritoneum. Supposing it to be detached and drawn out, the following parts would have peritoneum taken from them, viz. the

Bag of  
the  
omen-  
tum.

Bound-  
aries.

Opens  
into  
general  
cavity by  
foramen  
of Wins-  
low.

small omentum (posterior piece), the posterior part of the stomach, the great omentum (inner piece), the upper aspect of the transverse colon, the pancreas and the spine, and the posterior part of the liver. Should this piece of peritoneum be removed, there is not any hindrance to the vessels reaching the different viscera; and it may readily be conceived how the detached membrane could be replaced over the viscera, and around the vessels without being perforated by them.

Foramen  
of Wins-  
low.

*b.* The *foramen of Winslow* is the space behind the small omentum, through which the bag of the omentum opens into the general cavity of the peritoneum. In front of it is the small omentum, and behind are the vena cava and the spine. Above it is the liver (lobulus Spigelii), and below is the duodenum. Should this hole be closed by inflammation, there might be a dropsical collection either in the bag of the omentum, or in the general bag of the peritoneum.

Splenic  
omen-  
tum.

The *splenic omentum* reaches from the great end of the stomach to the concave surface of the spleen, and does not consist usually of two strata or pieces, like the other omenta. It covers the vessels that pass between the two viscera, and is continued inferiorly into the great omentum.

Perito-  
neum  
attach-  
ing large  
intestine  
forms

*Folds on the large intestine.*—The large intestine is connected to the wall of the abdomen by folds of the peritoneum (meso-colic), which are formed of two pieces, as the other processes. Each part of the colon has a separate meso-colon attaching it: thus there is an ascending, a transverse, a descending, and a sigmoid meso-colon: the cæcum is also fixed by a meso-cæcum, and the rectum by a meso-rectum.

Meso-  
cæcum.

*a.* The *meso-cæcum* attaches the cæcum to the right iliac fossa. Usually the peritoneum does not surround the cæcum so as to form a fold behind it, but in some bodies the serous membrane does give a suspensory band to that part of the intestine.

Ascend-  
ing,  
descend-  
ing,

*b.* By the *ascending* and the *descending meso-colon*, the ascending and the descending part of the colon are kept in place. In these folds, as in that of the cæcum, the peritoneum is not commonly in contact behind the intestine, though it may meet behind and form processes. The *sigmoid meso-colon* is a long piece of the serous membrane, and attaches the sigmoid flexure of the colon to the left iliac fossa. The *meso-rectum* contains the hæmorrhoidal vessels, and connects the rectum to the front of the sacrum.

and  
sigmoid  
meso-  
colon.



c. The *transverse meso-colon* is a more perfect fold than either of the others connected with the large intestine, and serves as a partition between the small intestine and the stomach, liver, and spleen. By one side it is fixed to the colon, and by the other side to the abdominal wall below the pancreas. It is formed of two layers of peritoneum, as before said, which enclose the vessels of the colon.

Trans-  
verse  
meso-  
colon,

Small processes of the peritoneum are attached along the tube of the great intestine, chiefly to the transverse colon; they are the *appendices epiploicæ*, and contain fat.

Appen-  
dices  
epi-  
ploicæ.

*Folds of the small intestine.*—The small intestine is not enveloped by the peritoneum after the same manner through all its extent. For whilst the jejunum and ileum are attached to the abdominal wall by one fold (mesentery), the duodenum has special connections with the serous membrane.

Perito-  
neal  
covering  
of small  
intestine.

*Serous covering of the duodenum.*—The first part of the duodenum is surrounded by peritoneum, like the stomach; the next part is covered only in front; and the last part, that crosses the aorta, is but slightly in contact with the serous membrane, for at first it lies between the strata of the transverse meso-colon, and then beneath the upper part of the superior mesenteric artery.

Perito-  
neum on  
duode-  
num.

The *mesentery* supports the rest of the small intestine (jejunum and ileum), and is stronger than any other fold of the serous membrane. Its inner end is narrow, and is attached to the spine, from the left side of the second lumbar vertebra to the junction of the right os ilii with the sacrum. The other end of the fold is wide, and is connected with the intestine. Between its two layers are the superior mesenteric vessels and nerves, with lymphatic glands and lacteals.

Mesen-  
tery.

Form.

Attach-  
ments.

Parts  
contain-  
ed in it.

*Ligaments of the liver.*—The reflections of the peritoneum between the liver and the wall of the abdominal cavity are named ligaments. There is a suspensory fold along the upper part, containing the obliterated umbilical vein; and there is a coronary ligament along the posterior border.

Peri-  
toneal  
folds of  
the liver.

The *suspensory* or *falciform ligament* is placed between the upper convex surface of the liver, and the parietes of the abdomen. It is falciform in shape, and has the base turned forwards, and the apex backwards. The lower border is concave, and is attached to the liver; whilst the opposite border is convex, and is connected to the abdominal wall, on

Supen-  
sory li-  
gament.

Shape.

Attach-  
ments.

the right side of the linea alba, and to the under part of the diaphragm. In its base or free part is contained the remnant of the umbilical vein, which is named the *round ligament*. This fold is produced by the passage of the umbilical vein to the liver, above the sac of the peritoneum; and with a little care the dissector will be able to detach the serous membrane from the vein, and to trace the sac continuously upwards on each side of it into the suspensory ligament.

The *coronary ligament* is a short but wide process of the peritoneum, which connects the hinder part of the liver to the diaphragm. It reaches all across the liver; though at each side it is enlarged, and forms a triangularly shaped piece; to these larger pieces of it the terms right and left lateral ligaments have been applied.

*a.* The *left triangular* or *lateral portion* is attached to the liver above the edge of the left lobe, and is formed by two pieces of peritoneum, which are in contact; it lies in front of the œsophagean opening in the diaphragm.

*b.* The *right triangular* or *lateral portion* lies deeply in the hypochondriac region, in front of the vena cava inferior. Its two pieces of peritoneum are widely separated from one another and between them the kidney touches the liver.

#### MESENTERIC VESSELS AND SYMPATHETIC NERVE.

*Directions.*—The vessels and nerves (mesenteric) that are distributed to the alimentary tube, except to the upper and the lower part, may be first dissected. After these have been examined, and the connections of the aorta and vena cava have been seen, the intestine can be taken out to give room for the display of the viscera in the upper part of the cavity.

**MESENTERIC VESSELS.**—The mesenteric arteries (superior and inferior) are two large visceral branches of the aorta, which supply the whole of the intestinal tube, except the duodenum and the rectum. Each is accompanied by a vein, and by a plexus of nerves of the same name derived from the sympathetic.

*Dissection.*—For the dissection of the superior mesenteric vessels and nerves, the great omentum and the transverse colon are to be placed on the margin of the ribs, and one

layer (anterior) of the mesentery is to be removed. Whilst tracing the branches of the artery to the small intestine, the student will meet with corresponding veins, and with offsets of the sympathetic nerves on the arteries. Some mesenteric glands and a few lacteal vessels will come into view at the same time. The branches from the right side of the vessel to the large intestine are next to be followed. After all the branches have been cleaned, the trunk of the artery should be traced back beneath the pancreas, and the plexus of nerves surrounding it should be defined.

The *superior mesenteric artery* supplies branches to the small intestine beyond the duodenal part, and to half the large intestine, viz. as far as the end of the transverse colon. Arising from the aorta near the diaphragm, the vessel is directed downwards between the layers of the mesentery, where it forms an arch with the convexity to the left side, and terminates in offsets to the cæcum and the end of the small intestine. At first the artery lies beneath the pancreas and the splenic vein; and as it descends to the mesentery it is placed in front of the duodenum and the left renal vein. This vessel is surrounded by the mesenteric plexus of nerves, and is accompanied by the vein of the same name.

Superior mesenteric artery.

Courses to intestine in the mesentery.

Connections

*Branches.*—Whilst the vessel is covered by the pancreas, it gives a small branch to that body and the duodenum. Its other branches are intestinal: those from the left or convex side of the vessel (*rami intestinales*) supply the jejunum and the ileum; and those from the opposite side supply the colon, and are named colic arteries.

and branches.

The *pancreatico-duodenal branch* (inferior) is of small size, and after giving twigs to the pancreas, extends from left to right along the concavity of the duodenum, and anastomoses with the other duodenal branches.

Pancreatico-duodenal.

The *branches to the small intestine*, viz. to the jejunum and the ileum, are about twelve in number, and pass from the left side of the artery, between the layers of the mesentery, to their destination. About two inches from their origin, or sooner, the branches bifurcate, and each resulting branch unites with a similar offset from the collateral arteries, so as to form a series of arches. From the convexity of those arches other branches take origin, which

Branches to small intestine.

Number

and arrangement in arches.

Distribution  
on the  
gut.

Arteries  
of large  
gut.

Ileo-colic  
branch

ends on  
cæcum.

Right  
colic  
branch  
supplies  
ascend-  
ing  
colon.

Middle  
colic  
branch  
passes to trans-  
verse  
colon.

They  
form  
arches  
before  
entering  
intes-  
tine.

Superior  
mesenteric  
vein.

Mesenteric  
glands

divide and unite in the same way as before. This process is repeated four or five times between the origin and the distribution of the arteries, but at each branching the size of the vessel diminishes. From the last set of arches, twigs are sent to the intestine; these pass on both aspects of the tube, and anastomose round it, supplying its structure.

The *branches to the large intestine* are three in number, ileo-colic, right colic, and middle colic arteries.

*a.* The *ileo-colic* artery arises from the right side of the mesenteric trunk; it descends to the cæcum, and divides into branches, that encircle the head of the colon, like the tube of the small intestine. A descending offset is distributed to the lower part of the ileum, and to the cæcum and the vermiform appendix; whilst an ascending offset supplies the beginning of the ascending colon, and anastomoses with the right colic artery.

*b.* The *right colic artery* is commonly an offset of the preceding, instead of a separate branch from the trunk. Its course is to the right or ascending colon; near this it divides into an ascending and a descending piece, and anastomoses with the ileo-colic artery on the one side, and the middle colic on the other. This artery gives ramifications to the ascending colon.

*c.* The *middle colic branch* arises from the upper part of the superior mesenteric artery, opposite the transverse mesocolon. Entering between the layers of that fold of the peritoneum, the vessel divides into two large diverging branches: — the right branch, anastomoses with the artery to the ascending colon, and the left inosculates on the descending colon with a branch (left colic) of the inferior mesenteric artery. The intestinal twigs to the transverse colon are supplied from these two divisions, but before entering the gut they are united in arches like those to the small intestine.

The *superior mesenteric vein* commences in that part of the intestinal tube to which the artery is distributed, and its radicles unite into one trunk. Thus formed, the vein accompanies the artery beneath the pancreas, and there joins the splenic vein to form the vena portæ.

The *mesenteric lymphatic glands* are numerous between the layers of the mesentery, and are lodged in the intervals



between the branches of the vessels: along the large intestine are a few other lymphatic glands, *meso-colic*, which receive the lymphatics of the large intestine. The lactiferous or chyloferous vessels of the small intestine, and the lymphatics of the part of the large intestine supplied by the superior mesenteric artery, pass through the mesenteric glands to reach the thoracic duct.

receive lymphatics of small, and of part of large intestine.

*Dissection.*—By drawing the small intestine over to the right side, the dissector will perceive the inferior mesenteric artery on the front of the aorta, a little above the bifurcation of the vessel. The peritoneum should be removed with care from the vessel, and its branches should be traced outwards to the remaining half of the large intestine: a part of the artery enters the pelvis, but this will be afterwards dissected. On the artery and its branches is the inferior mesenteric plexus of nerves. The mesenteric vein is likewise to be followed upwards to its junction with the splenic, or with the superior mesenteric vein. On the aorta the dissector will meet with a plexus of nerves which is to be left uninjured.

Dissection of inferior mesenteric.

The *inferior mesenteric artery* supplies branches to the part of the large intestine beyond the transverse colon, and communicating with the superior mesenteric, assists to maintain the chain of anastomosis along the intestinal tube. This vessel is of smaller size than the superior mesenteric, and arises from the aorta from one to two inches above the bifurcation. At first the vessel descends on the aorta, and then crosses the left common iliac artery in its course to the pelvis, where it ends in branches to the rectum (superior hæmorrhoidal). The following *branches* are furnished by it to the descending colon and the sigmoid flexure.

Inferior mesenteric artery.

Place of origin. Course

and branches.

The *left colic artery* ascends in front of the left kidney, and divides into ascending and descending branches for the supply of the descending colon. By the ascending part it anastomoses with the middle colic branch of the superior mesenteric artery.

Left colic branch to the descending colon.

The *sigmoid artery* is distributed to the sigmoid flexure. Passing almost transversely outwards, it divides into branches, that anastomose above with the preceding colic branch, and below with the hæmorrhoidal. Here, as in the rest of

Sigmoid branch

to sig-

moid  
flexure.

the intestinal tube, arches are formed by the arteries destined for the supply of the intestine.

Branch  
to rec-  
tum.

The *superior hæmorrhoidal artery* enters between the layers of the meso-rectum, and is distributed to the lower part of the great intestine : it will be described in the dissection of the pelvis.

Inferior  
mesen-  
teric  
vein.

The *inferior mesenteric vein* begins in the part of the great intestine to which its companion artery is distributed, and ascends along the psoas muscle, away from the artery, to open into the splenic vein beneath the pancreas. Occasionally it joins the superior mesenteric vein.

Veins of  
intestine  
without  
valves.

The mesenteric veins are without valves, and may be injected from the trunk to the branches like an artery.

Lymph-  
atic  
glands.

*Lymphatic glands* are found by the side of the descending colon and the sigmoid flexure. The lymphatics from those parts, after passing through the glands, enter the left lumbar lymphatic glands.

Some  
plexuses  
of the  
sympa-  
thetic  
to the  
viscera.

**SYMPATHETIC NERVE.**—The following plexuses of the sympathetic, derived from the solar plexus beneath the stomach, are in connection with the vessels that are now dissected, viz. superior mesenteric, aortic, spermatic, inferior mesenteric, and hypogastric. The remaining parts of the sympathetic nerve in the abdomen will be subsequently referred to.

Dissec-  
tion of  
aortic  
plexus.

*Dissection.*—On the two mesenteric arteries the dissector has already made out the plexuses of nerves that are distributed to the intestinal tube beyond the duodenum : and it now remains to trace, on the aorta itself, the connecting nerves between the mesenteric plexuses. By taking the peritoneum from the aorta between the mesenteric vessels, the aortic plexus will appear : from the upper part of this plexus an offset is to be followed along the spermatic artery ; this may be done, on the left side, where the vessel is partly laid bare.

Of hypo-  
gastric  
plexus.

By removing the serous membrane from the front of the sacrum, and following downwards, over the iliac arteries, the nerves from the aortic plexus and the lumbar ganglia, the dissector will arrive at the hypogastric plexus of the pelvis.

Supe-  
rior me-  
senteric  
plexus

The *superior mesenteric plexus* is a large offset on the mesenteric artery and its branches, and is distributed to the

same extent of the intestinal tube as the vessel supplies. The nerves closely surround the artery with a sheath, and are at first covered by the pancreas. In the mesentery, near the intestine, some of the nerves leave the arteries, and divide and communicate with others before entering the gut.

The secondary plexuses are the same as the branches of the artery, viz. intestinal nerves to the small intestine; and an ileo-colic, a right colic, and a middle colic plexus to the large intestine.

The *aortic plexus* is a network of nerves, that covers the aorta below the superior mesenteric artery. Superiorly it is continuous with the solar plexus; and inferiorly it ends on each side in branches, that cross the common iliac artery, and enter the hypogastric plexus of the pelvis. From it an offset is furnished to the two visceral arteries of the aorta below the renal and superior mesenteric trunks, viz. to the spermatic and inferior mesenteric arteries.

The aortic plexus is stronger on the sides than on the front of the aorta, in consequence of its receiving accessory branches from the lumbar ganglia, especially the left. At the upper part the plexus seems to be derived from an offset, on each side of the aorta, which is connected with the solar and renal plexuses.

The *spermatic plexus* is formed by an offset from both the aortic and the renal plexus. The nerves from it run on the spermatic artery to the testicle: and in the cord they join other filaments on the vas deferens.

In the female, the nerves on the spermatic (ovarian) artery are supplied to the ovary and the uterus.

The *inferior mesenteric plexus* surrounds the trunk and branches of the artery of the same name, and is supplied to the same part of the intestinal tube as the artery is distributed to. This plexus is furnished from the left part of the aortic plexus; and the nerves composing it are whiter and larger than in either of the preceding offsets of the sympathetic. Near the intestine (sigmoid flexure) the branching of the nerves, and the union of the contiguous twigs are well marked.

The following secondary plexuses are named from the arteries they accompany, and are distributed like them to the

intestine, viz. the left colic, the sigmoid, and the superior hæmorrhoidal plexus.

Union  
of the  
nerves  
on the  
intes-  
tinal  
tube.

On the intestinal tube the nerves of one plexus join those of another. Thus the superior mesenteric joins by one end the nerves to the duodenum, and by the other the nerves to the large intestine from the inferior mesenteric plexus. And the inferior mesenteric plexus communicates below with branches to the rectum from the pelvic centre.

Hypo-  
gastric  
plexus.  
Situa-  
tion.

The *hypogastric plexus*, or the large prævertebral centre for the supply of sympathetic nerves to the viscera of the pelvis, is situate in front of the upper part of the sacrum and beneath the peritoneum. It is developed more on each side than in the centre; and the nerves, which are large and flat, have a plexiform arrangement, but without any ganglionic masses on them. By its upper part the plexus receives on each side the termination of the aortic plexus; and it is joined by some filaments from one or two of the upper sacral ganglia. Inferiorly the plexus ends in two parts, right and left, the last being the largest, which are continued forwards with the branches of the internal iliac artery to the pelvic plexuses and the viscera.

In it  
aortic  
plexus  
ends;

and  
from it  
offsets  
are sent  
to pelvic  
viscera.

Parts  
around  
aorta  
and  
cava.

CONNECTIONS OF THE AORTA AND VENA CAVA.—The connections of the *abdominal aorta* and of the *vena cava* may be next looked to, before the viscera are removed from the body.

Dissec-  
tion to  
see  
them.

*Dissection.* — The part of the abdominal aorta below the origin of the superior mesenteric artery has been laid bare by the previous dissection. To see it higher up, it will be necessary to detach the great omentum from the stomach, without injuring the gastro-epiploic artery, and after raising the stomach and the spleen, to remove the peritoneum from the surface of the pancreas. A short arterial trunk (cæliac axis) above the pancreas is not to be cleaned now, otherwise the nerves about it would be destroyed. The vena cava will be dissected at the same time as the aorta.

Aorta  
lies in  
middle  
of spine.

The *aorta* enters the abdomen between the pillars of the diaphragm, and divides into iliac arteries opposite the left side of the fourth lumbar vertebra. At the diaphragm the vessel occupies the middle line of the spine, but it gradually inclines to the left as it descends. In the abdomen the aorta is covered at first by the solar plexus, and by the pancreas

Parts  
around.



and the splenic vein; still lower (beyond the superior mesenteric artery) by the duodenum, and the left renal vein; and thence to its termination by the peritoneum and the aortic plexus. The vessel lies on the lumbar vertebræ; and to its right side is the vena cava. Its branches are furnished to the viscera and the wall of the abdomen, but these will be enumerated farther on.

Branch-  
es.

The *vena cava inferior* commences on the right side of the fifth lumbar vertebræ by the union of the common iliac veins, and reaches from that spot to the heart. In the abdomen this venous trunk is placed on the right side of the vertebral column; and it and the aorta are concealed by the same parts. As high as the crus of the diaphragm it is close to the aorta, but above that spot it ascends on the right of the crus, and is imbedded in the posterior part of the liver. Lastly, it leaves the abdomen by an aperture in the tendinous part of the diaphragm, on the right of the aortic opening. The vena cava is joined by some branches from the abdominal viscera, and by others corresponding to the branches of the aorta that are supplied to the parietes of the abdomen.

Vena  
cava :  
extent  
and con-  
nections;

is by the  
side of  
the  
aorta,

except  
above.

Branch-  
es.

# CONNECTIONS OF THE DUODENUM AND PANCREAS.

*Directions.*—The situation, and the connections of the duodenum and pancreas should be next looked to.

*Dissection.*—To see satisfactorily the duodenum and the pancreas, the intestinal tube, beyond the duodenum, is to be removed in the following way:—one ligature is to be placed on the upper part of the jejunum, another on the lower end of the sigmoid flexure of the colon, and the gut is to be cut through at the points at which it is tied. The detached piece of the intestinal tube can be taken away by cutting through the vessels and the peritoneum that connect it to the wall of the abdomen; after it has been separated, it is to be set aside for examination whilst the body is turned.

Remove  
intestine

To make the viscera fit for examination, the student should moderately inflate the stomach and duodenum from the cut extremity of the latter; and whilst cleaning them, he is to be careful of the vessels and nerves. On turning upwards the stomach he will be able to trace the pancreas

to see  
the duo-  
denum,

and pan-  
creas.

from the spleen on the one hand to the duodenum on the other; and on raising the duodenum, to find the common bile duct between it and the head of the pancreas.

Extent  
of duo-  
denum;

course  
and situ-  
ation.

Divi-  
sion.

First  
part is  
shortest,  
and is  
move-  
able.

Second  
part is  
fixed,

and rests  
on the  
kidney.

The  
third  
part is  
the long-  
est,

and is  
move-  
able.

Parts  
around  
it.

Form  
and situ-  
ation of

**DUODENUM.**—The first part of the small intestine, or the duodenum, begins at the small end of the stomach, and, crossing the spinal column, ends on the left side of the second lumbar vertebra. It makes a curve around the head of the pancreas, and occupies the right hypochondriac, right lumbar, and umbilical regions of the abdomen: its peritoneal covering is incomplete and peculiar (p. 505.). From its winding course around the pancreas it is divided into three parts—superior transverse, vertical, and inferior transverse.

The superior transverse part is free and moveable, like the stomach; it measures about two inches in length, and is directed from the pylorus to the neck of the gall bladder, ascending slightly in its progress from one point to another. In front it is overlapped by the liver, as well as by the gall bladder when this is distended; and behind it are the bile duct and the vena portæ.

The vertical part is fixed almost immoveably by the peritoneum and the pancreas. It is nearly three inches in length, and descends from the gall bladder as far as the third lumbar vertebra. Superficial to this part is the right bend of the colon, and beneath it are the kidney and its vessels; whilst on its inner side is the head of the pancreas, with the common bile duct. The ducts of the pancreas and liver pour their contents into this piece of the duodenum.

The inferior transverse part is the longest of the three, and is continued across the spinal column to end in the jejunal portion of the small intestine. As it crosses the spine, it ascends from the third to the second lumbar vertebra, and corresponds to the attachment of the transverse meso-colic fold of the peritoneum, being between its layers; it has the following connections with the parts around:—In front of it are the superior mesenteric vessels, with their plexus of nerves; beneath it lie the aorta and the vena cava, with the pillars of the diaphragm, and sometimes the left renal vein is between it and the aorta; above it is the pancreas.

**PANCREAS.**—The pancreas is situate behind the stomach, and has numerous and complicated connections. Of an

elongated form, it extends across the spine from the spleen to the duodenum, and occupies the left hypochondriac, the umbilical, and the right lumbar region of the abdomen. the pancreas.

The gland is covered anteriorly by the ascending layer of the transverse meso-colon, and is in contact posteriorly with the aorta, the vena cava, and the pillars of the diaphragm; it likewise conceals the splenic vein and the commencement of the vena portæ. Projecting above the upper border, near the centre, is the arterial trunk of the cœliac axis; to the left of that vessel, along the same border, is the splenic artery, whilst to the right of it are the hepatic artery and the first part of the duodenum. At the lower border, the superior mesenteric vessels emerge opposite the cœliac axis; to the right of that spot is the third part of the duodenum, and to the left of it the inferior mesenteric, ascending to join the splenic vein. The left end or the tail of the pancreas touches the spleen, and is over the left kidney; and the right extremity, or the head of the gland, is received into the concavity of the duodenum, the two being partly separated behind by the common bile duct, and in front by the pancreatico-duodenal artery. Its connections by the surfaces, borders, and extremities.

#### VESSELS AND NERVES OF THE CHYLO-POIETIC VISCERA.

A short branch from the aorta, viz. the cœliac axis, furnishes arteries to the stomach, duodenum, liver, pancreas, and spleen; this subdivides into three chief branches, coronary, hepatic, and splenic, whose destination is expressed by their names. The veins corresponding to those vessels are collected into one trunk—the vena portæ; and the nerves are supplied from the vagus and the sympathetic trunks. Vessels and nerves of chylo-poietic viscera.

*Dissection.*—The vessels have been in part laid bare by the previous dissection, and the preparation of them will be completed by the removal of the cellular membrane and the peritoneum from each. Before beginning this task the student should take care that the liver is well raised; and whilst completing it he should spare the plexuses of nerves that surround the vessels. Starting from the cœliac axis, he may first follow to the left side the small coronary artery, and clear its branches to the œsophagus and the stomach. Next the hepatic artery, with the vena portæ and the bile How to dissect cœliac axis and its several branches.

duct, may be traced to the liver and the gall bladder, and a considerable branch of it is to be pursued, beneath the pylorus, to the stomach, duodenum, and pancreas. Lastly, the splenic artery, that lies along the upper border of the pancreas, is to be cleaned, and its branches to the pancreas, stomach, and spleen defined. The veins will be dissected for the most part with the arteries, but the origin of the vena portæ is to be made out beneath the pancreas.

This trunk supplies the three following branches:—

The COELIAC AXIS is the first visceral branch of the abdominal aorta, and arises from that vessel between the pillars of the diaphragm. It is a short thick trunk, about half an inch long, which projects above the upper border of the pancreas, and is surrounded by the nerves of the solar plexus of the sympathetic. Its branches—coronary, hepatic, and splenic,—radiate from the trunk (whence the name axis) to their distribution to the viscera in the upper part of the abdomen.

Coronary, which gives

1. The *coronary artery* is the smallest of the three branches, and passes between the layers of the little omentum to the left orifice of the stomach. At that spot it furnishes some œsophageal branches, and then turns from left to right, along the upper border of the stomach, to anastomose with a branch (pyloric) from the hepatic artery. Its offsets to the œsophagus and the stomach are thus disposed of:—

offsets to the œsophagus

*a.* The *œsophageal branches* ascend on the gullet through the opening in the diaphragm, and after supplying that tube, anastomose on it with branches from the thoracic aorta.

and to the stomach.

*b.* The *gastric branches* are given to both sides of the stomach as the artery lies along it, and those to the left end communicate with twigs (*vasa brevia*) of the splenic artery.

Splenic artery

2. The *splenic artery* is the largest branch of the cœliac axis in the adult. It is a tortuous artery, and runs almost horizontally to the left, along the upper border of the pancreas, to the spleen. Near this body it divides into its terminal branches (*splenic*), which are about six in number (from four to ten), and enter the substance of the spleen by the concave surface towards the stomach. In its course the vessel is accompanied by the splenic vein, which is below it, and it distributes branches to the pancreas and the stomach.

supplies the spleen,

the pancreas by

*a. Pancreatic branches.*—Numerous small branches are



supplied to the gland as the artery lies along it: and one of these, *art. pancreatica magna*, arises near the left end of the gland, and runs to the right, with the duct, in the substance of the viscus. large and small twigs,

*b.* The *branches for the stomach* arise from the divisions of the artery near the spleen. Some of these, *vasa brevia*, turn upwards to the left end of the stomach, between or beneath the gastro-splenic omentum, and ramify in the coats of that organ. Another branch, *art. gastro-epiploica sinistra*, which is larger than the others, turns to the right, along the great curvature of the stomach, between the layers of the great omentum, and inosculates with the right gastro-epiploic branch of the hepatic artery. This artery distributes twigs to both surfaces of the stomach, as well as between the pieces of peritoneum forming the great omentum. and the stomach by vasa brevia

*3.* The *hepatic artery* is the largest, in the fetus, of the three branches into which the cœliac axis divides; but in the adult it is intermediate in size between the other two, and is encircled by the largest plexus of nerves. In its course to the liver, the vessel is first bent to the right towards the small end of the stomach, where it supplies its principal branches (superior pyloric and gastro-epiploic). It then ascends between the layers of the little omentum, on the left side of the bile duct and the vena portæ, and divides near the transverse fissure of the liver into two large terminal arteries—the right and left hepatic. Its branches are distributed not only to the liver, but freely to the stomach, the duodenum, and the pancreas. and left gastro-epiploic.

*a.* The *superior pyloric branch* descends to the upper border of the stomach, and running from right to left anastomoses with the coronary artery; it distributes small arterial twigs on both the anterior and the posterior aspect of the stomach. Hepatic artery;

*b.* The *right gastro-epiploic branch*\* (*art. gast. epiploica dextra*) is a trunk of considerable size, which descends beneath the duodenum near the pylorus, then turns from right to left along the great curvature of the stomach, between the pieces of the great omentum, and inosculates with the left courses to the liver,

\* Frequently this artery is named gastro-duodenal as far as to the spot where it gives off the branch to the duodenum and pancreas.

gastro-epiploic branch of the splenic artery. On the surfaces of the stomach, some branches are given upwards, and others downwards between the layers of the omentum. It furnishes the following branches to the stomach, and the pancreas and the duodenum : —

inferior pyloric, Small *inferior pyloric* branches arise from it and end in the small extremity of the stomach.

and pancreatico-duodenal. The *pancreatico-duodenal branch* (superior) leaves the trunk opposite the lower border of the duodenum, and runs along the curve of that intestine, lying between it and the pancreas ; it anastomoses below with the pancreatico-duodenal branch (inferior) of the superior mesenteric artery (p. 507.). Both the duodenum and the pancreas receive offsets from this vessel. On the posterior aspect of these viscera is another small artery with a similar position and distribution.

Branches to the liver ; *c.* The *hepatic branches* sink into the liver at the transverse fissure, and ramify in its substance.

one for the right lobe and gall bladder, The *right branch* is divided when about to enter the liver at the right end of the transverse fissure, and supplies the following small artery to the gall bladder. The *cystic* artery, on reaching the neck of the gall bladder, divides into two twigs that ramify on the opposite surfaces, and are distributed to the coats.

and one for the left lobe, The *left branch* is smaller than the other, and enters the liver at the left end of the transverse fissure. A branch to the Spigelian lobe of the liver arises from this division of the artery.

Three veins, viz. — **VEINS.**—The veins of the viscera of this part of the abdomen are three in number, viz. the superior coronary, the splenic, and the portal vein.

coronary from the stomach ; The *superior coronary vein* lies along the upper border of the stomach. It begins in the œsophagus and the left part of the stomach, and joins the vena portæ at the pylorus.

splenic from the spleen, The *splenic vein* is of large size, and is formed by the union of branches that issue from the spleen. It takes much the same course as the artery, but is lower than it, and runs beneath the pancreas to the front of the vena cava, where it joins the superior mesenteric vein to form the vena portæ.

stomach, and pancreas. Between its origin and termination it receives branches corresponding to the following arteries: vasa brevia, left gastro-epiploic, and pancreatic ; it is also joined by the inferior mesenteric vein about the middle of its length.

The *vena portæ* conveys to the liver the blood that has been circulated through the following chylo-poietic viscera, viz. the alimentary canal, the pancreas, and the spleen. This vein commences by roots in the viscera above mentioned, like any other vein; but it is deficient in valves, and ramifies through the structure of the liver in the same manner as an artery. Its radicles communicate here and there on the intestinal tube with small systemic veins, more particularly on the rectum.

*Vena portæ* resembles an artery in its branching.

The vein results from the union of the splenic and superior mesenteric veins (p. 508.); and its origin is placed in front of the vena cava, but beneath the pancreas and about two inches from the right end. This vessel is about four inches long, and is directed upwards in the small omentum, behind the bile duct and the hepatic artery, to the transverse fissure of the liver, where it divides into a right and a left branch.

Its origin,

length, and termination.

In its course it is joined by the coronary or gastric vein, and by the cystic vein near the liver.

The *right branch* is sometimes joined by the cystic vein, and enters the transverse fissure to ramify in the liver.

Accessory branches.

Terminal branches right and left.

The *left branch* is distributed to the left part of the liver, and gives a small branch to the Spigelian lobe of that viscus.

**BILE DUCTS.**—Two ducts issue at the transverse fissure of the liver, one from each lobe, and unite to form the *common hepatic duct*: the excretory tube, thus formed, is an inch and a half long. Below the length mentioned the duct receives that of the gall bladder, and the union of the two forms the common bile duct.

Common hepatic duct;

how formed.

The *common bile duct* (ductus communis choledochus), which is formed as above said, is about three inches long: it descends almost vertically beneath the upper transverse piece of the duodenum, then between the pancreas and the vertical piece of the duodenum, and opens into this part of the intestine at the inner side, and above the middle. Before piercing the coats of the intestine, it is commonly joined by the pancreatic duct, but the two may enter the duodenum separately. Whilst in the small omentum, the duct lies to the right of the hepatic artery, and somewhat before the portal vein.

Common bile duct;

length and course.

Termination.

## SYMPATHETIC AND VAGUS NERVES.

General  
disposi-  
tion in  
the ab-  
domen.

**SYMPATHETIC NERVE.**—In the abdomen the sympathetic nerve consists, as in the thorax, of a gangliated cord on each side of the vertebral column; and of prevertebral centres or plexuses, which furnish branches to the viscera.

Two  
large  
centres,  
solar

Two prevertebral plexuses are found in the abdomen. One of these is the solar or epigastric plexus, which is placed behind the stomach, and supplies nerves to all the viscera above the cavity of the pelvis. The other, or the hypogas-

and hy-  
pogas-  
tric.

tric plexus, is situate in the pelvis, and distributes nerves to the pelvic viscera. The offsets or the secondary plexuses of these centres accompany the bloodvessels to their destination.

Part to  
be seen  
in the  
abdo-  
men.

The visceral part of the sympathetic nerve that remains to be seen, consists of the great epigastric centre, viz. the semilunar ganglia and the solar plexus, with their offsets.

How to  
lay bare  
solar  
plexus.

*Dissection.*—To denude the great prevertebral centre above mentioned, the following dissection is to be made:—After the air has been let out of the stomach and the duodenum, the portal vein, the common bile duct, and the gastro-epiploic artery are to be cut through behind the pylorus; and the stomach, the duodenum, and the pancreas are to be drawn over to the left side. On raising the liver, and taking away some cellular tissue, the vena cava appears: the vein is to be cut across above the junction of the renal vein with it, and the lower end is to be drawn down with hooks.

Semi-  
lunar  
ganglia.

Beneath the vein the dissector will find the large reddish semilunar ganglion of the right side. From its inner part he should trace the numerous nerves which form the solar plexus around the cœliac and superior mesenteric arteries; and should unravel the offsets around those arteries, with their secondary plexuses. From the outer part of the ganglion branches are to be traced to the kidney, the supra-renal body, and the diaphragmatic arteries. At its upper part the student may observe the large splanchnic nerve; and deeper than it, one or two other smaller splanchnic nerves, that throw themselves into the solar and renal plexuses. Mixed up with the nerves of the solar plexus are numerous



lymphatic glands and a dense cellular membrane, which require to be removed with care.

The student should then trace the ending of the pneumogastric nerves on the stomach. The left nerve will be found in front near the upper border; and the right nerve will be seen at a corresponding point on the opposite aspect. Branches are to be traced from the right nerve to the plexus of the sympathetic by the side of the cœliac axis, and from the left to the hepatic plexus.

Follow the ending of the vagus nerves.

The **EPIGASTRIC** or **SOLAR PLEXUS** is the largest of the prevertebral plexuses of the sympathetic, and furnishes nerves to all the viscera of the abdomen above the pelvis. It is a large network of nerves and ganglia, which lies in front of the aorta and the pillars of the diaphragm, and extends from the supra-renal capsule of one side to that of the other. It surrounds the cœliac axis and the superior mesenteric artery, and extends downwards to the pancreas. The plexus is connected on each side with the large and small splanchnic nerves, and it is joined also by some twigs from the right pneumogastric nerve. Large offsets are furnished to the different viscera along the vessels.

Solar plexus;

appearance,

extent;

gives offsets on blood vessels.

Semilunar ganglia;

situation; form.

Nerves connected with each.

The *semilunar ganglia* of the solar plexus, one on each side, are the largest ganglia in the body. Each is situate at the upper and outer part of the plexus, close to the supra-renal capsule, and on the side of the pillar of the diaphragm. The ganglion of the right side is beneath the vena cava. Irregular in shape, the mass is sometimes oval, and at other times divided into smaller ganglia. From the outer side nerves are directed to the kidney and the supra-renal capsule, and to the inner side the cords of the solar plexus are connected. By the upper end it is joined by the great splanchnic nerve.

*Offsets of the plexus.*—The nerves supplied to the viscera are conveyed on the branches of the aorta, forming plexuses around them; thus there are cœliac, mesenteric, renal, spermatic, and other plexuses. The diaphragmatic artery has also a separate plexus on it.

Several offsets of the plexus.

*Diaphragmatic plexus.*—The nerves that form this plexus come from the upper and outer part of the semilunar ganglion. They are placed at first on the phrenic artery, but they soon leave it to enter the substance of the diaphragm.

Plexus to the diaphragm

A communication takes place between the phrenic nerve of the cervical plexus and these branches of the sympathetic.

has a  
ganglion  
on right  
side.

On the under surface of the diaphragm is a small ganglion where this offset of the plexus joins the spinal nerve, and from it filaments are supplied to the vena cava and the supra-renal body. The ganglion is absent on the left side.—(Swan.)

Supra-  
renal  
nerves.

The *supra-renal nerves* are very large and numerous, in comparison with the mass supplied, and are directed almost horizontally outwards to the supra-renal body, which they enter at the upper part. One of the splanchnic nerves communicates with this plexus.

Renal  
plexus

The *renal plexus* is derived from the semilunar ganglion, and the outer part of the solar plexus, and it is further joined by one of the two smallest splanchnic nerves. The nerves surround the renal artery, having small ganglia on them, and enter the kidney with the vessels. An offset is given from the renal nerves to the spermatic plexus (p. 511.).

joins  
sperm-  
atic.

Celiac  
plexus

The *celiac plexus* is a direct continuation forwards of the solar plexus around the artery named celiac axis. It is further joined by the small splanchnic nerve on each side, and by an offset from the right pneumogastric nerve. The plexus surrounds the artery, and divides, like it, into three parts—coronary, splenic, and hepatic.

divides  
like the  
artery,

into co-  
ronary

*a.* The *coronary plexus* accompanies the coronary artery to the upper border of the stomach which it supplies. It communicates with the left vagus nerve, and with the sympathetic on the pyloric artery.

splenic,

*b.* The *splenic plexus* surrounds the splenic artery, and is conducted by it to the substance of the spleen. It furnishes offsets, like the artery, to the pancreas, and other nerves to the stomach along the left gastro-epiploic artery. This plexus is joined by twigs from the left semilunar ganglion, and by an offset from the right pneumogastric nerve.

and  
hepatic.

*c.* The *hepatic plexus* is continued on the vena portæ, the hepatic artery, and the bile duct to the transverse fissure of the liver, where it enters the liver and ramifies on the vessels. Whilst ascending in the small omentum the plexus is joined on the left side by offsets from the left vagus and phrenic nerves.—(Swan.)

The last  
has these  
second-  
ary,

Secondary plexuses are furnished around the branches of the hepatic artery, which have the same name and distribution as the vessels. The following are these plexuses :—

pyloric;  
gastro-  
duode-

A *pyloric plexus* accompanies the pyloric artery to the upper border of the stomach. There are two other plexuses—*gastro-*

*epiploic* (right) and *pancreatico-duodenal*, corresponding to the branches of the artery: the former meets nerves from the splenic plexus, and the latter communicates with the superior mesenteric plexus on the end of the duodenum. A *cystic* plexus is distributed to the gall bladder with its artery.

nal,  
epiploic,  
pancre-  
atic,  
and  
cystic.

The remaining offsets of the solar plexus, viz. superior and inferior mesenteric, aortic, and spermatic, have been already described (page 510.); but the derivation of the superior mesenteric and aortic plexuses from the epigastric centre can now be seen.

*Ending of the splanchnic nerves.*—The *large nerve* perforates the crus of the diaphragm, and generally ends altogether in the semilunar ganglion, but it may give filaments to the renal plexus and the supra-renal body. The *small nerve* comes through the same opening in the diaphragm as the preceding, and ends in the celiac plexus; but it enters the renal plexus if the smallest splanchnic nerve is absent. The *smallest nerve*, after piercing the diaphragm, joins the renal plexus.

Ending  
of large  
splanchnic  
nerve,  
small,  
and  
smallest.

*Ending of the vagus nerve.*—In the abdomen the pneumogastric nerves are to be followed to their distribution in the stomach. The *left* divides into branches, that extend over the front and along the small curvature of the stomach; these join the sympathetic, and give offsets to the hepatic plexus. The *right* nerve is distributed to the posterior surface of the stomach near the upper border, and communicates with the celiac and the splenic plexus.

Ending  
of left  
vagus  
and  
right.

*Dissection.*—The viscera are now to be removed from the abdomen in order that the body may be turned for the dissection of the back, and the other parts. The stomach and the spleen with the duodenum and the pancreas are to be taken away by cutting through the œsophagus near the diaphragm, and dividing the vessels and nerves they receive. The liver is also to be removed by cutting across its ligaments, and dividing the vena cava between its posterior border and the diaphragm. At the same time the right kidney is to be taken out with its supra-renal body; and lastly the dissector should remove the left testicle by cutting through the cord.

Prepare  
for turn-  
ing the  
body by  
remov-  
ing the  
viscera.

*Directions.*—Supposing the body now to be turned for the dissection of the back, and to lie with the face downwards

Direc-  
tions for  
the dis-  
sector.

for the usual time, the dissector can first examine the disposition of the fascia lumborum, which is described in the DISSECTION OF THE BACK, p. 402. The rest of the time he should occupy in examining the form and structure of the viscera, as in the following section.

## SECTION IV.

### ANATOMY OF THE VISCERA OF THE ABDOMEN.

#### THE STOMACH.

**Definition.** THE stomach is the dilated part of the alimentary tube between the œsophagus and the small intestine, into which the food is received to be changed into chyme.

**Separate and blow up the stomach.** *Dissection.*—To see the form of the stomach this viscus must be blown up moderately and the surface cleaned; but previously, the spleen is to be detached and the duodenum cut through near the pylorus.

**Form,** *Form and Divisions.*—The stomach is somewhat conical in form, with the base or wider part turned to the left, and the apex to the right side; and it is directed obliquely across the abdomen. Its size varies much in different bodies, and is sometimes much diminished by a constriction in the centre: when it is moderately distended, it is about twelve inches long and four wide. This viscus presents for examination two ends, two orifices, two surfaces, and two borders or curves.

**Left end** *Extremities.*—The left end or tuberosity (fundus ventriculi) is the largest part of the stomach, and projects about three inches to the left of the œsophagean opening. The **and right** right or pyloric end is much smaller than the other, is cylindrical, and forms the apex of the cone, to which the stomach is likened.

**cardiac** *Openings.*—The left opening (cardiac), which communicates with the œsophagus, is at the highest part of the stomach, and is funnel-shaped towards the cavity of the organ. The right or inferior orifice (pylorus) opens into the duodenum, and is guarded internally by a valve: at the same spot the stomach is slightly constricted externally, where a firm circular ring may be felt.

**and pyloric openings; last has a valve.**



*Surfaces.*—The surfaces are somewhat flattened when the stomach is empty, but rounded when it is distended. Surfaces rounded or flat. The parts in contact with the sides have been referred to (p. 496.).

*Borders.*—The upper border, or small curve of the stomach, is concave towards the left opening, but convex at the opposite end; and the lower border, or large curve, is convex, except near the right end, where it is concave:—the concavity of the one border corresponds to the convexity of the other. An arterial arch and a fold of peritoneum (omentum) extend along each border. Upper border; lower border; difference in outline.

**STRUCTURE.**—In the wall of the stomach are found four layers or coats, viz. a serous, a muscular, a cellular or fibrous, and a mucous; together with vessels, nerves, and lymphatics. Four strata are in the stomach.

1. *Serous coat.*—The peritoneum gives a covering to the stomach, and is adherent to the surface except at the margins, where an interval exists corresponding to the attachment of the small and the large omentum. In this space are contained the vessels, nerves, and lymphatics of the stomach surrounded by cellular membrane. During distension of the stomach, the space above mentioned is destroyed. The serous coat is thin and adherent.

2. The *muscular coat* will be laid bare by the removal of the serous covering. It consists of three sets of muscular fibres, viz. longitudinal, circular, and oblique, which lie from without inwards in the order mentioned: the fibres are unstriped. The muscular coat is made up of

a. The *longitudinal fibres* are derived from those of the œsophagus; they spread over the surfaces, without entirely covering them, and are continued onwards to the pylorus and the small intestine. These fibres are most marked along the borders, particularly the smaller one; and at the pylorus they are much stronger than in the centre of the stomach. longitudinal,

b. The *circular fibres* form the middle stratum of the muscular coat, and will be best seen by removing the longitudinal fibres, near the pylorus. They reach from the cardiac to the pyloric end of the stomach; but at the latter part they are most numerous and strongest, and form a firm ring around the pyloric opening. circular,

c. The *oblique fibres* are continuous with the circular or deep layer of fibres of the œsophagus, and form only part of and oblique fibres.

a layer in the gastric wall. On the left of the cardiac orifice they are seen to arch over the great end of the stomach, and then to spread out on the anterior and posterior surfaces, gradually disappearing on them.

The cellular coat is thin, but firm.

3. *Fibrous or submucous coat*.—By removing the muscular layer over a small spot, the cellular or fibrous coat will appear as a white shining stratum. Formed of fine areolar tissue, this coat gives strength to the stomach, and serves as a bed in which the vessels and nerves ramify before their final distribution to the mucous coat. If a small opening is made in this membrane, the mucous coat projects through it when the stomach is distended with air.

Mucous coat ;

4. The *mucous coat* will come into view on cutting open the stomach, but the appearances about to be described can be seen only in a recent stomach.

feel,

This coat is a thickish layer, smooth and soft to the touch, which, in the natural and healthy condition, is found

colour,

of a pale rose colour soon after death. In infancy the natural redness is greater than in childhood or in old age ; and

folds,

in the empty state of the stomach the membrane is less vascular than during digestion. When the stomach is contracted,

thickness ;

the membrane is thrown into numerous wavy lines or *rugæ*, which are longitudinal along the great curve,

disposition at pylorus.

towards the pylorus. The thickness of the mucous membrane is greatest near the pylorus ; and at that spot it forms a fold,

On the surface are pits or alveoli ;

opposite the muscular ring, which assists in closing the opening. If this membrane and its submucous layer are removed

their size,

from the pyloric part of the stomach, the ring of muscular fibres (sphincter of the pylorus) will be more perfectly seen.

shape,

*Microscopic structure of the mucous membrane*.—With the aid of a lens the surface of the mucous membrane, when

and appearance near pylorus.

well washed, will be seen to be marked all over by shallow depressions or alveoli, which measure from  $\frac{1}{200}$ th to  $\frac{1}{100}$ th

The texture made up

of an inch across : these depressions are occupied by the apertures of minute tubes. Generally hexagonal or polygonal

in outline, the hollows become larger and more elongated towards the small end of the stomach. Near the pylorus,

too, the margins of the alveoli project, and are irregular, so as to resemble rudimentary villi.

By means of a thin section under the microscope, the membrane is seen to be formed almost altogether of minute

vertical tubes that lie side by side, and project into the sub-mucous cellular tissue. Measuring from  $\frac{1}{60}$ th to  $\frac{1}{20}$ th of an inch in length, the tubes are closed at the deep end; but they open on the surface of the stomach both in the alveoli, and in the inter-alveolar spaces. For the most part they are straight, but towards the pylorus they become longer, and somewhat sacculated at the deep extremity. Their interior is lined by columnar epithelium, which becomes spheroidal in the bottom of the tube; and filling them is a colourless fluid, which contains a granular material.

of tubes  
of small  
size;

mostly  
straight  
with  
closed  
deep  
end,  
lined by  
epithe-  
lium;  
contain  
fluid.

Over the surface of the mucous membrane small lentiform *follicles* are scattered, which have a depression in the centre, and correspond to the solitary follicles in the intestine. These are in greatest number near the pyloric end of the stomach, and are most marked in young children.

Folli-  
cles,

A columnar *epithelium* covers the surface of the mucous membrane, and enters the small tubes, as before mentioned.

Epithe-  
lial co-  
vering.

*Blood-vessels and nerves of the stomach.*—The different *arteries* of the stomach, after supplying the muscular coat, ramify in the submucous cellular tissue, and terminate in the mucous coat. From that anastomosis in the submucous stratum, small offsets are continued on the tubes to the inner surface of the mucous membrane, where they form a net-work. The *veins* begin in the mucous coat, receive branches from the muscular coat, and deliver their blood into the portal system. Two layers of *lymphatics*, superficial and deep, are found in the stomach. The *nerves* are derived from the pneumogastric and sympathetic, as before said, p. 523.

Arteries,

veins,  
lymph-  
atics,  
and  
nerves.

#### SMALL INTESTINE.

The three parts into which the small intestine is divided, viz. duodenum, jejunum, and ileum, have the following differences in their characters:—

Charac-  
ters.

The *duodenum* measures about as much as the breadth of twelve fingers (about ten inches), and is more fixed than the rest of the intestinal tube. It is wider in capacity than either the jejunum or the ileum, and its muscular coat is also thicker. Into it the common bile duct and the pancreatic duct pour their contents.

Length  
and fix-  
edness.

Width  
and thick-  
ness.  
Ducts  
entering  
it.

The *jejunum* and the *ileum* together are about twenty feet long, and are connected to the mesentery by one border. There is not any perceptible difference between the termi-

Length.

Division of the one and the commencement of the other, but  
 arbitrary. two fifths of the length are assigned to the jejunum, and  
 three fifths to the ileum. At the ends, however, a marked  
 differences at the ends. difference may be observed; for the upper part of the  
 jejunum is thicker and more vascular than the lower part of  
 the ileum, and its width is also greater.

Wall has same strata as the stomach. STRUCTURE.—In the small intestine the wall is formed  
 by the same number of layers as in the stomach, viz. serous,  
 muscular, cellular, and mucous; and these have the same  
 position from within outwards. The different structures are  
 to be examined on the duodenum; and on pieces taken from  
 the upper part of the jejunum, from the lower end of the  
 ileum, and from the middle of the small intestine. After  
 the pieces of intestine have been cut off, they are to be dis-  
 tended with air.

Serous coat

1. The *serous coat* is closely connected with the subjacent  
 muscular layer. To the greater part of the small intestine  
 (jejunum and ileum) it furnishes a covering, except at the  
 attached part where the vessels enter: at this spot a space  
 exists, resembling that at the borders of the stomach, where  
 the peritoneum is reflected off to form the mesentery. The  
 peritoneum surrounds the duodenum only partly; this pecu-  
 liarity has been described at p. 505.

like that of the stomach,

except in the duode-  
 num.

Muscu-  
 lar coat  
 is form-  
 ed by a

2. The *muscular coat* is constructed of two sets of fibres,  
 a superficial or longitudinal, and a deep or circular. The  
 fibres are pale in colour, and are unstriped.

longitu-  
 dinal

a. The *longitudinal fibres* will be seen only by a careful  
 removal of the peritoneum, for they are generally taken  
 away with that membrane. They form a thin layer, which  
 is most marked at the free border of the gut.

and a  
 circular  
 layer.

b. The *circular fibres* are much more distinct than the  
 others, and give the chief strength to the muscular coat:  
 they do not appear to form complete rings around the tube  
 of the intestine.

Cellular  
 coat like  
 that in  
 stomach.

3. The *cellular coat* has the same position, with respect  
 to other parts, and the same use as the corresponding layer  
 in the stomach.

Dissect  
 cellular  
 coat.

*Dissection.*—On the removal of a part of the muscular  
 stratum from the jejunum or the ileum, this submucous  
 cellular layer will come into view.

Glands

In the upper part of the duodenum the student is to seek



some small compound glands,—those of Brunner, which are of Brunner, imbedded in the submucous tissue. They lie beneath the mucous membrane, and will be seen shining through the cellular coat, when the muscular coat has been taken away.

A piece of intestine may be opened and washed, to show the mucous coat; but the gut should be cut along the line of attachment of the mesentery, so as to avoid Peyer's glands on the opposite side.

4. *Mucous coat*.—The lining membrane of the small intestine is thicker and more vascular at the beginning than at the ending of the tube, and is also marked by numerous prominent folds (valvulæ conniventes). The surface of the membrane is soft, and is covered with small points (villi). Occupying the substance of the mucous coat are numerous glands; and covering the whole is a columnar epithelium.

The *valvulæ conniventes* (valves of Kerkring) are permanent folds of the mucous membrane, which are arranged circularly, one after another, along the intestine, and project into the alimentary mass. Crescentic in form, they extend round the intestine for half or two thirds of its circle, and some end in bifurcated extremities. Larger and smaller folds are met with, sometimes alternating; and the larger ones are about two inches long, with two thirds of an inch in depth towards the centre. Each valve is formed of a doubling of the mucous membrane, which encloses cellular membrane and vessels between the layers.

The valves begin in the duodenum, one or two inches beyond the pylorus, and are continued in regular succession to the middle of the jejunum; but beyond that point they become smaller, and more distant one from another, and finally disappear about the middle of the ileum, having previously become irregular and rudimentary. The valvulæ are largest and most regular beyond, and not far from the opening of the bile duct.

The *aperture* of the *common bile* and *pancreatic ducts* is a narrow orifice, from three to four inches from the pylorus, and is situate in a small prominence on the mucous membrane of the duodenum, at the inner and posterior part of the intestine. A probe passed into the bile duct will show the obliquity of the course (half an inch) through the wall

Sometimes double. of the intestine. Sometimes the pancreatic duct opens by a distinct orifice.

Parts to be learnt in the intestine. *Microscopic structure of the mucous membrane.*—With the use of the microscope, and with fresh pieces of intestine, the student will be able to make out the nature of the villi, the several glandular structures, and the epithelium.

The villi cover the surface; *Villi.*—When the mucus is washed away from a piece of the lower part of the duodenum, and this is examined in water, the mucous membrane will be found to be studded over very thickly with small projections, which give it the appearance of velvet. Existing along the whole of the small intestine, both on the valves and between them, these bodies are irregular in form, some being triangular, others conical or cylindrical with a large end. Their length is from one fourth to one third of a line. They are best marked where the valvulæ conniventes are largest; there their number is estimated at 50 to 90 in a square line, but in the lower end of the ileum at only 40 to 70 in the same extent of the intestine.—Krause.

their shape, size, and number. Each villus is an extension of the mucous coat, which contains a capillary net-work of arteries, mostly a single vein, and lacteal vessels. The entire surface of each is invested with columnar epithelium.

Composition. *Glands.*—In the glandular apparatus of the small intestine are included the crypts of Lieberkühn, some solitary glands, and Peyer's and Brunner's glands.

Several kinds of glands. *The crypts of Lieberkühn* are minute simple tubes, similar to those in the stomach, though not so closely aggregated, and are found throughout the small intestine. These tubes open on the surface of the mucous membrane, by small orifices, between the villi and around the larger glands; but at the opposite end they are closed, and project into the sub-mucous cellular layer. Their length is from  $\frac{1}{50}$ th to  $\frac{1}{20}$ th of a line, and their diameter is  $\frac{1}{50}$ th of a line. They are filled with a fluid that contains granules, and are lined by a columnar epithelium.

Simple tubes as in the stomach, but not so close; their size and contents. *The solitary glands* are roundish white eminences, about the size of mustard seed, if distended, which are scattered along the small intestine, but in greatest numbers in the jejunum. Placed on any side of the intestine, or even on or between the valvulæ conniventes, these bodies are covered

by the villi of the mucous membrane, and have around them the apertures of the crypts of Lieberkühn. These glands are small sacs, which contain an opaque whitish granular fluid, but have not an aperture into the intestine. Closed sacs.

The *glands of Peyer* (glandulæ agminatæ) are found chiefly in the ileum, in the form of oval patches, which measure from half an inch to two inches or more in length, and about half an inch in width. These glands are situated on the part of the intestine opposite to the attachment of the mesentery, and their direction is longitudinal in the gut. Usually they are from twenty to thirty in number. In the lower part of the ileum the patches are largest and most numerous; but they decrease in number and size upwards from that spot, till at the lower part of the jejunum they become irregular in form, and may consist only of small roundish masses. Glands of Peyer; size; situation; number; peculiarities;

A patch, when examined with the microscope, appears to be only a collection of the solitary glands, for it consists of a number of small flattened vesicles or sacs, which are round or oval in form, and are covered by the mucous membrane. Like the glands referred to, the vesicles contain a whitish consistent fluid, and are commonly without any aperture, though they have been found with openings into the intestine. Around the vesicles is a circle of apertures of the crypts before described. The mucous membrane over them is a little hollowed, and may in some instances be furnished with villi. Between the vesicles the lining membrane of the bowel has the same appearance as in other parts. Composition of a gland same as that of the solitary glands.

*Glands of Brunner.*—Directions have been already given how to display these glands (p. 528.). They are small compound glands, similar to the buccal and labial glands of the mouth, which exist only in the duodenum. Near the pylorus these bodies are most numerous, and there they are visible without a lens, being nearly as large as hemp seed. When examined more minutely, the glands are found to consist of lobules, with appertaining little excretory tubes; and each ends on the surface of the mucous membrane by a duct, whose aperture is slightly larger than the mouths of the contiguous crypts of Lieberkühn. In the small secretory cells of the gland the epithelium is laminar. Compound glands, or Brunner's; composition. Apertures of their ducts.

*Epithelium.*—The epithelial lining of the mucous mem- The epithelium

is columnar.

brane of the small intestine is of the columnar or cylindrical kind. For the villi it forms a very distinct covering of elongated or prismatic pieces; it also sinks into the crypts of Lieberkühn, and gives them a lining.

How to see the cellular coat.

*Dissection.*—To show the cellular membrane between the coats of the intestine, a piece of the bowel turned inside out, is to be inflated forcibly; and to ensure the success of the attempt, a few cuts may be previously made here and there through the peritoneal coat. The air enters the wall of the intestine, where the peritoneal covering is wanting, and then spreads through the whole gut; but opposite the solitary glands and the patches of Peyer the mucous coat is more closely connected with the neighbouring structures, and the subjacent cellular stratum will not be distended with the air. The intestine may be examined when it is dry.

Arteries;

*Vessels of the intestine.*—The branches of *arteries* ramify in the submucous cellular layer, and end in small twigs that form a network in the mucous membrane to supply the valves, the villi, and the glands. Opposite the patches of Peyer's glands the intestine is most vascular; and the vessels form circles around the follicles, and supply offsets to them.

veins;

absorbents.

The *veins* have their usual resemblance to the companion arteries. The *absorbents* consist of a superficial longitudinal set (lymphatics), and of a deep transverse set (lacteals), which end in larger vessels in the mesentery. Beneath the patches of Peyer's glands the lymphatics form distinct plexuses.

Two coats in the bile duct,

glands.

*Structure of the bile duct.*—The bile duct consists of a strong fibrous coat, with some contractile fibre-cells, and of an internal or mucous coat. Opening on the surface of the mucous membrane are two sets of glands; one set consists of small single cells collected together, and the other glands have branched tubes.

## LARGE INTESTINE.

Extent of the gut;

length;

The large intestine is the part of the alimentary canal between the termination of the ileum and the anus. Its divisions, and the connection of these by peritoneum to the abdominal wall have been described (pp. 497. 504.). In length this part of the alimentary canal measures about five or six



feet, — one fifth of the extent of the whole intestinal tube. The diameter of the colon is largest at the commencement size ; in the cæcum, and gradually decreases from that part, as far as the rectum, where there is, however, a dilatation near the end.

When compared with the small intestine, the colon is found to be distinguished by the following characters: — it is of greater capacity, being in some parts as large again, and is more fixed in its position. The large intestine is also free from coils, except in the left iliac fossa, where it forms the sigmoid flexure. Instead of being a smooth cylindrical tube, the colon is sacculated, and is marked by three longitudinal muscular bands, which alternate with as many rows of dilatations or small sacs. Attached to the surface, at intervals, especially along the transverse colon, are processes of peritoneum, containing fat, the appendices epiploïcæ. In the rectum, or the lower part of the large intestine, the surface is smooth, and the bands have disappeared.

Compared with small gut, larger, more fixed, not coiled. Sacculated with bands.

Appendages. In the rectum.

*Dissection.* — For the purpose of examining the large intestine the student should select and blow up the cæcum, with part of the ileum entering it; he should also prepare in a similar way a piece (about four inches) of the transverse colon, and a piece of the sigmoid flexure. The cellular membrane is to be removed with care from each, after it has been inflated.

Take pieces of the large intestine.

The CÆCUM, or the head of the colon (*caput cæcum coli*), is the rounded part of the large intestine which projects, in the form of a pouch, below the junction of the ileum with it. It measures about two inches and a half in length, and, though gradually narrowing inferiorly, the cæcum is the widest part of the colon, — hence the name *caput coli*. At its inner side it is joined by the small intestine; and still lower there is a small worm-like projection — the vermiform appendix.

Definition of cæcum ; length and width ; receives ileum and appendix.

*Appendix vermiformis.* — This little convoluted projection is attached to the lower and posterior part of the cæcum, of which it was the direct continuation at one period in the growth of the embryo. From three to six inches in length, the appendix is rather larger than a goose-quill, and is connected to the inner part of the cæcum by a fold of peritoneum. It is hollow, and has an aperture of communication

Vermiform appendix ; attachment ; dimensions ; It is hollow.

with the intestine. In structure it resembles the rest of the colon.

Dry the  
cæcum,  
and open  
it to see  
the  
valves.

*Dissection.* — To study the interior of the cæcum, and the valve between it and the small intestine, the specimen now under examination should be dried. After the cæcum has been dried the following cuts should be made into it:—One oval piece is to be taken from the end of the ileum; another from the side of the cæcum, opposite the entrance of the small intestine; and lastly the end of the colon included in the ligature is to be cut off.

Situation  
of the  
valve;

two  
pieces  
form it;

one ileo-  
colic,

the other  
ileo-  
cæcal.

These  
are join-  
ed at the  
ends,

and form  
fræna.

Opening  
in the  
valve.

The  
valve a  
prolon-  
gation of  
the wall  
of the  
gut.

Append-  
ix opens  
into  
cæcum.

Ridges  
in the  
cæcum;

*Ileo-cæcal valve.*—On looking into the intestine, the ileo-cæcal valve will be seen at the entrance of the ileum into the cæcum. This structure is composed of two pieces, each with a different inclination, which project into the interior of the cæcum, and bound a narrow, nearly transverse aperture of communication between the two differently-sized parts of the alimentary canal. The upper piece of the valve (ileo-colic) projects vertically into the large intestine, opposite the junction of the ilium with the colon: and the lower piece (ileo-cæcal), which is the larger of the two, has a horizontal direction between the ileum and the cæcum. At each extremity of the opening the pieces of the valve are blended together, and the resulting folds extend transversely for some distance on the intestine, forming the *fræna* or *retinacula* of the valve. The size of the opening in the valve depends upon the distension of the intestine; for when the cæcum is enlarged, so as to stretch the *fræna*, the margins of the opening are approximated, and may be made to touch.

Each piece of the valve is formed by the circular muscular fibres of the intestinal tube, covered by mucous membrane; as if the ileum was thrust obliquely through the wall of the cæcum, after being deprived of its peritoneal coat and its layer of longitudinal fibres. The arrangement above referred to is easily seen, on a fresh specimen, by dividing the peritoneum and the longitudinal fibres, and then gently drawing out the ileum.

The *opening of the appendix* into the cæcum is placed below that of the ileum. A small fold of mucous membrane partly closes the aperture, and acts as a valve.

*Folds or ridges* are directed transversely in the interior of the gut, and correspond to the depressions on the outer sur-

face between the sacculi. These eminences result from the doubling of the wall of the intestine, and the largest enclose vessels and cellular membrane.

STRUCTURE OF THE COLON.—The coats of the large intestine are the same in number and kind as in the small gut, viz. a serous, muscular, cellular, and mucous: their relative position to one another is also the same.

1. *Serous coat*.—The peritoneum does not cover the large intestine in the same degree throughout. It covers the front of the cæcum, and the front and sides of the ascending and descending colon; but in neither does it commonly reach the posterior aspect (p. 504.). The transverse colon is incased like the stomach, and has an interval along both the anterior and the posterior border, at the attachments of the transverse meso-colon and the great omentum.

2. The *muscular coat* is formed by longitudinal and circular fibres, as in the small intestine, but the former are arranged in bands.

a. The *longitudinal* set of fibres may be traced in the cæcum as a thin layer over the surface, but they are collected for the most part into three longitudinal bands, each being about half an inch in width. On the vermiform appendix the longitudinal fibres form a uniform layer; but they are continued thence as three bands along the cæcum and colon to the rectum, where they are again diffused over the surface. When the bands are divided the intestine unfolds and becomes elongated,—the sacculi and the ridges in the interior of the gut disappearing at the same time.

b. The *circular fibres* are spread over the surface, but are most marked in the folds or ridges that project into the intestine. In the rectum (to be afterwards seen) they also form the band of the internal sphincter muscle.

3. The *cellular coat* resembles that of the small intestine in every particular. It will be exposed by removing the peritoneal and muscular coverings.

4. The *mucous coat*, which will be seen on opening the intestine, is smooth, and of a pale yellow colour. It is not thrown into special folds, except in the rectum, for the ridges in the interior of the gut are formed by all the coats. The surface is free from villi; and by this circumstance the mucous membrane of the large can be distinguished from

that of the small intestine. This difference of the surface in the two portions of the tube is well seen in the ileo-cæcal valve; for the upper surface which looks to the small intestine is covered with villi even to the edge of the opening, whilst the lower surface which is covered by the lining membrane of the cæcum is free from those projections.

*Microscopic appearances.*—In a fresh piece of intestine, the mucous membrane will be seen, under the microscope, to possess small tubes or crypts, some larger solitary follicles, and an epithelial covering.

The *tubules* or crypts occupy the whole length of the large gut, and resemble those of the small intestine, but are more numerous and closer together. Their orifices on the surface are circular, and are more uniformly diffused than the apertures of the crypts in the small intestine. A vertical section of the membrane will show the tubes to extend vertically from the surface into the submucous coat, and to be of greater length than the crypts of Lieberkühn in the jejunum and ileum.

The *solitary follicles* are found all through the large intestine, scattered here and there; but they are in greatest number in the cæcum, and in the vermiform appendix. They are whitish rounded bodies from  $\frac{1}{2}$  to 1 line in diameter, and are situate in the submucous cellular layer amongst the tubules. These follicular glands are simple sacs with a dilated cavity and a narrow neck opening into the intestine, being in form something like a small rounded fruit with a stalk.

The *epithelium* is of the columnar kind, as it is in the small intestine, and enters the tubules.

*Vessels.*—The distribution of the vessels in the wall of the large intestine is the same as in that of the smaller bowel. The absorbent vessels, after leaving the intestine, join the lymphatic glands along the side of the colon.

#### THE PANCREAS.

The pancreas is a narrow flattened gland about seven inches in length, which has some resemblance to a dog's tongue. It is larger at the right than at the left end; and is divided into a head, tail, and body.

The *head*, or the right extremity, occupies the concavity



of the duodenum, and projects above and below the body of the gland, like the head of a hammer beyond the handle; and the lower projecting piece is directed to the left along the duodenum as far as the superior mesenteric vessels, beneath which it passes. The left extremity, or the *tail*, is rounded, and touches the spleen. The *body* of the gland is narrowest a little to the right of the vertebral column, and is thickest at the upper border; it measures about one inch and a half in breadth, and from half an inch to an inch in thickness. Its connections with surrounding parts are described at p. 514.

of the head,  
of the tail,  
and of the body.

*Dissection.*—Let the pancreas be placed on the anterior surface, and the excretory duct contained in its substance be traced, posteriorly, from right to left. The duct will be recognised by its white colour.

Trace out the duct.

*STRUCTURE.*—The pancreas is a compound gland, and is provided with a special duct. It is destitute of a distinct capsule, but it is surrounded by cellular tissue, which projects into the interior, and connects together the lobules. The fluid secreted by it assists in the digestion of the aliment.

It is a compound gland, without a distinct capsule.

The glandular structure is soft and loose in texture, and is of a reddish, or greyish white colour. It consists of lobules, which are united into larger masses by cellular tissue, vessels, and ducts. In analysing a lobule it will be found to consist ultimately, as in the parotid, of the branchings of the excretory duct, which end in closed vesicular extremities, and are surrounded by a plexus of vessels.

Texture and colour;  
constitution like the salivary glands.

The *duct* of the pancreas (canal of Wirsung) extends the entire length of the gland, and is somewhat nearer the lower than the upper border. It begins in the tail of the pancreas, where it presents a bifurcated extremity; as it continues onwards to the head of the gland, it receives many branches, and it finally ends by opening into the duodenum, either in union with, or separate from the common bile duct (p. 529.). Of the tributary branches the largest is derived from the head of the pancreas. The duct measures one line or one line and a half in diameter near the duodenum, and is formed of a *fibrous* and a *mucous* coat: the latter is lined by a cylindrical *epithelium*, and is provided with small compound glands in the duct, and its largest branches.

The duct of the gland;  
extent;  
branches;  
termination;  
size and structure;

Occasionally there are two pancreatic ducts: or the branch

peculiarities;

from the head of the pancreas may open separately into the duodenum, one inch or more from the chief duct.

Vessels  
and  
nerves.

*Vessels and nerves.*—The arteries and veins have been described already: and the lymphatics join the lumbar glands. The nerves are furnished by the solar plexus.

#### THE SPLEEN.

Consistence  
and  
colour  
of the  
spleen;

The spleen is a vascular spongy organ of a bluish or purple colour, sometimes approaching to gray: it has but slight consistence, so that the texture is friable, and easily broken under pressure. The use of the spleen is unknown.

use;

form;

position;

surfaces;

The viscus is somewhat elliptical in shape, and is placed vertically against the great end of the stomach, as before described (p. 500.). On the outer aspect the surface is convex towards the ribs. On the inner aspect, the surface is marked by a longitudinal ridge, nearer the posterior than the anterior border, into which the vessels plunge to enter the interior; whilst before and behind the ridge, the surface is flattened or somewhat hollowed. The spot where the vessels enter, is named the hilus of the spleen. The anterior border is thinner than the posterior, and is often notched. Of the two extremities, the lower is more pointed than the upper.

borders;

ends.

Size

The size of the spleen varies much at different times. In the adult it measures commonly about five inches in length, three or four inches in breadth, and one or one inch and a half in thickness. Its weight lies between four and ten ounces, and is rather less in the female than in the male.

and  
weight.

Some-  
times  
access-  
ory  
spleens.

Small masses or *accessory spleens* (splenculi) are often found near the fissure of the spleen, in the gastro-splenic omentum, or in the great omentum. Varying in size from a bean to a moderate sized plum, these bodies are commonly one or two in number; but they may be many more. In one instance they exceeded even a score.

Two  
coats  
and  
special  
material  
in the  
spleen.

**STRUCTURE.**—Enveloping the spleen are two coverings, a serous and a fibro-elastic. The mass of the spleen is formed by a network of fibrous tissue, which contains in its meshes the proper splenic substance, and the Malpighian corpuscles. Throughout the whole mass the blood vessels and the nerves ramify. No duct exists in connection with this organ.

1. The *serous* or *peritoneal coat* incases the spleen, covering the surface, except at the hilus and the upper and posterior border. It is closely connected to the subjacent fibrous coat. Serosus coat nearly complete.

2. The *fibro-elastic coat* (tunica albuginea) gives strength to the viscus, and forms a complete case for it. At the fissure on the inner surface, this investment enters the interior of the spleen with the vessels, to which it furnishes sheaths. If an attempt is made to detach this coat, numerous fibrous processes will be seen to be connected with the inner surface. Its colour is whitish; and its structure is made up of areolar and elastic tissue. In certain animals, some contractile muscular fibre cells are present in it. Fibrous coat sends inwards processes. Fibres that form it.

*Dissection.*—The spongy structure will come into view, by washing and squeezing a piece of fresh (bullock's) spleen under water, so as to remove the grumous looking material. Interior of spleen,

The *trabecular tissue* forms a network through the whole interior of the spleen, similar to that of a sponge, which is joined on the one hand to the external casing and on the other to the sheaths around the vessels. The fibrous processes are white, flattened or cylindrical, and average from  $\frac{1}{10}$  to  $\frac{1}{3}$  of a line: they consist of fibrous and elastic tissue, though Kölliker thinks there may be muscular fibre cells in the smallest microscopic bands. The interstices between the fibres communicate freely together, and contain the proper substance of the spleen, and the vessels. and disposition of fibrous tissue in it. To form an areolar structure.

*Microscopic appearances.*—The characters of the substance of the spleen, and those of the Malpighian bodies must be made out with the aid of the microscope. Parts seen with microscope.

The *splenic pulp* is a soft semi-fluid red-brown mass, which fills the areolæ of the interspersed white trabecular structure. Under the microscope this material is composed of very fine fibres and blood vessels, with special cells, and small masses of blood undergoing transformation into pale nucleated cells (Kölliker). Splenic substance; colour, and cells.

The special cells are united by a reddish-yellow fluid, and form the half of the pulpy substance: they are of different sizes, apparently as if in different stages of growth, the smallest being nucleus-like bodies, and the largest, pale one or two nucleated, and granular cells. Cells of spleen pulp.

The *Malpighian corpuscles* are best seen in the human Malpi-

ghian  
bodies;  
size;  
attach-  
ment;  
consti-  
tuents.

body after sudden death, or in children. They are small vesicular bodies, averaging  $\frac{1}{6}$  of a line in diameter, and are appended, mostly without pedicles, to the sheaths of the smallest branches of the arteries; they project into the pulp of the spleen, and are surrounded by it except at the attached side. Each is a closed sac, having a membranous case, with contents.

The coat of the corpuscle is transparent, and consists of the same tissue as the sheaths of the small arteries with which it is continuous. In the interior is a tenacious whitish mass, with different sized cells of the same nature as those in the spleen pulp.

Splenic  
artery  
supplies  
corpus-  
cles of  
spleen.

*Blood-vessels.*—The branches of the *splenic artery* enter the spleen, and their ramifications are surrounded by the sheaths of tissue, even to the terminal twigs. In this viscus the chief branches are said not to join together; and they accompany the veins till they have a size from  $\frac{1}{2}$  to  $\frac{1}{10}$  of a line. Then they leave the veins, and, still surrounded by sheaths, end in the smallest branches; these pass by the Malpighian bodies, to which they are said to give fine twigs, and end by means of tufts of offsets in the splenic pulp. The *splenic vein* begins in the capillaries occupying the splenic pulp in the intertrabecular spaces, as in other parts of the body, and without dilatations (Kölliker). The branches of veins are much larger than the arteries which they accompany to the fissure of the spleen; and in their course they receive accessory branches, some joining at a right angle.

Vein  
begins  
by ca-  
pillaries.

Lymph-  
atics.

Nerves.

*Nerves and lymphatics.*—The *lymphatics* are superficial and deep, and enter the glands in the gastro-splenic omentum; their arrangement in the spleen is unknown. The *nerves* come from the solar plexus, and surround the artery and its branches; according to Ecker they end in free points by the sides of the arterial tufts.

#### THE LIVER.

Office of  
the liver.

The liver secretes the bile, and is the largest gland in the body. Its duct opens into the duodenum with that of the pancreas.

Clean  
the ves-  
els on

*Dissection.*—Preparatory to examining the liver, the vessels at the under surface should be dissected out. This



proceeding will be facilitated by distending the vena portæ with cotton wool, and the gall bladder with air through its duct. The several vessels and ducts are then to be defined, and the gall bladder to be cleaned. On following outwards the left branch of the vena portæ to the longitudinal or antero-posterior fissure, it will be found connected anteriorly with the remains of the umbilical vein, and posteriorly with the remains of the ductus venosus.

The *liver* is of a red-brown colour and firm consistence; and weighs commonly in the adult from three to four pounds (fifty to sixty ounces). Transversely the gland measures from ten to twelve inches; from front to back between six and seven inches; and in thickness, at the right end, about three inches, but this last measurement must change with the spot examined.

In its shape the liver is somewhat square; and in form it differs at the surfaces, borders, and extremities; it is also marked by several lobes and fossæ, and by fissures, which contain vessels. The ligaments and the connections of the liver are described at pp. 499. 505.

*Surfaces.*—On the upper aspect the liver is convex: extending from front to back is the suspensory ligament, which divides the upper surface into two unequal parts, of which the right is the larger. The under surface is irregular, and presents lobes, fissures, and fossæ: in contact with this surface is the gall-bladder; and a longitudinal fissure divides it into a right and a left lobe.

*Borders.*—The anterior border is thin, and is marked by two notches: one is opposite the fissure on the under surface before alluded to, and the other corresponds to the edge of the gall-bladder. The posterior border is much thicker at the right end than at the left, and in that part it is connected by cellular tissue to the kidney and the diaphragm. Opposite the vertebral column is a hollow in this border; and the vena cava is partly imbedded in the substance of the liver on the right of that spot.

*Extremities.*—The right part of the liver is thick and rounded, but the left is thin and flattened.

*Lobes.*—On the under surface, the liver is divided primarily into two lobes, a right and a left, by the longitudinal fissure that passes from before backwards; and the right

the  
under  
surface.

colour,  
and con-  
sistence;  
Weight,  
measure-  
ments.

Form  
and divi-  
sions.

Upper  
surface  
smooth;  
under  
surface  
irregu-  
lar.

Anterior  
border is  
thin and  
notched,

posterior  
is thick-  
er,

and also  
notched.

Extre-  
mities.

Lobes  
are on  
under  
surface,  
and are  
five, viz.

lobe is further subdivided into three others, viz. the square lobe, the Spigelian lobe, and the caudate lobe.

left, The left lobe is smaller and thinner than the right, and has a slight depression inferiorly where it touches the stomach.

right ; The right lobe forms the greater part of the liver, and is separated from the left by the longitudinal fissure on the one aspect, and by the suspensory ligament on the other. To it the gall-bladder is attached ; and the following lobes are projections on its under surface.

last sub-  
divided  
into

square, The square lobe (*lobulus quadratus*) is situate between the gall-bladder and the longitudinal fissure. It reaches anteriorly to the margin of the liver, and posteriorly to the fissure (transverse) by which the vessels enter the interior of the viscus.

Spige-  
lian,

The Spigelian lobe lies behind the transverse fissure, and forms a roundish projection on the surface. On its left side is the longitudinal fissure, and on its right, the vena cava inferior.

and cau-  
date  
lobe.

The caudate lobe is a slight elongated eminence, that is directed from the Spigelian lobe behind the transverse fissure, so as to form the posterior boundary of that sulcus. Where the fissure terminates, this projection subsides in the right lobe.

Three  
fissures,  
viz.

*Fissures.*—Extending horizontally half across the right part of the liver, between the Spigelian and caudate lobes on the one hand, and the square lobe on the other, is the transverse or portal fissure. This fissure or *hilus* is nearer the posterior than the anterior border of the liver, and contains the vessels, nerves, ducts, and lymphatics of the viscus. At its left end, it is united at a right angle with the longitudinal fissure.

portal,  
or trans-  
verse,

longitu-  
dinal ;

The longitudinal fissure extends from the front to the back of the liver between the right and left lobes. In the part anterior to the transverse fissure (fissure for the umbilical vein) is the remnant of the umbilical vein, which is called round ligament, and is oftentimes arched over by a piece of the hepatic substance (*pons hepatis*). In the part behind the transverse fissure (fissure for the ductus venosus) is a small obliterated cord that remains from the ductus venosus of the foetus.

The fissure or groove for the vena cava is placed on the right side of the Spigelian lobe, and is frequently bridged over by the liver. If the cava be opened, the large hepatic veins will be seen entering it.

one for the vena cava.

*Fossæ.*—On the under surface of the right lobe are these depressions: one for the gall-bladder, to the right of the square lobe; another for the colon, near the anterior part; and a third for the kidney, near the posterior part.

Fossæ beneath.

*Vessels of the transverse fissure.*—The vessels lying in the transverse fissure, viz. vena portæ, hepatic artery and duct, have the following disposition:—the duct is anterior, the portal vein posterior, and the artery between the other two.

Vessels in the transverse fissure;

*Hepatic duct.*—The duct that conveys away the bile, is formed by two branches; these issue from the liver, one from each lobe, and are soon blended in a common tube or hepatic duct. After a distance of two inches, the hepatic duct is joined by the duct of the gall-bladder; and the union of the two gives rise to the common bile-duct. The *hepatic artery* is divided into two, one for each lobe, and its branches are surrounded by nerves and lymphatics. The *vena portæ* branches, like the artery, into two trunks, for the same lobes, and gives an offset to the Spigelian lobe: its left branch is the longest.

situation and branching.

*Fœtal condition of the umbilical vein.*—In the longitudinal fissure are the remains of a vessel which has the undermentioned arrangement in the fœtus. Before birth the large *umbilical vein* occupies the longitudinal fissure, and opens posteriorly into the vena cava; but the part of the vessel beyond the transverse fissure receives the name *ductus venosus*. Branches are supplied from the vein at that period to both lobes of the liver, and a large one, that is directed to the right lobe, is continuous with the left division of the vena portæ. After birth the anterior part of the umbilical vein is closed, and becomes eventually the round ligament: and the posterior part, or the ductus venosus, is also obliterated, only a thin cord remaining in its place; whilst the lateral branches, which are in a line with those of the vena portæ, remain open, and subsequently form part of the portal system of vessels. Occasionally the ductus venosus is found more or less pervious.

In the longitudinal fissure in the fœtus,

condition after birth.

Glandular structure is incased by two coats.

**STRUCTURE OF THE LIVER.**—The substance of the liver consists of a collection of small secreting bodies, called lobules or acini; together with a large proportion of vessels, which are concerned both in the production of the secretion and in the nutrition of the organ. The whole is surrounded by a fibrous and a serous coat.

Serous coat,

1. *Serous coat.*—The peritoneum invests the liver almost completely, and adheres closely to the subjacent coat. At certain spots, intervals exist between the two, viz. in the fissures occupied by vessels, at the lines of attachment of the ligaments, and at the surface covered by the gall-bladder. Where the right lateral ligament is inserted the space is the largest.

Fibrous covering is

2. The *fibrous covering* is very thin, but it is rather stronger where the peritoneum is not in contact with it. It invests the liver, and is continuous, at the transverse fissure, with the fibrous sheath (capsule of Glisson) that surrounds the vessels in the interior of the hepatic mass. When the membrane is torn from the surface, it is found to be connected with fine shreds, that dip between the lobules or the glandular structure of the liver.

prolonged to the interior.

Lobules of the liver;

*Size and form of the lobules.*—The lobules constitute the proper hepatic substance, and can be seen on the exterior of the liver, on a cut surface of it, or by means of a rent of the mass. As thus observed, these bodies are about the size of a pin's head, and measure from half a line to a line in diameter. Closely massed together, each presents a dark central point, and is isolated from the surrounding ones by a cellular stratum. By means of transverse and vertical sections of the lobules, their form will appear triangular on the exterior, but five or many sided in the interior of the liver. They are clustered around the smallest divisions (sublobular) of the hepatic vein, to which each is connected by a small twig issuing from the centre (intra-lobular vein), something like the attachment of the lamina to the stalk or petiole of a leaf. The part of each lobule in contact with the small sublobular vein, wants the cellular covering that invests the other sides.

size and appearance;

form and cellular investment.

Difficult to study lobules.

To study the minute structure of these secretory elements of the hepatic substance, the student should have the differ-



ent vessels of the liver minutely injected, and should be provided with a microscope.

*Constituents of the lobules.*—Each lobule or elementary piece of the liver is composed of hepatic secretory cells, that are arranged in lines so as to leave intervals between them; and is provided with a capillary network of vessels, and with radicles of an excretory duct. A lobule is a distinct gland.

*Cells of the lobules.*—The hepatic or *biliary* cells, under the microscope, are seen to be of an irregular form, being rounded or flattened, elongated, or many sided; and to possess a bright nucleated nucleus, or even more than one. Biliary cells of the lobule. In size they vary from  $\frac{1}{1080}$  to  $\frac{1}{840}$ th of an inch; they are of a yellowish colour, and enclose a half fluid substance, probably the elements of the bile, together with fatty and yellow colouring particles. These nucleated cells adhere together by their surfaces so as to form rows, with spaces between them, which radiate from the centre to the circumference: and this linear arrangement is oftentimes less regular at the outer third of the lobule. The cells are connected with the origin of the ducts, and are concerned in the secretion of the bile. Situation and form; size and contents; connection with ducts.

*Arrangement of the vessels.*—The disposition of the several vessels is the following: The smallest branches of the *vena portæ*, after uniting in a circle around the lobule, where they are named interlobular, enter its substance, and form therein a network of capillaries near the circumference. Arrangement of its vessels, viz. vena portæ, The *hepatic vein* occupies the centre of the lobule, and its radicles communicate with the portal plexus; it issues from the base of the lobule as the intralobular vein. hepatic vein, The *radicles* of the *bile duct* are supposed to form a plexus in the lobule; and bile duct, connected with these are the secretory hepatic or biliary cells that produce the bile. The roots of the bile duct leave the lobule at its circumference, and are joined in an interlobular plexus outside it, like the portal vessels.

From the facts above stated respecting the arrangement of the vessels, it appears that the portal capillaries conduct the blood from which bile is secreted; that the hepatic vein carries back the superfluous blood; and that the secreted bile is conveyed away by the branches of the biliary duct. Use of the vessels,

**VESSELS OF THE LIVER.**—Two sets of vessels ramify in the liver:—One set, concerned in the secretion and the Arrangement of vessels

in the liver.

nutrition of the organ, enters the transverse fissure, and is directed transversely in spaces named portal canals, where it is enveloped by fibrous tissue, the capsule of Glisson. The other set, or the hepatic veins, is without a sheath, and runs from the anterior to the posterior border of the liver; it conveys to the vena cava the blood that has been circulated through the organ. The ramifications of these different vessels are to be traced in the liver.

Capsule of Glisson, with vessels in transverse fissure

a cellular sheath extends to the lobules.

The *capsule of Glisson* is a layer of fibro-cellular structure, that envelops the vessels entering the liver through the transverse fissure. In this sheath the vessels ramify, and in it they are minutely divided before their termination in the lobules. Processes of the sheath accompany the small interlobular vessels, and join the cellular covering of the lobules. If a transverse section is made of a portal canal, the vessels will retract somewhat into the loose surrounding tissue.

Vena portæ

occupies portal canals,

and supplies vaginal

and interlobular branches.

Bile duct.

The *vena portæ* ramifies in the liver like an artery, and the blood is circulated through it in the same manner, viz. from trunk to branches. After entering the transverse fissure the vein divides into primary branches; these lie in the portal canals or spaces with offsets of the hepatic artery, the hepatic duct, and the nerves and lymphatics. The same division is repeated again and again; and the resulting vessels give off minute lateral branches, some of which, *vaginal*, ramify in the cellular sheath before their final distribution to the hepatic substance, whilst others pass to the lobules without previous anastomosis. Finally, the last branches of the vein penetrate between the lobules, around which they form a circle, and then end in the interior as before explained: where these twigs lie between the lobules they are named *interlobular*.

*Hepatic duct*.—The commencement of the duct within the lobules is uncertain; but probably the duct has a reticular arrangement amongst the portal vessels, its radicles corresponding to the spaces between the rows of cells, and being lined by a thin membrane. On leaving the lobules the branches form a plexus, *interlobular*, between them; and the small ducts soon unite into larger *vaginal* branches, that lie in the portal canals with the other vessels. Lastly, the ducts are collected into a right and a left trunk, which leave the liver at the transverse fissure as before described.

Some ducts in the lateral ligament.

Ducts have been found in the left lateral ligament of the liver, between the layers of the peritoneum; they anastomose together and are accompanied by branches of the vessels of the liver, viz. vena portæ, hepatic artery, and hepatic vein.

The *hepatic artery* is consumed in the nutrition of the structure of the liver. Whilst surrounded by the capsule of Glisson it furnishes *vaginal* branches to that sheath, which ramify in it and give it a red appearance in a well injected liver; it supplies other twigs to the coats of the *vena portæ* and the biliary duct. From the vaginal branches some few offsets are sent to the lobules to supply their structure. This artery is supposed by Mr. Kiernan to terminate in venous capillaries that communicate with the branches of the *vena portæ*.

Hepatic artery nourishes the liver, and joins *vena portæ*.

The *hepatic veins* (*venæ cavæ hepaticæ*) begin by a plexus in the interior of each lobule, and from it an *intralobular* vein issues at the base; these join together and form still larger or *sublobular* branches. The next sized branches cease to receive any intralobular twigs, and merely unite with neighbouring branches to produce larger veins. Finally, the hepatic veins are collected into large trunks, that are directed from before backwards to the *vena cava inferior*, into which they open by large orifices. The *venæ cavæ hepaticæ* may be said to be without a cellular sheath, for it is very slight only in the larger trunks; so that when they are cut across the ends remain patent in consequence of their close connection with the hepatic structure.

Hepatic veins without a sheath

begin in the lobules, and end in the *vena cava*.

#### THE GALL BLADDER.

The gall-bladder is the receptacle of the bile, and is situated in a depression on the under surface of the right lobe of the liver, to the right of the square lobe. Conical in form, or pear-shaped, its larger end (*fundus*) is directed forwards beyond the margin of the liver; whilst the smaller end, or the neck, is turned in the opposite direction, and bends downwards to end in the cystic duct by a zigzag part. In length the gall-bladder measures three or four inches, and in breadth rather more than an inch at the fundus, or the widest part. It holds rather more than an ounce. By one surface the sac is in contact with the liver, and on the opposite it is covered by peritoneum. The larger end touches the abdominal wall opposite the tip of the cartilage of the tenth rib, and is contiguous to the transverse colon; and the small end touches the duodenum.

Use and situation;

form;

size;

connections;

*Structure*.—The wall of the gall-bladder has a peritoneal, a fibrous and muscular, and a mucous coat, with thin intervening cellular layers.

Structure of wall.

The *serous coat* is stretched over the under or free aspect

Serous coat.

of the gall-bladder, and surrounds the large end when the viscus is distended.

Fibrous  
and  
muscu-  
lar  
stratum.

The *muscular coat* which has not great strength, gives a complete covering to the sac, and has much fibrous tissue intermixed with it.

Mucous  
layer  
is areo-  
lar on  
surface,

The *mucous coat* is marked internally by numerous ridges and intervening depressions, which give an areolar or honey-comb appearance to the surface. On laying open the gall-bladder, this condition will be seen, with the aid of a lens, to be most developed about the centre of the sac, and to diminish towards each extremity. In the larger hollows, there

are other smaller depressions which lead to mucous follicles. The surface of the mucous membrane is covered by a columnar epithelium.

Projec-  
tions of  
the wall.

Where the gall-bladder is bent, at its junction with the cystic duct, its coats project into the interior, and give rise to ridges that resemble the parietal septa in the sacculated large intestine.

Duct of  
gall-  
bladder.

The *cystic duct* joins the hepatic duct at an acute angle, to form the ductus communis choledochus. It is about an inch and a half long, and is distended and somewhat sacculated near the gall-bladder.

Struc-  
ture  
same as  
sac,  
and is  
provided  
with  
glands,

*Structure.*—The coats of the duct are the same as those of the sac from which it leads, but the muscular fibre cells are very few. The mucous lining is provided with branched glands, as in the hepatic and common bile ducts (p. 532.). But in the hepatic ducts the glands are arranged in a row on each side.

Mucous  
coat like  
a screw,

*Valve of the gall-bladder.*—On slitting open the duct the mucous membrane is seen to form a series of semilunar projections (from nine to twenty), which are arranged obliquely around the tube, like the thread of a screw, and increase in size towards the gall-bladder. This structure is best seen on a gall-bladder that has been inflated and dried; as in this state the parts of the bladder between the folds are most distended, giving rise to the sacculated appearance.

Artery,  
and  
vein,  
  
nerves,  
and  
lymph-  
atics.

*Blood-vessels and nerves.*—The vessels of the gall-bladder are named cystic; the *artery* is a branch of the hepatic, and the vein opens into the vena portæ near the liver. The *nerves* are derived from the hepatic plexus, and entwine around the vessels. The *lymphatics* follow the cystic duct, and join the deep lymphatics on the spinal column.



## THE KIDNEY AND THE URETER.

The organ for the secretion of urine has a characteristic form: flattened on the sides, it is larger at the upper than at the lower extremity, and is hollowed out at the inner part of its circumference. For the purpose of distinguishing between the right and left kidneys, let the excavated margin be supposed to be turned to the spinal column, whilst the ureter, or the excretory tube, is kept more posterior than the other vessels; and let that end be directed downwards, towards which the ureter is naturally inclined.

With the special form above mentioned, the kidney is of a deep red colour, and presents an even surface. Its length is about four inches, its breadth two, and its thickness about one inch; but the left is commonly longer and more slender than the right kidney. The usual weight of this body is about five ounces and a half in the male, and rather less in the female.

The upper extremity of the kidney is rounded, is thicker than the lower, and is surmounted by the supra-renal body; the lower end is flat, and more pointed. The relative position with respect to the spinal column has been before detailed (p. 500.). On its anterior aspect the kidney is convex, but on the opposite surface it is flattened. The outer border is convex; but the inner is excavated, and is marked by a longitudinal fissure, *hilum*. In the interior of the kidney is a hollow, named *sinus*, into which the hilum leads, and in which the vessels and the duct are contained, before they pierce the renal substance.

In the fissure of the kidney the several vessels are thus placed with respect to one another:—The divisions of the renal vein are in front, the ureter is behind, and the branches of the artery lie between the other two. On the vessels the nerves and lymphatics ramify, and cellular structure surrounds the whole.

*Dissection.*—To examine the interior of the kidney it will be necessary to cut through it from the inner to the outer border, and to remove the loose cellular membrane from the vessels, and the divisions of the excretory duct that enter the hilum. The hollow or sinus, that contains the blood-vessels, now comes into view.

Renal substance divided into cortical and pyramidal.

The *interior of the kidney* appears on a section to consist of two different materials, viz. of an external granular or cortical part: and of internal, darker coloured, pyramidal masses, that converge towards the centre, and are connected with the divisions of the excretory duct. But it will subsequently appear that each of these parts is constructed of the same elements, though somewhat differently arranged.

Extent of cortical substance;

colour;

consistence;

composition.

The *cortical substance*, or the external part, forms about three-fourths of the kidney; it covers the pyramidal masses with a layer about two lines in thickness, and sends prolongations between the same nearly to their extremities. Its colour is of a light red, unless the kidney is blanched; and its consistence is so slight that the mass gives way beneath the finger. This layer is formed of a congeries of convoluted uriniferous tubes, surrounded by vascular plexuses; and, in a well-injected specimen, red points (Malpighian bodies) are seen scattered here and there through its texture.

Pyramids; number, form, and direction;

end in papillæ.

Physical characters;

composition.

The *pyramidal masses* (pyramids of Malpighi, medullary substance,) are twelve or eighteen in number, and converge to the sinus of the kidney. Each mass is conical in form: it has the base turned towards the circumference of the organ, where it is surrounded by the cortical substance; and the apex, which is free from cortical covering, directed to the hollow at the inner part of the kidney. At this last spot it ends in a smooth, rounded part, named *mamilla* or *papilla*, and is surrounded by one of the divisions (calyx) of the excretory tube. Occasionally two of the masses are united in one papillary termination. This portion of the kidney is denser than the cortex, its colour is darker, and its cut surface has a grooved appearance. The conically shaped mass is constructed of uriniferous tubes, like the cortical covering; but in it the tubes have become straight, and are converging to their termination on the papilla. If the mass is compressed, urine will exude from the tubes, through apertures in the apex.

Rudimentary condition of the kidney.

In the human fœtus, and in some animals, the kidney is divided into separate lobes; and each lobe consists of a pyramidal mass, with a cortical envelope. With the growth of the human kidney the original divisions disappear, and the cortical covering of contiguous lobes is blended to produce the interlobular cortical part. But in the adult the uriniferous tubes and the vessels of each pyra-

mid and its envelope, which correspond to one of the primary lobes, are distinct as in the organ in its lobular condition.

**STRUCTURE OF THE KIDNEY.** — The substance of the kidney consists of a mass of minute secretory tubes, intermixed with blood-vessels, lymphatics, nerves, and fine cellular tissue. The whole is incased by a fibrous coat.

Secretory tubes are incased by a fibrous coat.

The *fibrous coat* is a white firm case, which is connected with the renal tissue by fine processes and vessels, but is readily detached from it by slight force. At the inner margin of the kidney, it sinks into the hollow or sinus, and sends processes on the entering vessels: at the same spot it is continuous with the fibrous coat of the excretory duct.

Fibrous coat

sends in offsets.

To obtain a knowledge of the anatomy of the secreting tubes, and to make out the disposition of the blood-vessels, the dissector will require a microscope and good fine injections of the part.

How the kidney is to be studied.

**Arrangement.** — The *uriniferous tubes* (tubuli uriniferi) are the ramified terminations of the excretory duct, which pour out the urine. In the cortex of the kidney, where the tubes present closed extremities (tubes of Ferrein), they are innumerable, are very convoluted, and of different sizes, though they average about  $\frac{1}{600}$ th of an inch. In this part they are closely surrounded by a plexus of blood-vessels, and are usually distinct one from another. A certain number of the tubes converge towards each pyramid, and having become straight, are directed downwards, as a conical bundle, to the apex of that body, where they open by somewhat dilated orifices. In the pyramid the tubes lie close together, and have but few vessels between them; they further diminish in number, from base to apex, by repeated unions, and are enveloped by a uniting or parenchymatous structure. On a section of one of the pyramids, near the lower end, the number of tubes was estimated by Krause at a hundred in a square line.

Uriniferous tubes;

Character in cortex of kidney; convoluted, surrounded by vessels;

in pyramid straight,

fewer in number and vessels;

have open mouths inferiorly.

**Structure and ending of the tubes.** — The tubes consist of a thin basement membrane; and they are lined by an epithelium of the spheroidal kind, which forms three-fourths of the thickness of the wall, except in the pyramid, where it is thinner, and the cells smaller and flatter. The tubes terminate in free extremities; and each tube presents a dilated or saccular part, which contains a small vascular Malpighian

Structure of the wall of a tube;

basement membrane and epithelium.

body, and is perforated by the two vessels connected with that body.\* Into this little sac the epithelial lining does not extend, for it ceases at the neck, becoming very delicate and translucent. Dilatations for the lodgment of the Malpighian body are said to be connected with the side, as well as the end of the tubes.

Corpuscles in the tabules.

Size;

composed of two vessels.

The *Malpighian corpuscles* (glomeruli of Ruysch) are small, rounded or oblong, vascular bodies, that are contained in the dilated sacs of the uriniferal tubes. Each little vascular tuft has commonly a diameter of  $\frac{1}{120}$ th of an inch, and is formed by the capillary ramifications of two small vessels that perforate the end of the containing tube. One vessel (afferent) is a small twig of the renal artery, which forms the exterior of the tuft by its branchings; the other (efferent) occupies the centre of the tuft, and issuing from the tube ends in the plexus on a neighbouring uriniferal tube. This capillary body is free in the cavity of the tube that secretes the urine, but it is covered by some nucleated scales.

Blood-vessels are large, and arteries are peculiar.

**BLOOD-VESSELS.**—The artery and vein that are distributed to the kidney are very large in proportion to the size of the organ they nourish; and some small arterial branches have a peculiar disposition in the Malpighian bodies before they become capillary, and end in the veins.

Branches of the artery

reach exterior,

supply tubules, and form glomeruli.

Veins begin around tubules,

and end in vena cava.

*Renal artery.*—As the artery enters the kidney it divides into four or five branches, which are invested by sheaths of the fibrous capsule, and are transmitted to the cortical substance between the pyramidal masses. Some of the offsets of a chief branch enter the pyramidal mass, and ramify on the tubes, forming anastomotic loops parallel with those tubes, whilst the continuation of the trunk is distributed in the cortex around the pyramid. The terminal twigs of the artery end either in the Malpighian bodies or in a vascular plexus around the uriniferal tubes.

*Renal vein.*—This vein begins in the capillary plexuses on the convoluted urine tubes, and its larger branches are directed to the centre of the kidney, where they communicate around the pyramidal masses. From this spot the divisions of the vein accompany those of the artery, and are united finally into one trunk that opens into the vena cava. Some of the small roots of the vein

\* See a Paper in the *Philosophical Transactions* for 1842, Part I., On the Structure and Use of the Malpighian Bodies of the Kidney, by W. Bowman, F.R.S.



may be seen to form an arborescent appearance on the surface of the kidney.

The URETER is the tube by which the fluid secreted in the kidney is conveyed to the bladder. Its anatomy must be studied afterwards, when the body is in a suitable position. Between its origin and termination the duct measures from sixteen to eighteen inches in length. Its size corresponds commonly to that of a large quill; but near the kidney it is dilated into a funnel-shaped part, named *pelvis*, and near the bladder it is again somewhat dilated, though the lower aperture, by which it terminates, is the narrowest part of the tube.

Ureter;  
office;

length.

Size  
varies.

In its course from one viscus to another, the ureter is close beneath the peritoneum, and is directed obliquely downwards and inwards along the posterior wall of the abdomen as far as the pelvis, where it becomes almost horizontal in direction in the posterior false ligament of the bladder. At first the ureter is placed over the psoas muscle, inclining on the right side towards the inferior vena cava; and then it lies over the common or the external iliac artery\*, being situate between the vessel and the sigmoid flexure on the left side, and between it and the end of the ileum on the right side. Lastly, it will be subsequently seen to lie below the level of the obliterated hypogastric artery, in the posterior ligament of the bladder. About the middle of the psoas this excretory tube is crossed by the spermatic vessels. Sometimes the ureter is found divided into two for a certain distance.

Course

and con-  
nections.

Some-  
times  
double.

*Part in the kidney.*—Near the kidney the ureter is dilated into a pouch, named *pelvis*, in the hilum; and when traced upwards into the viscus, it is found to begin by a set of cup-shaped tubes, named *calices*, or infundibula, which vary in number from seven to thirteen. Each cup-shaped part embraces the rounded end of a pyramidal mass, and receives the urine that flows through the apertures in that projection; and sometimes a calix surrounds two or more papillæ. The several calices are united together to form two or three

Ureter  
has  
calices,

dilated  
near the  
kidney,

which  
embrace  
pyra-  
mids,

\* In a dozen uninjected bodies that were examined for me by Mr. S. F. Statham, the ureter was found as frequently over the one as the other of the two vessels mentioned.

larger tubes ; and these are finally blended in the excretory duct or the ureter.

Two coats in ureter, muscular and mucous.

*Structure.*— The *ureter* consists of an external or muscular, and an internal or mucous coat. The muscular covering forms a dense bluish-white layer, which is composed of an external or longitudinal, and an internal or circular stratum. The *mucous* coat is thrown into longitudinal folds during the contracted state of the ureter, and is lined by an epithelium of the spheroidal form.

The calices also two coats.

The *calices* resemble the rest of the duct in having a muscular and a mucous coat. Around the pyramid the enveloping tunic of the kidney is continuous with the calyx ; and at the apex of that body, the mucous lining is prolonged into the uriniferous tubes through the small openings of the papilla.

#### THE SUPRA-RENAL CAPSULE.

Use unknown.

This small body, whose use is unknown, has received its name from its position in the abdomen. Its vessels and nerves are numerous, but it is not provided with any excretory duct.

No duct.

Situation,

It is situated, one on each side, on the front of the upper extremity of the kidney ; and without care it may be removed with the surrounding fat, which it resembles. Its

form and colour,

colour is yellowish ; and its form resembles that of a cocked hat. The upper part is convex, but the base or lower part

size and weight.

is hollowed, where it touches the kidney. Its size in the adult is about one inch and a half in depth, and rather less in width ; and its weight is between one and two drachms, but the left is commonly larger than the right capsule.

Connections.

Some cellular tissue attaches the supra-renal body to the kidney, and large vessels and nerves retain it in situation. The connections with the surrounding parts are the same as those of the upper end of the kidney. Thus this body rests on the diaphragm on both sides ; whilst above the right one is the liver, and above the left the pancreas and the spleen. On the inner side of the right capsule is the vena cava, with part of the solar plexus ; and internal to the left is the aorta, with the same plexus of nerves.

A cap-

*Structure.*— By means of a perpendicular section, the

supra-renal body will be seen to be formed of a firm external or cortical part, and of an internal soft and dark material. sule surrounds it. The whole is surrounded by a thin fibrous capsule, that sends processes into the interior and along the blood-vessels. Two different structures, viz.— With the aid of a microscope, the nature of the two materials above noticed will be found to be as below stated :—

The *cortical* part is yellowish in colour and striated. Its ultimate structure consists, according to Mr. Simon, of very small closed tubes, about  $\frac{1}{700}$ th of an inch in diameter, which are arranged vertically around the central part, and surrounded by blood-vessels. In these fine microscopic tubes there are contained bodies like nuclei, together with nucleated granular cells, granules, and particles of oil. a cortical, which consists of tubules,

The *central* soft part is of a black or dark brown hue ; it is formed chiefly of a plexus of minute veins with some elements similar to those in the cortical part. In the interior of the mass there is a space (? venous). and a central vascular part.

*Blood-vessels.*—Numerous branches of *arteries* are furnished to the supra-renal body from the diaphragmatic and renal arteries, and from the aorta. In the interior of this body the arteries end in capillary plexuses that surround the small tubes above described. Arteries. The *veins* originate in the plexuses on the tubes, and the several branches are collected into a trunk that opens on the right side into the vena cava, and on the left, into the renal vein. Veins.

## THE TESTES.

The testes are two glandular organs for the secretion of the semen, and are lodged in the scrotum. Each is suspended by the spermatic cord, and its coverings (p. 477.), but the left is usually lower than the right ; and each is provided with an excretory duct named vas deferens. A serous sac Situation in the scrotum and enveloped by a serous sac. partly surrounds each organ.

*Dissection.*—For the purpose of examining the serous covering of the testicle (tunica vaginalis), make an aperture into it and inflate it. The surface both of the sac and the spermatic cord are then to be cleaned, and the vessels of the latter are to be followed to their entrance into the testicle. To see the serous sac.

The *tunica vaginalis* is a serous bag, which is continuous with the peritoneal lining of the abdomen in the fœtus, but becomes subsequently a distinct sac, in consequence of the obliteration of the tube that connected the two. It invests Serous bag partly

covers the testicle. the testicle after the manner of other serous membranes; for the testicle is placed behind it, so as to be partly enveloped by it, and yet not in the enclosed cavity. The sac, however, is larger than is necessary for covering the testicle, and projects some distance above it. Like other serous membranes, it has an external rough, and an internal secerning smooth surface; and like them it has a visceral and a parietal part. To examine its disposition the sac should be opened.

its visceral part The visceral layer (tunica vagin. testis) covers the testicle, except posteriorly, where the vessels enter or leave it, and is inseparably united with the special fibrous coat of the viscus. On the outer side it extends farther back than on the inner, and it passes between the testis and the arched body (epididymis) that lies on this aspect of the organ.

and parietal. The parietal part of the sac (tunic. vagin. scroti) is more extensive than the piece covering the testicle, and lines the immediately contiguous layer of the scrotum.

Testicle oval. *Form and position of the testis.* — The testicle is oval in shape, with a smooth surface, and is flattened on the sides.

Margins. The anterior margin is convex, and the posterior, which is flatter, is pierced by the spermatic vessels and nerves.

Bodies on the testicle. Stretching like an arch along the outer part of the testis is the epididymis, or the convoluted part of the excretory duct of the organ; and attached to the upper part of the testis, or that of the epididymis, is a very small body, two or three lines in length, whose use is unknown.

Suspended obliquely. It is suspended obliquely, so that the upper part is directed forwards and somewhat outwards, and the lower end backwards and rather inwards.

Dimensions and weight. *Size and weight.* — In length the testis is an inch and a half or two inches; from before backwards it measures rather more than an inch, and from side to side rather less than in inch. Its weight is nearly an ounce, and the left is frequently larger than the other.

A dense tunic contains small secreting tubes. *STRUCTURE.* — The substance of the testicle is composed of a mass of minute secerning tubes, around which the blood-vessels are disposed in plexuses. Surrounding and supporting the delicate seminiferous tubes is a dense covering of the tunica albuginea. Its excretory or efferent duct is named vas deferens.

How to *Dissection.* — With the view of examining the investing



fibrous coat, let the testis be placed on its outer side, viz. see the structure of the testis. that on which the epididymis lies, and be fixed in that position with pins. The fibrous coat may then be cut through along the anterior part, and raised as far backwards as to the entrance of the blood-vessels: in this proceeding a number of fine bands will be seen traversing the substance of the testicle, and a short septal piece (mediastinum) will be observed at the back of the viscus, where the vessels enter. It will be necessary to remove part of the testicular mass of tubes, to bring into view the mediastinum, and to trace back some of the finer septa to it.

The *tunica albuginea*, or the fibrous coat of the testicle, Fibrous coat ; characters ; use. is of a bluish-white colour, and resembles in appearance and structure the sclerotic coat of the eye-ball. This membrane supports the soft glandular part of the testicle, and maintains the shape of the organ by reason of its dense and unyielding nature. Besides determining the general form, it sends inwards processes to support and separate the seminal Sends inwards processes, tubes. These several offsets of the membrane are seen in the dissection that has been made ; and one of them, which is larger than the rest, is placed at the back of the testicle, and is named mediastinum.

The *mediastinum testis* (corpus Highmorianum) projects which are mediastinum and into the gland for the distance of a few lines with the blood-vessels. It is situate at the back of the testis, extending from the upper nearly to the lower part, and is larger and deeper above than below. When it is cut across it is seen to be formed of two lateral pieces, which are united anteriorly at an acute angle : to its front and sides the finer septal processes are connected : and in its interior are contained the blood-vessels, and a network of seminal ducts forming the rete testis.

Of the *finer processes* of the tunica albuginea, which enter finer septa. the testis, there are two kinds : those of one set are round, cord-like, but of different lengths, are fixed posteriorly to the mediastinum, and serve to maintain the shape of the testis ; those of the other, form delicate membranous septa, which divide the seminal tubes into masses named lobes, and are continued, like the rest, to join the mediastinum.

*Tunica vasculosa*.—Within the tunica albuginea is a thin A vascular layer vascular layer, which has been named as above by Sir A.

lines it  
(tunica  
vascu-  
losa).

Cooper. It lines the fibrous coat, covering the different septa in the interior of the gland; and is formed of the ramifications of the blood-vessels united by areolar tissue, like the pia mater of the brain. In it the arteries are subdivided before they are distributed on the secerning tubes, and the veins in the interior are supported.

Seminal  
tubes;

*Form and size of the seminal tubes* (tubuli seminiferi).—

appear-  
ance and

These secerning tubes are the minute branched extremities of the duct or vas deferens. They are very wavy, and are but slightly held together by fine cellular tissue and surrounding blood-vessels, so that they may be readily drawn out of the testis for some distance. Their length is said by Monro to be sixteen feet, but by Lauth to be only two feet and a quarter. The size and the characters of the minute tubules can be learned only with the aid of the microscope.

length;

commu-  
nica-  
tions;

size;

struc-  
ture.

*Ending and structure.*—Towards the circumference of the testis, the tubes have for the most part distinct closed extremities; but some communicate, forming loops or arches, and others are united deeper in the gland. The diameter of the tubules varies from  $\frac{1}{200}$ th to  $\frac{1}{150}$ th of an inch. The wall of the tubuli is thin, but it has considerable strength: lining the interior is a nucleated granular epithelium, and on the exterior is a plexus of blood-vessels.

Tubes  
change  
their  
name.

*Names from the arrangement of the tubes.*—The names of the several parts of the testis are derived from the disposition of the seminal tubes in the interior. Thus, where the tubules are collected into separate masses, they form the lobes of the testis; as they enter the mediastinum testis they become straight, and are named tubuli recti; where they communicate in the mediastinum, they produce the rete testis; and, lastly, as they leave the upper part of the gland, and become convoluted, they are called coni vasculosi, or vasa efferentia.

They  
form the  
lobes,

The lobes of the testis are formed, as above explained, by bundles of the seminiferal tubes, and are situate in the intervals between the processes sent inwards from the tunica albuginea. The number of these is differently stated: according to one authority (Berres) they are 250: but according to another (Krause), 400 or more. They are conical in form, with the base of each turned to the circumference, and the apex to the mediastinum testis. Each is made up of one,

number;

form.

Tubes in

two, or more tortuous seminal tubules; and the tubes of one lobe are sometimes united with those of the neighbouring lobes. Towards the apex of each lobe the tubules become less bent, and are united together; and the tubuli of the several lobes are further joined at the same spot into larger canals that form the tubuli recti.

them and  
arrange-  
ment.

*Tubuli recti*.—The seminal tubes that issue from the several lobes unite together, becoming larger in size and straighter in direction, and are named tubuli recti or vasa recta: they are about twenty in number, and pierce the fibrous mediastinum, entering into its interior.

They  
next be-  
come  
straight  
(tubuli  
recti);

*Rete testis*.—In the substance of the mediastinum the tubes lose their former name, and are directed to the upper end of the testis. They are situate in the anterior part of that fibrous process, in front of the blood-vessels, and freely communicate, so as to form a network, the rete testis.

after-  
wards  
join to-  
gether  
(rete  
testis),

*Vasa efferentia*.—About twelve or twenty seminal tubes issue from the top of the rete testis, and leave the upper part of the testicle as the vasa efferentia. These are larger than the tubes of which they are the continuation, and end in the common excretory duct. Though straight at first, they soon become convoluted; whence the name *coni vasculosi*, that has been given to them. When they are unravelled, they are from six to eight inches long; and they will be found to join the excretory duct at intervals of about three inches.

and then  
leave the  
gland  
(vasa  
efferen-  
tia).

The EXCRETORY DUCT of the testis receives the vasa efferentia from the upper part of the gland, and extends thence to the urethra. Its first part, which is in contact with the testis, is very flexuous, and forms the epididymis; but the remainder is straight, and is named vas deferens.

Excre-  
tory  
duct

The *epididymis* extends, in the form of an arch, along the outer side of the testis, from the upper to the lower end, and receives its name from its situation. Opposite the upper part of the testicle it presents an enlarged portion or head, the *globus major*, and at the lower part of that organ it becomes more pointed or tail-like—*globus minor*, before ending in the vas deferens. The intervening narrow part of the epididymis is called the body. Its head is attached to the testis by the vasa efferentia that open into it; and its tail or lower part is fixed to the tunica albuginea by some

is bent  
on the  
testicle  
forming  
epidi-  
dymis;

how  
named;

fibrous tissue, and by the reflection of the tunica vaginalis. After the removal of the serous membrane and fibrous tissue, the epididymis may be seen to be formed of a single tube, bent into a zigzag form, whose bends are united into one mass by fibrous tissue. This tube, when unravelled, measures twenty feet in length. The diameter of its canal is about  $\frac{1}{70}$ th of an inch; but there is a slight diminution in size towards the globus minor.

The *vas deferens* begins opposite the lower end of the testis, at the termination of the globus minor of the epididymis. At first this part of the excretory duct is slightly wavy, but afterwards it becomes, for the most part, a firm round tube. In its course to the urethra, it ascends on the inner side of the testicle to reach the blood-vessels of the spermatic cord, with which it enters the internal abdominal ring; it is then directed along the side of the bladder, and through the prostate, to open on the inner surface of the latter (see PELVIC VISCERA). The length of this part of the excretory duct is about two feet, and the width of its canal about  $\frac{1}{30}$ th of an inch. Near its termination the *vas deferens* becomes enlarged and tortuous; but this condition will be referred to with the viscera of the pelvis.

Connected with the *vas deferens*, in the angle of union between it and the epididymis, is sometimes found a small narrow cæcal appendage, the *vas aberrans* of Haller. This body is convoluted, and projects upwards for two or three inches amongst the vessels of the cord. Like the epididymis, it is much longer when it is unravelled, measuring sometimes fourteen inches, but it may not exceed an inch and a half in length. Its capacity is greatest at the free end. Its use is unknown. The *vas aberrans* may be found divided or doubled.

*Structure.*—The excretory duct of the testis is formed chiefly by a thick, muscular coat; this is covered externally by cellular tissue, and lined internally by epithelium. To the feel the duct is firm and wiry, like whip-cord; and on a section its wall is dense and of a yellow colour, but it is thinnest at the head of the epididymis. The *muscular coat* is composed of longitudinal and circular fibres arranged in strata, so that externally and internally is a longitudinal layer, the latter being very thin, and between them is a



layer of circular fibres. The *mucous membrane* is marked and a mucous. by longitudinal ridges in the straight part of the canal, and by irregular ones in the sacculated part. A columnar epithelium covers the inner surface.

The canal of the vas deferens is larger than that of the Vas aberrans like the duct. epididymis, as before stated. The vas aberrans resembles the vas deferens in structure.

*Blood-vessels and nerves of the testicle.*—The branches of the Artery. *spermatic artery* pierce the back of the testis, and enter the posterior part of the mediastinum, behind the rete testis. Leaving the mediastinum, the vessels are finely divided in the vascular membrane that lines the interior of the tunica albuginea. After being thus divided, offsets are continued on the fine septa between the lobes to the seminal tubules, on which they are distributed. The *spermatic veins* Veins. begin in the plexuses around the seminal tubes, and issue from the gland at the posterior part; they then ascend along the cord, forming a plexus, and end in one trunk. On the right side this joins the vena cava, and on the left, the renal vein (p. 571.). The *lymphatics* Lymphatics and nerves. ascend on the blood-vessels, and join the lumbar glands. The *nerves* are derived from the sympathetic, and accompany the arteries to the testis.

*Of vas deferens.*—A special blood-vessel, the *artery of the vas deferens*, Vessels of the duct. is furnished to the excretory duct from the upper vesical artery; and some *veins* from the *epididymis* enter the spermatic veins.

## SECTION V.

### AORTA AND VENA CAVA, AND THE DEEP MUSCLES.

*Directions.*—AFTER the body is replaced in its former position on the back, the student should prepare for examination Dissect blood-vessels and muscles. first the diaphragm, next the large vessels and their branches, and then the remaining deep muscles of the abdomen.

*Dissection.*—For the dissection of the diaphragm it will To see the diaphragm. be necessary to remove the peritoneum from the under surface of that muscle, defining especially the central tendinous part, and the fleshy processes or pillars which are fixed to the lumbar vertebræ. Whilst cleaning the surface the student should be careful of the vessels and the nerves on or towards the pillars. On the right side two aponeurotic bands or arches, which give attachment to the muscular fibres, should

be dissected out:—one curves over the psoas muscle; and the other extends from the transverse process of the first lumbar vertebra to the last rib.

Dia-<sup>1</sup>  
phragm.  
Situation  
and  
form.

Origin  
at the  
circum-  
ference.

Insertion  
of fibres  
into a  
central  
tendon.

Parts in  
contact  
with the  
under  
surface,

and with  
the  
upper.

Attach-  
ment of  
border.

Aper-  
tures in  
the  
muscle.

Arch.

The DIAPHRAGM forms the vaulted moveable partition between the thorax and the abdomen; it is fleshy externally, where it is attached to the surrounding ribs and the spinal column, and has its tendon in the centre. The *origin* of the muscle is at the circumference, and is similar on each side of the middle line. Thus, beginning in front and passing backwards, the diaphragm will be found connected by fleshy fibres with the posterior part of the xiphoid cartilage, and with the inner aspect of the six lower ribs; with two aponeurotic arches between the last rib and the vertebræ,—one being placed over the quadratus lumborum, and the other over the psoas muscle; and, lastly, it is connected with the bodies of some of the lumbar vertebræ by a thick muscular part or pillar. From this extensive origin externally, the fibres are directed inwards, with different degrees of obliquity and length to the central median tendon, but some have a peculiar disposition in the pillars which will be afterwards noted. The abdominal surface is covered for the most part by the peritoneum: in contact with it, on the right side, are the liver and the kidney; and on the left side, the stomach, the spleen, and the left kidney: in contact also with the pillars is the pancreas, together with the solar plexus and the semilunar ganglia. The thoracic surface is covered by the pleura and the pericardium, and is convex towards the thorax (p. 390.). At the circumference of the muscle, the fleshy processes of origin alternate with like parts of the transversalis muscle: a cellular interval separates the slips to the xiphoid cartilage and the seventh rib; and a second interval sometimes exists between the fibres from the last rib, and those from the arch over the quadratus lumborum muscle. In the diaphragm are certain apertures for the transmission of parts from the thorax to the abdomen, viz. one for the œsophagus, another for the vena cava, and a third for the aorta between the pillars of the muscle and the spinal column: moreover, the pillars are perforated by the splanchnic and sympathetic nerves.

The muscle is curved across the intracostal space, being convex towards the chest, and concave to the abdomen; and

the arch reaches higher on the right than the left side (p. 337.). The height of the arch is constantly varying with the change in the condition of the diaphragm in respiration, being carried upwards or downwards from the average level. In forced expiration the muscle ascends and reaches the upper border of the fourth rib on the right, and the fifth rib on the left side. In forced inspiration, it descends, and its slope would be represented by a line drawn from the ensiform cartilage towards the tenth rib.

Height  
in forced  
expira-  
tion

and  
inspira-  
tion.

The following parts, that have been mentioned incidentally in describing the diaphragm, are now to be noticed more fully: they are the central tendon, the pillars, and the arches and apertures.

Special  
parts to  
be ex-  
amined.

The *central tendon* (tendo diaphragmatis, cordiform tendon), occupying the middle of the diaphragm, is surrounded by muscular fibres. It is of a pearly white colour, and its tendinous fibres cross in different planes and in different directions. In form it resembles a trefoil leaf; of its three segments the central one is the largest, whilst the left is the smallest.

Central  
tendon,

like a  
trefoil  
leaf.

The *pillars* (crura appendices) are two large muscular and tendinous processes, one on each side of the abdominal aorta. They are pointed and tendinous below, where they are attached to the lumbar vertebræ, but large and fleshy above; and between them is a tendinous arch over the aorta. In each pillar the fleshy fibres, that succeed to the tendon, pass upwards and forwards, diverging from each other. The external and middle join the central tendon without intermixing. But the internal fibres of opposite sides cross one another in the following manner: those of the right side, for instance, ascend by the side of the aorta, and pass to the left of the middle line, decussating between that vessel and the opening of the œsophagus with those of its fellow; having changed sides, these fibres are directed upwards to the central tendon around the œsophagean opening, which they limit on the left. The fibres of the other crus may be traced in the same way, to form the right half of the œsophagean opening. In the decussation between the aorta and the œsophagus the fasciculus of fibres from the right crus is larger than that from the left, and is anterior to it.

Two  
pillars,

with  
certain  
resem-  
blances.

Arrange-  
ment of  
fibres in  
each,

as they  
ascend  
to the  
tendon.

The pillars differ somewhat on opposite sides. The right

Differ-  
ences in

the pillars.

is the larger of the two, and is fixed by tendinous processes to the bodies of the first three lumbar vertebræ, as well as their intervertebral substance, and reaches to that between the third and fourth vertebræ. The left pillar\*, which is situate more on the side of the spine, is partly concealed by the aorta, and does not reach so far as the right by the depth of a vertebra, or of an intervertebral substance.

Two arches,

The *arches* (ligamenta arcuata) are two fibrous bands over the quadratus lumborum and psoas muscles on each side.

internal or true,

The arch over the psoas (lig. arcuat. internum) is the strongest, and is connected by the one end to the tendinous part of the pillar of the diaphragm, and by the other end to the transverse process of the first or second lumbar vertebra.

and external or false.

The external arch over the quadratus lumborum muscle (lig. arcuat. externum) is only a thickened part of the fascia covering that muscle, and extends from the same transverse process (first or second lumbar) to the last rib. As before said, fleshy fibres take origin from both bands.

Apertures are—

For the aorta;

its contents.

For œsophagus and nerves.

For the vena cava.

Fissures in the pillars.

Take away greater

*Apertures.*—There are three large openings in the diaphragm for the aorta, the vena cava, and the œsophagus; with some smaller fissures for nerves and vessels. The opening for the aorta is rather behind than in the diaphragm, for it is situate between the pillars of the muscle and the spinal column: it transmits the aorta, the thoracic duct, and sometimes the vena azygos. The opening for the œsophagus and pneumo-gastric nerves is rather above and to the left of the aortic aperture: it is situate in the muscular part of the diaphragm, and is bounded by the fibres of the pillars, as above explained. The opening for the vena cava is placed in the right division of the central tendon, or between the right and middle pieces, and its margins are attached to the vein by tendinous fibres. It is described as being of a square form (foramen quadratum).

There is a *fissure* in each pillar for the splanchnic nerves, with one, in the left, for the small azygos vein. Sometimes the large azygos vein pierces the right pillar instead of passing with the aorta.

*Dissection.*—After the diaphragm has been learnt, the ribs that support it on each side may be cut through, and

\* Not very unfrequently this pillar may be found wanting.



the pieces of the ribs together with the diaphragm, except the pillars and the arches at the posterior part, may be taken away to facilitate the dissection of the deep vessels and muscles.

The large vessels of the abdomen, viz. the aorta and the vena cava, are now to be cleaned by removing from their surface the cellular membrane with the remains of the sympathetic nerve and the lymphatic glands; and their branches are also to be followed to the diaphragm, to the kidney and the supra-renal body, to the testicle, and to the lumbar vertebræ and the spinal cord. In like manner the large iliac divisions of the aorta and cava are to be laid bare as far as Poupart's ligament. The ureter and the spermatic vessels are to be cleaned as they cross the iliac artery; and on this artery, branches of a small nerve (genito-crural), are to be sought near the thigh.

The psoas, quadratus, and iliacus muscles are to be cleaned on the right side; but on the left side the fascia covering the muscles is to be shown, and the fat to be cleared away from about the kidney. The psoas muscle is the more internal, and lies on the side of the spine: on its surface, and in the fat external to it, the branches of the lumbar plexus will be found. The genito-crural nerve lies on the front, and four other nerves issue at the outer border—the ilio-hypogastric and ilio-inguinal near the top, the external cutaneous about the centre, and the large anterior crural at the lower part. Along the inner border of the muscle the gangliated cord of the sympathetic is to be sought, with a chain of lumbar lymphatic glands; and somewhat below the pelvic part of the muscle, the obturator nerve. External to the psoas is the quadratus lumborum muscle, and crossing it near the last rib is the last dorsal nerve, with an artery. In the hollow of the os ilii is the iliacus muscle. Both these may be cleaned on the right side, whilst the fascia that covers them may be observed on the opposite side.

The ABDOMINAL AORTA extends from the last dorsal vertebra to the left side of the body of the fourth lumbar vertebra, where it divides into the common iliac arteries. Its commencement is between the fleshy pillars of the diaphragm, and its termination is nearly on a level with the highest part of the crest of the ilium. The connections of the vessel

part of  
the dia-  
phragm.

Aorta,  
cava, and  
branch-  
es.

Dissect  
psoas.

Nerves  
of lum-  
bar  
plexus.

Dissect  
quadra-  
tus lum-  
borum.

Iliacus  
muscle.

Extent  
of the  
aorta.

Connec-  
tions.

with surrounding parts have been before referred to (p. 512.), and its branches now remain to be examined.

Place of  
origin of  
the  
branch-  
es ;

The *branches* of the aorta are numerous, and arise in the following order :—First, are the diaphragmatic arteries, two in number, which, if they arise separately, leave the sides of the vessel immediately it appears in the abdomen. Close to the tendinous ring of the diaphragm the single trunk of the celiac axis arises from the front of the aorta ; and about a quarter of an inch lower down, also on its front, the trunk of the superior mesenteric artery begins. Half an inch lower the renal arteries, right and left, take origin from the sides of the aorta. On the fore part of the trunk, close above each renal, is the small capsular branch, and below the renal is the spermatic artery. From the front of the aorta, one to two inches above the bifurcation, springs the inferior mesenteric artery ; and from the angle of division the small middle sacral artery runs downwards. Four or five small lumbar arteries on each side come from the posterior part of the vessel, opposite the bodies of the corresponding vertebræ.

their  
classifi-  
cation.

The branches may be classified into two sets,—one that supplies the viscera of the abdomen (visceral), and another that is furnished to the abdominal walls (parietal).

Visceral  
branch-  
es.

A. The *visceral branches* are celiac axis, superior and inferior mesenteric, renal, capsular, and spermatic. All this set, except the three last, viz. the renal, capsular, and spermatic, have been examined (p. 506—516.).

Renal  
artery.

The *renal arteries* leave the aorta nearly at a right angle, and are directed outwards, one on each side. Near the kidney each divides into four or five branches, which enter its substance between the vein and the ureter. Each lies beneath its companion vein, being surrounded by a plexus of nerves, and supplies small twigs to the supra-renal capsule (inferior capsular), to the ureter, and to the cellular membrane about the kidney.

is be-  
neath its  
vein ;  
gives  
offsets.

Differ-  
ence be-  
tween  
left and  
right.

The arteries of opposite sides have some differences. The left is the shortest, owing to the position of the aorta. The right crosses the spine, and passes beneath the vena cava. Varieties, both in the number, and the place of origin of this artery, are frequent.

Capsular  
artery.

The *middle capsular artery* is a small branch that runs

almost transversely outwards to the supra-renal body, to which it is distributed. This artery anastomoses with the other branches supplied to the supra-renal body by the renal and phrenic arteries. It is of large size in the foetus.

The *spermatic artery* is destined for the testicle, and is remarkable in being small in size in proportion to its length; in leaving the cavity of the abdomen; and in having the part in the abdomen straight, but that in the cord tortuous. Spermatic artery is remarkable. From its origin below the renal, the vessel passes downwards along the posterior wall of the abdomen, beneath the peritoneum, to the internal abdominal ring, where it enters the spermatic cord, as before described (p. 478.). In the course specified, the vessel passes first along the front of the psoas, crossing over the ureter; and as it leaves the abdomen it turns round the epigastric artery, but is separated from that vessel by the vas deferens. On the right side the artery crosses the vena cava. It is accompanied by the spermatic vein, and the spermatic plexus of nerves. Course to the testicle.

In the female the corresponding artery (ovarian) descends into the pelvis to the ovary and the uterus. In the female.

In the foetus, before the testicle leaves the abdomen, the spermatic artery is very short, but the vessel becomes elongated in proportion as the part supplied is removed from its former site. Condition in foetus.

B. The *parietal branches* of the aorta are the phrenic, lumbar, and middle sacral arteries. Branches to wall of abdomen.

The *diaphragmatic* or *inferior phrenic arteries* are directed upwards and outwards along the under surface of the diaphragm, near the posterior part, and end in anastomotic and muscular branches. The left artery passes behind the oesophageal opening, and the right behind the vena cava. Each ends in two branches:—one (internal) passes onwards towards the fore part of the diaphragm, and anastomoses with its fellow of the opposite side, and with the branch (musculo-phrenic) that is supplied to the diaphragm, from the internal mammary (p. 263.); the other (external) is larger, and is directed outwards to the side of the muscle, where it meets with the intercostal arteries. Middle phrenic course of left and right. Distribution.

Small *branches* supplied to the supra-renal body by the external division of this artery are named superior capsular. Some twigs Small offshoots.

are given by the left artery to the œsophagus, and by the right to the vena cava.

The other parietal branches, viz. lumbar and middle sacral, are not dissected out in this stage: the former will be seen after the lumbar plexus (p. 579.), and the latter in the pelvis.

Extent  
and ter-  
mina-  
tion.

Connec-  
tions.

Branch-  
es.

Differ-  
ence be-  
tween  
right

and left  
vessel.

Place of  
origin;

length;

place of  
division.

This  
artery  
leads to  
lower  
limb.

Extent

The COMMON ILIAC ARTERY is directed outwards from the bifurcation of the aorta to the base of the sacrum, and divides into two large trunks opposite the fibro-cartilage between that bone and the last lumbar vertebra:—one of these supplies the lower limb (external iliac), and the other enters the pelvis (internal iliac). Placed obliquely on the vertebral column, the vessel measures about two inches in length, and is covered by the peritoneum, by branches of the sympathetic nerve, and sometimes by the ureter. To the outer side at first is the vena cava, and near its termination is the psoas muscle. It is accompanied by a vein of the same name. Usually it does not furnish any named branch, but it may give origin to the ilio-lumbar, or a renal artery.

On opposite sides the vessels have some differences. The artery of the right side is rather the longest, in consequence of the position of the aorta on the left side of the spine: the companion vein is at first beneath, but external to the artery at the upper part, where it enters the vena cava in that position; and beneath the right artery also is the left common iliac vein. The left artery is crossed by the continuation of the inferior mesenteric artery, and the corresponding vein is situate below it.

*Peculiarities.*—The *place of origin* changes with that of the bifurcation of the aorta.

The *length* ranges from less than half an inch (in one case) to four inches and a half; but in the majority of instances, it varies between one inch and a half and three inches (Quain).

The *place of division* oscillates between the middle of the last lumbar vertebra and the upper border of the sacrum, but occasionally it will be above or below those points. Generally the left artery divides lower than the right.

The EXTERNAL ILIAC ARTERY is the commencement of the leading vessel of the lower limb, and is contained in the cavity of the abdomen. Its extent is from the bifurcation of the common iliac to the lower border of Poupart's ligament,



where it becomes femoral; and its direction would be indicated, on the surface of the abdomen, by a line from the left of the umbilicus to the middle of the space between the symphysis pubis and the crest of the ilium. The vessel lies above the brim of the pelvis, in its course to Poupart's ligament, and is covered closely by the peritoneum in all its extent. Near its origin it is crossed sometimes by the ureter; and near Poupart's ligament the thick layer of subperitoneal fat conceals the artery, whilst the spermatic vessels, and part of the genito-crural nerve here lie on it for a short distance; before the artery leaves the abdomen, the circumflex iliac vein crosses it, and the vas deferens bends down along its inner side. To the outer side of the vessel is the psoas, except at its termination under Poupart's ligament, where that muscle lies beneath it. A chain of lymphatic glands is placed along the front and the inner side of the artery. The position of the external iliac vein is not the same on both sides. On the left side the vein is altogether internal to the artery; whilst on the right side the vein, though internal in position on the pubes, afterwards lies beneath the arterial trunk.

and direction.

Connections with parts around,

and with vein.

Two large *branches*, epigastric and circumflex iliac, arise from the artery a few lines from its end, and are distributed to the wall of the abdomen (p. 480.): but the number of the branches may be altered by the epigastric being transferred from it, or the other being divided into two. Some small unnamed twigs are given by it to the psoas muscle and the lymphatic glands.

Two branches:

*Peculiarities.* — *In position of usual branches.* — The epigastric and circumflex branches may wander over the part of the artery between Poupart's ligament and one inch and a half, or two inches and a half above that band: of the two the epigastric arises highest.

origin varies.

*In unusual branches.* — Though the trunk of the vessel is commonly free from any unusual branch, it may be occupied between the end and the middle by the obturator artery, or further on by the internal circumflex artery of the thigh.

Occasional branches from it.

**VEINS.** — The veins of the abdomen correspond so closely to the arteries, both in the number, extent, and connections of the trunks, as to render unnecessary the same detail as in the description of the arteries. Further, as the veins increase in size, from the circumference towards the centre of

Veins of the abdomen, except vena portæ.

the body, those most distant from the heart will be first described.

Anatomy of external iliac.

Position to artery

The *external iliac* continues the femoral vein to the abdomen beneath Poupart's ligament. It has an extent like that of the artery of the same name, and ends by uniting with the vein from the pelvis (internal iliac) to form the common iliac vein. On the pubes it is on the same level as the artery, and lies inside it between the psoas and pectineus muscles; but this position is not retained throughout, for, though the left vein remains internal to, the right slips beneath its artery.

Branches.

The veins that open into it are the epigastric and circumflex iliac (p. 481.).

Common iliac veins form cava.

Difference in length and connections.

The *common iliac vein* ascends by the side of its companion artery, the right almost vertically, and the left obliquely, to the right side of the body of the fifth lumbar vertebra (the upper part), where the two are blended in one trunk—the vena cava. The right vein is the shortest, and is at first behind, but afterwards outside the artery of the same side. The left is altogether below the artery of its own side, and moreover crosses beneath the right common iliac artery.

Veins to it.

Each receives the ilio-lumbar, and the lateral sacral branch sometimes; and the common iliac of the left side is joined by the middle sacral vein.

Place where the veins join may change.

*Peculiarities.*—Instead of the common iliac veins uniting at the spot mentioned, they may be continued upwards, one on each side of the aorta, as high as the kidney, before the left crosses the spine to join the right, and give origin to the vena cava. In these cases the vein on the left side receives one renal vein, and the two common iliacs are connected by a small intervening branch at the spot where they are usually united.

Lower cava is by side of the aorta.

The *VENA CAVA INFERIOR* collects, and conveys to the heart the blood of the lower half of the body. Taking origin, as before said, on the right side of the fifth lumbar vertebra, rather below the bifurcation of the aorta, this large vein ascends on the right side of the vertebral column, and reaches the heart by perforating the diaphragm. Its connections with the surrounding parts have been already described (p. 513.).

Extent and connections.

Branches from

In this course the cava receives parietal branches from the wall of the abdomen and the diaphragm, and visceral

branches from the testicle, the kidney, the supra-renal body, abdomen, and the liver. The veins belonging to the digestive apparatus, viz. to the intestinal canal, the spleen, and the pancreas, are united to form the vena portæ (p. 519.); and the blood circulating in those veins reaches the cava only after it has circulated through the liver, and then through the indirect channel of the veins of the liver,—the venæ cavæ hepaticæ. except digestive apparatus.

The *lumbar veins* enter the posterior part of the vena cava, and correspond in number and course to the arteries of the same name: they will be dissected with those arteries. Lumbar veins after.

The *spermatic vein* enters the abdomen by the internal abdominal ring, after forming the spermatic plexus in the cord (p. 478.). At first the vein consists of two branches in the abdomen, which lie on the sides of the spermatic artery; but these soon merge into one trunk, which ends on the left side in the renal vein, opening into it at right angles; and on the right side, in the inferior cava, which it pierces obliquely below the renal vein. As the vein ascends to its destination, it receives one or more branches from the wall of the abdomen, and from the fat about the kidney. Spermatic vein ends differently on left and right sides.

In the female this vein (ovarian) has the same ending as in the male, and it forms a plexus in the broad ligament of the uterus. Vein in the female.

The *renal or emulgent vein* is of large size, and joins the vena cava at a right angle. It commences, by many branches, in the kidney; and the trunk resulting from their union is superficial to the renal artery. The right is the shortest, and joins the cava higher up than the other. The left vein crosses the aorta close to the origin of the superior mesenteric artery: it receives separate branches from the spermatic and supra-renal veins of the same side. Renal vein; position to artery; difference on two sides. Branches.

The *supra-renal vein* is of considerable size when it is compared with that of the body from which it comes. On the right side it opens into the cava, and on the left side into the renal vein. Supra-renal ends differently.

The *diaphragmatic veins* (inferior), two for each artery, spring from the under surface of the diaphragm. They join the cava either as one trunk or two. Phrenic veins.

The *hepatic veins* enter the cava where it is in contact with the liver. These veins are described in the dissection of the liver (p. 547.). Hepatic veins, before noticed.

Vena cava may be also on left side, or in part,

*Peculiarities of the vena cava.*—*In position.*—Where transposition of the viscera exists, the vena cava is found on the left of the spine. But without that transposition the vein may be on the left side of the aorta as high as the renal vein, before it crosses that vessel to take its usual place.

or may end in the azygos vein.

*In ending.*—Instead of opening into the heart, the lower cava may be found entering the upper cava; and in these rare instances it finds its way to that vessel by entering the intercostal or azygos vein. In this condition the inferior cava is wanting at the heart, and the blood from the lower part of the body is then transmitted to the heart by the superior cava. Should this deviation exist, the hepatic veins would form a separate trunk, and open into the right auricle in the situation of the inferior cava.

#### THE DEEP MUSCLES.

The deep muscles in the interior of the abdomen, that remain to be learnt, are the psoas, iliacus, and quadratus lumborum. Some fasciæ are also to be seen in connection with the muscles.

Psoas magnus; situation; origin.

The PSOAS MAGNUS reaches from the lumbar vertebræ to the femur, and is situate partly in the abdomen and partly in the thigh. The muscle *arises* from the front of the transverse processes of the lumbar vertebræ; from the bodies of the last dorsal and all the lumbar vertebræ by five processes, but it is not attached to all the side of the vertebræ, for each process is connected only with the upper and lower border of the two contiguous vertebræ, and their intervertebral substance. The fibres are directed downwards, and give rise to a roundish muscle, which gradually diminishes towards Poupart's ligament. Inferiorly the muscle ends in a tendon on the outer aspect, which receives the fibres of the iliacus, and passes beneath Poupart's ligament to be *inserted* behind the small trochanter of the femur, and into the contiguous part of the bone.

Direction of the fibres.

Insertion.

Connections in front,

The abdominal part of the muscle has the following connections:—in front of it are the internal arch of the diaphragm, the kidney with its vessels and duct, the spermatic vessels and the genito-crural nerve, and, near Poupart's ligament, the ending of the external iliac artery. Posteriorly the muscle is in contact with the transverse processes, with part of the quadratus lumborum, and with the innomi-

behind;



nate bone. The outer border touches the quadratus and iliacus, and branches of the lumbar plexus issue from beneath it. The inner border is partly connected to the vertebræ, and is partly free along the margin of the pelvis: — along the vertebral part of this border lie the sympathetic nerve and some lumbar glands, with the cava on the right, and the aorta on the left side; along the pelvic part of the muscle are the external iliac artery and vein, and the obturator nerve below. It has been before said that the muscle is connected only with the margins of the vertebræ; and it may be seen that, opposite the centre of those bones, the fibres are attached to tendinous arches over the lumbar vessels.

of outer  
border,

of inner  
border;

along;  
pelvic

and ver-  
tebral  
part.

PSOAS PARVUS is a small muscle with a long and flat tendon, which is placed on the front of the large psoas, but is rarely present. Its fibres *arise* from the bodies of the last dorsal and first lumbar vertebræ, and their intervening fibro-cartilage, like the large psoas. Its tendon becomes broader inferiorly, and is *inserted* into the ilio-pectineal eminence and the brim of the pelvis. The tendon is connected with the fascia covering the iliacus muscle.

Psoas  
parvus;  
origin;

inser-  
tion;  
often  
absent.

The ILIACUS MUSCLE occupies the hollow (iliac fossa) on the inner aspect of the os ilii, and is blended inferiorly with the psoas muscle. It is triangular in form, and has a fleshy *origin* from the iliac fossa and the ilio-lumbar ligament, from the base of the sacrum, and in front from the capsule of the hip-joint. The fibres pass inwards to the tendon of the psoas, uniting with it even to its *insertion* into the femur, and some reach separately that bone. Above Poupart's ligament the muscle is covered on both sides by the iliac fascia; but in front of the right is the cæcum, and in front of the left muscle is the sigmoid flexure. Beneath it are the innominate bone and the capsule of the hip-joint. The inner margin is in contact with the psoas and the anterior crural nerve. The connections of the united psoas and iliacus below Poupart's ligament are given with the dissection of the thigh.

Iliacus  
has the  
form of  
the iliac  
fossa.

origin;

inser-  
tion;  
parts  
covering  
it on  
opposite  
sides.

To the  
inner  
side is  
the  
psoas.

The QUADRATUS LUMBORUM is a short thick muscle between the crest of the ilium and the last rib. About two inches wide inferiorly, it arises from the ilio-vertebral ligament, and the crest of the ilium anterior to it. The fibres

This  
muscle  
has two  
parts; —  
outer,  
which is  
largest,

and posterior; ascend to be inserted into the lower border of the last rib for a variable distance, and by distinct fleshy and tendinous slips, into the apices of the transverse processes of the last dorsal and the four or five upper lumbar vertebræ, as well as into the body of the last dorsal vertebra. Occasionally there is an anterior stratum of fibres, at the upper part, which is attached internally to the tips of the transverse processes of the three middle lumbar vertebræ, and externally to the lower border of the last rib. This muscle is incased in a sheath derived from the fascia lumborum. Crossing the surface are branches of the lumbar plexus, together with the last dorsal nerve. Beneath the quadratus is the mass of the erector spinæ muscle.

*Fascia of the quadratus.*—Covering the surface of the quadratus is a thin membrane, which is derived from the tendon of the transversalis abdominis (fascia lumborum, p. 403.), and passes in front of the quadratus to be fixed to the roots of the transverse processes, above to the crest of the ilium, and below to the last rib. This fascia forms the thickened band called ligamentum arcuatum externum.

*Fascia of the iliacus and psoas.*—This fascia covers the two muscles, and extends in different directions as far as their attachments. Over the iliacus muscle the membrane is thickest; and a strong accession is received from the tendon of the small psoas, when that muscle is present. Its disposition at Poupart's ligament, and the part that it takes in the formation of the crural sheath have been before explained (p. 491.). When traced inwards over the psoas, the membrane will be found to be inserted into the os ilii near the brim of the pelvis; and when followed upwards it will be seen to become thin, to be fixed on the one side to the lumbar vertebræ and the ligamentum arcuatum internum, and to be blended on the other with the fascia on the quadratus: at its attachment to the vertebræ it has the same digitate and arched condition as the psoas. The fascia should be divided over the psoas on the left side, and reflected towards the brim of the pelvis.

*Dissection.*—The student is now to clean the lymphatic glands that lie along the vertebræ, and to trace upwards some lymphatic vessels to the thoracic duct. To show the commencement of the duct the diaphragm is to be divided

over the aorta, and its pillars thrown to each side; then a piece may be cut out of the aorta opposite the first lumbar vertebra. The beginning of the duct (*chyli receptaculum*) and of the *vena azygos* may now be well seen, and may be followed upwards into the thorax.

and the recep-  
taculum,  
azygos  
veins,

On the left side the student may trace the splanchnic nerves and the small *vena azygos* through the pillar of the diaphragm, and show the trunk of the sympathetic nerve entering the abdomen beneath the arch over the *psoas* muscle.

splanchnic  
nerves.

*Lymphatic glands*.—A chain of glands is placed along the side of the external iliac artery, and along the front and sides of the lumbar vertebræ; these are connected by short tubes which increase in size and diminish in number until at the upper part of the lumbar vertebræ only three trunks remain to form the common thoracic duct. Into these glands the lymphatics of the lower limb, those of the viscera and wall of the abdomen, and those of the genital organs and testicle are received.

Lumbar lymph-  
atics of  
the ab-  
domen

end in  
one duct.

Ducts  
entering  
glands.

*Receptaculum chyli*.—The thoracic duct begins in the abdomen, by the union of three or four large lymphatic vessels. Its commencement is marked by a considerable dilatation, which is named *receptaculum*, and is placed on the right side of the aorta, about opposite the second lumbar vertebra. The duct then enters the thorax by passing through the diaphragm with the aorta.

Begin-  
ning of  
the tho-  
racic  
duct,

on right  
of aorta,  
at second  
lumbar  
vertebra.

*Beginning of the azygos veins*.—The right vein (*vena azygos major*) begins opposite the first or second lumbar vertebra by a small branch, that is continuous with a lumbar vein, or, it may be, with the *vena cava* or the *renal vein*. However formed, the vein enters the thorax with the thoracic duct and the aorta, to the right of which it lies; but it may pierce the crus of the diaphragm, as it leaves the abdomen. The left or small *azygos vein* begins on the left side of the spine, joining here one of the lumbar veins or the *renal vein*, and passes through the pillar of the diaphragm, or through the aortic opening. The anatomy of these veins is given in the description of the thorax, p. 383.

Large  
azygos  
vein;

entrance  
into  
thorax.

Small  
azygos  
vein.

## SECTION VI.

LUMBAR SPINAL NERVES AND THE CORD OF THE  
SYMPATHETIC.

THE spinal nerves of the loins resemble those in the lower part of the neck, in being united in a plexus, and supplying a limb, and the parts of the trunk contiguous to it.

*Dissection.*—The lumbar nerves and their plexus are to be seen on the left side, and to bring them into view, the dissector should scrape away the left psoas. For the most part the fleshy fibres may be removed freely; but a small branch (accessory of the obturator) should be looked for at first at the inner border of the muscle. In the substance of the quadratus lumborum a communication may sometimes be found between the last dorsal and the first lumbar nerve. The branches of the sympathetic that join the spinal nerves are to be followed along the lumbar arteries.

Dissec-  
tion of  
the lum-  
bar  
plexus  
on left  
side,

and of  
the  
nerves  
joining  
it;

and on  
right.

Four  
lumbar  
nerves  
enter the  
plexus,

and  
supply  
muscles;

fifth  
to the  
sacral  
plexus  
named  
lumbo-  
sacral.

On the right side the psoas may be left untouched to see at what places the nerves issue from it.

**SPINAL LUMBAR NERVES.**—The anterior primary branches of the lumbar nerves, except the last, enter into the lumbar plexus. Five in number, they increase in size from the first to the last, and are joined by filaments of the sympathetic near the intervertebral foramina. They supply branches also to the psoas and quadratus lumborum muscles.

The fifth or lowest nerve receives a communicating branch from the fourth nerve, and descends into the pelvis to enter the sacral plexus. After this nerve is joined by the offset from the fourth, the name *lumbo-sacral* is applied to the common trunk.

Plexus  
how  
formed.

Situa-  
tion.

Connec-  
tions  
with  
nerves.

THE LUMBAR PLEXUS is formed by loops of communication between the four highest lumbar nerves. Contained in the substance of the psoas, near its posterior part, the plexus increases in size from above downwards, like the individual nerves. Superiorly a connection is sometimes found between the first lumbar and the last dorsal nerve, and inferiorly the large lumbo-sacral cord unites the lumbar and sacral plexuses.



The *branches* of the plexus supply the lower part of the abdominal wall, the fore part of the thigh, and the inner side of the leg; they are six in number, viz. : —

The *ilio-hypogastric branch* is derived from the first nerve, and appears at the outer border of the psoas muscle, near the upper part: this and the following branch are cutaneous nerves of the buttock and the lower part of the trunk. The branch is directed over the quadratus lumborum to the crest of the ilium, and enters the wall of the abdomen by traversing the transversalis abdominis. Its termination in the integuments of the buttock and abdomen, by means of an iliac and a hypogastric branch, has been already mentioned (p. 462.).

The *ilio-inguinal branch* arises with the preceding from the first nerve, and issues from the psoas nearly at the same spot. Of smaller size than the ilio-hypogastric, this branch courses outwards over the quadratus and iliacus muscles towards the front of the crest of the ilium, where it pierces the transversalis abdominis. The farther course of the nerve in the abdominal wall, and its distribution over the scrotum and the groin, are before noticed (pp. 462. 475.).

The size of this nerve depends upon that of the ilio-hypogastric branch; and the nerve may be absent if the latter is large.

The *genito-crural nerve* is distributed, as the name expresses, to the genital organs and the limb. It arises from the second lumbar nerve, and from the connecting loop between this and the first: it soon pierces the fibres of the psoas, and descending on the surface of the muscle divides into a genital and a crural branch. Sometimes the nerve is divided in the psoas, and the branches perforate separately the muscle.

a. The *genital branch* descends on the external iliac artery, and furnishes offsets around it; it passes from the abdomen with the spermatic vessels, and is distributed in the cremaster muscle. In the female the nerve is lost in the round ligament.

b. The *crural branch* issues beneath Poupart's ligament to supply the integument of the thigh. See Cutaneous Nerves of the Thigh.

The *external cutaneous nerve* of the thigh arises from the

nerve in  
the ab-  
domen  
to reach  
the  
thigh.

second nerve of the plexus, or from the loop between it and the third, and appears about the middle of the outer border of the psoas. The nerve then takes an oblique course across the iliacus to the interval between the anterior spinous processes of the ilium, and leaves the abdomen beneath Poupart's ligament, to be distributed on the outer aspect of the limb.

Origin  
of this  
nerve.

The *anterior crural nerve* is by far the largest offset of the plexus, and supplies branches to the extensor muscles of the knee joint, and the front of the thigh. Taking origin from the third and fourth nerves, and receiving a fasciculus also from the second, this large nerve appears towards the lower part of the psoas, and then lies in the hollow between that muscle and the iliacus. It passes from the abdomen beneath Poupart's ligament; but before its final branching in the thigh, the nerve furnishes the following twigs:—

Position  
in the  
abdo-  
men;  
its  
branches  
here

to illia-  
cus,

Some small *branches* are given to the *iliacus* from the outer side of the nerve, whilst it lies in contact with that muscle.

to femo-  
ral ar-  
tery.

A *branch to the femoral artery* is distributed around the upper part of that vessel: its place of origin varies much.

Obtura-  
tor  
nerve in  
the ab-  
domen;

to reach  
the  
thigh;

its ac-  
cessory  
branch

supplies  
hip joint.

Sympa-  
thetic  
cord in  
the ab-  
domen

The *obturator nerve* appertains to the adductor muscles of the thigh. Derived from the third and fourth nerves in the plexus, it is directed beneath the psoas to the inner or pelvic border; escaped from beneath that muscle the nerve crosses the pelvic cavity below the external iliac, but above the obturator vessels, and enters the thigh through the aperture in the upper part of the thyroïd foramen. Occasionally the obturator gives origin to the following branch:—

The *accessory obturator nerve* arises near the beginning of the trunk of the obturator, or from the third and fourth nerves of the plexus. Its course is along the inner border of the psoas, beneath the investing fascia, and over the surface of the os pubis to the thigh, where it ends by joining the obturator nerve, and supplying the hip joint.

**GANGLIATED CORD OF THE SYMPATHETIC.**—The lumbar part of the gangliated cord of the sympathetic in the abdomen is placed on the side of the spinal column, and is continuous upwards, beneath the inner arch of the diaphragm, with the thoracic, and downwards with the pelvic part of the same

cord. It lies along the inner border of the psoas muscle, nearer the front of the vertebræ than the like part in the thorax, and is somewhat concealed on the right side by the vena cava. Each cord presents four or five oblong ganglia opposite the bodies of the vertebræ; and from these, connecting branches to the spinal nerves, and branches of distribution are supplied.

*a. Connecting branches.*—From each ganglion two small branches are directed backwards, along the centre of the body of the vertebra, with the lumbar artery; these unite with the anterior division of a spinal nerve near the intervertebral foramen, or they are often divided between two spinal nerves. The connecting branches are longest in the lumbar region, in consequence of the cord being carried forwards by the psoas muscle to the fore part of the vertebræ.

*b. Branches for distribution.*—Most of the internal branches throw themselves into the aortic and hypogastric plexuses, and so reach the viscera indirectly. Some filaments enter the vertebræ and their connecting ligaments.

*Last dorsal nerve.*—The anterior division of the last dorsal nerve resembles the other intercostal nerves in its distribution, but differs from them in not being contained in an intercostal space. Lying below the last rib, the nerve is directed outwards across the upper part of the quadratus lumborum, and beneath the fascia covering that muscle. At the outer border of the quadratus it pierces the posterior aponeurosis of the transversalis abdominis (fascia lumborum), enters the wall of the abdomen, and ends in an abdominal and a cutaneous branch (p. 462.). Near the spine it furnishes a small branch to the quadratus muscle; and it may communicate by means of this with the first lumbar nerve. An offset from the first lumbar artery accompanies the nerve.

The LUMBAR ARTERIES are some of the parietal branches of the aorta (p. 566.), and are furnished to the spinal canal and the wall of the abdomen: they resemble the aortic intercostal branches in their course and distribution. Commonly five in number on each side, these arteries arise opposite the centre of the vertebræ, and the vessels of opposite sides are sometimes joined in a common trunk: they then pass backwards in the hollow of the vertebræ, beneath the pillar of the

joins  
that in  
thorax;

has four  
or five  
ganglia;

their  
branches  
to either  
the  
spinal  
nerves

or the  
plexuses  
for the  
supply  
of the  
viscera.

This  
nerve is  
like the  
inter-  
costal.

Course  
in wall  
of the  
abdomen.

Five in  
number  
on each  
side,  
like the  
inter-  
costal.

Course

and termina-  
tion in diaphragm and the psoas, to reach the intervals between the transverse processes, where each ends in an abdominal and a dorsal branch. The arteries of the right side pass beneath the vena cava.

a branch  
to the  
back, a. The *dorsal branch* continues onwards to the back between the transverse processes, and supplies a branch to the spinal canal. The distribution of the artery is described with the vessels of the back and those of the spinal cord (pp. 416. 430.).

and a  
branch  
to the  
wall of  
the ab-  
domen. b. The *abdominal branches* are directed outwards beneath the quadratus lumborum, the first being the largest, and enter the posterior part of the abdominal wall, where they anastomose with the lower intercostal, the circumflex iliac, and the ilio-lumbar arteries: these branches supply the psoas and quadratus muscles. The branch of the first, and sometimes that of the last artery, is superficial to the quadratus; and the size of the last two varies with that of the ilio-lumbar offset of the internal iliac artery.

The  
veins re-  
semble  
the arte-  
ries, The LUMBAR VEINS are the same in number, and have the same course as the arteries. Commencing by the union of a dorsal and an abdominal branch at the root of the transverse process, the trunk of the vein is directed forwards with the artery to the vena cava. These vessels open into the posterior part of the cava, either singly, or conjointly with those of the opposite side. The veins of the left side are longer than those of the right, and pass beneath the aorta.

A plexus  
is formed  
around  
the  
trans-  
verse  
process-  
es. Beneath the psoas muscle the lumbar veins communicate freely around the transverse processes with one another, with the ilio-lumbar, and sometimes with the common iliac, so as to form a plexus of veins. Issuing from the plexus on each side is a venous trunk, the ascending lumbar vein, which joins the azygos vein of the corresponding half of the body.



## CAVITY OF THE PELVIS.

The cavity of the pelvis is but a part of the general abdominal space (p. 493.), and is situate below the brim or inlet of the true pelvis.

Definition of and situation.

*Boundaries.* — The space is surrounded by the firm bony ring of the pelvic bones, and therefore admits of little alteration in its form or capacity. Behind it is bounded by the sacrum and the coccyx, and, laterally and in front, by the innominate bones covered by the obturator muscles. Inferiorly, or towards the perinæum, the cavity is limited by the fascia reflected from the wall to the viscera, and by the levatores ani and coccygei muscles: it is only in this last direction, where the bounding structures are moveable, that alterations can be made in the capacity of the space.

Boundaries.

*Contents.* — In the interior are contained the urinary bladder, the lower end of the large intestine, or the rectum, and some of the generative organs according to the sex. All these parts have vessels, nerves, and lymphatics distributed to them, and the serous membrane is reflected over them.

Contents.

## SECTION I.

## FASCIA OF THE PELVIS AND MUSCLES OF THE OUTLET.

ON the wall of the pelvis is a thin fascia (pelvic), which extends from the brim to the outlet, and covers the obturator muscle. At a certain level a visceral portion is directed inwards from it to the rectum and the bladder, and this is named recto-vesical fascia from the viscera with which it is connected.

Outline of the fascia of the pelvis.

*Dissection.* — To bring into view the parietal part, or the pelvic fascia, the external iliac vessels, and the psoas if this has not been removed in the dissection of the lumbar plexus, are to be taken away on the left side of the body. The obturator vessels and nerve are to be cut away on the same side;

Steps to define the pelvic fascia.

and the peritoneum being detached from the wall of the pelvis, the fascia will be seen on scraping away a large quantity of fat with the handle of the scalpel. But the membrane is now apparent only in its upper half, or as low as the situation of the piece that is prolonged inwards to the viscera; to see its lower half, the student must raise the pelvis and look to the fascia covering the outer wall of the ischio-rectal fossa. Should the perinæum be undissected, the fat must now be taken from the hollow referred to. If the scalpel be pushed upwards in the fossa, it will enter the pelvis where the visceral joins the parietal piece, and will mark the position of the levator ani muscle between the two.

The *pelvic fascia* is a thin membrane in close contact with the obturator muscle, and is fixed to the bone around the attachment of the fleshy fibres, so that it might be called the special fascia (obturator) of that muscle. Superiorly it reaches the brim of the pelvis for a short distance at the lateral aspect of the cavity; in front of that spot it quits the brim, and, still following the muscle, forms an arch below the obturator vessels, whilst farther to the middle line it is fixed along an oblique line near the lower part of the symphysis pubis. Inferiorly the fascia is attached to the margin of the great sacro-sciatic ligament, and to the rami of the ischium and pubes; but below the pubic arch it is continued from the one bone to the other for a certain distance,

so as to join the recto-vesical piece at this spot, and to close the front of the cavity of the pelvis. At a certain level, viz. that of a line prolonged from the lower part of the symphysis pubis to the spine of the ischium, the fascia sends inwards the recto-vesical piece to the viscera of the pelvis: the origin of this offset is indicated by a whitish band, which marks also the attachment of the levator ani muscle beneath.

The outer surface of the fascia is in contact with the obturator muscle. The inner surface, above the origin of the recto-vesical piece, is in the cavity of the pelvis, but below that spot, in the ischio-rectal fossa. At the posterior border of the obturator muscle a thin membrane is continued backwards to the front of the sacrum, over the sacral plexus and the pyriformis muscle, but beneath the vessels, by which it is perforated.

It may here be remarked that the term "pelvic" is not

Fascia  
of the  
wall of  
the pel-  
vis.

Its at-  
tach-  
ment  
around  
the ob-  
turator  
muscle;

partly  
closes  
aperture  
of pelvis  
in front;

gives off  
recto-  
vesical  
piece.

Connec-  
tions of  
the  
fascia.

Different  
terms

always applied, as in the previous description, to the fascia in its whole extent from the brim to the outlet of the pelvis, but that the name "obturator" is given to the half of it below the recto-vesical piece. Those who make this distinction describe the pelvic fascia as dividing into obturator and recto-vesical layers at the level of the line mentioned.

applied  
to the  
fascia.

The *recto-vesical fascia* may now be seen in a measure; but it will be better displayed after the innominate bone has been taken away for the purpose of giving a side view of the pelvis.

Recto-  
vesical  
layer  
after.

*Dissection.*—To obtain a side view of the pelvis it will be necessary to separate one innominate bone, say the left. The pelvic fascia is first to be detached from the bone and the obturator muscle, but without destroying the attachments of the white band of the fascia before and behind. The innominate bone is then to be sawn through in front rather external to the symphysis; and the lateral part of the sacrum is likewise to be sawn through. After the innominate bone has been somewhat separated from the rest of the pelvis, the spine of the ischium with the pelvic fascia attached to it may be cut off with a bone forceps, and then the rest of the bone may be removed by cutting through the pyriformis muscle, the vessels and nerves passing through the sacro-sciatic notch, and any other structure that may be attached to it.

How to  
remove  
the in-  
nomi-  
nate  
bone.

A small block is afterwards to be placed beneath the pelvis; the bladder is to be moderately distended with air; and some tow is to be introduced into the rectum, also into the vagina of the female, as well as a small piece into the pouch of the peritoneum between the bladder and the rectum. After the viscera are thus made prominent, the recto-vesical fascia and the spine of the ischium should be raised with hooks, whilst the surfaces of the levator ani and coccygeus muscles are cleaned.

Prepara-  
tion of  
the  
parts.

*Parts closing the outlet of the pelvis.*—In addition to the recto-vesical fascia, the following parts fill the large outlet of the dried pelvis. Beginning behind, the student will first meet with the pyriformis, passing through the great sacro-sciatic notch, with the gluteal artery and nerve above it. Next he will come to the coccygeus muscle, with the sacro-sciatic ligament stretched between the spine of the ischium and the

Outlet  
of pelvis  
is closed  
by

pyri-  
formis,  
by  
coccyge-  
us, and  
sacro-  
sciatic

liga-  
ments,  
with  
vessels  
and  
nerves ;

by leva-  
tor ani,

and by  
pelvic  
fascia  
below  
the  
pubes.

Coccy-  
geus ;  
origin

and in-  
sertion.

Con-  
nec-  
tions of  
surfaces

and  
borders.

levator  
ani ;  
situa-  
tion.

Origin  
partly  
bony,  
and  
partly  
mem-  
branous.

Inser-  
tion  
along  
middle  
line of  
the peri-  
næum.

Borders  
and

coccyx, one border of the muscle reaching towards the pyriformis, and the other to the levator ani; and between the posterior border and the pyriformis will be the sacral plexus of nerves, and the sciatic and pudic vessels. The greater part of the rest of the space will be seen to be closed by the levator ani, which extends forwards from the coccygeus and the spine of the ischium, to the posterior part of the symphysis pubis, and meets its fellow inferiorly; but, in front, the muscles of opposite sides are separated by the urethra and the prostate gland, and the interval between them is closed by the fascia lining the pelvis.

The COCCYGEUS MUSCLE is flat and triangular, and assists to close the outlet of the pelvis. It *arises* by a narrow part from the spine of the ischium, and some fibres are attached to the small sacro-sciatic ligament. Widening as it passes inwards, the muscle is *inserted* into the side of the coccyx and the lower part of the sacrum. The inner surface looks to the pelvis, and is in contact with the rectum on the left side; the opposite surface rests on the small sacro-sciatic ligament. The posterior border is contiguous to the pyriformis muscle, only vessels and nerves intervening, and the anterior or lower border is parallel to the levator ani muscle.

The LEVATOR ANI is a thin flat muscle, which is attached above to the side of the pelvis, and descends below into the outlet of that cavity, where it joins its fellow, and supports the viscera. It *arises* anteriorly by fleshy fibres from an oblique line on the posterior aspect of the pubes, and posteriorly, from the inner surface of the spine of the ischium; and between those two points of bone the muscle takes origin from the under part of the recto-vesical fascia, along the line of the white band before alluded to (p. 582.). All the fibres are directed downwards to the middle line of the body, to be *inserted* after the following manner:—The anterior, the longest, descend by the side of the prostate and join, anterior to the rectum, with the muscle of the opposite side in the central point of the perinæum; the middle fibres are inserted into the side of the rectum; whilst the posterior meet the opposite muscle behind the gut, and are also attached to the side of the coccyx, as before described in the dissection of the perinæum (p. 441.). The



anterior fibres of the levator are in contact with the fascia that closes the pelvic cavity below the arch of the pubes, and the posterior are parallel to the coccygeus muscle. The upper surface is contiguous to the recto-vesical fascia, and the viscera of the pelvis; and the under surface looks to the perinæum (ischio-rectal fossa). The two muscles, by their union, form a fleshy layer or diaphragm across the outlet of the pelvis, similar to that which separates the abdomen from the chest: this partition is convex below and concave above, and gives passage to the rectum. In front there is an interval between the anterior fibres, which allows the urethra, together with the vagina in the female, to pass from the pelvis.

surfaces.

Two muscles form a fleshy diaphragm.

The anterior part of the muscle that descends by the side of the prostate, and unites with its fellow below the membranous part of the urethra, thus supporting that canal as in a sling, has been named *levator seu compressor prostatae*.

Anterior fibres named levator prostatae.

*Dissection.*—The recto-vesical fascia will be seen by detaching the fleshy fibres of the levator ani at their origin, and the coccygeus muscle from the spine of the ischium, and throwing both downwards. Below the spot at which the fascia reaches the side of the prostate gland and the rectum it gives sheaths to those viscera; and to demonstrate these sheaths one incision is to be made along the prostate, and another along the lower end of the rectum, below the attachment of the fascia.

Dissection for the recto-vesical fascia.

The *recto-vesical fascia* is derived from the pelvic fascia, and supports and partly invests the viscera of the pelvis. Arising, as before said, on a level with the band that extends from the pubes to the spine of the ischium, the fascia is directed inwards on the levator ani, and has the following disposition on the viscera:—In the middle line in front it is continued from the back of the pubes to the apex and the upper surface of the prostate; here it closes the pelvis before the levatores ani, and forms on each side of the middle line a roundish band, the anterior ligament of the bladder. More to the side, the fascia is attached to the lateral part of the prostate and to the side of the bladder, giving rise to the lateral vesical ligament. And still farther back it reaches the side of the rectum. The fascia does not cease, where it meets the viscera, by becoming blended with their coats,

Recto-vesical fascia

arises from pelvic fascia,

and is reflected on to the viscera, supporting them.

It gives sheaths to the

prostate and rectum,

but is continued downwards around the prostate and the rectum, so as to form sheaths for those viscera, below the level of its attachment to them. The sheath that is prolonged on the gut becomes thin and cellular towards the anus; whilst that on the prostate is separated from its viscus by a plexus of veins (prostatic), and sends an offset backwards to incase the vesiculæ seminales. The recto-vesical fasciæ of opposite sides form a partition, like that of the levatores ani muscles, across the pelvis, which is perforated by the prostate and the rectum; but in the case of the fascia the viscera receive sheaths from the membrane as they pass through it.

and forms part of the floor of the pelvis.

Fascia in the female.

In the female the fascia has much the same arrangement as in the male; but the vagina, instead of the prostate, perforates the membrane, and receives a tube from it.

Pieces of the fascia.

The *true ligaments of the bladder* are two on each side, anterior and lateral, and are derived from the recto-vesical fascia.

form the anterior

*a.* The *anterior* reaches from the posterior aspect of the pubes to the upper surface of the prostate, and the neck of the bladder: it is a narrow white band, and encloses some muscular fibres of the bladder. Between the ligaments of opposite sides, the recto-vesical fascia dips down to reach the apex of the prostate.

and lateral ligaments of the bladder.

*b.* The *lateral ligament* is a piece of the same fascia, that is fixed to the lateral part of the prostate gland, at the upper border, and to the side of the bladder on the same level.

False ligaments of bladder.

There are other ligaments of the bladder (false ligaments), which are derived from the peritoneum investing it, and will be seen in the following section.

## SECTION II.

### CONNECTIONS OF THE VISCERA IN THE MALE.

Dissection of female pelvis.

*Directions.*—If the student should be dissecting a female pelvis, he will find the description of it at page 594.

Contents of the pelvis.

*Contents and position.*—The viscera in the cavity of the male pelvis are the lower end of the large intestine (rectum); the bladder with its excretory tube—the urethra; together with some generative organs, viz. the seminal vesicles and their ducts. These have the following situation:—

The rectum is behind all, and takes a curved course, with the convexity backwards, along the front of the sacrum and the coccyx. The bladder is placed in the concavity of the rectum, its neck being surrounded by the prostate gland; and the urethra curves forwards from it above the tube of the intestine. Beneath the bladder—that is to say, between it and the rectum,—are the little seminal sacs with their ducts. These organs are partly surrounded by the peritoneum.

*Dissection.*—All the recto-vesical fascia, except the anterior ligament of the bladder, may now be taken from the viscera. The obliterated remnant of the internal iliac artery (hypogastric) should next be followed forwards, along the bladder, from the back of the pelvis; but the other branches of the same artery to the lower limb are to be cut through. When the fat and the vessels have been cleared away, the pouch of the peritoneum, in which wool has been placed, will be brought into view, with the ureter passing to the bladder.

The prostate may now be cleaned, and the vesiculæ seminales which are behind it defined: the part of the bladder below the peritoneum is likewise to be prepared, and at the same time the vas deferens, which lies on the lateral aspect of that viscus, is to be followed down to the seminal sacs. Lastly, the cellular layer is to be removed from the part of the rectum below the peritoneum, but the branches to it from the inferior mesenteric artery are to be preserved. If the bladder has become flaccid, half fill it with air, in order that its connections may be studied.

The *peritoneum* does not envelop the viscera of the pelvis so completely as those of the upper part of the abdomen. After partly surrounding the upper portion of the rectum, and fixing it by a process—*meso-rectum*, the membrane can be traced to the back of the bladder, where it projects for some way between this viscus and the rectum, forming the recto-vesical pouch. On each side of the rectum the serous membrane is arrested by the internal iliac-artery, and gives rise to a fold, the posterior ligament of the bladder. Tracing the peritoneum upwards on the bladder, the student will find it covering all the posterior surface; and the posterior part of each lateral region, as far forwards as the position of the

Outline  
of their  
position.

Take  
away  
fascia  
and  
some  
vessels.

The  
several  
viscera  
are to be  
cleaned.

The pe-  
ritone-  
um

covers  
partly  
the  
rectum

and  
partly  
the  
bladder,

leaving  
front  
and  
lower  
part  
unco-  
vered.

obliterated hypogastric artery, but at that vessel it is reflected from the sides and summit of the bladder to the wall of the pelvis and abdomen. All the anterior surface of the bladder is therefore uncovered by peritoneum; and when the bladder is distended it rises above the pubes so as to allow of its being opened in front without injury to the serous membrane.

The  
pouch  
between  
the rec-  
tum and  
bladder.  
Extent  
forwards  
and dis-  
tance  
from the  
anus  
vary.

The *recto-vesical pouch* is wide behind, where it corresponds to the interval between the iliac arteries, and is narrow in front between the rectum and the bladder. Anteriorly it extends as far as, or even into the interval between the vesiculæ seminales; it ends usually about one inch and a half from the tip of the coccyx, but sometimes it reaches the prostate gland. The distance of the pouch from the anus is commonly about four inches; but this will vary with the state of the bladder, for if this viscus is distended, the pouch of the peritoneum will be raised with it, and therefore be removed farther from the end of the intestine.

Folds of  
it, false  
liga-  
ments  
of the  
bladder,  
viz.—

*False ligaments of the bladder.*—Where the peritoneum is reflected from the bladder to the wall of the cavity, it gives rise to the false ligaments of that viscus. These are five in number:—two posterior, two lateral, and one superior.

two pos-  
terior,

The *posterior* ligament (one on each side) reaches from the back of the pelvis to the bladder, and contains the obliterated hypogastric artery, the ureter, and some vessels and nerves. Between these is the hollow of the recto-vesical pouch.

two  
lateral,

The *lateral ligament*, also one on a side, is a wide piece of peritoneum, that is reflected from the side of the bladder to the iliac fossa, and the wall of the pelvis. Along its line of attachment to the bladder is the obliterated hypogastric artery.

and one  
superior.

The *superior ligament* is reflected from the upper part of the bladder to the abdominal wall, along the same obliterated vessel.

Extent  
of the  
rectum,

length,

The RECTUM, or the lower part of the great intestine, extends from the junction between the sacrum and the ilium to the anus, and is kept in place by the peritoneum and the recto-vesical fascia. The intestine is about eight inches long, and takes a winding course, for it follows the curve



of the sacrum and coccyx; it is divided into three parts, and divisions.  
upper, middle, and lower.

The *upper part*, longer than the others, extends obliquely First piece  
from the sacro-iliac junction to the centre of the third piece  
of the sacrum. It is surrounded almost entirely by the peri- most covered by peritoneum.  
ritoneum which forms the meso-rectum behind it; it lies  
against the sacrum, and on the pyriformis muscle and the  
sacral plexus of the left side. In contact with its left side  
are the branches of the internal iliac artery, and the left  
ureter. In some bodies this part of the intestine is much  
curved to the right side.\*

The *middle piece* lies beneath the bladder, and reaches to Middle piece  
the tip of the coccyx: it is about three inches in length, and  
is covered by peritoneum on the upper aspect, for about two  
thirds of its extent. Resting on it is the lower or triangular only covered in front.  
part of the bladder, with the vesiculæ seminales and the  
prostate gland; and behind it is the bone. On the left side  
is the coccygeus muscle.

The *lower part* is about an inch and a half in length, and Last piece is uncovered.  
is curved from the tip of the coccyx to the anus: at first it  
is much dilated, but at the anus it is contracted. This end  
of the intestine is without peritoneal covering, and is sup-  
ported by the lower part of the triangular ligament of the  
urethra, and by the levatores ani muscles. Above the ex- Connections with parts around.  
tremity of the rectum (in this position of the body) are the  
prostate, the membranous part of the urethra, and the bulb  
of the same tube; but as the gut gradually recedes from  
the urethra, an angular interval is left between the two.  
The levatores ani muscles descend on its sides, and unite  
beneath it, supporting it in a sling; and the sphincter  
muscles surround the aperture. Sometimes this end of the Sometimes dilated.  
intestine is very much enlarged, especially in women or old  
men; and it rises up on each side of the prostate in the  
latter, so as to surround this except above.

The URINARY BLADDER (vesica urinaria) is situate in the Bladder is in

\* In the dissecting-room of the College (Session 1851—1852) I saw an example of the rectum being placed altogether on the right side of the sacrum. In this body the lower end of the left colon crossed the spine, at the top of the sacrum, and the rectum descended through the pelvis, on the right of the middle line to the end of the coccyx. The body was dissected by Messrs. Gange and Merryweather.

pelvis  
when  
empty,

pelvis, and is the receptacle for the fluid secreted by the kidneys. When the bladder is contracted it is of a triangular form, and lies within the pelvis against the anterior wall of the cavity. But when it is distended it becomes of a conical shape, with the larger part directed towards the rectum, and the apex to the abdominal wall; and it is slightly curved over the anterior part of the pelvis as it projects beyond the bone. If a line through its centre were prolonged, it would touch the abdominal wall somewhere (according to the distension) between the umbilicus and the pubes in the one direction, and the end of the coccyx in the other direction. The organ is maintained in its position by the recto-vesical fascia, and the peritoneum, which form its ligaments. See pages 586. 588.

and pro-  
jects  
above  
when  
full.

Axis.

Divi-  
sions.

For the purpose of studying its connections the bladder is divided into the following parts:—a summit and base, and a body and neck.

Apex  
has cords  
on it.

The *summit* or apex of the bladder is rounded, and from its anterior part three ligamentous cords are prolonged to the umbilicus: the central one of these is the remnant of the urachus, and the two lateral are formed by the obliterated hypogastric arteries. If the bladder is full, the apex is above, but otherwise below the pubes. All the surface behind the obliterated vessels is covered by peritoneum.

Base

alters in  
shape;  
parts in  
contact  
with it.

The *base* (fundus) is large, and rests on the middle piece of the rectum. In the state of emptiness of the bladder the base is scarcely prominent; but in distension of the viscus, this part extends lower, and becomes widened. Connected with the under part of the bladder are the vesiculæ seminales and the vasa deferentia; and between these is a triangular space, from which the peritoneum is absent.

Sur-  
faces:  
anterior

and pos-  
terior;  
lateral.

*Surfaces of the body.*—The anterior part of the bladder is in contact with the posterior surface of the symphysis pubis, or with the lower part of the abdominal wall if it is distended, and is altogether free from peritoneum; whilst the posterior surface, on the other hand, is entirely covered by serous membrane. Extending along the upper part of each lateral region is the obliterated hypogastric vessel, and crossing it lower down is the vas deferens; near the under part is the entrance of the ureter into the bladder. All the

side of the bladder behind the obliterated vessel is covered by peritoneum, but the rest is uncovered.

The *neck* (cervix) is the narrow anterior part of the bladder that joins the urethra. It is surrounded by the prostate gland. Neck.

The position of the bladder in the pelvis is not the same in adult as in early life. For in the child this viscus projects above the brim of the pelvis into the hypogastric region of the abdomen, and the cervix is the lowest part. But in the adult the bladder is concealed by the larger pelvic bones, and the base or fundus projects inferiorly. Position in pelvis varies with age.

The *ureter* enters the posterior ligament of the bladder, after crossing the common or the external iliac artery, and forms an arch below the level of the obliterated hypogastric vessel; it reaches forwards to enter the bladder near the lower part, and somewhat on the side, at the distance of about two inches and a half from the prostate gland. Ureter in pelvis, and entrance into bladder.

The PROSTATE GLAND surrounds the neck of the bladder. It is placed below the level of the symphysis pubis, as well as posterior to it, and is supported by the rectum. Its shape is that of a cone with the base turned backwards, and its size equals a large horse chesnut. In the present position of the pelvis, a line through the middle of the gland would be directed obliquely downwards and backwards, though in the erect state of the body, it would be almost horizontal. Position of the prostate; form; axis;

The *upper surface* is about three quarters of an inch below the symphysis pubis, and is connected to it by the anterior ligaments of the bladder. On this aspect are branches of the dorsal vein of the penis. upper surface;

The *under surface* has the greatest extent, and is contiguous to the rectum; this is the part that is felt by the finger introduced into the bowel through the anus. under surface.

The *apex* touches the fascia of the pelvis that closes the interval between the rami of the pubes; and the base surrounds the vesiculæ seminales with the vasa deferentia, and limits anteriorly the triangular space at the base of the bladder. Apex and base.

The prostate is enveloped by a sheath obtained from the recto-vesical fascia (p. 585.), and a plexus of veins (prostatic) surrounds it: through the middle of the gland the urethra takes its course to the penis. The size of the prostate alters It is contained in a sheath; size may increase.

much with increasing age, and in old people it may acquire a considerable magnitude.

**Seminal vesicles ;** The VESICULÆ SEMINALES are two small elongated sacs, each about two inches long, between the under part of the bladder and the rectum. Each is pyramidal in form, and has the larger end turned backwards towards the ureter, whilst the smaller is surrounded by the prostate. Along the inner side is the vas deferens. At the prostate gland the vesiculæ are almost close together ; but farther backwards they diverge from one another, and enclose with the pouch of the peritoneum a triangular space at the under aspect of the bladder. The vesiculæ are contained in a membranous sheath, which is derived from the recto-vesical fascia.

**Vas deferens ;** The VAS DEFERENS or the excretory duct of the testis, in its course to the urethra, enters the abdomen by the internal abdominal ring, and is then directed inwards along the side and under part of the bladder to the base of the prostate, where it forms the common ejaculatory duct by joining with the duct from the vesicula. The position of this tube to the external iliac artery has been noticed ; on the bladder it may be seen to lie internal to the ureter, and internal to the vesicula of the same side. By the side of the vesicula the duct is much enlarged, and is sacculated.

**The urethra ;** The URETHRA is the excretory passage for the urine and semen, and reaches from the bladder to the end of the penis. **length ;** Its length varies from seven and a half to eight inches and a half, and it presents one or two curves according to the state of the penis. At first the canal is directed forwards and upwards, through the triangular ligament of the perinæum, to the body of the penis, forming a large curve with the concavity to the pubes. Thence to its termination the urethra is applied to the penis ; and whilst this body remains pendant, it forms a second bend with the concavity downwards, but if the penis is raised, the canal makes but one curve throughout. **its divisions.** The canal is divided into three parts, prostatic, membranous, and spongy.

**Prostatic,** The *prostatic part* is contained in the prostate gland, and receives its name from that circumstance. Its length and connections are the same as those of the gland (p. 591.).

**mem. br. us,** The *membranous part* is nearly an inch long, and inter-



venes between the apex of the prostate and the front of the perinæal triangular ligament. It is somewhat curved upwards, and the bulb of the next portion of the urethral tube is directed backwards below it, so that the under part appears to measure less than the upper. Surrounding it are the muscular fibres of the constrictor urethræ; close below it are Cowper's glands, and beneath or behind it is the rectum. This division of the urethra is the weakest; but it is supported by the triangular ligament.

connec-  
tions.

The *spongy part* is so named from its being surrounded by a cellular and vascular structure. It is applied to the body of the penis assisting to form this, and terminates anteriorly in the orifice named meatus urinarius in the end of the glans. It is the longest part of the urethra, and measures about five inches. At its commencement this division of the excretory canal is surrounded by the ejaculator urinæ muscle.

and  
spongy.

*Dissection.*—All the tegumentary covering of the penis may be removed, to see the component parts of that body: and after its removal the spongy part of the urethra will be better seen.

Dissec-  
tion.

The PENIS is a cylindrical body, which is attached to the front of the pubes, and depends from it in front of the scrotum. It is constructed of two firm fibrous masses named corpora cavernosa, that form the principal part of the organ; and below these is a soft spongy substance (*corpus spongiosum*) that surrounds the urethra, and forms the head or the glans penis. A tegumentary investment covers the whole, and is supplied with vessels and nerves; these have been noticed at p. 464.

Con-  
stituents  
and  
situation  
of the  
penis.

The *corpora cavernosa* form the bulk of the penis, and are two dense, fibrous, almost cylindrical tubes, which are filled with vascular structure. Each is fixed posteriorly to the rami of the ischium and os pubis by a thick pointed process, the *crus penis*; and after a distance of an inch and a half it becomes blended with its fellow in the body of the penis. Near its junction with its fellow there is a slight swelling on the crus—the bulb of the corpus cavernosum.

Corpora  
caver-  
nosa  
form  
body of  
penis,

(Kobelt.) The *body* of the penis, formed by the union of the corpora cavernosa, is grooved above and below along the middle line, and presents anteriorly a narrowed but truncated extremity that is covered by the glans penis; along

but each  
is sepa-  
rate  
behind.

Form  
and  
attach-  
ment of  
penis.

its under surface the urethra is conducted. Besides the attachment of the corpora cavernosa by the crura, the body of the penis is connected with the front of the symphysis pubis by the suspensory ligament.

Corpus  
spongiosum

The *corpus spongiosum urethræ* encloses the urethral canal, and forms the head of the penis. It has a vascular and erectile structure, like the corpora cavernosa, but is much less strong. Commencing posteriorly by a dilated part — the bulb, this structure extends forwards around the urethra to the extremity of the penis, where it swells out into the conical glans penis.

sur-  
rounds  
urethra,  
and  
swells  
into

the bulb,

The *bulb* is in front of the triangular ligament of the urethra, and opposite the point of junction of the crura of the corpora cavernosa. It is directed backwards slightly below the membranous part of the urethra, and is fixed by fibrous tissue to the front of the triangular ligament. The accelerator urinæ muscle covers it. The enlargement usually presents a central depression, with a bulging on each side, and is subdivided into two lobes.

which is  
lobed,

and the  
conical  
glans  
penis.

The *glans penis* is somewhat conical in form, and covers the blunt end of the corpora cavernosa. Its base is directed backwards, and is marked by a slightly prominent border — the *corona glandis*; it is also sloped obliquely along the under aspect, from the apex to the base. In the apex is a vertical slit, in which the urethral canal terminates; and below that aperture is an excavation that contains the frænum preputii.

### SECTION III.

#### CONNECTIONS OF THE VISCERA IN THE FEMALE.

Con-  
tents of  
the  
female  
pelvis,

IN the pelvis of the female are contained the lower end of the intestinal tube, and the bladder and the urethra, as in the male; but there are in addition the generative organs, viz. the uterus with its accessories, and the vagina.

and their  
situa-  
tion.

*Position.*—The rectum is posterior to the rest as in the male pelvis and forms a like curve. In the concavity of the bent intestine lie the uterus with its appendages, and the tube of the vagina. And in front of these are the bladder and the urethral canal. In this sex there are three tubes

connected with the viscera, and all are directed forwards, one above another, to the surface, viz. the tube of the urethra, that of the vagina, and that of the rectum.

*Directions.*—The description in Section I. (p. 581.) of the male pelvis must be used for instructions respecting the removal of the innominate bone, and for the anatomy of the fasciæ, and the muscles of the outlet of the pelvis.

After the student has learnt, as directed above, the fasciæ and the muscles, which are nearly alike in both sexes, he may make the following special dissection of the viscera of the female pelvis.

*Dissection.*—On taking away the recto-vesical fascia and some cellular membrane, the several viscera will come into view. To maintain the position of the uterus, this may be held up with a piece of string passed through the upper part. The reflections of the peritoneum on the viscera are to be preserved, and a piece of cotton wool is to be placed between the rectum and the uterus. The obliterated part of the internal iliac artery is to be followed forwards to the bladder, but all the other branches may be cut away on this the left side; the ureter will be found passing to the bladder close to that artery. Afterwards the urethra, the vagina, and the rectum are to be cleaned, and partly separated from one another at the anterior part of the pelvis, but the arteries on the rectum are to be preserved.

The *peritoneum* gives a partial covering to the viscera, as in the male pelvis. Investing the upper part of the rectum, and forming behind it the meso-rectum, the membrane is continued for a short distance on the front of the intestine to the posterior part of the vagina, and the back of the uterus. It covers the posterior, and the greater part of the anterior surface of the uterus, and can be traced to the bladder without again touching the vagina. On each side of the uterus it forms a wide fold (broad ligament), which attaches that viscus to the wall of the abdomen and pelvis. As the peritoneum is followed upwards to the wall of the abdomen, it will be found to cover the posterior surface of the bladder, and on each side, the part behind the position of the obliterated hypogastric artery. In the female, the pouch between the rectum and the bladder can scarcely be said to exist, because the vagina intervenes between the two, and

Use description of male pelvis.

Then clean the viscera of the female pelvis.

Reflections of the peritoneum.

arrests, so to express it, the passing forwards of the peritoneum. In the pelvis the serous membrane forms the following ligaments for the uterus and bladder : —

Folds or ligaments are—

broad ligament of the uterus,

that is subdivided into three parts ;

The *broad ligament of the uterus* passes from the side of the uterus to the wall of the abdomen, and supports that organ in the cavity of the pelvis. By its position across the pelvis, it divides the cavity into an anterior and a posterior part: in the former are placed the bladder, urethra, and vagina; in the latter the upper part of the rectum, and the small intestine when it reaches the pelvis. Each ligament shows traces of a subdivision into three pieces, corresponding to the bodies contained between its two layers; thus there is a posterior piece that belongs to the ovary and its ligament; an anterior, near the upper part, which is appropriated to the round ligament; and a middle piece, the highest of all, that surrounds the Fallopian tube. It is at the free extremity of the Fallopian tube that the peritoneum is continuous with a mucous membrane.

and anterior ligament.

Between the neck of the uterus and the back of the bladder is a small fold on each side, which is sometimes described as the *anterior ligament* of the uterus.

Five ligaments of the bladder.

The *false ligaments of the bladder* are the same as in the male, and are five in number, viz. two posterior, two lateral, and a superior: they are all blended in one large piece of peritoneum that reaches from the bladder to the side and the front of the pelvis. In the female the posterior ligament, containing the ureter and the vessels of the bladder, is less marked than in the male, because the uterus intervenes and pushes aside the vessels.

Connections of the rectum, viz.

The RECTUM is not so curved in the female as in the male, and is generally larger. Descending along the middle of the sacrum and coccyx to the anus, the intestine is divided into three parts : —

of upper

The *first part* extends to the third piece of the sacrum, and is enveloped by the peritoneum, except posteriorly: its connexions are similar to those of the rectum in the male.

middle,

The *middle part* reaches to the tip of the coccyx, and has the vagina above and in contact with it. The peritoneum covers the front for a very short distance.

and lower part.

The *lower part* curves to the anus away from the vagina, so as to leave between the two a space which corresponds, on



the surface of the body, to the part of the perinæum between the anus and the vulva. The levatores ani are on each side, and unite below it, and the sphincter muscles surround the extremity.

The UTERUS is somewhat of a conical shape, and is flat-<sup>Form and situation.</sup>tened from before backwards. It is situate in the pelvis between the bladder and the rectum, and is retained in place by the broad ligaments. Its wider end is free and placed upwards, and the lower end communicates with the vagina : unless enlarged, it lies below the brim of the pelvis. This<sup>Position to the brim of pelvis.</sup> viscus is tilted forwards, so that its position is oblique in the cavity of the pelvis ; and a line through the centre of the organ would correspond to the axis of the inlet of the pelvic<sup>Axis.</sup> cavity, but not to that of the vagina.

The *anterior surface* is covered by peritoneum, except in<sup>Surfaces</sup> the lower fourth, where it is in contact with the bladder. The *posterior surface* is altogether invested by the serous membrane.

The *upper end* (fundus vel basis uteri) is the largest part<sup>Extremities.</sup> of the organ, and is in contact with the small intestine. The *lower end*, or the neck (cervix uteri) is received into the vagina.

To each *side* is attached the broad ligament with the<sup>On the side are</sup> Fallopian tube, the round ligament, and the ovary.

a. The *Fallopian tube* is contained in the free border of<sup>Fallopian tube,</sup> the ligament ; one end is connected to the upper angle of the uterus, whilst the other is loose in the cavity of the pelvis. At its attachment to the uterus the tube is of small size, but at the opposite extremity it is dilated, like the end of a trumpet, and fringed, forming the corpus fimbriatum.

b. The *round* or suspensory *ligament* is a fibrous cord,<sup>round ligament</sup> that is directed outwards through the internal abdominal ring, and the inguinal canal, to the groin. This cord lies over the obliterated hypogastric, and the external iliac artery ; and is surrounded by the peritoneum, which accompanies it a short way into the canal.

c. The *ovary* is placed nearly horizontally, and bulges at<sup>and the ovary and</sup> the posterior aspect of the broad ligament ; it is connected to the uterus at the inner end by a special fibrous band, *ligament*<sup>its ligament.</sup> of the ovary. Its form is oval, and its margins are turned forwards and backwards. Its size is very variable.

**Extent and form ;** The VAGINA is the tube by which the uterus communicates with the exterior of the body. It is somewhat cylindrical in shape, though flattened on the front and back ; and its length is from four to five inches. The vagina is slightly curved as it follows the bend of the rectum, and its axis therefore corresponds at first to the centre of the outlet, but higher up to that of the cavity of the pelvis. In front the vagina is in contact with the base of the bladder, and the urethra ; and beneath or below it is the rectum. To the side is attached the recto-vesical fascia, which sends a sheath along the lower half of the tube. The upper end receives the neck of the uterus by an aperture in the anterior or upper wall ; and the lower end is the narrowest part of the canal, and is surrounded by the sphincter vaginæ muscle. In children, and in the virgin, the external aperture is closed by the hymen. The vagina is surrounded by a large plexus of veins.

**length ;**

**axis ;**

**connections.**

**Lower end closed sometimes.**

**Bladder** The BLADDER is placed at the anterior part of the pelvis, above the vagina and in contact with the back of the pubes. Its form, position, and connections so closely resemble those of the bladder in the male body, as to render it unnecessary to repeat them again (see p. 589.). The chief differences in the bladder of the two sexes are the following : —

**resembles that of the male.**

**Differences between in the two sexes.** In the female the bladder is larger than in the male, and its transverse exceeds its vertical measurement. The base is of less extent ; it is in contact with the vagina and the lower part of the uterus ; and it does not project below the level of the urethra, so as to form a pouch as in the male. On the side of the viscus there is not any vas deferens ; and the prostate is absent from the neck.

**Course of ureter.** The *ureter* has a longer course in the pelvis of the female than in that of the male, before it reaches the bladder. After crossing the internal iliac vessels, it passes by the neck of the uterus ere it arrives at its destination.

**Urethra ; length and form ; connections with parts around.** The *urethra* is a small narrow tube about one inch and a half long, which curves slightly below the symphysis pubis, the concavity being upwards. Its situation is above the vagina, and its external opening is placed within the vulva. In its course to the surface it is imbedded in the tissue of the vaginal wall, and perforates the triangular ligament of the perineum ; but before reaching the last structure it is surrounded by the muscular fibres of the constrictor urethræ

(p. 457.). A plexus of veins surrounds the urethra as well as the vagina.

## SECTION IV

### VESSELS AND NERVES OF THE PELVIS.

*Direction.*—THIS section is to be used by the dissectors of both the male and the female pelvis.

In the pelvis are the internal iliac vessels, and their branches to the viscera; the sacral nerves and the sacral plexus; and the sympathetic nerve, consisting of both a gangliated cord, and offsets of the hypogastric plexus. Vessels and nerves of the pelvis.

*Directions.*—The internal iliac vessels are to be dissected on the right side. But the air should be previously let out of the bladder, and this viscus and the rectum, together with the uterus and the vagina in the female, should be drawn from their situation in the centre of the pelvis. To dissect the vessels of the pelvis.

*Dissection.*—The peritoneum and the cellular membrane are to be removed from the viscera and the trunks of the vessels, as well as from the branches that leave the pelvis or supply the viscera; and the obliterated cord of the artery is to be traced on the bladder to the umbilicus. With the vessels are offsets of the hypogastric plexus of nerves, but, in the present state of the body, these will probably not be seen; and in dissecting the vessels to the bladder and the rectum, branches of the spinal sacral nerves will come into view. The veins in a general dissection may be removed to make clean the arteries. When the vessels are quite prepared the bladder may be again distended, and the viscera replaced. Nerves.

THE INTERNAL ILIAC ARTERY is one of the trunks resulting from the division of the common iliac vessel, and furnishes branches to the viscera and the wall of the pelvis, to the generative organs, and to the thigh. Destination of the artery;

In the adult the vessel is a short trunk, of large capacity, which measures about an inch and a half in length. Directed downwards, as far as the sacro-sciatic notch, the artery terminates in two large branches, from which the several offsets are furnished. From its extremity a partly obliterated vessel (obliterated hypogastric) extends forwards to the size and length;  
termination;

position of vein ; bladder. In entering the pelvis the artery lies in front of the lumbo-sacral nerve and the pyriformis muscle, and is contained in the fold of peritoneum that forms the posterior ligament of the bladder. It is accompanied by the internal iliac vein, which is posterior to it, and somewhat on the outer part on the right side.

Branches. The *branches* of the artery are numerous, and arise usually in the following manner :—from the posterior division of the trunk arise the ilio-lumbar, lateral sacral, and gluteal branches; and from the anterior division come the vesical (upper and lower) obturator, sciatic, and pudic; and, in the female, the uterine and vaginal branches.

Condition of the artery in the fœtus, *Artery in the fœtus.*—In the fœtus the internal iliac becomes the *hypogastric artery*, and leaves the abdomen by the umbilicus. At that time it is larger than the external iliac artery; and, entering but slightly into the cavity of the pelvis, it is directed forwards to the back of the bladder, and then upwards along the side of that viscus to the apex. Beyond the bladder the vessel ascends along the posterior aspect of the abdominal wall with the urachus, converging to its fellow; at the umbilicus the vessels of opposite sides come into contact with the umbilical vein, and, passing from the abdomen through the aperture at that spot, enter into the placental cord, and receive the name *umbilical*. In the fœtus, as in the adult, similar branches are furnished by the artery, though their relative size at the two periods is very different.

and its transformation into that of the adult. *Change to adult state.*—When uterine life has ceased the hypogastric artery diminishes in consequence of the arrest of the current of blood through it, and finally becomes obliterated more or less completely as far back as an inch and a half of its commencement, only a cord remaining in the position of the former vessel. Commonly, the cord remains pervious by means of a very small canal as far as the upper part of the bladder, and gives origin to the vesical arteries.

Trunk varies in length, *Peculiarities.*—The *length* of the internal iliac artery varies from half an inch to three inches, its extreme measurements; but in two thirds of a certain number of bodies (Quain) it ranged from an inch to an inch and a half. The increased and diminished extent of the internal, is dependent upon the shortening and lengthening of the common iliac artery.



The *ending* of the vessel may be at any spot between the usual place of origin and termination.

The branches arising from the posterior division of the internal iliac, are, ilio-lumbar, lateral sacral, and gluteal.

1. The *ilio-lumbar branch* passes outwards beneath the psoas muscle and the obturator nerve, but in front of the lumbo-sacral nerve, and divides into an ascending and a transverse branch in the iliac fossa.

a. The ascending or *lumbar* offset, which is beneath the psoas, supplies that muscle and the quadratus lumborum, and anastomoses with the last lumbar artery: it sends a small *spinal* branch through the foramen between the sacrum and the last lumbar vertebra.

b. The transverse or *iliac* part divides into branches that ramify in the iliacus muscle, some running over and some beneath it. At the crest of the ilium these branches anastomose with the lumbar and circumflex iliac arteries; and some twigs from the deep branches communicate with the obturator artery, and enter the innominate bone.

2. The *lateral sacral branches* are two in number, superior and inferior, but the upper is the largest; they correspond in situation to the lumbar arteries, and form a chain of anastomoses by the side of the apertures in the front of the sacrum. These branches supply the pyriformis and coccygeus muscles, and anastomose with the preceding, as well as with the middle sacral branch. A small *spinal* branch enters the spinal canal through each aperture in the sacrum.

3. The *gluteal artery* is a short thick trunk, that appears to be the continuation of the posterior division of the internal iliac. Its destination is to the gluteal muscles on the dorsum of the innominate bone, and it is transmitted from the pelvis above the border of the pyriformis muscle, with its accompanying vein and the superior gluteal nerve.

In the pelvis this artery gives small *branches* to the contiguous muscles, viz. the iliacus, pyriformis, and obturator, and a nutritious artery to the os ilii.

The branches from the anterior division of the internal iliac artery are the following:—

1. The *vesical arteries* are named superior and inferior,

and in the spot at which it ends.

Branches of the posterior trunk.

Ilio-lumbar has an

ascending and

a transverse branch.

Lateral sacral arteries

supply spinal branch.

Gluteal artery.

Small offsets.

Branches of the anterior trunk.

Vesical arteries;

and are distributed to the upper and lower parts of the bladder.

three or  
four  
upper,

*a.* The *upper vesical* are three or four in number, and arise at intervals from the partly obliterated hypogastric trunk; the lowest is sometimes called middle vesical branch. Offsets are distributed from these branches to all the body and upper part of the bladder.

and a  
lower,

*b.* The *lower vesical* artery arises from the front of the internal iliac in common with a branch to the rectum, or with one to the vagina in the female. It is distributed to the base of the bladder, the vesiculæ seminales, and the prostate. A small offset from this artery, or from the upper vesical, is furnished to the vas deferens, and ascends on it as far as the inguinal canal.

with an  
offset to  
the rec-  
tum.

2. The *branch to the rectum* (middle hæmorrhoidal) is commonly supplied by the inferior vesical, as before said, or by the pudic. It ramifies on the anterior and lower part of the rectum, and on the vagina in the female, and anastomoses with the superior and inferior hæmorrhoidal arteries.

Obtura-  
tor ar-  
tery

courses  
across  
pelvis.

3. The *obturator artery* is distributed, outside the pelvis, and merely crosses this cavity to reach the aperture of exit. The branch springs usually from the anterior division of the internal iliac artery, and is directed forwards below the brim of the pelvis to the aperture in the upper part of the thyroid foramen. Passing from the pelvis by that opening, the artery ends in two branches, that encircle the membrane closing the thyroid foramen beneath the muscle in that spot.

Offsets  
in pelvis;

In the pelvis the artery has its companion nerve above, and vein below it, and it distributes the following small branches:—

iliac and

*a. Iliac branch.*—Amongst other small offsets, the obturator furnishes a twig to the iliac fossa to supply the bone and the iliacus muscle; this anastomoses with the ilio-lumbar artery.

pubic  
branch.

*b. The pubic branch,* arising as the artery is about to leave the pelvis, ascends on the posterior aspect of the pubes, and communicates with the corresponding branch of the opposite side, as well as with the offset sent downwards from the epigastric artery. There may be more than one branch to the pubes.

Its ori-

*Peculiarities.*—The obturator artery may arise at the front of

the pelvis, from the epigastric instead of the internal iliac, and turn down almost vertically to the thyroid aperture. Or, it may arise by two roots, one from the epigastric, another from the internal iliac, the roots varying in size in different instances : thus they may be nearly equal in size ; that from the internal iliac may be the larger of the two ; or that from the epigastric may be the largest. The position of the obturator to the internal crural ring, in the instances of its origin from the epigastric, has been before alluded to (p. 492.).

In some bodies, the obturator may be found to take origin from the external iliac artery.

An account of the frequency with which these different peculiarities occur, will be found in Mr. Quain's work on the "Anatomy of the Arteries." Suffice it to say here, that the origin from the internal iliac is the most frequent, that from the epigastric next, and the origin from the two sources, or from the external iliac artery, the least frequent.

4. The *sciatic artery* is the next largest branch to the gluteal ; it is distributed to the buttock, and may be considered the offset by which the internal iliac artery terminates. The artery is continued over the pyriformis muscle and the sacral plexus to the lower part of the sacro-sciatic notch, where it leaves the pelvis between the pyriformis and the coccygeus. External to the pelvis it divides into branches beneath the gluteus maximus muscle. In the pelvis it supplies the pyriformis and coccygeus muscles.

5. The *pudic artery* supplies the perinæum and the genital organs, and has nearly the same connections in the pelvis as the sciatic, from which it often springs. If the artery arises by a separate trunk from the internal iliac, it accompanies the sciatic, though external to it, and leaves the pelvis between the pyriformis and coccygeus. At the back of the pelvis it winds over the spine of the ischium, and enters the perinæum. (See p. 452.)

In the pelvic part of its course the artery gives some unimportant branches, and frequently the middle hæmorrhoidal branch arises from it.

*Peculiarities.*—The pudic artery is sometimes smaller than usual, and fails to supply some of its ordinary perinæal branches, especially the terminal that are required by the penis. In those cases the deficient branches are derived from an artery, *accessory pudic* (Quain), which takes origin mostly from the trunk of the pudic inside the pelvis, and courses forwards on the side of the bladder,

gin from  
epigas-  
tric,  
or iliac,  
or from  
both.

From  
external  
iliac.

Fre-  
quency  
of the  
different  
origins.

Sciatic  
artery

in the  
pelvis,

and out-  
side it.

Pudic  
artery in  
the pel-  
vis.

Some  
small  
offsets.

When  
smaller  
than  
usual,  
an acces-  
sory  
branch  
comes  
from  
internal  
iliac.

and the upper part of the prostate gland, to leave the pelvis below the pubic arch. It furnishes branches to supply the place of those that are wanting.

Branches in the female.

The branches of the internal iliac artery that are peculiar to the female are two, the uterine and vaginal.

Uterine artery

6. The *uterine artery* passes inwards between the layers of the broad ligament, to the neck of the uterus. At that part the vessel changes its direction, and ascends along the side of the uterus to the fundus, where it anastomoses with the ovarian artery (spermatic) of the aorta. Numerous branches enter the substance of the uterus, ramifying in it, and anastomose with those of the opposite side. This artery and its branches are remarkable for their tortuous condition.

supplies uterus.

Offsets to vagina,

a. At the neck of the uterus some small twigs are supplied to the vagina and the bladder; and the special vaginal artery may arise from it at that spot.

and the broad ligament.

b. *Branches in the broad ligament.*—One branch accompanies the round ligament into the inguinal canal and anastomoses with a branch of the epigastric. Another extends on the Fallopian tube, and divides into long branches that reach the end. And a third offset, according to J. Weber, is distributed to the ovary.

Vaginal artery.

7. The *vaginal artery* seldom arises separately from the internal iliac: combined with the preceding, or with the branch to the rectum, this artery extends to the vagina, and ramifies in its wall as low as the outer orifice.

Branches of the aorta.

*Other arteries in the pelvis.*—The remaining arteries in the pelvis, that are not derived from the internal iliac, are the ovarian, superior hæmorrhoidal, and middle sacral.

Ovarian artery.

The *ovarian artery* has been described in part with the branches of the aorta, and has been traced to the pelvis (p. 567.). After passing the brim of the pelvis it becomes tortuous, and enters the broad ligament to be distributed to the ovary: in the ligament there is a free anastomosis between the ovarian and uterine arteries.

Superior hæmorrhoidal.

The *superior hæmorrhoidal artery* is the continuation of the trunk of the inferior mesenteric behind the rectum, and divides into two branches opposite the middle of the sacrum. From the point of the division of the trunk these branches are continued along the rectum, one on each side, to the lower part of the gut, where they anastomose with



the other vessels, viz. the middle and inferior hæmorrhoidal arteries.

The *middle sacral artery*, a small branch from the bifurcation of the aorta, descends along the middle line of the body, over the last lumbar vertebra, the sacrum, and the coccyx, and terminates at the lower part of the spinal column, by anastomosing with the lateral sacral arteries. Middle sacral, which

In its course the artery gives small branches laterally, opposite each vertebral element of the sacrum, to anastomose with the lateral sacral arteries, and supply the nerves, and the bones with their periosteum. Sometimes a small branch is furnished by it to the lower end of the rectum, which takes the place of the middle hæmorrhoidal artery. has these offsets.

The INTERNAL ILIAC VEIN receives the blood from the wall of the pelvis, and the pelvic viscera, by branches corresponding for the most part to those of the arteries. The vein is a short and thick trunk, which is situate at first on the inner side of the internal iliac artery; but as it ascends to join with the external iliac it passes behind, and on the right side reaches even the outer aspect of its companion vessel. Veins uniting in this trunk; position to its artery.

Some of the *branches* that form the trunk of the internal iliac vein, viz. the gluteal, obturator, and sciatic, have the same anatomy as the arteries; but the following branches, the pudic and dorsal of the penis, the vesical and hæmorrhoidal, the uterine and vaginal, have some peculiarities. Its branches that are peculiar are

The *pudic vein* receives roots corresponding to the branches of the artery in the perinæum, but not those corresponding to the offsets of the artery on the dorsum of the penis. Its hæmorrhoidal branch commences in a large plexus around the lower end of the rectum (plexus hæmorrhoidalis) with which the superior hæmorrhoidal vein communicates. pudic vein,

The *dorsal vein* of the penis receives vessels from the body of the penis, viz. the corpora cavernosa and corpus spongiosum, pierces the triangular ligament of the urethra, and divides into two, a right and a left branch, which enter a plexus around the membranous part of the urethra and the prostate. dorsal vein of penis,

The *vesical veins* commence in a plexus about the lower vesical,

part of the bladder, and anastomose with the prostatic and hæmorrhoidal veins.

uterine,  
and

The *uterine veins* are numerous, and form a plexus in and by the side of the uterus. This plexus inosculates above with the ovarian plexus, and below with one on the vagina.

vaginal  
veins.

The *vaginal veins* also surround the vagina with a large vascular plexus.

Parietal  
veins.

*Parietal veins of the pelvis.*—The other veins of the wall of the pelvis, viz. the ilio lumbar, lateral sacral, and middle sacral, open into the common iliac vein.

Dissec-  
tion of  
the  
nerves  
of the  
pelvis

*Dissection.*—To dissect the nerves of the pelvis it will be necessary to detach the urethra from the arch of the pubes, and to cut through on the right side the recto-vesical fascia and the levator ani, together with the visceral arteries, in order that the viscera may be drawn from the side of the pelvis. If the bladder is distended let the air escape from it.

sacral  
and coc-  
cygeal,

By means of this dissection the sacral nerves will be seen as they issue from the sacral foramina; and the dissector should follow the first four into the sacral plexus, as well as some branches from the fourth to the viscera. A branch of nerve, superior gluteal, is to be shown arising from the lumbo-sacral cord, as this passes to the sacral plexus. The last sacral and the coccygeal nerve are of small size, and will be found coming through the coccygeus muscle close to the coccyx; these are to be dissected with care, and the student will best find them by tracing connecting filaments that pass from one to another, beginning above with the offset from the fourth nerve.

and sym-  
pathetic.

At the lower part of the rectum, bladder, and vagina is a large plexus of the sympathetic, the pelvic plexus, which sends offsets to the viscera along the arteries. This plexus is generally destroyed in this stage of the dissection; but if it should remain the student may trace the offsets from it, and the communicating branches with the spinal nerves.

Sacral  
nerves  
are five;

*SPINAL SACRAL NERVES.*—The anterior primary branches of the sacral nerves are five in number, and decrease suddenly in size from above downwards; for whilst the first two are large trunks, the last two are small and slender. Issuing by the apertures in the front of the sacrum (the fifth nerve excepted), the nerves receive short filaments of communication from the gangliated cord of the sympathetic. The

those

three first nerves, and part of the fourth enter the sacral plexus, but the fifth ends on the back of the coccyx. that are peculiar are

The peculiarities of the fourth and fifth sacral, and the coccygeal nerve, may be noticed before the plexus formed by the other nerves is learnt.

The *fourth nerve* divides into two parts, as above stated: fourth, one communicates with the sacral plexus; the other distributes the following branches to the viscera and the surrounding muscles, and joins the fifth nerve. which gives

*a. The visceral branches* supply chiefly the bladder and the vagina, and communicate with the sympathetic nerve to form the pelvic plexus. Sometimes these branches come from the third sacral nerve. visceral

*b. The muscular branches* are three in number. One rather long branch enters the levator ani on its visceral aspect; another supplies the coccygeus; and the third reaches the perinæum by piercing the coccygeus muscle. (See page 442.) and muscular offsets;

The *fifth nerve* comes forwards from the lower end of the spinal canal through the coccygeus muscle. As soon as it appears in the pelvis it receives the communicating branch from the fourth nerve; it is then directed downwards in front of the coccygeus, where it is joined by the coccygeal nerve, and perforates that muscle near the tip of the coccyx, to end on the posterior surface of the bone. fifth is below apertures in sacrum, ends on coccyx.

The *coccygeal nerve* (sixth sacral), after leaving the lower end of the spinal canal, appears through the coccygeus muscle, and joins the fifth sacral nerve in the manner above stated. Coccygeal nerve.

**SACRAL PLEXUS.**—This plexus is a large flat band, in which are united the lumbo-sacral cord, the first three sacral nerves, and part of the fourth sacral nerve. It is situated on the pyriformis muscle, and beneath the sciatic and pudic branches of the internal iliac artery. From the spot where the nerves join, the plexus becomes gradually smaller towards the lower end; and, leaving the pelvis below the pyriformis, terminates in branches for the lower limb. Sacral plexus; situation and form.

Most of the *branches* of the plexus arise outside the pelvis, and are distributed to the back of the lower limb. Only two internal muscles of the pelvis (pyriformis and obturator internus) receive their nerves from the sacral plexus. Its branches to muscles inside the pelvis;

one to  
obturator,

The *nerve to the obturator internus muscle* arises from the part of the plexus resulting from the union of the lumbo-sacral with the first sacral nerve; it leaves the pelvis with the pudic artery, and winds over the spine of the ischium and through the small sacro-sciatic notch to enter the perinæal surface of the muscle.

two to  
pyriformis.

The *nerves to the pyriformis* are commonly two in number, and arise from separate parts of the plexus: they enter the muscle at its visceral aspect.

Pudic  
nerve

now  
seen  
at its  
origin.

The *pudic nerve*, like the artery of the same name, supplies the rectum, the perinæum, and the genital organs. The nerve arises at the lower part of the plexus as this is about to pass from the pelvis, and then accompanies its artery through the small sacro-sciatic notch to the perinæum. (See p. 453.)

Branches  
to the  
lower  
limb  
after.

The remaining branches of the plexus, viz., the small and great sciatic nerves, with small muscular offsets to the gemelli and quadratus femoris, are described with the lower limb.—  
See DISSECTION OF THE BUTTOCK.

Superior  
gluteal  
nerve

ends in  
gluteal  
muscles.

The *superior gluteal nerve* is a branch of the lumbo-sacral cord, and arises from it opposite the upper part of the large sacro-sciatic notch. It passes outwards above the pyriformis muscle to the back of the pelvis, where it ends chiefly in branches for the two smaller gluteal muscles.

Trace  
out the  
sympathetic.

*Dissection.*—Besides the large plexus of the sympathetic by the side of the bladder, the student will have to dissect the part of the gangliated cord that lies in front of the sacrum: its several ganglia (three or four), and their branches will come into view, on the removal of the cellular membrane.

Sympathetic  
in the pelvis.

**SYMPATHETIC NERVE.**—In the pelvis the sympathetic nerve consists of a gangliated cord on each side, and of two lateral plexuses for the supply of the viscera.

The  
gangliated  
cord

joins one  
of opposite  
side below,  
where there  
is a ganglion.

The *gangliated cord* lies on the front of the sacrum and internal to the series of apertures in that bone. It is continuous superiorly with the lumbar part of the cord by a single or double internodal piece; whilst inferiorly the cords of opposite sides converge, and are united in front of the coccyx by means of a loop, on which is situate a single median ganglion, *gang. impar*. Each cord is marked by ganglia at intervals, the number varying from three to five.

Offsets

From the ganglia branches of communication pass to the



spinal nerves, and some filaments are directed inwards in front of the sacrum. of the ganglia

The *connecting branches* are two to each ganglion, gray and white, and are very short; but, like those of the lumbar ganglia, they may enter two sacral nerves instead of one. The gray connecting cord unites the ganglion and the spinal nerve, but the white one is continued over the ganglion to the plexuses for the viscera.\* to the spinal nerves;

The *internal branches* are smaller than those of other parts of the cord, and communicate in front of the sacrum, and around the middle sacral artery, with branches from the opposite side. From the first, or two first ganglia some filaments are furnished to the hypogastric plexus; and from the terminal connecting branches and the ganglion impar, in front of the coccyx, offsets descend over that bone. to the hypogastric plexus and the viscera.

The *visceral* or *pelvic plexuses* (lateral inferior hypogastric) are two in number, a right and a left, and are continuous with the lateral prolongations of the hypogastric plexus (p. 512.) Each is situate by the side of the bladder and the rectum, or the side of the vagina in the female, and is united with offsets from the third and fourth sacral nerves, to constitute the above-named plexus. Numerous ganglia are found in the plexus, especially at the points of union of the spinal and sympathetic nerves. Plexuses of the sympathetic: situation; how formed.

From each plexus *offsets* are furnished to the viscera of the pelvis, and to the genital organs, along the branches of the internal iliac artery. These different secondary plexuses have the same name as the vessels on which they are placed; but as they may not be seen in the dissection, a mere enumeration of them will be sufficient. Offsets to the viscera of the male, viz.—

The *inferior hæmorrhoidal plexus* is an offset to the rectum from the back of the plexus, and joins the sympathetic on the superior hæmorrhoidal artery. to the rectum;

The *vesical plexus* contains large offsets, with many white fibred or spinal nerves, and passes forwards to the side, and the lower part of the bladder. It gives one plexus to the vesicula seminalis, and another to the vas deferens. to the bladder;

The *prostatic plexus* leaves the lower part of the pelvic plexus and is distributed to the substance of the prostate gland. At the to the prostate gland

\* See a Paper on the "Nerves of the Uterus," by Mr. J. S. Beck, in the *Philosophical Transactions* for 1846.

and the  
penis.

front of the prostate an offset (cavernous) is continued onwards to the dorsum of the penis, to supply the cavernous structure. On the penis the cavernous nerves join the pudic nerve.

Offsets  
in the  
female :

In the female there are the following additional plexuses, for the supply of the viscera peculiar to that sex : —

to the  
ovary ;

*Ovarian plexus.* — The principal nerves to the ovary are derived from the renal and aortic plexuses, and accompany the artery to that body ; but the uterine nerves also supply some filaments to it.

to the  
vagina ;

*Vaginal plexus.* — The nerves to the vagina are of large size, and are not plexiform, but consist in greater part of spinal nerve fibres : they end in the lower part of the tube.

and to  
the  
uterus.

The *uterine nerves* are furnished to the uterus without admixture with the spinal nerves. The nerves ascend along the side of the uterus, and are, for the most part, long slender filaments, without ganglia or communications to their termination in the substance of the viscus. Some few nerves that surround the arteries are plexiform and ganglionic.—Beck. The Fallopian tube receives its branches from the uterine nerves.

Chain of  
glands in  
pelvis ;

The *lymphatic glands* of the pelvis form a chain in front of the sacrum, and along the internal iliac artery. The efferent ducts of these bodies join the lumbar glands. Into these glands the deep lymphatics of the penis, those of the genital organs in the female, and the lymphatics of the viscera and the wall of the pelvis, are collected.

lymphatics  
entering  
them.

## SECTION V.

### ANATOMY OF THE VISCERA OF THE MALE.

*Directions.* — THE bladder and the parts at its base, viz. the vesiculæ seminales and the prostate gland, are to be taken first for examination.\*

Take out  
the vis-  
cera.

*Dissection.* — To study the form and structure of the viscera, it will be necessary to remove them from the cavity of the pelvis. For this purpose the student should carry the scalpel around the pelvic outlet, close to the osseous boundaries, so as to detach the crura of the penis from the bones, and to divide the parts connected with the end of the rectum.

\* The anatomy of the viscera of the female is contained in section 6. p. 624.

After the viscera are removed, the rectum is to be separated from the other viscera, but the bladder and the penis and urethra are to remain united. After the bladder has been distended with air, the peritoneum and the cellular membrane are to be dissected from the muscular fibres: the prostate gland and the vesiculæ seminales are to be afterwards cleaned; and the duct of the latter, and that of the vas deferens, to be followed into the gland. If any of the integument has been left on the penis and the urethra it is to be removed.

Clean  
the  
bladder  
and  
prostate.

#### THE PROSTATE GLAND AND SEMINAL VESICLES.

**PROSTATE GLAND.**—This is a firm glandular body that secretes a special fluid, and surrounds the neck of the bladder and the beginning of the urethra. Its connections with the surrounding parts have been enumerated (p. 591.).

Use and  
situation.

The gland is conical in form, with the base or larger end directed backwards, and is usually likened to a chesnut, which it much resembles. Its dimensions in different directions are the following:—Transversely at the base it measures about an inch and a half; from apex to base rather more than an inch; and in depth about three quarters of an inch or an inch: so that an incision directed obliquely downwards and outwards from the apex to the base of the gland, at its lateral part, will be the longest that can be practised in this body. Its weight is about an ounce, but in this respect it varies greatly.

Form,  
  
dimen-  
sions,

and  
weight.

The upper surface of the prostate is rounded, but a slight groove lies along the middle; and the under surface, which is larger and flatter, is marked by a median hollow that indicates the division into lateral lobes. The posterior part, or the base, is thick, and in its centre is an excavation which receives the common ejaculatory ducts.

Sur-  
faces;

and base.

Three lobes are described in the prostate, viz. a middle and two lateral, though there is little division of the glandular mass. The *lateral* lobes are similar on each side, and are separated only by the hollow on the under surface; they form the chief part of the gland, and are prolonged back, on each side, beyond the notch in the base. The *middle* lobe will be brought into view by detaching the vesiculæ semi-

Three  
lobes;

two  
lateral

and a  
central.

nales and the ejaculatory ducts from the bladder: it is a small piece of the gland between the neck of the bladder and the ejaculatory ducts, which extends transversely between the lateral lobes. Oftentimes this middle lobe is enlarged in old people, and projects upwards into the bladder, so as to interfere with the flow of the urine from that viscus, or the passage of a catheter into it.

Gland contains three tubes,

The urethra and the two common ejaculatory ducts are contained in the substance of the gland: the former is transmitted through the gland from base to apex; and the latter perforate it obliquely to terminate in the urethral canal.

Structure.

*Structure.*—On a section the gland appears reddish in colour, and is very firm to the feel, though it is lacerable. It is made up of a mass of fibrous and muscular tissue with interspersed glandular structure; and the whole is enveloped by a fibrous coat.

Fibrous case distinct from pelvic fascia.

*Fibrous covering.*—This forms a thin investment for the gland, and sends offsets into the interior. It is quite distinct from the dense capsule derived from the pelvic fascia, and is separated from that by the plexus of veins. It is said to contain many pale contractile fibre cells.

Muscular and fibrous tissue;

*Muscular tissue.*—The firm fibrous looking part of the gland consists of pale muscular fibre cells, intermixed with nucleated fibres and cellular tissue. Although interwoven with one another, the fibres are arranged in bundles that radiate from the centre to the circumference, and thus favour the splitting of the gland in that direction instead of across.—Kölliker. This arrangement will be afterwards better seen when the urethra has been opened.

How arranged.

Glands only few;

*Glandular structure.*—This element forms but about one third of the whole gland. The ducts are branched as in other glands; and when they are traced into the interior from the urethra, the final radicles will be found to be surrounded by small sessile vesicles, which open into them.

nature and ending;

on ducts are vesicles.

On the exterior of the vesicles and the ducts the blood-vessels ramify; and lining the interior of the tubes is an epithelium of the columnar kind, which becomes laminar in the vesicles. The ducts of the gland are not collected into one excretory tube, but vary in number from twelve



to twenty, and open into the prostatic part of the urethra (p. 618.). Ducts open into urethra.

*Blood-vessels.*—The *arteries* are unimportant, and are furnished by the vesical and hæmorrhoidal (p. 602.). The *veins* form a plexus around the gland, which communicates in front with the dorsal vein of the penis, and behind with a plexus of veins at the base of the bladder. In old men this vascular communication gives rise to considerable hæmorrhage when it is cut in the operation of lithotomy. Arteries. Veins form a plexus.

**VESICULÆ SEMINALES.**—These vesicles are two membranous sacs, that are supposed to serve as reservoirs for the secreted semen. They are placed on the under part of the bladder behind the prostate, and diverge from one another so as to limit laterally a triangular surface at this aspect of the viscus: their form and connections have been already described (p. 592.). Though sacculated behind, the vesicula becomes straight and somewhat narrowed in front; and at the base of the prostate it is blended with the vas deferens to form the common ejaculatory duct. Definition. Situation. Sacculated.

The vesicula seminalis consists, like the epididymis, of a tube bent into a zigzag form, so as to produce lateral sacs or pouches, which are bound together by fibrous tissue; this cellular structure will be shown by means of a cut into it. When the bends of the vesicle are undone, its formative tube, which is about the size of a quill, measures from four to six inches, and ends posteriorly in a closed extremity: connected with the tube, at intervals, are some lateral cæcal appendages. Formed of a coiled tube. Length.

*End of vas deferens.*—Opposite the vesicula the vas deferens is increased in capacity, and is rather sacculated like the contiguous vesicle; but before it joins with the tube of that body to form the common ejaculatory duct, it diminishes in size, and becomes straight. End of vas deferens.

*Structure.*—The seminal vesicle has the same number of coats, and the same in kind as the vas deferens (p. 560.). The *case* of the recto-vesical fascia, that contains the vesicles, is said (Kölliker) to contain well marked muscular fibre cells at the posterior part; and the membrane that joins them inferiorly, within the sheath, to have a similar structure. The *mucous membrane* is thrown into ridges by the bending of the tube, and presents an areolar or honeycomb Vesicle has a special and a mucous coat.

**Vas deferens same.** appearance: it is lined by a laminar epithelium. In the sacculated part of the vas deferens the mucous lining resembles in a slight degree that in the vesicula.

**How formed.** *Common seminal ducts.*—These tubes (right and left) are formed by the junction of the duct of the vesicula seminalis with the vas deferens of the same side, and convey the semen to the urethra. They begin opposite the base of the prostate, and are directed upwards and forwards through the glandular mass, and along the sides of a hollow (vesicula prostatica), to open into the urethral tube. Their length is rather less than an inch, and their course is convergent to their termination, where they are close together in the floor of the urethra (p. 618.)

**Structure.** *Structure.*—The wall of the common duct is thinner than that of the vas deferens, but it possesses similar coats.

#### THE BLADDER.

**Bladder out of the body.** After the bladder has been separated from the surrounding parts, its form, and the extent of its different regions can be more conveniently observed.

**Form.** Whilst the bladder was in the body, it was conical in shape, and rather flattened from before backwards; but now it is more circular than when in its natural position, and has lost that arched form by which it adapts itself in distension to the curve of the pelvis. If this viscus is moderately dilated, it measures about five inches in length, and about three inches across.—Hüschke. Its capacity is greatly influenced by the age and sex, and by the habits of the individual. Ordinarily the bladder holds about a pint, and as a general rule it is larger in the female than in the male.

**Coats of the bladder.** *STRUCTURE.*—A muscular and a mucous coat, with an intervening cellular layer, exist in the wall of the bladder: at parts the peritoneum may also be enumerated as a constituent of the wall. The vessels and nerves are large.

**Peritoneal.** The imperfect covering of *peritoneum* has been described (p. 587.), and has been removed.

**Muscular has two strata;** The *muscular* coat is formed of two layers of unstriped muscular fibres, viz. an external or longitudinal, and an internal or circular; there are also some special fibres connected with the ends of the ureters.

a. The *longitudinal* fibres form a continuous covering, and extend from the apex to the base: above they are connected with the urachus, and below they are attached to the upper part of the prostate gland, with the exception of an anterior fasciculus on each side, which is united to the back of the os pubis, through the anterior true ligament of the bladder. On the front and back of the bladder the muscular layer is stronger, and its fibres more vertical, than on the lateral parts. Sometimes this outer layer of fibres has been called *detrusor urinæ*, from its action in the expulsion of the urine.

external  
or longi-  
tudinal,

forms  
detrusor  
urinæ;

b. The *circular* fibres are thin, and scattered on the body of the bladder; but around the cervix they are collected into a thick bundle, which is called the *sphincter vesicæ*. In some instances the fibres are hypertrophied, and project into the interior of the organ, forming the fasciculated bladder; and in other bodies the mucous coat may be forced outwards here and there, between the fibres, in the form of sacs, producing the sacculated bladder.

internal  
or circu-  
lar gives  
rise to  
sphinc-  
ter.

c. The third set of muscular fibres is continued from the openings of the ureters to the prostate gland, and will be seen when the bladder is opened.

Other  
muscular  
fibres.

*Cellular coat.*—This stratum is placed between the muscular and mucous layers, and is enumerated amongst the coats of the bladder; it is composed of areolar and elastic tissues as in other hollow viscera, and in it the blood-vessels ramify.

Cellular  
coat.

*Dissection.*—The bladder is now to be opened by an incision down the front; and the same cut is to be continued along the upper part of the prostate gland.

Open  
the  
bladder.

The *mucous membrane* of the bladder is continuous posteriorly with that lining the ureters, and anteriorly with that of the urethra. It is very slightly united to the muscular layer in consequence of the intervention of the submucous stratum, and is thrown into numerous folds, in the flaccid state of the viscus, except over a small triangular surface behind the opening into the urethra. The membrane is soft and smooth to the feel, and of a pale rose colour in the healthy state. Its surface is studded with small mucous follicles, particularly towards the neck of the bladder. A *spheroidal* epithelium covers the surface.

Mucous  
coat

has folds

except  
on one  
spot.

Follicles.  
A Epithe-  
lium.

*Interior of the bladder.*—Within the bladder the following

Interior

of the bladder. parts are to be remarked, viz., the orifices of the ureters and urethra, the triangular space, and the muscles of the ureters.

Opening of urethra with its uvula. *Orifices.* — At the lower and anterior part of the bladder is the orifice of the urethra, surrounded by the prostate gland. The mucous membrane presents here some longitudinal folds, and the aperture is partly closed by a small prominence below, *uvula vesicæ*, occasioned by a thickening of the submucous tissue. This eminence is placed in front of the middle lobe of the prostate, and from its anterior part a slight ridge is continued to the floor of the urethra.

Openings of the ureters. About an inch and a half behind the orifice of the urethra, and rather more than that distance apart, are the two narrow openings of the ureters. These excretory tubes for the urine perforate the wall of the bladder obliquely, lying in it for the distance of nearly an inch, and therefore the reflux of fluid through them towards the kidney is prevented, as the bladder is distended: they terminate on each side by a contracted slit-like opening in the centre of a prominence.

Trigone of the bladder; how bounded; part corresponding externally. *Triangular surface.* — Immediately behind the orifice of the urethra is a smooth triangularly-shaped part of the bladder, which is named *trigone* (*trigonum vesicæ*). Its apex reaches the prostate, and its base the ureters; or its boundaries may be marked out by a line on each side from the urethra to the ureter, and by a transverse one behind between the ureters. This space corresponds to the interval at the base of the bladder, between the prostate in front and the vesiculæ and vasa deferentia on the sides; and over it the mucous coat is closely united to the fibrous and muscular, so as to prevent the accidental folds found in the other parts of the empty bladder.

To expose muscles of ureters. *Dissection.* — The muscles of the ureters will come into view on the removal of the mucous membrane, along a line from the urethra to the opening of the ureter of each side: the fibres are best marked in a muscular bladder.

These muscles pass from ureters to the prostate. The *muscles of the ureters* are “two strong fleshy columns, which descend from the orifices of the ureters towards the orifice of the bladder,” where they become blended into one. “Where these columns unite, they are most fleshy, and their fibres are more intricate; then directing their course towards the lower and backmost part of the prostate, they degenerate



into tendon, and are inserted into the portion called the third lobe of the prostate.”\*

*Blood-vessels and nerves.*—The source of the vesical *arteries*, and *Arteries*; the termination of the *veins* are before detailed (pp. 601. 605.). *veins*; In the bladder the vessels are disposed in greatest number about its base and neck. Most of the *nerves* that are distributed to the *nerves*. bladder, though supplied from the pelvic plexus of the sympathetic (p. 609.), are derived directly from the spinal nerves.

#### THE URETHRA AND PENIS.

URETHRA. — The tube of the urethra extends from the neck of the bladder to the end of the penis, and has an <sup>Extent and</sup> length; average length of about eight inches. In that extent the canal is supported by the prostate, by the spongy structure of the penis, and by muscular fibre, so that it does not require, so to say, a thick continuous muscular coat as in <sup>no special</sup> coat. many other excretory tubes. The size of the urethra varies at different spots, and the tube is divided, as before said <sup>Division into</sup> parts. (p. 592.), into a prostatic, a membranous, and a spongy part.

*Dissection.*—To open the urethra, let the incision through the upper part of the prostate be continued onwards to the <sup>How to</sup> open the urethra. extremity of the penis, so as to divide the corpus cavernosum of that body rather on one side of the middle line, and to leave uncut the septum in it.

The *prostatic* part is nearer the upper than the lower aspect of the gland that surrounds it, and lies at first above the middle lobe of the prostate. It is about one inch and a quarter in length, and is altogether the widest and most extensible division of the urethral canal. The form of this <sup>Prostatic part.</sup> part of the tube is spindle-shaped, for it is larger in the middle than at either end. Its transverse measurement, at the neck of the bladder, is about a quarter of an inch; at its centre a line or two more; and at the front rather less than at the back. <sup>Dimen- sions and shape;</sup>

On the floor of the passage, at the neck of the bladder, is the eminence of the uvula vesicæ. In front of this is a <sup>diamete- ter.</sup> central longitudinal ridge of the mucous lining, about three <sup>On the floor is a crest.</sup>

\* See a Paper by Sir C. Bell, in the *Med.-Chir. Transactions*, vol. iii.: “Account of the Muscles of the Ureters.”

quarters of an inch in length and larger behind than before, which is prolonged anteriorly towards the membranous part of the canal, and is named *crest* of the urethra (*veru montanum, caput galinaginis*); it is formed, like the uvula, by a thickening of the submucous tissue. In the central fold or crest of the mucous membrane, near its posterior extremity, is a slight hollow named *vesicula prostatica*, or *sinus pocularis*.

In the crest is a pouch.

Vesicula projects into the prostate,

and in it are the ejaculatory ducts.

Prostatic sinuses also in floor.

Membranous part.

Dimensions.

Parts around.

Spongy part.

Dimensions.

The depression in the mucous fold, or the *vesicula prostatica*, is a cæcal appendage to the urethral canal, and is directed backwards and downwards in the substance of the prostate, for the distance of a quarter of an inch or rather more, passing beneath the middle and between the lateral lobes; its orifice in the urethra is about a line wide, and its closed extremity is dilated. In its wall, on each side, is contained the common ejaculatory duct, which opens by a narrow slit on or within the free margin of the mouth of the sac. Small glands likewise open on the surface of the mucous membrane lining it. Some bristles should be introduced into the ejaculatory ducts, to render evident their position and apertures.

On each side of the central ridge or crest is an excavation of the glandular substance, named the *prostatic sinus*. Into this hollow the ducts of the lateral lobes of the prostate open; whilst the apertures of those of the middle lobe are seen at the posterior part of the central ridge, behind the hollow in it.

The *membranous part* of the urethra is nearly an inch in length, and intervenes between the apex of the prostate gland and the bulb of the corpus spongiosum urethræ. This is the narrowest portion of the whole canal, with the exception of the orifice, and measures rather less than a quarter of an inch. It is the weakest of the three divisions of the canal, and is supported only by a thin stratum of erectile tissue, by some vessels, and by the compressor urethræ muscle.

The *spongy part* includes the rest of the urethra, viz. to the end of the penis. It is about five inches in length, and its strength depends upon an enveloping material, named corpus spongiosum urethræ. The average size of the canal is about a quarter of an inch in diameter, though at the

vertical slit (meatus urinarius), by which it terminates on the glans penis, the tube is smaller than at any other part of the urethra. Two dilatations exist in the floor of the spongy portion:—one is contained in the bulb or bulbous part of the urethra, and is named *sinus* of the bulb; the other is situate in the glans penis, and has been called *fossa navicularis* from its shape. Two dilatations: one in bulb, one in glans.

*Mucous lining of the urethra.*—The mucous membrane of the urethra is continued into the bladder, as well as into the ducts opening into the canal, and joins in front the tegumentary covering of the glans penis. It is of a reddish colour; colour in the spongy and membranous portions, but in the prostate it becomes whiter. In the spongy part it is thrown into longitudinal folds during the contracted state of the penis. Its surface is studded with follicles, and with the apertures of mucous glands; and is provided with papillæ towards the external orifice. Its *epithelial* covering is of the columnar kind, but near the meatus externus this becomes laminar. Extent; folds; glands; epithelium.

Some small pouches or *lacunæ* are seen in the interior of the canal, chiefly along the floor, as far back as the prostate, and have their apertures turned towards the outer orifice of the urethra. One of these is larger than the rest, *lacuna magna*, and is placed generally on the upper aspect or roof of the urethra, opposite the fossa navicularis. The ducts of the prostate and of Cowper's glands open on the mucous membrane: the former have been described; the latter are two in number, and terminate, one on each side, on the floor of the urethra near the front of the bulb, but in the ordinary examination they are seldom to be recognised. Lacunæ. One larger than the rest. Ducts of glands of Cowper.

*Submucous tissue.*—Beneath the mucous lining of the urethra is a stratum of contractile fibre-cells, mixed with elastic and fibrous tissues: this structure differs in its characters along the canal. It is most developed in the prostate, where it forms two strata: an internal one of longitudinal fibres, forming the projection of the crest; and an external one of circular fibres. In the membranous portion of the canal this fibro-muscular structure is less abundant, and seems to be limited to a longitudinal layer, the place of circular being supplied by the fibres of the constrictor urethræ. In the spongy part the submucous structure is richer in and Submucous tissue; nature; arrangement in prostate, in membranous,

spongy  
parts.

fibrous than in muscular elements; and the latter are only longitudinal in direction.

Erectile  
tissue  
through-  
out.

In the prostatic and membranous divisions of the urethra there is, in addition, a thin enveloping layer of vascular or erectile tissue, that is continued backwards from the corpus spongiosum urethræ to the neck of the bladder.

Penis  
formed  
of two  
vascular  
erectile  
bodies.

STRUCTURE OF THE PENIS.—The form and the connections of the penis having been described at page 593., it remains now to notice the tissues of which it is composed. The section already made through the penis shows this body to be made up of two masses of spongy and vascular tissue, incased in fibrous membranes—one constituting the corpora cavernosa, the other the corpus spongiosum urethræ.

Cavern-  
ous ma-  
terial;  
the  
struc-  
tures of  
which it  
consists.

*Corpora cavernosa.*—Each corpus cavernosum is constructed of a firm fibrous tunic, that encloses a cavernous or trabecular structure, and contains a plexus of vessels in the intervals of the spongy mass. An incomplete median septum exists along the body of the penis between the corpora cavernosa.

A fibrous  
case

that  
sends in  
process-  
es, viz.

The fibrous case of the corpus cavernosum is a white, strong, elastic covering, from half a line to a line in thickness. Along the middle line of the penis a septal process is sent inwards from it; and numerous other finer bands or trabeculæ of the spongy structure are connected with its inner surface. It is formed of white shining fibres that are mostly disposed longitudinally.

One  
septal  
piece,

which is  
imper-  
fect,

The septal process extends along the body of the penis, and is thicker and more perfect behind than in front. At the point of junction of the crura of the penis, this partition separates the enclosed cavity of the organ into two parts; but as it reaches forwards it becomes less strong, and is pierced by elongated apertures, which give it the appearance of a comb, whence the name *septum pectiniforme*. Through the intervals in the septum the vascular tissue of one corpus cavernosum communicates with that of the other.

and nu-  
merous  
bands  
and  
cords to  
form a  
network.

The cavernous or trabecular structure is a network of fibrous cords, that fills the interior of the corpora cavernosa. The fibrous processes are thinner towards the centre than at the circumference of the fibrous case; and the areolar spaces are larger in the centre and at the fore part of the contained cavity, than at the circumference or in the crura of the



penis. In addition to white fibrous tissue, the trabeculæ contain elastic fibres and muscular fibre cells. — Müller. The cellular structure of the penis may be demonstrated by sections of that body after it has been distended with air and dried. In the cords some pale fibres.

*Blood-vessels.* — The blood-vessels of the penis are large in size, and serve to nourish as well as minister to the function of the organ. Having entered the cavernous mass, they ramify in the interstices of the trabecular structure, and produce the erectile tissue. Vessels are erectile ;

The *arteries* of the corpora cavernosa are offsets of the pudic, both at the root and along the body of the penis. Entering the cavernous structure, they divide into branches, which ramify in the trabeculæ, becoming finer and finer, until they cease in one of the two following ways: — The greater number of the vessels terminate in capillaries, as in other parts; but Valentin states that some of the smallest arterial branches open by large orifices into the veins in the intertrabecular spaces, without the intervention of capillaries. Others of the terminal twigs end in tufts of short, slightly curled vessels — the *helicine* arteries of Müller, which project into the intertrabecular spaces, and become imbedded in the coat of the thin veins: these twisted vascular bodies have dilated cæcal extremities, and do not communicate with the veins. The *helicine* arteries exist in greatest number at the posterior part of each corpus cavernosum. Source of the arteries. Termination in capillaries. in dilated veins, or as the helicine arteries.

The *veins* fill the interspaces of the areolar structure, and anastomose freely together to form venous plexuses. In these spaces the walls of the veins are very thin, because they receive support from the surrounding fibrous structure. Into the large radicles of the veins the capillaries pour their contents; and the erectile condition of the corpus cavernosum is produced by the distension of those receptacles. By means of the apertures in the septum the veins of opposite sides communicate freely. Veins are dilated and form plexuses.

Most of the veins of the corpus cavernosum issue along the upper and under aspects of the penis, to end in the dorsal vein; but some escape near the roots of the body, and join the pudic vein and the prostatic plexus. Ending of the veins.

*Corpus spongiosum urethræ.* — This constituent part of Spongy

material of the penis ; the penis surrounds the urethra, and forms alone the bulb and the glans penis (p. 594.). The urethra is not enveloped equally on all sides by this tissue, for, at the bulb, only a thin stratum is above the canal. Posteriorly an offset of the corpus spongiosum is continued beyond the bulb, around the urethra.

Its structure like cavernous.

*Structure.*—The tissue of the corpus spongiosum is similar to that of the corpus cavernosum: thus it consists of a fibrous tunic, enclosing a trabecular structure, and has a plexiform arrangement of the blood-vessels.

The fibrous case.

The fibrous covering is less dense and strong than in the corpora cavernosa. A piece projects inwards from it in the middle line, opposite the bulb, which reaches forwards a short distance, and assists in dividing that body into two lobes. The trabecular bands are much finer, and more uniform in size, than those of the corpora cavernosa.

Blood-vessels likewise erectile,

*Blood-vessels.*—The terminal arrangement of the blood-vessels in the erectile structure of the corpus spongiosum is almost identical with that in the corpora cavernosa; but the helicine terminations of the arteries are absent from the glans penis, where the veins form a very close and regular plexus.

and helicine.

Source of arteries.

The *arteries* are derived from the pudic on each side; they are the artery of the bulb, and offsets from the dorsal artery, and enter the spongy structure—the first behind, and the latter in front. Kobelt describes another branch to the bulb, at the upper aspect.

Termination of the veins.

Most of the *veins*, including those of the glans, end in the large dorsal vein of the penis, and some communicate with those of the cavernous body; others issue from the bulb, and terminate in the pudic vein and the prostatic plexus.

Nerves.

*Nerves and lymphatics.*—The *nerves* of the penis are large and are furnished both by the spinal and sympathetic nerves (pp. 453—609.): on the bulb of the urethra and the glans penis, they end in Pacinian bodies.—Fick. The superficial *lymphatics* join the inguinal glands; the deep accompany the veins beneath the arch of the pubes, to end in the glands in the pelvis.

Lymphatics.

## THE RECTUM.

Rectum

The lower end of the large intestine, that is contained in

the pelvis, is not sacculated like the colon, but is smooth on <sup>is</sup> the surface. <sup>smooth.</sup>

*Dissection.*—The rectum is to be washed out, and then <sup>To pre-</sup> distended with air; and the peritoneum and the loose cellu- <sup>pare the</sup> lar membrane are to be removed from it. <sup>gut.</sup>

The *rectum* is about eight inches in length, and its <sup>Length;</sup> average diameter is that of the sigmoid flexure of the colon. Its size is uniform till towards the lower extremity, where it <sup>dimen-</sup> is dilated, particularly in old people, but at the aperture of <sup>sions.</sup> termination in the anus the gut is smaller than in any other part of its extent. The longitudinal bands of the colon are absent from this portion of the alimentary canal, and the fibres are spread over the surface.

*Structure.*—The rectum, like the rest of the large intestine, contains in its wall a peritoneal, a muscular, a <sup>Same</sup> mucous, and a submucous stratum. In it the muscular and <sup>coats as</sup> the mucous layers have certain peculiarities that serve to <sup>in the</sup> distinguish this from other parts of the intestinal tube. <sup>rest of</sup> <sup>the in-</sup> <sup>testine.</sup>

The *peritoneum* forms but an incomplete covering, and its <sup>Perito-</sup> arrangement is referred to in the description of the connec- <sup>neum.</sup> tions of the pelvic viscera (p. 587.).

The *muscular* coat consists of two planes of fibres, as in <sup>Muscu-</sup> the œsophagus, viz. a superficial or longitudinal, and a deep <sup>lar coat</sup> or circular. These fibres belong to the pale or unstriped kind, but in the internal sphincter some striped fibres may be present.

The *longitudinal* fibres are continuous with those in the <sup>has lon-</sup> bands on the colon, but are here diffused to form a stratum <sup>gitudinal</sup> around the gut.

The *circular* fibres describe arches along the intestine, and <sup>and cir-</sup> become thicker and stronger towards the lower extremity, <sup>cular</sup> where they are collected into the band of the internal <sup>fibres.</sup> sphincter muscle.

The *mucous* coat is more moveable than that in the colon, <sup>Mucous</sup> and resembles in this respect the lining of the œsophagus; <sup>coat</sup> it is also thicker and more vascular than that of the rest of <sup>thick and</sup> the large intestine. When the bowel is contracted the <sup>vascular.</sup> mucous lining is thrown into numerous accidental folds, <sup>Folds in</sup> some of which near the anus are longitudinal. But there <sup>it:</sup> are other three or four permanent folds, described by Mr. <sup>some</sup> Houston, which are about half an inch in width, and contain <sup>are per-</sup> <sup>manent.</sup>

some of the circular fibres of the gut.\* The most constant of these is about three inches from the anus, on the front of the rectum, opposite the base of the bladder; another is found on the right side of the intestine near the top; and the third is on the left side, midway between the other two: occasionally there is a fourth on the back of the rectum, about an inch from the anus. These folds are not well seen unless the gut has been hardened in spirit, whilst it is in its natural condition in the pelvis.

Struc-  
ture;

The mucous membrane has the same general structure as in the colon, but towards the anus the secretory apparatus gradually disappears.

Arteries.

*Blood-vessels.*—The *arteries* are supplied from three different sources: they are, superior hæmorrhoidal, from the inferior mesenteric; middle hæmorrhoidal, from the internal iliac artery; and inferior hæmorrhoidal, from the internal pudic. The *veins* are deficient in valves, and communicate freely around the lower end of the gut. Above, they join the inferior mesenteric vein, and, through it, reach the vena portæ; and, posteriorly, they pour some blood into the internal iliac vein by branches corresponding to the middle hæmorrhoidal artery.

Veins  
are with-  
out  
valves.

Nerves;

*Nerves and lymphatics.*—The nerves for the intestine are obtained from the sympathetic, and those for the sphincter, from the spinal system. The lymphatics terminate in the chain of glands on the sacrum.

lymph-  
atics.

## SECTION VI.

### ANATOMY OF THE VISCERA OF THE FEMALE.

Viscera  
in the  
pelvis.

THE viscera of the female pelvis consist of those common to both sexes, viz. the bladder and the urethra, with the rectum; and of those that are special to the female, viz. the organs of generation.

To re-  
move the  
viscera

*Dissection.*—The contents of the pelvis are to be removed together with the genital organs. In this proceeding, the student is to keep the scalpel close to the osseous boundary of the pelvic outlet, to avoid the end of the rectum, and the crura of the clitoris that are connected to the bone. After

\* Vol. v. of the *Dublin Hospital Reports*, "Observations on the Mucous Membrane of the Rectum."



the parts referred to are taken from the body, the rectum is to be detached from the uterus and the vagina, but the rest of the viscera may remain united until the genital organs have been examined. The bladder may be moderately distended, and the cellular membrane and the vessels are to be removed from the viscera.

## ORGANS OF GENERATION.

The generative organs of the female are classed into external and internal, from their position with respect to the pelvis.

The external or genital organs consist of the following parts:—the mons Veneris and the external labia, the clitoris and the internal labia, and the vestibule with the meatus urinarius. Within the external labia is the aperture of the vagina, with the hymen or the remnant of it. Sometimes the term vulva or pudendum is applied to these parts as a whole.

*Mons Veneris and labia pudendi.*—In front of the os pubis the integument is covered with hair, and is raised into a slight eminence, — *mons Veneris*, by a layer of subjacent fat. Extending downwards from the prominence mentioned, are two folds of integument, the *labia pudendi* (labia majora), which correspond to the scrotum in the male. Above and below, the labia are united, the points of junction being named commissures, but between them is an interval called *rima*. The labia decrease in thickness inferiorly; they are covered externally with a few hairs, but are lined internally with a mucous membrane provided with follicles and sebaceous glands. In them is a dartoid tissue resembling that in the male scrotum. Within the lower commissure of the labia is a small thin transverse fold of integuments named *fourchette*, or *frænulum*; and between this fold and the lower commissure is the interval of the *fossa navicularis*.

*Clitoris and nymphæ.*—Beneath the upper commissure of the labia majora is the projection of the clitoris, with the nymphæ or smaller labia descending from it.

*Dissection.*—To see the clitoris, the integument forming the upper commissure must be removed, and, after the body of the organ has been laid bare, the crura are to be followed outwards one to each side.

It is like the penis ; The clitoris is a small erectile body, and is the homologue of the penis ; it has the same anatomy as that organ, with the exception that the urethra and the spongy enveloping substance are not present below it. Its anterior extremity is terminated by a rounded part or *glans*, and is covered by a fold of the skin, corresponding to the prepuce of the male, which is provided with sebaceous glands. In structure this organ resembles the penis in the following particulars : — it consists of corpora cavernosa, which are attached by crura (one on each side) to the rami of the ischium and pubes and are then blended to form one body, with an imperfect pectiniform septum ; and further, it possesses a corpus spongiosum, but this structure is limited to the glans clitoridis, that it forms. In the interior of both constituent bodies is an erectile tissue, like that of the male (p. 621.). The *nymphæ* (labia minora) are two folds of mucous membrane that descend from the end of the clitoris, one on each side of the orifice of the vagina : they are continuous above with the preputial covering of the clitoris, and extend down about one inch and a half. The inner surface is continuous with the lining of the vestibular space and the vagina ; and the outer, with the covering of the external labium. Blood-vessels are contained in each fold.

*Vestibule and orifice of the urethra.* — Within the nymphæ, between the clitoris above and the vagina below, is an angular interval, about one inch and a half deep, which is called the *vestibule*. In the middle line of the vestibular space is the round orifice of the urethra, which is contained in an eminence about one inch below the clitoris, and near the aperture of the vagina.

*Orifice of the vagina and the hymen.* — The aperture of the vagina is close below the meatus urinarius, and varies much in size. In the child and in the virgin it is partly closed below by a thin semilunar fold of mucous membrane named the *hymen*. After the destruction of the membrane, small irregularly-shaped projections, *carunculæ myrtiformes*, exist around the opening of the vagina.

The internal generative organs are the uterus and the vagina, and the ovaries with the Fallopian tubes.

*Dissection.* — The viscera are now to be separated, so that the bladder and the urethra may be together, and the vagina

and the uterus remain united. The bladder is to be set aside for subsequent use, since the other organs may first be learnt. The surface of the vagina, and that of the lower part of the uterus should be cleaned, but the peritoneal investment of the latter is to be left untouched for the present.

## THE VAGINA.

The vagina is a dilatable tube, that is connected with the uterus at one end, and terminates in the vulva at the other. It has a curved course between the two points mentioned: and the anterior and posterior surfaces of the tube are not equal in length, for whilst the former measures about four inches, the latter is about five or six in extent.

In its position in the body the vagina is flattened from above downwards, so that the opposite surfaces may be in contact, but the upper end is rounded where it is joined to the uterus. Its size varies at different spots: thus the external orifice which is surrounded by the constrictor vaginæ muscle is the narrowest part, the middle portion is the largest, and the upper end is intermediate in dimensions between the other two.

After the vagina has been laid open by an incision along the upper wall, the position of the uterus in that wall, instead of at the extremity, may be remarked; and further, the tube can be seen to extend higher on the posterior than the anterior aspect of the cervix uteri. On the inner surface, towards the lower part, is a slight longitudinal ridge both in front and behind, named *columns* of the vagina. Before the tissue of the vagina has been distended, other transverse ridges or *rugæ* may be seen passing between the columns.

The wall of the vagina is thicker anteriorly, where the urethra is situate, than at any other part of the canal.

*Structure.*—The vaginal wall is formed by a spongy erectile tissue; this is covered externally by a dilatable and vascular fibro-cellular layer, and lined internally by mucous membrane. At its lower end the tube is surrounded by a band of the fibres of the sphincter vaginæ muscle (p. 456.).

The *erectile* tissue is most abundant at the lower part of the vagina, where it gives the greater thickness to the wall.

Two masses of the erectile tissue, one on each side of the

semi-  
bulbs,

opening of the vagina, have been described as the *semi-bulbs* by Taylor, and as the *bulbi vestibuli* by Kobelt. These are elongated masses of plexiform veins, about an inch in length, which are enclosed in fibrous membrane, and are situate one on each side of the vestibule, where they are covered on the outer side by the constrictor vaginae. At its upper part each is pointed, is continued to the clitoris, and communicates with the vessels of that body; whilst at the posterior rounded part it joins the venous plexus of the vagina. These bodies are supposed by Kobelt to be the homologue of the bulb of the corpus spongiosum urethrae in the male; but in the female this corresponding part is split, instead of forming one piece in the middle line, and each lateral half is thrust aside towards the crus clitoridis by the aperture of the vagina.

which  
corre-  
spond to  
the bulb  
of the  
male.

Mucous  
mem-  
brane  
of the  
vagina.

The *mucous membrane* is continued through the lower aperture, over the vessels of the nymphæ, which it encloses, to join the integument on the labia majora; and through the os uteri, at the opposite end, to the interior of the uterus. Many muciparous glands and follicles abound on the surface, but these are in greatest abundance at the upper part. A laminar *epithelium* gives a lining to the membrane.

Muscu-  
lar stratum.

Beneath the mucous membrane is a stratum of contractile fibre cells; these are arranged for the most part in a circular direction, but some have a longitudinal course. These are largest during pregnancy, or in those who have borne children.—Kölliker.

Arteries.

Veins  
are  
plexi-  
form.

*Blood-vessels and nerves.*—The *arteries* are derived from the visceral branches of the internal iliac. The *veins*, corresponding to the arteries, form a plexus around the vagina, as well as in the external or genital organs, and open into the internal iliac vein. For a description of the nerves see page 610.

Two  
glands  
analo-  
gous to  
Cow-  
per's.

*Glands of Bartholine.*—On the outer part of the vagina, near the aperture at the lower end, are two small yellowish glandular bodies, one on each side, that are homologous with Cowper's glands in the male. Each is about the size of a small bean; it is provided with a duct, that is directed forwards to open on the inner aspect of the corresponding nymphæ.



## THE UTERUS.

The uterus, or the womb is formed chiefly of unstriped muscular fibres. Its office is to receive and retain for a fixed period the developing ovum. Definition;

This viscus, in the virgin state, is pear-shaped, or rather triangular in consequence of the body being flattened, and presents inferiorly a rounded narrow part or neck. Deviations from the standard shape will be found in this organ in the infant, in which the neck is larger than the body; and in that of the aged female, in whom there is little separation between the same two parts. form;  
how changed.

Commonly the uterus measures about three inches in length, two in breadth at the upper part, and an inch in greatest thickness. Its weight varies from an ounce to an ounce and a half. But after gestation its size and volume always exceed the specification here made of them. Dimensions.

The *upper* end is convex, and is covered by peritoneum: the term *fundus* is applied to the part of the organ above the attachment of the Fallopian tube. The *lower* end is small and rounded, and in it is a transverse aperture of communication between the uterus and the vagina, named *os uteri* (*os tinæ*), whose margins or lips (*labia*) are smooth, and anterior and posterior in situation, but the hinder one is the longest. Towards the lower part the uterus is constricted, and this diminished portion is called the neck of the uterus (*cervix uteri*); it is surrounded by the vagina, and is covered by this to a greater extent behind than in front. It is about half an inch in length, and gradually tapers towards the extremity. The *body*, or the intervening part of the uterus, is more convex posteriorly than anteriorly, and decreases in size down to the neck. It is covered on both aspects by the peritoneum, except about half an inch in front at the lower part, where it connected to the bladder. To each side, which is straight, the parts contained in the broad fold of the peritoneum are attached, viz. the Fallopian tube at the top, the round ligament rather below and before it, and the ovary and its ligament below and behind the others. Upper end.  
The lower end is small; has an opening.  
Neck;  
body;  
sides.

*Dissection.*—To examine the interior of the uterus, a cut is to be made along the anterior wall, from the fundus to the Open the uterus.

os uteri; and then enough of the tissue is to be taken away on each side of the middle line to show the contained cavity.

Its thickness.

The *thickness* of the uterine wall is greatest opposite the middle of the body, and at the centre of the fundus; but from those spots the wall becomes thinner towards the attachment of the Fallopian tubes.

In the interior

is a triangular space in the body,

which is narrowed below, and a spindle-shaped space in the neck.

In the neck are ridges or the arbor vitæ.

Uterus is a muscular organ.

There are three strata:

external,

internal,

*Interior of the uterus.*—Within the uterus is a small space, which is artificially divided into two—one of the body, another of the neck of the organ. The *space* occupying the *body* of the viscus is triangular in form, and is larger than the other. The base is at the fundus of the uterus, where it is convex towards the cavity, and the angles are prolonged towards the Fallopian tubes. The apex is directed downwards, and joins the cavity in the cervix by a narrowed circular part, *isthmus* (os uteri internum). The *space* within the *neck* terminates inferiorly at the os uteri; and above at the space within the body, as before said, but this last opening may be smaller than the one into the vagina. It is larger at the middle than at either end, being spindle-shaped, and is somewhat flattened, like the cavity of the body. Along both the anterior and the posterior wall is a longitudinal ridge, and other ridges (*rugæ*) are directed obliquely from these on each side: this appearance has been named *arbor vitæ uterinus*. In the intervals between the *rugæ* are some mucous follicles, which sometimes become filled and distended with fluid, and give rise to the *ovula* of *Naboth*.

**STRUCTURE.**—The dense wall of the uterus is composed of layers of unstriped muscular fibre, intermixed with fibro-cellular structure, and large blood-vessels. On the exterior is the peritoneum, and lining the interior is a thin mucous membrane.

The *muscular* fibres can be demonstrated at the full period of gestation to form three strata in the wall of the uterus, viz. external, internal, and middle. The *external* layer contains fibres which are mostly transverse, but at the fundus and at the sides they are oblique, and there they are more marked than along the middle of the organ. Externally the fibres converge towards the broad ligament; some are inserted into that membrane; whilst others are prolonged on the Fallopian tube, the round ligament, and the ligament of the ovary. The *internal* fibres describe circles around the

openings of the Fallopian tubes, and spread from these till they meet at the middle line of the uterus. The *middle* or intervening set of fibres are more indistinct than the others, and have a less determinate direction. and middle.

The *mucous* lining is continued into the vagina at one end of the uterus, and into the Fallopian tubes at the other. In the interior of the uterus it is thin, smooth, and adherent. Like the mucous membrane of the intestine, it possesses tubular *glands*, which may be either straight and simple, or may be twisted or branched: the apertures of these are scattered over the surface. Between the rugæ of the cervix uteri mucous *follicles* and glands are collected. The *epithelial* covering of the mucous membrane is columnar and ciliated as low as the middle of the cavity of the neck, but laminar beyond that point. Mucous lining is covered with glands. Follicles in the neck Epithelium.

The *blood-vessels* of the uterus are large and tortuous; and the veins occupy canals in the uterine substance, in which they communicate freely together. The *arteries* are furnished from the uterine and ovarian branches: the *veins* correspond with the arteries in name and number. The *nerves* are derived from the sympathetic, and are very small in proportion to the size of the uterus: they are not enlarged in pregnancy.—Beck.\* Vessels are large. Arteries; veins; nerves.

*Round ligament of the uterus.*—This firm cord supports the uterus, and is contained partly in the broad ligament, and partly in the inguinal canal (p. 478.). It is about four or five inches in length, and is attached to the upper part of the uterus close below, and anterior to the Fallopian tube. A process of the peritoneum accompanies the part of the cord in the inguinal canal, and sometimes remains pervious for a short distance. The ligament is composed of unstriped muscular fibres, derived from the uterus, together with vessels and cellular membrane. This cord ends in groin. Attachment to uterus; how formed.

#### OVARIES AND FALLOPIAN TUBES.

**OVARY.**—The ovaries are two bodies, analogous to the testes of the male; they are contained in the broad ligaments of the uterus, one in each, and at the posterior aspect. Position;

Each ovary is of an elongated form, and somewhat flat- form and colour;

\* See a Paper in the *Philosophical Transactions* for 1846.

dimen-  
sions

and  
weight.

Con-  
tec-  
tions.

tened from above down ; it is of a whitish colour, with either a smooth or a scarred surface. Its volume is variable, but in the virgin state it is about one inch and a half in length, half that size in width, and a third in thickness ; its weight is nearly a quarter of an ounce.

The ovary is connected with the broad ligament by its anterior margin, where the vessels enter it. Its outer end is rounded, and is connected with one of the fimbriæ at the mouth of the Fallopian tube ; but the inner extremity is narrowed, and is attached to the side of the uterus by a fibrous cord, the ligament of the ovary, below the level of both the Fallopian tube and the round ligament.

Glandu-  
lar in  
struc-  
ture.

*Structure.*—The ovary consists of a spongy vascular tissue or stroma, which contains small vesicles, named Graafian, and is enclosed within a fibrous tunic. The peritoneum surrounds the whole, except at the attached margin.

A fibrous  
coat sur-  
rounds  
stroma.

The special *fibrous* coat (tunica albuginea) is of some thickness and of a whitish colour, whence its name, and is adherent to the contained stroma. Sometimes a yellow spot (corpus luteum) or some fibrous cicatrices may be seen in this covering.

In the  
stroma  
are small  
vesicles.

The *Graafian vesicles* are small round transparent bodies, and are from eight to twenty in number in women who have not borne children : they vary in size from a pin's head to a pea, and are scattered through the stroma of the ovary. They are largest in size towards the circumference of the organ, and sometimes they may be seen projecting through the fibrous coat.

Size and  
number.

Coat ;

Each consists of a transparent coat, and contains a fluid. The coat of the vesicle, named *ovi-capsule*, is formed of fine fibro-cellular structure, and is connected to the stroma of the ovary by a network of blood-vessels : lining it is a layer of nucleated cells—the *membr. granulosa* of Baer. The fluid in the interior is transparent and albuminous ; and in it is suspended the minute vesicular ovum, together with molecular granules.

contents.

Shed-  
ding of a  
vesicle.

When the Graafian vesicle is matured it bursts on the surface of the ovary, and the contained ovum escapes into the Fallopian tube. After the shedding of the ovum the ruptured vesicle gives origin to a yellow substance, *corpus luteum*, which changes finally into a cicatrix.

Form-  
ation of  
corpus  
luteum.



*Blood-vessels and nerves.*—The ovarian artery pierces the ovary Artery ; at the anterior or attached border, and its branches run in zig-zag lines through the stroma. The veins of this body, after escaping veins ; from its substance, form a plexus (*pampiniform*) near the ovary, and within the fold of the broad ligament. The nerves are derived nerves. from the sympathetic on the ovarian and uterine vessels.

**FALLOPIAN TUBES.** — These tubes convey the ova from Use, the ovaries to the uterus, and correspond in their office to the vasa deferentia in the male.

The tubes are two in number, one on each side. Each is length, about four inches in length : it is cord-like, at the inner end, where it is attached to the upper part of the uterus, but and increases in size towards the outer end, and terminates in a form. wide extremity, like the mouth of a trumpet. This dilated It is di- end is fringed and named *corpus fimbriatum*, and the serra- lated ex- tions of its circumference are called fimbriæ: when the fim- and fim- briated end is floated out in water, one of the processes may briated. be seen to be connected with the outer end of the ovary. In the centre of the fimbriæ is a groove, that leads to the orifice of the Fallopian tube.

On opening the tube with care, the size of the contained Size of space, and the small aperture into the uterus can be observed. the tube Its canal varies in size at different spots;—the narrowest is least at part is at the orifice into the uterus, where it scarcely gives the end s. passage to a fine bristle; towards the outer end it increases a little, but it is again rather diminished in diameter at the outer aperture.

*Structure.* — This excretory tube has the same structure A mus- as the uterus with which it is connected, viz. a muscular cular tunic, which is covered externally by peritoneum, and lined struc- by mucous membrane. ture.

The muscular coat is formed of an external or longitudi- Fibres nal, and of an internal or circular layer; both these are con- prolong- tinuous with similar strata in the wall of the uterus. ed from

The mucous membrane forms some longitudinal folds, Mucous particularly at the outer end. At the inner extremity of coat the canal it joins the mucous lining of the uterus, but at the outer end it is continuous with the peritoneal covering. A is con- columnar ciliated *epithelium* covers the surface, as in the tinuous uterus. with pe-

The blood-vessels and nerves are furnished from those that supply Vessels. the uterus and the ovary.

## THE BLADDER, URETHRA, AND RECTUM.

**BLADDER.**—The peculiarities in the form and size of the female bladder have been noticed in the description of the connections of the viscera of the female pelvis (p. 598.). For a notice of its structure, the anatomy of the male bladder is to be referred to (p. 614.).

**Dissection.**—To prepare the bladder, distend it with air, and remove the peritoneal covering and the cellular membrane from the muscular fibres. The urethra is to be slit open along the upper part with the bladder, after their external anatomy has been learnt.

**URETHRA.**—The length and the connections of this excretory tube are given in page 598.

The average diameter of the tube is rather more than a quarter of an inch, and the canal is enlarged and funnel-shaped towards the neck of the bladder. Near the external aperture there is a hollow in the floor of the tube. In consequence of not being surrounded by such resistant structures, the urethra is much more dilatable than the corresponding passage in the male.

**Structure.**—This tube, like the urethra of the male, consists of a mucous coat, which is enveloped by a plexus of blood-vessels, and by muscular fibre.

The *mucous* coat is pale except near the outer orifice. It is marked by longitudinal folds; and one of these, in the floor of the canal, resembles the median crest in the male urethra (p. 618.). Around the outer orifice are some mucous *follicles*; and towards the inner end are some tubular mucous *glands*, whose apertures are arranged in lines between the folds of the membrane, and are turned towards the bladder. A laminar *epithelium* is spread over the surface, which becomes irregular in form (spheroidal) at the bladder.

A *submucous* stratum of elastic and muscular tissues intervenes, as in the male, between the mucous coat and the vascular structure that envelops the canal of the urethra.

**RECTUM.**—The structure of the rectum is so similar in the two sexes that the student may use the description given for that tube in the section on the anatomy of the viscera of the male pelvis (p. 622.).

*Dissection.*—The rectum may be prepared for examination by distending it with air, and removing the peritoneal covering and the cellular membrane from it. Preparation of rectum.

## SECTION VII.

## INTERNAL MUSCLES AND THE LIGAMENTS OF THE PELVIS.

**MUSCLES.**—The two following muscles, pyriformis and obturator internus, have their origin within the cavity of the pelvis. Two muscles.

The **PYRIFORMIS MUSCLE** is wide and fleshy within the pelvis, and is directed outwards through the great sacro-sciatic notch to be inserted into the great trochanter of the femur. Narrowing in its progress, the muscle has received its name from its form. Pyriformis. Situation.

In the pelvis the pyriformis is attached by three slips to the second, third, and fourth pieces of the sacrum, both between, and external to the anterior apertures; as it passes from the pelvis, it takes origin also from the surface of the ilium which forms the upper part of the large sacro-sciatic notch, and from the great sacro-sciatic ligament. From this origin the fibres converge to the tendon of *insertion* into the trochanter. (See **DISSECTION OF THE BUTTOCK**). The anterior surface is in contact with the rectum, with the sacral plexus, and with the sciatic and pudic branches of the internal iliac vessels; whilst the opposite surface rests on the sacrum, and is covered by the great gluteal muscle outside the pelvis. The upper border is near the ilium, but separated from it by the gluteal vessels and the superior gluteal nerve; and the lower is contiguous to the coccygeus muscle, only the sciatic and pudic vessels and nerves intervening. Origin in the pelvis. Insertion. Its connections with parts around.

The **OBTURATOR INTERNUS MUSCLE**, like the preceding, has its origin in the pelvis, and its insertion out of the cavity at the great trochanter of the femur; but the part outside, is almost parallel in direction with that inside the pelvis. Obturator muscle. is bent over pelvis.

The muscle *arises* by a broad fleshy attachment from the inner surface of the obturator membrane, and the fibrous Origin in the pelvis.

Arch-  
ing  
of its  
tendons  
over the  
ischium.

Inser-  
tion.

Part of  
muscle  
is in  
pelvic  
cavity,

part in  
perinaeal  
space.

Coccy-  
geus  
muscle  
to be  
again re-  
ferred  
to.

arch bounding the notch containing the obturator vessels and nerve; from the surface of bone internal to the membrane; and from all the smooth surface of the os ischii behind the obturator hole, reaching upwards to the brim, downwards to the outlet, and backwards to the great sacro-sciatic notch of the pelvis. The fibres are directed backwards and somewhat downwards, and end in four or five tendinous pieces, which turn over the sharp pulley-like surface of the ischium corresponding to the space of the small sacro-sciatic notch. Outside the pelvis these tendons are blended into one, which is fixed into the great trochanter, and is met with in the dissection of the buttock. The pelvic portion of the muscle is in contact by one side with the wall of the pelvis and with the obturator membrane; by the other side with the fascia lining the pelvic wall, and towards its lower border with the pudic vessels and nerve. Above the level of the levator ani, viz. from the lower part of the symphysis pubis to the spine of the ischium, the muscle corresponds to the cavity of the pelvis, but below that line, to the ischio-rectal fossa.

**COC CYGEUS MUSCLE.**—The position and the connections of this muscle may now be studied in the interior of the pelvis. The muscle is described at p. 584.

#### ARTICULATIONS OF THE PELVIS.

Outline  
of the  
articula-  
tions.

The several bones of the pelvis have the following articulations with one another. The sacrum is joined by its base to the last lumbar vertebra, and by its apex to the coccyx, by special ligaments. Laterally, this central bone is united with the two innominate bones. And the innominate bones are connected together in front, as well as to the sacrum and the spinal column posteriorly.

Union of  
sacrum  
with last  
vertebra.

**SACRO-VERTEBRAL ARTICULATION.**—The base of the sacrum is articulated with the last lumbar vertebra by ligaments similar to those uniting one vertebra to another (p. 394.); and by one special ligament—the sacro-vertebral.

Dissec-  
tion.

*Dissection.*—For the best manner of bringing these different ligaments into view, the dissector must consult the directions that have been given respecting the dissection of the ligaments of the vertebræ (p. 394.).



The *common ligaments* between the bodies of the two bones are an anterior and a posterior ligament, with an intervening fibro-cartilaginous substance. Between the neural arch and the spines are the ligamenta subflava, and inter-spinous bands; and between the articular processes are capsular ligaments and synovial membranes.

By ligaments as in the vertebræ,

The *sacro-vertebral* ligament is a strong bundle of fibres, that reaches from the under aspect of the tip of the transverse process of the last lumbar vertebra, to the lateral part of the base of the sacrum. Widening as it descends, the ligament spreads, and joins the fibres in front of the lateral articulation between the sacrum and the innominate bone.

and by a special band, sacro-vertebral.

**SACRO-COCYGEAL ARTICULATION.**—The sacrum and the coccyx are united by a fibro-cartilage, and by an anterior and a posterior common ligament.

Union of sacrum and coccyx.

*Dissection.*—Little dissection is necessary for these ligaments. When the cellular membrane has been removed altogether from the bones, the ligaments will be apparent.

Dissection.

The *anterior ligament* (sacro-coccygeal) consists of a few fibres that pass between the bones in front of the fibro-cartilage.

An anterior and

The *posterior ligament* is wide at its attachment to the lower margin of the orifice of the sacral canal, but narrows as it descends to be inserted into the coccyx.

a posterior ligament,

The *fibro-cartilage* resembles that between the vertebræ, and is attached to the surfaces of the bones.

and a fibro-cartilage.

Whilst the several pieces of the coccyx remain separate, they are connected together by *anterior* and *posterior* bands, and by intervening thin *fibro-cartilage*. But in the male adult the bones are generally joined by ossific matter.

Union of the pieces of the coccyx.

**SACRO-ILIAC ARTICULATION.**—The irregular surfaces by which the sacrum and the innominate bone touch, are united by cartilage, and maintained in contact by anterior and posterior sacro-iliac ligaments. Inferiorly the bones are further connected, without being in contact, by the strong sacro-sciatic ligaments.

Union between the sacrum and ilium.

*Dissection.*—To see the posterior ligaments, the mass of muscle at the back of the sacrum is to be removed on the side on which the innominate bone remains; but the anterior bands will be visible on the removal of some cellular membrane. The great sacro-sciatic ligament is dissected with

To dissect the ligaments.

the lower limb, and the small ligament will be brought into view by removing the coccygeus.

**Anterior** The *anterior sacro-iliac* ligament consists of a few thin scattered fibres, that are attached to the sacrum and the ilium near their articular surfaces.

**and posterior ligaments;** The *posterior ligaments* (sacro-iliac) are much stronger than the anterior, and the fibres are collected into bundles.

**one more distinct than the rest,** These ligaments pass from the rough inner surface at the posterior extremity of the innominate bone to the first two pieces of the sacrum. One bundle, which is distinct from the others, and more superficial, is named the *oblique* or *long posterior* ligament; it is attached to the posterior superior spinous process of the ilium, and descends almost vertically to the third piece of the sacrum.

**with articular cartilage.** *Articular cartilage.*—Between the irregular surfaces of the bones in this articulation (sacro-iliac symphysis) is a thin uneven layer of cartilage. In it there is sometimes a hollow with irregular surfaces like that in the cartilage of the symphysis pubis. The cartilage may be detached with a knife, on separating the bones, after the other ligaments are examined.

**Sacro-sciatic ligaments are two ;** Two *sacro-sciatic ligaments* pass from the lateral part of the sacrum and coccyx to the spine and tuberosity of the ischium, across the space at the back of the pelvis, between the posterior border of the innominate bone and the sacrum; by their position they convert into two apertures or foramina (sacro-sciatic), the large sacro-sciatic excavation in the dried bones: these openings, and the parts they give passage to, are described in the dissection of the buttock. The ligaments are named large and small.

**large ;** The *large* ligament reaches from the side of the sacrum and coccyx to the tuberosity of the ischium; but it may have been cut in the dissection of the gluteal region, with which it is to be examined.

**small ;** The *small* ligament is attached internally by a wide part to the border of the sacrum and coccyx, where it is united with the origin of the preceding ligament. The fibres are directed outwards to the spine of the ischium, and are inserted into it by a narrowed part. Its pelvic surface is covered by the coccygeus muscle, and its opposite surface by the great sacro-sciatic ligament. Above this ligament,

**attach-  
ments**

**and con-  
nections.**

between it and the bone, is the large sacro-sciatic foramen, and below it is the small foramen of the same name.

LIGAMENTS OF THE INNOMINATE BONES. — The innominate bones are united in front, at the pubic symphysis, by an interposed cartilage and special ligaments; and behind, each is connected with the transverse process of the last lumbar vertebra by a band (ilio-lumbar). In the centre of the bone is a membranous structure closing the obturator aperture.

The *ilio-lumbar ligament* is triangular in form and is divided into fasciculi. Internally it is attached to the tip of the transverse process of the last lumbar vertebra; externally the fibres spread out, and are inserted into the crest of the ilium, opposite the posterior part of the iliac fossa on the inner aspect. To the upper border of this ligament part of the fascia lumborum is attached: its posterior surface is covered by the erector spinæ, and its anterior by the iliacus muscle.

The *obturator membrane* closes the foramen of the same name, and is composed of fibres crossing in different directions. It is attached at the outer and upper part to the bony margin of the foramen, except above where the obturator vessels lie; and is connected towards the inner part to the pelvic aspect of the bone. The surfaces of the ligament give attachment to the obturator muscles. Branches of the obturator artery and nerve perforate it.

PUBIC ARTICULATION (symphysis pubis). — The oval surfaces of the ossa pubis are united by cartilage, and by fibres in front of, and above the bones. They are also connected by a strong sub-pubic ligament.

The *anterior pubic ligament* is very strong, and is formed of different layers of fibres. The superficial are oblique, and cross one another, uniting with the aponeurosis of the external oblique muscle of the abdomen; but the deeper fibres are transverse, and pass between the cartilaginous surfaces of the bones. Some of the deeper fibres contain cartilage cells — Kölliker. There is not any *posterior* band; but beneath the periosteum there are a few scattered fibro-cartilaginous fibres, as in front, in contact with the cartilage.

Superior band.

The *superior* ligamentous bands are placed as their name expresses.

Sub-pubic ligament.

The *sub-pubic ligament* (ligam. arcuatum) is a strong triangularly-shaped band below the symphysis, and occupies the upper part of the pubic arch. Its fibres curve downwards, and are attached on each side to the upper part of the ramus of the pubes. The apex of the ligament touches the articular cartilage, and the base is turned towards the membranous part of the urethra and the muscle around it.

Cartilage, how seen ;

*Cartilage.* — This structure will be best seen by opening the articulation behind : a transverse section will also show the disposition of the anterior ligament of the articulation.

disposition in the symphysis ;

The surface of each innominate bone entering into the pubic symphysis is covered with a stratum of cartilage. In consequence of the shape of the bones, the opposite cartilages touch one another behind, but are separated in front by an interval, where they give attachment to the deep transverse fibres of the anterior ligament.

At the centre and the upper part of the articulation, the pieces of cartilage are generally blended in the middle line, but the extent of this union is very variable.

hollow in it.

Towards the posterior part of the cartilaginous mass is a hollow\* with uneven walls, and a synovial looking fluid. Here the structure is distinctly fibrous, with large interspersed compound cells.

\* This hollow varies much in size, and in the smoothness of its walls. It is said to increase in pregnancy. In two female bodies in which I examined it, the one being at the middle of pregnancy, the other not pregnant, the space occupied all the articulation except the part in front, where the fibrous bands of the anterior ligament are situate.



TABLE OF THE ARTERIES OF THE ABDOMEN.

The ABDOMINAL AORTA gives off

- 1. Phrenic.
- 2. coeliac axis\*
  - Coronary - - { Oesophageal gastric.
  - hepatic - - { Superior pyloric
  -

\* The branches marked with an asterisk are single.



TABLE OF THE SPINAL NERVES IN THE ABDOMEN.

LUMBAR SPINAL NERVES divide into - -	Posterior branches	Internal	Muscular.
		external	{ Muscular cutaneous.
	Anterior branches; of these the four first end in the LUMBAR PLEXUS*, which supplies - -	Ilio-hypogastric	{ Cutaneous of the ilium hypogastric branch.
		Ilio-inguinal	- { To integuments of the groin.
		external cutaneous	- { To integuments of the thigh.
		genito-crural	- { Genital branch crural branch.
		anterior-crural	{ Branches inside the pelvis { To the iliacus muscle. To the femoral artery.
			{ Branches outside the pelvis { are noticed in the thigh.
	obturator	- Accessory	- { Other offsets are described in the thigh.

SACRAL SPINAL NERVES divide into - -	Posterior branches unite together and give off	Muscular and cutaneous filaments.	
		Branches inside the pelvis	- { Visceral to levator ani to obturator internus to the pyriformis.
	The anterior branches of the four superior unite with the lumbo-sacral in the SACRAL PLEXUS†, and furnish	branches outside the pelvis	inferior hæmorrhoidal (some- times).
			To the superior gemellus to the inferior gemellus and the quadratus articular small sciatic great sciatic
		pudic	- { Inferior hæmorrhoidal superficial perineal—(anterior and posterior) muscular to the bulb dorsal of the penis.

\* The lumbo-sacral gives off the superior gluteal nerve.

† The other nerves are described at p. 607.

TABLE OF THE SYMPATHETIC NERVE OF THE ABDOMEN.

SOLAR PLEXUS* or prevertebral centre of the abdomen, furnishes the follow- ing plexuses :	{	Diaphragmatic	{	Coronary plexus	{	Pyloric
		cœliac - - -		hepatic - - -		right gastro-epiploic
						pancreat.-duodenal
						cystic.
				splenic - - -		Left gastro-epiploic
						pancreatic.
		superior mesenteric		-		Offsets to small and large intestine.
		supra-renal				
		renal - - -		-		Spermatic plexus, filaments to the.
		aortic - - -		-		Hypogastric.
	spermatic					
	inferior mesenteric	-	{	Offsets to the large intestine		
			{	Superior hæmorrhoidal.		
HYPOGASTRIC PLEXUS†, ends in the pelvic plexus on each side, which gives the fol- lowing plexuses :	{	Inferior hæmorrhoidal	{	Prostatic		
		vesical - - -		cavernous		
				deferential		
		uterine		to vesiculæ seminales.		
	vaginal.					
GANGLIATED CORD of the sympathetic in the abdomen sup- plies	{	External branches	{	To the lumbar and sacral		
				spinal nerves.		
		internal - - -		To aortic plexus		
				to hypogastric plexus		
		to join round middle				
		sacral artery				
		between the cords on the coccyx,				
		in the <i>ganglion impar</i> .				
* This receives	{	Great splanchnic nerves	{	This is joined	{	The aortic plexus
		part of small splanchnic		above by		filaments from the lumbar
		offset of pneumo-gastric.				ganglia.

PNEUMO-GASTRIC NERVE IN THE ABDOMEN.

Pneumo-gastric -	{	Right -	-	{ Coronary branches to the back of the stomach filaments to join the cœliac and splenic plexuses.	
	{	left -	-	{ Coronary branches to the front of the stomach and the hepatic plexus.	



## CHAPTER IX.

## DISSECTION OF THE LOWER LIMB.

## SECTION I.

## THE FRONT OF THE THIGH.

ALL the parts described in Section I. are to be examined before the time for turning the body has arrived. Directions.

*Position.* — During the dissection of the front of the thigh the body should lie on the back, with a block of a suitable size beneath the pelvis, and the lower limbs should hang over the end of the dissecting table. The limb is to be rotated outwards, so as to make evident a hollow at the upper part of the thigh; and is to be supported in a half bent position by means of a stool beneath the foot. Position of the body.

*Surface marking.* — Before any of the integument is removed from the limb, the student is to observe the chief markings and eminences on the surface of the thigh. Objects on the surface.

The limit between the thigh and the abdomen is marked in front by the firm band of Poupart's ligament intervening between the crest of the ilium and the pubes. On the outer side the division is indicated by the convexity of the crest of the innominate bone, which subsides behind in the sacrum and coccyx; and on the inner side, by the projection of the os pubis, from which a line of bone (rami of the pubes and ischium) may be traced backwards along the inner and upper part of the limb to the tuberosity of the ischium. Prominences limiting the thigh above.

On the anterior aspect of the thigh, and close to Poupart's ligament, is a slight hollow, corresponding to the triangular space of Scarpa, in which the large vessels of the limb are contained; and extending thence obliquely along the inner side of the limb, is a slight depression marking the situation Hollow of Scarpa's space.

**Groove over femoral artery.** of the femoral artery beneath: the position of this arterial trunk may be ascertained by a line on the surface from the centre of the interval between the symphysis pubis and the crest of the innominate bone, to the inner side of the patella.

**Position of great trochanter.** On the outer side of the thigh, about four inches below the crest of the ilium and the same distance from the anterior spine, the student will be able to recognise the well marked projection of the great trochanter of the femur. In a thin body the head of the femur may be felt by rotating the limb inwards and outwards, whilst the thumb of one hand is placed in the hollow below Poupart's ligament, and the fingers behind the great trochanter.

**Head of the femur.**

**Bony eminences of knee.** At the knee the outline of the several bones that enter into the formation of the joint may be traced with ease. Thus, in front of the joint, when it is half bent, the rounded prominent patella may be perceived; this is firmly fixed whilst the limb is kept in the same position, but is moved with great freedom when the joint is extended so as to relax the muscles that are inserted into it. On each side of the patella is the projection of the condyle of the femur, but that on the inner side is the largest. If the fingers are passed along the sides of the patella whilst the joint is half bent, they will be conducted by the condyles of the femur to the tuberosities of the head of the tibia, and to a slight hollow between the bones. Behind the joint is a slight depression over the situation of the ham or popliteal space; and on the sides of it are firm boundaries, formed chiefly by the tendons (ham-strings) of the flexor muscles of the leg.

**Patella.**

**Condyles of the femur.**

**Tuberosities of the tibia.**

**The ham behind.**

**Dissection.** — With the position of the limb the same as before directed, the student begins the dissection with the examination of the subcutaneous fatty tissue with its nerves and vessels.

**Take up the skin at the top of the thigh.** At first the integument is to be reflected only from the hollow on the front of the thigh close below Poupart's ligament. To raise the skin from this part an incision of about four inches in length, and only skin deep, is to be made from the pubes along the inner border of the thigh: at its lower end another cut is to be directed outwards across the front of the limb to the outer aspect; and at its upper end the knife is to be carried along the line of Poupart's ligament as far as the crest of the innominate bone. The piece

of skin included by these incisions is to be raised and turned outwards, without taking with it the subcutaneous fat.

The *superficial fascia* forms a general investment for the limb, and is constructed of a network of areolar tissue, with fat or adipose substance amongst the meshes. As a part of the common covering of the body, it will be found continuous with that of the contiguous regions, so that it may be followed inwards to the scrotum or labium, and upwards on the abdomen. Its thickness varies in different bodies, according to the quantity of fat deposited in it; and at the upper part of the thigh it is divided into two strata (superficial and deep) by some cutaneous vessels and inguinal glands. The superficial of the two layers is now apparent by the removal of the skin, but its connections will be made more evident after the following dissection.

*Dissection.*—To reflect the superficial stratum of the fascia, incisions similar to those in the skin are to be employed; and the separation from the subjacent structures is to be begun at the lower part, where the large saphenous vein, and a condensed or membranous appearance on the under surface, will mark the depth of the stratum. The handle of the scalpel may be advantageously employed in raising the fascia along the middle line of the limb; but, where vessels and glands are not found, viz. along the outer and inner borders of the thigh, the separation of the superficial fascia into two layers cannot be made.

The *subcutaneous layer* of this fascia decreases in thickness near Poupart's ligament, becoming more fibrous at the same spot; and at its under aspect is a smooth and membranous surface. It conceals the superficial vessels and the inguinal glands, and is separated by these from Poupart's ligament, so that it is unconnected to that band as it passes upwards to the abdomen, and is readily moved on it either upwards or downwards.

*Dissection.*—The inguinal glands and the superficial vessels are next to be laid bare by the removal of the surrounding fat, but the student is to be careful not to destroy the deeper, very thin layer of the superficial fascia which is beneath them, and chiefly to the inner side of the centre of the limb.

Three sets of vessels are to be found in the dissection: To see

the superficial vessels.

one set (artery and vein) are directed inwards to the pubes, and named external pudic; another, superficial epigastric, upwards over Poupart's ligament; and the third, or the superficial circumflex iliac, appears at the outer border of the limb. The large vein in the middle line of the thigh to which branches converge, is the internal saphenous. Some of the small lymphatic vessels may be traced from one inguinal gland to another.

lymphatics,

and nerves.

A small nerve, the ilio-inguinal, is to be sought on the inner side of the saphenous vein, and close to the pubes; and one of the terminal branches of the genito-crural nerve may be found a little outside the vein.

The arteries from the femoral.

**SUPERFICIAL VESSELS.**—The small cutaneous arteries at the top of the thigh are the highest branches of the femoral artery, and are furnished by that trunk as soon as it enters the thigh.

Veins join the saphenous.

They pierce the deep fascia of the limb (*fascia lata*), and are distributed in the integuments and the glands of the groin. A vein accompanies each artery, having the same name as its companion vessel, and ends in the upper part of the saphenous vein; but the description of these veins will be given in a subsequent page.

One external pudic artery;

The *external pudic* artery (superior) crosses the spermatic cord in its course inwards, and ends in the integument of the penis and scrotum, where it anastomoses with offsets of the internal pudic artery. Another external pudic branch (inferior) pierces the *fascia lata* at the inner border of the thigh, and ramifies also in the scrotum. In the female these branches supply the *labium pudendi*.

another beneath the fascia.

Superficial epigastric.

The *superficial epigastric* artery passes over Poupart's ligament to the lower part of the abdomen (p. 463.), and communicates with branches of the deep epigastric artery.

Superficial iliac.

The *superficial circumflex iliac* artery is the smallest of the three branches; and appearing on the outer border of the thigh, near the crest of the ilium, it is distributed in the integument.

Inguinal glands; two sets,

The *superficial inguinal glands* are arranged in two lines; one set lies across the thigh, near Poupart's ligament, and the other along the side of the saphenous vein. In the lower or longitudinal collection the glands are larger than in the upper, and receive the lymphatic vessels from the

which receive different



surface of the lower limb; whilst the upper or transverse lymphatics set are joined by the lymphatics of the penis, and those of the lower part of the abdomen. The glands vary much in both number and size, and not unfrequently those by the side of the vein are united together.

*Dissection.*—The deeper layer of the superficial fascia is to be detached from the subjacent fascia lata, by means of incisions similar to those for reflecting the subcutaneous stratum, except that the lower cut across the thigh is not to be made so far down. The handle of the scalpel is to be employed in the separation, and the dissector is to endeavour to avoid cutting the nerves and vessels. Internal to the saphenous vein a thin membrane can be easily raised, but external to that vessel there scarcely exists a continuous layer distinct from the fascia lata. In reflecting the stratum the margin of an aperture (saphenous) in the fascia lata will be apparent.

The deeper layer of the superficial fascia is a very thin membraniform stratum, which is most evident near Poupart's ligament, and on the inner side of the saphenous vein. About one inch below the ligament it conceals the large saphenous opening in the fascia lata, that transmits the saphenous vein, and some of the ducts of the lymphatic glands. As it stretches across the opening it is connected to the circumference,—internally by loose cellular membrane, but externally by firm fibrous bands; and it is also connected with the loose sheath of the femoral vessels that appears in that aperture. The part of this stratum over the saphenous opening is perforated by many small apertures for the transmission of the ducts of the glands, and has been named *cribriform* fascia, from its sieve-like appearance. In a hernial protrusion through that opening the cribriform portion is projected forwards by the gut, and forms one of the coverings.

*Dissection.*—Now the student has observed the disposition of the superficial fascia near Poupart's ligament, he may proceed to examine the remainder of this subcutaneous covering of the thigh, together with the vessels and the nerves in it.

To raise the skin from the front of the thigh, a cut is to be carried along the centre of the limb, over the knee-joint,

Raise the deep stratum of the superficial fascia.

Deep part of the superficial fascia

covers saphenous opening,

and is named cribriform fascia.

Dissection of the front of the thigh.

To take away the skin,

to rather below the tubercle of the tibia; at its extremity a transverse incision is to be made across the front of the leg, but this is to reach farthest on the inner side. The flaps of the skin may now be reflected inwards and outwards.

and follow saphenous vein.

The saphenous vein is first to be traced out as far as the skin is reflected, but in removing the tissue from it, the student should be careful of branches of the internal cutaneous nerve that lie along it.

Cutaneous nerves of front of thigh,

The cutaneous nerves of the front of the thigh are to be sought in the fat in the following positions:—On the outer margin is the external cutaneous nerve; in the centre are the branches of the middle cutaneous nerve; whilst at the inner margin lie the ramifications of the internal cutaneous nerve,—one small offset appearing near the upper part of the thigh, one or more about the middle, and one of the terminal branches (anterior) about the lower third.

and on side of the knee.

On the inner side of the knee three other cutaneous nerves are to be looked for:—One is a branch of the great saphenous, which is directed to the front of the patella; another is the trunk of the great saphenous nerve, which lies by the side of the vein of the same name, close to the lower part of the surface now dissected; and the third is a terminal branch (inner) of the internal cutaneous nerve, that is close behind the preceding, and communicates with it. Small cutaneous arteries accompany the nerves.

Superficial veins.

**SUPERFICIAL VEINS.**—All the veins on the anterior and inner aspects of the thigh are collected into one; and this trunk is named saphenous from the readiness with which it may be detected on the surface.

Internal saphenous vein in thigh

The *internal saphenous* vein is the cutaneous vessel of the inner side and front of the lower limb, and extends from the foot to the upper part of the thigh, where it joins the femoral vein. In the part of its course now dissected, the vessel lies somewhat behind the knee-joint inferiorly; but as it ascends to its termination, it is directed along the inner side and the front of the thigh. Near Poupart's ligament it pierces the fascia lata by a special opening named saphenous, and enters, as before said, the deep vein of the limb. Superficial branches join it both externally and internally; and near Poupart's ligament the three veins, corresponding to

pierces fascia lata to join the femoral.

Veins joining it

the arteries in that situation, viz. superficial pudic, epigastric, and circumflex iliac, terminate in it. Towards the upper part of the limb the veins of the inner side and the back of the thigh are most frequently united into one branch, that enters the trunk near the aperture in the fascia lata; and sometimes those on the outer side of the thigh are collected together in a similar way, so as to produce three large veins on the front of the thigh near the saphenous opening. On the side of the knee the vein generally receives a deep branch from the joint.

may form large trunks at the top of the thigh.

Some unnamed *cutaneous arteries* are distributed to the integuments along with the nerves; and the superficial branch of the anastomotic artery (p. 666.) accompanies the saphenous nerve.

Other cutaneous arteries.

**CUTANEOUS NERVES.**—The numerous cutaneous nerves of the thigh are derived from branches of the lumbar plexus (p. 576.), and are distributed in greater abundance on the inner than the outer margin of the limb.

Cutaneous nerves.

*Ilio-inguinal.*—This nerve (p. 577.) is small in size, and reaches the surface by passing through the external abdominal ring; it supplies the scrotum, and ends in the contiguous part of the thigh, internal to the saphenous vein.

Ilio-inguinal

is near scrotum.

*Genito-crural.*—The *crural* branch of this nerve (p. 577.) pierces the fascia lata near Poupart's ligament, rather external to the line of the femoral artery. After the nerve has become superficial, it communicates with the middle cutaneous nerve, and extends on the anterior aspect of the thigh as far as midway between the knee and the pelvis. Occasionally this branch is of large size, and, reaching the outer side of the limb, takes the place of branches of the external cutaneous nerve.

Genito-crural is on front of thigh as far as the middle.

The *external cutaneous nerve* (p. 577.) is distributed on the outer aspect of the limb. At first it is contained in a prominent ridge of the fascia lata on the outer margin of the thigh, where it divides into an anterior and a posterior branch. The *posterior* branch is soon subdivided into two or three others, which arch backwards, supplying the integuments of the outer part of the thigh as low as the middle, and the highest offsets are crossed by branches of the last dorsal nerve. The *anterior* branch extends to the lower half of the thigh. It appears on the surface of the fascia lata, about four inches from Poupart's ligament; and as it is continued to the knee, it distributes branches laterally, but those towards the outer and posterior surfaces are the most numerous, and the largest in size. Near the knee it sometimes communicates with the branch of the great saphenous nerve.

External cutaneous

is spent on the outer part of the thigh by two branches.

Middle  
cutane-  
ous

is on  
front of  
the  
thigh,  
and  
reaches  
the knee.

Internal  
cutane-  
ous

is di-  
vided  
into two.

The an-  
terior  
branch

extends  
to knee  
along the  
septum.

The  
inner  
ends in  
upper  
part of  
the leg.

Other  
small  
twigs to  
inner  
part of  
the  
thigh.

Internal  
saphe-  
nous

appears  
by the  
knee and  
passes to  
the leg.

A branch  
from it  
over the  
patella

*Middle cutaneous.*—The nerve for the centre of the front of the thigh is a cutaneous offset from the anterior crural, and divides into two branches that may pierce the fascia at separate spots. It is transmitted through the fascia lata about three inches from Poupert's ligament, and its branches are continued to the knee, where it communicates with the offset of the great saphenous nerve over the patella. In the superficial fascia this nerve is united with the genito-crural and internal cutaneous nerves. In some instances the nerve is inclined to the inner side of the knee, and is substituted for a branch (anterior) of the following nerve.

*Internal cutaneous.*—Derived from the anterior crural trunk, like the preceding, this nerve is furnished to all the inner side of the thigh. It is divided into two branches (anterior and inner), that perforate the fascia in separate places.

*a.* The *anterior* branch becomes cutaneous in the lower third of the thigh in the line of the inner intermuscular septum, along or somewhat behind which it is continued to the knee. This branch is distributed in the integument of the lower third of the thigh at the inner part, as well as in that over the patella and the inner side of the knee-joint, and is united with the branch of the internal saphenous nerve. Occasionally this part of the nerve is found below the level of the knee-joint; and in that case it is larger than usual, and is joined by a small offset from the saphenous nerve.

*b.* The *inner* branch perforates the fascia at the inner side of the knee behind the internal saphenous nerve, with which it communicates; it furnishes offsets to the lower part of the thigh, and the upper half of the leg on the inner surface.

Other small cutaneous branches for the supply of the inner side of the thigh arise from either the trunk, or the two final branches of the internal cutaneous nerve, and appear by the side of the saphenous vein, after piercing the fascia lata. One or two come into view near the upper part of the vein, and reach as far as the middle of the thigh; and one, of larger size than the rest, appears where the others cease, and extends as far as the knee. These cutaneous offsets usually communicate.

*Internal saphenous.*—A branch of the anterior crural, like the two preceding, this nerve is continued to the foot, but only a little part of it is now visible. The nerve pierces the fascia on the inner side of the knee, and, after communicating with the inner branch of the internal cutaneous, gives forwards some offsets over that joint; finally it accompanies the saphenous vein to the leg and foot.

One branch of the saphenous nerve (*patellar*) appears on the surface of the fascia, higher than the trunk from which it springs. It is soon joined by the internal cutaneous nerve, and ends in many



branches over the patella; its ramifications communicate with offsets from the external and middle cutaneous, and the trunk of the saphenous nerve, and form an interlacement (*plexus patellæ*) over the joint. When this branch is small its place is taken by the internal cutaneous nerve.

forms a plexus with others.

*Dissection.*—Let the fat and the inguinal glands be now removed from the surface of the fascia lata, without however destroying the cutaneous nerves. At the upper part of the thigh the student is to define the margin of the saphenous opening, by detaching the bands of fibrous tissue that are blended with the superficial fascia. After those bands are broken through, the handle of the scalpel being the instrument used, the outer semilunar margin of the saphenous opening comes into view, but the student must not expect to find it so defined as it is represented in drawings.

Clean the surface of the fascia lata,

and define saphenous opening.

The *fascia lata* is the deep aponeurosis of the thigh. It surrounds the limb, giving this a firm sheath, and sends inwards septa between the different muscles. This membranous investment is of a bluish white colour, and very variable thickness, though it is always stronger on the outer than on the inner aspect of the limb, in consequence of the insertion into it of the tensor vaginæ femoris and gluteus maximus muscles. In fat bodies it is sometimes so slight as to be taken away with the superficial fascia.

Fascia lata surrounds limb;

strength varies.

Numerous apertures exist in the fascia for the transmission of the cutaneous nerves and vessels, and the largest of these is near Poupart's ligament, for the passage of the internal saphenous vein. The processes, prolonged from the under surface, form septa between, and fibrous sheaths for the several muscles. Some of these are larger than the rest, and are named specially the intermuscular septa of the thigh: thus two, outer and inner, are fixed to the femur, so as to limit on the sides the extensors of the leg; and a third intervenes between the adductors and the flexors of the leg. The position of these partitions is marked on the surface by white lines.

Apertures in it.

Processes between the muscles.

At the upper extremity of the thigh the fascia is fixed to the prominent and bony parts of the pelvis. Taking the circumference of the limb, the student will find it connected externally with the crest of the ilium; in the middle line behind with the lower end of the sacrum and the coccyx;

Connected with bone at upper part of thigh.

Difference at lower part.

internally with the ramus of the ischium and the os pubis; and in front with Poupart's ligament, between the pubes and the iliac crest. At the lower part of the thigh, behind the knee-joint, it passes uninterruptedly to the leg; but in front of the articulation it is blended with an expansion from the extensor muscles, and is continued over the patella, but separated from the bone by a bursa, to be inserted into the heads of the tibia and fibula.

Cover the fascia except above.

*Directions.*—The flaps of skin that were removed from the front of the thigh, to follow the cutaneous vessels and nerves, are now to be replaced, and the saphenous opening is next to be learnt.

Saphenous opening; situation, form, and size.

The *saphenous opening* in the fascia lata receives its appellation from transmitting the saphenous vein. This aperture is oval in form, and is situate rather to the inner side of the middle line of the thigh; it measures about half an inch in width and one inch and a half in length. Its upper extremity (superior cornu) is at Poupart's ligament; and its lower extremity (inferior cornu) is distant from that structure about one inch and a half, and presents a well defined margin.

Inner margin is not sharp;

The inner margin of the opening is deficient in a firm or sharp edge, for the fascia constructing it is stretched over a flat subjacent muscle (pectineus), and is posterior to the level of the femoral vessels. The outer bounding part is much stronger, and has a semilunar border, whose concavity is turned downwards and inwards: this is named from its shape, *falciform* border or margin of the saphenous opening (falciform process of Burns); it is superficial to the femoral vessels, and is connected by fibrous bands to their sheath, and to the deep layer of the superficial fascia. If the outer edge be traced upwards, it will be found to arch to the inner side of the femoral vein, and to be blended with the base of Gimbernat's ligament (part of the insertion of Poupart's ligament): the upper end of this border, where it is internal to the vessels, has been known as the *femoral* ligament.

outer is firm and semilunar,

and arches to join Gimbernat's ligament.

Tense-ness of the margins depends on the position of the limb.

The rigidity of the margin of the saphenous opening is much influenced by the position of the limb; for if the finger be placed beneath the upper part of the falciform border, whilst the limb is moved in different directions, the dissector will perceive that this band is most unyielding when the

limb is extended and rotated outwards, and most relaxed when the thigh is flexed and turned in the opposite direction.

Through the lower part of the opening the saphenous vein, and the ducts of the inguinal glands are transmitted : and through the upper part, close to the falciform edge, a femoral hernia would project.

Parts transmitted through the opening.

Sometimes terms are applied to the fascia on opposite sides of the saphenous opening, as if there was a distinct structure in each spot ; thus the piece on the outer side of the opening is called iliac part of the fascia lata, from its attachment to the os ilii ; whilst that on the inner side, which is fixed to the os pubis, is named the pubic part of the fascia lata.

Nomenclature of the fascia at the top of the thigh.

PARTS CONCERNED IN FEMORAL HERNIA.—Besides the saphenous opening, the dissector has to study the under-mentioned parts, to obtain a knowledge of the structures amongst which the hernial protrusion is situate ; viz. the crural arch and Gimbernat's ligament, the crural sheath, the crural canal and the crural ring, together with a membranous partition (septum crurale) between the thigh and the abdomen.

Anatomy of parts concerned in a femoral hernia.

*Dissection.*—To examine Poupart's ligament and a loose sheath of membrane that surrounds the femoral vessels, the piece of the fascia lata that forms the falciform border of the saphenous opening is to be reflected by the following incisions. One cut is to be begun near the edge of the falciform border, and be carried outwards parallel and close to Poupart's ligament for one inch and a half ; another is to be directed obliquely downwards from the termination of the first, to a little below the inferior cornu of the opening. When the fascia has been turned inwards and some fat removed, the tube of membrane (crural sheath) will be brought into view as it descends beneath Poupart's ligament.

Dissection to see a sheath around femoral vessels.

With the handle of the scalpel the sheath is to be separated carefully from the fascia lata beneath, and from the ligament in front of it : and Gimbernat's ligament on the inner side of the sheath, to which the upper end of the falciform border is united, is to be defined.

Define sheath.

*Poupart's ligament*, or the crural arch, is a firm band, derived from the aponeurosis of the external oblique muscle of the abdomen, which stretches from the front of the crest of

The crural arch ; attach-ments ;

form; the ilium to the os pubis (p. 466.). When viewed on the surface, the arch has not a straight direction between its bony attachments, as long as the fascia lata is entire, but is curved downwards towards the thigh. Its outer half is oblique; but its inner half is almost horizontal, and widens as it approaches the pubes, where it is inserted into the spine, as well as into the pectineal line of that bone for about an inch, forming Gimbernat's ligament. The space beneath the crural arch, between it and the innominate bone, is closed by the parts passing from the abdomen to the thigh, and is larger in the female than in the male. The outer half of the interval is filled by the fleshy psoas and iliacus muscles, to which the arch is so closely bound by fascia, as to prevent any protrusion of intestine at this spot; and the inner half of the space is occupied by the femoral vessels and their sheath.

parts  
closing  
hollow  
beneath.

Gimbernat's ligament is part of the insertion of Poupart's.

Form, situation, and connections.

*Gimbernat's ligament.* — The structure that has received the name of Gimbernat's ligament, is the part of the tendon of the external oblique muscle of the abdomen that is inserted into the pectineal line of the pubes (p. 469.). It is only part of the attachment of the crural arch to the bone; but when Poupart's ligament is in its natural position, and the structure is looked at from below, this piece of the tendon appears triangular in form, with its base directed outwards. It is about one inch in length. Its apex is at the spine of the pubes; whilst its base is in contact with the sheath of the femoral vessels, and is blended with the fascia lata,—the part that forms the outer margin of the saphenous opening. By one margin (anterior) it is continuous with the crural arch, and by the opposite it is fixed to the pectineal line of the pubes. In the erect position of the body the ligament is almost horizontal, and one surface is directed upwards to the abdominal cavity, whilst the other is turned towards the thigh. On forcibly raising the crural arch, the continuation of Gimbernat's ligament with that band will plainly appear.

Crural sheath.

Shape

and connections;

The *crural* or *femoral sheath* is a loose tube of membrane around the femoral vessels. It has the form of a funnel sloped unequally on the sides: the wide part or base of the tube is turned upwards; and the narrow part ceases about two inches below Poupart's ligament, by blending with the



common cellular sheath of the blood-vessels. Its outer border is nearly straight, and is perforated by the genito-crural nerve. Its inner border is oblique, and is pierced by the lymphatics and the saphenous vein; this part of the sheath appears in the saphenous opening, and is connected to the falciform margin and the superficial fascia. In front of the sheath and behind it is the fascia lata of the thigh. The tube of membrane is continuous with the fasciæ that line the abdomen in this way; the anterior part is prolonged beneath Poupart's ligament into the fascia transversalis, and the posterior half is continued into the fascia iliaca (p. 491.).

Crossing the front of the crural sheath below the arch of Poupart's ligament, is a thickened fibrous band, which has been named the *deep crural arch*. This band is supposed to occasion sometimes the stricture of the subjacent intestine in a femoral hernia. A notice of it is given with the description of the fascia transversalis (p. 479.).

*Dissection.* — The student may open the sheath by an incision across the front, and raise the loose anterior part with hooks. A piece of the cellular investment of the femoral vessels is to be cut out over the situation of both the artery and the vein. When this has been done two thin partitions may be defined; one is on the inner side of the vein separating it from a gland, the other is between the vein and the artery. A cellular stratum may be seen over the upper aperture of the sheath, closing the tube towards the abdomen.

The *interior* of the *crural sheath* is occupied by the femoral vessels, and is divided into three compartments by two partitions. The position of those septa has been before referred to,—one being internal to the femoral vein, and the other between the two large vessels. In the outer compartment is the femoral artery, lying close to the side of the sheath; in the middle one is the femoral vein; and in the inner one (crural canal) is only a lymphatic gland. The femoral vessels are surrounded by a common cellular covering, which is distinct from the crural or femoral sheath now described.

*Crural canal.*—This term is applied to the innermost space in the interior of the crural sheath. Its extent is about half an inch, for it reaches only from the base of Gimbernat's

ligament to the upper cornu of the saphenous opening. Anterior to the sheath at this part, and consequently to the space, are Poupart's ligament and the upper end of the falciform margin of the saphenous opening; whilst behind it is the pectineus muscle, covered by fascia lata. On the inner side is Gimbernats's ligament, and on the outer side is the femoral vein. The aperture by which it communicates above with the cavity of the abdomen is named the crural ring. Through this canal or space the intestine in femoral hernia passes from the abdomen.

Extent,  
and parts  
around  
it.

Defini-  
tion of  
term  
crural  
canal  
here em-  
ployed.

Crural  
ring.  
Situa-  
tion and  
form.

Struc-  
tures  
around.

Some writers apply the term crural canal to all the space included in the sheath, and describe therefore the femoral vessels as being in the crural canal; but the appellation crural canal is here confined, as above stated, to the space in the sheath internal to the vessels.

The *crural* or *femoral ring* is the upper opening of the crural canal towards the abdominal cavity.\* It is on a level with the base of Gimbernats's ligament, and is larger in the female than in the male. It is oval in shape; and its greatest measurement is from side to side, in which direction it equals about half an inch. The structures that surround the opening, outside the crural sheath, are nearly similar to those bounding the crural canal, viz. in front the crural arch with the spermatic cord in the male, and the round ligament in the female; behind, the os pubis covered by fascia lata; on the outside the femoral vein; and on the inside Gimbernats's ligament. The position of the several vessels along the sides of the ring is stated at p. 492.

Crural  
septum;

position;

how  
formed.

Femoral  
hernia.

*Septum crurale.*—The part of the subperitoneal layer of fat, which is placed over the opening of the crural ring, has been named crural septum (Cloquet) from its position between the thigh and the abdomen. The situation of the partition is now visible, but its characters are ascertained in the dissection of the abdomen (p. 490.).

**FEMORAL HERNIA.**—This kind of hernia consists in a protrusion of the intestine into the thigh beneath Poupart's

\* Gimbernats used the name crural ring, and Mr. Lawrence proposes to call it femoral aperture. Might not the nomenclature employed be made more to resemble that used in describing inguinal hernia, by calling this the internal crural aperture, and the saphenous opening the external crural aperture?

ligament. In this affection the gut descends always in the crural or femoral sheath, and commonly on the inner side of the vein, though occasionally it may be situate on the outer side of the artery.

*Course.* — At first the intestine takes a vertical direction in its progress from the abdomen to the surface of the body, and passes through the crural ring, and along the crural canal as far as the saphenous opening. At this spot it changes its course, and is directed forwards; and should the gut protrude still farther the hernia again alters its direction and ascends towards the abdomen, in consequence of the ascent being easier than the descent on the front of the thigh. The winding course of the hernia must suggest to the dissector the direction in which attempts should be made to replace the intestine in the abdominal cavity. With the view of making the bowel retrace its course, it will be necessary first to press it down towards the saphenous opening, and afterwards backwards and upwards towards the crural canal and ring. The previous dissection will have demonstrated the necessity of raising the limb, and rotating it inwards during the manipulation to return the displaced intestine to its cavity, in order that the margin of the saphenous opening, and the other tissues may be relaxed.

*Coverings.* — As the intestine takes the course above specified it is clothed by the following structures, which it elongates and pushes before it: they are here enumerated from within outwards, in the order in which they are received. First is a covering of the peritoneum lining the abdomen; next one from the crural septum across the crural ring; after this comes a stratum from the femoral sheath, unless the hernia bursts through an aperture in the side; still farther out is a layer of the cribriform fascia; and, lastly, there is an investment of the superficial fat or fascia, together with the skin. From without inwards the order of the different strata will be reversed. The coverings may vary, or be conjoined in different degrees according to the condition of the hernia. In some instances, as above explained, the prolongation from the femoral sheath is wanting; and in an old hernia the covering derived from the septum crurale is usually united with that from the crural sheath, so as to form one layer, the *fascia propria* (Cooper). In

Definition;  
;

course;  
first vertical,  
;

next directed forwards, and then upwards.

By what means it is to be pushed back.

Coverings for the gut from the

peritoneum, crural septum, crural sheath, cribriform fascia, fat and skin.

The coverings may be altered.

The surgeon does not find so many as the anatomist.

general, in an operation for the relief of the strangulated bowel, the surgeon, after dividing the subcutaneous fat, can recognise but little of the coverings enumerated by anatomists until he meets with that of the sub-peritoneal fat or septum crurale.

Place of stricture.

How it is to be removed.

*Seat of stricture.*—The strangulation of a femoral hernia may be situate either at the crural ring, or at the saphenous opening. If the constriction is at the latter spot, it will be removed by dividing upwards the firm band of the falciform margin of the saphenous opening, which arches over the hernia. If it is in the neck of the sac it is occasioned by the base of Gimbernat's ligament; and will be relieved by an incision into that structure, of a few lines in extent, with the knife directed inwards horizontally. The several vessels that may be wounded in attempting to relieve the strangulated intestine are enumerated at page 492. The preceding statements apply to the operation requiring the hernial sac to be opened for the relief of the strangulated bowel.

Supposing the sac opened.

Clean out Scarpa's triangular space.

*Dissection.*—The triangular space at the top of the thigh will be prepared by removing the fascia lata from the hollow near Poupart's ligament, and cleaning the parts that then come into view. The muscular boundaries on the sides may be first dissected; then the remains of the crural sheath are to be taken away, and the femoral vessels to be followed downwards as far as the sartorius muscle. On the outer side of the vessels the divisions of the anterior crural nerve are to be sought, together with the branches of an artery (profunda) which are buried in the fat. All the cellular tissue is to be cleared out of the space; and, in removing it from beneath the femoral artery, the student is to seek for one or two small nerves to the pectineus muscle.

Triangular space at top of the thigh;

extent;

boundaries;

The TRIANGULAR SPACE OF SCARPA is situate at the upper part of the thigh, and is beneath the hollow observable on the anterior aspect, near Poupart's ligament. It corresponds to the axillary space in the upper limb. Commonly its extent is equal to that of the upper third of the thigh; but its length varies according to the breadth of the sartorius, and the height at which this muscle crosses inwards. The base of the space is at Poupart's ligament, and the apex, at the meeting of the sartorius with the adductor longus muscle. Bounding the hollow on the outer



side are the conjoined psoas and iliacus, for about two inches, and below these is the sartorius; on the inner side are the pectineus and adductor longus muscles, and between and behind them near the femur, is a small part of the adductor brevis.

In this space are contained the femoral artery and vein, contents. and the anterior crural nerve, and some of their branches, with a considerable quantity of cellular tissue. The femoral Femoral vessels, artery runs through the centre of the hollow, and supplies some small cutaneous branches, as well as a large deep offset, the profunda: a small offset (superficial pudic) is directed and their branch-  
es. from it to the pubes across the inner boundary. On the inner side of the artery is the vein which is here joined by the saphenous and profunda branches. Half an inch Anterior  
crural  
nerve external to the vessel is the large anterior crural nerve, which is hidden at first between the iliacus and psoas, but afterwards becomes more superficial and divides into branches.

**FEMORAL ARTERY.**—This vessel is a continuation of the Femoral  
artery ; external iliac artery of the abdomen, and retains the term femoral only for a given distance in the thigh. It reaches from the lower border of Poupart's ligament to the margin extent ; of the opening in the adductor magnus muscle; and it occupies the front and the inner part of the thigh for only two-thirds of the length, for at the spot mentioned it turns backwards into the ham, and takes the name popliteal. The course. course of the vessel will be indicated, during rotation outwards of the limb, by a line drawn to the inner side of the patella from a point midway between the symphysis pubis and the anterior spine of the ilium. In the upper part of its Position to  
the  
femur. course the artery lies rather internal to the head of the femur, and is comparatively superficial, being uncovered by Division  
into two  
parts. muscle; but, in the lower part, it is placed along the inner side of the shaft of the femur, and is beneath the sartorius muscle. This difference in its connections allows of a division of the arterial trunk into two parts; viz. one in the upper, and one in the middle third of the thigh.

The artery in the upper third of the thigh is contained in The  
upper  
part  
of  
the  
ar-  
tery  
is  
superfi-  
cial. Scarpa's triangular space, where it is enveloped by the crural sheath for about two inches, and is covered only by the skin and the superficial fascia, and by the fascia lata and some

Parts  
behind  
it.

inguinal glands. At first the artery rests on the psoas muscle; and it is subsequently placed over the pectineus, though at some distance from it in this position of the limb, and is separated from it by cellular tissue, and by the profunda vessels and the femoral vein. Its companion vein and the anterior crural nerve have the following position with respect to it:—the femoral vein is on the inner side and close to it at the pubes, but lower down it is placed behind the artery; the anterior crural nerve is on the outer side, being distant about half an inch near Poupart's ligament, and some of the branches of the nerve approach the artery near the apex of the containing space.

Position  
of vein  
and  
nerve.

Branches  
of this  
part  
already  
seen,  
except

The *branches* of this part of the artery are the superficial epigastric and circumflex iliac, two superficial pudic, and the deep femoral branch: the cutaneous offsets have been seen (p. 648.), with the exception of the following, which is beneath the fascia lata.

one ex-  
ternal  
pudic,  
which is  
beneath  
the  
fascia,

The external or *superficial pudic* artery (inferior) arises separately from, or in common with the other pudic branch (superior) (p. 648.). The course of this artery is inwards over the pectineus muscle to the scrotum or the labium pudendi, according to the sex: it perforates the fascia lata at the inner border of the thigh to reach its place of destination. In the integument it anastomoses with branches of the superficial perinæal artery.

and the  
profun-  
da.

Origin

and po-  
sition in  
Scarpa's  
triangle.

The *deep femoral* branch, or the *profunda*, is the largest offset of the femoral artery\*, and arises from the outer part of that vessel, one inch to two inches (Quain) below Poupart's ligament. This branch is consumed in the muscles of the thigh, and its distribution will be afterwards ascertained. In the present dissection it is seen to be placed over the iliacus muscle, where it gives the external circumflex artery to the outer part of the thigh; and then to be directed, with a large vein, beneath the trunks of the femoral vessels to the inner side of the femur.

Femoral  
vein:  
first in-

FEMORAL VEIN.—The principal vein of the limb, whilst in the triangular space in the upper part of the thigh, has

\* Some anatomists apply the term common femoral to the part of the vessel above the origin of the profunda, and give the names superficial and deep femoral to the nearly equal parts into which it divides.

almost the same relative anatomy as the artery. Its position to the artery is not the same, however, throughout: for beneath Poupart's ligament it is on the inner side of that trunk, and on the same level, and is supported on the os pubis between the psoas and pectineus muscles; but it soon winds beneath the artery, and appears on the outer side opposite the upper border of the adductor longus muscle. In this space the vein receives the internal saphenous and the deep femoral branches.

side the artery,

after-wards outside it.

*Peculiarities in the vessels.* — The deviations from the common condition of the vessels in the triangular space, which will here be noted, refer to a change in their position, or to the unusual origin of the chief branch of the artery.

Peculiarities

*Position of the vein.* — The position of the vein with respect to the artery may be altered: for the venous trunk may be placed on the inner side through all the triangular space; or it may be slit so as to present a large vein on each side of the artery for a greater or less extent; or one of the two veins may lie over the arterial tube.

in the position of the vein, or the vein may be divided.

*Origin of the profunda.* — The profunda branch, though arising commonly from the femoral artery between one inch and two inches from Poupart's ligament, may approach nearer to the ligament until it arrives opposite that band, or may even go beyond, and be fixed to the external iliac artery (one example, Quain). But the branch may recede farther and farther from the ligament, till (as in one example, Quain) it leaves the parent trunk at the distance of four inches from the commencement; so that in applying a ligature to the femoral artery in the upper part of the thigh, the thread should be placed four inches below Poupart's ligament, in order that the spot chosen may be free from the disturbing influence of an occasional large offset.

Origin of profunda varies from Poupart's ligament to four inches below.

*Dissection.* — To proceed with the deep dissection, the flaps of skin are to be thrown aside; and the fascia lata is to be cut along the middle line of the thigh and knee, and to be reflected to each side, nearly to the same extent as the skin. Over the knee-joint the student will find the fascia united with the tendon of the extensor muscles of the leg. The limb is to be retained in the same position as in the dissection of the other parts.

Take the fascia from the front of the thigh.

In raising the inner piece of the membrane the narrow muscle (sartorius) that appears should be followed to its insertion into the tibia, and care should be taken of the

Follow out sartorius,


and pre-serve nerves in contact with it. small nerves along its inner border, viz. : the two branches of the internal cutaneous above; the great saphenous and its branch below; and a plexus between the saphenous, internal cutaneous, and obturator, at the middle of the thigh. The dissector is to avoid displacing the muscle whilst he is removing its sheath of fascia.

Dissect the adductors, Internal to the sartorius are some strong muscles (adductors) that are inclined outwards: these are to be laid bare; and the student is to seek a branch of the obturator nerve, to the plexus before mentioned, beneath the more superficial muscle (adductor longus), near where this touches the sartorius.

and clean the extensor muscles. On the outer side of the sartorius are the large extensor muscles of the leg. For the dissection of these the knee is to be bent to make tense their fibres: and the expansion, below, from their tendon to the fascia lata and the knee-joint is to be looked to. One little muscle at the upper part of the thigh, tensor of the fascia lata, is to be cleaned; and a strip of the fascia, corresponding to its width, should be left along the outer aspect of the thigh: behind this slip, the investing membrane is to be divided by one or two transverse cuts, and to be followed backwards to its attachment to the linea aspera of the femur.

Muscles on the front of the thigh. DEEP PARTS ON THE FRONT OF THE THIGH.—The muscles on the front of the thigh are the sartorius, and the extensor of the leg. Many muscles are combined in the extensor, viz. the rectus, vastus externus, and vastus internus and crureus. At the top of the thigh is the small tensor of the fascia lata.

Vessels. A portion of the femoral vessels, viz. the lower half, lies amongst the muscles and supplies them with branches.

Nerves. One large ~~nerve~~  the anterior crural, furnishes offsets to the muscles on the front of the thigh, and is to be learnt with them.

Sarto-rius; The SARTORIUS is the longest muscle in the body, and extends from the pelvis to the leg: it arches over the front of the thigh, passing from the outer to the inner side of the limb, and lies in a hollow between the extensors on the one side, and the adductors on the other. It has a tendinous origin from the anterior upper spinous process of the ilium,



and from the interval between this and the inferior process. Its fibres constitute a thin, ribband-like muscle, which ends in a tendon below the knee, and is *inserted* into the inner surface of the tibia, for about an inch below the tubercle, and three quarters of an inch from the crest of the bone. The muscle is superficial throughout, and is perforated by some cutaneous nerves and vessels. Its upper part is oblique, and forms the outer boundary of the triangular space that contains the femoral artery; it rests on the iliacus, rectus, and adductor longus muscles, as well as on the anterior crural nerve and the femoral vessels. The middle part is vertical: at first it lies in a hollow between the vastus internus and the adductor muscles, this connection continuing as low as the opening for the femoral artery; but beyond that point, the sartorius lies between the vastus and the inner hamstring muscles, where it bounds the popliteal space at the inner side. The femoral vessels and their accompanying nerves are concealed by this portion of the muscle. The lower or tendinous part lies on the internal lateral ligament of the knee-joint, superficial to the tendons of the gracilis and semitendinosus, and separated from them by a prolongation of their synovial membrane: from its upper border there is an aponeurotic expansion that joins, over the knee, that from the extensors; and from its lower border, another that blends with the fascia of the leg. Below the tendon the great saphenous nerve appears with its artery; and piercing it, is the branch of the same nerve.

*Dissection.* — The sartorius is to be turned aside, or cut through if it is necessary, to follow the remaining part of the femoral artery. Beneath the muscle is an aponeurosis between the adductor and extensor muscles; when this is divided the internal saphenous nerve, and a nerve to the vastus internus muscle that sends an offshoot to the knee-joint, will come into view. The plexus of nerves on the inner side of the thigh may now be more completely dissected. The femoral vessels and their branches are to be nicely cleaned. Where the femoral artery passes to the back of the limb its small anastomotic branch arises; this is to be pursued in the fibres of the vastus internus to the knee, and a branch of it is to be followed with the saphenous nerve.

course  
over the  
thigh;  
inser-  
tion.

Con-  
nections  
of the  
first  
or ob-  
lique  
part;

of the  
middle  
part;

and of  
the lower  
part.

Divide  
the sar-  
torius,

and dis-  
sect  
nerves  
and  
vessels.

Aponeurosis over the femoral artery :

The *aponeurotic covering* of the femoral vessels exists where these are covered by the sartorius. It is formed of strong fibres, that are directed transversely between the vastus internus and the tendons of the adductor muscles. Inferiorly the membranous structure ceases at the opening in the adductor magnus by a defined border, beneath which the saphenous nerve and its artery escape.

ends below by a defined border.

Deep part of the femoral artery.

Connections.

*Femoral artery in the middle of the thigh.*—In the middle third the femoral artery is more deeply placed than in the upper third of the thigh. It is covered by the sartorius muscle and the subjacent aponeurosis, in addition to the integuments and the superficial and deep fasciæ; and it lies in a hollow, bounded on the one side by the vastus internus, and on the other by the adductor longus and adductor magnus, by which it is conducted to the opening in the last muscle. On the outer side of the artery and close to it, is the femoral vein; to the outer side also, is the internal saphenous nerve, which is beneath the aponeurosis before noticed, but is not contained within the cellular sheath of the vessels.

Position of vein and saphenous nerve.

Branches.

*Branches.*—Only one named branch, anastomotic, springs from this part of the artery, for the other offsets belong to the muscles.

Anastomotic, which

The *anastomotic branch* (arter. anastomotica magna) arises close to the opening in the adductor muscle, and splits at once into two parts, superficial and deep.

divides into a superficial and a deep branch.

*a.* The *superficial* offset continues with the saphenous nerve to the lower border of the sartorius, and, piercing the fascia lata, ramifies in the integument. *b.* The *deep* or anterior branch is concealed in the fibres of the vastus internus, and descends in them, in front of the tendon of the adductor magnus, to the inner side of the knee-joint, where it anastomoses with the articular branches of the popliteal and anterior tibial arteries. A branch passes outwards from it in the substance of the vastus; this forms an arch in front of the lower end of the femur with an offset of the external articular artery, and supplies the joint.

The two pieces of the anastomotic artery may be separate at their origin, and spring from distinct parts of the parent trunk.

Muscular

*Muscular branches.*—The branches for the supply of the

muscles leave the outer part of the femoral artery, and be-  
long mostly to the sartorius and the vastus internus.

branch-  
es.

The *femoral vein*, in its connections with the parts around, and in its branches, corresponds closely to the femoral artery. Its position with respect to the artery is, as above said, external to, and in contact with it.

Femoral  
vein.

*Peculiarities in the splitting of the artery.*—Occasionally the femoral artery is split into two below the origin of the profunda. Four examples of this peculiarity have been met with, but, in all, the trunks were blended again into one above the opening in the adductor muscle.

The fe-  
moral  
artery  
may be  
divided.

*Position of the vein.*—The femoral vein may change its position here, as in the upper part (p. 663.), and be found on the inner side of the artery; or it may be divided into two trunks, that lie on the sides of its companion vessel.

The vein  
may be  
inside  
the  
artery;

*Size of the vein.*—In some bodies this part of the femoral vein is very small in size, in consequence of the popliteal coursing along the back of the thigh to enter the profunda vein, instead of accompanying the main artery of the limb through the aperture in the adductor magnus.

or split;  
or very  
small.

*Dissection.*—The femoral artery and vein are to be cut across below the origin of the profunda, and to be thrown downwards, preparatory to the deeper dissection. After these are cut, all the cellular membrane and the small veins are to be carefully removed from amongst the branches of the profunda artery and the anterior crural nerve. By this step the upper part of the vastus internus and crureus muscles will be prepared for learning.

To ex-  
pose  
muscles  
on front  
of the  
femur.

The TENSOR VAGINÆ FEMORIS extends only along the upper third of the thigh, and is the smallest and the most external of the outer set of muscles. It takes *origin* from the front of the crest of the ilium, at the outer aspect, and from the anterior margin and the two anterior spinous processes of the same bone. Its fibres form a fleshy belly about two inches wide, and are *inserted* into the fascia lata about three inches below, and in front of the line of the great trochanter of the femur. At its origin the muscle is situate between the sartorius and the gluteus medius, and its fibres are blended with the latter. Beneath it are the ascending branches of the external circumflex artery, and a branch of the superior gluteal nerve that enters it at the under aspect. A strong sheath of fascia surrounds the muscle.

Tensor  
vaginæ  
femoris  
arises  
from  
pelvis,

ends in  
fascia  
lata.

Parts  
around.

Cut  
through  
the last  
muscle.

*Dissection.*—After the muscle has been learnt, the slip of fascia extending from it to the knee may be cut through; and the tensor of the fascia lata being detached from the muscles around, the head of the rectus muscle may be followed to the pelvis.

Outline  
of mus-  
cles on  
front of  
thigh.

The TRICEPS EXTENSOR of the leg consists of three parts, which may be described as three muscles with a common insertion, viz. rectus, vastus externus, and vastus internus and crureus. Or like the extensor of the arm, the muscle may be considered single below and attached by a common tendon; but divided into heads above, that are inserted into separate points of bone.

Rectus  
has an

origin  
at the  
pelvis,  
which is  
double,

The RECTUS FEMORIS forms a fleshy prominence on the front of the thigh, and reaches from the pelvis to the head of the tibia. At its *origin* from the pelvis the muscle has two tendinous processes or heads:—one arises from the anterior inferior spinous process of the ilium; the other (to be afterwards seen) is fixed into a depression on the back of the ilium, close above the brim of the acetabulum. Fleshy fibres succeed to the tendon; and they end inferiorly in another tendon, which joins those of the muscles beneath, and is *inserted* with them into the head of the tibia. The rectus is larger at the middle than at the ends; and its fibres are directed from the centre to the sides, like the feather of a quill, giving rise to that condition called penniform. It is subcutaneous except above, where it is overlaid by the sartorius; but it conceals branches of the external circumflex artery and the anterior crural nerve, and rests on the muscular mass of the vastus and crureus. The upper tendon of the muscle reaches farthest on the anterior surface, where the sartorius lies on it; whilst the lower tendon is most extensive on the posterior aspect, or towards the subjacent muscles.

and an  
insertion  
into the  
head of  
the tibia.

The  
muscle  
is penni-  
form,  
and su-  
perficial,  
except  
above.

Cut the  
rectus,

*Dissection.*—To see the remaining muscles, cut across the rectus near its lower end, and raise it without injuring the branches of vessels and nerves beneath it. The muscular mass on the front of the femur is to be divided into two, along the situation of some descending vessels and nerves. The muscle external to those vessels is the vastus externus, and the larger mass, internal to them, is composed of the vastus internus and crureus: the two last muscles are in-

and  
separate  
the ex-  
tensor  
muscles.



separably united, but if the student wishes to make two distinct parts, he may carry the scalpel through the fibres in a line with the inner border of the patella.

The VASTUS EXTERNUS is one of the parts of the strong extensor muscle of the leg, and its attachment to the femur is very narrow in comparison with its size and thickness. It has a lengthened *origin* externally (beginning above) from the root of the neck of the femur; from the front and the outer surface of the root of the great trochanter; from the line connecting the trochanter with the linea aspera; from the outer margin of the linea aspera; from two-thirds of the line extending downwards to the outer condyle; and, lastly, from the external intermuscular septum. Inferiorly the fibres of the muscle end in an aponeurosis; and this blends with the tendons of the rectus and vastus internus to form a common tendon. The muscle is pointed at the upper part, but enlarged below, where it produces the prominence on the outer side of the thigh. Its cutaneous surface is aponeurotic at the upper part, and is covered by the rectus and tensor vaginæ femoris muscles; but the deep surface rests on the vastus and crureus, and on branches of the external circumflex artery and the anterior crural nerve.

Vastus  
externus

is thin  
at the  
origin;

but is  
thicker  
below,  
at its in-  
sertion.

Parts in  
contact  
with the  
surfaces.

The VASTUS INTERNUS and CRUREUS are inseparably united, and will be here described as one muscle. The fleshy mass arises from the anterior and lateral surfaces of the femur, except at the ends, and its limits may be thus indicated:— It reaches upwards as far as the anterior intertrochanteric line and the trochanter; downwards, to about two inches from the articular end of the femur; outwards, to the vastus externus; and inwards, to the internal margin of the linea aspera as well as the lines continued from it towards the ends of the bone, viz. towards the small trochanter in one direction, and the inner condyle of the femur in the opposite direction. At the lower end of the muscle the fibres terminate in a cutaneous aponeurosis that blends in the common tendon of insertion. The upper part of the muscular mass is buried beneath the sartorius and rectus muscles; but the lower part is superficial, and projects more than the vastus externus at the opposite side of the thigh. The adductor muscles are almost inseparably joined with the vastus along their attachment to the linea aspera.

Vastus  
internus  
and cru-  
reus.

One  
mass on  
the front  
of the  
femur.

Its ori-  
gin;

insertion  
by a  
common  
tendon.

Upper  
part is  
deep,  
but the  
lower is  
super-  
ficial.

Lay bare  
the com-  
mon  
tendon  
of the  
exten-  
sors.

*Dissection.*—The common tendon of the vasti and rectus can be demonstrated, when the expansion from it over the knee-joint is divided along the middle of the patella to the head of the tibia. By reflecting inwards and outwards that thin prolongation the tendon will be laid bare. A strong transverse band will be likewise seen on each side of the patella; the outer of the two is the strongest.

Tendon  
of the  
exten-  
sors;

attach-  
ments;

bursa  
beneath.

Expan-  
sion  
from  
it.

The *tendon* of the *extensor muscles* of the leg is common as before said, to the rectus, the vastus externus, and the united vastus internus and crureus. Its position is in front of the knee-joint, to which it serves the office of an anterior ligament. Wide above where the muscular fibres terminate, it narrows as it descends over the joint, and is inserted inferiorly into the prominence of the tubercle of the tibia and the bone below it for an inch. Close to its attachment to the tibia a synovial bursa is beneath it; and in its fibres the patella is situate, like a sesamoid bone in other situations. (See Ligament of the Patella.) From the upper part of the tendon an aponeurotic expansion is derived: this prolongation, which is strongest on the inner side, is united with the fascia lata and the other tendinous offsets to form a capsule around the joint, and is fixed below to the heads of the tibia and fibula.

Small  
subcru-  
reus  
muscle;

ends on  
the sac  
of the  
joint.

Inter-  
muscular  
septa.

are two:

the outer  
is the  
strong-  
est;

the inner  
is indis-  
tinct.

*Subcrureus muscle.*—Beneath the united vastus and crureus, near the knee-joint, is a thin subcrural band of pale fibres. It is but a part of the muscle on the front of the femur, which is separated from the rest of the fibres by a cellular layer. Attached therefore to the front of the femur in its lower fourth, it ends in aponeurotic fibres on the outer surface of the synovial sac of the knee-joint.

*Intermuscular septa.*—The processes of the fascia lata that limit laterally the extensor muscles of the leg, are thus named, and are fixed to the linea aspera, and the lines leading from it to the condyles of the femur.

The *external* septum is the strongest, and reaches from the outer condyle of the femur to the insertion of the gluteus maximus. It is situate between the vastus externus and the short head of the biceps, to which it gives origin; and is perforated near the outer condyle by the upper external articular vessels. The *inner* partition is very thin along the side of the vastus internus; and, between the inner condyle

and the linea aspera, its place is supplied by the strong tendon of the adductor magnus. The internal articular vessels are transmitted through it to the front of the knee-joint.

The *external circumflex artery* is the chief vessel for the supply of the muscles of the front of the thigh. It arises from the outer side of the profunda (deep femoral) artery, and is directed horizontally outwards through the divisions of the anterior crural nerve, and beneath the sartorius and rectus muscles, to the under surface of the vastus externus, where it ends in branches. Offsets are given from this artery to the rectus and the sartorius; and its terminal branches consist of an ascending, a transverse, and a descending set.

Artery to the muscles on the front of the thigh.

Its branches are —

a. The *ascending branches* are about three in number, and are directed beneath the tensor vaginæ femoris to the back of the ilium, where they anastomose with the gluteal artery.

an ascending set,

b. The *transverse* or middle set, the least numerous and the smallest in size, perforate the vastus externus, and anastomose on the back of the thigh with the sciatic and perforating arteries.

a transverse,

c. The *descending branches* are the largest, and are distributed to the vasti muscles. One considerable offset enters the vastus externus, and reaching the knee, anastomoses on it with the external articular arteries.

and a descending set.

*Peculiarities in the origin* of this artery are very frequent. Thus the vessel may arise as one trunk from the superficial instead of the deep femoral artery. Or it may be represented by two pieces, which may spring from either of the two femoral trunks: or these may be derived from both trunks — one piece being obtained from each: this last arrangement is the most frequently found.

Varieties in the trunk and branches.

The ANTERIOR CRURAL NERVE is derived from the lumbar plexus (p. 578.), and supplies the muscles and the integument of the front of the thigh, and the integument of the inner side of the leg. Soon after the trunk of the nerve leaves the abdomen it is flattened, and is divided into a superficial or cutaneous, and a deep or muscular part.

Nerve of the front of the thigh

is divided.

A. The *superficial* part of the nerve ends in these three branches: the internal and the middle cutaneous of the thigh, and the great saphenous.

From its superficial part arise —

The *middle cutaneous nerve* perforates the fascia lata, middle

cutaneous ; sometimes also the sartorius, about three inches below Poupart's ligament, and extends on the surface of the thigh to the knee. Its cutaneous distribution is described at page 652.

internal cutaneous ; The *internal cutaneous nerve* sends two or more small twigs through the fascia lata to the integument of the upper third of the thigh, and then divides in front of the femoral artery, or on the inner side, into the two following branches, anterior and inner.\* Sometimes these branches, in which the nerve ordinarily ends, arise from the anterior crural trunk at separate spots.

which has The *anterior* branch is directed to the inner side of the knee-joint. As far as the middle of the thigh it lies over the sartorius, but it then pierces the fascia lata, and ramifies in the integument as before said (p. 652.).

anterior and The *inner* branch is distributed in the integument of the inner side of the leg, just below the knee, but it remains beneath the fascia lata as far as the knee (p. 652.). Whilst underneath the fascia the nerve lies along the inner border of the sartorius, and joins in a plexus, about the middle of the thigh, with offsets of the obturator and internal saphenous nerves. When this branch is small it ends in the plexus just mentioned, and in twigs to the inner part of the thigh, instead of being continued onwards to the leg.

Internal saphenous nerve The *internal saphenous* nerve is the largest of the three superficial branches ; it becomes cutaneous on the inner side of the knee, and accompanies the vein of the same name to the foot (p. 652.). In the thigh the nerve takes the course of the deep blood-vessels: thus it approaches the femoral artery, where this is concealed by the sartorius, and is continued along the outer side of that vessel, beneath the aponeurosis covering the same, as far as the opening in the adductor magnus muscle. At that spot the nerve passes from beneath the aponeurosis, and is continued under the sartorius muscle to the upper part of the leg, to become cutaneous as before said. It supplies two cutaneous offsets whilst it is contained in the thigh beneath the fascia.

becomes cutaneous at the knee; One of these offsets (*communicating branch*) arises about the middle of the thigh, and crosses inwards, beneath the sartorius, to

has a communicating

\* This is the arrangement that is most commonly met with. — See foot note to the Second Edition, p. 624.



join the internal cutaneous and the obturator in the plexus: this branch is sometimes absent. The other *branch* to the *front* of the *patella* springs from the nerve near the knee-joint, and perforating the sartorius muscle and the fascia lata, ends in the integument over the knee (p. 652.).

B. The *deep* or *muscular* part of the anterior crural nerve gives branches to all the muscles of the front of the thigh, except the tensor vaginae femoris; and supplies also an offset to one of the adductor muscles, viz. the pectineus.

Two slender *nerves* cross beneath the femoral artery, and enter the anterior surface of the *pectineus*.

*Branches* to the *sartorius* are furnished by the middle or by the internal cutaneous nerve, whilst it is in contact with that muscle.

A *nerve* enters the under surface of the *rectus* muscle at the upper part, and divides into branches as it is about to penetrate the fibres.

The *nerve* to the *vastus externus* divides into two or more branches as it enters the muscle. From one of these an *articular* filament is continued downwards to the knee-joint, which it enters on the anterior aspect.

The *nerve* to the *vastus internus* is nearly as large in size as the internal saphenous, in common with which it often arises. To the upper part of the muscle it furnishes one or more branches, and is then continued beneath the aponeurosis covering the femoral vessels as far as the centre of the thigh, where it ends in offsets to the muscle and the knee-joint.

The *articular* branch is prolonged to the inner side of the knee-joint, on or in the vastus, and on the tendon of the adductor magnus, and is distributed over the synovial membrane of the front of the articulation: this small nerve accompanies the deep branch of the anastomotic artery.

A *branch* of nerve to the *tensor vaginae femoris* is derived from the superior gluteal (p. 687.), and enters the under surface of the muscle. In the fibres it extends nearly to the lower end.

*Directions.*—After the examination of the muscles of the front of the thigh with the vessels and nerves that are furnished to them, the student is next to learn the adductor muscles and their vessels and nerves.

*Dissection.*—To prepare the muscles, the cellular tissue is

tion of adductor muscles. to be taken from them, and the superficial adductors are to be separated one from another. Let the student be careful of the branches of the obturator nerve in connection with the muscles, viz. those offsets entering the muscular fibres, and the plexus on the inner side of the thigh. Lastly, should any cellular tissue and veins be left with the profunda and its branches, the whole must be cleared away.

#### DEEP PARTS ON THE INNER SIDE OF THE THIGH.

The adductor muscles and their position. The muscles in this position are the three adductors, longus, brevis, and magnus, with the gracilis and the pectineus; these have the under-mentioned position with respect to one another. Internal to all and the longest, is the gracilis. Superficial to the others, are the pectineus and the adductor longus; and beneath those two are the short adductor and the adductor magnus.

Vessels. In connection with these muscles, and supplying them, are the profunda artery (of the femoral) and its branches, with the accompanying vein.

Nerve. The obturator nerve lies amongst the adductor muscles, and furnishes branches to them.

Gracilis The GRACILIS reaches from the pelvis to the tibia, and is fleshy and riband-like above, but tendinous below. The muscle *arises* by an aponeurosis, two to three inches in depth, from the lower half of the body and all the descending ramus of the os pubis close to the inner margin. Inferiorly it is *inserted* by a flat tendon, about half an inch wide, into the inner surface of the tibia, beneath the sartorius. The muscle is superficial throughout. At the upper part of the thigh it is flattened against the adductor magnus, so as to have its borders directed forwards and backwards; but in the lower third it intervenes between the sartorius and semi-membranosus muscles, and forms part of the inner boundary of the popliteal space. Its tendon, near the insertion, is above that of the semi-tendinosus, though on the same level, and both lie over the internal lateral ligament; and an expansion is continued from it to the fascia of the leg, as in the tendon of the sartorius. A bursa separates it from the ligament of the joint, and projects above it to the sartorius tendon.

Position to other muscles. takes origin from the pelvis, is inserted into tibia.

The PECTINEUS is the highest of the muscles directed from the pelvis to the inner side of the femur. It has a fleshy origin from the crest on the os pubis between the spine and the pectineal eminence, and from the triangular surface of bone in front of that line; and it is *inserted* inferiorly by a tendon, about two inches in width, into the back of the small trochanter, and the upper half of the line which extends from it to the linea aspera. The muscle is twisted, so that the surfaces which are directed forwards and backwards near the pelvis, are turned inwards and outwards at the femur. The pectineus lies between the psoas and the adductor longus; and the internal circumflex vessels pass between its outer border and the former muscle. One surface is in contact with the fascia lata; and the opposite touches the obturator muscle and nerve, and the adductor brevis.

Pectineus.

Origin from pubes,

inserted into femur.

Muscle is twisted.

Parts on the sides and surfaces.

The ADDUCTOR LONGUS lies below the pectineus, and is triangular in form, with the apex at the pelvis and the base at the femur. It *arises* by a narrow tendon from the body of the os pubis near the angle of union of the crest and the symphysis, and is *inserted* along the middle third of the shaft of the femur into the inner margin of the linea aspera. This muscle is situate between the gracilis and the pectineus, and forms part of the inner boundary of the triangular space containing the femoral vessels. Its anterior surface is covered near the femur by the femoral vessels and the sartorius; and the posterior rests on the other two adductors, on part of the obturator nerve, and on the deep femoral artery. Aponeurotic bands connect the tendon of the muscle at its insertion with the tendons of the adductor magnus and vastus internus.

Adductor longus extends from pelvis to femur.

Its connections with muscles and vessels.

*Dissection.*—Some of the deeper muscles, with the obturator nerve and the profunda vessels, will be arrived at by reflecting the two last muscles.

Dissection of

On cutting through the pectineus near the pubes, and throwing it down, the dissector may occasionally find the small accessory nerve of the obturator that turns beneath its outer border; if this is present, its branches to the hip-joint and the obturator nerve are to be traced out. The adductor longus is then to be divided near its origin, and raised with care, so as not to destroy the branches of the

obturator nerve

obturator nerve beneath; its tendon is also to be detached from that of the adductor magnus to see the branches of the profunda artery. Now, the adductor brevis will be laid bare, with a part of the obturator nerve crossing over it to enter the plexus at the inner side of the thigh, and with a deeper part of the same nerve beneath it; the muscle should be separated from the subjacent adductor magnus, where the lower branch of the nerve and an artery issue. In this last step of the dissection the student should seek a small articular branch of the obturator nerve, that descends on and in the fibres of the adductor magnus to the knee-joint.

The *accessory obturator nerve*\* (Schmidt) is derived from the trunk of the obturator near the lumbar plexus (p. 578.), and passes from the abdomen over the brim of the pelvis. In the thigh this branch turns beneath the pectineus and joins the superficial part of the obturator nerve: at the same spot it supplies an offset to the under surface of the pectineus, and another to the hip-joint with the articular artery. When the nerve is small, one or more of these offsets are wanting.

The ADDUCTOR BREVIS has a thin fleshy and aponeurotic attachment to the front of the os pubis. External in position to the gracilis, with which it is united, the muscle *arises* from the front of the symphysis and the ramus of the pubes, reaching upwards to the adductor longus, but not quite so low as the muscle with which it is conjoined. It is *inserted* behind the pectineus into all the line leading from the linea aspera towards the small trochanter. In front of the muscle are the pectineus and the adductor longus; but it is gradually uncovered by the latter below, and the contiguous borders of the two are side by side at their insertion into the femur: on this aspect, too, are the superficial piece of the obturator nerve, and the profunda artery. Behind the muscle is the adductor magnus, with the deep piece of the obturator nerve. In contact with the upper border is the obturator externus, and the internal circumflex artery passes between the two.

\* This small nerve is often absent; it was found only four or five times in nine or ten bodies that were examined by its discoverer. The name given to it by Schmidt refers to this irregularity, viz. nerv. ad obturatorem accessorius inconstans.— *Commentarius de Nervis Lumbalibus.*



The OBTURATOR NERVE is a branch of the lumbar plexus (p. 578.), and supplies the adductor muscles of the thigh, as well as the hip and knee-joints. The nerve issues from the pelvis through the aperture in the upper part of the thyroid foramen; and it divides in that opening into two parts, which are named superficial and deep, from their position with respect to the adductor brevis muscle.

Obtura-  
tor  
nerve  
  
is divi-  
ded into  
two:

The *anterior* or *superficial* part of the nerve joins the plexus of the internal cutaneous and saphenous nerves at the inner aspect of the thigh (p. 672.). The nerve is directed over the adductor brevis, but beneath the pectineus and the adductor longus. At the lower border of the last muscle it furnishes an offset to join in the interlacement of the nerves, but the remainder of it is continued to the femoral artery, on which it is distributed. In addition to the branches before mentioned, the nerve receives (sometimes) the communicating twig from its accessory branch, and supplies the hip-joint, and some of the surrounding muscles.

the su-  
perficial  
part  
  
joins  
plexus  
in the  
thigh,  
ends on  
femoral  
artery.  
  
Branch-  
es are

*Branches.*—Near the pelvis or in the aperture of exit, this division of the nerve sends outwards an *articular* twig to the hip-joint, with the artery to the same part. *Muscular* branches are furnished to the adductor longus, the adductor brevis, and the gracilis.

to hip-  
joint,  
  
Muscu-  
lar to  
some ad-  
ductors.

*Unusual condition of the nerve.*—In some bodies this superficial division of the nerve is of large size, and extends beyond the plexus in the middle of the thigh. In such instances the nerve joins freely in the plexus, and gives cutaneous offsets to the integument of the thigh; but is afterwards continued along the inner border of the sartorius to the inner side of the knee, where it perforates the fascia to end in the integument: it has, in fact, a position and distribution similar to that of the inner branch of the internal cutaneous nerve (p. 672.), whose place it takes.

This  
part may  
be larger  
  
and ex-  
tend to  
the inner  
side of  
the  
knee.

The *posterior* or *deep* part of the obturator nerve pierces the fibres of the external obturator muscle, and is continued beneath the adductor brevis to be distributed chiefly in the adductor magnus. Offsets are given from it to the contiguous muscles, and one to supply the knee-joint.

Deep  
part of  
the  
nerve

*Branches.*—*Muscular* branches enter the obturator externus as the nerve pierces it; others belong to the large, and sometimes also to the short adductor. A slender *articular* branch enters the fibres of the adductor magnus and gives branch

ends in  
adductor  
magnus,  
  
and gives  
branch

to knee-joint. towards the lower part, and passes through them, near the linea aspera, to reach the popliteal artery, by which it is conducted to the back of the knee-joint: its termination must be seen in the dissection of the popliteal space.

Dissect profunda. *Dissection.*—To prepare the profunda artery and its branches, supposing the veins and the cellular membrane removed, it will be requisite to follow backwards the internal circumflex artery above the upper border of the adductor brevis, and to trace the perforating branches through the tendons of the adductors near the femur.

Pro-funda artery, origin, course, and ending. The PROFUNDA (deep femoral) is the chief muscular artery of the thigh, and arises from the femoral trunk about one inch and a half below Poupart's ligament (p. 662.). At its origin the vessel is placed on the outer side of the parent trunk. It is then directed inwards beneath the femoral vessels to the inner side of the femur. Again changing the direction of its course, it runs parallel to the femoral artery, but deeper in position, to the lower third of the thigh, where it ends in a small branch that pierces the adductor magnus. Where the vessel lies in the triangular space of the thigh (near its origin) it rests on the iliacus muscle, but on the inner side of the femur it is placed over the adductor brevis, and from that spot to its termination, between the adductors longus and magnus.

Branches to muscles of the thigh join freely. Its *branches* are numerous to the surrounding muscles and the bone, and maintain free anastomoses with other vessels supplied to the upper part of the thigh, as well as with those of the leg. It is through these communications that the blood finds its way to the lower part of the limb when the tube of the chief artery is obliterated either above or below the origin of the profunda. The branches to the adductor muscles are unnamed. The named branches are these:—external circumflex to the extensor muscles of the leg; internal circumflex round the inner side of the femur to the back of the thigh; and perforating arteries through the adductors to the same locality.

The named branches are—  
external circumflex; The *external circumflex* artery has been described in the dissection of the muscles of the front of the thigh (p. 671.).

internal circumflex; The *internal circumflex* branch arises from the inner and posterior part of the profunda, and turns backwards between the psoas and pectineus, above the border of the adductor brevis, along the side

of the tendon of the external obturator muscle. Having reached the back of the thigh, it ends in two branches, which will be seen in the dissection of the buttock. It supplies the under-mentioned branches to the inner side of the thigh:—An *articular* artery enters the hip-joint through the notch in the acetabulum. At the border of the adductor brevis two *muscular* branches arise: one ascends to the obturator and the superficial adductor muscles; the other, which is larger, descends beneath the adductor brevis, and ends in this and the largest adductor.

*Peculiarities in origin.*—The origin of the internal circumflex is very variable. In one body it may be from the femoral artery above the profunda; in another from the external iliac artery, or its branches—the epigastric and circumflex iliac.

The *perforating branches* are usually three in number, and pierce the tendons of some of the adductor muscles close to the linea aspera of the femur. The *first* is opposite the lower border of the pectineus, and perforates the short and large adductors. The *second* branch arises lower down, and passes through the same muscles as the preceding: from it a *nutritious* artery is supplied to the femur. The *third* artery springs from the deep femoral trunk below the adductor brevis, and is transmitted through the adductor magnus. The terminal branch of the profunda (fourth perforating) pierces the adductor magnus. These several branches supply the muscles on the back and the outer part of the thigh; and anastomose above with branches of the internal iliac, and below with those of the popliteal artery.

The *profunda vein* results from the union of the different branches corresponding to those of its companion artery. It closely accompanies the artery of the same name, to which it is superficial, being between this and the femoral vessels. Sometimes the vein is suddenly enlarged at the upper part by the union of a large trunk from the popliteal vein, which is directed upwards behind the adductor magnus, and then pierces this muscle.

*Dissection.*—To bring into view the remaining muscles, viz. the adductor magnus, the obturator externus, and the insertion of the psoas and iliacus, the adductor brevis is to be cut through, and the cellular membrane to be removed from each. After the adductor magnus has been learnt, it will be needful to detach a few of the upper fibres to examine the obturator externus.

The ADDUCTOR MAGNUS is narrow at the pelvis, and wide at the femur: triangular in form, the base is directed up-

wards, whilst one side is attached to the femur and the other is free at the inner part of the thigh.

origin is narrow ;

fibres diverge to their insertion,

some being horizontal,

others vertical,

and form two different parts.

Connections of the anterior and posterior surface ;

upper and lower borders ;

and its insertion.

Opening for the vessels ;

The muscle takes its origin from the part of the innominate bone that corresponds to the subpubic arch, extending from the lower border of the symphysis pubis to the lower part of the tuberosity of the ischium. The fibres are directed with different degrees of obliquity, to their attachment to the femur. Thus the upper fibres, from the rami of the pubes and ischium, diverge from their origin, and construct almost a distinct part : they are horizontal above, but become more and more oblique below, and are *inserted* (from above down) into the linea quadrati and the line continued from the great trochanter to the linea aspera, into all the linea aspera, and into a small part of the line leading from that crest of bone to the inner condyle of the femur. Whilst the remaining fibres from the tuberosity of the ischium are vertical in direction, and end in a tendon at about the lower third of the thigh ; this tendon is inserted into the inner condyle of the femur, and is connected by a fibrous expansion to the line leading upwards from that point of the bone to the linea aspera.

The muscle consists of the two parts above described, which differ in their characters. The upper one, thin and fleshy, forms a septum between the other adductors and the muscles on the back of the thigh ; but the inner or lower piece, partly fleshy and partly tendinous, constitutes the inner thick margin of the muscle. On the anterior surface are the other two adductor muscles and the pectineus, with the obturator nerve and the profunda artery. The posterior surface is in connection with the hamstring muscles and the great sciatic nerve. In contact with the upper border are the obturator externus and the quadratus femoris, with the internal circumflex artery ; and along the lower or inner border are the gracilis and the sartorius. At its attachment to the femur the muscle is closely united with the other adductors, particularly the adductor longus, and is there pierced by apertures for the passage of the femoral and perforating arteries.

The *opening* in the adductor *for* the transmission of *the femoral vessels* into the popliteal space is tendinous on the anterior, but fleshy at the posterior aspect. It is situate at



the point of junction of the middle with the lower third of the thigh, and is larger than is necessary for the passage of the vessels. On the outside it is bounded by the vastus internus, but on the inside, by the tendon of the adductor magnus, with some fibres added from that of the long adductor.

The PSOAS and ILIACUS arise separately in the abdomen (p. 572.), but are united in the thigh. The conjoined crural portion of these muscles comes beneath Poupart's ligament, and descends to be *inserted* by a tendon into the back of the small trochanter of the femur, as well as by fleshy fibres into a special surface of the bone in front of and below that eminence. Beneath the ligament the muscles occupy the interval between the ilio-pectineal eminence and the anterior superior spinous process of the ilium. On the front of the psoas is the femoral artery, and between the two muscles lies the anterior crural nerve; whilst the fleshy mass covers the capsule of the hip-joint and an intervening bursa. The pectineus and the internal circumflex artery are contiguous to the inner border; and the sartorius and vastus internus, to the outer edge of the muscles.

The OBTURATOR EXTERNUS is of a conical form, with the base at the pelvis and the apex at the femur. The fibres of the muscle take *origin* from the outer surface of the obturator membrane for the anterior two-thirds; and from the bone bounding internally the foramen of the same name, though unequally, for opposite the symphysis pubis the attachment is an inch wide, but lower down only half that width. From that spot the fibres are directed obliquely outwards and backwards to be *inserted* by a tendon into the pit at the root of the great trochanter. This muscle is concealed by the pectineus, adductor brevis, and adductor magnus; it is pierced by part of the obturator nerve, and covers the obturator membrane and artery. As it courses backwards it is in contact with the inner, and the lower part of the hip-joint. The insertion of the muscle will be seen in the dissection of the buttock.

*Dissection.*—By detaching the obturator muscle in part from the pelvis, the branches of the artery and nerve of the same name will be seen amongst its fibres.

The *obturator artery* is a branch of the internal iliac in

tor ar- the pelvis (p. 602.), and enters the thigh through the upper  
tery part of the thyroid foramen; whilst in its aperture the  
divides artery divides into two parts, that inosculate, and form a  
into two, circle around the obturator membrane beneath the muscle.

upper The *upper* branch extends along the inner half of the  
and membrane, and anastomoses inferiorly with the other. The  
lower lower perforates the membrane beneath the upper branch,  
branch; and turns downwards to form a circle by uniting with the  
preceding: this supplies an *articular* twig to the hip-joint.

this Offsets of the obturator artery are furnished to the  
gives ar- muscle that covers it; and some small twigs extend even to  
ticular the upper part of the adductors.  
twig.

Muscu-  
lar.

Branch- *Branches* of *nerve* to the muscle come from the deep divi-  
es of the sion of the obturator trunk, and perforate the membrane  
the nerve. with the lower branch of the artery.

## SECTION II.

### THE BUTTOCK, OR THE GLUTEAL REGION.

Position of the body. *Position.*—DURING the dissection of the back of the thigh the body is placed with the face down; and the pelvis is to be raised by blocks until the lower limbs hang almost vertically over the end of the dissecting table.

Directions. *Directions.*—Now the body is turned, the student can better recognise the points of bone that mark, posteriorly, the limit between the thigh and the abdomen (p. 645.). Both this section and the following one are to be gone through in the time appointed for the body to lie in its present position.

Take up the skin. *Dissection.*—The integument is to be raised from the buttock by means of these incisions:—One is to be made along the crest of the ilium, and to be continued in the middle line of the sacrum to the tip of the coccyx; another is to be begun where the first terminates, and to be carried outwards and downwards on the thigh till it is about six inches below the great trochanter. The flap of skin thus marked out above and below is to be thrown down.

Cutaneous nerves. Several of the cutaneous nerves of this region will be found in the fat, or beneath it, along the line of the crest of

the ilium. Beginning in front, the student will first meet with branches of the external cutaneous rather below the crest. Crossing the crest, near its front, is an offset of the last dorsal nerve, and, farther back, another from the ilio-hypogastric nerve; whilst in a line with the outer border of the erector spinæ are two or three branches of the lumbar nerves. By the side of the sacrum and coccyx are two or three offsets of the sacral nerves.

The remaining cutaneous nerves are derived from the small sciatic, and must be sought, beneath the fat, along the line of the lower incision, where they come from underneath the gluteus maximus; some turn upwards over that muscle, and others are directed down to the thigh.

**CUTANEOUS NERVES.**—The nerves distributed in the integument of the buttock are small but numerous, and are derived from the spinal nerves (posterior divisions), from the branches of the lumbar and sacral plexuses, and from the last dorsal nerve.

*Branches from the spinal nerves.*—The branches from the posterior divisions of the lumbar nerves are two or three in number, and cross the crest of the ilium at the place of attachment of the erector spinæ: they ramify in the integument covering the gluteus muscle, and some branches may be traced nearly to the trochanter major. The branches of the sacral nerves perforate the gluteus maximus near its origin, and are then directed outwards for a short distance in the integument over it. These offsets are usually three in number; the largest is opposite the lower end of the sacrum, another is near the crest of the ilium, and the third is between the other two.

*Nerves from the lumbar plexus.*—Parts of two nerves from the lumbar plexus, viz. ilio-hypogastric and external cutaneous, are spent in the integument of this region. The iliac branch of the ilio-hypogastric nerve crosses the crest of the ilium in front of the branches from the lumbar nerves, and extends only a short distance below the crest: this branch is very variable in size, or it may be wanting. Offsets of the external cutaneous nerve of the thigh bend backwards to the integument above the great trochanter, and cross the divisions of the branch of the last dorsal nerve.

*Nerves from the sacral plexus.*—Only one nerve of this plexus, the small sciatic, sends superficial branches to the buttock. Its cutaneous offsets appear along the lower border of the gluteus maximus; two or three ascend round the edge of the muscle, and

from  
above  
where  
found.

Other  
nerves of  
small  
sciatic.

Sources  
of the  
cutaneous  
nerves.

From  
lumbar

and  
sacral  
nerves.

From  
lumbar  
plexus,  
through  
ilio-hy-  
pogas-  
tric, and

external  
cutaneous.

From  
sacral  
plexus,  
through  
small  
sciatic.

are lost in the integument over the lower part; the remaining branches descend to the thigh, and will be afterwards noticed on it.

The *last dorsal nerve* supplies the buttock by means of its lateral cutaneous branch (p. 462.). This offset perforates the muscles of the abdomen, and crosses the anterior part of the crest of the ilium to be distributed over the fore part of the gluteal region, as low as the great trochanter.

*Dissection.*—In the dissection of this region, the thin and unimportant deep fascia may be disregarded, in order that the great gluteal muscle, which is the most difficult in the body to make clean, may be well displayed. Supposing the student desirous to lay bare the muscle at once, let him turn aside the cutaneous nerves, and draw away and rotate inwards the limb, to make tense the muscular fibres. Having cut through the fat and fascia down to the muscle, let him carry the scalpel along one fibre at a time in the direction of a line from the sacrum to the femur, until all the coarse fasciculi are cleaned. If it is the right limb, the dissection may be begun at the upper border; but if the left, at the lower margin of the muscle.

The *fascia of the buttock* is a prolongation of that enveloping the thigh, and is fixed to the crest of the ilium, and the sacrum and the coccyx. It is much thicker in front of than on the gluteus maximus, and gives attachment anteriorly to the gluteus medius which it covers. At the edge of the gluteus maximus the fascia is slit to encase this muscle.

The GLUTEUS MAXIMUS is the most superficial muscle of the buttock, and reaches from the pelvis to the upper part of the femur. Its origin from the pelvis is partly osseous and partly aponeurotic:—thus it is attached superiorly to the innominate bone, viz. to the posterior fourth of the crest of the ilium, and to a special impression on the bone below the crest; inferiorly it is connected with the back of the last piece of the sacrum, with the side of the coccyx, and with the great sacro-sciatic ligament; and between those osseous attachments it is fixed into the aponeurosis covering the multifidus spinæ muscle. From this origin the fibres are directed outwards to their *insertion*:—the upper two-thirds, with a few of the lowest fibres end in the fascia lata of the outer part of the thigh; and the remainder are fixed into

From  
last  
dorsal  
nerve.

Clean  
gluteus  
maxi-  
mus.

Mode of  
proceed-  
ing.

Fascia  
of the  
buttock  
is thin  
and un-  
import-  
ant.

Gluteus  
maxi-  
mus.

Origin  
above  
from  
pelvis;

inserted  
below  
into the  
femur.



the femur in the lower part (three inches) of the line leading from the linea aspera to the great trochanter. The gluteus forms the prominence of the buttock, and resembles the deltoid in its situation and in the coarseness of its texture. Its cutaneous surface is covered by the common investing fasciæ of the limb, and the superficial nerves; the parts in contact with the under surface will be seen when the muscle is cut through. The upper border overlays the gluteus medius; and the lower border, which is longer and thicker than the upper, forms the fold of the nates and bounds posteriorly the perinæal space. Beneath the lower border the hamstring muscles and the sciatic vessels and nerve are placed.

Connections of the surfaces

and borders.

*Dissection.*—The gluteus maximus is to be cut across near the pelvis but external to the sacral nerves perforating it, and without injuring the subjacent sacro-sciatic ligament, to which the lower fibres are closely joined. The depth of the muscle will be ascertained by the fascia beneath it, and by some vessels. When this intermuscular layer is arrived at, the outer part of the gluteus is to be thrown towards its insertion, and the sciatic artery and nerves are to be detached from the under surface, though the branches that enter the muscular surface must be cut.

Divide the gluteus maximus.

The loose fat is to be taken away from the hollow between the pelvis and the trochanter, without injuring the vessels and nerves; the several muscles of this region are then to be cleaned, and the fibres of each are to be made tense, at the time of its dissection, by rotating the femur. In removing the fat from the tuberosity of the ischium and from the great trochanter, the bursa on each prominence of bone should be observed. The vessels, nerves, and muscles to be made out in this region, are noticed below in the enumeration of the parts beneath the gluteus.

Clean parts beneath.

Lastly, the origin of the muscle is to be removed; and the sacral nerves, being dissected out of it, are to be followed to the surface of the great sacro-sciatic ligament, where they are united, and concealed by some aponeurotic fibres.

Dissect out sacral nerves.

*Parts beneath the gluteus.*—At its origin the gluteus maximus rests on the pelvis, and conceals part of the ilium, sacrum, and coccyx; above, the muscle also covers the tuberosity of the ischium, the origin of the hamstring muscles,

Parts covered by gluteus at its origin

and in-  
sertion, and the great sacro-sciatic ligament. At its insertion it covers the upper end of the femur with the great trochanter, and the origin of the vastus externus. Between the muscle and each prominence of bone (tuberosity and trochanter) is a large, loose synovial membrane; and between it and the vastus externus is another sac.

and by  
the in-  
terven-  
ing part  
of the  
muscle. In the hollow between the pelvis and the femur the muscle conceals, from above downwards, the undermentioned parts:—First is a portion of the gluteus medius; and below it is the pyriformis, with the superficial branch of the gluteal artery between them. Coming from beneath the pyriformis are the sciatic vessels, and the sciatic nerves (large and small), which descend to the back of the thigh between the great trochanter and the tuberosity of the ischium; with these are the pudic vessels and nerve, and the nerve to the obturator internus muscle, which are directed inwards through the small sacro-sciatic notch. Still lower down is the tendon of the obturator internus muscle, with a fleshy fasciculus (gemellus) above and below it. Next follow the thin quadratus femoris muscle, and the upper part of the adductor magnus; at the upper border of the quadratus is the tendon of the obturator externus, and at the lower border, between it and the adductor, is one of the terminal branches of the internal circumflex artery.

The ex-  
ternal  
branches  
of sacral  
nerves  
are  
united  
beneath  
gluteus. *Sacral nerves.*—The external branches of the posterior divisions of the three first sacral nerves, after passing outwards beneath the multifidus spinæ (p. 420.), are joined by loops on the surface of the great sacro-sciatic ligament. Two or three cutaneous offsets are derived from this intercommunication, and pierce the fibres of the gluteus maximus to be distributed on the surface (p. 683.).

Gluteus  
medius The GLUTEUS MEDIUS is triangular in form, and has its base at the innominate bone, and its apex at the femur. It arises from the outer surface of the os ilii, between the crest and the superior curved line, except where the gluteus maximus is attached; and from the strong fascia covering its anterior part. The fibres of origin converge to a tendon which is inserted into an impression across the outer surface of the great trochanter, extending from the tip behind to the root in front. The superficial surface is concealed in part by the gluteus maximus; and the deep is in contact with the glu-  
and in-  
serted  
into tro-  
chanter.  
Convec-  
tions.

teus minimus, and the gluteal vessels and nerve. The anterior border is joined with the gluteus minimus, and the posterior is contiguous to the pyriformis, only the gluteal artery intervening. A small bursa is between the tendon of insertion and the trochanter.

*Dissection.*—When the gluteus medius is detached from the ilium, and partly separated from the gluteus minimus beneath, the gluteal vessels and nerve will come into view. The two chief branches of the artery and nerve,—one being near the crest of the ilium, and the other lower down,—are to be traced through the fleshy fibres as the reflection of the gluteus is proceeded with; and the accompanying nerve is to be followed on at the same time to the tensor vaginae femoris muscle. A branch of the artery to the gluteus maximus has necessarily been cut in removing that muscle.

The *gluteal artery* is the largest branch of the internal iliac (p. 601.), and issues from the pelvis above the pyriformis muscle. On the dorsum of the ilium it ends in offsets that supply the gluteal muscles and the bone, and anastomose with the other branches in this situation. Its named branches are superficial and deep:—

*a.* The *superficial* branch sends inwards a few twigs over the sacrum, and ends in the gluteus maximus, which it penetrates on the under surface.

*b.* The *deep branch* is the continuation of the artery, and lies between the two smaller gluteal muscles: it subdivides into two pieces. One (superior) courses along the origin of the gluteus minimus, with a branch of the nerve, to the front of the crest of the ilium, where it anastomoses with the ascending branches of the external circumflex artery. The other division (inferior) is directed forwards over the middle of the smallest gluteal muscle, towards the lower anterior spine of the ilium and the great trochanter, and communicates also with the external circumflex branches; some offsets from it pierce the muscle to supply the hip-joint.

*Vein.*—The companion vein of this artery enters the pelvis, and ends in the internal iliac vein.

The *superior gluteal nerve* is a branch of the lumbo-sacral cord (p. 576.). It accompanies the gluteal artery, and divides, like it, into two branches for the supply of the two smallest gluteal muscles; but the lower branch may be traced forwards into the tensor vaginae femoris.

Detach gluteus medius to see gluteal vessels

and nerve.

Gluteal artery is

divided into two:

superficial and

deep branch:

this has an upper

and a lower piece.

Gluteal vein.

Superior gluteal nerve is muscular.

Gluteus  
mini-  
mus.

Attach-  
ments.

Is next  
the bone,

and is  
joined  
with  
preced-  
ing.

Divide  
smallest  
gluteus.

Outer  
head of  
the rec-  
tus ;  
where  
attached.

Origin  
in the  
pelvis.

Inser-  
tion into  
the  
femur ;

lies in  
sacro-  
sciatic  
notch.

position  
to other  
parts.

Dissect  
out the  
vessels  
and the  
nerves.

The *GLUTEUS MINIMUS* is likewise conical in shape, and *arises* from the dorsum of the ilium between the curved lines on the bone. The fibres are collected on a tendon, which is *inserted* into an oblique impression along the fore part of the great trochanter, and is united inferiorly with that of the gluteus medius. One surface is in contact with the gluteus medius, and the gluteal vessels and nerve ; the other, with the hip-joint and the bone, and the outer head of the rectus femoris muscle. The anterior border is blended with the other gluteus ; and the posterior touches the pyri-formis muscle.

*Dissection.*—The smallest gluteal muscle should be cut through near the innominate bone, and the tendinous part of the rectus femoris, close above the hip-joint, defined. Whilst detaching the muscle from the parts beneath, the student cannot fail to notice the connection between its tendon and the capsule of the joint. The deep vessels to the articulation may be observed and followed after the muscle is removed.

The *outer head* of the *rectus femoris* is a slip of tendon about an inch and a half long, that reaches outwards, almost horizontally, above the margin of the acetabulum. In front it joins the other tendinous piece of the rectus, that is attached to the anterior inferior spine of the ilium ; and below it is connected by fibres with the capsule of the hip-joint.

The *PYRIFORMIS* *arises* in the pelvis from the front of the sacrum (p. 635.), and comes from that cavity through the great sacro-sciatic notch. Outside the pelvis it ends in a tendon, and is *inserted* by it into the upper border of the great trochanter, between the gluteus medius and minimus, and is frequently united with the latter. As the muscle passes through the sacro-sciatic notch it divides that space into two parts : the upper of these gives passage to the gluteal vessels and nerve, and the lower to the sciatic and pudic vessels and nerves. Its upper border is contiguous to the gluteus medius, and its lower edge to the gemellus superior. Like the other rotator muscles in this situation, it is covered by the gluteus maximus, and rests on the hip-joint.

*Dissection.*—The pyriformis may be cut across, and raised towards the sacrum, to allow the dissector to trace upwards the sciatic and pudic vessels, and the corresponding



nerves to the lower part of the sacral plexus. Some small offsets to the gemellus superior and the hip-joint are to be sought at the lower part of the plexus. A branch to the inferior gemellus and the quadratus will be found by raising the trunk of the great sciatic nerve; but it will be followed to its termination afterwards, since it passes beneath those muscles.

SCIATIC AND PUDIC VESSELS.—The vessels on the back of the pelvis, below the pyriformis muscle, are branches of the internal iliac, like the gluteal artery (p. 603.).

The vessels come from the iliac.

The *sciatic artery* supplies the buttock. After escaping from the pelvis below the pyriformis, it descends over the gemelli and obturator muscles, in the interval between the tuberosity of the ischium and the trochanter, as far as the quadratus femoris; here the artery ends in branches for the supply of the surrounding parts, and for anastomosis with the internal circumflex branch of the profunda artery. In this course it furnishes *muscular* offsets to the great gluteus and the rotator muscles, and some *articular* branches to the hip-joint: some cutaneous offsets bend round the margin of the gluteus (p. 442.). It supplies also the following named branches:—

Sciatic artery;

course

and ending.

Branches to joint and muscles.

a. The *coccygeal branch*, arising close to the pelvis, perforates the great sacro-sciatic ligament and the gluteus maximus, and ramifies in this muscle, and on the back of the sacrum.

Coccygeal branch.

b. The *branch to the great sciatic nerve* (comes nervi ischiadici) is very slender, and enters the substance of the nerve near the pelvis; it extends in the nerve along the thigh, supplying offsets to it.

Branch to the sciatic nerve.

c. The *branch to the quadratus* passes with the nerve of the same name beneath the gemelli and obturator internus, and gives branches to the hip-joint and the inferior gemellus before it terminates in its muscle.

Branch to the quadratus.

The *pudic artery* belongs to the perinæum and the genital organs: it is less than the sciatic, and internal to it. Only a small part of the vessel is seen on the back of the pelvis, for, after winding over the spine of the ischium, it enters the perinæal space through the small sacro-sciatic notch, and is there distributed (p. 452.). It supplies a small branch over the back of the sacrum, which anastomoses with the gluteal and sciatic vessels; and a twig from it accompanies the nerve to the obturator internus muscle.

Pudic artery.

crosses spine of the ischium.

**Veins.** The *veins* with the sciatic and pudic arteries receive contributing twigs corresponding to the branches of those arteries, and open into the internal iliac vein.

**Nerves come from sacral plexus.** **SCIATIC AND PUDIC NERVES.**—The nerves appearing at the back of the pelvis, below the pyriformis, are branches of the sacral plexus to the lower limb, or to parts beyond the gluteal region (p. 607.). Some small muscular branches are present at the same spot.

**Small sciatic nerve is chiefly a cutaneous nerve;** The *small sciatic* may be considered a cutaneous nerve of the back of the thigh, for it supplies only one muscle—the gluteus maximus: it springs from the lower part of the sacral plexus, generally by two parts that remain separate. The nerve takes the course of the sciatic artery as far as the lower border of the great gluteus, where it gives many cutaneous branches upwards and downwards: much diminished in size at that spot, the nerve is continued along the back of the thigh, beneath the fascia, and ends in the integument of the posterior part of the leg. The branches that are distributed on or near the buttock are muscular and cutaneous.

**gives branches to gluteus maximus.** *a.* The *muscular branches* (inferior gluteal) enter the under surface of the gluteus maximus near the lower border. A separate offset of the sacral plexus is usually furnished to the upper part of the muscle.

**Cutaneous nerves over the buttock and to the thigh;** *b.* The *cutaneous branches* are directed either upwards or downwards at the border of the gluteus. The *upper* set are distributed in the superficial fascia over the lower part of the muscle. The *lower* set supply the integument of the inner side of the thigh at the posterior aspect: one of these branches, which is larger than the others, is distributed to the genital organs, and is named *inferior pudendal* (p. 446.); as it courses to the perinæum, it turns below the tuberosity of the ischium, and perforates the fascia lata only when it has nearly reached the perinæal space. Sometimes the inferior pudendal is a distinct branch of the plexus.

**Great sciatic nerve; outline of,** The *great sciatic* is the largest nerve in the body, and is the source of all the muscular, and most of the cutaneous branches beyond the knee, as well as of the muscular branches at the back of the thigh. At its origin it appears to be a prolongation of the interlacement of the nerves of the sacral plexus. After leaving the pelvis, it is directed through the region of the buttock to the posterior part of the thigh, where it divides into branches for the leg. In the part of

and ending;

course

its course now dissected, viz., to the lower border of the gluteus maximus, it lies in the hollow between the tuberosity of the ischium and the great trochanter, and rests on the external rotator muscles below the pyriformis. Oftentimes the nerve is divided into two large trunks at its origin, and one of them pierces the fibres of the pyriformis muscle. Commonly it does not supply any branch to the buttock, but it may give origin to a few filaments to the hip-joint.

in the  
buttock.

No  
branch  
in this  
part.

Pudic  
nerve.

The *pudic nerve* winds over the spine of the ischium with its companion artery and the nerve to the obturator internus muscle, and is distributed with the vessel to the perinæum and the genital organs (p. 453.). No branch is supplied by it to the buttock.

The remaining muscular and articular branches are derived from the lower part of the sacral plexus.

Other  
branches  
of the  
plexus.

Some *nerves* to the *hip-joint* perforate the back of the capsular ligament, and supply the articulation.

Nerves  
to the  
hip;

A *nerve* to the *superior gemellus* is a very small twig, and arises separately from the lower part of the plexus.

to su-  
perior  
gemel-  
lus.

A *nerve* to the *inferior gemellus* and the *quadratus* is a slender branch; it passes with a companion artery beneath the gemelli and the obturator internus, and ends in the two muscles from which it receives its designation. This nerve will be more fully seen in a subsequent dissection, when *articular* filaments from it to the hip-joint may be recognised.

Nerve to  
gemel-  
lus and  
quadra-  
tus.

*Dissection.*—To see the remaining small rotator muscles, hook aside the great sciatic nerve, and take away the branches of the sciatic artery if it may be necessary. In cleaning these muscles the limb should be kept rotated inwards. The gemelli are to be turned aside from the tendon of the obturator internus.

Clean  
rotator  
muscles.

The SUPERIOR GEMELLUS is the highest of the two muscular slips along the sides of the tendon of the obturator muscle. Internally it is attached to the spine of the ischium, and externally it is inserted with the obturator into the great trochanter. Oftentimes this muscle is absent.

Superior  
gemellus

is often  
absent.

The INFERIOR GEMELLUS is larger and more constant than its fellow. Its *origin* is connected with the inner and hinder part of the tuberosity of the ischium, and its *insertion* is the same as that of the obturator tendon. This muscle is placed

Inferior  
gemellus

inserted  
with ob-  
turator.

between the obturator internus and quadratus muscles, but near the femur the tendon of the obturator externus comes into contact with its lower border.

Obturator internus has part in

and part outside pelvis ;

latter part lies over hip joint ;

its tendon is divided on the edge of the pelvis.

Quadratus femoris ;

origin ;

insertion ;

parts above and beneath it,

and at lower border.

Dissect circumflex artery.

Internal circum-

The OBTURATOR INTERNUS arises inside the pelvis, and passes to the exterior through the small sacro-sciatic notch (p. 635.). Escaped from the pelvis, the muscle is directed outwards over the articulation of the hip, and is *inserted* by a tendon with the gemelli into the upper border of the great trochanter, in front of the pyriformis, as well as into the inner surface of that process above the pit at the root. Outside the pelvis the obturator is mostly tendinous, and is embraced by the gemelli muscles and a synovial sac. Crossing the muscle are the large and small sciatic nerves, and the sciatic vessels ; and covering the whole is the gluteus maximus. On cutting through the tendon, and raising the inner end, it will be found divided into four or five pieces as it turns over the margin of the pelvis ; at this spot the pelvis is marked by ridges of fibro-cartilage, that correspond to the intervals between the tendons, and the whole is lubricated by a synovial membrane.

The QUADRATUS FEMORIS has the form expressed by its name, and is situate between the inferior gemellus and the adductor magnus. Internally it *arises* from the outer surface of the tuberosity of the ischium, along the side of the origin of the semimembranosus and part of the adductor magnus ; externally it is *inserted* into the linea quadrati of the upper end of the femur, above the attachment of the great adductor to the same line. By one surface it is in contact with the sciatic vessels and nerves and the gluteus ; and by the other surface it rests on the obturator externus, the internal circumflex artery, and the small branches of both the nerve and artery that supply it. Between its lower border and the adductor magnus one of the terminal branches of the internal circumflex artery issues. Between it and the small trochanter is a bursa, which is also common to the upper part of the adductor magnus.

*Dissection.*—The quadratus and the gemelli muscles may now be cut across, so that the obturator externus, the ending of the internal circumflex artery, and the small nerve and artery to the same muscles, may be dissected out.

The *internal circumflex* branch of the profunda artery



(p. 678.) divides finally into two parts. One ascends beneath the quadratus, in this position of the body, to the pit of the trochanter, where it anastomoses with the sciatic artery, and supplies the bone. The other passes between the quadratus and adductor magnus to the hamstring muscles, and communicates likewise with the sciatic artery.

The OBTURATOR EXTERNUS has been dissected at its origin in the front of the thigh (p. 681.). In the part of its course now laid bare, the muscle winds backwards below the hip-joint, and ascends from that position to be *inserted* into the pit at the root of the great trochanter. On the back of the pelvis the obturator externus is covered by the quadratus, except near the femur, where the upper border is in contact with the inferior gemellus.

The SACRO-SCIATIC LIGAMENTS pass from the innominate bone to the sacrum and the coccyx; they are two in number, and are named large and small.

The *large* or *posterior* ligament is attached internally to the lower posterior spine of the ilium, and to the side of the sacrum and coccyx; and externally it is inserted into an impression on the anterior and inner part of the tuberosity of the ischium. It is wide next the sacrum, but is contracted towards the middle, and is expanded again at the ischial tuberosity; from its outer attachment it sends upwards a prolongation along the ramus of the ischium. On the cutaneous surface are the branches of the sacral nerves; and the gluteus maximus conceals and takes origin from it.

The *small ligament* will be seen on dividing the other near the tuberosity of the ischium. At the sacrum and coccyx it is united with the large ligamentous band, but at the opposite end it is inserted into the spine of the ischium. It is less strong than the superficial ligament, by which it is concealed, and rests on the coccygeus muscle.

These ligaments convert the large sacro-sciatic notch of the dried pelvis into two apertures or foramina by their attachments to the bones. Between the insertion of both into the innominate bone (the spine and tuberosity) is the small sacro-sciatic foramen, which contains the internal obturator muscle with its nerve, and the pudic vessels and nerve. Whilst above the smaller ligament is the large sacro-sciatic foramen, which gives passage to the pyriformis

flex  
arteryends in  
two  
branch-  
es.Obtura-  
tor ex-  
ternusis insert-  
ed into  
the tro-  
chanter.  
Connec-  
tions.Sacro-  
sciatic  
liga-  
ments.Attach-  
ments  
of the  
large  
one.

Form;

gives a  
prolon-  
gation.Small  
liga-  
mentattach-  
ments;they  
give rise  
to two  
notches:small,  
with  
contents,

large,

and parts muscle, and several vessels and nerves, viz. the gluteal vessels, and the superior gluteal nerve above, and the sciatic and pudic vessels and nerves, with some muscular branches of the sacral plexus below it.

### SECTION III.

#### THE BACK OF THE THIGH.

*Directions.*—THE ham or the popliteal space may be dissected after the buttock, in order that its size and boundaries may be less disturbed than they would be if they were seen subsequently to the examination of the muscles at the back of the thigh. When this space has been learnt the student will return to the dissection of the thigh.

*Position.*—The limb is to remain in the same position as in the dissection of the buttock.

*Dissection.*—To remove the skin from the popliteal region, let an incision be made behind the knee-joint, beginning it about six inches above the knee, and ending it four inches below the joint. At each extremity of this longitudinal cut, let a transverse incision be made, so as to allow the skin to be raised in two flaps, the one being turned outwards, and the other inwards.

In the superficial fascia some small cutaneous nerves may be found, viz. one or two twigs in the middle line of the limb from the small sciatic nerve beneath the fascia; and some offsets of the internal cutaneous towards the inner part of the limb.

*Fascia lata.*—After the fat is removed, the special fascia of the limb will be brought into view. Where it covers the popliteal space it is strengthened by transverse fibres, particularly on the outer side; and at each side it is connected with the tendons bounding that interval. The short saphenous vein perforates it sometimes opposite the knee, but usually at a spot lower down.

*Dissection.*—The fascia over the ham is now to be removed without injuring the small sciatic nerve and the short saphenous vein, which are beneath it. A large quantity of fat may next be taken out of the space, and the several

vessels and nerves be looked for. After the ham has been cleaned, the sartorius and the gracilis are to be replaced on the inner side.

In the middle line the student will first come upon the large internal popliteal nerve, and nearer the outer side, on the external popliteal; both give branches, and their offsets will be recognised more certainly by tracing them from above down along the trunk of the nerve, than by proceeding in the opposite direction. In fat bodies the small nerves to the knee-joint are difficult to find. Under cover of the outer boundary, and deep in the space, is an articular nerve (external), which sometimes arises from the great sciatic. Seek the nerves in the space,

In the bottom of the space are the popliteal vessels, and the vein is more superficial than the artery. The student is to seek an articular branch (superior), on each side, close above the condyle of the femur. Numerous other branches of the vessels to the muscles around, especially below, are to be cleaned. On the upper part of the artery the branch of nerve from the obturator to the knee-joint may be found. and clean the vessels. With obturator nerve.

The POPLITEAL SPACE, or the ham, is the hollow behind the knee which allows of the free flexion of the joint. In it the large vessels of the limb are contained. When dissected, this interval has the form of a lozenge, and extends upwards along one-third of the femur, and downwards along one-sixth of the tibia; but in the natural condition of the parts the sides are approximated by the fascia of the limb, and the space is limited almost to the region of the joint. The ham; situation and extent.

This hollow is situate between the attachments of the muscles at the back of the limb to the condyles of the femur, and the lateral boundaries are therefore formed in part by the muscles of the thigh (hamstrings), and in part by those of the leg. Thus, on the outer side, is the biceps muscle as far as the joint, and the plantaris and the external head of the gastrocnemius are below it; but on the inner side, as low as the articulation, are the semimembranosus and semitendinosus muscles, with the gracilis and sartorius between them and the femur; and beyond the joint is the inner head of the gastrocnemius. The upper point of the ham is limited by the apposition of the inner and outer hamstring muscles, in the middle line of the thigh; and the lower point, Boundaries; outer and inner. Limit above

and below. by the union of the heads of the gastrocnemius. Stretched across this cavity is the fascia lata; and, forming the deep boundary, or the floor, are the following parts, — the lower end of the posterior surface of the femur included between the lines to the condyles, the posterior ligament of the knee-joint, and the popliteus muscle with the upper end of the tibia.

Greatest width and depth; contents. The popliteal space is widest opposite the knee-joint, where the muscles are most drawn to the sides, and is deepest above the articular end of the femur. In it are contained the popliteal vessels and their branches, and the ending of the external saphenous vein; the popliteal divisions of the great sciatic nerve, and some of their branches; with some lymphatic glands, and a large quantity of fat. The small sciatic nerve lies over the space; and the branch of the obturator is on the artery in the bottom of the hollow.

Popliteal artery; extent; part is in the ham, and part beyond. The POPLITEAL ARTERY is the continuation of the femoral trunk, and reaches from the opening in the adductor magnus to the lower border of the popliteus muscle; at this spot it terminates by bifurcating into the anterior and posterior tibial vessels. In a part of its extent it lies in the ham, and is uncovered by muscle; but, inferiorly, it is beneath the gastrocnemius, and beyond the limits of the popliteal space as above defined: the description of the artery may, therefore, be divided into two parts, corresponding with the difference in the connections.

The part in the space; course and connections. In the ham the vessel is inclined obliquely from the inner side of the limb to the interval between the condyles of the femur, and is then directed along the middle of the space over the knee-joint. In this course it is overlaid at first by the belly of the semimembranosus muscle, but thence onwards to the gastrocnemius it is covered only by the fat, the fascia lata, and the integuments. Beneath it is the lower part of the posterior surface of the femur, together with the posterior ligament of the knee-joint. In contact with the vessel, and somewhat on its outer side, lies the popliteal vein, so that, on looking into the space, the arterial trunk is almost covered by it; but, lower down, in the interval between the heads of the gastrocnemius, the vein and its branches altogether conceal the artery. More superficial than the large vessels, and slightly external to them in posi-

Position of vein



tion, is placed the internal popliteal nerve, which, however, and of the nerve. like the vein, lies over the artery between the heads of the gastrocnemius.

*Dissection.* — To see the artery beneath the gastrocnemius Cut the head of the gastrocnemius. the inner head of this muscle should be cut through, and raised from the subjacent parts. On removing the cellular tissue the vessels and nerves will appear. The lower articular branches of the vessels and nerves are now brought into view ;—the inner artery is below the head of the tibia, and the outer higher up between the tibia and fibula, each with a vein and a nerve.

Whilst the *artery* is beneath the gastrocnemius it sinks Connections of the artery farther on. deeply into the limb, and is crossed by a small muscle, the plantaris. It is placed on the popliteus muscle. Both the vein and the nerve (internal popliteal) change their position Position of vein and nerve. to the artery, and gradually cross over it, so as to lie on its inner side at the lower border of the popliteus.

*Branches* are furnished by the artery to the surrounding Branches. muscles, and to the articulation ; those that enter the joint are five in number, and are called articular, viz., two superior, inner and outer ; two inferior, also inner and outer ; and a central or azygos branch.

The *muscular branches* have not received separate names, Muscular branches and cutaneous. with the exception of those to the gastrocnemius and soleus, which are called *sural* arteries. One superficial or cutaneous branch accompanies the short saphenous nerve above the muscles of the leg.

The *superior articular* arteries arise from the popliteal Branches to the joint are five ; trunk, one from the inner and one from the outer side, above the condyles of the femur ; they are directed almost transversely beneath the hamstring muscles, and turn round the two superior, bone to the front of the joint.

The *external* one perforates the intermuscular septum, and external divides in the substance of the vastus externus : some of the branches end in that muscle, and anastomose with the external circumflex (of the profunda) ; others descend to the joint ; and one offset forms an arch across the bone with the anastomotic artery.

The *internal* artery, oftentimes very small, winds beneath the tendon of the adductor magnus, and terminates in branches in the vastus internus, that supply it and the knee-joint, and communicate with the anastomotic artery. and internal.

The *inferior articular* branches lie beneath the gastro-Two inferior ;

cnemius, but are not on the same level on the two sides of the limb, for the inner one descends below the head of the tibia, whilst the outer one is placed above the fibula. Each lies beneath the lateral ligament of its own side.

also ex-  
ternal

The *external* branch supplies the outer side of the knee-joint, and anastomoses with the other vessels on the articulation, and with the recurrent branch of the anterior tibial artery: it sends an offset beneath the ligament of the patella to join a twig from the lower internal branch.

and in-  
ternal;

The *internal* artery turns upwards to the joint at the anterior border of the internal lateral ligament, and after taking its share in the free anastomoses over the joint, ends in offsets for the articulation and the head of the tibia.

and one  
central  
artery.

The *azygos* branch enters the back of the joint through the posterior ligament, and is distributed to the ligamentous structures and the synovial membrane of the interior.

Popliteal  
vein. —

The POPLITEAL VEIN originates in the union of the venæ comites of the anterior and posterior tibial vessels, and has the same extent and connections as the artery it accompanies.

Position  
to the  
artery.

At the lower border of the popliteus muscle the vein is internal to the arterial trunk; between the heads of the gastrocnemius it is superficial to that vessel; and thence to the opening in the adductor magnus it is to the outer side, and close to the artery. It is joined by branches corresponding to those of the artery, as well as by the short saphenous vein.

Branch-  
es.

Popliteal  
artery  
may  
divide  
soon.

*Peculiarities in the division of the artery.* — The chief peculiarity of the popliteal artery consists in its early division into terminal branches. In some bodies the artery will be found divided as high as the back of the knee-joint, and in such instances the anterior tibial artery may lie beneath the popliteus muscle.

Vein  
may  
leave  
the ar-  
tery  
or be  
split.

*Course of the vein.* — The popliteal vein may pass through the adductor magnus at a spot higher than the common opening, and enter the profunda vein.

*Double vein.* — Or there may be a venous trunk on each side of the artery for a certain distance, in consequence of the venæ comites of the tibial arteries not being blended together as soon as is usually the case.

Popliteal  
nerves  
are two,

inner

The POPLITEAL NERVES are two large trunks that are derived from the division of the great sciatic in the thigh; they are named internal and external from their relative position. In the popliteal space each furnishes cutaneous

and articular offsets, but only the inner one supplies branches and to muscles. outer.

The *internal popliteal* nerve is larger than the external, and occupies the middle of the ham. Its connections are the same as those of the artery, that is to say, it is partly superficial and partly covered by the gastrocnemius : like the vessel it extends through the back of the leg, and retains the name popliteal only to the lower border of the popliteus muscle. Its position with reference to the vessels has been already noticed. The branches that arise from it here are the following : —

The internal nerve in the space.

Branches are

Two or three small *articular* twigs are furnished to the knee-joint with the vessels. One is with the lower internal articular artery, and is of considerable size ; and another takes the same course as the azygos artery. Occasionally a third may be found with the upper internal articular artery.

two or three articular ;

*Muscular* branches arise from the nerve between the heads of the gastrocnemius. One supplies both heads of the gastrocnemius and the plantaris ; another descends beneath the gastrocnemius and enters the cutaneous surface of the soleus ; and a third penetrates the popliteus at the under aspect, after turning round the lower border.

to the superficial muscles of the leg, and popliteus ;

The *external saphenous* nerve (ram. communicans tibialis) is the largest branch, and is a cutaneous offset to the leg and foot. It lies on the surface of the gastrocnemius, but beneath the fascia, as far as the middle of the leg, where it becomes cutaneous, and will be afterwards seen (p. 707.).

external saphenous nerve.

The *external popliteal nerve* (peroneal) lies along the outer boundary of the ham, and follows the biceps muscle to the head of the fibula. Below the head of that bone the nerve enters the fibres of the peroneus longus muscle, and divides beneath it into two,—musculo-cutaneous and anterior tibial. Its branches whilst in the popliteal space are cutaneous and articular.

External popliteal nerve.

Branches ;

The *articular* nerve runs with the upper external artery to the outer side of the knee, where it sends a twig along the lower articular artery, and enters the joint.

one articular.

The *peroneal communicating* branch (ram. communicans fibularis) is a cutaneous nerve, and joins the external saphenous branch of the internal popliteal about the middle of the leg. It arises near the head of the fibula, and soon pierces the deep fascia ; cutaneous offsets are given by it to the back of the leg.

A communicating branch.

One or two other *cutaneous* offsets are furnished by the external Cutane-

ous off-sets. popliteal to the integument on the outer part of the leg in the upper half.

Articular nerve of the obturator. The *articular branch* of the *obturator nerve* perforates the adductor magnus, and is conducted by the popliteal artery to the back of the knee-joint. After supplying filaments to the vessel, the nerve enters the articulation through the posterior ligament.

Lymphatic glands around the artery. The *lymphatic glands* of the popliteal space are situated around the large arterial trunk; two or three are ranged on the sides, whilst one is superficial to, and another beneath the vessel: they are joined by the deep lymphatic vessels of the lower limb, as well as by the superficial accompanying the saphenous vein.

Dissect the back of the thigh. *Dissection.*—Now the anatomy of the popliteal space has been learnt, the student may proceed with the dissection of the back of the thigh. The piece of skin therefore that remains between the buttock and the popliteal space, should be divided and reflected to the sides.

Seek out cutaneous nerves. In the fat on the sides of the limb offsets of the internal and external cutaneous nerves of the front of the thigh may be found, and along the middle line, some filaments from the small sciatic nerve.

Clean muscles and nerves. Lastly, remove the deep fascia of the limb, taking care of the small sciatic nerve; and then clean the hamstring muscles, and trace into them branches of the great sciatic nerve.

Three muscles on back of thigh. The MUSCLES ON THE BACK OF THE THIGH act as flexors of the leg. They extend from the pelvis to the bones of the leg, and are named hamstrings from their cord-like appearance on the sides of the ham: they are three in number, viz. biceps, semitendinosus, and semimembranosus; the first of these lies on the outer, and the others on the inner side of the popliteal space.

Situation. The BICEPS has two heads of *origin*, long and short, which are attached to the pelvis and the femur. The long head arises from the middle impression on the back of the tuberosity of the ischium, in common with the semitendinosus muscle; the short head is fixed to the femur below the gluteus maximus, viz. to the linea aspera, to nearly the whole of the line leading inferiorly to the outer condyle, and to the external intermuscular septum. The fibres from these sources are collected together to form the belly of the muscle, and end

Biceps arises by a long

and a short head;



inferiorly in a tendon, which is *inserted* into the head of the fibula by two processes, that embrace the external lateral ligament. The muscle is superficial, except at the origin, where it is covered by the gluteus; and it rests on the upper part of the semimembranosus, on the great sciatic nerve, and on the adductor magnus muscle. On the inner side is the semitendinosus muscle as far as the ham. Its tendon gives offsets to the deep fascia of the limb.

is inserted into the fibula.

Connections of the muscle.

The SEMITENDINOSUS is a slender muscle, and receives its name from its appearance. It *arises* from the tuberosity of the ischium with the long head of the biceps, and by fleshy fibres from the tendon of that muscle; and inferiorly it is *inserted* into the inner surface of the tibia, close below the gracilis, and for about the same distance. This muscle, like the biceps, is partly covered by the gluteus maximus; it rests on the semimembranosus, and on the internal lateral ligament of the knee-joint. A tendinous intersection is to be observed about its middle. The outer border is in contact with the biceps as far as the popliteal space. As the tendon turns forwards to its insertion, an expansion is continued from it to the fascia of the leg; and it is separated from that of the sartorius by the bursa before referred to (p. 665.).

Semitendinosus is attached to pelvis and tibia.

Surrounding parts in contact with it.

The SEMIMEMBRANOSUS muscle is tendinous at both ends, and its name is taken from the membraniform appearance of the upper tendon. The muscle is attached above to the highest impression on the back of the tuberosity of the ischium, above and external to the semitendinosus and biceps; and it is *inserted* below at the hinder and inner part of the head of the tibia. The muscle presents a thick fleshy belly inferiorly, where it bounds the popliteal space: on it is the semitendinosus, which is lodged in a hollow in the upper tendon; and beneath it is the adductor magnus. Along the outer border is the great sciatic nerve, and below the place of division of that nerve, is the internal popliteal trunk. The insertion of the muscle will be dissected with the tendons in connection with the knee-joint.

Semimembranosus

reaches from pelvis to tibia.

Parts around it.

The *great sciatic nerve* lies on the adductor magnus between the buttock and the popliteal space, and divides into the two popliteal nerves about the middle of the thigh, though its point of bifurcation may be carried upwards

Great sciatic nerve in the thigh.

as far as the pelvis. In this extent the nerve lies along the outer border of the semimembranosus, and is crossed by the long head of the biceps. At its upper part it supplies branches to the flexor muscles at the back of the thigh, and to the adductor magnus.

supplies  
flexor  
and  
adductor  
muscles.

*Small sciatic nerve.*—Between the gluteus maximus and the ham this small nerve is close beneath the fascia, but it becomes cutaneous below the knee, and accompanies the external or posterior saphenous vein for a short distance. Small *cutaneous* filaments pierce the fascia of the thigh, and the largest of these is near the popliteal space.

cutane-  
ous off-  
sets.

Detach  
the ham-  
strings.

*Dissection.*—To see the posterior surface of the adductor magnus, and the branches of the perforating arteries, the hamstring muscles must be detached from the tuberosity of the ischium, and thrown down, and the branches of arteries and nerves they receive may be cut through if it is necessary. The parts referred to are to be cleaned.

Poste-  
rior  
aspect of  
adductor  
magnus.

*Adductor magnus muscle.*—At its posterior aspect the large adductor is altogether fleshy, even to the opening for the femoral artery; and the fibres from the rami of the pubes and ischium appear to form a part almost distinct from those connected with the tuberosity of the ischium. In contact with this surface are the hamstring muscles and the great sciatic nerve.

Number  
of arte-  
ries.

*Ending of the perforating arteries.*—These arteries are four in number, and the spots at which they pierce the adductor muscles have been before referred to p. 679.

Muscles  
supplied

On the back of the thigh all of them supply offsets to the flexor muscles of the leg. The three lowest are directed outwards, close to the bone and through the short head of the biceps, to the vastus externus in which they end; but the second perforating artery may run higher up than the attachment of the head of the biceps.

end in  
vastus  
exter-  
nus.

Hip-  
joint,  
how  
formed;

**THE HIP-JOINT.**—This articulation is a ball and socket-joint, in which the head of the femur is received into the acetabulum, or the cup-shaped cavity of the innominate bone. Connecting the bones are the following ligaments:—one to deepen the receiving cavity, which is named cotyloid; another between the articular surfaces of the bones, the interarticular; and a loose capsule around all.

its liga-  
ments.

*Dissection.*—The muscles are to be taken away from the back of the hip-joint, and the upper and lower attachments of the capsular ligament to be defined. Afterwards the front of the joint should be dissected in the same manner, with the body turned over for a short time if this change in the position does not interfere with the other dissections.

The *capsular ligament* is a loose fibrous covering that is fixed by one end around the acetabulum, and by the other to the neck of the femur. Its upper margin is attached to the circumference of the acetabular cavity at a short distance from the edge, as well as to a transverse ligamentous band over the notch at the inner side of the cavity. Its lower margin is inserted in front into the anterior trochanteric line; and behind into the neck of the femur about a finger's breadth from the posterior trochanteric line, and the trochanters. The capsule is thinnest below, where it is in contact with the obturator externus. In front it is thickened by a band of fibres — *ilio-femoral* ligament, which crosses from the lower of the two anterior spines of the ilium to the trochanteric line; and at the upper and outer part there is another strong band, that is attached externally to the top of the great trochanter in front, and is connected with the tendon of the gluteus minimus. Posteriorly the joint is covered by the external rotator muscles; anteriorly by the psoas and iliacus, a bursa being between; and below by the obturator externus.

*Dissection.*—The capsular ligament should be divided over the prominence of the head of the femur, and this bone disarticulated to see the cotyloid and interarticular ligaments.

The *cotyloid ligament* is a band of fibro-cartilage, which is fixed to the margin of the acetabulum, and is prolonged across the notch on the inner side, so as to form part of the *transverse* ligament. It is thickest at its attachment to the bone, and becomes gradually thinner towards the free margin, where it is applied to the head of the femur. This ligament deepens the socket for the femur in the same manner as the glenoid ligament increases the surface for the reception of the head of the humerus.

The *transverse ligament* is a firm but narrow band, that reaches across the notch at the inner side of the acetabulum:

Lay bare the capsule.

Capsule.

Attachments above

and below.

On the front is a band of fibres.

Another outside.

Muscles around.

Cut open the capsule.

Cotyloid ligament

attached around acetabulum.

Transverse ligament.

how formed, it consists partly of special fibres that are attached to the margins of the notch, and partly of some from the cotyloid ligament. Beneath it is an aperture by which the vessels enter the acetabulum to nourish the fat in the bottom of that hollow.

Round ligament The *interarticular ligament* (ligam. teres) is a strong band connecting the femur with the innominate bone. One extremity is roundish, and is inserted into the pit in the head of the femur; the other is bifid, and is connected to the sides of the notch in the cotyloid cavity, the lowest lip of the notch receiving the strongest band.

Synovial membrane. A *synovial membrane* lines the capsular ligament, and is continued along it to the acetabulum and the head of the femur. In the bottom of the cotyloid cavity it is reflected over the fat in that situation, and surrounds the ligamentum teres.

Detach the limb. *Dissection.*—To see the surface of the acetabulum the lower limb is to be separated from the trunk by dividing the interarticular ligament, and cutting through any parts that attach it to the rest of the body.

Articular surfaces of the bones. *Surfaces of bone.*—The articular surfaces of the bones are not completely covered with cartilage. In the head of the femur is a pit into which the round ligament is inserted. In the bottom of the acetabulum is a space free from cartilage, in which a reddish fatty mass is lodged: this is sometimes called the synovial gland. Beneath the transverse ligament an artery and a nerve enter the joint to supply the fat.

Synovial gland.

## SECTION IV.

### THE BACK OF THE LEG.

Examine the surface. *Directions.*—BEFORE the dissection of the leg is begun, the student should make himself acquainted, as in the thigh, with the prominences of bone or muscle on the surface, and with the markings that lead to the position of the subjacent vessels.

In the leg the tibia and fibula are superficial. *Prominences on the surface.*—The bones of the leg can be traced beneath the skin from the knee to the ankle-joint. On the inner side of the limb is the tibia, which is subcu-



taneous in all its extent, and is limited in front and behind by a sharp ridge. Above, it presents in front a prominent tubercle into which the ligament of the patella is inserted; and below, it ends on the inner side of the ankle in the internal malleolar projection. On the outer side of the leg the fibula may be felt with ease in the lower half of its length, but with more difficulty in the upper half, in consequence of the prominence of the muscles of the calf. The head of this bone may be recognised below the knee; and the lower end forms the projection (malleolus) on the outer side of the ankle-joint.

On the posterior aspect of the leg is the projection of the calf: this is formed by the superficial muscles, and from it descends the firm band of the tendo Achillis, by which those muscles are connected with the heel. Between the tendon and the edge of the tibia, but nearest the former, is the superficial part of the posterior tibial artery. In front, between the tibia and fibula, are the extensor muscles of the foot and toes, amongst which the anterior tibial artery lies deeply: the position of the vessel will be indicated by a line from the centre of the ankle-joint, to the inner side of the head of the fibula.

Behind  
is calf of  
the leg.

Tendo  
Achil-  
lis and  
tibial  
vessels.

Before,  
anterior  
tibial  
vessels.

On the sides of the ankle-joint are the prominent malleoli; and when the joint is extended, the head of the astragalus projects below the border of the tibia.

Ankle-  
joint.

At the inner border of the foot, about an inch from the internal malleolus, is the prominent scaphoid bone pointing out the spot at which an amputation (that of Chopart) is practised; whilst farther forwards, by about one inch and a half, is a slight depression that marks the articulation between the internal cuneiform bone and the metatarsal bone of the great toe. About the centre of the outer border of the foot is the eminence of the tarsal end of the fifth metatarsal bone. A line over the dorsum of the foot, from the centre of the ankle-joint to the interval between the two inner toes, will be over the position of the artery of this part.

Inner  
border of  
the foot.

Outer  
border.

Dorsal  
artery.

*Position.*—For the dissection of the back of the leg the limb is to be placed on its front, with the foot over the side of the dissecting-table, and the muscles of the calf are to be put on the stretch by fastening the foot.

Position  
of the  
part.

Take  
away the  
skin.

*Dissection.*—For the removal of the skin, one cut may be made along the middle of the leg to the sole of the foot, where a transverse incision is to be carried over the heel. The two resulting flaps of skin may be raised; the outer one is to be detached as far as the fibula, and the other as far as the inner margin of the tibia.

Seek cu-  
taneous  
nerves  
in the  
fat.

In the superficial fascia the cutaneous nerves and vessels are to be followed. On the inner side, close to the tibia, is the internal saphenous vein with the nerve of the same name, together with twigs of the internal cutaneous, near the knee. In the centre is the external saphenous vein, with the small sciatic nerve above, and the external saphenous nerve below the middle of the leg. On the outer side are the cutaneous offsets of the external popliteal nerve.

Super-  
ficial  
fascia.

The *superficial fascia* or the fatty layer of the back of the leg is least thick over the tibia. Over the line of the superficial vessels it may be separated into two layers as in the thigh.

Two su-  
perficial  
veins.

**SUPERFICIAL VEINS.**—Two veins appear in the dissection of the back of the leg, which are named saphenous—inner and outer.

Internal  
saphe-  
nous.

The *internal saphenous* vein begins in an arch on the dorsum of the foot; it ascends along the leg in front of the inner ankle, and then behind the inner edge of the tibia, to reach the thigh, where it has been already noticed (p. 650.). In the leg the vein is joined by superficial branches, and by deep roots from the tibial veins.

External  
saphe-  
nous.

The *external saphenous* vein begins at the outer end of the arch on the dorsum of the foot, and appears below the outer ankle. The vein then courses along the back of the leg to the ham, where it ends in the popliteal vein. It receives large branches about the heel, and others on the back of the leg.

Cutane-  
ous  
nerves.

**CUTANEOUS NERVES.**—The nerves in the superficial fascia of the back of the leg are prolongations of branches already examined in part, viz. the internal and external saphenous, cutaneous offsets of the external popliteal, the small sciatic nerve, and offsets of the internal cutaneous of the thigh.

Internal  
saphe-

The *internal saphenous* nerve, which has been traced before to the knee (p. 672.), accompanies the vein of the same name in the

leg, and terminates at the middle of the inner border of the foot. In the leg the nerve gives off lateral cutaneous offsets, and the outer of these turn over the tibia to the anterior aspect.

nous in the leg. Termination.

The *external saphenous* nerve is a branch of the internal popliteal (p. 699.) ; perforating the deep fascia about the middle of the leg, it is continued with the external saphenous vein below the outer ankle, and is distributed to the outer side of the foot and little toe. As soon as the nerve appears it is joined by the communicating branch of the external popliteal, and near the heel it gives large long branches to the integuments of that part.

External saphenous ends on the foot ;

branches to the leg.

*Cutaneous nerves of the external popliteal.*—One branch of the external popliteal trunk (r. communicans fibularis, p. 699.) joins the external saphenous nerve, usually, about the middle of the leg\* ; but it is not uncommon to find this branch extend as a distinct nerve, unconnected with the other, as far as the heel. The other small *cutaneous* offsets of the external popliteal terminate over the outer side of the leg.

Branches of the popliteal communicating and cutaneous.

The *small sciatic* nerve perforates the fascia near the popliteal space, and reaches with the external saphenous vein to about the middle of the leg ; it ramifies in the integuments, and joins the external saphenous nerve.

Termination of small sciatic.

*Offsets of the internal cutaneous.*—Behind the internal saphenous nerve, near the knee, are the terminal branches of the inner division of the internal cutaneous nerve of the thigh (p. 672.) ; these extend to the middle, sometimes the lower third of the leg, and communicate with the internal saphenous nerve.

Termination of internal cutaneous.

*Dissection.*—The deep fascia will be seen by removing the fat. The superficial vessels and nerves may either be cut or turned aside.

Take away the fat.

The special or *deep fascia* on the posterior aspect of the leg covers the muscles, and sends a thick process between the deep and superficial layers. Above, it is continuous with the investing membrane of the thigh, and receives offsets from the tendons about the knee ; below, it joins the internal annular ligament. Externally it is continued uninterruptedly from the one aspect of the limb to the other, but internally it is fixed to the edge of the tibia. Veins are transmitted through it from the superficial to the deep vessels.

Deep fascia. Continuation.

and attachments.

*Dissection.*—The fascia is to be divided along the centre of the leg as far as the heel, and to be taken from the surface of the gastrocnemius muscle. By fixing with a stitch

Take away the fascia.

\* Occasionally the junction may take place in or near the popliteal space.

the inner head that has been cut, the cleaning the fibres of the muscle will be facilitated.

Muscles  
in super-  
ficial  
layer.

**SUPERFICIAL LAYER OF MUSCLES.**—In the calf of the leg there are three muscles, gastrocnemius, soleus, and plantaris, which are united in a common tendon, and extend the ankle: the two first are large, and give rise to the prominence on the surface, but the last is inconsiderable in size and is chiefly tendinous.

Gastro-  
cnemius.

arises by  
two  
heads  
from the  
femur,

ends be-  
low in  
tendo  
Achillis.

Parts  
covered  
by it.

The **GASTROCNEMIUS** is the most superficial muscle; united below in the common tendon; it has above two distinct pieces or heads, which connect it with the condyles of the femur. The inner head of *origin* is attached by a tendon to an impression at the posterior aspect of the inner condyle, behind the insertion of the adductor magnus, and by fleshy fibres to the line above the condyle. The outer head is fixed by a tendon to a pit on the outer surface of the corresponding condyle, above the attachment of the popliteus muscle. These pieces are united along the middle line by a narrow tendinous slip, and terminate inferiorly in the common tendon of insertion of the muscles of the superficial layer. One surface is covered by the fascia; the other is in contact with the soleus and the plantaris, and with the popliteal vessels and the internal popliteal nerve. The heads, by which the muscle arises, assist to form the lateral boundaries of the popliteal space: and the inner descends lower than the outer. In the tendon of the outer head is a piece of fibro-cartilage, or a sesamoid bone.

Detach  
part of  
gastro-  
cnemius.

**Dissection.**—To see the soleus, the remaining head of the gastrocnemius is to be reflected by cutting it across, as well as the vessels and nerves it receives. After the muscle has been thrown down, the soleus and the plantaris must be cleaned.

Soleus

is at-  
tached  
to the  
bones of  
the leg.

The **SOLEUS** is a large flat muscle that is attached to both bones of the leg, and terminates, like the gastrocnemius, in the strong common tendon. It *arises* from the head, and the upper half of the posterior surface of the shaft of the fibula; from the oblique line across the tibia, and from the posterior edge of this bone in the middle third; and, between the bones, from an aponeurotic arch over the large blood-vessels. Its fibres are directed downwards to the lower tendon. The superficial part of the soleus is in contact with

and joins  
below  
the ten-  
don.



the gastrocnemius; and the opposed surfaces of the two are aponeurotic. Beneath the muscle are the bones of the leg, the deep layer of flexors, and the vessels and nerves.

The *common tendon* of the gastrocnemius, soleus, and plantaris, (*tendo Achillis*) is the strongest in the body. It is wide above, and commences about the middle of the leg, though it receives fleshy fibres on the under surface nearly to the lower end: it is *inserted* by a narrow and rounded bundle into the lower part of the os calcis at the posterior aspect. A bursa intervenes between it and the upper part of the calcaneum. The tendon is close beneath the fascia; and lying along its outer side, but superficial to it, is the external saphenous vein.

The PLANTARIS is remarkable in having the longest tendon in the body, which takes the appearance of a riband when it is stretched laterally. The fibres of the muscle arise from the line above the outer condyle of the femur, and from the posterior ligament of the knee joint, and soon end in the tendon which is *inserted* into the os calcis with, or by the side of the *tendo Achillis*. The belly of the muscle, which is about three inches in length, is concealed by the gastrocnemius, but the tendon appears on the inner side of the *tendo Achillis* about the middle of the leg. This little muscle crosses the popliteal vessels, and lies on the soleus.

*Dissection.* — The soleus is to be detached from the bones of the leg, and the vessels and nerves it receives are to be divided; but in raising it the student should take care not to injure the deep fascia and the vessels and nerves. The superficial muscles may next be removed by cutting through their tendons near the os calcis.

The piece of fascia between the muscles of the superficial and deep layer is then to be cleaned; and the integuments between the inner ankle and the heel are to be taken away to lay bare the annular ligament, but a cutaneous nerve to the sole of the foot in this spot is not to be destroyed.

Lastly the student should open the bursa between the *tendo Achillis* and the os calcis, if this has not been done.

*Deep part of the fascia.* — This intermuscular layer of the fascia of the leg is fixed to the tibia and fibula, and binds down the deep layer of flexor muscles. Beneath the soleus it is thin and indistinct; but below that muscle it is much

stronger, and is marked by some transverse fibres near the malleoli, which give it the appearance of an annular ligament in that situation. Inferiorly it joins the annular ligament between the heel and the inner ankle.

Clean  
the deep  
muscles.

*Dissection.* — The deep layer of muscles, and the trunks and offsets of the posterior tibial and peroneal vessels, and the posterior tibial nerve, will be made ready for examination by the removal of the fascia and the cellular membrane. A muscle between the bones (tibialis posticus) is partly concealed by an aponeurosis which gives origin to the muscles on its sides, and will not fully appear till after this has been divided.

Four  
muscles  
in the  
deep  
layer.

Position  
and

destina-  
tion.

DEEP LAYER OF MUSCLES. — The deep flexor muscles at the back of the leg are four in number, viz. popliteus, flexor longus pollicis, flexor longus digitorum, and tibialis posticus. The first of these is close to the knee-joint; it crosses the bones, and is covered by a special aponeurosis. The flexors lie on the bones, that of the great toe being on the fibula, and that of the other toes on the tibia. And the last muscle covers the interosseous membrane. With the exception of the popliteus, all enter the sole of the foot, and have a fleshy part parallel to the bones of the leg, and a tendinous part beneath the tarsus.

Popli-  
teus  
arises  
within  
knee-  
joint.

Inserted  
into  
tibia.

Parts  
around  
it.

The POPLITEUS arises within the capsule of the knee-joint; it is attached by a tendon to the fore part of an oblong depression on the outer surface of the external condyle of the femur, below the external lateral ligament. External to the capsule of the joint the tendon gives origin to the fleshy fibres which radiate from it, and are *inserted* into the tibia above the oblique line on the posterior surface. The muscle lies on the tibia, and is covered by a fascia, derived in great part from the tendon of the semimembranosus muscle. On it lie the popliteal vessels and nerve, with the gastrocnemius and plantaris. Along the upper border are the lower articular vessels and nerve of the inner side of the knee. The insertion of the muscle corresponds to the attachment of the soleus to the tibia; and the origin will be seen with the dissection of the ligaments of the knee-joint.

Flexor  
longus  
pollicis  
is at-  
tached

The FLEXOR LONGUS POLLICIS PEDIS arises below the soleus from the lower half of the posterior surface of the fibula except an inch below, from the intermuscular septum between

it and the peronei muscles, and from the aponeurosis over the tibialis. Inferiorly the tendon of the muscle enters a groove in the astragalus, and afterwards crosses the sole of the foot to reach the great toe. In part the muscle is covered by the soleus; but in part it is superficial, and is in contact with the fascia. It rests on the fibula and the lower end of the tibia, and conceals the peroneal vessels. Along the inner side are the posterior tibial nerve and vessels; and contiguous to the outer margin, but separated by the fascia, are the peronei muscles.

to fibula,  
is partly superficial.

Muscles and vessels on sides.

The FLEXOR LONGUS DIGITORUM PEDIS is attached to the posterior surface of the tibia from the popliteus to about three inches from the lower extremity, and it also takes origin from the aponeurosis covering the tibialis posticus. Its tendon enters a partition in the annular ligament behind the sheath of the tibialis, and escaped from the ligament divides in the sole of the foot into tendons for the four outer toes. The muscle is narrow and pointed superiorly and is placed beneath the soleus; but in the lower half it is in contact with the fascia, and the posterior tibial nerve and vessels lie on it. The deep surface rests on the tibia and the tibialis posticus.

Flexor longus digitorum lies on tibia;

in the ligament;

part is superficial below soleus.

The TIBIALIS POSTICUS occupies superiorly the interval between the bones of the leg, but it crosses inferiorly beneath the long flexor of the toes to reach the inner side of the foot. The muscle arises from the posterior surface of the interosseous membrane, except about two inches below, and from the aponeurosis that covers it: from a surface of the tibia, contiguous to the interosseous membrane, which reaches from the head of the bone to rather below the attachment of the flexor longus digitorum; and from the adjacent inner surface of the fibula for the three middle fifths of its length. In the lower fourth of the leg this muscle is directed beneath the flexor digitorum; and its tendon entering the inner space in the annular ligament, reaches the inner side of the foot to be inserted into the scaphoid and other bones. The tibialis is concealed by the aponeurosis before mentioned, and is overlapped by the neighbouring muscles, but in the lower fourth of the leg it is placed between the tibia and the long flexor of the toes: on the muscle are the posterior tibial vessels and nerve. The upper part presents two

Tibialis covers interosseous membrane,

crosses beneath the flexor of the toes.

Muscles and vessels in connection with it.

pointed processes of attachment to the bones—that to the tibia being the highest, between which the anterior tibial vessels are directed forwards.

The muscle covered by an aponeurosis. The *aponeurosis* covering the tibialis is attached laterally to the bones, but has a defined border inferiorly over the muscle. By one surface it gives origin to the flexors of the toes, and by the other to the tibialis.

Extent. The POSTERIOR TIBIAL ARTERY is one of the branches resulting from the bifurcation of the popliteal trunk. The artery extends from the lower border of the popliteus muscle to the lower part of the internal annular ligament, where it ends in two plantar branches for the sole of the foot. At its origin the artery lies midway between the tibia and fibula, but as it approaches the lower part of the leg it gradually inclines inwards; and at its termination it is placed below the tibia, in the centre of the hollow between the heel and the inner ankle.

Parts covering the upper and lower half. As far as the middle (in length) of the leg the vessel is concealed by two muscles of the calf, viz. the gastrocnemius and soleus; but below that spot, as it lies between the tendo Achillis and the inner edge of the tibia, it is covered only by the integuments and the deep fascia. At its termination it is beneath the annular ligament. For the greatest part of its extent the arterial trunk lies over the tibialis posticus, but afterwards on the flexor digitorum, and on the lower end of the tibia and the ankle joint.

Veins. Nerve. Venæ comites (posterior tibial veins) closely surround the vessel. The posterior tibial nerve is at first internal to the artery, but at the distance of one inch and a half it has crossed to the outer side, and retains that position throughout.

Branches. This artery supplies *branches* to the muscles and the tibia, and a large peroneal trunk to the outer side of the leg.

Muscular. *Muscular branches* supply the deep layer of muscles and the soleus; an offset from a branch to the latter muscle pierces the fleshy attachment to the tibia, and ascends to the knee-joint.

Nutritious to tibia. A *nutritious* artery of the tibia is uncertain in its place of origin: passing through the tibialis, it enters the canal on the posterior surface of the bone, and ramifies in the interior.

Communicating. A *communicating* branch to the peroneal arises opposite the lower end of the tibia, and passes outwards beneath the flexor pollicis, to unite in an arch with a corresponding offset of the peroneal artery.



The *peroneal artery* is often as large as the posterior tibial, and arises from that vessel about one inch and a half from the beginning. It takes the fibula as its guide, and lying close to the bone in the fibres of the flexor pollicis, reaches the lower part of the interosseous membrane. At this spot it sends forwards a branch to the front of the leg (anterior peroneal), and continues over the articulation between the tibia and fibula to the outer side of the foot, where it terminates in branches, and anastomoses with the tarsal and external plantar arteries. Two companion veins surround the artery.

Peroneal artery.  
is contained in flexor pollicis.

Termination

*Branches.*—Besides the anterior peroneal, it furnishes muscular, nutritious, and communicating offsets.

Branches.

*Muscular* branches are distributed to the soleus and the deep flexors, and some turn round the fibula to the peronei muscles.

Muscular.

The *nutritious* artery is smaller than that to the tibia, and is transmitted through the tibialis posticus, to the aperture about the middle of the fibula.

Nutritious to fibula.

The *anterior peroneal* branch passes forwards through an aperture in the lower part of the interosseous membrane, and is directed in front of the fibula to the dorsum and the outer part of the foot: on the front of the leg and foot it anastomoses with the external malleolar and tarsal branches of the anterior tibial artery.

Anterior peroneal

to front of foot.

A *communicating* offset near the ankle joint joins in an arch, as before mentioned, with a similar branch of the posterior tibial; sometimes there is a second arch between the same vessels.

Communicating.

*Peculiarities in the arteries.*—The *posterior tibial artery* may be smaller than usual, or absent; its place will then be supplied below in the foot by a large peroneal artery, which will be directed inwards at the lower end of the tibia, and either join the small tibial vessel, or run alone to the sole of the foot.

Size of tibial changes.

The *peroneal artery* may arise from the popliteal, or from the anterior tibial artery. And its anterior peroneal branch may take the place of the anterior tibial artery on the dorsum of the foot.

Origin and ending of peroneal vary.

A compensating principle may be observed amongst the arteries of the foot as in those of the hand, by means of which the deficiency in one is supplied by an enlarged offset of another.

Substitutions.

The *posterior tibial veins* begin on the inner side of the foot by the union of the plantar veins; they ascend, one on each side of their artery, and unite with the anterior tibial trunks at the lower border of the popliteus, to form the large popliteal vein. They receive the peroneal veins, and branches

Posterior tibial veins.

corresponding to the offsets of the artery: branches connect them also with the saphenous veins.

**Posterior tibial nerve.** The *posterior tibial nerve* is a continuation of the internal popliteal, and reaches, like the artery, from the lower border of the popliteus muscle to the interval between the os calcis and the inner malleolus. Whilst beneath the annular ligament or somewhat higher than it, the nerve divides into the internal and external plantar branches of the foot. Its connections with surrounding parts are the same as those of the artery; but its position to the vessel changes, for it lies on the inner side of the posterior tibial artery above the origin of the peroneal offset, but on the outer side thence to the termination. Its lateral branches are chiefly muscular.

**Extent and connections.** *Muscular branches* enter the deep flexors, and arise either at separate points along the trunk, or together from the internal popliteal nerve. There is an offset for each muscle, except the popliteus, but the branch for the tibialis is the largest, and that for the flexor pollicis lies on the peroneal artery.

**Position to the artery.** A *cutaneous nerve* of the sole of the foot pierces the internal annular ligament, and ends in the integument of the inner and under part of the heel; this nerve will be followed to its termination in the dissection of the foot.

**Branches.** The *internal annular ligament* is placed between the heel and the inner ankle, and serves to confine the tendons of the deep flexor muscles of the foot and toes. Attached by a pointed part to the internal malleolus, the fibres diverge from it, and are inserted into the os calcis. One border (upper) is continuous with the fascia of the leg; and the opposite gives attachment to the abductor pollicis muscle of the foot. From the under or deep surface are given off processes, that separate, and form sheaths for the tendons. When the sheaths are opened, the innermost will be found to contain the tibialis posticus, which is lodged in a groove in the malleolus: immediately behind this is another space for the flexor digitorum; and about three quarters of an inch nearer the os calcis, is the interval in which the flexor pollicis lies, contained in a groove in the astragalus. Each sheath is lined by a synovial membrane.

**Muscular to the deep flexors.** *Vessels beneath the ligament.*—The posterior tibial vessels in passing beneath the ligament lie between the tendons of the flexor pollicis and flexor digitorum, but rather nearer the

latter. The artery supplies here small *offsets* to the tarsus, and the ankle-joint. Occasionally the artery divides beneath or even above the ligament. The nerve is nearer than the artery to the os calcis; but it is sometimes bifurcated beneath the ligament, so that a nerve may lie on each side of the tibial vessels.

## SECTION V.

## THE SOLE OF THE FOOT.

*Position.* — The foot is to be placed over a block of some thickness with the sole towards the dissector, and the part is to be made tense by fastening down, and separating the toes.

*Dissection.* — The skin is to be raised as two flaps, inner and outer, by means of one incision along the centre of the sole from the heel to the anterior part, and by another across the foot at the root of the toes. Afterwards the skin is to be removed from each toe, and the lateral digital vessels and nerves are to be dissected out at the same time. In the fat near the heel the student should follow the cutaneous nerve of the sole of the foot (p. 714.) and trace out, at a little distance from each border of the foot, some small branches of the plantar nerves and arteries.

The *subcutaneous fat* of the sole of the foot is very abundant, and forms the thickest cushion over the parts of the surface that press most on the ground in standing, viz. over the os calcis, and the line of the metatarso-phalangeal articulations.

*Dissection.* — The fat should now be removed, and the plantar fascia be laid bare. Begin the dissection near the heel, and follow forwards the fascia toward the toes, to each of which a process is to be traced. In the intervals between these processes the digital nerves and arteries will be found, covered by much cellular and fibrous tissue; but the vessels and nerves to the inner side of the great toe, and the outer side of the little toe, pierce the fascia farther back than the rest.

The student is next to dissect a transverse fibrous band between the toes, over the digital vessels and nerves; and

beneath  
the liga-  
ment.

Position  
of the  
part.

Raise  
the skin

and dis-  
sect cu-  
taneous  
nerves.

Subcu-  
taneous  
fat.

Lay bare  
the  
plantar  
fascia,

and the  
digital  
vessels  
and  
nerves.

Define  
the liga-  
ment of  
the toes.

when this has been defined, to remove the fat from the toes to see the sheaths of the tendons.

Plantar fascia.

*Plantar fascia.* — The special fascia of the sole of the foot is of a pearly white colour and great strength, and sends septa between the muscles. Its thickness varies in different parts of the foot; and from this circumstance, and from the existence of longitudinal depressions, where the two chief intermuscular septa are attached, the fascia is divided into a central and two lateral parts.

Division into parts.

Central part

The central part, which is much the thickest, is pointed at its attachment to the os calcis, but widens and becomes thinner as it extends forwards. A slight depression, corresponding to an intermuscular septum, marks its limit on each side. Opposite the heads of the metatarsal bones it divides into five processes, which are continued onwards to the toes, one to each. If one of the processes be divided longitudinally, and its parts reflected to the sides, it will be seen to join, at the centre, the sheath of the flexor tendons, whilst it is attached on the sides to the margins of the metatarsal bone, and to the ligament uniting one of these bones to another. Where the processes separate from one another the digital vessels and nerves and the lumbricales muscles become superficial, and transverse fibres arch over the intervals between them.

divides into five pieces.

Termination of the pieces.

Arched fibres over vessels.

Inner part of the fascia;

outer part.

The lateral parts of the fascia are thinner than the central piece. On the inner margin of the foot the fascia has but little strength, and is continued to the dorsum; but on the outer side it is increased in thickness, and presents a strong band between the os calcis and the projection of the fifth metatarsal bone.

Expose the septa.

*Dissection.* — To examine the septa, a longitudinal incision may be made along the centre of the foot, and a transverse one near the calcaneum. On detaching the fascia from the subjacent flexor brevis digitorum, by carrying the scalpel from before backwards, the processes will appear on the sides of that muscle.

Two intermuscular septa;

inner

The *intermuscular septa* pass down on the sides of the flexor brevis digitorum, and thus isolate the central muscle in the superficial layer of the sole of the foot. The inner one lies between the short flexor and the abductor pollicis, and is perforated by the internal plantar nerve, and by the



tendon of the flexor pollicis longus. The outer one, between the short flexor and the abductor minimi digiti, is pierced by the digital nerve and artery for the outer side of the little toe. A piece of fascia reaches across the foot from the one septum to the other, beneath the short flexor.

The *transverse ligament* crosses the roots of the toes, and is contained in the skin forming the rudimentary web of the foot. It is a band of fibres which is attached at the extremities to the great and little toes, and is connected with the sheath of the tendons of each of the others, as it passes over it. Beneath it are the digital nerves and vessels.

The *sheaths* of the *flexor tendons* are similar to those of the fingers though not so distinct, and serve to confine the tendons against the grooved bones. The sheath is weak opposite the articulations between the phalanges, but is strengthened by a band opposite the centre of both the metatarsal and the next phalanx. Each is lubricated by a synovial membrane, and contains tendons of the long and short flexor muscles.

*Dissection.*—In the sole of the foot the muscles are numerous, and have been arranged in four layers. To prepare the first layer all the fascia must be taken away, but this dissection must be made with some care lest the digital branches of the plantar nerves, which become superficial to the muscles towards the toes, should be injured. The tendons of the short flexor muscle are to be followed to the toes, and the sheaths in which they are contained must be opened.

**FIRST LAYER OF MUSCLES.**—In the first layer, which is now visible, are three muscles, viz., the flexor brevis digitorum, the abductor pollicis, and abductor minimi digiti: the short flexor of the toes is in the centre of the foot, and each of the others is in a line with the toe on which it acts.

The ABDUCTOR POLLICIS is the most internal of the muscles of the superficial layer, and is bifurcated at its posterior attachment. It takes *origin* from the larger tubercle on the under part of the os calcis; from the internal annular ligament, and the tendinous structures on the inner side of the foot as far as the internal cuneiform bone; and from the plantar fascia. In front the muscle ends in a tendon, which is joined by fibres of the short flexor of the great toe, and is *inserted*, with the tendon of the flexor into the inner side of the base

and  
outer.

Trans-  
verse  
ligament  
of the  
toes.

Sheaths  
of flexor  
tendons.

Dissect  
first  
layer of  
muscles.

Muscles  
are in  
four  
layers;  
three  
muscles  
in the  
first.

Abduc-  
tor pol-  
licis;  
origin;

inser-  
tion;

connec- of the metatarsal phalanx of the great toe. The cutaneous  
tions. surface of the muscle is in contact with the plantar fascia ;  
and the other touches the plantar vessels and nerves, the  
tendons of the long flexors of the toes, and the accessory  
muscle.

Flexor The FLEXOR BREVIS DIGITORUM (flexor perforatus) arises  
brevis posteriorly by a pointed tendinous process from the inner side  
digito- of the larger tubercle of the os calcis, and by fleshy fibres  
rum from the plantar fascia and its septa. About the centre of  
the foot the muscle ends in four small tendons ; these are  
directed forwards over the tendons of the long flexor, and  
entering the sheaths of the four smaller toes, are *inserted*  
into the middle phalanges. In the sheath of the toe, the  
tendon of this muscle lies at first on that of the long flexor  
(in this position) ; but opposite the middle of the metatarsal  
phalanx it is slit for the passage of the other, and is attached  
by two processes to the sides of the middle phalanx. The  
short flexor of the toes is contained in a sheath of the plantar  
fascia, and occupies the middle of the foot : it conceals the  
tendon of the long flexor of the toes, the accessory muscle,  
and the external plantar vessels and nerve.

Abduc- The ABDUCTOR MINIMI DIGITI has a wide *origin* behind  
tor of the from the outer and inner tubercles of the os calcis, and from  
little toe. the plantar fascia and the external intermuscular septum.  
It ends anteriorly in a tendon which is *inserted*, with the  
short flexor of the little toe, into the outer side of the base  
of the metatarsal phalanx of that toe. The muscle lies along  
the outer border of the foot, and conceals the flexor acces-  
sorius, and the tendon of the peroneus longus. On its inner  
side are the external plantar vessels and nerve.

Dissect Dissection. — To bring into view the second layer of  
plantar muscles and the plantar vessels and nerves, the muscles al-  
vessels ready examined must be reflected. Cut through the flexor  
and nerves. brevis at the os calcis, and as it is raised, notice a branch of  
nerve and artery to it ; divide the abductor minimi digiti  
near its origin, and turning it to the outer side of the foot,  
seek a small nerve and vessel to it close to the bone. The  
abductor pollicis can be drawn aside if it is necessary, but it  
may remain uncut till afterwards. Now the plantar vessels  
and nerves are to be followed forwards to their termination,  
and backwards to their origin ; and the tendons of the long

flexors of the toes, the accessory muscle, and the small lumbricales, should be freed from cellular membrane.

The PLANTAR ARTERIES are the terminal branches of the posterior tibial trunk. They are two in number, and are named external and internal from their relative position in the sole of the foot. Of the two the former is the larger; and it forms the plantar arch of arteries, from which digital branches are furnished to the toes.

Two  
plantar  
arteries:

inner  
and  
outer.

The *internal* artery is commonly inconsiderable in size, and is directed forwards, under cover of the abductor pollicis, to the root of the great toe: here it ends either in small branches to the side of the foot, or in digital branches to the two inner toes which anastomose with the external plantar artery.

internal  
small;

ends on  
side of  
the foot.

The *external* artery has an arched course in the foot, with the concavity of the arch turned inwards, and supplies branches to the toes. Starting from the inner part of the foot, the vessel is first directed outwards across the sole, and then obliquely forwards towards the root of the great toe, or to the side on which it began, so that the vessel twice crosses the foot. In the first half of its extent, the artery is comparatively superficial, and extends from the inner side of the calcaneum to the base of the metatarsal bone of the little toe; in the other half it lies deeply in the foot, in contact with the interosseous muscles, and forms the plantar arch between the little and the great toe.

External  
artery  
has  
curved  
course;

partly  
super-  
ficial,

partly  
deep.

Only the first part of the artery is now laid bare; the remaining part, that supplies the digital branches, will be noticed after the examination of the third layer of muscles (p. 719.). As far as the metatarsal bone of the little toe, the vessel is concealed by the abductor pollicis and the flexor brevis digitorum, but for a short distance near its termination it lies in the interval between the last muscle and the abductor minimi digiti. In this extent it is placed on the os calcis, and the flexor accessorius; and it is accompanied by venæ comites, and the external plantar nerve. It supplies offsets to the muscles between which it lies, and some branches to the outer side of the foot for anastomosis with the peroneal artery.

Super-  
ficial  
part.

Con-  
nections.

Veins  
and  
nerve.

Branch-  
es.

The PLANTAR NERVES are derived from the bifurcation of the posterior tibial nerve behind the inner ankle. They are

Plan-  
tar  
nerves  
also two,

two in number, like the arteries, and have the same connections as those vessels, for each accompanies a plantar artery; but the larger nerve is found with the smaller blood-vessel.

but the inner is largest.

Internal nerve to three toes and a half.

Other branches.

The *internal plantar* nerve courses with its artery between the short flexor and the abductor pollicis, and divides into four digital branches for the supply of both sides of the three inner toes, and half the fourth; it thus resembles the median nerve in the hand in the number and distribution of its digital branches. Offsets are given by it to the short flexor and the abductor pollicis, and a few superficial twigs perforate the fascia.

Digital nerves are divided except first; muscular branches;

The *digital* nerves have a numerical designation, and the first is nearest the inner border of the foot. The branch to the inner side of the great toe is undivided, but the others are bifurcated at the clefts between the toes. Muscular branches are furnished by the nerves before they reach the toes; thus, the first (most internal) supplies the flexor brevis pollicis; the second, the inner lumbrical muscle; and the third, the next lumbrical muscle.

give cutaneous

*On the toes.*—Each of the three outer nerves, being divided at the spot mentioned, supplies cutaneous offsets to the contiguous sides of two toes, and to the cutis beneath the nail; and articular filaments are distributed to the joints, as in the fingers.

and articular offsets.

External nerve to one toe and a half;

The *external plantar* nerve furnishes the remaining digital nerves, viz., to both sides of the little toe, and the outer side of the next, and ends in the deep muscles of the sole of the foot. This nerve corresponds in its arrangement to the ulnar nerve in the hand. It has the same course as the external plantar artery, and divides at the outer margin of the flexor brevis digitorum into a superficial and a deep portion:—the former gives origin to two digital nerves; but the latter accompanies the arch of the plantar artery into the foot, and will be afterwards dissected. Whilst the external plantar nerve is concealed by the short flexor of the toes, it gives muscular branches to the abductor minimi digiti and the flexor accessorius.

has superficial and deep part.

Branches.

Two digital branches from su-

The *digital branches* of the external plantar nerve are but two, and resemble those of the ulnar nerve in the hand. One is undivided; it is distributed to the outer side of the



little toe, and gives branches to the flexor brevis minimi digiti, and the interosseous muscles of the fourth space. The other bifurcates at the cleft between the two outer toes, and supplies their collateral surfaces: this nerve communicates in the foot with the last digital branch of the internal plantar nerve.

perforal  
part.

One is  
undivided.

*On the toes.* — On the sides of the toes the digital nerves have the same distribution as those from the other plantar trunk.

Distribution  
like  
others.

*Dissection.* — To complete the preparation of the second layer of muscles, the origin of the abductor pollicis should be detached from the os calcis, and the muscle should be turned inwards. The internal plantar nerve and artery, and the superficial portion of the external plantar nerve, are to be cut across and thrown forwards; but the external plantar artery and the nerve with it are not to be injured. All the cellular membrane and the fascia are to be taken away from near the toes.

Lay  
bare  
second  
layer of  
muscles.

SECOND LAYER OF MUSCLES. — In this layer are the tendons of the two flexor muscles at the back of the leg, viz., the flexor longus digitorum and flexor longus pollicis, which cross one another: connected with the former, soon after it enters the foot, is an accessory muscular slip, and at its division into pieces are four slender muscles named lumbricales.

Tendons  
and muscles  
of the  
second  
layer.

The tendon of the FLEXOR LONGUS DIGITORUM, whilst entering the foot beneath the annular ligament, lies on the internal lateral ligament of the ankle-joint. In the foot it is directed obliquely towards the centre of the sole, where it is joined by the tendon of the flexor longus pollicis and the accessory muscle, and divides into tendons for the four outer toes. Each tendon enters the sheath of the toe with, and beneath a tendon from the flexor brevis. About the centre of the metatarsal phalanx the tendon of the long flexor is transmitted through the other, and passes onwards to be inserted into the base of the ungual phalanx. The tendon of the flexor longus digitorum is sometimes increased in size by its junction with that of the long flexor of the great toe.

Tendon  
of the  
flexor of  
the toes

divides  
into  
four.

These  
enter  
the  
sheaths  
of the  
outer  
toes and  
pierce  
the other  
tendons.

The *lumbricales* are four small muscles between the tendons of the flexor longus digitorum. Each arises from two tendons, with the exception of the most internal; and

Four  
lumbrical-  
cales.

Attach-  
ment to

toes and  
long  
flexor.

this last is connected with the inner side of the tendon to the second toe. Each is *inserted* into the tibial side of the base of the metatarsal phalanx in the four outer toes; and from the insertion an expansion is prolonged to the dorsum of the phalanx to join the aponeurotic covering on it. These muscles decrease in size from the inner to the outer side of the foot.

Flexor  
accessorius

The *accessorius muscle* has two heads of origin:—one is tendinous, and is attached to the under or outer surface of the os calcis, and the ligamentum longum plantæ; the other is large and fleshy and springs from the inner or concave surface of the calcaneum. The fibres end in aponeurotic bands, that join the tendon of the flexor longus digitorum about the centre of the foot, so as to form a kind of groove for it. The muscle is bifurcated behind, and the heads of origin are separated by the long plantar ligament. On it are the external plantar vessels and nerve, and the flexor brevis digitorum conceals it.

is joined  
with  
flexor  
longus.

Insertion  
of  
tendon  
of flexor  
pollicis.

The tendon of the FLEXOR LONGUS POLLICIS in the sole of the foot is deeper than that of the flexor longus digitorum, to which it is united by a strong tendinous process: it is then directed to the root of the great toe, enters the digital sheath, and is *inserted* into the base of the ungual phalanx. Between the calcaneum and the internal malleolus this tendon lies in a groove in the astragalus; and in the foot, in a groove below the tubercle (*sustentaculum tali*) of the os calcis.

Dissect  
third  
layer of  
muscles.

*Dissection.*—For the dissection of the third layer of muscles, the accessorius and the tendons of the long flexor are to be cut through near the calcaneum, and turned towards the toes; whilst raising the tendons the external plantar nerve and artery are not to be interfered with, and two small nerves to the two external lumbricales are to be looked for. Afterwards the cellular membrane is to be taken from the muscles now brought into view.

Third  
layer of  
muscles.

**THIRD LAYER OF MUSCLES.**—Only the short muscles of the great and the little toe enter into this layer. On the metatarsal bone of the great toe the flexor brevis pollicis lies, and external to it is the adductor pollicis; on the metatarsal bone of the little toe is the flexor brevis minimi digiti.

Position.

Crossing the heads of the metatarsal bones is the trans-

versalis pedis muscle. The fleshy mass between the adductor pollicis and the short flexor of the little toe consists of the interossei muscles of the next layer.

The FLEXOR BREVIS POLLICIS muscle is tendinous and pointed at the posterior part, but bifurcated in front. It is attached posteriorly to the cuboid bone and to a prolongation from the tendon of the tibialis posticus to the external cuneiform bones. Near the front of the metatarsal bone of the great toe it divides into two heads, which are inserted into the sides of the base of the metatarsal phalanx. Resting on the muscle, and in the interval between the heads, is the tendon of the flexor longus pollicis. The inner head joins the abductor, and the outer is united with the adductor pollicis. A sesamoid bone is developed in the tendon connected with each head.

Flexor brevis pollicis is bifurcated before and joins other muscles.

The ADDUCTOR POLLICIS, which is larger than the preceding muscle, and external to it, arises from the sheath of the tendon of the peroneus longus, and from the bases of the third and fourth metatarsal bones. Anteriorly the muscle is united with the outer head of the short flexor, and is inserted with it into the base of the metatarsal phalanx of the great toe. To the inner side is the flexor brevis; and beneath the outer border the external plantar artery and nerve are directed inwards.

Adductor pollicis

joins outer head of short flexor.

Covers plantar arch.

The TRANSVERSALIS PEDIS is placed transversely over the heads of the metatarsal bones. Its origin is by fleshy bundles from the four outer bones (frequently not from the little toe); and its insertion is united with that of the adductor pollicis. The cutaneous surface is covered by the tendons, and the vessels and nerves of the toes; and the opposite surface is in contact with the interossei muscles. This muscle is sometimes described as a part of the adductor pollicis.

Transversalis pedis

attached to ends of the toes.

The FLEXOR BREVIS MINIMI DIGITI is a small narrow muscle; it lies on the metatarsal bone of the little toe, and resembles one of the interossei. Attached to the metatarsal bone, and slightly to the sheath of the peroneus longus, it is inserted into the outer side of the base of the metatarsal phalanx of the same toe, and into the inferior ligament of the metatarso-phalangeal articulation.

Flexor minimi digiti is like an interosseous.

*Dissection.*—In order that the deep vessels and nerves

Dissect

the deep  
vessels  
and  
nerves.

may be seen, the flexor brevis and adductor pollicis are to be cut through at their posterior part, and thrown towards the toes, but the nerves supplying them are to be preserved. Beneath the adductor is the plantar arch, and the external plantar nerve, with their branches; and in the first interosseous space is the part of the dorsal artery of the foot that enters the sole. All these vessels and nerves require careful cleaning. The muscles projecting between the metatarsal bones are the interossei.

Arch of  
the  
plantar  
artery.

The *plantar arch* is the part of the external plantar artery that extends obliquely from the base of the metatarsal bone of the little toe to the back of the first interosseous space (p. 719.): internally the arch is completed by a communicating branch from the dorsal artery of the foot. It is placed across the tarsal ends of the metatarsal bones in contact with the interossei, being between the third and fourth layers of muscles in the foot. From the front or convexity of the arch the digital branches are supplied, and from the opposite side small muscular branches arise. From the under part are given off three small arteries, the *posterior perforating*, which pass to the dorsum of the foot through the three outer intermetatarsal spaces, and anastomose with the interosseous branches of the anterior tibial artery.

Extent  
and  
connections  
with  
muscles.

Branch-  
es.

Poste-  
rior per-  
forating.

Digital  
branches  
to three  
outer  
toes and  
half the  
next.

Anterior  
perforat-  
ing off-  
sets.

The *digital branches* are four in number, and supply both sides of the three outer toes, and half of the next. The one to the outer side of the little toe is single; the others lie in the three outer metatarsal spaces, and bifurcate in front to supply the contiguous sides of two toes. Where they divide, they send small communicating branches—*anterior perforating*, to the interosseous arteries on the dorsum of the foot.

Distri-  
bution.

*On the toes.*—On the sides of the toes the disposition of the arteries is like that in the hand:—they extend to the last phalanx, where they unite in an arch, and give offsets to the ball of the toe; and near the front of both the metatarsal and the next phalanx, they form anastomotic loops beneath the tendons, from which the phalangeal articulations are supplied.

Ending  
of the  
dorsal  
artery of  
the foot;

The *dorsal artery of the foot* enters the sole at the posterior part of the first (inner) intermetatarsal space, and supplies digital offsets to both sides of the great toe and to half



the next, in the same manner as the radial artery in the hand is distributed to one digit and a half. Besides these, it furnishes a communicating branch to join the plantar arch.

The *digital branch* (art. magna pollicis) extends to the front of the space, and divides into collateral branches for the great toe and the next. Near the front of the metatarsal bone it sends inwards, beneath the flexor muscles, the digital branch for the inner side of the great toe. its digital branch,

These arteries have the same arrangement along the toes as the other digital branches. on the digits.

The *deep branch* of the *external plantar nerve* passes with the arch of the artery, and ends internally in the adductor pollicis. In addition it furnishes branches to all the interossei, one or both in the external space excepted; to the transversalis pedis; and to the two external lumbrical muscles. External plantar nerve ends in the deep muscles.

*Dissection.*—It will be needful to remove the transversalis pedis muscle, to see a ligamentous band across the heads of the metatarsal bones. Dissection.

The *transverse metatarsal ligament* is a strong fibrous band, like that in the hand (p. 314.), that connects together the anterior extremities of all the metatarsal bones. A thin fascia that covers the interossei muscles is connected to its hinder part. It is concealed by the transversalis pedis, and by the tendons, vessels, and nerves of the toes. Transverse metatarsal ligament.

*Dissection.*—To complete the dissection of the last layer of muscles, the flexor brevis minimi digiti may be detached and thrown forwards. Then the metatarsal ligament is to be divided between the bones, the knife being carried directly backwards in the centre of each interosseous space except the first, in order that the two interossei muscles may be separated one from another. The fascia covering these muscles should be taken away, and the branches of the external plantar nerve to them dissected out. All the interossei are visible in the sole of the foot. Dissect the last layer of the muscles.

**FOURTH LAYER OF MUSCLES.**—In the fourth and last layer of the foot are contained the interossei muscles, and the tendons of the tibialis posticus and peroneus longus muscles. Fourth layer of muscles.

The INTEROSSEI MUSCLES are situate in the intervals between the metatarsal bones: their arrangement corresponds closely to that of the interossei in the hand, and like them Interossei, are

plantar  
and dor-  
sal.

they are classed into two sets, plantar and dorsal. Seven in number, there are three plantar and four dorsal; and two are found in each space, except in the internal one.

Three  
plantar  
for three  
outer  
toes.

The *plantar interossei* belong to the three outer metatarsal bones: they arise from the under and inner surfaces of those bones, and are inserted into the tibial side of the base of the metatarsal phalanx of the same toes; and an expansion is continued from each to the extensor tendon on the dorsum of the phalanx. These muscles are smaller than the dorsal, and are placed more in the sole of the foot.

Four  
dorsal  
lie be-  
tween  
the  
bones;

The *dorsal interossei*, one in each space, arise from the lateral surfaces of the two bones between which they lie, and are inserted into a particular side of the metatarsal phalanx of certain toes:—Thus, the two internal muscles are attached to the second toe, one to each side; the next to the outer side of the third toe, and the remaining one to the outer side of the fourth toe. An expansion is continued from the tendons to those of the extensors on the dorsum of the phalanges; and the posterior perforating arteries pierce the hinder extremities of the muscles. These small muscles will be partly seen on the dorsum of the foot.

toes  
inserted  
into.

Action  
of the  
muscles.

The attachment of the dorsal muscles to the toes may be remembered by considering them abductors as in the hand (p. 314.) from the middle line of the second digit: the two outer muscles will draw their respective toes from the rest, and the two connected with the second digit will move it to the right or the left of the line referred to.

Trace  
out the  
deep  
tendons.

*Dissection.*—Follow the tendon of the *tibialis posticus* muscle from its position behind the inner malleolus to its insertion into the scaphoid bone, and trace the numerous processes that it sends forwards and outwards. Open also the fibrous sheath of the tendon of the *peroneus longus*, which crosses from the outer to the inner side of the foot.

Insertion  
of ten-  
don of  
*tibialis*  
*posticus*.

The tendon of the *TIBIALIS POSTICUS*, after leaving the groove in the inner malleolus, is continued forwards over the internal lateral ligament of the ankle-joint, and beneath the articulation between the astragalus and the *os scaphoides*, and is inserted into the prominence of the latter bone. From its insertion processes are continued to many of the other bones of the foot. One is directed backwards to the margin of the groove in the *os calcis* for the tendon of the flexor

longus pollicis. Two offsets are directed forwards :—one is prolonged to the internal cuneiform bone ; the other, much the largest, is attached to the middle and outer cuneiform, to the os cuboides, and to the bases of the second, third, and fourth metatarsal bones. Where the tendon is placed beneath the articulation of the astragalus, it contains a sesamoid bone, or a fibro-cartilage.

The tendon of the PERONEUS LONGUS MUSCLE turns round the cuboid bone, and placed in the groove on the under surface, is continued inwards to be inserted into the internal cuneiform bone, and the base of the metatarsal bone of the great toe ; it sends a process also to the base of the second metatarsal bone. In the sole of the foot it is contained in a sheath which is formed, for the most part, by the fibres of the long plantar ligament prolonged to the tarsal ends of the third and fourth metatarsal bones. A separate synovial membrane lubricates the sheath. Where the tendon turns round the cuboid bone it is thickened, and contains fibro-cartilage or a sesamoid bone.

Insertion  
of ten-  
don of  
peroneus  
longus.

## SECTION VI.

### THE FRONT OF THE LEG.

*Position.*—THE limb is to be raised to a convenient height by putting blocks beneath the knee, and the foot is to be extended in order that the muscles on the front of the leg may be put on the stretch.

Position  
of the  
limb.

*Dissection.*—To enable the dissector to raise the skin from the leg and foot, one incision should be made along the middle line, from the knee to the toes, and this should be intersected by cross cuts at the ankle and the web of the foot.

Raise  
the skin.

After the flaps of skin are reflected, the cutaneous vessels and nerves are to be looked for. At the inner part of the leg are some filaments from the great saphenous nerve, and at the outer side, others from the cutaneous ramifications of the external popliteal nerve. Perforating the fascia in the lower third, on the anterior aspect, is the musculo-cutaneous nerve, whose branches should be pursued to the toes.

Seek the  
cutane-  
ous  
nerves in  
the leg ;

on the  
foot both  
vessels  
and  
nerves.

On the dorsum of the foot is an arch of veins, which ends at the sides in the saphenous veins. On the outer side is the short saphenous nerve; and in the interval between the great toe and the next, is the cutaneous part of the anterior tibial nerve. The nerves should be traced to the ends of the toes by removing the integuments.

After the several vessels and nerves are dissected, the fat is to be taken away, in order that the fascia may be seen.

Cutane-  
ous  
veins.

The *venous arch on the dorsum of the foot* has its convexity turned forwards, and receives digital branches from the toes; but at its concavity it is joined by small veins from the instep. Internally and externally it joins the saphenous veins.

Internal  
saphen-  
ous.

The *internal saphenous vein* begins at the inner side of the great toe, and in the arch of veins; it ascends along the inner side of the foot, and in front of the inner ankle to the inner part of the leg, where it has been before seen (650.). It receives branches from the inner side and the sole of the foot.

External  
saphen-  
ous.

The *external saphenous vein* begins on the outside of the little toe and the foot, and in the venous arch; it is then continued below the outer ankle to the back of the leg (p. 706.).

Source  
of the  
cutane-  
ous  
nerves.

**CUTANEOUS NERVES.** All the superficial nerves on the front of the leg and foot are derived from branches of the popliteal trunks, viz., from the musculo-cutaneous and anterior tibial nerves of the external popliteal, and from the external saphenous nerve of the internal popliteal. Some inconsiderable offsets to the sides of the leg from the internal and external saphenous do not require separate notice.

Muscu-  
lo-cuta-  
neous  
supplies  
certain  
toes ;

The *musculo-cutaneous nerve* has a cutaneous termination, and its place of destination is the dorsum of the foot and the toes. Perforating the fascia in the lower third of the leg, it divides into two principal branches (inner and outer), which give digital nerves to the sides of all the toes, except the outer part of the little toe and the contiguous sides of the great toe and the next. The digital branches may be traced in the integument as far as the end of the last phalanx.

divides  
into

inner  
and

a. The *inner branch* communicates with the internal saphenous nerve, and supplies the inner side of the foot and great toe: it also joins the anterior tibial nerve.

outer  
branch.

b. The *outer branch* divides into three nerves, which lie over the



three outer interosseous spaces, and bifurcate at the web of the foot for the supply of the contiguous sides of the four toes corresponding to those spaces: it joins the external saphenous nerve on the outer part of the foot.

The *anterior tibial nerve* becomes cutaneous in the first interosseous space, and is distributed to the opposed sides of the great toe and the next. The musculo-cutaneous nerve joins it, and sometimes assists in supplying the same toes. Anterior tibial, where found.

The *external saphenous nerve* comes from the back of the leg below the outer ankle, and is continued along the foot to the outside of the little toe. Occasionally it supplies both sides of the little toe, and part or more of the next. External saphenous.

The *fascia of the front of the leg* is thickest near the knee-joint, where it gives origin to muscles. It is fixed internally and externally to the tibia and fibula. Intermuscular septa are prolonged from the deep surface, and one of these, that is attached to the fibula, separates the muscles on the front from those on the outer side of the leg. Superiorly the fascia is connected to the heads of the bones, but inferiorly it is continued to the dorsum of the foot. Above and below the ankle-joint are some strong transverse fibres, marking the position of the two parts of the anterior annular ligament; and below the end of the fibula is another band, the external annular ligament. Deep fascia of the leg; attachments; transverse fibres at the ankle.

*Dissection.*—The fascia is to be removed from the leg, and the dorsum of the foot, but the thickened band of the annular ligament above and below the end of the tibia, is to be left. On separating the fascia from the anterior muscles, let the edge of the scalpel be directed upwards. In like manner the fascia may be taken from the peronei muscles on the outside of the fibula, but without destroying the band below that bone. Take away the fascia.

On the dorsum of the foot the dorsal vessels with their nerve, and the short extensor of the toes are to be dissected; and, in the leg, the anterior tibial nerve and vessels are to be followed into their intermuscular space and then cleaned. Clean nerves and vessels.

The *anterior annular ligament* consists of two parts, upper and lower, which confine the muscles in their position: the former serving to bind the fleshy part to the bones of the leg, and the latter to keep down the tendons on the dorsum of the foot. Anterior annular ligament;

- its upper      The *upper part* is attached laterally to the bones of the leg, and possesses a separate sheath for the tibialis anticus.
- and lower part.      The *lower part* is in front of the tarsal bones. It is inserted externally into the upper surface of the os calcis, in front of the depression for the interosseous ligament; and, internally, by a thin and widened piece into the plantar fascia and the inner malleolus. In this part of the ligament there are three sheaths: the inner one is for the tibialis anticus; the next for the extensor pollicis; and the outer one for the extensor longus digitorum and peroneus. Separate synovial membranes lubricate the sheaths.
- Sheaths differ in each.      The *external annular ligament* is attached on the one side to the outer malleolus, and on the other to the outer surface of the os calcis; it contains the tendons of the peronei muscles in one sheath, which is lined by a synovial membrane.
- External annular ligament.      The MUSCLES ON THE FRONT OF THE LEG are three in number; they are flexors of the ankle and extensors of the toes. The large muscle next the tibia is the tibialis anticus; that next the fibula, the extensor longus digitorum, — its lower part with a separate tendon to the fifth metatarsal bone being called peroneus tertius; and the one between these, in the lower half of the leg, is the extensor pollicis.
- Muscles on the front of the leg and foot.      On the dorsum of the foot is only one muscle, the extensor brevis digitorum.
- Tibialis anticus;      The TIBIALIS ANTICUS reaches the tarsus: it is thick and fleshy in the upper, but tendinous in the lower part of the leg. It *arises* from the outer tuberosity and the two upper thirds of the tibia, from the contiguous part of the interosseous ligament, and from the fascia of the leg and the intermuscular septum between it and the next muscle. After passing through the innermost compartment in the annular ligament, the tendon is *inserted* into the under surface of the internal cuneiform bone, and sends forwards a process to the metatarsal bone of the great toe. The muscle is subfascial. It lies at first external to the tibia, resting on the interosseous membrane, but it is then placed successively over the end of the tibia, the ankle-joint, and the inner line of the tarsal bones. The outer border touches the extensor muscles of the toes, and partly conceals the anterior tibial vessels as low as the foot.
- origin,      inser-  
tion.
- Parts beneath the muscle, and on the sides.

The **EXTENSOR PROPRIUS POLLICIS** is deeply placed at its origin between the former muscle and the extensor longus digitorum, but its tendon becomes superficial on the dorsum of the foot. The muscle *arises* from the three middle fifths of the anterior surface of the fibula, and from the interosseous ligament for the same distance. The tendon comes to the surface through a sheath in the lower part of the annular ligament, and then continues over the inner part of the tarsus to be *inserted* into the last phalanx of the great toe. The anterior tibial vessels are to the inner side of the muscle as low as the sheath in the ligament, but afterwards to the outer side of the tendon, so that they are crossed by it beneath the ligament.

Extensor pollicis

attached to fibula,

and great toe, crosses the vessels.

The **EXTENSOR LONGUS DIGITORUM**, like the tibial muscle, is fleshy in the leg and tendinous on the foot. Its *origin* is from the tuberosity of the tibia (the outer part), from the head and three-fourths of the anterior surface of the fibula, from a small part (about an inch above) of the interosseous membrane, and from the fascia of the leg and the intermuscular septum on each side. The tendon enters its sheath in the annular ligament with the peroneus tertius, and divides into four pieces. Below the ligament these tendons are continued to the four outer toes, and are *inserted* by processes into the middle and ungual phalanges.

Extensor longus arises from fibula;

inserted into four outer toes.

On the phalanges of the toes the tendons have the same arrangement as in the hand. For, on the metatarsal phalanx, the tendons of the long and short extensor join with prolongations from the interossei and lumbricales to form a membranous expansion. At the further end of this phalanx the expansion divides into three parts—a central and two lateral; the central piece is inserted into the base of the middle phalanx, while the lateral ones unite at the front of that bone, and are fixed into the ungual phalanx.

Arrangement of the tendons on the toes.

In the leg the muscle is placed between the peroneus on the one side, and the tibialis anticus and extensor proprius pollicis on the other; it lies on the fibula, and on the lower end of the tibia and the ankle-joint. On the foot the tendons rest on the extensor brevis digitorum; and the vessels and nerve of this part are internal to them.

Connections of the muscle.

The *peroneus tertius* may be considered a part of the extensor longus digitorum, from which it is seldom separate

Peroneus tertius

is the  
lower  
part of  
the ex-  
tensor.

at its origin. It arises from the lower fourth of the anterior surface of the fibula, from the lower end of the interosseous ligament, and from the intermuscular septum between it and the peroneal muscles; and it is *inserted* by a tendon into the tarsal end of the metatarsal bone of the little toe. This muscle has the same connections in the leg as the lower part of the long extensor, and is contained in the same space in the annular ligament.

Anterior  
tibial  
artery;

The ANTERIOR TIBIAL ARTERY extends from the bifurcation of the popliteal trunk to the front of the ankle-joint, where it loses the name tibial, and becomes the dorsal artery of the foot. The course of the artery is at first forwards, through the aperture in the upper part of the interosseous membrane, and then along the front of that membrane and the tibia to the foot. A line from the inner side of the head of the fibula to the centre of the ankle will mark the position of the vessel.

course  
and ex-  
tent;

In the upper third of the leg the artery lies between the tibialis anticus and the extensor longus digitorum; and in the lower two thirds between the tibial muscle and the extensor proprius pollicis, but towards the lower end of the vessel, this last muscle becomes superficial, and crosses to its inner side. The artery rests on the interosseous membrane in two thirds of its extent, and is overlapped by the fleshy bellies of the contiguous muscles, so that it is at a great depth from the surface; but it is in front of the tibia and the ankle-joint in the lower third, and is comparatively superficial, for it here lies between only the tendons of the muscles.

connec-  
tions  
with  
parts  
around.

Position  
of veins

Venæ comites closely entwine around the artery, covering it very closely with cross branches on the upper part. The anterior tibial nerve approaches the tibial vessels about the middle third of the leg, and continues with them, crossing once or twice. At the lower end of the artery the nerve is on the outer side.

and  
nerve;

branch-  
es.

*Branches.*—In the leg the anterior tibial artery furnishes mostly muscular offsets, but near the knee and ankle-joints other named branches take origin, and a cutaneous branch accompanies the musculo-cutaneous nerve.

Recur-  
rent.

A *recurrent branch* leaves the trunk as soon as it appears above the interosseous membrane, and ascends in the tibialis anticus



muscle to the knee-joint. On the joint it anastomoses with the other articular arteries.

*Malleolar arteries* (internal and external) arise near the ankle-joint, and, as their name expresses, are distributed over the ends of the tibia and fibula. The internal is the least regular in size and origin; the external anastomoses with the anterior peroneal artery.

Malleolar  
inner  
and  
outer.

Some small *articular branches* are supplied from the lower end of the artery to the ankle-joint.

Articular.

The DORSAL ARTERY of the foot is the continuation of the anterior tibial, and extends from the front of the ankle-joint to the posterior part of the first interosseous space; at this interval it passes downwards between the heads of the interosseous muscle, to end in the sole as before described (p. 724.).

Dorsal  
artery;  
extent  
and  
course;

The artery is supported by the inner row of the tarsus, viz., the astragalus and the scaphoid and cuneiform bones; and is covered by the integuments and the deep fascia, but near its termination it is crossed by the inner tendon of the extensor brevis muscle. The tendon of the extensor pollicis is on the inner side; and that of the extensor brevis digitorum on the outer side, except for about half an inch before the artery dips into the sole of the foot, at which spot this tendon crosses to the inner side of the vessel. The veins have the same position with respect to the artery as in the leg, and the nerve is external to it.

connec-  
tions.  
  
Position  
of veins  
and  
nerve.

*Branches.* — Offsets are given to the bones and the ligaments of the foot: those from the outer side of the vessel have received the names tarsal and metatarsal from their distribution. A small interosseous branch is likewise furnished to the first intermetatarsal space.

Branch-  
es.

The *tarsal branch* arises opposite the scaphoid bone, and runs beneath the extensor brevis digitorum to the outer side of the foot, where it divides into twigs that inosculate with the metatarsal, plantar, and peroneal arteries: it supplies offsets to the extensor muscle, beneath which it lies.

Tarsal.

The *metatarsal branch* takes an arched course to the outer part of the foot, near the base of the metatarsal bones and beneath the extensor muscle, and its terminal branches anastomose with the external plantar and tarsal arteries.

Metatar-  
sal,

From the convexity of this arch, which is turned forwards, three interosseous arteries are furnished to the three outer spaces: these

which  
gives in-

terosseous. supply the interosseous muscles, and divide at the cleft of the toes into two dorsal collateral branches. At the fore part and the back of each space the interosseous arteries join the deep vessels in the sole of the foot by means of the anterior and posterior perforating arteries.

First interosseous. The *first interosseous branch* (arteria dorsalis pollicis pedis) arises from the trunk of the artery as this is about to leave the dorsum of the foot; it extends forwards in the space between the first two toes, and is distributed like the other interosseous branches of the metatarsal artery.

Anterior tibial veins. The *anterior tibial veins* have the same extent and connections as the artery they accompany. They have their usual position along the artery, one on each side, around which they form loops by cross branches; they end in the popliteal vein. The branches they receive correspond to those of the artery; and they communicate with the internal saphenous vein.

Varieties in anterior tibial. *Peculiarities in size.* — The anterior tibial may be small, or even wanting, in which case the place of its diminished or deficient part will be supplied by the posterior tibial or the peroneal artery.

*In position.* — On the dorsum of the foot it is often removed farther outwards than the direction of a line from the centre of the ankle to the posterior part of the first interosseous space.

and dorsal artery. *Substitution.* — The place of the dorsal artery of the foot may be taken by a large anterior peroneal artery.

Divide extensor longus. *Dissection.* — To examine the extensor brevis digitorum on the dorsum of the foot, cut through the tendons of the extensor longus and peroneus tertius below the annular ligament, and throw them towards the toes. The attachment of the muscle to the os calcis should be defined.

Extensor brevis. The EXTENSOR BREVIS DIGITORUM is a short thin muscle on the dorsum of the foot. It arises from the outer surface of the os calcis in front of the groove for the peroneus brevis muscle, and from the anterior annular ligament (the lower band); the muscle ends in four tendons, which spring from as many fleshy bellies, and are *inserted* into the four inner toes. The tendon to the great toe has a distinct attachment to the base of the metatarsal phalanx; but the rest are united to the outer side of the tendons of the long extensor, and assist to form the expansion on the metatarsal phalanx (p. 731.). The muscle lies on the tarsus, and is

sends tendons to four inner toes;

insertion of these.

partly concealed by the tendons of the long extensor. Its inner tendon crosses the dorsal artery of the foot.

*Dissection.*—The branches of artery and nerve that are beneath the extensor brevis will be laid bare by dividing that muscle near its front, and turning it upwards. By cutting through the lower band of the annular ligament over the tendon of the extensor pollicis, and throwing outwards the external half of it, the different sheaths of the ligament, the attachment of it to the os calcis, and the origin of the extensor brevis digitorum from it may be observed.

Cut through extensor brevis.

The anterior tibial and musculo-cutaneous nerves are to be followed upwards to their origin from the external popliteal; and a small branch from the same nerve is to be traced through the tibialis anticus to the knee-joint.

Follow up the nerves.

NERVES TO THE FRONT OF THE LEG.—Between the fibula and the peroneus longus muscle the external popliteal nerve divides into the recurrent articular, musculo-cutaneous, and anterior tibial branches.

Nerves of the front of the leg.

The *recurrent articular branch* is very small, and takes the course of the artery of the same name through the tibialis anticus muscle to the knee-joint.

Recurrent.

The *musculo-cutaneous nerve* is beneath the fascia in the first part of its course, and is continued between the extensor longus digitorum and the peronei muscles to the lower third of the leg, where it pierces the fascia, and is distributed to the dorsum of the foot and the toes (p. 728.). Before the nerve becomes cutaneous, it furnishes branches to the peronei muscles.

Musculo-cutaneous

supplies peronei.

The *anterior tibial nerve* (interosseous) is directed inwards beneath the extensor longus digitorum, and reaches the artery of the same name about the middle of the leg. From this spot it takes the course of the vessel along the foot to the first interosseous space, in which it ends on the surface (see p. 729.). In the leg it crosses the anterior tibial artery once or more, but its position on the foot is external to the dorsal artery.

Anterior tibial is with the artery.

*Branches.*—In the leg the nerve supplies the anterior tibial muscle and the extensor of the toes. On the dorsum of the foot it gives a considerable branch to the short extensor; this becomes enlarged, and gives offsets to the articulations of the foot.

Branches.

External  
muscles  
of the  
leg.

**MUSCLES ON THE OUTER PART OF THE LEG.**—Only two muscles are found in this situation : they are named peronei from their attachment to the fibula, and are distinguished by terms (*longus* and *brevis*) expressive of their relative length. Intermuscular processes of fascia, which are attached to the fibula, isolate these muscles from others, viz. from the soleus and flexor pollicis behind, and from the extensor longus digitorum in front.

Pero-  
neus lon-  
gus.

The PERONEUS LONGUS is the more superficial of the two muscles, and passes round the outer border of the foot into the sole to end in the cuneiform and metatarsal bones. It arises from the head of the fibula, from the outer surface of the shaft of the bone for two thirds of its length, and from the fascia and the intermuscular septa. Inferiorly it ends in a tendon which is contained, with that of the peroneus brevis, in the groove at the back of the external malleolus, and the sheath of the external annular ligament. Afterwards the tendon is continued in a separate sheath, below that of the peroneus brevis, along the side of the os calcis to the groove in the outer border of the cuboid bone, by which it enters the sole of the foot. Its position in the foot, and its insertion into the tarsal and the metatarsal bones, are described in page 727. In the leg the muscle is immediately

insertion  
into  
bones of  
the foot.

Position  
in the  
leg.

beneath the fascia, and lies on the peroneus brevis. Beneath its annular ligament it is placed over the middle piece of the external lateral ligament of the ankle, with the peroneus brevis, and surrounded by a single synovial membrane common to both. The extensor longus digitorum and the soleus muscles are fixed to the fibula laterally with respect to it, one being on each side.

Pero-  
neus brevis  
is attach-  
ed to  
fibula.

The PERONEUS BREVIS reaches the outer side of the foot, and is connected with the metatarsal bone of the little toe. It is smaller than the preceding muscle, and inferior to it in position. The muscle arises from the outer surface of the shaft of the fibula for about the two lower thirds, and from the intermuscular septa. Its tendon passes, with that of the peroneus longus, beneath the external annular ligament, and is placed next the fibula as it turns below this bone. Escaped from the ligament, the tendon enters a distinct fibrous sheath, which conducts it along the tarsus to its insertion into the base of the metatarsal bone of the little

and bone  
of the



toe. In the leg the muscle is beneath the peroneus longus, little toe; except in front. On the outer side of the os calcis it is contained in a sheath above the tendon of the former muscle; connections. and each sheath is lined by a prolongation from the common synovial membrane behind the outer ankle.

## SECTION VII.

### LIGAMENTS OF THE KNEE, ANKLE, AND FOOT.

*Directions.*—The student may now examine the remaining articulations of the limb, and may take first the knee-joint, unless this has become dry; in that case the ankle-joint and the ligaments of the foot may be dissected whilst the other is being moistened. Examine first the knee-joint.

*Dissection.*—For the dissection of the ligaments of each articulation, it is sufficient to detach the muscles and tendons from around it, and to remove the cellular or fibrous structure that may obscure or conceal the ligamentous bands. Dissection to see

In the knee-joint a kind of capsule is to be defined around the articular surfaces of the bones; and there are four other ligaments, anterior and posterior, internal and external, which are thickened bands at their respective parts of the articulation. Some tendons, namely, those of the biceps, popliteus, adductor magnus, and semimembranosus, are to be followed to their insertion, and a part of each is to be left. a capsule and the external ligaments.

THE ARTICULATION OF THE KNEE.—The knee is the largest hinge joint in the body, and is formed by the contiguous ends of the tibia and femur with the patella. The articular surfaces of the bones are covered with cartilage, and are maintained in apposition by the following ligaments:— Bones in the knee-joint.

A *capsule* surrounds the ends of the bones, and fills the intervals between the stronger special ligaments. The fascia lata is closely united with it, and in front it receives accessory fibres from the vasti and crureus, and from the biceps and sartorius; and, behind, from the tendon of the semimembranosus. It is connected with the interarticular cartilages, and the tendon of the popliteus muscle perforates it. Capsule only an imperfect covering.

**External lateral ligament is small.** *a.* The *external lateral ligament* is round and cord-like ; it is attached to the outer condyle of the femur below the tendon of the gastrocnemius, and descends vertically between two pieces of the tendon of the biceps to the outer part of the head of the fibula. A second fasciculus, *short external lateral ligament* is sometimes found behind the other. Beneath the ligament are the tendon of the popliteus, and the lower external articular vessels and nerve.

**Tendon of the biceps is divided.** The *tendon* of the *biceps* is inserted into the upper part of the head of the fibula by two processes, and from one of these there is a prolongation to the head of the tibia. The external lateral ligament passes between the pieces into which the tendon splits.

**Tendon of the popliteus is attached to outer condyle ;** The *tendon* of the *popliteus* may be followed to the femur by dividing the external lateral and capsular ligaments. It arises from the fore part of the oblong depression on the outer surface of the external condyle of the femur ; and, in its course to the outside of the joint, it crosses the external semilunar cartilage and the upper tibio-peroneal articulation. When the joint is bent, the tendon lies in the hollow on the condyle.

**adductor magnus to the inner.** The *tendon* of the *adductor magnus* is inserted into a tubercle on the inner surface of the internal condyle above the attachment of the internal lateral ligament.

**Internal lateral ligament ; attachments ;** *b.* The *internal lateral ligament* is scarcely distinguishable from the capsule at its attachment to the condyle of the femur ; but it becomes thicker inferiorly, and is fixed to the inner surface and the posterior border of the tibia nearly as low as the popliteus muscle. The tendons of the sartorius, gracilis, and semitendinosus muscles lie over the ligament ; and the tendon of the semimembranosus, and the lower internal articular vessels are beneath it : to the posterior edge some fibres of the tendon of the semimembranosus are added.

**is joined by semimembranosus.** The *tendon* of the *semimembranosus* muscle is to be followed beneath the internal lateral ligament. It is inserted beneath the ligament into an impression at the hinder part of the inner tuberosity of the head of the tibia, and sends some fibres to that band ; it gives also one membranous prolongation to join the fascia covering the popliteus muscle, and another to the posterior ligament of the knee-joint.

**Insertion of the semimembranosus.**

c. The *posterior ligament* (ligament of Winslow) is formed in great part by the fibres from the tendon of the semimembranosus, which are directed across the joint to the outer condyle, but a deeper set of fibres is continuous with the general capsule. Numerous apertures exist in it for the passage of vessels and nerves to the interior of the articulation. .

Posterior ligament.

Two sets of fibres

d. The *anterior ligament* (ligamentum patellæ) or the tendon of insertion of the extensor muscles of the leg, is about three inches long, and is narrower in the middle than at the ends. Superiorly, it is attached to the lower part of the patella and the depression on the inner surface; and, inferiorly, it is inserted into the tubercle of the head of the tibia, and an inch of the bone below it. The expansion of the vasti covers it; and a bursa intervenes between it and the tubercle of the tibia (see p. 770.).

Anterior ligament, or

tendon of the extensors.

*Dissection.*—To see the reflections of the synovial membrane raise the knee on blocks, and open the joint by an incision along each side from the front to the back. When the anterior part of the capsule with the patella is thrown down, a fold (mucous ligament) will be seen extending from the end of the femur to the front of the joint below the patella. On each side of the patella is a similar fold (alar ligament), containing some fat.

Open the knee-joint,

The limb is afterwards to be taken from this position, and part of the posterior ligament is to be removed, to lay bare the crucial ligaments at the back of the joint; but the limb is to be replaced in the former position before the structures are learnt.

and dissect crucial ligaments.

The *synovial membrane* lines the interior of the capsule, and is continued to the articular ends of the bones. Besides covering the capsule, it invests the interarticular cartilages, and sends a pouch between the tendon of the popliteus and the external cartilage and the head of the tibia: it is likewise reflected over the strong crucial ligaments at the back of the joint. On the front of the femur the sac of the membrane extends two inches above the articular surface. In the centre of the joint is a fold (mucous ligament) which contains a small vessel and some cellular tissue, and extends from the interval between the condyles to the fat below the patella. On each side of the patella is another fold (alar ligament),

Synovial membrane

extends above articular surfaces; is thrown into folds named mucous

and alar  
liga-  
ments.

occasioned by the fat at this spot, which is continuous with the former below the patella.

Dissect  
internal  
liga-  
ments.

*Dissection.*—The ligamentous structures within the capsule will be brought into view, whilst the limb is still in the same position, by detaching the patella and its ligament, and clearing away the fat that is behind it; but in this step the student must be careful of a small transverse band that connects anteriorly the interarticular cartilages. The remains of the capsule and the synovial membrane are finally to be cleared away from both the crucial ligaments and the interarticular cartilages.

Other li-  
gaments  
within  
the cap-  
sule.

*Ligaments within the capsule.*—The remaining ligamentous structures, although within the capsule, are external to the sac of the synovial membrane which is reflected over them: they consist of the crucial ligaments in the middle line: of two flat plates of fibro-cartilage, the interarticular or semi-lunar, on the head of the tibia; and of the transverse ligament between the fore part of the last.

Two  
crucial  
liga-  
ments.

The *crucial ligaments* are two strong fibrous processes, which intervene between the ends of the tibia and femur, and chiefly maintain those bones in contact. They cross one another somewhat like the legs of the letter X, from which circumstance they have received their name. One is anterior to the other in position at the attachment to the tibia.

Anterior  
is ob-  
lique;  
its at-  
tach-  
ments;

*a.* The *anterior* ligament is oblique in its direction, and is smaller than the posterior. Inferiorly it is attached to the inner lip of the hollow in front of the spine of the tibia, close to the inner articular surface; and superiorly it is inserted into the back part of the outer condyle of the femur, on the inner surface, and slightly into the interval between the condyles.

posterior  
is verti-  
cal.

*b.* The *posterior* ligament is almost vertical between the bones at the back of the joint. By the lower end it is fixed to the back of the depression behind the spine of the tibia, at the margin of the bone; and by the upper extremity it is inserted into the fore part of the hollow between the condyles of the femur, and into the contiguous surface of the inner condyle.

Their  
use in  
flexion

The use of these ligaments in the movements of the joint, after the other ligaments have been cut through, should be



studied. When the joint is bent the posterior ligament is stretched, and when it is straightened the anterior band is made tense. and extension.

In rotation inwards of the tibia the ligaments are crossed tightly, and the movement is arrested by the anterior fasciculus; but in rotation outwards the ligaments untwist, becoming almost parallel, and that bone may be turned back foremost. In rotation.

As long as both ligaments are whole the femur cannot be dislodged from the tibia. If the anterior be cut the femur can be displaced backwards; but if the posterior is divided, whilst the other remains entire, the same bone can be brought in front of the tibia. In keeping the bones in a line.

Since the ligaments act in the manner above stated in keeping the articular surfaces one on another, both will be called into play in extreme flexion and extension. For in great flexion the anterior will be stretched with the posterior crucial, because there is an attempt to separate the articular surfaces backwards at the same time. So in great extension, the posterior comes into action after the anterior ligament, to prevent the femur being carried forwards. In extreme flexion and extension.

The *interarticular* or *semilunar cartilages* are two fibro-cartilaginous plates, which partly cover the articular surface of the tibia. They are thickest at the outer margin, where they are united by fibres to the capsule; and are hollowed on the upper surface, so as to assist in giving depth to the fossæ for the reception of the condyles of the femur. At their attachments to the bone they are coarsely fibrous, like the crucial ligament, and become cartilaginous only where they lie between the articular surfaces. The synovial membrane is reflected over them. Semilunar cartilages are two.

*a.* The *internal* cartilage is semicircular in form, and is a segment of a larger circle than the external. In front it is attached by a pointed part to an impression close in front of the inner articular surface of the tibia, and in a line with the anterior margin of the head of that bone. At the back, where it is much wider, it is fixed to the inner lip of the hollow behind the spine of the tibia, between the attachment of the other cartilage and the posterior crucial ligament. Internal is semicircular.

*b.* The *external* cartilage is nearly circular in form, and is connected to the bone within the points of attachment of External, nearly

circular  
in form,

its fellow. Its anterior part is fixed to the bottom of the depression in front of the spine of the tibia, and close to that point of bone; and its posterior extremity is inserted into the middle of the spine, between the two osseous points. From the posterior part of this disc a ligamentous fasciculus ascends to the inner condyle of the femur, to be inserted before or behind the posterior crucial ligament. This fibro-cartilage is less closely united to the capsule than the internal, for the tendon of the popliteus muscle separates it behind from that membrane.

has a  
band of  
liga-  
ment.

Trans-  
verse li-  
gament.

The *transverse ligament* is a narrow band of fibres between the semilunar cartilages at the front of the joint. Sometimes it is scarcely perceptible.

Articu-  
lar end  
of the  
femur,

*Articular surface of the bones.*—The lower end of the femur presents on each side a large convex condyle, and between them a slightly hollowed part; of the two, the articular surface on the external condyle is the largest and extends highest. Each condyloid half of the bone has the following differences in its surface: altogether in front is a trochlea or pulley-like surface formed by both; at the posterior part each is rounded and convex, but the inner one most so; whilst the intervening part of each is flattened.

tibia,

On the head of the tibia are two articular surfaces, but the inner one is deepest, and has the greatest extent.

and pa-  
tella.

The surface of the patella is divided into two parts, but unequally, by a vertical ridge, so that the outer, which corresponds to the wider face on the external condyle of the femur, is the largest in size.

Articu-  
lation  
of tibia  
and fibu-  
la.

PERONEO TIBIAL ARTICULATIONS. — The tibia and fibula are united by ligamentous bands at the ends, where they touch, and by an interosseous ligament between the shafts of the bones. The surfaces in contact are tipped with cartilage, and a synovial membrane is present in the joint.

Dissec-  
tion of  
the liga-  
ments.

*Dissection.* — The muscles are to be taken away from the front and the back of the interosseous ligament; and the cellular membrane is to be removed from a small band in front of, and behind both the upper and lower articulations between the tibia and fibula. After the examination of the ankle-joint, a strong interosseous ligament may be seen at the lower part of the leg by forcibly tearing the bones one from another.

*a.* The *upper articulation*, like the lower, is almost im-<sup>Upper articulation,</sup>movable, and therefore the structures between the ends of the bones are slight and simple. Only two small bands, anterior and posterior, are present here.

The *anterior ligament* extends before the joint from the<sup>by anterior</sup> outer tuberosity of the tibia, to the head of the fibula. The *posterior ligament*, thinner than the anterior, is attached to<sup>and posterior band.</sup> corresponding parts of the bones behind the joint, and is covered by the tendon of the popliteus muscle. A *synovial membrane* lines the articulation, and projects upwards so as to touch that of the knee-joint.

*b.* The *lower articulation* is continuous with the ankle-<sup>Lower articulation has</sup> joint, for the same synovial membrane serves for the two. Besides an anterior and a posterior band, there is an inferior ligament between the lower ends of the bones.

The *anterior ligament* reaches obliquely from the lower<sup>anterior,</sup> end of the tibia to that of the fibula; and the *posterior* has<sup>posterior,</sup> attachments behind the joint, similar to those of the band in front. The *inferior ligament* is continuous with the fibres<sup>and inferior ligament.</sup> of the posterior, but is stronger than it. It is fixed on the one side to the end of the fibula, and on the other along the posterior edge of the articular surface of the tibia, so as to assist in deepening the hollow into which the astragalus is received.

The *interosseous ligament* is an aponeurotic partition be-<sup>Interosseous ligament between the bones,</sup> tween the muscles on the front and the back of the leg. Its fibres are for the most part directed downwards from the outer border of the tibia to the ridge on the anterior or inner surface of the fibula; but some few cross in the opposite direction. Both superiorly and inferiorly is an aperture which transmits vessels, viz. the anterior tibial at the one spot, and the anterior peroneal at the other. Some strong irregular bundles of fibres, which constitute the *inferior interosseous ligament*,<sup>inferior ligament.</sup> extend between the bones below the aperture for the anterior peroneal artery; these take different directions, like the fibres of the rest of the interosseous membrane.

ARTICULATION OF THE ANKLE. — Like the knee, the ankle<sup>Bones of the ankle-joint.</sup> is a ginglymoid or hinge joint. In this instance the upper surface of the astragalus is received into an arch formed by the lower ends of the tibia and fibula, and the four ligaments

belonging to this kind of articulation connect together the bones.

Dissec-  
tion of  
the an-  
kle-joint,

*Dissection.*—To make the dissection required for the ligaments of the ankle-joint, the cellular membrane and vessels must be removed from the front and back of that articulation. For the purpose of defining the lateral ligaments, the limb must be placed first on one side and then on the other: the internal ligament is wide and strong, and is beneath the tendon of the tibialis posticus; the external is divided into three separate pieces, and to find these the peronei muscles, and the remains of the annular ligament below the outer malleolus should be taken away.

Anterior  
ligament  
is thin  
and im-  
perfect.

The *anterior* or tibio-tarsal *ligament* is a thin fibrous membrane, which is attached to the tibia close to the articular surface, and to the upper part of the astragalus near the articulation with the scaphoid bone. The ligament is not usually a continuous membrane, for in it are some cellular intervals and apertures for vessels. On the sides it joins the lateral ligaments.

Poste-  
rior liga-  
ment.

The *posterior ligament* is formed chiefly of transverse fibres, which seem to be continuous with the posterior piece of the external lateral ligament. It is inserted into the tibia and the astragalus, close to the articular surfaces.

Internal  
or del-  
toid;  
attach-  
ments.

The *internal lateral* or deltoid *ligament* is attached by its upper or pointed part to the inner malleolus, and by its base to the astragalus, the os calcis, and the scaphoid bone. From its upper attachment the fibres radiate to their insertion below in this manner;—the posterior are directed to the hinder part of the inner surface of the astragalus; the middle pass vertically to the side of the sustentaculum tali of the os calcis; and the anterior which are thin and oblique, join the inferior calcaneo-scaphoid ligament, and the inner side of the scaphoid bone. The tendons of the tibialis posticus and flexor longus digitorum are in contact with this ligament.

External  
has three  
parts:

The *external lateral ligament* consists of three separate pieces, anterior, middle, and posterior: two of these (anterior and posterior) are attached to the astragalus, and the other to the os calcis. The *anterior* piece is a short flat band, which is directed from the fore part of the malleolus to the astragalus, in front of the lateral articular surface. The *middle* portion is round and cord-like, and descends from the

anterior,

middle,



tip of the malleolus to the outer surface of the os calcis, about the middle. The *posterior* part is the strongest, and is almost horizontal in direction; it is connected externally to the pit on the under surface of the malleolus, and is inserted into the posterior surface of the astragalus, extending to the groove for the flexor proprius pollicis tendon. The posterior and middle fasciculi are in contact with the peronei muscles. The middle part is altogether removed from the synovial membrane of the ankle-joint; and both it and the under surface of the posterior piece are in contact with the synovial membrane between the astragalus and the os calcis.

and posterior.

Connections.

*Dissection.*—Dividing the ligaments of the ankle-joint, separate the astragalus from the bones of the leg, to see the osseous surfaces entering into the joint.

Open the ankle-joint.

*Articular surfaces.*—On the tibia there are two articular faces, one of which corresponds to the end of its shaft, and the other to the malleolus; but on the fibula only the surface of the malleolus, that is turned to the astragalus, is tipped with cartilage. The astragalus has a central articular surface, that touches the end of the tibia; and on the sides are similar articular impressions that are in contact with the malleoli, but the outer one is the largest.

Surfaces of the bones in the joint.

The *synovial membrane* of the joint lines the capsule, and sends a process upwards to the lower peroneo-tibial articulation.

Synovial sac.

ARTICULATIONS OF THE ASTRAGALUS AND OS CALCIS.—These two chief bones of the tarsus are united to one another, as well as to the bones in front of them, by separate articulations.

Articulations of the two chief bones.

*Dissection.*—All the rest of the joints of the foot will be demonstrated by removing from both the dorsum and the sole the parts that have been already examined, and then cleaning the ligaments. Between the different tarsal bones bands of ligament extend, which will be defined by removing the cellular membrane from the intervals between them.

Dissection for the joints of the tarsus.

*a. The astragalus with the os calcis.*—These bones are kept together by a strong interosseous ligament; and there is also a thin band both on the outer side and behind.

Astragalus and os calcis,

The *posterior ligament* consists of a few fibres between the bones, where they are grooved by the tendon of the flexor pollicis; and the *external ligament* is connected to the

posterior, external, and

interosseous ligament.

sides of the astragalus and os calcis, near the middle piece of the external lateral ligament of the ankle-joint. The *interosseous ligament* consists of strong vertical and oblique fibres, that are attached above and below to the depressions on the contiguous surfaces of the two bones. This band extends across the bones, and its depth is greatest at the outer side. The astragalus will be subsequently removed, and then the bones will be seen to have articular surfaces and synovial sacs. There are two *articular surfaces* where the bones touch, viz. behind the ligament, and in front of it. Two *synovial membranes* exist between the bones, one for each articulation; and the one in front of the interosseous ligament is continued between the head of the astragalus and the scaphoid bone.

Articular surfaces and synovial membranes.

Astragalus and scaphoid bone.

*b. The astragalus with the scaphoid bone.*—The large head of the astragalus is received into the hollow of the scaphoid bone, and is united to it only by a dorsal ligament; for the place of a plantar ligament is supplied by a strong band between the os calcis and the scaphoid bone, which will be presently noticed.

Dorsal ligament.

The *dorsal* or *astragalo-scaphoid ligament* is attached to the astragalus close to the articulation, and to the dorsal surface of the scaphoid bone: its attachments will be better seen when it is cut through. The *synovial membrane* of the joint is the same as that for the articulation between the astragalus and the anterior part of the os calcis.

Synovial membrane.

Os calcis and scaphoid, by

*c. The os calcis with the scaphoid bone.*—These bones are not in contact, but ligamentous bands extend between them both below, and on the outer side of the head of the astragalus, and thus make more perfect the socket for the reception of the fore part of the last bone.

inferior and

The *inferior ligament* (calcaneo-scaphoid) will be defined in the sole of the foot by removing some fibro-cartilaginous substance from it; and its upper surface, together with the other ligament, will be brought into view by sawing off the part of the astragalus that is in front of the interosseous ligament to the os calcis. It is attached by one extremity to the anterior part of the os calcis, and by the other, to a groove on the under surface of the scaphoid bone. The tendon of the tibialis posticus is beneath the ligament in the sole of the foot, and on it the head of the astragalus rests.

The *external calcaneo scaphoid* is an interosseous ligament, and is outside the head of the astragalus; it is about half an inch deep. Behind, it is fixed to the os calcis, between the articular surfaces for the cuboid bone and the astragalus; and in front it is attached to the outer side of the os scaphoides. These ligaments enter into the articulation of the astragalus with the scaphoid bone, and are lined by the same synovial membrane.

external  
liga-  
ments  
that

enter  
into as-  
tragalo-  
scaphoid  
articula-  
tion.

d. *The os calcis with the cuboid bone.*—The ligaments in this articulation are plantar and dorsal, the former being much the strongest; and there is also an internal or interosseous band.

Os calcis  
and cu-  
boid  
bone, by

The *dorsal ligament* (superior calcaneo-cuboid) is a thin fasciculus of fibres, which is attached to the upper surfaces of the contiguous ends of the os calcis and the cuboid bone, and is divided into one or two parts. At the inner side of the os cuboides is another rather strong internal or interosseous band from the os calcis. The *inferior calcaneo-cuboid ligament* in the sole of the foot is the strongest, and is divided into a superficial and a deep part:—The superficial portion (*ligamentum longum plantæ*) is attached to the under surface of the os calcis, and its fibres pass forwards to be connected to the ridge on the under part of the cuboid bone; whilst some are prolonged over the tendon of the peroneus longus muscle, assisting to form its sheath, and are attached to the tarsal ends of the third and fourth metatarsal bones. The deep piece of the ligament will be seen, on division of the superficial, to extend from the eminence on the fore part of the under surface of the os calcis, to the portion of the cuboid bone behind the ridge. A single synovial membrane belongs to the articulation.

dorsal

and infe-  
rior li-  
gament.

The last  
is strong-  
est, and  
divided  
into two  
parts.

Synovial  
sac.

*Dissection.*—The interosseous ligament uniting the astragalus and the os calcis is now to be cut through to demonstrate the articular surfaces, the synovial sacs, and the attachment of the ligament.

Dissec-  
tion.

ARTICULATIONS OF THE SCAPHOID BONE.—The scaphoid bone articulates in front with the three cuneiform bones, and laterally with the os cuboides, by dorsal and plantar bands.

Union  
of the  
scaphoid  
bone

a. In the articulation with the cuneiform bones there are three small dorsal ligaments, one to each bone, but the innermost is the strongest. The place of plantar bands is sup-

to the  
cunei-  
form

plied by processes of the tendon of the *tibialis posticus*. A *synovial membrane* lines the articulation, and sends forwards prolongations between the cuneiform bones.

and the  
cuboid  
bone.

*b.* In the *articulation* with the *os cuboides* there is a *dorsal* oblique band of fibres; a *plantar* transverse band, which is concealed by the tendon of the *tibialis posticus*; and a strong *interosseous* ligament between the contiguous surfaces of the bones. At the points of contact of the scaphoid and cuboid bones the surfaces are tipped with cartilage, and furnished with a prolongation from the common *synovial membrane* of the tarsus.

Union  
of the  
cunei-  
form  
bones

ARTICULATIONS OF THE CUNEIFORM BONES.—These bones are united to one another by cross bands; and the external one articulates with the *os cuboides* after a similar manner.

one with  
another,

*a.* The three *cuneiform bones* are connected together by short transverse *dorsal* bands between the upper surfaces. Similar *plantar* ligaments are wanting, except between the two innermost. There are also *interosseous* ligaments between the contiguous surfaces of the bones.

and with  
the  
cuboid  
bone.

*b.* Where the *external cuneiform* touches the *cuboid bone* the surfaces are covered with cartilage, and furnished with a prolongation of the common tarsal *synovial membrane*. A *dorsal* ligament passes transversely between the two, and a *plantar* ligament takes a similar direction. Between the bones there is also an *interosseous* ligament.

Synovial  
sac.

The *synovial membrane* of the articulations of the cuneiform bones is common to many of the bones of the tarsus. Placed between the scaphoid and the three cuneiform bones, it sends a prolongation forwards between the two inner cuneiforms to the second and third metatarsal bones, and another outwards to the articulations of the scaphoid and the external cuneiform with the cuboid bone.

Union  
of the  
meta-  
tarsus,  
by

ARTICULATION OF THE METATARSAL BONES.—The bases of the metatarsal bones, except the first, are connected together by dorsal, plantar, and interosseous ligaments; and where the contiguous parts touch they are covered with cartilage, and have part of a *synovial sac*.

dorsal,

The *dorsal ligaments* are small transverse bands that pass from the base of one metatarsal bone to that of the next, on the upper surface, in the four outer toes. The *plantar* ligaments are similar to the dorsal, between the same bones.

plantar,



The *interosseous* ligaments are short, transverse fibres between the rough lateral surfaces of the four outer bones, and may be afterwards seen by tearing these asunder.

and interosseous ligaments.

*Lateral union.*—The four outer bones touch one another laterally, and the second lies against the internal cuneiform. At those spots they are covered with cartilage, and provided with synovial membrane, that is derived from the sacs serving for the articulation of the metatarsal with the tarsal bones.

Lateral union.

Synovial sacs.

The metatarsal bone of the great toe, like that of the thumb, is not united to the others by any intervening bands : it has its own articulation with the internal cuneiform bone.

Articulation of great toe.

The digital ends of all the metatarsal bones are further united by the *transverse metatarsal ligament* ; this has been described in page 725.

Anterior ligament.

ARTICULATIONS OF THE TARSAL AND METATARSAL BONES. — The last row of the tarsus articulates with the metatarsus in the following manner ; the three cuneiform with the three inner metatarsal, and the cuboid with the two outer metatarsal bones. The bones are tipped with cartilage where they are in contact, and have, moreover, dorsal, plantar, and lateral ligaments.

Articulation of the tarsus and metatarsus.

*a.* The *dorsal ligaments* are thin bands of fibres, that are either longitudinal or oblique, as they extend from the tarsal to the metatarsal bones. Each metatarsal bone has one, except that of the second toe, to which there are three : — the first has its band from the inner cuneiform bone ; the second its three bands from the cuneiform bones, one from each ; the third has a ligament from the external cuneiform ; and the fourth and fifth have a fasciculus to each from the os cuboides.

Dorsal ligaments.

*b.* The *plantar ligaments* are mostly longitudinal ; there is one from each cuneiform to its corresponding metatarsal bone, but between the cuboid and the remaining metatarsal bones there are only some scattered fibres. Oblique plantar ligaments between the same bones are also present in the sole of the foot : for instance, a superficial fasciculus of fibres extends from the front of the internal cuneiform to the second and third metatarsal bones ; and from the external cuneiform there is a superficial band to the metatarsal bone of the little toe.

Plantar are longitudinal or oblique.

Longitudinal interosseous ligaments.

c. The *lateral ligaments* are longitudinal; they lie deeply between the bones, and are connected with the second and third metatarsals: they will be better seen by partly cutting the transverse bands joining the bases of the metatarsals. The bone of the second toe has two, one on each side;—the inner being strong and attached to the internal cuneiform, and the outer to the middle or the outer cuneiform bone. The bone of the third toe is also provided with two lateral bands: of these, the outer is fixed into the external cuneiform, and the inner into the middle cuneiform bone.\*

Line of the articulation across the foot.

*Line of the articulation.*—The line of the articulations between the tarsus and metatarsus is zig-zag, in consequence of the unequal lengths of the cuneiform bones. To open the articulations the knife should be carried obliquely forwards from the tuberosity of the fifth to the base of the second metatarsal bone; then about two lines further back for the union of the second metatarsal with the middle cuneiform; and, finally, half an inch in front of this last articulation for the joint of the internal cuneiform with the first metatarsal bone.

Three synovial membranes.

The *synovial membranes* in the articulation are three in number. There is one between the internal cuneiform and its metatarsal bone. A second is between the cuboid and the two outer metatarsals, and serves for the adjacent lateral articular surfaces of these bones. The third is placed in the articulation between the middle and the external cuneiform with their corresponding (second and third) metatarsal bones, and is an offset of the common synovial membrane that belongs to the articulation of the scaphoid with the cuneiform bones (p. 748.): prolongations from it are furnished to the lateral articular parts of the second, third, and fourth (inner side) metatarsals.

Separate bones for interosseous ligaments.

*Dissection.*—All the superficial ligaments having been taken away, the cuneiform bones may be forcibly separated from one another and from the os cuboides; the latter from the os scaphoides; and the bases of the metatarsal bones from one another to see the interosseous ligaments between them: the dissector will sometimes find the bones tear sooner than the ligaments.

\* The ligaments inserted into the contiguous surfaces of the middle and external cuneiform bones, may occasionally be wanting.

ARTICULATION OF THE METATARSUS WITH THE PHALANGES. — These are ball and socket joints, in which the head of the metatarsal bone is received into the cup-shaped cavity of the phalanx. Union of metatarsus and phalanges, by

Each articulation has two *lateral* and an *inferior ligament*, as in the hand, and the joint is further strengthened above by an expansion derived from the tendon of the short extensor of the toes. A distinct *synovial membrane* exists in each. In the articulation of the great toe there are two sesamoid bones, which are connected with the inferior and lateral ligaments. two lateral and inferior ligaments. Synovial sac.

All these structures are better seen in the hand, where they are more distinct; and their anatomy is more fully described in the dissection of that part. See page 332. See the hand.

ARTICULATIONS OF THE PHALANGES. — There are two phalangeal joints to each toe, except to the first. The same ligaments are found in these as in the metatarso-phalangeal joints, viz., two *lateral* and an *inferior*. The joint between the two last phalanges is least distinct, and oftentimes the small bones are connected together by osseous material. These ligaments receive a more particular notice in the dissection of the hand (p. 333.). Union of the phalanges same as before described in the hand.

TABLE OF THE ARTERIES OF THE LOWER LIMB.

The FEMORAL ARTERY gives off	External pudic - } Superior			
	superficial epigastric - } inferior.			
	superficial circumflex iliac.			
	Profunda	External circumflex	-	{ Ascending descending transverse.
		internal circumflex	-	{ Muscular articular ascending transverse } final branches.
		first perforating		
		second perforating	-	nutritious.
		third perforating		
		terminal branch.		
	Muscular			
	Anastomotic	-	{ Superficial deep branch.	
	Popliteal	Muscular upper internal upper external articular lower internal lower external articular azygos articular sural.		
		Anterior tibial	-	{ Recurrent cutaneous muscular internal malleolar external malleolar articular tarsal
			-	{ metatarsal
			-	{ three inter- osseous.
			-	{ first interosseous communicating to deep arch
			-	{ digital
			-	{ To great toe and half the next.
		Posterior tibial	-	{ peroneal
			-	{ Muscular nutritious to fibula anterior peroneal.
			-	{ nutritious to tibia communicating to peroneal
			-	{ articular
-			{ internal plantar	
-			{ external plantar	
			{ Muscular	
			{ plantar arch	
		{ Muscular posterior perforating digital, for three toes and a half anterior perforating.		

\* The branches of the internal iliac artery that end in the limb, will be found in the table of the arteries of the abdomen.



TABLE OF THE VEINS OF THE LOWER LIMB.

The FEMORAL VEIN, continued from the popliteal, receives	Popliteal	-	-	Posterior tibial	-	-	external plantar	{	muscular	{	Posterior perforating digital from three toes and a half. anterior perforating.				
									plantar arch						
									internal plantar articular communicating to saphenous nutritious						
									peroneal			-	-	{	Anterior peroneal muscular nutritious.
	Anterior tibial	-	-	-	-	-	communicating to deep arch	{	Digital from great toe and half the next.						
							interosseous								
							metatarsal				{	Three interosseous.			
	External saphenous	-	-	-	-	-	tarsal malleolar communicating to saphenous muscular recurrent	{							
	Anastomotic	-	-	-	-	-	Branch from dorsal arch of foot plantar veins from outer side of os calcis cutaneous in the leg.	{							
	Profunda	-	-	-	-	-	Terminal branch first perforating second perforating third perforating	{	Nutritious.						
External circumflex							{				Ascending transverse descending.				
Internal circumflex							{				Muscular articular.				
Internal saphenous	-	-	-	-	-	Branch from dorsal arch of the foot plantar veins about os calcis communicating with posterior and anterior tibial	{								
Internal saphenous	-	-	-	-	-	communicating with deep veins of thigh cutaneous from outer and inner parts of thigh external pudic superficial epigastric superficial circumflex iliac.	{								

TABLE OF THE NERVES OF THE LOWER LIMB.

Nerves of the Lumbar Plexus in the Limb.	1. External cutaneous	Posterior and anterior branches.	
	2. Obturator	accessory - to obturator externus to articulation	{ To obturator trunk to pectineus to hip-joint.
		superficial division - deep division -	{ Muscular - to plexus in the thigh To adductor brevis and magnus articular.
	3. Anterior crural	Superficial portion - deep part -	{ To gracilis to adductor longus. Muscular - middle cutaneous internal cutaneous - Anterior and inner branches. To rectus to vastus externus - articular. to vastus internus - articular. and crureus } Muscular - internal saphenous - Branch to plexus over patella to leg and foot.
	4. Branch of genito-crural	To integuments.	
Nerves of the Sacral Plexus in the Limb.	1. Small sciatic	Inferior gluteal inferior pudendal cutaneous to gluteal region, thigh, and leg.	
	2. Great sciatic	Articular to hip to hamstrings.	
		external popliteal - internal popliteal -	{ Articular cutaneous peroneal communicating recurrent articular musculo-cutaneous - anterior tibial - posterior tibial - Articular muscular short saphenous. Muscular to flexors internal plantar { Cutaneous of the sole muscular four digital communicating branch articular to the toes. external plantar { Superficial part - Muscular two digital articular deep part - Muscular articular.
	3. To quadratus and gemelli	articular.	
	Superior gluteal	To glutei to tensor vaginæ femoris.	

## CHAPTER X.

## DISSECTION OF THE EYE.

THE eyeball is the organ of vision. It is lodged in the orbit, and is supported in this hollow on a mass of fat; it is surrounded by muscles which impart to it its several movements. Two lids or shields protect the eyeball from external injury, and moderate the quantity of light admitted into the interior; and the anterior or exposed surface is covered by a mucous membrane (conjunctiva).

Situation  
of the  
eye-ball.

Parts "  
around  
and in  
front of  
it.

*Directions.*—In the absence of specimens of the human eye, the structure must be learnt on that of some large animal, as the ox for example. Let the student, therefore, procure half a dozen or more eyes of the ox for the purpose of dissection. One or two small basins will be needed, and in the bottom of one of them, or of a deep plate, some melted wax or tallow should be run.

The dis-  
section  
to be  
made on  
the eye  
of the  
ox.

*Dissection.*—To see the general form of the ball of the eye, and the outer surface of the external coat, the attachment of the different muscles should be taken away, and the loose mucous membrane should be removed from around the anterior part.

Detach  
the mus-  
cles.

The *ball of the eye* is roundish in form, and consists of two parts which differ greatly in appearance, viz. an opaque or posterior, forming four-fifths of the whole, and a smaller transparent portion (cornea) in front; these two parts are segments of different-sized spheres, and the anterior belongs to the smaller one. To the back of the globe the optic nerve is attached, rather to the inner side of the axis of the ball; and around it the nutritive vessels and the nerves are disposed. The antero-posterior diameter of the ball amounts to about an inch, and exceeds the transverse by about a line.

Form of  
the ball.

Position  
of optic  
nerve.

Dia-  
me-  
ter.

The organ of vision is composed of certain parts essential to the function, and of others requisite for protection and support. Its sentient constituent is a fine expansion of the

Outline  
of the  
elements  
of the  
organ of  
vision.

optic nerve (retina). Within the nervous expansion are central transparent parts to bring the rays of light to a focus on it; and in front of these is a moveable curtain (iris) to regulate the formation of the image in the interior. To defend such delicate structures, certain denser strata or coats are arranged around it; and to absorb the superabundant rays of light entering the eyeball, one of them is covered by a layer of pigment cells.

Number  
of coats

and cen-  
tral  
parts.

The coats of the eyeball, forming three strata, are arranged one within another, and are named sclerotic, choroid, and retina. The transparent media in the interior are likewise three, viz. the lens, the aqueous humor, and the vitreous body.

*Dissection.*—To obtain a general idea of the structures to be dissected, the student may destroy one eyeball for that purpose by cutting through it circularly: he will then be able to recognise generally the arrangement of the parts mentioned above, and their strength and appearance; and will be better able to follow the directions that are afterwards given.

Sclerotic  
coat is  
fibrous.

The SCLEROTIC COAT (cornea opaca) is the most external stratum of the eyeball, and forms a firm, whitish, and opaque covering, which supports the more delicate structures within.

Dissec-  
tion to  
see the  
interior.

*Dissection.*—To examine the inner and outer surfaces of this coat, and the cornea, it will be necessary to cut circularly through the sclerotic or outer coat, with a blunt-pointed scissors, close to the cornea; and then to separate the cornea from the front of the eyeball, by destroying a structure that fixes it slightly; in raising the cornea, the student may observe the aqueous fluid escape from the containing chamber. Lastly the other structures may be removed from the interior of the sclerotic covering; and the central parts of the ball may be set aside for subsequent use.

Form  
and ex-  
tent.

Aper-  
tures  
behind

The *sclerotic tunic* of the eye is bell-shaped, and extends from the entrance of the optic nerve to the margin of the cornea, forming about four-fifths of the ball. At its posterior part and a little to the inner side of the centre (one tenth of an inch), the optic nerve is transmitted through an aperture in it: this opening decreases in size from without inwards, and is cribriform when the nerve is drawn out—the lattice-like condition being due to the union with its margin



of the bundles of fibrous tissue between the funiculi of the nerve. Other smaller apertures for the passage of the nutritive vessels and nerves are situate around that for the optic nerve. In front is the large rounded hole into which the cornea is received: it measures about half an inch transversely, and rather less from above down. On the outer surface this coat is smooth, except where the muscles are attached; but on the inner aspect it is covered with a flocculent cellular layer, and with the ends of ruptured vessels and nerves, and is of a dark colour. The sclerotic covering is thickest at the back of the eyeball, but it becomes thinner and whiter towards the cornea, where it is visible as the "white of the eye;" but where it joins the cornea it becomes again somewhat thickened.

and in front.

Outer and inner surface.

Thick-ness.

*Structure.*—The sclerotic coat is formed of layers of white fibrous tissue, mixed with yellow or elastic fibres. Though interlaced with one another, the fibres have rather a longitudinal direction towards the back of the ball, and a transverse one at the outer surface near the cornea. A few irregularly shaped pigment cells are scattered amongst the fibres towards the cornea.

Formed of white and yellow tissue

with pigment cells.

**CORNEA.**—This firm transparent membrane (cornea pel- lucida) fits into the front of the eyeball, of which it forms about one fifth. Its shape is circular, though, when viewed in front, particularly in the ox, it appears largest in the transverse direction in consequence of the sclerotic structure reaching further on it above and below than on the sides. It is smooth and soft to the touch, is convex anteriorly but concave posteriorly, and is of equal thickness throughout. Its anterior is of rather less extent than its posterior surface. At the circumference it is blended with the sclerotic coat by continuity of tissue.

Cornea :

extent and form.

Curve.

Surface.

This clear and diaphanous structure, resembling in appearance the glass of a watch, bounds the anterior chamber of the eyeball, and gives passage to the rays of light entering the organ. When the cornea is supported by the aqueous humour, it deflects the rays of light transmitted to the eye, and thus influences by its greater or smaller convexity the different degrees of sight at a distance. After death it becomes flaccid from the transudation of the aqueous humour ;

Situation in front of the sclerotic.

Its action on the rays of light.

or if it is immersed in water it is rendered opaque by infiltration of the tissue by that fluid.

*Structure.*—The cornea is laminar in texture; and in the healthy condition blood-vessels do not permeate its structure, but cease in loops at its circumference. It is constructed of a special, thick basement part called *cornea proper*: in front of this is a thin elastic layer with an epithelial stratum; and behind it is another fine elastic membrane covered by an epithelium. The two structures in front of the thick proper cornea constitute the conjunctiva.

The *cornea proper* (lamellated cornea) is made up of a series of layers, about sixty in number in a section at a given spot, which join one another at numerous points, and cannot therefore be detached for any distance.\* Between the layers there are elongated tubular spaces (corneal tubes), which are mostly parallel on the same level, but cross obliquely those on a different plane, from which they are usually distinct; these intervals do not contain fluid, but are moistened by a vapour. This structure possesses great toughness; and its transparency depends upon the parallelism of the different strata, and their distance from one another being duly maintained, for, if they are disarranged by compression or other means, the translucency is destroyed. The laminae of the cornea are formed of white fibrous tissue, continuous with that of the sclerotic coat, but here flattened into membranous layers, and arranged one over another.

The *posterior elastic layer* may be peeled off after a cut has been made across the cornea. It is a thin, but dense and hard membrane, that tears readily when an attempt is made to detach it, and curls up when it is separated; it is always transparent, and remains so after boiling, after the action of acids, and even after maceration. At the edge of the cornea this lamina breaks up into processes, which turn backwards, and become blended with the outer margin of the iris, the ciliary circle, and the sclerotic coat. Though very elastic, this membrane is apparently without a definite struc-

\* The facts stated in this, and in many other places in the description, are obtained from Mr. Bowman's *Lectures on the Eye*, and from the *Physiological Anatomy*, part third, 1847, of Dr. Todd and Mr. Bowman.

ture. A laminar *epithelium*, like that on serous membranes, has an *epithelium*. clothes its free surface.

The *anterior elastic layer* is also a transparent structure, similar in its properties to the posterior, but thicker than it ("from 1-1200th to 1-2000th of an inch"), which extends over the front of the cornea, and seems to be the basement membrane of the conjunctiva. From its posterior surface fine shreds are continued into the cornea proper. On its anterior aspect is the conjunctival *epithelium*; this is formed of three or four layers of scales, the deeper being columnar, but the superficial laminar in form. *Anterior elastic layer is part of conjunctiva ;* *has an epithelium.*

CHOROID COAT.—The next coat or covering of the ball of the eye is within the sclerotic, and is formed chiefly of blood-vessels and pigment cells; its strength is but slight, and its interior is lined by a pigmentary membrane. *Choroid coat is vascular.*

*Dissection.*—Supposing only the sclerotic coat of an eye cut through near the anterior part, as before directed (p. 756.), it will be necessary, in order that the choroid coat may be laid bare, to take away the rest of the sclerotic. The outer coat is to be removed in water, and two incisions are to be directed backwards in it, one on each side of the ball, to the optic nerve. In removing the flaps of that coat, some cellular connections are to be broken through, but the slender vessels and nerves are to be preserved. The white ring around the eye in front, that comes into view during the dissection, is the ciliary ligament, which limits the extent forwards of the black choroid coat. *Dissection to see the choroid coat.*

For the purpose of seeing the anterior termination of the choroid coat in the ciliary processes, let another eyeball be taken on which the sclerotic covering has been divided, and the cornea removed as before; and after making two or three cuts in the sclerotic towards the optic nerve, the resulting flaps should be pinned to the wax in the plate, so as to support the eye in an upright position. Let another eye be prepared in the same manner. On the one ball, in which the anterior view of the processes is to be obtained, proceed to remove with care the iris, tearing it away from both the white ring of the ciliary ligament, and the ciliary processes beneath, so as to leave these undisturbed and displayed. On the other ball a posterior view of the processes is to be prepared: in this dissection the iris is to be left untouched, but *To see the ciliary processes* *by an anterior* *and a posterior view.*

the choroid coat is to be divided all round with a scissors, a little behind the ring of the ciliary ligament, and to be taken away with that ligament, the attached iris, and the ciliary processes behind—all in one piece. By gently washing the back of the iris the small processes will be made manifest. By means of the last dissection, the interior of the choroid coat may be seen. The structure of the membrane may be examined on a fragment obtained from the eye that was destroyed in making the preparation of the sclerotic coat.

To see the interior, and the structure.

To make a vertical section.

If a vertical section is made of another eyeball, it will show the ciliary processes in their natural position, and will demonstrate the relative situation of all the parts. This section, which it is difficult to make, should be attempted in water with a sharp, large knife, and on a surface of wax or wood: after the eye has been divided, the halves should remain in water.

Form and extent.

The *choroid coat* is a thin membrane of a dark colour, and forms a segment of a sphere: like the sclerotic stratum, it extends from the optic nerve to the fore part of the eyeball. When viewed on the eye in which the ciliary ligament is entire, it appears to end at the ligament; but it may be seen in the other dissections to bend inwards behind that ring and the iris, and to end in a series of pointed processes, *pars plicata*, around an anterior opening for the admission of the rays of light. This covering is thicker and stronger behind than in front: it is supported at the bottom of the eyeball by its close connection to the sclerotic coat, and in front, by the ciliary ligament. Posteriorly it is pierced by a round aperture for the passage of the optic nerve; and anteriorly is the large opening within the ring of folds called ciliary processes. The outer surface is flocculent, and is covered by the remnants of a pigmentary areolar tissue (*membrana fusca*) between it and the sclerotic coat; on it may be seen small veins arranged in parallel arches as they open into the larger trunks, and lying on its surface are the ciliary vessels and nerves. The inner surface is smooth, and is lined by a thin pigmentary epithelial layer (*membrana pigmenti*), though in the eye of the ox it shines through that layer with a metallic lustre.

Anterior termination.

Openings.

Outer surface rough;

inner smooth.

Ciliary processes.

The *ciliary processes*, or the folds or plaits by which the choroidal coat is terminated in front, are arranged around



the lens, like the many petals of a flower, forming a circle (corpus ciliare). These processes lie side by side, and consist of larger and smaller folds; together they are about sixty in number, but the latter do not reach the free extremities of the larger kind, and often blend with them. The folds are thin externally at the commencement, near the ciliary ligament, but increase in depth internally, and projecting inwards, end around the lens; but at their inner extremity they are bent away from the lens towards the iris, and so assist to bound circumferentially the space (posterior chamber) behind the iris. Behind, the ciliary processes are closely connected with the membrane on the front of the vitreous humour, for they fit into hollows between folds on the anterior aspect of that membrane. In front they are in contact with the back of the iris, with the tissue of which they are continuous.

Position.

Two kinds, small, and large.

Connections with parts around.

*Structure.*—The choroid coat and its ciliary processes are formed principally of blood-vessels, with dark pigment cells, for there is only a small quantity of white fibrous tissue intermixed with the other structures.

Parts entering into its structure.

On the outer surface the larger branches of both arteries and veins lie side by side, and the veins form parallel curves (*vasa vorticosa*) as they end in four or five chief efferent trunks. On the inner surface the vessels may be seen in an injected eye to form a net-work of capillaries with smaller meshes than elsewhere, whose interstices are rather less towards the back than the front of the eyeball: this part of the choroidal coat is sometimes described as a separate layer (*tunica Ruyschiana*). In the interspaces of the vessels towards the outer surface there are ramified irregular pigment cells, which contain a nucleus and molecular grains of dark brown colouring matter; but towards the inner surface, where the vessels form so close a plexus, the pigment cells are wanting.

A plexus of blood-vessels

with large meshes externally,

but very close internally.

Pigment cells only externally.

In the ciliary processes there is also a texture of ramified blood-vessels, with intermixed pigment cells, as in the choroid coat; but the cells are in greatest abundance on the under or posterior aspect, as well as in the intervals between the processes.

Structure of ciliary processes.

The *pigmentary membrane* (choroidal epithelium).—On the inner surface of the choroid coat and the ciliary processes

Pigmentary layer

formed of cells that contain the pigment.

is a thin pigmentary lining. This structure is easily detached, and may be seen with the microscope to consist of a single stratum of five or six-sided nucleated cells with granular contents. Though the layer lines all the inner surface of the choroid coat, the quantity of contained pigment varies at different spots: in the eye of the ox for instance the colouring matter is absent from the cells in the bottom of the eye, and allows some fibrous tissue of the choroid (*tape-tum*) to shine through it; and in the albino the pigment is altogether deficient in the cells, so that the vessels give a red appearance to the interior of the eye. This dark layer absorbs the superabundant rays of light entering the eyeball.

Occasionally pigment absent.

Ciliary ligament.

**CILIARY LIGAMENT AND MUSCLE.**—In the eye from which the sclerotic coat has been removed, the white band of the ciliary ligament (*annulus albidus*), with the muscle close behind it, may be seen in its natural position outside the part of the choroid coat that is reflected inwards to form the ciliary processes.

Situation.

*Ciliary ligament.*—This circle is situate in the ball of the eye nearly opposite the junction of the cornea with the sclerotic tunic, and serves the purpose of suspending the iris, and uniting the other coats at the fore part of the eye. Externally it is closely connected with the sclerotic, but a small interval the *sinus circularis iridis* exists between the two. Internally the iris and the posterior elastic layer of the cornea are attached to it; and behind it is a grayish stratum (ciliary muscle) on the surface of the choroid coat for about one eighth of an inch. It consists of fibrous tissue, derived from the elastic layer of the cornea, with some circular fibres outside these.

Connections with other parts.

Ciliary muscle.

The *ciliary muscle* consists of unstriped fibres, and forms a grayish layer, about an eighth of an inch wide, on the surface of the choroid coat, close to the ciliary ligament. It is connected in front with the ligament, and the fibres are directed backwards and inwards, to end on the choroid coat. The nerves to the iris pierce its fibres.

Attachments.

Iris is vascular and muscular.

The **IRIS** is a vascular contractile structure, whose vessels are continuous with those of the choroidal tissue. Its position and connections may be observed in the different dissections that have been prepared.

Situation;

It is suspended vertically in front of the aperture in the

anterior part of the choroid coat, which it partly closes, and is pierced by an aperture for the transmission of the rays of light. It is circular in form, is variously coloured in different form; individuals, and is immersed in the aqueous humour.

By its circumference the iris is connected with the posterior elastic layer of the cornea and the ciliary ligament, and by means of the last body with the sclerotic coat close to the cornea. The aperture in it is named the *pupil* of the eye; this is slightly internal to the centre, and is nearly circular in form, but its size is constantly varying (from  $\frac{1}{20}$  to  $\frac{1}{3}$  of an inch) by the contraction and relaxation of the muscular fibres, according to the degree of light acting on the optic nerve. The anterior surface is free in the aqueous humour, and is marked by lines converging towards the pupil. The posterior surface is blended at the circumference with the ciliary processes; but it is free internally, and is covered with a thick layer of pigment, to which the name *uvea* has been applied.

attach-  
ment.

Situa-  
tion and  
size of  
the cen-  
tral  
aper-  
ture.

Anterior  
surface;

poste-  
rior.

*Structure.*—The iris is composed of some unstriped muscular fibres of a peculiar character, of a plexus of blood-vessels, and of pigment cells between the vascular twigs.

Ele-  
mentary  
struc-  
tures.

*Muscular fibres.*—On examining the iris in an albino, its fibres will be found interlacing and converging towards the pupil, where they are connected in a more or less perfect ring of fibres around that aperture.\* Besides these muscular fibres, Mr. Bowman finds other hair-like fibres, unbranched, whose nature is unknown. Enlargement of the pupil may be effected by shortening of the radiating fibres, and diminution, by contraction of the circular ring. The movements of the iris regulate the quantity of light admitted into the eye.

Muscu-  
lar fibres  
both ra-  
diating  
and cir-  
cular;

how  
they act.

use.

The *pigment cells* in the iris are irregular in shape, like those in the choroid coat, and are scattered through the tissue. The colour of the anterior and posterior surfaces appears to be dependent upon the difference in their number and arrangement.

Pigment  
cells de-  
termine  
the  
colour.

The *arteries* of the iris have a looped arrangement, something like the muscular fibres: they are derived chiefly from

Arteries  
are ra-  
diating

\* In one instance Mr. Bowman says there was "at the very verge of the pupil an appearance of a set of circular fibres."

the long and the anterior ciliary branches, but some come from the vessels of the ciliary processes. On arriving at the ciliary muscle the two former form a circle around the margin of the iris; from this loop other anastomotic branches are directed towards the pupil, near which they terminate in a second arterial circle; and at the verge of the pupil is a third circle of almost capillary vessels.

and loop-  
ed as the  
fibres.

Mem-  
brane  
of the  
pupil  
in the  
fetus;  
situa-  
tion;

*Membrane of the pupil.* — In the fetus before the seventh month, the aperture of the pupil is closed by a vascular transparent membrane. This structure is attached to the anterior surface of the iris, over the situation of the middle vascular circle, and divides into two distinct chambers the space in which the iris is suspended. Vessels shoot into it from the circle before referred to, and communicate across the middle line; but at about the eighth month the vessels become impervious, and at the time of birth only fragments of the membrane remain.

time of  
disap-  
pear-  
ance.

Arteries  
of the  
eyeball  
are

**CILIARY VESSELS AND NERVES.** — The ciliary arteries are offsets of the ophthalmic (p. 49.), and supply the choroid coat, the ciliary processes, and the iris: they are classed into posterior and anterior, and two of the first set are named long ciliary, but they will not be seen without a special injection of the vessels of the eye.

posterior  
at the  
back;

The *posterior* (short) *ciliary* branches pierce the sclerotic coat around and close to the optic nerve, and run on the surface of the choroid membrane till they enter its substance.

two of  
them  
named  
long  
ciliary.

Two of this set (long ciliary) are directed forward to the ciliary ligament, one on each side of the eyeball, and form a circle around the iris, as before explained, before being distributed in it; in the ball the outer one lies rather above, and the inner rather below the level of the axis.

Anterior  
ciliary  
at the  
front.

The *anterior ciliary* arteries are smaller than the posterior, and arise at the front of the orbit, chiefly from muscular branches; they pierce the sclerotic coat about a line behind the cornea, and join the arterial circle of the long ciliary vessels before they end in the iris. In inflammation of the iris these vessels are enlarged, and form a ring around the cornea.

Veins  
form  
vasa  
vorti-  
cosa, end

The *veins* leaving the choroid coat are commonly four in number, and the branches entering these trunks form arches (*vasa vorticosa*) on the surface: they perforate the sclerotic



layer at separate points, midway between the cornea and the optic nerve, and end in the ophthalmic vein.

The *ciliary nerves* are derived from the lenticular ganglion, and from the nasal nerve (p. 48.). Entering the back of the eyeball with the arteries, they are continued forwards with the vessels between the sclerotic and choroid coats as far as the annulus albidus: at this spot the nerves pierce the fibres of the ciliary muscle, and enter the iris, but their manner of ending is unknown. Offsets from the nerves supply the ciliary muscle.

*Chamber of the aqueous humour.*—The space between the cornea in front and the lens behind, in which the iris is suspended, contains a clear fluid named the aqueous humour. In the fetus this interval is separated into two distinct parts by the iris and the pupillary membrane, but in the adult it is only partly divided, for the two communicate through the pupil. The boundaries of the two chambers may be seen in the eye on which a vertical section has been made.

The anterior chamber is the larger part of the space before mentioned; it is limited in front by the cornea, but behind by the ciliary ligament and the iris. The posterior chamber is less than half the size of the anterior. In front it is bounded by the iris; behind by the lens, and a piece of the membrane on the front of the vitreous humour; and at the circumference by the ciliary processes, as these are inclined obliquely to the back of the iris.

*The aqueous humour* is quite transparent, and consists nearly of pure water. A small quantity of chloride of sodium, with some extractive matter, is in solution in it. It has been supposed that this fluid was secreted by a special membrane lining the cavity, but evidence of such a structure is wanting.

**RETINA.** — This coat (*tunica nervea*) is formed by an expansion of the optic nerve, and is the most delicate of all the structures in the eyeball. On it an image of objects is produced by the rays of light being brought to a focus in the bottom of the eye.

*Dissection.* — The retina can be satisfactorily examined only on an eye that is used before forty-eight hours have expired after death. To bring it into view on the eyeball on which the choroid coat was dissected, the choroidal covering

in the  
ophthal-  
mic.;

Ciliary  
nerves

end in  
iris and  
ciliary  
muscle.

Space  
contains  
aqueous  
humour

is partly  
divided  
into two  
by the  
iris.

Anterior  
part,

posteri-  
or;  
its  
bound-  
aries.

Aqueous  
humour.

Retina  
is formed  
by optic  
nerve.

Dissec-  
tions to  
see the  
retina.

must be torn away carefully with two pair of forceps whilst the eye is immersed in water. If an entire eye is used for the purpose, a thread may be passed through the cornea, and fastened to a pin fixed in wax; then on removing in water the sclerotic and choroid coats, the retina will be laid bare. The interior of the retina may be seen in the eye from which the cornea, the iris, and the corpus ciliare have been removed in front.

**Situation in eyeball;** The *retina* is the most internal of the three concentric strata in the globe of the eye, and is situate between the choroid coat and the transparent mass (vitreous humour) that is lodged in the interior. It is moulded upon, and supported by the vitreous body; and its form is that of a segment of a sphere, as in the other coats, but its aperture in front is rather larger. Beginning behind in the optic nerve, this thin layer extends forwards nearly as far as the annulus albidus, viz. to the spot at which the choroid coat becomes folded (outer margin of the corpus ciliare), where it ends in a wavy border — the *ora serrata*.

**form** **and extent;** This nervous expansion is of a pinkish gray colour, and is semitransparent when fresh, so that an image can be seen on it at the bottom of the eye when the two external coats are removed; but it soon loses this translucency, and is moreover rendered opaque by the action of water and other substances. Its thickness is greater at the posterior than at the anterior part of the eyeball.

**colour;** **transparency and thickness.** On the outer surface are some fine shreds, fragments of a structure (Jacob's membrane) to be noticed presently, which float in the fluid in which the preparation may be placed; and in a fresh eye, on which the coats have been removed from behind, a continuous layer of this membrane may be detached with care. On looking to the inside through the vitreous body, the surface will be found covered with folds, but these are accidental, in consequence of the membrane having lost its proper support; and at the spot where the optic nerve expands (*porus opticus*) is the central artery of the retina. But in the interior of the human eye, in the axis of the ball, and  $\frac{1}{10}$ th of an inch outside the entrance of the optic nerve, is a slight roundish eminence of the retina, of a yellow colour, and  $\frac{1}{12}$ th of an inch in diameter, which is named the yellow spot of Sæmmerring (*limbus luteus*). In

**Outer surface is flocculent.**

**On the inner surface are seen**

**porus opticus,**

**limbus luteus,**

the centre of that spot is a minute aperture, *foramen centrale* (Sæmmerring), which is supposed to penetrate through the nervous layer of the retina, though not through the outer flocculent stratum or the membrane of Jacob. In the eye of a fetus of the ninth month, which had been hardened in chromic acid, Mr. Bowman found the foramen to be but the narrow neck of a small "follicular pouch" of the retina, which projected towards the vitreous body.\*

*Structure.*—In the retina are two layers or strata of different materials, together with blood-vessels: the inner of the two is formed by nerve substance; and the outer, or Jacob's membrane, by peculiar elements.

*a.* The *layer of nerve substance* is made up of the same elements as the gray matter of the encephalon, viz. of a granular matrix containing different-sized nerve cells, with nerve fibres instead of nerve tubes; these constituents have the following arrangement:—The tubules of the optic nerve, having become solid in texture and gray in colour from the absence of the white substance of Schwann, radiate from the end of the optic trunk, and communicate together to construct a thin stratum at the inner aspect of the nervous layer; this delicate lamina diminishes in strength as it is followed forwards. Outside the nerve fibres is a stratum of the granular material: this begins around the entrance of the optic nerve, and becomes thinner, like the fibrous, as it extends forwards. Scattered through its substance are large pale nucleated vesicles, with a few caudate nerve cells (Bowman); and towards its outer aspect are other nucleus-like cells (agglomerated granules), which are globular in shape and closely united together.

In the yellow spot of Sæmmerring the nerve elements have a special arrangement: the nerve fibres pass around instead of over the surface; and the granular stratum, with its nucleated (and caudate?) vesicles increased in number, seem alone to occupy that part of the retina.

In the nervous layer is a *plexus of blood-vessels*, which is derived from the central vessels of the retina contained in the optic nerve (p. 49.). When the nerve becomes membraniform the artery divides into four or five branches; these pierce

foramen  
centrale.

Two  
layers  
in the  
retina.

One of  
nerve  
sub-  
stance

has two  
strata,

an inner  
of alter-  
ed nerve  
tubules,

and an  
outer of  
granular  
and nu-  
clear  
bodies.

In yellow  
spot  
how ar-  
ranged.

Blood-  
vessels  
in this  
layer.

\* Vol. vi. p. 102. of the *Dublin Quarterly Journal of Medical Science*.

the stratum of fibres, and end in a network of capillaries in the granular matrix outside them, like the vessels in the gray substance of the encephalon, and without forming a separate layer: a marginal vessel runs circularly round the ball at the anterior termination (ora serrata) of the retina. The larger branches of the artery keep clear of the axis of the eyeball, and the spot of Sæmmerring, and only capillaries occupy the limbus luteus. In the fetus a branch of the artery is distributed to the back of the lens.

Outer layer has special parts.

*b.* The *outer stratum* of the retina (Jacob's membrane) that forms the delicate film between the nervous substance and the choroidal epithelium consists of two different elements — rods and bulbs — both being microscopic objects.

**Rods ;** The *rods* are transparent solid cylindrical or hexagonal bodies, which are pointed at one end and square at the other : they are placed perpendicularly between the ocular coats, so that the pointed or conical ends are directed outwards to the choroidal epithelium, into recesses on which they are received, and the bases rest on the granular layer of the retina. **form ;** In water and soon after death these bodies decompose ; the point separates and becomes globular, whilst the remainder also changes and even assumes the form of a hook. **how kept in position.**

**Bulbs** The *bulbs* are transparent rounded bodies, in contact with the granular layer of the retina, which are scattered at equal distances amongst the rods, and do not reach to the apices of these last. Occasionally there appears to be a spur projecting from the outer part amongst the rods. These bodies are best seen in fishes where they have a somewhat different constitution (Hanover). \*

Vitreous body.

**VITREOUS BODY.**—A transparent mass fills the greater part of the space within the coats of the eyeball, which has been named vitreous body from its resemblance to glass ; it consists of a clear aqueous fluid, contained in a translucent membrane, and has the consistence of jelly.

**Dissection.**—The vitreous body may be seen on the eye on which the retina was dissected, by taking away the retina, the ciliary ligament and processes, and the iris. To obtain a view of its anterior part with the lens in situation, an eyeball should be pinned upright on wax ; the sclerotic and

To obtain a view of it.

\* *Recherches Microscopiques sur le Système Nerveux*, 1844.



choroid coats should be cut through about two lines behind the cornea (p. 759.); and on removing carefully the cornea, and the ciliary ligament and ciliary processes, the vitreous body will become apparent.

The *vitreous body* is globular in form, and fills four fifths of the ball of the eye, reaching forwards nearly to the iris. In front the vitreous body is slightly hollowed, and receives the lens with its capsule, to which it is closely united. The fluid of the vitreous body has nearly the same composition as the aqueous humour, and is contained in the meshes of a close web of fibrous tissue. Enveloping the whole is a thin membrane named *hyaloid*.

Part of the globe filled by it.

In front is the lens.

Structure; a web of tissue containing water.

Hyaloid membrane.

The *hyaloid membrane* is the fine transparent covering of the vitreous body. It passes continuously over the surface of that mass; and it is supposed by some to send inwards processes towards the centre, which divide the vitreous substance into segments, as in an orange. At its outer surface it is united to the retina by a layer of transparent cells; and at the inner aspect are a few delicate nuclei. At the bottom of the eyeball, opposite the optic nerve, the membrane is more closely joined to the parts around; for at that spot in the fetus it was reflected inwards, through the centre of the vitreous mass, along the blood-vessels supplying the back of the lens. This membrane and the vitreous mass are extra-vascular, and receive their nutritive material from the vessels of the ciliary processes and the retina.

Connections, outer and inner.

Process into the vitreous mass.

*Suspensory ligament of the lens* (Retzius). — This is the transparent membranous structure, situate around the lens at the front of the hyaloid membrane, that intervenes between the anterior termination (ora serrata) of the retina and the lens. This thin membrane is fibrous and elastic and is connected to the plaited part of the choroid coat (corpus ciliare) by a granular material. After the ciliary processes of the choroid coat are detached from it, dark lines of pigment cover the surface; and when these are washed away plaits or folds, *ciliary processes*, come into view, which resemble the processes of the choroid coat, but are less prominent and longer: these two sets of folds are dovetailed together, the prominences of one membrane being received into hollows on the other.

Suspensory ligament,

extent,

nature,

is marked by folds

that are fitted between ciliary processes.

Canal of Petit;

*Canal of Petit*. — Around the margin of the lens is a

small canal, about two lines across, which has received the above name. It is situate between the plaited part of the suspensory ligament and the front of the hyaloid membrane — being the interval of separation between the two. When the canal has been opened and distended with air, it is sacculated at regular intervals, like the large intestine, in consequence of the inflation of the plaits of the anterior boundary. The margin of the capsule of the lens projects into the space.

**CRYSTALLINE LENS AND ITS CAPSULE.** — The crystalline lens is situate behind the pupil of the eye, and acts chiefly in bringing to a focus on the retina the rays of light passing through that aperture.

*Dissection.* — The lens will be obtained by cutting across the thin membranous capsule in which it is enclosed.

The *lens* is contained in a capsule, and is seated in a hollow on the front of the vitreous body. The anterior part projects towards the iris and the pupil; whilst the posterior is received in the vitreous body, to which it is firmly fixed. The circumference of its case corresponds to the canal of Petit.

When the lens is removed it is a solid and transparent doubly convex body; but the curves are unequal on the two surfaces, the posterior being greater than the anterior. Its margin is somewhat rounded. The density increases from the circumference to the centre; for the superficial part rubs off easily with the finger; but the deeper portion is hard and firm, and is named the *nucleus*. Its measurement from side to side is from one third to half an inch, and from before back about one sixth of an inch. On each surface are three lines diverging from the centre, and reaching towards the margin; they are the edges of septa, and are so situate that those on one side are intermediate in position to those on the other. In the human eye they are not distinctly seen, because they bifurcate repeatedly as they extend outwards.

Covering the surface of the lens, and connecting it with the capsule, is a layer of very transparent nucleated cells, which can be recognised only in a fresh eye (Todd and Bowman). After a little time these cells break down, probably from the absorption of the aqueous humour, and form

situation;

anterior part sacculated.

Lens of the eyeball.

Open capsule of lens.

Situation and connections.

Surfaces are curved unequally;

density;

dimensions;

lines on the surfaces.

A layer of cells joins it to the capsule.

the fluid that has been called *aqua Morgagni*; but naturally there is not any fluid between the lens and its capsule.

*Structure.*—After the lens has been hardened by spirit or boiling, it may be demonstrated to consist of a series of layers arranged one within another, like those in an onion. Under the microscope each layer may be seen to be constructed of minute parallel fibres. No blood-vessels are found in its texture. It consists mostly of albumen.

The *laminæ* of each surface have their apices in the centre, where the septa meet, and may be detached from one another at that spot, and turned outwards. The constituent fibres of the laminæ are about  $\frac{1}{5000}$ th of an inch in diameter, but they are flattened at the margin of the lens, and the deeper fibres are narrowed and less separate. In the wider part of the laminæ they have slightly wavy edges, by which contiguous fibres are dovetailed together: this digitation is best seen in the lens of the codfish. They are connected at their extremities to the partitions on the opposite surfaces of the lens in this way: those that are attached to the spot where the septa meet on the one aspect, are fixed to the extremity of a septum on the other aspect; and the rest of the fibres passing between two septa, begin and end at opposite points in each.

*Changes with age.*—In infancy the lens is situate further forwards than in adult age, and touches the iris. Its form is nearly spherical in the fetus, but its convexity decreases with age, particularly on the anterior aspect, until the lens becomes flattened in old people. In the fetus it is reddish in colour, is soft, and is not quite transparent; in youth and mature age it is firm and clear; and in old age it becomes denser and of a yellowish colour.

The *capsule* of the *lens* is a firm but very elastic transparent case, that closely surrounds the lens. Its anterior surface is free in the posterior chamber of the eye but gives attachment towards the circumference ( $\frac{1}{16}$ th of an inch off) to the suspensory ligament; its posterior surface is connected with the hyaloid membrane of the vitreous body. The anterior part of the capsule is three or four times thicker than the posterior, as far outwards as to the attachment of the suspensory ligament, and supports itself after the removal of the lens; it is firm and quite transparent, and remains clear

Lens is laminar.

Form of the laminæ;

constructed of minute fibres

that are wavy at the edge, and attached to the septa by their ends.

Changes in situation;

form,

colour, and

consistence.

Capsule of the lens;

its anterior part is firm and transparent;

after immersion in spirit, acids, and boiling water, like the elastic layer of the cornea. The posterior part of the capsule is thin and membranous, and decreases in thickness towards the centre.

In the adult human eye the capsule of the lens is not supplied with blood vessels; but in the fetus a branch of the central artery of the retina passes through the vitreous body to supply it on the posterior aspect.



## CHAPTER XI.

## DISSECTION OF THE EAR.

THE organ of hearing is made up of many complex parts, that are lodged in, or are attached to the surface of the temporal bone. Definition.

The sentient structure in this organ, as in the eyeball, is an expansion of a special nerve over a membrane containing fluid. For protection this structure is enclosed in bone. It is surrounded by certain accessory bodies that collect, and convey to it the undulations of sound, or influence the effect of the same on the auditory nerve. Outline of the elements of the organ of hearing.

The several parts constituting the auditory apparatus may be arranged into those outside, and those within the substance of the temporal bone. Arrangement into two sets.

A. The external set (outer ear), which may be first examined, include the pinna or auricle, and the auditory canal: the former has been noticed at page 37., and the latter is described below. Outer set.

The AUDITORY CANAL (*meatus auditorius externus*) is the passage which leads from the pinna to a cavity in the temporal bone named the tympanum, and transmits inwards the sounds. Auditory canal.

*Dissection.*—To obtain a view of this canal, a recent temporal bone is to be taken, to which the cartilaginous pinna remains attached. After the soft parts are removed, the squamous part of the bone in front of the Glasserian fissure is to be sawn off; and the fore part of the meatus, except the portion below that gives support to the thin membrana tympani, is to be cut away with a bone forceps. How to obtain a view of it;

This canal is about one inch and a quarter in length, and is formed partly by bone, and partly by cartilage and membrane. It is directed forwards somewhat obliquely, and is bent downwards rather beyond the middle, so that the floor slopes from that spot both outwards and inwards. In shape length; direction; size and shape.

it is rather flattened from before backwards; and it is narrowest at the bent part. The outer extremity is continuous with a hollow (concha) of the external ear, and the inner is closed by the membrana tympani.

Cartilaginous part

*a.* The *cartilaginous* part is about half an inch in length, and is formed by that portion of the pinna of the outer ear which is attached to the margin of the meatus; but at the upper and posterior aspect the cartilage is deficient, and the tube is closed by fibrous tissue. Two or three fissures (Santorini) are found in the piece of cartilage.

is deficient above.

Osseous part is bent;

outer end;

inner end;

*b.* The *osseous* part is about three quarters of an inch long in the adult, and is constricted about the middle, near which it is bent as before said. Its outer extremity is dilated, and the posterior projects farther than the anterior wall; the margin is rough, and gives attachment to the cartilage of the pinna. The inner end is less dilated, and is marked, except at the upper part, by a groove in the dry bone, for the insertion of the membrane of the tympanum; it is so sloped that the anterior wall juts out more than the posterior by about two lines.

condition in the fetus.

In the fetus the osseous part is absent. After birth it grows out of the osseous ring (tympanic bone) that supports the membrana tympani, and joins the rest of the temporal bone.

Lining membrane is derived from the skin.

Ceruminous glands.

*Lining of the meatus.*—A prolongation of the integument lines the auditory passage, and is continued over the membrane of the tympanum in the form of a thin pellicle. Around the entrance of the meatus are some fine hairs. In the subcutaneous tissue of the cartilaginous part of the meatus are some ceruminous glands, resembling in form and arrangement the sweat glands of the skin, which secrete the ear wax, and open on the surface by separate orifices; these are most abundant in that portion of the tube which is formed by fibrous tissue.

Vessels.

Nerves.

*Vessels and nerves.*—The meatus receives its *arteries* from the posterior auricular, the internal maxillary, and the temporal branches of the external carotid trunk. Its *nerves* are derived from the auriculo-temporal branch of the fifth nerve, and enter the auditory passage between the bone and the cartilage (p. 95.).

Internal set of

*B.* The internal constituents of the auditory apparatus are

enclosed within the temporal bone, and consist of two large spaces, named tympanum and labyrinth, with their accessory parts.

The TYMPANUM, or drum of the ear, is a hollow interposed between the meatus auditorius and the deeper labyrinthic cavity. It communicates with the pharynx by a tube (Eustachian), through which the mucous membrane and the air have access to it; and it is traversed by a chain of small bones, with special muscles and ligaments connected with the ossicles. Numerous and minute vessels and nerves are in the space.

*Dissection.*—The tympanic cavity is to be opened in both a dried and a recent bone.

On the dry temporal bone, after removing most of the squamous portion by means of a vertical cut of the saw through the root of the zygoma, and the Glasserian fissure, the tympanum will be brought into view by cutting away with the bone forceps the anterior part of the meatus auditorius, and the projecting bone above that forms the roof of the cavity.

In the recent bone, in addition to the preparation already made of the meatus auditorius, only the roof of the tympanum should be taken away as far as may be necessary, and without doing injury to the membrana tympani, the chorda tympani nerve, and the chain of bones with its muscles.

*Form.*—The cavity of the tympanum has the form of a small, round, flat box, placed on the edge, for the outer and inner boundaries are flattened and the circumference is circular. Its size is greater from point to point of the circumference than across the space, or from without inwards, being in the former direction about half an inch, but in the latter not more than half that measurement.

The *inner boundary* is of greater extent than the outer, and on it the following objects are to be noticed. About the centre is the large projection of the *promontory*, which becomes pointed posteriorly, and is marked by two or three minute grooves that lodge the nerves forming the anastomosis of Jacobson. Above and below the posterior or narrowed part of the promontory is a large aperture, and both lead into the labyrinthic spaces. The upper opening resembles in shape the half segment of a circle, with the con-

**Fenestra ovalis,** vexity placed upwards, and is named *fenestra ovalis*: towards the vestibular cavity (part of the labyrinth) it has a sharp, prominent margin; and into it, in the recent state, the inner bone (stapes) of the osseous chain is fixed. The lower aperture is in form like the upper one, though more arched; and the base is vertical and directed backwards: it is named *fenestra rotunda*, and leads into the cochlea. In the recent state it is closed by a thin membrane, *secondary membrane* of the tympanum.

**In outer bound-ary mem-brana tympani and Glasse-rian fissure.** The *outer boundary* of the cavity is formed by the mem-brana tympani, and by a small part of the surrounding bone. Above the membrane and in front of it, is the *Glasserian* or glenoid fissure, which is occupied, in the fresh condition of the body, by the long process of one of the small bones (mal-leus), and by a small muscle (laxator tympani). Crossing the membrane towards the upper part, is the chorda tympani nerve, which passes through an aperture internal to the Glasserian fissure.

**Circum-ference;** The *circumference* of the tympanum is circular, and in some parts it is rough and uneven on the surface. In pass-ing around the cavity, the student may observe the following points in its anatomy.

**roof;** The roof is wide and flattened, and consists of the thin osseous plate forming part of the cranial surface of the tem-poral bone. The floor is narrow, and curved over the sub-jacent jugular fossa; it presents in the dry bone more or less of an areolar or spongy texture, as well as some small apertures that open into that fossa.

**At back,** At the posterior part of the circumference, towards the roof, is a large aperture leading into the mastoid cells. Be-low this aperture, but near the inner wall and on a level with the narrowed part of the promontory, is a small conical projection, named the *pyramid*: this is perforated by an aperture, and contains the stapedius muscle; attaching it generally to the above-mentioned part of the promontory, is

**opening of mas-toid cells;**  
**pyramid;**  
**aqueduct of Fallo-pius.** a small round spiculum of bone. In a line with the pyramid, and arching upwards from it above the fenestra ovalis, is a ridge of bone marking the situation of the aqueduct of Fal-lopius.

**In front** The front of the tympanic cavity corresponds to the carotid canal, only a thin scale of bone intervening: in it are the apertures of two canals that lie on the outer side of



the passage for the carotid artery:—the upper one contains the tensor tympani muscle, and the lower one is the Eustachian tube. Between the two canals is a thin osseous lamina, which is hollowed above and dilated at the inner end, and is named *processus cochleariformis*.

piani and Eustachian tube, with bone between.

Some parts that have been referred to above, viz. the membrana tympani, the Eustachian tube, and the secondary tympanic membrane, require a separate notice.

The *membrana tympani* is a thin partition between the meatus auditorius and the cavity of the tympanum. It is oval in form, taking the shape of the meatus, and is attached by its circumference to a groove at the inner end of the auditory passage; but in the fetus it is fitted into a separate osseous ring, the tympanic bone. The membrane is placed very obliquely with respect to the meatus, so that it meets the floor of that space at an angle of 45 degrees, and the outer surface is directed downwards. Towards the auditory canal the surface is concave; but in the tympanum it is convex, and has attached to its upper half the handle of one of the tympanic ossicles (malleus).

Membrana tympani; state in the adult and the fetus.

Situation;

surfaces.

*Structure*.—This membrane is formed of three strata or structures, an external, internal, and middle. Two of these are obtained from common coverings of the body: thus, the outer one is part of the integument lining the meatus; and the inner layer is derived from the mucous membrane of the tympanum. The middle stratum is formed of fibrous tissue, and is fixed to the groove in the bone as before said: from the centre, where it is connected with the handle of the malleus, fibres radiate towards the circumference, and near the margin is a band of strong circular fibres.

It is formed of a cuticular, epithelial, and fibrous stratum.

The *Eustachian tube* is the channel through which the tympanic cavity communicates with the fauces. It is about an inch and a half in length, and is directed downwards and inwards to the pharynx; like the meatus auditorius, it is partly osseous and partly cartilaginous in texture.

Eustachian tube has

The *osseous* part is rather more than half an inch in length, and is narrowed at the middle. Its opening in the tympanum and its situation with respect to the canal for the tensor tympani muscle have been alluded to; its course in the temporal bone is along the angle of union of the squamous and petrous portions, external to the aperture that contains the

an osseous part;

situation

and termination., carotid artery. Externally it ends in a dilated and somewhat oval opening, with the longest measurement in a vertical direction; its margin is irregular, and gives attachment to the special cartilage that completes the canal. The *cartilaginous* part of the tube is nearly an inch in length, and extends from the temporal bone to the interior of the pharynx. (See p. 132.) Through this tube the mucous membrane of the tympanum is continuous with that of the pharynx; and through it, by reason of its inclination downwards, the mucus passes from that cavity.

Membrane in fenestra rotunda. The *secondary membrane of the tympanum* is placed within the fenestra rotunda, and is rather concave towards the tympanum, but convex towards the cochlear passage which it closes.

Construction of three layers. It is formed of three strata, like the membrane on the opposite side of the tympanum, viz. an external or mucous, derived from the lining of the tympanum; an internal or serous, continuous with that clothing the cochlea; and a central layer of fibrous tissue with, according to Pappenheim, some elastic tissue at the circumference.

Ossicles of the tympanum are three. OSSICLES OF THE TYMPANUM.—These are three in number, and are placed in a line across the tympanic cavity. The outer one is named malleus from its resemblance to a mallet; the next, incus, from its similitude to an anvil; and the last, stapes, from its likeness to a stirrup. For the examination of these little bones the student should be provided with some separate dry specimens, besides the ossicles that are in position in the cavity.

Malleus has head, neck, handle, short. The *malleus* is the longest bone and is twisted and bent: it is large at one end (head) and small and pointed at the other (handle), and has besides two processes, with a narrowed part or neck. The *head* or capitulum is free in the cavity, is oval in shape, and is smooth except at the back, where there is a depression for articulation with the next bone. The *neck* is the slightly twisted part between the head and the processes. The *handle* or manubrium decreases in size towards the tip, and is flattened from before backwards, except at the extremity where it is compressed in the opposite direction: to its outer margin the membrana tympani is connected. The *processes* of the bone are two in number, long and short:—The *short* one springs from the

root of the handle on the outer side, and is connected with the membrane of the tympanum. The *long* process — and long process. processus gracilis, is a flattened slender point of bone, which is connected with the neck of the malleus at the anterior aspect, and extends into the Glasserian fissure: in the adult this process cannot be separated from the surrounding bone with which it is joined.

The *incus* is a flattened bone, and consists of a body and Incus, two processes. The *body* is hollowed at the upper and anterior part to articulate with the malleus. The two *processes* (long and short) extend from the side opposite to the articulation:—the shorter process is somewhat conical, and is received into the aperture of the mastoid cells; the long process decreases towards the extremity, where it curves and ends in a rounded and convex point, the *orbicular* with orbicular point. process.

The *stapes* has, like a stirrup, a base or wider part, and Stapes ; two sides or crura that are blended at the opposite end in a head. The *base* is formed by a thin osseous plate, which is base ; convex at one margin and almost flat at the other, corresponding to the shape of the fenestra ovalis; the surface that is turned to the vestibule is convex, whilst the opposite is excavated. The *head* is marked by a superficial depression, head ; that receives the orbicular process of the incus; and below it is a constricted part, the neck of the bone. The *crura* crura. extend from the base to the neck, and are grooved, like the base, on the inner surface: the anterior crus is shorter and straighter than the other.

*Position of the ossicles.*—The *malleus* is placed vertically in the tympanum, with the head upwards, and the articular surface turned backwards to be connected with the incus: its handle is attached externally to the membrana tympani; and its long process is directed forwards into the Glasserian fissure. The *incus* is so placed that the long process is vertical, and the short one horizontal. Externally it is united with the malleus, and its processes are thus disposed:—the short one is received posteriorly into the mastoid cells; and the long process descends, like the handle of the malleus, but rather posterior to it and nearer the inner wall of the cavity, to join inferiorly with the stapes. The *stirrup* bone has a horizontal position, with the crura directed forwards and Position of the malleus, of the incus, and of the stapes.

backwards : its base is fixed into the fenestra ovalis, and its head is united with the long process of the incus.

*Ligaments of the ossicles.*—The small bones of the tympanic cavity are united into one chain by articular ligaments, and are further kept in position by ligaments that fix them to the surrounding bone.

*a. From one bone to another.*—The ossicles are connected together at the points where they touch by articulations corresponding to those of larger bones ; for the osseous surfaces are covered with cartilage, and are surrounded by a capsular ligament of fibrous tissue, whilst a synovial sac is present in each joint. One articulation of the nature above described exists between the heads of the malleus and incus, and a second between the extremity of the long process of the incus and the head of the stapes.

In the recent bone a thin membrane closes the interval between the crura of the stapes, and is attached to the groove on their inner aspect.

*b. Between the bones and the wall.*—The bones are kept in situation by the reflection of the mucous membrane, and by a special ligament from each. From the head of the *malleus* a short suspensory band of fibres is directed upwards to the roof of the tympanum. Another ligamentous band passes backwards from the *incus*, near the end of its short process, to the posterior part of the containing cavity. And the base of the *stapes* is connected to the margin of the fenestra ovalis by fibres that constitute an orbicular ligament.

*Muscles of the ossicles.*—Three muscles which possess striped fibres are in connection with the chain of bones ; two of these are attached to the malleus, the other to the stapes.

The *tensor tympani* (internal muscle of the malleus) is contained in a special bony canal, and to see it completely this must be laid open : it is the largest and most distinct of the muscles of the tympanum, and takes the shape of the containing tube. The muscle *arises* from the surface of its bony canal, also slightly in front from the cartilage of the Eustachian tube, and its fibres are directed backwards. Posteriorly it ends in a tendon, which is reflected over the end of the cochleariform process as over a pulley, and is *inserted* into the inner border of the handle of the malleus, near its base. It receives a special nerve from the otic ganglion.

The bones have two sets of ligaments ;

either to join one to another

with membrane of stapes :

or to fix them to the tympanic wall.

Three muscles to the ossicles.

Tensor tympani is in a bony canal, which gives it origin,

and is inserted into malleus.



The *stapedius* is lodged in the canal hollowed in the interior of the pyramid. Arising from the circumference of the tube, the muscle ends superiorly in a small tendon; this issues from the pyramid, and is *inserted* into the neck of the stapes at the posterior part.

Stapedius is in the pyramid

attached to stapes.

*Laxator tympani* (external muscle of the malleus). — It is connected externally with the spinous process of the sphenoid bone; and its tendon, passing through the Glasserian fissure, is attached to the neck of the malleus above the processus gracilis.

Laxator tympani

*Mucous membrane of the tympanum.* — The mucous lining of the tympanic cavity adheres closely to the wall, and is continuous with that of the pharynx through the Eustachian tube: it assists to close the meatus auditorius and the fenestra rotunda, and is, moreover, continued into the mastoid cells through the aperture leading into them. Its surface is covered with a ciliated *epithelium*. A layer of epithelium can be detached from the inner surface of the membrana tympani, in the same manner as a cuticular stratum may be separated on the outer side.

Lining of tympanum

Epithelium.

**BLOOD-VESSELS.** — The *arteries* of the tympanum are furnished from the following branches of the external carotid, viz., internal maxillary, posterior auricular, ascending pharyngeal; and some offsets come also from the internal carotid, whilst it is contained in the temporal bone. The *veins* join the middle meningeal and pharyngeal trunks.

Arteries are branches of carotid.

a. The internal maxillary artery supplies first a *tympanic branch* (inferior), that is distributed around the membrane of the tympanum; next it gives an offset to the cavity from the petrosal branch of the middle meningeal artery, which enters the temporal bone by the hiatus Fallopii.

From internal maxillary.

b. The stylo-mastoid branch of the posterior auricular artery, entering the lower end of the aqueduct of Fallopius, gives twigs to the back of the cavity, and the mastoid cells. One of this set, *superior tympanic*, anastomoses with the tympanic branch of the internal maxillary artery, and forms a circle around the membrana tympani, from which branches are directed inwards.

Posterior auricular.

c. Other branches from the ascending pharyngeal, or from the inferior palatine artery, enter the space along the Eustachian tube.

Inferior palatine.

**NERVES.**—The lining membrane of the tympanum is supplied from the plexiform communication (tympanic plexus) established between Jacobson's and the sympathetic nerve; but the muscles derive their nerves from another source. Crossing the cavity is the chorda tympani branch of the facial nerve.

*Dissection.*—The preparation of the tympanic plexus will require a separate fresh temporal bone, that has been softened in diluted hydro-chloric acid, after the nerves have been hardened in spirit. The origin of Jacobson's nerve from the glosso-pharyngeal is first to be sought close to the skull (p. 113.); and the auricular branch of the pneumogastric is to be looked for at the same time.

Supposing the nerves to be found, the student should place the scalpel on the outer side of the Eustachian tube, and carry it backwards through the vaginal and styloid processes of the temporal bone, so as to take away the outer part of the tympanum, but not to open the lower end of the aqueduct of Fallopius, lest the facial nerve should be injured. After the tympanum has been laid open, Jacobson's nerve is to be followed in its canal, and the branches that lie in the grooves on the surface of the promontory are to be pursued—one of these arching forwards and two coursing upwards.

The connections of the chorda tympani nerve can be seen on the preparation used for the muscles.

The *tympanic branch* of the glosso-pharyngeal nerve (nerve of Jacobson, p. 113.) enters a special aperture in the temporal bone, and is conducted by it to the inner wall of the tympanum. At this spot the nerve supplies filaments to the lining membrane of the cavity; and it terminates in the three following branches, that are contained in grooves on the promontory, and connect this nerve with others.\*

*Branches.*—One branch is arched, forwards and downwards, and enters the carotid canal to communicate with the sympathetic on the artery (p. 120.). A second is directed

\* Instead of viewing these filaments as offsets of the nerve of Jacobson, it may be supposed that they are branches derived from the other nerves to which they are united. According to this view the *tympanic plexus* would be derived from many sources.

upwards to join the large superficial petrosal nerve in the hiatus Fallopii (p. 147.). And the third filament has the following course to reach the otic ganglion: it ascends towards the upper surface of the petrous part of the temporal bone, passing in front of the fenestra ovalis but beneath the canal for the tensor tympani muscle, and near the gangliform enlargement on the facial nerve, to which it is connected by filaments (p. 151.). Beyond the union with the facial, this nerve is named *small superficial petrosal*, and is continued forwards external to the hiatus Fallopii, but without appearing on the surface of the temporal bone, until it issues from the skull to end in the otic ganglion (p. 152.).

sal  
nerve,  
and a  
third to  
otic gan-  
glion,

called  
small  
petrosal.

*Nerves to muscles.*—The tensor tympani muscle is supplied by a branch from the otic ganglion (p. 152.); the stapedius receives an offset from the facial trunk; and the laxator tympani from the chorda tympani nerve.

Nerves  
for the  
muscles.

The *chorda tympani* is a branch of the facial nerve, and is now seen in the part of its course through the tympanum. Entering the cavity behind, it crosses the membrana tympani, and issues from the space by a special aperture to join the gustatory nerve. It is described at page 151.

Chorda  
tympani  
crosses  
cavity.

The *auricular branch* of the vagus nerve, though not a nerve of the tympanum, is an offset to the outer ear, and may be now traced in the softened bone. Arising in the jugular fossa (p. 115.), the nerve enters a canal which conducts it across the lower end of the aqueduct of Fallopius, and through the substance of the temporal bone to the back of the pinna of the ear.

Branch  
of vagus  
to the  
outer  
ear.

THE LABYRINTH.—The inner and fundamental portion of the organ of hearing is so named from its complexity. It consists of dense osseous parts; and of membranous sacs for the expansion of the auditory nerve, which are contained within the former. It is divided into an osseous and a membranous labyrinth.

Laby-  
rinth  
formed  
of osse-  
ous and  
mem-  
branous  
parts.

A. The osseous labyrinth consists of three parts, viz. the vestibule, the semicircular canals, and the cochlea; these communicate externally with the tympanum, and internally with the meatus internus that transmits the auditory nerve.

Consti-  
tuents  
of the  
osseous  
part.

The VESTIBULE is the common central cavity of the osseous labyrinth, and is placed behind the cochlea but in front of the semicircular canals.

Vesti-  
bule.

Dissec-  
tion to  
see it.

*Dissection.* — This cavity may be seen on the dry bone that has been used for the preparation of the tympanum. The bone is to be sawn through vertically close to the inner wall of the tympanum, so as to lay bare this wall and the fenestra ovalis leading into the vestibule: in this section one of the semicircular canals (horizontal) may be laid open just above the fenestra ovalis. By enlarging the fenestra ovalis a very little in a direction upwards and forwards, the end of the superior semicircular canal, and the vestibular space will appear. Other views of the cavity may be obtained by sections of the bone in different directions, according to the skill and the knowledge of the dissector.

Form,

The *vestibular space* is somewhat oval in form, the extremities of the oval being placed forwards and backwards, and the under part or floor is more narrowed than the upper part or roof. It measures about  $\frac{1}{3}$  of an inch in different directions, but it is narrower from without inwards. The following objects are to be noted on the boundaries of the space.

dimen-  
sions.

Aper-  
tures be-  
fore and  
behind.

In front, close to the outer wall, is a large aperture leading into the cochlea; and behind are five round openings of the the three semicircular canals.

Outer  
wall has  
an aper-  
ture.

The outer wall corresponds to the tympanic cavity, and in it is the aperture of the fenestra ovalis.

Crest on  
inner  
wall;

On the inner wall, nearer the front than the back of the cavity, is a vertical ridge or *crista*. In front of the ridge is a small circular depression, *fovea hemispherica*, which presents anteriorly some minute apertures for nerves, and corresponds to the bottom of the meatus auditorius internus.

fossa in  
front of  
it;

Behind the crest of bone, near the common opening of two of the semicircular canals, is the opening of the aqueduct of the vestibule, which ends on the posterior surface of the petrous portion of the temporal bone.

and an  
aqueduct  
behind.

Roof has  
a fossa.

On the roof is a slight transversely oval depression, *fovea semi-elliptica*, which is separated from the fovea hemispherica by a continuation of the *crista* before mentioned on the inner wall.

Three  
canals;

The SEMICIRCULAR CANALS are three osseous tubes, which are situate behind the vestibule, and are named from their form.

prepara-  
tion of  
them;

*Dissection.* — These small canals will be easily brought into view by the removal of the surrounding bone by means



of a file or some cutting instrument. Two may be seen opening near the aperture made in the vestibule, and may be followed thence; but the third is altogether towards the posterior aspect of the petrous portion of the temporal bone.

The *canals* are of unequal lengths, but each forms more than half a circle: they communicate at each end with the vestibule, and the contiguous ends of two are blended together so as to give but five openings into that cavity. Each is marked by one dilated extremity which is called the *ampulla*. When a tube is cut across it is not circular, but is compressed laterally, and measures about  $\frac{1}{20}$  of an inch, though in the ampulla the size is as large again.

From a difference in the direction taken by the tubes, they have been named superior and posterior vertical, and horizontal. The *superior* vertical canal crosses the upper border of the petrous part of the temporal bone, where it forms a projection. Its extremities are more distant than in the other tubes: its outer end is marked by the ampulla, whilst the inner is joined with the following. The *posterior* vertical tube is directed backwards from its junction with the preceding towards the posterior surface of the temporal bone; the upper end is united with the superior vertical canal to form a common tube, and the lower end is free and dilated. The *horizontal* canal has separate apertures, and is the shortest of the three. Deeper in position than the superior vertical, it lies in the substance of the bone nearly on a level with the fenestra ovalis; its dilated end is at the outer side close above that aperture.

**COCHLEA.**—This part of the osseous labyrinth has a position anterior to the vestibule, and has received its name from its resemblance to a snail's shell.

**Dissection.**—To obtain a view of the cochlea in the dried bone, it will be needful to cut or file away gradually on the preparation before used for displaying the vestibule, the surface of bone forming the promontory of the tympanum; or this may be done on another piece of bone in which the semicircular canals are not laid bare. The horizontal direction of this body will be best seen by cutting away the bone above it. To dissect the same parts in the recent state, a softened bone should be used.

The *cochlea* is conical in form, and is placed almost hori-

length ;  
termina-  
tion by  
five  
open-  
ings ;

one end  
dilated ;

form and  
size.

They are  
named

superior  
vertical,

posterior  
vertical,

and ho-  
rizontal.

Cochlea.

Dissec-  
tion for  
it in dry

and  
recent  
bone.

Form

zontally in front of the vestibular space. The base of this body is turned to the meatus auditorius internus, and is perforated by small apertures; whilst the apex is directed to the upper and anterior part of the inner wall of the tympanum, opposite the canal for the tensor tympani muscle. Its length is about a quarter of an inch, and its width at the base is about the same. Resembling a snail-shell in construction, the cochlea consists of a tube wound spirally round a central part or axis; but it differs from a shell in the fact of the tube being subdivided into two by a partition, and in the circumstance of the central part or axis being much thicker.

In the description of the cochlea it will be necessary to notice separately the axis or centre, the spiral tube, and the partition with the two passages.

The *spiral tube* forms two turns and a half around the axis, and terminates above in a closed extremity, named the *cupola*. When measured along the outer side, the tube is about one inch and a half long; its diameter at the beginning is about one-tenth of an inch, but it gradually diminishes to half that size towards the opposite end. Of the turns that the tube makes, the first is much the largest: this projects at its commencement into the tympanum, and gives rise to the eminence of the promontory on the inner wall of that cavity. The second turn is included within the first. The last half turn bends sharply round, and presents a free semilunar margin at one side. In the recent bone the tube is divided into two passages (*scalæ*) by a septum: in the dry bone a remnant of this partition is seen in the form of a thin plate of bone (*lamina spiralis*); and, on the outer wall, opposite this ridge of bone, is a slight groove.

The *axis* or *modiolus* (*collumella*) consists of the bony substance included within the coils of the spiral tube: it is limited externally by a condensed stratum—the wall of the spiral tube; and is formed internally of a porous material. Its shape is conical, and its size diminishes rapidly towards the last half turn of the spiral tube, where it is very thin but not porous, and may be said to end; though it is commonly described as being continued upwards from this spot to the tip of the cochlea, and as being bent and enlarged, and pre-

senting a free margin.\* The axis is perforated by canals that transmit vessels and nerves in the fresh state; and a central one is larger than the others. Winding around the axis is the thin osseous plate before referred to, the *lamina spiralis*, which projects a certain distance into the spiral tube, and forms part of the septum. Around it is a spiral piece of bone.

*Septum of the spiral tube.*—The partition dividing the tube of the cochlea into two passages, in the recent bone, consists of an osseous and a membranous portion. Septum of the tube bony and membranous. Osseous part;

*a.* The *osseous* part, which is formed by the *lamina spiralis*, extends about half way across the tube. It begins inferiorly in the vestibule, where it is wide, and is attached to the outer wall so as to shut out the fenestra rotunda from that cavity; and diminishing in size in its progress, it ends in a free point, named the *hamulus*, opposite the margin of the modiolus at the last half turn of the cochlea. Between the point in which the osseous lamina terminates and the margin referred to, is a space that, in the recent state, is converted by membrane into a foramen (*hiatus helicotrema*), and allows the intercommunication of the passages of the cochlear tube. The *lamina spiralis* is formed by two plates of bone, that enclose osseous canals for vessels and nerves, and are separated furthest at the modiolus. The side turned to the lower of the two cochlear passages is freely pierced by nerves and vessels; whilst the opposite is covered in the outer fifth of its extent, by a structure resembling cartilage, which ends in a toothed edge near the margin of the spiral lamina, and has been named *denticulate lamina*. (Todd and Bowman.)† that ends above in a point

*b.* The *membranous* part reaches from the edge of the *lamina spiralis* to the groove in the outer wall of the tube of the cochlea, and is continued upwards to the top of that tube beyond the terminal hook of the *lamina spiralis*. Near the bony part of the partition this structure has a glassy appearance, like the elastic layer of the cornea; but beyond that over an aperture, through which the scalæ join.

difference on two sides; on upper aspect is the denticulate structure.

Membranous part; extent upwards; piece glassy,

\* Some Anatomists apply the term *infundibulum* to the appearance that this bent part of the modiolus (? top of the cochlear tube) presents when it is looked at from the second turn of the cochlea. Others understand by the term the funnel-shaped space enclosed in the terminal half bend of the tube of the cochlea.

† In the work before referred to, *Physiological Anatomy*, &c.

spot it is a gelatinous-looking tissue, to which the authors above quoted have given the name *cochlearis muscle*.\*

*Scalae of the cochlea*.—These are the two passages into which the spiral tube of the cochlea is divided by its septum. They are placed the one above the other, and are named *scala vestibuli* and *scala tympani*; the former is nearest the apex of the cochlea. Above they communicate through the aperture named helicotrema; and below they end differently as the names express: one (*scala vestibuli*) opens into the front of the vestibule; the other (*scala tympani*) is shut out from the vestibular cavity, and is closed below by the membrane of the fenestra rotunda. On the whole they are nearly equal in size, but each has certain peculiarities: thus the vestibular scala is largest above and extends to the apex of the cochlea; whilst the tympanic scala is largest near the base, and connected with it is the small *aqueduct* of the cochlea, that is situate close to the ridge or crest near the beginning of the scala, and opens on the under aspect of the petrous portion of the temporal bone.

*Lining membrane of the osseous labyrinth*.—A thin membrane of a fibro-serous character lines the vestibule, the semicircular canals, and the *scalae* of the cochlea, and is likewise continued into the aqueducts of the vestibule and cochlea.† On the outer wall of the vestibule it closes the opening into the tympanic cavity. The outer surface of the membrane is adherent to the bone; but the inner is covered by an epithelium, and secretes a thin serous fluid, *liquor Cotunnii*, or perilymph. This fluid in the interior fills the *scalae* of the cochlea, and surrounds the membranous labyrinth.

B. The MEMBRANOUS LABYRINTH is constituted of sacs containing fluid, over which the auditory nerve is expanded. The sacs are two in number, viz. the utricle and the saccule,

\* The muscular nature of this structure is questioned by Kölliker. He considers it rather ligamentous.

† This membrane was considered by Breschet to be originally part of the fibro-serous lining of the skull. It is supposed by him that the membrane has been gradually enclosed by bone, until the connection between it and the parent structure has been obliterated, except by means of the small process that lines the aqueduct of the vestibule.—*Recherches Anatomiques et Physiologiques*.



and have the general form of the surrounding bony parts: they are confined to the vestibule and the semicircular canals, and are surrounded by the perilymph.

*Dissection.* — The delicate internal parts of the ear, with their vessels and nerves, cannot be dissected except on a temporal bone, that has been put in spirits, and afterwards softened in acid. The previous instructions for the dissection of the osseous labyrinth will guide the student to the situation of the membranous structures within it, but the surrounding softened material must be removed with great care. A lens and a microscope will be needed for the complete examination of the sacs. For the display of the blood-vessels a minute injection should be made of them.

The *utricle*, or the common sinus, is the larger of the two sacs, and is situate at the posterior and upper part of the vestibule, where it corresponds to the fovea semi-elliptica in the roof. It is transversely oval in form, and connected with it posteriorly are three looped tubes, that are prolonged into the semicircular canals. The sac and its offsets are filled with a clear fluid, like water, which is named endolymph; and in the wall of the sac is a small calcareous deposit (otolith) opposite the entrance of the nerve into it.

The prolongations into the semicircular canals are smaller than the osseous tubes, being only one third of their diameter; and the interval between the bone and the membrane is filled by the perilymph. In form they resemble the bony cases, for they are marked at one end by a dilatation corresponding to the ampulla of the osseous tubes, and, further, two are blended at one end, like the canals they occupy: they communicate with the utricle by five openings, and are filled with the endolymphic fluid of that sac. At each ampullary enlargement there is in the interior a transverse projection into the cavity, and at that spot a branch of the auditory nerve enters the wall.

The *sacculle* is a smaller and a rounder cyst than the utricle, and is placed in front of it in the hollow of the fovea hemispherica. Like the larger sac, it has a translucent wall, in which is an otolith opposite the entrance of the nerve; it is also filled by endolymph. It is doubtful whether the two sacs communicate.

*Structure of the sacs.* — The wall of the membranous

Dissection of them in a fresh bone.

The utricle; situation

and form;

contains a fluid

and otolith.

Tubes are sent into the arched canals,

dilated at one end,

contain a fluid.

Smaller sac is before the other.

Do the two join?

Wall of

the sac has three strata. labyrinth is translucent and firm; but it is more opaque where the vessels and nerves enter it. Three strata enter into the construction of the membrane, together with blood-vessels and nerves. The outer covering is loose and flocculent, and easily detached, and contains irregular pigment cells. The middle stratum is clear and tough, and appears like cartilage, or, where it is thin, like the hyaloid membrane of the eyeball (Todd and Bowman). And the inner one is formed by a layer of nucleated cells, that are easily separated from one another.

Otoliths are grains of lime in cells. The small calcareous masses, or the otoliths, consist of minute grains of carbonate of lime deposited in cells (Krieger), and connected by fibrous tissue with the inner part of the wall of the utricle and saccule. Within the enlargement of each semicircular tube some calcareous material (otolith) is contained in the cells lining it.—(Todd and Bowman.)

Blood-vessels of the membrane. BLOOD-VESSELS. — The membranes of the labyrinthine cavity receive their blood from an artery that enters the internal auditory meatus with the nerve. The veins are united into one, and end in the superior petrosal sinus.

Internal auditory artery. The *internal auditory* artery arises from the basilar trunk within the skull (p. 187.), and enters the internal meatus with the auditory nerve. In the bottom of that hollow it divides into two branches — one for the vestibule, another for the cochlea.

has a branch to membranous sacs; a. The *branch* to the *vestibule*, after piercing the wall of the cavity, subdivides into small branches, that ramify over the exterior of the membranous labyrinth, and the tubes occupying the semicircular canals. The vessels end in a network of capillaries in the substance of the membranous wall, as well as on the interior, about the termination of the nerves.

and another to the cochlea. b. The *branch* to the *cochlea* subdivides into twigs that enter the canals in the modiolus. Small offsets from these are directed outwards through holes in the lamina spiralis, and communicate together in loops near the margin of that osseous zone, but in greatest number on that surface towards the tympanic scala. From this anastomosis vessels are supplied to the membrane lining the scalæ, and to the structure called cochlearis muscle. A capillary vessel is

placed longitudinally in the membranous part of the septum scalarum, and communicates here and there with the arterial loops before mentioned.

The *vein*. — One branch of vein is derived from the cochlea, and another from the membranous labyrinth: the two are united near the cochlea, and the trunk ends in the superior petrosal sinus of the base of the skull. Vein to petrosal sinus.

NERVE OF THE LABYRINTH. — Only one special nerve, *auditory*, is distributed to the labyrinth (p. 195.). Entering the internal auditory meatus, the nerve divides into two branches, like the artery, viz., an anterior for the cochlea, and a posterior for the membranous labyrinth. In both branches there are nerve cells contained: in that to the labyrinth they form a reddish gray swelling, which was named *intumescencia ganglioformis* by Scarpa. Auditory nerve divides into two.

a. The *cochlear branch* divides at the base of the modiolus into twigs that enter the apertures in that body. These small divisions of the nerve are directed outwards with the vessels in the canals in the lamina spiralis, but nearest the tympanic scala, where they form a plexiform arrangement, with lengthened interspaces. Beyond the bone the nerve tubules cease to divide, and reach a short distance into the membranous part of the septum scalarum, where they are arranged in conical sets parallel to one another; but their mode of ending is not satisfactorily made out. The nerve fibres do not lose the white substance of Schwann at their termination, but retain it in the minutest tubules. A cochlear branch, whose filaments end in the septum, retaining white substance.

b. The *vestibular branch* ends in three nerves for the membranous labyrinth: these pierce the cribriform plate in the bottom of the meatus, and are thus distributed: — one appertains to the utricle, and to the enlargements on the tubes contained in the superior vertical and horizontal semicircular canals; a second ends in the saccule; and the third belongs to the ampullary swelling on the tube of the posterior vertical semicircular canal. Vestibular branch divides into three;

*Termination of the vestibular nerves.* — The ending of the nerve fibres on the sacs is different from the termination of them on the ampullary enlargements. their termination;

In the *membranous sacs* the nerve enters where the otolith is situate, and its filaments separate, some passing amongst the calcareous matter, and spread out on the inner surface. on the sacs

ose  
white  
sub-  
stance,

and end  
in fibres  
inside.

In the  
arched  
tubes  
they  
form a  
projec-  
tion, and  
end in  
loops  
therein.

Meeting with the lining of nucleated cells, the tubules lose the white substance of Schwann, and probably end in a "fibrous film," like that of the inner stratum of the nervous layer of the retina (Todd and Bowman). The same authors state that some of the tubules surrounded by the otolith appear to terminate in free points, as in the frog, without losing their white substance.

In the *ampullary enlargement* of the tubes of the semi-circular canals the nerve enters the concave side, where it forms a forked eminence (Steifensand), corresponding to the projection in the interior. The nerve tubules do not spread out as in the sacs, but are confined to the swelling, in which they end in a series of loops (Wagner). In the cod-fish the nerves are said to terminate in free extremities as well as in loops.—(Todd and Bowman.)



# INDEX.

The letter (o) prefixed to the figures refers to the origin, (c) to the course, and (d) to the distribution of a nerve or vessel that is described in different pages.

- ABDOMEN**, 493.  
     surface of, 458.  
**Abdominal aponeurosis**, 466.  
     cavity, 493.  
     hernia, 482.  
     regions, 494.  
     ring, external, 467.  
         internal, 476. 484.  
**Abducens nerve**, (o) 194. (c) 20. (d) 50.  
**Abductor indicis**, 315.  
     minimi digiti, 312.  
         pedis, 718.  
     oculi, 45.  
     pollicis manûs, 310.  
         pedis, 717.  
**Accelerator urinæ muscle**, 447.  
**Accessorius muscle**, 722.  
     ad sacro-lumbalem, 409.  
**Accessory nerve of the obturator**, (o) 578.  
     (d) 676.  
         pudic artery, 603.  
**Acini of the liver**, structure, 497.  
**Acromial artery**, inferior, 226.  
     superior, 365.  
     cutaneous nerves, 267.  
     thoracic artery, 257.  
**Acromio-clavicular articulation**, 271.  
**Adductor brevis**, 676.  
     longus, 675.  
     magnus, 679. 702.  
     minimi digiti, 312.  
     oculi, 50.  
     pollicis manûs, 311.  
         pedis, 723.  
**Air cells of the lung**, 378.  
**Alar ligaments of the knee**, 739.  
**Alveolar plexus**, 149.  
**Ampullæ**, membranous, 789.  
     of the semi-circular canals, 785.  
**Amygdaloid lobe of cerebellum**, 232.  
**Anastomotic artery of brachial**, 280.  
     of femoral, 666.  
**Anconeus muscle**, 319.  
**Angular artery**, 29.  
     vein, 7.  
**Ankle-joint**, 743.  
**Annular ligament of ankle**, anterior, 729.  
     external, 730.  
     internal, 714.  
     ligament of wrist, anterior, 315.  
         posterior, 316.  
             323.  
     protuberance, 203.  
**Annulus of Vieussens**, 351.  
**Anterior commissure**, 223.  
     medullary velum, 234.  
**Anti-helix**, 37.  
**Anti-tragus**, 37.  
     muscle, 38.  
**Aorta**, 362.  
     abdominal, 512. 565.  
     thoracic, 380.  
**Aortic arch**, 362.  
     opening, 564.  
     plexus, 511.  
     sinus, 363.  
**Aperture of the aorta**, 358.  
     of the cavæ, 352.  
     of the coronary arteries, 358.  
         vein, 352.  
     of the Eustachian tube, 132.  
     of the femoral artery, 680.  
     of the larynx, 132.  
     of the mouth, 132.  
     of the nares, 131.  
     for the œsophagus, 132.  
     of the pulmonary artery, 355.  
         veins, 356.  
**Aponeurosis**, epicranial, 3.  
     of external oblique, 466.  
     of the femoral artery, 665.  
     intercostal, 261.  
     of internal oblique, 470.  
     lumbar, 403.  
     palmar, 305.  
     of the pharynx, 129.

- Aponeurosis, plantar, 716.  
     of the soft palate, 133.  
     temporal, 4.  
     of the transversalis muscle,  
         403. 472.  
     vertebral, 407.  
 Appendages of the eye, 34.  
 Appendices epiploicæ, 505.  
 Appendix auriculæ, 351. 356.  
     cæci, 533.  
     vermiformis, 533.  
 Aqua Morgagni, 771.  
 Aqueduct of the cochlea, 788.  
     of Fallopius, 776.  
     of Sylvius, 223.  
     of the vestibule, 784.  
 Aqueous humour, 765.  
 Arachnoid membrane of the brain, 183.  
     of the spine, 424.  
 Arbor vitæ cerebelli, 235.  
     vitæ uteri, 630.  
 Arch of aorta, 362.  
     crural or femoral, 655.  
     of diaphragm, 564.  
     palmar deep, 313.  
         superficial, 306.  
     plantar, 724.  
     of soft palate, 133.  
 Arciform fibres, 202.  
 Areola of the mamma, 248.  
 Arm, dissection of, 273.  
     veins of, 274.  
 Arter. acromialis, inferior, 257.  
     anastomotica brachialis, 280.  
         magna, 666.  
     angularis faciei, 29.  
     aorta abdominalis, 512. 565.  
         thoracica, 362. 380.  
     articulares inferiores, 697.  
         superiores, 697.  
     articularis azygos, 698.  
     auricularis posterior, 6. 84.  
     auditorius, 187. 790.  
     axillaris, 255.  
     basilaris, 187.  
     brachialis, 279.  
     brachio-cephalica, 364.  
     bronchiales, 379. 381.  
     buccalis, 92.  
     capsularis inferior, 566.  
         media, 566.  
         superior, 567.  
     carotis communis dextra, 78.  
         sinistra, 123.  
             365.  
         externa, 81.  
         interna, 21. 107. 188.  
     carpi ulnaris anterior, 300.  
         posterior, 300.  
     Arter. carpi radialis anterior, 297.  
         posterior, 323.  
     centralis retinæ, 49. 767.  
     cerebelli inferior, 187.  
         inferior anterior, 187.  
         superior, 187.  
     cerebri anterior, 189.  
         media, 189.  
         posterior, 188.  
     cervicalis ascendens, 74.  
     cervicalis profunda, 74.  
     choroidea cerebri, 189.  
     ciliares anteriores, 49. 764.  
         posteriores, 49. 764.  
     circumflexa anterior, 258. 268.  
         externa, 671.  
         ilii interna, 481.  
         ilii superficialis, 648.  
         interna, 481. 693.  
         posterior, 258. 268.  
     coccygea, 689.  
     cochlearis, 790.  
     cœliaca, 516.  
     colica dextra, 508.  
         media, 508.  
         sinistra, 509.  
     comes nervi ischiadici, 689.  
         mediani, 303.  
         phrenici, 263.  
     communicans cerebri anterior, 189.  
         posterior,  
             189.  
         palmaris, 306.  
         plantaris, 725.  
     coronaria dextra, 348.  
         labii inferioris, 29.  
         superioris, 29.  
         sinistra, 349.  
         ventriculi, 516.  
     corporis bulbosi, 452.  
         cavernosi, 452.  
     cremasterica, 481.  
     crico-thyroidea, 83.  
     cystica, 518.  
     deferentialis, 561.  
     dentalis anterior, 106.  
         inferior, 91. 96.  
         superior, 93.  
     diaphragmatica, 567.  
     digitales manûs, 307.  
         pedis, 724.  
     dorsales pollicis, 323.  
     dorsalis carpi radialis, 323.  
         carpi ulnaris, 300.  
         indicis, 323.  
         linguæ, 101.  
         pedis, 724. 733.  
         penis, 453.  
         pollicis pedis, 734.

Arter. dorsalis scapulæ, 257. 273.  
     epigastrica, 480.  
         superficialis, 463. 648.  
     ethmoidalis, anterior, 49.  
         posterior, 49.  
     facialis, 29. 83.  
     femoralis, 661. 666.  
     frontalis, 6. 49.  
     gastricæ, 516, 517.  
     gastro-epiploïca, dextra, 517.  
         sinistra, 517.  
     glutea, 601. 687.  
     hæmorrhoidales inferiores, 442.  
     hæmorrhoidalis superior, 510. 604.  
     helicinæ, 621.  
     hepatica, 517. 547.  
     hyoidea lingualis, 101.  
         thyroideæ, 83.  
     hypogastrica, 600.  
     iliaca communis, 568.  
         externa, 568.  
         interna, 599.  
     ileo-colica, 508.  
         lumbalis, 601.  
     incisoria, 96.  
     infra-acromialis, 257.  
         orbitalis, 105.  
         scapularis, 266.  
     innominata, 364.  
     intercostales anteriores, 263.  
         rami anteriores, 264.  
             381.  
         posteriores, 381.  
     intercostalis superior, 74. 382.  
     interlobulares, 547.  
     interossea, 300.  
         anterior, 303.  
         posterior, 322.  
     interosseæ manûs, 323.  
         pedis, 734.  
     intestinales, 507.  
     intra-spinales, 435.  
     ischiadica, 603. 689.  
     labialis inferior, 96.  
     lachrymalis, 48.  
     laryngealis inferior, 169.  
         superior, 83. 168.  
     lingualis, 100.  
     lumbales, 579.  
         rami anteriores, 580.  
         posteriores, 416.  
     magna pollicis manûs, 313.  
         pedis, 725.  
     malleolares, 733.  
     mammaria interna, 73. 263. 480.  
     masseterica, 92.  
     maxillaris interna, 91.  
     mediastinæ, 263. 381.  
     meningeæ media, 17. 91.

Arter. meningeæ parva, 17. 92.  
     meningeæ anteriores, 17.  
         posteriores, 17.  
     mesenterica inferior, 509.  
         superior, 507.  
     metacarpa radialis, 323.  
         ulnaris, 300.  
     metatarsæ, 733.  
     musculo-phrenica, 263.  
     mylo-hyoidea, 91.  
     nasalis, 49.  
         lateralis, 29.  
         septi, 29.  
     nutritia femoris, 679.  
         fibulæ, 713.  
         humeri, 280.  
         tibiæ, 712.  
     obturatoria, 602. 681.  
     occipitalis, 6. 84.  
     œsophageales, 381. 516.  
     ophthalmica, 21. 48.  
     ovariana, 604.  
     palatina inferior, 83.  
         superior, 148.  
     palmaris profunda, 306.  
     palpebralis inferior, 49.  
         superior, 49.  
     pancreaticæ, 516.  
     pancreatico-duodenalis, 507. 518.  
     perforantes femorales, 679. 702.  
         mammaria internæ,  
             263.  
         manûs, 313.  
         pedis, 724.  
     pericardiæ, 381.  
     perinæi superficialis, 445.  
     peronea, 713.  
         anterior, 713.  
     petrosal, 17.  
     pharyngea ascendens, 110.  
     phrenicæ inferiores, 567.  
         superiores, 370.  
     plantaris externa, 719. 724.  
         interna, 719.  
     poplitea, 696.  
     princeps cervicis, 415.  
         pollicis, 313.  
     profunda cervicis, 74. 415.  
         femoris, 662. 678.  
         inferior, 280.  
         superior, 280. 286.  
     pterygoideæ, 92.  
     pterygo-palatina, 149.  
     pudendæ externæ, 648. 662.  
         internæ, 452. 603.  
     pulmonalis, 361. 379.  
         dextra, 361.  
         sinistra, 361.  
     pylorica inferior, 518.

arter. pylorica superior, 517.  
     radialis, 296. 313. 323.  
         indicis, 313.  
 ranina, 101.  
 recurrens interossea posterior, 322.  
     radialis, 297.  
     tibialis, 732.  
     ulnaris anterior, 300.  
         posterior, 300.  
 renales, 566.  
 sacra media, 605.  
 sacro-lateralis, 601.  
 scapularis posterior, 405.  
 sciatica, 603. 689.  
 sigmoidea, 509.  
 spermatica, 561. 567.  
 spheno-palatina, 148.  
 spinales posteriores, 186.  
 spinalis anterior, 186.  
 splenica, 516. 540.  
 sterno-mastoidea, 83.  
 stylo-mastoidea, 84.  
 subclavia dextra, 70.  
     sinistra, 122. 365.  
 sublingualis, 101.  
 submental, 83.  
 subscapularis, 257.  
 superficialis cervicalis, 405.  
     volæ, 297.  
 supra-orbitalis, 6. 49.  
     scapularis, 73. 272.  
     spinalis, 272.  
 tarsea, 733.  
 temporales profundæ, 92.  
 temporalis, 84.  
     anterior, 6.  
     media, 85.  
     posterior, 6.  
     superficialis, 6.  
 thoracica acromialis, 257.  
     alaris, 257.  
     longa, 257.  
     suprema, 257.  
 thyroidea ima, 74.  
     inferior, 73.  
     superior, 82.  
 tibialis antica, 732.  
     postica, 712. 714.  
 tonsillaris, 83.  
 transversalis colli, 73. 405.  
     faciei, 30. 85.  
     perinæi, 445.  
     pontis, 187.  
     pubis, 480.  
 tympanica, 92. 781.  
     inferior, 781.  
     superior, 781.  
 ulnaris, 299. 306.  
 umbilicalis, 600.

Arter. uterina, 604.  
     vaginales hepatis, 547.  
     vaginalis, 604.  
     vertebralis, 72. 177. 186.  
     vesicalis inferior, 601.  
         superior, 602.  
     vestibuli, 790.  
     vidiana, 149.  
 Articular popliteal arteries, 697.  
     nerves, 699.  
 Articulation, acromio-clavicular, 271.  
     astragalo-scapoid, 746.  
     astragalus to os calcis, 745.  
     atlo-axoidean, 179. 181.  
     of bones of the tympanum,  
         780.  
     of carpal bones, 329.  
     carpo-metacarpal, 331.  
     of cervical vertebræ, 179.  
     chondro-costal, 393.  
         sternal, 393.  
     of coccygeal bones, 637.  
     coraco-clavicular, 271.  
     of costal cartilages, 393.  
     costo-clavicular, 182.  
         vertebral, 391.  
     crico-arytænoid, 173.  
         thyroid, 173.  
     of cuneiform bones, 748.  
     cuneiform to cuboid, 748.  
         to scaphoid, 748.  
     of dorsal vertebræ, 393.  
     femoro-tibial or knee, 737.  
     humero-cubital or elbow,  
         324.  
     ilio-femoral or hip, 702.  
     of lower jaw, 89.  
     of lumbar vertebræ, 393.  
     of the metacarpal bones, 330.  
     metacarpo-phalangeal, 332.  
     metatarsal, 748.  
     metatarso-phalangeal, 751.  
     occipito-atloidean, 179.  
         axoidean, 180.  
     os calcis to cuboid, 747.  
         to scaphoid, 746.  
     peroneo-tibial, 742.  
     phalangeal of fingers, 333.  
         of toes, 751.  
     of pubic symphysis, 639.  
     radio-carpal or wrist, 327.  
         cubital inferior, 328.  
         superior, 326.  
     sacro-coccygeal, 637.  
         iliac, 637.  
         vertebral, 636.  
     scaphoid to cuboid, 748.  
         to cuneiform, 747.  
     scapulo-clavicular, 271.



Articulation, scapulo humeral, 287.  
     sterno-clavicular, 182.  
     sternum, pieces of, 393.  
     tarso-metatarsal, 749.  
     temporo-maxillary, 89.  
     thyro-arytænoid, 173.  
     tibio-tarsal or ankle, 743.  
     of vertebræ, 393.  
 Arcus externus diaphragmatis, 564.  
     internus diaphragmatis, 564.  
 Arytæno-epiglottidean folds, 132.  
 Arytænoid cartilages, 171.  
     glands, 136.  
     muscle, 162.  
 Ascending cervical artery, 74.  
     vein, 73.  
     pharyngeal artery, 110.  
     vein, 111.  
 Attollens aurem, 2.  
     oculum, 45.  
 Attrahens aurem, 2.  
 Auditory artery, 790.  
     tube, external, 773.  
     nerve, (o) 195. (d) 791.  
 Auricle of the ear, 37.  
 Auricles of the heart, 347.  
     left, 355.  
     right, 351.  
     structure of, 360.  
 Auriculæ, 351. 356.  
 Auricular artery, posterior, (d) 6. (o) 84.  
     nerves, anterior, 8. 95.  
     inferior, 95.  
     posterior, 8. 40. 115.  
     vein, 7.  
     nerve of vagus, (o) 115. (d) 783.  
 Auriculo-temporal nerve, 8. 94.  
 Auriculo-ventricular aperture, left, 357.  
     right, 354.  
 Auricularis magnus nerve, 8.  
 Axilla, 250  
     dissection of, 245. 249.  
 Axillary artery, 255.  
     glands, 252.  
     plexus, 258.  
     vein, 258.  
 Axis, cœliac, of artery, 516.  
     thyroid, of artery, 73.  
 Azygos, artery, 698.  
     ganglion, 608.  
     veins, (o) 575. (d) 383.  
     uvulæ muscle, 136.  
 Back, dissection of, 398.  
 Base of brain, 206.  
     of the skull, arteries of, 17. 21.  
     dissection of, 13.  
     nerves of, 18. 22.

Basilar artery, 187.  
     sinus, 16.  
 Basilic vein, 275.  
 Beak of the corpus callosum, 210.  
 Biceps femoris muscle, 700. 738.  
     flexor cubiti, 278. 288. 316.  
 Bicuspid teeth, 138.  
 Bile ducts, 519. 529.  
     structure, 532.  
 Biventer cervicis muscle, 411.  
 Biventral lobe, 232.  
 Bladder, 614.  
     ligaments of, 586. 588.  
     connections of, 589.  
     structure of, 614.  
 Bones of the ear, 778.  
     ligaments of, 780.  
     muscles of, 780.  
 Brachial aponeurosis, 277.  
     artery, 279.  
     plexus, 75. 258.  
     veins, 280.  
 Brachialis anticus, 283. 316.  
 Brachio-cephalic artery, 364.  
     vein, left, 367.  
     right, 367.  
 Brain, base of, 206.  
     examination of interior, 213.  
     membranes of, 10. 183.  
     origin of nerves, 190.  
     preservation of, 13.  
     removal of, 12.  
     vessels of, 186.  
 Breast, 247.  
 Bronchial arteries, (o) 381. (d) 379.  
     glands, 385.  
     veins, 379. 381.  
 Bronchus, left, 375.  
     right, 375.  
     structure of, 377.  
 Brunner's glands, 531.  
 Buccal artery, 92.  
     nerve, 94.  
 Buccinator muscle, 28.  
 Bulb of the urethra, 594.  
     artery of, 452. (d) 622.  
     nerve of, 453.  
 Bulbi vestibuli, 628.  
 Bulbous part of the urethra, 619.  
 Bulbus olfactorius, 192.  
 Calamus scriptorius, 236.  
 Calices of the kidney, 553.  
 Caliciform papillæ, 154.  
 Canal of Petit, 769.  
     of the tensor tympani, 777.  
 Capsular arteries, inferior, 566.  
     middle, 566.

- Capsular arteries, superior, 567.  
     veins, 571.  
     ligament of the hip, 703.  
         of the knee, 737.  
         of the shoulder, 288.  
         of the thumb, 331.  
 Capsule of crystalline lens, 771.  
     of Glisson, 546.  
     supra-renal, 554.  
 Caput coli, 533.  
     gallinaginis, 618.  
 Cardiac nerve, inferior, (o) 121. (d) 373.  
     middle, (o) 121. (d) 373.  
     of pneumo-gastric, (o) 116.  
         371. (d) 350. 371.  
     superior, (o) 120. (d) 350.  
         373.  
     plexus, 350. 373.  
     veins, 349.  
 Carneæ columnæ, 353. 357.  
 Carotid artery, external, 81.  
     internal, (d) 21. 188. (c)  
         107.  
     left common, 123. 365.  
     right common, 78.  
     plexus, 22  
 Carpal artery, radial anterior, 297.  
     posterior, 323.  
     ulnar anterior, 300.  
     posterior, 300.  
 Carpo-metacarpal articulation, 331.  
 Cartilage, arytenoid, 171.  
     cricoid, 170.  
     cuneiform, 171.  
     of the ear, 38.  
     thyroid, 170.  
     triangular of the nose, 141.  
 Cartilages of the nose, 32.  
     of Santorini, 171.  
     of trachea, 174.  
 Caruncula lachrymalis, 36.  
 Carunculæ myrtiformes, 626.  
 Cava, inferior, 570.  
     superior, 366.  
 Cavernous body, 620.  
     artery of, (o) 452. (d)  
         621.  
     plexus, 22.  
     sinus, 16.  
 Cavities of the heart, 350.  
 Cavity of the omentum, 503.  
 Central artery of the retina, (o) 49. (d)  
     767.  
     pillar of the cochlea, 786.  
     point of the perinæum, 447.  
 Centrum ovale cerebri, 214.  
 Cephalic vein, 275.  
 Cerebellar arteries, inferior, 187.  
     superior, 187.  
 Cerebellum, form of, 229.  
     lobes of, 231.  
     structure of, 233.  
 Cerebral artery, anterior, 189.  
     middle, 189.  
     posterior, 188.  
     protuberance, form, 203.  
         structure, 204.  
 Cerebrum, division into lobes, 207.  
     form of, 205.  
     structure, 226.  
 Cervical fascia, 55. 62.  
     ganglion, inferior, 121.  
         middle, 121.  
         superior, 119.  
     glands, 60.  
     nerves, anterior branches, 75. 177.  
         posterior, 177. 399. 412.  
     plexus of nerves, 76.  
         deep branches,  
             77.  
         superficial, 59.  
 Cervicalis, ascendens artery, 74.  
     muscle, 409.  
     vein, 73.  
     profunda artery, (o) 74. (d)  
         415.  
         vein, 73. 416.  
     superficialis nerve, 59. 61.  
 Cervico-facial nerve, 41.  
 Cervix uteri, 629.  
     vesicæ, 591.  
 Chamber of the eye, anterior, 765.  
     posterior, 765.  
 Cheeks, 138.  
 Chiasma of the optic nerves, 193.  
 Chondro-costal articulations, 393.  
     sternal articulations, 393.  
 Chorda tympani nerve, (o) 151. (d) 96.  
 Chordæ tendineæ, 354.  
     vocales, 166.  
     Willisii, 11.  
 Choroid artery of the brain, 189. 222.  
     coat of the eye, 759.  
     plexuses of the brain, 222. 238.  
     veins of the eye, 761.  
         of the brain, 222.  
 Choroidal epithelium, 761.  
 Cilia, 34.  
 Ciliary arteries, (o) 49. (d) 764.  
     ligament, 762.  
     muscle, 762.  
     processes of the choroid, 760.  
         of the suspensory liga-  
         ment, 769.  
     nerves of nasal, (o) 47. (d) 765.  
         of lenticular ganglion, 48.  
         765.  
 Circle of Willis, 189.

- Circular sinus, 16.  
 Circumflex artery, anterior, 268.  
     external, 671.  
     iliac artery, deep, 481. 569.  
         superficial, 648.  
         internal, 481. 693.  
         posterior, 268.  
     nerve, (o) 259. (d) 268.  
 Clavicular cutaneous nerves, 60.  
 Clitoris, 625.  
 Cochlea, 785.  
     nerve of, 791.  
     vessels of, 790.  
 Coccygeal artery, 689.  
     muscle, 584.  
     nerve, 420. 607.  
 Cœcum coli, 533.  
     connections of, 498.  
     structure of, 535.  
 Cœliac artery, 516.  
     plexus, 522.  
 Colic artery, left, 509.  
     middle, 508.  
     right, 508.  
     veins, 508. 510.  
 Colon, 497—499.  
     course of, 497.  
     structure of, 535.  
 Columnæ carneæ, 353.  
 Columns of the cord, 432.  
     vagina, 627.  
 Comes nervi ischiadici artery, 689.  
     phrenici artery, 263. 370.  
 Commissure, anterior, 223.  
     of the cerebellum, 235.  
     of the cord, 432. 433.  
     great, 228.  
     of the optic nerves, 193.  
     posterior, 224.  
     soft, 223.  
 Commissural fibres of the medulla, 202.  
 Communicating artery of anterior cere-  
     bral, 189.  
     of posterior cere-  
     bral, 189.  
     in the palm, 306.  
     saphenous nerve, 699.  
         707.  
 Complexus muscle, 410.  
 Compressor of the nose, 25.  
     of the urethra, 450.  
 Conarium, 225.  
 Concha, 37.  
 Coni vasculosi, 559.  
 Conical papillæ, 154.  
 Conjoined tendon, 472.  
 Conjunctiva, 36.  
 Conoid ligament, 271.  
 Constrictor inferior, 130.  
 Constrictor of the fauces, 135.  
     middle, 130.  
     superior, 130.  
     urethræ, 450.  
 Convolutions of the brain, 212.  
     of corpus callosum, 212.  
     of hemisphere, 212.  
     of longitudinal fissure, 212.  
     of Sylvian fissure, 208.  
 Coraco-brachialis muscle, 278.  
     clavicular articulation, 271.  
     humeral ligament, 288.  
 Cordiform tendon, 563.  
 Cords of the abdominal wall, 489.  
 Cornea, 757.  
     structure, 758.  
 Cornicula laryngis, 171.  
 Cornua of lateral ventricle, 216.  
 Corona glandis, 594.  
 Coronary vessels of the heart, 348.  
     of the lips, 29.  
     artery of the stomach, 516.  
     ligament of the liver, 506.  
     plexus of the stomach, 522.  
     plexuses of the heart, 350.  
     sinus, 349.  
     vein of the stomach, 518.  
 Corpora albicantia, 209.  
     Arantii, 355. 358.  
     cavernosa, 593. 620.  
     Malpighiana, 539. 552.  
     mamillaria, 209.  
     olivaria, 199. 200.  
     pyramidalia anteriora, 198.  
         posteriora, 199.  
     quadrigemina, 226.  
     restiformia, 175. 177.  
 Corpus callosum, 210. 214.  
     ciliare, 761.  
     dentatum cerebelli, 235.  
     denticulatum, 426.  
     fimbriatum, uteri, 633.  
     geniculatum externum, 225.  
         internum, 225.  
     Highmori, 557.  
     luteum, 632.  
     olivare, 199. 200.  
     spongiosum urethræ, 593. 622.  
     striatum, 219.  
     thyroideum, 124.  
 Corpuscles of Malpighi, 539. 552.  
 Corrugator supercillii muscle, 24.  
 Cortex of the tongue, 158.  
 Cortical substance of the kidney, 550.  
 Costo-clavicular ligament, 182.  
     coracoid membrane, 254.  
     transverse ligaments, 392.  
 Cotyloid ligament, 703.  
 Covered band of Reil, 212.

- Cowper's glands, 451.
- Cranial aponeurosis, 3.
  - nerves, 18. (o) 190.
- Cremaster muscle, 471.
- Cremasteric artery, 478. 481.
  - fascia, 471.
- Cribriform fascia, 649.
- Crico-arytænoid articulation, 173.
  - muscle, lateral, 163.
  - posterior, 162.
- thyroid articulation, 173.
  - membrane, 173.
  - muscle, 162.
- Cricoid cartilage, 170.
- Crista vestibuli, 784.
- Crucial ligaments, 740.
- Crura cerebelli, 234.
  - cerebri, 208.
  - of the diaphragm, 563.
  - of the fornix, 225.
- Crureus muscle, 669.
- Crural arch, 655.
  - deep, 479.
  - canal, 657.
  - hernia, 490. 658.
  - nerve, (o) 578. (d) 671.
  - ring, 491. 658.
  - sheath, 491. 656.
- Crypts of Lieberkuehn, 530.
- Crystalline lens, 770.
  - structure, 771.
  - capsule, 771.
- Cupola cochleæ, 786.
- Cuneiform articulations, 748.
  - cartilages, 171.
- Cutaneous nerves of the abdomen, 461.
  - of the arm, 276.
  - of the back, 399.
  - of the buttock, 683.
  - of the face, 40.
  - of the foot, back, 728.
    - sole, 714.
  - of the forearm, 291.
  - of the hand, back, 292.
    - 301.
    - palm, 302.
  - of the head, 7.
  - of the leg, back, 706.
    - front, 728.
  - of the neck, behind,
    - 399.
    - fore part,
      - 59. 61.
  - of the perinæum, 445.
  - of the shoulder, 267.
  - of the thigh, back, 700.
    - front, 651.
  - of the thorax, 246.
- Cystic artery, 518.
- Cystic duct, 548.
  - plexus of nerves, 523.
- Dartoid tissue, 464.
- Decussation of the pyramids, 201.
- Deep cervical artery, (o) 74. (d) 415.
  - crural arch, 479.
  - transverse muscle of perinæum, 448.
- Deferential artery, 561.
- Deltoid ligament, 744.
  - muscle, 267.
- Dens sapientiæ, 138.
- Dental artery, anterior, 106.
  - inferior, 91. 96.
  - superior, 93.
- nerve, anterior, 105.
  - inferior, 95.
  - posterior, 105.
- Dentate fascia, 221.
  - ligament, 426.
- Denticulate lamina, 787.
- Descendens noni nerve, 81.
- Depressor anguli oris, 28.
  - epiglottidis, 163.
  - labii inferioris, 28.
  - alæ nasi, 26.
- Diaphragm, 390. 562.
  - arteries of, 370. 567.
  - plexus of, 521.
- Digastric muscle, 79.
  - nerve, 40.
- Digital arteries of plantar, 724.
  - of radial, 313.
  - of tibial, anterior, 725.
  - of ulnar, 307.
- nerves of median, 308.
  - of plantar, 720.
  - of radial, 292.
  - of ulnar, 307.
- Dilator of the nose, 25.
- Dissection of the abdomen, 458.
  - of the abdominal cavity, 493.
  - of the abdominal wall, 459.
  - of the anterior commissure, 224.
  - of the arm, 273.
  - of the axilla, 245.
  - of the back, 398.
  - of the base of the skull, 13.
  - of the brain, membranes, and
    - nerves, 183.
  - of the buttock, 682.
  - of the cardiac plexus, 372.
  - of the carotid artery, internal,
    - 107.
  - of the carotid plexus, 21.
  - of the cerebellum, 229.
  - of the cerebrum, 205.
  - of the corpus callosum, 210.
    - 214.



Dissection of the corpus striatum, 219.  
 of the crus cerebri, 208.  
 of the external ear, 37.  
 of the internal ear, 773.  
 of the eighth nerve, 111.  
 of the eye, 755.  
     lids, 34.  
 of the face, 22.  
 of femoral hernia, 490.  
 of the fifth ventricle of the brain, 217.  
 of the foot, back, 727.  
     sole, 715.  
 of the forearm, 289.  
     back, 316.  
     front, 289.  
 of the fourth ventricle, 235.  
 of the glosso-pharyngeal nerve, 111.  
 of the hand, back, 290.  
     palm, 304.  
 of the head, deep parts, 106.  
     external parts, 1.  
     internal parts, 9.  
 of the heart, 345.  
 of the hypogastric plexus, 510.  
 of the inferior maxillary nerve, 85. 90.  
 of the inguinal hernia, 482.  
     region, 482.  
 of the internal maxillary artery, 85. 90.  
 of Jacobson's nerve, 782.  
 of the labyrinth, 784.  
 of the larynx, 161.  
     cartilages, 169.  
     muscles, 162.  
     nerves, 167.  
 of the lateral ventricles, 215.  
 of the left side of the neck, 122.  
 of the leg, back, 704.  
     front, 727.  
 of the ligaments of atlas and axis, 179.  
 of the ligaments of atlas and occiput, 179.  
 of the ligaments of axis and occiput, 180.  
 of the ligaments of clavicle and scapula, 271.  
 of the ligaments of hip-joint, 702.  
 of the ligaments of jaw, 89.  
 of the ligaments of lower limb, 737.  
 of the ligaments of pelvis, 636.  
 of the ligaments of ribs, 391.  
 of the ligaments of shoulder, 287.

Dissection of the ligaments of upper limb, 324.  
 of the ligaments of the vertebræ, 393.  
 of the lower limb, 645.  
 of Meckel's ganglion, 144.  
 of the medulla oblongata, 197.  
 of the neck, 53.  
 of the neck, anterior triangle, 60. 62.  
     posterior triangle, 56.  
 of the ninth nerve, 111.  
 of the nose, 139.  
 of the ophthalmic of the fifth nerve, 18. 42.  
 of the orbit, 42.  
 of the otic ganglion, 151.  
 of the pelvis, female, 594.  
     side view, 595.  
 of the pelvis, male, 582.  
     side view, 583.  
 of the perinæum, female, 455.  
     male, 437.  
 of the pharynx, 127.  
 of the pneumo-gastric nerve, 111.  
 of the pons, 203.  
 of the popliteal space, 694.  
 of the portio dura nerve, 39. 149.  
 of the portio mollis nerve, 789.  
 of the pterygoid region, 85.  
 of the sacral plexus, 606.  
 of the saphenous opening, 653.  
 of the semilunar ganglia, 520.  
 of the shoulder, 267.  
 of the soft palate, 133.  
 of the solar plexus, 520.  
 of the spermatic cord, 476.  
 of the spinal cord, 423.  
 of the submaxillary region, 97.  
 of the superior maxillary nerve, 105.  
 of the testis, 555.  
 of the thigh, back, 694.  
     front, 645.  
 of the third ventricle, 222.  
 of the thorax, 336.  
 of the tongue, 153.  
 of the triangular space of the thigh, 660.  
 of the tympanum, 775.  
     vessels and nerves, 782.  
 of the upper limb, 244.  
 of the vena cava inferior, 564.  
 of the vidian nerve, 145.  
 Divisions of the cord, 432.  
 Dorsal artery of the foot, 724. 733.

- Dorsal artery of the penis, 453. (d) 465.  
     of the tongue, 101.  
     of the scapula (o) 257. (d) 273.  
     nerves, anterior branches, 389. 264.  
         posterior branches, 414.  
     of the penis, (o) 453. (d) 465.  
 Dorsi-spinal veins, 416.  
 Ductus ad nasum, 53.  
     arteriosus, 361.  
     communis choledochus, 519.  
     cysticus, 548.  
     ejaculatorius, 614.  
     hepaticus, 543.  
     lymphaticus, 75. 386.  
     pancreaticus, 537.  
     Stenonis, 3.  
     thoracicus, 123. 386.  
     Whartoni, 103.  
 Duodenum, connections, 514.  
     peritonæum of, 505.  
     structure, 527.  
 Dura mater, 10.  
     of the cord, 423.  
     nerves of, 426.  
     vessels of, 426.  
 Ear, external, 37.  
     internal, 773.  
 Eighth nerve, 20. 112. (o) 195.  
 Elastic layers of cornea, 758.  
 Elbow-joint 324.  
 Eminentia collateralis, 217.  
     teres, 236.  
 Encephalon, 205.  
 Endocardium, 360.  
 Endolymph, 789.  
 Epididymis, 559.  
 Epigastric artery, 480. 569.  
     superficial, 648.  
     region of the abdomen, 494.  
     veins, 481.  
 Epiglottidean gland, 172.  
 Epiglottis, 171.  
 Epiploon, 503.  
 Erector clitoridis, 456.  
     penis, 447.  
     spinæ, 409.  
 Ethmoidal arteries, 49.  
 Eustachian tube, cartilaginous part, 132.  
     osseous part, 777.  
     valve, 352.  
 Expansion from the vasti, 770.  
 Extensor carpi radialis brevis, 317.  
     longus, 317.  
     carpi ulnaris, 319.  
     digiti minimi, 319.  
     digitorum brevis, 734.  
     communis, 318.  
 Extensor digitorum longus pedis, 731.  
     indicis, 321.  
     ossis metacarpi, 320.  
     proprius pollicis, 731.  
     primi internodii pollicis, 320.  
     secundi internodii pollicis, 321.  
 External cutaneous nerves of arm, 276.  
     cutaneous nerve of thigh, (o) 577. (d) 651.  
 Eye, 755.  
     brows, 34.  
     globe, 755.  
     lashes, 34.  
     lids, 34.  
     nerves of, 37.  
     structure, 34.  
     vessels, 36.  
 Facial artery, (d) 29. (o) 83.  
     nerve, (d) 39. (c) 150. (o) 195.  
     vein, 29.  
 Falciform ligament of the liver, 505.  
     border of saphenous opening, 654.  
 Fallopian tube, 597. 633.  
 Falx cerebelli, 14.  
     cerebri, 10.  
 Fascia axillary, 246.  
     brachial, 277.  
     cervical, deep, 55. 62.  
     costo-coracoid, 254.  
     cremasteric, 471.  
     cribriform, 649.  
     dentata, 221.  
     of the forearm, 293.  
     iliac, 574.  
     intercolumnar, 468.  
     intermuscular of the humerus, 285.  
         of the thigh, 770.  
     lata, 653.  
     of the leg, 707. 727.  
     lumborum, 403.  
     obturator, 582.  
     palmar, 305.  
     pelvic, 582.  
     perinæal, deep, 449.  
         superficial 444.  
     plantar, deep, 716.  
     propria, 659.  
     of the quadratus, 574.  
     recto-vesical, 585.  
     spermatic, 468.  
     temporal, 4.  
     transversalis, 476.  
 Fasciculus teres, 236.  
 Femoral arch, 655.  
     artery, 661. 666.  
     canal, 657.  
     hernia, 490. 658.

- Femoral ring, 491. 658.  
     sheath, 491. 657.  
         interior of, 657.  
     vein, 662. 667.  
 Femoro-tibial articulation, 737.  
 Fenestra ovalis, 776.  
     rotunda, 776.  
 Fibres of the cerebrum, 226.  
     of the cerebellum, 234.  
 Fibro-cartilage. See Interarticular.  
 Fifth nerve, 19. 194.  
 Fillet of the corpus callosum, 210.  
     of the olivary body, 200. 205. 226.  
 Fimbriæ of the Fallopiian tube, 633.  
 First nerve, (o) 191 (d) 143. (c) 18.  
 Fissure of the cerebrum, 211.  
     longitudinal, 542.  
     of Sylvius, 207.  
     transverse, 542.  
     for vena cava, 543.  
 Fissures of Santorini, 39.  
     of the cord, 431.  
 Flexor accessorius muscle, 722.  
     brevis minimi digiti, 312.  
         pedis, 723.  
     carpi radialis, 295. 315.  
         ulnaris, 296.  
     digitorum brevis pedis, 718.  
         longus pedis, 711. 721.  
         profundus, 302. 309.  
         sublimis, 298. 309.  
     pollicis longus, 303. 310.  
         pedis, 710. 722.  
     pollicis brevis, 311.  
         pedis, 723.  
 Flocculus cerebelli, 232.  
 Follicles Meibomian, 36.  
     ceruminous, 774.  
     solitary, 530. 536.  
 Foramen centrale of the eye, 767.  
     of Monro, 219.  
     ovale, 351.  
     of Winslow, 504.  
 Foramina Thebesii, 352.  
 Forearm, dissection of, 289.  
     cutaneous nerves, 291.  
     veins, 290.  
 Fornix, 218. 225.  
 Fossa-hemispherica, 784.  
     semi-elliptica, 784.  
     ischio-rectal, 440.  
     navicular of the urethra, 619.  
         of the pudendum, 625.  
     ovalis, 351.  
 Fossæ of abdominal wall, 489.  
 Fourth nerve, (o) 193. (c) 19. (d) 44.  
     ventricle, 235.  
 Fovea semi-elliptica, 784.  
     hemispherica, 784.  
     Foveæ of fourth ventricle, 236.  
 Frænulum labii, 138.  
 Frænulum linguæ, 138.  
     præputii, 464.  
 Frontal artery, 6. 49.  
     nerve, 44.  
     vein, 7.  
 Fungiform papillæ, 154.  
 Funiculus cuneatus, 199.  
 Galen, veins of, 221.  
 Ganglia, cervical, inferior, 121.  
     middle, 121.  
     superior, 119.  
     lumbar, 578.  
     sacral, 608.  
     semilunar, 521.  
     of spinal nerves, 429.  
     thoracic, 387.  
 Ganglion of the vagus, 114.  
     azygos, 608.  
     Gasserian, 19.  
     impar, 608.  
     jugular, 112.  
     lenticular, 48.  
     Meckel's 145.  
     ophthalmic, 48.  
     otic, 152.  
     petrosal, 113.  
     spheno-palatine, 145.  
     submaxillary, 102.  
     thyroid, 121.  
 Gall bladder, 547.  
     structure, 547.  
 Gastric, arteries, 516.  
     plexus, 522.  
     vein, 518.  
 Gastro-colic omentum, 503.  
     epiploic arteries, 517.  
         veins, 518.  
     hepatic omentum, 502.  
 Gastrocnemius, muscle, 708.  
 Gemellus inferior muscle, 691.  
     superior muscle, 691.  
 Genio-hyo-glossus, 100. 158.  
     hyoid muscle, 100.  
 Genito-crural nerve, (o) 577. (d) 478. 651.  
 Gimbernati's ligament, 656.  
 Gland, epiglottidean, 172.  
     lachrymal, 44.  
     parotid, 30.  
     pineal, 225.  
     pituitary, 210.  
     prostate, 611.  
     sublingual, 103.  
     submaxillary, 97.  
 Glands, arytenoid, 136.  
     axillary, 252.  
     bronchial, 385.

- Glands, Bartoline's, 628.  
 Brunner's, 531.  
 cardiac, 385.  
 cervical, 60.  
 ceruminous, 774.  
 concatenate, 60.  
 Cowper's 451.  
 inguinal, 463. 648.  
 intercostal, 385.  
 intestinal, 530.  
 labial, 138.  
 laryngeal, 167.  
 lingual, 160.  
 lumbar, 575.  
 mammary, 247.  
 mediastinal, 385.  
 Meibomian, 36.  
 mesenteric, 508.  
 molar, 82.  
 odoriferous, 464.  
 œsophageal, 385.  
 of Pacchionus, 11.  
 pelvic, 610.  
 Peyer's, 531.  
 popliteal, 700.  
 solitary, 530.  
 tracheal, 175.
- Glans of the clitoris, 626.  
 of the penis, 594.
- Glasserian fissure, 776.
- Glenoid ligament, 288.
- Glisson's capsule, 546.
- Globus major epididymis, 559.  
 minor epididymis, 559.
- Glosso-pharyngeal nerve, (o) 195. (d) 112. 160.
- Glottis, 165.
- Gluteal artery, (o) 601. (d) 687.  
 nerve, superior, 608. 687.  
 nerves, inferior, 690.
- Gluteus maximus muscle, 684.  
 medius muscle, 686.  
 minimus muscle, 688.
- Graafian vesicles, 632.
- Gracilis muscle, 674.
- Great omentum, 503.
- Grey nucleus of the cord, 433.  
 substance of the cord, 433.  
 of the corpus striatum, 220.  
 of the medulla oblongata, 202. 238.  
 of the third ventricle, 223.
- Grey tubercle of Rolando, 203.
- Gustatory nerve, 96. (d) 101. 160.
- Gyrus fornicatus, 212.
- Ham, 695.
- Hamulus laminæ spiralis, 787.
- Hand, 304.
- Hand, dissection of, 304.
- Hæmorrhoidal artery, inferior, 442.  
 middle, 602.  
 superior, (o) 510.  
 (d) 604.  
 nerve, inferior, 442.  
 plexus, 609.
- Head, dissection of, 1.
- Heart, 345.  
 constituents, 347.  
 dissection of, 345.  
 position, 346.  
 structure of, 353.
- Helicis major muscle, 38.  
 minor muscle, 38.
- Helicotrema, 787.
- Helix, 37.
- Hepatic artery, 517. (d) 547.  
 cells, 545.  
 ducts, 543. 548. (o) 546.  
 plexus, 522.  
 veins, 547.
- Hernia, crural or femoral, 490.  
 inguinal, external, 483.  
 internal, 486.  
 umbilical, 488.
- Hiatus cochleæ, 787.
- Hip-joint, 702.
- Hippocampus, major, 220.  
 minor, 220.
- Hollow before elbow, 294.
- Humero-cubital articulation, 324.
- Hyaloid membrane, 769.
- Hymen, 626.
- Hyo-glossus muscle, 99. 157.  
 glossal membrane, 156.
- Hyoid bone, 169.
- Hypochondriac region of abdomen, 494.
- Hypogastric plexus of nerves, 512.  
 region of the abdomen, 494.
- Hypoglossal nerve, (o) 196. (c) 117.  
 (d) 80. 102. 160.
- Ileo-cæcal valve, 534.  
 colic artery, 508.  
 valve, 534.
- Ileum intestine, connections of, 497.  
 structure of, 528.
- Iliac artery, common, 568.  
 external, 568.  
 internal, 599.  
 fascia, 574.  
 region of the abdomen, 494.  
 vein, common, 570.  
 external, 570.  
 internal, 605.
- Iliacus muscle, 573. 681.
- Ilio-femoral articulation, 702.  
 hypogastric nerve, 462. 475. 577.



- Ilio-inguinal nerve, (d) 462. 475. (o) 577.  
     lumbar artery, 601.  
 Incisor branch of nerve, 96.  
     teeth, 139.  
 Incus, 779.  
 Indicator muscle, 321.  
 Inferior cornu of the lateral ventricle, 217.  
 Inferior maxillary nerve, (o) 19. (d) 92.  
 Infra-costal muscle, 389.  
     orbital artery, 105.  
         nerve, 41. 105.  
         vein, 106.  
     scapular artery, 266.  
     trochlear nerve, 47.  
 Infra-spinatus muscle, 269.  
 Infundibulum of the brain, 209.  
     of the cochlea, 786.  
 Inguinal canal, 483.  
     glands, 463.  
     hernia, external, 483.  
         internal, 486.  
     region of the abdomen, 494.  
 Innominate artery, 364.  
     veins, 367.  
 Interarticular cartilage of the jaw, 90.  
     of the hip, 704.  
     of the knee, 741.  
     of the ribs, 392.  
     of the scapula, 271.  
     sterno-clavicular,  
         182.  
     of the vertebræ,  
         395.  
     of the wrist, 329.  
 Interclavicular ligament, 182.  
 Intercolumnar fascia, 468.  
     fibres, 468.  
 Intercostal aponeurosis, 261. 389.  
     arteries, anterior branches, 264.  
         381.  
         posterior branches,  
             382.  
     artery, superior, (o) 74. (d)  
         382.  
     muscle, external, 261.  
     internal, 262.  
     nerves, 389. (d) 264. 474.  
     nerves, cutaneous anterior, 247.  
     nerves, cutaneous lateral, 247  
     veins, superior, 382.  
 Intercosto-humeral nerve, (o) 247. (d)  
     277.  
 Intestine, large, 532.  
     small, 527.  
 Intermuscular septa of the arm, 285.  
     of the thigh, 770.  
 Internal cutaneous nerve of arm, 276. 282.  
     291.  
 Internal cutaneous nerve of thigh, (d)  
     652. (o) 672.  
 Interosseous arteries of the foot, 734.  
     of the hand, 323.  
         artery, anterior, 303.  
         posterior, 322.  
     ligament of the arm, 327.  
         of the leg, 743.  
     muscles of the foot, 725.  
         of the hand, 314.  
     nerve, anterior, 304.  
         posterior, 322.  
 Interspinal muscles, 418.  
 Intertransverse muscles, 177. 418.  
 Intervertebral substance, 395.  
 Intestinal arteries, 507. 532.  
     canal divisions, 495.  
     structure, 528. 535.  
 Intra-spinal arteries 435.  
     veins, 435.  
 Iris, 762.  
     structure of, 763.  
 Ischio-rectal fossa, 440.  
 Island of Reil, 208.  
 Isthmus faucium, 132.  
     of the thyroid body, 124.  
     of the uterus, 630.  
 Iter a tertio ad quartum ventriculum, 223.  
     ad infundibulum, 222.  
 Jacob's membrane, 766.  
     structure, 768.  
 Jacobson's nerve, (o) 113. (d) 782.  
 Jejunum, connections of, 497.  
     structure, 528.  
 Joint, ankle, 743.  
     elbow, 324.  
     hip, 702.  
     knee, 737.  
     lower jaw, 89.  
     shoulder, 287.  
     wrist, 327.  
 Jugular ganglion, 112.  
     vein, anterior, 65.  
         external, 55.  
         internal, 79. 109.  
 Kidney, 549.  
     connections of, 500.  
     structure, 551.  
     vessels of, 552.  
 Knee of the corpus callosum, 210.  
 Knee-joint, 737.  
 Labia pudendi externa, 625.  
     interna, 626.  
 Labial glands, 138.  
     artery, inferior, 96.  
     nerve, 96.  
 Labyrinth, membranous, 788.

- Labyrinth, osseous, 783.  
 Lachrymal artery, 48.  
     canals, 52.  
     duct, 53.  
     gland, 44.  
     nerve, 44.  
     point, 34. 52.  
     sac, 53.  
 Lacteal ducts, 249.  
 Lacunæ of the urethra, 619.  
 Lamina cinerea, 210.  
     spiralis cochleæ, 787.  
 Laminæ of cerebellum, 233.  
     of the lens, 771.  
 Large intestine connections, 497.  
     structure and form of 532.  
 Laryngeal arteries, 168.  
     nerve, external, 115.  
         inferior, (o) 116. (d)  
         168.  
         superior, (o) 115. (d)  
         168.  
     pouch, 166.  
 Larynx, 161.  
     aperture of, 164.  
     cartilages of, 170.  
     interior of, 164.  
     muscles, 162.  
     nerves, 168.  
     ventricle, 165.  
     vessels, 168.  
 Lateral column of the medulla, 198. 201.  
     of the cord, 432.  
     sinus, 15.  
     ventricles, 216.  
 Latissimus dorsi, 260. 401.  
 Laxator tympani, 781.  
 Leg, dissection of the back, 704.  
     front, 727.  
 Lens of the eye, 770.  
     structure of, 771.  
 Lenticular ganglion, 48.  
 Levator anguli oris, 28.  
     scapulæ, 404.  
     ani, 441. 584.  
     glandulæ thyreoidæ, 124.  
     labii superioris, 27.  
         alæque nasi, 25.  
     menti, 27.  
     palati, 134.  
     palpebræ superioris, 45.  
 Levatores costarum, 421.  
 Lieberkuehn's crypts, 530.  
 Ligament of the lung, 339.  
 Ligaments of the bladder, 586. 588.  
     of the larynx, 172.  
     of the ovary, 632.  
     of the pinna, 39.  
     of the uterus, 596.  
 Ligament, acromio-clavicular, 271.  
     alar of the knee, 739.  
     annular, anterior of the ankle,  
         729.  
         external of the ankle  
         730.  
         internal of the ankle,  
         714.  
     anterior of the wrist,  
         315.  
     posterior of the wrist,  
         316. 323.  
     anterior, special, of ankle, 744.  
         of elbow-joint,  
         325.  
         of knee-joint,  
         739.  
         of wrist-joint,  
         328.  
     astragalo-scaploid, 746.  
     atlo-axoid, anterior, 179.  
         posterior, 179.  
         transverse, 181.  
     calcaneo-astragaloid, 745.  
     calcaneo-cuboid, 747.  
     calcaneo-scaploid, 746.  
     capsular of the hip, 703.  
         of the knee, 737.  
         of the shoulder, 288.  
         of the thumb, 331.  
     carpal, dorsal, 329.  
         palmar, 329.  
     carpo-metacarpal, 331.  
     chondro-sternal, 393.  
     common, anterior, of vertebræ,  
         394.  
     common, posterior, 394.  
     conoid, 271.  
     coraco-acromial, 272.  
         clavicular, 271.  
         humeral, 288.  
     costo-clavicular, 182.  
     coracoid, 254.  
         transverse, anterior, 392.  
         middle, 393.  
         posterior, 392.  
     costo-vertebral, 392.  
     cotyloid, 703.  
     crico-thyroid, 173.  
     crucial, 740.  
     deltoid, 744.  
     dorsal of the carpus, 294.  
     glenoid, 288.  
     ilio-femoral, 704.  
         lumbar, 639.  
     interarticular of the clavicle,  
         182.  
         of the hip, 704.  
         of the jaw, 90.

Ligament, interarticular of the knee, 741.  
     of the pubes, 640.  
     of the ribs, 392.  
     of the wrist, 329.  
 - interclavicular, 182.  
 interosseous of astragalus and  
     os calcis, 746.  
 interosseous of carpus, 329.  
     332.  
 interosseous of cuneiform bones,  
     748. 750.  
 interosseous of metacarpal bones,  
     332.  
 interosseous of metatarsal bones,  
     749.  
 interosseous of radius and ulna,  
     327.  
 interosseous of the scaphoid and  
     cuboid, 748.  
 interosseous of the tibia and  
     fibula, 743.  
 interosseous, inferior, of the  
     tibia and fibula, 743.  
 interspinal, 297.  
 intertransverse, 397.  
 intervertebral, 395.  
 lateral, external of the ankle,  
     744.  
 lateral, internal, 744.  
 lateral, external of the carpus,  
     328.  
 lateral, internal, 323.  
 lateral, external of the elbow,  
     325.  
 lateral, internal, 325.  
 lateral, phalangeal of the foot,  
     751.  
 lateral, phalangeal of the hand,  
     332.  
 lateral, external of the jaw, 89.  
 lateral, internal, 89.  
 lateral, external of the knee, 738.  
 lateral, internal, 738.  
 lateral, external of the wrist,  
     328.  
 lateral, internal, 328.  
 long plantar, 747.  
 metacarpal, dorsal, 330.  
     palmar, 330.  
 metatarsal, dorsal, 748.  
     palmar, 748.  
 mucous, 739.  
 obturator, 639.  
 occipito-atloid, anterior, 179.  
     posterior, 179.  
 occipito-axoid, 180.  
 odontoid, 180.  
 orbicular of the radius, 326.  
 of the patella, 739.

Ligament, peroneo-tibial, 742.  
     of Poupart, 469.  
     posterior of ankle, 744.  
         of elbow, 325.  
         of knee, 739.  
         of wrist, 328.  
     proper of the scapula, 271.  
     pubic anterior, 639.  
         superior, 640.  
     round of the hip, 704.  
     round of the radius and ulna, 327.  
     sacro-coceygeal, anterior, 637.  
         posterior, 637.  
     sacro-iliac, anterior, 638.  
         posterior, 638.  
     sacro-sciatic, large, 638. 693.  
         small, 638. 693.  
     sacro-vertebral, 637.  
     of the scapula, anterior, 272.  
         posterior, 271.  
     sterno-clavicular, 182.  
     stylo-hyoid, 107.  
         maxillary, 90.  
     sub-pubic, 640.  
     supra-spinous, 397.  
     suspensory of penis, 464.  
     tarso-metatarsal, dorsal, 749.  
         lateral, 750.  
         plantar, 749.  
     thyro-hyoid, 172.  
         arytænoid, 166.  
     tibio-tarsal, 744.  
     transverse of the atlas, 181.  
         of the fingers, 306.  
         of the hip, 703.  
         of the knee, 742.  
         of metacarpus, 314.  
         of metatarsus, 725.  
         of the toes, 717.  
     trapezoid, 271.  
     triangular of the abdomen, 469.  
         of the urethra, 449.  
     of Winslow, or posterior, 739.  
 Ligamentum arcuatum, 564.  
     denticulatum, 426.  
     latum pulmonis, 339.  
     longum plantæ, 747.  
     mucosum, 739.  
     nuchæ, 401.  
     patellæ, 739.  
     subflavum, 396.  
     teres, 704.  
 Limbus luteus, 766.  
 Linea alba, 467.  
     semilunaris, 474.  
 Lineæ transversæ, 474.  
 Lingual artery, 100.  
     glands, 160.  
     nerve, 96. (d) 101.

- Lingual vein, 101.  
 Lingualis muscles, 159.  
 Lips, 138.  
 Liquor Cotunnii, 788.  
 Lithotomy, parts cut, 454.  
 Liver, 540.  
     ligaments, 505.  
     connections of, 499.  
     structure, 544.  
     vessels, 543. (d) 545.  
 Lobes of the cerebellum, 231.  
     of the cerebrum, 207.  
 Lobular biliary plexus, 546.  
     venous plexus, 545.  
 Lobules of the testis, 558.  
     of the liver, 544.  
 Lobulus auris, 37.  
     caudatus, 542.  
     quadratus, 542.  
     Spigellii, 542.  
 Locus cæruleus, 237.  
     niger, 209.  
     perforatus anticus, 211.  
     posticus, 209.  
 Longissimus dorsi, 409.  
 Longitudinal fibres of the brain, 228.  
     fissure of the liver, 542.  
     sinus, inferior, 14.  
     superior, 11.  
 Longus colli muscle, 175.  
 Lumbar aponeurosis, 403.  
     arteries, 579.  
         anterior branches, 580.  
         posterior branches, 416.  
     ganglia, 579.  
     glands, 575.  
     nerves, anterior branches, 576.  
         posterior branches, 414.  
     plexus, 576.  
     region of the abdomen, 494.  
     veins, 416. 580.  
 Lumbo-sacral nerve, 576.  
 Lumbricales of the foot, 721.  
     of the hand, 310.  
 Lungs, 341.  
     form, 341.  
     connections, 341.  
     physical characters, 376.  
     structure, 377.  
     vessels and nerves, 379.  
 Lymphatic duct, 385.  
     right, 75. 386.  
 Lymphatics of the arm, 275.  
     of the axilla, 252.  
     of the groin, 463. 648.  
     of the lungs, 379.  
     of the mesentery, 508.  
     of the neck, 60.  
     of the pelvis, 610.  
 Lymphatics of the popliteal space, 700.  
     of the thorax, 385.  
 Lyra, 219.  
 Malleus, 778.  
 Malleolar arteries, 733.  
 Malpighian corpuscles of spleen, 539.  
     of kidney, 552.  
 Mamillæ of the kidney, 550.  
 Mamma, 247.  
     structure of, 248.  
 Mammary artery, internal, (o) 73. (c)  
     263. 480.  
     gland, 247.  
 Masseter muscle, 86.  
 Masseteric artery, 92.  
     nerve, 94.  
 Mastoid cells, 776.  
 Maxillary artery, internal, 91.  
     nerve, inferior, (o) 19. (d) 93.  
     superior, 19. 105.  
     vein, internal, 93.  
 Meatus auditorius externus, 774.  
     auditorius, nerves of, 774.  
     vessels of, 774.  
     urinarius, 619.  
 Meatuses of the nose, 141.  
 Meckel's ganglion, 145.  
 Median basilic vein, 275.  
     cephalic vein, 275.  
     nerve, (o) 259. (c) 282. (d) 301.  
     308.  
     vein, 274. 291.  
 Mediastinal arteries, 263. 381.  
 Mediastinum of thorax, 340.  
     testis, 557.  
 Medulla oblongata, 197.  
     grey matter of, 202.  
     structure of, 200.  
     spinalis, 430.  
 Medullary layer of the retina, 767.  
     substance of the kidney, 550.  
     velum, anterior, 234.  
     posterior, 232.  
 Meibomian follicles, 36.  
 Membrana fusca, 760.  
     granulosa, 632.  
     pigmenti, 761.  
     pupillaris, 764.  
     sacciformis, 329.  
     tympani, 777.  
 Membranes of the brain, 10. 183.  
 Membrane hyaloid, 769.  
     Jacob's, 766.  
     of the labyrinth, 788.  
 Membranous labyrinth, 788.  
     part of the cochlea, 787.  
     part of the urethra, 592. 618.  
 Meningeal artery, anterior, 17.



Meningial artery, middle, 17. 91.  
     posterior, 17. 84.  
     small, 17. 92.  
     nerves, 17.  
 Mesenteric artery, inferior, 509.  
     superior, 507.  
     glands, 508.  
     plexus, inferior, 511.  
     superior, 510.  
     vein, inferior, 510.  
     superior, 508.  
 Mesentery, 505.  
 Meso-cæcum, 504.  
     colon, left, 504.  
     right, 504.  
     transverse, 505.  
     rectum, 504.  
 Metacarpal arteries, 300.  
 Metatarsal artery, 733.  
 Mitral valve, 357.  
 Modiolus, 786.  
 Molar teeth, 139.  
     glands, 82.  
 Mons veneris, 625.  
 Motor oculi nerve, (o) 193. (c) 19. (d) 46. 50.  
 Mouth, cavity of, 137.  
 Multifidus spinæ muscle, 419.  
 Muscles of the ureters, 616.  
 Musculi papillares, 353. 357.  
     pectinati, 351. 356.  
 Musculo-phrenic artery, 263. 480.  
     cutaneous nerve, (o) 735. (d) 728.  
     of the arm, (o) 259.  
     (c) 283 (d) 292.  
 Musculo-spiral nerve, 259. 286.  
 Musc. abductor digiti minimi, 312.  
     digiti minimi pedis, 718.  
     indicis, 315.  
     oculi, 45.  
     pollicis, 310.  
     pollicis pedis, 717.  
     accelerator urinæ, 447.  
     accessorius pedis, 722.  
     accessorius ad sacro-lumbalem, 409.  
     adductor brevis, 676.  
     digiti minimi, 312.  
     longus, 675.  
     magnus, 679.  
     oculi, 50.  
     pollicis manûs, 311.  
     pedis, 723.  
     anconeus, 319.  
     anti-tragus, 38.  
     arytænoideus, 162.  
     arytæno-thyro-epiglottideus, 163.  
     attollens aurem, 2.  
     oculum, 45.  
     attrahens aurem, 2.

Musc. azygos uvulæ, 136.  
 biceps femoris, 700. 738.  
     flexor cubiti, 273. 288. 316.  
 biverter cervicis, 411.  
 brachialis anticus, 283. 316.  
 buccinator, 28.  
 cervicalis ascendens, 409.  
 ciliaris, 762.  
 circumflexus palati, 134.  
 coccygeus, 584.  
 complexus, 410.  
 compressor naris, 25.  
     urethræ, 450.  
 constrictor inferior, 130.  
     isthmi faucium, 123.  
     medius, 130.  
     superior, 130.  
     urethræ, 450.  
     vaginæ, 456.  
 coraco-brachialis, 278.  
 corrugator supercilii, 24.  
 cremastericus, 471.  
 crico-arytænoideus lateralis, 163.  
     posticus, 162.  
     thyroideus, 162.  
 crureus, 669.  
 deltoides, 267.  
 depressor anguli oris, 27.  
     epiglottidis, 163.  
     labii inferioris, 27.  
     nasi, 26.  
     alæ, 26.  
 diaphragma, 390. 562.  
 digastricus, 80.  
 dilatator naris, 25.  
 erector clitoridis, 456.  
     penis, 447.  
     spinæ, 409.  
 extensor carpi radialis brevior, 317.  
     longior, 317.  
     ulnaris, 319.  
     digiti minimi, 319.  
     digitorum brevis pedis, 734.  
     digitorum communis, 318.  
     digitorum longus pedis, 731.  
     indicis, 321.  
     ossis metacarpi pollicis, 320.  
     pollicis proprius, 731.  
     primi internodii pollicis, 320.  
     secundi internodii pollicis, 321.  
 flexor accessorius, 722.  
     brevis digiti minimi, 312.  
     brevis digiti minimi pedis, 723.

Musc. flexor carpi radialis, 295. 315.  
     ulnaris, 296.  
     digitorum brevis pedis, 718.  
         profundus, 302.  
         309.  
         sublimis, 298. 309.  
         longus pedis, 711.  
         721.  
     pollicis longus, 303. 310.  
         pedis, 710. 722.  
     pollicis brevis, 311.  
         pedis, 723.  
 gastrocnemius, 708.  
 gemellus inferior, 691.  
     superior, 691.  
 genio-hyo-glossus, 100.  
     hyoideus, 100.  
 glosso-pharyngeus, 158.  
 gluteus maximus, 684.  
     medius, 686.  
     minimus, 688.  
 gracilis, 674.  
 helicis major, 38.  
     minor, 38.  
 hyo-glossus, 99.  
 iliacus, 573. 681.  
 indicator, 321.  
 infra-costalis, 389.  
     spinatus, 269.  
 intercostales externi, 261.  
     interni, 262.  
 interossei manûs dorsales, 314.  
     palmares, 314.  
     pedis dorsales, 726.  
     plantares, 726.  
 interspinales, 418.  
 inter-transversales, 177. 418.  
 latissimus dorsi, 260. 401.  
 laxator tympani, 781.  
 levator anguli oris, 27.  
     scapulæ, 404.  
     ani, 441. 584.  
 levator glandulæ thyreoideæ, 124.  
     labii superioris, 27.  
         alæque nasi, 25.  
     menti, 27.  
     palati, 134.  
     palpebræ, 45.  
     uvulæ, 136.  
 levatores costarum, 421.  
 linguales, 159.  
 longissimus dorsi, 409.  
 longus colli, 175.  
 lumbricales manûs, 310.  
     pedis, 721.  
 mallei externus, 781.  
     internus, 780.  
 massetericus, 86.  
 multifidus spinæ, 419.  
 mylo-hyoideus, 97.

Musc. obliquus abdominis externus, 466.  
     internus, 470.  
 obliquus capitis inferior, 417.  
     superior, 417.  
 obliquus oculi inferior, 51.  
     superior, 46.  
 obturator externus, 681. 693.  
     internus, 685. 692.  
 occipito-frontalis, 3.  
 omo-hyoideus, 66. 405.  
 opponens digiti minimi, 312.  
     pollicis, 311.  
 orbicularis oris, 26.  
     palpebrarum, 24.  
 palato-glossus, 135.  
     pharyngeus, 135.  
 palmaris brevis, 305.  
     longus, 295.  
 papillares, 353. 357.  
 pectineus, 675.  
 pectoralis major, 252.  
     minor, 254.  
 peroneus brevis, 736.  
     longus, 727. 736.  
     tertius, 731.  
 plantaris, 709.  
 platysma myoides, 55. 61.  
 popliteus, 710. 738.  
 pronator quadratus, 303.  
     radii teres, 295.  
 psoas magnus, 572. 681.  
     parvus, 573.  
 pterygoideus externus, 88.  
     internus, 89.  
 pyramidalis abdominis, 474.  
     nasi, 25.  
 pyriformis, 688.  
 quadratus femoris, 692.  
     lumborum, 573.  
 quadriceps extensor cruris, 668.  
 rectus abdominis, 473.  
     capitis anticus major, 176.  
         minor, 176.  
         lateralis, 118.  
     capitis posticus major, 417.  
         minor, 417.  
     femoris, 668. 688.  
     oculi externus, 50.  
         inferior, 50.  
         internus, 50.  
         superior, 45.  
 retrahens aurem, 2.  
 rhomboideus major, 404.  
     minor, 404.  
 risorius Santorini, 28.  
 rotatores spinæ, 419.  
 sacro-lumbalis, 409.  
 sartorius, 664.  
 scalenus anticus, 69.  
     medius, 69.

- Musc. scalenus posticus, 70.  
     semi-spinalis colli, 418.  
         dorsi, 418.  
     semi-membranosus, 701. 738.  
     semi-tendinosus, 701.  
     serratus magnus, 260.  
         posticus inferior, 406.  
         superior, 406.  
     soleus, 708.  
     sphincter ani externus, 441.  
         internus, 441.  
         vaginæ, 456.  
     spinalis dorsi, 408.  
     splenius capitis, 407.  
         colli, 407.  
     stapedius, 781.  
     sterno-cleido-mastoideus, 66.  
         hyoideus, 67.  
         thyroideus, 97.  
     stylo-glossus, 100.  
         hyoideus, 80.  
         pharyngeus, 107.  
     subanconeus, 285.  
     subclavius, 255.  
     subcrureus, 770.  
     subscapularis, 266.  
     supinator radii brevis, 321.  
         longus, 317.  
     supra-spinatus, 272.  
     temporalis, 4. 87.  
     tensor palati, 134.  
         tarsi, 51.  
         tympani, 780.  
         vaginæ femoris, 667.  
     teres major, 270.  
         minor, 269.  
     thyro-arytænoideus, 163.  
         epiglottideus, 163.  
         hyoideus, 67.  
     tibialis anticus, 730.  
         posticus, 711. 726.  
     trachelo-mastoideus, 410.  
     tragus, 38.  
     transversalis abdominis, 472.  
         colli, 410.  
     transversus auris, 38.  
         pedis, 723.  
         perinæi, 448.  
             alter, 448.  
         profundus, 450.  
         linguæ, 159.  
     trapezius, 400.  
     triangularis sterni, 263.  
     triceps extensor cruris, 668.  
         cubiti, 284.  
     vastus, externus, 669.  
         internus, 669.  
     zygomatæus major, 28.  
         minor, 28.
- Mylo-hyoid artery, 91.  
     muscle, 97.  
     nerve, 95.
- Nares posterior, 131.
- Nasal artery, 49.  
     lateral, 29.  
     cartilages, 32. 141.  
     duct, 53.  
     fossæ, 140.  
     nerve, (d) 47. (c) 148.
- Naso-palatine nerve, 147.  
     artery, 148.
- Neck, anterior triangle of, 63.  
     posterior, 56.  
     dissection of, 53. 60.
- Nerve of Wrisberg, (o) 259 (d) 276.  
     282.
- Nerve to the inferior gemellus and quad-  
     ratus, 691.  
     crureus, 673.  
     latissimus, 260.  
     levator anguli scapulæ, 78.  
     longus colli, 76.  
     obturator internus, 608.  
     pectineus, 673.  
     recti and obliqui, 413.  
     pyriformis, 608.  
     rhomboid muscle, 76. 406.  
     scaleni, 76.  
     serratus muscle, (o) 76. (d)  
         260.  
     subclavius, 76.  
     superior gemellus, 691.  
     tensor tympani, 783.  
         vaginæ femoris, 673.  
     teres major, 260.  
         minor, 269.  
     vastus externus, 673.  
         internus, 673.
- Nerv. abducens, (o) 194. (c) 20. (d) 50.  
     accessorius obturatorii, 578. 676.  
     accessorius spinalis, 116. 196. 400.  
     acromiales cutanei, 267.  
     articulares poplitei, 699.  
     articulares poplitei obturatoris,  
         677. 700.  
     auditorius, 195. 791.  
     articulares anteriores, 8. 95.  
     articularis magnus, 8. 59.  
     auricularis pneumogastricus, (o)  
         115. (d) 783.  
     auricularis inferior, 95.  
         posterior, 8. 40.  
     auriculo-temporalis, 8. 94.  
     buccinatorius, 94.  
     buccales, 41. 94.  
     cardiacus inferior, (o) 121. 127.  
         (d) 374.

Nerv. cardiacus medius (o) 121. 127. (d) 374.  
 cardiaci pneumogastrici, 116. 371.  
   (d) 371.  
 cardiacus superior, (o) 120. 127.  
   (d) 350. 374.  
 cervicales nervi facialis, 61.  
 cervicales, rami anteriores, 75. 177.  
   rami posteriores, 412.  
 cervicalis, superficialis, 59. 61.  
 cervico-facialis, 41.  
 chorda tympani, 96. 151.  
 ciliares ganglii ophthalmici, 48.  
 ciliares nasalis, 47. (d) 765.  
 circumflexus, 259. 268.  
 claviculares cutanei, 59.  
 coccygealis 420.  
 cochlearis, 791.  
 communicans filularis, 699. 707.  
 corporis bulbosi, 453.  
 cruralis, (o) 578. (d) 671.  
 cutanei abdominis, anteriores, 462.  
   laterales, 462.  
 cutaneus externus brachialis (o)  
   259. (c) 283. (d) 276. 292.  
 cutaneus externus lumbalis, (o)  
   577. (d) 651.  
 cutaneus externus musculo-spiralis,  
   276. 287. 292.  
 cutaneus internus brachialis, major,  
   276. 282. 291.  
 cutaneus internus brachialis, minor,  
   259. 276. 282.  
 cutaneus internus femoris, (d) 652.  
   (o) 672.  
 cutaneus internus ischiadicus, 690.  
 cutaneus internus musculo-spiralis,  
   276. 287.  
 cutaneus obturatorii, 677.  
 cutaneus maxillaris inferioris, 96.  
   superioris, 105.  
 cutaneus medius femoris, (o) 671.  
   (d) 652.  
 cutaneus musculo-cutaneus, 276.  
   palmaris, 301. 304.  
   plantaris, 714.  
   radialis, 292.  
 dorsalis manûs, 292. 301.  
 dentales posteriores, 106.  
 dentalis anterior, 106.  
   inferior, 95.  
 descendens noni, 81.  
 diaphragmaticus, (o) 77. (d) 370.  
 digastricus, 40.  
 digitales mediani, 308.  
   plantares, 720.  
   radiales, 292.  
   ulnares, 307.  
 dorsales, rami anteriores, 264. 389.

Nerv. dorsales, rami posteriores, 414.  
 dorsalis penis, 465.  
   ulnaris, 292.  
 facialis, 39. 151. 195.  
 frontalis, 44.  
 genito-cruralis, 577.  
 genito-cruralis, ramus femoralis,  
   577. 651.  
 genito-cruralis, ramus genitalis,  
   478. 577.  
 glosso-pharyngeus, 112. 195.  
 glutei inferiores, 690.  
 gluteus superior, 608. 687.  
 gustatorius, 96.  
 hæmorrhoidales superiores, 609.  
 hæmorrhoidalis inferior, 442.  
 hepatici, 522.  
 hypoglossus, 80. 102. 117. 196.  
 ilio-hypogastricus, 462. 577.  
 inguinalis, 462. 577.  
 incisorius, 96.  
 infra-maxillares nervi facialis, 42.  
   61.  
   orbitales nervi facialis, 41.  
   orbitalis, 105.  
   trochlearis, 47.  
 intercostales, 264. 389.  
 intercosto-cutanei anteriores, 247.  
 intercosto-cutanei laterales, 247.  
 intercosto-humerales, 247. 276.  
 interosseus anticus, 304.  
   posticus, 322.  
 ischiadicus major, 690.  
   minor, 690. 707.  
 labialis, 96.  
 lachrymalis, 45.  
 laryngeus externus, 115.  
 laryngeus inferior, (o) 116. 371.  
   (d) 168.  
 laryngeus superior, (o) 115. (d)  
   168.  
 lingualis, 80. 102. 117. 196.  
 lumbales, rami anteriores, 576.  
   rami posteriores, 414.  
 lumbo-sacralis, 576.  
 malares nervi facialis, 41.  
 malaris, 52.  
 massetericus, 94.  
 maxillaris inferior, (o) 19. (d) 93.  
   superior, 19. 105.  
 medianus, 282. 300. 308.  
 meningeæ, 17.  
 molles, 120.  
 motor oculi, (o) 193. (c) 19. (d)  
   46. 50.  
 musculo-cutaneus brachii, 259. 283.  
   292.  
 musculo-cutaneus cruris, 735. (d)  
   728.



Nerv. musculo-spiralis, (o) 259. (d) 286.  
 mylo-hyoideus, 95.  
 nasalis, (c) 47. (o) 44. (d) 148.  
     maxillaris, 147.  
 naso-palatinus, 147.  
 obturatorius, (o) 578. (d) 677.  
     articularis, 677.  
 occipitalis major, 9. 399. 412.  
     minor, (d) 9. (o) 59.  
 œsophageales, 372.  
 olfactorius, (c) 18. (o) 191. (d)  
     143.  
 ophthalmicus, 20. 44.  
 opticus, 50. 224. 767.  
 orbitalis, (d) 52. (o) 106.  
 palatinus magnus, 146.  
     medius, 146.  
     minor, 146.  
 palpebrales, 37.  
 palmaris cutaneus, 301.  
     ulnaris profundus, 314.  
     superficialis, 307.  
 perforans Casserii, (o) 259. (c) 283.  
     (d) 292.  
 perinæales superficiales, 445.  
 petrosus superficialis magnus, 22.  
     147.  
 petrosus superficialis parvus, (o)  
     783. (c) 22. (d) 152.  
 pharyngei, 114.  
 pharyngeus, 115.  
 phrenicus, 77. 370.  
 plantaris externus, 720.  
     externus profundus, 725.  
     internus, 720.  
 pneumo-gastricus, 114. 195. 370.  
 popliteus externus, 699.  
     internus, 699.  
 portio dura, 39. 150. 195.  
     mollis, (o) 195. (d) 791.  
 pterygoidei, 94.  
 pterygoideus internus, 152.  
 pudendus inferior, (o) 690. (d) 446.  
 pudendus internus, (o) 608. (d)  
     453.  
 pulmonares anteriores, 371.  
     posteriores, 371.  
 radialis, 292. 302.  
 recurrens, 116. 371. (d) 168.  
     articularis, 735.  
 renales, 522.  
 respiratorius externus, (o) 76. (d)  
     260.  
 sacrales, rami anteriores, 606.  
     rami posteriores, 420. 683.  
 saphenus externus, 699. 707. (d)  
     729.  
     internus, (o) 672. (d)  
     652. 707.

Nerv. sciaticus magnus, 690.  
     parvus, 690.  
 spermatici, 478.  
 spheno-palatini, 105.  
 spinales, 75. 412. 427.  
 splanchnicus major, (o) 387. (d)  
     523.  
     minor, (o) 388. (d)  
     523.  
     minimus, (o) 388. (d)  
     523.  
 splenici, 522.  
 stylo-hyoideus, 40.  
 sub-occipitalis, ramus anterior, 118.  
 sub-occipitalis, ramus posterior, 413.  
 subscapulares, 259.  
 superficialis cordis dexter, (o) 120.  
     (d) 373.  
 superficialis cordis sinister, (o) 127.  
     (d) 350.  
 supra-maxillares nervi facialis, 42.  
     orbitalis, 7. 44.  
     scapularis, 76. 273.  
     trochlearis, 7. 44.  
 sympatheticus abdominis, 520. 578.  
     608.  
 sympatheticus cervicis, 118.  
     pelvis, 608.  
     thoracis, 387.  
 temporales nervi facialis, 41.  
     profundi, 93.  
 temporales superficiales, (d) 8. (o)  
     95. 105.  
 temporo-facialis, 40.  
 thoracici anteriores, 247.  
     laterales, 247.  
 thoracicus posterior, 76. 260.  
 thyro-hyoideus, 81.  
 tibialis anticus, 735. (d) 729.  
     posticus, 714.  
 trigeminus, 19. 194.  
 trochlearis, 19. 44. 193.  
 tympanicus, (o) 113. (d) 782.  
 ulnaris, 282. 301. 307. 314.  
 uterini, 610.  
 vaginales, 610.  
 vestibularis, 791.  
 vidianus, 147.  
 Ninth nerve, (o) 196. (c) 21. 81. 117.  
     (d) 80.  
 Nodule, 231.  
 Nose, cartilages, 32.  
     cavity of, 140.  
     meatus of, 141.  
     vessels and nerves of, 147. 148.  
 Nuclei of medulla oblongata, 237.  
 Nutritious artery of fibula, 713.  
     of femur, 679.  
     of humerus, 280.

Nutritious artery of tibia, 712.

Nymphæ, 626.

Obliquus abdominis externus, 466.

internus, 470.

capitis inferior muscle, 417.

superior muscle, 417.

oculi inferior, 51.

superior, 46.

Obturator artery, (o) 602. (d) 681.

fascia, 582.

ligament, 639.

muscle, external, 681. 693.

internal, 635. 692.

nerve, (o) 578. (d) 677.

Occipital artery, (o) 84. (c) 415. (d) 6.

vein, 7. 416.

sinus, 15.

nerves, 9. 59. 413.

Occipito-atloid articulation, 179.

ligaments, 179.

axoid ligaments, 180.

frontalis muscle, 3.

Odontoid ligaments, 180.

Esophagus, connections of, 126. 384.

structure, 137. 384.

Esophageal arteries, 381. 516.

nerves, 372.

opening of diaphragm, 564.

Olfactory bulb, 192.

nerve, (o) 191. (d) 143. (c) 18.

region, 143.

Olivary body, 199, 200.

fasciculus, 200. 205. 226.

Omentum, great, 503.

small, 502.

splenic, 504.

Omo-hyoid muscle, 66. 405.

Ophthalmic artery, 48.

ganglion, 48.

nerve, (o) 19. (c) 20. (d) 44.

vein, 49.

Opponens pollicis muscle, 311.

Optic commissure, 193.

nerve, (o) 224. (c) 50. (d) 767.

thalamus, 224. 229.

tract, 192.

Ora serrata, 766.

Orbicular ligament of the radius, 326.

Orbicularis oris, 26.

palpebrarum, 24.

Orbit, 42.

muscles of, 43.

nerves, 43.

periosteum of, 43.

vessels, 48.

Orbital branch of nerve, (d) 52. (o) 105.

Orifice of the urethra, 619. 626.

of the uterus, 629.

Orifice of the vagina, 626.

Os hyoides, 169.

Ossicles of the tympanum, 778.

Ossicula auditûs, 778.

Os tincæ, 630.

uteri, externum, 630.

internum, 630.

Otic ganglion, 152.

Otoliths, 789, 790.

Outlet of the pelvis, 583.

Ovaries, 597. 631.

arteries of, 567. 604.

Ovula, 632.

Palatine arteries, superior, 148.

artery, inferior, 83.

nerve, external, 146.

large, 146.

small, 146.

Palato-glossus, 135. 157.

Palato-pharyngeus, 135.

Palm of the hand, 304.

cutaneous nerves of, 304.

Palmar arch, deep, 313.

superficial, 306.

nerve of the ulnar, deep, 314.

nerve of the ulnar, superficial, 307.

cutaneous nerves, 301. 304.

fascia, 305.

Palmaris brevis muscle, 305.

longus muscle, 295.

Palpebræ, 34.

Palpebral arteries, 49.

ligament, 35.

nerves, 37.

veins, 30.

Pampiniform plexus, 633.

Pancreas, 536.

connections, 514.

structure of, 537.

Pancreatic arteries, 516.

duct, 537.

veins, 518.

Pancreatico-duodenal arteries, 507. 518.

Papillæ of the tongue, 153.

Parotid gland, 30.

arteries, 85.

Pecten of Reil, 227.

Pectineus muscle, 675.

Pectoralis major muscle, 252.

minor muscle, 254.

Peduncle of the cerebellum, inferior, 234.

middle, 234.

superior, 233.

of the cerebrum, 208.

Peduncle of the pineal body, 225.

Peduncular fibres, 226.

Pelvis, female, dissection of, 594.

male, 581.

- Pelvis, male, dissection of, 581.  
 Pelvic cavity, 581.  
     fascia, 582.  
 Penis, 593.  
     integument of, 464.  
     structure of, 620.  
     vessels of, 465. 621.  
 Perforating arteries of the femoral, 679.  
     702.  
         of internal mamma-  
         ry, 263.  
         of the palm, 313.  
         of the sole, 724.  
 Perforans Casserii nerve, (o) 259. (c) 283.  
     (d) 292.  
 Pericardium, 343.  
     vessels of, 345. 381.  
 Perilymph, 789.  
 Perinæum, female, 455.  
     male, 437.  
 Perinæal artery, superficial, 445.  
     fascia, deep, 449.  
         superficial, 444.  
     nerves, superficial, 445.  
 Periosteum of the orbit, 43.  
 Peritoneal prolongation on the cord, 477.  
 Peritoneum, 501.  
     of female pelvis, 595.  
     of male pelvis, 587.  
 Peroneal artery, 713.  
     anterior, 713.  
 Peroneus brevis muscle, 736.  
     longus muscle, 727. 736.  
     tertius muscle, 731.  
 Peroneo-tibial articulations, 742.  
 Pes accessorius, 217.  
     hippocampi, 221.  
 Petrosal ganglion, 113.  
 Petrosal sinus, inferior, 16.  
     superior, 16.  
     nerve, large, 22. 147.  
         small, 783. (d) 22. 152.  
         third, 22.  
 Peyer's glands, 531.  
 Pharynx, 127.  
     interior, 131.  
     muscles of, 130.  
     openings of, 131.  
 Pharyngeal ascending artery, 110.  
     nerve, 115.  
     vein, 111.  
 Pharyngeal-glossal muscle, 158.  
 Phrenic artery, 370.  
     nerve, 77. 369.  
 Pia mater of the brain, 184.  
     of the cord, 425.  
 Pigmentary membrane, 761.  
 Pillars of the abdominal ring, 467.  
     of the fornix, 225.  
 Pineal body, 225.  
 Pinna, or auricle of the ear, 37.  
 Pituitary body, 210.  
 Plantar aponeurosis, 716.  
     arch of the artery, 724.  
     artery, 719.  
     ligament, long, 747.  
     nerve, external, 720. 725.  
         internal, 720.  
 Plantaris muscle, 709.  
 Platysma myoides muscle, 55. 61.  
 Pleuræ, 339.  
 Plexus aortic, 511.  
     brachial, 75.  
     cardiac, superficial, 350.  
         deep, 372.  
     carotid, 22.  
     cavernous, 22.  
     cervical, 76.  
         posterior, 413.  
     choroides cerebri, 222.  
         cerebelli, 238.  
     cœliac, 522.  
     coronary, anterior, 350.  
         posterior, 350.  
     coronary of the stomach, 522.  
     diaphragmatic, 521.  
     hepatic, 522.  
     hæmorrhoidal, 609.  
     hypogastric, 512.  
     lumbar, 576.  
     mesenteric, inferior, 511.  
         superior, 510.  
     œsophagean, 372.  
     ovarian, 610.  
     pampiniform, 633.  
     pelvic, 609.  
     pharyngeal, 114.  
     prostatic, 609.  
     pterygoid of veins, 93.  
     pulmonary, anterior, 371.  
         posterior, 371.  
     renal, 522.  
         supra, 522.  
     sacral, 607.  
     solar, 521.  
     spermatic of nerves, 511.  
         of veins, 478.  
     splenic, 522.  
     tympanic, 782.  
     uterine, 610.  
     vaginal, 610.  
     vesical, 609.  
     vesico-prostatic, 609.  
     vertebral, 178.  
 Plica semilunaris, 36.  
 Pneumo-gastric nerve, (o) 195. (c) 114.  
     (d) 370.  
 Pomum Adami, 170.

- Pons Varolii, 203.  
     structure of, 204.  
 Popliteal artery, 696.  
     glands, 700.  
     nerve, external, 699.  
         internal, 698.  
     space, 695.  
     vein, 698.  
 Popliteus muscle, 710. 738.  
 Portio dura, (o) 195. (c) 151. (d) 35.  
     mollis, (o) 195. (d) 791.  
 Porus opticus, 766.  
 Posterior commissure, 224.  
     ligament of knee, 739.  
     medullary velum, 234.  
     pyramid, 199.  
     triangle of the neck, 56.  
 Poupert's ligament, 469. 655.  
 Pouch, laryngeal, 166.  
     of the auricula, 351. 356.  
 Prepuce, 464.  
 Princeps cervicis artery, 415.  
     pollicis artery, 313.  
         of the foot, 725.  
 Processus cochleariformis, 777.  
     e cerebello ad testes, 233.  
     vermiformes, 230. 235.  
 Profunda artery, inferior, 280.  
     of the neck, (o) 74. (d) 415.  
     of the thigh, 662. 678.  
     superior, (o) 280. (d) 286.  
 Promontory, 775.  
 Pronator quadratus muscle, 303.  
     radii teres muscle, 295.  
 Prostate gland, 611.  
     connections, 591.  
     structure, 612.  
 Prostatic part of the urethra, 617.  
     sinuses, 618.  
 Psoas magnus muscle, 572. 681.  
     parvus muscle, 573.  
 Pterygoid arteries, 92.  
     nerve, external, 94.  
         internal, 152.  
     plexus of veins, 93.  
 Pterygoideus externus muscle, 88.  
     internus muscle, 89.  
 Pterygo-maxillary region, 85.  
     palatine artery, 149.  
 Pubic region of the abdomen, 494.  
     symphysis, 639.  
 Pudendum, 625.  
 Pudendal inferior nerve, (o) 690, (d) 446.  
 Pudic arteries, external, 648. 662.  
     artery, internal (d) 452. (o) 603.  
     nerve, internal, (o) 608. (d) 453.  
 Pulmonary artery, 361. (d) 379.  
 Pulmonary nerves, 371.  
     veins, 368.  
 Puncta lachrymalia, 34. 52.  
 Pupil, 763.  
 Pylorus, 524.  
 Pyloric arteries, 517. 518.  
 Pyramid, anterior, 198. 200.  
     decussation of, 201.  
     of the cerebellum, 231.  
     of the thyroid body, 124.  
     of the tympanum, 776.  
     posterior, 199.  
 Pyramidal fibres of the medulla, 200.  
     masses of kidney, 550.  
 Pyramidalis abdominis muscle, 474.  
     nasi muscle, 25.  
 Pyriformis muscle, 635. 688.  
 Quadratus femoris muscle, 692.  
     lumborum muscle, 573.  
 Radial artery, 296. (d) 313. 323.  
     nerve, (d) 292. (c) 302.  
     veins, 291.  
         cutaneous, 293.  
 Radialis indicis artery, 313.  
 Radio-carpal articulation, 327.  
 Radio-ulnar articulations, 326. 328.  
 Ranine artery, 101.  
     veins, 101.  
 Raphé of the corpus callosum, 215.  
     of the perinæum, 438.  
 Receptaculum chyli, 575.  
 Recto-vesical fascia, 585.  
     pouch, 588.  
 Rectus abdominis muscle, 473.  
     capitis anticus major, 176.  
         minor, 176.  
     posticus major, 417.  
         minor, 417.  
     lateralis, 118.  
     femoris, 668. 688.  
     oculi externus, 50.  
         inferior, 50.  
         internus, 50.  
         superior, 45.  
 Rectum, connections of, in the female, 596.  
     in the male, 589.  
     structure, 623.  
 Recurrent interosseous artery, 322.  
     radial, 297.  
     tibial, 732.  
     ulnar, anterior, 300.  
         posterior, 300.  
     nerve of pneumo-gastric, (o) 116. 371. (d) 168.  
     nerve of the tibial, 735.  
 Removal of the brain, 12.  
 Renal artery, 566. (d) 552.



- Renal plexus, 522.  
 vein, (o) 552. (c) 571.
- Respiratory nerve, external, (o) 76. (d) 260.
- Restiform body, 199. 201.
- Rete testis, 559.
- Retina, 765.  
 structure, 767.
- Retrahens aurem, 2.
- Rhomboideus major muscles, 404.  
 minor, 404.
- Rima of the glottis, 165.
- Ring, abdominal, external, 467.  
 internal, 476. 484.  
 femoral, 491, 658.
- Risorius Santorini muscle, 28.
- Root of the lung, 342.
- Roots of the nerves, 427.
- Rotatores spinæ, 419.
- Round ligament of the hip-joint, 704.  
 of the liver, 506.  
 of the uterus, 597. 631.
- Rugæ of the bladder, 615.  
 of the stomach, 526.  
 of the vagina, 627.
- Sacculus laryngis, 166.  
 vestibuli, 789.
- Sacral artery, lateral, 601.  
 middle, 605.-  
 ganglia, 608.  
 nerves, anterior branches, 606.  
 posterior branches, 420. 683.  
 plexus, 607.  
 veins, 606.
- Sacro-coccygeal articulation, 637.  
 iliac, 637.  
 vertebral, 636.  
 lumbalis muscle, 409.  
 sciatic ligament, large, 638. 693.  
 small, 638. 693.
- Salvatella vein, 291.
- Saphenous vein, external, 706. (o) 728.  
 internal, 650. 706. (o) 728.  
 opening, 654.  
 nerve, external, 699. (d) 707. 729.  
 internal, (o) 672. (d) 652. 706.
- Sartorius muscle, 664.
- Scala tympani, 788.  
 vestibuli, 788.
- Scalenus anticus muscle, 69.  
 medius, 69.  
 posticus, 70.
- Scapular artery, posterior, 405.  
 ligaments, 271.
- Scapular muscles, 265.
- Scapulo-clavicular articulation, 271.
- Scapulo-humeral, 287.
- Scarpa's triangle, 660.
- Schneiderian membrane, 142.
- Sciatic artery, (o) 603. (d) 689.  
 nerve, large, 690.  
 small, 690.
- Sclerotic coat of the eye, 756.
- Scrotum, 464.
- Second nerve, (o) 224. (c) 50. (d) 767.
- Secondary membrane of the tympanum, 778.
- Segments of the cord, 432.
- Semicircular canals, 784.
- Semilunar cartilages, 741.  
 ganglia, 521.  
 valves of aorta, 358.  
 of pulmonary artery, 355.
- Semi-bulbs of vagina, 628.
- Semi-membranosus muscle, 701. 738.
- Seminiferous tubes, 558.
- Semi-spinalis colli muscle, 418.  
 dorsi muscle, 418.
- Semi-tendinosus muscle, 701.
- Septum auricularum, 351.  
 cochleæ, 787.  
 crurale, 491. 658.  
 intermuscular, of the arm, 285.  
 of the thigh, 770.  
 lucidum, 217.  
 medullæ oblongatæ, 202.  
 nasi, 140.  
 pontis, 205.  
 pectiniforme, 620.  
 scroti, 464.  
 of the tongue, 156.  
 ventriculorum, 217.
- Serratus magnus muscle, 260.  
 posticus inferior, 406.  
 superior, 406.
- Seventh nerve, (o) 195. (c) 151. (d) 35.
- Sheath of the fingers, 306.  
 of the rectus, 473.  
 of the toes, 717.
- Shoulder-joint, 287.
- Sigmoid artery, 509.  
 flexure of the colon, 499.  
 valves, 355. 358.
- Sinus, basilar, 16.  
 of the bulb, 619.  
 cavernous, 16.  
 circular, of Ridley, 16.  
 lateral, 15.  
 longitudinal, inferior, 14.  
 superior, 11.  
 occipital, 15.  
 petrosal, inferior, 16.

- Sinus, petrosal, superior, 16.  
     pocularis, 618.  
     prostaticus, 618.  
     straight, of the skull, 15.  
     torcular, 14.  
     transverse, 16.  
     of Valsalva, 358.  
 Sixth nerve, (o) 194. (c) 20. (d) 50.  
 Small intestine, 497.  
     omentum, 502.  
 Socia parotidis, 31.  
 Soft commissure, 223.  
 Soft palate, 133.  
     muscles of, 134.  
 Solar plexus, 521.  
 Sole of the foot, dissection of, 715.  
 Soleus muscle, 708.  
 Spermatic artery, (o) 567. (d) 561.  
     cord, 477.  
     fascia, 468.  
     nerves, 478.  
     plexus, 478. 511.  
     veins, (o) 561. (c) 478. 571.  
 Spheno-palatine artery, 148.  
     ganglion, 145.  
     nerves, 105. 146.  
 Sphincter ani externus, 441.  
     internus, 441.  
 Sphincter vaginae, 456.  
     vesicae, 615.  
 Spigelian lobe, 542.  
 Spinal accessory nerve, (o) 196. (d) 116.  
     400.  
     arteries, 186. 430.  
     cord, 430.  
         membranes of, 423.  
     cord, structure, 433.  
     nerves, 427.  
         filaments of origin, 434.  
         roots of, 427.  
     veins, 430.  
 Spinalis dorsi muscle, 408.  
 Spiral tube of the cochlea, 786.  
 Splanchnic nerve, large, 387. (d) 523.  
     small, 388. (d) 523.  
     smallest, 388. (d) 523.  
 Spleen, 538.  
     connections, 500.  
     structure, 538.  
 Splenic artery, 516. 540.  
     omentum, 504.  
     plexus of nerves, 522.  
     vein, 518. 540.  
 Splenius capitis muscle, 407.  
     colli, 407.  
 Spongy bones, 141.  
     part of the urethra, 593. 618.  
 Stapedius muscle, 781.  
 Stapes bone, 779.  
 Stellate ligament, 392.  
 Stenson's duct, 31.  
 Sterno-clavicular articulation, 182.  
     cleido-mastoid muscle, 66.  
     hyoid muscle, 67.  
     thyroid, 67.  
 Stomach, form and divisions, 524.  
     connections of, 495.  
     structure of, 525.  
 Straight sinus, 15.  
 Stylo-hyoid ligament, 107.  
     muscle, 80.  
     nerve, 40.  
     glossus muscle, 100. 157.  
     mastoid artery, 80. 83.  
     maxillary ligament, 90.  
     pharyngeus muscle, 107.  
 Subanconeus muscle, 285.  
 Sub-arachnoid space, 184.  
     of the cord, 425.  
 Subclavian artery, left, 122. (o) 365.  
     right, 70.  
     vein, 74.  
 Subclavius muscle, 255.  
 Subcutaneous malar nerve, 52.  
 Sublingual artery, 101.  
     gland, 103.  
 Submaxillary ganglion, 102.  
     gland, 97.  
     region, 97.  
 Submental artery, 83.  
 Sub-occipital nerve, anterior branch, 118.  
     posterior branch, 413.  
 Subperitoneal fat, 476. 490.  
 Subpubic ligament, 640.  
 Subscapular artery, 257.  
     nerves, 259.  
     vein, 258.  
 Subscapularis muscle, 266.  
 Substantia cinerea gelatinosa, 434.  
 Sulci of brain, 212.  
 Sulcus, longitudinal, of the liver, 542.  
     transverse, 542.  
 Sulcus of the spinal cord, anterior, 432.  
     lateral, 432.  
     posterior, 432.  
 Superficialis cervicalis artery, 405.  
     volæ, 297.  
 Superficial fascia of the abdomen, 460.  
     of the perinæum, 444.  
     of the thigh, 647. 649.  
 Supinator radii brevis, 321.  
     longus, 317.  
 Supra-orbital artery, 6. 49.  
     nerve, 7. 44.  
     renal capsule, 554.  
     plexus, 522.  
     scapular artery, 73. 272.  
         nerve, 76. 273. 405.

- Supra-spinal artery, 272.  
     nerve, 273.  
     spinatus muscle, 272.  
     trochlear nerve, 7. 44.
- Suspensory ligament of the lens, 769.  
     of the liver, 505.  
     of the penis, 464.
- Sympathetic nerve in the abdomen, 520.  
     578. 608.  
     in the head, 22.  
     in the neck, 118.  
     in the pelvis, 608.  
     in the thorax, 387.
- Symphysis pubis, 639.
- Synovial gland, 704.
- Tænia hippocampi, 221.  
     semicircularis, 220.
- Tapetum, 762.
- Tarsal artery, 733.  
     cartilages, 35.
- Tarso-metatarsal articulations, 749.
- Teeth, 138.
- Tegmentum, 209.
- Temporal aponeurosis, 4.  
     artery, 84.  
         deep, 92.  
         middle, 85.  
         superficial, 6.  
     fascia, 4.  
     muscle, 4. 87.  
     nerves, deep, 93.  
         superficial, 8. 41.  
     vein, 7. 85.
- Temporo-facial nerve, 40.  
     maxillary articulation, 89.
- Tendo Achillis, 709.  
     palpebrarum, 35.
- Tendon of triceps extensor, 770.
- Tensor palati muscle, 134.  
     tarsi, 51.  
     tympani, 780.  
     vaginæ femoris, 667.
- Tentorium cerebelli, 14.
- Teres major muscle, 270.  
     minor, 269.
- Testes, 555.
- Thalamus opticus, 224. 229.
- Thebesian foramina, 352.  
     valve, 352.
- Thigh, dissection of, back, 694.  
     front, 645.
- Third nerve, (o) 193. (c) 19. (d) 46. 50.  
     ventricle, 222.
- Thoracic duct, 123. 385.  
     ganglia, 387.  
     nerves, anterior, 259.  
     nerve, posterior, (o) 76. (d) 260.
- Thoracica-acromialis, artery, 257.
- Thoracica-alaris, 257.  
     humeraria, 257.  
     longa, 257.  
     suprema, 257.
- Thorax, boundaries of, 337.  
     parietes of, 261. 388.
- Thyro-arytæmoid articulation, 173.  
     ligaments, 166.  
     arytænoideus muscle, 163.  
     epiglottidean ligament, 173.  
     hyoid membrane, 172.  
         muscle, 67.  
         nerve, 81.
- Thyroid artery, inferior, 73. 169.  
     lowest, 74.  
     superior, 82. 168.  
     axis of artery, 73.  
     body, 124.  
     cartilage, 170.  
     plexus of veins, 124.  
     vein, inferior, 74. 125.  
         middle, 79.  
         superior, 83. 169.
- Tibial artery, anterior, 732.  
     posterior, 712. 714.  
     nerve, anterior, 735. (d) 729.  
         posterior, 714.  
     veins, anterior, 734.
- Tibial veins, posterior, 713.
- Tibialis anticus muscle, 730.  
     posticus, 711. 726.
- Tibio-tarsal articulation, 744.
- Tongue, 153.  
     muscles of, 157.  
     nerves of, 160.  
     vessels of, 161.
- Tonsil, 136.
- Tonsillitic artery, 83.
- Torcular Herophili, 14.
- Trachea, connections of, 125. 375.  
     structure of, 174.
- Trachelo-mastoid muscle, 410.
- Tragus, 37.  
     muscle, 38.
- Transverse fissure of the cerebrum, 221.  
     of the liver, 542.  
     ligament of the acetabulum,  
         703.  
     ligament of the atlas, 181.  
         of the metacarpus,  
             314.  
         of the metatarsus,  
             725.  
         of the knee, 742.  
     perinæal artery, 445.  
     sinus, 15.
- Transversalis abdominis muscle, 472.  
     cervicalis artery, (o) 73. (d)  
         405.

Transversalis colli muscle, 410.  
     faciei artery, (o) 85. (d) 30.  
     fascia, 476.  
 Transversus auriculæ muscle, 38.  
     linguæ, 159.  
     pedis, 723.  
     perinæi, 448.  
     deep, 450.  
 Trapezius muscle, 400.  
 Trapezoid ligament, 271.  
 Triangle of the neck, anterior, 63.  
     posterior, 56.  
 Triangular cartilage of the nose, 141.  
     fibro-cartilage of wrist, 329.  
     ligament of the groin, 469.  
     of the urethra, 449.  
     space of the thigh, 660.  
 Triangularis sterni muscle, 263.  
 Triceps extensor cruris, 668.  
     cubiti, 284.  
 Tricuspid valve, 354.  
 Trigeminal nerve, (o) 194. (c) 19.  
 Trigonum vesicæ, 616.  
 Trochlea, 46.  
 Trochlear nerve, infra, 47.  
     supra, 7. 44.  
 Tube of the cochlea, 786.  
 Tuberc cinereum, 209.  
 Tubercle of Rolando, 203.  
 Tubercula quadrigemina, 226.  
 Tuberculum Loweri, 351.  
 Tubules of the stomach, 526.  
     of small intestine, 530.  
     of large intestine, 536.  
 Tubuli seminiferi, 558.  
     uriniferi, 551.  
 Tunica albuginea oculi, 756.  
     testis, 557.  
     conjunctiva, 36.  
     Ruyschiana, 761.  
     vaginalis, 555.  
     vasculosa testis, 557.  
 Turbinate bones, 141.  
 Tympanic artery, 92.  
 Tympanum, 775.  
     arteries of, 781.  
     lining membrane, 781.  
     nerves of, 782.  
 Ulnar artery, 299. 306.  
     nerve, (o) 259. (c) 282. (d) 301.  
     307.  
     veins, 291.  
     cutaneous, anterior, 291.  
     posterior, 291.  
 Umbilical hernia, 488.  
     region of the abdomen, 494.  
 Umbilicus, 467.  
 Ureter, 553. 591.

Urethra, female, 634.  
     connections, 598.  
     orifice of, 626.  
     structure, 634.  
     male, interior, 617.  
     connections, 592.  
     structure, 619.  
 Uterine arteries, 604. 631.  
     plexus of nerves, 610.  
     veins and sinuses, 606. 631.  
 Uterus, 629.  
     interior of, 630.  
     ligaments of, 596.  
     connections of, 597.  
     structure of, 630.  
 Utricle of the ear, 789.  
     of the urethra, 618.  
 Uvea iridis, 763.  
 Uvula cerebelli, 231.  
     palati, 133.  
     vesicæ, 616.  
 Vagina, connections, 598. 626.  
     structure and form, 627.  
 Vaginal arteries, 604.  
     plexus, 610.  
     veins, 606.  
 Vagus nerve, 114. 195. 370. 523.  
 Vallecula, 230.  
 Valve, cystic, 548.  
     Eustachian, 352.  
     of cæcum, 534.  
     mitral, 357.  
     semilunar, 355. 358.  
     of Thebesius, 352.  
     tricuspid, 354.  
     of Vieussens, 234.  
 Valvulæ conniventes, 529.  
 Vas deferens, 560.  
     aberrans, 560.  
 Vasa brevia arteries, 517.  
     efferentia testis, 559.  
     rete testis, 559.  
     vorticiosa, 761.  
 Vastus externus muscle, 669.  
     internus muscle, 669.  
 Vein, alveolar, 149.  
     angular, 7.  
     ascending cervical, 73.  
     lumbar, 580.  
     pharyngeal, 111.  
     auditory, 791.  
     auricular posterior, 7. 84.  
     axillary, 258.  
     azygos, large, 383. 575.  
     small, 383. 575.  
     superior, left, 383.  
     basilic, 275.  
     brachial, 280.



Vein, brachio-cephalic, left, 367.  
right, 367.

bronchial, left, 381.  
right, 381.

cardiac, anterior, 349.  
great, 349.  
small, 350.

cava, inferior, 570.  
superior, 366.

cephalic, 275.

cerebral, 11. 190.

choroid, 764.

circumflex iliac, 481.

coronary, of the heart, 349.  
of the stomach, 518.

of the corpus cavernosum, 621.  
striatum, 222.

deep cervical, 73. 416.

diaphragmatic, inferior, 571.  
superior, 370.

dorsi-spinal, 416.

dorsal, of the penis, 465. 605.

emulgent, 571.

epigastric, deep, 481.  
superficial, 651.

facial, 29. 84.

femoral, 662. 667.

frontal, 7.

of Galen, 222.

gastro-epiploic, left, 518.

hæmorrhoidal, 605.

hepatic, 547.

iliac, common, 570.  
external, 570.  
internal, 605.

infra-orbital, 106.

innominate, 367.

intercostal, 382.  
posterior branch, 416.  
superior, left, 382.  
right, 382.

intra-spinal, 435.

interlobular, 546.

intra-lobular, 547.

jugular, anterior, 65.  
external, 55.  
internal, left, 124.  
right, 79. 109.

laryngeal, 169.

lingual, 101.

longitudinal, of the spine, anterior,  
435.

lumbar, or vertebro-lumbar, 416.  
580.

mammary, internal, 264.

median, of the arm, 274. 291.  
basilic, 275.  
cephalic, 275.

maxillary, internal, 93.

Vein, mesenteric, inferior, 510.  
superior, 508.  
occipital, 7. 84. 416.  
ophthalmic, 49.  
palpebral, inferior, 30.  
pancreatic, 518.  
perinæal, superficial, 445.  
pharyngeal, 111.  
phrenic, inferior, 571.  
popliteal, 698.  
portal, 519. (d) 546.  
posterior spinal, plexus of, 436.  
profunda, of the thigh, 679.  
pterygoid plexus, 93.  
pudic, external, 651.  
internal, (o) 621. (c) 453.  
605.  
pulmonary, 368.  
radial, cutaneous, 291.  
ranine, 101.  
renal, 571.  
sacral, lateral, 606.  
middle, 606.  
saphenous, external, 706. (o) 728.  
internal, 651. 706. (o)  
728.  
spermatic, 478. 561. 571.  
spinal, 430.  
splenic, 518. 540.  
subclavian, 74.  
sublobular, 547.  
subscapular, 258.  
supra-orbital, 7.  
renal, 571.  
scapular, 74. 273.  
temporal, 85.  
superficial, 7.  
thyroid, inferior, 74.  
middle, 110.  
superior, 83.  
tibial, anterior, 734.  
posterior, 713.  
transverse, cervical, 74.  
tympanic, 781.  
ulnar, 291.  
cutaneous, anterior, 291.  
posterior, 291.  
umbilical, 543.  
uterine, 606.  
vaginal, 606.  
vertebral, 73. 178.  
of the vertebræ, 436.  
vertebro-costal, 382.  
lumbar, 416. 580.  
vesical, 605.  
Velum interpositum, 222.  
pendulum palati, 133.  
Vena cava, inferior, 513.  
superior, 366.

- Vena portæ, 519. (d) 546.  
 Venæ cavæ hepaticæ, 547.  
 Venous arch of the foot, 728.  
     of the hand, 291.  
 Ventricles of the brain, 215.  
     fifth, 218.  
 Ventricles, fourth, 235.  
     lateral, 216.  
     third, 222.  
 Ventricles of the heart, 348.  
     left, 356.  
     right, 353.  
     structure of, 360.  
     of the larynx, 165.  
 Vermiform appendix, 533.  
     processes, 230. 235.  
 Vertebral artery, (o) 72. (c) 177. (d)  
     186.  
     plexus, 178.  
     vein, 73. (o) 178.  
 Vessels of the brain, 186.  
     of the dura mater, 17.  
 Veru montanum, 618.  
 Vesica urinaria, 614.  
 Vesical artery, inferior, 601.  
     superior, 601.  
 Vesical plexus of nerves, 609.  
     veins, 605.  
 Vesicula prostatica, 618.  
 Vesiculæ seminales connections, 592.  
     structure, 613.  
 Vestibule of the ear, 783.  
     artery of, 790.  
     nerve of, 791.  
     of the vulva, 626.  
 Vidian artery, 149.  
     nerve, 147.  
 Villi, intestinal, 530.  
 Vitreous body, 768.  
     fluid, 769.  
 Vocal cords, 166.  
 Vulva, 625.  
 Wharton's duct, 103.  
 Winslow's foramen, 504.  
 Wrisberg's nerve, 259. 276. 282.  
 Wrist joint, 327.  
 Yellow spot of Scæmmerring, 766, 767.  
 Zygomaticus, major muscle, 28.  
     minor, 28.

THE END.



LONDON:

 SPOTTISWOODES and SHAW,  
 New-street-Square.

